

**“A RANDOMIZED PROSPECTIVE STUDY ON
LIFT(LIGATION OF INTERSPHINCTERIC FISTULA
TRACT) AND FISTULECTOMY IN PATIENTS WITH
GRADE I AND II ST. JAMES UNIVERSITY
CLASSIFICATION FISTULA IN ANO” AT GOVT. KILPAUK
MEDICAL COLLEGE HOSPITAL.”**

Dissertation submitted to

**THE TAMILNADU DR. M.G.R. MEDICAL UNIVERSITY,
CHENNAI**

With partial fulfillment of the regulations for the award of the degree of

M.S (General Surgery)

Branch-I



Government Kilpauk Medical College

Chennai

May -2018

BONAFIDE CERTIFICATE

This is to certify that the dissertation entitled **“A Randomized prospective Study on LIFT (Ligation of intersphincteric fistula tract) and Fistulectomy in patients with grade I and II St. James university classification Fistula in ano”** at Govt. Kilpauk Medical College Hospital is a bonafide work of Dr. VENKATESH. B. K. submitted to The Tamilnadu Dr.M.G.R Medical University in partial fulfillment of requirements for the award of the degree of M.S. BRANCH I (GENERAL SURGERY) examination to be held in MAY, 2018.

Prof. M. Alli, DGO., M.S.,

Professor of General Surgery
Govt. Kilpauk Medical College,
Chennai – 600 010.

Prof. R. Kannan, M.S.,

H.O.D, Dept. of General Surgery
Govt. Kilpauk Medical College,
Chennai – 600 010.

PROF. P.VASANTHAMANI, MD., DGO., MNAMS., DCPSY., MBA

DEAN

Government Kilpauk Medical College & Hospital

Chennai – 600 010

DECLARATION BY THE CANDIDATE

I hereby declare that this dissertation titled “**A Randomized prospective study on LIFT(Ligation of intersphincteric fistula tract) and Fistulectomy in patients with grade I and II St. James university classification Fistula in ano**” at Govt. Kilpauk Medical College Hospital is a bonafide and genuine research work carried out by me in the Department of General Surgery, Government Kilpauk Medical and Hospital, Chennai-10, under the guidance of our Chief **Prof.Dr.M. ALLI DGO.,MS.,** Government Kilpauk Medical College and Hospital.

This dissertation is submitted to **THE TAMILNADU DR. M.G.R. MEDICAL UNIVERSITY, CHENNAI** in partial fulfilment of the University regulations for the award of M.S degree (General Surgery) Branch I, examination to be held in MAY 2018.

Date:

Place: Chennai

Dr. B. K. VENKATESH

CERTIFICATE BY THE GUIDE

This is to certify that the dissertation titled “**A Randomized prospective study on LIFT(Ligation of intersphincteric fistula tract) and Fistulectomy in patients with grade I and II St. James university classification Fistula in ano**” in the General Surgery Department at Govt. Kilpauk Medical College Hospital is a bonafide research work done by Dr. B. K. Venkatesh, post graduate in M.S. General Surgery, Government Kilpauk Medical College & Hospital, Chennai-10 under my direct guidance and supervision in my satisfaction and in partial fulfillment of the requirements for the degree of **M.S. General Surgery**.

Date:

Place: Chennai

Prof. M. ALLI DGO., M.S.,
Professor of General Surgery,
Govt. Kilpauk Medical College,
Chennai-10

ACKNOWLEDGEMENT

I am most thankful to **Prof. P. VASANTHAMANI MD., DGO., MNAMS., DCPSY., MBA.,** Dean, Kilpauk Medical College and Hospital for giving me the opportunity to conduct this study in the Department of General Surgery, Government Kilpauk Medical College & Hospital, Chennai-10.

I thank **Prof. R. Kannan M.S,** Professor and Head of the department of General Surgery for his relentless care and concern that he has shown towards me to bring out this dissertation.

My deepest gratitude to my guide and mentor **Prof. M. ALLI DGO., M.S.,** Professor of the Department,, Department of General Surgery, Kilpauk Medical College, who has inspired me immeasurably during my training as a post graduate student.

I also acknowledge the invaluable advice and inputs received from **Dr. Vijayakumar. K. K M.S, Dr. Arun. D M.S, Dr. Chandrabose Ambedkar M.S, Dr. Amilthan M.S and Dr. Jayalakshmi M.S** in shaping up this study.

This study would have not been possible without the support of my fellow post graduates and interns who have been a great source of help.

The most important part of any medical research is patients. I owe a great deal of gratitude to each and every one of them.

I would like to thank God for all that he has bestowed upon me.

I would like to thank my parents for making me who I am today and for supporting me in every deed of mine.

I thank each and every person involved in making this manuscript from inception to publication.



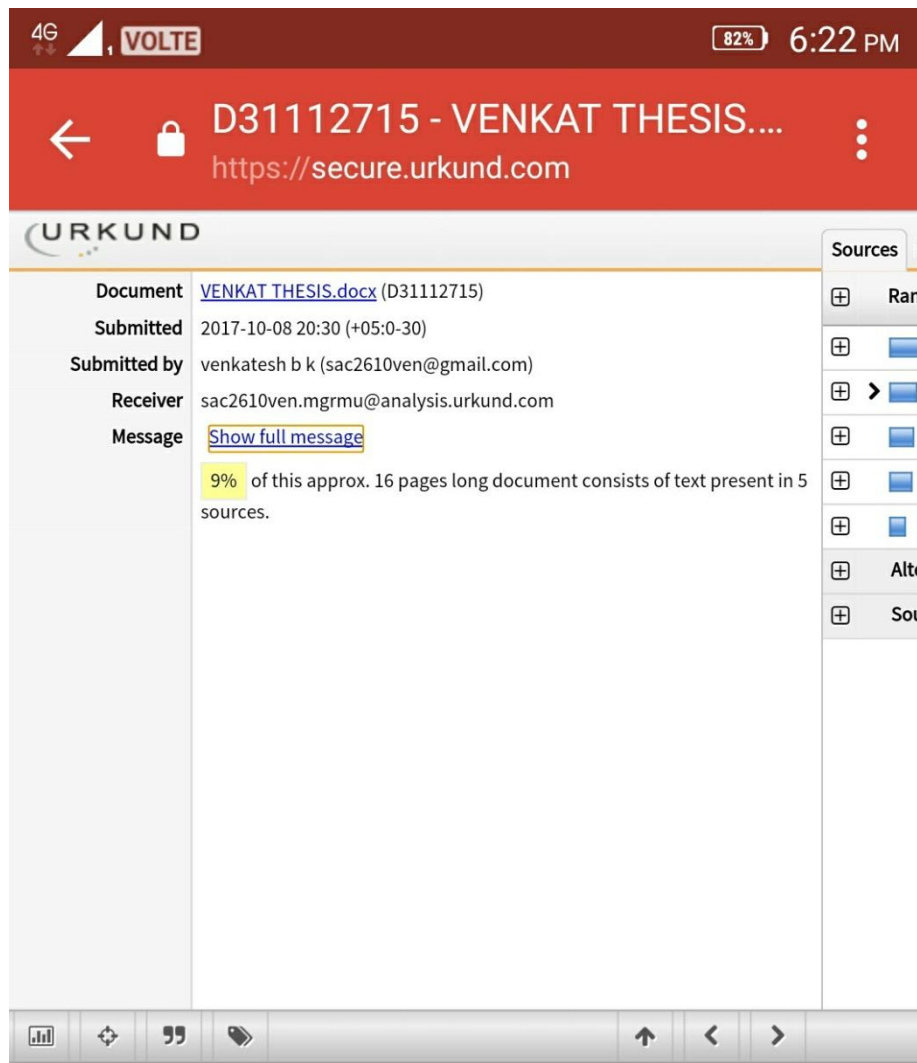

"A Randomized prospective Study on LIFT(Ligation of intersphincteric fistula tract) and Fistulectomy in patients with fistula in ano" At Govt. Kilpauk Medical College Hospital.">

| | | | |
|--|-----|--------|------------|
| 76% | # 1 | Active | Urkund' |
| submitted to | | | submitte |
| The Tamilnadu Dr. M.G.R. Medical University, Chennai With | | | Tamil N |
| partial fulfilment of the regulations for the | | | partial fu |
| award of the degree of | | | |
| M.S (General Surgery) Branch-I | | | |
| Government Kilpauk Medical College | | | |
| Chennai May -2018 BONAFIDE CERTIFICATE This is to certify that the | | | |

INSTITUTIONAL ETHICS COMMITTEE
GOVT. KILPAUK MEDICAL COLLEGE,
CHENNAI-10

Protocol ID. No.19/2017 Meeting held on 20/01/2017
CERTIFICATE OF APPROVAL

The Institutional Ethical Committee of Govt. Kilpauk Medical College, Chennai reviewed and discussed the application for approval
"A Randomized Prospective Study on LIFT(Ligation of Intersphincteric Fistula Tract) and Fistulaectomy in patients with grade I and II St.James university classification fistula in ano at Govt. Kilpauk medical college hospital " submitted by
Dr.B.K.Venkatesh, Postgraduate in General Surgery, Govt. Kilpauk Medical College, Chennai.

The Proposal is APPROVED.

The Institutional Ethical Committee expects to be informed about the progress of the study any Adverse Drug Reaction Occurring in the Course of the study any change in the protocol and patient information /informed consent and asks to be provided a copy of the final report.


DEAN
Govt. Kilpauk Medical College,
Chennai-10.


14/2/17

TABLE OF CONTENTS

| S.NO | TITLE | PAGE NO |
|-------------|--------------------------------------|----------------|
| 1 | AIMS OF STUDY | 1 |
| 2 | HISTORY | 2 |
| 3 | REVIEW OF LITERATURE | 4 |
| 4 | METHODS AND MATERIALS | 50 |
| 5 | OBSERVATION AND DATA ANALYSIS | 54 |
| 6 | DISCUSSION | 68 |
| 7 | CONCLUSION | 74 |
| 8 | BIBLIOGRAPHY | |
| 9 | MASTER CHART | |

AIMS OF STUDY

This study form compares two approaches to FISTULA IN ANO repairs, LIFT and Fistulectomy, in a tertiary care set up.

In view of the large number of Fistula in ano cases being treated in this hospital it has been considered worthwhile due to cost effectiveness and infrastructure available to us, at the moment. The study compares these two techniques regarding:

- a. Duration of surgery
- b. Post operative wound healing time
- c. Post operative wound infection rate
- d. Short term incontinence

HISTORY

HISTORY

- Treatment of Fistula in ano date back to the days of Hippocrates. Today, the Cryptoglandular Basis of Parks classification is the widely accepted one. Treatment of intersphincteric fistula has proved most challenging as it crosses the external sphincter. Though various treatments have been suggested over the years, there is no absolute Gold Standard.
- Hippocrates used horse hair with lint as seton which was periodically tightened.[1]
- Albucascus and John of Ardene tried to rely on patience for treatment but patients often wanted quick treatments.
- Complex fistulas treatment using setons has been described in ‘Treaties of Fistulas’ by Ardene.
- Frederick Salmon successfully treated Charles Dickens in 1835, urging him to open “ The Infirmary for the Relief of the Poor Afflicted with Fistula and other diseases of the Rectum”. It was then renamed as St.Mark’s Hospital for Fistula and other diseases of the rectum.
- Sir Lockhart Mummery remarked that treatment of fistula is usually difficult , more so than complete excision of rectum or gastroenterostomy.[1]

- Recently many treatment options have popped up for Fistula in ano. Anal advancement flaps are argued to be the best even though requirement of greater skill, pain, bleeding and other complications pose counter arguments.
- Fistula plugs are considered effective based on a trial in UK but their efficacy compared to other methods is not well demonstrated.
- Ligation of intersphincteric fistula tract (LIFT) and its modifications have produced promising results.
- Treatment of Fistula in ano aims at getting rid of the fistula, preserving sphincter function and preventing recurrence. Prognosis is usually affected by complexity and underlying disease that caused the fistula in the first place.

REVIEW OF LITERATURE

ANATOMY

The Pelvic cavity in the body consists of an inlet and outlet in which the outlet is formed by Levator Ani and the Coccygeous. The Perineal region is a diamond shaped area medial to the thighs appreciated well in the lithotomy position.

Anterior apex is formed by the inferior aspect of arcuate ligament and pubic segments while the posterior apex is formed by the coccyx.[2]

Anterolaterally this extends till Ischiopubic ramus and posterolaterally extends till the Sacrotuberous ligaments. Ischial tuberosity divides the region into the urogenital and Anal triangle.

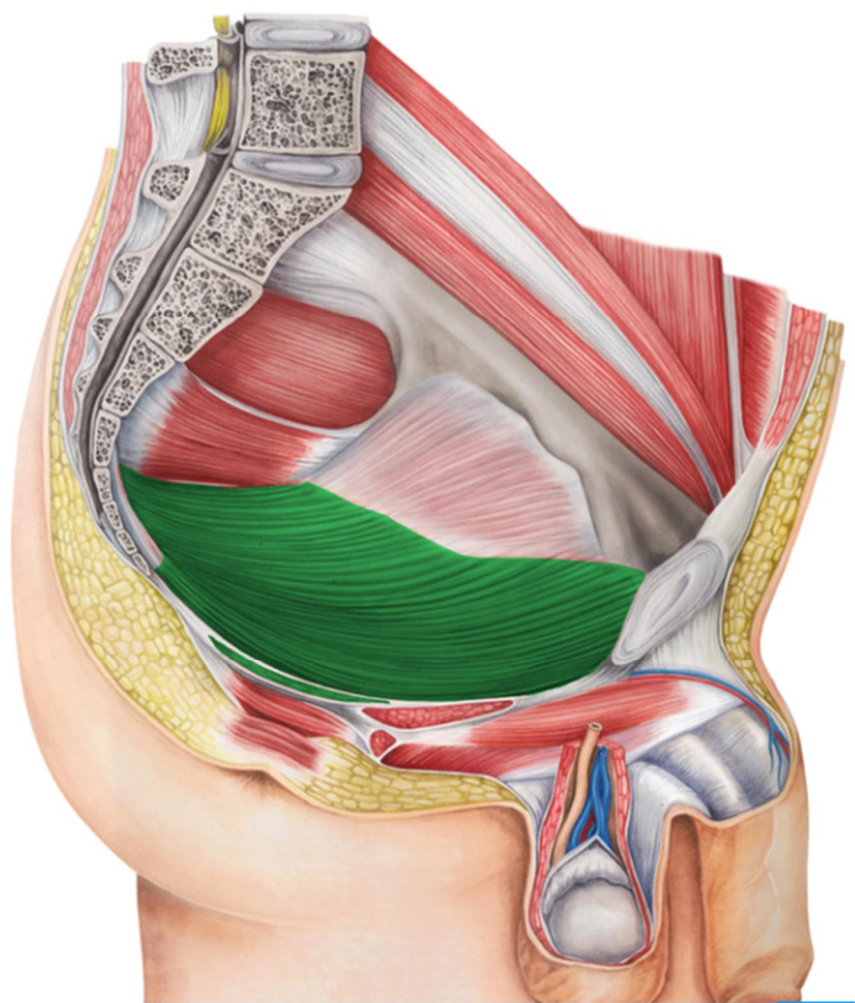

BOUNDARIES OF PERINEAL REGION

Anal triangle includes the anal orifice with the respective external genitalia. The midpoint of Interischial line , posterior to the posterior commissure of Vagina is the surface marking of Perineal body.

Gynecological perineum which facilitates excretion , ejection and reproduction is marked at the midpoint of Interischial line and the Anus. It consists of many blood vessels , lymphatics and nerves. The rich innervation of Perineum makes it highly sensitive.

Anatomical Borders:



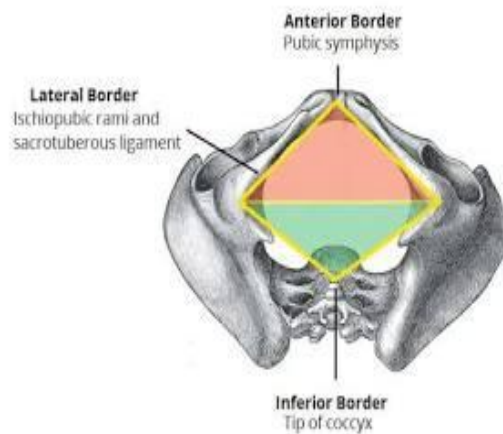

Surface Borders:



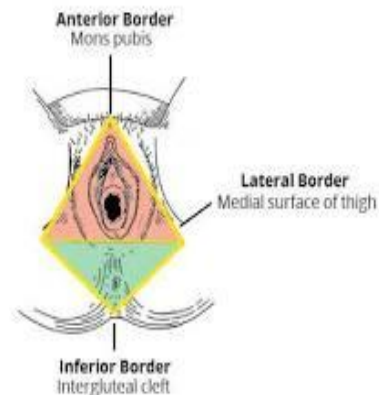

UROGENITAL TRIANGLE

Anterior portion of the perineal region bound by the Interischial line called the Urogenital triangle is almost similar in males and females exhibiting a few differences in its contents.

The perineal membrane also called the inferior fascia of the Urogenital diaphragm, is a sheet of fibrous tissue which divides the Perineal space into Superficial and Deep Perineal space.

Transverse perineal ligament is where the membrane is attached to the Arcuate ligament of the Pubic Symphysis in males and Pubourethral ligament in females.

The Deep Perineal pouch consists of

- Superficial Transverse muscles
- Pudendal neuromusculature
- Corpus Spongiosum
- Corpora Cavernosa

The Perineal body is a fibromuscular mass with many muscular attachments and forms an important structure in the Perineal region. It is related anteriorly to Bulbospongiosum, posteriorly to External Anal sphincter and superiorly to Rectoprostatic septum of the pelvis.[3]

Urogenital triangle

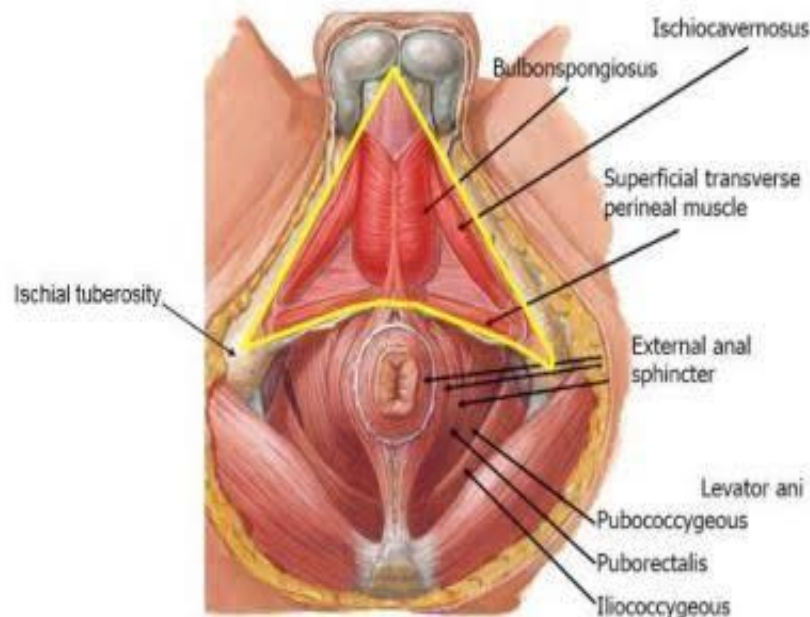

MUSCLES OF UROGENITAL TRIANGLE

The muscles used for reproductive process and urinary excretion are

- Superficial Transverse Perinei
 - Deep Transverse Perinea
 - Bulbospongiosus
 - Ischiocavernosus
1. Superficial Transverse Perinea which are attached to the Ischial Tuberosity and Perineal Body posterior to the Anus.
 2. Deep Transverse Perinei which are anteriorly deficient and attached to the Perineal Body and Ischiopubic Ramus

3. Bulbospongiosus in females inserts in the Corpora Cavernosa of Clitoris. While in males they are attached to the Transverse Superficial Perineal muscles. They assist mainly in voiding during micturition and expulsion of semen and vaginal secretions.
4. Ischiocavernosus present in males assists in stabilising the erect penis and is larger compared to the one in females which assists in erection of clitoris.



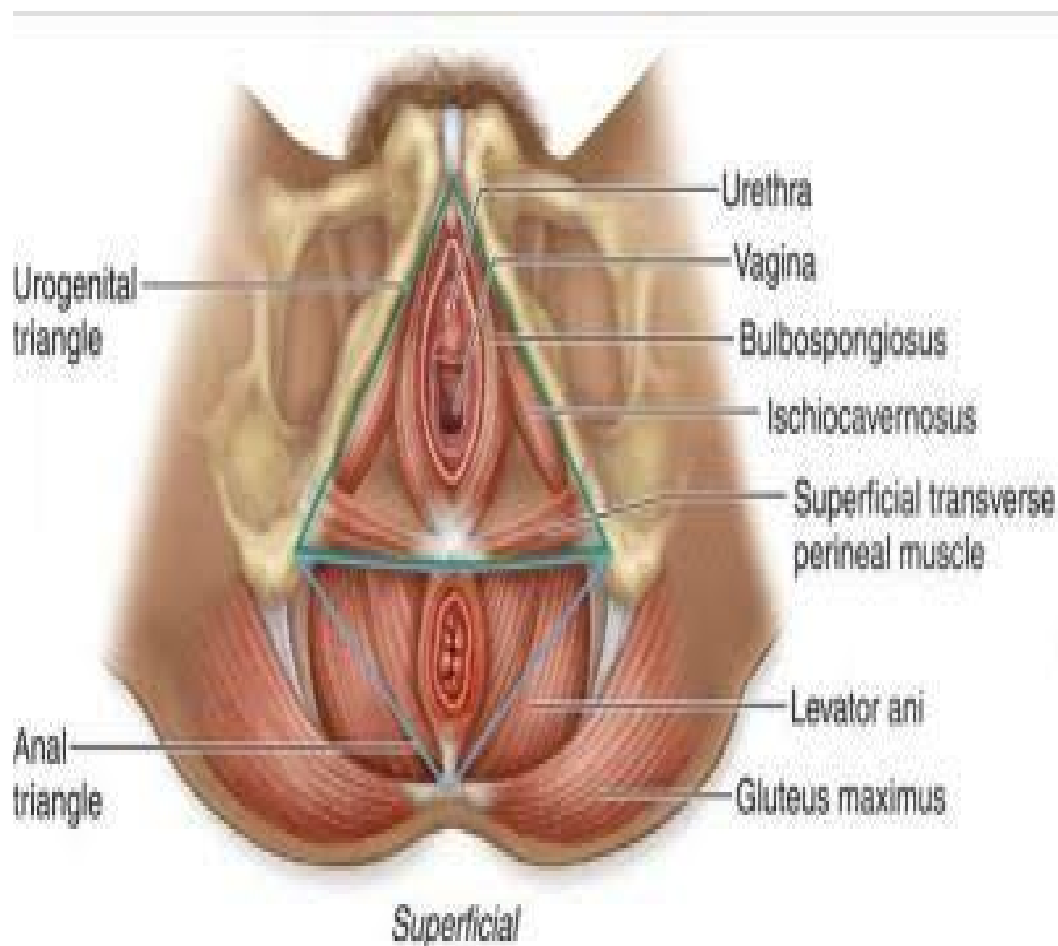

FEMALE UROGENITAL TRIANGLE

It consists of Mons Pubis , Labia Majora , Labia Minora , Clitoris , Vaginal and Urethral orifices. The muscles which are involved are Urethrovaginalis which as suggested by the name surround the Urethral and Vaginal orifices. Urethra and diaphragm divide the Urogenital diaphragm into two triangular halves which is held intact with the help of Pubourethral ligaments.



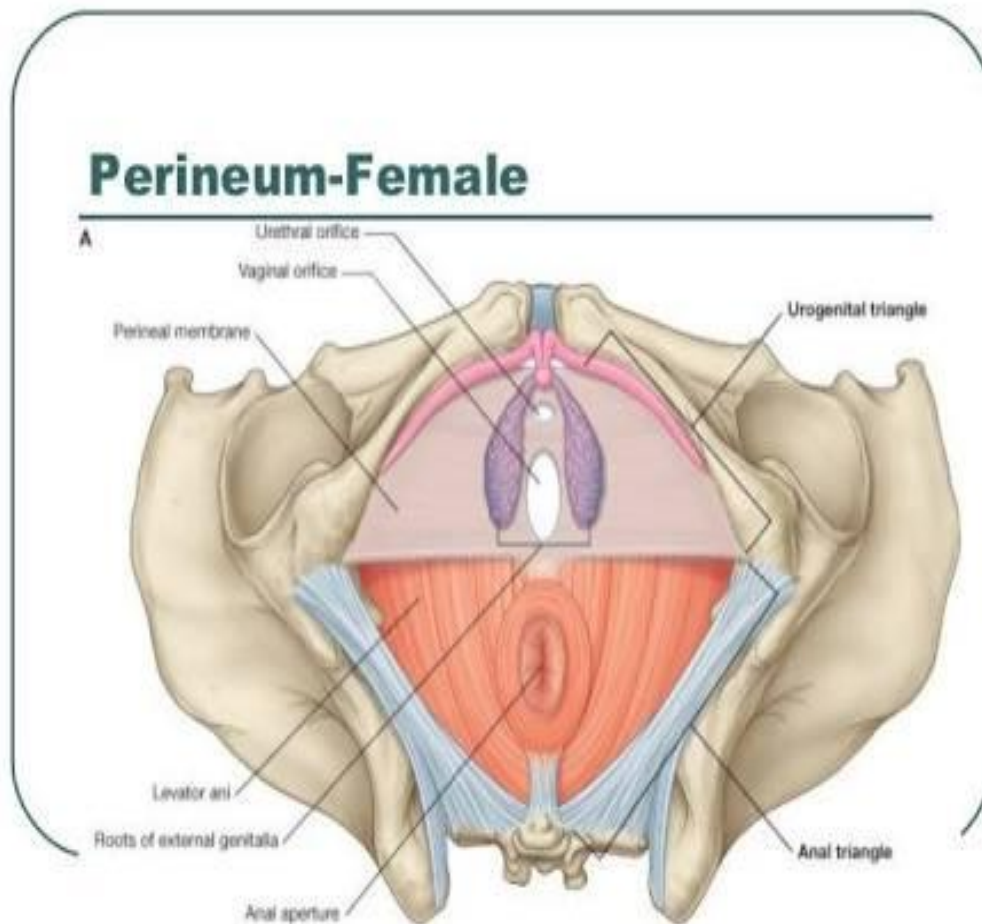

MALE UROGENITAL TRIANGLE

It consists of the Bulb of Penis and Scrotum which assist in the attachment of penis.

The nerves, vessels, Bulbourethral ducts, Urethra all pass over the Perineal membrane. The Perineal Raphe is continuous with the Perineal body.



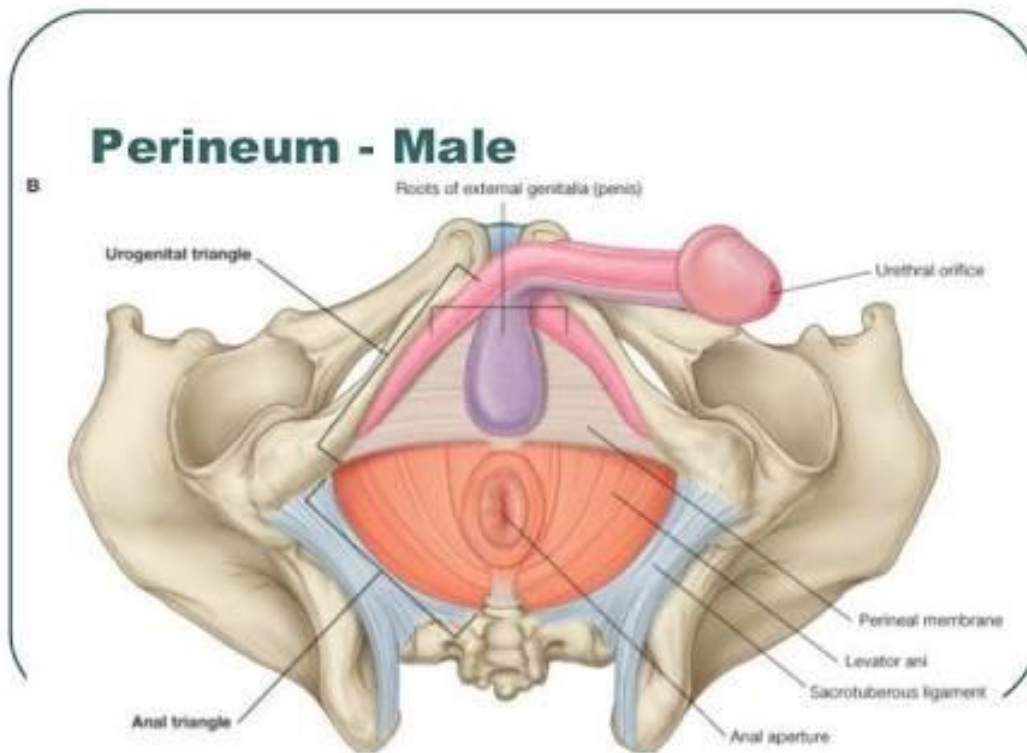

ANORECTAL TRIANGLE

The posterior part of the Perineal region is called the anorectal region which is considerably wider in females allowing the passage of baby through the pelvic cavity to be more convenient. The Urogenital triangle forms the anterior part with the Coccyx forming the apex. [3]

Not only the wider transverse diameter but also the anteroposterior distance between the Pubic Arch and Coccyx determines the passage of baby through the cavity.

The Ischioanal fossa with horse shoe shaped appearance present on either side of the Anal canal is limited medially by the sloping Levator Ani muscles and the External Anal sphincter and laterally by the Obturator Internus muscle and its fascia.

The deep fascia of Anal triangle covers the deep region of Ischioanal fossa while the Superficial fascia is the continuation of fascia of Perineal skin, buttocks and thigh.

The external anal sphincter on voluntary contraction restricts defecation and flatus.

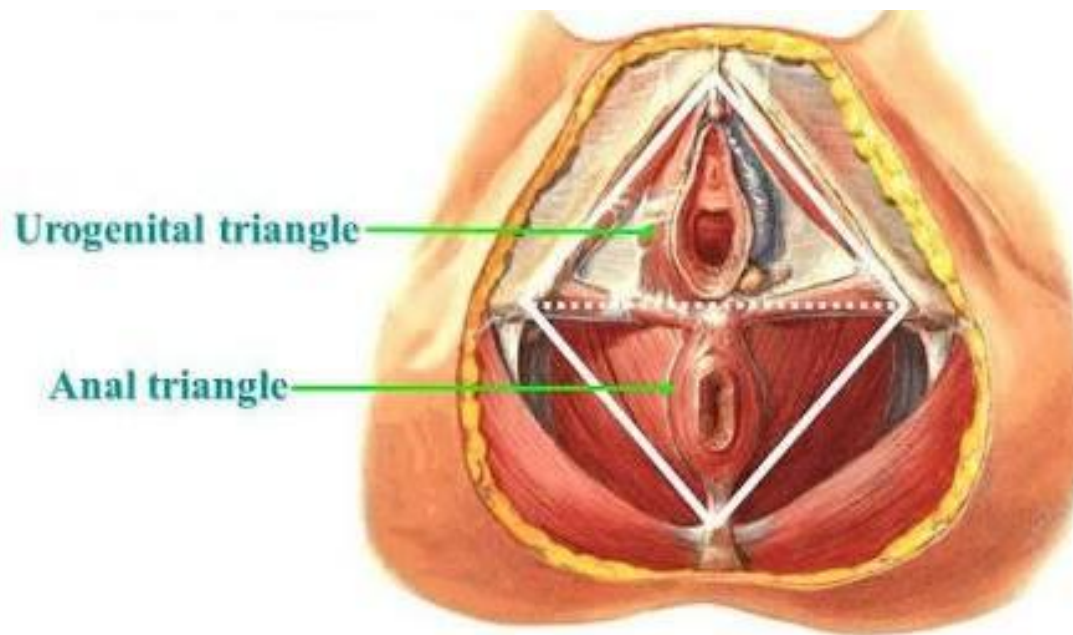

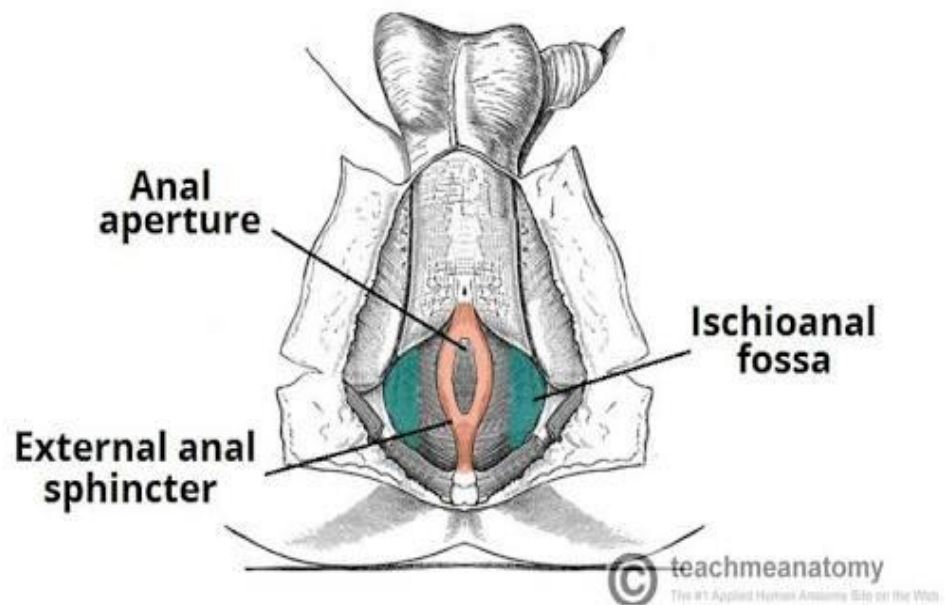

BLOOD SUPPLY

The chief supplying artery is the Internal Pudental Artery which gives cavernosal and dorsal arteries to the Penis and Vestibule, vaginal branches in females, are branches of Internal Iliac Artery.

The branches of Internal Pudental Artery are the Inferior Rectal Artery supplying the External Anal sphincter and the Perineal arteries anastomosing with Posterior Scrotal and Inferior Rectal arteries.

Their main region of supply includes Scrotum, Labia, Perineal body and Transverse Perinei muscles.[2,3]



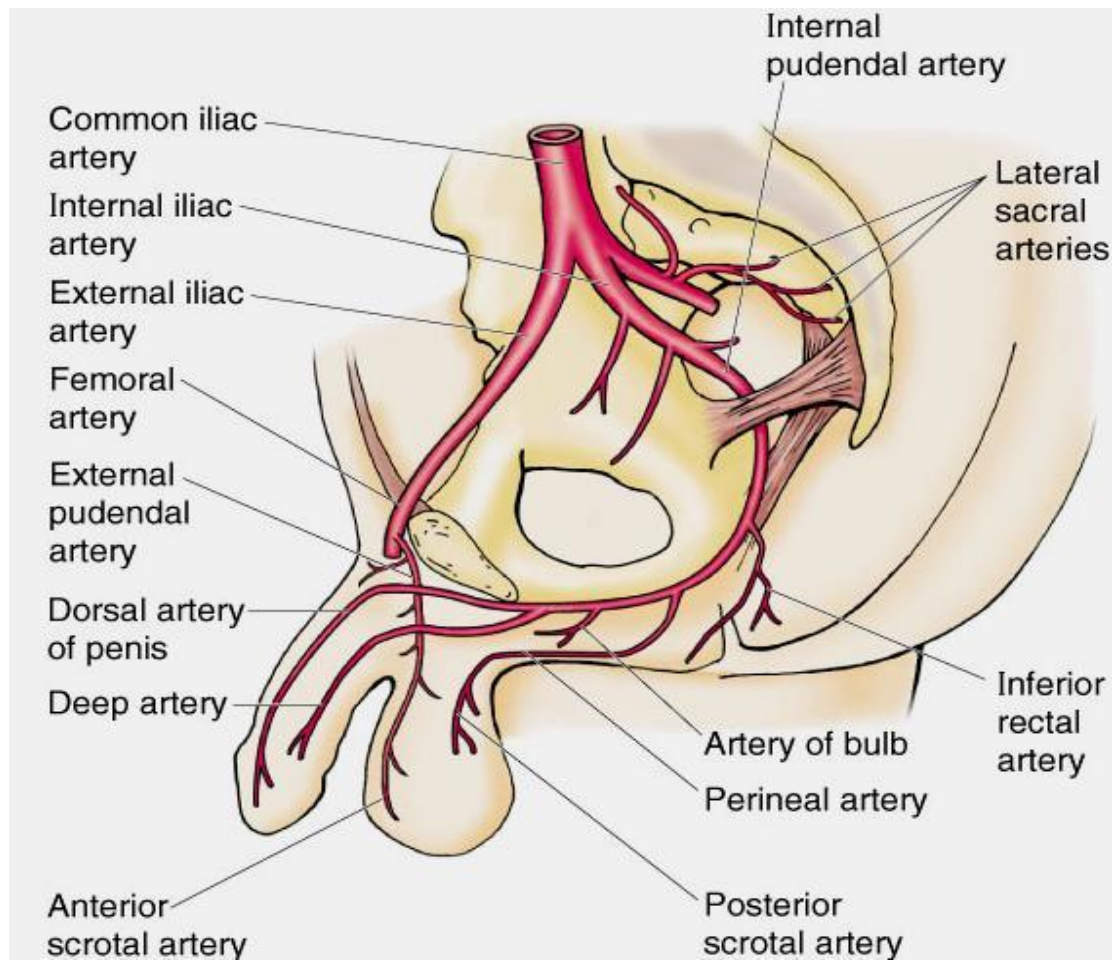

INNERVATION

The major source of innervation is the Pudendal nerves which includes the Inferior Rectal Nerve, Dorsal Nerve of Clitoris/Penis and the Perineal Nerve being the largest supplying the Transverse Perinei, Ischiocavernosus and Bulbospongiosus.

The External Anal sphincter and the skin surrounding the Anus is innervated by Inferior Rectal Nerve while Corpus Cavernosa is innervated by Dorsal Nerve of Clitoris / Penis.[2,3]



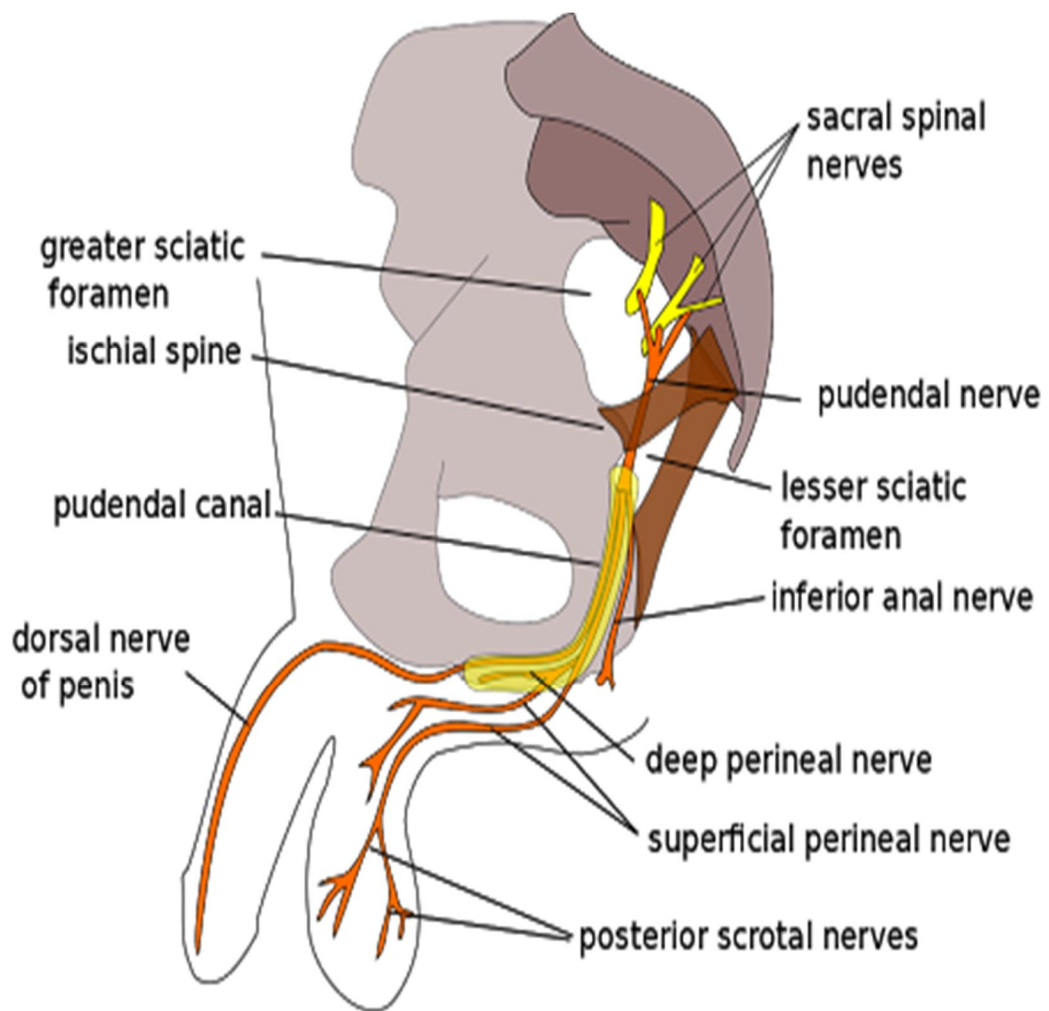

FISTULA IN ANO

BACKGROUND

Perianal fistula is an abnormal tract or cavity that connects a primary opening inside the anal canal to a secondary opening in the Perianal skin. These fistulas are often confused with Hidradenitis Suppurativa, infected Inclusion cysts, Pilonidal sinus or Bartholin gland abscesses in females.

They often arise due to infection resulting in abscess. Symptoms range from minor discomfort to pus discharge with hygiene problems to sepsis.

References to Fistula in ano date back from the time of Hippocrates. Late nineteenth and early twentieth centuries saw the works of prominent surgeons and physicians in this condition. Treatment remains challenging, surgery being the treatment of choice[4,5,6].

GOODSALL'S RULE

The Goodsall rule helps to anticipate the anatomy. It states that fistulas with external opening anterior to a plane passing transversely through the center of the anus will follow a straight radial course to the Dentate line and the fistulas with their openings posterior to this line will follow a curved course. Exceptions to this rule are external openings lying more than 3 cm from the anal verge.[7,8]



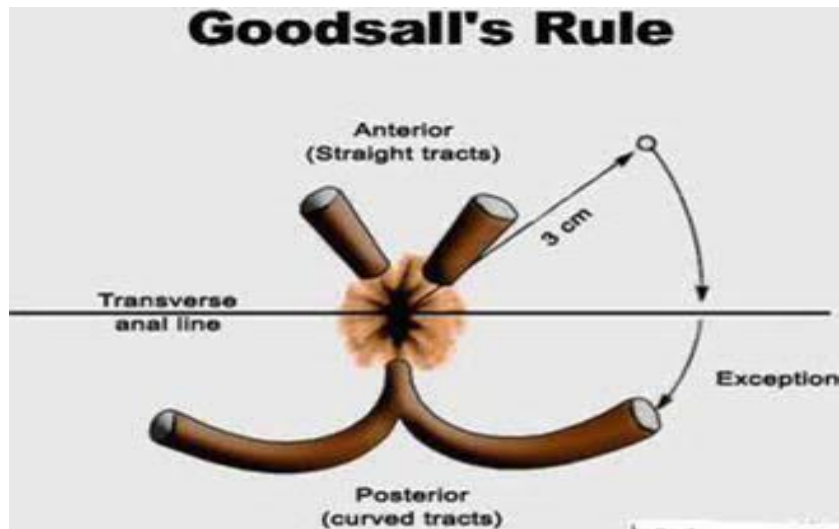

CLASSIFICATION

One of the most commonly used systems is the Parks classification system. According to this classification, Perianal fistulas are classified into four types[9]

- Intersphincteric
- Transsphincteric
- Suprasphincteric
- Extrasphincteric



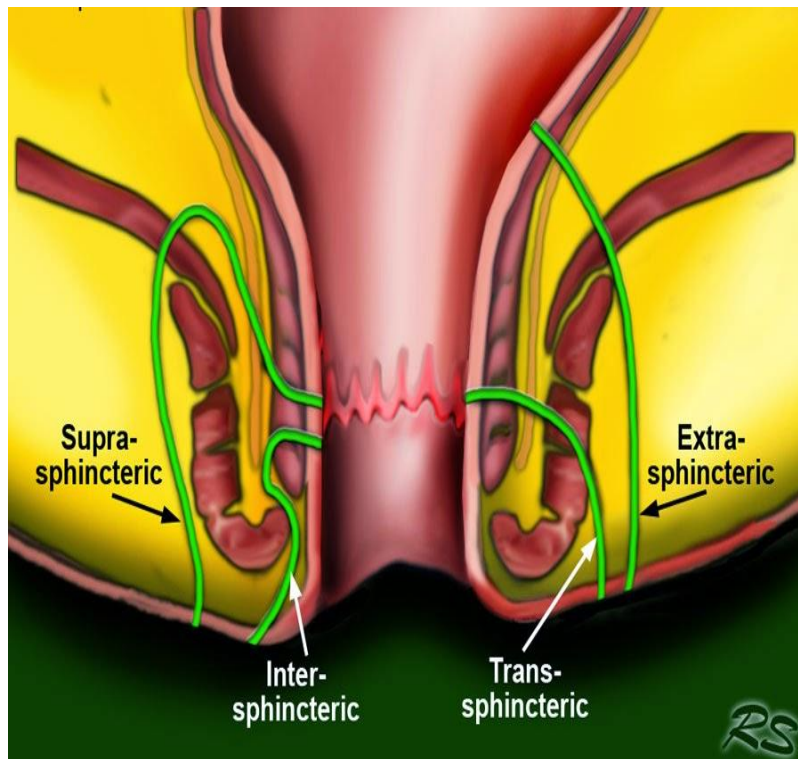

INTERSPHINCTRIC FISTULA

- Comprises of 70% fistulas
- Due to Perianal abscess
- Begins at Dentate line, tracks through the internal sphincter to the space between the two anal sphincters and terminates in the Perianal skin.



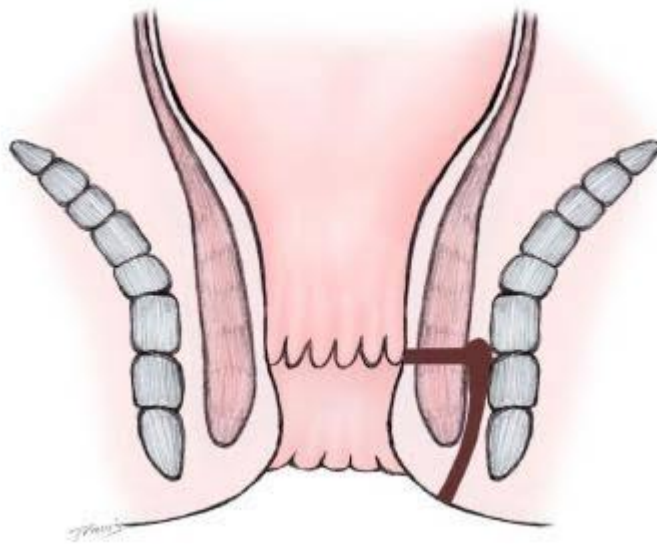

TRANS-SPHINCTERIC FISTULA

- Comprises of 25% fistulas
- Due to Ischiorectal fossa abscess
- Tracks from Dentate line into the Ischiorectal fossa to the Perianal skin.



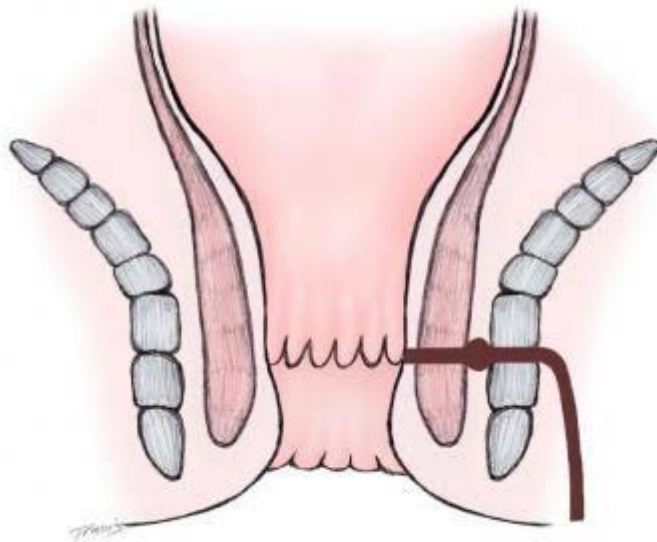

SUPRASPHINCTERIC FISTULA

- Comprises of 5%
- Due to Supralevator abscess
- Passes from the Dentate line to the Intersphincteric space superior to the Puborectalis, then curves downwards laterally to the External Anal sphincter into the fossa and finally into the skin.



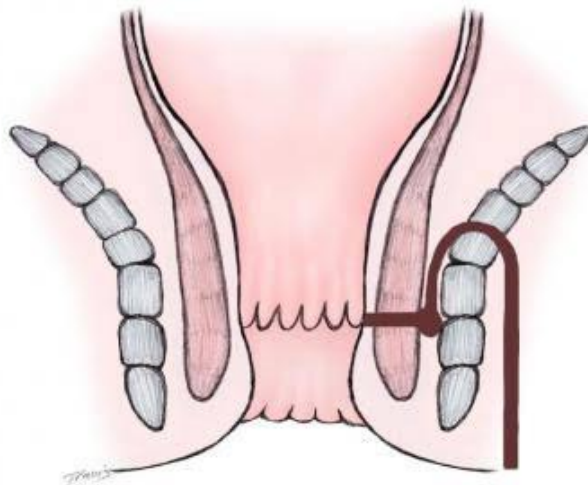

EXTRASPHINCTERIC FISTULA

- Only 1%
- Due to foreign body penetration, penetrating injury, Crohns disease, carcinoma, Pelvic Inflammatory Disease.
- Runs from the skin through the Ischiorectal fossa, tracks upwards and through Levator Ani to the Rectal wall completely outside the sphincter.



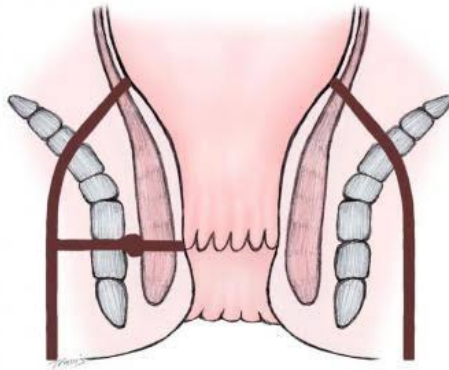

Procedural terminology gives the following types in classification of Perianal fistulas.

- Subcutaneous
- Submuscular
- Complex, recurrent
- Second stage

ETIOLOGY

- It is usually caused by a previous Anorectal abscess.
- The Anal crypt glands arranged circumferentially at the level of
- Dentate line provide a path for infecting organisms. After treatment a tract lined by granulation tissue is left behind.
- 7-40% of cases occur after an Anorectal abscess[10,11].
- Trauma, Crohn's disease, Anal fissure, carcinoma, radiation, TB and other causes may also predispose to Fistula in ano.
- Incidence of fistula from anal abscess ranges from 26%-38%.[12].

- Mean patient age is 38.3 years.[13]

CLINICAL PRESENTATION

- History of previous pain
- History of swelling and drainage of abscess
- Bleeding
- Diarrhea
- Skin excoriation
- External opening
- In a complex fistula, the patient may have history of Inflammatory Bowel Disease, Diverticulitis, previous radiation, TB, steroid therapy or HIV infection.

PHYSICAL EXAMINATION

The entire perineum must be observed for an external opening that may appear as an open sinus or elevation of granulation tissue.

Digital rectal examination (DRE) may reveal fibrous tract or cord beneath the skin. Spontaneous discharge of blood or pus may be expressible.

The relationship between the Anorectal ring and the position of the tract must be determined before the administration of anaesthesia.

Internal opening is usually imaged by Anoscopy. Proctoscopy in case of Rectal diseases is indicated. Most patients cannot tolerate even gentle probing of the tract.

WORK UP

LABORATORY STUDIES

Physical examination remains the mainstay though normal preoperative laboratory studies are to be performed.

IMAGING STUDIES

Routine evaluation does not make use of radiologic studies. However, such studies are useful to identify secondary tracts in recurrent disease.[14]

Fistulography

Radiographic images are used to outline the fistula tract following the injection of contrast via the internal opening.

It can be painful and requires the ability to visualize the internal opening. It is 16-48% accurate.[15]



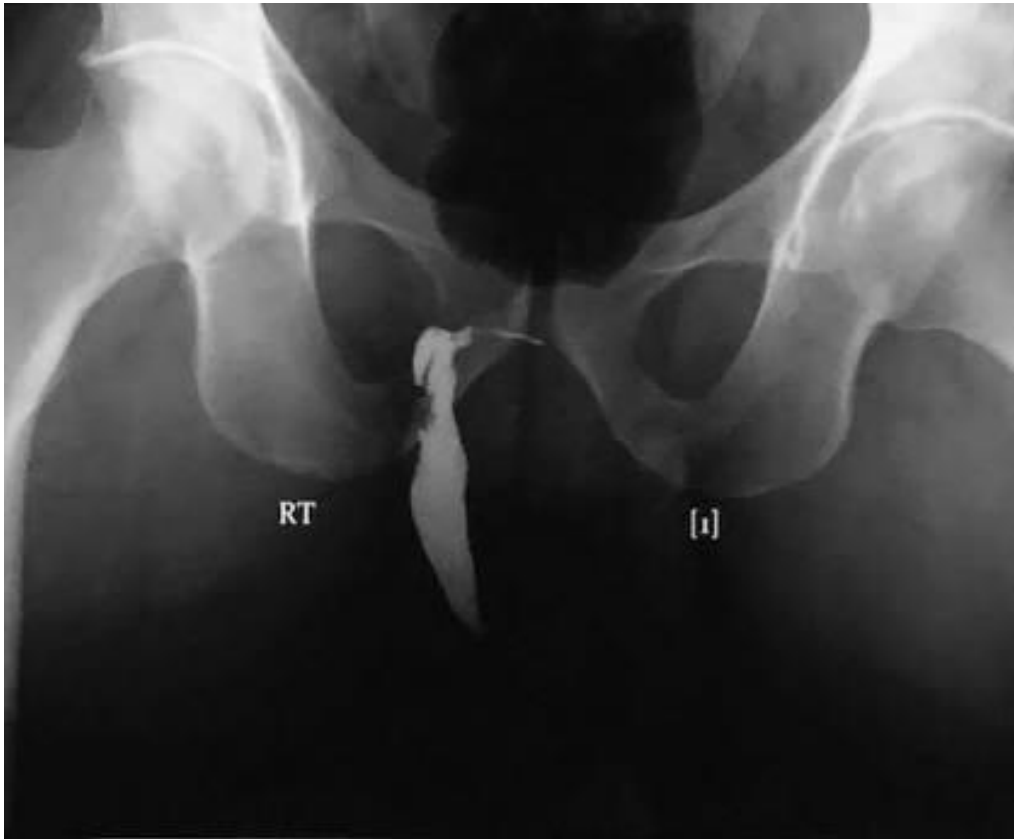

Endoanal/endorectal ultrasonography

A 7 MHz or 10 MHz ultrasound transducer is passed into the Anal canal to differentiate between Intersphincteric and Transsphincteric lesions. Suprasphincteric lesions are defined using water filled balloon transducer.

Missed internal openings and those outlining the fistula tract can be aided by adding hydrogen peroxide through the external opening. It is better than physical examination in detecting the internal opening.[16]



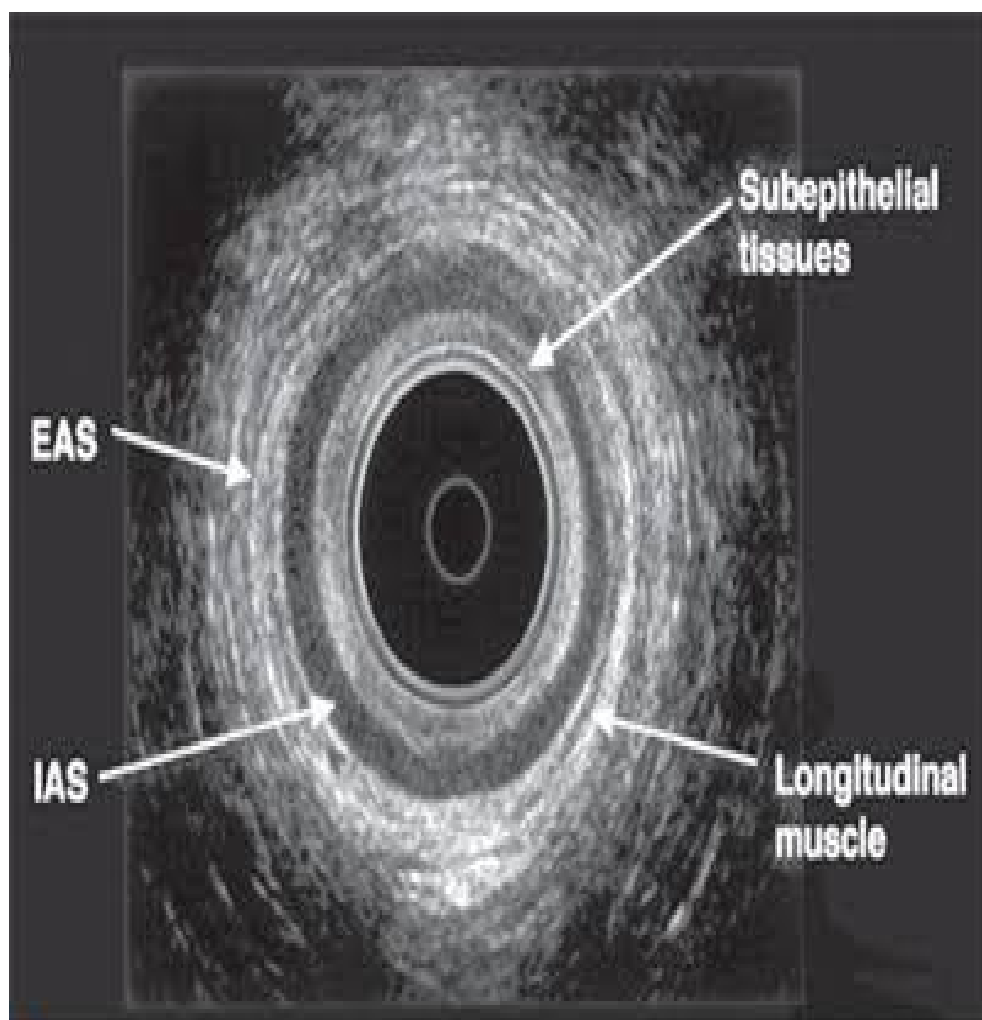

A

Magnetic resonance imaging

They show the concordance with operative findings. They are the study of choice for complex and recurrent fistulas. It provides information on otherwise unknown secondary extensions, thus reducing recurrence rates.[17,18]

There is special classification for Perianal fistulas based on MRI imaging. It is **St. James university hospital classification**. It includes five grades.

GRADE 1

Simple linear Intersphincteric fistula.

GRADE 2

Intersphincteric fistula associated with abscess or secondary tracts.

GRADE 3

Transsphincteric fistula.

GRADE 4

Transsphincteric fistula associated with abscess or secondary tracts.

GRADE 5

Supralevator and Transelevator extension



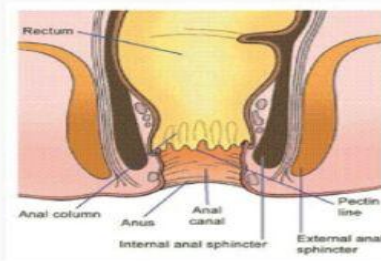

A-Normal anatomy



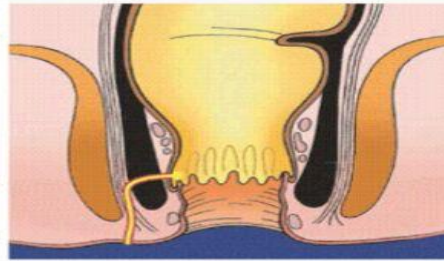

B-Intersphincteric (Grade I)



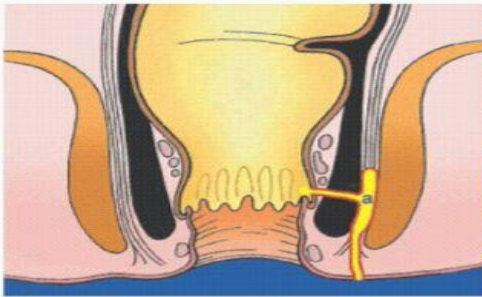

C-Intersphincteric with abscess formation (Grade II)



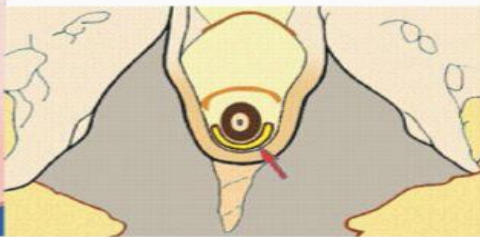

D-Intersphincteric horseshoe (Grade II)



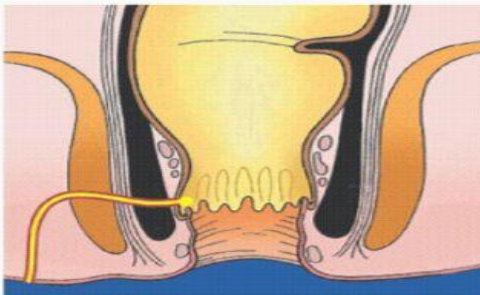

E-Trans-sphincteric fistula (Grade III)



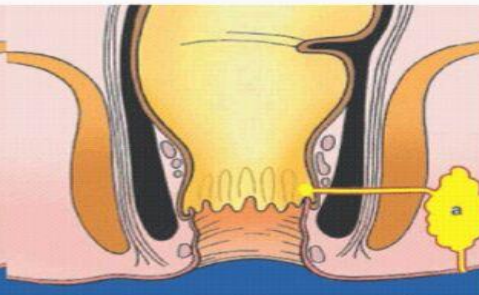

F-Trans-Sphincteric fistula with abscess (Grade IV)



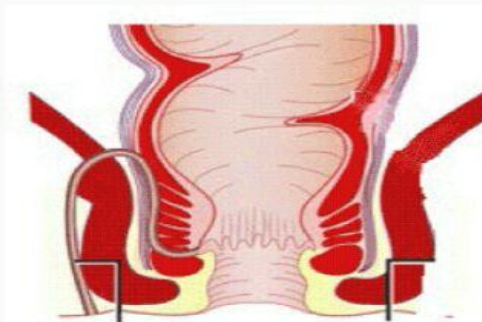

G-Supra-sphincteric fistula (Grade V)



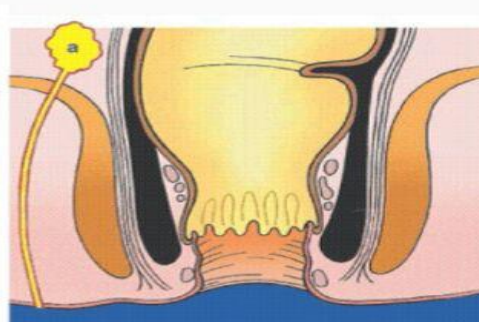

H-Extra-sphincteric (Grade V)

Computed tomography

It is indicated in case of Perirectal Inflammatory Disease to delineate fluid pockets. Oral and rectal contrasts are administered.

Barium enema/small bowel series

Patients with complex multiple fistulas and recurrent disease benefit by this method.

Anal manometry

It is rarely used to evaluate Fistula in ano. However it is used for operative planning.

Surgical division of sphincter mechanism is avoided if a decrease in pressure is found.

PROCEDURES

EXAMINATION UNDER ANAESTHESIA

It is done before surgical intervention if outpatient evaluation is not comfortable or not sufficient.

They help to locate the course and identify the internal opening.

1. Hydrogen peroxide, milk or dilute Methylene Blue is injected into the external opening and egress at the Dentate line is observed.

2. Dimpling or protrusion of the involved crypt may be caused by traction of external opening.

3. A blunt tip crypt probe is inserted through the external opening to reveal the direction of the tract.

PROCTOSIGMOIDOSCOPY/ COLONOSCOPY

It is done to rule out any associated disease in the rectum.



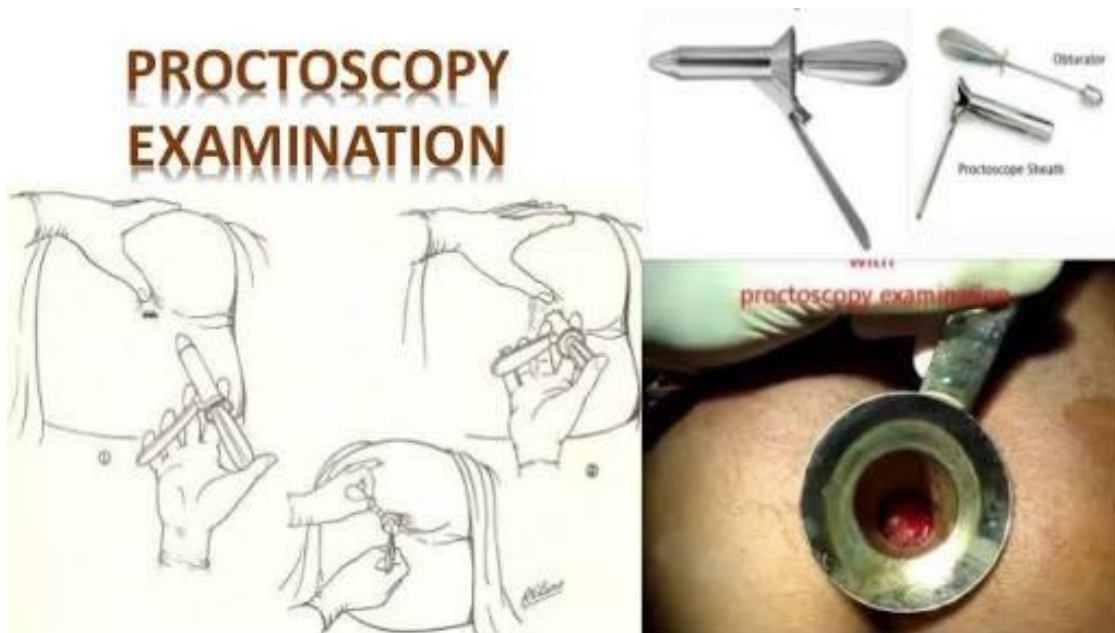

TREATMENT AND MANAGEMENT

APPROACH CONSIDERATIONS

Symptoms of recurrent Anorectal sepsis lead to therapeutic interventions. Acute cases require incision and drainage. In case of Crohn's disease, definitive repair requires the intra abdominal disease to be controlled. Pan proctocolectomy is indicated for recurrent fistulous disease with persistent sepsis.

Infliximab is responsive in 50-60% of Crohn's disease cases. Non symptomatic fistulas found on regular examination require no therapy.[19,20]

Preoperative considerations are

1. Rectal irrigation with enema.
2. General/ local anaesthesia or regional block
3. Preoperative antibiotics.
4. **Prone jack knife position** with buttocks apart.[21,22]

Intraoperative considerations are

1. Examination of the extent under anaesthesia.
2. Identifying the internal opening.
3. Local anaesthetic block at the end for post operative analgesia.

FISTULOTOMY

- 85-95% of the primary fistulas benefit by the laying open technique called Fistulotomy.[23,24,25,26,27]
- A probe is passed into the tract and the over lying tissues are divided, thereby opening the entire fibrous tract.
- At low levels, the internal and subcutaneous external sphincter are divided at right angles.
- Continence remains unaffected.
- Seton placement is done if the tract courses higher into the sphincter.
- Tract base granulation tissue should be completely removed by curettage.
- Internal healing before external closure is promoted by opening the wound out on the skin 1-2 cm adjacent to the external opening.
- Complete Fistulectomy creates larger wounds and offer no recurrence advantage.

Fistulotomy



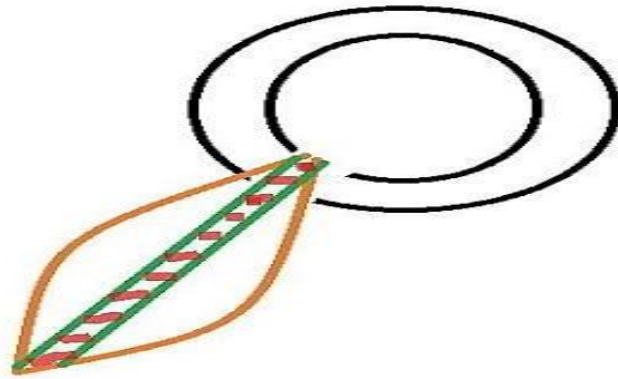

Fistulectomy





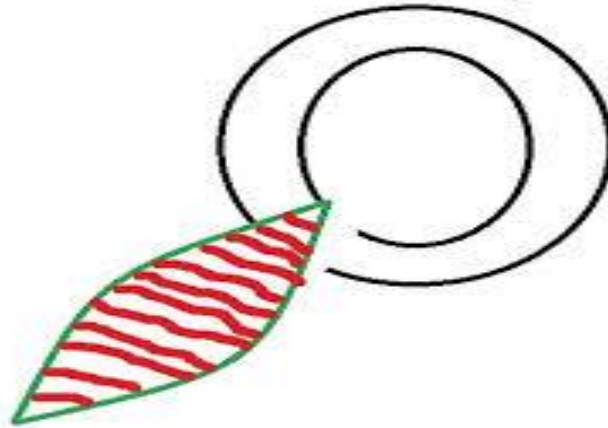

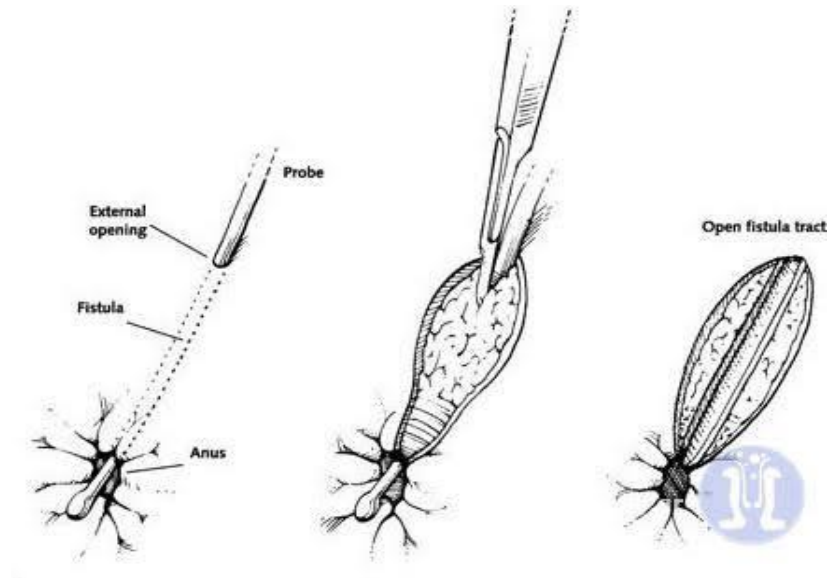

SETON PLACEMENT

- They are large silk sutures, silastic vessel markers or rubber bands that are threaded through the tract.
- They help to drain, to promote fibrosis and to cut through the fistula.
- They are useful in patients with complex, recurrent, anterior fistulas, poor preoperative sphincter pressures or in Crohn's disease.[28,29,30]



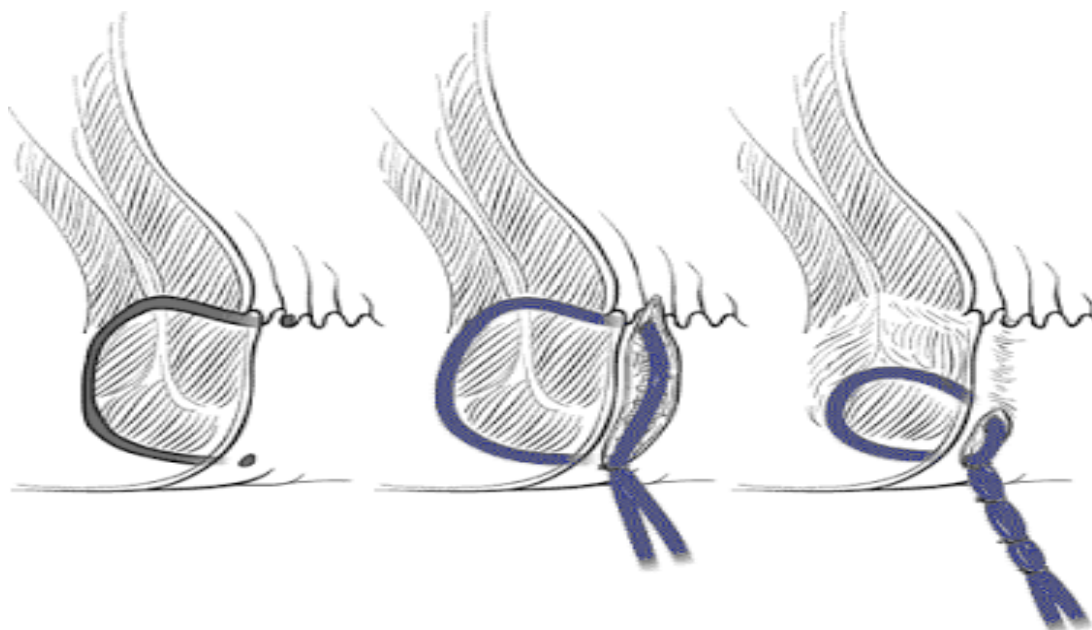

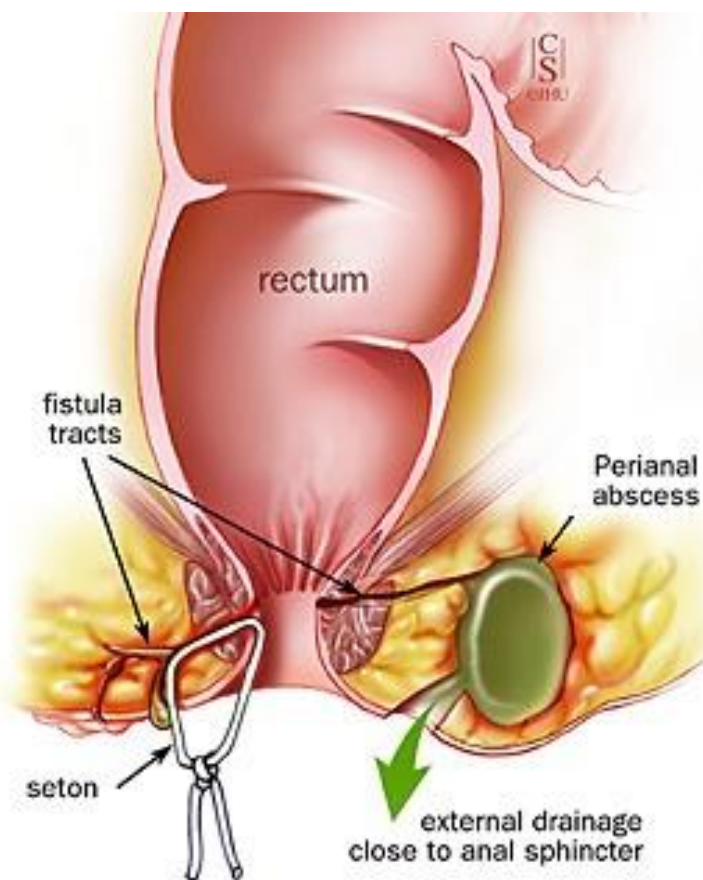

SINGLE STAGE SETON

- The seton is passed through the tract around the Deep External sphincter after opening the skin, subcutaneous tissue, Internal sphincter and subcutaneous External sphincter. It is then tightened and tied with a separate silk tie.

- Fibrosis occurs above the seton and exteriorizes the tract. It is tightened on subsequent visits and pulled through over 6-8 weeks.

- Recurrence of incontinence should be considered.

- However success rates are 82-100%.[31,32,33]

TWO STAGE SETON (DRAINING/FIBROSING)

- The seton is passed around the deep portion of the External sphincter. This is left loose to drain the Intersphincteric space and to promote fibrosis.

- After the wound is healed, the seton is removed without dividing the remaining encircled Deep External sphincter.

- Success rates are 60-78%.

MUCOSAL ADVANCEMENT FLAP

It is used specifically in chronic high fistula. It is a one stage procedure with no additional sphincter damage. However there is poor success in case of Crohn's disease or acute infection. Raise a rectal mucomuscular flap. Close the internal muscle defect with an absorbable suture and sew the flap over the internal opening so that the muscular repair is not overlapped by the suture line.[34,35]



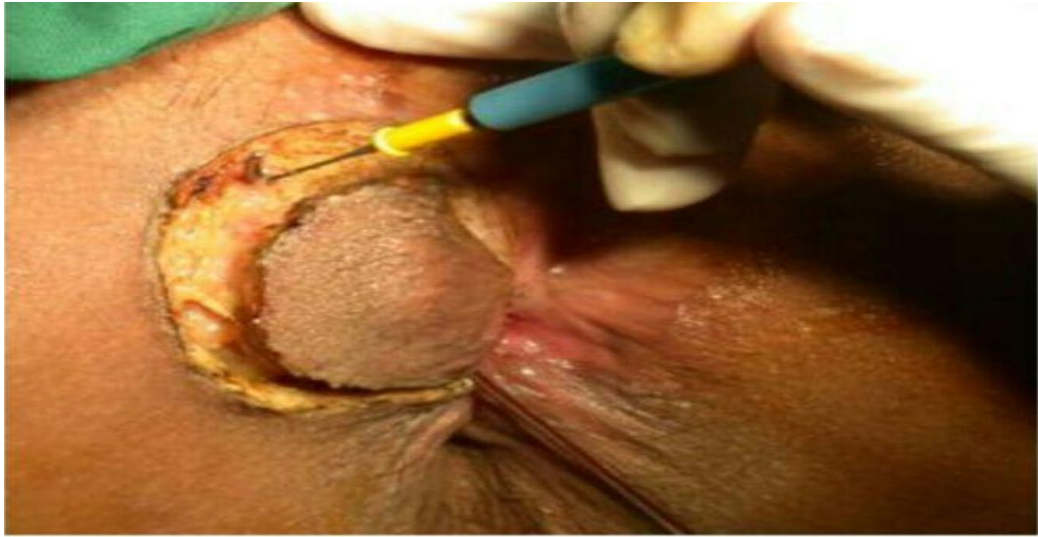

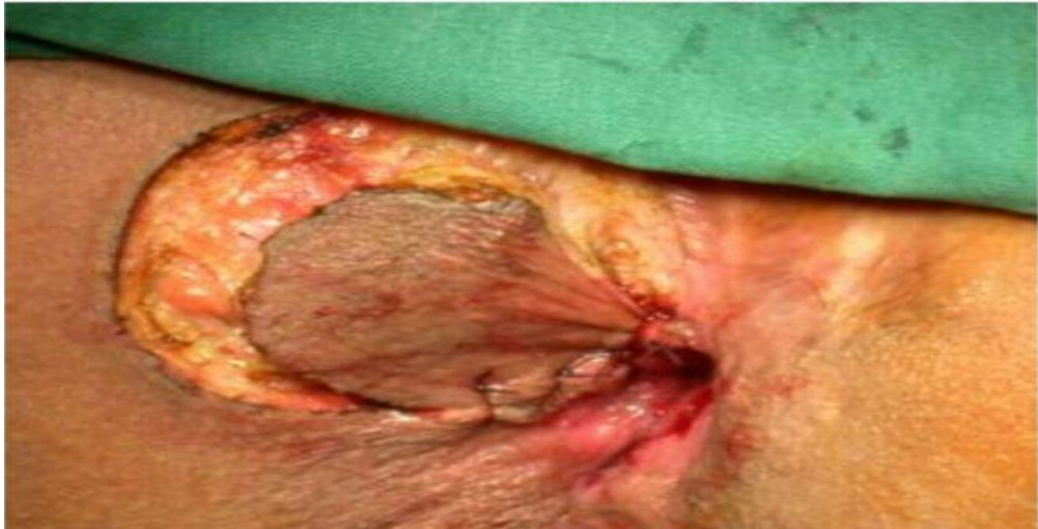

PLUGS AND ADHESIVES

- Biotechnological advancements have led to the developments of new tissue adhesives and Fistula plugs. They offer reduced postoperative morbidity and risk of incontinence.[36,37]
- Fibrin glue treatment with one year follow up shows 40-80% recurrence rate.
- Acellular dermal matrix, Gore Bio A fistula plug show early success rates in low fistulas.[38,39,40]
- In Fistulizing Anoperitoneal Crohn's disease, the plug is not found superior to seton removal.[41,42]
- Transsphincteric Fistula in ano is repaired by a combined sphincter sparing method of an anal fistula plug and a rectal advancement flap.[43,44,45]

Fistula Plug



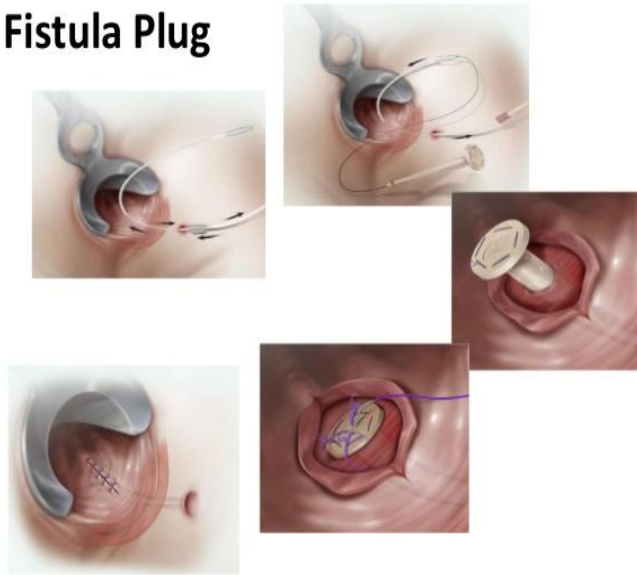

LIFT PROCEDURE

Ligation of intersphincteric fistula tract is done for complex Transsphincteric and Intersphincteric fistulas. The internal opening is closed securely and the infected cryptoglandular tissue is removed.[46]

On identifying the Intersphincteric tract, it is hooked with a small right angle clamp and ligated close to the Internal sphincter. The tract is divided distal to the point of ligation. It is confirmed by injecting hydrogen peroxide. The external opening and remnant tract is curetted. Finally the incision is sutured loosely with an absorbable suture. The curetted wound is left open for dressing.[47]

In 2007, Arun Rojanasukul, Thai colorectal surgeon developed this procedure for the first time. The healing percentages in the first report were 94% in 2007.[48,49]

In 1993, Matos et al described a total anal sphincter saving procedure. He described an intersphincteric approach for the fistulous tract and excision of Intersphincteric anal gland infection. The technique is not widely accepted.[50]

LIFT technique causes less trauma to internal sphincter when compared to the other fistula operative procedures.

Recurrence is higher than anorectal advancement flap. However time to return to work is shorter.



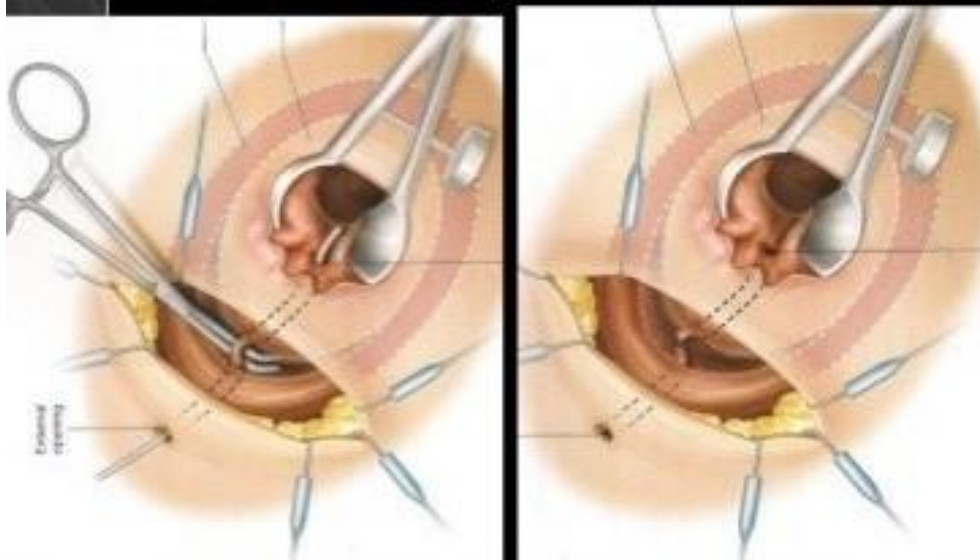

LIFT Procedure

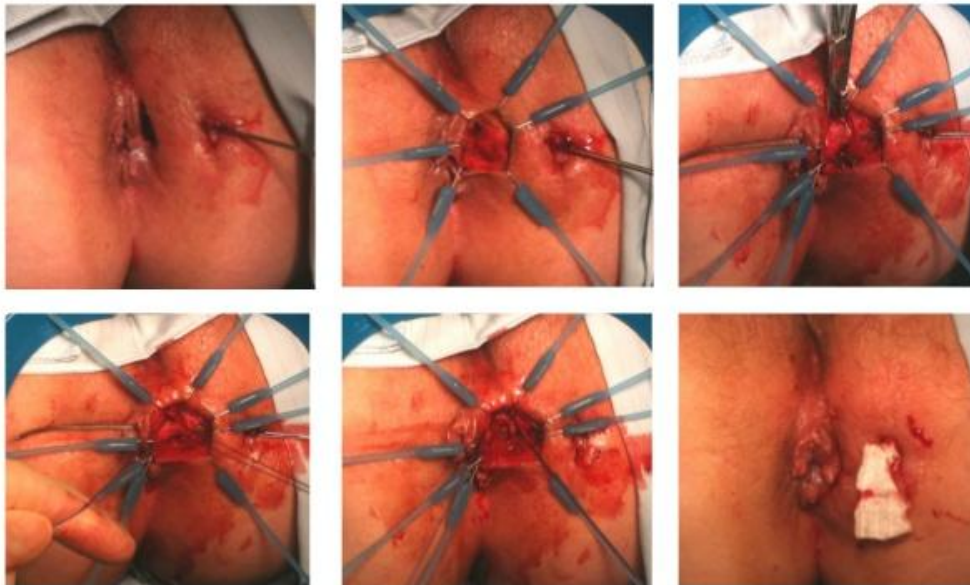

The steps of novel LIFT procedure are as follows

1. Identify the internal opening by injecting dye through the external opening.



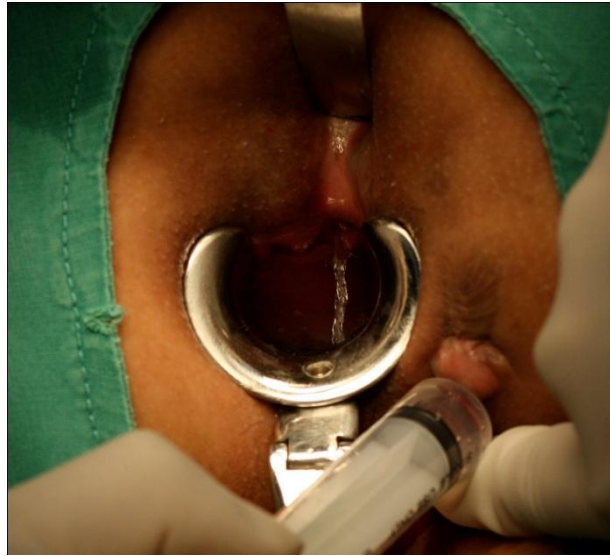

2. Make an incision at the Intersphincteric groove and dissect along the Intersphincteric plane using artery forceps until the Intersphincteric fistulous tract is identified.



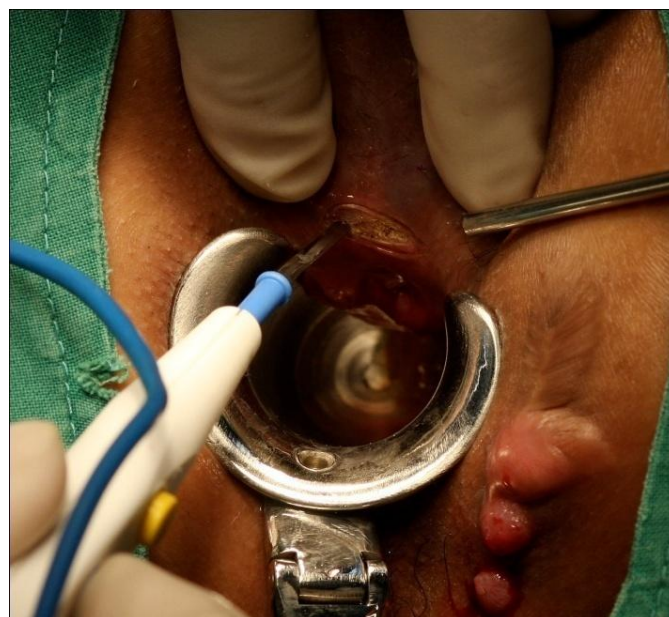

3. Identify the Intersphincteric tract and Hook out the Intersphincteric fistula tract.



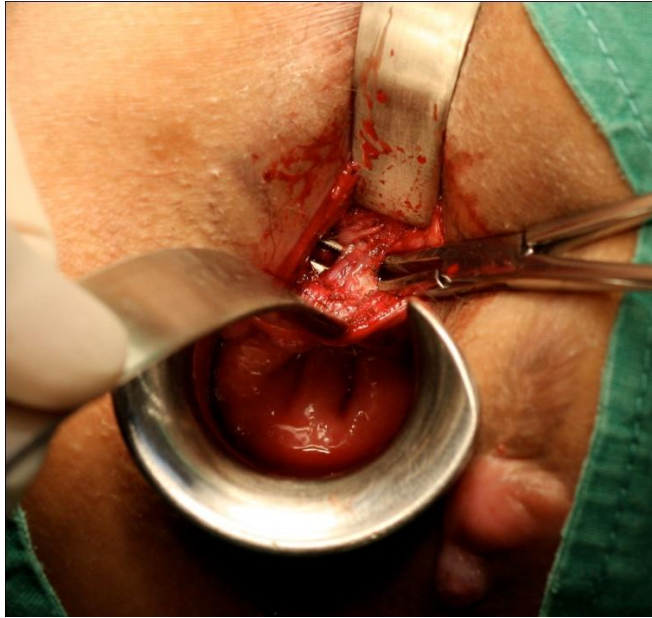

4. Suture ligate the tract using absorbable suture material and the fistula tract is removed.



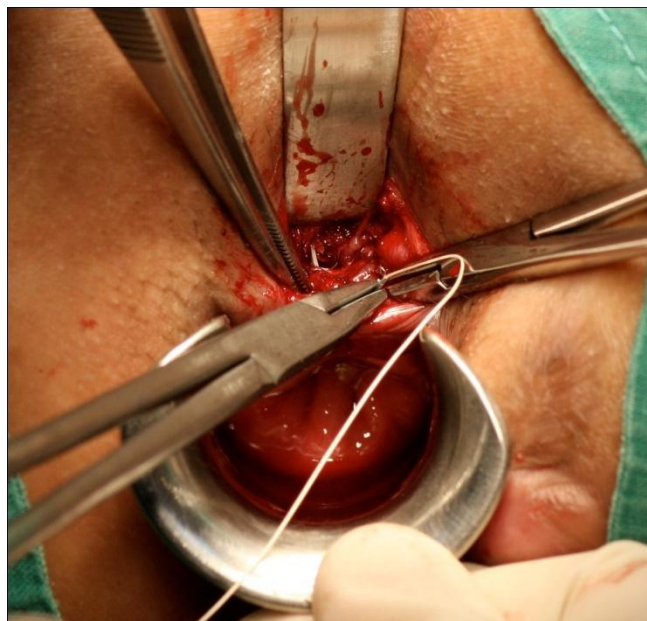

5. From the external opening curette is passed upto the ligature and curettage is done.



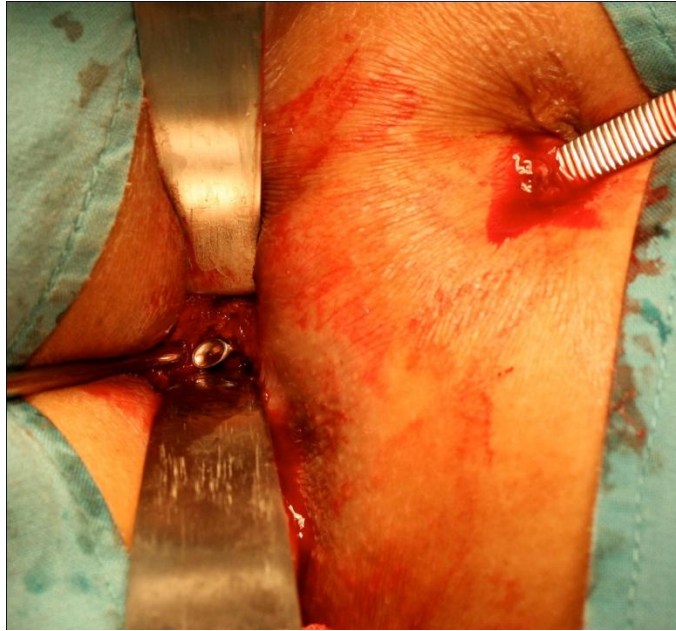

6. External sphincter defect is identified and suture ligated.



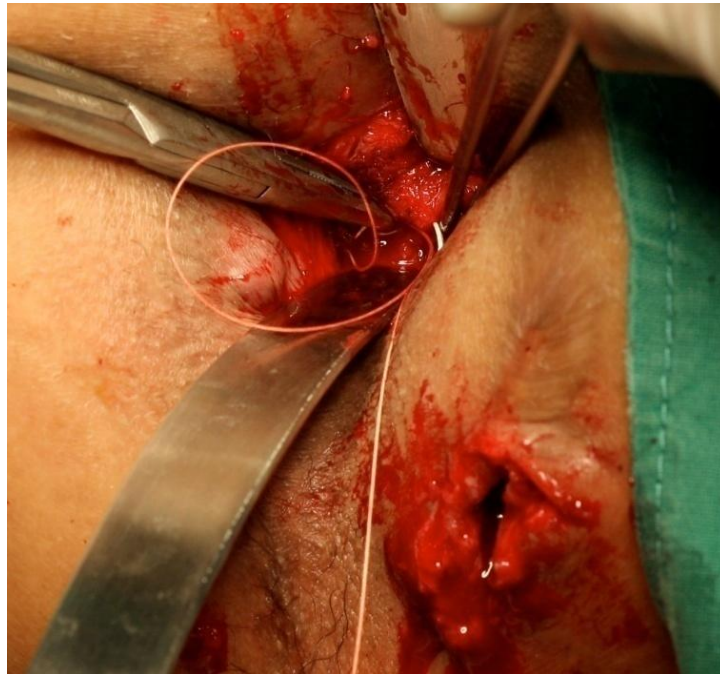

7. Intersphincteric wound is closed.

FISTULECTOMY

Fistulectomy is one of the treatment methods to resolve anal fistulas. This procedure offers higher chance of permanent recovery from the disease when compared to drainage seton, fistula plug or fistulotomy. It also helps to completely resolve associated symptoms like chronic diarrhea and incontinence.

Fistulectomy is different from Fistulotomy. Fistulotomy is a procedure used for the treatment of anal fistula in which it involves simply cutting the fistulous tract and the tract is laid open to facilitate healing.

Fistulectomy is a procedure in which the entire fistulous tract is removed completely. Fistulectomy is a more effective procedure than Fistulotomy but it offers a bigger raw area and hence it has a slightly longer recovery period and has some increased risk of complications post operatively.

Fistulectomy is a day care procedure done in hospitals under general or spinal anaesthesia. If no complications occur during or after the procedure, patient can be discharged immediately after the anaesthetic effects have worn off.

Before proceeding to surgery, the surgeon injects a contrast dye through the external opening of the fistula or he uses an imaging film , i.e either an X ray or MRI to make sure of the course of the fistulous tract. In this procedure, Surgeon must remove all the three parts of fistula

1. External opening
2. Internal opening

3. The tract

Make sure of the sphincter muscle integrity as much as possible during the procedure. The procedure takes only around 45 minutes to an hour and patients take about 4-6 weeks to heal completely.

Fistulectomy is an invasive procedure and it involves medium to large incisions in the anal region. Hence it has increased risk of complications post operatively mainly post operative pain and infection.

Other important risks of Fistulectomy include:

- Severe scarring
- Distortion
- Recurrence
- Incontinence.



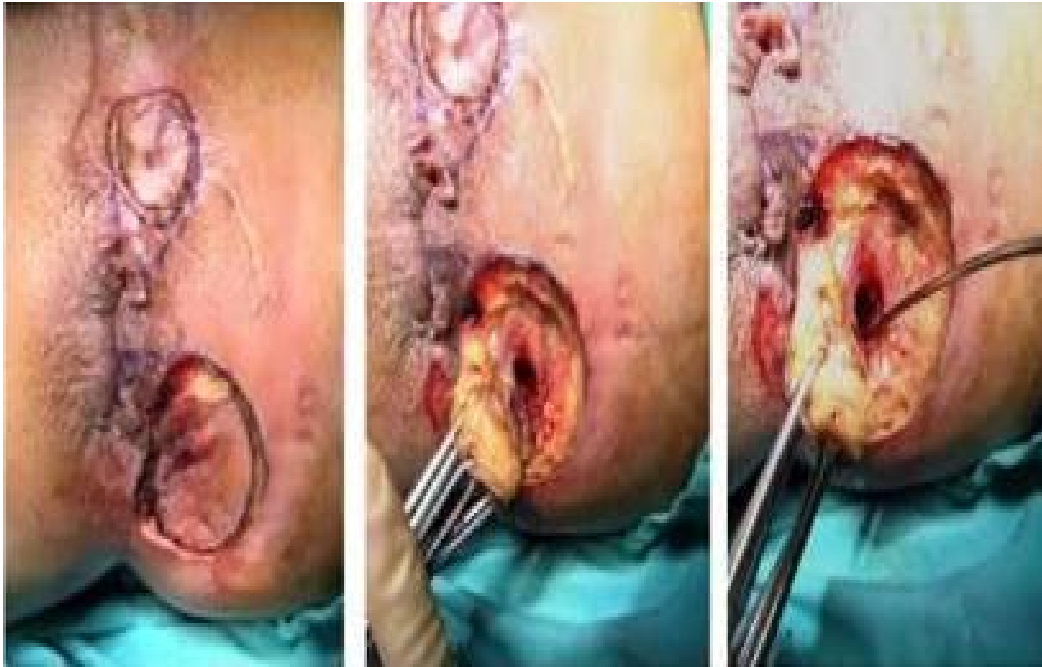

DIVERSION

Complex persistent Fistula in ano due to Perineal Necrotizing Fasciitis, severe Anorectal Crohn's disease, reoperative Rectovaginal fistulas and radiation induced cases require the creation of fecal diversion.

POST OPERATIVE CARE

- Sitz bath
- Analgesics
- Stool bulking agents
- Close follow up with discharge instructions.

COMPLICATIONS

EARLY:

1. Urinary retention
2. Bleeding
3. Fecal impaction
4. Thrombosed hemorrhoids

LATE:

1. Recurrence
2. Incontinence
3. Anal stenosis
4. Delayed wound healing

LONG TERM MONITORING

- Frequent visits within first few weeks
- Ensure prevention of premature internal wound closure
- Healing occurs within 6 weeks.

MATERIALS AND METHODS

Source (study population)

The patients admitted in Govt. Kilpauk Medical College Hospital including Govt. Royapettah Hospitals, Chennai at Department of General Surgery who are having Fistula in ano.

Study period:

January 2017 to June 2017

Inclusion criteria:

- Patients giving informed consent for the procedure.
- Patients aged more than 18 years of both the genders.
- Patients without any comorbidities.
- Fistula in ano not associated with Inflammatory Bowel Disease, TB and malignancy.
- Patients with grade I and II St. James University Classification

Exclusion criteria

- Denial of consent
- Patients less than 18 years of age

- Patients with comorbid conditions like immune compromised patients, patients on cancer chemotherapy, immunotherapy and on long term steroids.
- Fistula in ano associated with Inflammatory Bowel Disease, TB and malignancy.
- Patients with grade III, IV and V St. James University Classification Fistula in ano.

Sample size:

Totally 100 patients divided into two groups, 50 in group A and 50 in group B admitted from the period of January 2017 to June 2017.

Group A:

Patients undergoing Fistulectomy

Group B:

Patients undergoing LIFT (Ligation of intersphincteric fistula tract).

METHODOLOGY

This study includes 100 patients admitted in the Department of General Surgery, Govt. Kilpauk Medical College Hospitals including the Govt. Royapettah Hospital during the period of January 2017 to June 2017 with Fistula in ano. The patients admitted with Fistula in ano who satisfy the inclusion criteria are selected for the study. Out of these 100 patients, 50 were randomized as group A, who had undergone Fistulectomy as treatment and remaining 50 were randomized as group B, who had undergone LIFT (Ligation of Intersphincteric Fistula Tract) as treatment of Fistula in ano.

- In all cases, bowel preparation in the form of enema was given on the prior day of surgery.
- In the group A, Fistula in ano was treated with Fistulectomy .
- In the group B, Fistula in ano was treated with LIFT(Ligation of Intersphincteric Fistula Tract).
- The patients were followed up for 6 months directly. Patients who did not turn up for follow up were asked to notify the development of any wound complication through postal correspondence.
- Preoperatively all patients received Inj. Ceftriaxone 1 gm i.v stat.
- Postoperatively all patients received Inj. Ceftriaxone 1 gm i.v bd and Inj. Metronidazole 500 mg i.v tds for 3 days , as antibiotics.

All patient received analgesics.

- All patients were operated under spinal anaesthesia.
- During the operation, a record was kept regarding the time required for the surgery.
- Post operatively patients were asked to answer the questionnaire and patients were also observed for immediate post operative complications like post operative wound infection and bleeding per Rectum and late post operative complications like Anal incontinence and recurrence.
- Follow up of patients was done at 1,3 and 6 months and patients are asked to fill the questionnaire in each follow up.
- Data of each patient was collected as per the proforma.
- Data analysis and the benefits in the treatment of Fistula in ano between Fistulectomy and LIFT was compared based on
 1. Duration of procedure
 2. Post operative Wound healing time
 3. Post operative wound infection rate
 4. Short term incontinence.

OBSERVATION AND DATA ANALYSIS

COMPARISON OF RESULTS

RESULT ANALYSIS

TABLE 1: AGE DISTRIBUTION IN GROUP – A

| S.NO | AGE DISTRIBUTION (in years) | NO. OF SUBJECTS | PERCENTAGE |
|------|-----------------------------------|--------------------|-------------|
| 1. | 20-29 | 18 | 36% |
| 2. | 30-39 | 16 | 32% |
| 3. | 40-49 | 10 | 20% |
| 4. | 50-59 | 6 | 12% |
| | TOTAL | 50 | 100% |

In our study, group A consist of 50 patients who underwent Fistulectomy.
About 68 % includes age group between 20 to 40 as given in the above table.

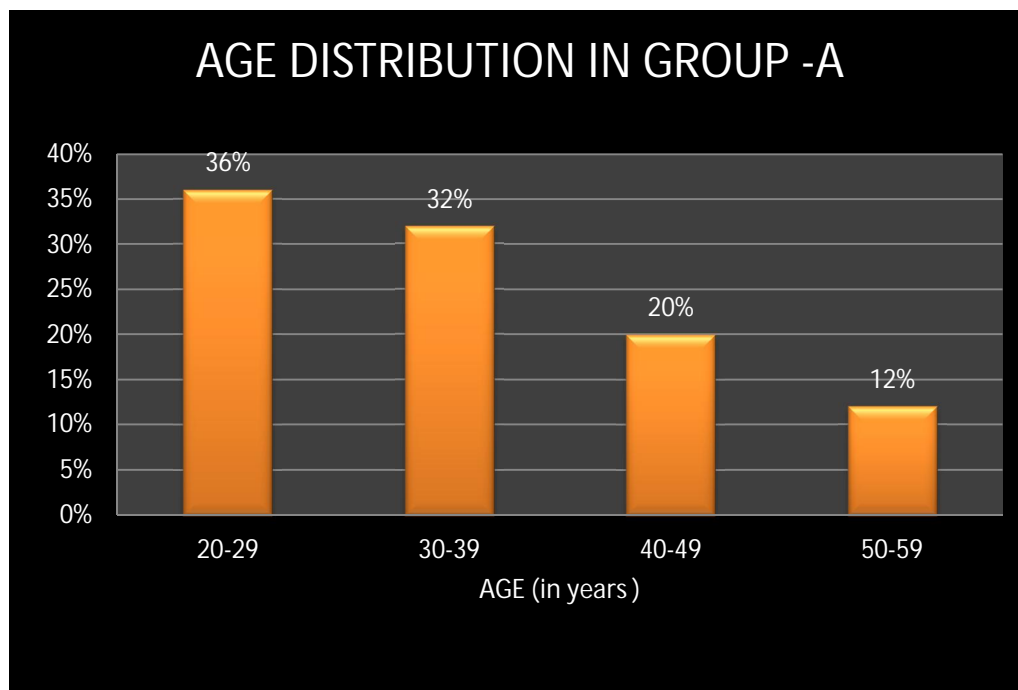

The above graph shows the age distribution in group A patients who have undergone Fistulectomy.

TABLE 2: AGE DISTRIBUTION IN GROUP- B

| S.NO | AGE DISTRIBUTION (in years) | NO.OF SUBJECTS | PERCENTAGE |
|-------------|--|---------------------------|-------------------|
| 1. | 20-29 | 14 | 28% |
| 2. | 30-39 | 16 | 32% |
| 3. | 40-49 | 14 | 28% |
| 4. | 50-59 | 6 | 12% |
| | TOTAL | 50 | 100% |

In our study, group B consist of 50 patients who underwent LIFT(Ligation of Intersphincteric Fistula Tract). 32% includes age group from 30-39 and 28% of fistulas is distributed in both 20-29 group and 40-49 group as on the above table.



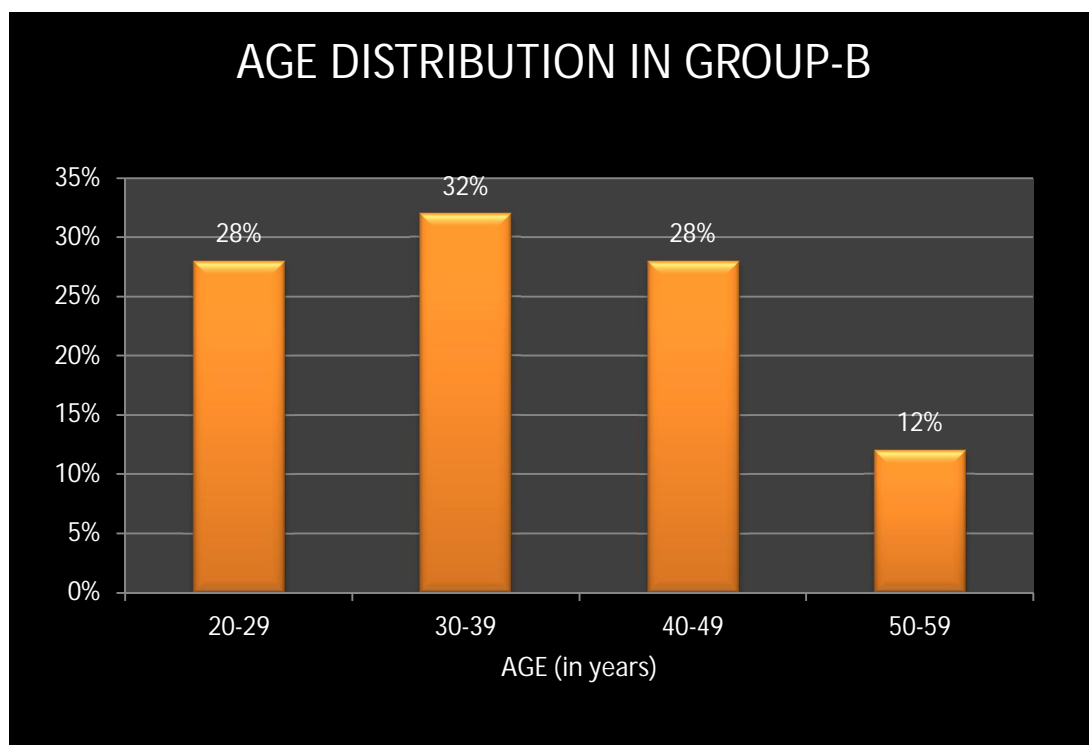

The above graph shows the age distribution of subjects in group B who undergone LIFT (Ligation of Intersphincteric Fistula Tract) procedure.

TABLE 3: GENDER DISTRIBUTION IN GROUP- A

| S.NO | GENDER | NO. OF SUBJECTS | PERCENTAGE |
|-------------|---------------|----------------------------|-------------------|
| 1. | Male | 28 | 56% |
| 2. | Female | 22 | 44% |

In our study, group A consists of about 56% males and 44% females.

GENDER DISTRIBUTION IN GROUP-A

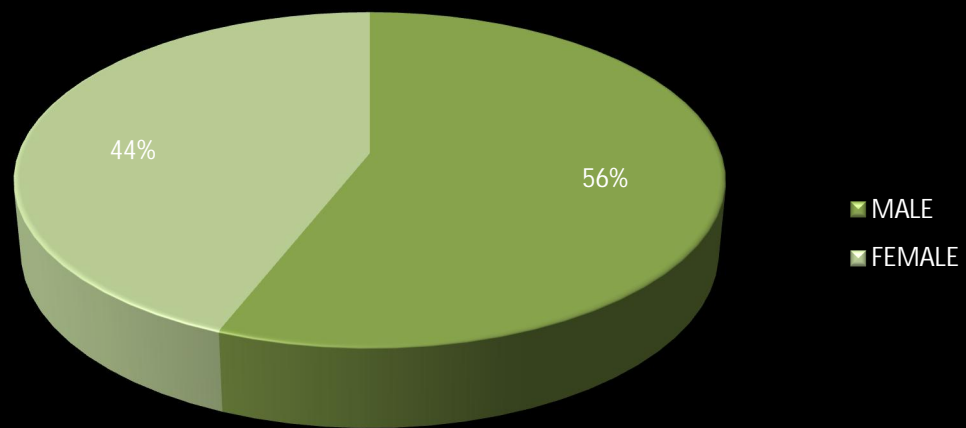

TABLE 4: GENDER DISTRIBUTION IN GROUP-B

| S.No | GENDER | NO .OF SUBJECTS | PERCENTAGE |
|-------------|---------------|----------------------------|-------------------|
| 1. | Male | 25 | 50% |
| 2. | Female | 25 | 50% |

In our study, group B consists of 50% males and 50% females.

GENDER DISTRIBUTION IN GROUP-B



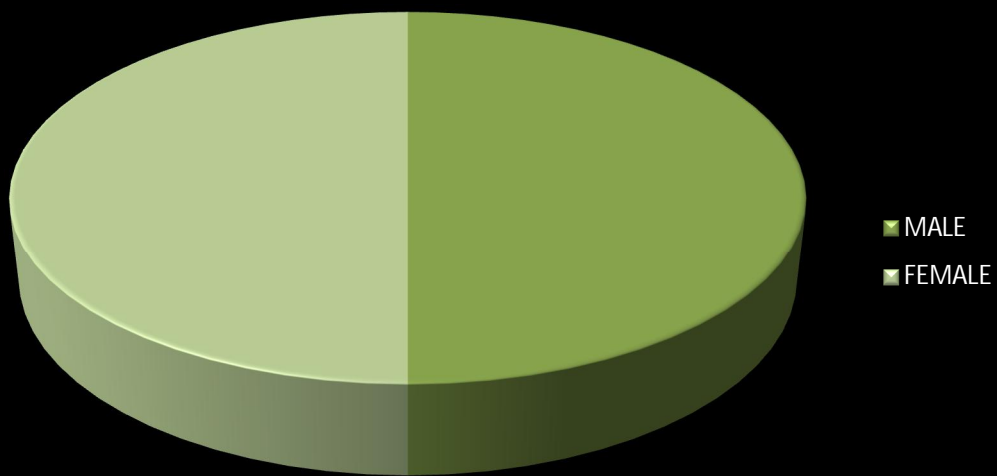

**TABLE 5: COMPARISON OF DURATION OF PROCEDURE IN GROUP A
& GROUP B**

| S.NO | DURATION OF PROCEDURE (in minutes) | GROUP A | | GROUP B | |
|------|--|--------------------|-----|--------------------|-----|
| | | NO. OF SUBJECTS | % | NO. OF SUBJECTS | % |
| 1. | 20-30 | 9 | 18% | 28 | 56% |
| 2. | 30-40 | 18 | 36% | 19 | 38% |
| 3. | 40-50 | 21 | 42% | 3 | 6% |
| 4. | 50-60 | 2 | 4% | 0 | 0% |

In our study , among group A patients who undergone Fistulectomy the average duration of procedure is around 40 minutes.

In our study, among group B patients who undergone LIFT procedure the average duration of procedure is around 30 minutes.

Hence, the duration of procedure is shorter in LIFT when compared to Fistulectomy.



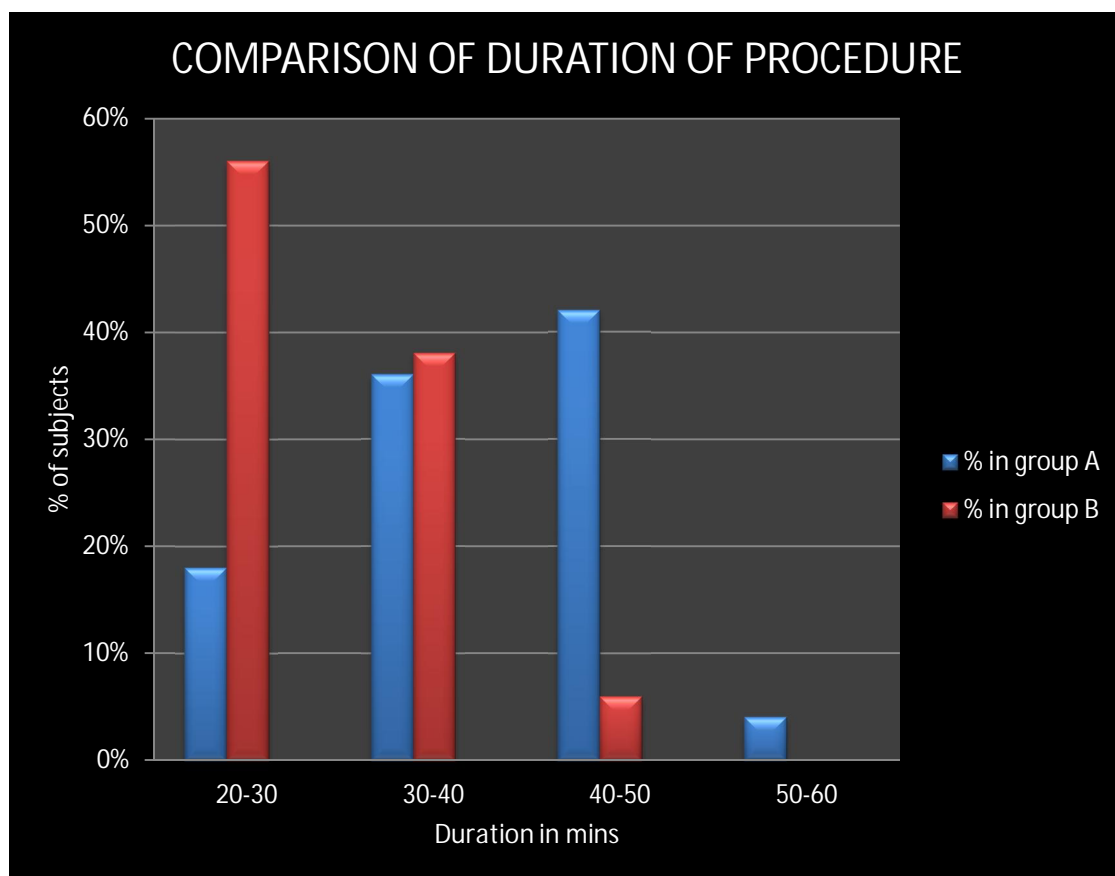

The above graph shows the comparison of duration of procedure between group A who have undergone Fistulectomy and group B who have undergone LIFT.

**TABLE 6: COMPARISON OF POST OPERATIVE WOUND HEALING
TIME IN GROUP A & GROUP B**

| S.NO | WOUND HEALING TIME (in weeks) | GROUP A | | GROUP B | |
|------|--|--------------------|-----|--------------------|-----|
| | | NO. OF SUBJECTS | % | NO. OF SUBJECTS | % |
| 1. | 3-5 | 0 | 0% | 21 | 42% |
| 2. | 5-7 | 17 | 34% | 21 | 42% |
| 3. | 7-9 | 24 | 48% | 8 | 16% |
| 4. | 9-11 | 9 | 18% | 0 | 0% |

In our study, among group A the average post operative wound healing time is around 7 weeks.

In our study among group B the average post operative wound healing time is around 5 weeks.

Hence, post operative wound healing time is shorter in LIFT procedure than Fistulectomy and hence hospital stay is less among LIFT procedure patients when compared to Fistulectomy.



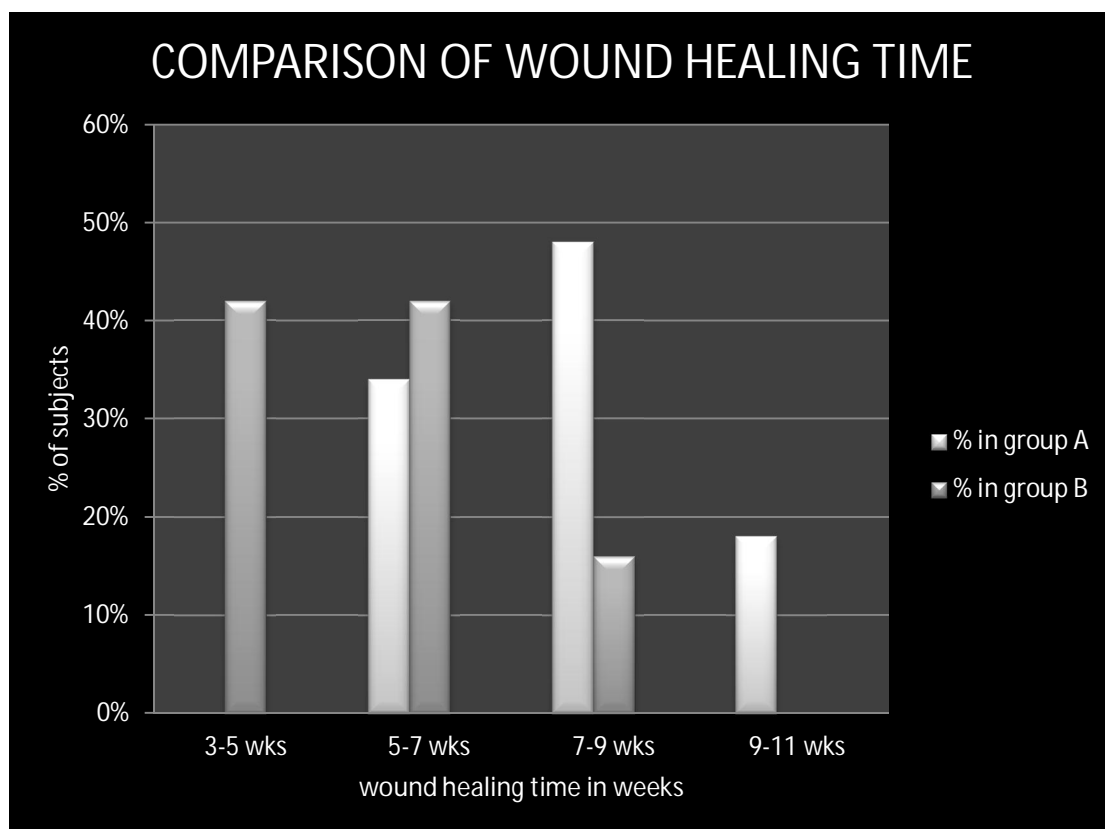

The above graph shows the comparison of post operative wound healing time among group A who have undergone Fistulectomy and group B who have undergone LIFT procedure.

TABLE 7: COMPARISON OF WOUND INFECTION RATE IN BOTH THE GROUPS:

| TYPES OF PROCEDURE | WOUND INFECTION RATE | | | | CHI SQUARE VALUE | P VALUE |
|---------------------------|----------------------|-----|----|-----|------------------|----------|
| | yes | % | no | % | | |
| FISTULECTOMY (GROUP A) | 22 | 44% | 28 | 56% | 4.4563 | 0.034772 |
| LIFT (GROUP B) | 12 | 24% | 38 | 76% | | |

The chi square value is 4.4563

The p value is 0.03477

This analysis shows that the result is significant at $p < .05$

This comparison shows that post operative wound infection rate is higher in Fistulectomy than LIFT procedure.



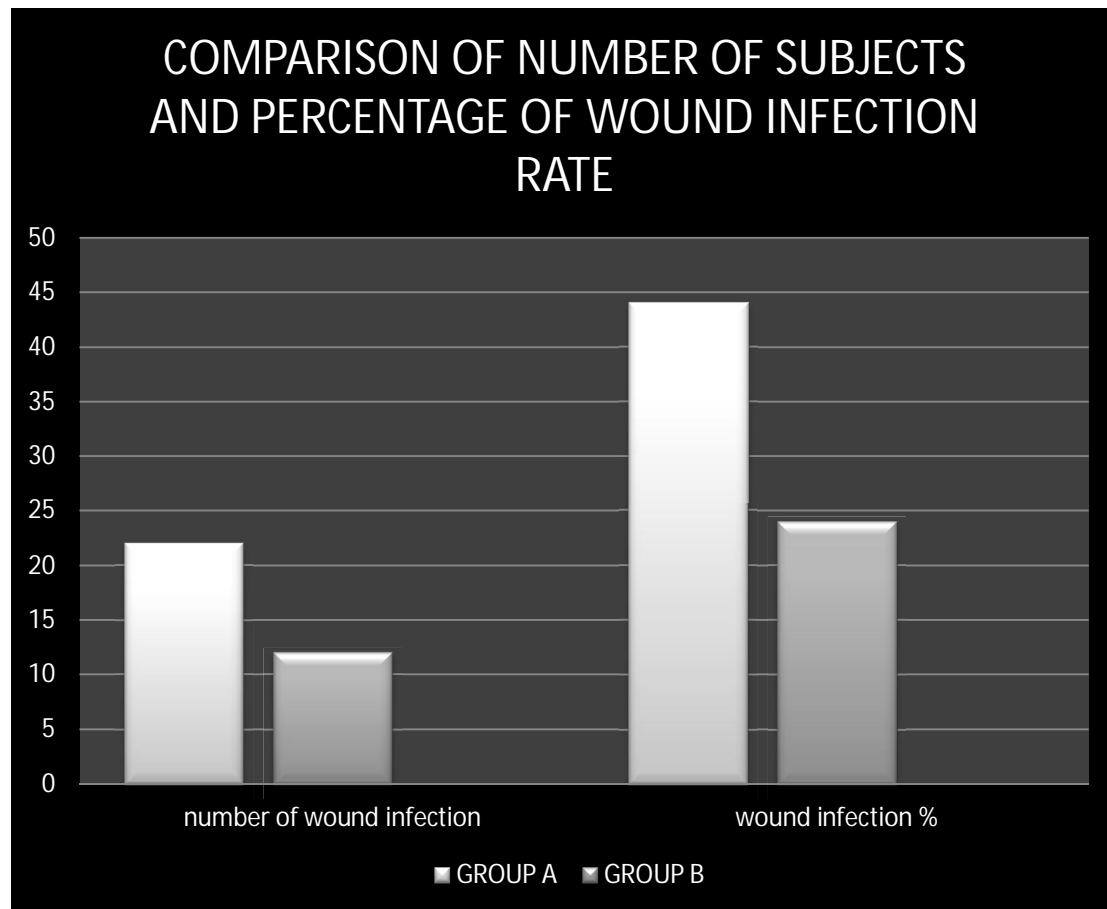

DISCUSSION

Total number of patients analysed for this study were 100, among which 50 patients had undergone Fistulectomy and were grouped as group A. The other 50 patients had undergone LIFT (Ligation of Intersphincteric Fistula Tract) and were grouped as group B.

- In this study, in group A, 50 patients underwent Fistulectomy as the treatment for the Fistula in ano and about 88% of the patients were above 20 and below 50 years of age. In group B, 50 patients underwent LIFT as the treatment for the Fistula in ano, similarly as in group A about 88% were included within 20-50 years of age. Hence summing up both the groups, the incidence of Perianal fistula is more between the age group of 20 and 50 years of age.

- In this study, in group A, out of the 50 patients who underwent Fistulectomy as the treatment of Fistula in ano, about 56% were males and remaining 44% females. Similarly in group B, out of the 50 patients who underwent LIFT as the treatment, about 50% were males and remaining 50% were females. Hence summing up both the groups and on analyzing the results, the incidence of Perianal fistula is equal in both the genders.

- In this study, in group A, of the 50 patients who underwent Fistulectomy, preoperative record showed that duration of procedure for Fistulectomy of around 78% falls between 30-50 minutes. Hence the average duration of procedure for performing Fistulectomy is around 40 minutes. Similarly preoperative record showed that duration of procedure for LIFT, around 94% falls between 20-40 minutes. Hence the average duration of procedure for performing LIFT is around 30 minutes. On summing up both the groups the duration of procedure for performing LIFT procedure is shorter when compared to Fistulectomy.

- In our study, in post operative follow up period, post operative healing time is measured in weeks in group A and B. In group A, who underwent fistulectomy, 82% falls between 5-9 weeks. Hence the average post operative healing time for Fistulectomy is 7 weeks. Similarly, in group B, who underwent LIFT, 84% falls between 3-7 weeks. Hence the average post operative healing time for LIFT procedure is 5 weeks. On summing up both the groups, the average post operative healing time is less for LIFT procedure than Fistulectomy because of the smaller incision and smaller raw area

in case of LIFT. Hence post operative hospital stay is also less for patients who have undergone LIFT procedure when compared to Fistulectomy.

- In our study, post operative wound infection rate is compared among group A and group B patients. In group A, who underwent Fistulectomy, 22 patients got wound infection among the 50 patients because of the increased time of procedure, large incision, more manipulation and bigger raw area exposure post operatively. In group B, who underwent LIFT procedure, only 12 patients acquired wound infection. On comparison and analysis of the two groups, wound infection rate in Fistulectomy is more when compared to LIFT procedure and chi square value is 4.4563 and p value is 0.034772 which is less than 0.05. Hence the study is significant and shows that LIFT procedure produces lesser wound infection rate when compared to Fistulectomy in the treatment of fistula in ano.

- In our study, on comparing post operative short term incontinence in group A and group B, among group A patients who underwent Fistulectomy, only 2 out of 50 patients had the complication of incontinence and among group B who underwent LIFT procedure no patients reported with incontinence. Hence it shows LIFT produces lesser incontinence when compared to Fistulectomy.

- **Rojanasakul et al.**, from Thailand in 2009 developed the LIFT technique saving the anal sphincter with the success rate of 94.4%. The advantage of LIFT technique are anal sphincter saving, minimal tissue injury hence a shorter healing time and small scar.

- **Shanwani et al.**, from Malaysia studied LIFT procedure with the success rate of 82% and considered it as a safe and easy procedure to perform with good outcomes.

- **Alapach et al.**, in Thai Journal of Surgery have done a “**Comparative Study on LIFT and Conventional Fistulotomy in the Treatment of Fistula in ano at Hai Yai hospital**” concluded that LIFT is successful with shorter healing time and lower incidence of post operative anal incontinence.

- “**Comparison of LIFT and Fistulotomy in Treatment of Intersphincteric and Low Transsphincteric Anal Fistula- A Prospective Randomized Study**” done in June 2015, a conference paper in diseases of Colon and Rectum studied in 30 patients and concluded that LIFT and Fistulotomy have similar success rates but wound healing time is significantly shorter in LIFT and Fistulotomy has an additional increase in the incidence of anal incontinence compared to LIFT.

- In IOSR Journal of Dental and Medical Sciences, “**A Comparative Study on Various Techniques in Management of Fistula in ano**” done by Department of General Surgery in Govt. Mohan Kumaramangalam Medical College, Salem and concluded that LIFT procedure has least or literally no intraoperative or postoperative complications with very short hospital stay , no risk of anal incontinence or stricture and no risk of recurrence.

- In WJGS (World Journal of Gastrointestinal Surgery), General Surgery Department from Bangkok Hospital had done “**A Study on LIFT and its Modification in the Treatment of Fistula in ano**” and concluded that LIFT is a good procedure for maintaining continence.

- **Sileri.D., Franceschilli.L., Angelucci.G.P. et al.,** in 2011 Techcoloproctol had done a prospective observational study on “**LIFT to Treat Anal fistula- Early results**” and suggested that this novel sphincter saving procedure is effective and safe in treating anal fistulas.

- **Hong.K.D., Kalsarkar.S. et al.,** in 2014 Techcoloproctol had done a Metanalysis and Systematic review on “**LIFT to Treat Anal fistulas**” and showed that LIFT appears to be an effective and safe treatment for Transsphincteric and Complex anal fistulas.

CONCLUSION

General surgeons perform surgeries for Fistula in ano day in and day out as elective procedures. Fistula in ano is more common nowadays because of improper hygiene.

3 major basic aims of Fistula in ano surgeries are

1. Control of sepsis
2. Closure of fistula
3. Maintenance of continence.

Nowadays, operations for Fistula in ano are classified as sphincter sacrificing and sphincter sparing surgeries. Sphincter sacrificing surgeries includes Fistulotomy and Fistulectomy. Sphincter sparing surgeries includes Anal fistula plug, Anal advancement flap, Seton usage and LIFT (Ligation of Intersphincteric Fistula Tract).

In our hospital set up Fistula in ano is mostly treated with Fistulectomy which is a standard procedure. Post operatively many patients had delayed healing time and increased hospital stay due to large wound and some patients developed postoperative anal incontinence due to sphincter injury which affects patients' day to day activities.

The present study compared the utility and effectiveness of two standard procedures LIFT (Ligation of Intersphincteric Fistula Tract) and Fistulectomy in

terms of duration of procedure, wound healing time , duration of hospital stay, wound infection rate and short term incontinence.

This study proves that the LIFT procedure gives better outcomes when compared to Fistulectomy in the treatment of Perianal fistula. LIFT is a less time consuming procedure than the Fistulectomy, so there is also decreased complication due to prolonged anaesthesia. Post operative surgical site wound infection rate is of less percentage in LIFT when compared to Fistulectomy.

BIBLIOGRAPHY

1. Colman ML. Anal Fistula. *Colon & Rectal Surgery*. 5th ed. Philadelphia, Pa: Lippincott Williams & Wilkins; 2005. Chapter 11. Cosman BC. All's Well That Ends Well: Shakespeare's treatment of anal fistula. *Dis Colon Rectum*. 1998 Jul. 41(7):914-24.
2. Drake, Richard L. Gray's Atlas Of Anatomy. 2nd ed. Philadelphia, PA: Churchill Livingstone/Elsevier, 2015.
3. Sinnatamby, Chummy S, and R.J. Last. Last's anatomy. 12th ed. Edinburgh: Churchill Livingstone/Elsevier, 2011.
4. Cosman BC. All's Well That Ends Well: Shakespeare's treatment of anal fistula. *Dis Colon Rectum*. 1998 Jul. 41(7):914-24.
5. Phillips J, Lees N, Arnall F. Current management of fistula-in-ano. *Br J Hosp Med (Lond)*. 2015 Mar. 76 (3):142, 144-7.
6. Vasilevsky CA, Gordon PH. Benign Anorectal: Abscess and Fistula. Wolff BG, Fleshman JW, Beck DE, Pemberton JH, Wexner SD, eds. *The ASCRS Textbook of Colon and Rectal Surgery*. New York, NY: Springer; 2007. Chapter 13.
7. Williams JG, Farrands PA, Williams AB, et al. The treatment of anal fistula: ACPGBI position statement. *Colorectal Dis*. 2007 Oct. 9 Suppl 4:18-50.

8. Rosen L. Anorectal abscess-fistulae. *Surg Clin North Am.* 1994 Dec. 74(6):1293-308.
9. Ross ST. Fistula in ano. *Surg Clin North Am.* 1988 Dec. 68(6):1417-26.
10. Parks AG, Gordon PH, Hardcastle JD. A classification of fistula-in-ano. *Br J Surg.* 1976 Jan. 63(1):1-12.
11. Hancock BD. ABC of colorectal diseases. Anal fissures and fistulas. *BMJ.* 1992 Apr 4. 304(6831):904-7.
12. Hamalainen KP, Sainio AP. Incidence of fistulas after drainage of acute anorectal abscesses. *Dis Colon Rectum.* 1998 Nov. 41(11):1357-61; discussion 1361-2.
13. Ramanujam PS, Prasad ML, Abcarian H. The role of seton in fistulotomy of the anus. *Surg Gynecol Obstet.* 1983 Nov. 157(5):419-22.
14. Sainio P. Fistula-in-ano in a defined population. Incidence and epidemiological aspects. *Ann Chir Gynaecol.* 1984. 73(4):219-24.
15. Sun MR, Smith MP, Kane RA. Current techniques in imaging of fistula in ano: three-dimensional endoanal ultrasound and magnetic resonance imaging. *Semin Ultrasound CT MR.* 2008 Dec. 29(6):454-71.
16. Weisman RI, Orsay CP, Pearl RK, Abcarian H. The role of fistulography in fistula-in-ano. Report of five cases. *Dis Colon Rectum.* 1991 Feb. 34(2):181-4.

17. Nevler A, Beer-Gabel M, Lebedyev A, Soffer A, Carter D, Zbar AP. Transperineal Ultrasonography (Tp-US) In Perianal Crohn's Disease And Recurrent Cryptogenic Fistula-In-Ano. *Colorectal Dis.* 2013 Mar 12.
18. Beckingham IJ, Spencer JA, Ward J, Dyke GW, Adams C, Ambrose NS. Prospective evaluation of dynamic contrast enhanced magnetic resonance imaging in the evaluation of fistula in ano. *Br J Surg.* 1996 Oct. 83(10):1396-8.
19. Buchanan GN, Halligan S, Williams AB, Cohen CR, Tarroni D, Phillips RK, et al. Magnetic resonance imaging for primary fistula in ano. *Br J Surg.* 2003 Jul. 90(7):877-81.
20. Seow-Choen F, Nicholls RJ. Anal fistula. *Br J Surg.* 1992 Mar. 79(3):197-205. .
21. Present DH, Rutgeerts P, Targan S, Hanauer SB, Mayer L, van Hogezaand RA, et al. Infliximab for the treatment of fistulas in patients with Crohn's disease. *N Engl J Med.* 1999 May 6. 340(18):1398-405.
22. Cho YB, Park KJ, Yoon SN, Song KH, Kim do S, Jung SH, et al. Long-term results of adipose-derived stem cell therapy for the treatment of Crohn's fistula. *Stem Cells Transl Med.* 2015 May. 4 (5):532-7.
23. Garcia-Olmo D, Guadalajara H, Rubio-Perez I, Herreros MD, de-la-Quintana P, Garcia-Arranz M. Recurrent anal fistulae: limited surgery

supported by stem cells. *World J Gastroenterol*. 2015 Mar 21. 21 (11):3330-6.

24. Afsarlar CE, Karaman A, Tanir G, Karaman I, Yilmaz E, Erdogan D, et al. Perianal abscess and fistula-in-ano in children: clinical characteristic, management and outcome. *Pediatr Surg Int*. 2011 Oct. 27(10):1063-8.
25. American Society of Colon and Rectal Surgeons. Practice parameters for treatment of fistula-in-ano--supporting documentation. The Standards Practice Task Force. *Dis Colon Rectum*. 1996 Dec. 39(12):1363-72. .
26. Ho YH, Tan M, Leong AF, Seow-Choen F. Marsupialization of fistulotomy wounds improves healing: a randomized controlled trial. *Br J Surg*. 1998 Jan. 85(1):105-7.
27. Sangwan YP, Rosen L, Riether RD, Stasik JJ, Sheets JA, Khubchandani IT. Is simple fistula-in-ano simple?. *Dis Colon Rectum*. 1994 Sep. 37(9):885-9. .
28. Blumetti J, Abcarian A, Quinteros F, Chaudhry V, Prasad L, Abcarian H. Evolution of treatment of fistula in ano. *World J Surg*. 2012 May. 36(5):1162-7.
29. McCourtney JS, Finlay IG. Setons in the surgical management of fistula in ano. *Br J Surg*. 1995 Apr. 82(4):448-52.

30. Memon AA, Murtaza G, Azami R, Zafar H, Chawla T, Laghari AA. Treatment of complex fistula in ano with cable-tie seton: a prospective case series. *ISRN Surg*. 2011. 2011:636952.
31. Memon AA, Murtaza G, Azami R, Zafar H, Chawla T, Laghari AA. Treatment of complex fistula in ano with cable-tie seton: a prospective case series. *ISRN Surg*. 2011. 2011:636952.
32. Cox SW, Senagore AJ, Luchtefeld MA, Mazier WP. Outcome after incision and drainage with fistulotomy for ischiorectal abscess. *Am Surg*. 1997 Aug. 63(8):686-9.
33. Hammond TM, Knowles CH, Porrett T, Lunniss PJ. The Snug Seton: short and medium term results of slow fistulotomy for idiopathic anal fistulae. *Colorectal Dis*. 2006 May. 8(4):328-37.
34. Dziki A, Bartos M. Seton treatment of anal fistula: experience with a new modification. *Eur J Surg*. 1998 Jul. 164(7):543-8.
35. Abbas MA, Lemus-Rangel R, Hamadani A. Long-term outcome of endorectal advancement flap for complex anorectal fistulae. *Am Surg*. 2008 Oct. 74(10):921-4.
36. Leng Q, Jin HY. Anal fistula plug vs mucosa advancement flap in complex fistula-in-ano: A meta-analysis. *World J Gastrointest Surg*. 2012 Nov 27. 4(11):256-61.

37. Chung W, Kazemi P, Ko D, Sun C, Brown CJ, Raval M, et al. Anal fistula plug and fibrin glue versus conventional treatment in repair of complex anal fistulas. *Am J Surg*. 2009 May. 197(5):604-8.
38. O'Riordan JM, Datta I, Johnston C, Baxter NN. A systematic review of the anal fistula plug for patients with Crohn's and non-Crohn's related fistula-in-ano. *Dis Colon Rectum*. 2012 Mar. 55(3):351-8.
39. Johnson EK, Gaw JU, Armstrong DN. Efficacy of anal fistula plug vs. fibrin glue in closure of anorectal fistulas. *Dis Colon Rectum*. 2006 Mar. 49(3):371-6.
40. Buchanan GN, Bartram CI, Phillips RK. Efficacy of fibrin sealant in the management of complex anal fistula: a prospective trial. *Dis Colon Rectum*. 2003 Sep. 46(9):1167-74.
41. Loungnarath R, Dietz DW, Mutch MG, Birnbaum EH, Kodner IJ, Fleshman JW. Fibrin glue treatment of complex anal fistulas has low success rate. *Dis Colon Rectum*. 2004 Apr. 47(4):432-6.
42. Champagne BJ, O'Connor LM, Ferguson M, Orangio GR, Schertzer ME, Armstrong DN. Efficacy of anal fistula plug in closure of cryptoglandular fistulas: long-term follow-up. *Dis Colon Rectum*. 2006 Dec. 49(12):1817-21.

43. Safar B, Jobanputra S, Sands D, Weiss EG, Nogueras JJ, Wexner SD. Anal fistula plug: initial experience and outcomes. *Dis Colon Rectum*. 2009 Feb. 52(2):248-52. .
44. Abbas MA, Jackson CH, Haigh PI. Predictors of outcome for anal fistula surgery. *Arch Surg*. 2011 Sep. 146(9):1011-6. .
45. Han JG, Xu HM, Song WL, Jin ML, Gao JS, Wang ZJ, et al. Histologic analysis of acellular dermal matrix in the treatment of anal fistula in an animal model. *J Am Coll Surg*. 2009 Jun. 208(6):1099-106. .
46. Senéjoux A, Siproudhis L, Abramowitz L, Munoz Bongrand N, Desseaux K, Bouguen G, et al. Fistula plug in fistulising ano-perineal Crohn's disease: a randomized controlled trial. *J Crohns Colitis*. 2015 Sep 8. Borreman P, de Gheldere C, Fierens J, Vanclooster P. Can a flap help the plug ? Or vice versa ? Proposing a combined sphincter-sparing anal fistula repair. *Acta Chir Belg*. 2014 Nov-Dec. 114 (6):376-80.
47. Rojanasakul A, Pattanaarun J, Sahakitrungruang C, Tantiphlachiva K. Total anal sphincter saving technique for fistula-in-ano; the ligation of intersphincteric fistula tract. *J Med Assoc Thai*. 2007 Mar. 90(3):581-6. .
48. Rojanasakul A. LIFT procedure: a simplified technique for fistula-in-ano. *Tech Coloproctol*. 2009 Sep. 13(3):237-40.

49. Bleier JI, Moloo H, Goldberg SM. Ligation of the intersphincteric fistula tract: an effective new technique for complex fistulas. *Dis Colon Rectum*. 2010 Jan. 53(1):43-6.
50. Mushaya C, Bartlett L, Schulze B, Ho YH. Ligation of intersphincteric fistula tract compared with advancement flap for complex anorectal fistulas requiring initial seton drainage. *Am J Surg*. 2012 Sep. 204(3):283-9.

MASTER CHART

| Name | Age | Sex | OP NO. | Procedure type | Duration of procedure in mins | wound healing time in weeks | wound infection | short term incontinence |
|---------------|-----|-----|--------|----------------|-------------------------------|-----------------------------|-----------------|-------------------------|
| srinivasan | 45 | M | 4526 | F | 35 | 7 | 0 | 0 |
| Vinoth | 38 | M | 6953 | F | 25 | 9 | 0 | 0 |
| Rani | 30 | F | 3625 | F | 40 | 10 | 1 | 0 |
| saravanan | 28 | M | 9654 | F | 45 | 6 | 0 | 0 |
| periyasamy | 34 | M | 3256 | F | 55 | 9 | 1 | 0 |
| Amritha | 26 | F | 4852 | F | 35 | 10 | 1 | 0 |
| Rajesh | 54 | M | 1563 | F | 25 | 7 | 0 | 0 |
| Dinesh | 27 | M | 5489 | F | 30 | 9 | 1 | 0 |
| Rajkumar | 24 | M | 6659 | F | 35 | 6 | 0 | 0 |
| Iyappan | 43 | M | 3254 | F | 45 | 8 | 0 | 0 |
| Shanthi | 42 | F | 2596 | F | 45 | 9 | 1 | 0 |
| shenbagavalli | 48 | F | 1254 | F | 40 | 10 | 1 | 0 |
| pachaiyammal | 56 | F | 3300 | F | 45 | 7 | 0 | 0 |
| kaja moideen | 34 | M | 5962 | F | 40 | 9 | 1 | 0 |
| unnamalai | 36 | F | 3620 | F | 45 | 10 | 1 | 0 |
| kamatchi | 32 | F | 1520 | F | 35 | 11 | 1 | 0 |
| krishnaveni | 27 | F | 1852 | F | 40 | 7 | 0 | 0 |
| thanikachalam | 41 | M | 3620 | F | 25 | 8 | 1 | 0 |
| Rajesh | 21 | M | 9874 | F | 25 | 6 | 0 | 0 |
| Selvaraj | 27 | M | 6523 | F | 30 | 8 | 1 | 0 |
| pushpalatha | 29 | F | 2214 | F | 30 | 7 | 0 | 0 |
| Vijaya | 31 | F | 5698 | F | 35 | 7 | 0 | 0 |
| Shalini | 24 | F | 3699 | F | 45 | 9 | 1 | 0 |
| kathavarayan | 45 | M | 2588 | F | 50 | 9 | 1 | 0 |
| chakrabani | 34 | M | 8523 | F | 35 | 10 | 1 | 0 |
| Papitha | 32 | F | 8520 | F | 35 | 8 | 0 | 0 |
| narayanan | 28 | M | 7410 | F | 45 | 8 | 0 | 0 |
| Yasar | 22 | M | 1596 | F | 40 | 7 | 0 | 0 |
| Babu | 35 | M | 3524 | F | 45 | 7 | 0 | 0 |
| gunasekar | 41 | M | 1856 | F | 45 | 9 | 1 | 0 |
| Ramesh | 49 | M | 6851 | F | 45 | 8 | 0 | 0 |
| Michael | 22 | M | 3206 | F | 50 | 7 | 0 | 0 |
| nagappan | 53 | M | 9996 | F | 45 | 7 | 0 | 1 |
| Ajay | 24 | M | 3326 | F | 35 | 8 | 0 | 0 |
| Kalyani | 36 | F | 5586 | F | 35 | 10 | 1 | 0 |
| paneerselvam | 50 | M | 4448 | F | 30 | 8 | 0 | 0 |
| manjunathan | 35 | M | 3693 | F | 45 | 11 | 1 | 0 |

| | | | | | | | | |
|-------------|----|---|------|---|----|----|---|---|
| janarthanan | 34 | M | 2583 | F | 50 | 9 | 0 | 0 |
| Nagaraj | 40 | M | 8888 | F | 55 | 9 | 1 | 0 |
| Raghavi | 28 | F | 9653 | F | 45 | 7 | 0 | 0 |
| Sulthana | 32 | F | 3256 | F | 40 | 8 | 1 | 0 |
| Kamini | 22 | F | 4458 | F | 45 | 7 | 0 | 0 |
| Mala | 23 | F | 9994 | F | 50 | 9 | 1 | 0 |
| rajeshwari | 29 | F | 5912 | F | 45 | 7 | 0 | 0 |
| mariyammal | 45 | F | 5000 | F | 40 | 9 | 1 | 0 |
| Govindan | 31 | M | 6748 | F | 35 | 8 | 0 | 0 |
| Durairaj | 25 | M | 6895 | F | 30 | 7 | 0 | 0 |
| Malliga | 50 | F | 3562 | F | 40 | 8 | 0 | 0 |
| lokeshwari | 34 | F | 9563 | F | 45 | 8 | 0 | 0 |
| rathinammal | 56 | F | 3201 | F | 45 | 10 | 1 | 1 |

F - FISTULECTOMY

0 – No

1 – Yes

| Name | age | sex | op number | procedure type | duration of procedure in mins | wound healing time in weeks | wound infection | short term incontinence |
|---------------|-----|-----|-----------|----------------|-------------------------------|-----------------------------|-----------------|-------------------------|
| Gowri | 41 | F | 4859 | L | 25 | 4 | 0 | 0 |
| Raja | 33 | M | 2630 | L | 25 | 5 | 0 | 0 |
| Devi | 45 | F | 7529 | L | 25 | 5 | 0 | 0 |
| Moorthy | 41 | M | 3652 | L | 30 | 7 | 1 | 0 |
| Ganesan | 54 | M | 5963 | L | 35 | 5 | 0 | 0 |
| sundaram | 35 | M | 1115 | L | 40 | 5 | 0 | 0 |
| Sumathi | 31 | F | 2222 | L | 35 | 6 | 0 | 0 |
| Savitha | 26 | F | 3598 | L | 25 | 6 | 0 | 0 |
| Chandru | 31 | M | 6359 | L | 40 | 8 | 1 | 0 |
| sudhakar | 35 | M | 4853 | L | 30 | 6 | 0 | 0 |
| Nithya | 25 | F | 8639 | L | 35 | 6 | 0 | 0 |
| kalaiarasan | 43 | M | 5328 | L | 25 | 5 | 0 | 0 |
| muniyappan | 38 | M | 2614 | L | 25 | 4 | 0 | 0 |
| Jeevan | 29 | M | 5362 | L | 45 | 5 | 0 | 0 |
| Sathya | 27 | F | 2954 | L | 40 | 8 | 1 | 0 |
| Nancy | 24 | F | 5263 | L | 30 | 7 | 0 | 0 |
| Rani | 45 | F | 2893 | L | 35 | 6 | 0 | 0 |
| Ravi | 43 | M | 4265 | L | 25 | 6 | 0 | 0 |
| Joseph | 30 | M | 1220 | L | 30 | 8 | 1 | 0 |
| meganathan | 52 | M | 9523 | L | 25 | 7 | 0 | 0 |
| jeyalakshmi | 43 | F | 5863 | L | 25 | 7 | 0 | 0 |
| sudamani | 51 | F | 2963 | L | 35 | 5 | 0 | 0 |
| pachaiyappan | 46 | M | 8593 | L | 30 | 6 | 0 | 0 |
| dharuman | 32 | M | 1453 | L | 30 | 8 | 1 | 0 |
| nagarajan | 32 | M | 3625 | L | 35 | 5 | 0 | 0 |
| rajalakshmi | 36 | F | 1563 | L | 40 | 4 | 0 | 0 |
| Mohan | 42 | M | 4896 | L | 35 | 7 | 1 | 0 |
| janarthanan | 25 | M | 2631 | L | 45 | 4 | 0 | 0 |
| Shanthi | 29 | F | 2635 | L | 40 | 4 | 0 | 0 |
| mahalakshmi | 46 | M | 4896 | L | 35 | 8 | 1 | 0 |
| Priya | 23 | F | 3214 | L | 25 | 7 | 0 | 0 |
| Balaji | 33 | M | 2368 | L | 25 | 5 | 0 | 0 |
| Aayisha | 26 | F | 8216 | L | 30 | 7 | 1 | 0 |
| poongothai | 42 | F | 1230 | L | 30 | 4 | 0 | 0 |
| purushothaman | 51 | M | 2928 | L | 35 | 6 | 0 | 0 |
| Angel | 33 | F | 9876 | L | 35 | 7 | 1 | 0 |
| Anjali | 26 | F | 2818 | L | 25 | 4 | 0 | 0 |
| Bharathi | 34 | F | 2237 | L | 35 | 4 | 0 | 0 |

| | | | | | | | | |
|------------|----|---|------|---|----|---|---|---|
| yesunathan | 42 | M | 6543 | L | 30 | 8 | 1 | 0 |
| Arasi | 22 | F | 8976 | L | 40 | 6 | 0 | 0 |
| Venkat | 27 | M | 2191 | L | 40 | 6 | 0 | 0 |
| Gowri | 39 | F | 5282 | L | 45 | 8 | 1 | 0 |
| Fathima | 32 | F | 3661 | L | 40 | 5 | 0 | 0 |
| Arul | 43 | M | 2020 | L | 30 | 6 | 0 | 0 |
| Murugan | 52 | M | 7953 | L | 35 | 7 | 1 | 0 |
| Kanmani | 27 | F | 1221 | L | 25 | 5 | 0 | 0 |
| Malliga | 44 | F | 3048 | L | 25 | 4 | 0 | 0 |
| Vasanthi | 39 | F | 8334 | L | 30 | 8 | 0 | 0 |
| duraisaamy | 35 | M | 7841 | L | 30 | 6 | 0 | 0 |
| Jenifer | 22 | F | 9231 | L | 25 | 5 | 0 | 0 |

L – LIFT (Ligation of intersphincteric fistula tract)

0 – No

1 – Yes

Data collection form

- Id of the patient: Sex : Date:
- Investigator name: Time:

Pre-operative data

- Date of birth:
- Smoking history (current smoker (Y or N)):
- Medical history (COPD, diabetes, cardiac disease, TB):
- Preoperative Radiotherapy or chemotherapy:
- Preoperative long term corticosteroids:
- Previous perianal surgeries:
- Previous history of inflammatory bowel disease or lower GI malignancy:
- Grading of fistula in ano :

Intra op details

- Type of operation:
- Type of anaesthesia:
- Length of incision:
- Blood loss:
- Operation time duration:
- Antibiotic prophylaxis:
- Suture material:
- Pain medication:

Post-operative data

- Duration of stay in Ward:
- Surgical site infection:
- Bleeding per rectum:
- Fever:
- Wound gaping and discharge:
- Difficulty in passing stools or anal incontinence:
- Pain scoring by visual analog score on post op day 1 and 5 and at discharge:
- Post op follow up: during each visit once a week in first post op month and biweekly from second post op month
- Activities of daily living:

Return to occupation: