

DISSERTATION ON

# **A STUDY ON EPISTAXIS**

Submitted in partial fulfillment of the requirements for  
**M.S. DEGREE BRANCH-IV OTORHINOLARYNGOLOGY**

of

THE TAMILNADU DR. M.G.R. MEDICAL UNIVERSITY



**UPGRADED INSTITUTE OF OTORHINOLARYNGOLOGY**

**MADRAS MEDICAL COLLEGE**

**CHENNAI – 600 003.**

**MARCH – 2010**

## **CERTIFICATE**

This is to certify that this dissertation entitled “**A STUDY ON EPISTAXIS**” submitted by **Dr. R. NANMULLAI**, appearing for **M.S. ENT.** Branch IV Degree examination in March 2010 is a bonafide record of work done by him under my direct guidance and supervision in partial fulfillment of regulations of the **Tamil Nadu Dr. M.G.R. Medical University, Chennai**. I forward this to the **Tamil Nadu Dr. M.G.R. Medical University, Chennai, India**.

**DIRECTOR & PROFESSOR,**

Upgraded Institute of Otorhinolaryngology,  
Madras Medical College,  
Government General Hospital,  
Chennai – 600 003.

**DEAN,**

Madras Medical College,  
Government General Hospital,  
Chennai – 600 003.

## **ACKNOWLEDGEMENT**

I would like to express my sincere gratitude to **Prof J MOHANASUNDARAM M.D, DNB,Ph D , The DEAN**, Madras Medical College, and Government General Hospital chennai, for having permitted me to use the hospital material in this study.

I am immensely grateful to **Prof. K. BALAKUMAR, M.S., D.L.O.**, The Director and Professor, Upgraded Institute of Otorhinolaryngology, for his valuable suggestions, encouragement and help in conducting this study.

I am immensely thankful to **Prof. A. MURALEEDHARAN, M.S., D.L.O.**, Professor, Upgraded Institute of Otorhinolaryngology, for his valuable guidance in conducting this study.

I am greatly indebted to **Prof. JACINTH.C.CORNELIUS, M.S., D.L.O.**, Professor, Upgraded Institute of Otorhinolaryngology, who encouraged and helped me throughout this study.

I am greatly thankful to **Prof. G.GANANATHAN, M.S., D.L.O.**, Professor, Upgraded Institute of Otorhinolaryngology for helping me in this study.

I express my sincere thanks to all the **Assistant Professors**, for their thoughtful guidance throughout the work.

I thank the **Secretary and Chairman of Institutional Ethical Committee**, Government General Hospital and Madras Medical College, Chennai.

I thank all the paramedical staff and other staff of the Upgraded Institute of Otorhinolaryngology for all their help and cooperation in conducting this study.

I thank all my colleagues and friends for their constant encouragement and valuable criticism.

Last but not least, I express my gratitude for the generosity shown by all the patients who participated in this study.

I am extremely thankful to my family members for their continuous support.



## CONTENTS

Chapter No	TITLE	Page NO
1	INTRODUCTION	1
2	AIMS OF THE STUDY	2
3	REVIEW OF LITERATURE	3
4	MATERIAL AND METHODS	43
5	OBSERVATIONS	45
6	DISCUSSION	57
7	SUMMARY	62
8	CONCLUSION	64
9	BIBLIOGRAPHY	65
10	PROFORMA	70
11	ABBREVIATIONS	78
12	MASTER CHART	79
13	INSTITUTIONAL ETHICAL COMMITTEE CERTIFICATE	

## **INTRODUCTION**

Epistaxis by definition is bleeding through the nose and is one of the most common and most difficult emergencies to treat. About 60% of people experience the episode atleast once in life time, with less then 10% of these requiring medical attention<sup>18,19</sup>.

Most episodes are minor in nature and affected persons don't seek medical attention. In rare cases there may be massive epistaxis also. It gives much fear and anxiety of that of tumour and other non treatable conditions to the general population.

Epistaxis can have an anterior or posterior source and can be from septum or lateral nasal wall. A brief and pertinent history and physical examination generally determine the cause of bleeding.

Both systemic and local factors play a role. Hospital admission should be considered for patients with significant comorbid conditions or complications of blood loss.

Most of the cases can be managed conservatively with anterior nasal packing which exerts direct pressure over bleeding points.

## **AIMS OF THE STUDY**

1. To find out the most common aetiology
2. Prevalence of epistaxis in each sex / age groups.
3. Relation and correlation of nasal anatomical variations with respect to epistaxis.
4. For early identification of the cause and thereby early management.

## **REVIEW OF LITERATURE**

### **HISTORY OF EPISTAXIS**

Epi-from above.

Staxis – drop by drop of fluid.

#### **Bleeding through the nose.**

Bleeding from the nose has been known from time immemorial. It has been mentioned in medical literature as early as 5<sup>th</sup> century B.C.

- **HIPPOCRATES** 5<sup>th</sup> century was the person first to note that pressure on the alae nasi was an effective method of controlling nose bleeds. He only first used cold fomentation and nasal packing to arrest bleeding<sup>1</sup>.
- **ALI IBN RABBAN – AL-TABIRI** (AD 850) – in “The paradise of Wisdom” has written that “The complaint of nose bleeding is due to swelling of a vein and its rupture or perhaps a reduction in the force which confines the blood within”<sup>1</sup>.
- **MORGAGNI** (1769) recognized 'The extremely turgid blood vessels about that part where the alae nasi are formed with the bone, about a finger's breadth more or less from the bottom of the nostril'. He has stopped nose bleeds by introducing his finger and 'pressing that part, whereupon the blood ceased to flow, so that it was not even discharged

by posterior nostril into the fauces'<sup>1</sup>.

- **MORGAGNI** drew his inspiration from his teacher “VALSALVA” and for this reason little's area is called “LOCUS VALSALVAE”<sup>1</sup>.

**VALSALVA** – Thought that the nasal bleeding was arterial in origin, and he stopped the bleeding by 'syringing the nose with cold water and applied spirit of wine to constrict the mouths of swollen arteries'<sup>1</sup>.

- **MAHOMED** (1880 – 81) described relation of hypertension with epistaxis in old age<sup>1</sup>. He stated that 'the frequency with which severe epistaxis occurs in old people with high arterial pressure is striking and for them very fortunate for if their noses did not bleed their brains would<sup>1</sup>.
- **LITTLE** (1879) in 'Hospital Gazette' – described the caudal end of septum as the site of bleeding<sup>1</sup>.
- **KIESSEL BACH** (1880) described similar observations, as LITTLE<sup>1</sup>.
- **PILZ OF BRESSLAU** (1868) was the first to tie common carotid artery for epistaxis<sup>1</sup>.
- **SEIFFERT** (1928) first described ligation of internal maxillary artery via transantral route for epistaxis<sup>1</sup>.
- **GOOD YEAR** (1937) – first to tie anterior ethmoidal artery for epistaxis.
- **MARCUS** (1940) – not only revealed that endoscopy is helpful in

diagnosing epistaxis but also treated epistaxis by SPHENOPALATINE ARTERY LIGATION using endoscope<sup>6</sup>.

- **LANGER AND TERRY** – demonstrated ANTERIOR ETHMOIDAL ARTERY LIGATION with nasal endoscopy<sup>2</sup>.

## **VASCULAR ANATOMY OF NOSE**

### **LAST (1978) CLASSIFICATION OF BLOOD SUPPLY OF NOSE<sup>3</sup>**

TWO SYSTEMS OF ARTERIES SUPPLIES THE NOSE.

- **Internal carotid artery.**

- **External carotid artery.**

**Internal carotid artery supplies nose via,**

- Anterior ethmoidal artery.
- Posterior ethmoidal artery.

**External carotid artery supplies nose via,**

- Sphenopalatine artery – *Artery of Epistaxis*.
- Greater palatine artery.
- Superior labial artery.

#### **INTERNAL CAROTID SYSTEM**

##### **Anterior ethmoidal artery**

- Arises from the ophthalmic branch of the internal carotid artery.
- 2.4 cm posterior to anterior lacrimal crest.
- Supplies anterosuperior quadrant of the nasal septum and the lateral nasal wall.
- Varies in direct proportion to posterior ethmoidal artery.
- Absent unilaterally in 14%, bilaterally in 2.5%.

### **Posterior ethmoidal artery**

- Arises from the ophthalmic branch of the internal carotid artery.
- 3.6 cm posterior to anterior lacrimal crest.
- Supplies posterosuperior quadrant of the septum and lateral wall of the nose.
- Dominant vessel of nose in embryonic life.
- If anterior ethmoid is absent, may arise directly from circle of Willis.
- Smaller than the anterior ethmoidal and absent in 20 – 30% of individuals<sup>11,22</sup>.

### **EXTERNAL CAROTID SYSTEM**

#### **Sphenopalatine artery**

- **Artery of epistaxis** – coronary artery of nose.
- Main arterial supply of nose.
- Arises from the 3<sup>rd</sup> part of the internal maxillary branch of the external carotid artery.
- Supplies posterior part of the lateral nasal wall and posteroinferior part of the septum.
- Comes out as 3 or more branches from sphenopalatine foramen into nasal cavity.

#### **Greater palatine artery**



- Arises from the 3<sup>rd</sup> part of the internal maxillary branch of the external carotid artery.
- Supplies anteroinferior quadrant of the nasal septum and lateral wall of the nose.

**Superior labial artery**

- Branch of the facial artery of the external carotid artery.
- Supplies anteroinferior quadrant of the nasal septum and lateral wall of the nose.

## SUMMARY OF VASCULAR SUPPLY OF NASAL CAVITY

### **External carotid artery**



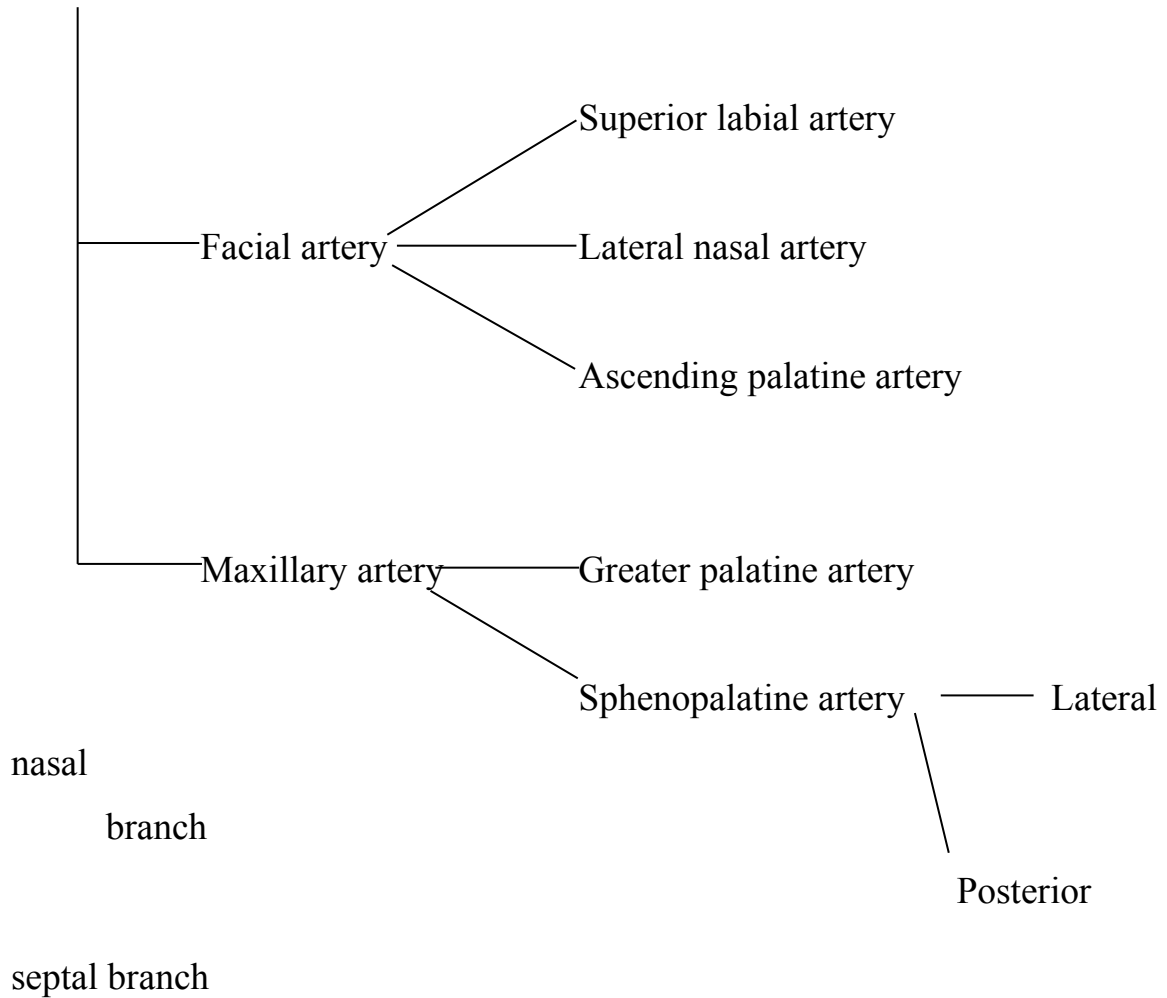

### **Internal carotid artery**



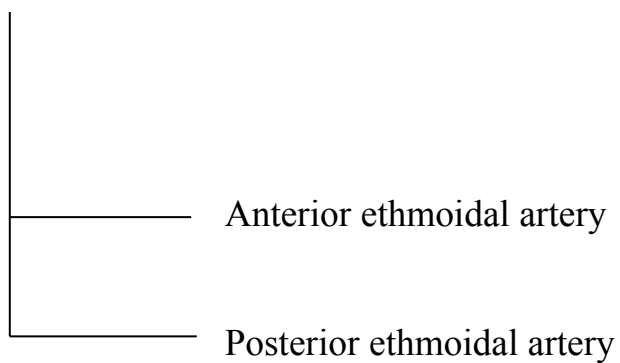

## ARTERIAL SUPPLY – LATERAL WALL OF NOSE



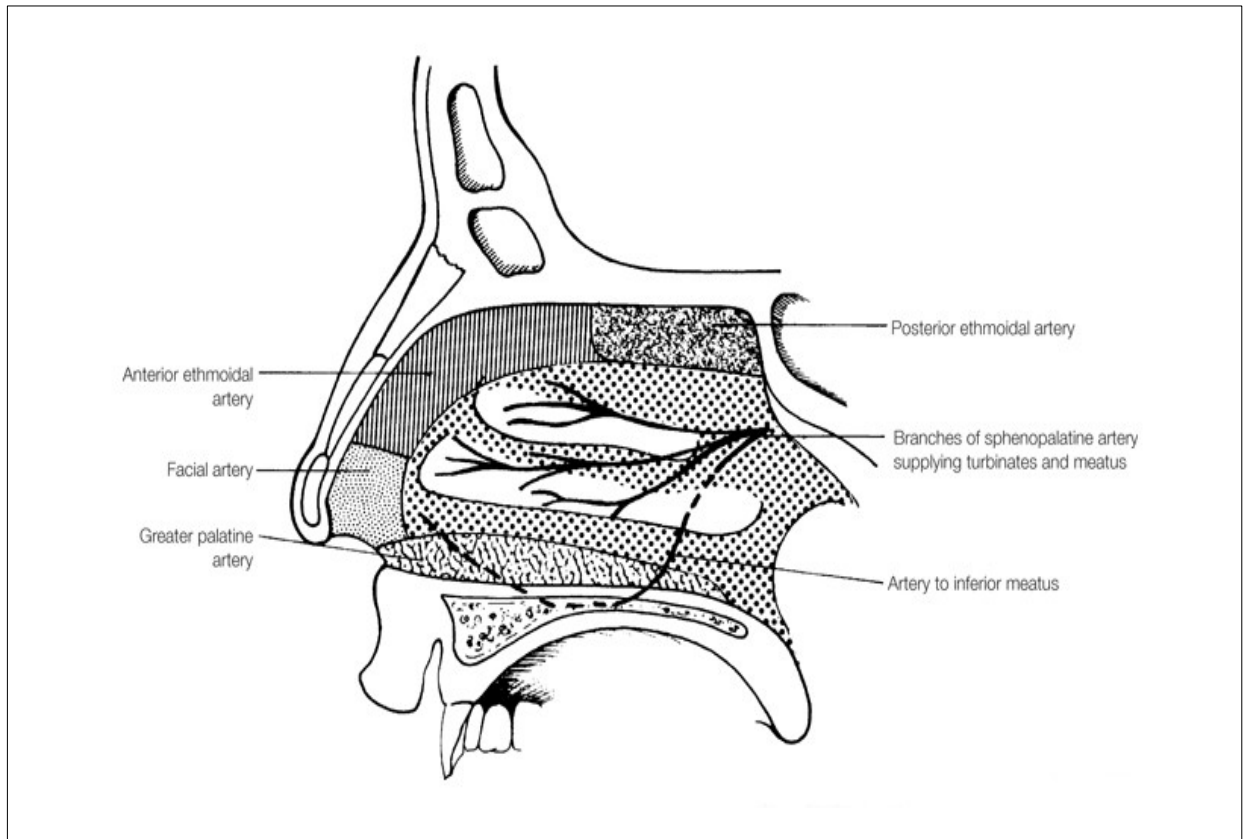

## ARTERIAL SUPPLY – SEPTUM OF NOSE



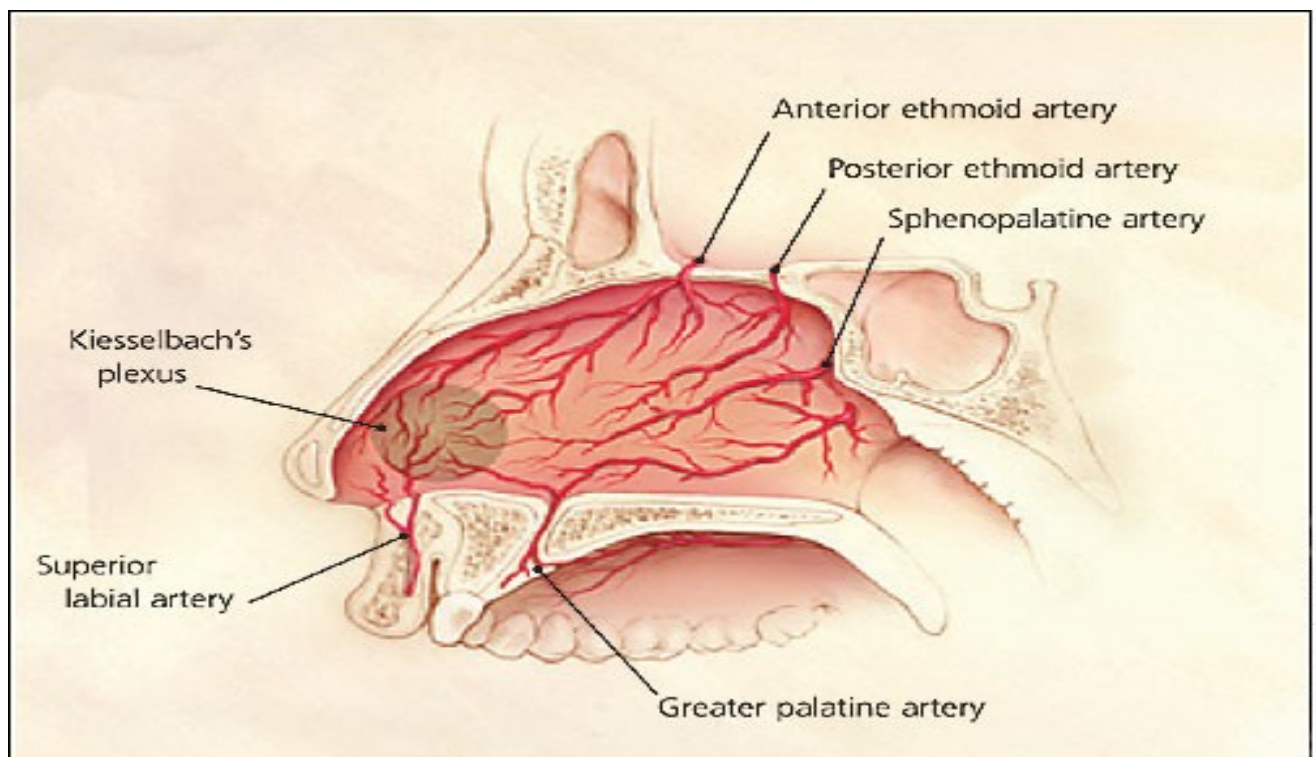

## **MICROVASCULAR ANATOMY OF NOSE**

Knowledge of the micro circulation of the nasal cavity is essential for the best management of epistaxis. But there are lot of anatomical variations in the microvascular anatomy of the nose particularly, the branching of the sphenopalatine artery – the artery of epistaxis<sup>5</sup>.

**Sphenopalatine artery** is the most important arterial supply to nasal cavity (septum and lateral nasal wall). It enters through the **sphenopalatine foramen** which lies just inferior to the horizontal attachment of the middle turbinate and may be damaged in excessive enlargement of a middle meatal antrostomy. It divides into **posterior septal and posterior lateral rami**.

**Posterior lateral** division gives the **inferior and middle turbinate arteries** which runs in bony tunnels within the turbinates with reduced likelihood of that can be involved in epistaxis<sup>9,10</sup>. In the inferior meatus, the sphenopalatine branch dips below the level of the palate to re-emerge anteriorly, leaving the central portion of the meatus relatively avascular.

The **posterior septal branch** of the sphenopalatine artery runs medially across the face of sphenoid to the posterior part of the septum and supplies the posteroinferior septum and then takes an undulating course

anteroinferiorly in the mucoperichondrium.

The **greater palatine artery** enters the nasal cavity via the incisive canal and supplies the anteroinferior part of the septum and part of the lateral nasal wall adjacent to palate.

**Nasal septal rami of the superior labial branch of the facial artery** supplies most anterior part of the septum and contributes to Kiesselbach's plexus. Lateral nasal artery, branch of the facial artery supplies vestibule and ascending palatine artery of the facial artery supplies a small area of the nasal cavity.

**Anterior ethmoidal artery** after its origin from the ophthalmic artery in the orbit passes between superior oblique and medial rectus muscle to the anterior ethmoidal canal and traverses the ethmoid and nasal cavities. It terminates in the region of the ethmoid fovea in a meningeal branch and a larger branch to the nasal roof, olfactory cleft and superior turbinate. It reaches the nasal cavity through the cribroethmoidal foramen and the cribriform plate and divides into the anterior nasal artery with superior, lateral and medial nasal branches, as well as a posterior branch. Anterior ethmoidal artery supplies anterosuperior part of the septum and the lateral nasal wall.

The **posterior ethmoidal artery** is smaller than the anterior

ethmoidal artery and is present in only 80% of individuals<sup>11</sup>. It passes above the superior oblique muscle to enter the posterior ethmoidal foramen situated 5mm anterior to the optic canal and 10 to 15mm behind the anterior ethmoidal foramen. It divides into a terminal meningeal branch and a branch to the posterosuperior nasal cavity (supplies posterosuperior portion of the nasal septum and the lateral nasal wall), olfactory sulcus and sphenoethmoidal recess.

There is **considerable overlap between the internal and external carotid arterial systems** on each side and between right and left side which may complicate attempts at arterial ligation in the management of epistaxis. Compensatory anastomotic flow via the facial arteries is thought to explain rebleeding which may occur following ligation or embolization.

There is a **sinusoid system in the nasal submucosa under autonomic control** on the most anterior septum and on the septum adjacent to the inferior turbinate and on the inferior and middle turbinates. This anterior septal tubercle was first described by **Morgagni**.

Clinically middle turbinate serves as a guide in deciding whether bleeding is from the internal or external carotid system and helps the surgeon to decide as to which artery has to be ligated.

## **SURGICAL ANATOMY OF THE SPHENOPALATINE**

### **FORAMEN**

- Portal for the major arterial supply of the nasal cavity.
- Laterally lies the pterygopalatine space.
- Transmits the sphenopalatine artery, vein and the nasal palatine nerve.
- Key to the procedure of Endoscopic Sphenopalatine Artery Ligation (ESPAL).
- Crista ethmoidalis, a small bony projection lies anterior to the foramen in about 96% of cases, an important landmark during endoscopic procedure<sup>29</sup>.

## **SPECIAL AREAS OF BLEEDING**

### **Arterial bleeding**

**LITTLE'S AREA** – James Little (1879)<sup>8</sup>

(or)

Kiesselbach's plexus (1880)<sup>8</sup>

(or)

Locus valsalvae

Caudal end of septum is the site where anastomosis of branches of the

Superior labial artery,

Nasopalatine artery,

Greater palatine artery,

Anterior ethmoidal artery and

Coronary artery of nose takes place.

**Majority of bleeding occurs from here in children.**

Bleeding from Little's area is more common because:

- Little's area is more vascular and it is covered by thin mucosa, so it is easily susceptible to injuries, particularly nose picking.
- Anatomical relationship to inspired air-Little's area is present in the anteroinferior part of septum above the level of the narrowest segment of nasal passage – **Nasal valve**. At this point inspiratory



air flow is more rapid and directed towards septum. Rapid dry air causes inhibition of normal mucociliary action and in turn causes crust formation and bleeding.

### **Venous bleeding**

- 1.Common in young persons.
- 2.Arises from vein which lies immediately behind the columella at the anterior edge of Little's area.
- 3.Mostly from **retrocolumellar vein**.
- 4.It runs vertically downwards and crosses the floor of the nose obliquely before joining the plexus on lateral wall of nose.

### **Haemorrhagic nodules**

- Padgham and Parham (1993)<sup>20</sup>.
- Consists of an aneurysmal dilatation of an unusually sited muscular artery with evidence of hypertensive changes in the wall and thrombus and haemorrhage in adjacent connective tissue.

### **Woodruff's plexus**

- Woodruff (1949)<sup>25</sup>.
- Naso-nasopharyngeal plexus.
- Collection of large blood vessels found in many people in the

lateral wall of the inferior meatus posteriorly.

- Appears to originate from the posterior pharyngeal wall.
- Venous in origin.

## **Deviated Nasal Septum and Septal spur**

Very few individuals have a perfectly straight septum. Most deviated nasal septums are asymptomatic.

The septal deformities may be classified into:

### **1. Deviations.**

Deviations are smooth deflections involving bony or cartilaginous portions or both. They are 'C' shaped or 'S' shaped.

### **2. Spurs.**

Sharp angulations in septum.

### **3. Dislocations.**

Displacement of septal cartilage into nasal cavity.

The inspiratory air currents are often abnormally displaced and frequently become concentrated on small areas of nasal mucosa, producing an excessive drying effect. Crusting will then occur, and the separation of the crusts often produces ulceration and bleeding. The protective mucous layer may then be lost and resistance to infection reduced. The mucosa around a septal deviation may become oedematous as a result of **Bernoulli's** principle,

which states that when there is a flow of gas through a constriction lateral pressure drops which will, in turn, predispose to mucosal oedema in the affected area, thus further increasing the obstruction and leads to infection and *epistaxis*.

## **Septal turbinate**

The septal turbinate represents an area (often visible on CT ) of engorged vascular nasal mucosa on the septum. It may be unilateral or bilateral and can be a source of profound epistaxis. Its location may explain why a submucous resection cures some cases of septal epistaxis.

## **OTHER SITES OF BLEEDING**

High in anterior part of septum.

Brown's area – posterior part of middle turbinate.

Inferior turbinates.

Lateral nasal wall.

Paranasal sinuses.

Nasopharynx.

Anterior cranial fossa when fractured.

## **VASCULAR PHYSIOLOGY OF NOSE**

The dynamics of the nasal circulation depend to a large extent on the presence of **ARTERIOARTERIAL ANASTOMOSES** between the various arteries which contribute to the vascular supply of the nose. The branches of the anterior and posterior ethmoidal arteries join in a series of arcades in the upper one-third of the nose and the branches of the sphenopalatine artery anastomoses with those of the ethmoidal arteries above the level of the middle turbinate. Opposing heads of pressure meet in the anastomoses with a sharp interface between the two, which can be displaced by dropping the pressure in one or other of the opposing systems<sup>1</sup>.

**Shaheen (1967)** demonstrated, by means of dye injection into the carotid vessels of live humans, that the dispersion of dye in the nasal mucous membrane could be affected by dropping the pressure in the system not being injected<sup>10</sup>. For instance, dye injected into the internal carotid artery failed to appear in the nose, confirming the poor circulation of the ethmoidal vessels, but when the external carotid was occluded at the time of injection the entire upper half of the nose was suffused with dye from above downwards. The rapidity with which such dye displacement takes place, confirms the importance of the arterioarterial anastomoses within the nose<sup>1</sup>.

The importance of possible **ANASTOMOSES ACROSS THE MIDLINE** also must not be overlooked, either at the nasopharyngeal end or between the two anterior ethmoidal arteries at the crista galli. These observations could well explain the many documented reports of failed ligation in which surgeons assumed, probably incorrectly, that they had tied the wrong vessel simply because bleeding had not stopped after ligation<sup>1</sup>.

The **ARTERIOVENOUS ANASTOMOSES** which are present at the anterior end of the inferior turbinate and septum at a microscopical level are probably of little importance in the aetiology and persistence of epistaxis, but their precise role remains unclear<sup>1</sup>.

## **VASCULAR PATHOLOGY OF NOSE**

Examination of the medium and smaller nasal arteries of persons dying in middle and old age has shown that these are subject to a progressive replacement of the muscle tissue in the tunica media by collagen (Shaheen, 1967)<sup>10</sup>. This change varies from interstitial fibrosis to almost complete replacement of the muscle by scar tissue. It seems that persons giving a history of epistaxis exhibit the more severe changes, but this is not to say that these changes are necessarily responsible for vessel rupture. They could, however, account for the lengthy duration of arterial haemorrhages, presumably because of a failure of the vessel to contract down in the absence of sufficient muscle in the tunica media<sup>1</sup>.

It is also apparent that larger vessels of the calibre of the maxillary artery are prone to calcification (Monckeberg's sclerosis)<sup>1</sup>. The resulting lack of elasticity could be contributed to the pathogenesis of small vessel rupture by the creation of a local systolic hypertension.

The precise mechanism of bleeding is thought to be a dissecting aneurysm of the nasopalatine artery or one of its branches, but the factors initiating this process have, so far, not been identified.

It is also a mystery why bleeding should occur from the retrocolumellar vein in young subjects. Careful inspection of the site shortly after a bleed some times reveals a tiny area of local ballooning overlying the

vein, and this could possibly signify an area of vessel wall weakening, perhaps as a result of localized ischaemia and or trauma.

## CLASSIFICATION OF EPISTAXIS

Structured clinical classification<sup>30</sup>

<b>Primary</b>	No proven causal factor.
<b>Secondary</b>	Proven causal factor.
<b>Childhood</b>	< 16 Years.
<b>Adult</b>	> 16 Years.
<b>Anterior</b>	Bleeding point anterior to piriform aperture.
<b>Posterior</b>	Bleeding point posterior to piriform aperture.

- **Anterior epistaxis:** Bleeding from a source anterior to the plane of the piriform aperture. This includes bleeding from the anterior septum and rare bleeds from the vestibular skin and mucocutaneous junction.
- **Posterior epistaxis:** Bleeding from a vessel situated posterior to the piriform aperture. This allows further subdivision into lateral wall, septal and nasal floor bleeding.
- Pearson(1983)<sup>42</sup> considered posterior epistaxis when bleeding point could not be located despite examination with a headlight, vasoconstrictors and suction, which is a clinically useful definition.
- Descriptive classification based on the severity and frequency of bleeding, Recurrent and acute, severe.

## **SYSTEM FOR NAMING BLOOD-CLOTTING FACTORS<sup>41</sup>**

Factor <sup>a</sup>	Names
I	Fibrinogen
II	Prothrombin
III	Thromboplastin
IV	Calcium
V	Proaccelerin, labile factor, accelerator globulin
VII	Proconvertin, SPCA, stable factor
VIII	Antihemophilic factor (AHF), antihemophilic factor A, Antihemophilic globulin (AHG)
IX	Plasma thromboplastic component (PTC), christmas factor, Antihemophilic factor B
X	Stuart-power factor
XI	Plasma thromboplastin antecedent (PTA), antihemophilic factor C
XII	Hageman factor, glass factor
XIII	Fibrin-stabilizing factor, Laki-Lorand factor
HMW-K	High-molecular-weight kininogen, Fitzgerald factor
Pre-K <sub>a</sub>	Prekallikrein, Fletcher factor
Ka	Kallikrein
PL	Platelet phospholipid

<sup>a</sup>Factor VI is not a separate entity and has been dropped.



## RESPONSE TO INJURY<sup>41</sup>



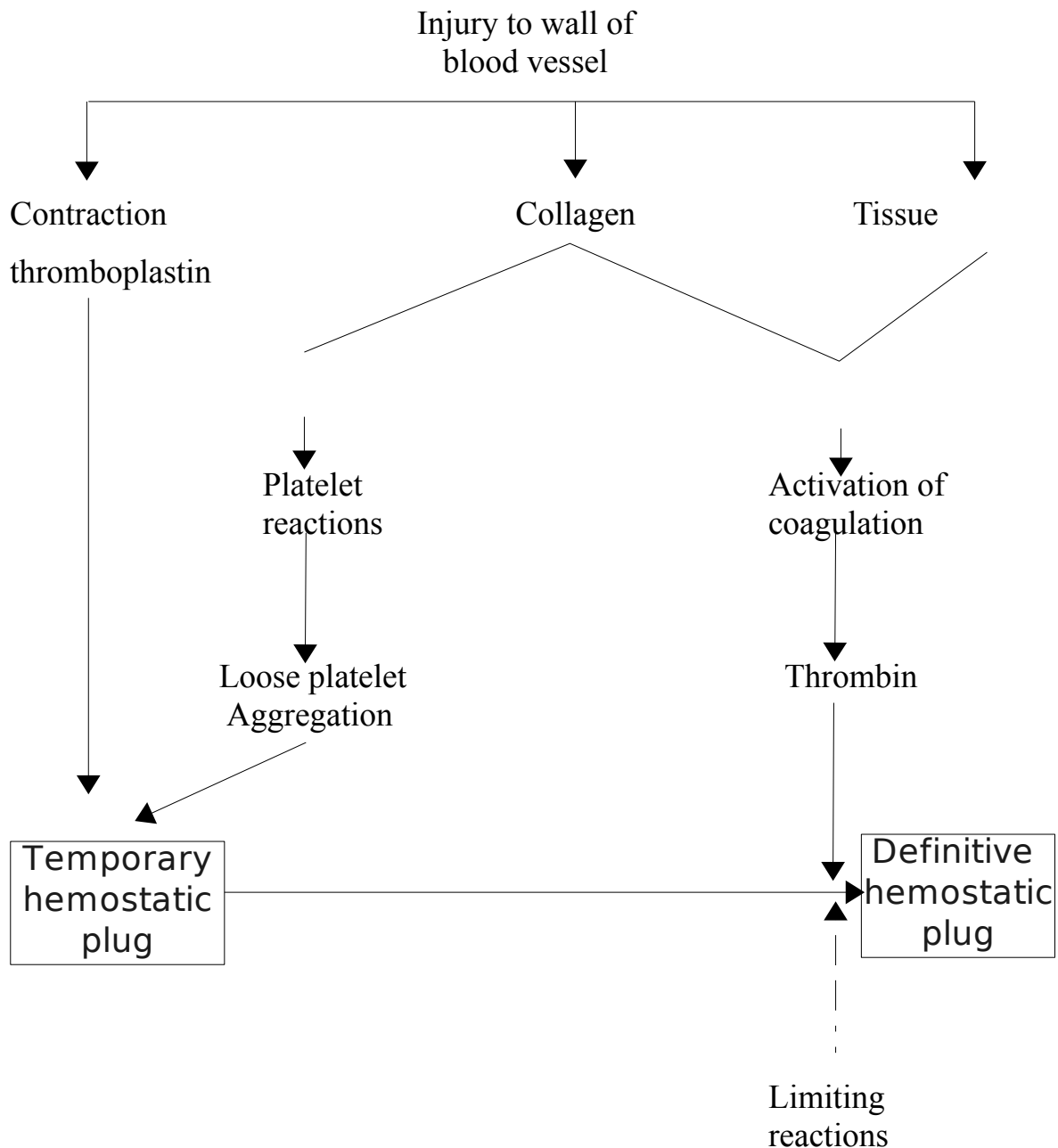

Summary of reactions involved in hemostasis.

The dashed arrow indicates inhibition.

Injury when occurs initiates a series of events that lead to the formation of a clot (hemostasis) which seals off the damaged region that prevents further blood loss.

Initial event is constriction of the vessel and formation of a temporary hemostatic plug of platelets.

## CLOTTING MECHANISM<sup>40</sup>



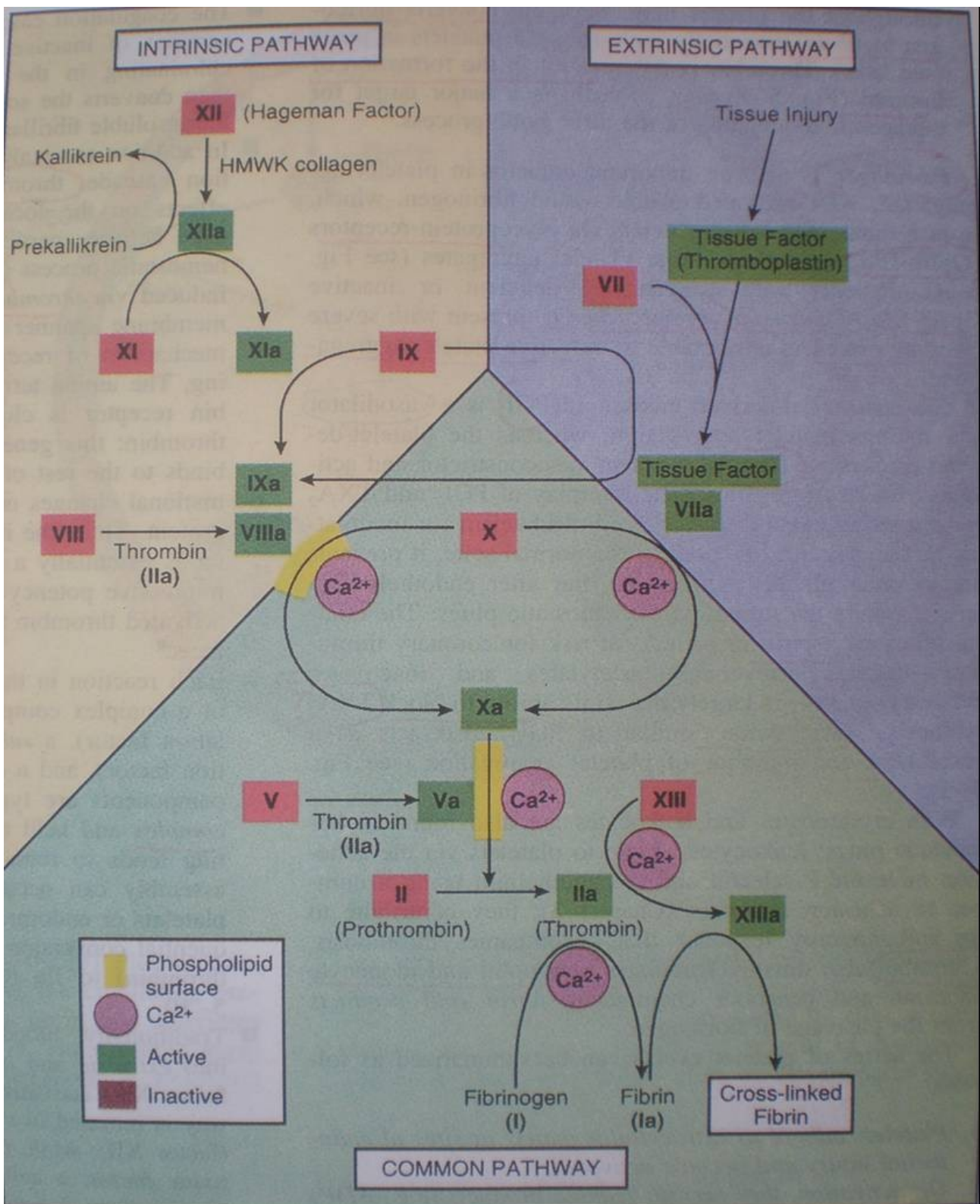

The clotting mechanism.

Endothelial cell



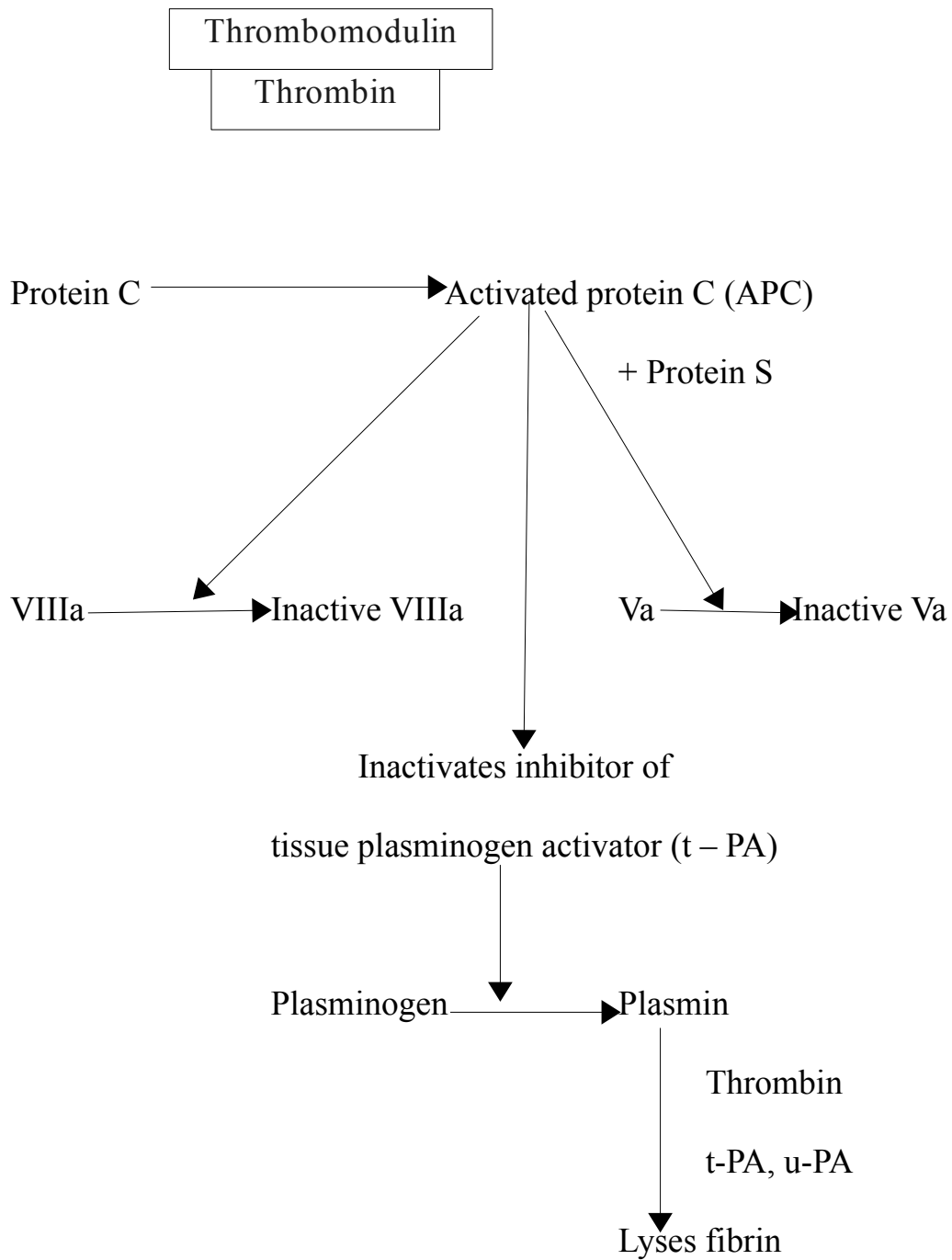

The fibrinolytic system and its regulation by protein C<sup>41</sup>

Anticlotting mechanism

# AETIOLOGY OF EPISTAXIS

## COMMONEST CAUSE BEING IDIOPATHIC.

Classified into<sup>1,7</sup>:

- Local Cause
- Systemic Cause

### **Local**

#### **Congenital**

Unilateral choanal atresia

Meningocele

Encephalocele

Glioma

#### **Acquired**

#### ***Infective***

##### **Acute**

Viral

Bacterial

Fungal

##### **Chronic**

##### **Specific**

Tuberculosis

Syphilis

Leprosy

Rhinoscleroma

**Non specific**

Ozaena

***Inflammatory***

Rhinosinusitis (allergic / vasomotor)

Nasal polyposis

***Trauma***

Iatrogenic

Facial trauma

Foreign body

Surgery

***Idiopathic***

Little's area,

Superior part of nose,

Middle meatus,

Woodruff's plexus

***Neoplastic***

**Benign**

Transitional cell papilloma,

Angiofibroma,

Others.

### **Malignant**

Squamous cell carcinoma,

Adenocarcinoma,

Adenoid cystic carcinoma,

Olfactory neuroblastoma,

Lymphoma.

### **Drug-induced**

Rhinitis medicamentosa (topical decongestants / cocaine)

### ***Inhalants***

Tobacco,

Cannabis,

Heroin,

Chrome,

Mercury,

Phosphorus,

Wood dust.

### **Systemic**

#### **1. Bleeding disorders**

- **Coagulopathies**

- **Inherited**

- Coagulation factor deficiencies,  
i.e. factor VIII (haemophilia A,B) and factor IX  
deficiency.

- **Acquired**

- Anticoagulants,  
Liver disease,  
Vitamin K deficiency  
Disseminated intravascular coagulation (DIC)  
Acquired inhibitor.

- **Platelet disorders**

- **Thrombocytopenia**

- Congenital*

- Acquired*

- Marrow failure,  
Aplasia,  
Drugs,  
Infiltration,  
Increased consumption  
Immune,

DIC,

Hypersplenism,

Massive blood loss.

## ■ Platelet dysfunction

### *congenital*

Von Willebrand's disease

Bernard Soulier syndrome

Glanzmann's thrombasthenia

### *Acquired*

Myeloproliferative disease

Leukaemia

Uraemia

Dysparaproteinaemias

Drugs : Aspirin, NSAID's

Acquired storage pool disease

i.e. bypass.

## ● Blood vessel disorders

### *Congenital*

Osteogenesis imperfecta

Hereditary haemorrhagic telangiectasia

### *Acquired*



Amyloid

Vasculitis

Vitamin C deficiency

- **Hyperfibrinolysis**

- Congenital*

- $\alpha_2$  antiplasmin deficiency

- Acquired*

- Malignancy

- DIC

- Fibrinolytic therapy i.e. streptokinase.

## **2. Drugs**

Aspirin

Anticoagulants

Chloramphenicol

Methotrexate

Immunosuppressives

Alcohol

Dipyridamole

## **3. Neoplasms**

## **4. Idiopathic**

Inflammatory disorder

Sarcoidosis

Wegener's granuloma

Lethal midline granuloma

## **5. Others**

Liver failure

Hypothyroidism

Cardiovascular conditions that increase  
venous pressure (Congestive heart  
failure, mitral valve stenosis)

Hypertension (unproven relationship)<sup>14</sup>

HIV

## **EPISTAXIS TRAY**

# **SUPPLIES AND EQUIPMENT FOR THE EVALUATION** **AND TREATMENT OF EPISTAXIS IN THE URGENT** **CARE SETTING**

### 1. Personal protective supplies

Mask

Gown

Eye protection

- Wall suction and tubing
- Frazier tip suction, size 10 and 12 French
- Headlight
- Nasal speculum
- Bayonet forceps
- Cotton or neurosurgical cottonoid sponges
- Silver nitrate cautery sticks
- Packing materials

Merocel nasal sponges (Merocel Corporation)

Vaseline strip gauze (Sherwood medical)

Gelfoam (Upjohn company)

Surgicel (Johnson & Johnson)

- Suction cautery unit
- 0- and 30- degree rigid nasal endoscopes with light source
- Optional loupe magnification
- Vasoconstrictors and anesthetics

4% or 10% cocaine (combination anesthetic / decongestant)

0.5% to 1% phenylephrine

2% topical lidocaine solution

1% injection lidocaine with 1:100,000 epinephrine

- Antibiotic ointment (without neomycin)
- Tongue blades
- Two 10-cc syringes with 18- and 27- gauge needles

- Epistaxis tray helps to attend cases immediately, to take emergency measures and to treat the patients effectively.
- Avoids delay in attending patients.

## **INVESTIGATIONS OF EPISTAXIS PATIENT**

**Depends upon provisional diagnosis.**

1. Complete Haemogram.
2. Blood Grouping and Typing.
3. Bleeding Profile.
4. Diagnostic Nasal Endoscopy.
5. Serum Biochemistry (Urea / Sugar / Electrolytes).
6. Urine Analysis.
7. Liver Function Test.
8. X-ray Paranasal Sinuses – Water's View.
9. CT Paranasal Sinuses and Brain – Plain and Contrast.
10. Electro Cardiography.
11. Chest X-ray PA View / CT scan.
12. Angiography / Digital Subtraction Angiogram.
13. MRI – Paranasal Sinuses / Brain / Angiogram.

## **TREATMENT OF EPISTAXIS**

**Depends on cause, site and severity of bleeding**

### **TREATMENT CONSISTS OF**

General treatment.

Local treatment to stop bleeding.

Treatment of specific cause of bleeding.

Arterial ligation – rarely.

### **GENERAL TREATMENT**

Reassurance

Bed rest

Sedation

Hospitalisation

Treatment of Shock – Resuscitation

1. Fluid replacement – crystalloids, colloids.
2. Blood Transfusion – if packed cell volume below 25%.

Antibiotic – for prevention of secondary infection.

Haemostatics

## **LOCAL TREATMENT TO STOP BLEEDING**

1. **Temporary pressure** over the alae nasi by pinching the nose, while sitting upright.

### **2. Anterior Nasal Packing :**

1. Vaseline Gauze
2. Gelfoam
3. Merocel, etc.,

### **3. Postnasal Packing** if necessary

1. Gauze
2. Foley's catheter
3. Balloon packs, etc.,

### **4. Cauterization of bleeding point**

- Chemical    -    1% Silver nitrate
- 40% Trichloroacetic acid
- Copper sulfate
- Carbolic acid, etc.,

Diathermy

### **5. Direct Therapies**

Bipolar diathermy

Chemical cautery

miniature targeted packs

Endoscopy control – bipolar diathermy

## 6. Indirect Therapies

Nasal packing – ribbon gauze with petroleum jelly or  
bismuth iodoform paraffin paste  
(BIPP)

Merocel and kaltostat – special tampons

Balloon catheters

Hot water Irrigation<sup>15</sup> – water at 50 degree C

Systemic medical therapy – Tranexamic acid  
– Epsilon Amino Caproic Acid  
(EACA)

## 7. Surgical Management

- Posterior packing;
- Ligation techniques;
- Septal surgery techniques;
- Embolization techniques;

**Complications of nasal packing** – ulcerations and abrasions, discomfort to the patient, synechiae, sinusitis, toxic shock syndrome, alar necrosis, septal or palatal necrosis, hypoxemia, apnea and cardiac arrhythmias requiring humidified oxygen, cardiac and hemodynamic monitoring.



## **TREATMENT OF SPECIFIC CAUSE**

The specific cause of bleeding must be identified and treated promptly.

**a) MEDICAL – MOSTLY FOR SYSTEMIC CAUSES**

**b) SURGICAL – MOSTLY FOR LOCAL CAUSES**

### **ARTERIAL LIGATION**

For severe epistaxis where causes are not known.

#### **DIRECT APPROACH**

External carotid artery.

Internal maxillary artery.

Anterior ethmoidal artery can be ligated – As adjuvant procedure or in cases of confirmed ethmoidal bleeding (Ethmoidal #, Iatrogenic tear).

#### **ENDOSCOPIC APPROACH**

Sphenopalatine artery ligation<sup>27,29</sup>.

Anterior ethmoidal artery can be ligated<sup>38</sup>.

### **ENDOSCOPIC MANAGEMENT OF EPISTAXIS CONSISTS OF**

1. Endoscopic cauterization.
2. Endoscopic septal surgery.
3. Endoscopic sinus surgery.
4. Endoscopic removal of mass, foreign body.
5. Endoscopic ligation of vessels.
6. Assistance in laser, cryo surgeries and other surgeries.

## **Management Protocols for acute epistaxis**



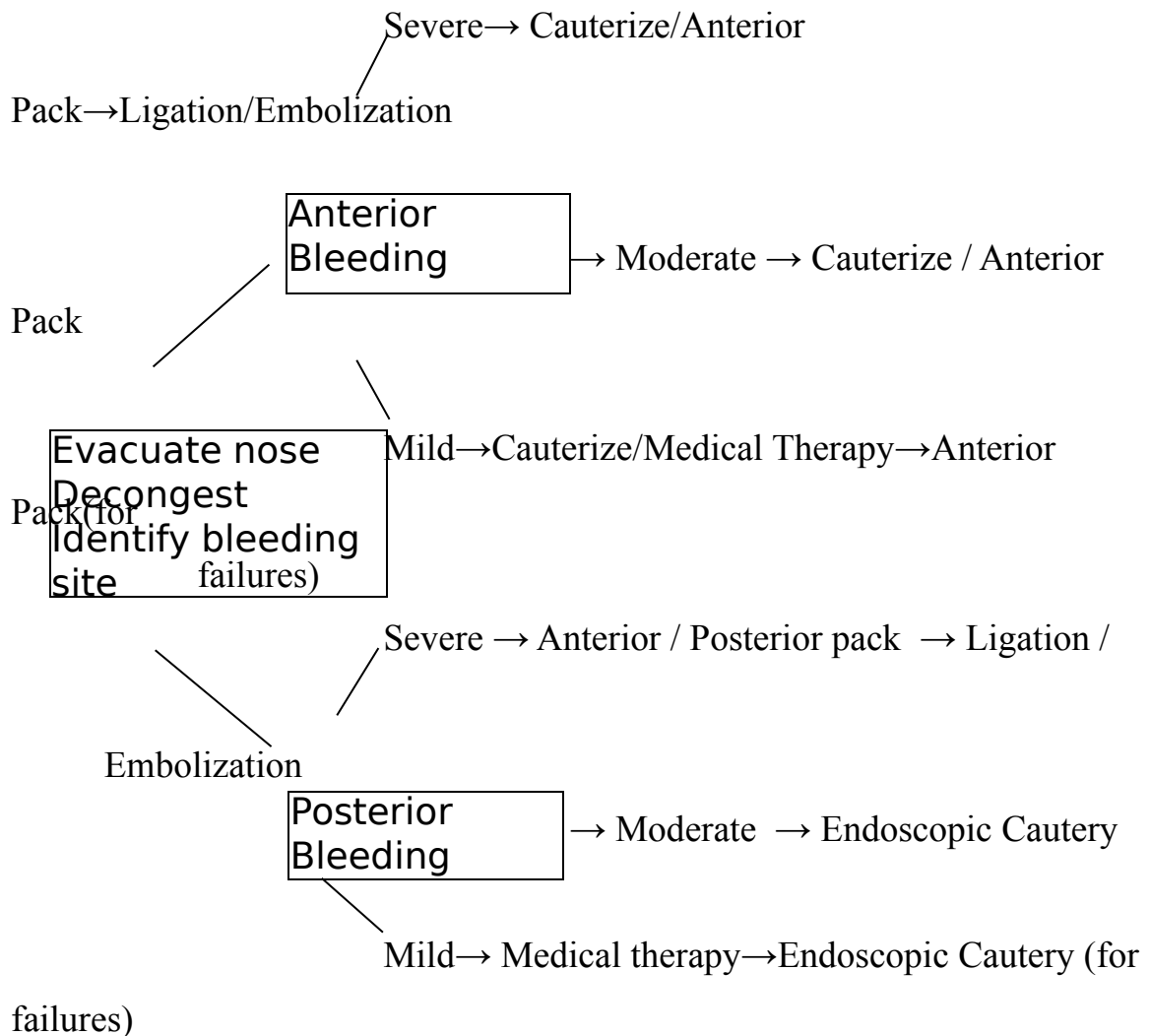

### **Conservative treatment**

Medical - For mild, recurrent without active bleeding

- Minimize or eliminate the initiating or exacerbating factors, limiting trauma.
- Nasal hydration.
- Hematological assessment.
- Hippocratic technique – advice to pinch nostril.

Anterior Nasal Cautery-to control acute anterior epistaxis -chemical or thermal.

## Management protocols for chronic or recurrent epistaxis<sup>23</sup>

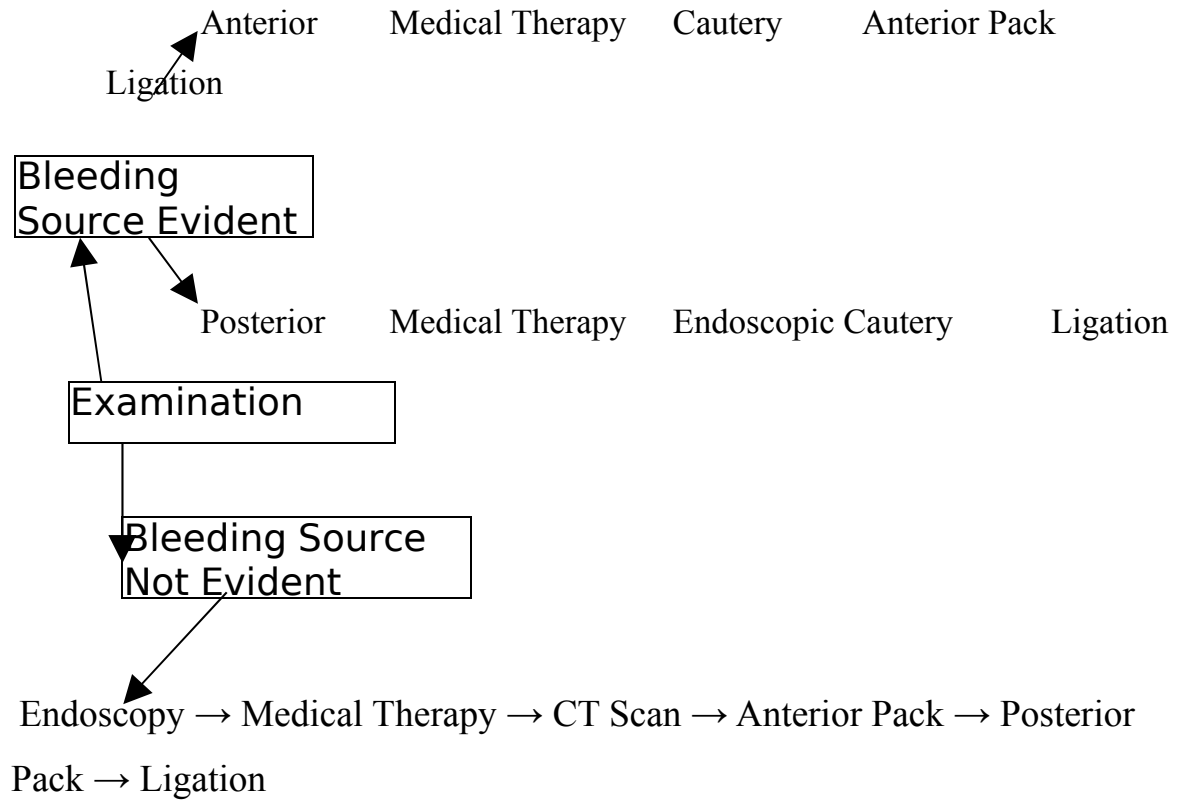

## MANAGEMENT STRATEGY FOR ADULT PRIMARY

### EPISTAXIS<sup>23</sup>



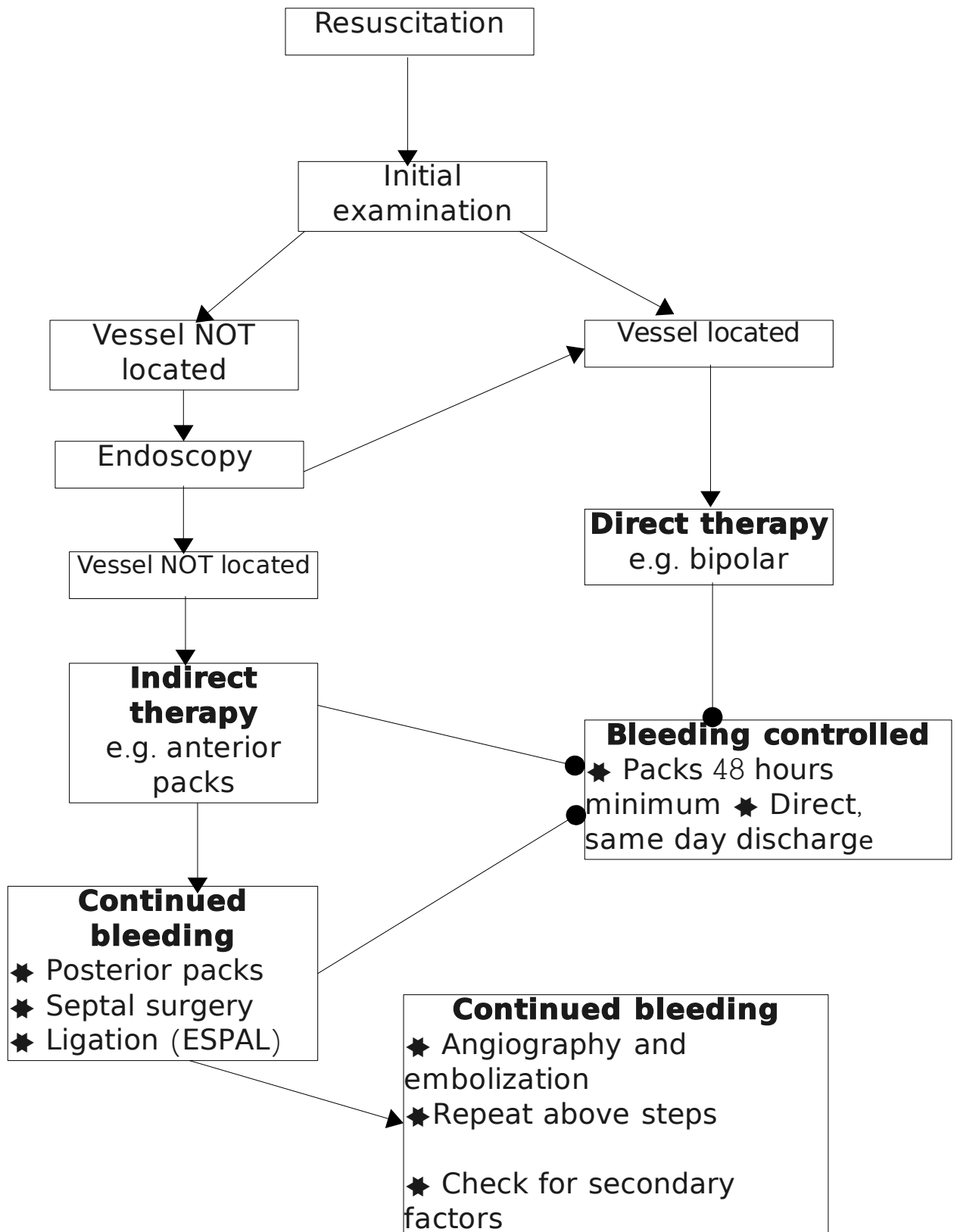

**TREATMENT ALGORITHM FOR HEREDITARY**  
**HAEMORRHAGIC TELANGIECTASIA<sup>16</sup>.**



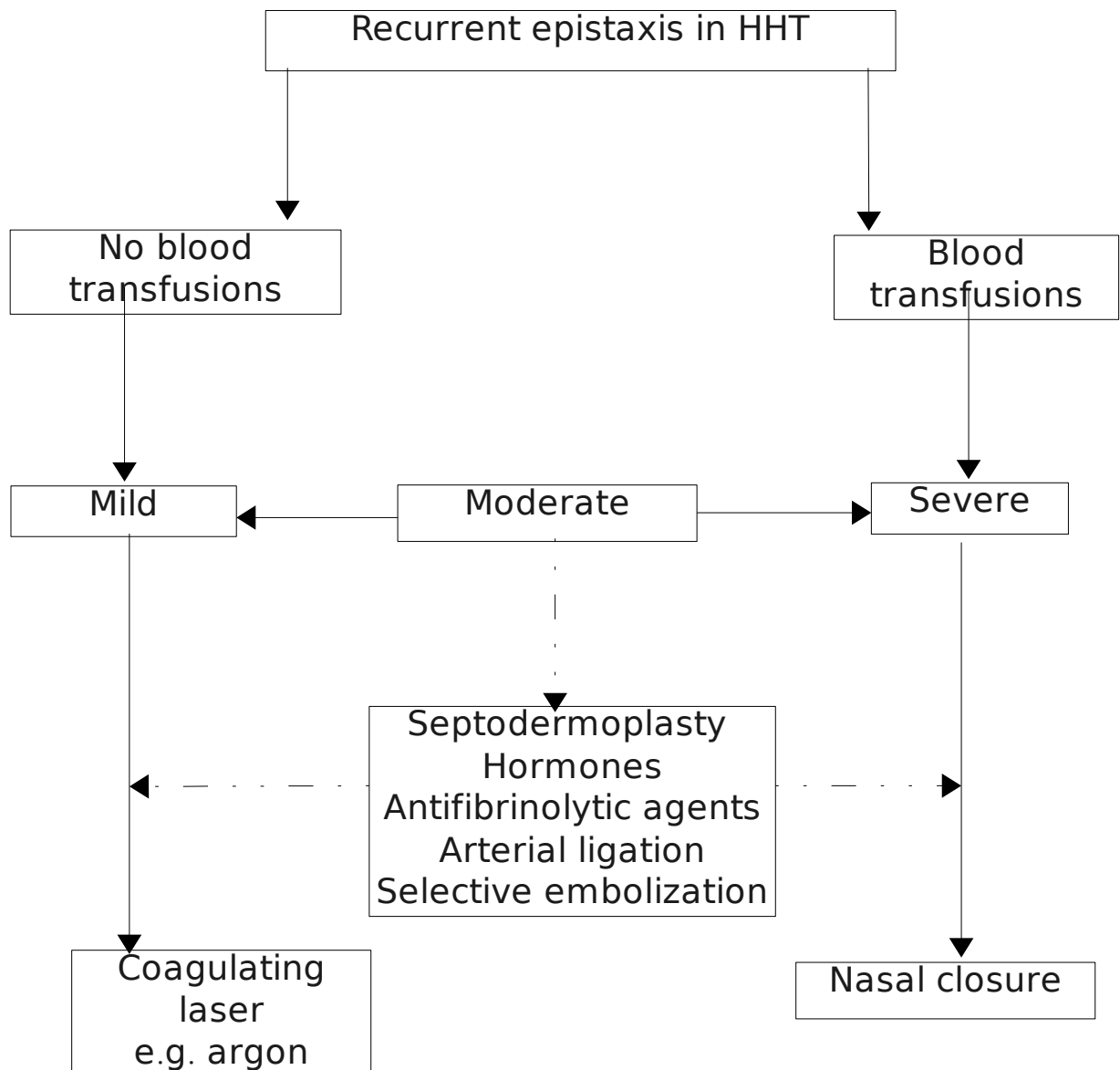

## **MATERIAL AND METHODS**

**Study design** – Prospective

**Study period** – July 2007 to September 2009

**Study place** – Upgraded institute of otorhinolaryngology, Government General Hospital, Madras Medical College, Chennai.

Patients above 12 years who reported with history of bleeding through the nose were examined and full head and neck examination done after elaborating detailed history.

- Examined to identify whether anterior or posterior bleeding and to identify the bleeding source.
- If bleeding was severe, anterior nasal packing and posterior nasal packing if necessary was done and all patients were admitted in the ward.
- Complete blood investigations and other relevant investigations like DNE, X-Ray, PNS/Chest, CTPNS, ECG etc done.
- For the patients for whom no active bleeding or source identified at the time of examination were advised relevant investigations, treatment and followup.
- 120 cases were included in this study from the ENT ward and out patient department from July 2007 – Sep 2009, UPGRADED INSTITUTE OF OTORHINOLARYNGOLOGY, Government

General Hospital and Madras Medical College, Chennai.

### **Inclusion Criteria**

1. Age group above 12 years
2. History of bleeding through the nose

### **Exclusion Criteria**

1. Age below 12 years
2. Patients who are not willing for study

No attempt was made to assess the nose of bleeding patients in severe epistaxis as immediate care was the primary requirement.

Traumatic epistaxis with poly trauma was excluded to give attention to immediate care of the patient to rule out and treat injury to other vital structures.

Patients with life threatening emergencies (ie myocardial infarction etc.)

**Endoscopes :** 0 and 30 degree, 4 mm rigid nasal endoscopes (Serwel and storz ) camera and light source and necessary instruments.

**Anaesthesia :** 4% Xylocaine topical and decongestant

**Packing :** Vaseline pack, merocel pack, post nasal pack, foley's catheter.

## **OBSERVATIONS**

**Table 1**

### **AETIOLOGY OF EPISTAXIS**

S. No	Etiology	Male	%	Female	%	Total	Total %
1	Idiopathic	31	25.83	25	20.83	56	46.67
2	Trauma / RTA	6	5	4	3.33	10	8.33
3	DNS / Spurr	1	0.83	2	1.67	3	2.5
4	Chr.Sinusitis / DNS	2	1.67	3	2.5	5	4.17
5	JNA / Rec. JNA	9	7.5	0	0	9	7.5
6	Rhinosporidiosis	3	2.5	0	0	3	2.5
7	Polyps / Sinonasal Polyposis	0	0	3	2.5	3	2.5
9	Septal Perforation	1	0.83	0	0	1	0.83
10	Rhinolith	1	0.83	0	0	1	0.83
11	Malignant Growth	5	4.17	1	0.83	6	5
12	Bleeding Polyposis	1	0.83	2	1.67	3	2.5
13	Chronic sinusitis	0	0	2	1.67	2	1.67
14	DNS	1	0.83	2	1.67	3	2.5
15	Granulation Tissue Lt Septum	1	0.83	0	0	1	0.83
16	Hypertensive	4	3.33	2	1.67	6	5
17	Benign mass / Inv. Papilloma	0	0	2	1.67	2	1.67
18	Haemangioma	1	0.83	0	0	1	0.83
19	Iatrogenic	2	1.67	0	0	2	1.67
20	Coagulation Deficits	3	2.5	0	0	3	2.5

**DNS – Deviated nasal septum.JNA – Juvenile nasopharyngeal angiofibroma**

The most common cause in this study is idiopathic (46.67 %).

Other causes noted are trauma(8.33%), DNS with Spur and sinusitis(10.84%), polyps(5%), benign(1.76%) and malignant(5%) growth.

Hypertension, rhinosporidiosis, hematological causes are noted.

Haemangioma, rhinolith, septal perforation and iatrogenic causes have also been noted.

JNA has been noted exclusively in adolescent males.



# AETIOLOGY OF EPISTAXIS



## **AETIOLOGY OF EPISTAXIS**

### **MALE AND FEMALE (%)**

**Table 2**

Aetiology	% of Male	% of Female
Idiopathic	25.83	20.83
Trauma / RTA	5	3.33
DNS / Spur	0.83	1.67
Chr.Sinusitis / DNS	1.67	2.5
JNA / Rec. JNA	7.5	0
Rhinosporidiosis	2.5	0
Polyps / Sinonasal Polyposis	0	2.5
Septal Perforation	0.83	0
Rhinolith	0.83	0
Malignant Growth maxilla	4.17	0.83
Bleeding Polyposis	0.83	1.67
Chronic sinusitis	0	1.67
DNS	0.83	1.67
Granulation Tissue Septum	0.83	0
Hypertensive	3.33	1.67
Benign mass / Inv. Papilloma	0	1.67
Haemangioma	0.83	0
Iatrogenic	1.67	0
Coagulation Deficits	2.5	0

# Aetiology of Epistaxis



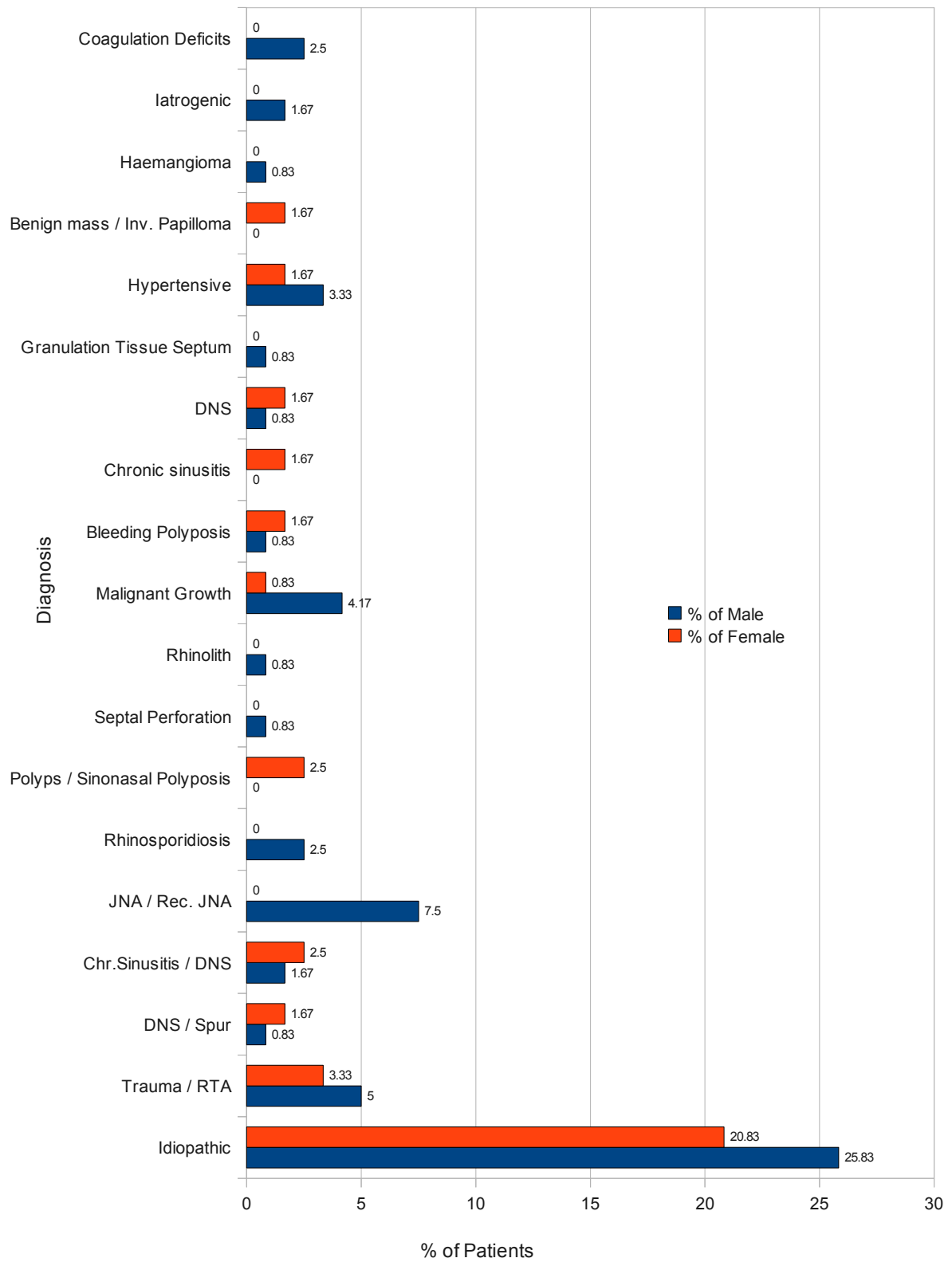

## **COMMONEST CAUSES IN EACH AGE GROUPS**

**Table 3**

Age Group	Males	Females
13 – 20	JNA/Idiopathic	Idiopathic
21 – 30	Idiopathic	Idiopathic / Trauma / DNS, Sinusitis
31 – 40	Idiopathic / Trauma	Idiopathic / Sinusitis
41 – 50	Idiopathic / Hypertension	Polyps / Malignancy
51 – 60	Malignancy / Idiopathic	Hypertension / Idiopathic
61 – 70	Malignancy / Idiopathic	-

The most common cause of epistaxis in this study is idiopathic(46.67%), in both sexes. (Male 25.83%, Female 20.83%)

Other common causes in this study are trauma (8.33%), DNS with chronic rhinosinusitis and DNS with spur (10.84%) and polyps (5%).

JNA is exclusively noted in second decade males, malignancy (5%) and hypertension has been noted in older age group.

Trauma has been noted mainly in 13 to 30 age group.

#### DISTRIBUTION-AGE GROUP

**Table 4**

S. No	Age Group in Years	Male	Female	Total	%
1	13 - 20	17	11	28	23.33
2	21 - 30	17	16	33	27.5
3	31 - 40	10	7	17	14.17
4	41 - 50	13	5	18	15
5	51 - 60	11	9	20	16.67
6	61 - 70	4	0	4	3.33

- The symptom of nose bleeding is more commonly noted in this study in 21 to 30 (27.5 %), 13 to 20 (23.33 %) age groups.
- The next most frequently involved group is 51 to 60 (16.67 %), 41 to 50 (15 % ) age group.
- JNA is exclusively noted in second decade adolescent males.

#### DISTRIBUTION-SEX

**Table 5**

S.No	Sex	No. Of Patient	%
1	Male	72	60
2	Female	48	40
	Total	120	100

## DISTRIBUTION-AGE GROUP



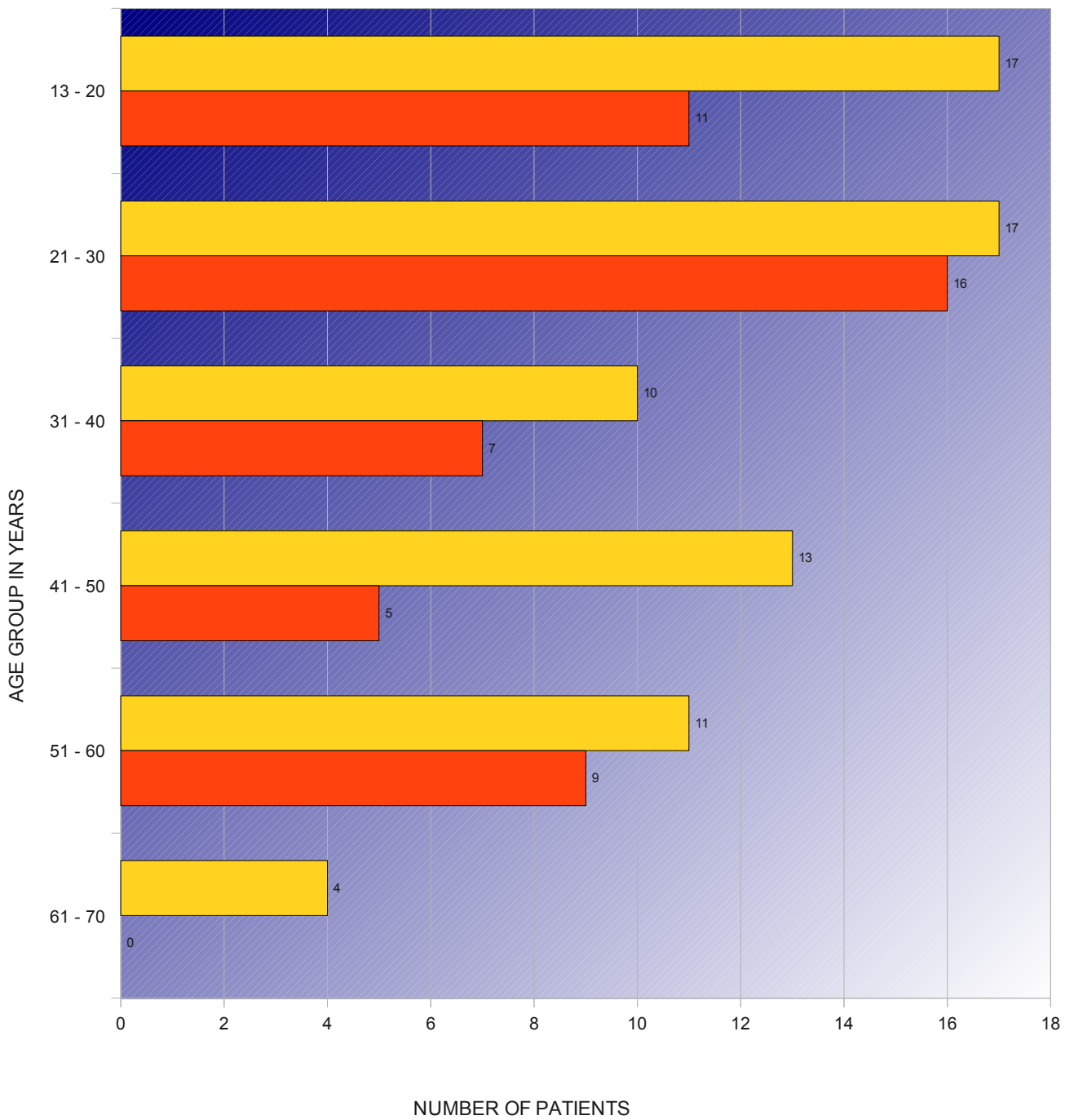

## DISTRIBUTION - SEX



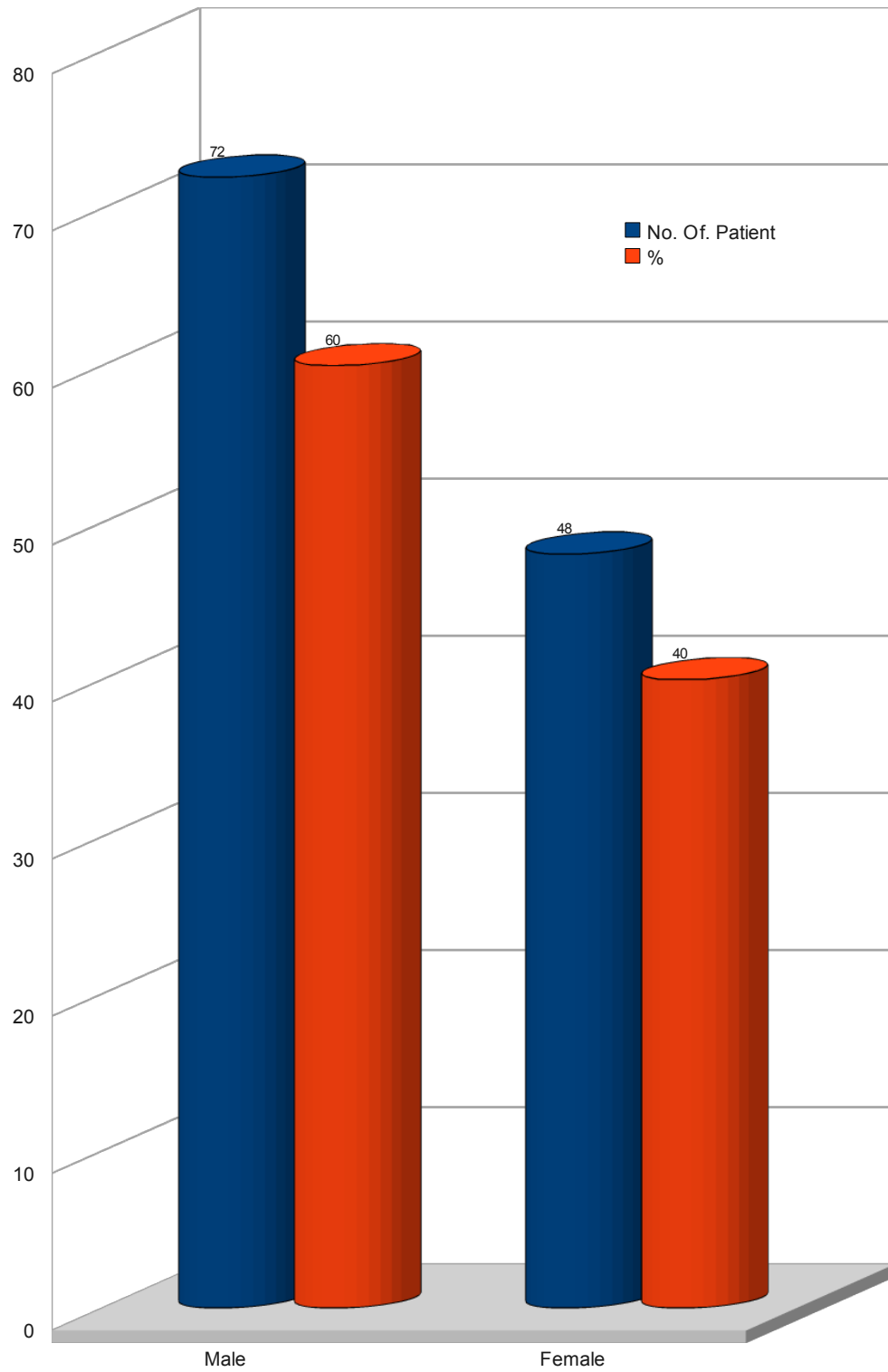

## **DISTRIBUTION-SEX - AGE GROUP**

**Table 6**

Age Group in Years	% of Male	% of Female	Total %
13 - 20	14.17	9.17	23.33
21 - 30	14.17	13.33	27.5
31 - 40	8.33	5.83	14.17
41 - 50	10.83	4.17	15
51 - 60	9.17	7.5	16.67
61 - 70	3.33	0	3.33

- Males are more commonly affected in this study(60%).
- Males are commonly affected more in almost all age groups.
- JNA is exclusively noted in adolescent males in this study.



## **ANATOMICAL VARIATIONS ASSOCIATED WITH** **EPISTAXIS**

**Table 7**

Anatomical Variations	Nos.
DNS – Gross	8
Spur	3
ITH	2
Mild / Moderate DNS	107

Very few individuals have a perfectly straight septum. Mostly deviated nasal

septums are asymptomatic.

Septal abnormalities are common. Between 1 and 80% of the population have a significant deviation<sup>37</sup>. The perceived association between epistaxis and septal abnormalities could be coincidental.

## ANATOMICAL VARIATIONS ASSOCIATED WITH EPISTAXIS







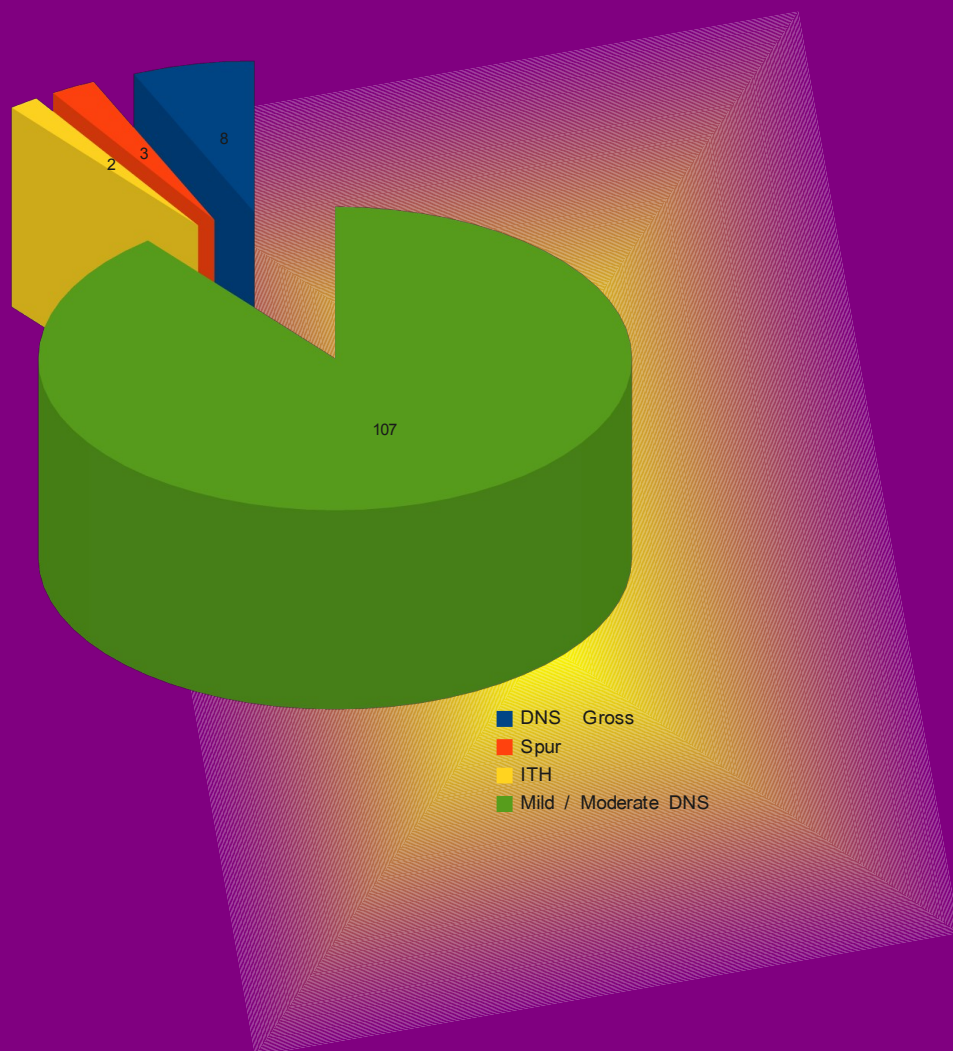

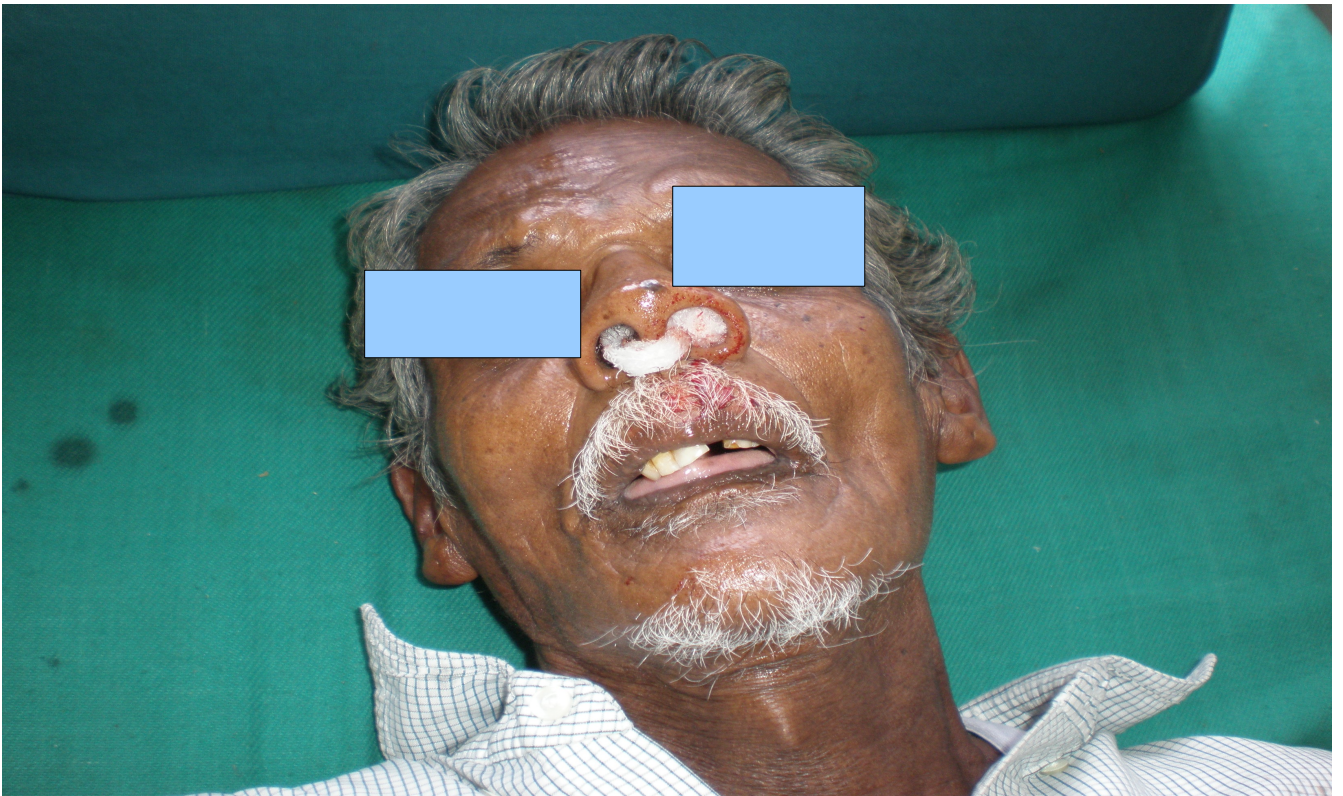

**ANTERIOR NASAL PACKING**

**ANTERIOR NASAL BLEEDING**





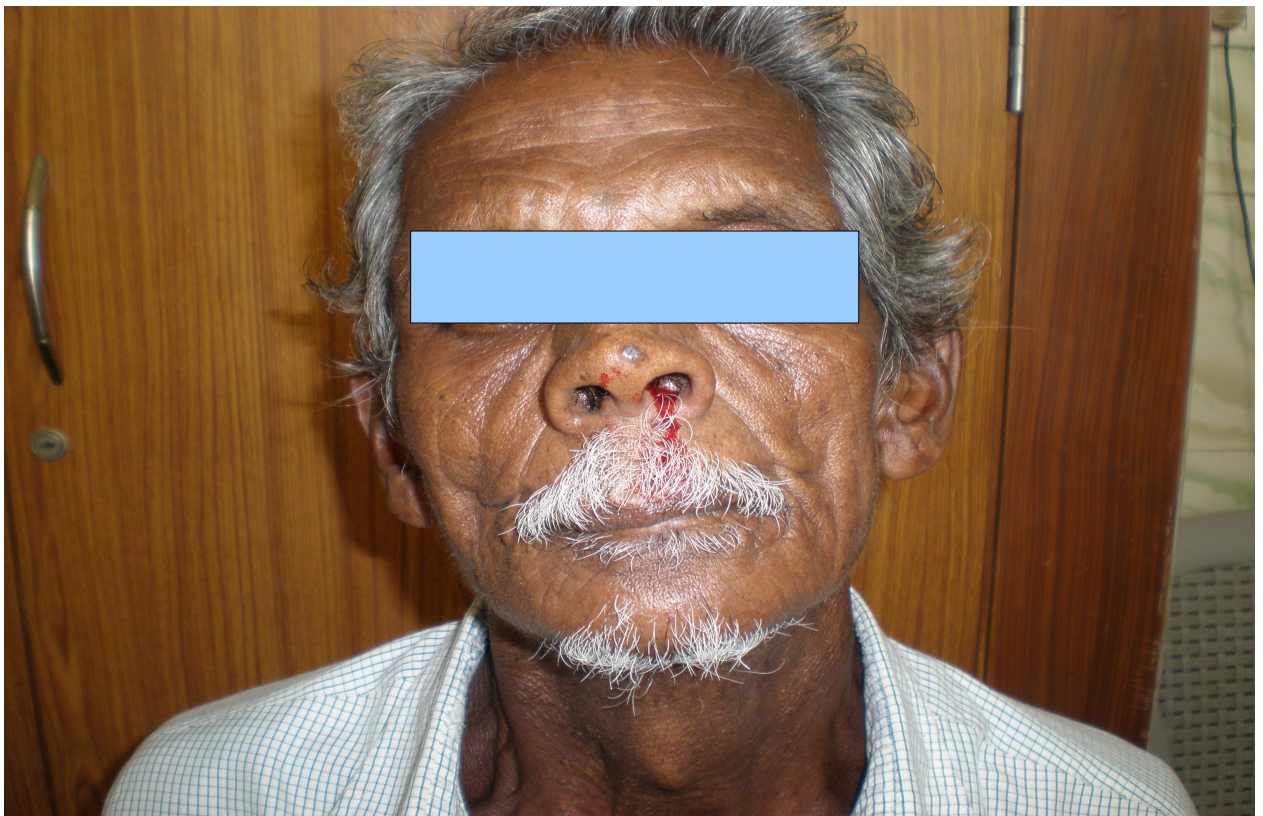

## ANTERIOR NASAL BLEEDING



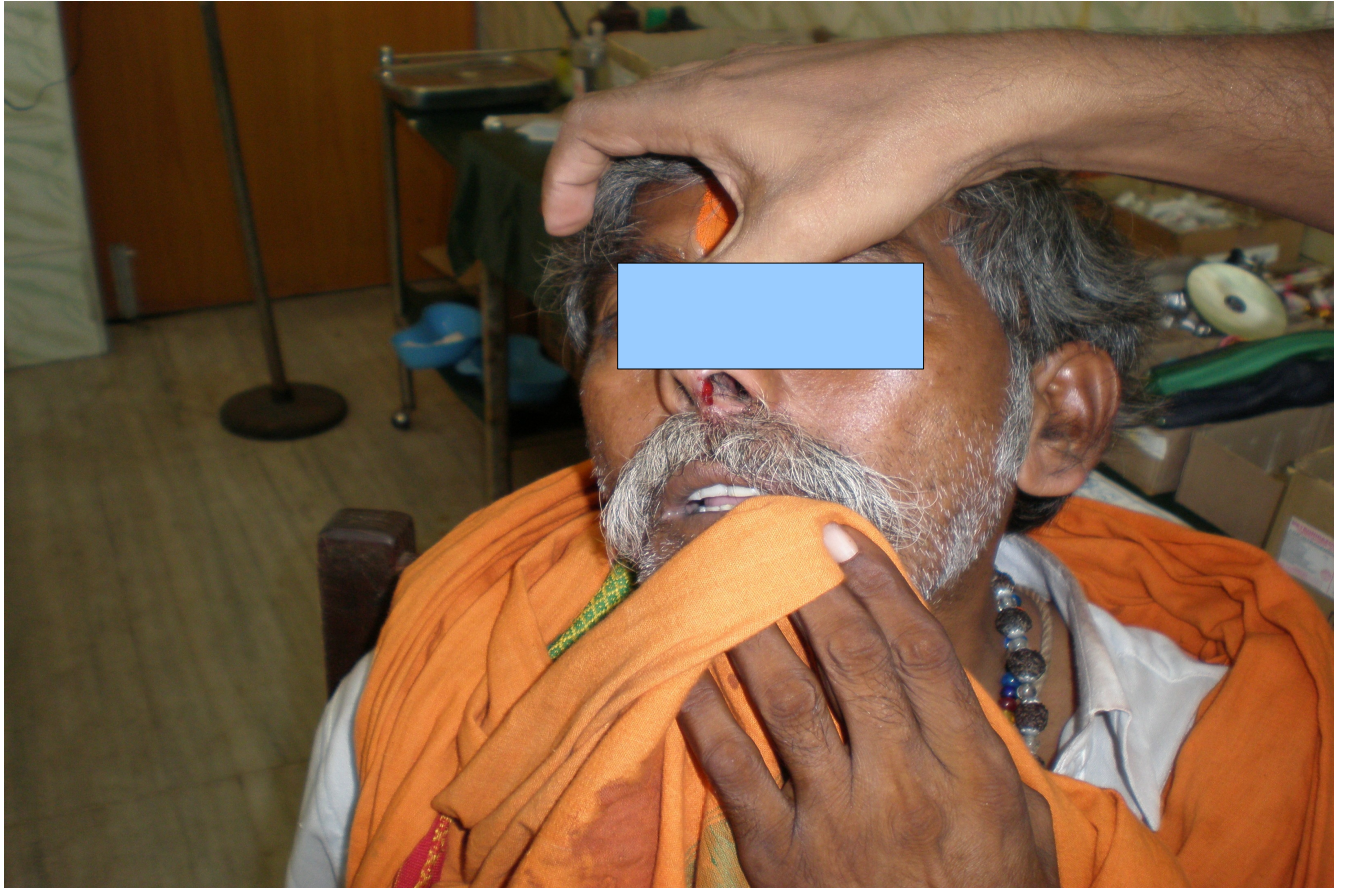

## ANTERIOR NASAL PACKING





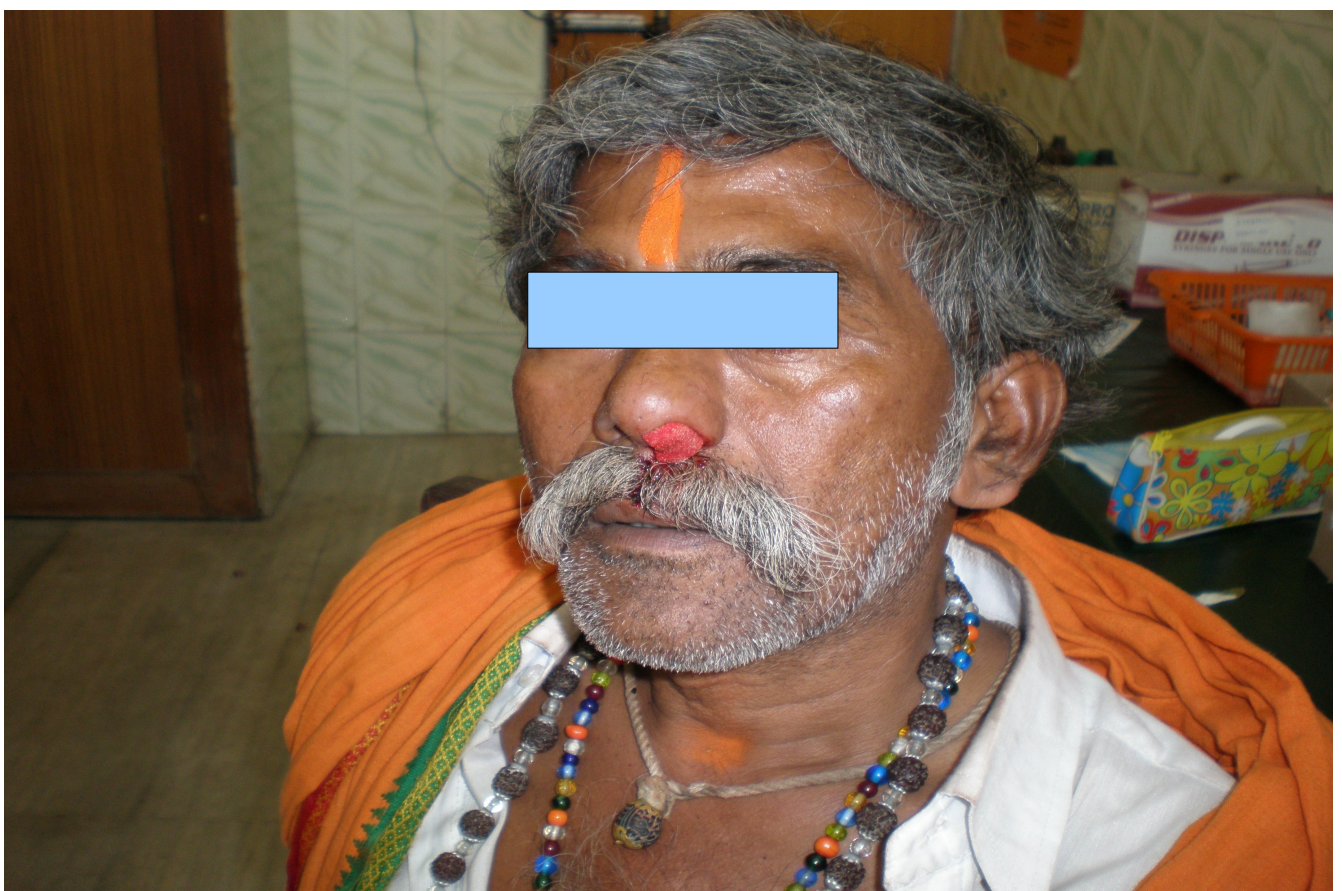

## **LITTLE'S AREA CONGESTION**



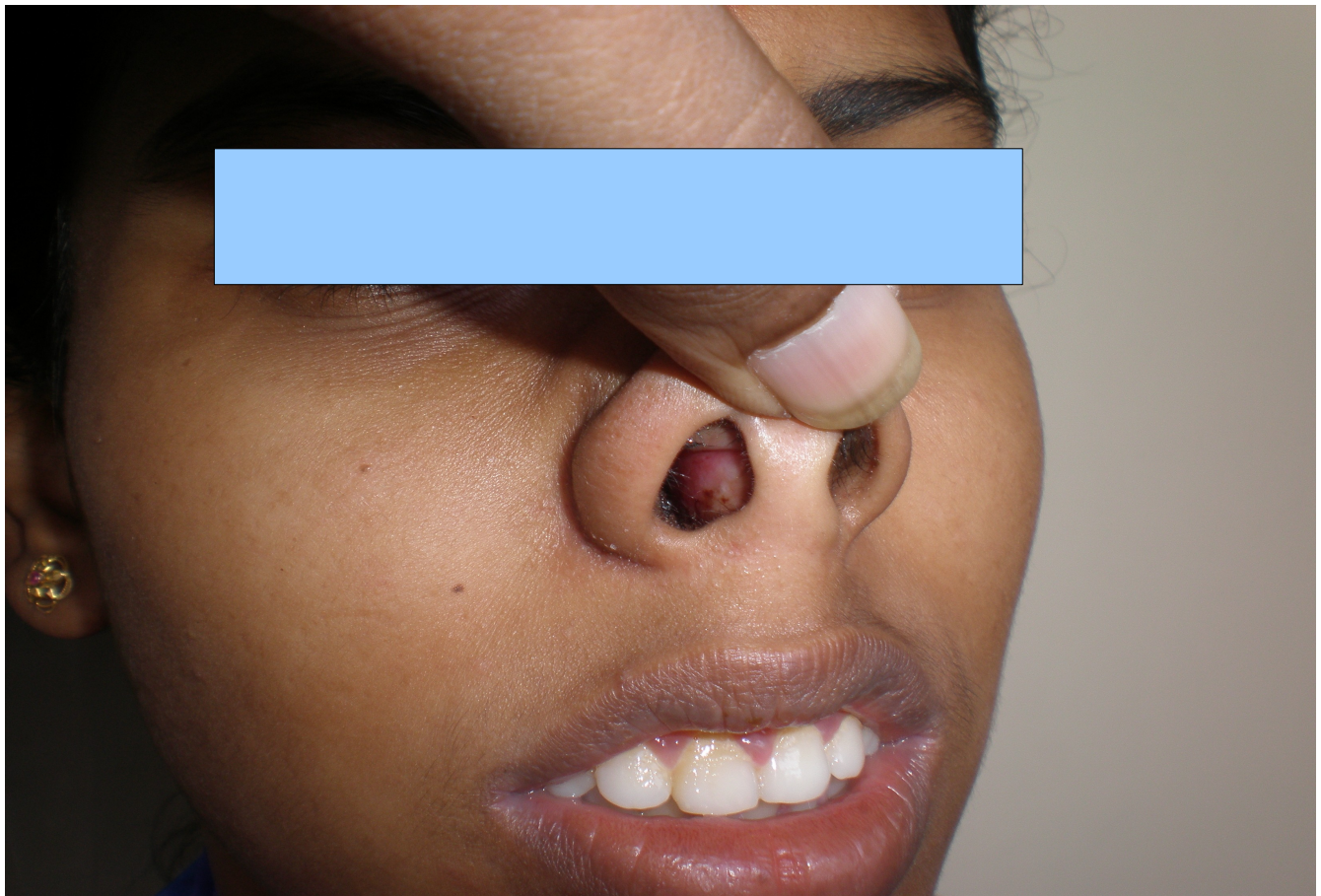

## **ANTERIOR NASAL CRUST**

## **ANTERIOR NASAL CRUST**

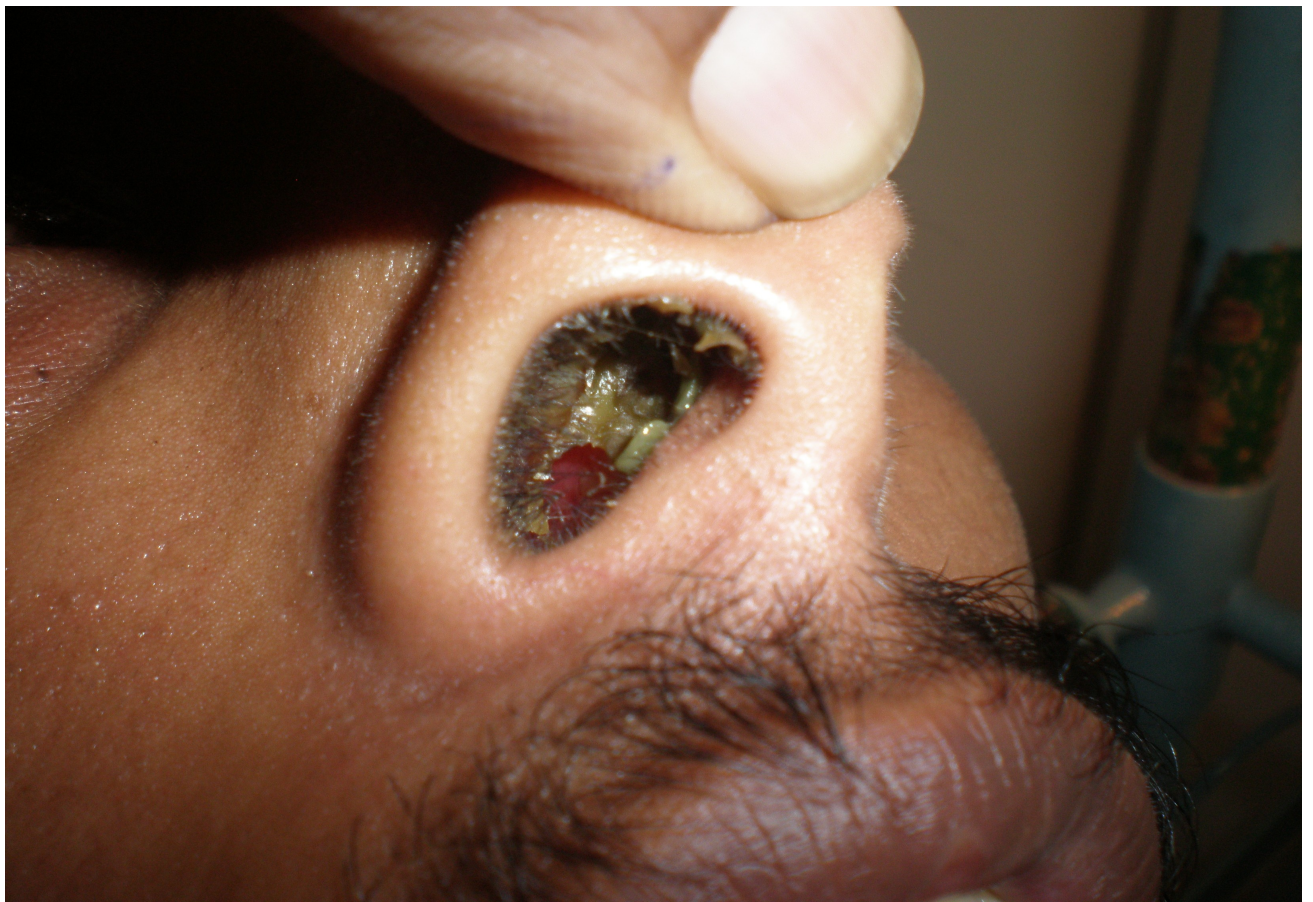

**SEPTAL PERFORATION**



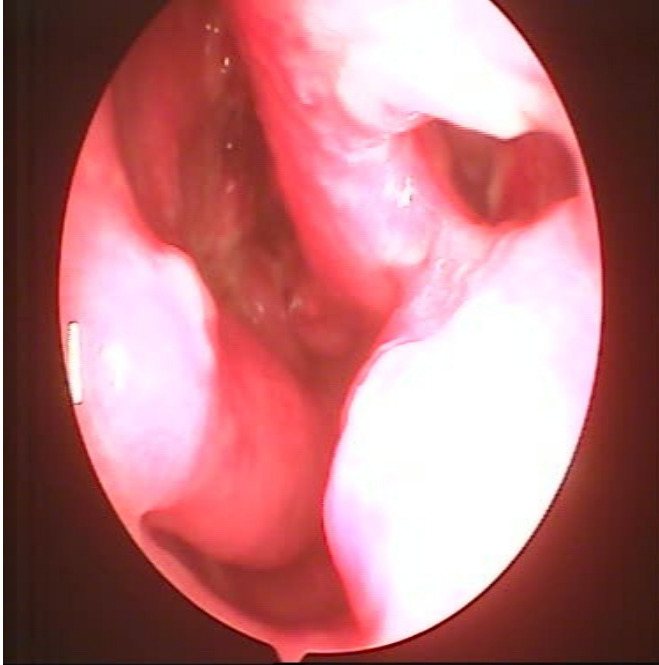

**DNS WITH SPUR**



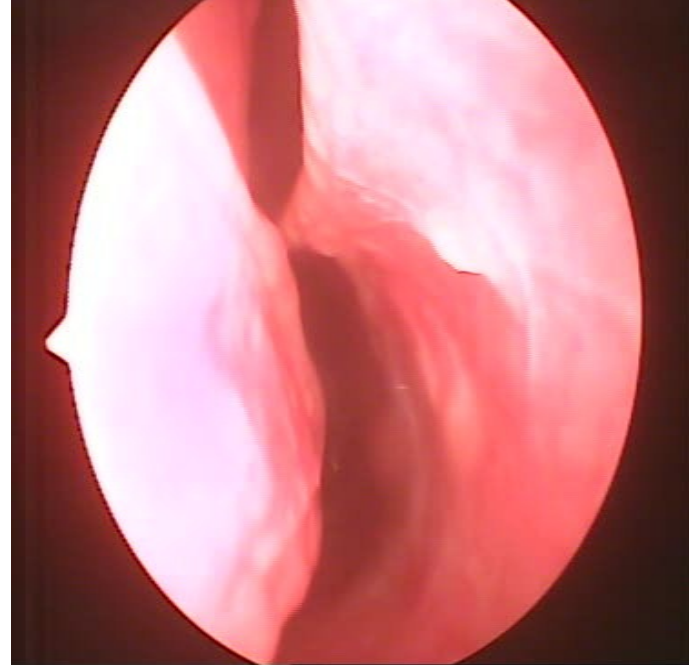

**SEPTAL HAEMANGIOMA**



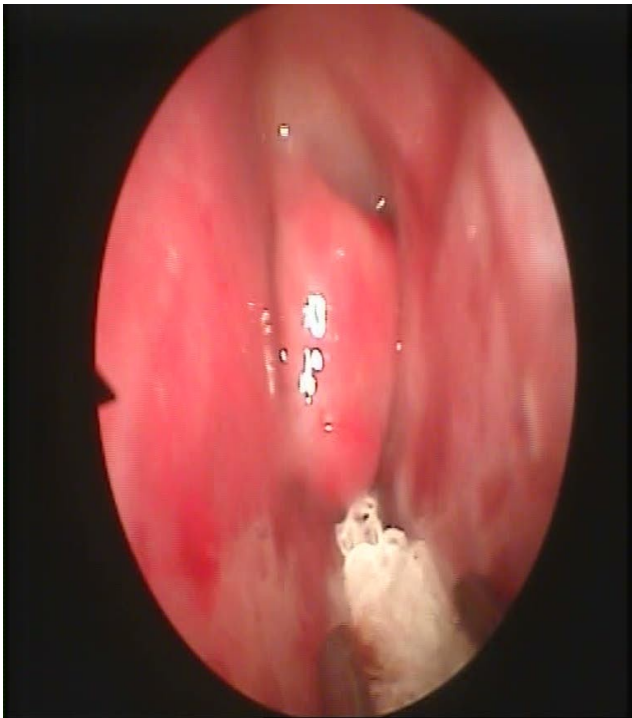

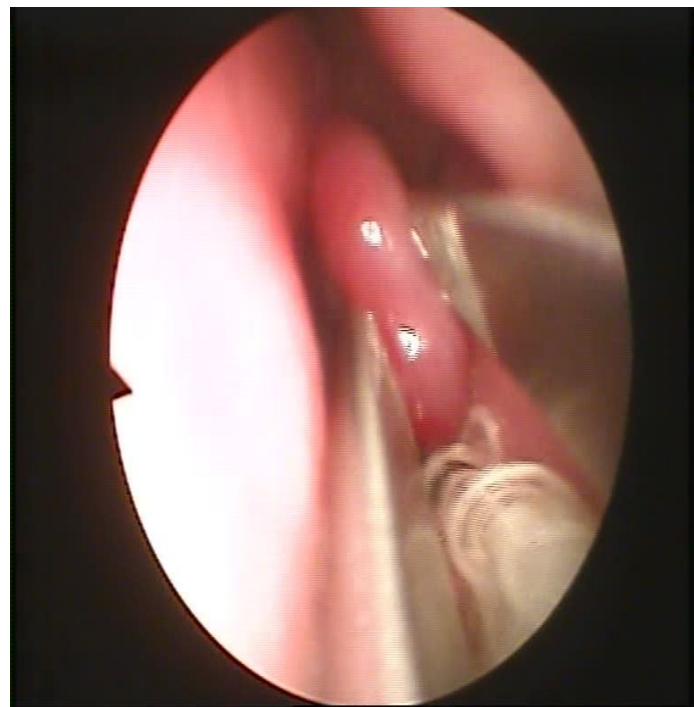

**RHINOSPORIDIOSIS**



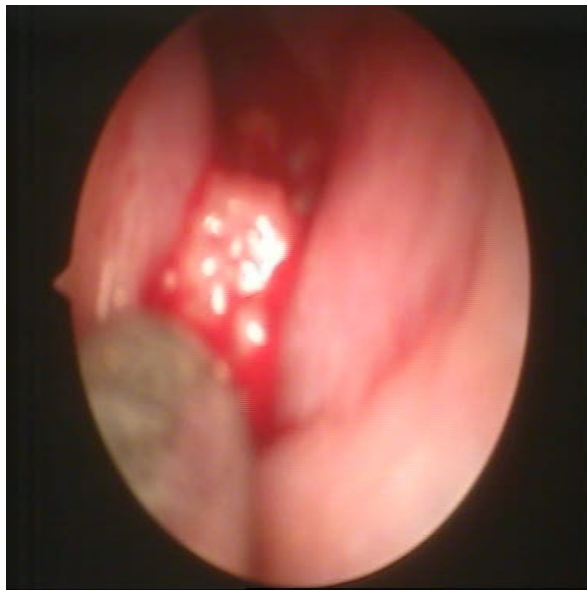

**INVERTED  
PAPILLOMA**



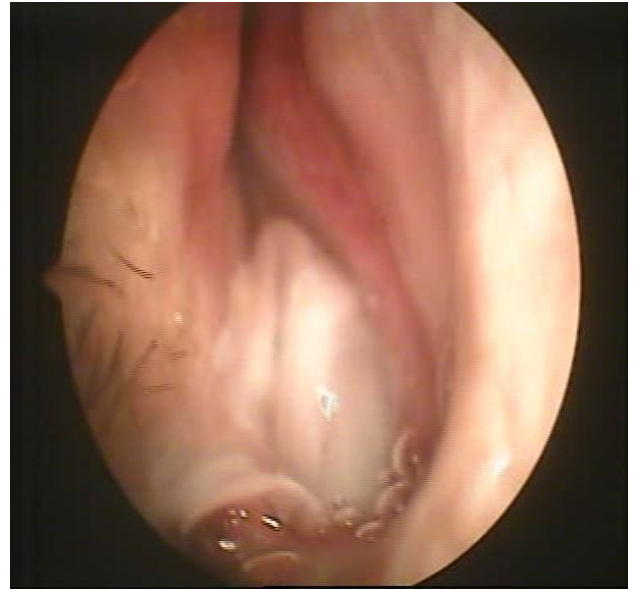

**DNS WITH SINUSITIS**



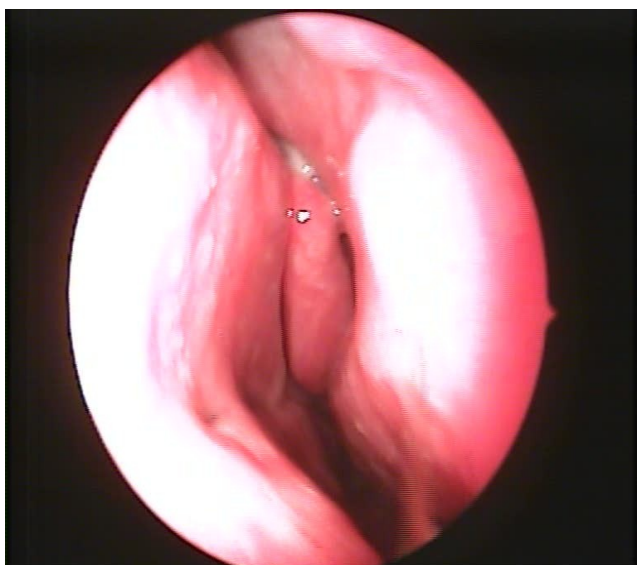

**DNS WITH  
SPUR**



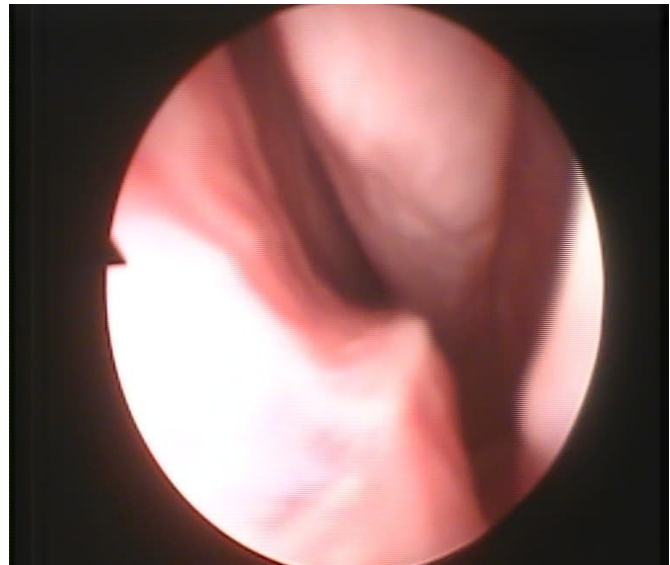

## JNA PATIENT WITH ANTEIOR NASAL PACKING



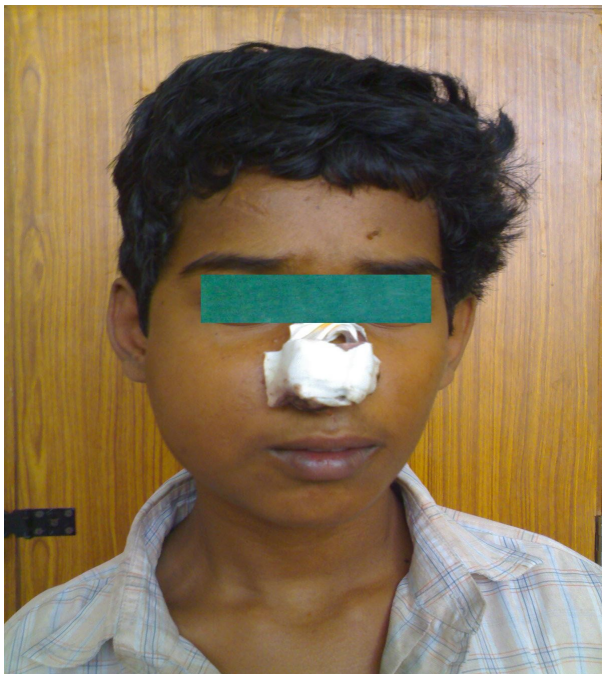

## AXIAL- CT SCAN



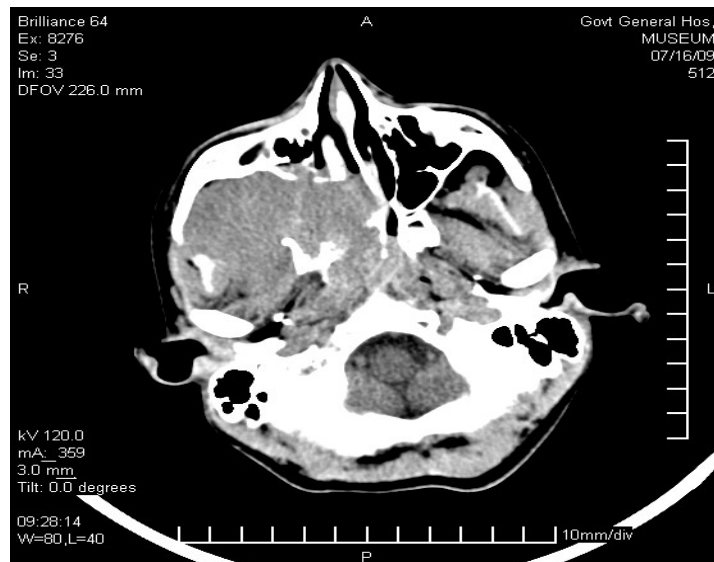

## AXIAL- CT SCAN



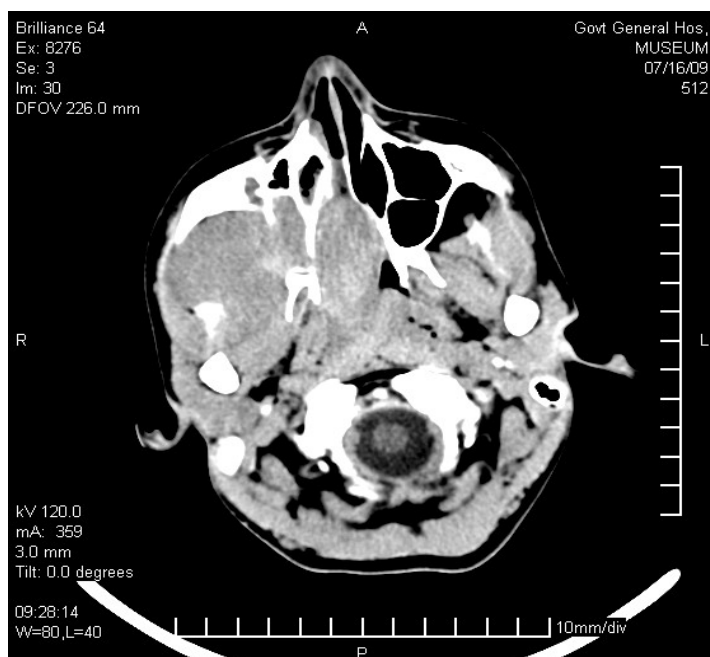

## CT ANGIOGRAM





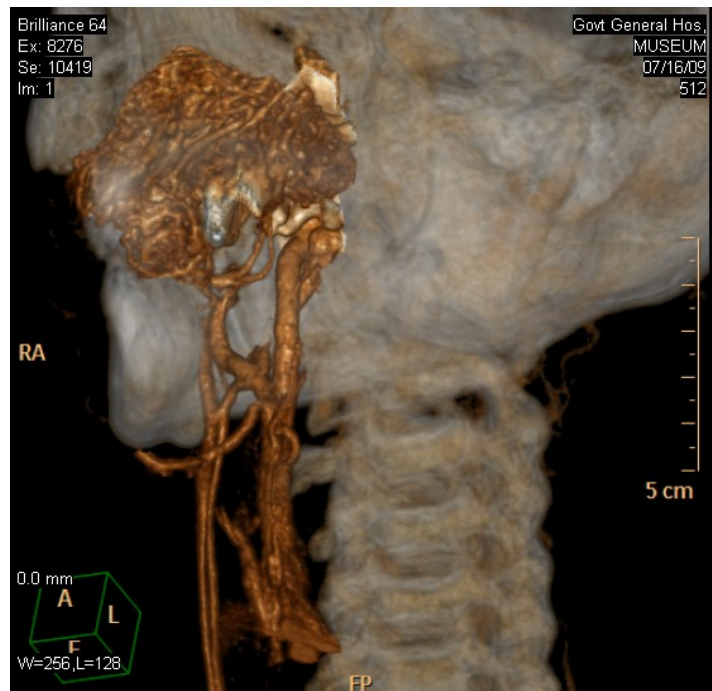

## **MULTIPLE FINDINGS IN SINGLE PATIENT**

**Table 8**

DNS with sinusitis	5
DNS with spur	3
JNA with DNS	5
Spur with Sinusitis	1
DNS with ITH	2

commonly noted finding is deviated nasal septum

Septal abnormalities are common. Between 1 and 80% of the population have a significant deviation. The perceived association between epistaxis and septal abnormalities could be coincidental.

## **BLEEDING DUE TO SYSTEMIC DISEASES**

**Table 9**

Cause	Nos
Hypertension	6
Coagulation Deficits	3

Although hypertension has long been considered as a cause of epistaxis no causal relationship has been proved<sup>14</sup>.

Hypertension can cause posterior bleeding and can cause severe bleeding in

older age group.

### **IATROGENIC CAUSES**

**Table 10**

Cause	Nos
Post Septal correction	1
Post Reduction Fracture Nasal bone	1

Settled with conservative management with anterior nasal packing

### **SYMPTOMATOLOGY**

**Table 11**

SYMPTOMS	NOs
Bleeding through nose	120
Nasal block	50
Head ache	39
Others	15

All the patients complained bleeding through nose of varying severity. Fifty patients had nasal block also with epistaxis. Thirty nine of the patients reported head ache with epistaxis.

Some patients had symptoms of allergy reporting sneezing and running nose.

One JNA patient had mild proptosis with swelling of cheek.

Two of the malignant growth maxilla patients also reported mild swelling of cheek.

## **NATURE OF BLEEDING**

**Table 12**

Anterior Bleeding	75
Posterior Bleeding	33
Ant + Post Bleeding	12

Most of the patients had anterior nasal bleeding (75). Thirty three patients had posterior bleeding and twelve patients had both anterior and posterior bleeding.

In anterior epistaxis bleeding was from septum in 57 patients and bleeding was from lateral nasal wall in 18 patients.

In posterior epistaxis 12 cases had bleeding from septum and 21 cases had bleeding form lateral nasal wall.

## **INVESTIGATION**

**Table 13**

Investigation	No's
Blood	120
DNE	120
X-Ray PNS	120
CT PNS	76
X-Ray NB	10

## SYMPTOMATOLOGY



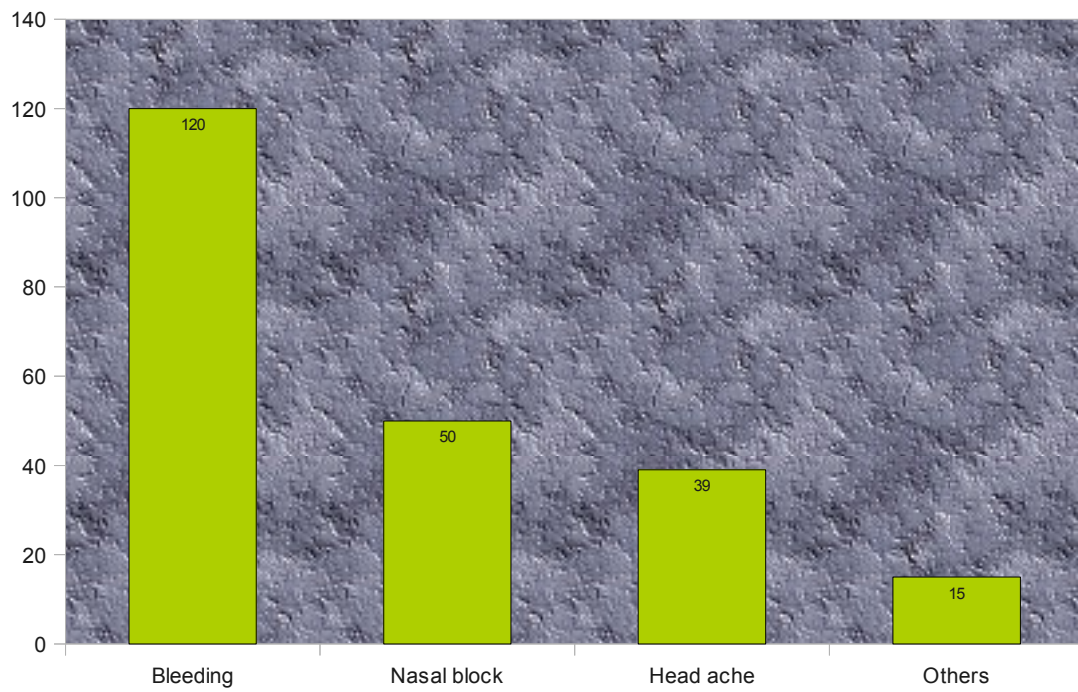

## NATURE OF BLEEDING



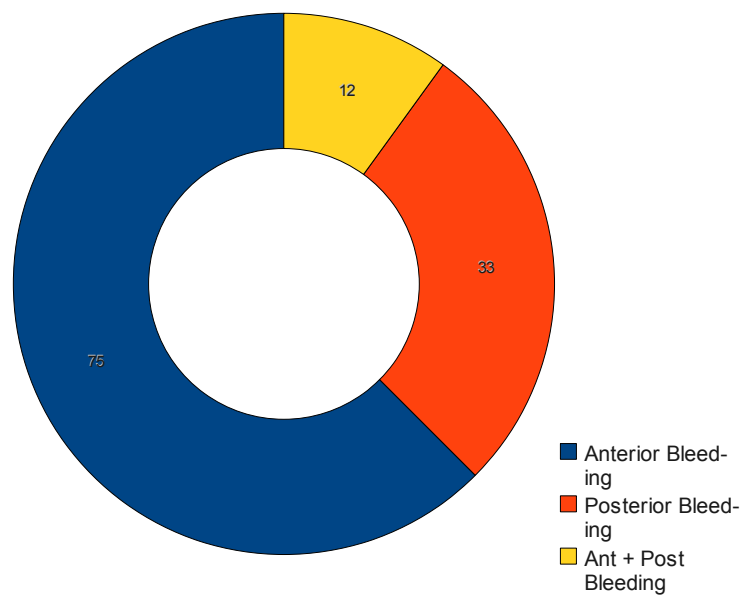

Basic blood investigation was done to all the patients (Complete blood count, bleeding time, clotting time, blood urea, sugar, serum creatinine, serum electrolytes, blood grouping and typing). Complete bleeding profile investigation was done according to history, clinical suspicion and clinical diagnosis and based on other investigations.

Diagnostic nasal endoscopy was done to all the patients to identify the source of bleeding after removal of nasal packing if done prior.

X-ray PNS-water's view was taken to all the patients as a basic investigation. For those patients who had history of trauma X-ray nasal bone was also taken.

CT PNS was done to 76 patients and CT angiogram was done to one JNA patient.

ECG and CXR-PA view was done accordingly. MRI was taken when necessary.

## **TREATMENT**

**Table 14**

Nasal Packing	No's
Anterior Packing	85
Ant + Post Packing	14
Observation	21

Most of the patients were treated conservatively Anterior nasal packing was done to 85 patients and anterior and postnasal packing was done to 14 patients. 21 patients without active bleed during admission were kept under observation. Endoscopic sphenopalatine artery ligation was done to one patient and endoscopic cauterization of bleeding point and endoscopic cauterization of granulation tissue was done to two patients.

## INVESTIGATIONS



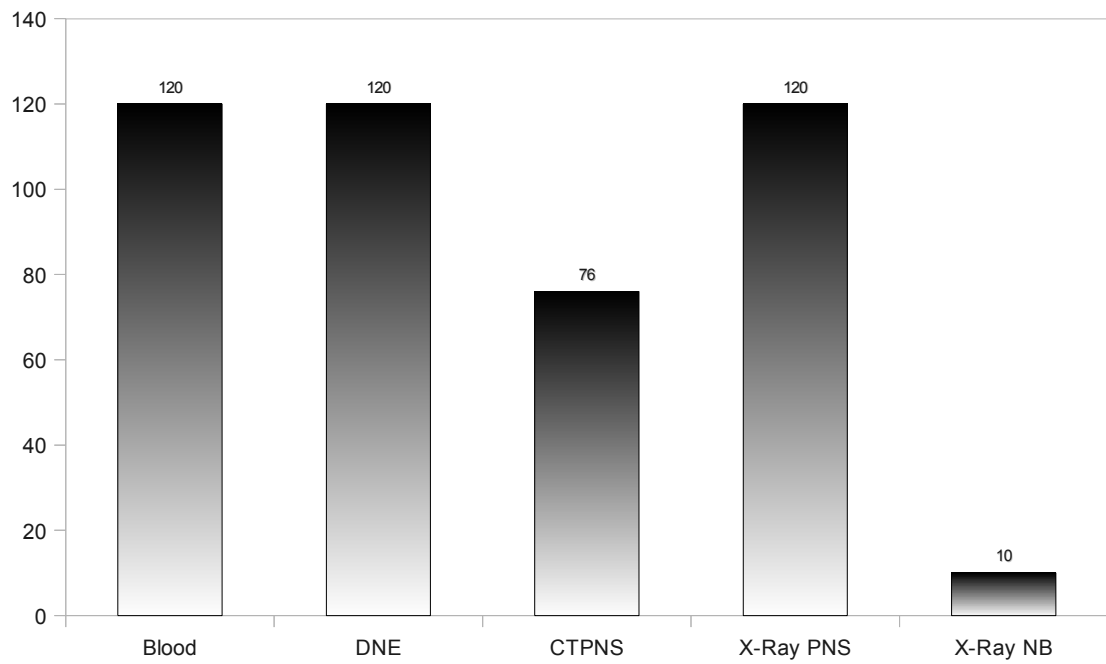

## TREATMENT



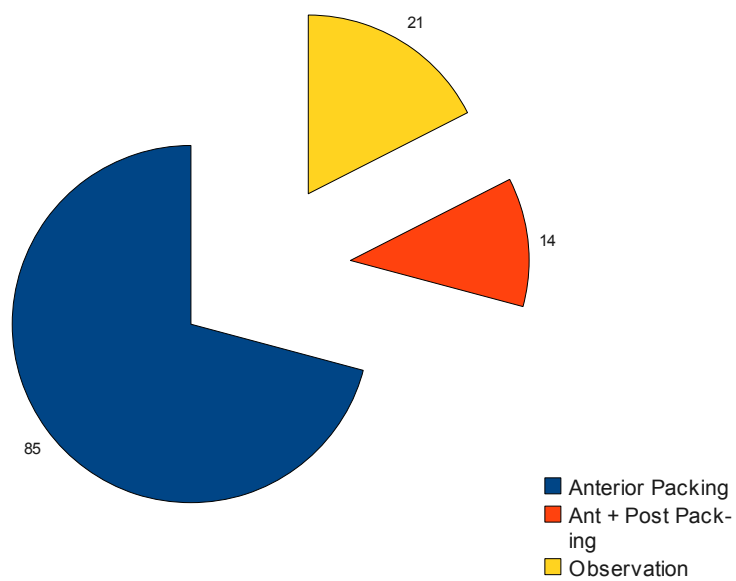

## **TREATMENT OF RELATED CAUSE**

**Table 15**

Cause	Treatment	Nos
Chronic sinusitis	FESS	2
DNS with Chronic sinusitis	FESS with SMR	5
DNS	SMR	3
DNS with concha	SMR with conchaplasty	3
JNA	Endoscopic excision	8
JNA	Excision-Transantral	1
Rhinosporidiosis	Endoscopic excision	3
Septal Haemangioma	Endoscopic excision	1
Papilloma	Endoscopic excision	1
Sinonasal polyposis	Endoscopic polypectomy	6
Rhinolith	Endoscopic excision	1
Malignancy-Maxilla	Total maxillectomy	2
Malignancy-Maxilla	Medial Maxillectomy/Endoscopic debulking	1+1
Malignancy-Maxilla	Radio therapy	2
Fracture nasal bone	Reduction	7



## **DISCUSSION**

Epistaxis- bleeding through the nose is one of the most common and most difficult emergencies to treat. About 60% of people experience the episode atleast once in life time with less than 10% of these requiring medical attention.

Most episodes are minor in nature but in some cases there could be massive bleeding. Epistaxis can be from anterior or posterior source and it can be from septum or lateral nasal wall. Both systemic and local factors play a role.

In the present study, 120 cases were studied from the out patient department and wards of the **upgraded institute of otorhinolaryngology of madras medical college and government general hospital Chennai.**

**Aetiology :-** In this study most cases were due to idiopathic cause (46.67%).

Our study correlates with

**Stell<sup>31</sup>**- Most cases are idiopathic, spontaneous bleeds without any proven precipitant or causal factor.

**Pollice PA and Yoder MG<sup>17</sup>**.- Epistaxis.

**Tan LKS and Calhoun KH<sup>33</sup>**- Epistaxis.

**Pond F and sizeland A<sup>34</sup>**- Epistaxis.

Often no cause for the bleeding is identified.

**Shaheen (1987)<sup>21</sup>** has stated that majority of cases of epistaxis are idiopathic and this study also proves this.

**Age group Distribution :-** In the present study more commonly affected age group are 21 to 30, 13 to 20.

Next commonly affected age group is 51 to 60 and then 41 to 50

**Shaheen** showed in his study of age distribution of epistaxis an increase in frequency between ages 15 – 25 years and 45 – 65 years and this present study more or less correlates with that.

JNA occurs exclusively in adolescent males and this study also proves this

**Sex Distribution :-** In the present study males are commonly affected than females and this study more or less correlates with studies of

**Juselius H. Epistaxis<sup>13</sup>**

**Juselies-:** has stated that males are little more commonly affected and has also noted higher incidence of epistaxis in older age groups which more or less correlates with this study in which males are commonly affected than females and age group 41 to 60 years is the next commonly affected group

after 13 to 30 years age group

**Padgham N Epistaxis<sup>12</sup> :-** Study show male preponderance.

**Pollice PA and Yoder MG<sup>17</sup> and Rubin Grandis J, et al<sup>32</sup>:-** Epistaxis appears to occur more often in males than in females.

**Tomkinson A and other<sup>26</sup>** Males are slightly more affected than females.

In the present study most cases were anterior nasal bleeds and were managed conservatively with anterior nasal packing<sup>24</sup>.

**Juselius H. Epistaxis<sup>13</sup>, Emanuel JM Epistaxis<sup>2</sup>, O Donnell M Robertson G, McGarry GW<sup>35</sup>:-** Most cases are easily manageable anterior nasal bleeds.

Surgical management were needed in 3 patients to control nasal bleeding.

**Kotecha B, Fowler S, Harkness P, Walmsley J, Brown P, Topham J<sup>36</sup>:-** Fewer than 10% of hospitalized patients require a general anaesthetic procedure to secure haemostasis.

Mild to moderate septal deviation were noted in most of the patients without any significant symptoms.

**Roblin DG, Eccles R<sup>37</sup>:-** Between 1 and 80% of the population have a significant deviation. Correlation between epistaxis and septal abnormalities can be coincidental

**Investigations :-** Basic blood investigation and diagnostic nasal endoscopy were done to all patients.

X-Ray nasal bone was taken for the patients with history of trauma to nose when nasal bone fracture was suspected clinically.

X-ray PNS was taken to all patients as a basic investigation to rule out any gross pathology.

CTPNS was taken to patients with clinical suspicion of malignancy, older age group patients, adolescent males with suspicion of JNA, patients of chronic sinusitis and to other required patients. MRI was taken when necessary.

ECG, chest X-ray, test for bleeding profile were taken to all relevant cases.

In older age groups radiological investigation is needed to rule out any malignancy.

Spontaneous, profuse bleeding in adolescent males requires nasal endoscopy, CT, MRI PNS to rule out JNA

**Treatment :-** Most cases were treated conservatively with anterior nasal packing(85 patients), some cases whom were without active bleeding during admission were observed(21 patients) and some cases were treated with anterior and posterior nasal packing(14 patients).

Endoscopic cauterization of suspected bleeding point was done to one patient and endoscopic cauterization of granulation tissue of septum was

done to one patient. Endoscopic sphenopalatine artery ligation was done to one patient.

Septal hemangioma and bleeding polyposis were treated endoscopically.

Other conditions like DNS, chronic sinusitis, rhinosporidiosis, nasal bone fracture, JNA, benign and malignant conditions were treated accordingly.

The endoscopy helps to identify bleeding points and to treat them effectively<sup>4,6</sup>.

Recurrent bleeding was seen in eleven patients whom were controlled with conservative measures. Both previous episode and present episode were treated with anterior nasal packing.

## **SUMMARY**

Epistaxis- bleeding through the nose is one of the most common and most difficult emergencies to treat. About 60% of people experience the episode atleast once in life time with less than 10% of these requiring medical attention.

Aims of this study is to find out the most common cause, early identification of the cause and thereby early management, prevalence in various age groups and sex and correlation of anatomical variations with respect to epistaxis.

In the present study, 120 cases were studied from the OPD and wards of the UIORL of MMC and GGH Chennai.

The commonest cause of epistaxis in both sexes was found to be idiopathic (46.67%). Other causes are trauma(8.33%), DNS with chronic sinusitis with spur (10.84%) and polyps (5%) malignancy (5%) . JNA is exclusively seen in adolescent males (5%). In older age group hypertension has to be considered and should be treated effectively.

Males (60%) were commonly affected than females (40%) in the present study.

Commonest age group involved was 21 to 30 years (27.5%), 13 to 20 years

(23.33%), 51 to 60 years (16.67%) and 41 to 50 years (15%).

Idiopathic as the commonest cause, males more commonly affected and age group involvement in the present study more or less correlates with other studies.

Most of the cases were anterior nasal bleed (62.5%) and were treated conservatively with anterior nasal packing.

Mild to moderate septal deviations was noted in most of the cases . These patients were not having any significant symptoms.

The incidence of recurrent epistaxis decreased significantly as most cases were diagnosed and treated immediately.

In older age groups radiological investigation was needed to rule out any malignancy.

Spontaneous, profuse bleeding in adolescent males requires nasal endoscopy, CT, MRI PNS to rule out JNA. Regular follow up was needed in post operative JNA cases rhinosporidiosis and in malignancy.

Moderate to severe epistaxis requires immediate packing and commonest problem in post packing nose is mucosal oedema and mucosal injury which may alter or mask the original pathology.

The endoscopy helps to identify bleeding points and to treat them effectively.

## **CONCLUSION**

- Idiopathic is the most common cause of epistaxis in this present study (46.67%).
- Other causes are trauma (8.33%), DNS with spurs and sinusitis (10.84%) and JNA in adolescent males.
- Males are commonly affected than females (60%).
- The most common age group affected is 13 to 30 years (50.83%) and 41 to 60 years (31.67%).
- Most cases are treated by conservative measures.

In older age groups radiological investigation is needed to rule out any malignancy.

- Spontaneous, profuse bleeding in adolescent males requires nasal endoscopy, CT, MRI PNS to rule out JNA.



## **BIBLIOGRAPHY**

1. J.C Watkinson. Epistaxis. Rhinology 6<sup>th</sup> edition 1997 p. 4/18/1-p. 4/18/8.
2. Jane M.Emanuel, Epistaxis, Otolaryngology and Head & Neck Surgery, third edition, 1998. Vol.2. p.852-865
3. John K.S Woo, surgery for epistaxis, Head and neck operative surgery, Ch.36, p.256-262
4. Bingham B and Dingle A.F., 1991. Endoscopic management of severe epistaxis – Journal of otolaryngology 20 : p. 442 – 443
5. Emmanuel babies, Sylvian Moreau, March Gaulliet de Rug, Pierre delams, Andre Valdazo. Arnaud Bequignon, Anatomic variations of arteries of nasal fossa, otolaryngology & Head and Neck surgery. Vol 128. No.2
6. Marcus MJ. Nasal endoscopic control of epistaxis. A preliminary evaluation otolaryngology and Head & Neck surgery. 102 : 273, 1990.
7. Morgagni JP. The seats and causes of diseases. Vol. 1. Alabama: Gryphon editions Ltd., 1983: 312 – 54 (first published in 1761)
8. Mackenzie D. Little's area or the locus Kiesselbachii. Journal of Laryngology. 1914; 1: 21 – 2
9. Burnham HH. An anatomical investigation of blood vessels of the

- lateral nasal wall and their relation to turbinates and sinuses. *Journal of Laryngology and Otology*. 1935; 8: 569 – 93.
10. Shaheen OH. Epistaxis in the middle aged and elderly. Thesis for the master of surgery in the university of London, 1967.
  11. Caliot PH, Plessis JL, Midy D, Poirier M, Ha JC. The intraorbital arrangement of the anterior and posterior ethmoidal foramina. *Surgical radiologic anatomy*. 1995;17:29- 33
  12. Padgham N. Epistaxis: anatomical and clinical correlates. *Journal of Laryngology and otology*. 1990; 104: 308 – 11.
  13. Juselius H. Epistaxis: a clinical study of 1724 patients. *Journal of Laryngology and otology*. 1974; 88: 317 – 27
  14. Lubianca-Neto JF, Bredemeier M, Carvahal EF, Arruda CA, Estrella E, Pletsch A et al. A study of the association between epistaxis and the severity of hypertension. *American Journal of Rhinology*. 1998; 12: 269 – 72.
  15. Stangerup SE, Dommerby H, Siim C, Kemp L, Stage J. New modification of hot-water irrigation in the treatment of posterior epistaxis. *Archives of Otolaryngology-Head and Neck surgery* 1999; 125: 686 – 90
  16. Lund VJ, Howard DJ. A treatment algorithm for the management of epistaxis in hereditary hemorrhagic telangiectasia. *American journal of*

- Rhinology. 1999; 13: 319 – 22.
17. Pollice PA and Yoder MG. Epistaxis: a retrospective review of hospitalized patients. Otolaryngol. Head Neck Surg. 1997; 117: 49-53
  18. Petruson B. Epistaxis. A clinical study with special reference to fibrinolysis. Acta Otolaryngol. Suppl. 1974; 317: 1 – 73
  19. Schaitkin B, Strauss M and Houck JR. Epistaxis: Medical versus surgical therapy: A comparison of efficacy, complications, and economic considerations. Laryngoscope 1987; 97: 1392 – 1396.
  20. PADGHAM N.P. and PARHAM D.M. (1993) Haemorrhagic nasal nodules. Clinical otolaryngology 18, 118-120.
  21. SHAHEEN O.H (1987) Epistaxis. Rhinology 5<sup>th</sup> edition London Butterworths pp 272 – 282
  22. Kirchner JA, Yanagisawa E, Crelin ES: Surgical anatomy of the ethmoidal arteries, Arch Otolaryngol 74: 40, 1961.
  23. Marks SC: Nasal and sinus surgery. Philadelphia, Saunders, 2000, p 451
  24. McGarry GW, Epistaxis MD thesis University of Glasgow 1996
  25. WOODRUFF G.H. (1949) Cardiovascular epistaxis and the nasopharyngeal plexus. Laryngoscope 59, 1238 – 1247
  26. Tomkinson A and others: Patterns of hospital attendance with epistaxis; Rhinology 35: 129, 1997

27. Voegels RL and others: Endoscopic ligation of the sphenopalatine artery for severe posterior epistaxis, *Otolaryngol Head neck surg* 124: 464, 2001.
28. Asian journal of ear, nose and throat vol 3, no 4, october to december 2005. management of epistaxis, Corry J Kucik and Timothy Clenney.
29. Bolger WE, Borgie RC, Melder P. the role of the crista ethmoidalis in endoscopic sphenopalatine artery ligation. *American journal of Rhinology*. 1999; 13: 81 – 6
30. Maran AGD, Lund VJ. (eds). Chapter 28. In: *Clinical rhinology*, New Yourk: Thieme Medical Publishers, 1990: 101 – 4
31. Stell PM. Epistaxis. *Clinical Otolaryngology*. 1977; 2: 263 – 73.
32. Rubin Grandis J, et al. *The Management of Epistaxis 3<sup>rd</sup> Edition*, American Academy of Otolaryngology -Head and Neck Surgery Foundation, Alexandria Va 1999
33. Tan LKS and Calhoun K H. Epistaxis. *Med. Clin. North Am.* 1999; 83:43-56
34. Pond F and Sizeland A. Epistaxis. Strategies for management. *Aus.Fam. Physician* 2000; 29:933-938
35. O'Donnell M, Robertson G, McGarry GW. A new bipolar diathermy probe for the outpatient management of adult acute epistaxis. *Clinical Otolaryngology*

36. Kotecha B, Fowler S, Harkness P, Walmsley J, Brown P, Topham J, Management of epistaxis: A national survey. *Annals of the Royal collage of Surgeons of England*. 1996; 78:444-6. Provides a snapshot of current practice.
37. Roblin DG, Eccles R. Review: What, if any, is the value of septal surgery? *Clinical Otolaryngology* 2002; 27:77.
38. Woolfood TJ, Jones NS, Endoscopic ligation of anterior ethmoidal artery in treatment of epistaxis. *Journal of Laryngology and Otology*. 2000; 114:858-60
39. Weiss NS. Relation of high blood pressure to headache, epistaxis and selected other symptoms. *The new England journal of Medicine*. 1972; 287:631-3
40. Hemodynamic disorders, thrombosis and shock. Richard N. Mitchell and Ramzi. S. Cotran in *pathologic basis of disease* 6<sup>th</sup> edition.
41. Review of medical physiology. William F. Ganong MD 23<sup>rd</sup> edition 2007
42. Pearson BW. Epistaxis : some observations on conservative management. *Journal of Laryngology and otology (supplement)* 1983; 8: 115-9. An excellent logical review of management.

## PROFORMA

UPGRADED INSTITUTE OF OTORHINOLARYNGOLOGY  
GOVERNMENT GENERAL HOSPITAL,  
MADRAS MEDICAL COLLEGE,  
CHENNAI – 3

Name                      Unit                      Age                      Sex

O.P. No, :

I.P. No    :

Occupation

Address

Date of admission

Date of endoscopy

Date of surgery

Date of discharge

### **Presenting Complaints**

Bleeding through the nose

Nasal block

Nasal discharg

Headache

Sneezing

Loss of smell

H/O hematemesis, melena, hemoptysis

H/O Ear, throat symptoms

H/O Loss of weight / Loss of appetite

## **Past History**

H/o Previous episodes

H/o Foreign body

H/o Drug intake (oral, topical)

H/o Bleeding disorder

H/o Blood transfusion

H/o Systemic disorders – IHD, hypertension, diabetes, asthma

H/o Previous surgery.

## **Personal History**

H/o Smoking,

H/o snuff use,

H/o Alcohol,

H/o Nose picking,

H/o Metallic poisoning.

## **Family History**

H/o Bleeding diathesis

## **Treatment History**

## **GENERAL EXAMINATION**

Pulse rate,

Blood pressure,

Anemia,

Jaundice,

Cyanosis,

Clubbing,

Petechiae,

Ecchymosis,

Generalized lymphadenopathy,

Cardiovascular system,

Respiratory system,

Abdominal examination,

Examination of cranial nerves



## **ENT EXAMINATION**

### **NOSE**

#### External examination

External contour,  
Bony tenderness,  
Bony crepitus,  
Columella retraction,  
Other findings.

#### **Anterior Rhinoscopy**

Vestibule,  
Little's area,  
Mucosa,  
Septum,  
Turbinates,  
Bleeding points / mass,  
Other findings

## **Posterior Rhinoscopy**

Choana,  
Posterior end of turbinates,  
Roof of nasopharynx,  
Eustachian tube orifice,  
Bleeding points,  
Adenoids / mass,  
Other findings.

Ear :

Throat :

Neck :

## **DIAGNOSTIC NASAL ENDOSCOPY**

Right

Left

Little's area

Turbinoseptal classification

Inferior meatus

Woodruff's area

Other findings

Inferior turbinate

Septum      DNS

Spur

Middle turbinate

Middle meatus

Uncinate

Bulla

Agger nasi

Other findings

Right

Left

High septal deviation

Superior turbinate

Spheno ethmoid recess

Apex of nasal fossa

Choana

Nasopharynx

Eustachian tube orifice

Roof of nasopharynx

Fossa of Rosenmuller

Other findings

## **OTHER INVESTIGATION**

Complete haemogram,

Packed cell volume,

Blood grouping & typing,

Bleeding profile,

Liver function tests,

Blood urea / sugar,

Chest X-ray,

ECG,

X-ray paranasal sinuses – Water's view,

CT PNS – coronal and axial cuts → 5mm → plain and contrast films,

Angiogram / Brain,

Digital subtraction angiogram,

MRI – PNS / Brain / Angiogram

## **EXPERT OPINION**

Haematologist opinion

Physician opinion

DIAGNOSIS:
------------

## **ABBREVIATIONS**

DNS – Deviated Nasal Septum.

JNA – Juvenile Nasopharyngeal Angiofibroma

Chr.Sinusitis – Chronic Sinusitis

ITH – Inferior Turbinate Hypertrophy

DNE – Diagnostic Nasal Endoscopy

ESPAL – Endoscopic Sphenopalatine Artery Ligation

PCV – Packed Cell Volume

EACA – Epsilon Amino Caproic Acid

BIPP – Bismuth Iodoform Paraffin Paste

Inv. Papilloma – Inverted Papilloma

FESS – Functional Endoscopic Sinus Surgery

SMR – Sub Mucosal Resection

Endo. Excision – Endoscopic Excision

ECA – External Carotid Artery

# NB – Fracture Nasal Bone

IHD – Ischaemic Heart Disease

# MASTER CHART

Sl. No	Name	Age	Sex	I.P No. / O.P. No.	Symptomatology				Investigations				Diagnosis	Treatment	
					Blee Ding	Nasal Block	Head Ache	Oth Ers	Blood	DNE	X-Ray PNS	C.T PNS		Primary	Related
1	John Lokesh	26	M	70983	+				√	√	√		Idiopathic	AN packing	
2	Ramesh	25	M	63630	+	+	+	+	√	√	√	√	DNS / Chr. Sinusitis	Observation	FESS / SMR
3	Isski	27	M	27961	+	+	+	+	√	√	√	√	DNS / Chr. Sinusitis	AN Packing	FESS / SMR
4	Ethiraj	22	M	44871	+				√	√	√		Iatrogenic (# N.B – Reduction)	AN packing	
5	Sanjay Kumar	28	M	64934	+				√	√	√	√	Idiopathic	AN packing	
6	Ramalingam	24	M	57548	+	+			√	√	√	√	JNA	AN + PN Packing	Endo. Excision
7	Veera	24	M	53684	+	+			√	√	√	√	Bleeding Polyposis Rt Nasal Cavity	AN Packing	Excision
8	Thangamani	30	M	55142	+				√	√	√		Idiopathic	Observation	
9	Gunasakaran	33	M	65122	+	+			√	√	√		Idiopathic	AN packing	
10	Nadarajan	55	M	14116	+		+		√	√	√	√	Idiopathic	AN packing	
11	Mani	57	M	60297	+		+		√	√	√	√	Hypertensive	AN + PN Packing	
12	Jayapragadeesh	19	M	71032	+	+	+		√	√	√		Iatrogenic (Post Septal Correction)	AN packing	
13	Charles	18	M	74261	+				√	√	√		Trauma # N.B	Observation	Reduction
14	Saravanan	32	M	82751	+	+	+		√	√	√		Trauma # N.B	AN packing	Reduction
15	Salman	35	M	3128	+	+			√	√	√		Trauma # N.B	Observation	Reduction
16	Vadivel	20	M	18197	+				√	√	√		RTA	AN packing	
17	Raj	38	M	56060	+				√	√	√		RTA	Observation	
18	Munusami	70	M	45065	+		+		√	√	√	√	Idiopathic	AN packing	
19	Sunder	45	M	64840	+				√	√	√		Septal Perforation	Observation	
20	Subramani	56	M	65588	+	+	+	+	√	√	√	√	CA. Maxilla – LT	AN packing	LT. Total Maxillectomy
21	Shakulhamidh	62	M	84464	+	+	+		√	√	√	√	CA. Maxilla – LT	Observation	Endo. Debulking
22	Vijayan	52	M	86105	+	+	+	+	√	√	√	√	CA. Maxilla – LT	Observation	LT. Total Maxillectomy
23	Rajendran	54	M	44487	+				√	√	√	√	Idiopathic	AN + PN Packing	
24	Perumal	50	M	53870	+	+			√	√	√	√	Idiopathic	AN packing	
25	Munusami	55	M	64333	+	+	+	+	√	√	√	√	Idiopathic	AN + PN Packing	
26	Muthu	47	M	49989	+				√	√	√	√	Idiopathic	AN packing	
27	AllahaPichai	50	M	35317	+				√	√	√	√	Hypertensive	AN packing	
28	Subramani	46	M	30762	+				√	√	√	√	Hypertensive	AN packing	
29	Pavalamalai	50	M	49982	+	+	+	+	√	√	√	√	Hypertensive	AN packing	
30	Muthu	47	M	49989	+				√	√	√	√	Idiopathic	AN packing	

Sl. No	Name	Age	Sex	LP No. / O.P. No.	Symptomatology				Investigations				Diagnosis	Treatment	
					Bleeding	Nasal Block	Head Ache	Oth Ers	Blood	DNE	X-Ray PNS	C.T PNS		Primary	Related
31	Purushothaman	25	M	71013	+	+			✓	✓	✓		Idiopathic	AN packing	
32	Shameer	28	M	74042	+				✓	✓	✓		Idiopathic	AN packing	
33	Subramani	65	M	76952	+				✓	✓	✓	✓	Idiopathic	AN packing	
34	Gogulraj	14	M	66092	+				✓	✓	✓	✓	Idiopathic	AN packing	
35	Velu	55	M	70329	+				✓	✓	✓	✓	Idiopathic	AN packing	
36	Johnpal	28	M	87424	+	+	+	+	✓	✓	✓		Idiopathic	AN packing	
37	Kannan	38	M	82712	+				✓	✓	✓		Idiopathic	Observation	
38	Sudhaheer	35	M	90767	+				✓	✓	✓		Idiopathic	AN packing	
39	Boopalan	42	M	90777	+				✓	✓	✓	✓	Idiopathic	AN packing	
40	Palani	25	M	96511	+				✓	✓	✓		Idiopathic	AN packing	
41	Deva	46	M	61592	+		+	+	✓	✓	✓	✓	Idiopathic	AN packing	
42	Mohan	48	M	7586	+				✓	✓	✓	✓	Polycythemia	AN packing	
43	Jeevan	30	M	75685	+				✓	✓	✓		Idiopathic	AN packing	
44	Subramani	17	M	1904	+				✓	✓	✓	✓	Idiopathic	AN packing	
45	Ganesh	48	M	84575	+				✓	✓	✓	✓	Haematological	AN + PN Packing	
46	Masthan	30	M	5178	+				✓	✓	✓		Idiopathic	Observation	
47	Radhakrishnan	58	M	7230	+				✓	✓	✓	✓	Idiopathic	AN packing	
48	Vengadesan	38	M	5403	+				✓	✓	✓		Idiopathic	AN packing	
49	Richard	32	M	9213	+	+			✓	✓	✓		Idiopathic	AN packing	
50	Munusami	62	M	4057	+				✓	✓	✓	✓	Idiopathic	AN packing	
51	Raja	48	M	15493	+				✓	✓	✓	✓	Clotting factor Dysfunction	DNS / Chr. Sinusitis	DNS / Chr. Sinusitis
52	Senkuttuvan	37	M	10303	+				✓	✓	✓		Idiopathic	Observation	
53	Jegan	19	M	22364	+				✓	✓	✓	✓	Idiopathic	AN packing	
54	Mohamed Shameer	22	M	14470	+				✓	✓	✓		Trauma	AN packing	
55	Ashraf	25	M	1951	+	+			✓	✓	✓	✓	DNS / Spur	AN packing	SMR
56	Subramani	30	M	86006	+	+	+		✓	✓	✓	✓	DNS Rt ITH	Observation	SMR /Inf. Turbinectomy
57	Sivasubramaniam	53	M	60014	+	+			✓	✓	✓	✓	Rhinosporidiosis /Rt	AN packing	Endo. Excision
58	Rajagopal	16	M	72656	+	+			✓	✓	✓	✓	REC. Rhinosporidiosis Lt	AN packing	Endo. Excision
59	Kumar	32	M	74302	+	+	+		✓	✓	✓	✓	REC. Rhinosporidiosis Lt	Observation	Endo. Excision
60	Raghman	55	M	52232	+	+			✓	✓	✓	✓	Adenoca Rt Maxilla	Observation	Rt Medial Maxillectomy



Sl. No	Name	Age	Sex	I.P No. / O.P. No.	Symptomatology				Investigations				Diagnosis	Treatment	
					Blee Ding	Nasal Block	Head Ache	Oth Ers	Blood	DNE	X-Ray PNS	C.T PNS		Primary	Related
61	Tirupathi	55	M	46263	+		+	+	√	√	√	√	REC. Lt Maxillary Growth	AN + PN Packing	
62	Balasundaram	18	M	53301	+	+	+		√	√	√	√	REC. JNA	AN + PN Packing	Endo. Excision
63	Kaliyan	20	M	65561	+	+			√	√	√	√	REC. JNA	AN packing	Endo. Excision
64	Rajkumar	20	M	79342	+	+	+	+	√	√	√	√	REC. JNA	AN + PN Packing	Endo. Excision
65	Deelipan	18	M	84409	+	+	+		√	√	√	√	JNA	AN + PN Packing	Endo. Excision
66	Amarnath	16	M	4381	+	+			√	√	√	√	JNA	AN + PN Packing	Endo. Excision
67	Nadarajan	20	M	14945	+	+	+		√	√	√	√	REC. JNA	AN + PN Packing	Endo. Excision
68	Vijay	19	M	29183	+	+			√	√	√	√	JNA	AN + PN Packing	Endo. Excision
69	Ilango	17	M	51188	+	+	+	+	√	√	√	√	JNA	AN packing	Transantral / ECA Contorl
70	Murugan	50	M	68081	+				√	√	√		Granulation Tissue Lt Septum	AN packing	Cauterization
71	Panneer selvam	16	M	50310	+				√	√	√		Septal Haemangioma - Rt	AN packing	Excision
72	Murugan	14	M	16633	+	+	+		√	√	√	√	Rhinolith	AN packing	Endo. Excision
73	Ashadevi	15	F	48745	+				√	√	√		Idiopathic	AN packing	
74	Meenachi	51	F	75636	+				√	√	√	√	Idiopathic	AN packing	
75	Kamachi	20	F	16413	+				√	√	√		Idiopathic	AN packing	
76	Pattu roja	34	F	23496	+			+	√	√	√	√	Idiopathic	AN packing	
77	Vijaya lakshmi	31	F	91779	+				√	√	√		Idiopathic	Observation	
78	Basheera	20	F	14634	+	+			√	√	√		Idiopathic	AN packing	
79	Alzhammal	55	F	31772	+		+		√	√	√	√	Hypertensive	AN packing	
80	Geetha	16	F	39655	+				√	√	√		Idiopathic	AN packing	
81	Latha	42	F	45151	+				√	√	√	√	Idiopathic	AN packing	
82	Nagarathinam	52	F	57234	+				√	√	√	√	Idiopathic	AN packing	
83	Vanaroja	20	F	47103	+				√	√	√		Idiopathic	AN packing + Cauterization	
84	Bakkiyam	60	F	39937	+				√	√	√	√	Hypertensive	AN packing	
85	Sudha	35	F	25301	+	+			√	√	√		Trauma # N.B	Observation	Reduction
86	Nathiya	19	F	18719	+				√	√	√		Idiopathic	AN packing	
87	Ravathi	25	F	13351	+				√	√	√		Idiopathic	AN packing	
88	Ulakammal	60	F	63714	+		+		√	√	√	√	Idiopathic	AN packing	
89	Vino	20	F	67225	+				√	√	√	√	Idiopathic	AN packing	
90	Mohamad beham	55	F	70112	+	+			√	√	√	√	Papilloma Lt	AN packing	Excision

SI. No	Name	Age	Sex	I.P No. / O.P. No.	Symptomatology				Investigations				Diagnosis	Treatment	
					Blee Ding	Nasal Block	Head Ache	Oth Ers	Blood	DNE	X-Ray PNS	C.T PNS		Primary	Related
91	Eswari	25	F	68191	+				√	√	√		Trauma # N.B	Observation	Reduction
92	Priya	21	F	77301	+				√	√	√		Trauma # N.B	AN packing	Reduction
93	Barathi	25	F	67667	+	+	+	+	√	√	√	√	DNS / Concha Bullosa	AN packing	SMR / Conchoplasty
94	Lalitha	34	F	40971	+	+	+		√	√	√	√	DNS / Bil.I.TH	Observation	SMR / Turbinectomy
95	Nagalakshmi	33	F	45154	+	+			√	√	√		DNS / Spur	AN packing	SMR
96	Vasanth	60	F	72230	+				√	√	√	√	Idiopathic	AN packing	
97	Samakhani	49	F	80121	+	+			√	√	√	√	REC. Inverted Papilloma	AN packing	
98	Kanchana	24	F	61029	+	+	+		√	√	√	√	DNS / Bil.Concha / Chr. Sinusitis	AN packing	FESS / Conchoplasty / SMR
99	Priya	18	F	57968	+	+			√	√	√		DNS / Spur	AN packing	SMR
100	Radha	30	F	50066	+	+	+		√	√	√	√	DNS / Chr. Sinusitis	AN packing	FESS / SMR
101	Kavitha	20	F	40903	+	+	+	+	√	√	√	√	Chr. Sinusitis	Observation	FESS
102	Suganthi	24	F	18253	+	+	+	+	√	√	√	√	Chr. Sinusitis	AN packing	FESS
103	Pushpavalli	38	F	55830	+	+	+		√	√	√	√	DNS / Chr. Sinusitis	AN packing	FESS / Septoplasty / Turbinoplasty
104	Bhuvaneswari	28	F	73556	+	+	+		√	√	√	√	Sinonasal Polyposis	AN packing	Endo. Polypectomy
105	Seethammal	54	F	74458	+	+	+		√	√	√	√	AntraChoanal Polyp Lt	Observation	Endo. Polypectomy
106	Vennila	45	F	72706	+	+	+		√	√	√	√	Bil.Ethmoidal Polyposis	AN packing	Endo. Polypectomy
107	Priya	18	F	50113	+				√	√	√		Idiopathic	AN packing	
108	Nirmala	26	F	53612	+				√	√	√		Idiopathic	AN packing	
109	Anjalai	25	F	55318	+				√	√	√		Idiopathic	AN packing	
110	Mari	48	F	46068	+	+	+		√	√	√	√	Bleeding Polyposis	AN packing	Endo. Polypectomy
111	Chithra	24	F	32733	+				√	√	√	√	Idiopathic	AN packing	
112	Lakshmi	25	F	32746	+				√	√	√	√	Idiopathic	AN packing	
113	Parimala	31	F	75226	+				√	√	√	√	Idiopathic	AN + PN packing + Endo. Cauterization - SPA	
114	Muniyammal	60	F	57044	+				√	√	√	√	Idiopathic	AN packing	
115	Meera	20	F	84278	+				√	√	√		Idiopathic	AN packing	
116	Gandimathi	50	F	13356	+				√	√	√	√	Idiopathic	AN packing	
117	Umadevi	22	F	1548	+				√	√	√		Idiopathic	AN packing	
118	Janath	27	F	56286	+				√	√	√		Trauma # N.B	AN packing	Reduction
119	Rajakumari	45	F	53045	+		+		√	√	√	√	CA. Maxilla	Observation	Radiotherapy
120	Mallika	50	F	58116	+	+	+		√	√	√	√	Lt. Nasal mass	AN packing	Endo. Excision