

OUTCOME OF GLAUCOMA SURGERY IN PATIENTS ON PROSTAGLANDIN ANALOGUES

**Dissertation submitted to The Tamil Nadu Dr. M.G.R. Medical
University in partial fulfilment of the requirements for the degree of
MS Ophthalmology**

**BRANCH - III
OPHTHALMOLOGY**



**THE TAMIL NADU
DR. M.G.R. MEDICAL UNIVERSITY
CHENNAI –600032**

MAY 2018

CERTIFICATE

This is to certify that this dissertation entitled “**Outcome of glaucoma surgery in patients on prostaglandin analogues**” submitted to the Tamil Nadu Dr MGR Medical University, is a bonafide work done by **Dr Aswin P.R, M.B.B.S**, under our guidance and supervision in the Glaucoma department of Aravind Eye Hospital and Post-Graduate Institute of Ophthalmology, Madurai during his residency programme from May 2016 – June 2017.

Dr S.R Krishnadas

Guide

Chief Consultant, Glaucoma Services,
Aravind Eye Hospital, Madurai - 20

Dr. N. Venkatesh Prajna

Professor & Head of Department
Aravind Eye Hospital,
Madurai - 20

Dr R. Rathinam

Principal

Aravind Eye Hospital, Madurai - 20

DECLARATION

I, **Dr. Aswin. P.R** solemnly declare the dissertation titled **“Outcome of glaucoma surgery in patients on prostaglandin analogues”** has been prepared by me. I also declare that this bonafide work or a part of this work was not submitted by me or any other for any award, degree, diploma to any other university board either in India or abroad. This dissertation is submitted to the **Tamil Nadu Dr. M. G. R. Medical University**, Chennai in partial fulfilment of the rules and regulation for the award of **M. S. Ophthalmology (BRANCH III)** to be held in May 2018.

Place: Madurai

Date:

Dr Aswin. P. R

Aravind Eye Hospital & Post Graduate Institute of Ophthalmology
Madurai

ACKNOWLEDGEMENT

At the outset, I take this opportunity to gratefully remember our founder and visionary Late ***Dr. G. Venkataswamy*** and pay my respectful homage.

I wish to express my heartfelt and sincere gratitude to my esteemed teacher and guide ***Dr. S.R Krishnadas***, Director HR/ Professor and Chief Consultant, Glaucoma services, Aravind Eye Care System for having guided me in the successful completion of this dissertation.

I am highly grateful to my co-guide, ***Dr.Neethu Mohan***, Medical consultant who has provided valuable guidance at each step of this work. Her wisdom and personal efforts has enriched this work, and I thank her whole-heartedly for it.

I am very grateful to ***Dr.George V.P*** Professor and Head of *Glaucoma services* for his suggestions and constant encouragement and providing the excellent pictures for this dissertation.

I am very grateful to ***Dr.P.Namperumalsamy***, Emeritus and Director Research of Aravind Eye Care system, ***Dr. G.Natchiar***, Director Emeritus ***Dr.M.Srinivasan*** Director Emeritus, ***Dr.R.D.Ravindran***, Director Aravind Eye Care System and ***Dr.N.Venkatesh Prajna***, Director Academics who have allowed me to avail the facilities of the hospital for this study.

I also thank ***Dr.R.Kim***, Chief Medical Officer, Aravind Eye Hospital, Madurai, for his support.

I would like to thank ***Dr.Shanti Radhakrishnan*** Professor and HOD, Department of Pathology, Aravind Eye Hospital, Madurai for the analysis of all the conjunctival biopsies done in this study.

I am grateful to the paramedical staff of Glaucoma services, who helped during counselling of patients, collection of samples and monitoring follow-up visits and my sincerest thanks to all the patients who were part of the study.

I would also like to thank biostatistician ***Mrs.Iswaraya*** who has helped with the task of compiling the statistics and enable in preparation of results.

My very sincere thanks to ***Mrs. Kumaragurupari***, Senior Librarian, and all other staff of the library for the immediate responses in providing all the articles and academic support required in the completion of this thesis.

Last but not the least I would like to thank my parents for being a constant support.

Finally, I thank God for helping me to carry out this work.

CONTENTS

Sl.No	Title	Page No.
1.	Introduction	1
2.	Theory	3
3.	Review of literature	41
5.	Materials and Methods	52
6.	Results	65
7.	Discussion	85
8.	Conclusion	91

Annexures

- Bibliography
- Abbreviation
- Consent Form
- Proforma
- Ethics Committee Approval
- Plagiarism Report
- Master Chart

PART - I

INTRODUCTION

Glaucoma is the second leading cause of irreversible blindness worldwide with an estimated 60.5 million affected by the disease in 2010 and 12 million people estimated to be blind due to it.(1) India is home to 12 million with Glaucoma and 1.5 million blind due to it as per the major prevalence studies in India in the recent past.(2–7)

Glaucoma by definition is “a group of disorders of multifactorial aetiology united by a clinically characteristic optic neuropathy with potentially progressive clinically visible changes at the optic nerve head, comprising focal or generalized thinning of the neuroretinal rim with excavation and enlargement of the optic cup, representing neurodegeneration of retinal ganglion cell axons and deformation of the lamina cribrosa, with corresponding diffuse and localized nerve fibre bundle pattern visual field loss..”(8) When the treatment is considered, IOP reduction is the only current evidence-based treatment strategy in all types of glaucoma and reduction in IOP is proven to reduce the progression of the disease (9–14).

According to the AAO practice guidelines, the treatment goals in glaucoma include achieving a stable optic nerve or retinal nerve fibre layer status, controlled IOP and stable visual fields while maintaining quality of life.(15) Most clinicians begin treatment with medical therapy

before considering laser or surgical therapy. This have been attributed to multiple clinical trials on medical therapy first showing comparable results to primary incisional surgery.(16,17) Ocular hypotensive therapy, due to the possibility of producing systemic side effects, other therapeutic options are currently preferred, with prostaglandin analogues being one of the most widely used (18) However, though multiple studies have shown the negative effects of long-term topical therapy on the ocular surface which affects the outcomes of subsequent filtration surgery, there is no conclusive evidence on whether prostaglandin analogues cause increased failure rates compared to other drugs. (19–23) It was to address these lacunae in medical literature the following study was conducted.

THEORY

FUNCTIONAL ANATOMY

The ciliary body, the trabecular meshwork and the uveoscleral pathway are the main structures involved in aqueous humour physiology.

The ciliary body is triangular in cross-section with its apex directed posteriorly towards the ora serrata and the base giving rise to the iris. Thus it bridges the anterior and posterior segments. The 2 principal functions of the ciliary body are: 1. Aqueous humor formation and 2. Accommodation.

It is attached at its base to the scleral spur. It is 6-7 mm wide and has 2 parts: 1. Pars plana (extends posteriorly from ora serrata to the ciliary processes) and 2. Pars plicata (richly vascularised anterior part) consisting of radial folds called ciliary processes which are the sites of aqueous humor formation. The ciliary processes have 2 layers of epithelium: inner non-pigmented layer and outer pigmented layer which lie with its apical surfaces apposed to each other by a complex system of junctions and cellular interdigitations.(24,25) The blood aqueous barrier is maintained by the presence of tight junctions (zonulae occludentes) along the lateral intercellular spaces. The non-pigmented epithelium has multiple basal infoldings, large nuclei, mitochondria, extensive

endoplasmic reticulum and Golgi complexes as they play a crucial role in aqueous production.

The role of ciliary body in accommodation is brought about by the ciliary muscle which consists of 3 layers of fibres which function as a unit: 1. The outer longitudinal fibres, 2. the middle radial fibres and 3. The innermost circular fibres. The ciliary body is supplied by both sympathetic, parasympathetic and sensory nervous systems. The sympathetic fibres originate from the superior cervical ganglion and carotid plexus while the parasympathetic fibres come from the Edinger-Westphal nucleus and pterygopalatine ganglion. The sensory fibres which arise from the trigeminal ganglion come via the ophthalmic nerve.(26)

The trabecular meshwork has been described as a circular sponge work of tissue that is triangular in cross-section, lined by trabeculocytes and forms the major part of the conventional outflow system. It can be divided into 3 components: 1. Uveal, 2. Corneoscleral, and 3. Juxtacanalicular meshwork. (27)

The uveal meshwork extends from the iris root and ciliary body to the peripheral cornea and forms the lateral border of the anterior chamber. It is composed of cord-like trabeculae with irregular apertures measuring between 25 to 75µm.

The corneoscleral meshwork extends from the scleral spur to the anterior wall of the scleral sulcus forming the major part of the trabecular meshwork. It consists of a series of thin, flat, perforated connective tissue sheets arranged in a laminar pattern which become progressively smaller nearing the Schlemm's canal.

The juxtacanalicular meshwork forms the outermost part and is composed of a layer of connective tissue lined on either side by endothelium. The outer endothelial lining forms the inner wall of the Schlemm's canal. This region contributes to maximum of the outflow resistance not only due its narrowness and tortuosity but also the resistance offered by extracellular proteoglycans and glycoproteins. (28)

Schlemm's canal is a circular tube lined by endothelial cells and surrounded by connective tissue. From the Schlemm's canal arise around 20-30 collector channels which drain into the deep and mid-scleral venous plexus.

Physiology of Aqueous Humour Production and Outflow

The aqueous humor provides a clear medium between the cornea and the lens, provides nutrition and removes metabolic wastes to both these structures. It also plays a role in neurotransmitter transport, homeostasis, drug transport and inflammatory reactions. The inflow and

outflow of aqueous humor regulates the intraocular pressure. The rate of inflow is approximately $2.4 \pm 0.6 \mu\text{L}/\text{min}$ in the adult eye.(13)The aqueous humour is produced by the non-pigmented epithelium of the ciliary body by 3 important processes– Ultrafiltration, Active transport and Diffusion.

The process by which fluid and its solutes cross a semipermeable membrane under a pressure gradient is called ultrafiltration. Diffusion is movement of the substance across a membrane along its concentration gradient. The pressure gradient here is between the capillary pressure and the interstitial fluid pressure (IOP) which promotes fluid movement. Diffusion and ultrafiltration are responsible for the accumulation of plasma ultrafiltrate in the stroma, behind tight junctions of the non-pigmented epithelium, from which the posterior chamber aqueous humor is derived

The high concentration of colloids in the tissue space of the ciliary process however retards fluid movement from the stroma into the posterior chamber. Ultrafiltration and diffusion thus can move fluid out of the capillaries into the stroma but by itself is not enough to produce the entire amount of fluid in the posterior chamber due to the resistance provided by the large colloidal oncotic pressure differential. Thus ultrafiltration moves fluid out of the cells into the stroma but requires an active metabolic process to bring it to the posterior chamber. (29)

The active transport is an energy-dependent process that selectively moves a substance against its electrochemical gradient across a cell membrane which occurs in the non-pigmented part of the ciliary epithelium and accounts for approximately 80% to 90% of the aqueous produced in the posterior chamber. (30,31) The selective trans-cellular transport of anions, cations and other molecules across a concentration gradient in the blood aqueous barrier by the non-pigmented ciliary epithelium creates the sufficient osmotic forces to attract water thus forming the aqueous humor. This is mediated by protein transporters distributed in the cell membrane and the energy required for the transport is generated by hydrolysis of adenosine triphosphate (ATP) to adenosine diphosphate (ADP), which is activated by Na^+ and K^+ mediated by $\text{Na}^+-\text{K}^+-\text{ATPase}$, an enzyme located in both the non-pigmented and pigmented ciliary epithelia

The outflow of aqueous from the eye occurs through 2 pathways. The conventional pathway consisting of the trabecular meshwork, passing through the Schlemm's canal and reaching the aqueous and episcleral veins via the collector channels. The non-conventional route is formed by the uveoscleral pathway where the aqueous enters the connective tissue between the muscle bundles, passes through the suprachoroidal space and exits through the sclera.

The balance between the production and drainage of aqueous humor is what maintains the intraocular pressure. Elevation of IOP usually occurs due to the disrupted aqueous outflow through the convention pathway and this is a major risk factor for glaucoma.(13)

Intraocular pressure

Intraocular pressure which was earlier considered the aetiology behind glaucoma is now being recognised as the only modifiable risk factor and is by far not the only risk factor.(15)It is regulated by the aqueous outflow system which has been explained in the previous section. Defects in this system can arise from chronic oxidative stress and/or from gene mutations. (32–34)The resultant increase in IOP is believed to cause mechanical deformation of the cribriform plates of the lamina cribrosa which in turn compress the optic nerve bundle causing glaucomatous changes in the optic nerve.(35)The trabecular meshwork has been demonstrated to show cytoskeletal changes, altered cellularity and changes in the extracellular matrix by multiple investigators. (36–40)It has been proven that IOP plays an important role in the neuropathy in POAG and reduction in the IOP reduces the risk of visual field progression in open-angle glaucoma.(12,14,16,17,41–44)A significant positive correlation has also been observed between the duration and

level of IOP and retinal ganglion cell loss with up to 50% loss seen during the initial 2-3 months of IOP elevation.(45–49)

However, the relationship between elevated IOP and glaucomatous optic neuropathy is highly variable. (9–11,50) Studies have shown only up to 10% of patients with elevated IOP show signs of visual field loss and instances where up to 61% of patients with low IOP (<21 mmHg) show glaucomatous disc and vision field changes.(51,52). Thus IOP though playing a key role in the pathogenesis of glaucoma cannot be considered as the sole etiology as it was previously considered but rather an important causative dose related risk factor.

Pathology of glaucoma

Glaucoma is currently considered more as an optic nerve disorder in which the intraocular pressure is only one of the many risk factors. All glaucomatous optic atrophy has been described in textbooks to have the following features in common: 1. progressive death of retinal ganglion cells, 2. characteristic excavation of the optic nerve head or cupping and 3.corresponding, functionally apparent, sequential, visual field deterioration in characteristic patterns. The pathophysiology of glaucoma, though not understood fully, is related to retinal ganglion cell death which is related to the intraocular pressure. The death of RGCs has been shown in animal eyes and patients with glaucoma as taking place in 2 phases: in

the first phase by apoptosis which is followed by a second phase neuronal loss due to the toxic effect of the degenerating axons in addition to continued exposure to elevated IOP. According to various theories, factors like elevated IOP and vascular dysregulation, contribute primarily in the form of obstruction to axoplasmic flow, altered laminar glial and connective tissue and microcirculatory changes at the laminar level during the initial stages. The glutamate or glycine released from the injured neurons and oxidative damage caused by nitric oxide and other reactive oxygen species causes further damage. This is followed by deformation and backward bending of the lamina cribrosa along with astrocyte and microglial activation at the ONH which results in the pathognomonic excavation and enlargement of the optic cup where there is death of the axons associated with loss of ganglion cells, with focal or generalized thinning and undermining of the neuroretinal rim.

The excavation of the optic nerve head or cupping seen in glaucoma has been described as due to 1.loss of neural rim axons, 2. elongation, stretching and collapse of the laminar beams and posterior bowing and 3. outward, centrifugal rotation of the laminar insertion into the scleral insertion zone.(53,54) these structural changes to the neurons produce corresponding functional changes like field defects.

Classification of glaucoma

Glaucoma can be classified into various types based on the presentation (Open angle / Closed angle), facility of aqueous outflow (pupillary block / without pupillary block) and presence / absence of other factors contributing to progressive vision and visual field loss (Primary / Secondary). Accurate treatment guides the treatment of glaucoma.

I. Angle closure glaucoma

A. Primary angle closure disease

1. Natural history

- i. Primary angle closure suspect
- ii. Primary angle closure
- iii. Primary angle closure glaucoma

2. Anterior segment mechanism of closure

- i. Iris-pupil obstruction eg. Pupillary block
- ii. Ciliary body anomalies eg. Plateau iris syndrome
- iii. Lens-pupil block eg. phacomorphic block

B. Secondary angle closures

1. Anterior pulling mechanisms

- i. Neovascular glaucoma
- ii. Iridocorneal endothelial syndrome

- iii. Posterior polymorphous dystrophy
- iv. Aniridia
- v. Penetrating keratoplasty
- vi. Epithelial downgrowth
- vii. Fibrous ingrowth
- viii. Flat anterior chamber

2. Posterior pushing mechanisms

- i. Ciliary block glaucoma
- ii. Cysts of the iris and ciliary body
- iii. Intraocular tumours
- iv. Nanophthalmos
- v. Suprachoroidal haemorrhage
- vi. Intravitreal air injection
- vii. Ciliochoroidal effusions
- viii. Scleral buckling procedure
- ix. Retrolental fibroplasia

II. Open-angle glaucoma

A. Primary open-angle glaucoma

- 1. IOP higher than normal range
- 2. IOP within normal range (Normal-tension glaucoma)

B. Secondary open-angle glaucoma

1. Pigmentary glaucoma
2. Pseudoexfoliation glaucoma
3. Steroid induced glaucoma
4. Lens-induced glaucoma
 - i. Phacolytic
 - ii. Lens-particle glaucoma
 - iii. Phacoanaphylaxis
5. Glaucoma after cataract surgery
 - i. α -chymotrypsin glaucoma
 - ii. Glaucoma with viscoelastics
 - iii. Pigment dispersion and intraocular lens induced
 - iv. UGH syndrome
 - v. Glaucoma post Nd-YAG laser posterior capsulotomy
 - vi. Glaucoma with vitreous in anterior chamber
6. Glaucoma after trauma
 - i. Chemical burns
 - ii. Electric shock
 - iii. Radiation
 - iv. Penetrating injury
 - v. Contusion injury

7. Glaucoma associated with intraocular haemorrhage

- i. Ghost cell glaucoma
- ii. Haemolytic glaucoma
- iii. Haemosiderosis

8. Glaucoma associated with Retinal detachment

9. Glaucoma after vitrectomy

- i. Intraocular gas
- ii. Intraocular silicone oil

10. Glaucoma with uveitis

- i. Fuchs heterochromic iridocyclitis
- ii. Glaucomatocyclitic crisis
- iii. Trabeculitis
- iv. Herpes simplex
- v. Herpes zoster

Primary Open Angle Glaucoma

Primary open angle glaucoma is a chronic progressive optic neuropathy with characteristic pattern of optic nerve damage and corresponding visual field loss which develops in the presence of open anterior chamber angles. It manifests by cupping and atrophy of the optic disc in the absence of other obvious causative ocular or systemic conditions known to cause glaucomatous disease. Elevated IOP is an

important risk factor for POAG along with other risk factors such as lower ocular perfusion pressure, race, low central corneal thickness, advanced age and positive family history.

The major theories for optic disc damage in POAG are –

1. Onset of vascular dysfunction causing ischemia to the optic nerve
2. Mechanical dysfunction via compression of the axons within lamina cribrosa

The cause of raised IOP in POAG is due to the resistance to aqueous outflow –suggested by multiple theories like

1. Trabecular meshwork by accumulated material.
2. Loss of trabecular endothelial cells.
3. Reduction in pore density and size in the inner wall of endothelium of Schlemm's canal.
4. Loss of giant vacuoles in the inner wall endothelium of the Schlemm's canal.
5. Loss of normal phagocytic activity.
6. Disturbance of neurologic feedback mechanism.

Pseudoexfoliation glaucoma

Pseudoexfoliation syndrome is characterised by slit-lamp visualization of white powdery fibrillar material (PXF material) in the anterior segment of the eye. Mutations in the LOXL1, seem to be present in nearly all cases of exfoliation syndrome and exfoliation glaucoma. Histologically, this material has been found in and on the lens epithelium and capsule, pupillary margin, ciliary epithelium, iris pigment epithelium, iris stroma, iris blood vessels, and subconjunctival tissue.

The chamber angle is often characterized by a trabecular meshwork that is heavily pigmented with brown pigment, usually in a variegated fashion along with an inferior pigmented deposition, scalloped in nature, present anterior to the Schwalbe line called the Sampaolesi line.

The mechanism by which pseudoexfoliation causes glaucoma is congestion of the trabecular meshwork by the fibrillar material causing Open angle glaucoma and the zonular laxity causing angle closure glaucoma. The mean IOP is also higher in affected PXF glaucoma individuals compared with primary open angle glaucoma patients with IOPs that also fluctuate more widely. Those individuals who have glaucoma at the time of diagnosis often not only have higher pressures, but also have more severe optic nerve damage compared to POAG.

Management of Glaucoma

The visual impairment caused by Glaucoma is irreversible and the loss of peripheral vision, depth perception and contrast sensitivity has a major effect on an individual's life. The treatment goals, according to AAO practice guidelines, include achieving a stable optic nerve or retinal nerve fibre layer status, controlled IOP and stable visual fields while maintaining quality of life. (15) The only way currently available and proven to slow or stop progressive glaucomatous damage is reducing the intraocular pressure below the level at which further damage to the optic nerve does not take place. Achieving this “target-pressure” is dependent on the patient - based on initial IOP, severity of damage, age, compliance and reasonable expectations. This needs to be continually reassessed and reset based on the clinical course.

The currently available modalities in attaining this target-IOP include medical therapy, laser trabeculoplasty, surgical options and cyclodestructive procedures. While multiple large-scale randomised studies have shown local treatment – either medical or surgical – lowers the intraocular pressure and prevents further visual field loss to a statistically significant extent in POAG, and OHT, the available evidence does not suggest which modality to be used as the first choice or when

should a patient who has been medically treated undergo surgery.
(17,42,44)

Most clinicians begin with medical therapy, then go on to laser surgery, and finally perform incisional surgery if the IOP is not adequately controlled. This stepwise process reflects the safety and efficacy of the treatments for the individual patient.

Conversely several clinical trials have studied using laser first or incisional surgery first and have obtained comparable results to primary medical therapy. (16,17,55)

Medical therapy – Antiglaucoma agents

The mainstay of treatment of over a century, owing to its safety, reliability and simplicity, majority of patients respond well to topical Antiglaucoma agents. More over being relatively cheaper and without the obvious risks associated with surgery, most patients prefer medical management initially. The Collaborative Normal tension Glaucoma Study (CNTGS) and the Early Manifest Glaucoma Trial both showed that reducing intraocular pressure had a positive effect by reducing the risk of visual field progression in open angle glaucoma. The Collaborative Glaucoma Initial Therapy Trial at the end of 5 years showed no difference in the progression of visual field loss with medical or surgical

management. Though the quality of life was equal in both groups, the local side-effects were more among the medically treated while the incidence of cataract and reduced visual acuity more following surgery. (12,14)

As explained in-detail in subsequent sections, due to the inflammatory reaction induced by long term topical therapy, medically treated eyes may not have as good a success rate following filtering surgery when compared to eyes treated with primary surgery.(21,22,56) Other problems associated with topical medical management were the possible local and systemic side-effects. Lastly there is the issue of compliance which is extremely important especially in a chronic disease condition like glaucoma.

Topical Antiglaucoma agents can be divided into 5 classes

1. Adrenergic receptor antagonists

- Timolol, Betaxolol, Levobunolol, Carteolol, Metoprolol

2. Adrenergic agonists

- Non Selective – Epinephrine, Dipivefrine

3. Cholinergic agents

- Direct acting – Pilocarpine
- Indirect acting – Echothiophate iodide, Demecurium bromide, Physostigmine, Neostigmine

4. Prostaglandin analogues

- Latanorpost, Bimatoprost, Travoprost, Unoprostone, Tafluprost

5. Carbonic anhydrase inhibitors

- Dorzolamide, Brinzolamide

Cholinergic agents

The first Antiglaucoma medication to be introduced was the calabar bean which turned out to be the original source for Physostigmine, a potent miotic. The IOP lowering effects and ability to break angle closure attacks were not appreciated till later in 1876 when it was reported by Laqueur and Weber independently. Weber was also the reason behind Pilocarpine, the second miotic, which still holds a place as an adjunctive therapy even a century since its introduction.

Mechanism of action

- Open angle glaucoma - acts on the muscarinic receptors in the smooth muscles and causes contraction of the ciliary muscle which produces traction on the scleral spur and displaces it posteriorly. This in turn causes further traction on the trabecular meshwork resulting in separation of the trabecular sheets and prevents the Schlemms canal from collapsing. Thus increasing aqueous outflow in open angle glaucoma.

- Angle closure glaucoma – Pilocarpine causes pupillary constriction by stimulating the muscarinic receptors on the iris sphincter. This pulls the iris root away from the angle and improves outflow in angle closure.

Uses

- Angle Closure glaucoma – to treat acute angle closure attack and facilitate laser iridotomy
- Peripheral iridotomy - to achieve miosis prior to laser iridotomy
- Plateau iris – to prevent synechial angle closure.

Side-effects

- Functional - Brow ache, Induced myopia, Punctal stenosis, Miosis leading to diminished vision and constricted fields
- Anatomical - Conjunctival congestion, Cataract, Rhegmatogenous Retinal detachment, Increased blood aqueous barrier permeability

Contraindications

- Active anterior uveitis
- Rubeosis iridis
- Extensive angle closure with very less conventional outflow– Pilocarpine can paradoxically elevate IOP by reducing the uveoscleral outflow

- High myopia
- History of retinal detachment
- Peripheral retinal degeneration

Adrenergic agonists

Epinephrine was introduced in 1901 when Jean Darrier first discovered its IOP lowering property and first described its role as an adjunct along with Pilocarpine as an Antiglaucoma medication.

The non-selective adrenergic agonists like Epinephrine and Dipivefrin act by reducing the aqueous production as well as by increasing both the conventional and uveo-scleral outflow. Although effective the non-selective adrenergic agonists have been largely replaced by selective alpha receptor agonists like Brimonidine, Apraclonidine and Clonidine.

Mechanism of action

- Reduces aqueous production
- Reduces episcleral venous pressure (Clonidine)
- Increased outflow facility
- Increased uveoscleral outflow (Brimonidine)
- Neuroprotection (Brimonidine)

Uses - Long term management of Open angle glaucoma and ocular hypertension

Side-effects

- Allergic conjunctivitis (Brimonidine)
- Dry mouth
- Somnolence

Contraindications – children and infants – Can cause CNS depression with risk of bradycardia, hypotension, seizures and apnoea.(67-68)

Carbonic anhydrase inhibitor

Acetazolamide first appeared in early 1950s and by 1954 its potent IOP lowering effect was known. However it had a number of unpleasant side effects and the topical formulation had little to no effect on IOP. The search for topical carbonic anhydrase inhibitors was nearly abandoned till Dorzolamide was marketed in 1995 by Merck Research Laboratories as a potent and safe Antiglaucoma agent. The second topical CAI was named Brinzolamide and marketed by Alcon Laboratories after FDA approval.

Mechanism of action – lower intraocular pressure by decreasing aqueous production by inhibiting carbonic anhydrase II isoenzyme in the ciliary epithelium

Indications – mainly as second line and adjunctive therapy due to thrice daily dosing and modest IOP reduction.

Side-effects

- Minimal irritation, transient blurred vision
- Metallic taste
- Periorbital dermatitis and allergic conjunctivitis
- Can worsen endothelial damage in decompensated corneas
- Transient myopia

Contraindication – Relative – pregnancy and lactation.

Beta blockers

1967 saw the introduction of Propranolol as the first beta blocker which was found to lower IOP after intravenous administration. The topical agent failed to gain popularity due to its adverse local side-effects. It was not till Timolol came in 1976 and the less effective but safer Betaxolol was approved in the 1980s that betablockers became the leading Antiglaucoma agents and revolutionized glaucoma pharmacology becoming the first line agents till it was finally dethroned by prostaglandins. However they still remain in common use as an adjunctive therapy owing to its efficacy, few ocular side-effects and cost. The main drawbacks however are the systemic side-effects.

Classification

- Non-Selective beta-blockers – Timolol maleate, Carteolol, Levobunolol
- Selective beta-blockers - Betaxolol

Mechanism of action – suppresses aqueous humour formation by 30-50% by inhibiting adenylate cyclase

Side-effects

- Ocular – Tear film abnormalities, punctate epithelial erosions, allergic conjunctivitis
- Systemic
 - CVS – bradycardia, hypotension, heart failure
 - RS – bronchospasm, aggravating asthma, emphysema, bronchitis
 - CNS – sleep disorders, depression, rarely hallucination

Contraindications – Asthma, Chronic obstructive pulmonary disorder, sinus bradycardia and heart block

Prostaglandin analogues

The safest and most effective glaucoma drugs till date, this class of drugs changed the landscape of glaucoma pharmacology unlike no other

and quickly replaced beta-blockers as the first-line agent in glaucoma. While the prototype molecule latanoprost was developed at Columbia University as early as 1982, it took until 1996 to achieve an approvable formulation (Xalatan™, acquired by Pfizer from Pharmacia). Over the next decade additional prostaglandin analogues started emerging such as Alcon's Travoprost (Travatan™), Allergan's Bimatoprost (Lumigan™) and Merck's Taflurprost

Mechanism of action

Many studies have shown that prostaglandin analogues not only increase outflow facility by increasing uveoscleral pathway functionally but also by altering it structurally. (57) Prostaglandin analogues have been shown to produce extracellular matrix remodelling, widening of the intermuscular spaces along the longitudinal ciliary muscle and dissolution of collagen types I and III. (58) Latanoprost was shown to increase matrix metalloproteinase 1 activity in the non-pigmented epithelium of the ciliary body which may account for the loss of extracellular matrix in the uveal tract and thus the increased uveoscleral outflow. (59)

Latanoprost 0.005% currently has become one of the most useful antiglaucoma agents due to its potency, single daily dosing and better safety profile.

Latanoprost is rapidly converted by the cornea into its acidic form which seems to be the active ingredient thus making latanoprost the pro-drug. It reaches maximum concentration in the aqueous humor 1-2 hours after instillation and has a half-life of 2-3 hours. In the blood stream, it reaches peak concentration in 5 minutes and has a half-life of 17 minutes.

Compared to timolol, which requires twice daily dosing and is less efficacious at night, once-a-day evening dose latanoprost was found to be more effective at lowering IOP. It persisted over 24 hours thus effectively flattening the diurnal curve and be efficacious throughout the night. There was however, a higher incidence of conjunctival hyperaemia but unlike timolol there was no incidence of any systemic side-effects like bradycardia or hypotension in patients on Latanoprost.(60) Latanoprost was also shown to have the best IOP-lowering effect, least systemic side-effects and very few significant local side-effects as compared to timolol, betaxolol and brimonidine. Waldock et al has also shown that in patients with significant steroid dependent asthma, latanoprost had no adverse effect on the respiratory system. (61)

In patients with normal tension glaucoma, Latanoprost 0.005% was found to be the most potent ocular hypotensive agent when compared to β -blockers, α agonists and carbonic anhydrase inhibitors. (62)

Latanoprost was also shown to be effective in pigmentary glaucoma and steroid induced glaucoma. (63,64).

Other currently available PG analogues include Bimatoprost and Travoprost. Bimatoprost in some studies seem to show a slightly better IOP lowering effect as compared with Latanoprost and Travoprost thus also making it the most cost-effective in reaching target IOP. It was however associated with a higher incidence of local side-effects when compared to latanoprost. (65–68)

Travoprost, when compared with Timolol have shown to have similar IOP lowering over a 24 hour period but had greater duration of action of upto 40hours from a single dose. (69,70)

Unlike latanoprost, travoprost is more effective when used twice daily compared to once daily. However the proportional increase in side-effects limits its twice daily use. (71)

Side-effects associated with pg analogues:

Conjunctival hyperemia – prostaglandins are autocoids which cause vascular changes like vasoconstriction, vasodilatation and increased vascular permeability. The mechanism is possibly due to release of Nitric oxide. Conjunctival hyperemia was less associated with latanoprost (5-15%) than travoprost (35-50%) and bimatoprost (5-45%). As the

hyperemia is mostly minimal and reduces with time, discontinuing the drug of successful treatment in view of the hyperemia is not recommended. (72,73)

Eyelash Changes – hypertrichosis is well documented sideeffect of prostaglandin analogue. Misdirected growth resulting in lash ptosis or trichiasis needing management has also been reported in some cases. This effect is also being studied among dermatologists for the treatment of alopecia. (74,75)

Induced iris darkening – an irreversible side-effect of all PGF2 alpha analogues, develops in the first year of treatment. The 2 possible mechanisms of induced iris darkening are an increase in iris stromal melanocyte numbers and increase melanogenesis or migration of iris stromal melanocytes to thicken the anterior border region. Incidence of iris hyperpigmentation after 6-12 months of therapy varies between 1-3% with travoprost, 5-10% with latanoprost and 1.1-1.5% with bimatoprost. (76–78)

Iris cysts – few cases have been reported with the use of latanoprost causing pigmented epithelial cyst formation possibly due to flow pressures caused by increased uveoscleral drainage. Withdrawal of the drug is also shown to cause reversal of the cysts without any recurrence. (79)

Periocular skin pigmentation – long term topical PG analogues have been associated with darkening of the skin of the lids or other sites around the eyes. The mechanism, though still unclear, is possibly due to the prostanoid effects on melanogenesis and melanin production. In case of bimatoprost, it is due to contact dermatitis. The change however is reversible unlike the iris hyperpigmentation. (80–83)

Breakdown of the blood-aqueous barrier – due to PG analogue use has been linked to recurrence of uveitis in susceptible individuals and cystoid macular edema especially when there is a coexisting disruption of the posterior lens capsule which allows the inflammatory mediators to reach the macula especially after cataract extraction or even YAG capsulotomy. (84,85)

Reactivation of Herpes simplex keratitis – occasional cases of reactivation of latent herpes keratitis have been reported following the use of Pg analogues in the form of dendrites, pseudodendrites and keratouveitis. (86)

Surgical management

When compared to medical therapy, surgical management is more likely to control IOP and maintain it for a longer duration. Though the visual function may be better preserved, the visual acuity may be affected

earlier as compared to medical management due to cataract formation. (87) Being less dependent on medications, the quality of life may be better and the factor of compliance is not much of significant concern. Moreover in the long run, provided there are no complications and the benefits remain, the cost of a one-time surgery may be less than the cost of using topical medications. (88,89)

However being an irreversible treatment option with a significant risk of complication and adverse sequelae, it is understandable why trial with primary medical management is generally preferred over primary surgery

Trabeculectomy

Modern trabeculectomy, popularised by Cairns in the 1960s quickly replaced the full-thickness surgery due to lesser complications and better success rates which improved even further with antimetabolites, collagen implants, releasable sutures, laser-suture-lysis and Anti-VEGFs. (90)

Trabeculectomy, a partial-thickness filtration surgery, is currently the first choice for medically intractable glaucoma. Surgery is generally indicated when there is no internal flow block and IOP remains too high despite maximally tolerated medical therapy. The success rate of modern

trabeculectomy in experienced hands is estimated between 60 and 100%, depending on patient selection, definition of success and length of follow-up. (91)

Cataract and Glaucoma

Glaucoma being a disease of the elderly often coexists with cataract and each condition can influence management of the other. In developing countries, glaucoma is often detected at an advanced stage when the patient presents with cataract. In areas with poor health care and accessibility, patients can present late with phacolytic or phacomorphic glaucoma. Progressive lens change can mimic the functional changes seen in glaucoma such as visual field loss and reduced visual acuity, the anatomical changes such as narrow angles and hinder optic disc visualization making diagnosis difficult. Alternatively long term Antiglaucoma medications (eg. anticholinesterases) or even prior glaucoma surgery can accelerate cataract formation. (92)

Hence the importance of considering both these diseases while planning the treatment of one.

While considering patients with glaucoma and visually significant cataract there are 3 choices

1. Cataract surgery first and tackle the glaucoma aspect later.
2. Glaucoma filtering surgery first and tackle the cataract aspect later after full healing.
3. A combined procedure with cataract extraction, IOL implantation along with a filtration surgery in one sitting.

Cataract surgery alone causes a long term pressure reduction of 2-4 mmHg which may be acceptable in a patient with minimal disc and field change and well controlled IOP on minimal medical therapy. However it is not sufficient for adequate IOP control in all cases thus requiring same or increased medical management after 1 year in a great majority of patients. (93,94)

In the presence of early cataract and medically refractory glaucoma, a good filtration procedure is a good choice. However the effect the subsequent cataract surgery has on the prior successful filtering surgery needs to be addressed. Most studies have shown that pre-existing filtering surgery can get compromised due to the subsequent cataract extraction with a bleb failure rate up to 30-40% possible due to the inflammation following the IOL surgery. Even temporally performed phacoemulsification has been reported to cause some adverse effect on

the pre-existing glaucoma control such as postoperative increased IOP, need for antiglaucoma medications or changes in bleb morphology. Thus it is possible to lose some IOP control from a prior filtering surgery if a cataract surgery is performed at a later date. (95–97)

The advantages of a combined surgery are as follows

1. Better long term IOP control than cataract surgery alone.
2. Surgery performed in a single sitting.
3. Excellent visual acuity following the surgery in a majority of the patients (in absence of retinal pathology)

Studies comparing ECCE + IOL + trabeculectomy with phacoemulsification + IOL + trabeculectomy, have shown the latter to be superior in most cases with reliable results such as better visual acuity, lower IOPs with fewer medications, fewer postop complications and morphologically better looking blebs. This was attributed to the smaller incisions needed for surgery. (59,97–100)

Addition of antimetabolites like MMC to Phacoemulsification + IOL + trabeculectomy have improved the outcomes of surgery even further with consistently low IOPs, good visual outcomes, large and functional blebs.

Characteristics of A filtering bleb

The appearance of filtering bleb is an important factor in evaluating the outcome of glaucoma filtering surgery. (101)Successful outcome can be anticipated when there is minimal engorgement of conjunctival vessel during first week. By second and third week, bleb becomes more localized and by the end of first month, a well-established and moderately diffuse bleb is formed. The bleb will become gradually less hyperemic, well established with microcystic vesicles on conjunctival surface in around three months. Bleb failure or subconjunctival fibrosis is the most common cause of filtering surgery failure.

Wound healing after Glaucoma surgery

The series of events from surgical trauma to formation of mature scar are



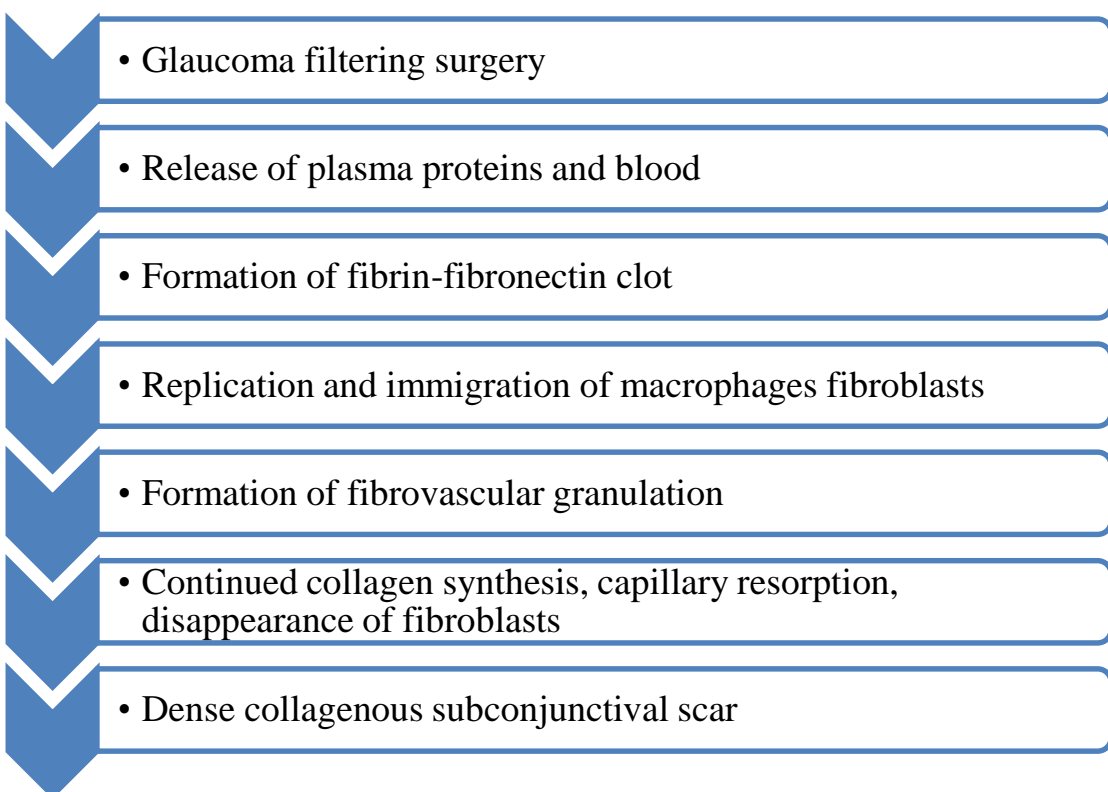

The surgically fashioned fistula between the anterior chamber and the sub-conjunctival space may fail to drain the aqueous humor successfully because of

- Closure of the fistula with granulation tissue in the immediate post-op period
- Encapsulated bleb or Tenon's capsule cyst which forms a thick walled cavity around the loculated aqueous preventing drainage during the first few weeks after surgery.
- Sub-conjunctival fibrosis and flattening of the bleb months or years after filtering surgery

Complications of filtering surgery

Intraoperative complications

1. Button holing of the conjunctiva – avoided by meticulous handling and use of non-toothed forceps. It is more common with re-surgery and presence of adhesions. They are difficult to manage and can result in hypotony, shallow anterior chamber or scarring of the bleb. Direct repair can be done using purse-string suture or mattress sutures using 10-0 Nylon. If repair is not possible, a new surgical can site can be chosen.

2. Flap-related complications – flap tears, premature entries and amputations can occur if the scleral dissection is done in the incorrect plane. This is more common in buphthalmic or myopic eyes thus requiring extra care in these conditions. Flap tears can be managed by suturing to the anterior limbal tissue and taking a new flap in a deeper plane. Total flap amputations however may need donor scleral flaps.
3. Hemorrhage – can occur subconjunctivally or from sclera during dissection which can affect visualization and can predispose to bleb failure. Hyphema can occur during iridectomy which may need drainage via paracentesis if large. Suprachoroidal haemorrhage though rare is a dreaded complication of filtering surgery and especially associated with higher preoperative IOPs, longer axial length and in patients with higher episcleral venous pressure. The risks are also significantly higher among aphakics, vitrectomised eyes, patients with congenital glaucoma and those who are on anticoagulants. This can be prevented in the high-risk groups by using pre-op hyperosmotic agents to reduce the IOP or releasing the aqueous gradually via paracentesis. If suspected, the flap should be immediately closed and sclerotomies performed in select cases after 2-3 weeks to drain the fluid.
4. Expulsive haemorrhage – due to sudden lowering of intraocular pressure leading to bleeding from suprachoroidal vessels. Prevented

by adequate lowering of IOP prior to surgery and controlled decompression of the globe intraoperatively via paracentesis.

Early Postoperative complications

1. High IOP and Deep chamber can be due to obstructed flow at the sclerotomy site due to tight sutures which can be released or lysed using laser or blood/fibrin/iris/vitreous plugging the ostium the latter two requiring intervention. Persistently flat bleb with a raised IOP can be due to scarring at the episcleral surface which can be managed using subconjunctival injections of 5FU with or without needling.
2. High IOP with a shallow chamber can be due to pupillary block resulting in iris bombe or aqueous misdirection. Aqueous misdirection or malignant glaucoma can be managed medically by cycloplegics and aqueous suppressants. No response to medical treatment indicates need for intervention by disrupting the anterior hyaloid face using Nd-YAG laser or pars plana vitrectomy.
3. Delayed Suprachoroidal haemorrhage characterised by sudden onset pain, nausea and loss of vision. Clinical features include, flat AC, loss of red reflex and dome shaped choroidal elevations. USG- B scan can demonstrate blood in the suprachoroidal space. Management of small

haemorrhages can be conservative with topical and systemic steroids while larger ones require drainage.

4. Wound leaks should be thought of if there is hypotony without a visible bleb and localised with the Seidel's test. If antimetabolites were used intraoperatively even small leaks may need surgical closure else conservative treatment with patching, aqueous suppressants, cycloplegics and topical antibiotics like gentamycin or tobramycin (known to induce scarring) may suffice especially if the leak is small with a well-formed bleb and anterior chamber.
5. Choroidal detachment is usually caused by hypotony. A vicious cycle can set in as the detachments further reduce aqueous flow. Management is mostly conservative with topical steroid and cycloplegics. Choroidal drainage is indicated only in kissing choroids and refractory choroidal detachment.

Late postop complication

1. Chronic hypotony is said to occur if the hypotony lasts for more than 3 months and is associated with drop in visual acuity and hypotony maculopathy characterised by choroidal folds with retinal striae without edema. Risk factors being young age and myopia. Treatment options that can be attempted prior to surgical revision with scleral

patch graft include soft contact lenses, cryotherapy to reduce bleb size, autologous blood injection and argon laser to the bleb.

2. Bleb leak usually seen in thin walled blebs following anti-metabolite application during surgery. Detected using Seidels test, if present, these can be managed with aqueous suppressants, antibiotics, patching or soft contact lenses. Risk of endophthalmitis warrants the need for careful monitoring of these cases. Leaks that do not respond to conservative management and large leaks need alternative options like – cyanoacrylate glue, fibrin tissue glue, autologous blood injection and surgical revision.
3. Failed or failing bleb – mainly attributed to subconjunctival fibrosis. Formation of an encapsulated bleb prevents filtration of aqueous out of the bleb. Bleb failure can be addressed by needling with antimetabolite injection. Repeat surgery may be needed when other measures fail.
4. Bleb related infections, blebitis and Endophthalmitis – common risk factors are thin-walled blebs seen with antimetabolite use, hypotony, leaking bleb, diabetes and inferior limbal blebs. Onset of infection can range from few days to up to 20 years following filtration surgery. Topical as well as systemic antibiotics are needed along with intravitreal injections in case of endophthalmitis.

REVIEW OF LITERATURE

The first line therapy for glaucoma continues to be Antiglaucoma medications and there is a high possibility that most individuals with glaucoma will be treated for prolonged periods of time with topical agents. It is thus necessary to assess the effect of these medications on the external and internal structures of the eye and what that translates to in subsequent filtration surgery.

Since conjunctival scarring was known to be the most common cause of bleb failure following trabeculectomy and patients who underwent early filtration surgery had better surgical outcomes when compared with those who were previously on topical medications, many ophthalmologists believed the local side effects of the drugs to be a causative factor. (21–23) Studies have been carried out since way back in 1989, in order to determine the local side-effects of Antiglaucoma medications. Sherwood et al conducted conjunctival and tenons capsule biopsies in 2 patient groups; one which underwent primary surgery for glaucoma and the other which received at least two types of topical Antiglaucoma medication for a minimum period of 1 year prior to surgery. They found a significant decrease in the number of goblet cells , increase in hyaline bodies and nonepithelial cells in the epithelium, an increase in macrophages, fibroblasts and mast cells in the substantia

propria and tenons capsule of multi-treatment group compared to the primary surgery group. This suggested that exhaustive medical therapy prior to surgery increases the number of tissue inflammatory cells and thus enhance the risk of external bleb scarring post filtration surgery. The limitations however were that the number of patients included in the study were far too low to note any differences among the different types of Antiglaucoma agents(22).

Longstaff et al in 1990 demonstrated that long term topical Antiglaucoma medications prior to surgery was a significant risk factor for surgical failure.(23) The same year Lavin et al compared the surgical outcomes among 2 groups of patients who underwent trabeculectomy - 1 group with a history of medical treatment for more than a year and the other group for less than 8 weeks. This unmasked retrospective clinical study provided significant proof that long term topical Antiglaucoma medications can adversely affect surgical outcomes. However the duration of treatment was not strictly documented.(21) Two years later Schwab et al had reported significant foreshortening of the inferior fornix secondary to conjunctival fibrosis further suggesting the possibility that long term medications increases the risk of surgical failure.(102)

Broadway et al first published a review article in 1993 on the conjunctival changes caused by topical Antiglaucoma medication in

which he suggested the conjunctival reaction to follow a spectrum from severe clinical disease to total tolerance. (Table 3.1) (56) The mechanisms that fall within this spectrum (Table 3.2) are many, with pseudopemphigoid being the most severe. Drugs like beta-blockers and pilocarpine have been reported to cause pseudopemphigoid though the numbers are relatively less. Most patients, he suggested, however only fall into the middle of the spectrum with subtle and subclinical clinical effects which are more pronounced with topical sympathomimetics and miotics compared to betablockers. Long term beta-blockers have been shown to cause conjunctival changes like epithelial oedema, reduced goblet cells and secretory epithelial cells.

Table 3.1. Conjunctival changes following topical medications

Severe Clinical Disease	Mild Clinical Disease	Subclinical effect	Total tolerance
Obvious signs and symptoms	Subtle signs and symptoms	No signs/symptoms but cellular and ultrastructural changes	No signs/symptoms, cellular /ultrastructural changes

Table 3.2. The mechanism by which conjunctiva reacts to drugs

1. Cicatrising conjunctivitis
2. Anaphylactoid (allergic) acute or chronic conjunctivitis (type I hypersensitivity)
3. Allergic contact conjunctivitis (type IV hypersensitivity)
4. Non-specific irritative/toxic conjunctivitis (non-immunological irritation to factors such as pH, tonicity, contamination)
5. Specific irritative/toxic conjunctivitis (characterised by the formation of lymphoid follicles)
6. Cumulative/deposition/dyschromia (for example, adrenochrome deposition with sympathomimetics)
7. Microbial imbalance and secondary conjunctivitis (delayed allergic response, ? type IV hypersensitivity)
8. Non-specific irritation (in the absence of clinical signs)
9. Subclinical cellular and
10.Ultra-structural changes
11.Total tolerance

Broadway et al later followed with two papers in 1994 on adverse effects of topical Antiglaucoma medications. The first, focused on the conjunctival cell profile and the second on the outcome of filtration surgery. Subsequently in 1996 he also studied the effect of topical

corticosteroid in reversal of the conjunctival changes induced by topical antiglaucoma medications. In their first study, which evaluated the conjunctival changes induced by Antiglaucoma medications, they found irrespective of type of drug, administration of topical medications for more than 3 years induced significant changes which were worse with multidrug therapy.(103)

Broadway et al in their subsequent study proved that long term topical combination therapy could be significant risk factor for failure of filtration surgery. They reported surgical failure being associated with changes in all 3 layers of the conjunctiva such as significantly more pale cells ($P<0.01$), macrophages and lymphocytes in the epithelium, fibroblasts ($P<0.05$) and macrophages ($P<0.05$) in the superficial substantia propria; and both macrophages and lymphocytes in the deep substantia propria ($P<0.01$). (19)

His follow-up study in 1996 on the effect of reversal of conjunctival changes was able to show not only a histologically significant reduction in conjunctival cellularity but also some improvement in the success rate of trabeculectomy when the patients were started on a weak topical corticosteroid and asked to discontinue the sympathomimetic 1 month prior to surgery. Patients with advanced glaucomatous field loss nearing fixation however were and should be

exempted from this regimen due to the theoretical risk of rise in IOP.(104)

Hong et al (2006) concluded that long term Antiglaucoma medications can alter the conjunctival surface by causing significant squamous metaplasia and thus adversely affect the outcome of glaucoma surgery. In this study the impression cytology scores according to Nelsons method were found to be higher among those on combination therapy as compared to single drug therapy though there was no significant difference among the different types of Antiglaucoma agents.(20,105)

Ocular surface disease and Glaucoma

Ocular surface disease is frequently encountered in patients with glaucoma especially those on long term topical agents. Fraunfelder et al (2006) reported a significantly higher incidence of corneal toxicities among patients on Antiglaucoma agents, when compared to those on topical aminoglycosides for bacterial keratitis. The pathophysiology was possibly through the reduction of tear-film stability.(106) Similar reports were also given by Baffa et al who suggested the preservative present in most Antiglaucoma medications could be the reason behind these changes especially BAK. (107)

In a baffling and surprising twist, our literature search also revealed a retrospective study by Johnson et al (1994) which suggested that preoperative use of topical medications did not influence the outcome of glaucoma surgery.(29) Unfortunately the full article was not accessible.

Prostaglandin analogues

Conjunctival hyperaemia as a side-effect is reported commonly following topical prostaglandin analogue therapy , over twice of that seen with timolol.(108) Our literature search revealed a meta analysis by Honrubia et al in 2008 and one by Eyawo et al in 2009 both of which showed higher incidence of hyperemia following topical Bimatoprost and travoprost as compared to Latanoprost.(73,109) Hyperaemia caused by prostaglandin analogues is of concern for ophthalmologists as it can lead to surgical failure as well as poor compliance due to the poor cosmesis. The cosmetic change is also of concern as it was attributed by nearly two-third of patients in another study by Friedman et al as a cause for non-compliance to treatment.(110) However there is no proven evidence stating that hyperemia alone decreases surgical success rates.

The incidence of subclinical inflammation is of significant concern as the status of the conjunctival and subconjunctival tissue is an important factor for surgical success. Guenoun et al who studied the action of prostaglandin analogues in vitro conjunctiva-derived cells suggested the

toxicity is more induced by the preservative than the medication itself. He also found a possible protective effect of prostaglandin analogues against BAK toxicity as he found reduced inflammatory markers even with higher BAK concentrations.(111) Conversely, Uusitalo et al reported HLA-DR expression, marker of inflammation, even among patients using preservative free prostaglandin analogues.(112) Furtado et al compared the conjunctival expression of HLA-DR, in eyes treated with topical prostaglandin analogues versus eyes treated with other drugs and found no significant increase in HLA-DR among the group on topical prostaglandin analogues. Interestingly in a previous study by the same group which studied impression cytology specimens, the expression of HLA-DR was higher among patients using prostaglandin analogues even without any clinical signs of inflammation which is frequent in early stage of treatment. (113,114) Russ et al compared the effects of prostaglandin analogues and timolol maleate in the rabbit conjunctiva and demonstrated that timolol induced more severe changes as compared to prostaglandin analogues which could be the consequence of enhanced fibroblast activity. They also reported increased goblet cell count in patients treated with prostaglandin analogues, a change not seen with timolol.(115) Terai et al who compared the effect of timolol and latanoprost on the human conjunctiva found the latanoprost treated group to have lesser inflammatory reaction than the timolol group. The study

also found an up regulation of CD68 antibodies, an indicator for acute and chronic inflammation, among the timolol group and concluded that latanoprost therapy might have a more favourable effect on the outcome of trabeculectomy. (116) Similar conclusions were also made by Pisella et al who compared in vitro and in vivo effects and showed while unpreserved formulations were definitely better, preserved latanoprost caused less toxicity than preserved timolol.(117)

Perez-Roca et al (2015) recently studied the effects of prostaglandin analogues on primary cultures of human conjunctival stromal cells and reported cell damage with all four prostaglandin analogues, latanoprost, bimatoprost, travoprost and tafluprost. Among the 4 formulations, tafluprost was less toxic although they did acknowledge the fact that this was the only formulation which did not contain BAK as a preservative. (118) The reduced toxicity of preservative free tafluprost compared to commercially available Latanoprost preserved with BAK was previously reported by Liang et al, back in 2008, on rabbit cornea and conjunctiva.(119)

Benzalkonium chloride

Used as a preservative in most glaucoma medications, Benzalkonium chloride (BAK) had been implicated as one of the major causes of conjunctival inflammation in eyes undergoing long term

treatment.(120) This quarternary ammonium detergent exerts antibacterial activity by causing non selective cytoplasmic membrane lysis and protein denaturation making it ideal to prevent bacterial contamination of traditionally designed multidose ophthalmic solution containers.(120) The down-side however has been the cytotoxic effects on the ocular surface which can cause conjunctival metaplasia and tear film breakdown.(19,121–123) Badouin C reported 24 out of 26 patients receiving treatment with two or more BAK preserved drugs for at least 1 year had abnormal inflammatory markers, fibroblastic markers or both. (124) Thus it wasn't a surprise when prolonged use of preserved antiglaucoma agents was associated with increased risk of early trabeculectomy failure owing to the subclinical conjunctival inflammation.(19) The PESO Study was able to show a dose response curve with respect to the amount of preoperative BAK exposure and proved that increased amount of preserved drops used per day increases the risk for early qualified failure. With each additional drop containing BAK, the study showed an increase in risk of failure by a factor of 1.21 making BAK the most likely etiological agent behind failure of filtration surgery. (125)

Alternatives to BAK

Three new, less toxic preservatives currently available are Purite, a stabilized oxychloro complex, Sofzia, a buffer system containing boric acid, propylene glycol, sorbitol, and zinc chloride, and Polyquad (polyquaternium- 1), a polycationic polymer previously used in personal care products and for contact lens care. Studies have shown, inflammatory cells and damage scores with purite based formulations to be significantly less than formulations containing BAK.(126). Sofzia or polyquad have also been shown to be safer than BAK.(127,128).

PART – II

MATERIALS AND METHODS

Objective

To evaluate the effects of prostaglandin analogues on surgical outcomes of glaucoma filtration surgery

- To determine the effect of topical prostaglandin analogues as compared to other antiglaucoma agents on the results of glaucoma filtration surgery.
- To determine the effects of prostaglandin analogues as compared with other Antiglaucoma agents on the cell population profile of the conjunctiva and to relate any differences to the outcome of glaucoma filtration surgery.

Materials and Methods

Study setting – Aravind Eye Hospital and PG Institute of Ophthalmology, Madurai

Study design – Cohort study

Study population – All diagnosed cases of POAG/PXFG undergoing Glaucoma triple procedure from Jan 2016 to December 2016 who have been on topical Antiglaucoma medications for a minimum period of 3 months

Duration of study – I year recruitment and 6 months follow-up

Selection criteria – patients >45 years age suffering from glaucoma (POAG or PXFG) on topical medications for a minimum of 3 months duration undergoing glaucoma triple procedure.

Exclusion criteria

- Patients suffering from ocular or systemic inflammatory diseases
- Patients on long term topical steroid medications
- Previous history of eye surgeries
- Secondary glaucoma

Statistical analysis

The information collected regarding all the selected cases were recorded in a Master Chart in Microsoft Excel sheet. Data analysis was done with the help of computer using the software Statistical Package for Social Sciences (SPSS Inc., Chicago, IL, version 22.0 for Windows).

Quantitative variables were expressed as mean and standard deviation. Student's unpaired test was used to test the significance of difference between quantitative variables and Yate's and Fisher's chi square tests for qualitative variables. A 'p' value less than 0.05 denotes significant relationship.

Sample size calculation

The sample size of 116 (58 in each arm) patients was calculated to be included in the study to prove the difference of surgical success between prostaglandin and non-prostaglandin groups, with assumed percentage of surgical success in prostaglandin 50% and in non-prostaglandin 75%, and 5% level of significance, 80% power.

Methodology

After obtaining permission from the institutional ethics committee consenting patients were selected based on the inclusion and exclusion criteria.

Informed consent forms were administered to the patients who satisfy the inclusion and exclusion criteria prior to the surgery.

Information was taken as per the proforma preoperatively. Patient was evaluated postoperatively for signs of bleb failure and followed up for upto 6 months.

Consenting patients who satisfy the selection criteria were subjected to a conjunctival biopsy at the time of surgery.

A 2mm x 2mm superior bulbar conjunctival biopsy was taken from the edge of the conjunctival flap at the time of filtration surgery with minimal crush damage and sent for histopathological examination after

preserving in formalin. Biopsy specimens were taken from the same conjunctival region to reduce the regional differences in cellularity. All biopsy specimens were taken before the application of antimetabolites.

The samples were evaluated by a masked observer, after processing and staining, for number of goblet cells, intraepithelial and subepithelial lymphocytes, mast cells and plasma cells under light microscope. The average of 3 high power fields was taken for cell counts. For each specimen, the numbers of goblet cells and lymphocytes were counted in the epithelial layer and the numbers of lymphocytes, plasma cells and mast cells were counted in the subepithelial layer and substantia propria. Cell counting and identification were established by rigid criteria. Cells were counted only when both nuclear and cytoplasmic morphologic features made clear identification of cell type possible.

Patients were evaluated during the subsequent follow-up visits and categorised based on the success criteria.

Surgical technique

A superior fornix-based conjunctival flap was dissected. Using gentle bipolar cautery hemostasis was achieved. Mitomycin C (MMC) 0.4mg/ml was soaked onto 3 fragments of weck-cell sponge and these were inserted into the subconjunctival space as posteriorly as possible.

After 2 minutes sponges were removed and the area was irrigated with 20ml balanced salt solution to wash out the residual MMC. A 4 × 4 mm triangular or quadrangular scleral flap was dissected upto the clear cornea. Phaco was performed via a temporal corneal section and intraocular lens inserted. A window opening is created under the flap with a Kelly's punch to remove a portion of the sclera, Schlemm's canal and the trabecular meshwork to enter the anterior chamber. The scleral flap closure was performed with fixed or releasable 10-0 nylon sutures depending upon the surgeon's judgement. Balanced salt solution was irrigated through the paracentesis to ensure filtration. Water tight conjunctival suturing was performed with 8-0 vicryl wing sutures. More balanced salt solution was irrigated through the paracentesis to form the anterior chamber. Intracameral Moxifloxacin 0.1mg was injected, atropine 1% drops were applied and eye was patched and shielded.

Post-operative care and evaluation

A standard post-operative regimen of topical antibiotic steroid eye drops (Gatifloxacin 0.3% w/v with Prednisolone acetate IP 1.0%) for first 90 days (in tapering doses every week) was followed in both the groups along with Homatropine eye drops (2 times a day for 1 month). Glaucoma medications for the non-operated eye were continued.

Post-operatively, patients of both groups were reviewed on

- 1st day
- 15days
- 1 month
- 3 months
- 6 months

In each visit the parameters assessed were

- Best corrected visual acuity using Snellen's Chart at 6 meters
- IOP using Goldmann Applanation Tonometer (except in Post-operative day 1)
- Number of anti-glaucoma medications used
- Complications and interventions

Complications were defined as follows- shallow anterior chamber, hyphema, choroidal effusion, persistent leakage, hypotony (IOP<5mmhg), macular edema, encapsulated bleb, suprachoroidal haemorrhage, blebitis and endophthalmitis.

Releasable suture removal, laser suture-lysis and bleb needling was considered as a part of normal post-operative care and therefore not considered as a re-surgery or failure. Bleb revision or repeat

trabeculectomy or use of Glaucoma drainage device were considered as re-surgery/failure.(129)

Surgical outcomes according to guidelines given by the World Glaucoma Association.(129)

- Complete success - final recorded IOP ≤ 21 mmHg and > 6 mmHg without anti glaucoma medications or bleb needling after surgery, no postoperative laser treatment (except for YAG capsulotomy or argon laser suture lysis) and no further incisional surgery for control of IOP.
- Qualified success - IOP ≤ 21 mmHg and > 6 mmHg with one or more anti glaucoma medications or bleb needling and no postoperative laser treatment (except for YAG capsulotomy or argon laser suture lysis) and no further incisional surgery for control of IOP.
- Failure - IOP of more than 21 mmHg or less than 6 mmHg on 2 consecutive study visits
- Complete failure - loss of light perception attributable to glaucoma, or the necessity for further glaucoma surgical intervention like incisional surgery or trans-scleral diode laser treatment to control IOP

Figure 4.1. Fornix based conjunctival flap

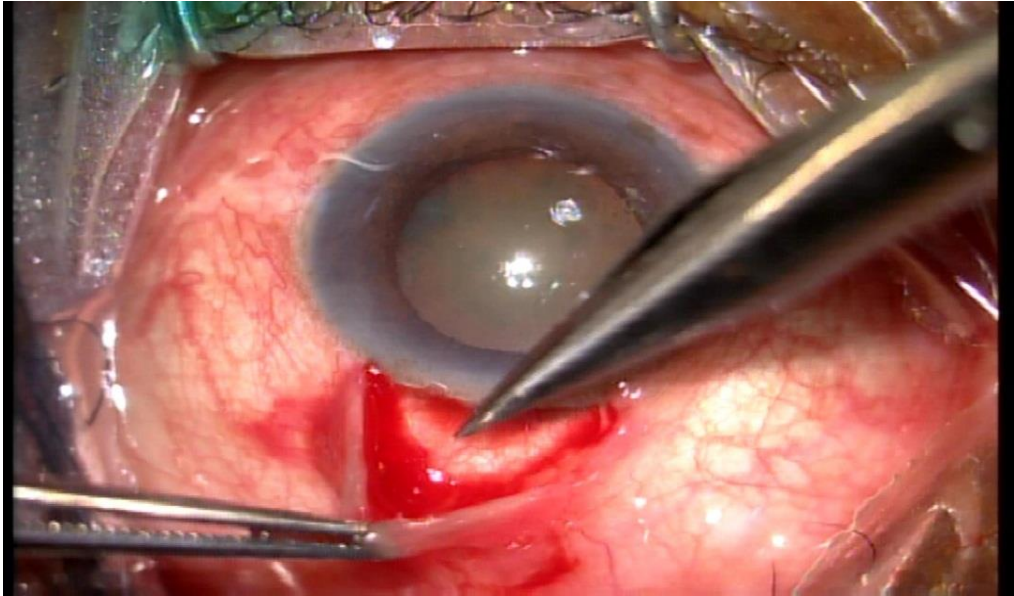

Figure 4.2. Application of MMC sponges

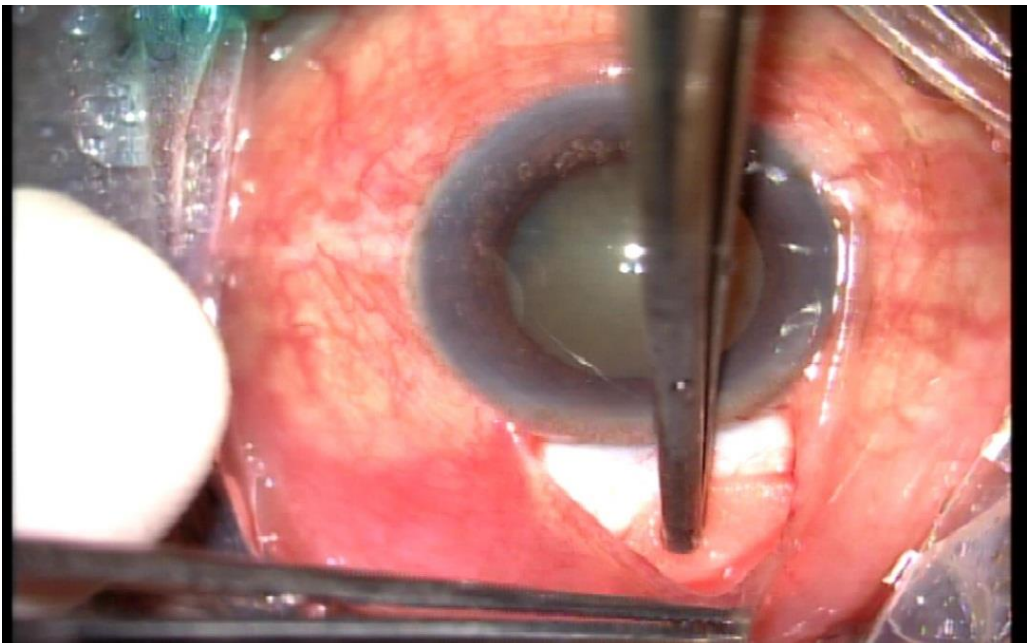

Figure 4.3. Creation of partial thickness scleral flap

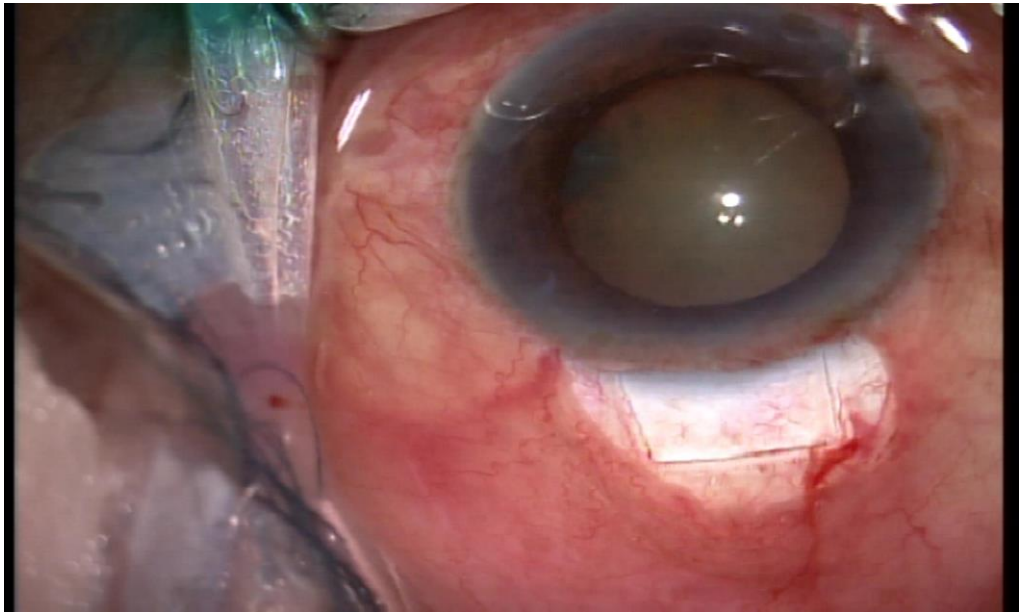

Figure 4.4. Phacoemulsification

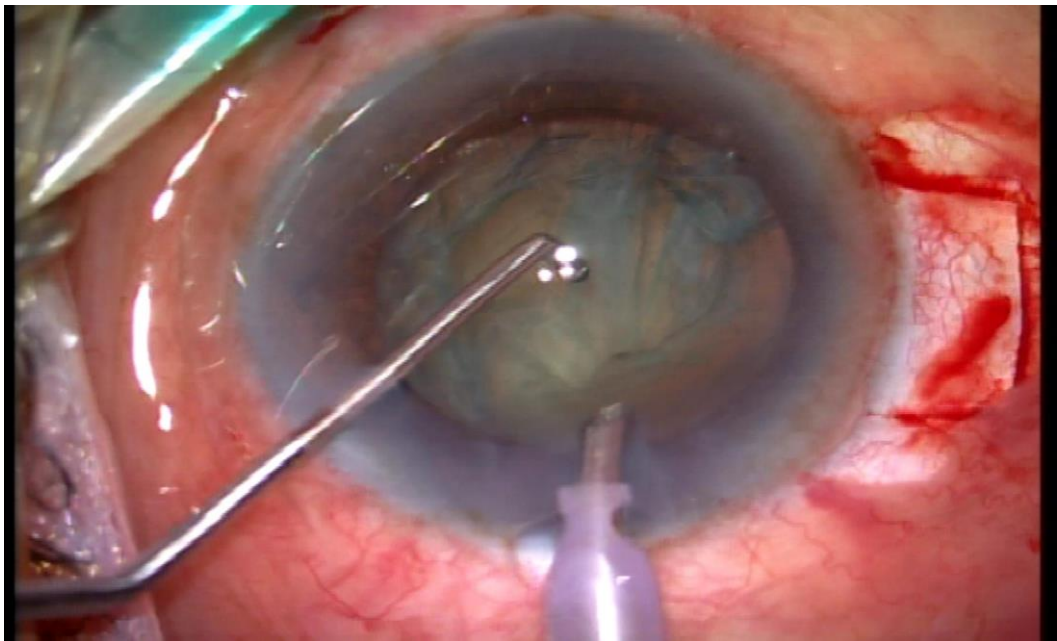

Figure 4.5. Foldable IOL placed in bag

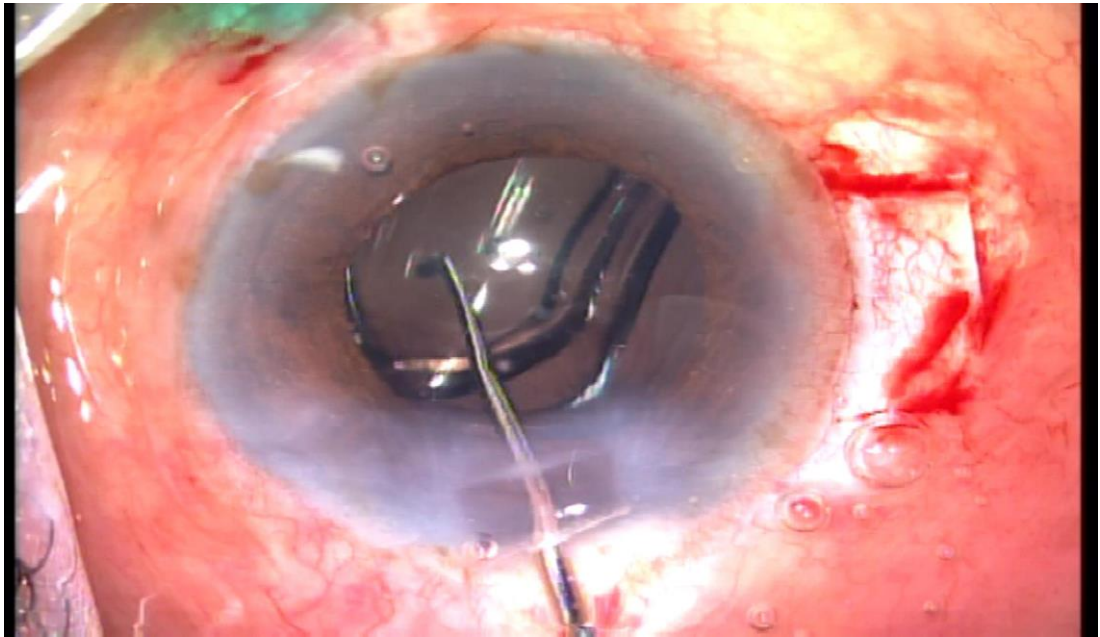

Figure 4.6. Sclerostomy using Kelly's punch

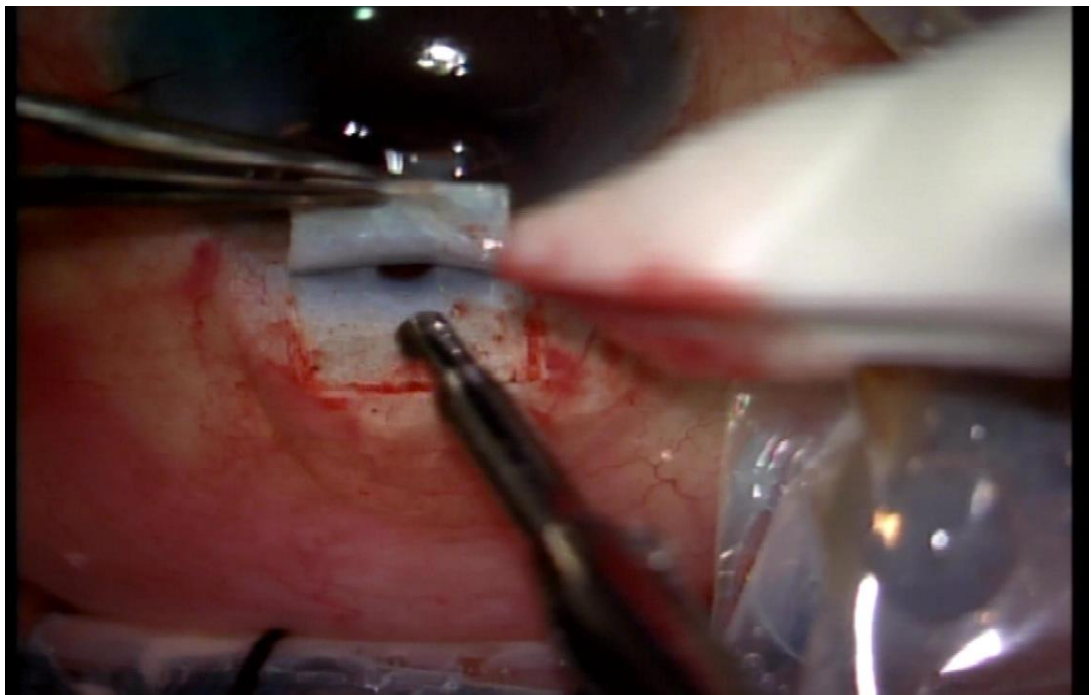

Figure 4.7. Surgical iridectomy

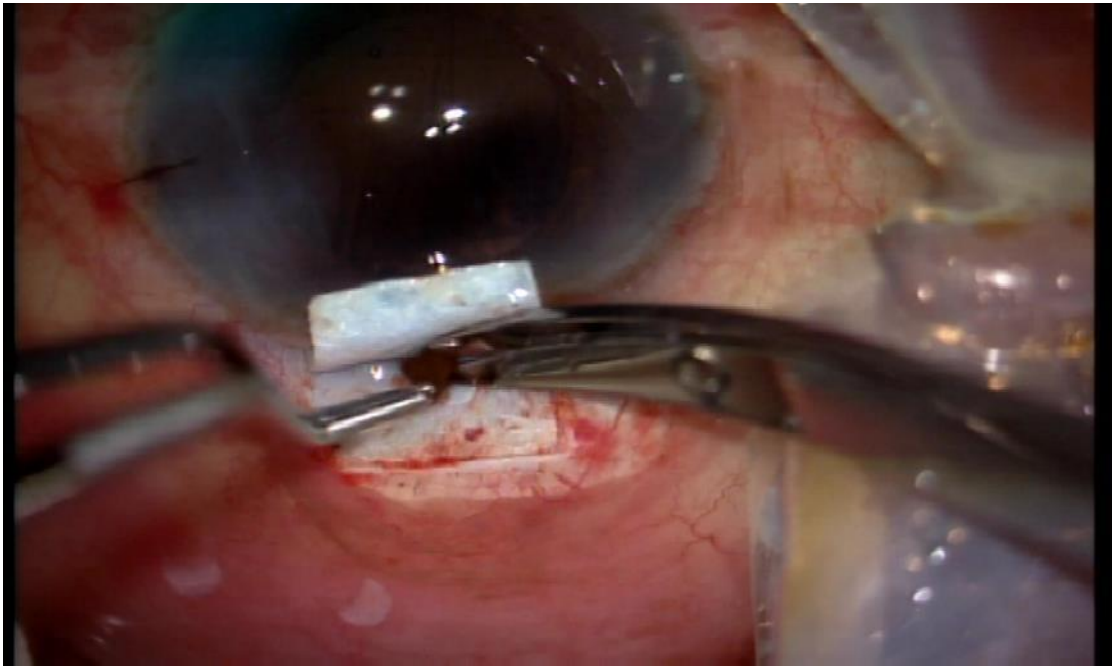

Figure 4.8. Closure of scleral flap with 10-0 Nylon sutures

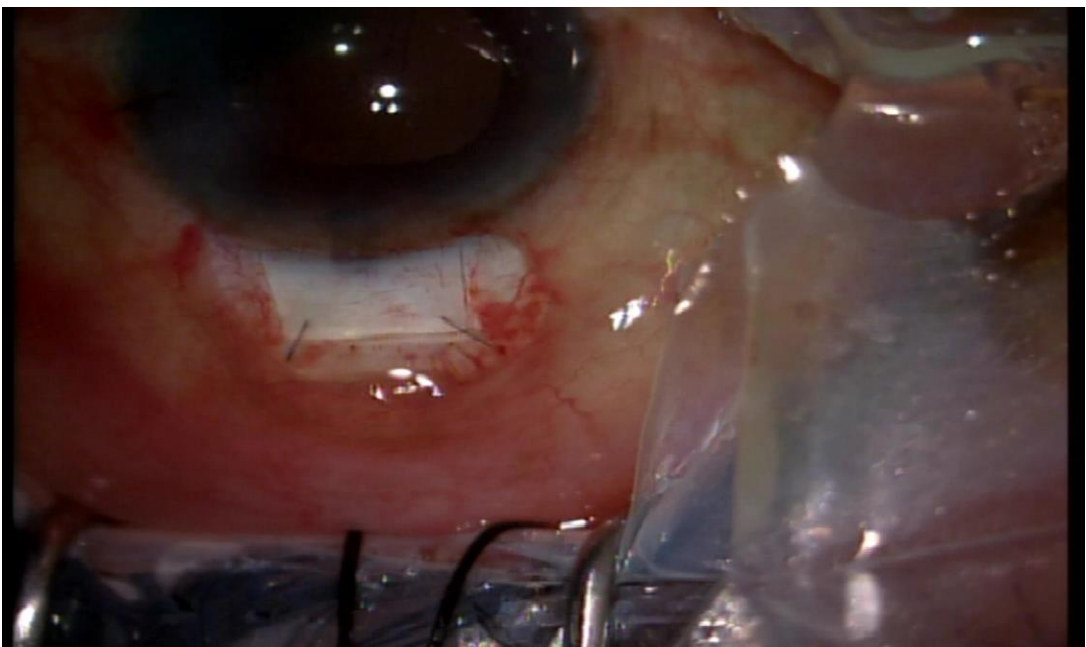

Figure 4.9. Conjunctival closure with 8-0 Vicryl sutures

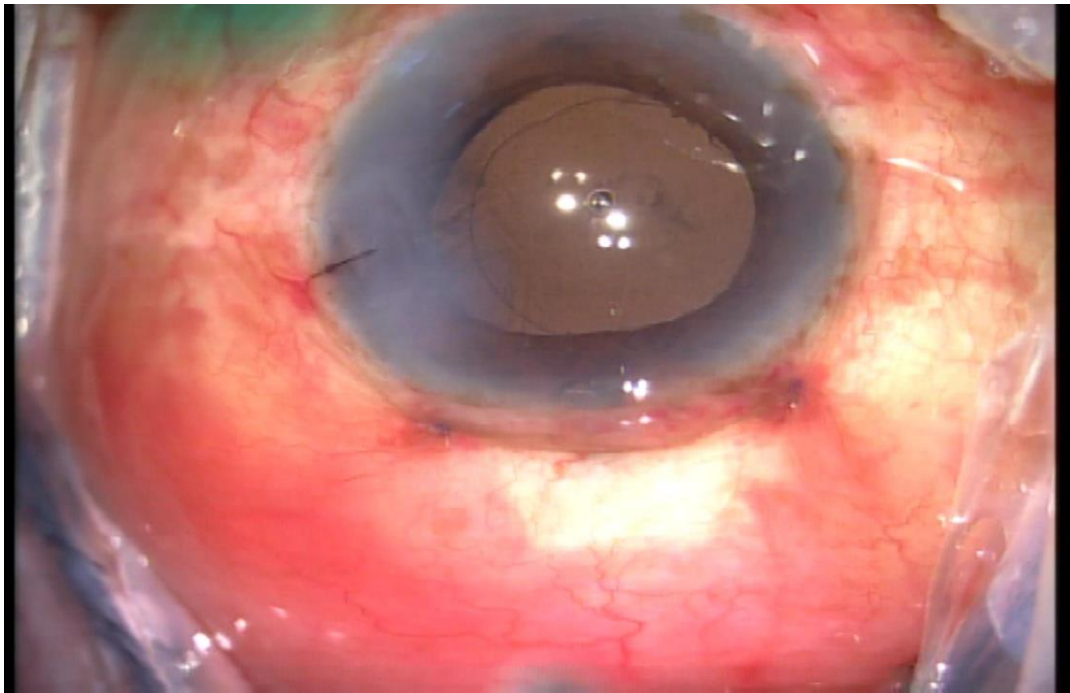

Figure 4.10. Good bleb at Postop day 1

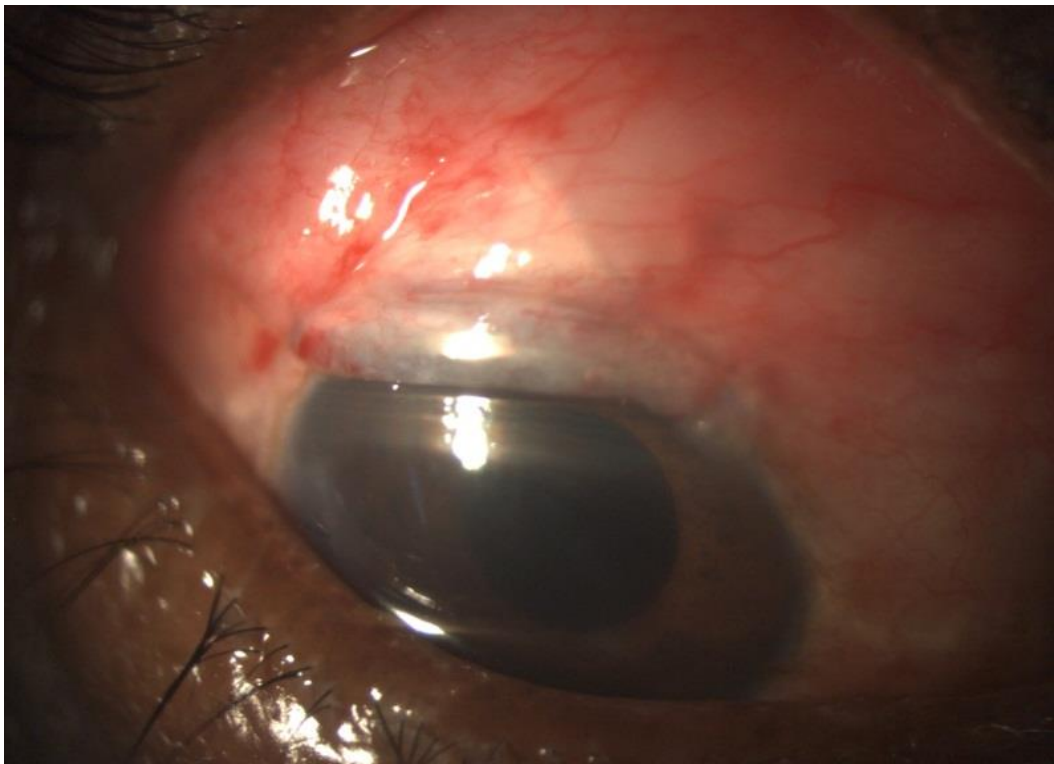

Figure 4.11. Good bleb at 2 weeks postop



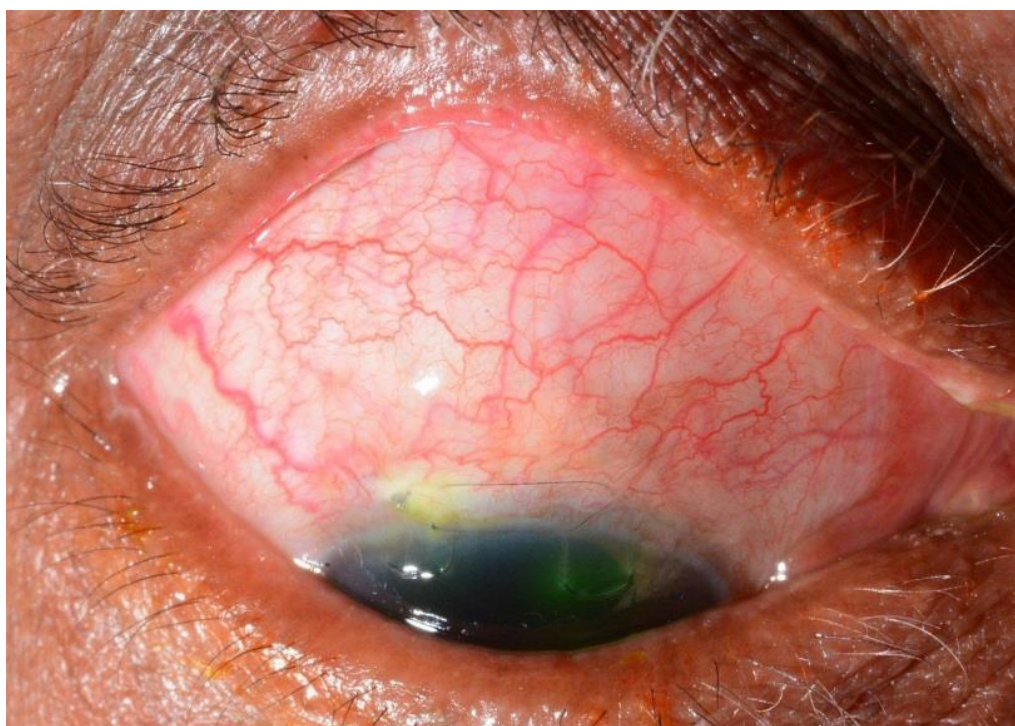

Figure 4.12. Well-functioning bleb at 1 month



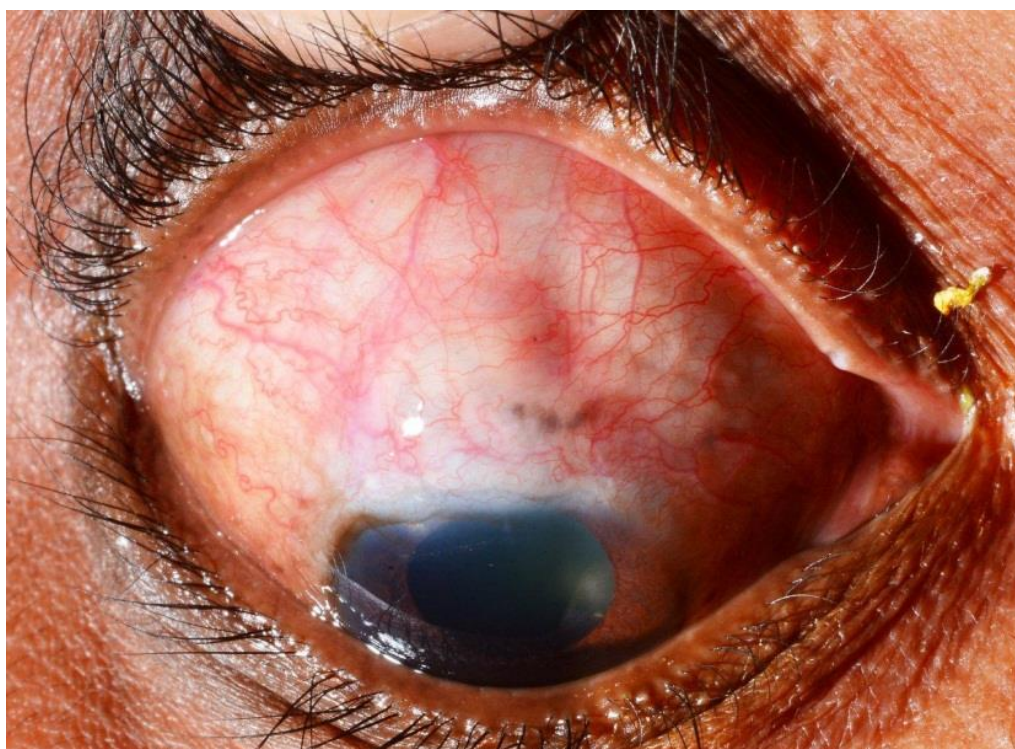

RESULTS

Over a one year recruitment period from January to December 2016 a total of 109 eyes of 109 patients were recruited who satisfied the inclusion and exclusion criteria. Of the total number recruited, 7 cases were lost to follow-up. The rest 102 patients were observed for a minimum period of 6 months from date of surgery for signs of bleb failure or fibrosis. The results and observations of our study has been shown in the following tables and their corresponding graphs.

Demographic details

Age distribution

Most patients in our study population (47.7%) were in the 6th and 7th decade of life. The mean (SD) age of patients in the PG analogue group was 62.9 (7.8) years and Non PG analogue group was 65.8 (9.5) years which was not statistically significant ($p = 0.096$).

Table 5.1

Age distribution	PG Group		Non PG Group	
	No	%	No	%
Up to 50 yrs	3	7.1	6	9.0
51 – 60 yrs	10	23.8	13	19.4
61 – 70 yrs	25	59.5	27	40.3
71 – 80 yrs	2	4.8	16	23.9
Above 80 yrs	2	4.8	5	7.5
Total	42	100.0	67	100.0
Range	45 – 81 yrs		45 – 82 yrs	
Mean	62.9		65.8	
SD	7.8		9.5	
‘p’	0.096 Not Significant			

Figure 5.1



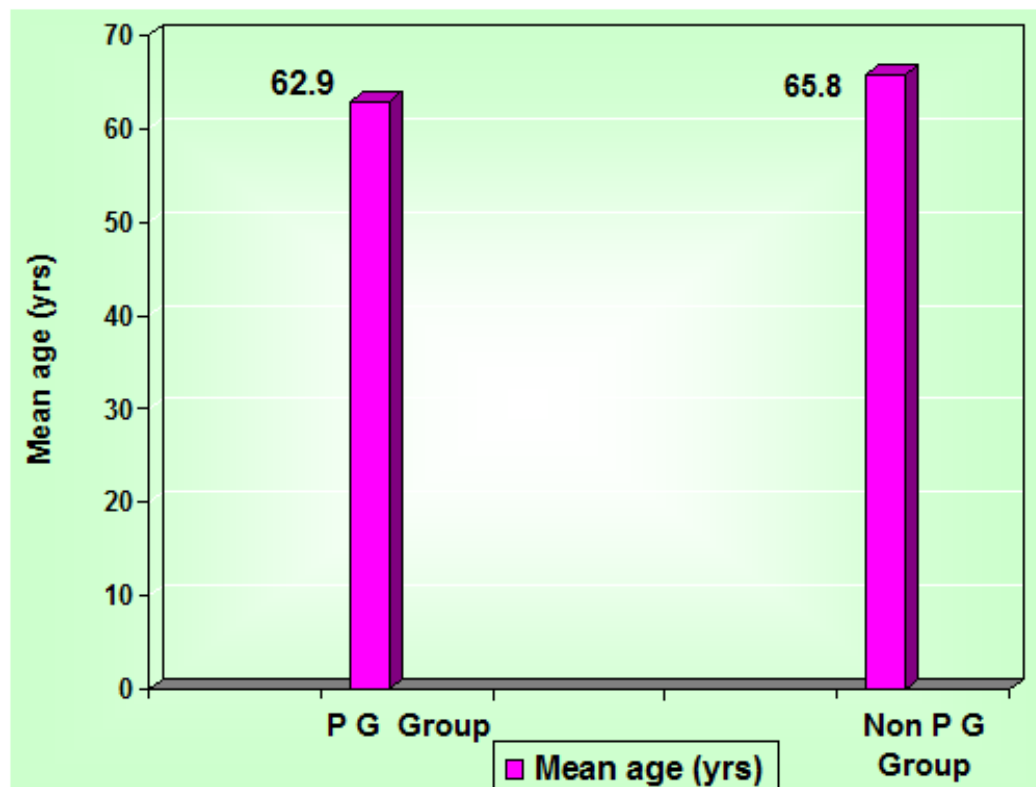

Sex distribution

Males formed the majority with 62.3%. Among those in the PG analogue group 66.7% were males while in the Non PG analogue group 59.7% were males. No statistically significant co-relation was found. (p=0.598).

Table 5.2

Sex	No of Cases in			
	PG Group		Non PG Group	
	No	%	No	%
Male	28	66.7	40	59.7
Female	14	33.3	27	40.3
‘p’	0.598 Not Significant			

Figure 5.2



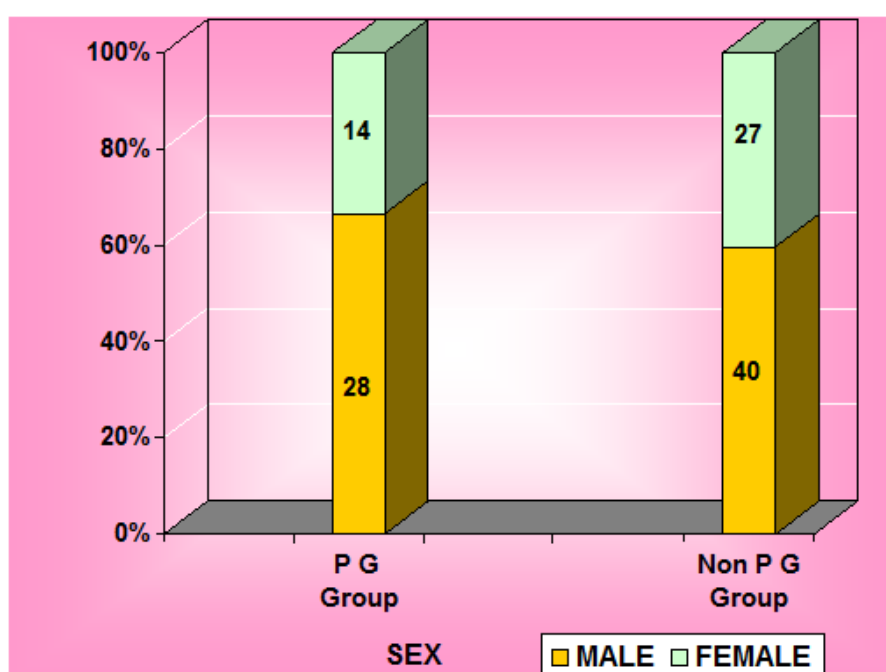

Diagnosis

Among the total number of cases 87 (79.8%) had Primary open angle glaucoma while 22 patients were diagnosed with Pseudoexfoliation glaucoma. Among the PG analogue group 81% had POAG while among the Non PG analogue group it was 79.1% with POAG.

Table 5.3

Diagnosis	No of Cases in			
	PG Group		Non PG Group	
	No	%	No	%
POAG	34	81.0	53	79.1
PXFG	8	19.0	14	20.9
'p'	0.991 Not Significant			

Figure 5.3



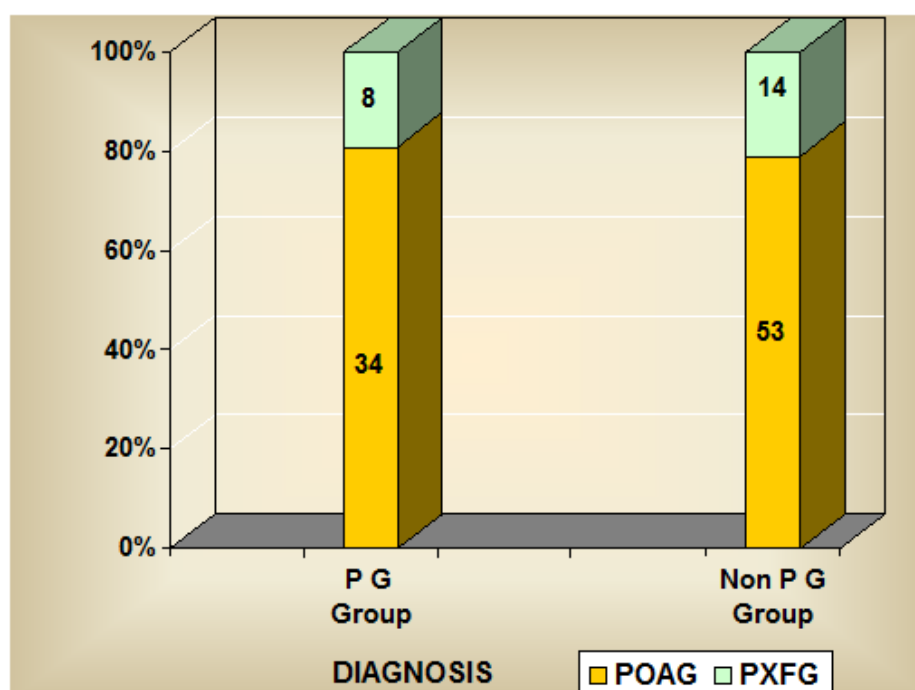

Drug Category

42 patients were in the PG analogue group while 67 were in the Non-PG analogue group. (Table 5.4) Among the PG analogue group 90.5% were on combination therapy while 50.7% were combination therapy in the Non-PG analogue group.

Table 5.4

Drug Category	PG Group		Non PG Group	
	No	%	No	%
Single drug PG Analogue	4	9.5	-	-
Single drug Non PG Analogue	-	-	33	49.3
Multidrug PG Analogue	38	90.5	-	-
Multidrug Non PG Analogue	-	-	34	50.7
Total	42	100.0	67	100.0

Figure 5.4



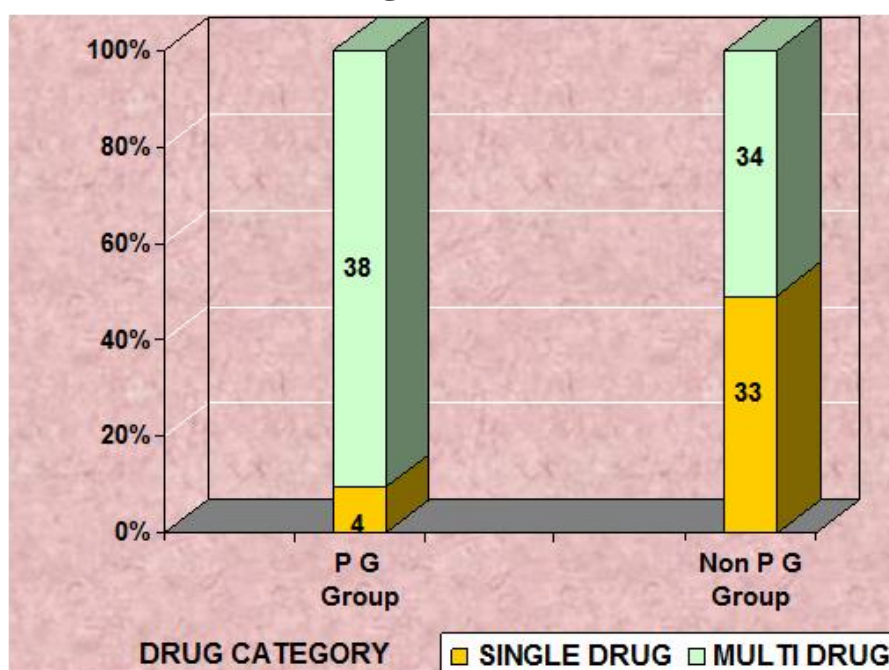

Duration of therapy till surgery

Mean duration of drug use was higher in the PG analogue group 46.4 months (SD 42.7months) compared to the Non PG analogue group 14.2 months (SD 14.1 months) which was statistically significant. ($p < 0.001$).

Table 5.5

Duration of Drug Use	PG Group		Non PG Group	
	No	%	No	%
< 6 months	8	19.0	28	41.8
6 – 12 months	7	16.7	16	23.9
1 – 5 yrs	14	33.3	23	34.3
Above 5 yrs	13	31.0	-	-
Range	3 – 144 months		2 – 60 months	
Mean	46.4 months		14.2 months	
SD	42.7 months		14.1 months	
‘p’	<0.001 Significant			

Figure 5.5



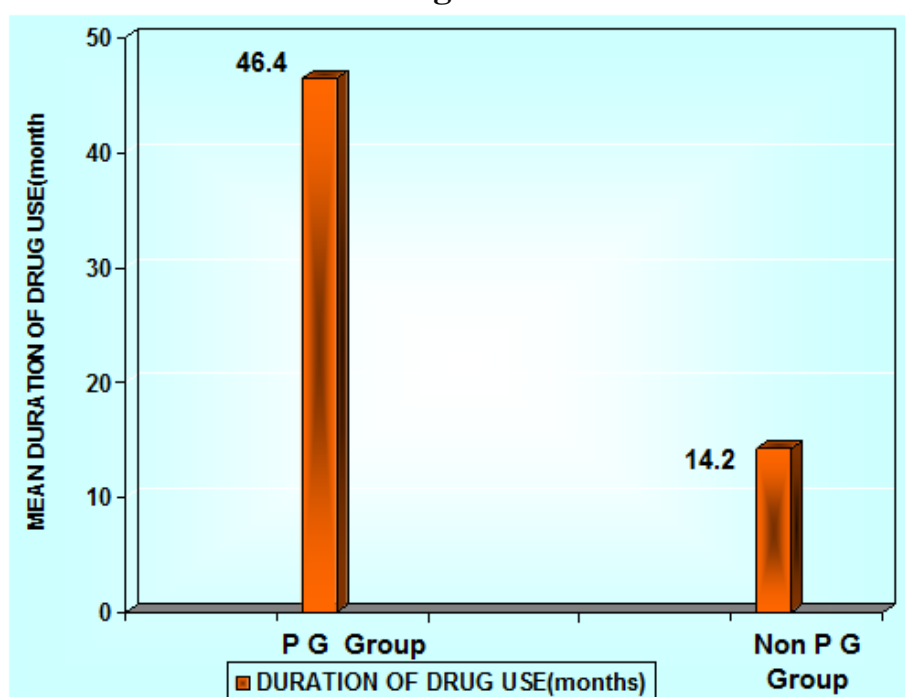

Exposure to PG analogue

Among those in the PG analogue group, the mean exposure to prostaglandin analogues was 40.4 months with a SD of 42.3 months.

Table 5.6

PG Analogue exposure	No of Cases in PG Group	
	No	%
< 6 months	12	28.6
6 – 12 months	7	16.7
1 – 5 yrs	11	26.2
Above 5 yrs	12	28.6
Total	42	100.0
Range	0 – 144 months	
Mean	40.4 months	
SD	42.3 months	

Figure 5.6



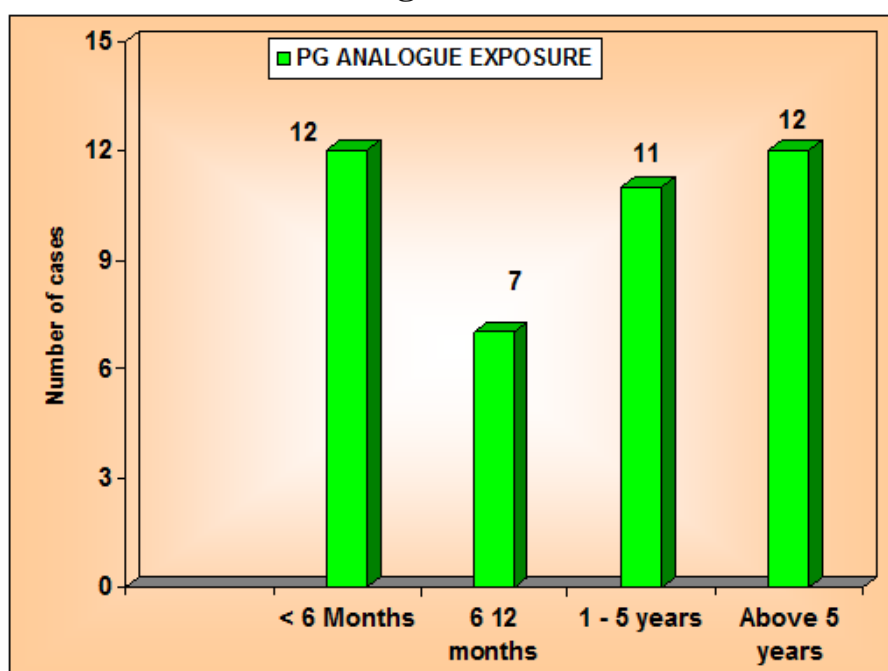

Intraocular Pressure

At pre-operative period, Mean (SD) IOP was 18.1(\pm 7) mmHg in PG analogue group and 18.1(4.5) mmHg in Non-PG analogue group which was found to be statistically significant ($p < 0.001$) (Table 5.7). At end of 6 months, IOP decreased to 15.0(\pm 5.2) mmHg in PG analogue group and 13.3(3.6) mmHg in Non-PG analogue group. Statistically significant difference between the groups was seen at 1 month ($p=0.037$) and 3 month ($p=0.003$) follow-ups postoperatively. Final IOP however was lower in Non-PG analogue group compared to PG-analogue group though without statistical significance ($P=0.051$) (Table 5.8)

Table 5.7

Period	I O P	
	Mean	S.D.
Pre operative	18.11	5.57
Post Operative	13.88	4.3
‘p’	< 0.001 Significant	

Table 5.8

Period	IOP (mm/Hg)				‘p’	Significance
	PG Group		Non PG Group			
	Mean	SD	Mean	SD		
Pre operative.	18.1	7.0	18.1	4.5	0.983	Not Significant
2 weeks follow up	16.7	5.6	16.5	5.7	0.88	Not Significant
1 month follow up	16.7	6.2	14.5	4.6	0.037	Significant
3 months follow up	16.9	7.7	13.7	4.0	0.007	Significant
6 months follow up	15.0	5.2	13.3	3.6	0.051	Not Significant

Figure 5.7



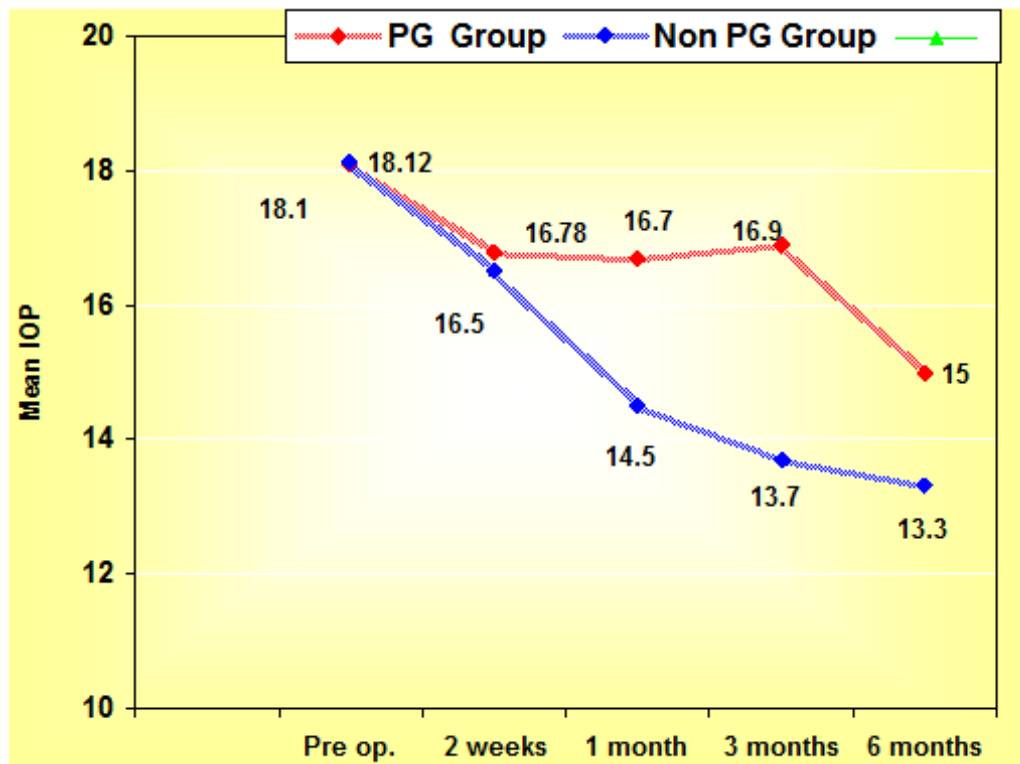

Visual acuity

Table 5.9 shows the results of visual acuity recorded in the pre-operative visit and on post-operative follow up (2 weeks, 1 month, 3 months and 6 months) Mean visual acuity between PG group and non PG group showed no statistically significant difference in each visit ($p>0.05$). Statistically significant difference was seen between the preoperative and postoperative visual acuity as shown in Table 5.10.

Table 5.9

Period	BCVA – Log MAR				‘p’	Significance
	PG Group		Non PG Group			
	Mean	SD	Mean	SD		
Pre-operative.	0.57	0.29	0.6	0.3	0.613	Not Significant
2 weeks follow up	0.112	0.149	0.149	0.188	0.342	Not Significant
1 month follow up	0.1	0.138	0.11	0.187	0.755	Not Significant
3 months follow up	0.086	0.127	0.11	0.193	0.501	Not Significant
6 months follow up	0.08	0.125	0.1	0.182	0.5	Not Significant

Figure 5.8

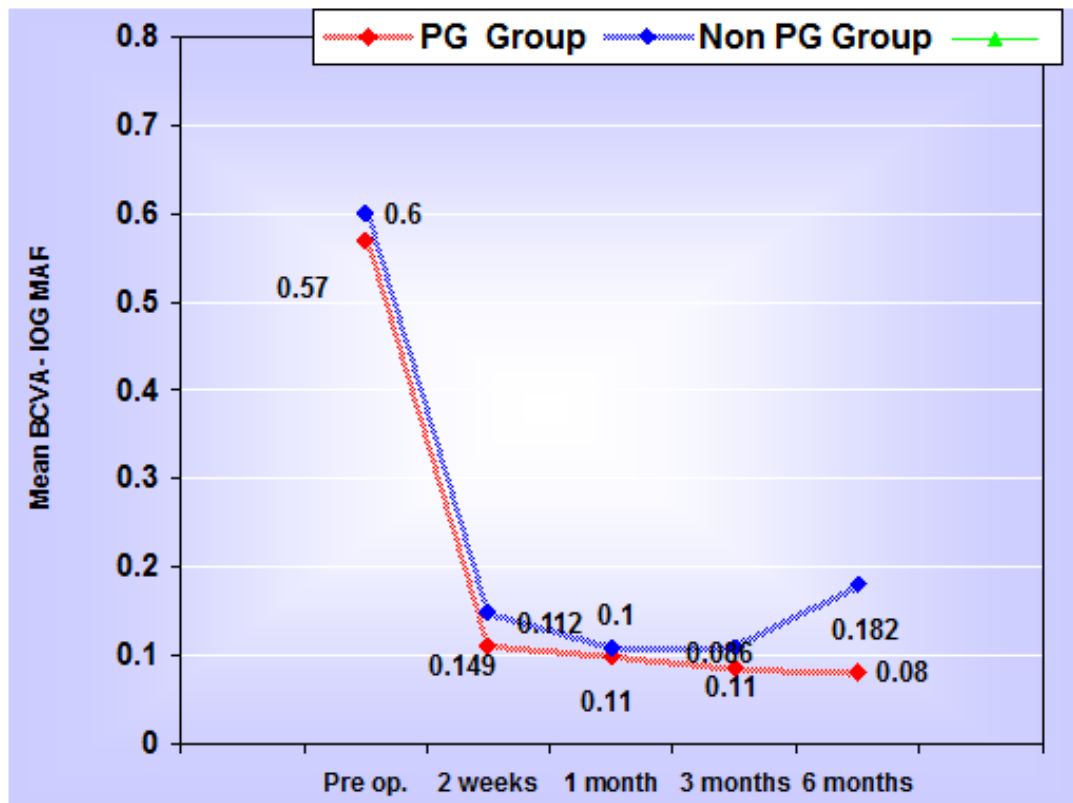

Table 5.10

Period	Visual acuity	
	Mean	S.D.
Pre-operative	0.71	1.42
Post-Operative	0.09	0.164
'p'	< 0.001 Significant	

Post-Operative Medications

Table 5.11 shows the number of postoperative antiglaucoma medications needed in both groups for control of Intraocular pressure. No statistically significant difference was found, however at 3 month and 6 months follow-up, patients on the PG analogue group required slightly higher number of medications.

Table 5.11

Number of medications at	Category				‘p’
	P G		NON PG		
	Mean	S.D.	Mean	S.D.	
2 weeks	0.048	0.309	0.03	0.172	0.7 Not Significant
1 month	0.128	0.469	0.179	0.548	0.629 Not Significant
3 months	0.528	0.941	0.185	0.556	0.051 Not Significant
6 months	0.694	1.064	0.409	0.803	0.131 Not Significant

Final visit medication

At the final follow up of 102 cases , 23 cases (63.89%) in the PG analogue group did not require any additional glaucoma medications, in 5 cases (13.89%) one anti-glaucoma medication was added to control the IOP, 8 cases (22.2%) required 2 or more anti-glaucoma medications to control the IOP. In the non PG analogue group 50 cases (75.76%) did not require any additional glaucoma medications, in 7 cases (10.61%) one anti-glaucoma medication was required to control the IOP and the rest 9 cases (13.63%) required 2 or more anti-glaucoma agents for IOP control. No statistically significant co-relation was found, the number of postop medications needed postoperatively was higher for the PG analogue group.

Table 5.12

	Number of Antiglaucoma medications			
Category	0	1	2 or more	
PG analogue	23	5	8	36 (35.3%)
Non PG analogue	50	7	9	66 (64.7%)
Total	73(71.6%)	12(11.8%)	17(16.7%)	102

Complications

Intraoperative complications encountered included one case of PCR with vitreous disturbance during phacoemulsification and one case of cheese wiring of the scleral flap during suturing. Both cases were managed well and did not have any significant sequelae and therefore not included under failure. Bleb needling with 5-FU(5mg/0.1ml) was done in 9 cases with 5 cases being done at 3 months postop. 5 cases were in PG analogue group and 4 cases in non-PG analogue group. There were no cases of bleb related infections or endophthalmitis in the study population. One patient in the PG analogue group underwent resurgery with glaucoma drainage device implantation (AADI) for failed surgery.

Surgical Outcome

Table 5.13 shows the surgical outcomes after 6 months among the PG and non PG analogue group. Though no statistically significant difference was found, the chances of successful filtration surgery were higher among the Non PG group compared to the PG analogue group.

Table 5.13

Outcome	Cases			
	PG Group		Non PG Group	
	No	%	No	%
Complete Success	21	50.0	48	71.6
Qualified Success	14	33.3	17	25.4
Failure	1	2.4	1	1.5
Complete Failure	-	-	-	-
Lost to follow up	6	14.3	1	1.5
'p'	0.206 Not Significant			

Figure 5.9



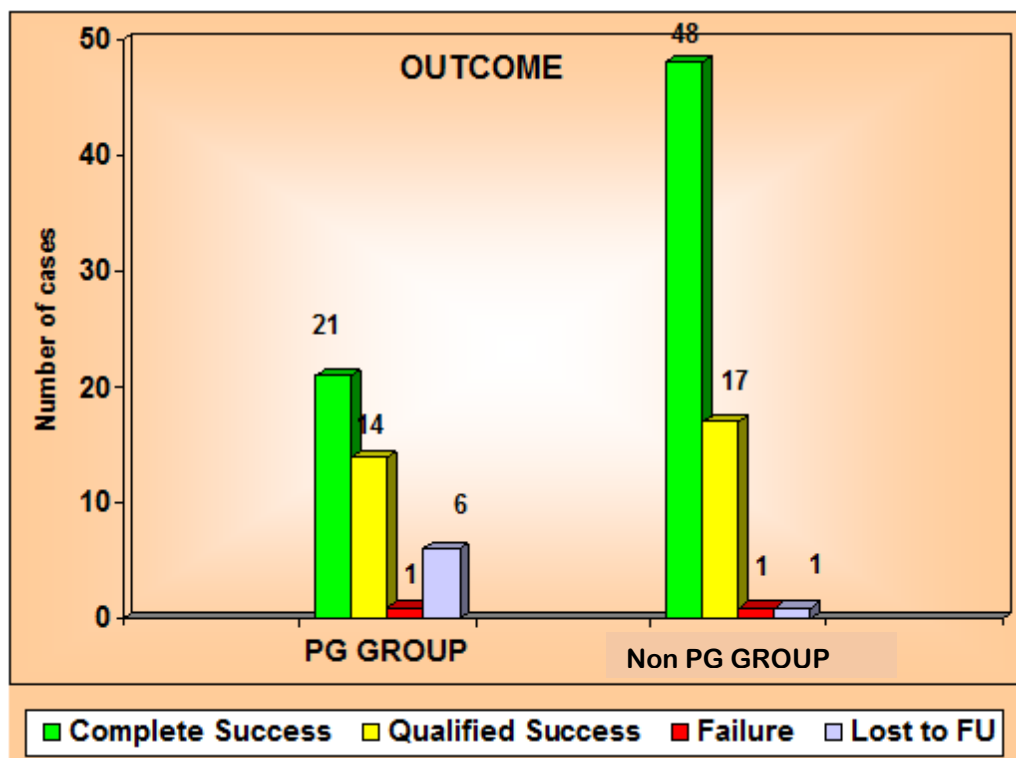

No statistically significant correlation was seen between diagnosis or total duration of preoperative medications with outcome as shown in Table 5.14 and Table 5.15.

Table 5.14

Diagnosis	Outcome			
	Success		Failure	
	No	%	No	%
POAG	53	65.4	28	24.6
PXFG	16	76.2	5	23.8
‘p’	0.498 Not Significant			

Table 5.15

Outcome	Total duration of drugs pre-operatively(months)	
	Mean	S.D.
Complete Success	22.1	28.9
Qualified Success	36.4	36.0
Failure	5.5	3.5
Complete Failure	-	-
Lost to follow up	7.7	7.2
‘P’	0.095 Not significant	

Histopathology – Conjunctival Analysis

Table 5.16 shows the results following histopathological analysis of 22 specimens. Though there was no statistical significance, the numbers of goblet cells and plasma cells were more in the PG analogue group while the number of mast cells were more in the non PG analogue group suggestive of more subclinical inflammation and fibrosis potential in the non PG analogue group.

Table 5.16

	PG. Group		Non PG Group		'p'
	Mean	S.D.	Mean	S.D.	
G.C.	1.63	2.41	0.28	0.4	0.069 Not significant
IELC	2.22	1.43	3.37	2.81	0.288 Not significant
SELC	8.75	6.5	8.28	5.8	0.859 Not significant
Mast Cells	1.72	1.31	1.92	1.46	0.742 Not significant
Plasma Cells	1.27	2.99	0.03	0.1	0.165 Not significant

Figure 5.10

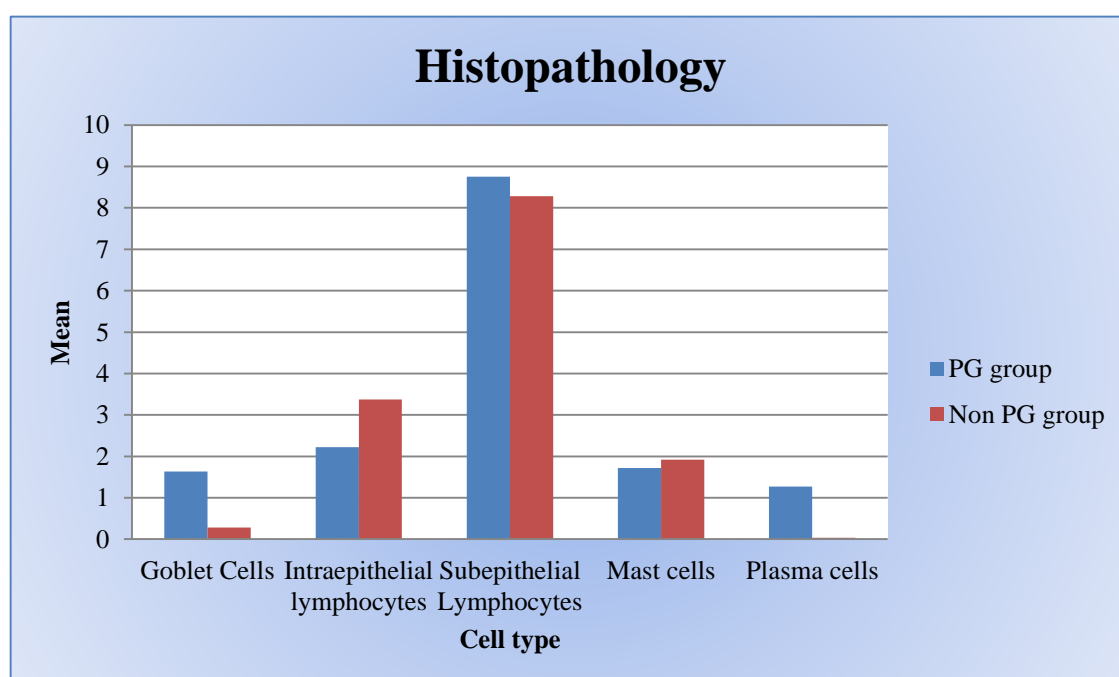

Figure 5.11. Stroma with increased mast cells and fibrosis

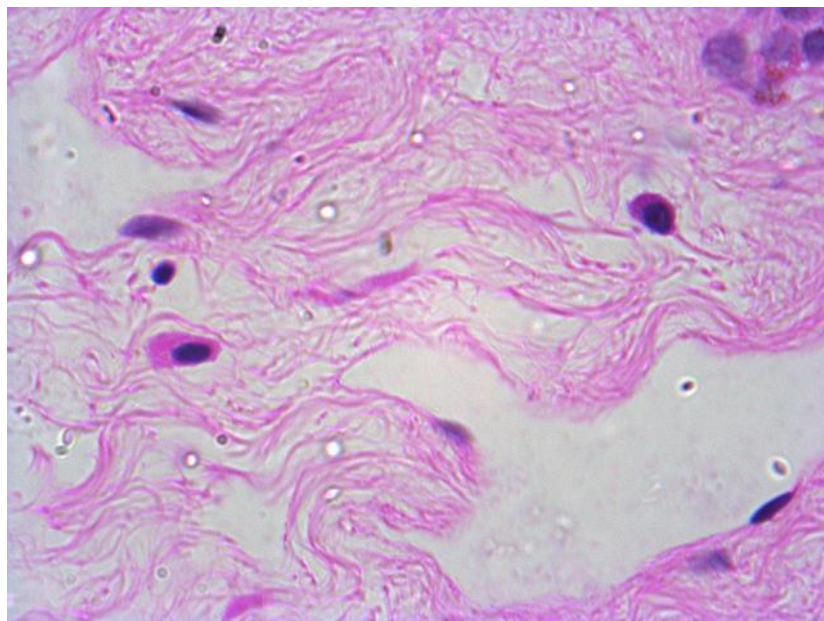

Figure 5.12. Inflammatory epithelium and stroma with increased epithelial and subepithelial lymphocytes

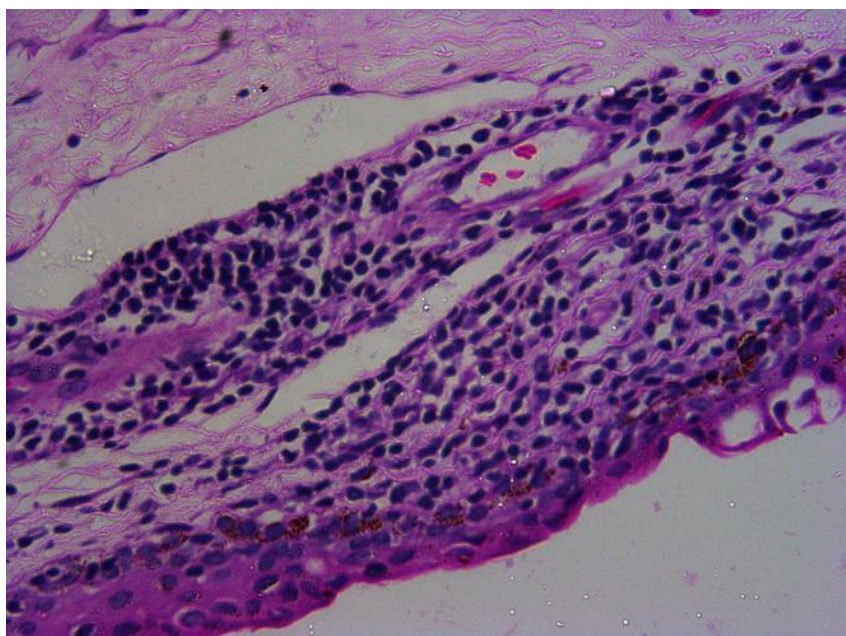

Figure 5.13. Epidermadised epithelium with reduced goblet cells

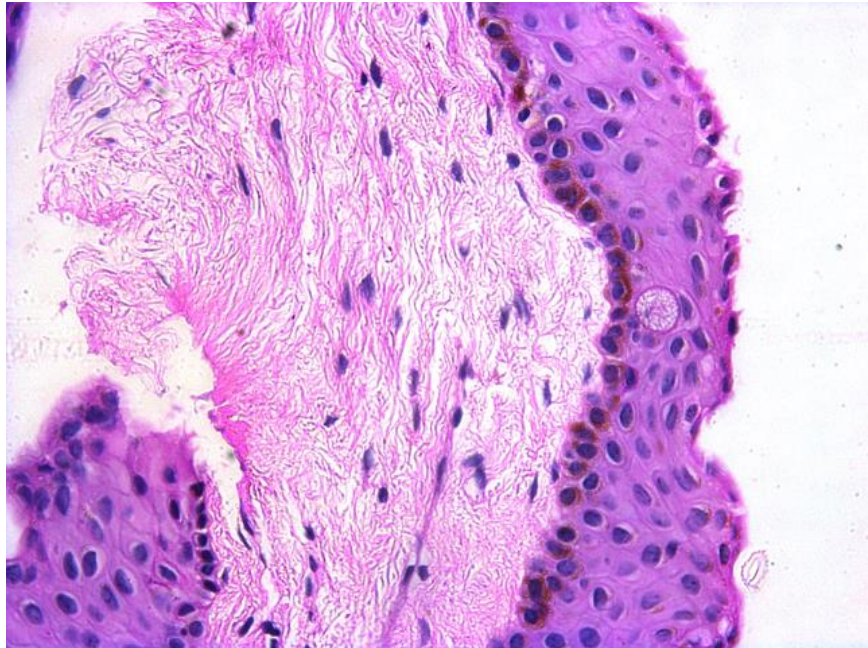

Figure 5.14. Fibrotic stroma with increased mast cells

Inlet showing degranulating mast cell



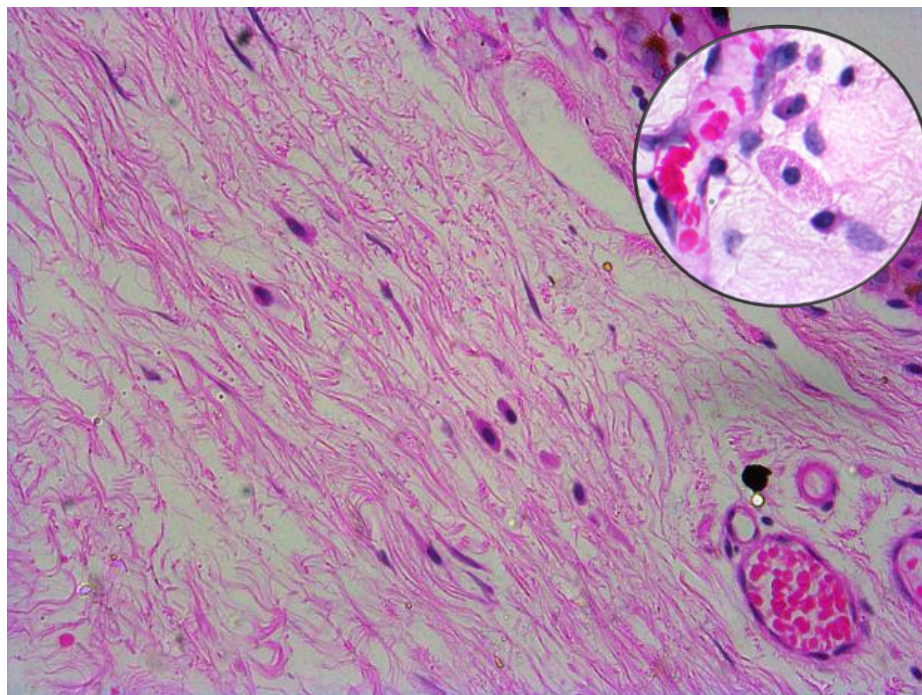

Conjunctival analysis and Surgical outcomes

Table 5.17 shows the surgical outcomes among the patients who underwent conjunctival biopsies. Though no statistically significant correlation was found between the cell count and surgical outcome, sub-epithelial lymphocytes, mast cells and plasma cells were shown to be lesser among patients with successful surgical outcomes after 6 months.

Table 5.17

	Outcome						
	Success		Qualified success and Failure		Lost to follow up		'p'
	Mean	S.D.	Mean	S.D.	Mean	S.D.	
G.C.	1.06	2.27	0.81	1.02	0.44	0.19	0.865 Not significant
IELC	2.52	1.76	3.71	2.94	1.67	1.86	0.391 Not significant
SELC	6.57	4.12	12.9	7.69	5.89	2.14	0.052 Not significant
Mast Cells	1.76	1.14	2.05	1.93	1.56	1.02	0.862 Not significant
Plasma Cells	0.08	0.29	1.57	3.59	0.33	0.58	0.321 Not significant

DISCUSSION

The main goal of glaucoma filtration surgery is to achieve a good functioning bleb with less complications and adequate reduction in intraocular pressure. An ideal bleb should be diffuse, with minimal elevation, relatively avascular with conjunctival microcysts. Many factors play a role in achieving this outcome. The most important being, the wound healing process in the conjunctival tissue which is greatly influenced by the degree of subconjunctival inflammation and fibrosis as shown in most previous studies. One of the main factors linked with an increase in failure rates is use of preoperative medications.

In our study of 109 eyes of 109 patients, 87 were POAG while the rest had pseudoexfoliation glaucoma. Forty two patients had received PG analogues prior to surgery while the rest 67 patients were on other antiglaucoma agents such as beta-blockers, carbonic anhydrase inhibitors and α -adrenergic agonists.

The pre-operative characteristics were comparable in both the groups with respect to the age, sex, pre op IOP and visual acuity.

With respect to the duration of therapy prior to surgery, PG analogue group had a significantly higher mean duration of use compared to the non PG analogue group.

Post-operative mean visual acuity between PG and Non PG analogue group showed no statistically significant difference in each visit ($P>0.05$). In each group, pre-operative and Final follow-up showed statistically significant improvement in visual acuity ($P<0.001$).

The post-operative IOP reduction was significant at the end point in both the groups. The IOP reduction in the PG and Non PG group did not show any statistically significant difference in the initial and final follow-ups. These however did show a statistically significant difference at the 1 month and 3 month visits with PG analogue group recording higher IOP reading as compared to the non PG analogue group ($p<0.05$)

Intraoperative complications were seen in only 2 cases with one case of Posterior capsular rent occurring during phacoemulsification and another case of cheese wiring of the scleral flap while suturing. While the former had successful surgical outcome, the latter required bleb needling postoperatively for bleb fibrosis.

50% of the PG analogue group and 71.6% of the Non PG analogue group had complete success while 33.33% of the PG group and 25.4% of the Non PG analogue group had qualified success. Failure was seen in only 2 cases with one needing resurgery with glaucoma drainage device for IOP control while another had unexplained reduced visual acuity postoperatively despite IOP control. Although there was no statistically

significant difference between the 2 groups the chance of surgical success was slightly higher in the non PG analogue group.

Previously conducted clinical and experimental studies have provided strong evidence that chronic use of antiglaucoma medications can induce ocular surface changes resulting in discomfort, inflammation, tear film instability and subconjunctival fibrosis which have been shown to be directly proportional to the duration of treatment and the type of medication used.(103,124,130–132)

Sherwood et was one of the first to prove this by comparing the conjunctiva of patients who underwent primary surgery compared to those who were treated with topical medications prior to surgery and was able to show beyond doubt that medical therapy prior to surgery increases the number of tissue inflammatory cells and thus enhance the risk of external bleb scarring post filtration surgery. He showed a significant increase in the number of macrophages, lymphocytes, fibroblasts, and mast cells in both the substantia propria of the conjunctiva and the Tenon's capsule of patients who had received long-term topical antiglaucoma medication. The drawback however was the low number of samples and that the type of medication used was not taken into consideration. Also currently used drugs like beta-blockers or

prostaglandin analogues were not available back then and hence this study.(22)

Similar reports were also given by Lavin et al and Longstaff et al which noted long term use of topical antiglaucoma medications as a significant risk factor for surgical failure.(21,23)

Our study most closely resembles the series of published literature by Broadway et al who studied the antiglaucoma agent induced conjunctival changes, outcomes of surgery and effects of reversal of those conjunctival changes by topical steroids.(56) However as prostaglandin analogues have made their entry to the arsenal only recently, little information is available about their influence. Russ et al compared the effects of prostaglandin analogues and timolol maleate in the rabbit conjunctiva and demonstrated that timolol induced more severe changes as compared to prostaglandin analogues which could be the consequence of enhanced fibroblast activity. They also reported increased goblet cell count in patients treated with prostaglandin analogues, a change not seen with timolol.(115,133) Terai et al who compared the effect of timolol and latanoprost on the human conjunctiva found the latanoprost treated group to have lesser inflammatory reaction than the timolol group. The study also found an up regulation of CD68 antibodies, an indicator for acute and chronic inflammation, among the timolol group and concluded that

latanoprost therapy might have a more favourable effect on the outcome of trabeculectomy. (116) Similarly in our study we found an increase in goblet cells among the PG analogue group and increase in mast cells in the non PG analogue group though there was no statistical significance. This is in accordance to other studies by Sherwood et al, Baudouin et al and Herreras et which demonstrated that timolol may induce a drop in goblet cells and crystallization pattern associated with keratoconjunctivitis sicca.(124,134)

Similar conclusions were also made by Pisella et al who compared in vitro and in vivo effects and showed while unpreserved formulations were definitely better, preserved latanoprost caused less toxicity than preserved timolol and may acutally have a protective effect against the toxicity caused by BAK.(117)

Thus in our study while there was no statistically significant difference in surgical outcomes between the 2 groups, the postoperative intraocular pressures were found to be higher in the PG analogue group. Interestingly the conjunctival biopsies did show higher goblet cell counts in the PG group, the subclinical inflammation was found to be higher among the Non PG analogue group even though the mean duration of treatment was found to be significantly higher in the PG analogue group.

Limitations and Recommendations

The limitations of our study were

1. Short follow-up period
2. Involvement of multiple surgeons.
3. Inclusion of both POAG and Pseudoexfoliation glaucoma which could influence the outcome of surgery
4. No specific preoperative drug protocol.
5. Effects of preservative used was not taken into consideration
6. Not a randomised control trial
7. Significant difference in the duration of medical treatment between the 2 groups
8. Insufficient or inadequate biopsy specimens

Recommendations

A single surgeon, randomised control trial with preservative free medications, longer follow-up period and standard preoperative regimen comparing the different PG analogues will be able to throw further light into the outcomes of surgery in these patients.

CONCLUSION

To conclude, in our study, we have found that while different drugs and the duration of use do influence the outcome of filtration surgery, there is no statistically significant difference in outcomes after preoperative use of prostaglandin analogues as compared with other agents. In accordance with previous studies, histopathologically, the conjunctival changes induced by prostaglandin analogues were more favourable to better surgical outcomes as compared with aqueous suppressants. The postoperative intraocular pressure reduction postoperatively however was found to be lesser and statistically significant at 1 and 3 month follow-ups for the Non PG analogue group compared to PG analogue group. A randomised controlled trial with longer follow-up and lesser confounding factors is necessary to put this debate to rest.

ANNEXURE

BIBLIOGRAPHY

1. Resnikoff S, Pascolini D, Etya 'ale D, Kocur I, Pararajasegaram R, Pokharel GP, et al. Global data on visual impairment in the year 2002 Policy and Practice. Bull World Health Organ. 2004;82(11).
2. George R, Ve RS, Vijaya L. Glaucoma in India: estimated burden of disease. J Glaucoma [Internet]. 2010;19(6):391–7. Available from: <http://www.ncbi.nlm.nih.gov/pubmed/20711029>
3. Jacob A, Thomas R, Koshi SP, Braganza A, Muliyl J. Prevalence of primary glaucoma in an urban south Indian population. Indian J Ophthalmol [Internet]. Medknow Publications and Media Pvt. Ltd.; 1998 Jun [cited 2016 Dec 27];46(2):81–6. Available from: <http://www.ncbi.nlm.nih.gov/pubmed/9847479>
4. Dandona L, Dandona R, Mandal P, Srinivas M, John RK, McCarty CA, et al. Angle-closure glaucoma in an urban population in southern India. The Andhra Pradesh eye disease study. Ophthalmology [Internet]. 2000 Sep [cited 2016 Dec 27];107(9):1710–6. Available from: <http://www.ncbi.nlm.nih.gov/pubmed/10964834>
5. Dandona L, Dandona R, Srinivas M, Mandal P, John RK, McCarty CA, et al. Open-angle glaucoma in an urban population in southern India: the Andhra Pradesh eye disease study. Ophthalmology [Internet]. 2000 Sep [cited 2016 Dec 27];107(9):1702–9. Available from: <http://www.ncbi.nlm.nih.gov/pubmed/10964833>
6. Raychaudhuri A, Lahiri SK, Bandyopadhyay M, Foster PJ, Reeves BC, Johnson GJ. A population based survey of the prevalence and types of glaucoma in rural West Bengal: the West Bengal Glaucoma Study. Br J Ophthalmol. 2005;89:1559–64.

7. Ramakrishnan R, Nirmalan PK, Krishnadas R, Thulasiraj R., Tielsch JM, Katz J, et al. Glaucoma in a rural population of southern India. *Ophthalmology* [Internet]. 2003 Aug [cited 2016 Dec 28];110(8):1484–90. Available from: <http://www.ncbi.nlm.nih.gov/pubmed/12917161>
8. Casson RJ, Chidlow G, Wood JP, Crowston JG, Goldberg I. Definition of glaucoma: clinical and experimental concepts. *Clin Experiment Ophthalmol* [Internet]. 2012;40(4):341–9. Available from: <http://doi.wiley.com/10.1111/j.1442-9071.2012.02773.x>
9. Dielemans I, Vingerling JR, Wolfs RC, Hofman A, Grobbee DE, de Jong PT. The prevalence of primary open-angle glaucoma in a population-based study in The Netherlands. The Rotterdam Study. *Ophthalmology* [Internet]. 1994 Nov [cited 2017 Jan 1];101(11):1851–5. Available from: <http://www.ncbi.nlm.nih.gov/pubmed/7800368>
10. Weih LM, Nanjan M, McCarty CA, Taylor HR. Prevalence and predictors of open-angle glaucoma: results from the visual impairment project. *Ophthalmology* [Internet]. 2001 Nov [cited 2017 Jan 1];108(11):1966–72. Available from: <http://www.ncbi.nlm.nih.gov/pubmed/11713063>
11. Le A, Mukesh BN, McCarty CA, Taylor HR. Risk factors associated with the incidence of open-angle glaucoma: the visual impairment project. *Invest Ophthalmol Vis Sci* [Internet]. 2003 Sep [cited 2017 Jan 1];44(9):3783–9. Available from: <http://www.ncbi.nlm.nih.gov/pubmed/12939292>
12. The effectiveness of intraocular pressure reduction in the treatment of normal-tension glaucoma. Collaborative Normal-Tension

- Glaucoma Study Group. Am J Ophthalmol [Internet]. 1998 Oct [cited 2017 Jan 1];126(4):498–505. Available from: <http://www.ncbi.nlm.nih.gov/pubmed/9780094>
13. Kass MA, Hart WM, Gordon M, Miller JP. Risk factors favoring the development of glaucomatous visual field loss in ocular hypertension. Surv Ophthalmol [Internet]. [cited 2017 Jan 1];25(3):155–62. Available from: <http://www.ncbi.nlm.nih.gov/pubmed/7008228>
 14. Leske MC, Heijl A, Hussein M, Bengtsson B, Hyman L, Komaroff E, et al. Factors for glaucoma progression and the effect of treatment: the early manifest glaucoma trial. Arch Ophthalmol (Chicago, Ill 1960) [Internet]. 2003 Jan [cited 2017 Jan 1];121(1):48–56. Available from: <http://www.ncbi.nlm.nih.gov/pubmed/12523884>
 15. Prum BE, Rosenberg LF, Gedde SJ, Mansberger SL, Stein JD, Moroi SE, et al. Primary Open-Angle Glaucoma Preferred Practice Pattern(®) Guidelines. Ophthalmology [Internet]. Elsevier; 2016 Jan [cited 2017 Jan 1];123(1):P41–111. Available from: <http://www.ncbi.nlm.nih.gov/pubmed/26581556>
 16. Lichter PR, Musch DC, Gillespie BW, Guire KE, Janz NK, Wren PA, et al. Interim clinical outcomes in the Collaborative Initial Glaucoma Treatment Study comparing initial treatment randomized to medications or surgery. Ophthalmology [Internet]. 2001 Nov [cited 2017 Jan 1];108(11):1943–53. Available from: <http://www.ncbi.nlm.nih.gov/pubmed/11713061>
 17. The Advanced Glaucoma Intervention Study (AGIS): 7. The relationship between control of intraocular pressure and visual field deterioration. The AGIS Investigators. Am J Ophthalmol [Internet].

2000 Oct [cited 2017 Jan 1];130(4):429–40. Available from:
<http://www.ncbi.nlm.nih.gov/pubmed/11024415>

18. Kanner E, Tsai JC. Glaucoma Medications. *Drugs Aging* [Internet]. Springer International Publishing; 2006 [cited 2017 Sep 30];23(4):321–32. Available from:
<http://link.springer.com/10.2165/00002512-200623040-00005>
19. David C, Hitchings RA. Adverse Effects of topical Antiglaucoma medications II. The outcome of filtration surgery. 2011;
20. Hong S, Lee CS, Seo KY, Seong GJ, Hong YJ. Effects of topical antiglaucoma application on conjunctival impression cytology specimens. *Am J Ophthalmol* [Internet]. 2006;142(1):185–6.
21. Lavin MJ, Wormald RP, Migdal CS, Hitchings RA. The influence of prior therapy on the success of trabeculectomy. *Arch Ophthalmol* (Chicago, Ill 1960) [Internet]. 1990 Nov [cited 2016 Dec 31];108(11):1543–8. Available from:
<http://www.ncbi.nlm.nih.gov/pubmed/2244836>
22. Sherwood MB, Grierson I, Millar L, Hitchings RA. Long-term morphologic effects of antiglaucoma drugs on the conjunctiva and Tenon's capsule in glaucomatous patients. *Ophthalmology*. 1989;96(3):327–35.
23. Longstaff S, Wormald RP, Mazover A, Hitchings RA. Glaucoma triple procedures: efficacy of intraocular pressure control and visual outcome. *Ophthalmic Surg* [Internet]. 1990 Nov [cited 2016 Dec 31];21(11):786–93. Available from:
<http://www.ncbi.nlm.nih.gov/pubmed/2270164>

24. Smelser GK. Electron microscopy of a typical epithelial cell and of the normal human ciliary process. *Trans Am Acad Ophthalmol Otolaryngol* [Internet]. [cited 2017 Jan 1];70(5):738–54. Available from: <http://www.ncbi.nlm.nih.gov/pubmed/5970711>
25. Tormey JM. The ciliary epithelium: an attempt to correlate structure and function. *Trans Am Acad Ophthalmol Otolaryngol* [Internet]. [cited 2017 Jan 1];70(5):755–66. Available from: <http://www.ncbi.nlm.nih.gov/pubmed/5970712>
26. Goel M, Picciani RG, Lee RK, Bhattacharya SK. Aqueous Humor Dynamics: A Review. *Open Ophthalmol J*. 2010;4:52–9.
27. Richter CU. The Clinical Atlas of Glaucoma. *Arch Ophthalmol* [Internet]. American Medical Association; 1987 Jul 1 [cited 2017 Sep 30];105(7):900–900. Available from: <http://archophth.jamanetwork.com/article.aspx?articleid=636765>
28. FINE BS. OBSERVATIONS ON THE DRAINAGE ANGLE IN MAN AND RHESUS MONKEY: A CONCEPT OF THE PATHOGENESIS OF CHRONIC SIMPLE GLAUCOMA. A LIGHT AND ELECTRON MICROSCOPIC STUDY. *Invest Ophthalmol* [Internet]. 1964 Dec [cited 2017 Feb 27];3:609–46. Available from: <http://www.ncbi.nlm.nih.gov/pubmed/14238875>
29. Johnson DH, Yoshikawa K, Brubaker RF, Hodge DO. The effect of long-term medical therapy on the outcome of filtration surgery. *Am J Ophthalmol* [Internet]. 1994 Feb 15 [cited 2015 Dec 3];117(2):139–48. Available from: <http://www.ncbi.nlm.nih.gov/pubmed/8116740>

30. Mark HH. Aqueous Humor Dynamics in Historical Perspective. *Surv Ophthalmol* [Internet]. 2010 Jan [cited 2017 Sep 30];55(1):89–100. Available from: <http://www.ncbi.nlm.nih.gov/pubmed/19783023>
31. Brubaker RF. Flow of aqueous humor in humans [The Friedenwald Lecture]. *Invest Ophthalmol Vis Sci* [Internet]. 1991 Dec [cited 2017 Sep 30];32(13):3145–66. Available from: <http://www.ncbi.nlm.nih.gov/pubmed/1748546>
32. Izzotti A, Saccà SC, Cartiglia C, De Flora S. Oxidative deoxyribonucleic acid damage in the eyes of glaucoma patients. *Am J Med* [Internet]. 2003 Jun 1 [cited 2017 Jan 1];114(8):638–46. Available from: <http://www.ncbi.nlm.nih.gov/pubmed/12798451>
33. Chen JZ, Kadlubar FF. A new clue to glaucoma pathogenesis. *Am J Med* [Internet]. 2003 Jun 1 [cited 2017 Jan 1];114(8):697–8. Available from: <http://www.ncbi.nlm.nih.gov/pubmed/12798460>
34. Challa P. Glaucoma genetics: advancing new understandings of glaucoma pathogenesis. *Int Ophthalmol Clin* [Internet]. 2004 [cited 2017 Jan 1];44(2):167–85. Available from: <http://www.ncbi.nlm.nih.gov/pubmed/15087735>
35. Yamamoto T, Kitazawa Y. Vascular pathogenesis of normal-tension glaucoma: a possible pathogenetic factor, other than intraocular pressure, of glaucomatous optic neuropathy. *Prog Retin Eye Res* [Internet]. 1998 Jan [cited 2017 Jan 1];17(1):127–43. Available from: <http://www.ncbi.nlm.nih.gov/pubmed/9537793>
36. Clark AF, Miggans ST, Wilson K, Browder S, McCartney MD. Cytoskeletal changes in cultured human glaucoma trabecular meshwork cells. *J Glaucoma* [Internet]. 1995 Jun [cited 2017 Jan

1];4(3):183–8. Available from:
<http://www.ncbi.nlm.nih.gov/pubmed/19920666>

37. Alvarado J, Murphy C, Juster R. Trabecular meshwork cellularity in primary open-angle glaucoma and nonglaucomatous normals. *Ophthalmology* [Internet]. 1984 Jun [cited 2017 Jan 1];91(6):564–79. Available from: <http://www.ncbi.nlm.nih.gov/pubmed/6462622>
38. Grierson I. What is open angle glaucoma? *Eye* [Internet]. 1987 Jan [cited 2017 Jan 1];1(1):15–28. Available from: <http://www.ncbi.nlm.nih.gov/pubmed/3556655>
39. Lütjen-Drecoll E, Shimizu T, Rohrbach M, Rohen JW. Quantitative analysis of “plaque material” in the inner- and outer wall of Schlemm’s canal in normal- and glaucomatous eyes. *Exp Eye Res* [Internet]. 1986 May [cited 2017 Jan 1];42(5):443–55. Available from: <http://www.ncbi.nlm.nih.gov/pubmed/3720863>
40. Knepper PA, Goossens W, Hvizd M, Palmberg PF. Glycosaminoglycans of the human trabecular meshwork in primary open-angle glaucoma. *Invest Ophthalmol Vis Sci* [Internet]. 1996 Jun [cited 2017 Jan 1];37(7):1360–7. Available from: <http://www.ncbi.nlm.nih.gov/pubmed/8641839>
41. Kass MA, Heuer DK, Higginbotham EJ, Johnson CA, Keltner JL, Miller JP, et al. The Ocular Hypertension Treatment Study. *Arch Ophthalmol* [Internet]. American Medical Association; 2002 Jun 1 [cited 2017 Jan 1];120(6):701. Available from: <http://archophth.jamanetwork.com/article.aspx?doi=10.1001/archophth.120.6.701>

42. Comparison of glaucomatous progression between untreated patients with normal-tension glaucoma and patients with therapeutically reduced intraocular pressures. Collaborative Normal-Tension Glaucoma Study Group. *Am J Ophthalmol* [Internet]. 1998 Oct [cited 2017 Jan 1];126(4):487–97. Available from: <http://www.ncbi.nlm.nih.gov/pubmed/9780093>
43. Gordon MO, Beiser JA, Brandt JD, Heuer DK, Higginbotham EJ, Johnson CA, et al. The Ocular Hypertension Treatment Study: baseline factors that predict the onset of primary open-angle glaucoma. *Arch Ophthalmol* (Chicago, Ill 1960) [Internet]. 2002 Jun [cited 2017 Jan 1];120(6):714-20-30. Available from: <http://www.ncbi.nlm.nih.gov/pubmed/12049575>
44. Heijl A, Leske MC, Bengtsson B, Hyman L, Bengtsson B, Hussein M, et al. Reduction of intraocular pressure and glaucoma progression: results from the Early Manifest Glaucoma Trial. *Arch Ophthalmol* (Chicago, Ill 1960) [Internet]. 2002 Oct [cited 2017 Jan 1];120(10):1268–79. Available from: <http://www.ncbi.nlm.nih.gov/pubmed/12365904>
45. Chauhan BC, Pan J, Archibald ML, LeVatte TL, Kelly MEM, Tremblay F. Effect of intraocular pressure on optic disc topography, electroretinography, and axonal loss in a chronic pressure-induced rat model of optic nerve damage. *Invest Ophthalmol Vis Sci* [Internet]. 2002 Sep [cited 2017 Jan 1];43(9):2969–76. Available from: <http://www.ncbi.nlm.nih.gov/pubmed/12202517>
46. Levkovitch-Verbin H, Quigley HA, Martin KRG, Valenta D, Baumrind LA, Pease ME. Translimbal laser photocoagulation to the trabecular meshwork as a model of glaucoma in rats. *Invest*

- Ophthalmol Vis Sci [Internet]. 2002 Feb [cited 2017 Jan 1];43(2):402–10. Available from: <http://www.ncbi.nlm.nih.gov/pubmed/11818384>
47. Mittag TW, Danias J, Pohorenec G, Yuan HM, Burakgazi E, Chalmers-Redman R, et al. Retinal damage after 3 to 4 months of elevated intraocular pressure in a rat glaucoma model. Invest Ophthalmol Vis Sci [Internet]. 2000 Oct [cited 2017 Jan 1];41(11):3451–9. Available from: <http://www.ncbi.nlm.nih.gov/pubmed/11006238>
 48. Naskar R, Wissing M, Thanos S. Detection of early neuron degeneration and accompanying microglial responses in the retina of a rat model of glaucoma. Invest Ophthalmol Vis Sci [Internet]. 2002 Sep [cited 2017 Jan 1];43(9):2962–8. Available from: <http://www.ncbi.nlm.nih.gov/pubmed/12202516>
 49. WoldeMussie E, Ruiz G, Wijono M, Wheeler LA. Neuroprotection of retinal ganglion cells by brimonidine in rats with laser-induced chronic ocular hypertension. Invest Ophthalmol Vis Sci [Internet]. 2001 Nov [cited 2017 Jan 1];42(12):2849–55. Available from: <http://www.ncbi.nlm.nih.gov/pubmed/11687528>
 50. Tham Y-C, Li X, Wong TY, Quigley HA, Aung T, Cheng C-Y. Global prevalence of glaucoma and projections of glaucoma burden through 2040: a systematic review and meta-analysis. Ophthalmology [Internet]. Elsevier; 2014 Nov 11 [cited 2015 Mar 8];121(11):2081–90. Available from: <http://www.aaojournal.org/article/S0161642014004333/fulltext>
 51. Varma R, Ying-Lai M, Francis BA, Nguyen BB-T, Deneen J, Wilson MR, et al. Prevalence of open-angle glaucoma and ocular

hypertension in Latinos. *Ophthalmology* [Internet]. 2004 Aug [cited 2017 Jan 1];111(8):1439–48. Available from: <http://www.ncbi.nlm.nih.gov/pubmed/15288969>

52. Iwase A, Suzuki Y, Araie M, Yamamoto T, Abe H, Shirato S, et al. The prevalence of primary open-angle glaucoma in Japanese. *Ophthalmology* [Internet]. 2004 Sep [cited 2017 Jan 1];111(9):1641–8. Available from: <http://www.ncbi.nlm.nih.gov/pubmed/15350316>
53. Emery JM, Landis D, Paton D, Boniuk M, Craig JM. The lamina cribrosa in normal and glaucomatous human eyes. *Trans Am Acad Ophthalmol Otolaryngol* [Internet]. [cited 2017 Jan 1];78(2):OP290–7. Available from: <http://www.ncbi.nlm.nih.gov/pubmed/4825057>
54. Quigley HA, Hohman RM, Addicks EM, Massof RW, Green WR. Morphologic changes in the lamina cribrosa correlated with neural loss in open-angle glaucoma. *Am J Ophthalmol* [Internet]. 1983 May [cited 2017 Jan 1];95(5):673–91. Available from: <http://www.ncbi.nlm.nih.gov/pubmed/6846459>
55. Ederer F, Gaasterland DA, Dally LG, Kim J, VanVeldhuisen PC, Blackwell B, et al. The Advanced Glaucoma Intervention Study (AGIS): 13. Comparison of treatment outcomes within race: 10-year results. *Ophthalmology* [Internet]. Elsevier; 2004 Apr 1 [cited 2017 Sep 30];111(4):651–64. Available from: <http://www.ncbi.nlm.nih.gov/pubmed/15051195>
56. Broadway D, Grierson I, Hitchings R. Adverse effects of topical antiglaucomatous medications on the conjunctiva. *Br J Ophthalmol*. 1993;77(9):590–6.

57. Winkler NS, Fautsch MP. Effects of prostaglandin analogues on aqueous humor outflow pathways. *J Ocul Pharmacol Ther* [Internet]. 2014;30(2–3):102–9. Available from: <http://www.pubmedcentral.nih.gov/articlerender.fcgi?artid=3991965&tool=pmcentrez&rendertype=abstract>
58. Carol B. Toris, PhD, B'Ann T. Gabelt, MS, and Paul L. Kaufman M. Update on the Mechanism of Action of Topical Prostaglandins for Intraocular Pressure Reduction. 2013;18(9):1199–216.
59. Sinskey RM. BECKER-SHAFFER'S DIAGNOSIS AND THERAPY OF THE GLAUCOMAS: Third Edition. Calif Med [Internet]. BMJ Publishing Group; 1972 [cited 2017 Sep 30];117(1):102. Available from: <https://www.ncbi.nlm.nih.gov/pmc/articles/PMC1518499/>
60. Alm A. Latanoprost in the treatment of glaucoma. *Clin Ophthalmol* [Internet]. Dove Press; 2014 [cited 2017 Sep 30];8:1967–85. Available from: <http://www.ncbi.nlm.nih.gov/pubmed/25328381>
61. Waldock A, Snape J, Graham CM. Effects of glaucoma medications on the cardiorespiratory and intraocular pressure status of newly diagnosed glaucoma patients. *Br J Ophthalmol* [Internet]. BMJ Publishing Group Ltd; 2000 Jul 1 [cited 2017 Sep 30];84(7):710–3. Available from: <http://www.ncbi.nlm.nih.gov/pubmed/10873979>
62. Greve EL, Rulo AH, Drance SM, Crichton AC, Mills RP, Hoyng PF. Reduced intraocular pressure and increased ocular perfusion pressure in normal tension glaucoma: a review of short-term studies with three dose regimens of latanoprost treatment. *Surv Ophthalmol* [Internet]. Elsevier; 1997 Feb 1 [cited 2017 Sep 30];41 Suppl 2:S89-92. Available from: <http://www.ncbi.nlm.nih.gov/pubmed/9154282>

63. Mastropasqua L, Carpineto P, Ciancaglini M, Gallenga PE. A 12-month, randomized, double-masked study comparing latanoprost with timolol in pigmentary glaucoma. *Ophthalmology* [Internet]. 1999 Mar [cited 2017 Sep 30];106(3):550–5. Available from: <http://www.ncbi.nlm.nih.gov/pubmed/10080213>
64. Scherer WJ, Hauber FA. Effect of latanoprost on intraocular pressure in steroid-induced glaucoma. *J Glaucoma* [Internet]. 2000 Apr [cited 2017 Sep 30];9(2):179–82. Available from: <http://www.ncbi.nlm.nih.gov/pubmed/10782629>
65. Choplin N, Bernstein P, Batoosingh AL, Whitcup SM, Bimatoprost/Latanoprost Study Group. A randomized, investigator-masked comparison of diurnal responder rates with bimatoprost and latanoprost in the lowering of intraocular pressure. *Surv Ophthalmol* [Internet]. 2004 Mar [cited 2017 Oct 1];49(2):S19–25. Available from: <http://www.ncbi.nlm.nih.gov/pubmed/15016558>
66. Gandolfi SA, Cimino L. Effect of bimatoprost on patients with primary open-angle glaucoma or ocular hypertension who are nonresponders to latanoprost. *Ophthalmology* [Internet]. 2003 Mar [cited 2017 Oct 1];110(3):609–14. Available from: <http://www.ncbi.nlm.nih.gov/pubmed/12623831>
67. Konstas AGP, Katsimbris JM, Lallios N, Boukaras GP, Jenkins JN, Stewart WC. Latanoprost 0.005% versus bimatoprost 0.03% in primary open-angle glaucoma patients. *Ophthalmology* [Internet]. 2005 Feb [cited 2017 Oct 1];112(2):262–6. Available from: <http://www.ncbi.nlm.nih.gov/pubmed/15691561>
68. Cantor LB, WuDunn D, Cortes A, Hoop J, Knotts S. Ocular hypotensive efficacy of bimatoprost 0.03% and travoprost 0.004% in

patients with glaucoma or ocular hypertension. *Surv Ophthalmol* [Internet]. 2004 Mar [cited 2017 Oct 1];49(2):S12–8. Available from: <http://www.ncbi.nlm.nih.gov/pubmed/15016557>

69. Fellman RL, Sullivan EK, Ratliff M, Silver LH, Whitson JT, Turner FD, et al. Comparison of travoprost 0.0015% and 0.004% with timolol 0.5% in patients with elevated intraocular pressure: a 6-month, masked, multicenter trial. *Ophthalmology* [Internet]. 2002 May [cited 2017 Oct 1];109(5):998–1008. Available from: <http://www.ncbi.nlm.nih.gov/pubmed/11986110>
70. Dubiner HB, Sircy MD, Landry T, Bergamini MVW, Silver LH, Darell Turner F, et al. Comparison of the diurnal ocular hypotensive efficacy of travoprost and latanoprost over a 44-hour period in patients with elevated intraocular pressure. *Clin Ther* [Internet]. 2004 Jan [cited 2017 Oct 1];26(1):84–91. Available from: <http://www.ncbi.nlm.nih.gov/pubmed/14996520>
71. Hellberg MR, McLaughlin MA, Sharif NA, DeSantis L, Dean TR, Kyba EP, et al. Identification and characterization of the ocular hypotensive efficacy of travoprost, a potent and selective FP prostaglandin receptor agonist, and AL-6598, a DP prostaglandin receptor agonist. *Surv Ophthalmol* [Internet]. 2002 Aug [cited 2017 Oct 1];47 Suppl 1:S13-33. Available from: <http://www.ncbi.nlm.nih.gov/pubmed/12204698>
72. Feldman RM. Conjunctival Hyperemia and the Use of Topical Prostaglandins in Glaucoma and Ocular Hypertension. *J Ocul Pharmacol Ther* [Internet]. 2003 Feb [cited 2017 Feb 5];19(1):23–35.

73. Honrubia F, García-Sánchez J, Polo V, de la Casa JMM, Soto J. Conjunctival hyperaemia with the use of latanoprost versus other prostaglandin analogues in patients with ocular hypertension or glaucoma: a meta-analysis of randomised clinical trials. *Br J Ophthalmol* [Internet]. 2009;93(3):316–21. Available from: <http://www.pubmedcentral.nih.gov/articlerender.fcgi?artid=2639645&tool=pmcentrez&rendertype=abstract>
74. Johnstone MA. Hypertrichosis and increased pigmentation of eyelashes and adjacent hair in the region of the ipsilateral eyelids of patients treated with unilateral topical latanoprost. *Am J Ophthalmol* [Internet]. 1997 Oct [cited 2017 Oct 1];124(4):544–7. Available from: <http://www.ncbi.nlm.nih.gov/pubmed/9323945>
75. Hart J, Shafranov G. Hypertrichosis of vellus hairs of the malar region after unilateral treatment with bimatoprost. *Am J Ophthalmol* [Internet]. 2004 Apr [cited 2017 Oct 1];137(4):756–7. Available from: <http://www.ncbi.nlm.nih.gov/pubmed/15059720>
76. Stjernschantz JW, Albert DM, Hu D-N, Drago F, Wistrand PJ. Mechanism and clinical significance of prostaglandin-induced iris pigmentation. *Surv Ophthalmol* [Internet]. 2002 Aug [cited 2017 Oct 1];47 Suppl 1:S162-75. Available from: <http://www.ncbi.nlm.nih.gov/pubmed/12204714>
77. McCarey BE, Kapik BM, Kane FE, Unoprostone Monotherapy Study Group. Low incidence of iris pigmentation and eyelash changes in 2 randomized clinical trials with unoprostone isopropyl 0.15%. *Ophthalmology* [Internet]. 2004 Aug [cited 2017 Oct 1];111(8):1480–8. Available from: <http://www.ncbi.nlm.nih.gov/pubmed/15288975>

78. Higginbotham EJ. Iatrogenic glaucoma therapy failure : the adverse effects of topical antiglaucoma medication treatment outcome. *Expert Rev Clinical Pharmacol*. 2009;87–99.
79. Krohn J, Hove VK. Iris cyst associated with topical administration of latanoprost. *Am J Ophthalmol* [Internet]. 1999 Jan [cited 2017 Oct 1];127(1):91–3. Available from: <http://www.ncbi.nlm.nih.gov/pubmed/9933009>
80. Kook MS, Lee K. Increased eyelid pigmentation associated with use of latanoprost. *Am J Ophthalmol* [Internet]. 2000 Jun [cited 2017 Oct 1];129(6):804–6. Available from: <http://www.ncbi.nlm.nih.gov/pubmed/10926995>
81. Herndon LW, Robert D Williams, Wand M, Asrani S. Increased periocular pigmentation with ocular hypotensive lipid use in African Americans. *Am J Ophthalmol* [Internet]. 2003 May [cited 2017 Oct 1];135(5):713–5. Available from: <http://www.ncbi.nlm.nih.gov/pubmed/12719085>
82. Wand M, Ritch R, Isbey EK, Zimmerman TJ. Latanoprost and periocular skin color changes. *Arch Ophthalmol* (Chicago, Ill 1960) [Internet]. 2001 Apr [cited 2017 Oct 1];119(4):614–5. Available from: <http://www.ncbi.nlm.nih.gov/pubmed/11296032>
83. Kapur R, Osmanovic S, Toyran S, Edward DP. Bimatoprost-Induced Periocular Skin Hyperpigmentation. *Arch Ophthalmol* [Internet]. 2005 Nov 1 [cited 2017 Oct 1];123(11):1541. Available from: <http://www.ncbi.nlm.nih.gov/pubmed/16286616>
84. Wand M, Shields BM. Cystoid macular edema in the era of ocular hypotensive lipids. *Am J Ophthalmol* [Internet]. 2002 Mar [cited

2017 Oct 1];133(3):393–7. Available from:
<http://www.ncbi.nlm.nih.gov/pubmed/11915838>

85. Miyake K, Ota I, Maekubo K, Ichihashi S, Miyake S. Latanoprost Accelerates Disruption of the Blood-Aqueous Barrier and the Incidence of Angiographic Cystoid Macular Edema in Early Postoperative Pseudophakias. *Arch Ophthalmol* [Internet]. American Medical Association; 1999 Jan 1 [cited 2017 Oct 1];117(1):34. Available from:
<http://archophth.jamanetwork.com/article.aspx?doi=10.1001/archophth.117.1.34>
86. Kothari MT, Mehta BK, Asher NS, Kothari KJ. Recurrence of bilateral herpes simplex virus keratitis following bimatoprost use. *Indian J Ophthalmol* [Internet]. Medknow Publications and Media Pvt. Ltd.; 2006 Mar [cited 2017 Oct 1];54(1):47–8. Available from:
<http://www.ncbi.nlm.nih.gov/pubmed/16531673>
87. Jay JL, Allan D. The benefit of early trabeculectomy versus conventional management in primary open angle glaucoma relative to severity of disease. *Eye* [Internet]. Nature Publishing Group; 1989 Sep 1 [cited 2017 Oct 1];3(5):528–35. Available from:
<http://www.nature.com/doifinder/10.1038/eye.1989.84>
88. Musch DC, Gillespie BW, Lichter PR, Niziol LM, Janz NK, CIGTS Study Investigators. Visual Field Progression in the Collaborative Initial Glaucoma Treatment Study. *Ophthalmology* [Internet]. 2009 Feb [cited 2017 Oct 1];116(2):200–207.e1. Available from:
<http://www.ncbi.nlm.nih.gov/pubmed/19019444>
89. Burr J, Azuara-Blanco A, Avenell A, Tuulonen A. Medical versus surgical interventions for open angle glaucoma. In: Burr J, editor.

Cochrane Database of Systematic Reviews [Internet]. Chichester, UK: John Wiley & Sons, Ltd; 2012 [cited 2017 Oct 1]. p. CD004399. Available from: <http://www.ncbi.nlm.nih.gov/pubmed/22972069>

90. Maunmenee AE. EXTERNAL FILTERING OPERATIONS FOR GLAUCOMA: THE MECHANISM OF FUNCTION AND FAILURE*. OPTH Soc. 1960;58.
91. Jones E, Clarke J, Khaw PT. Recent advances in trabeculectomy technique. Curr Opin Ophthalmol [Internet]. 2005 Apr [cited 2017 Oct 1];16(2):107–13. Available from: <http://www.ncbi.nlm.nih.gov/pubmed/15744141>
92. Hylton C, Congdon N, Friedman D, Kempen J, Quigley H, Bass E, et al. Cataract after glaucoma filtration surgery. Am J Ophthalmol [Internet]. 2003 Feb [cited 2017 Oct 1];135(2):231–2. Available from: <http://www.ncbi.nlm.nih.gov/pubmed/12566033>
93. Gunning FP, Greve EL. Uncontrolled primary angle closure glaucoma: results of early intercapsular cataract extraction and posterior chamber lens implantation. Int Ophthalmol [Internet]. Kluwer Academic Publishers; 1991 Jul [cited 2017 Oct 1];15(4):237–47. Available from: <http://link.springer.com/10.1007/BF00171026>
94. Alon U. How To Choose a Good Scientific Problem. Mol Cell [Internet]. Elsevier Inc.; 2009;35(6):726–8. Available from: <http://dx.doi.org/10.1016/j.molcel.2009.09.013>
95. Sugar HS. Postoperative cataract in successfully filtering glaucomatous eyes. Am J Ophthalmol [Internet]. 1970 May [cited 2017 Oct 1];69(5):740–6. Available from:

<http://www.ncbi.nlm.nih.gov/pubmed/5441350>

96. Kass MA. Cataract extraction in an eye with filtering bleb. *Ophthalmology* [Internet]. Elsevier; 1982 Aug 1 [cited 2017 Oct 1];89(8):871–4. Available from: <http://www.ncbi.nlm.nih.gov/pubmed/7133633>
97. Oyakawa RT, Maumenee AE. Clear-cornea cataract extraction in eyes with functioning filtering blebs. *Am J Ophthalmol* [Internet]. Elsevier; 1982 Mar 1 [cited 2017 Oct 1];93(3):294–8. Available from: <http://www.ncbi.nlm.nih.gov/pubmed/7072792>
98. Stark WJ, Goyal RK, Awad O, Vito E, Kouzis AC. The safety and efficacy of combined phacoemulsification and trabeculectomy with releasable sutures. *Br J Ophthalmol* [Internet]. BMJ Publishing Group; 2006 Feb [cited 2017 Oct 1];90(2):146–9. Available from: <http://www.ncbi.nlm.nih.gov/pubmed/16424522>
99. Wedrich A, Menapace R, Hirsch U, Papapanos P, Derbolav A, Ries E. Comparison of results and complications following combined ECCE-trabeculectomy versus small-incision-trabeculectomy and posterior chamber lens implantation. *Int Ophthalmol* [Internet]. Kluwer Academic Publishers; 1997 [cited 2017 Oct 1];20(1–3):125–9. Available from: <http://link.springer.com/10.1007/BF00212958>
100. Stewart WC, Crinkley CM, Carlson AN. Results of trabeculectomy combined with phacoemulsification versus trabeculectomy combined with extracapsular cataract extraction in patients with advanced glaucoma. *Ophthalmic Surg* [Internet]. 1994 [cited 2017 Oct 1];25(9):621–7. Available from: <http://www.ncbi.nlm.nih.gov/pubmed/7831007>

101. SUGAR S. The course of change in size of successful filtering cicatrices. *Am J Ophthalmol* [Internet]. 1960 Apr [cited 2017 Oct 1];49:795–800. Available from: <http://www.ncbi.nlm.nih.gov/pubmed/13835562>
102. Schwab IR, Linberg J V, Gioia VM, Benson WH, Chao GM. Foreshortening of the inferior conjunctival fornix associated with chronic glaucoma medications. *Ophthalmology* [Internet]. 1992 Feb [cited 2016 Jan 21];99(2):197–202. Available from: <http://www.ncbi.nlm.nih.gov/pubmed/1348114>
103. David C. Broadway, FRCOphth; Ian Grierson, PhD; Colm O'Brien, FRCOphth; Roger A. Hitchings Frco. Adverse effects of Topical Antiglaucoma medications 1. The conjunctival cell profile. 1991;18(1).
104. Broadway DC, Grierson I, Stürmer J, Hitchings RA, C D. Reversal of Topical Antiglaucoma Medication Effects on the Conjunctiva. Seven [Internet]. 2010 Mar [cited 2015 Nov 27];114(3):262–7. Available from: <http://www.ncbi.nlm.nih.gov/pubmed/8600884>
105. Nelson JD. Impression cytology. *Cornea* [Internet]. 1988 [cited 2017 Feb 5];7(1):71–81. Available from: <http://www.ncbi.nlm.nih.gov/pubmed/3280239>
106. Fraunfelder FW. Corneal Toxicity From Topical Ocular and Systemic Medications. *Cornea* [Internet]. 2006 Dec [cited 2016 Dec 31];25(10):1133–8. Available from: <http://content.wkhealth.com/linkback/openurl?sid=WKPTLP:landingpage&an=00003226-200612000-00001>

107. Baffa L do P, Ricardo JR da S, Dias AC, Modulo CM, Braz AM, Paula JS de, et al. Tear film and ocular surface alterations in chronic users of antiglaucoma medications. *Arq Bras Oftalmol* [Internet]. 2008;71(1):18–21. Available from: <http://ovidsp.ovid.com/ovidweb.cgi?T=JS&PAGE=reference&D=med5&NEWS=N&AN=18408831>
108. Zhang WY, Po ALW, Dua HS. Meta-analysis of randomised controlled trials comparing latanoprost with timolol in the treatment of patients with open angle glaucoma or ocular hypertension. 2001;983–90.
109. Eyawo O, Nachege J, Lefebvre P, Meyer D, Rachlis B, Lee C-W, et al. Efficacy and safety of prostaglandin analogues in patients with predominantly primary open-angle glaucoma or ocular hypertension: a meta-analysis. *Clin Ophthalmol* [Internet]. 2009;3:447–56. Available from: <http://www.pubmedcentral.nih.gov/articlerender.fcgi?artid=2724035&tool=pmcentrez&rendertype=abstract>
110. Friedman DS, Hahn SR, Gelb L, Tan J, Shah SN, Kim EE, et al. Doctor–Patient Communication, Health-Related Beliefs, and Adherence in Glaucoma. *Ophthalmology* [Internet]. 2008 Aug [cited 2016 Dec 31];115(8):1320–1327.e3. Available from: <http://www.ncbi.nlm.nih.gov/pubmed/18321582>
111. Guenoun J-M, Baudouin C, Rat P, Pauly A, Warnet J-M, Brignole-Baudouin F. In Vitro Study of Inflammatory Potential and Toxicity Profile of Latanoprost, Travoprost, and Bimatoprost in Conjunctiva-Derived Epithelial Cells. *Investig Ophthalmology Vis Sci* [Internet]. 2005 Jul 1 [cited 2016 Dec 31];46(7):2444. Available from: <http://www.ncbi.nlm.nih.gov/pubmed/15980234>

112. Uusitalo H, Kaarniranta K, Ropo A. Pharmacokinetics, efficacy and safety profiles of preserved and preservative-free tafluprost in healthy volunteers. *Acta Ophthalmol* [Internet]. 2008 Aug 22 [cited 2016 Dec 31];86:7–13. Available from: <http://www.ncbi.nlm.nih.gov/pubmed/18752509>
113. Furtado JM, Paula JS, Soares EG, Dhegaide NHS, Rocha EM, Donadi E, et al. Conjunctival inflammation in patients under topical glaucoma treatment with indication to surgery. *Acta Cir Bras* [Internet]. 2012;27(10):732–5. Available from: <http://ovidsp.ovid.com/ovidweb.cgi?T=JS&PAGE=reference&D=medl&NEWS=N&AN=23033136>
114. Rodrigues M de LV, Felipe Crosta DP da S, Soares CP, Deghaide NHS, Duarte R, Sakamoto FS, et al. Immunohistochemical Expression of HLA-DR in the Conjunctiva of Patients Under Topical Prostaglandin Analogs Treatment. *J Glaucoma* [Internet]. 2009 Mar [cited 2016 Dec 31];18(3):197–200. Available from: <http://www.ncbi.nlm.nih.gov/pubmed/19295371>
115. Russ HHA, Costa VP, Ferreira FM, Valgas SR, Correa Neto MA, Strobel E von L, et al. Conjunctival changes induced by prostaglandin analogues and timolol maleate: a histomorphometric study. *Arq Bras Oftalmol* [Internet]. Conselho Brasileiro de Oftalmologia; 2007 Dec [cited 2015 Nov 16];70(6):910–6. Available from: <http://www.ncbi.nlm.nih.gov/pubmed/18235898>
116. Terai N, Lampel J, Böhm AG, Rummelt C, Schmidt E, Lampel J, et al. Effect of latanoprost and timolol on the histopathology of the human conjunctiva Effect of latanoprost and timolol on the histopathology of the human conjunctiva. 2009;(April):219–24.

117. Pisella P-J, Debbasch C, Hamard P, Creuzot-Garcher C, Rat P, Brignole F, et al. Conjunctival Proinflammatory and Proapoptotic Effects of Latanoprost and Preserved and Unpreserved Timolol: An Ex Vivo and In Vitro Study. Invest Ophthalmol Vis Sci [Internet]. The Association for Research in Vision and Ophthalmology; 2004 May 1 [cited 2016 Dec 31];45(5):1360–8. Available from: <http://iovs.arvojournals.org/Article.aspx?doi=10.1167/iovs.03-1067>
118. Pérez-Roca F, Rodrigo-Morales E, Garzón I, Oliveira A-C, Martín-Piedra M-Á, Carriel V, et al. Effects of Four Formulations of Prostaglandin Analogs on Eye Surface Cells. A Comparative Study. PLoS One [Internet]. 2015 Jan [cited 2015 Nov 15];10(6):e0129419. Available from: <http://www.pubmedcentral.nih.gov/articlerender.fcgi?artid=4466352&tool=pmcentrez&rendertype=abstract>
119. Liang H, Baudouin C, Pauly A, Brignole-Baudouin F. Conjunctival and corneal reactions in rabbits following short- and repeated exposure to preservative-free tafluprost, commercially available latanoprost and 0.02% benzalkonium chloride. Br J Ophthalmol. 2008;92(9):1275–82.
120. Noecker R. Effects of common ophthalmic preservatives on ocular health. Adv Ther [Internet]. [cited 2017 Mar 7];18(5):205–15. Available from: <http://www.ncbi.nlm.nih.gov/pubmed/11783457>
121. Baudouin C, Liang H, Hamard P, Riancho L, Creuzot-Garcher C, Warnet J-M, et al. The Ocular Surface of Glaucoma Patients Treated over the Long Term Expresses Inflammatory Markers Related to Both T-Helper 1 and T-Helper 2 Pathways. Ophthalmology [Internet]. 2008 Jan [cited 2017 Mar 7];115(1):109–15. Available from: <http://www.ncbi.nlm.nih.gov/pubmed/17532048>

122. Burstein NL. Corneal cytotoxicity of topically applied drugs, vehicles and preservatives. *Surv Ophthalmol* [Internet]. [cited 2017 Mar 7];25(1):15–30. Available from: <http://www.ncbi.nlm.nih.gov/pubmed/6998034>
123. Ishibashi T, Yokoi N, Kinoshita S. Comparison of the short-term effects on the human corneal surface of topical timolol maleate with and without benzalkonium chloride. *J Glaucoma* [Internet]. 2003 Dec [cited 2017 Mar 7];12(6):486–90. Available from: <http://www.ncbi.nlm.nih.gov/pubmed/14646684>
124. Baudouin C, Pisella P-J, Fillacier K, Goldschild M, Becquet F, De Saint Jean M, et al. Ocular surface inflammatory changes induced by topical antiglaucoma drugs. *Ophthalmology* [Internet]. 1999 Mar [cited 2017 Mar 7];106(3):556–63. Available from: <http://www.ncbi.nlm.nih.gov/pubmed/10080214>
125. Boimer C, Birt CM. Preservative exposure and surgical outcomes in glaucoma patients: The PESO study. *J Glaucoma* [Internet]. 2013;22(9):730–5. Available from: <http://www.ncbi.nlm.nih.gov/pubmed/23524856>
126. Noecker RJ, Herrygers LA, Anwaruddin R. Corneal and conjunctival changes caused by commonly used glaucoma medications. *Cornea* [Internet]. 2004 Jul [cited 2017 Mar 7];23(5):490–6. Available from: <http://www.ncbi.nlm.nih.gov/pubmed/15220734>
127. Brignole-Baudouin F, Riancho L, Liang H, Baudouin C. Comparative *In Vitro* Toxicology Study of Travoprost Polyquad-preserved, Travoprost BAK-preserved, and Latanoprost BAK-preserved Ophthalmic Solutions on Human Conjunctival Epithelial Cells. *Curr Eye Res* [Internet]. 2011 Nov 14 [cited 2017 Mar 7];30(11):1111–20. Available from: <http://www.ncbi.nlm.nih.gov/pubmed/21988888>

7];36(11):979–88. Available from:
<http://www.ncbi.nlm.nih.gov/pubmed/21999224>

128. Yamazaki S, Nanno M, Kimura T, Suzumura H, Yoshikawa K. Effects of switching to SofZia-preserved travoprost in patients who presented with superficial punctate keratopathy while under treatment with latanoprost. *Jpn J Ophthalmol* [Internet]. Springer Japan; 2010 Jan 12 [cited 2017 Mar 7];54(1):7–14. Available from: <http://link.springer.com/10.1007/s10384-009-0754-8>
129. Shaarawy TM, Sherwood MB, Grehn F. WGA Guidelines on Design and Reporting of Glaucoma Surgical Trials [Internet]. 2009. 93 p. Available from: <https://books.google.com/books?id=n0vaqtLY5isC>
130. Mietz H, Esser JM, Welsandt G, Kociok N, Hueber A, Jousseaume A, et al. Latanoprost stimulates secretion of matrix metalloproteinases in tenon fibroblasts both in vitro and in vivo. *Invest Ophthalmol Vis Sci* [Internet]. 2003 Dec [cited 2017 Oct 1];44(12):5182–8. Available from: <http://www.ncbi.nlm.nih.gov/pubmed/14638715>
131. Baudouin C. Side effects of antiglaucomatous drugs on the ocular surface. *Curr Opin Ophthalmol* [Internet]. 1996 Apr [cited 2015 Nov 15];7(2):80–6. Available from: <http://www.ncbi.nlm.nih.gov/pubmed/10163327>
132. Blondin C, Hamard P, Cholley B, Haefliger-Cavaillon N, Baudouin C. In vitro effects of preserved or preservative-free antiglaucoma medications on human complement system. *Curr Eye Res* [Internet]. 2003 Oct [cited 2017 Oct 1];27(4):253–9. Available from: <http://www.ncbi.nlm.nih.gov/pubmed/14562177>

133. Russ HH, Nogueira-Filho PA, Barros JDN, de Faria NVL, Montiani-Ferreira F, Gomes JÁP, et al. Ocular surface evaluation in patients treated with a fixed combination of prostaglandin analogues with 0.5% timolol maleate topical monotherapy: a randomized clinical trial. *Clinics (Sao Paulo)* [Internet]. 2013;68(10):1318–24. Available from:
<http://www.pubmedcentral.nih.gov/articlerender.fcgi?artid=3798551&tool=pmcentrez&rendertype=abstract>
134. Herreras JM, Pastor JC, Calonge M, Asensio VM. Ocular surface alteration after long-term treatment with an antiglaucomatous drug. *Ophthalmology* [Internet]. 1992 Jul [cited 2017 Oct 1];99(7):1082–8. Available from: <http://www.ncbi.nlm.nih.gov/pubmed/1495787>

ABBREVIATIONS

POAG	-	PRIMARY OPEN ANGLE GLAUCOMA
PACG	-	PRIMARY ANGLE CLOSURE GLAUCOMA
PXFG	-	PSEUDOEXFOLIATION GLAUCOMA
IOP	-	INTRA OCULAR PRESSURE
MMC	-	MITOMYCIN C
5-FU	-	5-FLUOROURACIL
AC	-	ANTERIOR CHAMBER
OHT	-	OCULAR HYPERTENSION
BCVA	-	BEST CORRECTED VISUAL ACUITY
SD	-	STANDARD DEVIATION
MD	-	MEAN DEVIATION
PCR	-	POSTERIOR CAPSULAR RUPTURE
IOL	-	INTRAOCULAR LENS
BSS	-	BALANCE SALT SOLUTION
PG ANALOGUE - PROSTAGLANDIN ANALOGUE		
LSL	-	LASER SUTURE LYSIS
RSR	-	RELEASABLE SUTURE REMOVAL
AADI	-	AUROLAB AQUEOUS DRAINAGE DEVICE
GDD	-	GLAUCOMA DRAINAGE DEVICE
GC	-	GOBLET CELL
IELC	-	INTRA - EPITHELIAL LYMPHOCYTES
SELC	-	SUB-EPITHELIAL LYMPHOCYTES
MC	-	MAST CELL
PC	-	PLASMA CELL

CONSENT FORM

Informed Consent form to participate in a clinical trial

Study Title: **Outcome of glaucoma surgery in patients on prostaglandin analogues**

Protocol Number:

Subject's Name: _____ Subject's Initials: _____

- Subject ID No: _____
- Date of Birth / Age: _____

		Please put initial
1.	I confirm that I have understood the information about the study, procedures and treatments for the above study and have had the opportunity to ask questions and I have received satisfactory answers to all of my questions. I have been given a copy of the informed consent form to take home.	[]
2.	I understand that my participation in the study is voluntary and that I am free to withdraw at any time without giving any reason, without my medical care or legal rights being affected. However this may not be possible for certain surgical procedures.	[]

3.	I understand that the Investigator of the study wants to access my health records for research purpose. However I understand that my identity will not be revealed or information released to third parties or published.	[]
4.	I agree not to restrict the use of any data or results that arise from this study provided such a use is only for scientific purpose(s)	[]
5.	I agree to take part in the above study	[]

Signature (or Thumb impression) of the Subject:

Date: ____/____/____

Subject's Name:

Signature (or Thumb impression) of Legally Acceptable Representative (LAR):

_____ Date:

Signature of the Investigator: _____ Date:
_____/_____/_____

Investigator's Name:

Signature of the Witness _____

Date: ____/____/____

Name of the Witness:

PROFORMA

Outcome of glaucoma surgery in patients on prostaglandin analogues

Study sample Number

--	--	--	--

EYE – RIGHT / LEFT

Date dd/mm/yy

--	--	--	--	--	--

Patient details

Name

--	--	--	--	--	--	--	--	--	--	--	--

MR No

--	--	--	--	--	--	--	--	--	--	--	--

Age_____ years

Gender (M /F)

History

Age at diagnosis _____years

Time since diagnosis _____years _____months

IOP at first presentation _____mm Hg

Treatment History (current)

Sl No.	Drug	Conc.	Dose (drop/ day)	Exposure (yrs)	Preservative (with conc.)	Brand

Treatment history (prior)

Sl No.	Drug	Conc.	Dose (drop /day)	Exposure (yrs)	Preservative (with conc.)	Brand

Systemic history (Please tick the appropriate ones)

DM / HTN / Cardiac / Stroke / Others (please mention below)

Pre-op Ocular Examination

Right

Left

BCVA Distance		
BCVA Near		

Anterior Segment

Lids		
Conjunctiva		
Cornea		
AC		
Iris		
Pupil		
Lens		
IOP		

Anterior segment findings suggesting drug intolerance (mention if any)

--

Was topical therapy stopped prior to surgery (YES/NO) If yes mention drug and duration since stopped.

--

Fundus

Media		
Disc Size Colour Margin CDR NRR		
Blood vessels		
Macula		
Others		

<u>CCT</u>		
<u>Axial length</u>		

Diagnosis

Surgery Details

Type	
Date	
Block used	
Bridle suture (Sup Rectus/ Corneal traction)	
MMC use (if present/not)	
Postop Medications advised	

Intraop Complication Report

Traction suture related	
Conjunctival Flap related	
MMC application	
Scleral flap related	
Corneal injury	
Iridectomy related	
Others (Mention if any)	

Histopathological Report

Cell type	Number
Goblet cells	
Intraepithelial Lymphocytes	
Intrastromal lymphocytes	
Mast cells	
Plasma cells	

Follow Up

DD / MM / YY

1st Post-op visit

Date

--	--	--	--	--	--

BCVA		
Applanation tonometry		
Bleb description		
Fundus		
Complications		
Needling/Suture lysis/Suture release		

Antiglaucoma medications

2nd Post-op visit

Date

--	--	--	--	--	--

BCVA		
Applanation tonometry		
Bleb description		
Fundus		
Complications		
Needling/Suture lysis/Suture release		

Antiglaucoma medications

3rd Post-op Visit

Date

--	--	--	--	--	--

BCVA		
Applanation tonometry		
Bleb description		
Fundus		
Complications		
Needling/Suture lysis/Suture release		

Antiglaucoma medications

ARAVIND MEDICAL RESEARCH FOUNDATION
Institutional Ethics Committee

(REGISTRATION No. ECR/182/Inst/TN/2013 DATED 20.04.2013)

CHAIRMAN

Prof. R.Venkataratnam M.A., Ph.D

MEMBER SECRETARY

Dr. Lalitha Prajna MD, DNB

BASIC SCIENTIST

Dr. C. Srinivasan M.Sc., Ph.D

LEGAL EXPERT

Mr. M. Senthilkumar M.A., B.L

LEGAL EXPERT

Mr. ARM. Ganesh B.COM., LLB

PHARMACOLOGIST

Dr. J.R. Vijayalakshmi MD (Pharmacology)

SOCIAL SCIENTIST

Mr. R. Raja Govindasamy M.A., M.A

CLINICIAN

Dr. A. Amirtha Mekhala BDS, MPH, MFDSRCPS

Dr. T.S. Chandrasekaran MS., DO

Dr. S. Sabhesan DPM, MNAMS, Ph.D

Dr. R. Sharmila DNB

LAY PERSON

Mrs. Premalatha Panneerselvam M.A., M.Ed

12th December 2015

To

Dr. Aswin PR
MS Resident
Aravind Eye Hospital
Madurai

Dear Dr. Aswin,

Thesis Title: Outcome of glaucoma surgery in patients on prostaglandin analogues

IRB Code: IRB201600222

Thank you for submitting your thesis and seeking the approval from the ethics committee. The documents provided by you for consideration which include the thesis protocol and informed consent forms were reviewed for the research methodology and scientific content. The Ethical committee did not find any correction and has recommended the thesis to go ahead in the present form.

Thanking you

Yours Sincerely,



Dr. Lalitha Prajna
Member Secretary
Institutional Ethics Committee

MEMBER SECRETARY
INSTITUTIONAL ETHICS COMMITTEE
ARAVIND MEDICAL RESEARCH FOUNDATION
No.1, Anna Nagar, Madurai-625 020

1, Anna Nagar, Madurai 625 020, Tamil Nadu, India; Phone: 0452-435 6550; Fax: 91-452-253 0984
E-mail: amrf@aravind.org; www.aravind.org



ARAVIND EYE CARE SYSTEM

[illegible]

PART 1

INTRODUCTION Glaucoma is the second leading cause of irreversible blindness worldwide with an estimated 60.5 million affected by the disease in 2010 and 12 million people estimated to be blind due to it. [1] India is home to 12 million with Glaucoma and 1.5 million blind due to it as per the major prevalence studies in India in the recent past. [2-7] Glaucoma by definition is "a group of disorders of multifactorial aetiology, united by a clinically characteristic optic neuropathy with potentially progressive clinically visible changes at the optic nerve head, comprising focal or generalised thinning of the neuroretinal rim with excavation and enlargement of the optic cup, representing neurodegeneration of retinal ganglion cell axons and deformation of the lamina cribrosa, with corresponding diffuse and localized nerve fibre bundle pattern visual field loss." [8] When the treatment is considered, IOP reduction is the only current evidence-based treatment strategy in all types of glaucoma and reduction in IOP is proven to reduce the progression of the disease. **ADINCS_CITATION** ("catiónitems": [{"id": "ITEM-1", "itemData": {"ISSN": "0161-6420", "PMID": "77000368", "abstract": "PURPOSE The objective of this study is to assess the prevalence of primary open-angle glaucoma (POAG) in a defined population in Rotterdam, The Netherlands. METHODS The Rotterdam Study is a single-center prospective cohort study of a total population of more than 10,000 people, 55 years of age or older. For the current analysis, the first 3062 consecutive, unselected, noninstitutionalized participants were examined according to standard protocols, including perimetry. The diagnosis of POAG was based on the presence of a glaucomatous visual field defect combined with either a vertical cup: disc ratio of 0.5 or more or a cup:disc

Urkund Analysis Result

Analysed Document: PART 1.docx (D30918830)
Submitted: 10/1/2017 8:30:00 AM
Submitted By: aswin.kmc@gmail.com
Significance: 1 %

Sources included in the report:

<https://github.com/citation-style-language/schema/raw/master/csl-citation.json>

Instances where selected sources appear:

2

Study no	MR No.	EYE	Age	Gender	Diagnosis	Medication started on	Drugs used and Duration	PG 1 NONPG 2	Category	Total Duration	PG analogue exposure	Pre-op IOP	Pre-op BCVA	Axial Length	Date of surgery	Complications	Follow Up 2 WEEKS						Follow Up 1 month						Follow Up 3 months						Last follow-up 6 months						Outcome	CCT		
																	POD	BCVA	IOP	Bleb description	AGM	Secondary procedure	Date	BCVA	IOP	Bleb description	AGM	Secondary procedure	Date	BCVA (logMAR)	(mmHg)	Bleb description	AGM	y	Procedur	Date	(logMAR)	IOP (mmHg)	Bleb description	AGM			Secondary Procedure	
1	3933991	2	77	1	1	Dec-14	Misopt BD <i>iobrim BD</i>	2	4	24	0	15	0.3	21.63	06-02-2016	0	23-02-16	0.20	17	low bleb	none	released	29-03-16	0.00	14	bleb+	none	Apical LSL	23-03-16	0.48	17	low bleb	none		26-04-16	0	12		none	0	1	0.502		
2	4103773	2	81	2	1	04-03-2011	Alphagan Z+ Latacom 15/8/15	1	3	60	6	13	0.3	21.79	13-02-2016	0	01-03-16	0.00	11	bleb+	0	LSL	12-03-16	0.00	19	bleb+	0	LSL	28-03-16	0.20	12	bleb+	0	RSR	13-08-16	0.20	12	low bleb	0	0	1	0.545		
3	4136026	1	76	1	2	Aug-15	Britiblu BD	2	2	21	0	22	0.5	22.41	13-02-2016	0	01-03-16	0.60	21	flat bleb	none	removed +	18-03-16	0.50	18	low bleb		removed	01-04-16	0.50	15	low bleb		apical LSL	08-07-16	0.5	13	low bleb	0	0	1	0.519		
4	4209495	1	65	1	2	01-10-2015	Timoler BD	2	2	3	0	18	1.5	23.1	13-02-2016		19-02-16	0.20	26	vascularised bleb	Timole t BD	apical LSL	01-03-16	0.20	26	flat bleb	betabrim e/d BD	bleb needling+ iris repositioning	12-04-16	0.20	22	low bleb	Betabrim BD	none		12-08-16	0.20	16	low bleb	Betabrim BD	0	2	0.541	
5	4167765	2	45	2	1	25-11-2015	Misopt e/d	2	2	3	0	28	0	22.72	13-02-2016	0	16-02-16	0.20	14	with	0	0	22-02-16	0.20	14	diffuse	0	0	26-02-16	0.20	11	bleb+	0	0	0	01-07-16	0.2	7	vascular bleb	0	0	1	0.584	
6	4041103	2	60	1	2	20-05-2015	Combigan BDMonosopt BD	2	4	8	0	28	0.6	22.95	20-02-2016	0	05-03-16	0.00	16	low bleb	2 RS removed	21-03-16	0.00	14	bleb	0	apical LSL	09-04-16	0.00	10	bleb +	0	none	04-11-16	0	16	bleb+	0	0	1	0.568			
7	3995517	1	60	2	2	13-03-2015	Betabrim e/d	2	2	10	0	20	0.5	23.24	20-02-2016	0	04-03-16	0.50	19	flat bleb	0	LSL	04-03-16	0.50	20		0	LSL	24-03-16	0.00	16	flat bleb	0	apical LSL	16-07-16	0	18	low bleb	0	0	1	0.535		
8	4114907	1	69	1	2	01-09-2015	Bidin L51-9-15Monosopt Auroprost 8/9/15	1	3	5	5	30	0.5	24.19	23-02-2016	0	09-03-16	0.20	22	bleb+		nasal LSL	23-03-16	0.20	16	low bleb		LSL temporal	23-05-16	0.20	13	bleb+	0	0	0	20-06-16	0.20	12	bleb+	0	0	1	0.535	
9	3648757	2	58	1	1	28-08-2013	lotim e/d	2	2	24	0	14	1.07	22.4	25-02-2016	0	25-02-16	0.00	15	low bleb	0	LSL	05-04-16	0.00	16	low bleb	0	LSL	03-05-16	0.20	12	low bleb	0	LSL	31-08-16	0.17	10	low bleb	0	0	1	0.535		
10	3659017	2	60	1	1	17-10-2013	Brimolol BD	2	4	24	0	16	0.77	23.52	26-02-2016	0	13-03-16	0.00	16	low bleb	0	LSL	26-03-16	0.00	13	vascularity	0	LSL	27-04-16	0.00	19		0	none	27-07-16	0	13	low bleb	0	0	1	0.519		
11	4230215	2	72	1	1	01-01-2015	Timolol BD	2	2	12	0	18	0.3	23.24	01-03-2016	0	16-03-16	0.00	18	bleb+	0	RS removed	30-03-16	0.20	10	bleb	0	0	11-05-16	0.20	11	bleb+	0	0	0	15-07-16	0.2	11	low bleb	0	0	1	0.535	
12	4080934	1	65	2	1	13-07-2015	Aurobrim Dorzox 13/7/15	2	4	8	0	12	0.3	22.76	01-03-2016	0	12-03-16	0.20	11	bleb+	0	RS removed	21-03-16	0.00		iris at 8 oostium	0		04-04-16	0.50	10	bleb+	0	0	0	31-01-17	0.3	8	good bleb	0	0	1	0.519	
13	4046645	2	63	2	1	24-06-2013	Betabrim Dorzox Bimat	1	3	72	36	19	0.8	22.47	02-03-2016	0	07-03-16	0.30	13	bleb+	0	LSL	28-03-16	0.30	13	bleb+	0	LSL	25-03-16	0.30	20	bleb+	Cibrim T	Bleb needling	11-10-16	0.3	18	fibrosed bleb	Cibrim T Dorzas e/d	0	2	0.568		
14	3297523	2	69	1	1	01-01-2011	Brimolol Dorzox	2	4	60	0	26	0.3	23.24	03-03-2016		07-03-16	0.20	18	flat vascularised bleb	0	LSL	21-03-16	0.20	15	d bleb	0	LSL	29-04-16	0.20	16	low bleb	0	LSL	22-08-16	0.20	16	low bleb	0	0	1	0.502		
15	4121881	2	52	2	1	11-09-2015	Betabrim Auroprost	1	3	6	6	24	0.8	22.98	04-03-2016	0	18-03-16	0.00	22	bleb+	0	RSR	04-04-16	0.00	38	bleb	m	needling	11-04-16	0.00	18	bleb+	m		0	22-12-16	0	12	bleb+	Betabrim	0	2	0.535	
16	3354662	2	79	1	1	09-12-2009	Travocom Alphagan Z	1	3	84	84	15	0.2	23.38	05-03-2016	0	11-03-16	0.20	20	vascularised bleb	Combi gan		0	14-03-16	0.50	23	low bleb	Combigan RSR	03-05-16	0.50	36	flat vascularise d bleb	an D Lumigan	0		0	12-07-16	0.5	22		Combigan Lumigan 0 Misopt	0	2	0.56
17	3059185	1	81	1	1	05-10-2010	Latanoprost Timolet	1	3	72	72	20	0.5	23.32	10-03-2016	0	28-03-16	0.20	12	low bleb	0	0	07-04-16	0.20	12	low bleb	0	0	16-04-16	0.20	14	bleb+	0	LSL	01-08-16	0.2	13	low bleb	0	RSR	1	0.567		
18	4238872	1	48	2	1	2011	lotim e/d	2	2	60	0	20	1	23.9	28-04-2016		18-05-16	0.00	18	low bleb	0	LSL	25-05-16	0.00	20	bleb on pressure	0	0	01-06-16	0.00	12	low bleb	0	0	0	08-12-16	0	13	fibrosed bleb	Combigan BD	0	2	0.535	
19	3850808	2	70	1	1	23-07-2014	Misopt e/d Bidin	2	4	24	0	20	1	23.02	11-03-2016		24-03-16	0.80	13	vascularised bleb	0	0	31-03-16	0.80	20	low bleb	0	LSL	16-04-16	0.80	14	bleb+	0	LSL	28-12-16	0.8	17	bleb+	Misopt E/D bd	0	2	0.535		
20	3761771	2	64	1	1	11-03-2014	Betabrim Lupitros Monosopt	1	3	24	0	20	0.3	24.91	11-03-2016	0	05-04-16	0.20	21	fibrosing bleb	0	LSL	03-05-16	0.20	12	low diffuse bleb	0	LSL	07-05-16	0.20	18	bleb+	0	LSL	27-10-16	0.2	16	bleb+	Auroprost	0	2	0.502		
21	4366420	2	68	1	1	03-10-2016	Auroprost and Alphagan Z	1	3	3	3	14	1	24.41	17-01-2																													

43	4238872	2	48	2	1	2011	lotim e/d	2	2	60	0	30	1	23.93	29-03-2016	0	12-04-16	0.00	26	bleb raised on digital massage	0	2RS removed	27-04-16	0.00	15	low bleb diffuse bleb	0	apical LSL	11-05-16	0.00	24	flat bleb diffuse bleb	0	Bleb needling(11/5/16)	08-12-16	0	16	flat bleb	Combigan BD, Travatan e/d HS	0	2	0.519
44	4092202	1	68	1	1	29-01-2015	Combigan	2	4	12	0	14	0.5	26.96	03-05-2016	0	18-05-16	0.00	11	low bleb	0	0	04-06-16	0.00	10	low bleb	0	0	27-06-16	0.00	8		0	21-09-16	0	8	bleb+	0	RS removal	1	0.535	
45	802956	1	63	1	1	10-04-2009	Careprost Iobrim	1	3	84	84	12	0.6	25.1	10-05-2016	0	25-05-16	0.00	26	low diffuse vascularised bleb	0	RSR	03-06-16	0.00	28	thick walled flat vascularised bleb	0	LSL	13-06-16	0.00	22	flat vascularised bleb	Iobrim TID	Bleb needling (6/8/16)	04-11-16	0	12	low bleb	Lopres e/d BD	0	2	0.502
46	4198723	1	75	2	2	12-11-2015	Betabrim BD, Dorzox TDS	2	4	3	0	20	1.08	23.04	12-02-2016	0	01-03-16	0.00	32	flat bleb	0	apical suture	18-05-16	0.00	21	bleb+	Cibrim Z BD	0	07-06-16	0.00	20	low bleb	Cibrim Z bd and Dorzox TID	loose suture removal	21-02-17	0	20	AlphaganP + Tovaxo	0	2	0.551	
47	4198723	2	75	2	2		Betabrim BD, Dorzox TDS	2	4	4	0	21	0.6	23.01	11-05-2016	early FM, shallow AC	20-05-16	0.30	9	vascularise bleb choroidal folds	Flupred e/d QID FOR	360d shallow CD	07-06-16	0.00	20	low bleb	Alphagan P BE		06-09-16	0.00	18		Alphagan P bd	0	0	17	AlphaganP	2	0.548			
48	4145012	2	60	2	1	01-06-2015	Duobrom Travatan	1	3	4	4	16	1	22.1	17-10-2015	0	30-05-16	0.00	14	bleb+	LOST FOR FOLLOW UP																	0	0.502			
49	4004382	2	71	2	2	29-04-2015	Combigan	2	4	12	0	20	0.5	21.91	31-05-2016	0	15-06-16	0.00	13	bleb	0	LSL	30-06-16	0.00	22	flat bleb	0	LSL	15-07-16	0.00	16	flat bleb	0	0	20-08-16	0	12	flat bleb	0	0	1	0.519
50	3835900	1	63	1	1	30-06-2014	Combigan	2	4	24	0	21	0.8	23.36	18-08-2016	0	02-09-16	0.00	20	low bleb	0	1RS	23-09-16	0.00	15	bleb+	0	RSR	04-10-16	0.00	18	low bleb	0	LSL	15-02-17	0	19	flat bleb	0	0	1	0.502
51	3490176	1	75	2	1	13-06-2013	Brinolar	2	2	36	0	21	0.8	23.59	18-08-2016	0	02-09-16	0.00	10	low bleb	0	0	09-09-16	0.00	16	low bleb	0	1RSR	23-09-16	0.00	9	0	0	30-01-17	0	12	low bleb	0	0	1	0.535	
52	2565337	2	64	2	1	05-08-2015	Combigan BD	2	4	12	0	16	0.5	22.76	26-08-2016	0	08-09-16	0.00	15	low bleb	0	RSR	17-09-16	0.00	17	low bleb, localised DM strip	0	LSL	01-10-16	0.00	15	bleb+	0	0	09-12-16	0	10	low bleb	0	0	1	0.56
53	1969420	2	68	1	1	07-02-2014	Timoblu e/d	2	2	24	0	17	0.2	22.71	22-09-2016	0	07-10-16	0.00	12	vascularised bleb	0	LSL	14-10-16	0.00	17	low bleb, iris in ostium s/p LSL	0	0	18-10-16	0.00	15	low bleb, peaking pupil	Iris repositi oning on 21/10/16	0	12-11-16	0	13	low bleb	0	0	1	0.568
54	2299676	1	65	1	1	23-05-2008	Careprost Brimosun	1	3	96	96	16	0.6	22.5	21-09-2016	0	06-10-16	0.00	18	bleb+	0	RSR	LOST FOR FOLLOW UP																0	0.502		
55	4077389	1	57	2	1	08-07-2015	Latoprost RT Lopres 16/3/16	1	3	12	12	21	15	22.57	21-10-2016	0	09-11-16	0.00	12	bleb not raised by massage	0	LSL	23-11-16	0.00	12	low bleb	0	add LSL	25-01-17	0.00	14	low bleb	0	0	25-05-17	0.00	14	low bleb	0	0	1	0.549
56	3376630	1	81	1	2	30-06-2016	Lopres 0.5% Alphagan Z 27/7/16	2	4	4	0	20	1.07	22.7	14-10-2016	0	25-10-16	0.00	26	vascularised bleb	0	LSL	10-11-16	0.00	26	bleb not raising - vascularise d	0	apical LSL	10-12-16	0.00	12	bleb+	0	0	10-04-17	0.00	12	bleb+	0	0	1	0.471
57	4290004	1	45	1	1	24-05-2016	Brimocom e/d Travo z 1/7/16	1	3	5	3	16	1	22.62	22-10-2016	0	07-11-16	0.00	17	bleb+	0	0	18-11-17	0.00	18	bleb not raise with massage	0	LSL	20-12-16	0.00	18	bleb+	0	LSL	20-04-17	0.00	18	bleb+	0	0	1	0.551
58	4366420	1	68	1	1	30-07-2016	Combigan e/d	2	4	3	0	16	1	24.5	13-10-2016	0	04-11-16	0.20	23	avascular bleb on pressure	0	LSL	18-11-16	0.20	11	bleb+ diffuse bleb	0	LSL	02-12-16	0.00	12	good bleb	0	0	16-02-17	0	12	good bleb	0	0	1	0.535
59	4227695	2	65	2	1	25-02-2016	Alphagan Z stopped	1	3	4	3	16	0.6	23.35	30-06-2016	0	21-07-16	0.00	13		0	RSR	01-08-16	0.00	12		0	RSR	15-08-16	0.00	15	bleb+	0	LSL	14-12-16	0	10	good bleb	0	0	1	0.486
60	4349283	2	60	1	1	08-07-2016	Travoz+Brimolol	1	3	12	3	22	0.5	24.76	18-10-2016	0	07-11-16	0.00	16	vascularised bleb	0	LSL	21-11-16	0.00	12	low bleb	0	0	09-12-16	0.00	16	low bleb	0	LSL	09-01-17	0	16	raised mildly vascularised bleb	0	0	1	0.502
61	4374851	1	47	2	1	01-01-2014	Combigan and Brinolar	2	4	24	0	10	1	23.02	15-10-2016	0	25-10-16	0.20	15	flat bleb	0	1RS	07-11-16	0.20	12	low bleb	0	RSR	12-12-16	0.20	8	low bleb	0	0	16-01-17	0.2	8	low bleb	0	0	1	0.519
62	3376630	1	76	1	2	30-06-2016	Lopres	2	2	4	0	18	0.5	22.7	14-10-2016	0	25-10-16	0.00	26	low vascularised bleb	0	LSL	10-11-16	0.00	26	vascularise d bleb	0	LSL	10-12-16	0.00	12	bleb	0	0	14-04-17	0.00	12	bleb	0	0	1	0.472
63	4098634	1	65	1	1	07-01-2016	Combigan	2	4	7	0	28	0.6	23.58	03-08-2016	0	11-08-16	0.20	24	flat bleb with vascularizati on	0	RSR	22-08-16	0.20	18	bleb+	0	RSR	08-09-16	0.00	14	low bleb	0	LSL	23-09-16	0	14	diffuse bleb	0	0	1	0.469
64	3974337	2	71	2	1	15-04-2015	Timolet Alphagan Z	2	4	12	0	24	0.5	22.97	24-11-2016	0	09-12-16	0.20	16	low bleb	0	LSL	20-12-16	0.																		

78	2720431	2	55	1	1	20-01-2009	Ganfort Dorzox 14/7/15 Kalacom HS	1	3	84	84	20	0.5	24.66	18-02-2017	0	27-03-17	0.00	23	flat vascular bleb	0	0	06-04-17	0.00	22	bleb+	0	Goniopuncture	20-04-17	0.00	16	no bleb	Cibrim T	0	29-06-17	0	18	bleb+	Cibtim T	0	2	0.561
79	4405629	1	53	1	1	22-10-2016	Lopress	2	2	5	0	18	0.8	24.98	16-03-2017	0	07-04-17	0.00	13	vascularised bleb	0	LSL	22-04-17	0.00	10	bleb	0	0	25-05-17	0.00	10	low bleb	0	RSR	22-07-17	0	12	bleb	0	0	1	0.551
80	4446514	2	75	1	1	Dec-16	Bidin LS	2	2	4	0	14	0.3	23.26	19-04-2017	0	05-05-17	0.00	16	low bleb	0	LSL	22-05-17	0.00	4	diffuse bleb	0	0	07-06-17	0.00	4	diffuse bleb	0	0	07-07-17	0	10	diffuse bleb	0	0	1	0.551
81	4121853	2	68	2	1	11-06-2015	Misopt	2	2	9	0	20	0.6	22.72	16-03-2017	0	01-03-17	0.00	16	elevated flat vascularised bleb	0	LSL	15-03-17	0.00	11	vascularise d bleb	0	LSL	01-07-17	0.00	10	low bleb	0	0	01-08-17	0.00	10	low bleb	0	0	1	0.535
82	3487105	2	53	1	1	2013	Travo Z, Timolet OD	1	3	48	48	23	0.3	23.68	25-04-2017	0	11-05-17	0.00	22	diffuse bleb	0	RSR	25-05-17	0.00	16	mild conjunctiva retraction	0	LSL	13-07-17	0.00	12	avascular bleb	0	0	11-08-17	0.00	13	avascular bleb	0	0	1	0.502
83	4309759	2	81	1	2	18-05-2016	shift to Betabrim Dorzox	2	4	3	0	20	0.5	22.73	11-08-2016	0	24-08-16	0.20	12	bleb on pressure	0	0	13-09-16	0.20	12	low bleb+	0	anchoring suture release	11-10-16	0.20	12	low bleb	0	SR	19-12-16	0.2	12	low bleb	0	0	1	0.519
84	4476117	2	67	1	1	2015	Combigan	2	4	24	0	18	0.5	22.74	16-03-2017	0	01-04-17	0.00	19	bleb raised on digital massage	0	LSL	21-04-17	0.00	20	bleb fibrosis	Combigan	0	11-07-17	0.00	13	fibrosed bleb	Combigan BD	0	07-08-17	0	15	fibrosed bleb	Comigan BD	0	2	0.545
86	3530522	2	61	2	1	2014	Dortas T	2	4	36	0	16	0.8	22.91	06-11-2016	0	21-01-16	0.00	19	diffuse bleb	0	RSR	04-02-16	0.00	11	diffuse bleb with mild vascularisa tion	0	0	02-03-16	0.00	13	bleb+	0	0	12-07-17	0	19	diffuse bleb	Lopres	0	2	0.486
87	3825640	1	60	1	1	30-07-2014	Brimolol Latoprost RT	1	3	24	24	12	0.3	23.26	09-01-2016	0	25-01-16	0.00	20	flat bleb	0	RSR	09-02-16	0.00	20	flat bleb+	0	RSR	03-03-16	0.00	16	low bleb	0	LSL	28-06-16	0	13	low bleb	0	0	1	0.519
88	4189015	1	73	1	1	28-10-2015	Dorsum T	2	4	3	0	18	0.6	22.6	09-01-2016	0	18-01-16	0.20	19	low bleb	0	RSR	25-01-16	0.00	12	low bleb	0	0	08-02-16	0.00	14	bleb+	0	0	11-08-16	0	20	low bleb	Auroprost RT	0	2	0.502
89	3066215	1	76	1	1	07-05-2015	Misopt	2	2	8	0	14	0.2	22.4	09-01-2016	0	23-01-16	0.30	10	low vascularised bleb	0	RSR	04-02-16	0.20	10	low bleb	0	RSR	18-02-16	0.20	14	flat bleb	0	LSL	31-01-17	0.2	10	low bleb	0	0	1	0.486
90	3990442	2	68	1	1	05-03-2015	Brimolol	2	4	10	0	18	1	23.38	08-01-2016	0	23-01-16	0.20	24	bleb+	0	LSL	09-02-16	0.00	18	low bleb	0	LSL	09-03-16	0.00	13	bleb+	0	0	16-06-16	0	7	bleb+	0	0	1	0.551
91	4118987	1	62	1	2	2013	Auroprost RT	1	3	36	36	20	0.6	23.18	11-01-2016	0	26-01-16	0.20	17	bleb raised on digital massage	0	LSL	12-02-16	0.20	8	bleb+	0	0	12-03-16	0.20	12	bleb+	0	LSL	28-12-16	0.2	18	elevated bleb	0	0	1	0.497
92	4162454	1	46	1	1	16-10-2015	Brimolol	2	4	3	0	10	0.2	24.32	12-01-2016	0	27-01-16	0.00	14	bleb+	0	RSR	11-02-16	0.00	13	low bleb	0	RSR	09-03-16	0.00	20	?tenons cyst	Bleb needling	11-08-16	0	16	low bleb	0	0	2	0.495	
93	4133959	1	70	2	1	30-09-2015	lobrim	2	2	4	0	11	0.8	22.42	12-01-2016	0	23-01-16	0.20	10	flat bleb	0	LSL	06-02-16	0.20	10	low bleb	0	LSL	20-02-16	0.20	14	bleb+	0	LSL	11-08-16	0.2	8	good bleb+	0	0	1	0.502
94	4188706	2	58	1	1	28-10-2015	Brimolol	2	4	3	0	28	1.01	22.67	19-01-2016	cheese wiring flap	03-02-16	0.20	28	vascularised bleb	0	RSR	17-02-16	0.00	28	low bleb	0	LSL	04-03-16	0.00	26	fibrosed bleb	0	LSL	17-03-16	0	24	low bleb	Combigan and Dorzox	Bleb needling	2	0.584
95	4185201	2	61	2	1	23-12-2015	Aurotim e/d	2	2	9	0	11	0.8	22.89	15-09-2016	0	30-09-16	0.20	9	flat bleb	0	LSL	07-10-16	0.20	10	bleb	0	0	24-10-16	0.00	10	bleb +	0	LSL	27-01-17	0	15	bleb+	0	0	1	0.47
96	4095110	2	74	1	1	03-08-2015	Timolet OD	2	2	5	0	20	0.6	22.97	19-01-2016	0	03-02-16	0.20	20	vascularised bleb	0	RSR	10-02-16	0.20	15	good bleb	0	LSL	02-03-16	0.20	16	good bleb	0	0	02-06-16	0.20	15	good bleb	0	0	1	0.535
97	4185201	1	61	2	1	23-12-2015	Aurotim e/d	2	2	3	0	10	0.6	22.99	23-01-2016	0	08-02-16	0.20	12	low bleb	0	RSR	17-02-16	0.20	7	bleb +	0	LSL	31-03-16	0.20	12	flat bleb	0	0	23-06-16	0.2	18	bleb+	0	0	1	0.47
98	3907685	1	57	2	1	27-11-2014	Auroprost RT e/d	2	4	24	24	14	0.5	22.04	08-02-2016	0	08-02-16	0.30	16	vascularised bleb	0	LSL	22-02-16	0.30	16	flat bleb	0	LSL	15-04-16	0.30	13	bleb+	0	0	17-10-16	0.3	14	bleb+	0	0	1	0.502
99	4129116	1	82	1	1	24-09-2015	Betabrim	2	4	4	0	17	0.3	23.06	28-01-2016	0	08-02-16	0.20	12	bleb+	0	LSL	19-02-16	0.20	11	bleb+	0	LSL	21-04-16	0.00	12	bleb+	0	0	12-05-17	0	15	bleb	0	0	1	0.535
100	2384819	2	69	1	1	05-08-2015	Alphagan P	2	2	4	0	20	0.2	22.63	21-01-2016	0	17-02-16	0.00	16	low bleb	0	LSL	09-03-16	0.00	16	low bleb	0	LSL	06-04-16	0.00	13	flat bleb	Nuclear fragment removal	09-08-17	0	13	low bleb	0	0	1	0.551	
101	2286967	2	63	2	1	08-10-2008	Ganfort	1	3	96	96	20	0.5	24.61	20-01-2016	0	04-02-16	0.00	23	low bleb	0	LSL	16-02-16	0.00	22	bleb fibrosis	0	LSL	26-02-16	0.00	20	low bleb	Ganfort	LSL	16-06-16	0	12	low bleb	Ganfort	0	2	0.519
102	4182805	1	81	2	1	19-10-2015	Glucamol	2	2	3	0	16	0.8	23.06	20-01-2016	0	04-02-16	1.00	30	bleb+	Glucol mol	LSL	11-02-16	1.00	12	bleb+	Glucol mol	LSL	18-02-16	1.00	10	bleb	0	LSL	11-05							