

**COMPARITIVE STUDY BETWEEN SURGICAL AND NONSURGICAL  
MANAGEMENT IN PATIENTS WITH OBSTRUCTIVE JAUNDICE DUE TO  
CHOLEDOCHOLITHIASIS**



**By**

**DR.P.GUNASEELAN.,**

**Dissertation Submitted to the**

**TAMILNADU DR MGR MEDICAL UNIVERSITY**

**In partial fulfillment**

**Of the requirements for the Degree of**

**MASTER OF SURGERY**

**In**

**GENERAL GURGERY**

**Under the guidance of**

**PROF.P. RAGUMANI .,M S ., PROFESSOR**

**DEPARTMENT OF GENERAL SURGERY**

**MMC & RGGGH**

**DEPARTMENT OF GENERAL SURGERY**  
**MADRAS MEDICAL COLLEGE AND RGGGH**  
**CHENNAI – 600 003**

## **DECLARATION BY THE CANDIDATE**

I hereby declare that this dissertation **"COMPARITIVE STUDY BETWEEN SURGICAL AND NONSURGICAL MANAGEMENT IN PATIENTS WITH OBSTRUCTIVE JAUNDICE DUE TO CHOLEDOCHOLITHIASIS "** is a bonafide and genuine research work carried out by me under the guidance of PROF.P.RAGUMANI., M S., Professor, Department of General Surgery, MMC & RGGGH , CHENNAI.

**DATE:**

**PLACE:**

**DR P.GUNASEELAN**

**PG IN GENERAL SURGERY**

**MMC & RGGGH**

# **CERTIFICATE BY THE GUIDE**

**This to certify that the dissertation entitled**

**“COMPARITIVE STUDY BETWEEN SURGICAL AND NONSURGICAL  
MANAGEMENT IN PATIENTS WITH OBSTRUCTIVE JAUNDICE DUE  
TO CHOLEDOCHOLITHIASIS”**

**is a bonafide**

**research work done by Dr. .P.GUNASEELN in partial**

**fulfillment of the requirement for the degree of**

**Master of Surgery in General Surgery.**

**Date :**

**PROF P.RAGUMANI.,M S .,**

**Place:**

**PROFESSOR**

**DEPT. OF GENERAL SURGERY**

**MMC & RGGGH**

**ENDORSEMENT BY**  
**THE HEAD OF THE DEPARTMENT AND**  
**DEAN**

**This to certify that the dissertation entitled**  
**“COMPARITIVE STUDY BETWEEN SURGICAL AND NONSURGICAL**  
**MANAGEMENT IN PATIENTS WITH OBSTRUCTIVE JAUNDICE DUE**  
**TO CHOLEDOCHOLITHIASIS”**

**is a bonafide research work done by Dr.P.GUNASEELAN under the**  
**guidance of PROF P RAGUMANI., M S., Professor, Department of General**  
**Surgery , MMC & RGGGH , CHENNAI.**

**PROF. S. DEIVANAYAGAM**

HOD, Dept. Of General Surgery

MMC & RGGGH, Chennai.

**Date :**

**Place :**

**PROF. V. KANAGASABAI**

THE DEAN,

MMC & RGGGH

**Date :**

**Place :**

## **ACKNOWLEDGEMENTS**

I express my deep sense of gratitude and indebtedness to my respected teacher and guide, **PROF P . RAGUMANI .**, Professor , Department of General Surgery , MMC & RGGGH, whose valuable guidance and constant help have gone a long way in the preparation of this dissertation.

I acknowledge my sincere and heartfelt thanks with gratitude to **PROF. S. DEIVANAYAGAM.**, Professor and Head , Department of General Surgery, MMC & RGGGH for his constant help , advise and management .

I express my sincere and heartfelt gratitude to my former chiefs PROF A. PERIASAMY M S., for his clinical classes and lectures and whose valuable guidance and constant help have gone a long way in the preparation of this dissertation.

I am also thankful to Assitant professors , DR. MADHIVADHANAM., DR. N.SELVARAJ, DR. PARIMALA, DR. ABDUL RAHIM , DR. KOPERUNDEVI., for their timely suggestions.

I express my thanks to the DEAN , Madras Medical College and RGGGH, CHENNAI , for allowing me to utilise the resources of the college and hospital for this study.

I express my thanks to all all of the staff members of Department of General Surgery , and all my postgraduate colleagues and friends for their help during my study and preparation of this dissertation.

I always remember my family , for their everlasting blessings and encouragement.

Lastly , I express my thanks to my patients without them this study would not have been possible.

**DATE**

**DR P.GUNASEELAN**

**PLACE:**

**PG IN GENERAL SURGERY**

**MMC & RGGGH**

## **LIST OF ABBREVIATIONS USED**

1. CBD          Common bile duct
2. CBDE        Common bile duct exploration
3. DB          Direct Bilirubin
4. DOA         Date of admission
5. DOD         Date of discharge
6. DOS         Date of Surgery
7. ERCP        Endoscopic retrograde cholangiopancreatography
8. GB          Gall bladder
9. IP.No        In patient number
10. IOC        Intra operative cholangiogram



- 11. LFT      Liver function test
- 12. LRTI      Lower respiratory tract infection
- 13. MRCP      Magnetic resonance cholangiopancreatography
- 14. SSI      Surgical site infection
- 15. TB      Total bilirubin
- 16. TDS      Trans duodenal sphincterotomy
- 17. USG      Ultrasonography abdomen
- 18. PT      Prothrombin time

## **ABSTRACT:**

### **BACKGROUND:**

Obstructive jaundice is a frequent manifestation of biliary tract disorders. Evaluation and management of patients with jaundice is one of the challenging problems confronting the surgeon. CBD stones usually remain asymptomatic. Stones in biliary tree is the most common cause of obstructive jaundice. 10% to 18% of patients undergoing cholecystectomy for gallstones have CBD stones.

### **OBJECTIVE:**

1. ERCP versus open surgical bile duct clearance.
2. To compare the post procedural morbidity and mortality

### **MATERIALS AND METHODS:**

50 Patients with obstructive jaundice due to choledocholithiasis in Rajiv Gandhi Government General hospital were studied between June 2011 to December 2013

### **RESULTS:**

ERCP was less successful than open surgery in CBD stone clearance. There was increased rate of post operative morbidity in patients treated with open surgery.

**CONCLUSION:**

Open surgery has got high post procedural morbidity and low failure rate when compared to ERCP.

# **TABLE OF CONTENTS**

<b>CHAPTER</b>	<b>PAGE NO.</b>
1.Introduction	
2. Review of Literature	
3. Methodology	
4. Results	
5. Discussion	
6. Conclusion	
7. Summary	
8. Bibliography	
9. Annexure	

# **1.INTRODUCTION**

cholestatic jaundice is a frequent manifestation of biliary tract disorders. Evaluation and management of patients with jaundice is one of the challenging problems confronting the surgeon.

Cholelithiasis is a common surgical problem which makes Cholecystectomy one of the most frequently performed surgical procedures. CBD stones complicate the working and management of cholelithiasis necessitating additional diagnostic and therapeutic procedures and adds to morbidity and mortality of gall stone disease.

Although the stones in the CBD may be silent, the development of symptoms is potentially serious; obstructive jaundice, ascending cholangitis, acute pancreatitis are all associated with serious morbidity and at times, mortality which need immediate attention.

Common bile duct stones are present in approximately 5% of the patients undergoing elective cholecystectomy and 10% of patients with acute cholecystitis. No single blood test or combination of blood tests can predict whether or not a CBD stone is present. Intraoperative cholangiography is a gold standard for diagnosis, but CBD stones can be diagnosed preoperatively with ultrasound, ERCP or MRCP.

If CBD stones are diagnosed preoperatively, several different treatment modalities can be utilized. The factors that determine the optimal approach include the patient's age and general condition.

In the era of open cholecystectomy, most CBD stones found at surgery were managed surgically with only a minority managed by the alternative, namely, endoscopic retrograde cholangiopancreatography with or without endoscopic sphincterotomy (ERCP/ES) (Fletcher 1994). Studies suggested that surgical CBD stone extraction was the recommended option.

## **2. REVIEW OF LITERATURE**

### **HISTORICAL PERSPECTIVE**

The first open cholecystectomy was performed by Lagenbuch in 1882 .The first surgical exploration of the common bile duct was done in 1890 by Ludwig Courvoisier, a Swiss surgeon who made an incision in the common bile duct and removed a gall stone.

Choledocholithiasis is present in approximately in 10% of those who present for cholecystectomy. Definitive treatment of these patients include cholecystectomy and clearance of the entire ductal system. Courvoisier answered this challenge in the era of open biliary surgery in 1890, nearly eight years after Langenbuch performed his first cholecystectomy in 1882.

One of the first descriptions of common bile duct pathology was the report of cholangitis by Jean Martin Charcot, a French physician. In 1877, he published the clinical symptoms associated with the passage of common duct stones that we now know as Charcot's Triad- Right upper quadrant pain, fever with chills and jaundice . These clinical findings were extended by Telfer Reynolds, a hepatologist in Los Angeles, who recognized the presence of hypotension and altered mental status related to sepsis in cholangitis. Imaging of the biliary tree began with cholecystography by Evarts Graham and Warren Cole in 1924 .

Transhepaticocholangiography was developed by Carter and Saypol in 1952. The introduction of intraoperative cholangiography by Mirrizi in 1934 helped to further refine the indications for the CBD exploration.

An ironic historic vignette involves one of America's most prominent surgeon – William Stewart Halsted and his travails with the CBD. William Halsted died in 1922 following complications from his own two bile duct operations.

Hans Kehr, a German surgeon, contributed to biliary surgery by his book “The Practice of Biliary Tract Surgery in Words and Pictures” and development of the T-tube, which is still known as Kehr's Tube. For surgeons practicing from 1940 to 1990, open CBD exploration was a commonly performed operation.

The development of ERCP in 1968 and endoscopic sphincterotomy in 1974 allowed removal of common duct stones without a laparotomy. Though initially applied to patients felt to be poor surgical candidates, endoscopic transpapillary therapy gained increasing popularity over the next 20 years. One hundred years later (from the first cholecystectomy) in late 1980s, laparoscopic cholecystectomy was introduced, and soon became the standard of care for treatment. This was soon followed by the introduction of several minimally invasive techniques that have proven successful in treatment of choledocholithiasis in the laparoscopic era of biliary tract surgery.



## ANATOMY

### COMMON BILE DUCT(DUCTUS CHOLEDOCHUS):

The common bile duct begins at the union of the cystic and common hepatic ducts and ends at the papilla of Vater in the second part of the duodenum. Length of CBD varies from 5 cm to 15 cm. The diameter of CBD varies from 4mm to 6 mm.

The common bile duct (CBD) can be divided into four portions or segments

1. Supraduodenal - average length of 2 cm
2. Retroduodenal – average length of 1.5 cm
3. Pancreatic – average length of 3 cm
4. Intraduodenal – average length of 1.1 cm.



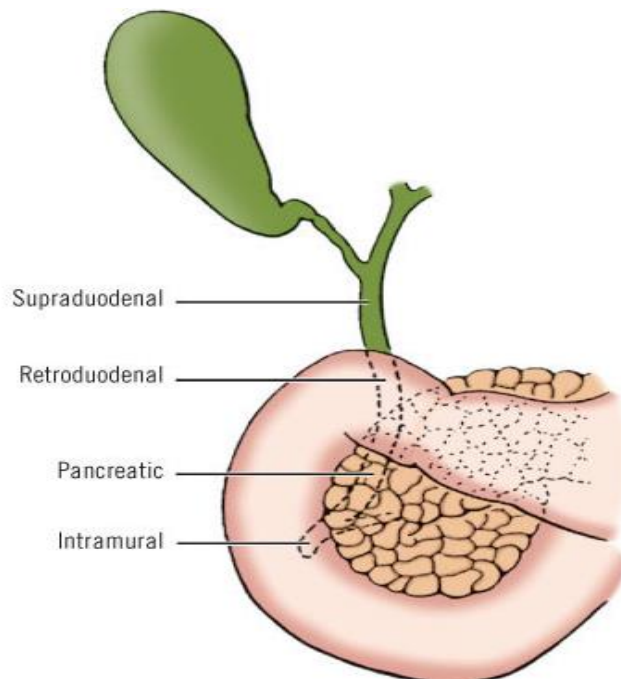

### **Supraduodenal Portion**

This part lies between the two leaves of the hepatoduodenal ligament, in front of the foramen of Winslow to the right of the hepatic artery, and anterior to the portal vein. One or more of the following may cross the supraduodenal portion anteriorly: right gastric, right hepatic, supraduodenal or even gastroduodenal artery. The relation of the right hepatic artery may lie to the right, left, anterior or posterior to the common bile duct.

### **Retroduodenal Portion**

This part lies between the superior margin of the first part of the duodenum and the superior margin of the head of pancreas. The gastroduodenal artery is to the left and the posterosuperior pancreaticoduodenal artery crosses first anterior to the bile ducts and then posterior to the duct just before it enters the duodenum.

### **Pancreatic Portion**

The pancreatic portion is covered by a pancreatic extension (tongue) in various proportions from completely covered (30%) to partially covered (44%) to uncovered (16.5%). The above description predicts the ease with which stone may be palpated after mobilization of Second part of the duodenum with Kocher's Maneuver.

## Intramural:

This part passes obliquely through the duodenal wall together with main pancreatic duct. Within the wall, the length average 15 mm<sup>10</sup> as it enters the wall, the common bile duct decreases in diameter from 5.7 to 3.3 mm<sup>11</sup>. The two ducts lie side by side with a common adventitia for several millimeters. The dividing septum becomes reduced to a mucosal membrane just before the confluence of the ducts.

The duodenal papilla (of Vater) lies at the end of the Intramural portion of the CBD. It is on the posteromedial wall of the second part of the duodenum. The distance of the papilla from the Pylorus is highly variable from 8 to 12 cm.

There is a complex of four sphincter composed of circular or spiral smooth muscle fibres surrounding the intramural portion of the CBD and pancreatic ducts. The sphincter is developmentally and functionally distinct from the duodenal musculature. The entire complex is called sphincter of oddi



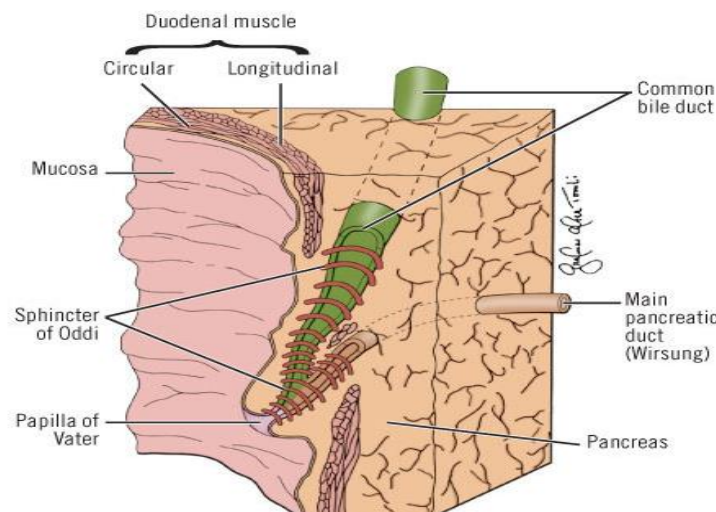

Incision of 5 mm steps while testing with a suitable dilator will help limit the incision of papillotomy to the shortest length necessary. On mucosal surface, the duodenal papilla of Vater is found where a longitudinal mucosal fold meets a transverse fold to form a T. The Ampulla is the common pancreaticobiliary channel below the junction of the ducts within the papilla.

It is classed into 3 types based on Michel's description .

**Type 1.** The pancreatic duct opens into the CBD, but at a variable distance from the orifice of duodenal papilla (85%).

**Type 2.** The pancreatic and CBD open separately on the duodenal papilla (5%).

**Type 3.** The pancreatic and CBD open into the duodenum at separate points (9%).

### **Diameter of the CBD**

The diameter measured varies with procedure performed to measure it . (Surgical inspection, cholangiogram, USG).

A CBD has been considered to be definitely enlarged, when:

> 8mm Drouin, 1964

> 10 mm Roux et al, 1959

> 12 mm LeQuesne et al, 1959

> 15 mm Longmire, 1963.

Hence, there is no consensus. But there is agreement on the fact that a CBD less than 5.7 mm is certainly normal and one over 10.8 mm indicates obstruction.

Ducts between these values must be considered equivocal. At 10.2 mm, the probability of pathology in the duct is 50%.

### **Arterial Supply of the CBD**

The upper portion is supplied by the cystic artery. The lower portion is supplied by a branch from posteriosuperior pancreaticoduodenal and retroduodenal artery.

There is a subepithelial, intramural and an epicholedocal plexus of vessels around the CBD. These provide collateral circulation between the cystic artery above and the superior pancreaticoduodenal artery below. Gastroduodenal branches to CBD runs on the side of CBD at 3 'o' clock and 9 'o' clock position.



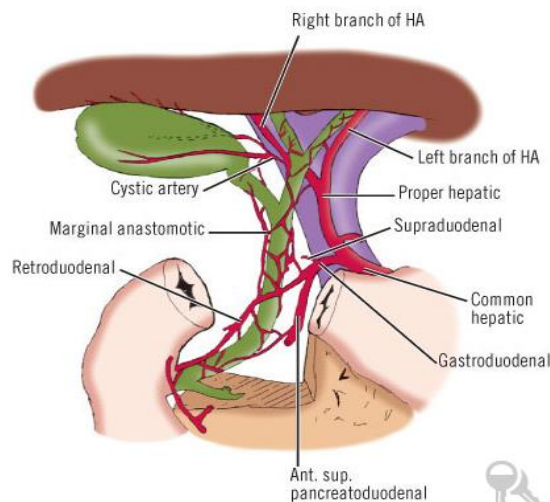

### **Venous Drainage of the CBD**

The upper portion drains via the cystic vein into the hepatic vein. An

Epicholedocal venous plexus on the CBD helps the surgeon identify the CBD.

However stripping of the CBD is not permissible.

## **Lymphatic Drainage**

The CBD drains into pericholedocal nodes which in turn drain into preaortic nodes around the celiac and superior mesenteric artery.

## **Nerve Supply**

Both sympathetic and parasympathetic (vagal) fibres derived from the celiac plexus reach the biliary tract as they follow the hepatic artery and its branches. The action of sympathetic nerves is vasomotor but that of parasympathetic is not known. Complete vagotomy does not impair bile output but it appears to result in a permanently enlarged gall bladder.

## **CHOLEDOCHOLITHIASIS**

Common bile duct stones are classified both by their point of origin as well as the time at which they are discovered relative to cholecystectomy.

### **A. Point of Origin:**

#### **1. Secondary Bile Duct Stones:**

These form in the gall bladder and pass down through the cystic duct into the CBD. Most CBD stones are of this type. Therefore, patients with CBD stones usually have gallstones. Even in cases where the gall bladder does not contain stone, chronic inflammatory changes in its wall and sludge in its Lumen indicate the presence of stones previously.

## **2.Primary Bile Duct Stone:**

To prove, that a stone originated in the CBD, is difficult except in cases of gall bladder agenesis. Saharia et al proposed the following criteria for primary CBD stones.

Patient should meet all the criteria, viz :

- ☐ Previous cholecystectomy with/without CBD Exploration.
- ☐ At least two years of symptom free interval after previous biliary surgery.
- ☐ Soft friable brown stones/ sludge in CBD.
- ☐ Absence of a long cystic duct or biliary stricture due to previous surgery.

Primary CBD stones are associated with the biliary stasis and infection. They are usually brown pigment type, which are soft and crumble easily when manipulated. The causes of the biliary stasis, which lead to their development, include biliary stricture, papillary stenosis or sphincter of oddi dysfunction. The incidence of primary CBD stone varies from 4% to 56% in different studies. The incidence of secondary CBD stone is age sensitive and varies from 11% to 18% as older patient have had gallstones for a longer period of time.

## **B. In Relation to Cholecystectomy:**

### **1. Retained:**

CBD stones are defined as retained if they are discovered within 2 years of cholecystectomy. The stones have characteristics of secondary stones.

### **2. Recurrent:**

CBD stones are defined as recurrent if they are detected more than 2 years following cholecystectomy.

## **NATURAL HISTORY OF CBD STONES**

CBD stones may remain asymptomatic for long periods. Clinically silent passage into the duodenum is known to occur in CBD stones, when they cause symptoms, present with major complications like cholangitis or pancreatitis. The morbidity of CBD stone is mainly due to biliary obstruction. CBD stones usually come to rest at the lower end of the CBD, at the ampulla of Vater. CBD obstruction causes the proximal duct to dilate and increases the pressure inside the duct. Normal intraductal pressure is 10 – 15 cm of H<sub>2</sub>O. This rises to 25-40 cm of H<sub>2</sub>O with complete obstruction. When the pressure increases to >15cm of H<sub>2</sub>O, bile flow decreases and flow stops at 30cm of H<sub>2</sub>O pressure. Therefore, during contact dissolution of retained CBD stone the pressure inside the duct should be monitored and maintained at below 15 cm of H<sub>2</sub>O. The degree and rate of onset of



obstruction and the amount of bacterial contamination of bile are the major factors that determine the symptoms. Acute obstruction usually causes biliary colic and Jaundice. Gradually developing obstruction may present with Jaundice alone. If bacteria proliferate cholangitis may result. In patients who have had recurrent bouts of cholangitis, the duct may become fibrotic and unable to dilate. If the obstruction is low grade and intermittent, the duct may not be dilated. If incomplete obstruction persists for a long time before a diagnosis is made secondary biliary cirrhosis with portal hypertension may develop which ultimately may progress to hepatic failure. To summarize the clinical cause may be complicated by acute gall stone pancreatitis, cholangitis or rarely hepatic abscess. The average time for choledocholithiasis to lead to biliary cirrhosis is 5 yrs depending on the extent of obstruction.

## **COMPOSITION OF CBD STONES**

### **1.Primary Stones.**

They usually are of the brown pigment variety. These tend to be lower in cholesterol content and higher in bilirubin content secondary to biliary stasis and bacterial infection.

### **2. Secondary Stones.**

These are cholesterol stones in 75% and black pigment stones in 25% of patients. Cholesterol stones are formed in the presence of cholesterol saturation,

biliary stasis, and nucleating factors. The formation of black pigment stones is associated with hemolytic disorders, cirrhosis, ileal resections, prolonged fasting and total parenteral nutrition.

### **INDICATORS OF CHOLEDOCHOLITHIASIS.**

<b>INDICATOR</b>	<b>SENSITIVITY</b>	<b>SPECIFICITY</b>
<b>Cholangitis</b>	<b>11%</b>	<b>99%</b>
<b>Choledocholithiasis on USG</b>	<b>38%</b>	<b>100%</b>
<b>Preoperative jaundice</b>	<b>36%</b>	<b>97%</b>
<b>Dilated CBD on USG</b>	<b>42%</b>	<b>96%</b>
<b>Jaundice</b>	<b>39%</b>	<b>92%</b>
<b>Elevated bilirubin</b>	<b>69%</b>	<b>88%</b>
<b>Elevated alkaline phosphatase</b>	<b>57%</b>	<b>86%</b>
<b>Pancreatitis</b>	<b>10%</b>	<b>95%</b>
<b>Acute cholecystitis</b>	<b>50%</b>	<b>76%</b>
<b>Elevated amylase</b>	<b>11%</b>	<b>95%</b>

### **DIAGNOSIS AND EVALUATION**

In the last decade, many refinements and advancements have been made in radiology; endoscopy and clinical laboratory testing that have improved the

diagnosis and evaluation of patients with choledocholithiasis and cholangitis. In some respect, the available tests are so numerous that care must be exercised to avoid over utilizing them. A careful old-fashioned but time honoured history and physical examination will guide the clinician in the proper direction in most cases.

A patient with symptomatic CBD stones may have the following:

## **CLINICAL FEATURES**

### **1) Pain.**

Abdominal pain commonly is intermittent but may be constant also. The pain is usually present as a deep visceral, mid epigastric pain and is often associated with nausea and or vomiting. Presence of fever points to cholangitis whereas in 20% of patients, back pain may be the prominent symptom and raises the possibility of associated pancreatitis.

### **2) Obstructive Jaundice.**

A small stone passes into the bile duct and impacts in the ampulla, causing pain and jaundice. The severity of jaundice depends on the duration of obstruction, but as the stone passes on, the jaundice resolves spontaneously. More commonly, there is a larger stone or stones within a dilated

bile duct. Sometimes, the number of stones in the duct leads to significant impairment of bile flow. At other times, a stone moves up and down within the duct and acts as a 'ball Valve', causing pain and jaundice when it impacts, but allowing the symptoms to resolve spontaneously as the stone floats up. The site of impaction is usually immediately above the ampulla, but it may be above a fibrotic narrowing in the bile duct, caused by the stone themselves. Complete impaction of a stone causes severe, progressive jaundice. Stones in the bile duct cause pain. However, from pain alone it is not easy to diagnose obstructive jaundice due to stone from that due to malignant disease.

### **3) Ascending Cholangitis**

The classic presentation of patient with cholangitis was described as fever, jaundice and abdominal pain by Charcot. However, 1/3 to 1/2 of patients will not have the complete triad. Reynolds and Dargan added the presenting symptom of shock and mental obtundation to the triad, to describe a group of patients with severe forms of the disease. Cholangitis is always associated with some degree of obstruction within the bile duct; stones in the duct are the cause in 80% of cases. Bile duct obstruction by stone release cytokine, which activate bacterial biofilm on these stones. There is a synergy of aerobic (*E.coli*, *S.fecalis*) and anerobic (*B.fragilis*, *clostridium perfringens*).

#### **4) Acute Pancreatitis**

Impaction of small stone at the ampulla and occlusion of pancreatic duct is a cause of acute pancreatitis. An early ultrasonographic examination of the biliary tract is therefore essential in every patient who is admitted with acute pancreatitis, particularly, if there is any change in the liver function tests. A few have evidence of a stone in the bile duct and an immediate endoscopic sphincterotomy and extraction of the stone may abort the episode of pancreatitis. The following signs may be present:

Patient may be icteric and toxic, with high fever and chills or may appear to be perfectly healthy. A palpable gall bladder is unusual in patients with obstructive jaundice from common duct stone because, the obstruction is transient and partial, and scarring of the gall bladder renders it inelastic and non-distensible (Courvoisier's law). Tenderness may be present in the right upper quadrant but is not as marked as in acute cholecystitis. Tender hepatic enlargement may occur.

#### **BIOCHEMICAL PARAMETERS:**

##### **1. Serum Bilirubin:**

In the routine clinical laboratory, total and direct reacting bilirubin are determined. Conjugated (direct) can be accurately assessed by high performance liquid chromatography; this has been found highly specific for cholestatic liver disease. A rise in serum bilirubin often appears within 24 hr after the onset of

symptoms. The absolute level usually remains under 10 mg/dl and most are in the range of 2-4 mg/dl. The direct (conjugated) fraction exceeds the indirect, but the later becomes elevated in most cases. Bilirubin levels do not ordinarily reach the high values seen in malignant tumour because the obstruction is usually transient and incomplete. In fact, fluctuating jaundice is so characteristic of choledocholithiasis that it fairly reliably differentiates between benign and malignant obstruction. After long standing obstruction bilirubin becomes covalently bound to serum albumin C, the so called delta bilirubin . This fraction disappears from serum with half life of albumin (20 days); this phenomenon accounts for the slow resolution of jaundice after relief of standing obstruction in spite of otherwise normal liver function.

## **2.Serum Alkaline Phosphatase**

The serum alkaline phosphatase level usually rises after biliary obstruction and may be the only chemical abnormality in patients without jaundice. The elevation of alkaline phosphatase in hepatobiliary disease is due to increased synthesis perhaps, stimulated by bile acids<sup>39</sup>. This explains why in patients with acute biliary obstruction, the elevation of alkaline phosphatase often lags behind the onset of symptom and even jaundice. When obstruction is relieved, the alkaline phosphatase and bilirubin levels return to normal within 1 – 2 weeks with the

exception that the former may remain elevated longer if the obstruction was prolonged.

### **3. Gamma-glutamyl transpeptidase (GGT)**

GGT increases markedly (upto 40 fold) in mechanical bile duct obstruction. It has been proposed that the ALT/GGT ratio was better able to differentiate between obstructive jaundice and hepatitis than alkaline phosphatase or any of the enzymes taken alone.

## **RADIOLOGICAL IMAGING**

### **Abdominal Sonography**

This is the first imaging investigation of choice to be used as it needs no special preparation, involves no ionizing radiation, simple to perform, provides accurate anatomic information, is portable and is non-invasive. It has been the single most valuable screening tests in the jaundiced patient in recent years . The presence of associated gall bladder stone can be confirmed in >98% and dilation of the intrahepatic biliary system can be identified. Unfortunately, its sensitivity for the detection of the CBD stone is only 15% to 30%. This is because the distal end of CBD is frequently obscured by duodenal or colonic gas. The presence of a stone can be inferred by the presence of dilated CBD, This has a sensitivity of 75%, the normal CBD measures 6 mm on ultrasound, and USG can often determine the

cause of obstruction. The demonstration of stones in the CBD depends upon their size and position. Large stones(>5 mm) usually can be visualised. Smaller stones may not cast an acoustic shadow and are more difficult to detect because, they lodge further down the duct, where duodenal gas may degrade the image.

Ultrasound has proved to be thoroughly reliable for detection of biliary dilation but it can be misleading in rare cases in which a partial obstruction is examined early, after the onset of obstruction before the dilation has developed .

### **Endoscopic Ultrasound**

Endoscopic ultrasound is a semi-invasive test that can be performed with very low rates of complications(< 0.1%) . The negative predictive value of endoscopic ultrasound is more than 97%. Therefore, when endoscopic ultrasound is negative for CBD stones, ERCP or intraoperative cholangiography can be avoided.

### **Magnetic Resonance Cholangiopancreatography (MRCP)**

MRCP has recently been developed as another non-invasive means of imaging the biliary tract. MRCP can diagnose CBD stones with sensitivity of 90%, a specificity of 100% and an overall diagnostic accuracy of 97%. The main



advantage is that it allows for direct imaging of biliary tract without the need for contrast or an invasive procedure. The disadvantages include high cost, lack of availability and lack of therapeutic capacity. MRCP has been used to screen patients at low and moderate risk of having CBD stones prior to ERCP. A normal MRCP avoids the need for ERCP.

### **Intraoperative Cholangiography (IOC)**

IOC can be successfully accomplished in more than 95% of the cases. It should be carefully evaluated for filling defects within the ducts, presence of contrast in the duodenum and the intrahepatic biliary anatomy. Debate continues over the need to perform routine intraoperative cholangiography. Advocates of its routine use argue that asymptomatic CBD stones can be identified and biliary injury can be prevented by performing it routinely. Critics suggest that incidence of retained stones is no greater when cholangiography is performed selectively, based on clinical and laboratory criteria. The indicator for performing cholangiography during cholecystectomy include

- A dilated CBD
- A wide cystic duct
- Palpable CBD stones
- Elevated LFT
- History of cholangitis, pancreatitis

If these criteria are strictly followed, approximately 30% of the patients will require IOC at the time of cholecystectomy. IOC can identify the size, number and location of CBD stones in addition to defining biliary anatomy. This information is critical in choosing the most appropriate treatment for CBD stones.

## **PREOPERATIVE PREPARATION OF THE PATIENT WITH OBSTRUCTIVE JAUNDICE.**

Adequate timing of the surgical intervention and preparation of the patient for surgery are essential in management of patients with obstructive lesions of the biliary tract. Undue delays exceeding 3-4 weeks increase both morbidity and mortality rates following surgical intervention. Adequate preparation entails the correction of metabolic abnormalities, improvement of the general condition of the patient and measures to minimize the incidence of complications associated with prolonged or severe cholestasis include:

1. Infections: cholangitis, septicemia, wound infection
2. Disorders of the clotting mechanism
3. Renal failure
4. Liver failure
5. Fluid and electrolyte abnormalities.

No evidence exists to support that wound healing is impaired in the presence of jaundice. Wound healing problems are largely confined to patients with malignant obstruction and are result of the underlying disease and its association with poor nutritional state. Oral diet is the safest, as enteral nutrition is considered essential for the maintenance of the mucosal integrity of the gut against bacterial translocation. Hypokalemia is frequently present and should be managed. Intravenous isotonic saline should not be administered.

### **PREVENTION OF INFECTIVE COMPLICATIONS:**

Infections of the biliary tract is much more commonly present in ductal calculous disease. In the absence of stenting, the majority of infections associated with biliary tract disorders are aerobic in origin and most commonly due to Gram negative bacilli. The use of prophylactic antibiotic therapy with a cephalosporin or aminoglycoside or piperacillin has shown to reduce the incidence of postoperative wound infections, cholangitis and septicemia. Bacterial proliferation in the bile following exploration of the CBD and insertion of a T-tube is extremely common and may become a source of infection and lead to the formation of calcium bilirubinate stones as a result of the deconjugation of the bilirubin-glucoronide by glucorinidase producing bacteria, particularly E.coli. Thus, a closed system of drainage should always be used and a bile culture performed a few days before the

removal of the T- tube. A course of the appropriate antibiotic should be administered if the culture is positive.

## **CORRECTION OF DISORDERS OF COAGULATION**

The most common disorder of coagulation encountered in patients with large bile duct obstruction is a prolonged prothrombin time due to the deficiency of Vitamin-K dependent factors. The intramuscular injection of Phytomenadione (10-20mg) will reverse the multifactorial clotting factors deficiency within 1-3 days. In severe hepatic disease, if the prothrombin time remains prolonged despite the above treatment, administration of fresh frozen plasma is necessary in the peri-operative period.

## **PREVENTION OF RENAL FAILURE**

The association between post-operative renal failure and severe conjugated hyperbilirubinemia is well known but the underlying mechanism of the renal impairment is inadequately understood, although a reduced glomerular filtration is usually present. Irrespective of the exact cause of the renal damage, there is good evidence that adequate hydration and pre-operative induction of a natriuresis/diuresis reduces the incidence of renal failure after surgical intervention in jaundiced patients. It is current routine practice to administer intravenous fluids

(5% dextrose saline) for 12-24 hrs before surgery. This is followed by an osmotic diuretic (mannitol) or a loop diuretic (frusemide) administered intravenously at the time of induction of anaesthesia. All patients undergoing surgery should be catheterized and urine output measured hourly. Further administration of diuretics (mannitol or frusemide) is indicated if the urine output falls consistently below 40 ml/h (despite adequate hydration and normovolemia) during surgery and subsequently thereafter.

## **MANAGEMENT OF CBD STONES**

The management of choledocholithiasis with or without cholangitis depends upon many variables which include:

- 1) Patients general and medical condition
- 2) Detection of stones in relation to cholecystectomy – prior, during or after cholecystectomy.
- 3) Experience of the surgeon
- 4) Availability and skill of endoscopists, interventional radiologists.

## **SURGICAL MANAGEMENT:**

### **Open Surgical Management**

While open cholecystectomy alone may be performed with little morbidity, and a mortality of less than 0.5%, the addition of an exploration of bile duct increases the morbidity and mortality by 3 to 7 times. This may be due to the

fact that the procedure is more often necessary in patients of advanced age and associated medical illness. In addition, the longer duration of the procedure and the presence of jaundice, cholangitis or pancreatitis in patients with CBD stones influence morbidity and mortality.

### **Indication for open CBD exploration**

- 1) Palpable stones in the CBD.
- 2) Jaundice with cholangitis
- 3) A stone visualized at intraoperative cholangiography
- 4) USG evidence of CBD stones.
- 5) Patients with failed endoscopic or laparoscopic CBD stone removal attempt.
- 6) Patients in whom an open cholecystectomy is performed for different reasons such as suspicion of cancer, presence of a biliary enteric fistula, Mirrizi's syndrome, should have palpation of the CBD and operative cholangiogram performed. If common bile duct stones are visualized, open CBD exploration is mandatory. Palpation of the CBD is often underestimated but is the most reliable indicator for choledochotomy, having an accuracy of 98% if a stone is judged palpable.

Obstructive jaundice with fever and chills is indicator of either cholangitis or acute cholecystitis. If patients with acute cholecystitis are excluded, this triad will

be associated with choledocholithiasis in approximately 97% of the patients. For the non jaundiced patient, per op cholangiography is with palpation of stones the most reliable determinant of the presence of CBD stones should be performed routinely at open cholecystectomy.

## **APPROACH TO THE CBD**

### **1. Supraduodenal :**

The common bile duct is exposed above the duodenum and it is helpful to mobilize the second part of the duodenum (Kocher's maneuver). The choledochostomy is longitudinal so as not to compromise the blood supply to the duct. The site of the choledochostomy is close to the duodenum to allow choledochoduodenostomy if required and to leave the greater length of bile duct above the choledochostomy should it be necessary to repair a postoperative bile duct stricture. The choledochostomy is performed on the anterolateral surface of the CBD in between two stay suture for a length of 2 cm subsequent to a needle choledochostomy which confirms the anatomical entity as the CBD. The sample bile is sent for culture and sensitivity. The common hepatic duct, right hepatic duct and left hepatic duct are explored using Desjardin's forceps and calculi removed. If duct contains small stones or sludge, irrigation can be done using normal saline. At the end of the procedure, a Kehr's T tube of 14Fr is inserted into CBD. The tube should preferably be of latex so as to form a well organized tract from the CBD to

the outside. It should be brought out through the lower end of incision over CBD, the short limb trimmed to 1 cm, the long limb brought out through a stab incision in the flank and CBD closed securely over T tube with interrupted PDS sutures.

### **Advantages of T Tube Drainage**

- 1) Decompression of the duct, in case of residual ductal obstruction.
- 2) Access for ductal imaging in the postoperative period.
- 3) Access for removal of residual common duct stones, should they be left after common bile duct exploration.

Postoperatively, the T – tube is allowed to drain freely into a sterile closed drainage bag. A T – tube cholangiogram is obtained on the ninth or tenth day after surgery, and if the duct is clear, the T – tube is clamped. Provided the patient does not develop any pain or discomfort, the tube can be removed after 24 hours of clamping it.

The only reliable method of confirming complete clearance of CBD is post exploratory T – tube cholangiography or choledochoscopy. Pitfalls of open CBD exploration include imaging the bile ducts, creating a false passage into the duodenum when probing the CBD, sepsis, failing to remove all of the biliary calculi.

## **2 Transduodenal**



This is carried out as a part of biliary enteric Drainage procedure or when CBD stone are present with CBD diameter  $< 4$  mm when supraduodenal exploration of CBD may have future risk of biliary stricture formation. It is further detailed under Biliary enteric drainage procedures.

### **3 Transcystic**

CBD may be explored in a dilated cystic duct and avoids the need for T – tube drainage.

### **Biliary Enteric Drainage Procedure**

Surgical biliary enteric drainage procedure must be considered in situations of:

- 1) Multiple stones
- 2) Incomplete removal of stones
- 3) Impacted distal bile duct stones.
- 4) Markedly dilated CBD.
- 5) Distal bile duct obstruction from tumour or stricture.
- 6) Re-occurrence after previous bile duct exploration.

The methods of surgical drainage include:

### **Transduodenal Sphincterotomy (TDS)**

It is employed when the common duct is less than 1.5cm in diameter in a young, low risk patient with a solitary impacted ampullary stone. However in elderly and high-risk patient with dilated ducts, choledochoduodenostomy is the procedure of choice. The duodenum is kocherised completely and the ampulla is located by passing a biliary Fogarty catheter through the CBD into the duodenum. A longitudinal duodenotomy is made over the ampulla. The duodenal wall at 11 O' clock is incised from the lip of the ampulla to a distance of 3 cm or the first transverse fold superior to the papilla. The duodenal mucosa and bile duct mucosa are approximated using fine absorbable sutures. The last suture must be placed at the apex to avoid duodenal leak. This procedure converts the ampulla into a wide stoma and hence incidence of retained stone is very less. The duodenotomy is closed transversely to prevent duodenal stenosis.

### **Complications**

- Acute pancreatitis.
- Restenosis of papille.
- Leak from duodenotomy.

### **Choledochoduodenostomy**

A dilated duct is the sine quo non for this procedure. It should not be performed with ducts less than 1.4cm in diameter and a duct narrower than 1.2 cm

is an absolute contraindication. The FUNNEL SYNDROME in which a distal bile duct stenosis is one of the most classic indication. Stomal patency is felt to be the most important factor for preventing both cholangitis and sump syndrome. Stoma of at least 14 mm, along with placing the anastomosis near the duodenum is important. This procedure is preferred because :

- The anastomosis between distal CBD and the adjacent duodenum is easily made.
- Danger of pancreatitis is absent.
- Long term results are good.

The choledochotomy is extended upto the duodenum for 2.5 cms. The duodenum is opened longitudinally for 1.5 cm along its superior border. A single layer absorbable interrupted suture in a side to side fashion are used to approximate CBD to duodenum. The knots shall be positioned outside, 2 mm apart. The anastomosis is started posteriorly - lower end of CBD opening to posterior lip of duodenotomy.

## **Complications**

- Bile leak
- Stricture at anastomosis leading to cholangitis.

- Sump Syndrome- It is caused by food and debris accumulating between the stones and the papilla of Vater. This leads to contamination of the large and small bile ducts with resulting recurrent cholangitis and even secondary biliary cirrhosis.

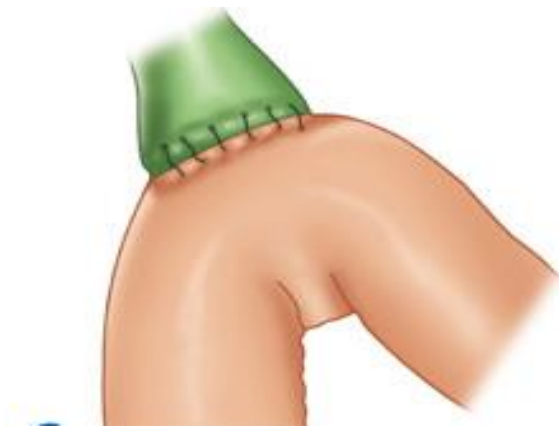

### **Choledochojejunostomy**

It is an alternative to choledochoduodenostomy, can be done with either a loop or Roux – en Y configuration of Jejunum. The Roux en Y usually is brought retro colic using a 60 cm afferent limb to protect against intestinal reflux and secondary cholangitis. This procedure is used as an alternative to choledochoduodenostomy when the feasibility of creating a tension free anastomosis is low.



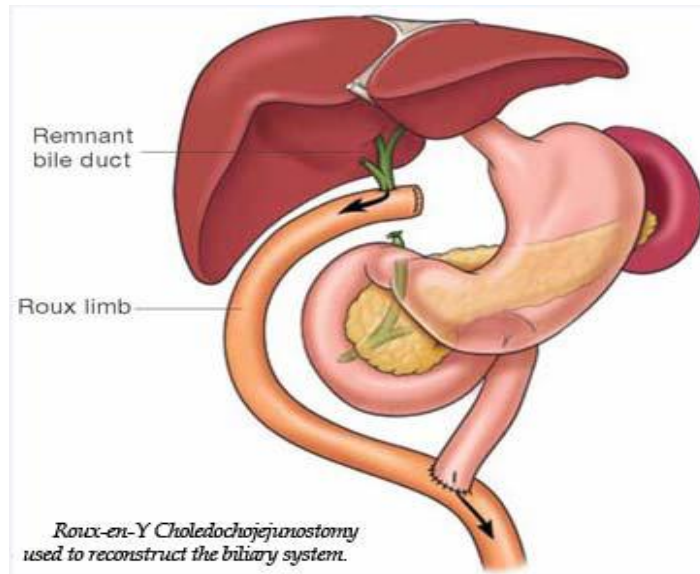

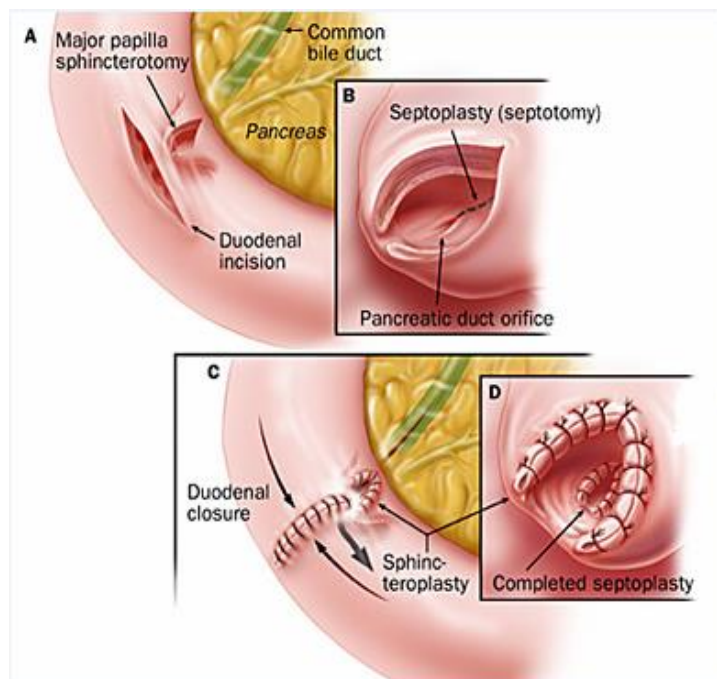

## Transduodenal sphincterotomy



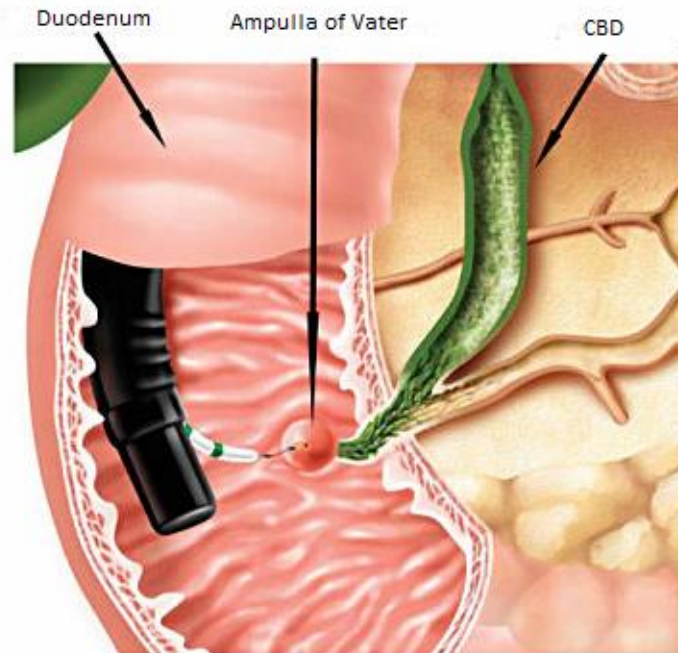

### **Endoscopic sphincterotomy**

## **ENDOSCOPIC MANAGEMENT OF CBD STONES**

In 1968 ERCP was introduced as a diagnostic tool to aid in the management of biliary and pancreatic disease<sup>48</sup>. Five years later, with development of endoscopic sphincterotomy, ERCP was transformed into a therapeutic modality.

### **Indications**

- 1) Acute cholangitis irrespective of gall bladder status.
- 2) Acute gall stone pancreatitis irrespective of gall bladder status.
- 3) Obstructive jaundice.

- 4) Post – cholecystectomy, stone(s) shown on intraoperative cholangiogram.
- 5) Post – cholecystectomy, retained stone(s), early presentation.
- 6) Post – cholecystectomy, late presentation.
- 7) Gall bladder in situ, variable risk factor for surgery, possible need for subsequent cholecystectomy.

### **Shortcomings Of The Endoscopic Approach**

CBD is inadequately cleared of stones due to

a) Inability to cannulate the papilla.

- ☐ Duodenal stenosis
- ☐ Roux – en – Y reconstruction
- ☐ Billroth II Gastrectomy
- ☐ Periapillary diverticulum

b) Inability to extract stone after adequate sphincterotomy due to:

- ☐ Narrow lower bile duct segment
- ☐ Stone > 15 mm in size
- ☐ Intrahepatic stones
- ☐ Stone proximal to a stricture
- ☐ Very large number of stones
- ☐ Stone consistency – hard
- ☐ Stone shape – square

## **Technique of Endoscopic Management**

ERCP stone extraction is successful 80% - 90% of time using the technique of sphincterotomy and balloon catheter or Dormia basket stone retrieval. The addition of mechanical, electrohydraulic, laser or intracorporeal shockwave Lithotripsy for large stones increases the success rate over 95%. The procedure is discussed under two headings below:

### **A. Access to the stone after selective bile duct cannulation**

#### **1) Endoscopic Sphincterotomy (ES)**

Entails division of the papilla and sphincter muscles to widen distal end of CBD with an sphincterotome. The incision is vertical and in a cephalad direction from the papillary orifice for a length of 10 to 15 mm but not beyond the first transverse fold of duodenal mucosa cephalad to orifice in order to prevent perforation and hemorrhage. The size of incision depends upon local anatomy, degree of CBD dilation and size of stone to be removed.

#### **2) Balloon sphincteroplasty.**

This is a sphincter preserving alternative to sphincterotomy that uses a high pressure hydrostatic balloon of 6 to 8 mm diameter to dilate the papilla. One drawback is the limited size of the papillary opening created as compared with sphincterotomy. Sphincteroplasty has been associated with a pancreatitis rate of 19 times greater than the rate associated with sphincterotomy.



**B Stone Retrieval.** Most stones are retrieved using:

1) **Fogarty Balloon:** It is used for removal of small stones and gravel, intrahepatic stones.

2) **Dormia Basket:** Stone > 1 cm, where better traction is needed.

Three situations that may lead to difficult extraction of stones include –  
Stones > 1.5 cm, location proximal to a stricture, multiple impacted stones. In such situation additional retrieval techniques may have to be used.

1) **Mechanical Lithotripsy.** This is the most common and simplest means of fragmenting large bile duct stone or when a significant discrepancy between the stone size and the diameter of the exit passage exists. A large strong Dormia basket is used to trap the stone. The stone is then crushed against a metal sheath by applying tension to the wires by the use of a crank handle. Success ranges from 90% for stones less than 1 cm to 68% for stones greater than 2.8 cm<sup>52</sup>. Impaction of the stone in the bile duct was found to be the only significant factor that predicted failure of Mechanical Lithotripsy.

2) **Intraductal Shockwave Lithotripsy.**

It is used when Mechanical Lithotripsy fails. It is performed using a cholangioscope that is inserted into the bile duct through the instrument channel of the duodenoscope – based on a ‘Mother – baby scope’ system. A flexible Lithotripsy probe then is passed into the bile duct through the working channel of

the cholangioscope. Shock waves are generated at the tip of the Lithotripsy probe using electrical (Electrohydraulic Lithotripsy) or light energy (Laser lithotripsy).<sup>53</sup> Impulses are fired on the surface of the stones under cholangioscopic guidance until the needed fragmentation is achieved. The main risk of intraductal shock wave therapy is bile duct injury resulting from a misguided shock wave. The avoidance of this complications makes cholangioscopic guidance necessary.

### **3) Endoprosthesis Placement.**

In a few situations where stone extraction is incomplete or impossible because of stone size, local anatomy, bleeding or technical difficulty leading to incomplete ES, a nasobiliary tube or endoprosthesis is inserted to provide biliary decompression and prevent stone impaction in the distal CBD. This serves as a temporizing therapy allowing for improvement in the patient's clinical condition until complete stone clearance is achieved either via additional endoscopic maneuvers or surgery.

### **Complications of ERCP**

1) **Pancreatitis:** It is the most common complication. The definition for ERCP induced pancreatitis is:

- New or worsened abdominal pain.

- Serum amylase – 2 or more times the upper limit of normal 24 hrs after the procedure.

- Requirement of at least 2 days of hospitalization.

Risk factors for ERCP pancreatitis include

- 1) Non-dilated biliary ducts, normal bilirubin, young age, female gender, suspected sphincter of Oddi dysfunction.

- 2) Perforation of the duodenum.

- 3) Bleeding.

- 4) Cholecystitis

- 5) Cholangitis.

## **INTERVENTIONAL RADIOLOGY MANAGEMENT OF CBD STONES**

Radiology of the biliary tract owes its beginning to contribution from surgery with the original description of transhepatic gall bladder puncture in 1921, cholecystography in 1923 and post surgical cholangiography in 1924 .

### **Access to the Biliary Tract :**

- 1) Post operative sinus track

- T – tube track

- Cholecystotomy tube track

2) Percutaneously via transhepatic route.

### **T- Tube track access:**

Instrumentation of a T – tube tract is an easy technical procedure and has implication for surgical T – tube placement. Precautions to be taken while inserting T – tube include :

- ☐ The caliber of T – tube should be at least 14 fr.
- ☐ The T tube should exit through a stab wound in the right flank in the anterior axillary line. Anterior T – tube tracks should not be made because instrumentation is difficult and the operator hands come into field of radiation.
- ☐ Latex T – tube should be used as silicon T – tube cause inadequate inflammatory reaction and hence poor sinus track formation.
- ☐ At least a total of 5 weeks should elapse for fibrous tract formation for stone extraction Obese, immunosuppressed, T –tube <14 Fr may require more than 5 weeks interval.

### **Transhepatic Route.**

This approach is used as a last resort when a postoperative drainage tract is not available, when surgical or endoscopic stone removal is contraindicated or not possible. This is an adaptation of percutaneous transhepatic cholangiography .

## **Cholecystostomy Tract.**

5 week waiting period after surgical cholecystostomy is needed before instrumentation. The CBD is entered through cystic duct. If deliberate cholecystostomy is performed, in the high risk patient with CBD stones, then the fundus can be sutured to the peritoneum of anterolateral abdominal wall. By this instrumentation can be done within 1 week.

## **Technique of CBD stone extraction:**

Done under conscious sedation. The T-tube is removed and a steerable catheter is maneuvered along side the stone. The basket is opened and stone ensnared through the T-tube track. This is done under fluoroscopic guidance. A 6-7mm stone can be removed through a 14 fr T-tube. Larger stones need to be fragmented using mechanical or laser lithotripsy.

## **Results:**

The success rate of radiological percutaneous stone extraction therapy through T-tube using basket is 88 to 97%<sup>56</sup>. The reasons for failure were:

- 1) Intrahepatic stones (50% of all cases)
- 2) Impacted distal CBD stones.
- 3) Inability to catheterise the tract due to a small T-tube tract.
- 4) Tortuous T-tube tract.

5) Inability to fragment large stone(>7mm)

**Complications:**

- Sinus tract perforation
- Bile leak
- Cholangitis
- Pancreatitis

**LAPROSCOPIC APPROACH TO CBD STONES:**

The treatment of CBD stones was relatively straight forward until the advent of laproscopic cholecystectomy in 1989. Laproscopic exploration of the CBD enables appropriate patients to undergo complete management of the calculous biliary tract disease with one invasive procedure. This modality of treatment is ideal for patients with CBD stones identified during intra op cholangiography or in patients with preop suspected suspected CBD stone managed at centers where laproscopic CBD explorations are routinely performed. There are two approaches for Laproscopic CBD exploration: Transcystic duct bile duct exploration and Laproscopic choledochotomy.

**Laproscopic Transcystic duct bile duct exploration:**

This technique involves blunt dissection of the cystic duct down to its junction with the CBD. A cystic ductotomy is made and a guide wire inserted into the bile duct. A cholangi catheter can then be advanced over the guide wire into the

bile duct and saline irrigated through the catheter in an attempt to flush small stones out of the bile duct. If the stones are larger than the lumen of the cystic duct; cystic duct is dilated with a balloon catheter. Stone retrieval baskets can then be inserted to extract stones under fluoroscopy. To document stone clearance a completion cholangiogram should be performed. A cystic duct drainage tube can be left in place if there are equivocal findings on cholangiogram. Later radiological extraction of the retained stones through the tract can be done.

### **Laposcopic Choledochotomy:**

A longitudinal choledochotomy is made on the anterior wall below the cystic duct. The choledochotomy should be as long as the diameter of the largest stone. Stones are extracted using baskets or balloon. Choledochotomy is then closed over 4-0 PDS sutures. This procedure requires skill to close the choledochostomy.

Clearance of all CBD stones is achieved in 75% to 95% of patients with laproscopic CBD exploration. Complications of lap CBD exploration include: Biliary leak, dislodged T-tube, biliary stricture, subhepatic fluid collection and damage to surrounding viscera.

### **3.METHODOLOGY**

The present study was carried out in patients with obstructive jaundice due to choledocholithiasis between June 2011 to December 2013 in Rajiv Gandhi Government General hospital attached to Madras Medical College.

Totally 50 patients with jaundice due to choledocholithiasis were included in the study. All the 50 patients were treated with either ERCP or with open surgery. Outcome of both the procedures were compared.

Types of outcome measures

1. Mortality at 30 days and at maximum follow-up.
- 2.Morbidity- Complications from surgery and procedures such as bile duct injuries, pancreatitis, cholangitis, pulmonary/cardiac/ renal complications.
- 3.Duct clearance as determined by cholangiogram at the time of intervention, lack of symptoms, signs or abnormal biochemistry/ liver function tests.
- 4.Number of procedures.
5. Duration of operation and/or procedure(s).
- 6.Duration of hospital stay.

All the above measures were compared between the two groups.

Detailed clinical history and examination were performed in all cases as per the proforma. Diagnostic investigations – ultrasonography abdomen, LFT were done in all cases. Perop cholangiogram was selectively used when USG was



negative for CBD stones, but history and biochemical parameters were suggestive of CBD stones.

Procedural investigations like Hb%, coagulation profile, TC, DC, RBS, Blood urea, serum creatinine, chest X ray and ECG were performed in all cases. Bile cultures were obtained in all cases.

#### INCLUSION CRITERIA:

1. All the cases of Common bile duct stones
2. CBD stones complicating as obstructive jaundice, cholangitis, pancreatitis.

#### EXCLUSION CRITERIA:

1. Patients with ductal obstruction due to malignant diseases.

All patients were screened for any coagulopathy and treated appropriately with Vitamin K or fresh frozen plasma depending upon the severity and urgency of the procedure. Pre op vitamin K was given to all patients. All patients were adequately hydrated and flushed with mannitol to prevent hepatorenal syndrome.

For open surgery with T-tube closure; discharge was done after the 10th day T-tube cholangiogram was negative for stones and dye in the duodenum was present. Patients with biliary enteric anastomosis were discharged when they were taking oral diet, feeling symptomatically better and the suture wound had healed. Some patients with surgical site infection had extended stay till the surgical wound was dry and healing. Patients who had undergone ERCP were discharged

when symptomatically better and taking oral diet .

Closed suction drains were used in all open and laparoscopic CBD exploration cases. It was kept in subhepatic space and removed after 48 hrs or when the collection was non bilious and less than 30 ml in 12 hrs. All patients were followed up on out patient basis with repeated assessment of patients' symptomatic status, physical exam, liver function tests and abdominal ultrasonography. The interval of follow was 1 week, 2 weeks, 1 month, 2 months, 6 months, 12 months, 18 months and 24 months.

Statistical analysis in the form of percentages, means, confidence intervals, standard deviations, sensitivity, specificity, positive predictive value were calculated to analyze the significance of the diagnostic investigations and the impact of the therapeutic procedures. The statistical software SPSS 11.0 was used for analysis of data, Microsoft word and Excel were used to generate graphs and tables.

## 5. RESULTS

**TABLE 1**

**Age distribution with gender**

Age in years	Male	Female	Total
<30	3(6%)	2(4%)	5(10%)
30-40	2(4%)	4(8%)	6(12%)
40-50	5(10%)	9(18%)	14(28%)
50-60	5(10%)	10(20%)	15(30%)
>60	4(8%)	6(12%)	10(20%)
Total	19(38%)	31(62%)	50(100%)
Mean	47.84	54.76	51.30

Age at incidence:

Age of the patients varied from 21 to 74 years. Mean age for male was 47.84 years and female was 54.76 years. Mean age was 51.30 years. Highest incidence was noted in the age group between 50 and 60 years and lowest incidence less than 30 years.

Sex incidence:

Out of the 50 patients 19(38%) were males and 31(62%) were females.

## GRAPH 1

### Age incidence



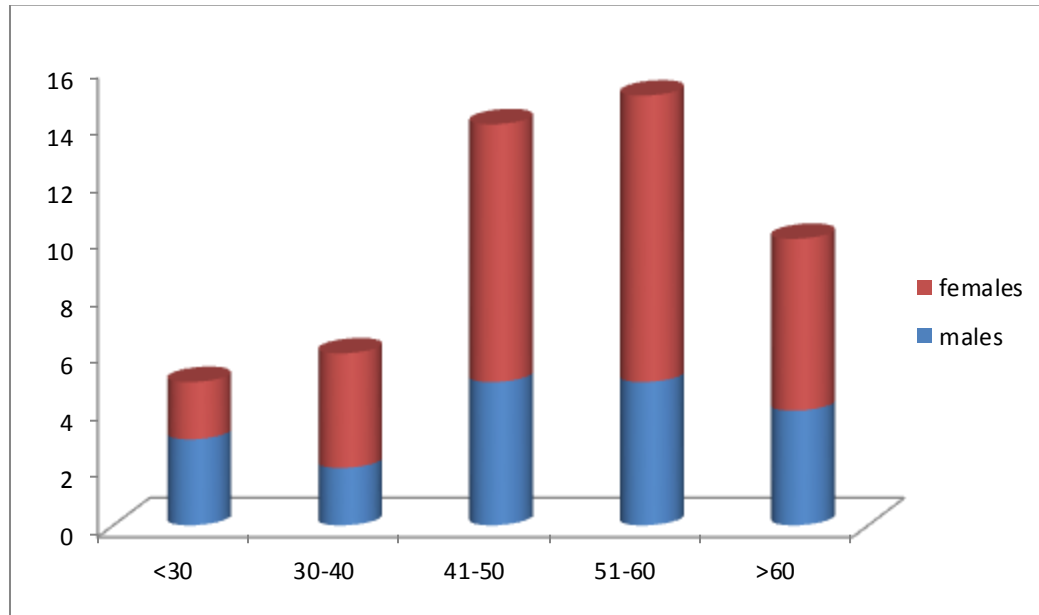

Age in years

## GRAPH 2

### Male /Female ratio



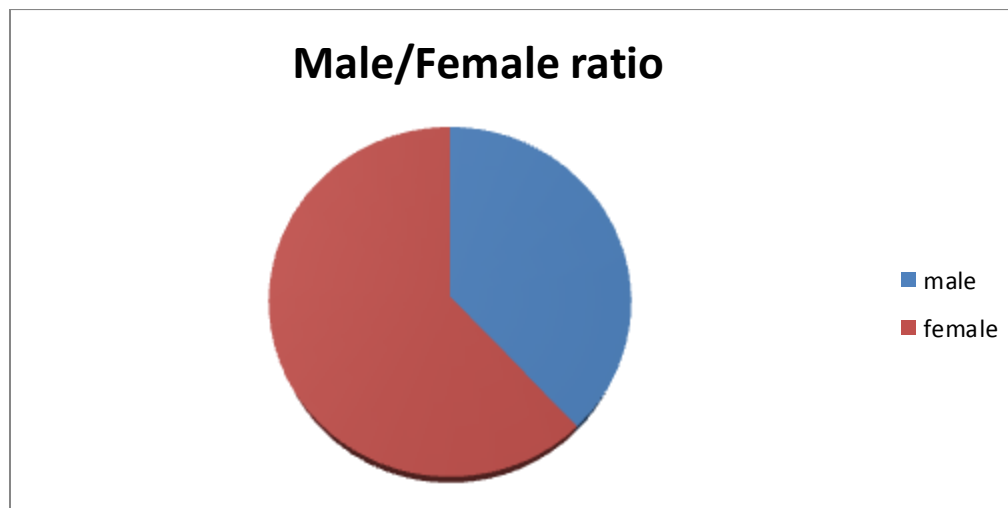

**TABLE 2**

**Incidence of CBD Stone in Relation to GB Stone Incidence.**

Type of stone	Number of cases
GB stone	784
CBD stone	50

CBD Stone patients as a % of GB Stone patients - 6.37%

**GRAPH 3**

**Incidence of CBD Stone in Relation to GB Stone Incidence.**



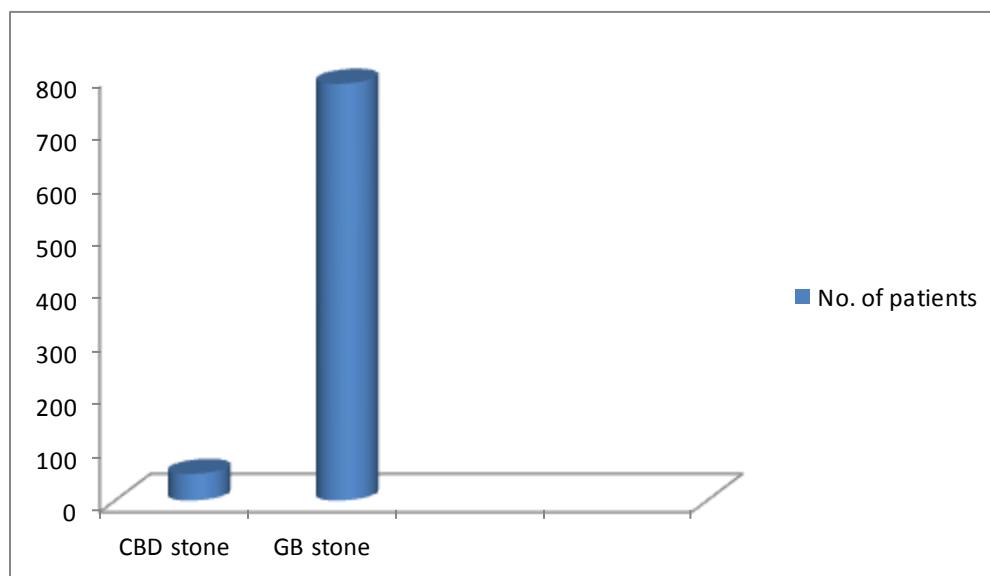

**TABLE 3**  
**Duration of Hospital stay.**

Duration of hospital stay in days	Number n=50	%
1 to 7	-	
8 to 14	15	30
15 to 21	26	52
>21	9	18
Mean = 18.3 days		

**Duration of Hospital Stay:**

15 patients (30%) stayed in the hospital for a duration ranging from 8 to 14 days. 26 patients (52%) stayed for a period of 15 to 21 days, 9 patients stayed or more than 21 days and no patient was discharged prior to 7 days of admission.

**GRAPH 4**

**Duration of Hospital stay.**



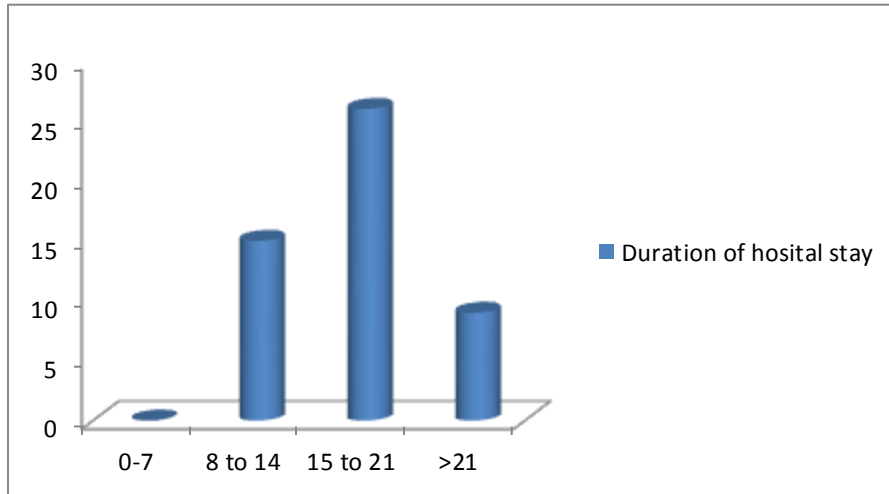

**TABLE 4**

**Presenting symptoms**

Presenting symptom	Number n=50	%
Pain	44	88
Jaundice	30	60
Fever	7	16
Pancreatitis	2	4

### **Presenting Symptoms.**

Pain abdomen was present in 44 patients(88%). Severe pain abdomen radiating to the back, suggesting pancreatitis was present in 2 patients (4). Jaundice was present in 30 patients(60%) and Fever was present in 7patients (14%).

**GRAPH 5**

#### **Presenting symptoms**





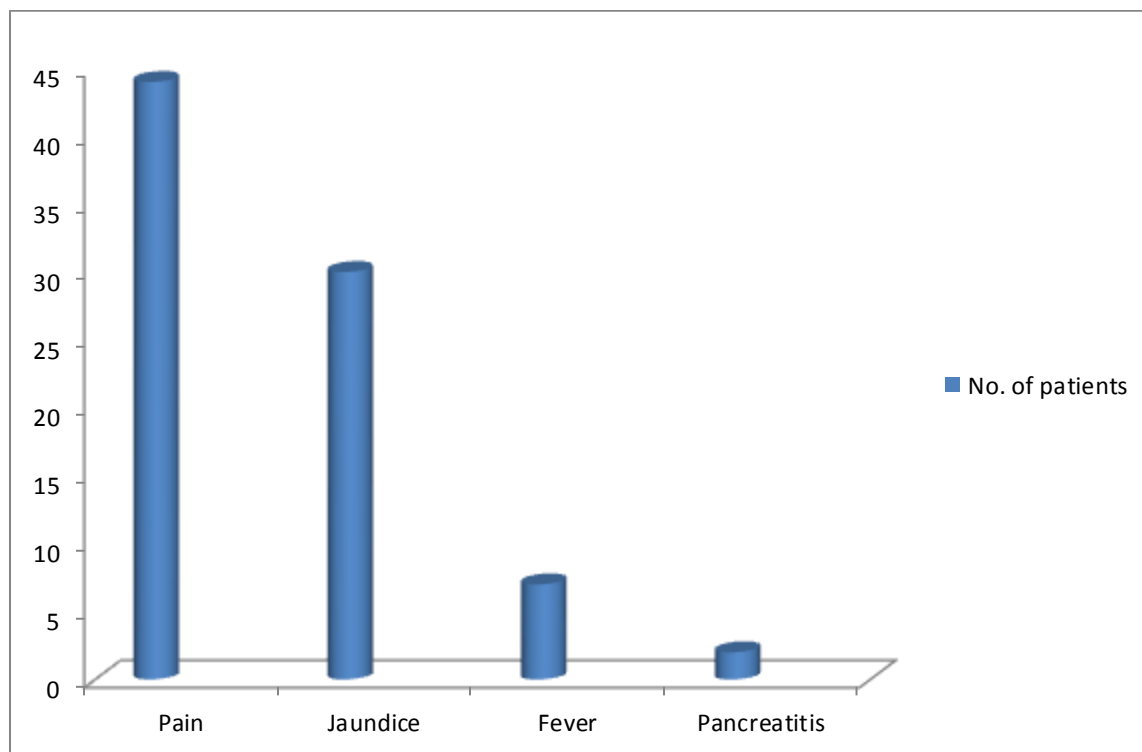

**TABLE 5**

**Past History**

Past History	Number n=50	%
Jaundice	6	12
Fever	12	24
DM	15	30
HTN	11	22

**Past History.**

6 patients (12%) had documented past history of jaundice, relieved by temporary biliary stent before inclusion in our study. 12 patients (24%) had recurrent attacks of fever with chills and rigors, suggestive of cholangitis. The most common co-morbid medical illness was DM (30%) followed by HTN (22%)

**GRAPH 6**

**Past History**



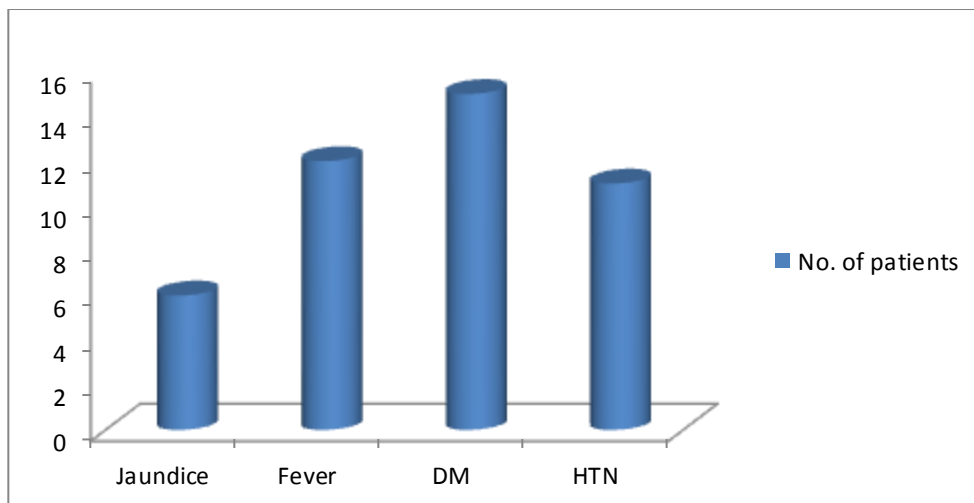

## LAB FINDINGS

**TABLE 6**

### Total Biluribin

Total Bilirubin(mg%)	Number n=50	%
$\leq 1$	8	16
$>1 - 2$	7	14
$>2 - 4$	15	30
$>4-6$	9	18
$>6$	11	22

Mean = 3.86 mg%; SD = 1.7026

35(70%) patients had clinical evidence of jaundice (icterus) because their total bilirubin values exceeded the clinical threshold of 2 mg%. Most of the patients had values between 2 to 4 mg% with highest value obtained of 15.6mg%.

## GRAPH 7

### Total bilirubin



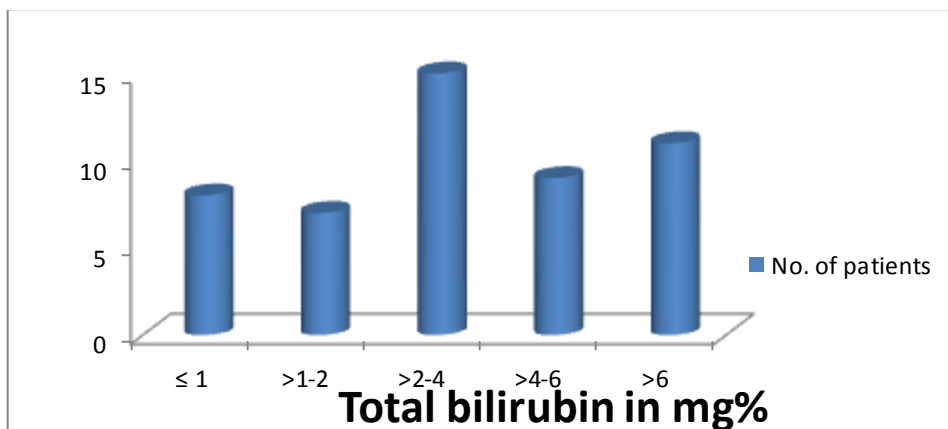

**TABLE 7**

**Conjugate Biluribin**

<b>Conjugate Biluribin mg%</b>	<b>Number n=50</b>	<b>%</b>
0.3 – 1	8	16
>1-3	17	34
>3-5	13	26
>5	12	24

Mean = 2.054 mg%; SD = 1.04

The mean conjugate bilirubin obtained was 2.054mg%. Most of the patients had values ranging from 1 to 3 mg%.

**GRAPH 8**

**Conjugated Bilirubin**



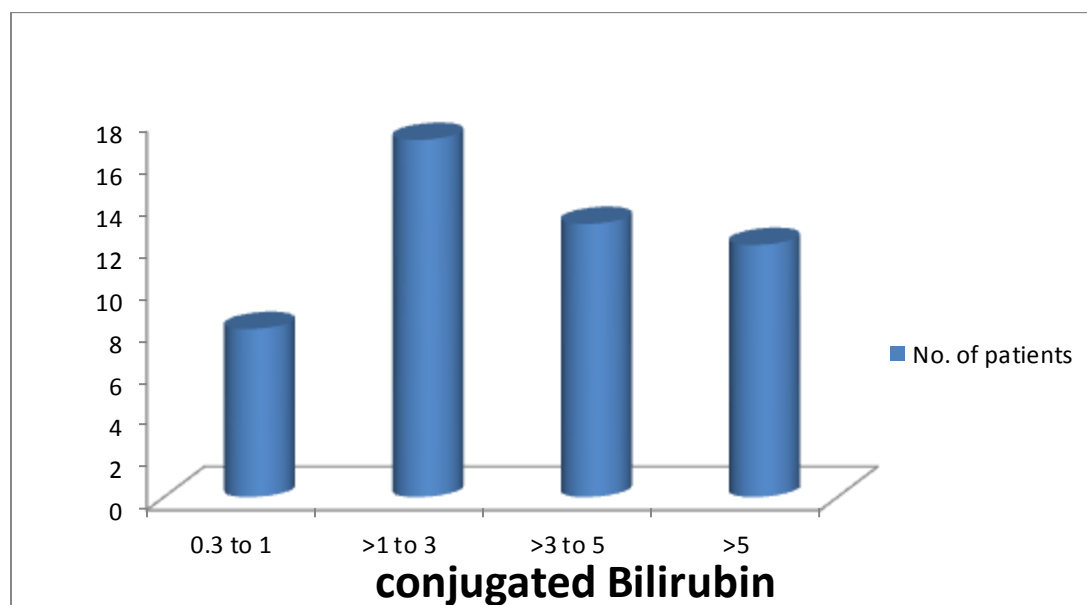

**TABLE 8**

**Alkaline Phosphatase**

Alkaline phosphate IU/L	Number n=50	%
130 to 150	7	14
>150 to 250	19	38
>250 to 350	8	16
>350 to 450	7	14
>450 to 550	6	12
>550	3	6

Mean = 273.2 IU/L; SD = 121

All patients had raised alkaline phosphatase. Even in 7 cases (14%) where total bilirubin was normal, alkaline phosphatase was raised, suggesting cholestasis.

Mean alkaline phosphatase was 273.2 IU/L. Most patients had values between 151 to 250 IU/L.

**GRAPH 9**

**Level of Blood Alkaline Phosphate in IU/L**



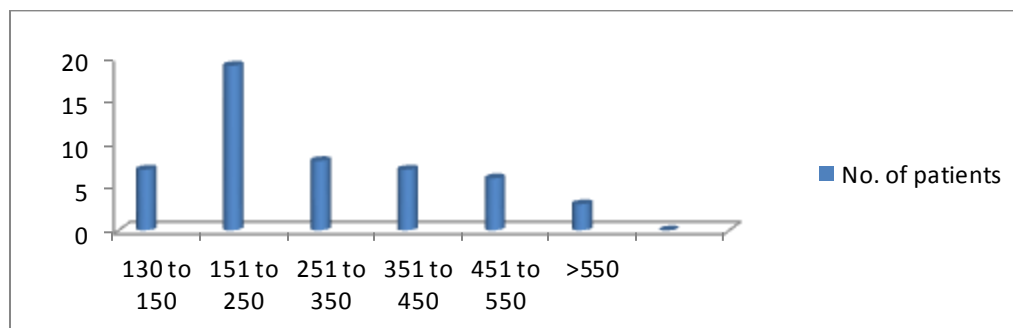

**TABLE 9**

**Ultrasonography Abdomen – Gall Bladder**

Findings	Number n=50	%
Normal GB	3	6
Wall thickening	44	88
Stones	43	86
Sludge	2	4
No Gall Bladder	3	6
Dilatation of IHBR	36	72

44 patients (88%) had thickened/contracted gall bladder suggestive of chronic cholecystitis. Similarly either sludge or stones were present in 45 patients(90%).3 patients(6%) had a sonologically normal gall bladder with CBD stones which was later confirmed to be primary CBD stones.3 patients (6%) had undergone cholecystectomy earlier.

**GRAPH 10**

**Ultrasonography of abdomen : Gall Bladder**



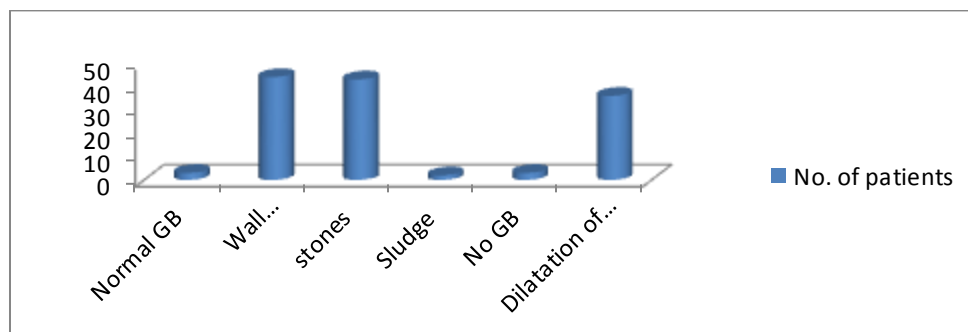

**TABLE 10**

**Ultrasonography of abdomen- CBD Diameter**

CBD diameter in mm	Number n=50	%
$\geq 8$ to $<10$	9	18
10 to $<12$	14	28
12 to $<14$	7	14
14 to $<16$	11	22
16 to $<18$	4	8
18 to $<20$	3	6
$\geq 20$	2	4

Mean = 15.32; SD = 4.86

The mean CBD diameter was 15.32 mm with most patients having CBD diameter either between 10 to 12 mm(28%).The highest recorded CBD diameter was 25mm.

**GRAPH 11**

**CBD Diameter in mm**



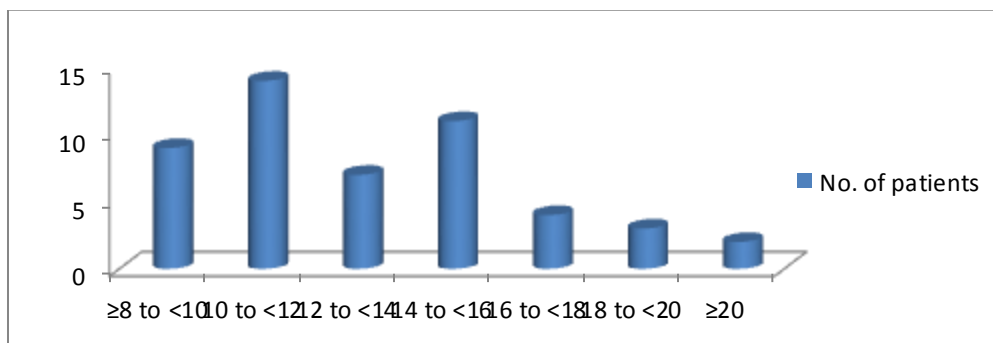

**TABLE 11**

**CBD Calculi as in Ultrasonography of abdomen**

Stones	Number n=50	%
Multiple	36	72
Single	8	16
False Negative	3	6
Sludge	3	6

44 patients(88%) had sonological evidence of stones in the CBD. 3(6 %) cases had false negative sonology of the CBD for stones which was confirmed with per op cholangiogram in 2 cases and by MRCP in one case.

**GRAPH 12**

**CBD calculi**



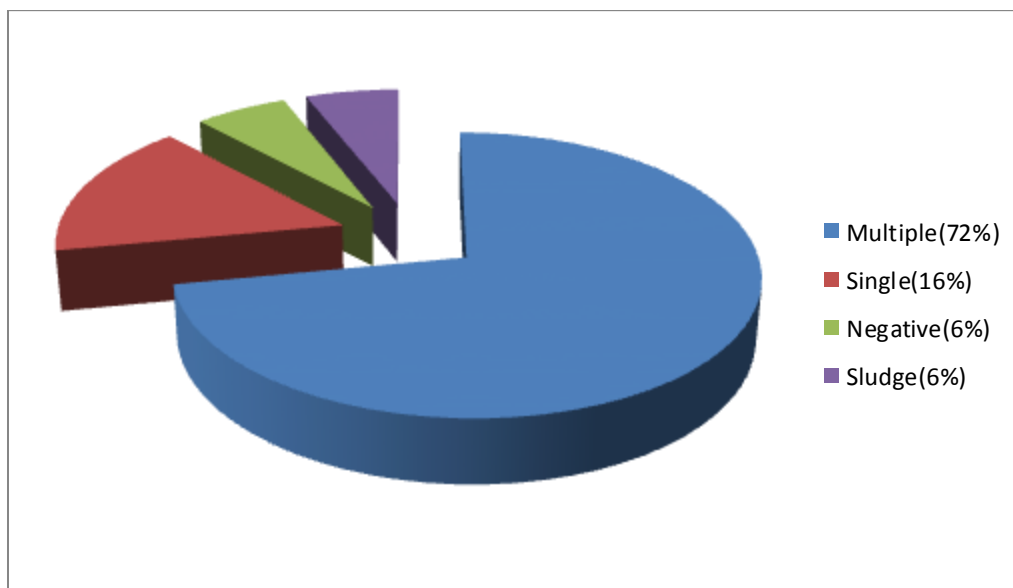

**TABLE 12**

**Bile Culture**

Bile culture	Number n=50	%
E.coli	32	64
Klebsiella	9	18
Enterococcus faecalis	3	6
No growth	6	12

Most common organism isolated was E.coli (64%) cases. 6 patients (12%) had no evidence of any growth despite of culturing for 48 hrs on both aerobic and anaerobic culture media. Klebsiella was grown in about 9 patients (18%).

**GRAPH 13**

**Bile Culture**





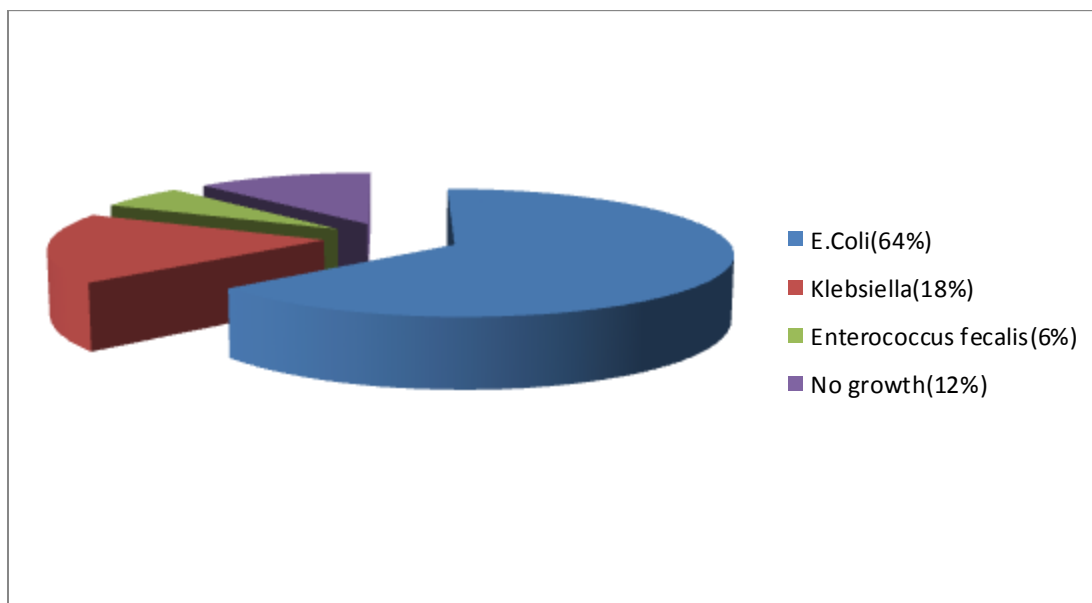

**TABLE 13****Per Op Cholangiogram**

Pre Clearance Per Op Cholangiogram	Number n=3	%
Stones visualised	3	100
Stones not visualised	0	-
Specificity		100

Post Clearance Per Op Cholangiogram	Number n=6	%
Filling defect(stone)	0	0
Flow into duodenum	5	83.33%
Specificity		83.33%

Per op cholangiogram was used in 3 cases with negative USG for CBD stones and had specificity of 100%. However per op cholangiogram was false positive in 1 case in post exploration cholangiogram bringing its specificity to 83.33% in this scenario.

**TABLE 14****ERCP**

Result	Number n=16	%
Stone visualisation	16	100
Successful clearance	11	68.75
Incomplete clearance when stent in situ	5	31.25
Post ERCP pancreatitis	2	12.5

ERCP had success of clearing the CBD of all the stones in 68.75% of the cases. It failed in 5 cases (31.25%) for which a temporary stent was left followed by open CBD exploration. 2 patients (12.5%) developed post ERCP pancreatitis.

**GRAPH 14****ERCP**

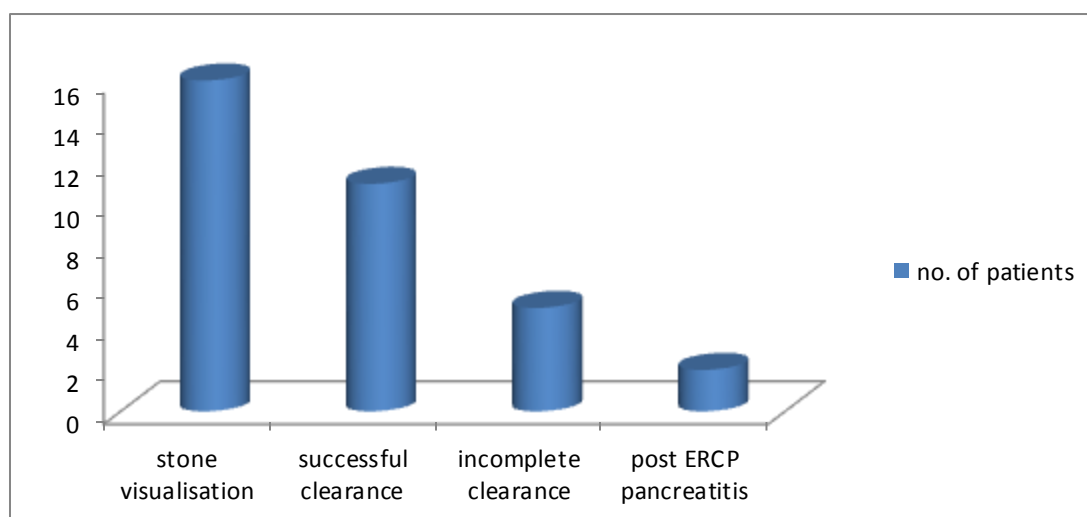

**TABLE 15**  
**Open Surgery**

Procedure	Number n=39	%
CBDE+ T- Tube closure	34	87.18
CBDE+ choledochoduodenostomy	4	10.26
CBDE+choledochojejunostomy	1	2.56
Hepaticojejunostomy	-	-

39 patients were subjected to open CBD exploration which also include 5 failed cases of ERCP. 34 patients (87.18%) underwent CBDE with T-tube closure. 4 patients (10.26%) underwent choledochoduodenostomy . 1 case(2.56%) underwent choledochojejunostomy as the patient had a scarred duodenum from acid peptic disease and had undergone Gastrojejunostomy earlier.

**GRAPH 15**  
**OPEN SURGERY**



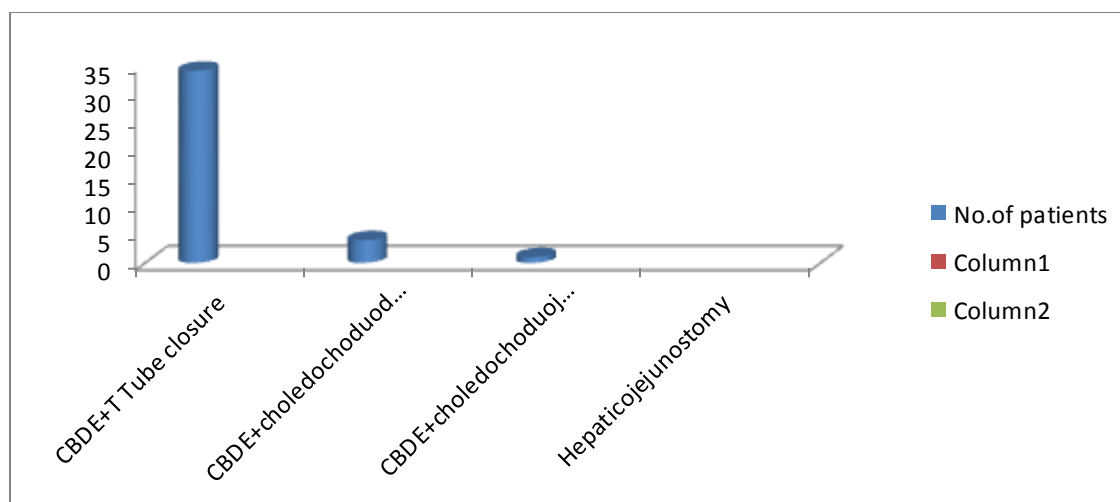

**TABLE 16****Complications of open surgery**

Complication	Number n=39	%
SSI	7	17.94
Bile leak	1	2.56
LRTI	4	10.25
Retained stone	0	0

Mortality- 0% Morbidity- 30.75%

7 patients (17.94%) developed infection of surgical wound as a result of contamination from the biliary tract. Bile leak was seen in 1 patient (2.56%) due to T-tube dislodgement. 4 patients (10.25%) developed lower respiratory tract infection (LRTI).

**TABLE 17**  
**FOLLOW UP**

Duration (months)	Number n=50	%
Till date	34	68
Upto 24 months	0	0
Upto 18 months	2	4
Upto 12 months	4	8
Upto 6 months	3	6
Upto 2 months	2	4
Lost after discharge	5	10

68 % (34 patients) have been followed up till the time of submission of this study. 14% (7 cases) were lost from follow up after 2 months of surgery.

**GRAPH 17**  
**FOLLOW UP**



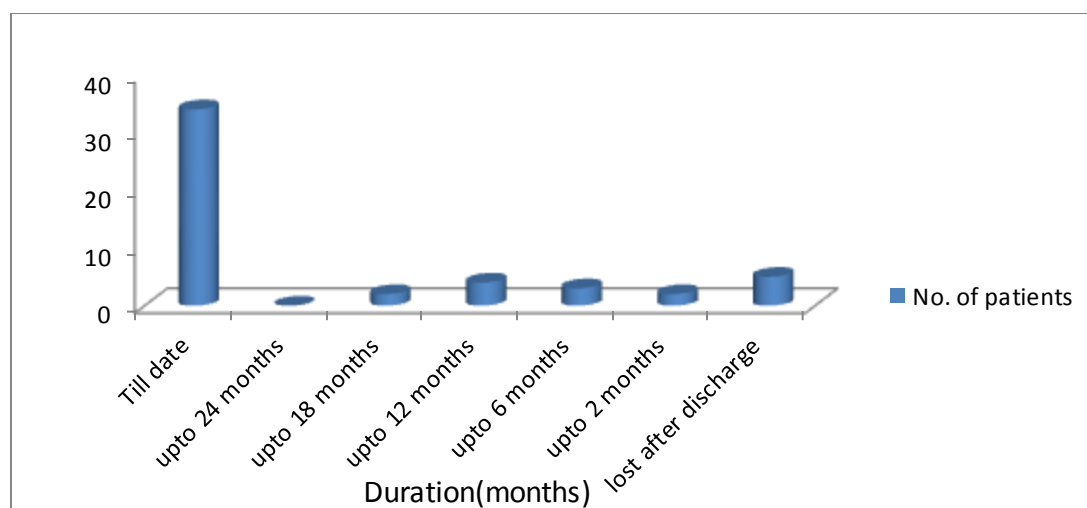

**TABLE 18**  
**OVERALL MORBIDITY**

Morbidity	%
Open Surgery	30.57
ERCP	12.5
Mortality	0

While mortality is nil in both open and ERCP procedures the post operative morbidity of open procedure was more when compared to ERCP.

**TABLE 19**  
**FAILIURE RATE**

Procedure	Number of cases	%
Open surgery	0	0
ERCP	5	31.25

Out of 16 patients who had undergone ERCP, incomplete clearance of the CBD or retained stones found in 5 patients (31.25%) . These patients had undergone open surgery after ERCP for complete clearance of the duct.

**GRAPH 18**  
**FAILIURE RATE**



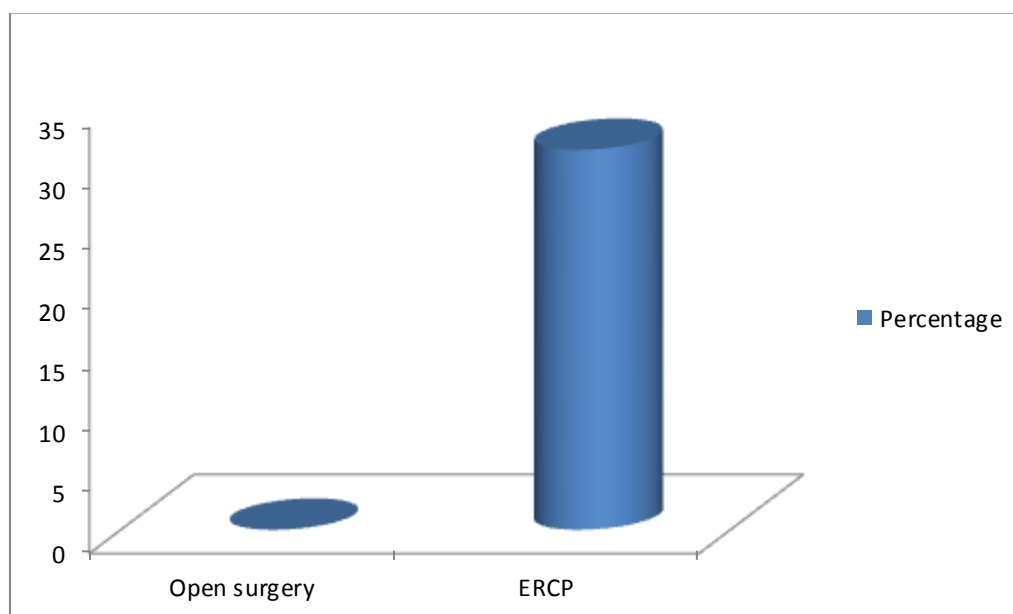

## 5.DISCUSSION

Common bile duct stones are present in approximately 5% of patients undergoing elective cholecystectomy and 10% of patients with acute cholecystitis. No single blood investigation or combination of blood investigations can predict whether or not a common bile duct stone is present.

Intraoperative cholangiography is the gold standard of diagnosis but CBD stone can be diagnosed preoperatively with ultrasound, ERCP, or magnetic resonance cholangiopancreatography. If choledocholithiasis is diagnosed preoperatively, several different modalities can be utilized. The factor that determine the optimal approach include patient's age and condition, the presence of jaundice or cholangitis and size of the duct and stone. Hence, algorithm for managing these patients will vary from one locale to another. There are specific conditions that mandate CBD open exploration and therefore the practicing surgeon must be well versed in those techniques.

The natural history of choledocholithiasis is unpredictable. Small stones may pass spontaneously into the duodenum without causing symptoms, or they may obstruct the pancreatic duct temporarily, induce an episode of pancreatitis, and pass into the duodenum with relief of symptoms. Stones that do not pass into the duodenum may reside in the bile duct for long, symptom free periods, then suddenly precipitate an episode of jaundice or cholangitis .



The study was conducted in the Department of General Surgery under madras Medical College . We have the essential infrastructure for open surgical management for CBD stones and endoscopic infrastructure. Through this study, it was aimed to describe the disease and develop a management protocol for patients with CBD stones in our setting. The present study has been carried out on patients who were admitted with CBD stones in Rajiv Gandhi Government General Hospital, Chennai from June 2011 to December 2013. Detailed clinical history and examinations were performed in all cases. Diagnosis of CBD stone causing jaundice was arrived at on the basis of abdominal ultrasonography and blood investigations. Selected cases were subjected to per operative cholangiography and ERCP based on their merit. Patients underwent relevant blood investigations – Hemoglobin, TC, DC, RBS, blood urea, Serum creatinine, Liver function test. Patients with abnormal bleeding, clotting time were subject to further evaluation using PT, aPTT. Bile culture and sensitivity were done for all cases.

Protocol was followed and patients were followed up, complications were studied.

## **Incidence of Disease**

During the study period, 784 cases of documented cholelithiasis were admitted out of these 50 had evidence of common bile duct stones. Thus incidence of CBD stone in milieu of cholelithiasis was 6.37%.

According to Gerard, the overall incidence of CBD stones was 8% of the cases with cholelithiasis.

## **Age Incidence**

Age of the patients varied from 21 to 74 yrs. Mean age for male was 47.84 years and female was 54.76 years. Mean age was 51.30 years. Highest incidence was noted in the age group between 50 and 60 years and lowest incidence less than 30 years.

In the study conducted by Gerard RM 61 (2000) maximum incidence was seen in age group between 50 – 59 yrs (20.1%).

## **Sex incidence**

The female to male ratio was 1.6. According to Gerard RM 61 (2000), the female to male ratio was 1.72.

## **Duration of Hospital Stay**

Mean duration of stay was 18.3 days. This was because of choledochotomy closure in all except cases which underwent complete stone clearance by ERCP or biliary enteric drainage were done on a T-tube. According to

Marwahs et al (2004) mean hospital stay was 4.4 days with primary choledochotomy closure and 15.4 days with closure on T – tube.

### **Presenting Symptoms**

Pain was the most common symptom. Pain abdomen was present in 44 patients(88%). Severe pain abdomen radiating to the back, suggesting pancreatitis was present in 2 patients (4%). Jaundice was present in 30 patients(60%) and Fever was present in 7patients (14%).

According to Wani NA et al, 94% had pain in the right upper abdomen. According to Acosta JM et al (1974)<sup>65</sup>, gall stones are responsible for 50% of all cases of pancreatitis. Conversely, 4 – 8% of patients with gall stones develop pancreatitis. This was in accordance to our study of pancreatitis in 2 cases (5.8%). Clinical jaundice was present in 16 patients (45.7%) with positive predictive value of 64%. This was roughly in accordance to meta-analysis by Abboud<sup>66</sup>(1996) et al which showed jaundice having positive predictive value of 39% for choledocholithiasis.

### **Past History**

6 patients (12%) had documented past history of jaundice, relieved by temporary biliary stent before inclusion in our study. 12 patients (24%) had recurrent attacks of fever with chills and rigors, suggestive of cholangitis. The most common co-morbid medical illness was DM (30%) followed by HTN (22%)

The specificity of cholangitis in predicting CBD stone was 100% but its sensitivity could not be calculated as no case where history suggestive of cholangitis was present and there was no CBD stone. Fever and pain abdomen may be also due acute cholecystitis but when present with chills and rigors with features of cholestasis; it goes in favour of cholangitis.

According to Abboud BA et al (1996) the specificity of cholangitis in predicting CBD stones was 99%.

## **ANALYSIS OF LAB INVESTIGATIONS**

### **Serum Total Bilirubin**

35(70%) patients had clinical evidence of jaundice (icterus) because their total bilirubin values exceeded the clinical threshold of 2 mg%. Most of the patients had values between 2 to 4 mg% with highest value obtained of 15.6mg%.

The sensitivity of elevated bilirubin in predicting CBD stones in our study was 91.2%. This is more than study done by Abboud<sup>66</sup> et al (1996) of 69% sensitivity probably due to advanced presentation of cases with prolonged and significant cholestasis.

The most common group was between 2 to 4 mg% (30%) which is in accordance with Lawrence et al (2003) which says that absolute level usually remain under 10 mg/dl and most are in the range of 2 – 4 mg/dl. Also, in all cases

the direct (conjugated) fraction exceeded indirect which is also in accordance with Lawrence 35 et al (2003).

### **Alkaline Phosphatase**

All patients had raised alkaline phosphatase. Even in 7 cases (14%) where total bilirubin was normal, alkaline phosphatase was raised, suggesting cholestasis. Mean alkaline phosphatase was 273.2 IU/L. Most patients had values between 151 to 250 IU/L. Even in cases where total bilirubin was normal there was elevation of alkaline phosphatase which is in accordance with Lawrence et al (2003) which states that serum alkaline phosphatase level usually rises and may be the only chemical abnormality in patients without jaundice; when the obstruction is relieved, the alkaline phosphatase and bilirubin should return to normal within 1–2 weeks with the exception that the former may remain elevated longer if the obstruction was prolonged.

### **ANALYSIS OF IMAGING MODALITIES**

#### **Abdominal Ultrasonography :**

##### **Gall Bladder**

46 patients (92%) had thickened/contracted gall bladder suggestive of chronic cholecystitis. Similarly either sludge or stones were present in 45 patients (90%). 3 patients (6%) had a sonologically normal gall bladder with CBD stones which was later confirmed to be primary CBD stones. 3 patients (6%) had

undergone cholecystectomy earlier. Our incidence of primary CBD stone was 2.9% which is lower than that quoted by Saharia<sup>1</sup> et al (1974) of 4%. This is because of small size of the study than Saharia. The abdominal USG was able to detect gall stones in gall bladder in all cases (100%) which is in agreement with Zinner MJ et al (1997) which states that the presence of associated gall bladder stone can be confirmed >98% of patient with gall stones and dilation of the intrahepatic biliary system can be identified in most.

### **CBD**

All patients had CBD ductal diameter of greater than or equal to 8 mm. The mean CBD diameter was 15.32 mm with most patients having CBD diameter either between 10 to 12 mm (28%). The highest recorded CBD diameter was 25mm. The specificity of USG for CBD stone was 100% which correlates with Abboud BA et al (1996). The specificity of USG was confirmed either with ERCP/per operative cholangiography or intraop assessment of the CBD.

### **BILE CULTURE**

Bile was routinely cultured. Most common organism isolated was E.coli (64%) cases. 6 patients (12%) had no evidence of any growth despite of culturing for 48 hrs on both aerobic and anaerobic culture media. Klebsiella was grown in about 9 patients (18%).

The above findings are in partial agreement with that of Wani NA et al (1991) who observed the following: E. coli (72.7%), Klebsiella (18.8%) and Sterile (33.3%).

## **ERCP**

A total of 16 patients were subjected to ERCP in our study. The Specificity of ERCP in confirming CBD stones was 100%, which compares with that of Frey et al (1982) of 98%. Sensitivity could not be determined as ERCP was only selectively used. All patients underwent ERCP with endoscopic sphincterotomy and stone extraction by either Dormia basket or Fogarty balloon. The success of ERCP in clearing the CBD of stones was 11 out of 16 cases (68.75%), which is in agreement with Freeman M et al (1996), which states that complete clearance of all CBD stones is achieved endoscopically in 71-75% of the patients with the first procedure and 84 – 95% of the patients with multiple endoscopic procedures.

## **Complications of ERCP**

- 1) Incomplete clearance – 5 cases (31.25%)
- 2) Post ERCP pancreatitis – 2 cases (12.5%)

The rates of post ERCP pancreatitis varies from less than 1% to 40%. The difference in criteria for determining pancreatitis, method of data collection and patient population (i.e., number of high risk patients included in the published series) are factors likely to affect post ERCP pancreatitis. According to Abdel

Aziz, et al 2007 May. The consensus conference identified pain persisting for 24hrs, associated with hyperamylasemia greater than 3 times the upper limit, as an indicator of pancreatitis (Testoni PA, 2002 Nov.). Our case had a pre ERCP amylase of 52 IU/L (normal range 28 to 100 IU/L) and post ERCP amylase at 24 hrs of 1072 IU/L, which fits into the criteria for post ERCP pancreatitis. The rate of impaction of Dormia basket is very rare, between 0.3 to 1%.



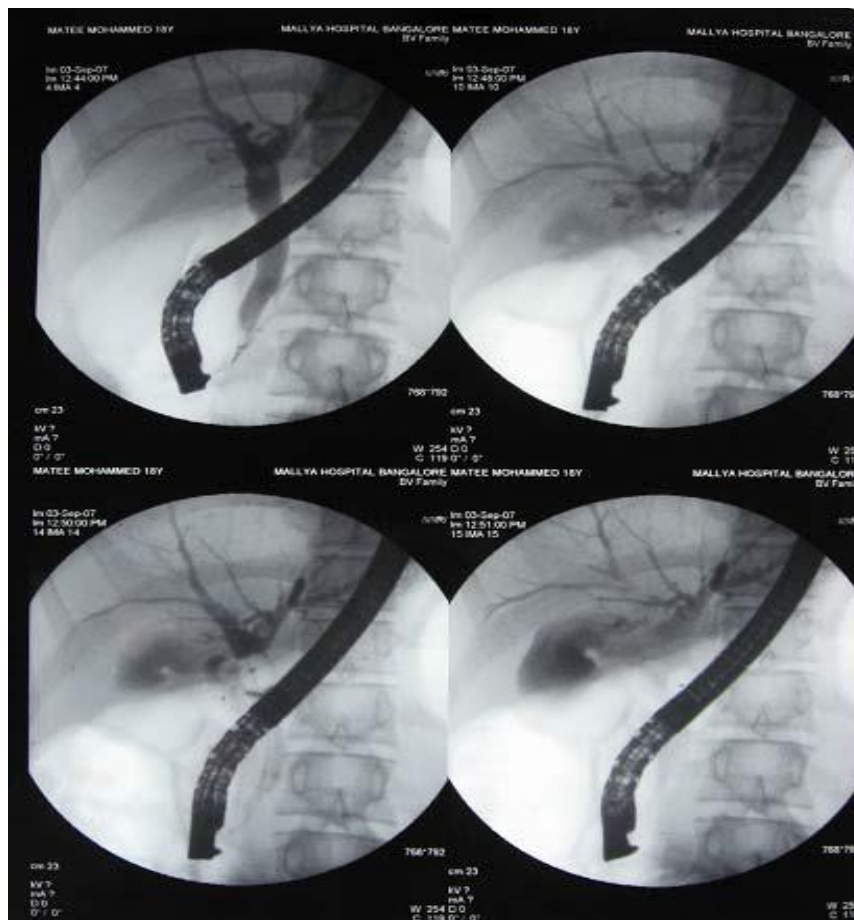

**C-arm image of ERCP showing successful clearance of CBD calculi**





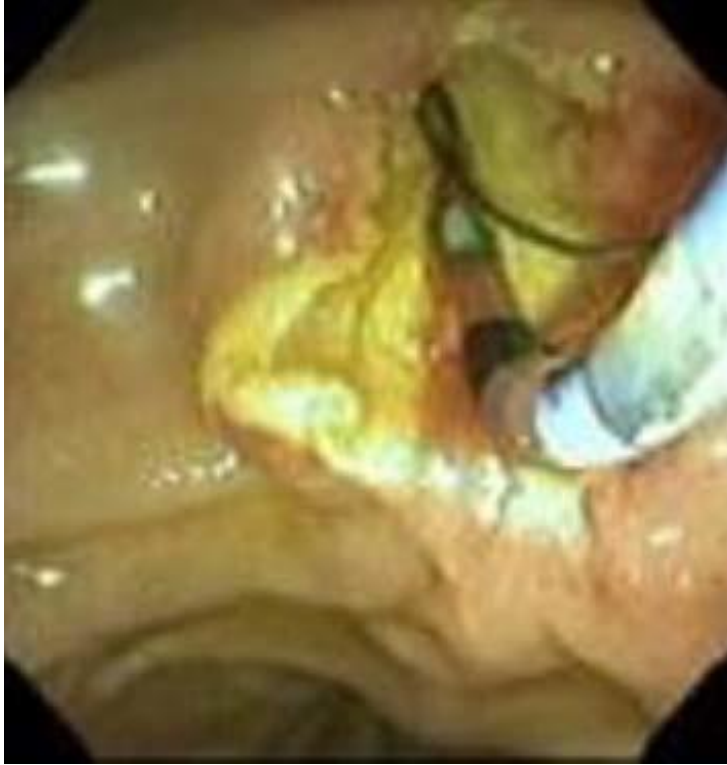

### **Endoscopic sphincterotomy**

#### **PEROP CHOLANGIOGRAM**

Only selective cholangiography was performed. Two methods were followed:

- 1) Transcystic for pre exploration cholangiogram.
- 2) Through T – tube after cholodochotomy for post exploration cholangiogram.

Our indication for cholangiography was:

- 1) Abdominal USG negative for CBD stones, but history and lab data suggestive of CBD stones (serum bilirubin more than 3mg%, elevated serum amylase, history of cholangitis, pancreatitis).

2) Post-exploration to confirm complete clearance of CBD stones especially when multiple stones were retrieved from CBD, but CBD diameter was not sufficient for biliary enteric drainage (<1.2 Cms).

Pre-explorative cholangiogram was possible for CBD stones in all cases.

Mulholland et al 2006, which states that if intra-operative cholangiography is selectively used for the following:

- A dilated CBD
- A wide cystic duct
- Palpable CBD stones
- Elevated LFT
- History of cholangitis, pancreatitis

Approximately 30% of the patients will require intraop cholangiogram at the time of cholecystectomy. Cholangiography was accurate in 100% of the cases in our studies compared to Gerard et al 2000, of 88%.



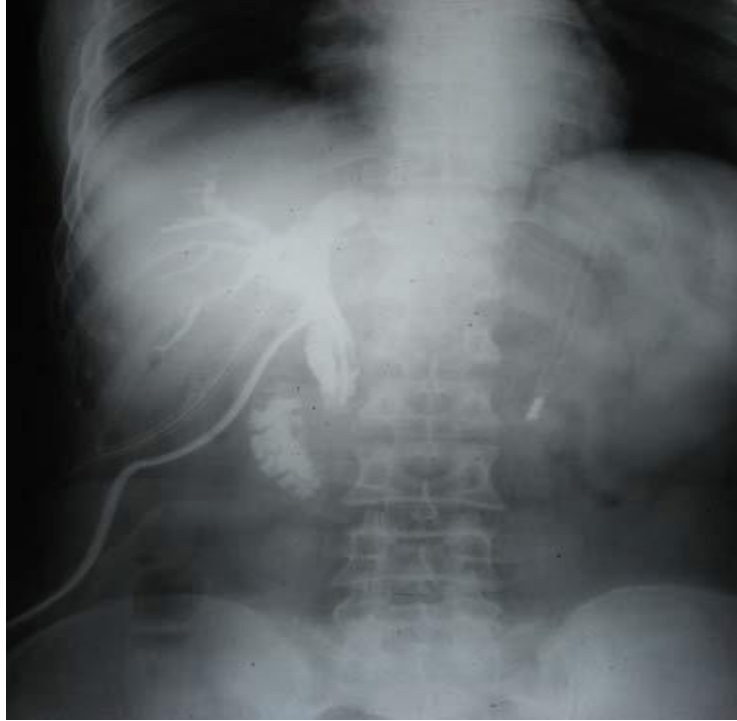

**Per op post-exploration cholangiogram showing flow of dye into the Duodenum**

## **TREATMENT**

Out of 50 patients, 16 patients underwent ERCP (32%). ERCP was successful in clearing CBD of stones in 11 cases (68.75%). In 5 cases, temporary stent was introduced due to incomplete clearance in which open CBD exploration was carried out. The total number open CBDE was 39 (68%).

## **OPEN CBD EXPLORATION:**

### **Procedure Present Study Other Study**

(n = 39) (n = 1132)

1. CBDE + T-tube closure -34(87.18 %) 1050 (92.8%)

2. CBDE + trasnsduodenal - 0 (0%) 45 (4%)

sphincteroplasty.

3. CBDE + Choledocho - 4 (10.26%) 35 (3%)

duodenostomy

4. CBDE + choledocho - 1 (2.56%) 0 (0%)

jejunostomy.

5. Hepaticojejunostomy - 0 (0%) 2 (0.02%)

While CBDE with T-tube drainage remained the most common procedure used in open CBD exploration; the biliary enteric drainage procedure of choice in our cases was choledochodudenostomy. Transduodenal sphinctrotomy was avoided as the same could be done endoscopically via ERCP. Choledochodudenostomy was used when the CBD was dilated (at least 12 mm, but preferred diameter was 20 mm and was associated with multiple stones, biliary sludge impacted, giant stones, ampullary stenosis, which is in accordance with the indications given by Blumgart et al 2007. One patient (2.56%) underwent Roux-en-y choledochojejunostomy, as one patient had post gastro jejunostomy status, done for peptic ulcer disease.

Patient had a CBD of 20 mm with multiple stones and pyloric stenosis. Hence choledochoduodenostomy could not be attempted because of duodenal scarring. Overall as a part of biliary enteric drainage choledochoduodenostomy was chosen. This is in accordance with Schein and Gliedmann 1981 which states that choledochoduodenostomy is a safe and simple operation with low morbidity and mortality especially in elderly patients than transduodenal sphincteroplasty .



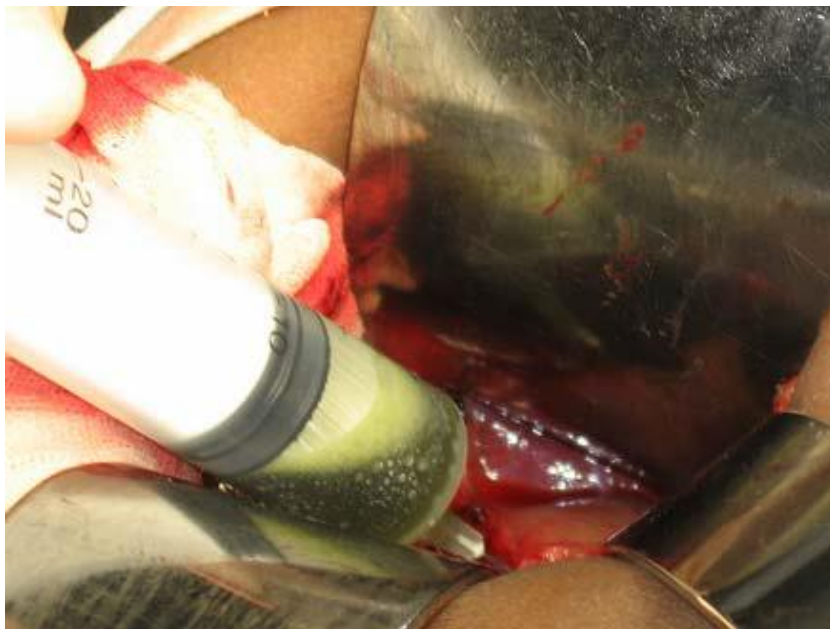

**Needle cholodochotomy**



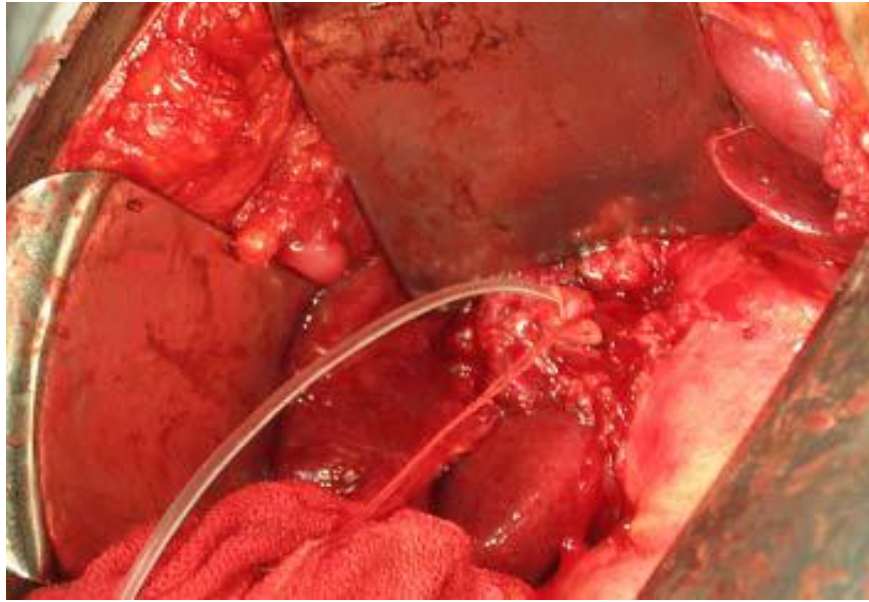

**Perop transcystic cholangiographic catheter in situ**



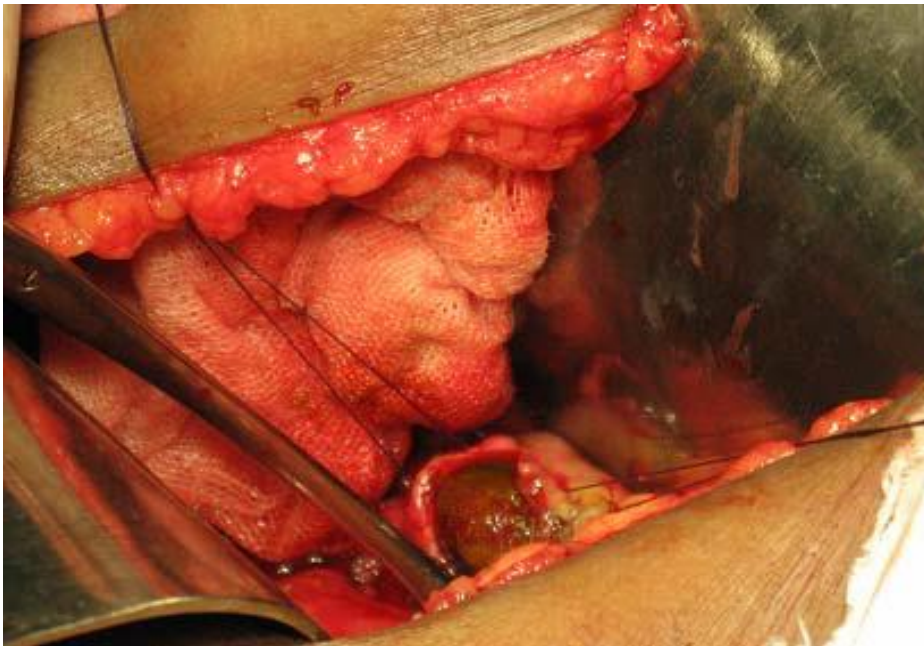

**Open cholodochotomy with stone in situ**



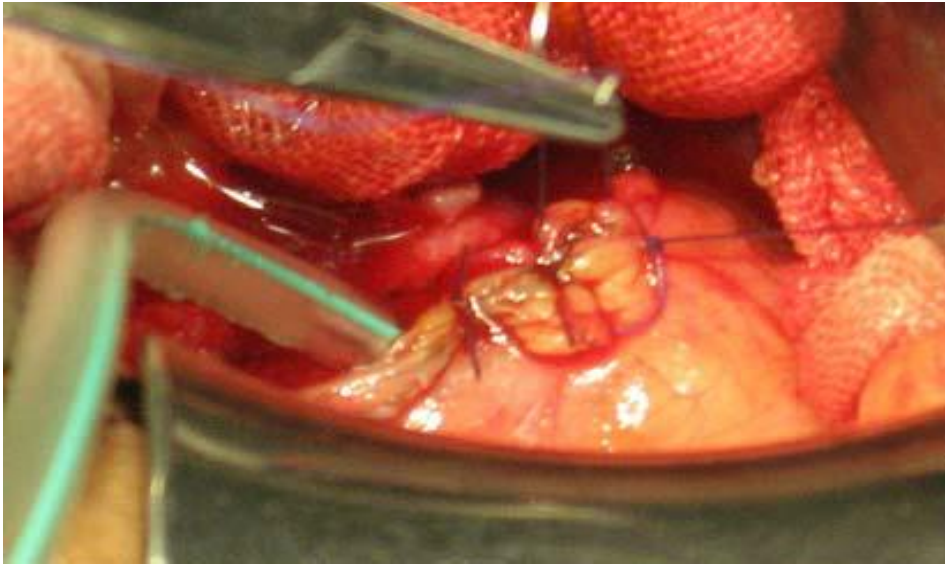

**Choledochotomy closure on T-tube**



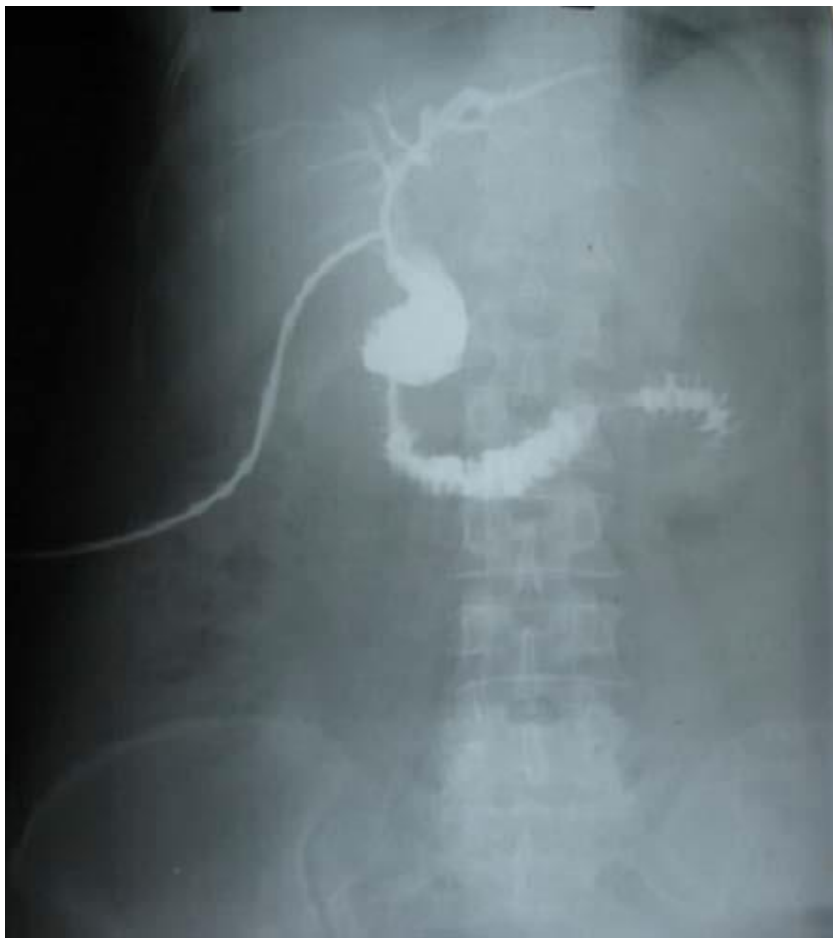

**10th day T-tube cholangiogram with free flow of bile into duodenum**

## **COMPLICATIONS**

### **1. ERCP**

- a) Incomplete clearance – 5 cases (31.25%)
- b) Post ERCP pancreatitis – 2 cases (12.5%)

Further discussion about the complication of ERCP has been dealt in Diagnostic ERCP section.

### **2. Open CBD Exploration:**

- a) Wound infection – 7 cases (17.94%)
- b) Bile leak – 1 case (2.56%)
- c) Chest infection – 4 cases (10.25%)
- d) Retained stone – 0 case (0%)

Morbidity: 30.75%

Mortality: 0%

#### **Wound infection:**

7 cases developed wound infection 3rd post op day onwards. As already elucidated in Bile Culture section; infected wounds cultured Klebsiella , Enterococcus . This led to extended hospitalization of 8 days on the average, and 2 cases needed secondary suturing of the wound.

Factors predisposing to infections were:

- a) Grossly dilated CBD with multiple stones – 5 cases



b) Isolation of Klebsiella and Enterococcus in bile culture – 7 cases (100%)

c) Gross contamination of the operating field on open choledochotomy, converting the wound from clean to clean contaminate – 5 cases.

d) History of cholangitis -4 cases.

### **Bile Leak**

1 case (2..56%) developed bile leak because of partial dislodgement of T – tube on post-operative day 8, due to the tugging of the T – tube by the patient. The position of the T- tube was confirmed by T-cholangiogram. Since dye was extravasating into the peritoneal cavity and there was no evidence of residual stone, the T – tube was removed.

### **Lower Respiratory Tract Infection (LRTI) :**

Two cases developed atelectasis followed by lower respiratory tract infection due to the pain of the open surgical wound. The patients were managed with chest physiotherapy and antibiotics. There was no increase in the length of hospitalization due to the above complication.

### **Retained Stones:**

None of the cases had residual stones post procedure or on the tenth day T-tube cholangiogram. This is because

1) Use of biliary-enteric drainage when multiple stones or CBD dilated over cms was present.

2) Confirmation of ductal clearance using perop cholangiogram in doubtful cases.

Though our morbidity of 25% is higher than that of Girard and Morin 1993 of 17% but the most frequent complications by them of retained stones, bile leak, wound complications are in line with our study, except for retained stones.

### **FOLLOW UP:**

All patients were followed up on out patient basis with repeated assessment of patients symptomatic status, physical exam, liver function tests and abdominal ultrasonography. 68% (34 patients) have been followed up till the time of submission of this study. 14.% (7cases) were lost from follow up after 2 months.

### **Overall Morbity And Mortality:**

While mortality is nil in both open and ERCP procedures the overall morbidity of open procedure was more accounting for 30.75% than ERCP 12.5 % .

0 % Mortality in open CBD exploration (Pappas et al, 1990) and endoscopic (Shivak 1989), laparoscopic CBD (Petelin, 1993) have been recorded which is in agreement with our study.

### **Failure rate:**

Out of 16 patients who had undergone ERCP, incomplete clearance of the CBD or retained stones found in 5 patients (31.25%) . These patients had undergone open surgery after ERCP for complete clearance of the duct. Failure rate of ERCP is more when compared to open CBD exploration.

## 7. SUMMARY

The study was conducted during the period from June 2011 to December 2013 at Rajiv Gandhi Government General Hospital, Chennai attached to Madras Medical College. A prospective clinical descriptive study consisting of 50 patients was taken. The mean age for male was 47.84 yrs and for female, it was 54.76 yrs. The highest incidence was noted in the 51 – 60 yrs age group. Lowest incidence was in the <30 yrs age group. The female to male ratio was 1.6 CBD stones were found in 6.37% of the cases with Gall Bladder stones. 15 patients (30%) stayed in the hospital for a duration ranging from 8 to 14 days. 26 patients (52%) stayed for a period of 15 to 21 days, 9 patients stayed or more than 21 days and no patient was discharged prior to 7 days of admission.

Pain abdomen was present in 44 patients (88%). Severe pain abdomen radiating to the back, suggesting pancreatitis was present in 2 patients (4%). Jaundice was present in 30 patients (60%) and Fever was present in 7 patients (14%).

6 patients (12%) had documented past history of jaundice, relieved by temporary biliary stent before inclusion in our study. 12 patients (24%) had recurrent attacks of fever with chills and rigors, suggestive of cholangitis. The most common co-morbid medical illness was DM (30%) followed by HTN (22%)

35(70%) patients had clinical evidence of jaundice (icterus) because their total bilirubin values exceeded the clinical threshold of 2 mg%. Most of the patients had values between 2 to 4 mg% with highest value obtained of 15.6mg%.

All patients had raised alkaline phosphatase. Even in 7 cases (14%) where total bilirubin was normal, alkaline phosphatase was raised, suggesting cholestasis. Mean alkaline phosphatase was 273.2 IU/L. Most patients had values between 151 to 250 IU/L.

44 patients (88%) had thickened/contracted gall bladder suggestive of chronic cholecystitis. Similarly either sludge or stones were present in 45 patients(90%). 3 patients(6%) had a sonologically normal gall bladder with CBD stones which was later confirmed to be primary CBD stones. 3 patients (6%) had undergone cholecystectomy earlier.

All patients had CBD ductal diameter of greater than or equal to 8 mm. The mean CBD diameter was 15.32 mm with most patients having CBD diameter either between 10 to 12 mm(28%). The highest recorded CBD diameter was 25mm. The specificity of USG for CBD stone was 100% which correlates with Abboud BA et al (1996). The specificity of USG was confirmed either with ERCP/per operative cholangiography or intraop assessment of the CBD.

Most common organism isolated was E.coli (64%) cases. 6 patients (12%) had no evidence of any growth despite of culturing for 48 hrs on both aerobic and anaerobic culture media. Klebsiella was grown in about 9 patients (18%).

Per op cholangiogram was used in 3 cases with negative USG for CBD stones and had specificity of 100%. However per op cholangiogram was false positive in 1 case in post exploration cholangiogram bringing its specificity to 83.33% in this scenario.

ERCP had success of clearing the CBD of all the stones in 68.75% of the cases. It failed in 5 cases (31.25%) for which a temporary stent was left followed by open CBD exploration. 2 patients (12.5%) developed post ERCP pancreatitis.

39 patients were subjected to open CBD exploration which also include 5 failed cases of ERCP. 34 patients (87.18%) underwent CBDE with T-tube closure. 4 patients (10.26%) underwent choledochoduodenostomy. 1 case (2.56%) underwent choledochojejunostomy as the patient had a scarred duodenum from acid peptic disease and had undergone Gastrojejunostomy earlier.

68% (34 patients) have been followed up till the time of submission of this study. 14% (7 cases) were lost from follow up after 2 months.

While mortality is nil in both open and ERCP procedures the overall morbidity of open procedure was more accounting for 30.75% than ERCP 12.5% .0 %  
Mortality in open CBD exploration .

Out of 16 patients who had undergone ERCP, incomplete clearance of the CBD or retained stones found in 5 patients (31.25%). These patients had undergone open surgery after ERCP for complete clearance of the duct. Failure rate of ERCP is more when compared to open CBD exploration.

## 8. CONCLUSION

The management of CBD stones has been subject to much debate during the past several years, especially with the advent of new laparoscopic techniques and greater expertise of endoscopic procedures. This study was undertaken to get a clinical perspective of CBD stones in the milieu of GB stones and to determine the optimal approach for the management with the age of the patient, general condition, complicating factors, availability of endoscopy and minimally invasive procedure, determining the algorithm of treatment. The end result of our study was the developing of a management protocol in our setting.

- CBD stones were present in 6.37% of gall bladder stone cases encountered.
- There was a steady rise of incidence of CBD stones beyond the age of 55 yrs with female patients outnumbering the males.
- Patients spent an average of 18.3 inpatient days for the treatment of CBD stones.
- Elevated bilirubin was a positive predictor of CBD stones in 88.2% of the cases. Elevated alkaline phosphatase was a further confirmatory index of cholestasis.
- Transabdominal ultrasonography was the imaging modality commonly used to detect CBD stones, as it was cost efficient, easily available, able to detect gall bladder stones in all our cases and CBD stones in 91% of our cases. It

was also used to measure CBD diameter which helped us to individualize the management based on it.

- Perop cholangiogram was used selectively when USG was doubtful of CBD stones, yet history and biochemical parameters suggestive of it. It was also used when confirmation of complete clearance of CBD of the stones was necessary peroperatively in order to avoid any biliary enteric drainage, because of insufficient ductal diameter for the same.
- Patients with CBD stones with acute biliary pancreatitis, cholangitis needing immediate decompression of CBD, patient who had already undergone cholecystectomy and patients with minimally dilated CBD where open exploration would have carried greater morbidity were subjected to ERCP.
- Bile culture in our cases revealed E.coli as the most common organism, but in relation to complications in terms of post-op wound infection, cholangitis, klebsiella, enterococcus outnumbered E.coli. Our most common treatment modality was open CBD exploration with closure of choledochotomy on T-tube being the most common procedure.
- Biliary enteric drainage in the form of choledochoduodenostomy, choledochojejunostomy was done in selective cases. Open CBD exploration was the last resort for failed minimally invasive treatment, like ERCP and lap



CBD exploration. The benefit of open CBD exploration exceeded its morbidity with zero mortality in well chosen cases.

To conclude, there can be no definite algorithm for the management of CBD stones as the patients' age, underlying general condition being the only standardizable factor with facilities for endoscopic, laparoscopic management being variably available from institution to institution and hence, necessitating tailoring the management of CBD stones depending upon the Institution's resources.

## 9. BIBLIOGRAPHY

- 1.Cameron JL.Current surgical therapy.8th ed.Philadelphia:Elsevier-Mosby;2004:403-404.
- 2.Petelin JB.Laposcopic common bile duct exploration.Surg Endosc 2003;17:1705-1715.
- 3.Tai CK,Tang CN,Ha JP,et al.Laparoscopic exploration of common bile duct stones in difficult choledocholithiasis.Surg Endosc 2004;18:910-14.
- 4.Cameron JL.Current surgical therapy.8th ed.Philadelphia:Elsevier-Mosby;2004:392-407.
- 5.Haubrich WS.Charcot of Charcot's triad.Gastroenterology 1998;115:541.
- 6.Graham E,Cole WH.Roentgenologic examination of the gall bladder;preliminary report of a new method utilizing the intravenous injection of tetrabromopenolphathalein.JAMA 1924;82:613-614.
- 7.Beal JM.Historic perspective of gall stones disease.Surg Endosc 1984;181-189.
- 8.Morgenstein L.Hans Kehr:not just,but foremost.Surg Endosc 1993;7:152-154.
- 9.Samano T.Varying relation of the common duct with the posterior face of the pancreas.J Int Coll Surg 1954;22:150.
- 10.Dowdy GS.The biliary tract.Lea and Febrige.Philadelphia 1969.
- 11.LeQuesne LP.Choledocholithiasis:Incidence,diagnosis and operative procedure in.Maingots(ed)Abdominal operations 6th ed.New York:Appleton-

Century-Crofts 1974.

12.Jones SA.Shincteroplasty in the treatment of biliary tract disease.Surg Clin North Am 1973;53:1123.

13.Michels NA.The hepatic,cystic and retroduodenal arteries and their relation to the biliary ducts.Ann Surg 1951;133:503.

14.Skandalakis JE,Gray SW,Rowe JS.Anatomical complications in general surgery.Mc Graw Hill;1983:125-143.

15.Leslie D.The width of the CBD.Surg Gynecol Obstet 1968;126:761.

16.Parke WN,Michels NA et .blood supply of the CBD.Surg Gynecol Obstet 1963;117:47.

17.Saint JH.The epicholedochol venous plexus and its importance as a means of identifying the CBD during operations on the extrahepatic biliary tract.Br J Surg 1961;48:489.

18.Rudick J,Hutchinson JS.Effects of vagal nerve section on the biliary system.Lancet 1964;1:579.

19.Saharia et al.Primary common duct stones.Ann Surg 1985;598-602.

20.Ko CW,Lee SP.Epidemiology and natural history of common bile duct stones and prediction of disease.Gastrointest Endosc 2002;56:165-169.

21.Zinner MJ et al.Maingot,s Abdominal perations.10thed.Stamford(CT):Appleton and Lange;1997:1739-1753.

22. Tierney S, Pitt HA. Choledocholithiasis and cholangitis. In: Bell RH, Rikkers LF, Mulholland MW (eds), Digestive Tract Surgery: A Text and Atlas. Philadelphia: Lippincott-Raven; 1996:407-431.
23. Benjamin JS. Biliary tract obstruction. Surgical Gastroenterology 1983;2:105-120.
24. Pappas G, Lynn JA Physiology of extrahepatic biliary tree. In: Wright R, Albert KGMM, Karren S, Mulholland, Sadler GDT (eds) Liver and biliary: Pathophysiology, diagnosis, management. 2nd ed. London: WB Saunders; 1985:105-120.
25. Csendes et al. CBD pressure in patients with CBD stone with or without suppurative cholangitis. Arch of Surg 1988;123:697-699.
26. Hallenbeck GA. Biliary and pancreatic intraductal pressure. In Code CF (ed). The handbook of physiology. Am Physiol Society 1971:1007-1025.
27. Jackman FR, Hilson GFR, et al. Bile bacteria in patient with benign bile duct stricture. Brit J Surg; 67:329-332.
28. Schiff I. Diseases of the liver. Philadelphia: JB Lippincott; 1993:334-432.
29. Kaplan MM et al. Increased synthesis of rat liver alkaline phosphatase by bile duct ligation. Hepatology 1983;3:368-376.
30. Price CP, Sammons HG. The nature of the serum alkaline phosphatase in liver diseases. Journal of clinical pathology 1974;27:392-398.

31. Dixon JM et al. Factors affecting mortality and morbidity after surgery for obstructive jaundice. *Gut* 1983;24:845-852.
32. Zollinger RM. Significance of pain and vomiting in cholelithiasis. *JAMA* 1935;105:1647-1652.
33. Morris PJ, Wood WC. *Oxford textbook of surgery*. 2nd. Oxford: Oxford university press; 2000:1685-1690.
34. Zinner MJ, Ashley SW. *Maingots Abdominal operations*. 11th ed. McGrawHill; 2007:865-887.
35. Way LW, Doherty GM. *Current Surgical diagnosis and treatment*. 11th ed. McGrawHill; 2003:613-615.
36. Sieg A, Koenig R, Ulrich D, Fevery J. Subfractionation of serum bilirubin by alkaline methanolysis and thin layer chromatography: an aid in the differential diagnosis of icteric disease. *Journal of Medicine* 1990;11:159-164.
37. Weiss JS et al. The clinical importance of protein bound fraction of serum bilirubin in patients with hyperbilirubinemia. *N Eng J Med* 1983;390:147-150.
38. Miller et al. Jaundice in severe bacterial infection. *Gastroenterology* 1976;21:94-97.
39. Seetharam S et al. The mechanism of elevated alkaline activity after bile duct ligation in the rat. *Hepatology* 1986;6:374.
40. Aronson KF, Hanson A, Nosslin B. The value of gamma glutamyl transpeptidase

in differentiating viral hepatitis from obstructive jaundice. A statistical comparison with alkaline phosphatase. *Acta Chirurgica Scandinavica* 1965;130:92-99.

41. Mulholland MW. Greenfield's surgery. scientific principles and practice. 4th ed. Philadelphia: Lippincott Williams and Wilkins; 2006:993-999

42. Blumgart LH. Surgery of the liver, biliary tract and pancreas. 4th ed. Philadelphia: Saunders-Elsevier; 2007.

43. Rosch T, Dillte HJ, Fockers P, et al. Major complication of Endoscopic ultrasonography: Presult of a survey of 42105 cases. *Gastrointest Endosc* 1993;39:341.

44. Way LW, Admiral WH, Dunphy JE. Management of choledocholithiasis. *Ann of Surg* 1972;69:617-619.

45. Doyle PJ, Ward MJN, Smith MA. The value of routine preoperative cholangiography: a report of 4000 cholecystectomies. *Brit J Surg* 1982;69:617-619.

46. Schein CJ, Gleidman ML. Choledochoduodenostomy as an adjunct to choledocholithotomy. *Surg Gynecol Obstet* 1981;152:797-804.

47. Aretnabale DX, Bahamondes JC. Choledochoduodenostomy for common duct stones. *World J Surg* 1998;22:1171-1174.

48. Mallery JS, et al. Standards of practice committee, American society for gastrointestinal endoscopic. *Gastrointest Endosc* 2003;56:5170-5174.

49. Carr-Locke DL. Therapeutic role of ERCP in the management of suspected common bile duct stones. *Gastrointest Endosc* 2002;56:S170-174.
50. Binmoeller KF, Schafer TE. Endoscopic management of bile duct stones, *J clin Gastroenterol* 2001;32:106-118.
51. Disario JA, Freeman ML, Bjorkman DJ, et al. Endoscopic balloon dilation compared with sphincterotomy for extraction of bile duct stones. *Gastroenterology* 2004;27:1291-1299.
52. Leung JW, Tu R. Mechanical lithotripsy for large bile duct stones. *Gastrointest Endosc* 2004;59:688-690.
53. Cipolletta L, Costamango G, Branio MA, et al. Endoscopic mechanical lithotripsy of difficult common bile duct stones. *Br J Surg* 1997;84:1407-1409.
54. Cole WH. The story of cholecystography. *Am J Surg* 1960;99:206-222.
55. Doller CT, Bilbao MK, Katon RM. Percutaneous transhepatic gallstone removal by needle tract. *Radiology* 1979;133:242-243.
56. Burhene. Percutaneous radiological removal of common bile duct stones through T-tube tract. *Am J Surg* 1976;131:260-262.
57. Vitale GC, Sanfilippo JS, Perisset J. *Laparoscopic surgery: An atlas for general surgeons*. Philadelphia: JB Lippincott ;1995:123-127.
58. Phillips EH, Korman JE. Laparoscopic management of common bile duct stones. In: Cameron JL, ed. *Current Surgical Therapy*. 6th St. Louis: Mosby;1998.

59. Rhodes M, Sussman L, Cohen L, et al. Randomized trial of laproscopic exploration of common bile duct versus post operative ERCP for CBD stones. *Lancet* 1998;351:159.
60. Metcalfe MS, et al. Is laproscopic intraoperative cholangiogram a matter of routine?. *Am J Surg*. 2004;187:475-481.
61. Girard RM, .Stones in the common bile duct:surgical approaches. In Blumgart LH, Fong (eds). *Surgery of the liver and biliary tract*. 3rd ed. Philadelphia: Saunders; 2000:737.
62. Girard RM, Morin M. Open cholecystectomy: Its morbidity and mortality as reference standard. *Can J Surg* 1993;36:75-80.
63. Marwah S, Singh I, Godara R, Sen J, Marwah N, Karwaska RK. Evalution of primary duct closure vs T-tube drainage following choledochotomy. *Indian J Gastroenterology* 2004;23:227-228...
64. Wani NA. *Indian J Surg* 1991;57:181-186.
65. Acosta JM, Ledesma CL. Gall stone migration as a cause of acute pancreatitis. *New Eng J Medicine* 1974;290:484-487.
66. Abboud PA, Malet PF, Berlin JA et al. Predictor of common bile duct stone prior to cholecystectomy: a meta -analysis. *Gastrointest Endosc* 1996;44:450-455.
67. Armstrong P, Wester ML. *Diagnostic and interventional radiology in surgical practice*. 2nd ed. Chapman and hall medical; 1995:138-139.



68. Normura T, et al. Enterococcal bacteria in patients with malignant biliary obstruction. *Digestive disease science* 2000;45:2183-2186.
69. Lipsett PA, Pitt HA. Acute cholangitis. *Surg clin North Am* 1990;70:1297.
70. Frey CF, Burbige EJ, Meinke WB, et al. Endoscopic retrograde cholangiopancreatography. *Am J Surg* 1982;144:109-114.
71. Freeman M, Nelson D, Sherman S, et al. Complication of Endoscopic biliary sphincterotomy. *N Eng J Med* 1996;335:909.
72. Abdel Aziz AM, Lehman GA. *World J gastroenterol* 2007 may21;13(19):2655-2668.
73. Testoni PA. *Journal of Pancreas* 2002 Nov;3(6):195-201.
74. Schein CJ, Gliedman ML. Choledochoduodenostomy as an adjunct to choledocholithotomy. *Surg Gynecol Obstet* 1981;152:797-804.
75. Papas TN, et al. 100 consecutive common duct exploration without mortality 1990. *Ann Surg* ;211:260-262.
76. Sivak MV. Endoscopic management of bile duct stones. *Am J Surg* 1989;158:228-240.
77. Petelin J. Laproscopic approach to common duct pathology 1993. *Am J Surg*;165:487.

## **10. ANNEXURES**

### **PROFORMA**

<b>NAME</b>	<b>IP NO</b>
<b>AGE</b>	<b>DOA</b>
<b>SEX</b>	<b>DOS</b>
<b>ADDRESS</b>	<b>DOD</b>

### **PRESENTING COMPLAINTS**

Pain Abdomen	Right upper quadrant pain
	Radiation to back
Jaundice	pale stools
	High colored urine
	Itching
Fever	
Others(specify)	

### **PAST HISTORY**

Jaundice

Fever/pain

Diabetes mellitus

Hypertension

## **PREVIOUS SURGERY**

Biliary

Non biliary

## **INVESTIGATIONS**

Hb%

PT

TC,DC

aPTT

RBS(FBS/PPBS)

Chest X ray

Blood Urea ECG

Serum Creatinine

Liver Function Test

Serum Bilirubin- Direct

Indirect

Alkaline phosphate

AST

ALT

GGT

Total Protein

Serum albumin

Serum globulin

Serum amylase(if necessary)

USG: Gall Bladder Wall

Stones

CBD Size

Stones

Liver Intra hepatic biliary dilation

Others (specify)

ERCP: CBD Diameter

Stones

BILE CULTURE: Organism cultured

**TREATMENT:**

ERCP        Pre/Post Cholecystectomy

Indication

Results

Complications

OPEN SURGERY    Per op Cholangiogram

Indication

Biliary Enteric drainage

10th day T-tube cholangiogram report

Result

## 10.MASTER CHART

S.No	IP No.	NAME	AG E	SE X	TYPE OF PROCEDURE	HOS P. STA Y	USG CBD CALCULI	USG CBD DIAMETE R (IN MM)	CONJ.BILIRUBI N	POST.OP COMPLICATION S
1.	5508 0	SAKUNTHALA	28	F	ERCP	8	SINGLE	10	0.6	
2.	6522 8	DEIVANAI	53	F	CBDE+CD	17	NIL	8	0.8	SSI
3.	6543 2	DURGAI	51	F	ERCP	11	MULTIPL E	17	3.7	
4.	6623 2	ANBUJAM	62	F	CBDE+T-TUBE	12	MULTIPL E	8	1.7	
5.	6016 3	ANANDAN	29	M	CBDE+CD	15	MULTIPL E	15	5.9	
6.	6559 0	ARJUNAN	53	M	ERCP	10	SINGLE	8	0.9	PANCREATITIS
7.	7076 6	FIAZ	45	M	CBDE+T-TUBE	11	MULTIPL E	11	2.9	
8.	7016 3	SUYAMBAKANI	55	F	CBDE+T-TUBE	17	NIL	9	0.9	LRTI
9.	6943 9	INDIRANI	47	F	CBDE+T-TUBE	23	MULTIPL E	19	5.8	
10.	6104	SUDHA	34	F	CBDE+CD	17	MULTIPL	15	5.5	BILE LEAK

	1						E			
11.	7210	SEETHARAMAN	66	M	ERCP	11	SINGLE	11	2.8	
	3									
12.	1098	SELVARANI	32	F	CBDE+T-TUBE	25	NIL	12	5.6	
	3									
13.	5471	KOKILA	63	F	CBDE+T-TUBE	18	SLUDGE	11	2.3	SSI
	1									
14.	5947	BHAVANI	25	F	ERCP	13	SINGLE	14	5.4	
	1									
15.	6541	SANTHA	62	F	CBDE+T-TUBE	26	MULTIPL	8	0.8	
	1						E			
16.	7002	GYATHRI	47	F	CBDE+T-TUBE	29	SINGLE	10	2.8	
	9									
17.	6349	THANGARAJ	27	M	ERCP	14	MULTIPL	16	5.3	
	9						E			
18.	7795	RADHAKRISHNAN	61	M	CBDE+T-TUBE	30	MULTIPL	12	4.9	SSI
	9						E			
19.	7883	CHELLAN	33	M	CBDE+T-TUBE	12	MULTIPL	8	0.9	
	7						E			
20.	7883	BHUVANESWARI	37	F	CBDE+T-TUBE PRE.ERCP INCOMPLETE	18	MULTIPL	11	5.1	
	2						E			
21.	7180	RAJENDRAN	50	M	ERCP	9	SINGLE	9	2.9	
	4									
22.	8764	RAVI	35	M	CBDE+T-TUBE	13	SINGLE	14	4.2	LRTI
	1									
23.	8347	CHITHRA	38	F	CBDE+T-TUBE	14	MULTIPL	13	4.7	

	2						E			
24.	85090	RAMACHANDRAN	63	M	CBDE+T-TUBE	16	MULTIPL E	10	2.9	
25.	92572	RUCKMANI	61	F	CBDE+T-TUBE PRE.ERCP INCOMPLETE	19	MULTIPL E	16	4.6	SSI
26.	87343	VASANTHI	41	F	CBDE+T-TUBE	23	SLUDGE	11	2.8	
27.	84381	KANNIAPPAN	55	M	CBDE+CJ	20	MULTIPL E	15	4.2	
28.	55172	VADIVU	54	F	CBDE+T-TUBE	17	MULTIPL E	13	2.9	
29.	67623	TAMILARASI	43	F	CBDE+CD	24	MULTIPL E	14	2.4	
30.	89109	KANNAN	70	M	ERCP	19	SINGLE	11	2.2	PANCREATITIS
31.	21342	MANOHARAN	54	M	CBDE+CD	24	MULTIPL E	9	0.9	
32.	18657	ELLAMMAL	52	F	CBDE+T-TUBE PRE.ERCP INCOMPLETE	13	MULTIPL E	10	2.5	
33.	17656	VENKATAMMAL	57	F	CBDE+T-TUBE	11	MULTIPL E	12	2.8	
34.	34859	RENUKA DEVI	47	F	ERCP	08	MULTIPL E	10	2.7	
35.	45236	AIYSHA BEEVI	51	F	CBDE+T-TUBE	15	MULTIPL E	14	4.9	
36.	6574	RAJESH	25	M	CBDE+T-TUBE	19	MULTIPL	15	4.1	LRTI

	3				PRE.ERCP INCOMPLETE		E			
37.	6759 1	VENDA	42	F	ERCP	15	MULTIPL E	13	2.9	
38.	7865 1	RAJA	44	M	CBDE+T-TUBE	17	MULTIPL E	11	2.7	SSI
39.	9876 2	ANBUKARASI	58	F	CBDE+T-TUBE	15	SLUDGE	9	0.7	
40.	8821 7	EAMBARAM	62	M	ERCP	16	MULTIPL E	10	2.2	
41.	1109	AMBUJAM	72	F	CBDE+T-TUBE	16	MULTIPL E	19	12.7	LRTI
42.	8971	KANAKA	42	F	CBDE+T-TUBE	17	MULTIPL E	11	2.9	
43.	1109 4	PARAMASIVAM	42	M	CBDE+T-TUBE	15	MULTIPL E	12	4.6	
44.	3289 4	RAJESWARI	54	F	CBDE+T-TUBE	18	MULTIPL E	21	11.9	SSI
45.	4572 8	BASHA	48	M	CBDE+T-TUBE	15	MULTIPL E	14	4.9	
46.	5436 2	BABYAMMAL	52	F	CBDE+T-TUBE PRE.ERCP INCOMPLETE	18	MULTIPL E	15	4.6	
47.	7625 2	MURUGAMMAL	42	F	CBDE+T-TUBE	19	MULTIPL E	18	10.7	
48.	8975 5	MALARODI	49	F	CBDE+T-TUBE	16	MULTIPL E	17	4.5	



49.	9021 3	RAMASAMY	59	M	CBDE+T-TUBE	25	MULTIPL E	15	4.7	
50.	785	VIMALA	68	F	CBDE+T-TUBE	29	MULTIPL E	25	15.6	SSI