

# **A DISSERTATION ON COMPARISON OF FINE NEEDLE ASPIRATION CYTOLOGY AND HISTOPATHOLOGY IN THYROID DISEASE**

Dissertation submitted to

**TN.DR. MGR MEDICAL UNIVERSITY**

In partial fulfillment for the award of

M.S. Branch – 1  
General surgery



**KILPAUK MEDICAL COLLEGE**

**CHENNAI - 600 010**

**March - 2010**

## **CERTIFICATE**

This is to certify that the dissertation entitled “**COMPARISON OF FINE NEEDLE ASPIRATION CYTOLOGY AND HISTOPATHOLOGY IN THYROID DISEASE**” is the bonafide original work of **Dr. S. Nirmala Devi** under the guidance of **Dr. Bhavani Shankar MS.**, Prof. General Surgery SIII unit KMCH, Chennai in partial fulfillment of the requirements for MS (General Surgery) branch II examination of the Tamil Nadu Dr. M.G.R Medical university to be held in March 2010. The period of postgraduate study and training was from May 2007 to March 2010.

**PROF Dr. BHAVANI SHANKAR  
MS.,**

Professor SIII Unit  
(General Surgery)  
Kilpauk Medical College and  
Hospital  
Chennai - 600 010

**PROF. Dr. UDAYAKUMAR,  
MS.,**

Professor and Head of Department  
General Surgery  
Kilpauk Medical College and  
Hospital  
Chennai -600 010

**Prof. Dr. V. KANAGASABAI  
THE DEAN**

Kilpauk Medical College and Hospital  
Chennai – 600 010

## **ACKNOWLEDGEMENT**

I am greatly indebted to Dr. **KANAGASABAI, MD**, Dean, Kilapuk Medical College and Hospital, Chennai for permitting me to utilize the hospital facilities for conducting this study.

I am extremely grateful to **PROF. Dr. UDAYAKUMAR, MS., Gen** surgery professor, HOD department of general surgery KMCH Chennai for all his support

I express my deep gratitude to **Dr. BHAVANI SHANKAR MS.**, general surgery chief SIII unit KMCH, who suggested this topic to me and for the valuable encouragement throughout my study.

I am thankful to all the Assistant civil surgeons for their invaluable help in every step during this study

I would especially like to thank **Dr. V.RAJALAKSHMI MD.**, professor and HOD, and faculty of Department of Pathology for their valuable guidance,

My sincere thanks to my family and friends for their moral support and encouragement.

## **LIST OF ABBREVIATIONS**

1. FNAC	-	FINE NEEDLE ASPIRATION CYTOLOGY
2. HPE	-	HISTOPATHOLOGY
3. RLN	-	RECURRENT LARYNGEAL NERVE
4. TSH	-	THYROID STIMULATING HORMONE
5. ATP	-	ADENOSINE TRIPHOSPHATE
6. CEA	-	CARCINO EMBRYONICANTIGEN
7. USG	-	ULTRASONOGRAM
8. PTC	-	PAPILLARY THYROID CARCINOMA
9. MTC	-	MEDULLARY THYROID CARCINOMA
10.MEN	-	MULTIPLE ENDOCRINE NEOPLASIA
11.CT	-	COMPUTED TOMOGRAM
12.RHT	-	RIGHT HEMI THYROIDECTOMY
13.LHT	-	LEFT HEMI THYROIDECTOMY
14.STT	-	SUBTOTAL THYROIDECTOMY
15.D.O.S	-	DATE OF SURGERY
16.CA	-	CARCINOMA
17.MNG	-	MULTINODULAR GOITER.
18.RT SNG	-	RIGHT SOLITARY NODULAR GOITER
19.LT SNG	-	LEFT SOLITARY NODULAR GOITER
20.NCG	-	NODULAR COLLOID GOITER

## CONTENTS

SL.NO	Index	Page No.
1.	INTRODUCTION	1
2	AIM OF THE STUDY	2
3	REVIEW OF LITERATURE	3
	1. Anatomy	4
	2. Physiology	8
	3. Investigations	10
	4. FNAC	13
	5. HPE	21
4	MATERIALS AND METHODS	38
5	OBSERVATIONS	41
6	DISCUSSION	45
7	CONCLUSION	51
8	BIBLIOGRAPHY	
9	PROFORMA	
10.	MASTER CHART	

# ***INTRODUCTION***

## **INTRODUCTION**

A thyroid nodule is a palpable swelling in a thyroid gland with an otherwise normal appearance. Prevalence ranges from 4% to 10% in general adult and 0.2 to 1.5% in children. Nodular, goiters are more common in women because of the presence of oestrogen receptors in thyroid tissue.

Most of the nodules are benign and only 5 to 10% of these nodules are malignant.

Many tests and procedures are available for evaluation of thyroid nodules. Among them FNAC is the initial investigation in euthyroid nodules. The incidence of malignant disease in cold nodule varies from 9% to 35% and the incidence of carcinoma in cystic lesion <4cm in size is less than 2%

# ***AIM OF THE STUDY***



## **AIM OF THE STUDY**

The purpose of this study was

1. To observe the correlation of FNAC and histopathology in various thyroid disorders.

Solitary nodular goiter

Multi nodular goiter

Suspected malignancy of thyroid

malignancy of thyroid

2. To stress the importance of HPE as final diagnostic tool.
3. The role of surgery as diagnostic as well as therapeutic.

# ***REVIEW OF LITERATURE***

## **DEVELOPMENT**

Thyroid develops from median endodermal diverticulum during 4<sup>th</sup> week of embryologic development. It descends from foramen caecum in front of pharynx as a bilobed diverticulum. By the end of 2<sup>nd</sup> month thyroid reaches its final position in front of trachea. The lower end of the diverticulum enlarges to form gland and the rest ie thyroglossal duct disappears. The lower end persists as pyramidal lobe.

## **ANATOMY**

The normal thyroid gland is light brown in colour and weighs approximately 20gm. Thyroid gland consists of right and left lobes that are joined to each other by the isthmus. A pyramidal lobe which represents the most caudal end of thyroglossal duct is found in approximate by 50% of individuals

Each lobe measures about 5x2.5cmx2.5cm and isthmus 1.2x1.2cm. There are two capsules for thyroid gland. True capsule is the peripheral condensation of the connective tissue of the gland.

The false capsule is derived from the pretracheal layer of deep cervical fascia. It is thin along the posterior border of the lobes. It is thick on the inner surface of the gland where it forms a suspensory ligament (of Berry) which connects the lobe to cricoid cartilage

The lobes are conical in shape. Each lobe has medial surface, lateral or superficial surface and posterolateral or posterior surface and two borders anterior and posterior.

## ANATOMY OF THYROID GLAND



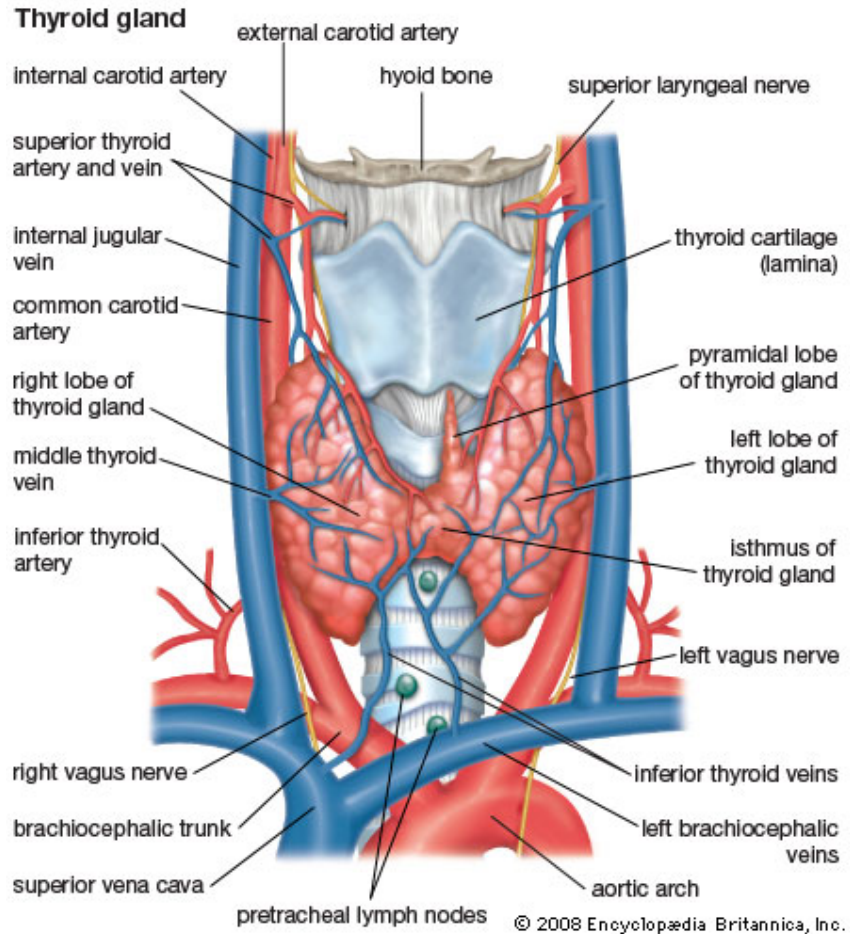

## **ARTERIAL SUPPLY:-**

- ❖ Paired superior thyroid arteries
- ❖ Paired inferior thyroid arteries
- ❖ Thyroidea ima artery
- ❖ Small branches from Laryngeal and tracheoesophageal arteries

The superior thyroid artery is the first anterior branch of the external carotid artery. It runs inferiorly to reach the superior pole of the gland. It runs close to external laryngeal nerve. It divides into anterior and posterior Branch.

Inferior thyroid artery is a branch of the thyrocervical trunk (which arises from the subclavian artery) It runs superiorly behind the carotid artery arches medially to reach lower pole of gland. Its terminal part is intimately related to recurrent laryngeal nerve. The artery divides into 4 or 5 glandular branches which pierce fascia and supply lower part of gland.

Superior thyroid artery supplies upper  $\frac{1}{3}$  of lobe and upper  $\frac{1}{2}$  of isthmus and inferior thyroid artery supplies lower  $\frac{2}{3}$  of lobe and lower half of the isthmus.

Thyroidea ima artery other name lowest thyroid artery arises from arch of aorta or from brachio cephalic trunk.

## **VENOUS DRAINAGE:-**

Superior thyroid vein emerges at the upper pole and drains into internal jugular vein. Middle thyroid vein drains into internal jugular vein. Inferior thyroid vein drains into brachio cephalic vein.

## **LYMPHATIC DRAINAGE:-**

Upper part of the gland drains into upper deep cervical ( directly (or) via prelaryngeal nodes)

Lower part of the gland -      Pre Tracheal nodes  
   Para tracheal nodes  
   Lower deep cervical nodes

But within the gland lymphatics form a plexus through which lymph may pass in any direction

## **NERVE SUPPLY**

Sympathetic: - superior and middle cervical sympathetic ganglia fibres enter with blood vessels and are vasomotor.

## **PARASYMPATHETIC:-**

From vagus nerve, fibres reach gland thro laryngeal nerve.

## **LARYNGEAL NERVES:-**

The left RLN arises from the vagus nerve where it crosses aortic arch loops around ligamentum arteriosum and runs towards tracheoesophageal groove.

Right RLN arises from vagus at its crossing with right subclavian artery. The Right RLN may be non recurrent in 0.5 to 1 % of people and associated with vascular anomaly. The Left RLN rarely non recurrent in cases with situs inversus and right sided aortic arch.

Superior laryngeal nerves arise from vagus nerve. Arises at the level of base of skull and travels along internal carotid artery and divides into two branches internal and external at the level of hyoid bone.

Internal branch is sensory to supraglottic larynx and injury results in aspiration. External branch runs alongside the superior thyroid vessels before innervation of cricothyroid muscle. In 20% of people this nerve crosses below the tip of superior pole and increased liability for injury. This nerve is also called as Amelita Galla curci or “high note” nerve after the opera singer. Injury results in difficulty in hitting high notes projecting the voice and voice fatigue during prolonged speech.



## **PHYSIOLOGY**

The average daily requirement of Iodine is 100 µmg/day. Fish, milk, egg, as additives in salt/ bread are the sources of iodine. Iodine is converted to iodide and rapidly absorbed from stomach and jejunum and distributed throughout the extra cellular space but mostly concentrated in thyroid gland by an active process.

### **SYNTHESIS OF THYROID HORMONE**

#### **I) Iodide trapping:-**

- Active ATP dependant process across basement membrane of thyrocyte
- Enzyme dehalogenase
- Concentrated in thyroid follicular cells

#### **II) Oxidation of iodide to iodine and iodination of tyrosine residues on**

Thyroglobulin to form monoiodo tyrosine (MITs) and diiodo tyrosine (DITS)

- The enzyme involved in this step is peroxidase at apical membrane

#### **III Coupling**

Formation of tetraiodo thyronine or thyroxine (T4) from two DITS

Formation of triiodothyronine from one MIT& one DIT

Thyroglobulin carrying T4 and T3 is then internalized by pinocytosis is digested in lysosomes.

IV) Thyroglobulin hydrolyses to release free T3 and T4 and MITS and DITS. The latter are deiodinated and recycled.

Thyroid hormones are transported in serum bound to carrier proteins like thyroxine binding globulin (TIBG) thyroxinebinding prealbumin (TBPA) and albumin

T3 is more active than T4. T3 is less tightly bound to proteins. Half life of T3 is 1 day whereas of Half life T4 is 7 days

About 75% of total T3 is derived from peripheral conversion from T4 is liver, muscles, kidney, anterior pituitary and catalyses by 5' mono deiodinase.

After tissue utilization, the hormones are deiodinated and the released iodine enters the metabolic pool. Residual hormones are conjugated with glucuronic acid and excreted in urine and bile

TSH is secreted by the anterior pituitary under the influence of TRH secreted by hypothalamus.

## **INVESTIGATION**

### **THYROID FUNCTION TESTS :-**

Serum T3, T4, TSH serum TSH –most sensitive and specific to find hypo or hyper function normal value 0.5 to 5.5 munits /m/ L

Free T3	-	3 to 9 pmol/l
Free T4	-	12 to 28 pmol/lt
Total T3	-	1.5 to 3.5 nmol/L
Total T4	-	55 to 150 nmol/l

### **THYROID AUTO ANTIBODIES:-**

In graves disease-TSH receptor antibodies are elevated

In Hashimoto's – Thyroglobulin antibodies

Thyroid peroxidase antibodies

Both are elevated

### **TUMOR MARKERS:-**

Serum calcitonin – medullary carcinoma

Serum thyroglobulin – residual or recurrent disease after surgery for differentiated cancers.

## **RADIOLOGY (XRAY):-**

Calcification is typical of psammoma bodies of papillary carcinoma maybe visible in plain xray. But calcification in xray neck is not diagnostic of malignancy.

Others like tracheal shift, scabbard trachea, calcified lesion of tuberculous adenitis can also be seen.

## **ULTRASOUND NECK :-**

Brightness – mode ultrasound is the most sensitive test to detect lesions in the thyroid. It accurately measures the dimensions, identifies structures and evaluates diffuse changes in the thyroid parenchyma. It is non invasive and relatively inexpensive and can identify nodules not apparent on physical examination, isotope scanning or other imaging techniques.

It should not be used as a substitute for physical examination. It is not indicated as screening test in general population. Because of high prevalence of small, clinically inapparent thyroid nodules and the minimal aggressiveness of most thyroid cancers, ultrasound should be used as a screening test only if well known risk factors are present

## **INDICATIONS :- (8)**

- In a patient who has a palpable nodule
- In a patient who has history of radiation
- In a patient who has family history of medullary carcinoma thyroid.
- If unexplained cervical adenopathy is present.

## **OTHER IMAGING TECHNIQUES**

MRI and CT are not recommended for routine use because they are rarely diagnostic for malignancy in nodular thyroid disease and costly.

They are useful to assess size , substernal extension and positional relationship of goiter to surrounding structures

We should be cautious while using CT contrast medium that contains iodine because it decreases subsequent iodine 131 uptake.

## **ISOTOPE SCAN:-**

It detects physiologically active thyroid tissue. Istopes used are <sup>123</sup>I and <sup>131</sup>I and 99m- Technetium pertechnetate. According to uptake nodules are classified as

Cold	-	No detectable uptake
Warm	-	Normal uptake
Hot	-	Increased uptake

The risk of malignancy is 15 to 20% in cold lesions and 5% in warm nodules.

I 131 – half life 8 to 10 days and used to screen and treat patients with differentiated thyroid cancers for metastatic disease.

### **FNAC:-**

It was first reported by martin and Ellis at sloan kettering cancer institute in 1930.

### **Advantages:-**

- ❖ Out patient procedure
- ❖ No anesthesia
- ❖ Cost effective
- ❖ Low complication rate

### **COMPLICATIONS:-**

Local hemorrhage – dissipates spontaneously

Tracheal puncture - coughing - spontaneous recovery

According to FNAC report, patients were classified in 3 groups as per EDDIS Classification (1981)

The utility of FNAC depends on the experience of pathologist to specify and predict neoplasia to rule out malignancy. It is relatively cost effective procedure and has gained patient acceptance.

FNAC can confirm the diagnosis of most primary cancer like papillary, medullary and Anaplastic thyroid cases as well as lymphomas. But follicular and hurthlecell carcinomas cannot be differentiated from benign counterparts by cytology it requires histological evidence of vascular or capsular invasion

#### **SATISFACTORY SMEAR:-**

6 clusters of benign cells in atleast 2 slides prepared from separate aspirates is the minimum material needed to diagnose benign lesion.

#### **ULTRA SOUND GUIDED FINE NEEDLE ASPIRATION (US-FNA) :-**

Recently ultrasound guided FNAC has become popular because of increased precision and the ability to guide the biopsy needle to the desired location in real time.

#### **Indications (8)**

1. Non diagnostic results by palpation guided FNAC

2. Complex (Solid /Cystic) nodule
3. Palpable small nodule <1.5cm
4. Impalpable incidentaloma
5. Abnormal cervical nodes
6. Nodule with suspicious ultrasonographic features.

Recent studies show that US-FNA decreases non diagnostic rates from 15% to between 3.5% to 7%

### **ULTRASOUND PREDICTION OF MALIGNANCY (8)**

Although no single ultrasound characteristic can unequivocally distinguish benign and malignant nodules, several features and more importantly a combination of features, have been evaluated as predictors of malignancy.

### **ULTRASOUND FEATURES OF MALIGNANCY:-**

- Microcalcifications – small intra nodular punctate hyperechoic spots with scanty or no posterior acoustic shadowing.
- Irregular or indistinct nodule margins
- Chaotic appearance of intra nodular vascular image
- Hypoechoic appearance of the nodule
- Nodule shape rounded appearance or a “more tall (antero posterior) than wide” shape of the nodule
- Suspected cervical Lymph adenopathy



## **TECHNIQUE:-**

Ultrasound machines with 7.5 to 10MHZ transducers give clear, concise and continuous visualization of the thyroid gland and permit real time visualization of the needle tip during FNA procedure to ensure accurate sampling of the desired area.

After the biopsy sites are identified, the needle is inserted just above the centre of the transducer. Because of the direct visualization of the needle , injury to vital neck structures is easily avoided. The needle should be directed to the peripheral part rather than central part to avoid cystic degenerative areas in nodule center. In case of pure cyst, the center of the lesion should be reached first to completely drain the fluid and submitted for cytologic analysis

In mixed lesion, the needle should be directed to the root of hubs or pedicles growing into cystic lumen (the inner area of the pedicle facing the lumen usually contains necrotic debris and cells with degenerative changes ) After complete drainage of the fluid , the solid areas and the peripheral borders of the lesion should be carefully sampled. FNAC features of various thyroid disorders are described in the following section

## **NODULAR COLLOID GOITER**

### **CRITERIA FOR DIAGNOSIS:-**

- Abundant colloid
- Small to moderate number of follicular epithelial cells in monolayer sheets or poorly cohesive groups.
- Fragile cytoplasm, many bare nuclei
- Differential diagnosis: - Inadequate samples, follicular carcinoma  
cystic papillary carcinoma.

## **AUTO IMMUNE THYROIDITIS**

### **CRITERIA FOR DIAGNOSIS**

#### **CLASSIC TYPE**

- ❖ Oxyphylic transformation of epithelial cells (Askanazy cells)
- ❖ Scanty or no colloid
- ❖ Moderate numbers of lymphocytes and plasma cells.

#### **FLORID TYPE :-**

- ❖ Mixed population of numerous lymphocytes as in reactive lymphadenitis
- ❖ No colloid
- ❖ Scanty or normal epithelium

Differential diagnosis ; lymphoma

## **FOLLICULAR NEOPLASM:-**

### **Criteria for diagnosis**

- ❖ Cellular often bloody smear
- ❖ Epithelial clusters of equal size scattered throughout the smear
- ❖ Syncytial cell aggregates with nuclear crowding
- ❖ Microfollicles, rosettes
- ❖ Scanty/ absent colloid

Findings are similar in follicular adenoma and carcinoma. Both are cellular composed of syncytial clusters of cells. There is a tendency for uniform nuclear arrangement in malignant nodule. Anisokaryosis is common in benign lesion.

## **PAPILLARY CARCINOMA**

- Syncytial aggregates with nuclear crowding
- Enlarged pale nuclei ovoid, powdery chromatin
- Multiple distinct nucleoli
- Intra nuclear cytoplasmic inclusions, nuclear grooves
- Dense cytoplasm
- Psammoma bodies

## **MEDULLARY CARCINOMA:-**

- Cellular smears with dispersed cells
- Variable cell pattern plasmacytoid, small spindle cell
- Uniform stippled chromatin
- Amyloid background (pink)
- Calcitonin positive staining

#### **ANAPLASTIC CARCINOMA:-**

- Bizarre, large, malignant cells epithelial /spindle Sarcomatoid type
- Prominent nuclear pleomorphism
- Mitotic figures
- Giant cell and spindle cell variants

#### **AFTER FNAC, CASES CAN BE CLASSIFIED INTO :-**

- Benign 65%
- Suspicious 20%
- Malignant 5%
- Non diagnostic 10%

Incidence of false positive rate is approximately 1%

False negative report is approximately 3%

**BENIGN:-**

- Nodular goiter
- Colloid goitre
- Lymphocytic thyroiditis
- Simple cyst
- Colloid nodule

**SUSPICIOUS:-**

- Hurthle cell lesion
- Follicular cell lesion

**MALIGNANT:-**

Papillary, medullary, Anaplastic, lymphoma

**NON DIAGNOSTIC: -**

Suggested repeat FNAC

**IMMUNE HISTOCHEMICAL MARKERS:-**

Several molecular markers are used to clarify suspicious FNAC result.

HMBE-1 is a mono clonal antibody that stains papillary carcinoma but does not stain benign follicular tumors. Galectin-3 which act as cell death suppressor is used to distinguish benign and malignant thyroid follicular tumors. But their sensitivity and specificity are low.

## **HISTOPATHOLOGY**

The specimens are given unique number and submitted for macroscopic assessment. They are left in formalin for atleast 1 day. A written description made. Representative samples are taken. Colored inks are used to identify surfaces.

Samples are placed in cassettes and embedded in paraffin wax to make a block. Sections with 5 $\mu$ m thickness are cut from the block using microtome. Sections are placed on glass slides and stained with haematoxylin and eosin (H and E). The slides are examined with a microscope by histopathologist and report given.

Microscopically the normal thyroid gland is made of round or oval follicles with an average diameter of 200 $\mu$ m. They are lined by single layer of follicular cells whose shape ranges from flattened to low columnar depending on their degree of activity.

The cytoplasm has a acidophilic staining quality: the greater the activity of the cell the greater the amount. The proliferative activity of follicular cells is related to age being highest in the prenatal group and lowest in adults.

The main ultra structural features of follicular cells are abundant granular endoplasmic reticulum, well developed golgi apparatus, Lysosomes and numerous microvilli in the luminal border. The intra luminal colloid is pale staining with scalloped borders in follicles with active secretory function and densely eosinophilic in inactive ones.

Immunohistochemically, reactivity for thyroglobulin is found both in the colloid and cytoplasm of the follicular cells.

Thyroid transcription factor I (TTF-1) is another important tumor marker for follicular cells.

The other major epithelial component of the thyroid gland is represented by neuroendocrine cells known as C'cells or para follicular cells.

The name parafollicular cells is a misnomer, because immunohistochemical and ultrastructural studies have shown that they occupy exclusively intrafollicular position.

Since they arise from neural crest via ultimobranchial body they are restricted to middle and upper thirds of the lateral lobes along their central axes.

The number of c cells varies according to age: they are numerous in infancy and old age then in adults. Most adult glands contain no more than 10 c cells in low power microscopic field. Ultrastructurally, c cells contain numerous dense core granules of neurosecretory type solid cell nests (rests) measuring 0.1mm on average can be detected in almost 90% neonatal thyroid gland they represent remnants of ultimobranchial body.

**MORPHOLOGIC VARIATIONS HAVING NO CLINICAL SIGNIFICANCE INCLUDE:**

1. Adipose metaplasia of Interfollicular stroma
2. Intrathyroidal islands of mature cartilage, presumably of bronchial pouch derivation.
3. Intrathyroidal islands of ectopic thymus
4. Intrathyroidal parathyroid.
5. Intrathyroidal bundles of skeletal muscle
6. Intrathyroidal salivary gland tissue
7. Accumulation of melanin –like pigment in the cytoplasm of follicular cells in old age that may become massive after administration of minocycline. It is called as melanosis thyroidei or black thyroid.



## **HETEROTOPIC THYROID TISSUE**

Heterotopic thyroid tissue can be found not only as a component of thyroglossal duct cyst but anywhere along the course of the thyroglossal duct. The most frequent location is base of tongue

The heterotopic thyroid does not differ microscopically from that seen in the main gland. Sometimes a capsule is formed around it in other instances, the follicles grow between the skeletal muscle of the tongue, a feature that may simulate invasion by tumor.

Other sites of heterotopic thyroid tissue are the anterior tongue, submandibular region, larynx, trachea, superior mediastinum and heart.

The common denominator in all these sites is their location in or close to midline. That area is called as Wolff's area and isosceles triangle by anatomists. The edge of the mandible forms the base and concavity of the aortic arch forms its apex.

Other rare sites include porta hepatis, adrenal gland and ovary.

Heterotopic thyroid tissue in any of these locations can be affected by the same disease that affects main gland (inflammation, hyperplasia, tumor)

## **DYS HORMONOGENETIC GOITER :-**

There are several types of goiter resulting from enzyme defects in hormone synthesis.

Grossly the gland is enlarged and multinodular.

Microscopically hyper cellular nodules exhibiting a variety of architectural appearances with predominance of solid and microfollicular patterns. Fibrosis may be seen.

A diagnostically important feature is the nuclear atypia (in the form of bizarre hyperchromatic nuclei) is present mainly in tissue between the hyperplastic nodules rather than in the nodules themselves.

As a result of continuous thyrotropin stimulation mitotic figures are seen.

## **GRAVES' DISEASE (DIFFUSE TOXIC GOITER)**

Usually presents in young adult female. Grossly the gland shows a mild to moderate symmetric diffuse enlargement. It is succulent and reddish and has the consistency of pancreatic tissue. The cut surface is uniformly gray or red depending on the degree of vascularity.

Microscopically the follicles are hyperplastic with prominent papillary infolding that may cause confusion with papillary carcinoma.

The colloid is pale and finely vacuolated with prominent scalloping where it abuts the epithelium.

The stroma contains lymphoid tissue aggregates with germinal centre formation.

### **NODULAR HYPERPLASIA – (MULTINODULAR GOITRE, SOLITARY NODULAR GOITRE, ADENOMATOUS HYPERPLASIA)**

Nodular hyperplasia is the most common thyroid disease.

Grossly, the thyroid is enlarged, its shape distorted the thyroid capsule may be stretched but is intact

On cross section, multiple nodules are seen, some surrounded by a partial or complete capsule. Secondary changes in the form of hemorrhage calcification and cystic degeneration are common

Microscopically there is a wide range of appearances some nodules may have huge follicles lined by flattened epithelium, some may be extremely cellular and hyperplastic and some may be composed of hurthle cells.

Huge dilated follicles may have a group of small active follicles at one pole called as Sanderson's polsters

There may be papillary projections protruding towards the centre of a cystically dilated follicle. This particular feature may lead to confusion with papillary carcinoma.

When follicles rupture, the exposed colloid induces granulomatous reaction with the appearance of histiocytes and foreign body type of giant cells.

Areas of fresh and old hemorrhage, coarse fibrous trabeculation and foci of calcification are common.

Variable number of chronic inflammatory cells are present in the stroma; the larger their number the higher the chances of post operative hypothyroidism.

The presence of atypical nuclei in case of nodular hyperplasia should raise the possibility of previous exposure to radioactive substances.

The differential diagnosis between a dominant nodule from a case of nodular hyperplasia and a true adenoma is based on a set of arbitrary criteria.

The adenoma is usually single, is totally surrounded by a capsule, is dissimilar from the remaining parenchyma, compresses adjacent tissue and is composed mainly of follicles that are smaller than those of the normal gland.

The lesion of nodular hyperplasia is almost always one of the many nodules, its capsule is incomplete, the follicular size is variable, and there is no compression of adjacent parenchyma.

### **Hashimoto's thyroiditis**

It is predominantly a disease of women over 40yrs of age.

Grossly, the typical case shows diffuse enlargement of the gland. However in some cases one lobe is more enlarged than the other and in others the disease has a distinctly multinodular quality. The consistency is firm but not stony hard as in Riedel's thyroiditis .

The cut surface is friable, vaguely nodular, yellowish gray and resembles hyperplastic lymphnode. Necrosis and calcification are absent. Colloid is not clearly discernible

### **Microscopically, the following feature are seen.**

1. Lymphocytic infiltration of the stroma

2. Oxyphilic change of the follicular epithelium.
3. Lymphoid tissue exhibits large follicles with prominent germinal centres.
4. Plasma cells, histiocytes and giant cells can be present
5. Variants fibrous and juvenile type

The thyroid follicles are small and atrophic. Most of them are lined by variable sized hurthle cells.

Immune histo chemically, the follicular cells of autoimmune thyroiditis resemble papillary carcinoma by showing greater reactivity for keratin, s-100 protein HLA-DR. In typical case of Hashimoto's the connective tissue is scanty. But in fibrous variant –fibrosis is more extensive.

In contrast to riedel's this is of dense hyaline type and does not extend beyond the thyroid capsule.

Complications of hashimoto's include malignant Lymphoma leukemia, papillary carcinoma and Hurthle cell neoplasm. Because all these there conditions evolve gradually from a setting of hyperplasia of the respective cell component, their early identification may be extremely difficult.

## **RIEDEL'S THYROIDITIS**

- Grossly the process is asymmetric and involves only localized areas of the gland.
- The affected portion is stony hard and cuts with great resistance.
- Dense fibrous tracts extend from the thyroid capsule into adjacent muscle resulting in obliteration of tissue planes during surgery.
- Microscopically the following features are seen
  - Extensive fibrous tissue completely replacing the involved area of gland.
  - Skeletal muscle cells in immediate area are directly infiltrated by fibrous tissue.

## **Follicular Adenoma**

It is a benign encapsulated tumor that shows evidence of follicular cell differentiation.

Adenomas are almost solitary except in genetically determined syndromes like Cowden syndrome.

Grossly adenomas are characteristically surrounded by thin capsule.

Variants -	Normo follicular	-	Simple
	Macro follicular	-	Colloid
	Micro follicular	-	Fetal
	Trabacular	-	Embryonal

Secondary changes like hemorrhage, fibrosis, calcification, bone formation and cystic degeneration are common.

Differential diagnosis includes Hyperplastic nodules and encapsulated papillary carcinoma.

### **HURTHLE CELL TUMORS :-**

These tumors are composed exclusively of follicular cells exhibiting onocytic features.

Mitochondrial accumulation in cytoplasm gives the granular appearance in oncocytes. Grossly, they are solid, tan and encapsulated.

Microscopically the pattern may be follicular, trabacular, or papillary. Follicular pattern is the most common variety. Tumors with capsular and vascular invasion are designated as carcinomas.

The pattern may be follicular, trabacular

Tumor with clear cut capsular and vascular involvement are designated as carcinomas.



## **PAPILLARY CARCINOMA :-**

On gross examination, papillary thyroid carcinomas are generally hard and whitish and remain flat on sectioning with blade in contrast to normal tissue on benign nodular lesions that tend to bulge.

Calcification, necrosis or cystic change may be seen.

Diagnosis depends on the presence of papillae and nuclear features

1. Ground Glass nuclei with inconspicuous nucleolus pushed against nuclear membrane
2. Nuclear pseudo inclusions
3. Nuclear groove
4. Nuclear microfilaments
5. Psammoma bodies seen in approximately half of the cases

Psammoma bodies are microscopic calcified deposits representing clumps of sloughed cells.



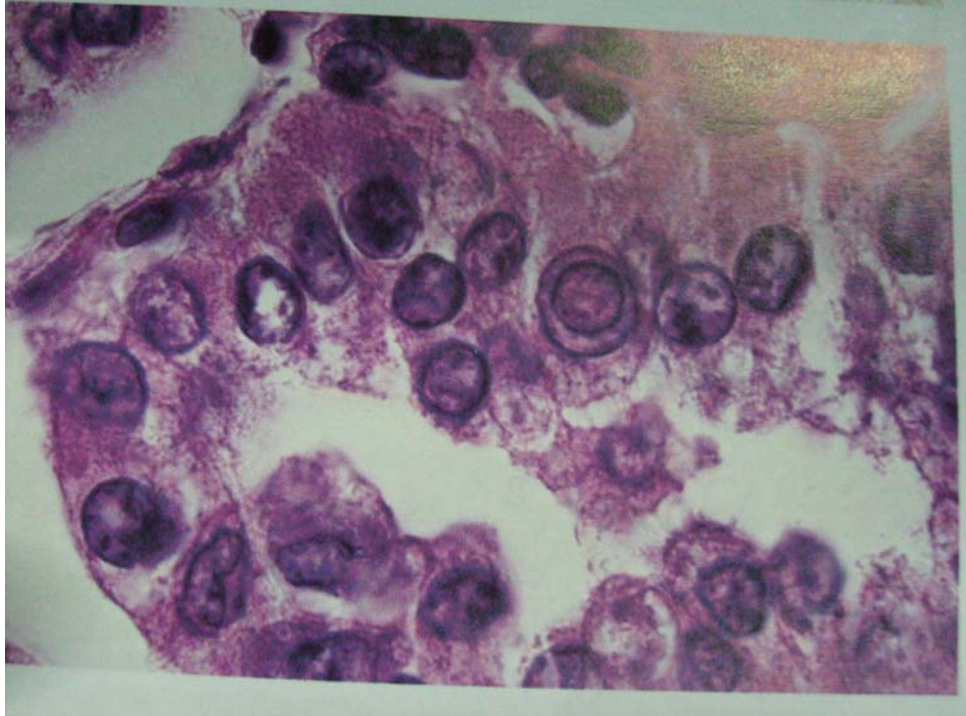

**Papillary Carcinoma**



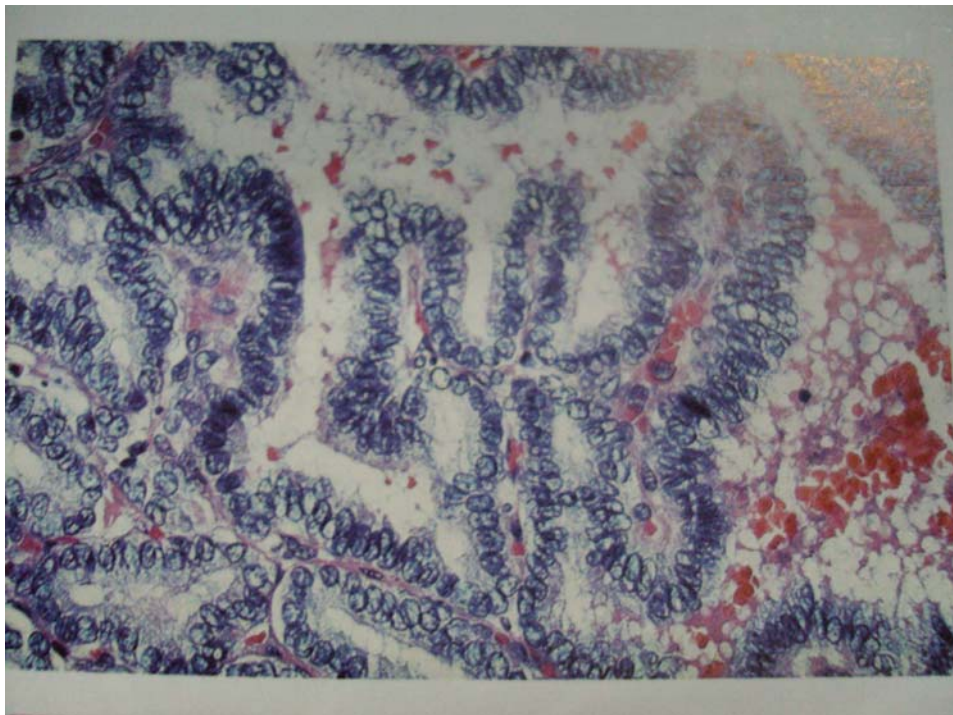

**Papillary Carcinoma - Nuclear Pseudo inclusions**

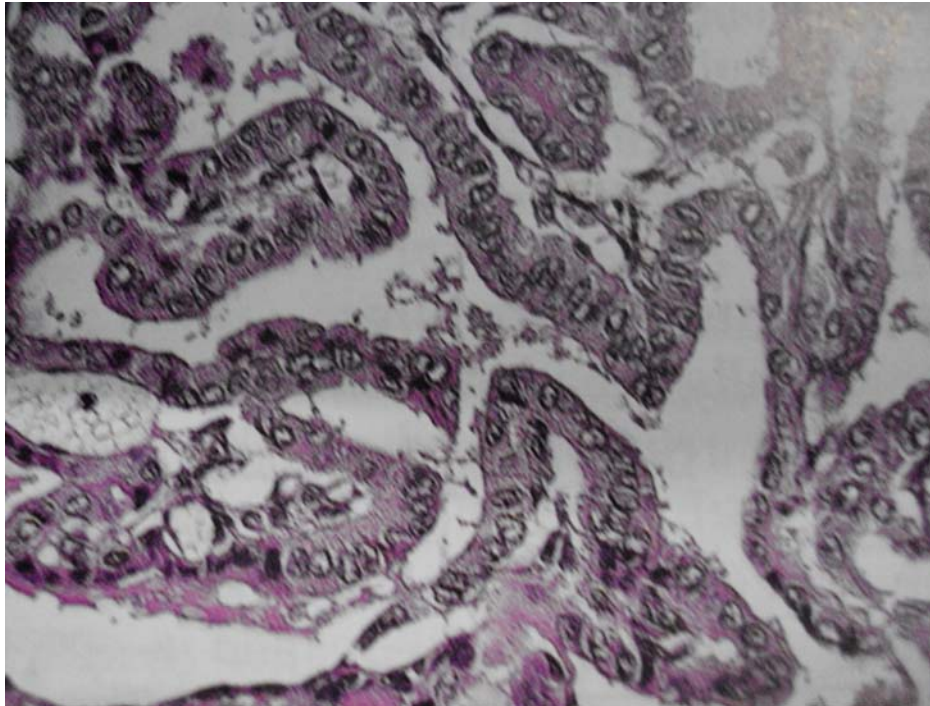

**Papillary Carcinoma - Classic Type**

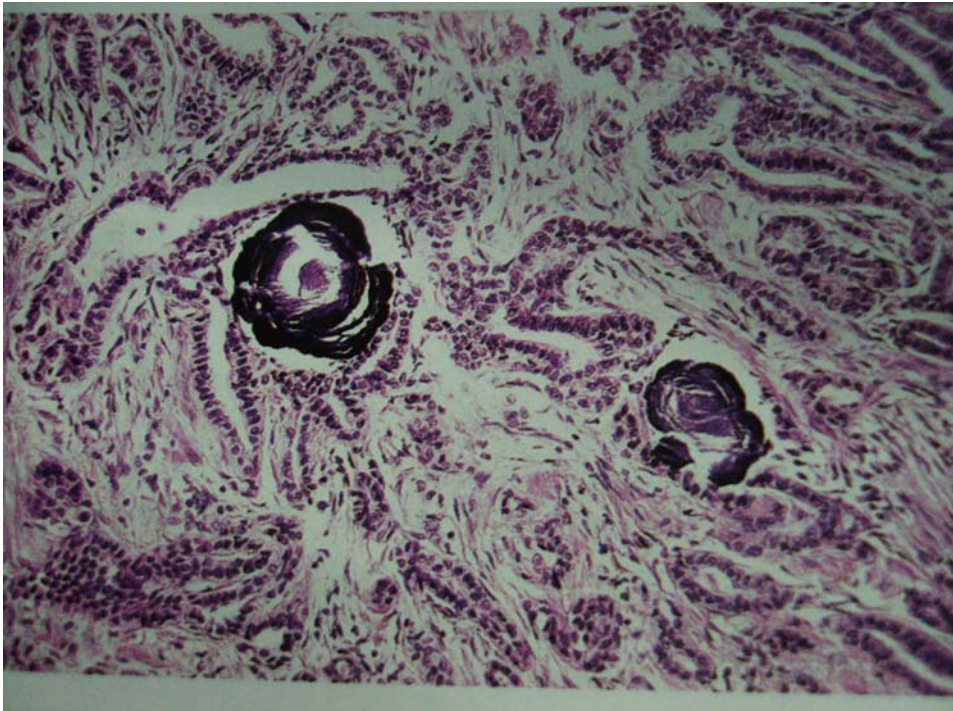

**Psammoma body - Papillary Carcinoma**





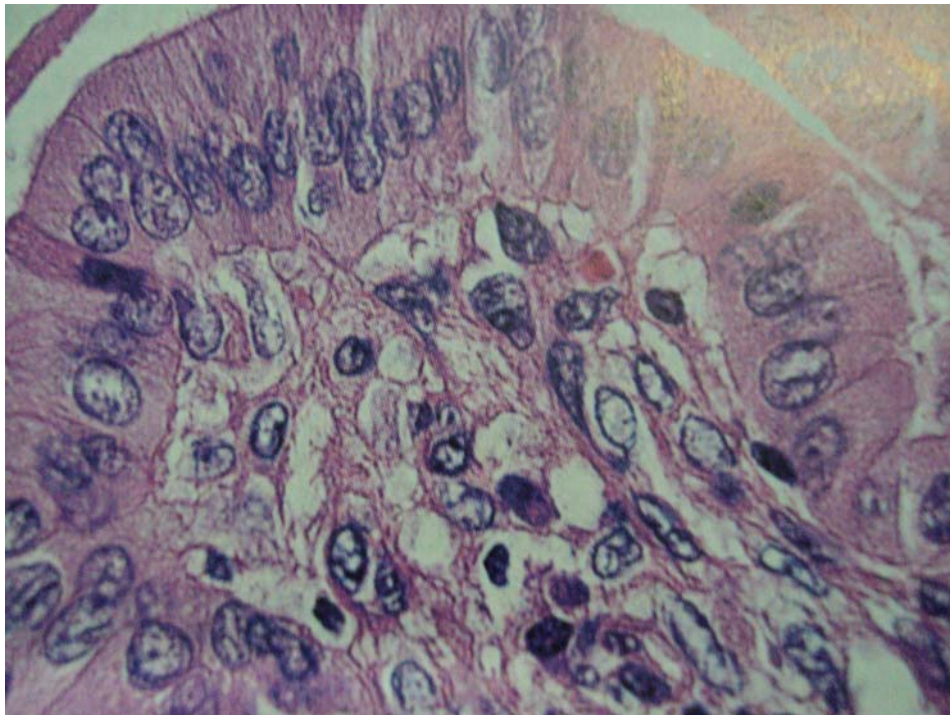

**Tall Cell Variant - Papillary Carcinoma**



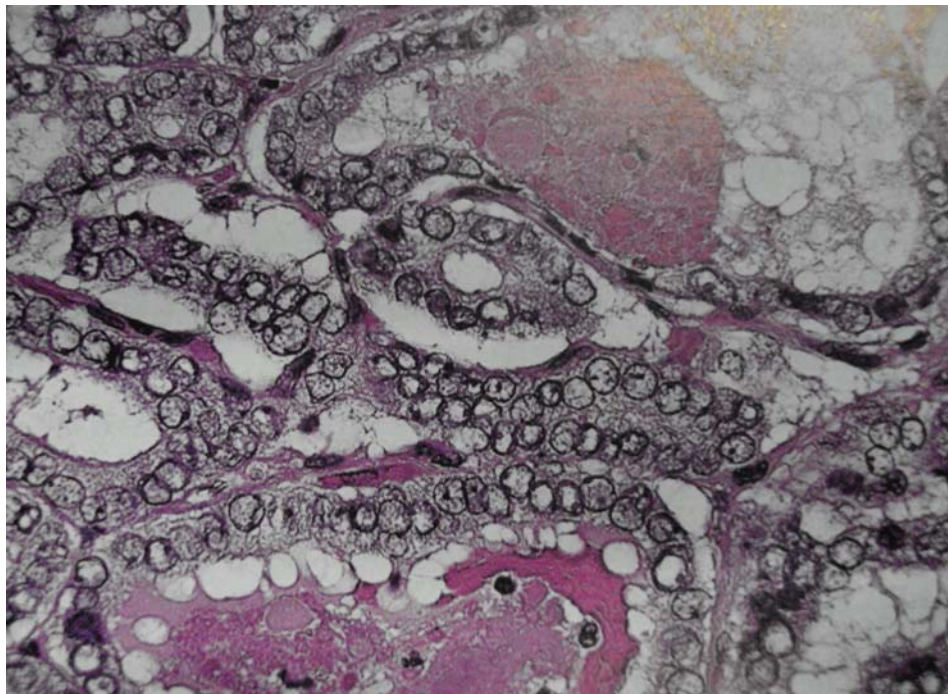

**Follicular variant - Papillary Carcinoma**

## **VARIANTS :-**

1. Papillary micro carcinoma
2. Encapsulated variant
3. Follicular variant
4. Encapsulated follicular variant
5. Diffuse sclerosing
6. Oxyphilic variant
7. Tall cell variant
8. Columnar cell variant
9. Clear cell
10. Insular
11. Trabacular

Tall cell, Insular, Columnar, diffuse sclerosing, clear cell, trabacular - variants account for approximately 1% of all papillary tumors are generally associated with worse prognosis.

Occult or micro carcinomas are defined as tumors of 1cm or less in size with no evidence of local invasiveness through the thyroid capsule or angioinvasion and are not associated with lymph node metastases. They are usually incidental findings at operative or histologic examination.

### **Follicular variant of papillary carcinoma**

This is a papillary carcinoma composed entirely of follicles. The diagnosis is based on nuclear features of papillary carcinoma. The follicular variant can be viewed as the balanced result of two biologic properties of the tumor cell; differentiation in the form of secretory activity and proliferation when one of these predominates over the other two further variants emerge.

When proliferation predominates solid variant occurs. Whose behavior is similar to papillary carcinoma.

When secretory activity predominates macro follicular variant is formed. This type resembles hyperplastic nodule.

### **Follicular Carcinoma**

- 1) Minimally invasive follicular carcinoma:- Grossly encapsulated with solid and fleshy cut surface. Blood vessel and capsular invasion.
- 2) Widely invasive follicular carcinoma:- lacks capsule, wide spread infiltration of blood vessels and adjacent thyroid tissue.

Microscopically the vessels should be of venous caliber, located in or immediately outside the capsule rather than within the tumor. These vessels lack elastic muscular layer.

Endothelial markers CD 31, factor VIII related antigen and ulex europaeus is useful.

Interruption of the capsule must be full thickness for the process to qualify as capsular invasion.

When less than 4 blood vessels are involved it is limited vascular invasion type and if more than or equal to 4 vessels involved it is extensive vascular invasion type.





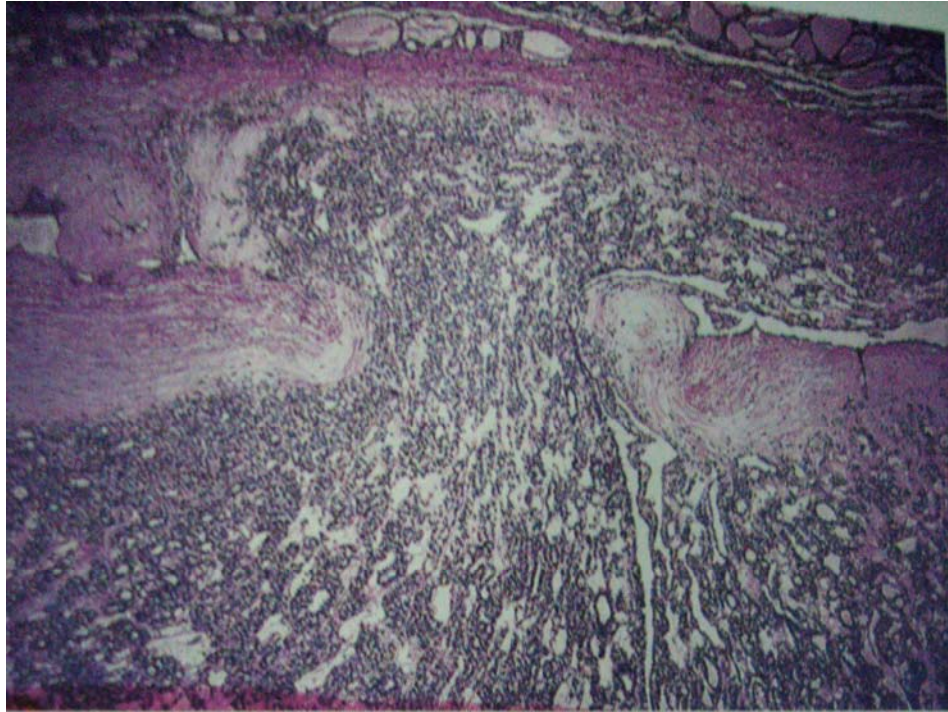

**Capsular invasion - Follicular Carcinoma**



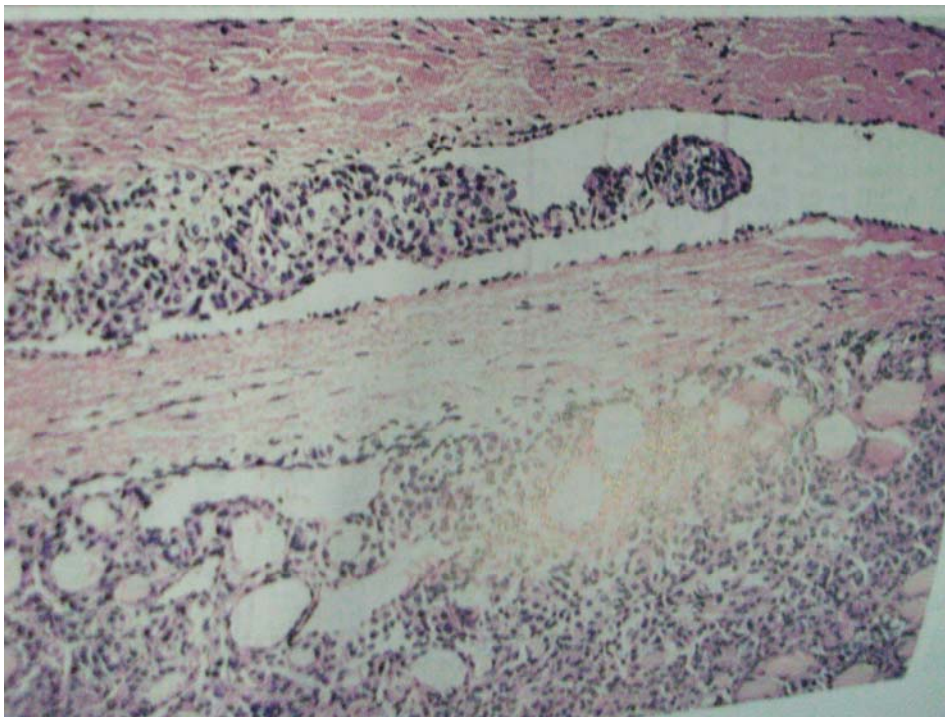

**Vascular invasion - Follicular Carcinoma**



## **MEDULLARY CARCINOMA :-**

They may be sporadic or familial. They are typically unilateral in sporadic cases and bilateral in familial forms. Familial form is invariably accompanied by 'c' cell hyperplasia.

In the residual gland 'C' cell hyperplasia is located in the central part of lateral lobes. The arbitrary figure of more than 6 cells per thyroid follicle has been suggested as an indicator of 'C' cell hyperplasia. ON GROSS EXAMINATION they are firm and whitish in appearance.

Microscopically the following features are seen in histopathological Examination

1. Round or polygonal or spindle shaped tumour cells
2. Nuclei tend to be eccentric with coarsely clumped chromatin
3. Amyloid deposits in 80% of cases

## **VARIANTS :**

- Follicular variant
- Papillary variant
- Smallcell variant
- Giant cell variant
- Oncocytic variant

In immuno histo chemistry the calcitonin is the important tumor marker in diagnostic point of view. These tumors also stain positively for CEA and Calcitonin gene related peptide.

## **ANAPLASTIC CARCINOMA**

Usually present in elderly patients as a rapidly growing mass. Grossly the tumor is solid with areas of hemorrhage and necrosis.

Microscopically the term undifferentiated or anaplastic carcinoma is used in thyroid gland in connection with two major categories that sometimes coexist. .

The first is undifferentiated in the sense that it does not make follicles, papillae but still retains an unmistakable epithelial appearance on morphologic and immuno histochemical grounds. This pattern is referred to as squamoid type with clear cut foci of keratinization.

The second category is composed of two patterns which are often seen together and grouped as sarcomatoid type: spindle cell and giant cell

There are two variants

Spindle cell and giant cell patterns

Cellular pleomorphism

High mitotic activity, necrosis

Invasion into gland and adjacent structures



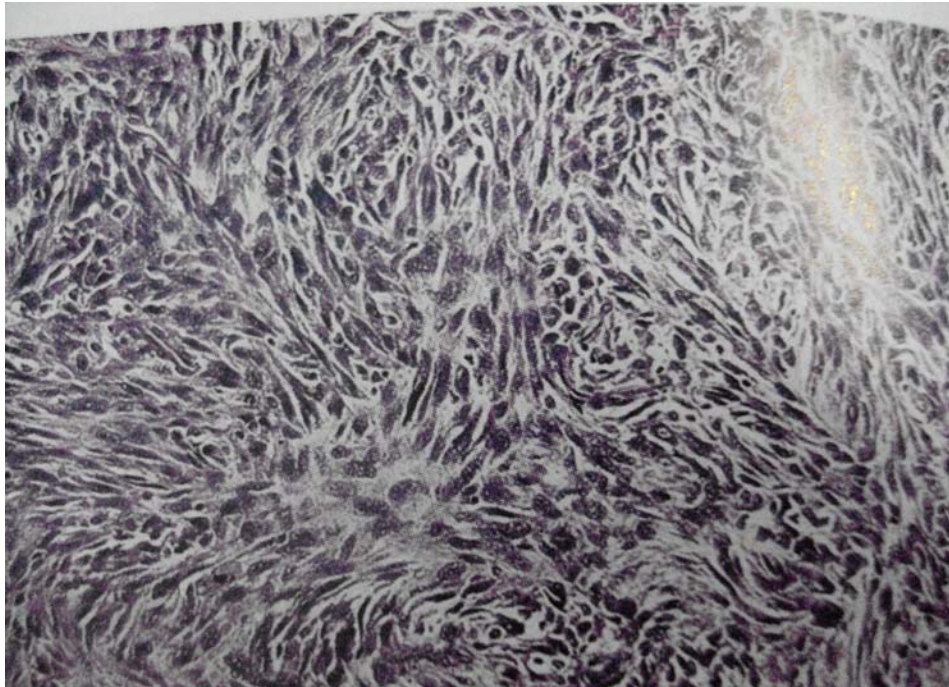

**Anaplastic Carcinoma - Spindle Cell Type**



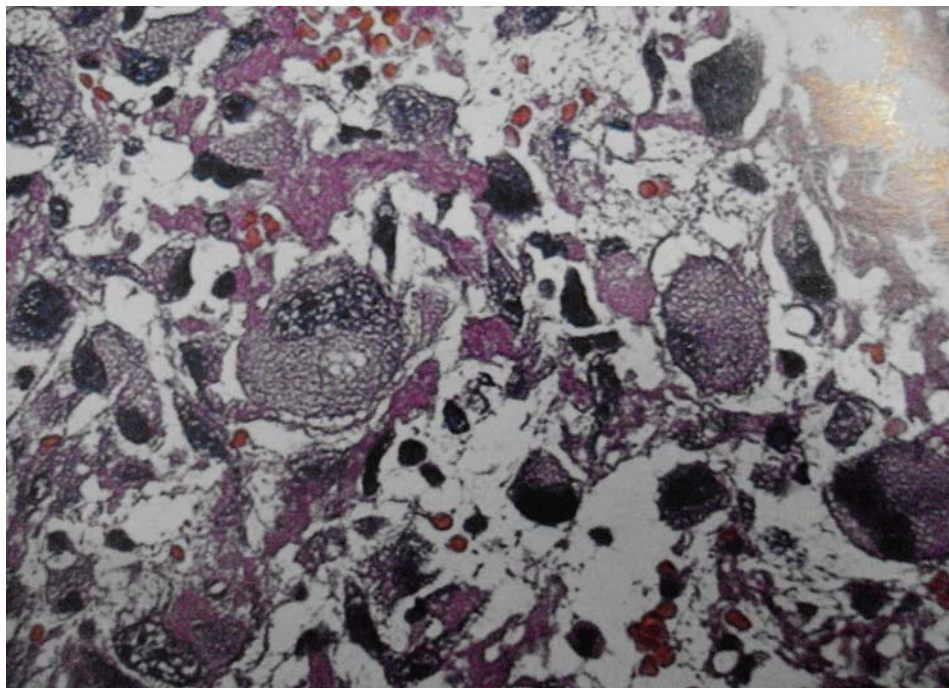

**Anaplastic Carcinoma - Giant Cell Type**

# ***MATERIALS AND METHODS***

## **MATERIALS AND METHODS**

This study include the patients who were operated for solitary and multinodular thyroid disease, suspicious malignant disease and malignant disease.

All cases were studied in detail with detailed clinical examination and investigations. Cases with hard thyroid swelling, male sex, fixity to surrounding structures, nerve involvement and cold nodules are studied in detail to rule out malignancy. Cases with cystic swellings are not aspirated they were subjected to surgery to rule out papillary carcinoma.

Study period :-

In our study the study period is between July 2008 to September 2009.

Study site:

General surgery department, Kilpauk, Medical College, Pathology department Kilpauk Medical College,

Study design:-

Prospective study.

**Equipments for FNAC:-**

FNA gun or 10cc syringe

22 to 24 gauge needle

Syringe holder

Glass slides

Alcohol

Fixative

Gauze pad

Adhesive bandage

**PROCEDURE:-**

Initial examination should be with patient in upright position but FNAC done in supine position. Place a pillow under the neck. Ask the patient to keep still and to refrain from swallowing. Perform 2 to 4 aspiration in same session.

Depending on the size of the thyroid swelling use different angles and change in point of entry. Cells are placed and prelabelled in dry glass slides. Some are immediately placed in 70% alcohol while others are air dried.

The stain used is papanicolaou or wrights stain. Skilled pathologist can accurately diagnose thyroid lesions.

### **GROUP I BENIGN**

All patients whose clinical examination showed features of solitary or multinodal thyroid disease with preoperative FANC as nodule, colloid, adenomatous goitre.

### **GROUP II SUSPICIOUS MALIGNANCY**

Solitary nodular or multinodular goiter with pre operative FNAC showing follicular neoplasm.

### **GROUP III**

- Hard swelling
- Pre operative FNAC showing malignancy
- H/o recent voice change
- H/o difficulty in breathing or swallowing
- Fixity to surrounding structures.
- Lymph node enlargement (secondary from thyroid nodule)

ALL 100 PATIENTS UNDERWENT SURGERY. **FINAL**

**HISTOPATHOLOGY REPORT OBTAINED FOR ALL PATIENTS.**

# ***RESULTS AND ANALYSIS***



## **RESULTS**

In our study out of 100 patients 11 were male and 89 were female patients Solitary thyroid Nodule observed in 36 cases (Male 7 - Female 29) Multinodular goiter observed in 64 cases (Male -4 Female 60).

### **SEX INCIDENCE**

Male -11 cases.

Female -89 cases.

### **AGE INCIDENCE**

Nodular thyroid disease occurred in age group of 10 to 70yrs.

Youngest patient 16 yrs.

Oldest patient 67 yrs.

Maximum incidence of 13 cases of solitary Nodular goiter recorded in 21to 30 yrs age group.

Maximum incidence of 21 cases Multi Nodular goiter recorded in 30 to 40 yrs age group.

### **INCIDENCE OF BENIGN AND MALIGNANT LESIONS**

In our study as per HPE report

Among 89 female case

- 12 cases are papillary carcinoma
- 2 cases are medullary carcinoma
- 75 cases are benign disorders

- Among 11 Male cases
- 3 Case were papillary carcinoma, 8 cases are benign disorders

#### Percentage of Benign Lesions

Female : 84.3%

In male : 72.7%

#### Percentage of malignant lesions :-

Female : 15.7%

Male : 27.2%

#### **AMONG SOLITARY NODULAR GOITER: - AS PER FNAC**

Nodular colloid goiter -23 cases

Follicular Neoplasm -7 cases

Hurthle cell neoplasm -1 case

Papillary neoplasm – 5 cases

#### **AMONG MULTINODULAR GOITER AS PER FNAC**

Nodular Colloid goiter - 59 cases

Follicular Neoplasm – 4 cases

Hurthle cell neoplasm – 1 case

## SEX REPORT



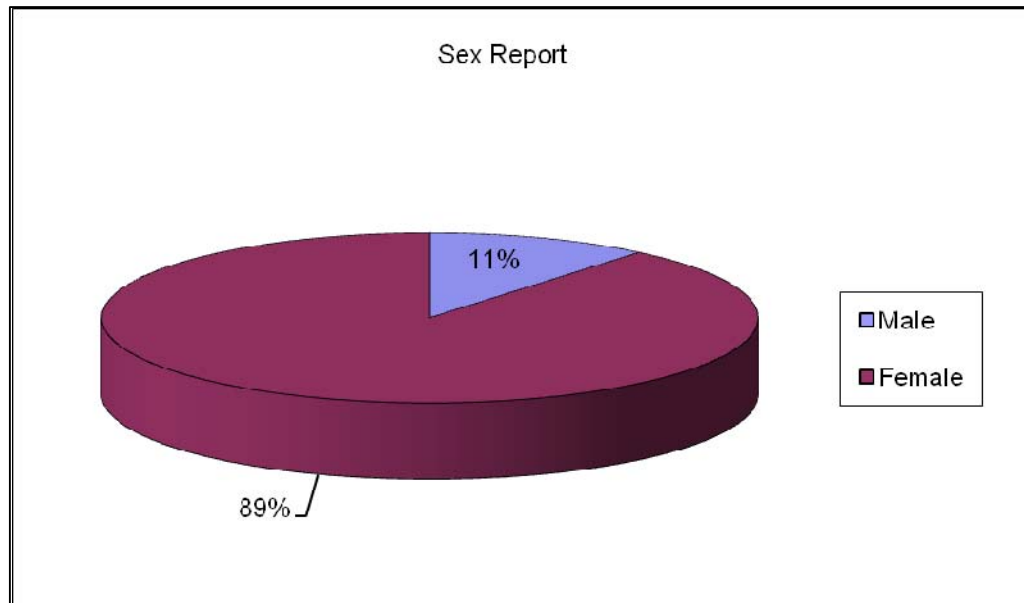

## AGE INCIDENCE



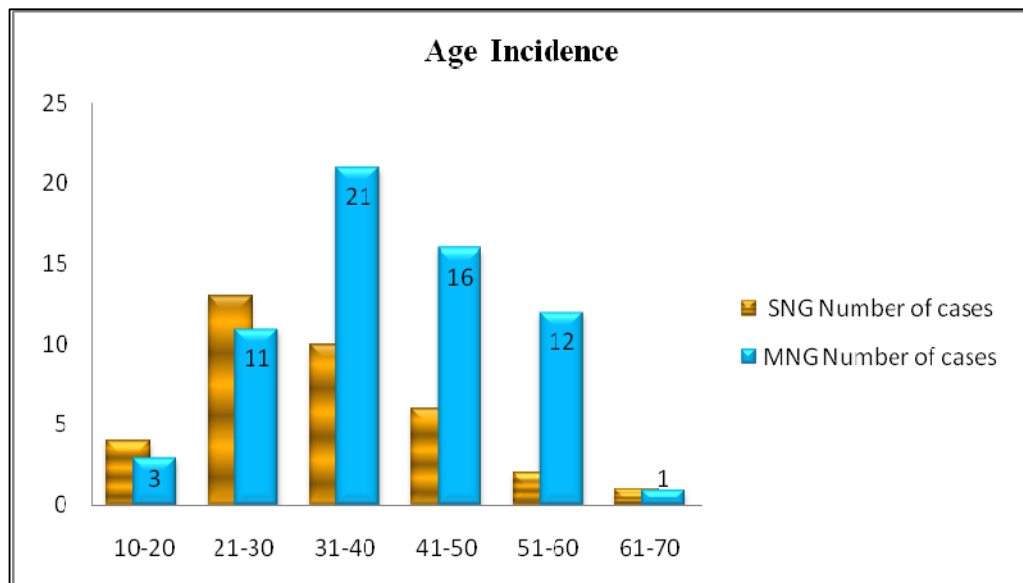

**AMONG SOLITARY NODULAR GROITRE AS PER FNAC**



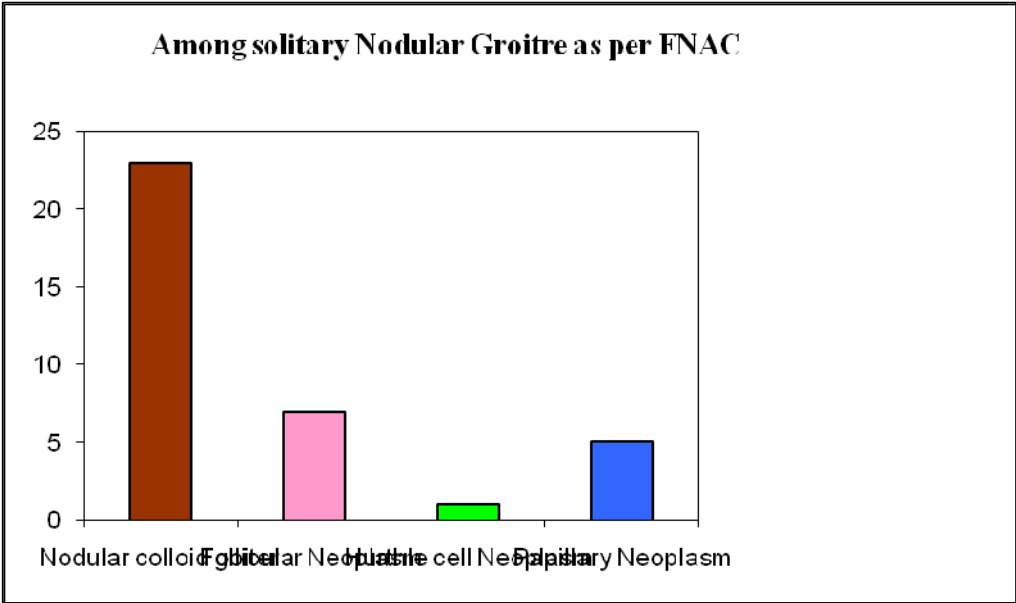

**AMONG MULTINODULAR GOITRE AS PER FNAC**



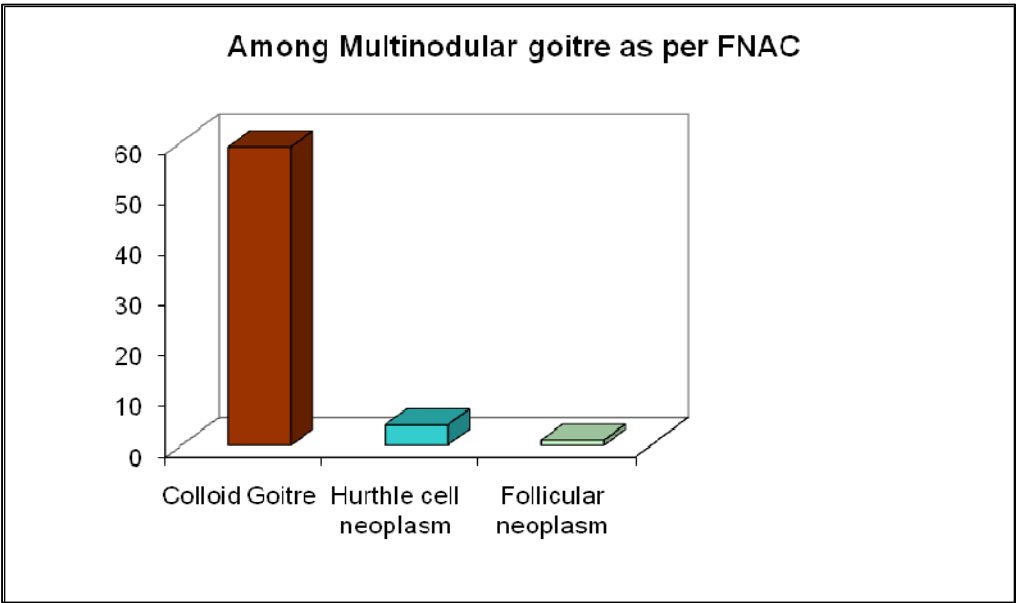

## PERCENTAGE OF BENIGN AND MALIGNANT LESION



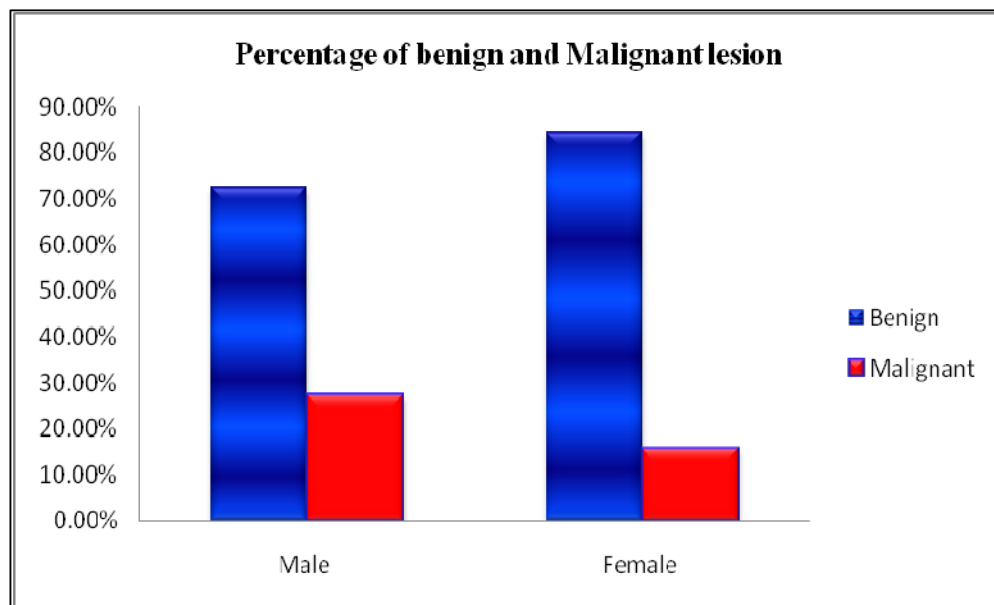

## **GROUP I**

### **Solitary Nodular Goiter**

Male - 5

Female - 18

Right Lobe -15

Left Lobe – 8

Number of pre operative FNAC =23

Correlated with HPE = 20

Percentage of correlation = 87%

Discordance in biopsy =3

Percentage of Discordance = 13%

### **Multi Nodular Goitre**

Male = 4 cases

Female = 55 cases

Pre operative FNAC 59 cases

Correlated with Biopsy :39 cases

Percentage of correlation : 66%

Discordance in Biopsy = 20

Percentage of discordance = 34%

## **Group II**

Male -2

Female -11

Among 13 cases

Preoperative FNAC

Correlated with Biopsy -8

Percentage of correlation 61.5%

Discordance in Biopsy:5

Percentage of discordance: 38.5%

## **Group III**

Solitary Nodular Goitre

Female -5

Male – Nil

Correlated with Biospy =5 cases

Percentage of correlation – 100%

Percentage of discordance – 0%

## CORRELATION OF FNAC & BIOPSY



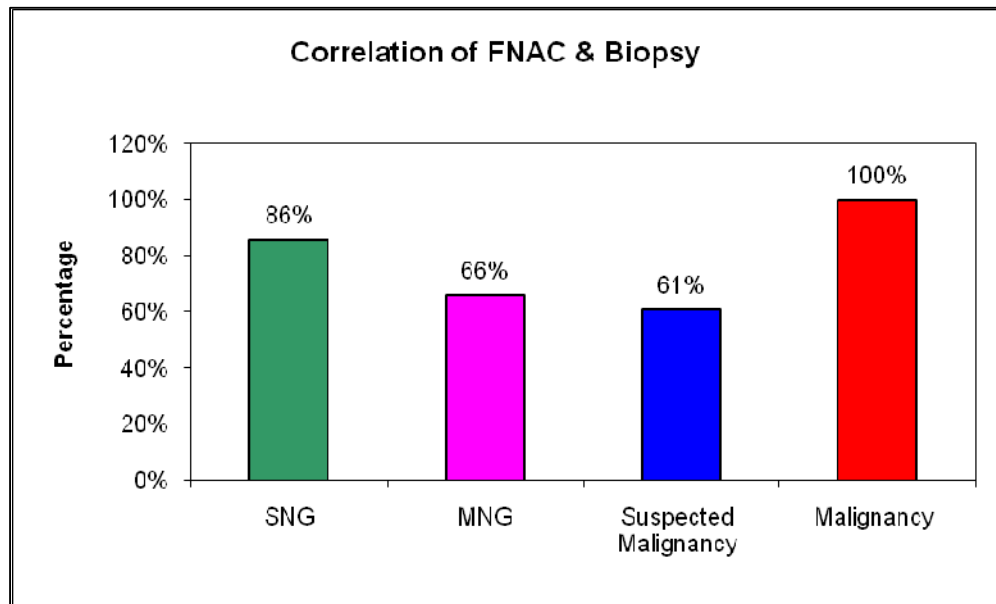

## DISCORDANCE OF FNAC & BIOSPY





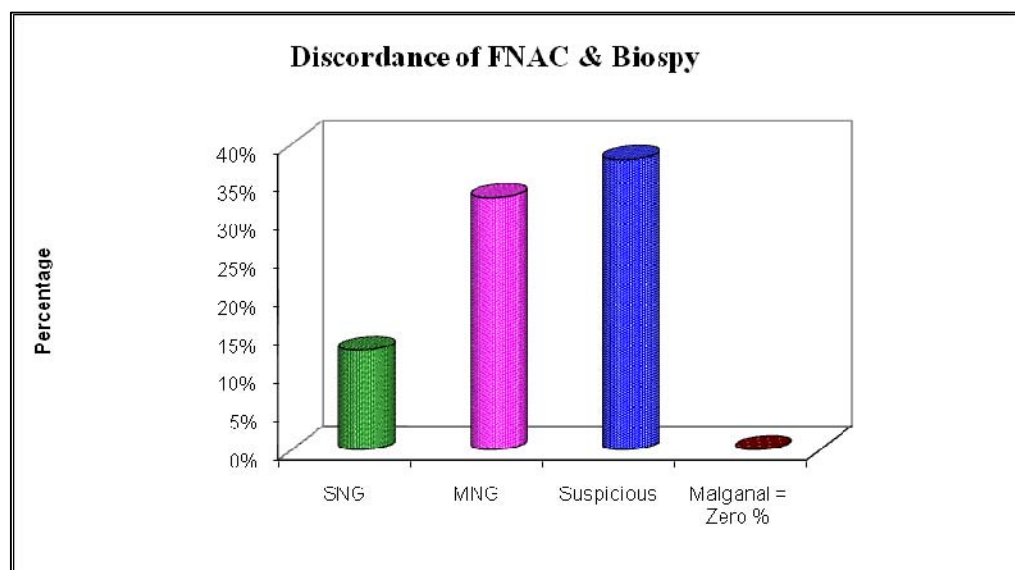

# ***DISCUSSION***

## **DISCUSSION**

FNAC is easy to perform and safe with minimum complication rate. Care must be taken to obtain an adequate specimen- most authors recommend between 3 to 6 aspirations. Satisfactory specimen contains atleast 6 groups of 10 to 15 well preserved cells. They are categorized by their appearance to benign, indeterminate or suspicious and malignant.

The diagnosis of papillary thyroid carcinoma by FNAC on the basis of characteristic nuclear changes is reliable and accurate with sensitivity and specificity both approaching 100%.

In our study among 100 cases 5 cases are reported as papillary carcinoma in FNAC. But after HPE report 15 cases are diagnosed as papillary carcinoma. Among 15 cases, 5 cases are follicular variant type, and 2 cases are Tall cell variant type. About 10 case of papillary carcinoma are misdiagnosed in FNAC.

In case of follicular neoplasm the sensitivity of FNAC is about 90% and specificity less than 50% this limits the usefulness of FNAC. Tpo immuno chemistry with monoclonal antibody (MO Ab 47) improves the

accuracy of FNAC for follicular lesions. It increases sensitivity to 100% specificity to 70%

B.Mundasad, P.C. pyper 2006 (15) conducted a study on Accuracy of FNAC in diagnosis of thyroid swellings. In their study among 144 patients - FNAC revealed 94% benign, 6% malignant 4% suspicions. 13% inadequate, 4% indeterminate. But histopathology showed 82% benign, 18% malignancy. In their study the inadequate sample rate was 13%. The most important factors include experience of the aspirator and criteria used to define a satisfactory sample. Published dates suggest inadequate sample ranges between 9 to 31% in their study false negative rate is 23% ie FNAC negative for cancer but histology positive for cancer.

As per AACE /AME task farce on thyroid nodules Endocr pract 2006:124 63-102 the average false negative rate is 5% their guidelines to minimize false negative results are. (9)

1. Aspirate multiple nodule sites
2. Aspirate multiple nodule sites in MNG
3. Follow up cytologically benign nodules

4. Submit cyst fluid for examination
5. Review studies with experienced cytopathologist

Oliver H beechars stated that goiters were frequently seen in women however, the incidence of carcinoma in man is greater than in women.

In our study among 100 cases, the incidence of carcinoma in Male ((27.7%) is greater than in female (15.7%). This is in accordance with various published reports.

Fenn,Krishnan 1976 found that there was no great sex predominance in the incidence of malignancy (20).

According to prof R.C suryaprakash – Andhra Pradesh – Adenoma thyroid was the commonest benign lesion and papillary carcinoma was the commonest malignant lesion.

Prof. R.L Gupta Delhi analyses 370 cases of solitary nodule. In his study, about 38.7%. OF HPE report was different from FNAC. His study showed the fact that FNAC is not fullproof and surgery with HPE report remain the only method of confirmation.

As Per Hossein gharib and papini (8) nodule size is not predictive of malignancy. They have reported the following features are associated with increased risk of malignancy in thyroid nodule

H/o of childhood head and neck radiation

Family H/o of PTC, MTC, or MEN 2 (multiple endocrine neoplasia)

Age 20 or >70 yrs

Male sex

Abnormal cervical adenopathy

Fixed nodule

Vocal cord paralysis.

They concluded that risk of cancer is not significantly higher for solitary nodular than for glands with multiple nodules.

But in our study the incidence of carcinoma in solitary nodular goiter (22.2%) is more than multinodular goiter (10.9%)

As per Feld while the prevalence of thyroid nodule is less common in children, the risk of malignancy appears to be much higher 14 to 40% as apposed to 5% in adults

According to koh and cole WH, the incidence of carcinoma in MNG varies from 7% to 17% (14).

In our study the incidence of carcinoma in MNG is 10.9%

Pier paolo gandolfi,(13) antoniofrisina Italy conducted retrospective study among 58 cases who were operated for MNG. In their study, the incidence of carcinoma is 13.7%. They have stated that risk of malignancy should not be under estimated and a dominate nodule in MNG should be valued as it were a single nodule in an otherwise normal gland.

Raghuveer pedamullu katuri medical college conducted retrospective study of 98 cases of MNG who underwent total thyroidectomy at guntur government general hospital (India) from 2001 to 2004 he found the prevalence of MNG in female 88% in males 12% and incidence of female 88%.

He concluded that inspite of negative FNAC the patients can still harbor a malignant focus due to high sampling error with MNG.

Ghasal analyzed 75 patients with solitary nodule accurate correlation of FNAC HPE and report was possible only in 55 cases. (22).

In our study among 36 solitary nodular goiters FNAC and HPE report correlation was possible only in 27 cases.

Gita Jayaram of New Delhi 1984 conducted FNAC study in 308 cases of SNG. She also pointed out difficulty in diagnosing follicular neoplasm and more number of false negative reports (23).

Kelly Lester Layfield reported the evaluation of cold nodule is a problem. It needs HPE for further management. (19)

# ***CONCLUSION***



## CONCLUSION

- ❖ In our study the commonest thyroid disease affecting study population are solitary nodular goiter, multinodular goiter, hashimoto's, papillary carcinoma thyroid.
- ❖ The percentage of correlation in Group I Solitary Nodular Goitre 87% and Multinodular goiter 66%
- ❖ The percentage of discordance in Group I Solitary Nodular Goitre 13% Multinodular goiter 34%
- ❖ The percentage of correlation in Group II 61.5%
- ❖ The percentage of discordance in Group II 38.5%
- ❖ The percentage of correlation in Group III 100%
- ❖ The percentage of discordance in Group III is 0%
- ❖ This study concludes nodular colloid goiter is the commonest benign lesion and papillary carcinoma is the commonest malignant lesion.
- ❖ The incidence of malignancy in Multinodular goiter 10.9%

- ❖ Incidence of carcinoma in solitary nodular goiter 22.2%
- ❖ FNAC is simple, safe, and cost effective but HPE remains final diagnostic tool. Because FNAC cannot differentiate between adenoma and carcinoma in follicular and hurthle cell lesions.
- ❖ For example in our study 10 cases were reported as follicular neoplasm in FNAC. Among them 6 cases were follicular adenoma, 3 cases were papillary carcinoma (follicular variant type ) and one case medullary carcinoma in HPE report.
- ❖ In our study 2 cases were suspected as Hurthle cell neoplasm in FNAC. After surgery one case became hurthle cell adenoma and one case as Hashimoto's thyroiditis.
- ❖ Hence the suspicious results in FNAC prove to be an area of uncertainty often resolved by diagnostic surgical resection.
- ❖ In case of Multinodular goiter even if the preoperative FNAC is negative it does not exclude with certainty the possibility of a carcinoma because the error in sampling the right area is greater. Such

evaluation may lead to non radical operation and the need of a second surgery or radio therapy.

- ❖ For example in our study 8 cases reported as nodular colloid goiter in FNAC turned out to papillary carcinoma in 7 cases and medullary carcinoma in one case after HPE report.

# ***BIBLIOGRAPHY***

## **BIBLIOGRAPHY**

- 1) Bailey and love's short practice of surgery 25<sup>th</sup> edition.
- 2) Schwartz principles of surgery 8<sup>th</sup> edition.
- 3) Robbins pathology -7<sup>th</sup> edition.
- 4) Grant's atlas of anatomy 10<sup>th</sup> edition p 666-667
- 5) Mastery of surgery Josef E. Fischer 5<sup>th</sup> edition.
- 6) Yolando C.D FNAC and diagnosis of thyroid cancer endocrinology and metabolism clinics of north America 1996i 25 69-72
- 7) Yolanda c. oertel MD fine needle aspiration of the thyroid Technique and Terminology endocrinology and clinics of North America 36(2007)737-751 metabolism.
- 8) Hossein Gharib MD enrico papini thyroid nodules clinical importance, assessment and treatment endocrinology and metabolism clinics of north America 36(2007) 707 to 735
- 9) AACE/AME Task farce on thyroid nodules American association of clinical endocrinologists and association Medici endocrinology medical guidelines for clinical practice for the diagnosis and management of thyroid nodules: Endocr pract 2006 12(1) 63-102.
- 10) Mary Jo welker and Diano orlov ohio state university college of medicine and public health, columbus- American family physician journal vol 67 No-3 Feb-1 2003.

- 11) Feld S.AACE clinical practice guidelines for the diagnosis and management of thyroid nodules. Thyroid nodule task force. Endocrinol Pract 1996;78-84.
- 12) Raghiveer pedamallu, S.B pedamallu, K Rama Rao and C pedamallu Incidence of occult cancer in MNG using HPE findings internet journal of surgery 2008 Vol 17 No1
- 13) Pier paolo Gandolfi, Antonio Frisina Acta Biomedica ateno parmease 2004;75:1014-117.
- 14) Kohn KB chang KW carcinoma in Multinodular goiter Br.J.Surg 1992 79(3) 266-7
- 15) B.Mundasd. I mcallister, J. Carson and P.Pyper Accuracy of fine needle aspiration cytology in diagnosis of thyroid swellings. Internet journal of endocrinology 2006-vol 2.No.2
- 16) Caraway Np. Snige N.samaan NA. Diagnostic pitfalls in thyroid needle aspiration a review of 394 cases. Diagn cytopathology 1993;9:345-350.
- 17) Svante R orrell – fine needle aspiration cytology fourth edition
- 18) Psarras et al 1972- the single thyroid nodule british journal of surgery 59:545,19 -27
- 19) Kelly lester J.Layfield John – clarifying the role of FNAC evaluation and frozen section examination intra operative management – thyroid cancer arch surgery 1989 vol 124. p 1201-1205

- 20) Fenn A.S et al. Solitary Nodules of thyroid gland Review of 342 cases  
– Indian Journal of surgery 1980-40 ; p.175-177
- 21) Dr. C. Suryaprakash Rao, Dr.D.V. Ramaskrishna kakinada  
Andhrapradhesh – An analysis of 100 cases of thyroid disease –ASI con  
1990- abstract of short papers.
- 22) Ghosal B. Paul.N.C Majundas PM 1984 (46) FNAC in diagnosis of  
thyroid nodules correlation with HPE report and application in thyroid  
surgery Indian Journal of surgery 1984:16:p76-83
- 23) Gita Jayaraman FNAC study in 308 cases of SN thyroid with HPE  
1984:16:P76-83
- 24) Sidabvy MK. Del rechio DM knoll SM. FNAC of thyroid nodules.  
Correlation between cytology and histology and evaluation of discrepant  
cases cancer 1997:81:253-259.
- 25) Barreen shah William R. Fleming John lynn Thyroid cancer. Recent  
advance in surgery 2004 -27<sup>th</sup> edition – 13-159-173
- 26) Antonio Belfiore – Giacomina LucioLa Rosa – FNAB of thyroid  
Endocrinology and metabolism clinics of North America – 2001-Vol 30-  
No 2 387-388.
- 27) Rosai and Ackerman's 9<sup>th</sup> edition – Juan Rosai

***PROFORMA***



## **PROFORMA**

Name

Age

Sex

IPNO

Presenting Complaints

Swelling

origin

Duration

Progress

Pain

Pressure effects

Toxic symptoms

Menstrual H/O

Obstetric H/O

H/O DM/HT/Tb

Family H/O

H/O Previous surgery

General examination

Pulse rate

B.P

Anemia

Cachexia

L/E

Systemic examination

CVS

RS

CNS

P/A

SKELETAL

ENT

Clinical diagnosis

Investigation

Lab :- Haemogram

Urine – Albumin , sugar

Blood – sugar, urea

T3T4 TSH

X ray chest

X ray Neck

USG Neck

FNAC

Treatment :- Surgery

Follow up :- Depends on HPE report

# ***MASTER CHART***