

# **TYPHOID ILEAL PERFORATION**

**DISSERTATION SUBMITTED FOR**

**MASTER OF SURGERY (BRANCH-I)**

**GENERAL SURGERY DEGREE EXAMINATION**

**APRIL -2012**



**THE TAMILNADU**

**DR.M.G.R.MEDICAL UNIVERSITY**

**CHENNAI**

## **BONAFIDE CERTIFICATE**

This is to certify that the dissertation entitled “**A STUDY OF TYPHOID ILEAL PERFORATION**” submitted by **Dr.Vinaykumar Gurumath** to the Tamil Nadu Dr. M.G.R Medical University, Chennai in partial fulfillment of the requirement for the award of **M.S Degree Branch-1 (General Surgery)** is a bonafied research work were carried out under his supervision and guidance from 2009 to 2011.

**Prof. Dr. M. Sekaran, M.S.,**  
Department of Surgery,  
Madurai Medical College,  
Madurai.

**Prof. Dr. Gobinath, M.S.,**  
Head of the Department,  
Department of surgery,  
Madurai Medical College,  
Madurai.

## **DECLARATION**

I **Dr. Vinaykumar Gurumath** declare that, I carried out this work on, “**A STUDY OF TYPHOID ILEAL PERFORATION**” at the Department of Surgery, Government Rajaji Hospital during the period of 2009 to 2011. I also declare that this bonafide work or a part of this work was not submitted by me or any others for any award, degree, diploma to any other university, Board either in India or abroad.

This is submitted to The Tamil Nadu Dr. M. G. R. Medical University, Chennai in partial fulfillment of the rules and regulations for the M.S degree examination in General Surgery.

Place: Madurai

Dr. Vinaykumar Gurumath

Date :

## ACKNOWLEDGEMENT

I am greatly indebted to my **Head of the department Prof. Dr. M. Gobinath, M.S.**, department of General Surgery, Government Rajaji Hospital, Madurai for his excellent guidance in conducting this study.

I am grateful to my unit chief, **Prof, Dr. M. Sekaran, M.S.**, **Professor of Surgery, Department of Surgery, Govt Rajaji Hospital, Madurai** for his help and guidance throughout this study.

I am grateful to my unit Assistant Professors, **Dr. M. Manikandan, M.S., Dr. J. Anto Fernando, M.S.**, for their help and guidance throughout this study.

I express my gratitude to **DEAN**, Government Rajaji Hospital, Madurai Medical College, Madurai for permitting me to use the clinical material for the study.

I extend my sincere thanks to the patients who submitted themselves for the study.

# CONTENTS

| S.No                            | Page No. |
|---------------------------------|----------|
| 1. Introduction                 | 1        |
| 2. Review of literature         | 3        |
| 3. Aim of the study             | 4        |
| 4. Anatomy of the Ileum         | 5        |
| 5. Etiopathogenesis & Pathology | 7        |
| 6. Diagnosis                    | 10       |
| 7. Etiological Factors          | 14       |
| 8. Treatment                    | 17       |
| 9. Complications                | 24       |
| 10. Materials & Methods         | 25       |
| 11. Clinical Data               | 27       |
| 12. Discussion                  | 47       |
| 12. Summary                     | 51       |
| 13. Conclusion                  | 53       |
| 14. Bibliography                |          |
| 15. Proforma                    |          |
| 16. Master Chart                |          |

## **INTRODUCTION**

Typhoid fever is endemic in South India especially seen in low socio-economic status. Typhoid fever is a protracted disease that includes bacteremic phase with fever and chills during the first week, wide spread reticuloendothelial involvement with rash abdominal pain and prostration in the second week and ulceration of Payer's patches with intestinal bleeding and perforation during third week.

It is one of the major cause of non traumatic ileal perforation in tropical countries like India. Ileal perforation is one of the most serious and life threatening complication of typhoid fever. Usually seen in second or third week after infection.

Perforation of ileum leads to contamination of peritoneal cavity with gastrointestinal secretions which may initiate catastrophic events which until stopped can be detrimental to the life of the patient. It is also challenging surgical emergency in

developing countries. Resulting peritonitis may be rapidly fatal unless it is treated promptly and vigorously.

Fifty patients were taken up for this study. In all cases perforation was established by clinical examination or radiology or laparotomy and typhoid fever was confirmed by blood culture or Widal reaction or histopathological examination.

Typhoid ileal perforations have high mortality and morbidity if not diagnosed properly. Conservative treatment is not suitable for ileal perforation. Surgery has been generally accepted as the treatment of choice. If patients are not diagnosed early, it progresses to death due to peritonitis. Mortality increases with delay in surgical intervention.

## **REVIEW OF LITERATURE**

Whereas it was described as 'Mesenteric fever' by B AGLIVI in 1696, typhoid fever was given its universal name in 1834. The surgical treatment has been known since LEYDDEN (1884), L. EJARS (1903) and WEBBER, JOHNSON, OSLER (1917). Initially 100% death rate was reported for the perforations, now a days this mortality rate, although decreasing, still remains very high, ranging from 1 to 39%.

Kuruvilla in the year 1967, found a solitary perforation in the terminal ileum at a laparotomy done for suspected duodenal ulcer perforation. After taking the specimens at the edges of ulcer for histopathological examination lesion was closed. Widal test was positive and histopathological examination appearances were suggestive of typhoid ulcer.

In early sixties, Huckstep's conservative management of typhoid ileal perforation became popular as result of higher morbidity and mortality associated with surgical intervention. With



improvement in surgical techniques & sepsis, pendulum has swung back in favor of surgical management of typhoid ileal perforation.

## **AIM OF THE STUDY**

1. To study the age incidence and presentation of typhoid ileal perforation.
2. To study the outcomes in typhoid ileal perforation.

## **ANATOMY OF THE ILEUM**

The ileum is the continuation of jejunum, measuring about 3-4 meters long, it is separated from caecum by ileocaecal valve. There is no line of demarcation between ileum and jejunum. However ileum is thinner than jejunum has more fat inside the mesentery than jejunum. Ileum has abundant Payer's patches unencapsulated lymphoid nodules. These form granular patches in the mucosa along the antimesenteric border.

Ileum is attached to the posterior abdominal wall by root of mesentery, which consist of two layers of peritoneum between which ileal branches and form a series of arterial arcades. Usually four to five arcades present, branches are accompanied by corresponding veins, nerve plexus and lymphatics.

Histologically ileum has 5 layers namely mucosa, submucosa, muscular layer, subserosa, serosa.

## ANATOMY OF THE ILEUM

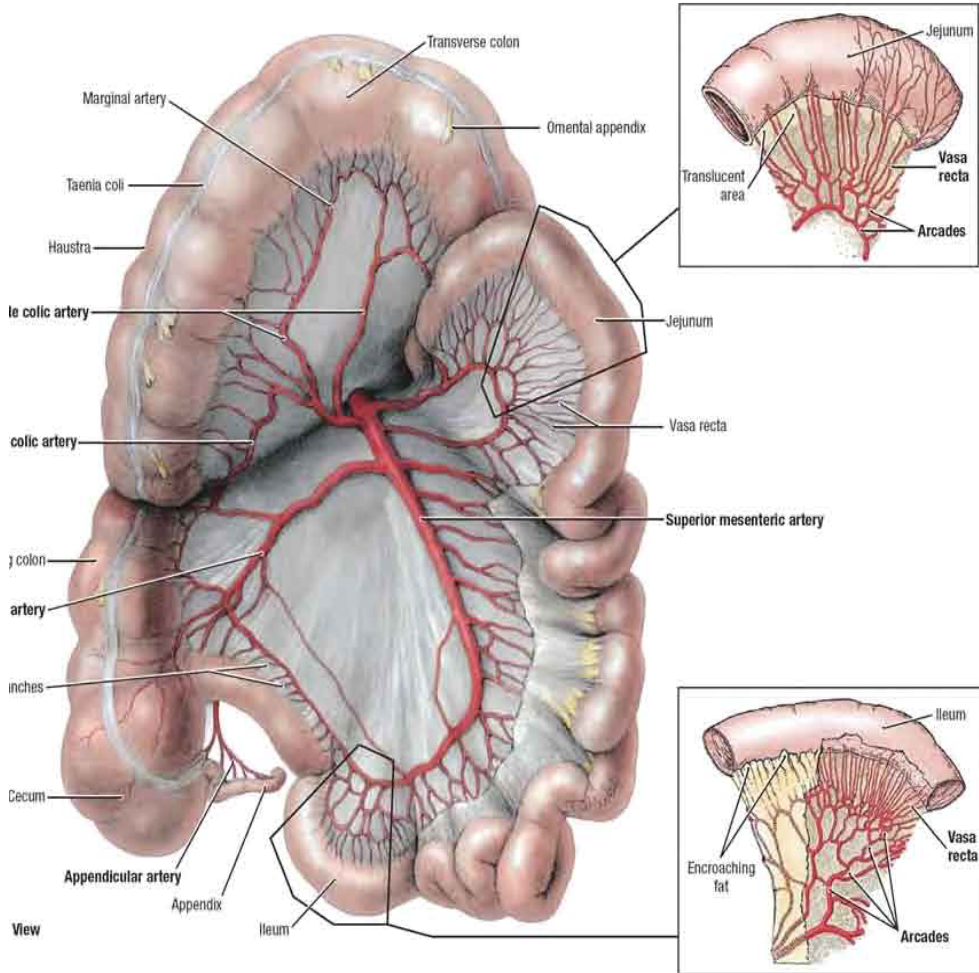

## **HISTOLOGY**

Inner most layer is mucosa containing intestinal glands, villi and lymph follicles. Submucosa is made of loose areolar tissue in which blood vessels and nerves ramify in it. The muscle coat is having two layers viz, outer longitudinal layer and inner circular layer. The serosa of the ileum is the outermost layer formed by peritoneum, which covers the gut completely except along the mesenteric border.

There are two types of lymphatic tissue in ileum viz., solitary and aggregated. The solitary lymph follicles are scattered all over the mucosa, whereas aggregated lymph follicles occupy the antimesenteric border in a lengthwise manner. They are about thirty in number and are larger in the lower part of the ileum. They swell during enteric fever. Since they are in the antimesenteric border, they perforate the gut, contents of intestine will pass into the peritoneal cavity and set up peritonitis.

## HISTOLOGY OF THE ILEUM



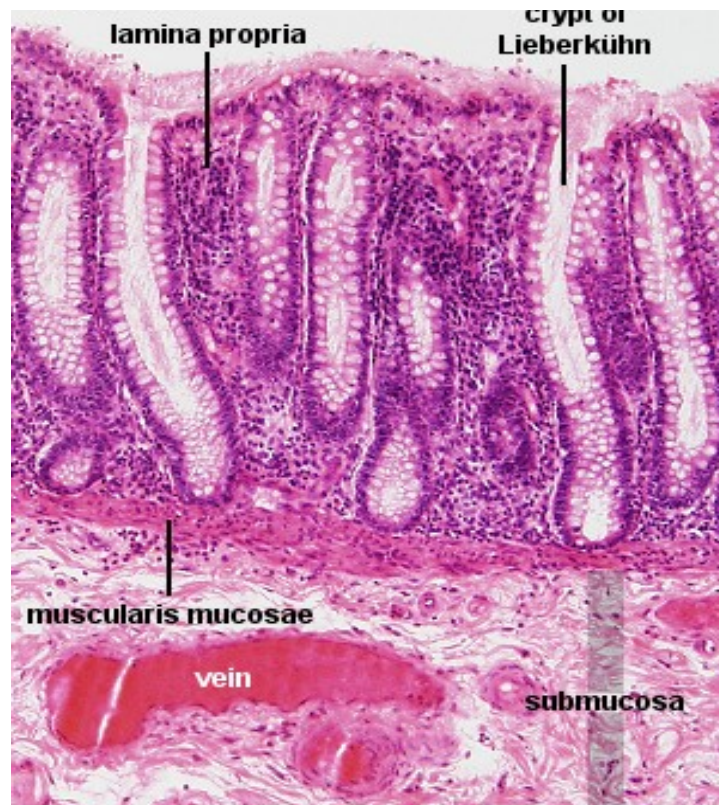

## **ETIOPATHOGENESIS AND PATHOLOGY**

### **TYPHOID FEVER**

Typhoid fever is an acute systemic illness caused by motile gram negative bacilli of the genus salmonella, usually *S.typhi*.

Humans are the only natural reservoir for *S.typhi*. Typhoid fever is acquired primarily through ingestion of contaminated water and food, much less commonly by direct finger to mouth contact with faeces, urine or other secretions. After ingestion organism invades the intestinal lymphatics and mesenteric nodes thus reach the blood stream. Once the bacteremia is established, it leads to the development of secondary areas of inflammation in the liver, gall bladder, spleen and bone marrow.

After one week of infection the bacteria are shed into the small bowel and appear in the stool.

The early change is hyperplasia of lymph follicles in ileum. The Payer's patches become swollen and ulcerated. This leads to capillary thrombosis and subsequent necrosis. In the second week necrosis and sloughing occur and ulceration of follicles leading on to perforation in the third week of disease.

## **PATHOLOGY**

Salmonella invades intestinal epithelial cells as well as macrophages. Intra macrophage growth is important in pathogenicity and this seems to be mediated by bacterial genes.

Proliferation of macrophages swells the lymphatic submucosal nodules in intestine mainly in Payer's patches of ileum. Later these Payer's patches become prominent elevations in terminal ileum. In second or third week of infection the mucosa over the Payer's patches shed leading to ulcer formation. Usually oval in shape with their long axis in longitudinal axis of ileum.

Once the infection is controlled these ulcers heal slowly with minimal scarring. Histologically mononuclear cells form nodular aggregates filled with red cells and nuclear debris. Polymorphonuclear cells are scarce found near the ulcerated surface of Payer's patches. Lymphocytes and plasma cells found diffusely distributed.

In case of uncontrolled disease, there will be excessive proliferation of lymphoid tissue in Payer's patches, resulting in rupture of necrotic patches leading to ileal perforations. Other



reticulo endothelial organs show marked histiocytosis mainly in spleen, liver, bonemarrow. Clinically hepatosplenomegaly is found. Microscopically reticuloendothelial organs show typhoid nodules with areas of necrosis.

## **DIAGNOSIS**

### **SIGN AND SYMPTOMS:**

The symptoms of typhoid ileal perforation are mainly abdominal pain with vomiting, associated with headache and fever. On examination there will be signs of abdominal tenderness which may be localized to right iliac fossa or diffuse with guarding and rigidity. It will be associated with abdominal distension, absent bowel sounds obliteration of liver dullness on percussion and free fluid in peritoneal cavity. Great emphasis has been given to above said sign and symptoms in making the diagnosis and deciding the criteria for inclusion of cases in our study.

In 1963, Franklin observed that most prominent features of typhoid ileal perforation are prolonged fever with diarrhoea and on examination diffuse abdominal pain with rebound tenderness in right iliac fossa.

History of prolonged fever with vomiting, diarrhoea with physical signs and symptoms suggestive of bowel perforation assume importance in making preoperative diagnosis of ileal

perforation. The laboratory tests like Widal reaction and blood culture are of less importance preoperatively.

### **WHITE CELL COUNT:**

Typhoid fever is classically associated with decreased leucocyte count. But marked leucocytosis is seen in peritonitis secondary to any cause. So typhoid ileal perforations are usually associated with either high normal or leucocytosis.

### **WIDAL REACTION:**

Widal reaction is based on identification of antibodies against Salmonella antigens. H-antigen(IgG) and O-antigen (IgM) agglutinating antibodies develop as early as fifth day after infection. These antibodies reach the maximum concentration during second or third week. Antibiotic administration in early period of infection leads to decreased antibody response resulting in negative Widal test. The rising titres of antibodies against S.typhi H & O Ag (more than 1 : 200 dilutions) in patient's serum is considered as positive test.

Kaul (1975) showed a positive widal test in 33% cases in their study, whereas Chauhan showed positive reaction in 70.1%

cases. Gandhi (1975) showed positive reaction in all his cases in study.

Saphala (1970) case study showed widal positivity in 80%. But Shah et al obtained negative reaction in 92% cases. Hence widal reaction is not a diagnostic test, it is to be taken as supportive for diagnosis.

### **BLOOD CULTURE:**

Positive blood cultures seen mainly in first week of infection. As the typhoid ileal perforation usually occurs in second or third week of infection, blood culture will be usually negative. Moreover blood cultures are affected by prior antibiotic treatment in early period of infection. So blood cultures are less sensitive than Widal reaction in typhoid ileal perforation.

### **ABDOMINAL X-RAY:**

Abdominal erect X-ray is taken to find out air under diaphragm (Pneumoperitoneum) in case of bowel perforation. The incidence of pneumoperitoneum is varying from one series to another.

### **ULTRASONOGRAPHY:**

Ultrasonography abdomen shows mesenteric lymphadenopathy, free peritoneal fluid in peritoneal cavity with dilated bowel loops, sometimes omental adhesions in right iliac fossa.

### **CT SCAN ABDOMEN:**

Contrast enhanced CT abdomen is useful in ileal perforation. It finds out mottled low density masses in the omental thickening of the bowel wall adjacent to mesentery, mesenteric lymphadenopathy, free fluid pelvis, hepatic pseudotumour appearance of typhoid nodules.

### **HISTOPATHOLOGICAL EXAMINATION:**

Histopathological examination of the specimen taken from the edge of ulcer shows areas of necrosis surrounded by plasma cells, mononuclear cells, polymorphs containing abundant cytoplasm with bacteria and debris. These cells also called as typhoid cells. Evidence of typhoid inflammation was shown by

chronic non specific mononuclear infiltration in 30 cases from the biopsy of the ulcer edge in our study.

## **ETIOLOGICAL FACTORS**

### **1. AGE INCIDENCE:**

Typhoid perforation is seen in all the age groups. The age group ranges from 2 to 80 years in E.G. Archampong study(1976). According to Kuruvilla (1978), most of the perforations occur in the second and third decade of life, the age range was 8-57 years. Most perforations occurred in the age group 10-19 followed by 20-29 years. Similarly in Venkataramani Seetharam series the youngest patient was 13 years and the lowest was 65 years. 60.5% of their patients were in the second and third decades of life.

### **2. SEASONAL INCIDENCE:**

Typhoid perforation occurs commonly in summer or autumn as seen in Kim et al (1975) study. Similarly in Swadia et al (1978) there was increased incidence of typhoid perforation in summer as well as in autumn.

### **3. GEOGRAPHICAL VARIATION:**

Incidence of typhoid perforation varies in different parts of the world. High incidence of typhoid perforation is seen in West Africa. In Ghana successive studies over the past ten years, have

found a significant increase in the incidence of perforation from 15% reported by Badoe (1966) to 35% by Archampong (1974). Ikyrub et al (1972) obtained the phenomenal incidence of 33.6% from the same centre. The reason for increase in incidence is not known. Although typhoid infection is common in other parts of West Africa perforation is rarely seen.

#### **4. SEX INCIDENCE:**

Males are more commonly affected than females. The reason for the male preponderance is not known, may be related to increased risk of exposure to typhoid infection. In our study also male predominance is observed, out of 50 cases 33 were males. M.J. Kuruvilla showed the total of 31 patients with perforation of which 25 were male (9). In Venkataramani (1990) series there were 106 males out of 124 cases of perforation. Forrest et al obtained 62 male cases in 85 perforation cases. The male to female ratio is 2.4:1 in Kim series. 9:1 in Gandhi et al and 2.3:1 in Archampong series (1976).



## **5. SITE OF PERFORATION:**

Typhoid perforation occurs predominantly in terminal ileum. Terminal ileum contains abundant Payer's patches which are predominantly infected in typhoid infection. Kim (1975) observed 80% cases of perforation occurred in the last 60 cm of ileum. Of which 72% perforations were within the last 40 cm. Similarly in Kuruvilla series (1978) perforations were confined to the last 30 cm of terminal ileum. Purohit et al noted all the perforations occurring within 40 cm from the ileocaecal junction.

## **TREATMENT**

Typhoid ileal perforation is a surgical emergency. After vigorous resuscitation and correction of dehydration & electrolyte imbalance all cases should be planned for definitive surgical intervention. Depending on the extent of ileum involved and general condition of patient surgical procedure varies. In any case, active early intervention reduces morbidity and mortality.

In the early sixties, conservative management of typhoid ileal perforation was favored. In 1960, Huckteps proposed the non surgical management of typhoid ileal perforation which was supported by Norman Taylor. As the surgical techniques were improved operative approach started getting more importance, and decline in mortality rate was observed with early surgical interventions.

In 1963, Li Franklin raised the following objects against the rationale of non operative management – With adequate gastro intestinal suction and specific antibiotic therapy further perforation

is unlikely. Evacuation of pus from the peritoneal cavity reduces the toxemia and enhance the recovery of the patient.

## **MANAGEMENT OF PERFORATION**

Patient's dehydration should be corrected. Preoperative antibiotic to cover both aerobic and anaerobic organism should be administered. Patients should be put on nasogastric aspiration and catheterised to monitor urinary output. Any imbalance in serum electrolyte concentration should be corrected accordingly. Depending on the general condition of patient and status of ileum, operative procedures differ.

## **SIMPLE CLOSURE OF PERFORATION**

This is simple and standard procedure for ileal perforation. After thorough laparotomy perforation site is sought out. All toxic fluid will be let out. Perforation is closed with atraumatic needle in two layers using 3-0 vicryl for full thickness and 3-0 silk for seromuscular layers. After thorough peritoneal lavage, flank drain will be kept in pelvis and hepatorenal pouch. Abdomen closed in layers.

Archampong (1976) noted that the more insidious the perforation, the greater are the bowel inflammation and edema at the time of perforation, causing greater friability and increased difficulty in handling and suturing the bowel during surgery. In 1985, Chauhan et al treated 138 cases of typhoid perforation surgically. In these patients, the principal operation was closure of the perforation and peritoneal drainage. The overall mortality of surgical treatment was 58.7%. Solitary perforations were treated by simple closure in several patients of Kuruvilla et al 1978. Forrest et al (1981) treated forty three patients of typhoid perforation with simple closure.

Where there were only one or two perforations simple closure had the advantage of being quick and easy. After vigorous resuscitation, simple closure of the uncomplicated solitary perforation and peritoneal lavage will suffice for most of the cases. Of simple closure, double layer closure of perforation lowered the mortality rate in comparison with single layer closure.

In Swadis (1978) study of 112 cases, 104 cases were treated by simple closure with only two cases of developing post operative

leakage and fistula. Thus the incidence of leakage was quite low and possibility of reperforation or leakage after simple closure has been unduly exaggerated. Hence uncomplicated solitary perforation without external evidence of other ulcers was treated by simple closure without undue tension.

The operative procedure depends on general condition of the patient and on surgeon's preference. But Kim (1975) treated 103 cases with simple closure and had mortality of only 10% whereas Purohit et al (1976) treated ten patients of typhoid perforation by simple closure after trimming the edge and had 100 percent success and claims it to be the ideal operation as it is quick and easy, satisfies requirement of wound healing, avoids inverting second layer stitches which often cut through the friable ileal wall. And also facilitates confirmation of diagnosis by biopsy of trimmed tissues. The average mortality of about 25% in Typhoid ileal perforation treated by simple closure led various authors to devise various

techniques to overcome the high mortality in an attempt to find out an ideal operation which would prevent re-perforation and other complications.

## **ALTERNATIVE OPERATIVE PROCEDURES:**

- Resection of the affected segment with an end to end anastomosis.
- Simple closure after excision of seromuscular layer surrounding the perforation.

## **RESECTION OF THE AFFECTED SEGMENT WITH END TO END ANASTOMOSIS:**

In typhoid ileal perforation, where there were multiple perforations or multiple ulcers or where ileal segment looked unhealthy or where perforation was accompanied by hemorrhage resection becomes the operation of choice. To start with, the veins were tied off and the segment intended for resection was clamped. Manipulation was kept to the minimum and care was taken to see that both sides of anastomotic site had adequate blood supply. Its advantages are:

1. Resection prevents re-perforation
2. It also prevents further perforation of nearby ulcer.

M.J. Kuruvilla (1978) treated 11 cases of their series with of anastomosis. Mulligan et al (1972) write 'at operation, resection seems rationale on feature to do more than merely repair the perforation. Kim (1975) obtained lower mortality in his series treated by resection when compared to simple closure.

#### **SIMPLE CLOSURE AFTER TRIMMING THE EDGES OF PERFORATION:**

It consists of simple closure of perforation after refreshing the edges combined with or without oversewing areas of apparent impending perforation. Purohit treated 10 patients of perforated ileum by simple closure after trimming the edges and had cent percent success rate. In Forrest 1981 series, 43 patients were treated by simple closure after refreshing the edges combined with oversewing the areas of impending perforation. But their series showed 30.2% of mortality rate.

#### **BLIND DRAINAGE:**

It is nothing but bilateral flank drainage under local anesthesia without laparotomy which could not be performed



because of very poor general condition of the patient who could not tolerate the great surgical manoeuvre. Kuruvilla M.J. (1978) treated three cases with blind drainage because of poor general condition, of which two patients died in days after drainage.

Blind drainage may help those patients who are too ill to withstand laparotomy. In most of the series, blind drainage procedure claimed cent percent mortality rate. Kala et al (1978) and Badoe. F. Series obtained 60% and 100% mortality rate respectively with blind drainage. Kim et al of Korea showed 20% of mortality rate in their study with blind drainage.

All cases of typhoid ileal perforation were given Inj. Ceftriaxone for 5 days followed by Tab. Ciprofloxacin for 2 weeks.

### **ANAESTHESIA FOR SURGICAL PROCEDURES OF ILEAL PERFORATION:**

In most of the cases of typhoid perforation, spinal anesthesia is preferred for surgical treatment. Those with hypotension or those who needed only blind drainage because of poor general condition,

we can use local anesthesia. In few cases with otherwise good health, general anesthesia is used.

## **COMPLICATIONS**

Various complications can occur following surgical treatment  
Viz.

### **EARLY COMPLICATIONS:**

Toxaemia, sepsis, respiratory infections, paralytic ileus, Intra abdominal abscess, transfusion reaction, meningism, reperforation.

### **LATE COMPLICATIONS:**

Wound infection, wound dehiscence, decubitus ulcer, burst abdomen, faecal fistula, Intestinal obstruction, incisional hernia.

Apart from the wound infection, the most common abdominal complication is wound dehiscence occurring in up to 30% (Shah—1967). This is the reflection of both the high incidence of infection and debility of the patient. As like as wound dehiscence, the development of faecal fistula is catastrophic. This may be the result of reperforation, perforation in another area or the

results of suture line break down. Its incidence varies from 4% to 21%. It has been reported in every type of surgery.

## **MATERIALS AND METHODS**

Fifty patients with ileal perforation who underwent surgery were included in this study from the year 2009 to 2011. In all the fifty cases pneumoperitoneum was confirmed by either clinically or radiologically. Typhoid etiology was confirmed by blood culture or Widal test or histopathological examination.

In all cases, routine investigations like haemoglobin, blood urea, Random sugar, serum creatinine and electrolytes done. Plain X ray abdomen erect and chest x ray PA view taken. Intraoperatively biopsy was taken in all the cases to confirm the etiology. Finally in all cases history, examination findings, line of management were recorded and followed up postoperatively.

## ILEAL PERFORATION AT THE ANTIMESENTERIC BORDER



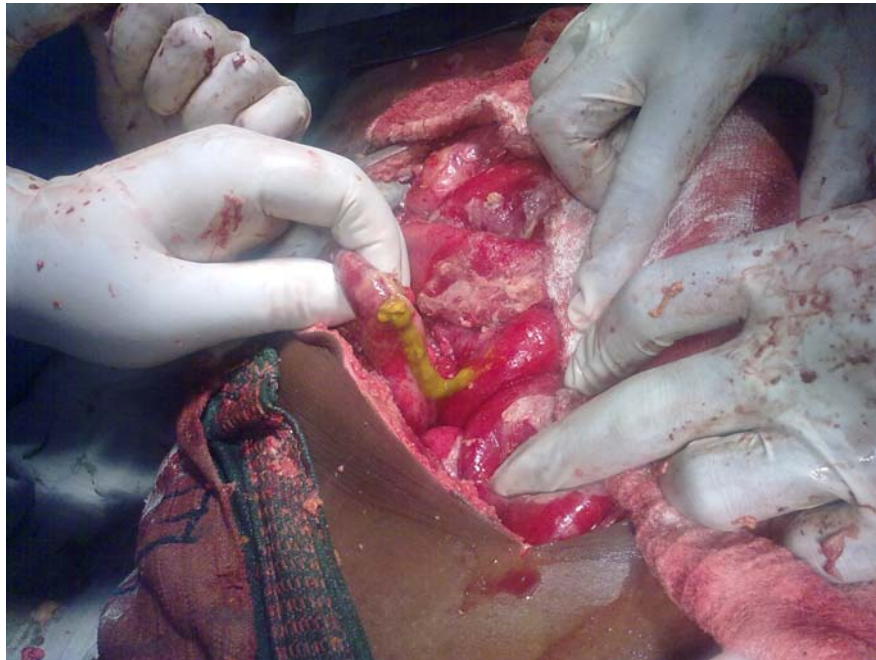

## **EXCLUSION CRITERIA:**

Ileal perforations secondary to trauma, tuberculosis, volvulus, strangulated hernia, necrotizing enteritis, mesenteric ischaemia were excluded from our study.

Surgical procedures adopted:

- Simple closure of perforation done in 35 cases.
- Resection of affected segment of bowel and end to end anastomosis done in 11 cases.
- Blind flank drainage done in 4 cases.

## ILEAL PERFORATION SITE EXPOSED



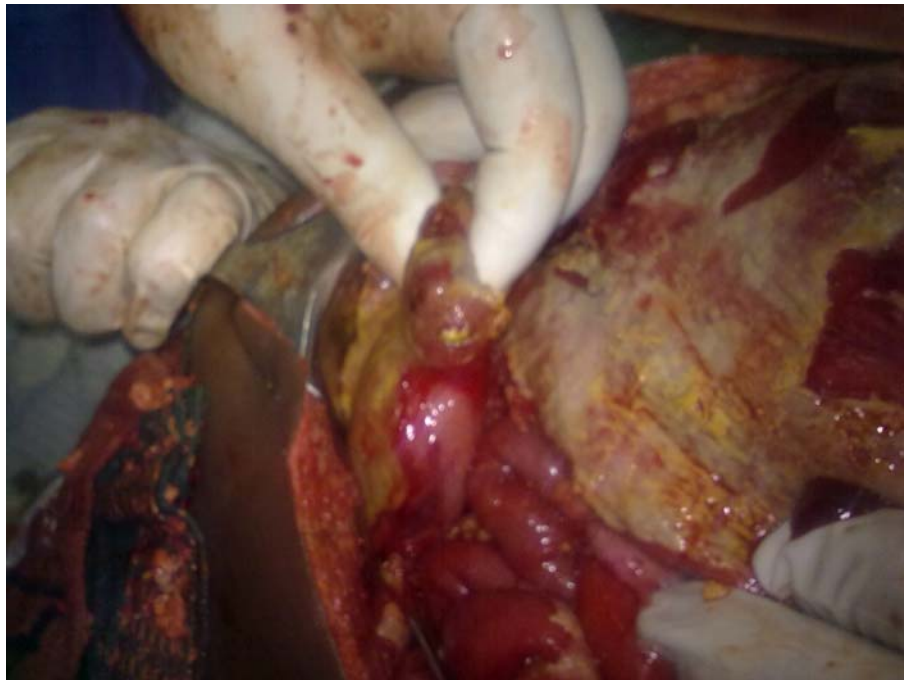

## **CLINICAL DATA**

In our study, we included 50 cases of typhoid ileal perforation. Ileal perforations due to other causes like trauma, tuberculosis, volvulus, intussusception, strangulate hernia, mesenteric vascular occlusion were excluded. In all cases, history is noted. Clinical findings recorded, all cases were treated surgically, intraoperative findings recorded. All cases were followed up postoperatively for 6 months.

In our study of 50 patients, Typhoid ileal perforation has occurred in 33 males (66%) and 17 females (34%), youngest patient in our study was 15 years and oldest was 72 years. 76% of cases were in second to fourth decades of life span ( Table-I)

Majority of cases presented with symptom complex of headache, fever abdominal pain, distension vomiting. On examination varying degree of abdominal tenderness, guarding, rigidity was found. Duration of each symptom is recorded (Table-II).



96% cases presented with abdominal pain whereas abdominal distension (66%), tenderness (80%) guarding (70%) in our study (Table-II).

The diagnosis was more difficult however in two categories of patient, a small group of patient in whom perforation occurred while under medical treatment and patients with protracted illness reaching several days after perforation. In the former group the signs of perforation were in abeyance because the complication developed insidiously. In the latter group gross abdominal distension over shadowed the other signs of perforation.

### **Widal Reaction:**

Widal test was done in all cases in our study. Positive widal reaction was seen in 33 cases (66%) and negative in remaining cases (34%). The widal reaction was more often positive than blood cultures in our study (Table-V).

**Blood culture:**

Blood culture was done in all cases in our study. Positive blood culture for Salmonella typhi observed in only 16 cases (32%) (Table-V).

## **ILEAL PERFORATION SITE EXPOSED**



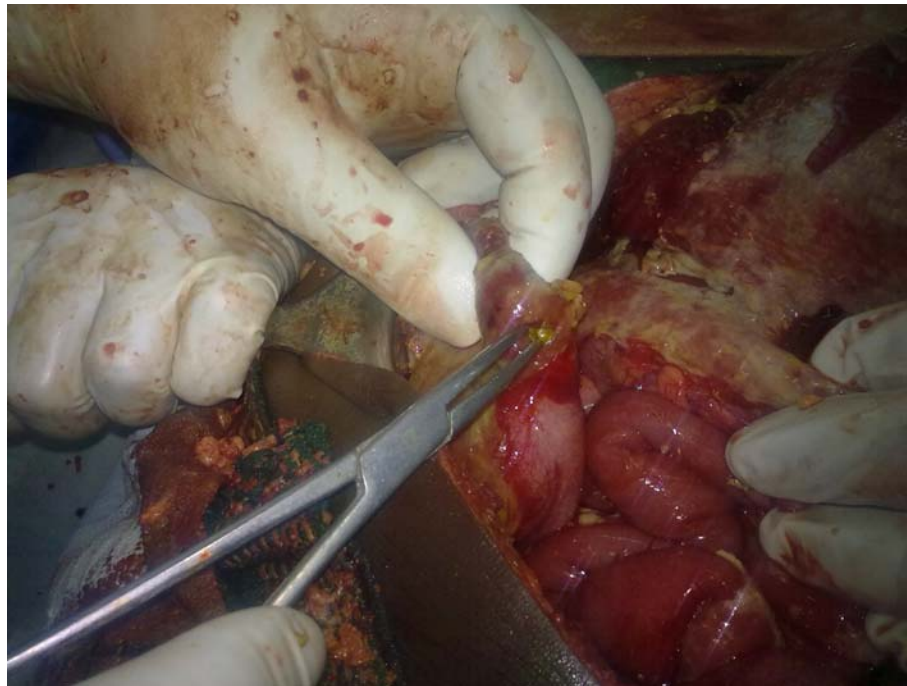

### **Histopathological Examination:**

In our study, intraoperatively biopsy was taken from the edge of ulcer and subjected for HPE. HPE suggestive of typhoid was seen in 30 cases (60%) (Table-V).

### **White Cell Count:**

Normal leucocyte count was seen in 10 cases (20%). High normal leucocyte count (8000-11000/cumm) observed in 23 cases (46%). Leucopenia seen in 9 cases (18%) and leucocytosis seen in 8 cases (16%) (Table-III).

### **X ray abdomen Erect:**

X ray abdomen erect was taken in all cases preoperatively. Pneumoperitoneum was seen in 70% cases.

### **Etiological Factors**

#### **AGE INCIDENCE:**

In our study, typhoid ileal perforation is seen in second decade through seventh decade. Most of the perforations occurred in second and third decade (22% cases) (Table-I).

#### SEX INCIDENCE:

Typhoid ileal perforation in our study was seen in 66% males and 34% females (Table-I).

#### SITE OF PERFORATION:

In 29.63% cases, perforation was confined to terminal ileum, last 25 cm from ileocaecal junction. In 30% cases, perforation was located between 25 and 50 cm from ileocaecal junction (Table-VI).

#### FEVER-PERFORATION INTERVAL:

As seen in other studies, perforation occurred in early course of disease in our study. 45 cases (90%) presented with perforation in early course of disease (< 2 weeks) (Table-XI). 88.88% patients who perforate during the first two weeks, of illness appear to have a better prognosis in typhoid ileal perforation.

## PRIMARY CLOSURE OF ILEAL PERFORATION



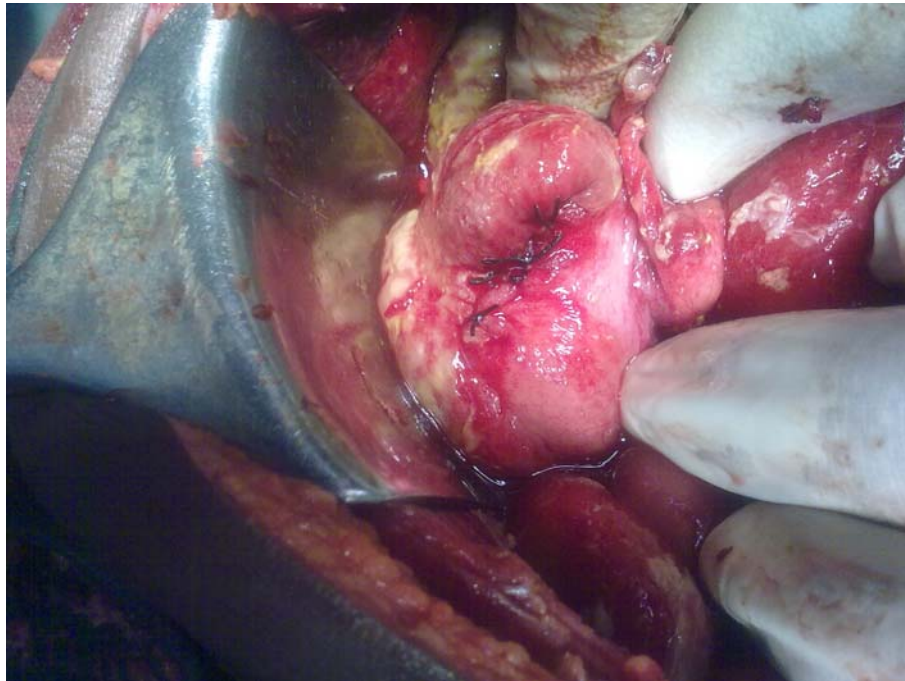

## **TREATMENT**

Various surgical methods were adopted for the present series.

### **SIMPLE CLOSURE OF THE PERFORATION**

Since the perforations were solitary one in 96% patients the principal operation was closure of the perforation and a flank drainage. Following simple closure 8 patient out of 35 perforation patients died, due to various complications showing the mortality rate of 22.85 % (Table - IX).

### **RESECTION AND END TO END ANASTOMOSIS**

Resection of the affected segment of ileum was performed in cases where there were multiple perforation as well as multiple ulcers with 36.36% mortality (Table-IX).

### **BLIND DRAINAGE**

Because of poor general condition, bilateral flank drainage was performed under local anesthesia in 4 cases who would not

tolerate great surgical manoeuvre. In this series, the mortality rate with blind drainage was 50% (Table - IX).

#### POST OPERATIVE COMPLICATIONS:

In the present series wound sepsis is the most common complication in 40% cases whereas the post-operative period was uneventful in 48% cases. Other complications like toxemia and paralytic ileus were developed in 32% and 20% cases respectively (Table-VII).

Our observations was similar to Forrest's view that wound dehiscence occurring in 6% cases, whereas in Forrest et al series, wound dehiscence was occurring in upto 6%.

The incidence of faecal fistula was 6.0% approaching to Swadia (1978) series. Its incidence was high upto 21% in Olurin series and Forrest series. The high fistula rate is the result of both poor wound healing and the nature of the lesion in the intestine.

Other complications included in this series are transfusion reaction Nil, Thrombophlebitis (2%), Pelvic abscess 4% and respiratory complications 14% (Table-VII). Only one case developed intestinal



obstruction (4%) six months after simple closure of perforation. That patient underwent laparotomy again and the adhesions were released.

#### MORTALITY RATE:

The overall mortality rate of Typhoid perforation in the present series was 28%. It was 50% with blind drainage (Table-IX).

**Table – I**

**AGE AND SEX DISTRIBUTION**

| Age<br>Group | Male |    | Female |    | Total |
|--------------|------|----|--------|----|-------|
|              | No.  | %  | No.    | %  |       |
| 0 – 10       | 0    | 0  | 0      | 0  | 0     |
| 11 – 20      | 2    | 4  | 1      | 2  | 3     |
| 21-30        | 6    | 12 | 6      | 12 | 12    |
| 31- 40       | 11   | 22 | 6      | 12 | 17    |
| 41 – 50      | 6    | 12 | 3      | 6  | 9     |
| 51 – 60      | 4    | 8  | 1      | 2  | 5     |
| 61 – 70      | 3    | 6  | 0      | 0  | 3     |
| 71 – 80      | 1    | 2  | 0      | 0  | 1     |
| Total        | 33   | 66 | 17     | 34 | 50    |

## AGE DISTRIBUTION

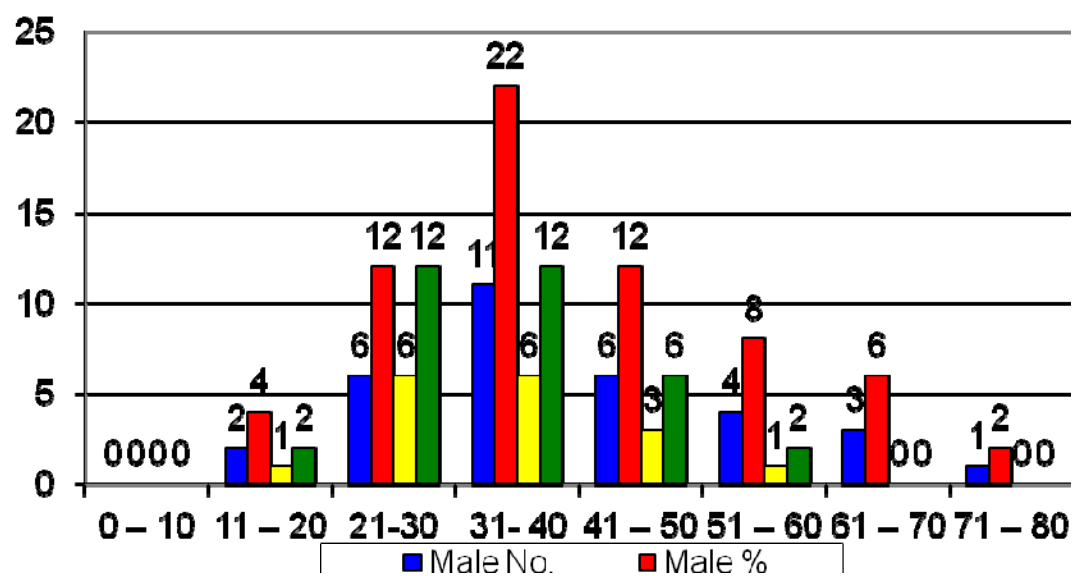

**Table – II**

**SIGNS AND SYMPTOMS**

| No. | Symptoms                       | Number of cases | Percentage |
|-----|--------------------------------|-----------------|------------|
| 1.  | Head ache                      | 25              | 50         |
| 2.  | Fever                          | 42              | 84         |
| 3.  | Vomiting                       | 16              | 32         |
| 4.  | Abdominal pain                 | 48              | 96         |
| 5.  | Bowel Habits                   |                 |            |
|     | Normal                         | 1               | 2          |
|     | Constipation                   | 33              | 66         |
|     | Diarrhoea                      | 12              | 24         |
| 6.  | Distension                     | 35              | 70         |
| 7.  | Respiratory                    | 6               | 12         |
| 8   | Anuria                         | 3               | 6          |
|     | SIGNS                          |                 |            |
| 9.  | Distension                     | 33              | 66         |
| 10. | Abdomen Tenderness             | 40              | 80         |
| 11  | Rigidity                       | 30              | 60         |
| 12  | Guarding                       | 35              | 70         |
| 13  | Free fluid                     | 10              | 20         |
| 14  | Bowel Sounds                   |                 |            |
|     | Normal                         | 4               | 8          |
|     | Absent                         | 32              | 64         |
|     | Increased                      | 3               | 6          |
| 15  | Obliteration of Liver Dullness | 34              | 68         |

# SIGNS AND SYMPTOMS

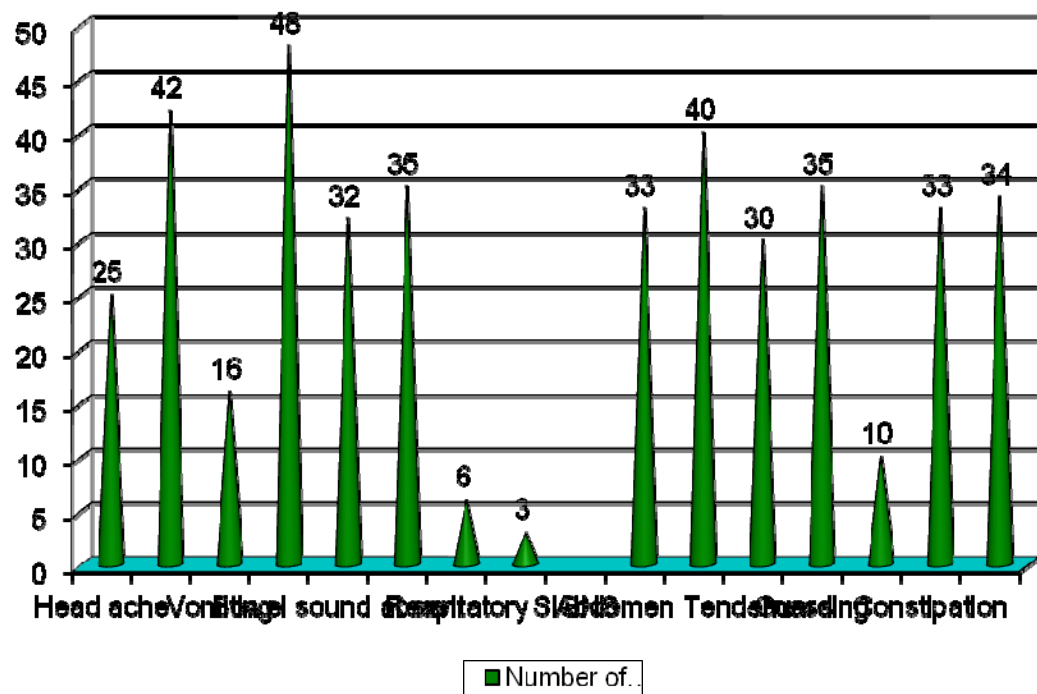

**Table – III**

**LABORATORY INVESTIGATIONS**

| SNo. | Laboratory Investigations                                | No.of patients | Percentage |
|------|--|----------------|------------|
| 1.   | Leukopaenia<br>< 4000 / cumm)                            | 9              | 18         |
| 2.   | Normal Total Leucocytes<br>Count (4000 – 8000)           | 10             | 20         |
| 3.   | High Normal Total<br>Leucocytes (8000 – 11000<br>/ cumm) | 23             | 46         |
| 4.   | Leucocytosis (>11000 /<br>cumm)                          | 8              | 16         |

### Laboratory Investigations



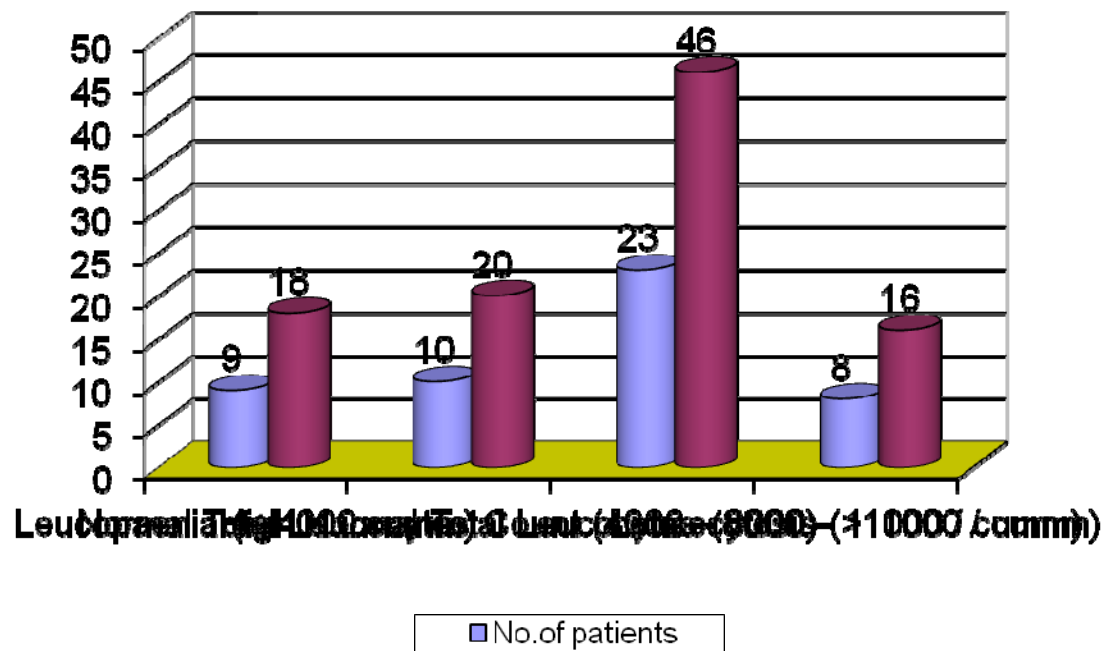

**Table -IV**

**ELECTROLYTE CHANGES**

| S.No. | Serum Potassium ion level | No.of cases preoperative | No.of cases post operative | Deaths | % of mortality |
|-------|---------------------------|--------------------------|----------------------------|--------|----------------|
| 1.    | Normal level              | 24                       | 36                         | 6      | 16.67          |
| 2.    | Low Level                 | 26                       | 14                         | 8      | 57.14          |

**Table – V**

**SEROLOGICAL TESTS AND HPE**

| S.No. | Name of the test | Positive Cases | Percentage | Negative cases | Total |
|-------|------------------|----------------|------------|----------------|-------|
| 1.    | Widal Test       | 33             | 66         | 17             | 50    |
| 2.    | Blood culture    | 16             | 32         | 34             | 50    |
| 3.    | HPE              | 30             | 60         | 20             | 50    |

**Serological Tests and HPE**

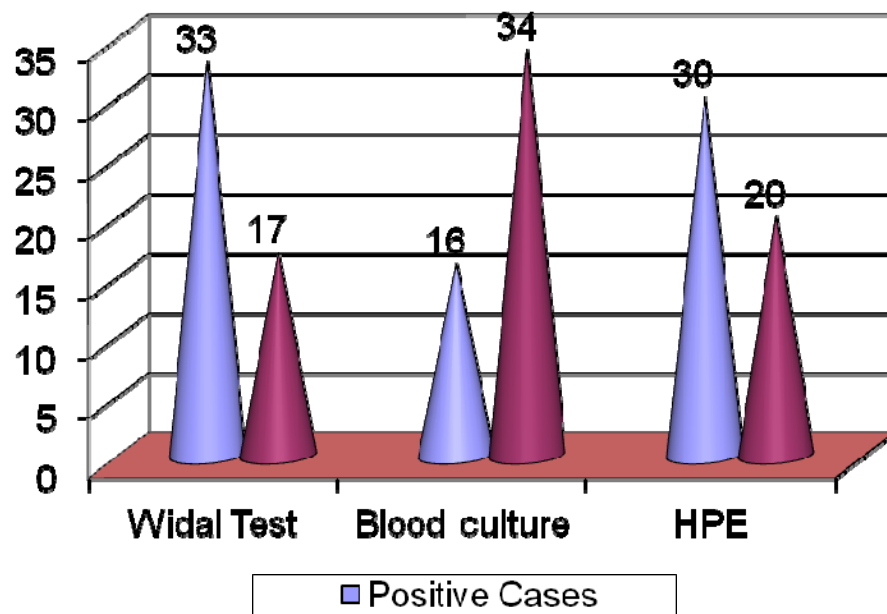

**Table – VI**

**SITE AND NUMBER OF PEFORATIONS**

| Site of perforation<br>from ileocaecal<br>junction | No.of cases | Death | %     |
|--|-------------|-------|-------|
| 0 – 25 cm  | 27          | 8     | 29.63 |
| 25 – 50 cm   | 20          | 6     | 30%   |
| > 50 cm  | 3           | 0     | 0     |

**Site and Number of perforation**

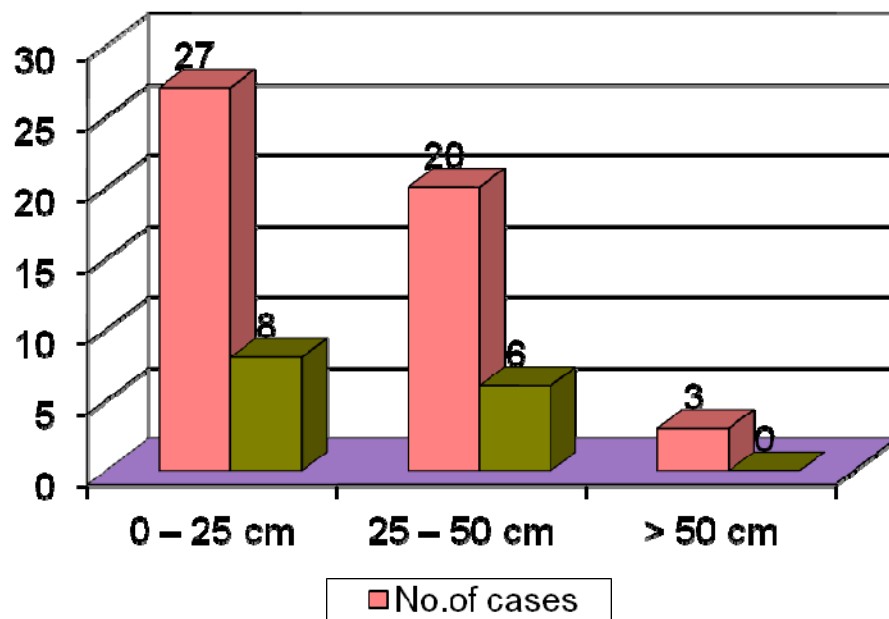

**Table – VII**

**COMPLICATIONS**

| No. | Complications                            | No of cases | %  |
|-----|--|-------------|----|
| 1.  | Wound dehiscence                         | 3           | 6  |
| 2.  | Toxemia                                  | 16          | 32 |
| 3.  | Paralytic ileus                          | 10          | 20 |
| 4.  | Sepsis                                   | 20          | 40 |
| 5.  | Transfusion reaction                     | 0           | 0  |
| 6.  | Respiratory                              | 7           | 14 |
| 7.  | Faecal fistula                           | 3           | 6  |
| 8.  | Pelvic abscess                           | 2           | 4  |
| 9.  | Thrombophlebitis                         | 1           | 2  |
| 10. | No infection                             | 24          | 48 |
| 11. | Encephalitis                             | 0           | 0  |
| 12. | Late complication Intestinal obstruction | 2           | 4  |

Complications



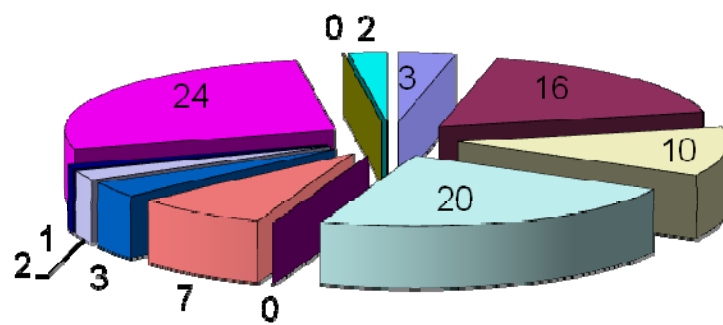

- Wound dehiscence
- Toxaemia
- Paralytic ileus
- Sepsis
- Transfusion reaction
- Respiratory

**Table – VIII**

**CAUSE OF DEATH**

| S.No. | Causes of Death          | No of cases | %     |
|-------|--------------------------|-------------|-------|
| 1.    | Circulatory failure      | 2           | 14.29 |
| 2.    | Respiratory complication | 2           | 14.29 |
| 3.    | Toxemia                  | 9           | 64.29 |
| 4.    | Faecal fistula           | 1           | 7.14  |

**Causes of Death**



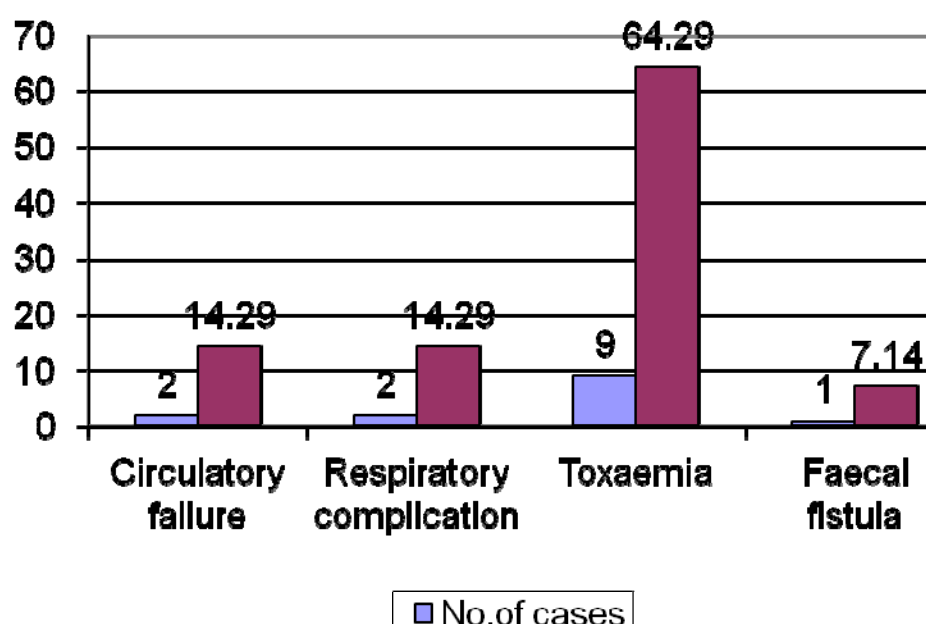

**Table – IX**

**METHOD OF TREATMENT & MORTALITY**

| Method                        | Alive       |    | Death       |       |
|-------------------------------|-------------|----|-------------|-------|
|                               | No.of cases | %  | No.of cases | %     |
| 1. Simple closure             | 35          | 27 | 8           | 22.85 |
| 2. Resection &<br>Anastamosis | 11          | 7  | 4           | 36.36 |
| 3. Flank drain                | 4           | 2  | 2           | 50    |
| Total                         | 50          | 36 | 14          |       |

Method of Treatment and Mortality Rate



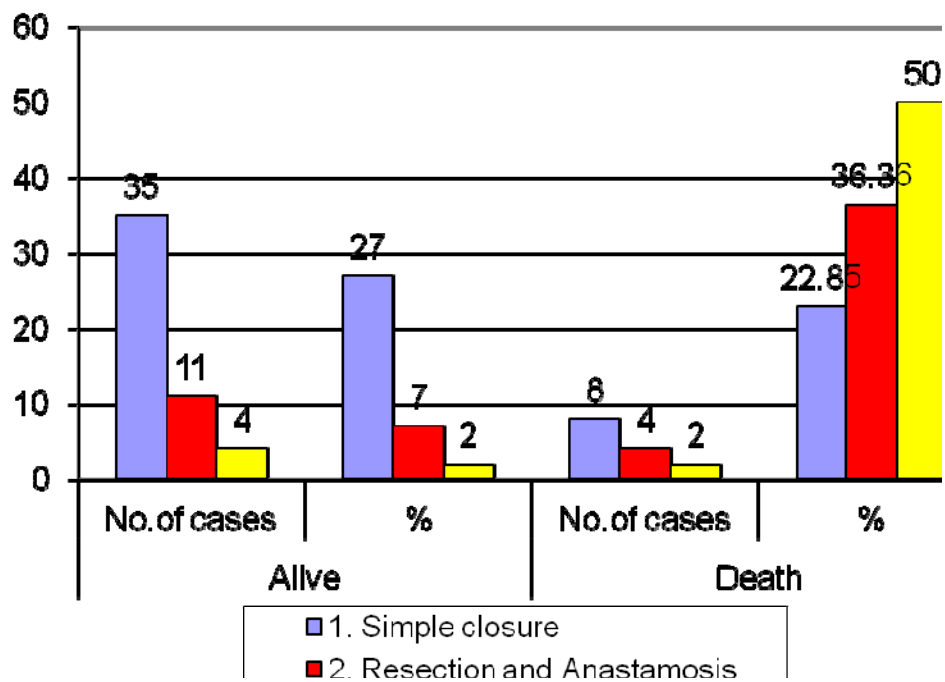

**Table – X**

**PROGNOSIS OF SURGERY Vs CONSERVATIVE**

**TREATMENT**

| Parameter      | No of cases | Alive |       | Death |       |
|----------------|-------------|-------|-------|-------|-------|
|                |             | No.   | %     | No.   | %     |
| Surgery        | 46          | 34    | 73.91 | 12    | 26.09 |
| Flank<br>Drain | 4           | 2     | 50    | 2     | 50    |

**Prognosis of Surgery Vs Conservative Management**

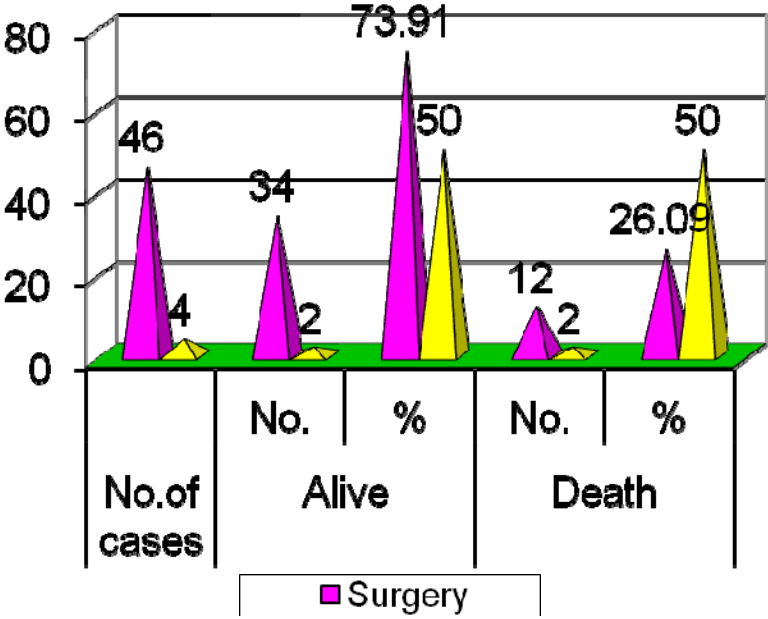

**Table – XI**

**MORTALITY IN RELATION TO ONSET OF  
PERFORATION & SURGERY INTERVAL**

| S.No | Perforation<br>surgery interval | Alive | Deaths | Total | Percentage |
|------|---------------------------------|-------|--------|-------|------------|
| 1.   | 24 hrs                          | 11    | 1      | 12    | 8.33       |
| 2.   | 24 – 48 hrs                     | 10    | 2      | 12    | 16.67      |
| 3.   | 48 – 72 hrs                     | 9     | 2      | 11    | 18.18      |
| 4.   | 72 – 96 hrs                     | 4     | 4      | 8     | 50         |
| 5.   | Above 96 hrs                    | 2     | 5      | 7     | 71.43      |

**Mortality in Relation to onset of perforation and surgery interval**

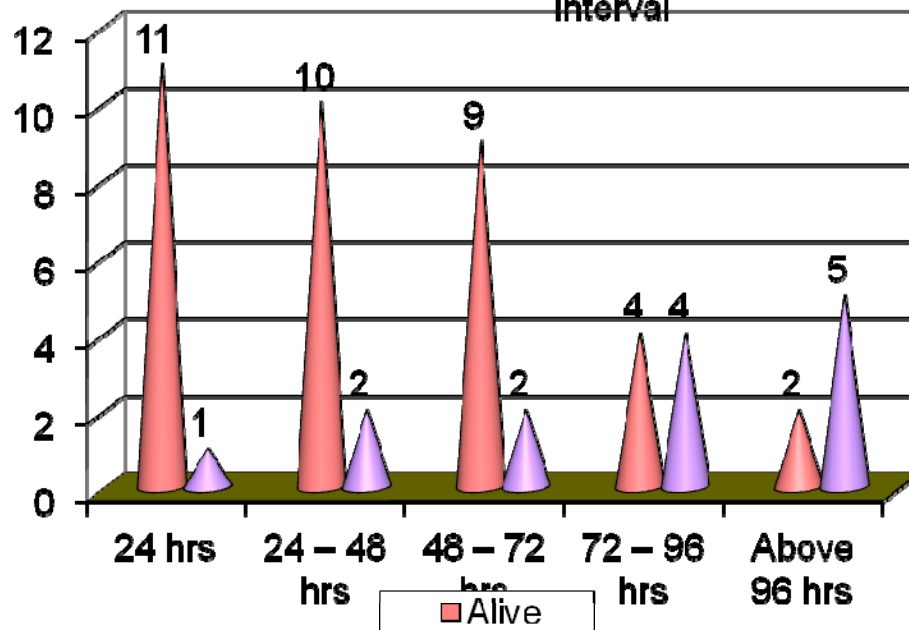

**Table – XII**

**PATTERN OF TYPHOID FEVER COMPLICATIONS**

| S.No | Duration    | No.of cases | Deaths | % of mortality |
|------|-------------|-------------|--------|----------------|
| 1.   | 0-5 days    | 8           | 1      | 12.25          |
| 2.   | 6 – 12 days | 27          | 7      | 25.93          |
| 3.   | 11-15 days  | 10          | 3      | 15             |
| 4.   | > 2 weeks   | 50          | 14     | 28             |

**Pattern of typhoid fever complication (Ileal perforation)**





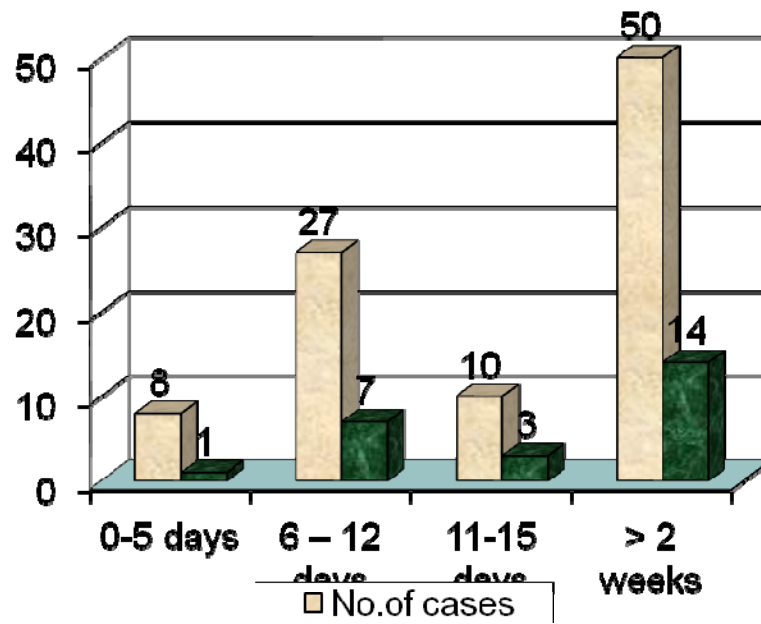

**Table –XIII**

**NUMBER OF PERFORATIONS**

|          | No.of cases | Death | %    |
|----------|-------------|-------|------|
| Single   | 48          | 12    | 25%  |
| Multiple | 2           | 2     | 100% |

## **DISCUSSION**

In our study of fifty cases of typhoid ileal perforation, we found that typhoid perforation occurs in both sexes & in our study males predominated. Perforation occurred in all age groups mainly third and fourth decade. Youngest patient in our study was 15 years & oldest was 72 years. Findings were similar to other studies, male predominance may be related to increased risk of exposure to infection. In all cases perforation was diagnosed either clinically or radiologically. Typhoid etiology was proved retrospectively by blood culture or widal test or histopathological examination.

In all cases duration of disease and clinical features were recorded. Important investigations done were X ray chest erect for diagnosing pneumoperitoneum & blood culture, widal reaction and HPE for evidence of typhoid etiology. Positive blood cultures seen mainly in first week of infection, as the typhoid perforation occur in second to third week the blood cultures will be usually negative. Moreover blood cultures are affected by prior antibiotic treatment in early course of disease. Widal test was positive in more cases than blood culture in our study. Widal reaction was positive in

66%, blood culture positive in 32% and histopathological examination suggestive in 60% cases.

Ileal perforation leads to contamination of peritoneal cavity with intestinal secretions containing bacterial flora. This initiates catastrophic events leading to septicemia with multi organ failure which until stopped can be detrimental to the life of patient. The management of ileal perforation was controversial, HUCKSTEP recommended conservative approach whereas HOOK GUERRANS advocated operative approach. At laparotomy ileal perforations were rarely found to be sealed or covered up with omentum. So if the patient is fit for laparotomy, surgical management is always better than conservative approach.

In our study we found that in case of single uncomplicated ileal perforation simple closure suffices. In case of multiple perforations resection of affected segment and end to end anastomosis is required. But in those who are not fit for laparotomy, can be managed by bilateral flank drain. Majority of perforations were limited to distal 25cm segment of ileum in our study. Multiple perforations carry poor prognosis comparing to solitary perforation.

Management of post operative complication is another important aspect. Majority had toxemia & sepsis (40%) in our study. Other complications were wound dehiscence, paralytic ileus, respiratory, fecal fistula etc. Two cases presented with intestinal obstruction as delayed complication. Incidence of complications in our study was comparable to other series like Mock C.N(1992), Kuruvilla(1978), Chauhan(1982) and Mulligan(1972).

Perforations close to ileocaecal junction had higher mortality. Perforations found within 25cm from ileocaecal junction had 29.63% mortality, whereas 30% mortality observed in those perforations found beyond 25cm. Similarly multiple perforations carried poor prognosis in comparison with solitary perforations.

Mortality rate increased with increase in perforation-surgery interval, in our study 8.33% mortality seen when interval was <24 hours, 16.67% when interval was 24-48 hours whereas 71.43% when interval was >96 hours.

Electrolyte imbalance especially Hypokalemia carries poor prognosis. Mortality of 57.14% was seen in those with

hypokalemia comparing to those with normal potassium levels (16.67%).

Mortality was found to be higher in those who presented late in their disease course. In those presented in first week of illness mortality was 12.25%, 15% in those presented in second week of illness whereas it is 60% in those presented late (> 2weeks).

Resection and anastomosis carried higher death rate (36.36%) and simple closure of perforation carried 22.85% mortality. Flank drainage had highest mortality (50%).

In our study Toxemia was most common cause of death accounting 64.29% mortality. Circulatory failure and respiratory complications were major cause of death in remaining patients.

## **SUMMARY**

In our study of fifty cases of Typhoid ileal perforation, 33 cases were males (66%) & 17 cases were females (34%). 56 % cases were belonged to third and fourth decade. All cases were subjected for Widal test which was positive in 33 cases (66%) & Blood culture was positive for *S.typhi* in 16 cases (32%). In all cases, HPE of ulcer done and it was positive in 30 cases (60%). 45 cases presented during first two weeks of disease course and appear to have good prognosis with mortality of 24.44%.

46 cases underwent operative procedures, among which 35 cases (70%) were treated with simple closure of perforation. 11 cases were treated with Resection and end to end anastomosis with mortality of 36.36%. In 4 cases blind flank drainage was done who were unfit for laparotomy with mortality rate of 50%.

27 cases were having perforation in distal ileum 25 cm from ileocaecal junction. 20 cases were having perforation in ileum 25-50 cm from ileocaecal junction. Perforation site beyond 50 cm from ileocecal junction were having good prognosis.

Sepsis was the most common complication (40%) in our studies. 20% cases developed post operative paralytic ileus & 14% developed respiratory complications. All patients were followed up for 6 months, 2 patients developed intestinal obstruction who were treated conservatively.

Those with multiple perforations had higher mortality than single perforation. Similarly electrolyte imbalance mainly hypokalemia carried poor prognosis.

Out of fifty cases 14 patients succumb to death, overall mortality was 28%. There was sharp increase in mortality with increase in duration between onset of perforation and surgery. Mortality rate was 8.33% for those with perforation-surgery interval 24 hours where as mortality rate was 71.43% for those with perforation-surgery interval above 96 hours. Most common cause of death in our study was Toxemia (64.29%).

## CONCLUSION

1. Typhoid ileal perforation occurs more commonly in males than females, more common in 2-4<sup>th</sup> decade.
2. Early surgical intervention carries good prognosis.
3. Patients with ileal perforation during the first two weeks of typhoid illness appear to have a better prognosis.
4. Blind drainage may help in those patients, who are not fit for major surgery.
5. Resection is necessary if there are multiple perforations and has equally good prognosis is simple closure.
6. There is a close association of low potassium with the prognosis. Those having hypokalemia carry poor prognosis.



## **BIBLIOGRAPHY**

1. Kuruvilla .M.J. F.R.C.S Role of resection in typhoid perforation Ann. R.Coll.Surg.Eng.Vol-60 1978.
2. Purohit P.G Surgical treatment of typhoid perforation. Indian J.Surg.40, 227-238. 1978.
3. Sabiston D. C. Text book of Surgery, 1972 : P 784.
4. Archampong E.Q. (1969) Operative treatment of typhoid perforation of the bowel Br.Med. J . 273-276.
5. Archampong E.Q. (1966) Typhoid perforation of the bowel a suggestion of the complacency. Ghana.Med.J. 13.51-56.
6. Archampong E.Q. (1976) Typhoid ileal perforation. Br.J.Surg. Vol.63 (1976) 3171-321.
7. Huckstep R.L. 1960. Recent advances in the surgery of typhoid fever. Ann.R.Coll.Surg.Engl.26,207-230.
8. Olurin .E.O. Ajay .O.O and Bohrer .S.P 1972 Typhoid perforations of the ileum. J.R.Coll. Surg.Edinb 17:353-363.
9. Mulligan .T.O Treatment of typhoid perforations of ileum. J.R.Coll.Surg.Edinb 17: 353-363.

10. Venkataramani sitaram M.C C.M.C Vellore. Typhoid ileal perforation a retrospective study, Ann.R.Coll.Surg.Eng Nov 1990.Vol 72, no6.
11. Dawkson .J.H. Surgical management of typhoid ileal perforation. Ann.Surg 1970;36:620-622.
12. Rains A.J.H and Retchie H.G Surgical complication of typhoid and paratyphoid in Bailey and Love's short practice of surgery 17<sup>th</sup> edition. London H.K. Lewis 1977:979.
13. Prasad .P.B. Choudry & Omprakash, Typhoid perforation treated by closure. J.Ind.Med.Asso 65, 297-299.
14. Bansali and S.K.Gastrointestinal perforations, a clinical study of 96 cases. J Post Grad.Med 1967:13 1-1.
15. Forest C.Eggleston and Bannu Santoshi-Typhoid perforation-Choice of perforation closure. Br.J.Surg.Vol.68 1981 341-342.
16. Indian medical gazette Feb 1992 & March 1993.
17. M.K.Chouhan and S.K.Pandae(Rajasthan) Typhoid enteric perforation Br.J.Surg, Vol-69,1982, 173-175.

18. Kim.J.P O.H.S.K & Jarrett.F. Management of ileal perforation due to typhoid fever . Ann.Surg 1975:181:88-91.
19. Swadia N.D.,Trivedi.P.M & Thakker .A.M. The problem of enteric ileal perforation. Ind.J.Surg 1978,41,643-651.
20. Spray.G.Ezajy M.M & Rahim.N. 31 cases of ileal perforation due to typhoid. J.Chir(Paris) 1973:106:341-352.
21. Wardhan H. Ganagopathyay .A.K. singhal.G.d. Intestinal perforation Austr.J.1989 Apr 25(2) 99-100.
22. Richens J.Management of bowel perforation in typhoid fever. Trop.Dect.1991 oct 21(4) 149-152.
23. Welch T.P & Martin N.C. Surgical management of typhoid perforation Lancet 1975:1:1078-80.
24. Mock.C.N Amaral J. Visser.L.E. Improvement in survival from typhoid ileal perforation results of 221 operative cases. Ann.Surg 1992 Mar:215(3) 244-249.
25. Jemni .L, Mehdi.A, Chakroun.M, Chatti.N. Copmlications of typhoid fever. Med.Trop, Mar 1989 49(2) 189-191.

26. Kurlberg G, frisk.B: Factors reducing mortality in typhoid ileal perforation. Trans.R.Soc.Trop.Med.Hyg 1991.
27. Egglesten.F.C Santhoshi B & Singh.C.M. Typhoid perforation of the bowel in 78 cases.Ann.Surg1979:190:31-35.
28. Abdel Meneim R.I. Surgical management of typhoid perforation Lancet 1975:1:1078-80.
29. Schwartz principles of surgery 8<sup>th</sup> edition-2005.
30. Kaul.B.K. Operative management of typhoid perforations. Int.Surg 1975-60:407-410.
31. Sabiston 18<sup>th</sup> edition textbook of surgery, 2008.

## A STUDY OF TYPHOID ILEAL PERFORATION

HEMOGLOBIN  
RANDOM BLOOD SUGAR

BLOOD UREA  
SERUM CREATININE  
SERUM ELECTROLYTES- Na, k, Cl, HCO<sub>3</sub>  
URINE ANALYSIS  
WIDAL TEST  
BLOOD CULTURE

RADIOLOGICAL INVESTIGATIONS:

X-RAY ABDOMEN ERECT  
X-CHEST PA VIEW  
ULTRASOUND/ CT ABDOMEN

OPERATIVE FINDINGS :  
OPERATIVE PROCEDURE :  
POST OPERATIVE COMPLICATIONS:  
HPE REPORT :  
FOLLOW UP :

# ASTER CHART

| S.No. | Name          | Age | Sex | IP No. | Site of Perforation from ileocecal junction (cms) | Associated lesions  | Procedure             | Widal Test | Blood culture | HPE | Outcome | Complications |
|-------|---------------|-----|-----|--------|---|---------------------|-----------------------|------------|---------------|-----|---------|---------------|
| 1     | Perumal       | 41  | M   | 52189  | 30  |                     | Simple closure        | +          | +             | +   | Death   | ST            |
| 2     | Xavier        | 32  | M   | 7850   | 15  |                     | Simple closure        | +          | -             | +   | Survive | -             |
| 3     | Saraswathi    | 14  | F   | 52180  | 35  |                     | Resection anastomosis | -          | -             | -   | Death   | ST            |
| 4     | Ganesan       | 43  | M   | 67731  | 20  |                     | Simple closure        | +          | +             | -   | Survive | -             |
| 5     | Asha          | 32  | F   | 19851  | 15  |                     | Simple closure        | -          | -             | +   | Survive | P             |
| 6     | Chellapandi   | 51  | M   | 61218  | 20  |                     | Resection anastomosis | +          | +             | -   | Survive | A             |
| 7     | Balamurugan   | 44  | M   | 89516  | 15  |                     | Flank drain           | +          | -             | +   | Survive | ST            |
| 8     | Santhanam     | 32  | M   | 42154  | 15  |                     | Simple closure        | -          | -             | +   | Death   | SWT           |
| 9     | Chinnammal    | 22  | F   | 98776  | 15  | Ileocaecal strictue | Resection anastomosis | +          | -             | +   | Survive | A             |
| 10    | Chitra        | 25  | F   | 1854   | 55  |                     | Simple closure        | +          | -             | -   | Survive | P             |
| 11    | Durai pandi   | 53  | M   | 48912  | 20  |                     | Resection anastomosis | -          | +             | -   | Survive | F             |
| 12    | Ganesan       | 35  | M   | 81214  | 40  |                     | Simple closure        | +          | -             | +   | Survive | R             |
| 13    | Vasudevan     | 47  | M   | 7581   | 45  |                     | Flank drain           | -          | +             | +   | Death   | ST            |
| 14    | Latha         | 33  | F   | 48321  | 15  |                     | Simple closure        | +          | -             | -   | Survive | -             |
| 15    | Mohan         | 56  | M   | 32451  | 35  |                     | Simple closure        | -          | -             | +   | Death   | ST            |
| 16    | Anitha        | 26  | F   | 69821  | 15  |                     | Simple closure        | +          | -             | +   | Survive | -             |
| 17    | Alagar        | 31  | M   | 58710  | 30  |                     | Simple closure        | +          | +             | -   | Survive | P             |
| 18    | Pandi         | 61  | M   | 78004  | 15  |                     | Resection anastomosis | -          | -             | -   | Survive | F             |
| 19    | Ramya         | 37  | F   | 82510  | 20  |                     | Simple closure        | +          | -             | +   | Death   | P             |
| 20    | Vellaisamy    | 31  | M   | 7851   | 35  |                     | Simple closure        | -          | +             | +   | Survive | -             |
| 21    | Kalyani       | 23  | F   | 64501  | 40  |                     | Resection anastomosis | +          | -             | +   | Death   | ST            |
| 22    | Gowtham       | 55  | M   | 55231  | 30  |                     | Simple closure        | +          | -             | +   | Survive | S             |
| 23    | Chinnammal    | 32  | F   | 8942   | 35  |                     | Simple closure        | +          | +             | -   | Survive | -             |
| 24    | Satheeshkumar | 62  | M   | 98092  | 20  |                     | Resection anastomosis | -          | -             | -   | Death   | ST            |
| 25    | Rakkkammal    | 39  | F   | 1891   | 15  |                     | Simple closure        | +          | -             | +   | Survive | I             |
| 26    | Kannan        | 63  | M   | 45214  | 15  |                     | Simple closure        | +          | -             | +   | Survive | S             |
| 27    | Muthukrishnan | 48  | M   | 43211  | 45  |                     | Simple closure        | +          | -             | +   | Survive | ST            |
| 28    | Maheshwari    | 42  | F   | 51251  | 20  |                     | Simple closure        | +          | +             | +   | Survive | S             |
| 29    | Suresh        | 22  | M   | 40818  | 30  |                     | Simple closure        | +          | -             | -   | Survive | P             |
| 30    | Tamilmuthu    | 50  | M   | 88618  | 45  |                     | Simple closure        | -          | -             | -   | Death   | SWTF          |

|    |              |    |   |        |    |                        |                          |   |   |   |         |      |
|----|--------------|----|---|--------|----|------------------------|--------------------------|---|---|---|---------|------|
| 31 | Kandasamy    | 31 | M | 71251  | 35 |                        | Resection<br>anastomosis | + | + | + | Survive | P    |
| 32 | Senthilkumar | 28 | M | 42163  | 20 |                        | Simple closure           | - | + | - | Survive | S    |
| 33 | Pratheepa    | 24 | F | 31818  | 20 | Ileocaecal<br>strictue | Resection<br>anastomosis | + | - | + | Death   | R    |
| 34 | Kathiravan   | 37 | M | 98910  | 55 |                        | Flank drain              | + | - | + | Survive | ST   |
| 35 | Poongodi     | 33 | F | 87725  | 15 |                        | Simple closure           | - | - | - | Survive | P    |
| 36 | Bose         | 39 | M | 35441  | 20 |                        | Simple closure           | + | - | + | Survive | P    |
| 37 | Vasudevan    | 19 | M | 4089   | 15 |                        | Simple closure           | - | - | - | Survive | -    |
| 38 | Jeyapandi    | 54 | M | 92441  | 15 |                        | Simple closure           | + | - | + | Death   | R    |
| 39 | Bharathiraja | 26 | M | 450619 | 20 |                        | Simple closure           | + | - | - | Survive | ST   |
| 40 | Priya        | 25 | F | 42143  | 45 |                        | Simple closure           | - | + | - | Survive | -    |
| 41 | Pandi        | 36 | M | 4489   | 30 |                        | Resection<br>anastomosis | + | - | + | Survive | SWTI |
| 42 | Lakshmi      | 51 | F | 9180   | 15 |                        | Simple closure           | - | - | + | Survive | P    |
| 43 | Pappammal    | 44 | F | 94231  | 20 |                        | Simple closure           | + | - | - | Death   | ST   |
| 44 | Karuppasamy  | 27 | M | 54218  | 35 |                        | Simple closure           | + | + | + | Survive | R    |
| 45 | Mookkan      | 17 | M | 4877   | 15 | Ileocaecal<br>strictue | Resection<br>anastomosis | - | - | + | Survive | R    |
| 46 | Natarajan    | 33 | M | 70218  | 45 |                        | Flank drain              | - | - | - | Death   | ST   |
| 47 | Durai pandi  | 24 | M | 94781  | 55 |                        | Simple closure           | + | + | + | Survive | P    |
| 48 | Gomathi      | 36 | F | 34815  | 20 |                        | Simple closure           | + | - | - | Survive | R    |
| 49 | Mahalingam   | 72 | M | 52182  | 20 |                        | Simple closure           | + | + | + | Survive | R    |
| 50 | Aruna        | 43 | F | 87810  | 45 |                        | Simple closure           | + | + | + | Death   | ST   |



## **KEY TO MASTER CHART**

|          |          |                                  |
|----------|----------|----------------------------------|
| <b>T</b> | <b>-</b> | <b>TOXEMIA</b>                   |
| <b>S</b> | <b>-</b> | <b>SEPSIS</b>                    |
| <b>W</b> | <b>-</b> | <b>WOUND DEHISCENCE</b>          |
| <b>P</b> | <b>-</b> | <b>PARALYTIC ILEUS</b>           |
| <b>R</b> | <b>-</b> | <b>RESPIRATORY COMPLICATIONS</b> |
| <b>F</b> | <b>-</b> | <b>FEACAL FISTULA</b>            |
| <b>I</b> | <b>-</b> | <b>INTESTINAL OBSTRUCTION</b>    |