

# **CLINICAL STUDY ON DERMATOLOGICAL PRESENTATION IN 100 CASES OF HIV INFECTION**

**DISSERTATION**

**Submitted To the Tamilnadu Dr.M.G.R. Medical University In Partial  
Fulfilment Of The Requirements For The Award Of Degree Of**

**M.D. BRANCH XII A  
(Dermatology, Venereology and Leprosy)**

**DEPARTMENT OF DERMATOLOGY, VENEREOLOGY & LEPROSY  
COIMBATORE MEDICAL COLLEGE  
COIMBATORE-641014**



**THE TAMILNADU DR.M.G.R.MEDICAL UNIVERSITY  
CHENNAI – TAMILNADU**

**APRIL – 2011**

## **CERTIFICATE**

This is to certify that this dissertation entitled “**CLINICAL STUDY ON DERMATOLOGICAL PRESENTATION IN 100 CASES OF HIV INFECTION**” is a bonafide work done by **DR. LINCY C.F**, Post Graduate in M.D. Dermatology, Venereology and Leprosy, Coimbatore Medical College, Coimbatore- 641014, during the academic year 2009-2010. This work was done under my direct guidance and supervision and submitted for the M.D.BRANCH XII A examination in April 2011 to the Tamil Nadu Dr.M.G.R. Medical University, Chennai.

**Dr.R.VIMALA, M.D.**  
DEAN,  
Coimbatore Medical College,  
Coimbatore- 641014

**Dr.P.P. RAMASAMY, M.D., D.D.,**  
Professor and Head of the Department,  
Department of Dermatology & Leprosy,  
Coimbatore Medical College,  
Coimbatore - 641014

## **DECLARATION**

I **Dr.LINCY C.F**, solemnly declare that this dissertation titled **“CLINICAL STUDY ON DERMATOLOGICAL PRESENTATION IN 100 CASES OF HIV INFECTION”** is a bonafide work done by me at Coimbatore Medical College during 2009-2010 under the guidance and supervision of Prof. Dr.P.P.Ramasamy, M.D., D.D., Professor and Head, Department of Dermatology, Coimbatore Medical College, Coimbatore-641014.

This dissertation is submitted to The Tamilnadu Dr. M.G.R Medical University, towards partial fulfilment of requirement for the award of M.D. Degree in Dermatology, Venereology and Leprosy (Branch XII A).

Place: Coimbatore.

**DR. LINCY. C. F**

Date:

## **SPECIAL ACKNOWLEDGEMENT**

My sincere thanks to Dr.**R.VIMALA M.D.** DEAN, Coimbatore Medical College, Coimbatore, for allowing me to do this dissertation and utilize the institutional facilities.

My sincere gratitude to Dr.**A.MATHIVANAN M.S,DCH.**, Medical Superintendent, Coimbatore Medical College, Coimbatore, for allowing me to do this dissertation and utilize the institutional facilities.



## **ACKNOWLEDGEMENT**

I am gratefully indebted to **Dr..P.P Ramasamy M.D., D.D.,** Professor and Head, Department of Dermatology and Leprosy for his invaluable guidance, motivation and help throughout the study. I express my gratefulness to Associate Prof. **Dr.K.Kannaki, M.D.,D.D.,** Department of Dermatology for her constant motivation and guidance.

My sincere thanks to **Dr.Thilagavathy,M.D.,D.V.,** Professor and Head, Department of Venereology, for her help and suggestions and to my former Professor **Dr.G.Srinivasan M.D.,D.V.,** for his advice. I would like to express my sincere and heartfelt gratitude to **Dr.K.Mahadevan, M.D., D.V.,** Reader, Department of Venereology for his kind help.

I wish to thank former Asst. Prof. **Dr.R.Muthukumaran, M.D.,** Tutor in Leprosy for his constant support and motivation.

I thank **Dr.M.Revathy, M.D.,** Asst. Professor, Department of Dermatology for her benevolent help and support.

I am very grateful to **Dr.B.Eswaramurthi, M.D.,** Asst.Professor, Department of Dermatology for his invaluable guidance and help.

I am also thankful to **Dr.R.Madhavan M.D.**, Asst.Professor, for his continuing guidance and support.

I am also thankful to **Dr.N.Kurinjpriya M.D.**, Tutor in leprosy for her support.

I am also grateful to ART Medical officers for their kind support and timely help.

I am also grateful to my colleagues and paramedical workers for the support and timely help.

A special mention of thanks to the patients for their co-operation without whom this study would not have been possible.

## **CONTENTS**

<b>SL NO.</b>	<b>TITLE</b>	<b>PAGE NO</b>
<b>1.</b>	<b>INTRODUCTION</b>	<b>1</b>
<b>2.</b>	<b>LITERATURE REVIEW</b>	<b>3</b>
<b>3.</b>	<b>AIM OF STUDY</b>	<b>43</b>
<b>4.</b>	<b>MATERIALS AND METHODS</b>	<b>44</b>
<b>5.</b>	<b>OBSERVATIONS AND RESULTS</b>	<b>46</b>
<b>6.</b>	<b>DISCUSSION</b>	<b>63</b>
<b>7.</b>	<b>CONCLUSION</b>	<b>67</b>
	<b>BIBLIOGRAPHY</b>	
	<b>PROFORMA</b>	
	<b>ABBREVIATIONS</b>	
	<b>MASTER CHART</b>	
	<b>KEY TO MASTER CHART</b>	

---

---

# *Introduction*

---

---

## **INTRODUCTION**

Acquired immunodeficiency syndrome (AIDS) was recognized as a new disease for the first time in 1981.<sup>1</sup> AIDS was recognized because in March 1981 eight cases of more aggressive form of Kaposi's Sarcoma had occurred amongst young gay men in New York and at the same time there was an increase in the number of cases of Pneumocystis Carinii pneumonia (PCP) in both California and New York.<sup>2, 3</sup> Despite the development of laboratory methods, dermatological symptoms were in the past and still are the basic indicators of presence and physical course of the disease; human immunodeficiency virus (HIV) infection and AIDS are frequently related to a wide range of skin and mucosal manifestations.<sup>1</sup> This ranges from macular, roseola like rash in the acute seroconversion syndrome to the extensive end-stage Kaposi's Sarcoma.<sup>4</sup>

In primary HIV infection manifestations like fever, joint pain and night sweats are non specific for identifying acute seroconversion, because in developing countries where other endemic diseases with similar complaints are common.<sup>5, 6</sup> In the developed countries, primary HIV-1 infection is estimated to be symptomatic in up to 80% of cases [Acute retroviral syndrome (ARS)]<sup>7</sup> with the advent of Highly Active Anti Retroviral Therapy, the course of HIV/AIDS has been significantly changed.

In this study an attempt is made to find out the various dermatological manifestations associated with HIV/AIDS and to identify the most common predictor of HIV/AIDS in this part of the country.

---

---

# *Literature Review*

---

---

## **LITERATURE REVIEW**

### **Epidemiology of HIV/AIDS:**

Ever since its recognition in 1981, HIV/AIDS Continues to ravage all the continents of the world.<sup>8</sup> More than 25 million people have died of AIDS since 1981.<sup>9</sup>

### **World Wide Statistics:**

At the end of 2008, women accounted for 50% of all adults living with HIV worldwide. Africa has over 14 million AIDS orphans. The number of people living with HIV has risen from around 8 million in 1990 to 33 million today, and is still growing. Around 67% of people living with HIV/AIDS are in Sub Saharan Africa. In developing and transitional countries, 9.5 million people are in immediate need of life saving AIDS drugs; of these only 4 million (42%) are receiving the drugs.<sup>9</sup>



**TABLE 1**

**Worldwide statistics of people living with HIV/AIDS**

<b>People Living with HIV/AIDS in 2008</b>	<b>Estimate (million)</b>
Adults	31.3
Women	15.7
Children	2.1

**TABLE 2**

**World HIV/AIDS statistics**



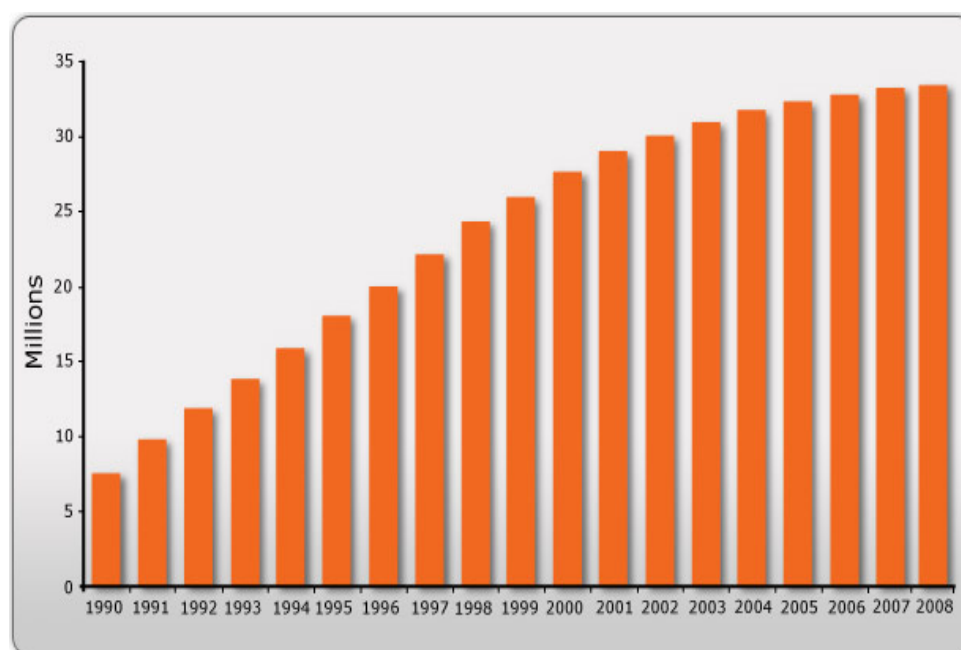

**European HIV and AIDS statistics:**

According to UNAIDS estimates, around 2.3 million people were living with HIV in Europe at the end of 2008.<sup>10</sup> The number of AIDS cases per million populations has declined slightly in western and central Europe, as a result of the widespread availability of antiretroviral drugs in this region.<sup>11</sup>

**South Africa National HIV survey 2008:**

10.9% of all South Africans over 2 years old were living with HIV in 2008. Among females, HIV prevalence is highest in those between 25 and 29 years old; among males, the peak is in the group aged 30-34 years<sup>12</sup>. Antenatal surveillance is internationally recognized as the most useful way of assessing HIV prevalence among women aged 15-19 years old, for which the antenatal survey produce a rate much higher than the household survey (15.9% compared to 9.4%).<sup>13</sup>

**Sub-Saharan Africa HIV and AIDS Statistics:**

An estimated 22.4 million adults and children were living with HIV in Sub-Saharan Africa at the end of 2008. During that year an estimated 1.4 million Africans died from AIDS. Around 14.1 million children have lost one or both parents in the epidemic, and in 2008 an estimated 1.8 million children were living with HIV.<sup>14</sup>

**India HIV and AIDS statistics:**

India has a population of one billion, around half of whom are adults in the sexually active age group. The first AIDS case in India was detected in 1986<sup>15</sup>, and since then HIV infection has been reported in all states and union territories. The highest HIV prevalence rates are found in Andhra Pradesh, Maharashtra, Tamil Nadu and Karnataka in the south and Manipur and Nagaland in the North-East. In the south states, HIV is primarily spread through heterosexual contacts. Infections in north-east are mainly found among injecting drug users (IDUs) and sex workers<sup>16</sup>. The average HIV prevalence among women attending antenatal clinics in India is 0.48% much higher rates found among people attending STD clinics, female sex workers (5.1%), Injecting drug users (7.2%) and men who have sex with men (7.4%)<sup>17</sup>

Antiretroviral drugs (ARVs) which can significantly delay the progression from HIV to AIDS have been available in developed countries since 1996. In India an estimated 300,000 people were receiving free ARVs by January 2010. This represents less than half of those estimated to be in antiretroviral treatment in India.<sup>18</sup>

## **HIV TRANSMISSION**

The primary routes of transmission are through sexual intercourse, vertically from mother to infant during pregnancy or early infancy, percutaneous exposure and exposure to infected blood and its products<sup>29</sup>.

### **SEXUAL TRANSMISSION:**

Sexual transmission of HIV infection can occur following vaginal and anal intercourse, and also through oral sex. Male to female HIV transmission is twice as effective as female to male transmission<sup>19</sup>. The risk of male to female of HIV transmission during a single genital exposure has been calculated as less than 0.2%<sup>20</sup>. The risk of male to male transmission per episode of unprotected anal intercourse has been estimated to between 0.3% and 10%.<sup>21</sup>

### **MOTHER TO CHILD TRANSMISSION (MTCT)**

HIV infection from an HIV positive mother to her child can occur during pregnancy, delivery or breast feeding<sup>22</sup>.

Without treatment around 15-30% of babies born to HIV positive women become infected with HIV during pregnancy and delivery<sup>23</sup>. A further 5-20% becomes infected through breast feeding<sup>24</sup>. In 2009, an estimated 4, 30,000 children become newly infected with, the majority of them through MTCT.<sup>22</sup>

The risk associated with prenatal transmission of HIV-1 are multifactorial. Known risk factors include high maternal plasma viremia, advanced clinical HIV-1 diseases, reduced maternal immunocompetence, vaginal delivery and a lengthy interval between rupture of the amniotic membrane and delivery.<sup>23</sup> In addition, exposure to maternal blood, presence of ulcerative genital infection in maternal vaginal tract at the time of delivery, illicit drug use during pregnancy, prematurity and low birth weight have all been associated with increased mother to child transmission.<sup>25</sup>

There is evidence suggesting that pregnancy also favours the progression of the HIV disease in the mother. The most important determinant is the viral load present in the mother.<sup>26</sup>

### **BLOOD – BORN TRANSMISSION OF HIV:**

There is approximately a 90% risk of transmission of HIV to a recipient if the blood is donated during the window period. Donor screening and HIV testing of donors can prevent HIV transmission through blood and blood products.<sup>29</sup>

### **OCCUPATIONAL EXPOSURE:**

The risk of HIV infection from a single percutaneous exposure is estimated to be approximately 0.3%. The risk of transmission following exposure to intact mucosa and skin is postulated to be considerably less.<sup>27</sup>

## **ORGAN AND TISSUE DONATION:**

HIV transmission can occur following the transplantation of human organs or following bone marrow transplantation from infected donors.<sup>28</sup>

## **STAGES OF HIV INFECTION:**

The HIV infected person will progress more or less sequentially through a series of characteristic clinical stages with the progressive depletion of CD<sub>4</sub><sup>+</sup> lymphocytes counts.<sup>30</sup>

The HIV Infection can be divided into four stages

1. Acute seroconversion illness or primary HIV infection
2. Asymptomatic stage of HIV infection
3. Late symptomatic stage of HIV infection.
4. Late Symptomatic and advanced stage of HIV infection (AIDS)

### **STAGE 1: PRIMARY HIV INFECTION**

Primary infection is also called the seroconversion illness or acute HIV infection.<sup>30</sup> However 30% - 50% of individuals present with mononucleosis like illness within 2 -6 week of exposure,<sup>31</sup> resolves within 2 weeks. Transient CD<sub>4</sub><sup>+</sup> lymphopaenia has been seen in the few patients studies.<sup>32</sup> It has been observed that a longer duration of symptomatic seroconversion is associated with more rapid progression of the disease.<sup>33, 34</sup> This being a stage of acute viremia, high levels of circulating free virions can be detected by RT- PCR.<sup>34</sup> The tests for HIV antibodies are negative in

this stage.<sup>30</sup> A seroconversion illness associated with HIV – 2 infections has been reported.<sup>35</sup>

## **STAGE 2: ASYMPTOMATIC STAGE OF HIV INFECTION:**

Duration varies from 6 months to 15 years.<sup>31</sup>

During this stage patient is asymptomatic and generally has no findings on physical examination except for persistent generalized lymphadenopathy (PGL) in some cases.<sup>36</sup> Occasionally people may experience headaches, which can be recurrent or chronic debilitating in nature.<sup>37</sup> The rate of decline of the CD<sub>4</sub> cell count has been estimated as 84 cells per year for the first 4 years after seroconversion.<sup>38</sup>

## **STAGE 3: EARLY SYMPTOMATIC STAGE OF HIV INFECTION:**

Using statistical models, it has been projected that 76% of HIV infected people will develop late symptomatic diseases by the year 16 of infection.<sup>39</sup> The rate of HIV 1 disease progression has been estimated to be 3 to 4 times greater than that of HIV 2.<sup>40</sup> Though in the early stage of HIV disease, the levels of virus detectable in the peripheral blood often remain low.<sup>30</sup> However this masks every rapid rate of virus production and destruction in lymphoid tissue.<sup>41</sup>

Anergy to skin testing increases as the CD4+ count falls below 400/ $\mu$ l with obvious implications for tuberculosis screening.<sup>30</sup> Common episodic

conditions during this stage of disease include Herpes zoster, Candidiasis, Seborrhoeic dermatitis, skin and nail infections like impetigo, folliculitis, fungal intertrigo and paronychia along with bacterial infection like pneumonia, bronchitis and sinusitis.<sup>30</sup>

Recurrent Herpes zoster is one of the earliest manifestation of symptomatic disease. Oral candidiasis and Oral hairy leukoplakia (OHL) also occur in Stage 3 of HIV<sup>30</sup>. In one study of cohorts of homosexual men, the 2 years progression of AIDS for men with Herpes zoster, Candidiasis, Oral hairy leukoplakia and constitutional symptoms were 25%, 39%, 42% and 100% respectively.<sup>42</sup>

#### **STAGE 4: LATE SYMPTOMATIC AND ADVANCED STAGES OF HIV INFECTION (AIDS)**

In the absence of treatment the HIV infection progress and the manifestation of late symptomatic disease typically appears in CD<sub>4</sub><sup>+</sup> count fall below 200/μl. In the absence of prophylaxis, *Pneumocystis carinii*, pneumonia (PCP) is the most common and life threatening infection<sup>30</sup>.

Crowe found that the order of appearance of opportunistic infection and malignancies during this stage was strongly correlated with the CD4<sup>+</sup> lymphocyte count<sup>43</sup>.



In advanced stage of HIV disease, where CD4+ cell counts have fallen below 50/μl, chorioretinitis, mycobacterium avium complex (MAC) and primary cerebral lymphoma may occur and HIV-1 associated dementia appears to progress more rapidly. Infections such as MAC, CMV, strongyloides stercoralis, herpes zoster or tuberculosis, that normally colonise superficially or are limited to an organ system or a local anatomic region, may invade other tissue or disseminate widely<sup>30</sup>. Several of these opportunistic diseases have been described in HIV-2 infected individuals.

#### **MUCO CUTANEOUS MANIFESTATIONS OF HIV INFECTION:**

Dermatological manifestations are seen at every stage of HIV infection and are often its presenting features<sup>44</sup>. The most common mucocutaneous lesions are oro-esophageal candidiasis, oral hairy leukoplakia, Kaposi's sarcoma, histoplasmosis, and, in Asia, *Penicillium marneffei* infection. Non-HIV-related skin lesions, such as psoriasis, seborrhoeic dermatitis, and nodular prurigo, may be the initial presentation among HIV infected patients attending outpatient clinics.<sup>45</sup>

#### **PATHOGENESIS**

Since HIV is not eliminated after primary infection, persistent virus replication occurs in lymphoid organs during the course of HIV infection.<sup>46</sup> Destruction of lymphoid tissue results in severe impairment of the ability to

maintain an effective on going HIV specific immune response and to generate immune response against new pathogens.<sup>47</sup> Epidermal Langerhans cells may become infected by HIV, and decreased Langerhans cell function could account for some of the cutaneous manifestations of HIV disease.<sup>46</sup>

**CUTANEOUS MANIFESTATIONS OF HIV**  
**CLASSIFICATION OF DERMATOSES IN HIV /AIDS:**  
**FUNGAL INFECTIONS**

*Candidiasis*

*Pityrosporum infection*

*Dermatophytosis*

*Cryptococcosis*

*Histoplasmosis*

*Penicilliosis*

*Aspergillosis.*

**VIRAL INFECTIONS**

*Herpes simplex infection*

*Varicella zoster infection*

*Epstein Barr virus infection*

*Cytomegalovirus infection*

*Human papilloma virus infection*

*Molluscum contagiosum*

*Hepatitis B and hepatitis C virus Infection*

**BACTERIAL INFECTIONS**

*Staphylococcal infections*

*Mycobacterial infections*

*Bacillary angiomatosis*

*Lymphogranuloma venereum*

*Syphilis*

*Chancroid*

**PARASITIC INFECTIONS**

*Scabies*

*Demodicidosis*

## **INFLAMMATORY DISORDERS**

*Seborrhoeic dermatitis*

*Psoriasis*

*Reiter's disease*

*Ichthyosiform dermatoses.*

*Papular and follicular eruption of HIV*

*Drug reaction*

## **NEOPLASIA**

*Kaposi sarcoma*

*Lymphoma*

Other cutaneous carcinomas

## **MISCELLANEOUS DERMATOSES**

*Hidradenitis suppurativa*

*Generalized hyper pigmentation*

*Insect bite reactions --- increased*

*Photosensitive eruptions*

## **HAIR CHANGES**

## **NAIL CHANGES**

## **CLASSIFICATION OF DERMATOSES IN HIV/ AIDS:**

### **FUNGAL INFECTIONS**

#### **Candidiasis**

**Candidiasis** or **thrush** is a fungal infection (mycosis) of any of the *Candida* species (all yeasts), of which *Candida albicans* is the most common.<sup>48, 49</sup> Mucocutaneous candidiasis occurs in 3 forms in persons with HIV infection: oropharyngeal, esophageal, and vulvovaginal disease. Oropharyngeal candidiasis (OPC) was among the initial manifestations of HIV-induced immunodeficiency to be recognized<sup>50,51</sup> and typically affects the majority of persons with advanced untreated HIV infection. Presenting months or years before more severe opportunistic illnesses, OPC may be a sentinel event indicating the presence or progression of HIV disease.<sup>52,53,54</sup> Although usually not associated with severe morbidity, OPC can be clinically significant. Severe OPC can interfere with the administration of medications and adequate nutritional intake, and may spread to the esophagus.<sup>55</sup> Esophageal candidiasis remains one of the most common opportunistic infections in countries where combination antiretroviral therapy (ART) is a routine part of the standard of care.<sup>56</sup> Vulvovaginal candidiasis is an important concern for women with HIV infection, although the relationship of vulvovaginal candidiasis to HIV infection remains unclear.<sup>57</sup> In resource-poor nations, mucocutaneous candidiasis is a formidable problem.<sup>58,59</sup> Despite the frequency of mucosal disease,

disseminated or invasive infections with *Candida* and related yeasts are surprisingly uncommon.

### **Pityrosporum infection**

*Malassezia furfur* has been linked to several skin diseases, including seborrheic dermatitis, folliculitis, pityriasis versicolor, and atopic dermatitis.<sup>60</sup> Seborrheic dermatitis is one of the earliest clinical markers of HIV infection.<sup>47</sup> *Pityrosporum* folliculitis (PF) is an inflammatory skin disorder that typically manifests as a pruritic, follicular papulopustular eruption distributed on the upper trunk of young to middle-aged adults. Weary et al first described *Pityrosporum* folliculitis in 1969, and, later in 1973.<sup>61</sup> *Pityrosporum* folliculitis is present on body locations in which *Malassezia* organisms are most abundant: back and chest, neck, shoulders, scalp.<sup>62</sup>

### **Dermatophytosis**

The dermatophyte infections that HIV-infected patients develop tend to be more severe, atypical and refractory to treatment.<sup>63</sup> Normally, these fungal infections remain superficial in the epidermis, but in HIV patients the infection can become invasive. The most common presentation of deep or locally invasive fungal infection is the eruption of nodules near the initial site of infection, but abscesses, mycetomas and atypical lesions are also possible. *T. rubrum* is most often the cause of this deeper infections.<sup>64</sup>

## **Cryptococcosis**

*Cryptococcus neoformans* is abundant in soil contaminated by pigeon droppings. Cryptococcosis is the most common cause of HIV-related meningitis in Central and Southern Africa, accounting for up to 40% of cases.<sup>65</sup> Pulmonary cryptococcosis is also being increasingly recognized with one study reporting 7% prevalence in a group of South African miners (HIV prevalence of 24%).<sup>66</sup> Secondary cutaneous infections occur in up to 15% of patients with disseminated cryptococcosis and often indicate a poor prognosis. Lesions usually begin as small papules that subsequently ulcerate, but may also present as abscesses, erythematous nodules, or cellulitis.<sup>67</sup>

## **Histoplasmosis**

Histoplasmosis is the most common of the endemic mycoses in patients with AIDS.<sup>68</sup> Disseminated histoplasmosis (DH) initially was reported in patients with AIDS in 1982.<sup>69</sup> In patients with advanced HIV infection, histoplasmosis almost always is manifested by signs of progressive disseminated disease, as opposed to the asymptomatic or limited pulmonary infection observed in the majority of healthy individuals exposed to *H.capsulatum*.<sup>70</sup> Histoplasmosis is common among AIDS patients because of their depressed immune system.<sup>71</sup> Skin manifestations are protean, ranging from papules to ulcers to erythema multiforme.<sup>72</sup>

## Penicilliosis

Penicilliosis is an infection caused by *Penicillium marneffei*, a dimorphic fungus endemic to Southeast Asia and the southern part of China.<sup>73</sup> Persons affected by penicilliosis usually have AIDS with low CD4+ lymphocyte count, typically <100 cells/ $\mu$ L. The average CD4+ count at presentation is 63.5 cells/ $\mu$ L.<sup>74, 75</sup> The most common presentation is disseminated infection manifested by fever, skin lesions, anemia, generalized lymphadenopathy, and hepatomegaly.<sup>74</sup> Patients with penicilliosis have a poor prognosis without treatment.<sup>74</sup> Skin lesions are present in approximately two third of cases and can be varied in appearance. Generalized papular eruptions, central umbilicated papules resembling those of molluscum contagiosum, acne like lesions and folliculitis all may occur. Skin lesions commonly occur on the face, trunk, and extremities. Pharyngeal and palatal lesions also can be seen.<sup>76</sup> Subcutaneous nodules occasionally can be seen.<sup>74</sup>



## **Aspergillosis**

Cutaneous *Aspergillosis* can occur as primary or secondary infection. Primary cutaneous aspergillosis is associated with local skin injury (from tape, intravenous catheter sites) and neutropenia. Lesions can appear as erythematous indurations with overlying pustules, hemorrhagic ulcers, or molluscum contagiosum-like lesions. Despite the severe immunosuppression that results from advanced HIV infection, there are relatively few cases of aspergillosis in patients with HIV disease.<sup>77</sup>

## **VIRAL INFECTIONS**

### **Herpes Simplex Infection**

Among HIV-1 infected individuals, HSV-1 and HSV-2 infections are common. In recent years, a number of studies have focused on the prevalence of HSV-2 among HIV-1 infected individuals, finding seroprevalence of 50-90% in some populations, significantly higher than among those without HIV-1.<sup>78</sup> HIV-1-infected persons, however, also can have frequent or persistent HSV lesions, often with extensive or deep ulcerations, particularly among those with low CD4+ count. In one study, the frequency of genital ulcer disease consistent with reactivation of genital herpes was found to increase in a stepwise fashion with declining CD4+ count.<sup>79</sup> Among HIV-1-infected persons, HSV mucosal shedding occurs

more frequently, and with higher quantity of HSV, among those with lower CD4+ counts.<sup>80, 81, 82</sup>

### **Varicella Zoster Infection**

Varicella zoster virus (VZV) infection is commonly seen early in the course of HIV infection, particularly in healthy-appearing individuals, before the onset of other symptoms.<sup>83,84,85,86,87</sup> Because most HIV-infected persons have had varicella previously, the initial manifestation of VZV infection is usually Herpes zoster. During the course of HIV disease, herpes zoster often precedes thrush and oral hairy leukoplakia by about one year.<sup>85</sup> Unlike zoster in individuals without HIV infection, this dermatomal eruption may be particularly bullous, hemorrhagic, necrotic, and painful in HIV-infected persons. The duration of blisters and crusts is usually 2 or 3 weeks. The approximate duration of significant pain is also 2 or 3 weeks. Necrotic lesions may last for up to 6 weeks and heal with severe scarring. This dermatomal scarring is characteristic of HIV-infected patients and should be sought when evaluating at-risk individuals.<sup>88</sup> Recurrences have been reported in up to 25% of African HIV-infected persons with herpes zoster.<sup>86</sup>

### **Epstein Barr Virus Infection**

It is a gamma herpesvirus, also called human herpesvirus 4.<sup>89,90</sup> Oral hairy leukoplakia is a hyperplastic EBV-induced mucocutaneous epithelial cell disease and the first pathologic manifestation attributable to replicative

EBV infection,<sup>91</sup> making the lesion unique in EBV biology. It is seen in up to 25% of homosexual men with AIDS but has been reported as well in other immunocompromised patients and, rarely, healthy individuals.<sup>91, 92</sup>

### **Cytomegalovirus Infection**

In humans it is commonly known as Human Herpesvirus<sup>93</sup>. Most healthy people who are infected by CMV after birth have no symptoms.<sup>93</sup> Some of them develop an infectious mononucleosis/glandular fever-like syndrome<sup>94</sup>.

### **Human Papilloma Virus Infection**

Superficial cutaneous infection with human papilloma virus (HPV) or warts, occurs with increased frequency in immunosuppressed patients. Lesions may be extensive and resistant to therapy. Condyloma acuminata are of special significance in persons with HIV infection. Cervical dysplasia and carcinoma are clearly associated with HPV infection.<sup>95</sup> Unfortunately, anorectal warts in HIV-infected men are difficult to eradicate.<sup>96</sup> Female HIV-infected patients must have regular gynaecological examinations and Papanicolaou (Pap) smears.<sup>97, 98</sup>

### **Molluscum Contagiosum**

Molluscum Contagiosum is characterised by a faint whitish core at the center of each papule, some of which may be slightly umbilicated.

Molluscum contagiosum occurs in approximately 10 to 20% of HIV-infected persons.<sup>83</sup> Early in the infection, the lesions are usually mild and localized to the groin or face. Once CD4 counts fall below 200, however, lesions tend to proliferate. They often number greater than 100 and may involve the face, trunk, and groin; there is a predilection for the eyelids.<sup>99</sup> Extensive molluscum contagiosum is a cutaneous marker of advanced HIV disease (CD4 < 50). At this stage, molluscum may extend onto mucosal surfaces of the lips or conjunctiva. Patients with advanced HIV disease are rarely cured of their molluscum. The finding of subclinical, microscopic infection in apparently normal skin may explain failure to cure patients.<sup>100</sup> Giant molluscum contagiosum should make one to suspect HIV disease.

### **Hepatitis B Virus Infection**

HBV is transmitted primarily through sexual contact and intra venous drug use, whereas perinatal and early childhood exposures are responsible for the majority of HBV transmission in high-prevalence countries. Although risk factors are similar, HBV is transmitted more efficiently than HIV.<sup>101, 102, 103</sup> Up to 90% of HIV-infected persons have at least one serum marker of previous exposure to HBV.<sup>104, 105</sup> And approximately 10% have evidence of chronic hepatitis B.<sup>106, 107, 108</sup>

## **Hepatitis C Virus Infection**

There are about 150 million chronic hepatitis C virus (HCV) carriers throughout the world, with an estimated global prevalence of 3% (range 0.1-5%).<sup>109</sup> Following exposure to HCV, approximately 85% of patients develop chronic infection.<sup>110, 111</sup> Co infection with HCV in HIV-infected individuals is common, presumably due to the shared route of transmission of these viruses. The prevalence of HCV infection among all HIV-infected individuals can be as high as 40% but this prevalence varies substantially among different risk groups.<sup>112</sup> The prevalence of HCV among intra venous drug users (IDUs) who are HIV infected is 50-90%.<sup>113,114,115,116,117</sup> In a large cohort of 3,048 HIV-infected subjects from the EuroSIDA study, 33% were HCV antibody positive and more than 75% of IDUs in this population were coinfectd.<sup>118</sup> However, the prevalence of HCV in HIV-infected men who have sex with men (MSM) is similar to that observed in HIV-negative homosexual males at 4-8%.<sup>115,119</sup> Although the rate of sexual transmission of HCV is low (<5%), this rate may be increased in the presence of HIV.

<sup>116,120,121,122,123</sup>

The rate of mother-to-infant transmission of HCV increases in the presence of HIV, presumably due to high levels of HCV viremia observed in co infected individual.<sup>124, 125,126</sup> HIV co infection has been associated with a

more rapid progression of liver disease as well as a higher prevalence of cirrhosis.<sup>115, 127,128,129</sup>

## **BACTERIAL INFECTIONS**

### **Staphylococcal Infections**

*Staphylococcus aureus* is the most common cutaneous bacterial infection in persons with HIV disease. Approximately 50% of HIV-infected persons are nasal carriers of *S. aureus*, explaining in part the high rate of infection.<sup>130, 131</sup> Infection with *S. aureus* may occur before any other signs or symptoms of HIV infection. Morphologic patterns that may occur include: bullous impetigo, ecthyma, folliculitis, hidradenitis-like plaques, abscesses, cellulitis, and pyomyositis.<sup>132</sup>

### **Bullous Impetigo**

Bullous impetigo is common in hot, humid weather, presenting as very superficial blisters or erosions, most commonly seen in the groin or axilla. Because the blisters are flaccid, they are short-lived; often only erosions or yellow crusts are present. These lesions closely mimic cutaneous candidiasis.<sup>133</sup>

### **Ecthyma**

Ecthyma is an eroded or superficially ulcerated lesion with an adherent crust. Under this crust is often a plane of purulent material teeming

with staphylococci. Removal of this crust is necessary to treat the lesion topically.

### **Folliculitis**

Folliculitis due to *S. aureus* occurs most commonly in the hairy areas of the trunk, groin, axilla, or face, especially in men who shave. Follicular pustules are the primary lesion. Often the follicular lesions of the trunk are intensely pruritic and may be mistaken for other pruritic dermatoses, such as scabies.<sup>133</sup> About 50% of HIV-infected persons with scabies have coexistent *S. aureus* folliculitis. Occasionally, follicular lesions extend more deeply, forming abscesses. Rarely, all follicles across several square centimeters are infected, forming a large, violaceous, hidradenitis-like plaque. The plaque may be studded with pustules and have deep tracts connecting infected follicles. These plaques may mimic Kaposi's Sarcoma, but overlying pustules are quite unusual in KS. Rarely, abscess of the muscle (pyomyositis) may occur.<sup>132, 133,134,135,136</sup>

### **Mycobacterial infections**

The World Health Organization (WHO) estimates that Tuberculosis is the cause of death for 13% of persons with AIDS.<sup>137</sup> Tuberculosis infection occurs when a susceptible person inhales droplet nuclei containing *Mycobacterium tuberculosis* organisms, generated when persons with pulmonary or laryngeal Tuberculosis disease cough, sneeze, shout, or sing

<sup>138</sup>. Persons with latent Tuberculosis infection are, by definition, asymptomatic. Among HIV-infected persons, the presentation of active TB disease is influenced by the degree of immunodeficiency.<sup>137,138</sup>

In addition, early after initiating ART in severely immunosuppressed patients, previously unrecognized subclinical TB can be unmasked by reconstitution of the immune system.<sup>139,140</sup> In HIV-infected patients without pronounced immunodeficiency (e.g., CD4<sup>+</sup> count >350 cells/μL), HIV-related TB clinically resembles TB among HIV-uninfected persons. The majority of patients have disease limited to the lungs, and common chest radiographic manifestations include upper lobe fibronodular infiltrates with or without cavitation<sup>141</sup>. However, extrapulmonary disease is more common in HIV-infected persons than in HIV-uninfected persons, regardless of CD4<sup>+</sup> counts, although clinical manifestations are not substantially different from those described in HIV-uninfected persons. TB must be ruled out in diseases of every organ<sup>142</sup>, but especially those related to CNS or meningeal symptoms in which early TB treatment is essential to improve the outcome.<sup>143, 144</sup>

In patients with CD4<sup>+</sup> count <200 cells/μL, Tuberculosis can be a severe systemic disease with high fevers, rapid progression, and sepsis syndrome.<sup>145</sup>



In patients with AIDS, however, the Mycobacterium avium complex (MAC) is one of the most common serious opportunistic infections (OIs). Among HIV-infected individuals, disseminated MAC historically has occurred almost exclusively in patients with a CD4 count <50 cells/ $\mu$ L.<sup>146, 147</sup> Colonization of the respiratory or gastrointestinal (GI) tract by MAC can occur without evident morbidity; however, MAC colonization of these sites indicates that patients are at increased risk for developing disseminated MAC infection.<sup>148</sup> Combination antiretroviral therapy (ART) has been associated with reduction in AIDS-related mortality, days of hospitalization, and the incidence of new OIs.<sup>149</sup> However, there have been numerous reports of aberrant clinical presentations of MAC since the introduction of combination ART.<sup>150, 151, 152, 153, 154, 155</sup>

### **Bacillary angiomatosis**

Bacillary angiomatosis (BA) is a disease characterized by unique vascular lesions caused by infection with small, gram-negative organisms of the genus *Bartonella*. Virtually all patients with this disease are infected with HIV1. A major challenge in the diagnosis of cutaneous BA is the diverse presentation of lesions.<sup>156, 157</sup> Skin lesions may be classified as predominantly cutaneous or subcutaneous.<sup>158</sup> Cutaneous lesions are often papular and red with a smooth or eroded surface,<sup>159, 160, 161, 162, 163, 164, 165, 166, 157, 167, 168, 169, 170, 171</sup> and papules may enlarge to

form large, pedunculated lesions.<sup>159,157,175</sup> These lesions have an obvious vascular appearance and an erythematous base and bleed profusely when traumatized. Other papular lesions and plaques may be dusky in colour, dry, scaly, and hyperkeratotic, with minimal clinical evidence of vascularity.<sup>156</sup> Cutaneous BA also may have the appearance of a cellulitic plaque; these cutaneous lesions often overlie osteolytic lesions.<sup>156, 162</sup> Dark-skinned patients may develop an indurated, hyper pigmented plaque that may be nearly black.<sup>176</sup> Cutaneous lesions may occur singly or number in the hundreds.<sup>157,159,164,175</sup>

Subcutaneous lesions may present as one or more deep nodules with flesh-colored<sup>157</sup> or erythematous overlying skin.<sup>176, 177</sup> Reports also describe presentation as a single, deep soft-tissue mass with normal-appearing overlying skin.<sup>156,178,179</sup>

### **Lymphogranuloma venereum**

Lymphogranuloma venereum (LGV) is caused by *Chlamydia trachomatis* serovars L1, L2, or L3.<sup>180</sup> The most common clinical manifestation of LGV among heterosexuals is tender inguinal and/or femoral lymphadenopathy that is typically unilateral. This infection is found most frequently in tropical and subtropical areas of the world.<sup>181</sup> The diagnosis is difficult to establish on clinical grounds alone and frequently relies upon

either serologic testing, culture, or more recently, nucleic acid amplification testing of direct specimens.<sup>182, 183</sup>

## **Syphilis**

Syphilis is the result of a bacterial infection of the genital tract by the bacterium *Treponema pallidum*. Most HIV-infected patients with *T pallidum* infection present with typical dermatologic clinical features of primary and secondary disease, such as chancres and diffuse maculopapular rashes.<sup>184, 185,</sup>

<sup>186, 187, 188</sup> Syphilis can present in one of four different stages: primary, secondary, latent, and tertiary.<sup>189</sup> Syphilis is associated with increased risk for HIV sexual acquisition and transmission.<sup>190, 191</sup> Early syphilis in HIV-infected persons may also cause a transient decrease in CD4+ count and increase in HIV viral load that improves with standard treatment regimens.<sup>192, 193, 194</sup>

## **Chancroid**

Chancroid, caused by infection with *Haemophilus ducreyi*, is characterised by ano-genital ulceration and lymphadenitis with progression to bubo formation. The incubation period for this disease is short, around 3–10 days, and the initial lesion is a papule that may progress to form an ulcer through an intermediate pustular stage.<sup>197</sup> In fact, HIV has been detected in chancroidal ulcers.<sup>195,196</sup>

## **PARASITIC INFECTIONS**

### **Scabies**

Scabies in HIV-infected persons usually presents with the typical pattern of pruritic papules with accentuation in the intertriginous areas, genitalia, and finger webs. With advancing immunosuppression, the infestation may exaggerate, becoming more widespread and refractory to treatment, and sparing the characteristic areas.<sup>198</sup> In rare cases, true crusted (Norwegian) scabies may occur in patients with advanced HIV disease. Norwegian scabies is nonpruritic and appears as thick crusts over some areas of the body. These crusts teem with mites and are highly contagious.<sup>199,</sup>

200,201,202

### **Demodicidosis**

Mites such as *Demodex folliculorum* and *D. Brevis* are natural host of the human pilosebaceous follicle and are responsible for skin disorders like , papular and pustular eruptions of the scalp, acne rosacea etc. . The highest concentration of the demodex is found in the cutaneous areas with more numerous sebaceous glands. Demodicidosis in patients infected with HIV is already reported in the relevant literature both in adults and in children.<sup>203</sup>

## **INFLAMMATORY DISODERS**

## **Seborrhoeic dermatitis**

Seborrhoeic dermatitis is a mild eruption, usually affecting the scalp and central areas of the face, which occurs in up to 5% of the non-HIV-infected population. Early in the HIV epidemic, many patients with symptomatic HIV disease had particularly severe seborrheic dermatitis. One study found an 83% point prevalence of seborrheic dermatitis associated with advanced HIV disease and a 42% point prevalence with symptomatic HIV disease.<sup>204</sup>

## **Psoriasis**

The clinical appearance of psoriasis is similar in HIV-infected and non-infected individuals. The incidence of severe involvement of the axillae and groin (sebopsoriasis), however, is increased in HIV-infected patients.<sup>205</sup> In addition, psoriatic erythroderma is not rare in these patients.<sup>206</sup> As in routine psoriasis, pruritus may be a serious problem for the HIV-infected patient with psoriasis. With scratching, secondary infection of excoriated psoriatic plaques with *S. aureus* may occur. Erythrodermic psoriasis in HIV-infected patients may be a sign of *S. aureus* septicemia, and the psoriasis may improve dramatically with only intravenous antibiotics.<sup>207</sup>

## **Reiter's disease**

Classic Reiter's disease consists of the triad of arthritis, conjunctivitis, and urethritis. Usually, symptoms of HIV infection and Reiter's disease

appear simultaneously or the HIV infection is symptomatic before the onset of Reiter's disease. Patients may initially present, however, with classic cutaneous lesions of RS before manifesting clinical symptoms of HIV infection.<sup>206, 208</sup>

### **Ichthyosiform dermatoses**

HIV-infected patients commonly complain of increasing dryness of the skin (xerosis).<sup>209,210</sup> Patients with an atopic diathesis (hay fever, asthma, or previous atopic dermatitis) are predisposed to this type of xerotic eczema. Dry and thickened skin, as is seen in acquired ichthyosis, is seen in patients with advanced HIV disease. Thickening of the palms and soles may be present as well.<sup>211,212</sup>

### **Papular and follicular eruption of HIV**

#### **Pruritic Papular Eruptions**

Pruritic papules are common in HIV infection<sup>213</sup> and are due to various causes. Reports describe *S. aureus* folliculitis, eosinophilic folliculitis, demodicidosis mites,<sup>214</sup> insect bite reactions, and granulomas with no identifiable infectious agent (e.g., granuloma annulare<sup>215</sup>) as causes of itching in the setting of HIV. We think there is no specific and unique "papular eruption of HIV infection." Most patients with this diagnosis have eosinophilic folliculitis<sup>216</sup>. Rarely, pruritus with no primary skin lesions may be the presenting sign of HIV disease.<sup>217</sup>

## **Eosinophilic Folliculitis of HIV Disease**

Bacteria do not cause all folliculitis in HIV-infected patients. Culture-negative folliculitis commonly reveals eosinophils on biopsy.<sup>218</sup> Cases in which the biopsy shows eosinophils within or around the follicle have been called eosinophilic folliculitis of HIV infection. This disorder typically occurs in HIV-infected persons with helper T cell counts below 200, so it is an important cutaneous marker of a specific stage of HIV disease. The eruption waxes and wanes. Intensely pruritic, edematous, urticarial papules and pustules appear in crops on the trunk or face or both. Cultures and histological examination for infectious agents are negative, but a relative peripheral eosinophilia may be present.<sup>219, 220</sup>

## **Drug reaction**

Trimethoprim Sulfamethoxazole is used frequently in managing PCP. The incidence of adverse reactions to the drug is very high; Most reactions occur in the second week of therapy and are typical maculopapular/morbilliform reactions. They begin in the groin and pressure areas and quickly generalize.<sup>221</sup> Other drug-induced hypersensitivity reactions in HIV-infected patients are urticarial reactions, exfoliative erythroderma, fixed-drug eruption, erythema multiforme, and toxic epidermal necrolysis. These reactions are most often due to antibiotics,

especially TMP-SMZ and the penicillins. These reactions may take up to 8 weeks to clear. Multiple sequential reactions are not unusual.<sup>222</sup>

## **NEOPLASIA**

### **Kaposi's sarcoma**

Kaposi's sarcoma (KS) is a neoplasm of endothelial cells involving the skin and, at times, other internal organs. KS is common among HIV-infected persons, but there is not an equal incidence in all risk groups. Most KS patients are homosexual men. In one series, 46% of homosexual men with advanced HIV disease had KS at the time of their initial diagnosis. The incidence in heterosexual injection drug users is only 3.8%.<sup>223</sup> Several homosexual men have been identified who developed KS but who are uninfected with HIV by all current testing methods.<sup>224</sup> These data support the involvement of a sexually transmitted infectious agent. Herpes virus 8 (HHV-8) has been associated with KS.<sup>225, 226,227,228,229,230,231</sup>

KS may affect any portion of the cutaneous surface. Initially, it appears as red-to-brown flat macules. Papules, nodules, and tumors may also be present or develop later. KS may affect mucosal surfaces and internal organs with or without involving the skin. Visceral involvement occurs in 72% of patients with advanced HIV disease and KS, most often affecting the gastrointestinal tract (50%), lymph nodes (50%), and lungs (37%).<sup>232</sup> The natural history of HIV-associated KS is not uniform, but the prognosis is



poor. The average survival of patients is 18 months.<sup>232</sup> Most individuals have generalized, slowly progressive disease; others have stable KS. Even more rarely, the disease may resolve spontaneously.<sup>233</sup> Poor prognostic findings include generalized disease and coexistent opportunistic infections; the latter are the most common cause of death.<sup>232</sup>

## **Lymphoma**

HIV-1-associated lymphoma was first incorporated into the U.S. Centers for Disease Control and Prevention's (CDC) case definition of AIDS in 1985.<sup>234,235</sup> Without effective antiretroviral therapy, it is estimated that 5-10% of all HIV-infected individuals will have lymphoma as either an initial or subsequent AIDS-defining condition.<sup>236</sup> A 1991 review<sup>237</sup> of 2,500 cases of HIV-1-associated lymphomas revealed that approximately 80% arose in the periphery (i.e., "systemic" lymphomas), and 20% arose in the central nervous system (CNS).<sup>238,239,240</sup> For HIV-1-associated systemic lymphomas, widespread disease involving extranodal sites is common.<sup>241, 242,243</sup>

## **Other cutaneous carcinomas**

Other cutaneous carcinomas are not unusual in HIV-infected patients. Fair-skinned patients with significant prior sun exposure are at risk for basal cell carcinomas (BCCs) and squamous cell carcinomas.<sup>244, 245,246</sup> BCCs commonly present on the back or chest as nonhealing scaly patches that may erode or bleed. Squamous cell carcinomas are associated with more sun exposure and are more common on the head and neck. Occasionally, HIV-

associated lymphoma of either T or B cells will present in the skin.<sup>246, 247,248,249</sup>

## **MISCELLANEOUS DERMATOSES**

### **Hidradenitis suppurativa**

Hidradenitis suppurativa (HS) is a disorder of the terminal follicular epithelium in the apocrine gland-bearing skin. It is characterized by comedo-like follicular occlusion, chronic relapsing inflammation, mucopurulent discharge, and progressive scarring.<sup>250</sup> The disease begins with the obstruction of the apocrine gland duct, resulting in the infection of the retained secretions.<sup>251</sup> Atypical sites were involved in HIV patients such as face, thighs which could be due to HIV-related immunosuppression. Etiology may also have an endocrinal component, and HIV-associated endocrinopathies may alter the course of the disease. Association of AIDS with a chronic skin condition like HS is a therapeutic challenge.<sup>252</sup>

### **Generalised hyper pigmentation**

Generalised hyper pigmentation and addisonian pigmentation, apparently independent of drug therapy have been reported in AIDS patients in southeast Asia.<sup>253,254</sup> Numerous factors are responsible, including drugs for treatment and prophylaxis, endocrine disturbances caused by HI, sun exposure and OIs.<sup>253</sup>

### **Insect bite reactions --- increased**

Urticarial pruritic papules are a common morphologic lesion in HIV-infected patients. In occasional patients, this lesion is associated with insect bites and is called papular urticaria. In HIV-infected patients in San Francisco, except for scabies mites, fleas most commonly cause papular urticaria. In the southern United States, mosquitoes may be the primary offender.<sup>255, 256</sup>

### **Photosensitive eruptions**

Reports rarely describe photosensitivity in HIV-infected persons.<sup>257</sup> Such reactions are not unusual, however. Erythematous patches and plaques appear during periods of increased sun exposure, primarily on exposed body parts, especially the dorsa of the hands, extensor forearms, side of the neck, and face. The photosensitivity is usually due to the shorter ultraviolet spectrum (UVB). Frequently prescribed photosensitizing medications (nonsteroidal anti-inflammatory drugs and TMP-SMZ) used in HIV-infected patients may play a role in their photosensitivity.<sup>88</sup>

### **HAIR CHANGES**

Severe tinea capitis with significant hair loss has been reported in several adult patients with AIDS<sup>258,259</sup>. Changes in hair length and consistency<sup>260,261</sup>, hypertrichosis of eyelashes and very long

eyelashes<sup>262,263</sup>, alopecia areata<sup>264,265</sup> and premature graying of the hair<sup>266,267</sup> have been reported in association with HIV infection.

## **NAIL CHANGES**

Diseases of the nail may be observed in up to 32% of patients.<sup>259</sup> Proximal subungual onychomycosis appear to be related to the effect of HIV infection on immune system.<sup>259, 268</sup> Others such as nail dyschromia are the result of antiretroviral therapy.<sup>259</sup>

## MAJOR MUCOCUTANEOUS FINDINGS IN INDIAN STUDIES

*Criton et al* studied the various mucocutaneous manifestations in HIV patients and found out that Generalised itching and dry skin is the commonest one followed by in order of frequency Lustreless hair, Hyper pigmented nail bed, Acne vulgaris, Oral candidiasis, Hyper pigmentation, Seborrhoea like lesions, Exaggerated insect bite reaction, Dermatophytosis and Viral infections.<sup>269</sup>

*Muhlemann et al* studied the various dermatological manifestations in HIV patients and found out that Extensive fungal infection is the most common, followed by Acneiform folliculitis, Seborrhoeic dermatitis, Axillary folliculitis, Kaposi's sarcoma, Xeroderma and Beard and neck impetigo. They concluded that chronic acneiform folliculitis, florid Beard and neck impetigo and fungal infections are early warning signs of AIDS.<sup>270</sup>

*Goodman et al* studied the various dermatological manifestations in HIV patients and found out that Candidiasis is the commonest one. The other manifestations are recorded in decreasing order Seborrhoeic dermatitis, Dermatophytosis, Xerosis/acquired ichthyosis, Herpes simplex, Molluscum contagiosum, Verrucae, Acne, Kaposi's sarcoma and Herpes zoster. They concluded that skin is the early and sensitive marker for the presence of clinically apparent HIV infection.<sup>271</sup>

***Matís et al*** studied the various mucocutaneous manifestations in HIV patients and found out that Onychomycosis is the commonest one followed by Seborrhoeic dermatitis, Oral hairy leukoplakia, Condyloma accuminata, Oral candidiasis, Herpes simplex, Molluscum contagiosum and Verruca vulgaris in decreasing order of frequency.<sup>272</sup>

***Valle*** studied the various dermatological manifestations in HIV patients and found out that Oral candidiasis is the commonest one, followed by Seborrhoeic dermatitis, Tinea interdigitale, Asteatosis, Infective eczematoid dermatitis, Warts, Acquired Ichthyosis and Herpes simplex. They found out that gradual worsening of seborrheic dermatitis paralleled the deterioration of the clinical condition and the development of acquired ichthyosis and gradual worsening of asteatosis was related to progression from ARC to AIDS.<sup>273</sup>

***Alesi et al*** studied the various mucocutaneous manifestations in HIV patients and found out that Seborrhoeic dermatitis is the commonest one, followed by Herpes simplex, Warts/ Condyloma accuminata, Oral hairy leukoplakia, Oral candidiasis, Folliculitis, Dermatophytosis, Kaposi's sarcoma and Herpes zoster in decreasing order of frequency. They concluded that Oral candidiasis and Herpes zoster are signs of transition to AIDS and Kaposi's sarcoma chronic Herpes simplex are classic signs of fully developed AIDS.<sup>274</sup>

***Kar et al*** studied the various mucocutaneous manifestations in HIV patients and found out that Oral thrush followed by Herpes zoster, Seborrhoeic dermatitis, Monilial balanoposthitis, Eosinophilic folliculitis and Dryness of the skin in decreasing order of frequency. They concluded that fungal or viral infections were the largest category of cutaneous disorders associated with HIV infection.<sup>275</sup>

***Kumarasamy et al*** studied the various mucocutaneous manifestations in HIV patients and found out that Oral candidiasis is the commonest finding. Other findings in the decreasing order of frequency are Multidermatomal Herpes zoster, Dermatophytosis, Genital herpes, Papular pruritic dermatitis, Staphylococcal infection, Oral hairy leukoplakia, Molluscum contagiosum, Genital warts and Scabies.<sup>276</sup>

***Jindal et al*** studied the various mucocutaneous manifestations in HIV patients and found out that Herpes zoster is the commonest one, followed by Mucocutaneous candidiasis, Dermatophytosis, Molluscum contagiosum, Scabies, Pyoderma, Venereal warts, Genital herpes, Chancroid, Candidal balanoposthitis, Herpes labialis, Seborrhoeic dermatitis, Pruritic papular eruptions, Mucosal lichen planus, Miliaria rubra, Lichen simplex chronicus and Drug rash.<sup>277</sup>

---

---

## *Aim of the Study*

---

---



## **AIM OF THE STUDY**

1. To collect data and analyze the dermatological presentations in HIV patients.
2. If the patients were on antiretroviral therapy to assess the frequency of specific dermatological diseases or adverse reactions to antiretroviral drugs.
3. To assess the common dermatological diseases in HIV patients.
4. To correlate the CD4<sup>+</sup> count at which usually each dermatological disease will occur.

---

---

# *Materials & Methods*

---

---

## **MATERIALS AND METHODS**

The study was conducted in Department of Dermatology, Venereology and Leprology, Coimbatore Medical College Hospital during the period May2009 to April 2010. All the patients attending the Dermatology outpatient department at Coimbatore Medical College Hospital were screened and HIV patients with Mucocutaneous manifestations were enrolled.

### **Inclusion criteria:**

All HIV patients attending the Skin and Venereology Department in Coimbatore medical college, age in between 18-55 years.

### **Exclusion criteria:**

1. Patients less than 18 years and more than 55 years.
2. Pregnant woman.

All the HIV patients with mucocutaneous manifestations were enrolled in a chronological order. For each patient name, age, sex, address, occupation and income etc noted. Complaints, duration, history of recurrences, history suggestive of risk to sexually transmitted infections, past history, family history and treatment history were also noted.

A thorough examination of both general and systemic carried out. Dermatological examination including the number, site, morphology and

distribution of primary and secondary lesions then examination of oral and genital mucosa, scalp, hair, nail, palms and soles carried out. Based on this patients were classified as having infective, inflammatory, neoplastic and other diseases.

Investigations like haemogram, blood sugar, blood VDRL, liver function test, urine examination, Mantoux test and CD4 count were done in all cases. Scraping for fungus, appropriate staining and biopsy were done in relevant cases.

All the patients were given symptomatic treatment. Details thus obtained were compiled, tabulated and statistically summarized.

---

---

# *Observations and Results*

---

---

## **OBSERVATIONS AND RESULTS**

After analyzing 100 HIV patients with mucocutaneous manifestations the following observations were made.

### **Sex incidence**

<b>Sex</b>	<b>Frequency</b>	<b>Percent</b>
Female	47	47
Male	53	53
<b>Total</b>	<b>100</b>	<b>100</b>

### **Graphical Representation of Sex Incidence:**

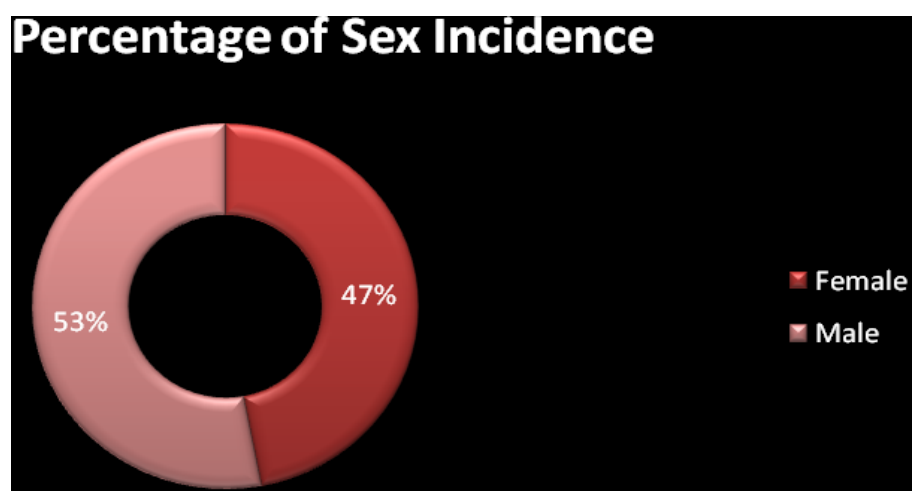

Out of 100 cases studied 57(57%) were males and 47(47%) were females. This indicates a male preponderance.

### Age incidence

Age	No. of Persons	Percentage
18-25	6	6
25-32	24	24
32-39	34	34
39-46	27	27
46-53	9	9
<b>Total</b>	<b>100</b>	<b>100</b>

### Graphical representation of Age incidence

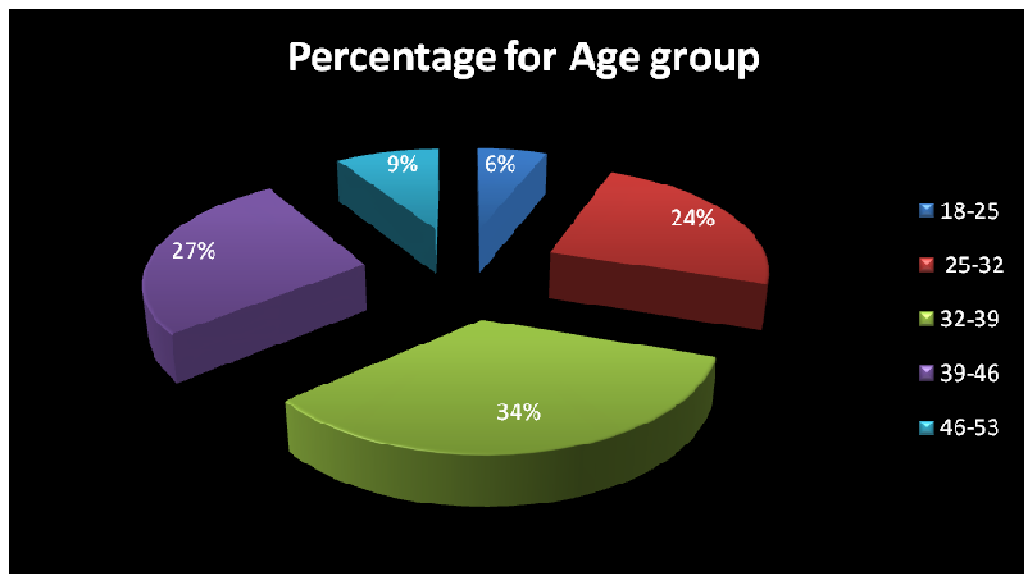

Maximum incidence was noted in the age group between 32-39 years (34%). Minimum incidence was noted in the age group between 18-25 years (6%).

### Incidence in Occupation

Occupation	No. of Persons	Percentage
Unskilled	42	42
Skilled	38	38
House wife	20	20
<b>Total</b>	<b>100</b>	<b>100</b>

### Graphical representation of Various Occupation



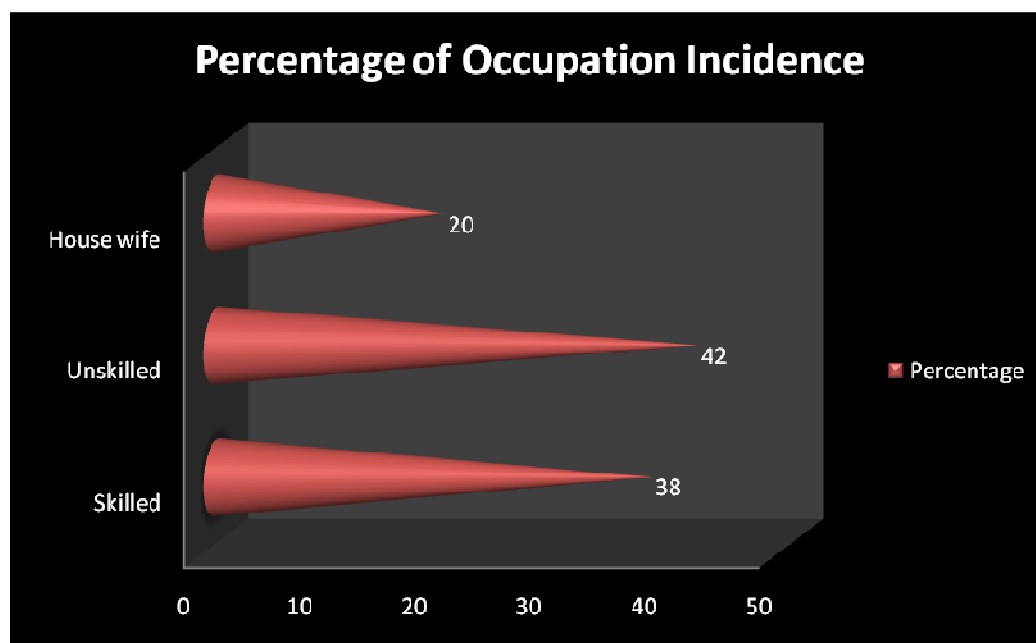

Out of the 100 cases studied, 42 (42%) were unskilled workers, 38(38%) were skilled workers and 20(20%) were house wife. Maximum incidence was observed in unskilled workers.



## Risk to STD

Category	Frequency	Percentage
PMC & EMC	32	32
EMC	18	18
Blood transfusion	13	13
Promiscuous	13	13
PMC	10	10
First husband	2	2
Homo sexual	1	1
I V drug	1	1
Denies	10	10
<b>Total</b>	<b>100</b>	<b>100</b>

## Graphical Representation for risk to STD

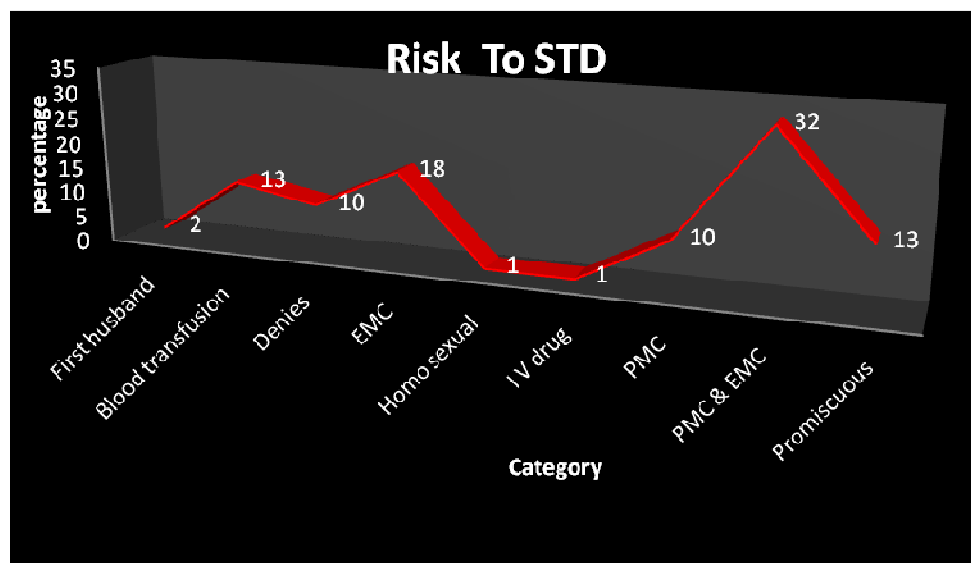

In 100 Patients observed 2% had received HIV from their first husband, 13% received infection through blood transfusion, 10% of them deny the fact that they had extra marital or premarital contact, 18% had extra marital contact, 1% had homosexual contact, 1% had Intravenous drug use, 10% had premarital contact, 32% had premarital contact and extra marital contact and 13% were promiscuous individuals.

## Skin Diseases in HIV Infected Patients

<b>Viral Infection</b>		
<b>Skin Disease</b>	<b>Frequency</b>	<b>Percentage</b>
HZ	13	13
H.Simplex	8	8
Verrruca Vulgaris	4	4
M.C	4	4
Chicken Pox	1	1
OHL	1	1
PR	1	1
<b>Fungal Infection</b>		
Dermatophyte	8	8
Candidiasis	7	7
T.V	1	1
<b>Bacterial Infection</b>		
Abscess	2	2
Folliculitis	1	1
Hansen's Disease	2	2
<b>Parasitic Infection</b>		
Scabies	1	1
<b>Inflammmatory Conditions</b>		
PPE	24	24
Psoriasis	3	3
Xerosis	4	4
Eczema	1	1
Nevirapine Rash	1	1
<b>Miscellaneous</b>		
Hidradenitis Suppurativa	2	2
Aphthous Ulcer	1	1
Pompholyx	1	1
PSE	2	2
AV	2	2
LP	2	2
Vitiligo	1	1
<b>Nail Changes</b>		
Long Melanonychia	2	2

## Graphical Representation for Skin Disease In HIV Infected Patients



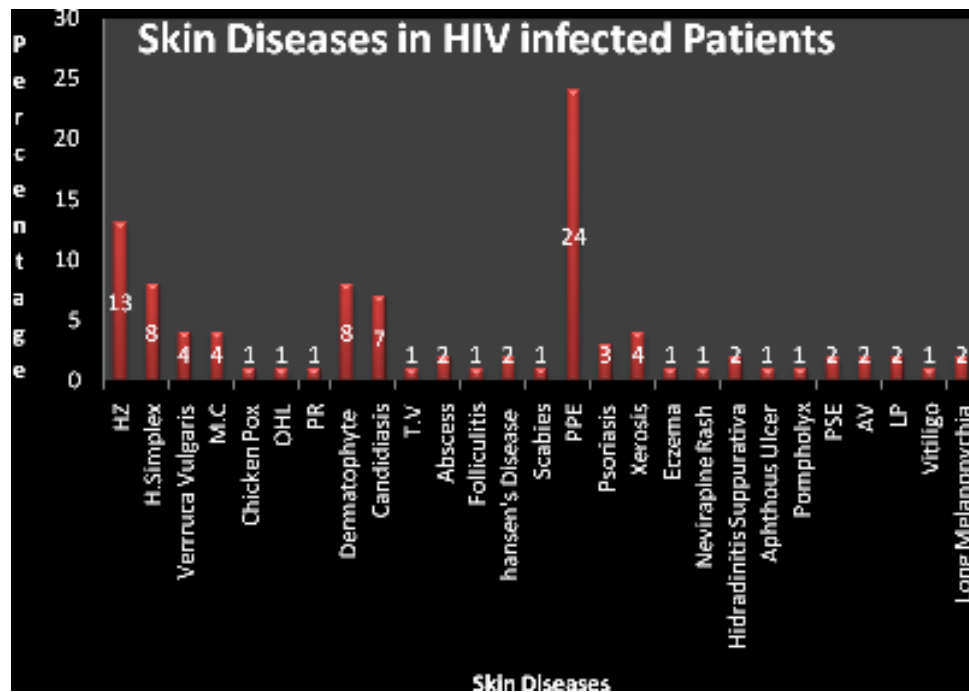

Out of the 100 cases studied Herpes zoster (13%) is the most common infectious disease and pruritic popular eruption (24%) is the most common non-infectious condition.

In 100 cases 13 cases were Herpes zoster (13%). Of which 8 cases were multidermatomal Herpes zoster. One case was associated with psoriasis. Next common viral infection is Herpes simplex, 8 cases (8%). Of which genital Herpes simplex was 5 cases and oral Herpes simplex was 3 cases. Extensive genital herpes was seen in 2 cases. There were 4 cases (4%) of Verruca vulgaris and 4 cases (4%) of Molluscum contagiosum. One case of Molluscum contagiosum was associated with plane wart. One case (1%)

was Oral hairy leukoplakia (OHL). There was one case (1%) of chicken pox. There was also one case (1%) of Pityriasis rosea.

Fungal infections are the next common infectious disease. Out of the 100 cases 8(8%) were Dermatophytic infection. There were 5 cases of Tinea corporis, 2 cases of Tinea unguium and one case of Tinea cruris. Candidiasis is the next common fungal infection. There were 7 cases (7%) of candidiasis. There were 4 of cases oral candidiasis, 2 cases of vulvo vaginal candidiasis and one case of oesophageal candidiasis. There was one case (1%) of Tinea versicolor.

Bacterial infections are the 3<sup>rd</sup> common infectious disease, 5 cases (5%). There were 2 cases of multiple skin abscess and one case of folliculitis. Also there were 2 cases of Hansen's disease, one case was Borderline Tuberculoid with type 1 lepra reaction and the other was Histoid Hansen.

Out of 100 cases there was only one case (1%) of scabies.

The most common skin condition is Pruritic papular eruption (PPE). There were 24 cases (24%) of Pruritic papular eruption. Out of this one case was associated with candidal intertrigo . Pruritic papular eruption was associated with oral candidiasis and seborrheic dermatitis in one case. There was one case associated with Tinea barbae. One was associated with OHL,

one with photosensitive eczema, one with melanonychia, one with melasma and one case with both melasma and melanonychia.

There were 4 cases (4%) of Xerosis. One was associated with asteatotic eczema and other one was with seborrheic dermatitis. There were 3 cases (3%) of Psoriasis. One case was associated with angular cheilitis. There were 2 cases of photosensitive eczema and one case of Pompholyx with Melasma. There was one case of Aphthous ulcer, one case of Eczema and one case of Nevirapine rash.

In miscellaneous conditions there were 2 cases (2%) of Hidradenitis suppurativa. Other conditions were 2 cases (2%) of Acne vulgaris, 2 cases of Lichen planus and one case of vitiligo.

## PAST HISTORY

Disease	Frequency	Percent
pulmonary TB	21	21
TB adinitis	2	2
DM	1	1
Typhoid	1	1
leprosy	1	1
HTN	1	1
None	73	73
<b>Total</b>	<b>100</b>	<b>100</b>

### Graphical Representation of Past history

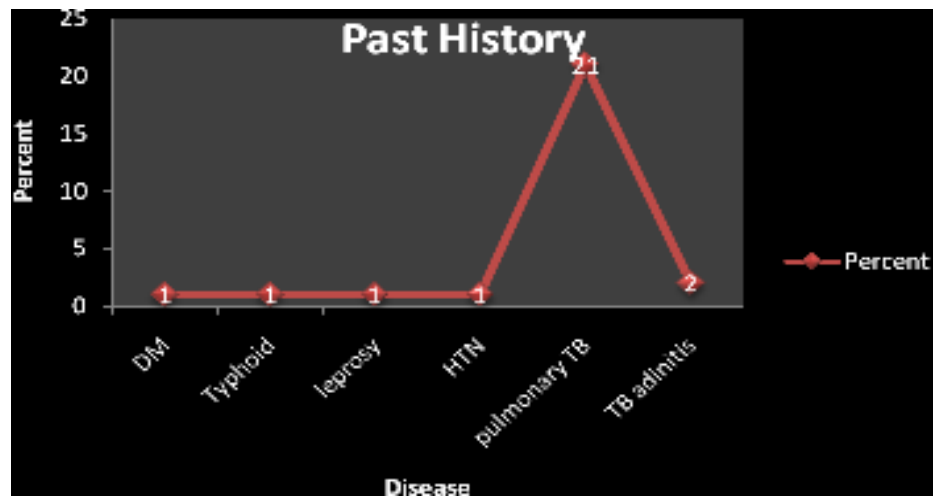

Out of the 100 cases 21(21%) had history of Pulmonary Tuberculosis. Two patients had history of tuberculous cervical lymphadenitis. One has Diabetes mellitus and one has Hypertension. History of Typhoid fever was recorded in one patient and one had history of Leprosy. Out of 100 73 cases (73%) had no history of any significant disease in past.

### **Treatment History**

<b>Category</b>	<b>Frequency</b>	<b>Percent</b>
ART	67	67
Not On ART	33	33
<b>Total</b>	<b>100</b>	<b>100</b>

### **Graphical Representation for Treatment History:**

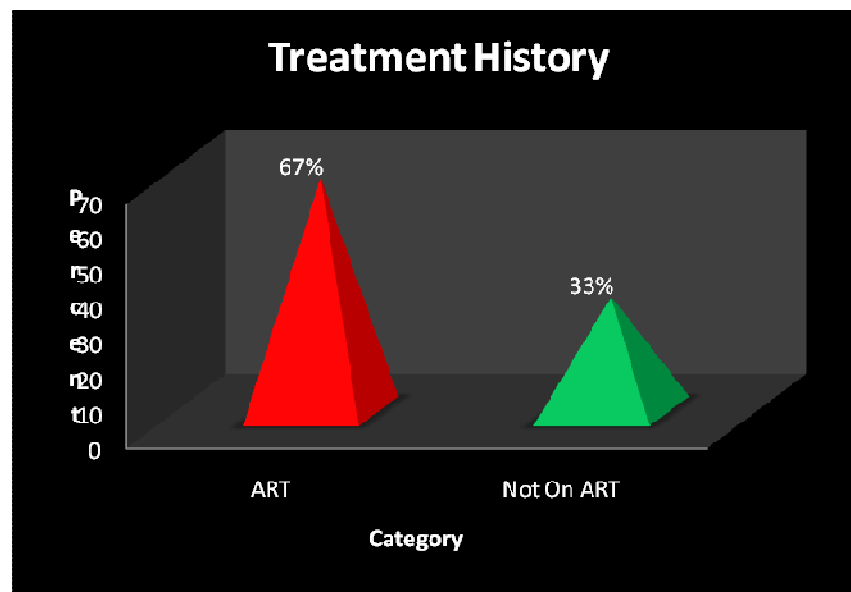

Out of the 100 patients 67(67%) was on ART and 33(33%) was not on ART.

## Family history

Family Details	Frequency	Percent
Spouse +ve	47	47
Spouse & children +ve	11	11
Spouse & children -ve	28	28
Children +ve	2	2
Unmarried	9	9
unknown	3	3
<b>Total</b>	<b>100</b>	<b>100</b>

## Graphical Representation for Family History



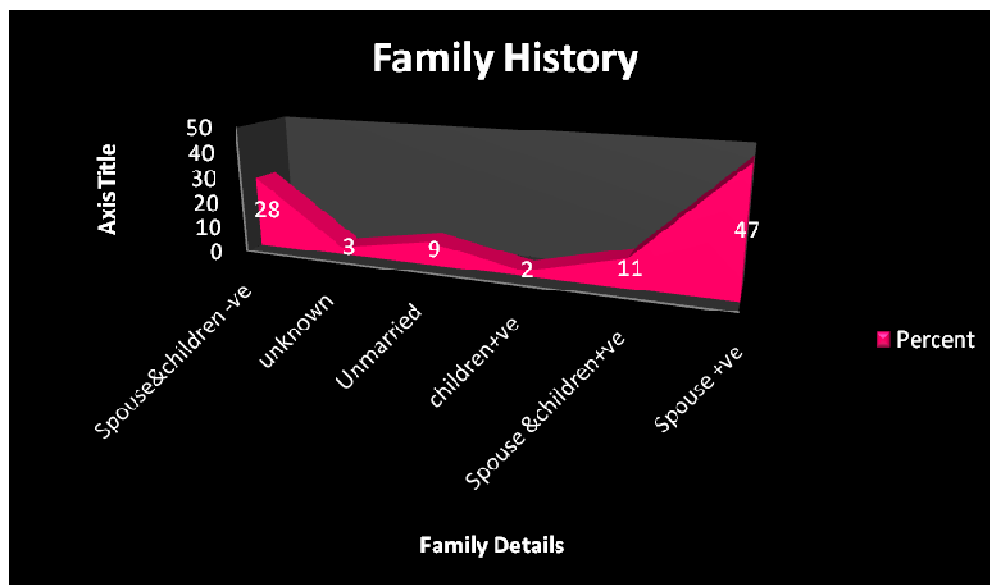

Out of the 100 patients spouse was HIV reactive in 47cases (47%). In 11 cases (11%) both spouse and children were HIV reactive. Only children were positive in 2 cases. Out of this 9 patients (9%) were unmarried. Both spouse and children were HIV nonreactive in 28 cases (28%).The status was unknown in 3 cases (3%).



## General Examination

Examination	Frequency	Percent
Normal	75	75
Pallor	25	25
<b>Total</b>	<b>100</b>	<b>100</b>

## Graphical Representation for General Examination



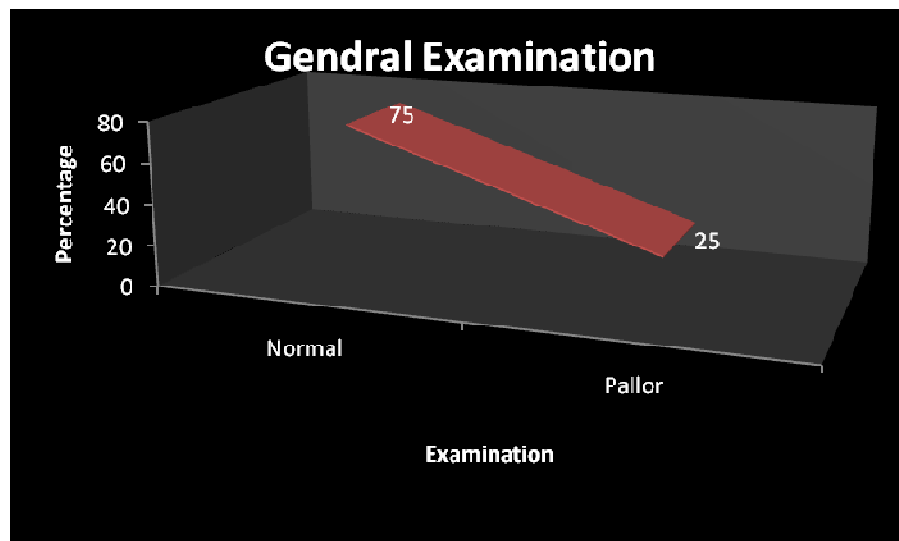

Out of these 100 cases pallor was observed in 25 patients (25%). No abnormality in general examination in 75 patients (75%).

## **Systemic examination**

Systemic examination was normal in all patients.

## **Investigations**

1. Complete haemogram: 25 patients had anaemia.
2. Blood sugar: normal in all patients
3. Blood VDRL: Non Reactive in all patients.
4. Liver function test: One patient had elevated bilirubin, SGOT, SGPT and ALP values.
5. Urine examination: Normal in all patients.
6. Mantoux Test: Negative in all patients.
7. CD4+ count was done by flowcytometry in all HIV positives.

Tabular representation of CD4+ count:

<b>CD4+ count</b>	<b>No. of Persons</b>	<b>Percentage</b>
<100	12	12
100-200	27	27
201-350	33	33
351-500	17	17
>500	11	11
<b>Total</b>	<b>100</b>	<b>100</b>

8. Scraping for fungus: Pseudo hyphae were seen in 7 cases. Hyalinised septate branching hyphae with spores were seen in 11 cases.
9. Staining: Multinucleated giant cells were seen in 17 cases. Molluscum bodies were observed in 4 cases. AFB staining for *Mycobacterium leprae* was positive in 1 case. Gram positive cocci were seen in 4 cases.
10. Biopsy: Biopsy was done in 9 cases. 3 cases were psoriasis. 2 cases were Lichen planus. One case was Histoid Hansen. One case was Borderline tuberculoid Leprosy with type 1 lepra reaction. One case was *Verruca vulgaris* and one was *Verruca plana*.

## Herpes Zoster



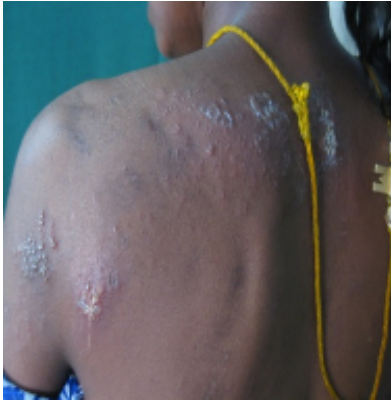

## Herpes Simplex



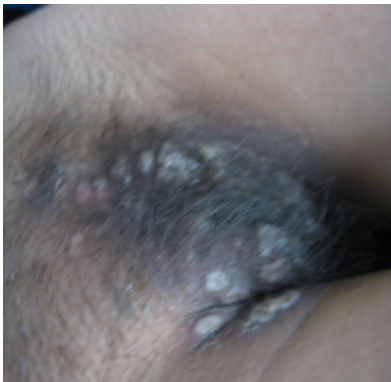

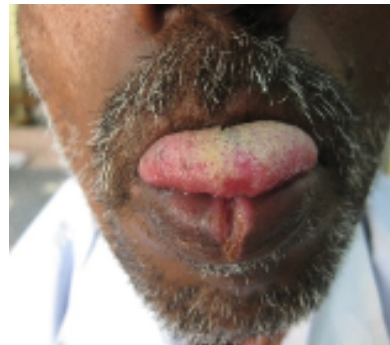

## Verruca Vulgaris



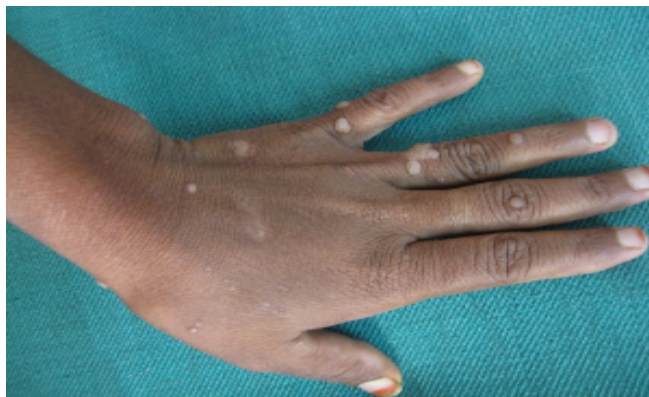

**Molluscum Contagiosum**



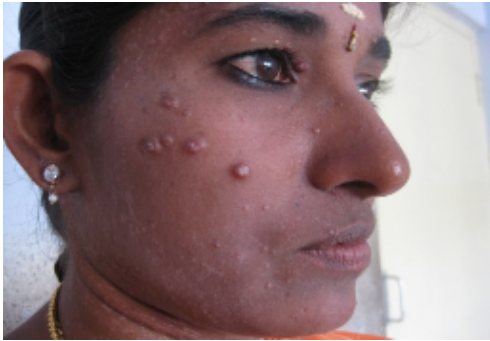

**OHL**



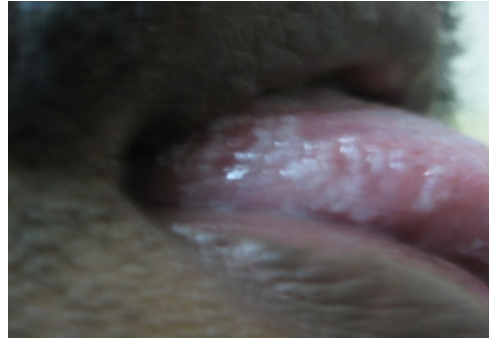

**PPE**



**Tinea Corporis**



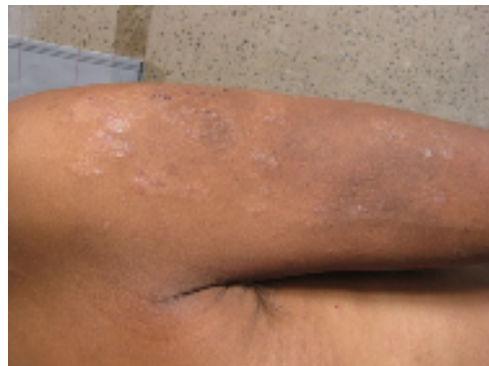

**Tinea Unguium**



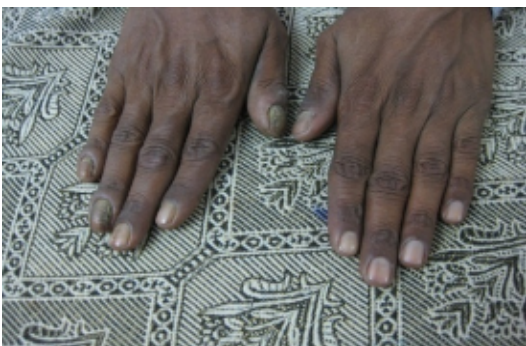

**Hidradenitis Suppurativa**



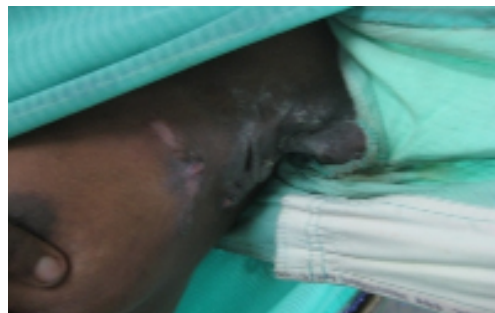

**Candidiasis**



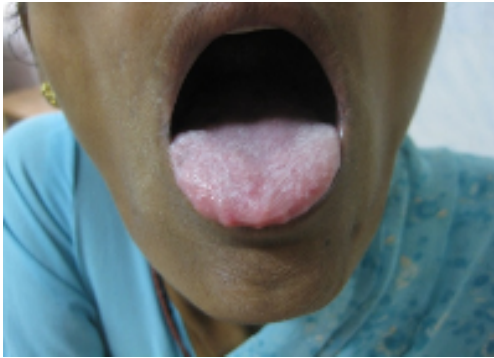

**Psoriasis**



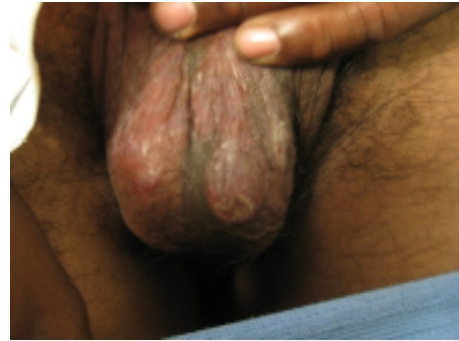

**Abscess**



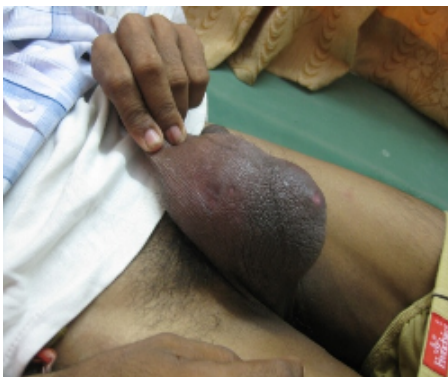

**Hansen's disease (Type 1 Reaction)**



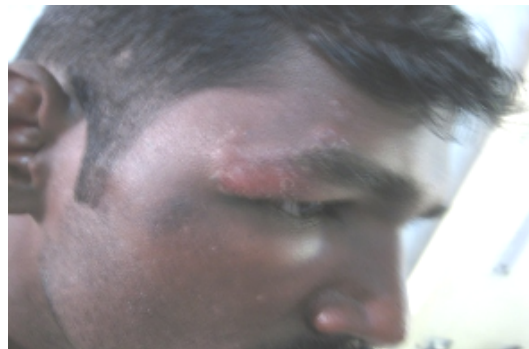

**Xerosis**



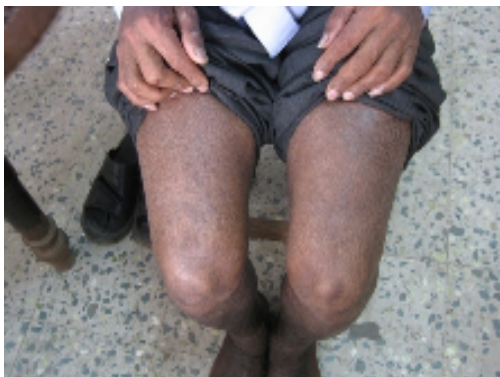

**PSE**



---

---

## *Discussion*

---

---

## **DISCUSSION**

In our study maximum incidence of cutaneous manifestation was noted in the age group between 32- 39(34%). This is similar to that reported in literature.<sup>277</sup> From our analysis we noted a male predominance in HIV population. Jindal N, et al. quoted a female predominance in cutaneous manifestations.<sup>277</sup> We observed a higher ratio of HIV infection in unskilled workers. This may be due to Coimbatore being an industrial area where migrant population is high. It was observed that most of the seropositive men had acquired the infection from commercial sex workers and had passed it on to their spouse through unprotected sexual intercourse. 91% infected person were married in this observation. Heterosexual transmission(75%) was the highest mode of transmission in our analysis, similar to other studies.<sup>277,278</sup> We also noted that HIV transmission through infected blood transfusion(13%) was somewhat low in our population compared to other study.<sup>279</sup> A good number of the patients (67%) were registered for Anti retroviral Therapy in our case study.

Because of immunosuppression, HIV positive patients have various cutaneous manifestations expected than others. In this analysis multiple lesions were observed in 16% of patients, this is to some extent less compared to other study.<sup>277</sup> In most of our patients the etiology was non infectious and the most common lesion was Pruritic papular eruption (24%). This is in concurrence with the findings of Ajay S et al .<sup>280</sup> Next to Pruritic



papular eruption the maximum etiology was viral infection mainly Herpes zoster (13%) of which 8 patients had multi dermatomal Herpes zoster similar to other study.<sup>277</sup> Its is important to recognize the wide and varied spectrum of Herpes zoster in HIV patients. In our analysis we had 8% of the patients with Herpes Simplex and 8% had Dermatophyte infection, our observation was similar to that of Kumarasamy et al<sup>276</sup> and Spira et al.<sup>280</sup> As most of the patient on ART the mucocutaneous Candidiasis was observed in 7% compared to Singh. H et al<sup>281</sup> study. Extensive Molluscum contagiosum was the manifestation of 4% of patients. This is low compared to the observations of Jindal. N. et al (13%).<sup>277</sup> We observed that 4% of patients had common wart, Compared to other studies<sup>276,277</sup> there was no case of Genital wart in this analysis.

In our analysis 4% patients had Xerosis, this may be due to the disease itself or due to chronic malnutrition. India is a developing country and malnutrition is a common problem, this value is somewhat less compared to other Indian studies.<sup>271, 278</sup> We also found out that 3% of patients had Psoriasis.

Although the prevalence of leprosy is falling in India, its recognition, especially tuberculoid leprosy, and diagnosis is important in the management of Immune Reconstitution Inflammatory syndrome (IRIS).<sup>282</sup> The disease was not so uncommon in our place. We detected 2 cases of

Hansen's disease. One case was presented as Immune Reconstitution Inflammatory syndrome (IRIS), after one month of ART. Previously undetected leprosy has been diagnosed after onset of IRIS in HIV patients.<sup>283, 284</sup> It was a case of Borderline Tuberculoid Leprosy with type 1 lepra reaction. The other case was Histoid Hansen.

We observed 2 cases of Hidradenitis suppurativa which is less compared to Nair SP et al study.<sup>285</sup> Although most of our study patients were on ART only 2 patients had longitudinal melanonychia. Sharma A et al reported 14% of patients with nail pigmentation.<sup>286</sup> Other condition observed in the present study were Oral hairy leukoplakia (1%) which is not as common as reported by Nair SP et al<sup>285</sup> may due to the fact that most of the patients were on ART. There were 2 cases of skin abscess and one case of folliculitis, this was less compared to study by Bhandary P G, et al.<sup>287</sup> There was one case of Nevirapine rash, this was low compared to other study.<sup>286</sup> There was one case of scabies. Jindal N, et al. was observed 4 patients (10%) with scabies.<sup>277</sup> There were 2 cases of Lichen planus, this was correlating with other study.<sup>277</sup> There were 2 cases of Seborrheic dermatitis, this was less compared to an earlier study.<sup>287</sup> Other conditions observed in our study were Aphthous ulcer, Pompholyx, Photosensitive eczema, Pityriasis rosea, Acne vulgaris, Chicken pox, Eczema, and Vitiligo. No case of cutaneous Neoplasia was observed.

Majority of skin disease was observed when the CD4+ count falls below 350. There were 33 patients with CD4+ count 201-350 and 27 patients with CD4+ 100-200. In patients with Pruritic Papular Eruption the CD4+ count was in the range of 68-280. In case of Herpes zoster the range of the CD4+ count was 46-493. Dermatophyte infection was seen in the range of 89-658. In Candidiasis the CD4+ count was low in most of the patients in the range of 80-335. In most of the patients with Herpes simplex there was low CD4+ count. Oral hairy leukoplakia was seen in the range of 64-180. This was comparable with the study by Shobhana A. et al.<sup>8</sup> There were 25% of patients with anemia, similar to other study.<sup>286</sup>

---

---

## *Conclusion*

---

---

## **CONCLUSION**

HIV/AIDS involves almost all the organs in the body. Mostly Infections and Malignancies are seen. Many a time the evolution of the cutaneous manifestation gives a clue to the diagnosis of HIV and stage of the disease. At times depending upon the CD4+ count, there is specific dermatological manifestations. Mostly cutaneous manifestations are clear markers of HIV disease, and many a time they may be the first lesion to be identified in an otherwise normal HIV reactive patient.

In the present study we have attempted to identify the common cutaneous markers of HIV/AIDS and we have found out that indeed there is a correlation between certain dermatological conditions and HIV spectrum. Various previous studies and our study are correlating each other. Most common presentation in our study is Pruritic Papular Eruption(24%).Then Herpes Zoster(13%), Herpes simplex(8%), Dermatophytosis(8%) and Candidiasis(7%) was observed. Incidence of Candidiasis was probably low because patients were coming in the earlier stage or had taken symptomatic treatment from outside.

To conclude cutaneous manifestations are the most common presentation of HIV disease and Pruritic Papular Eruption, and Herpes Zoster are the tell tale evidences of HIV disease.

---

---

# *Bibliography*

---

---

## **BIBLIOGRAPHY**

1. Regopaulos D, Paparizos.V and Katsambas.A, Cutaneous Markers of HIV infection. Clinics in Dermatology 2004; 22; 487 – 498.
2. Hywes K.B, Greere J.B, Marcus A et al. ‘Kaposi’s sarcoma in homosexual men: A report of eight cases ‘. Lancet 1981; 2: 598- 600.
3. MMWR Weekly ‘Kaposi’s sarcoma and pnemocysts Pneumonia among homosexual men – New York city and California’. 1981 July, 30(4); 305 – 308.
4. Srikanth K.P, Vijayakumar S, Aparna, Mallikarjun. A hospital based cross sectional study of mucocutanuons manifestations in the HIV infected. International journal of collaborative Research on Internal medicine of public health march 2010; 2 (3): 50 – 78.
5. Singh A, et al. The spectrum of mucocutaneous manifestations during the evolutionary phases of HIV disease; an emerging Indian Scenario. J Dermatol (Tokyo) 1999; 26: 294 – 304.
6. Bollinger RC, et al. Risk factors and clinical presentations of acute primary HIV infection. JAMA 1997; 278: 2085 -2089.
7. Schaker T, et al. Clinical and epidemiological eatures of primary HIV infection. Ann Intern Med 1996; 125: 257- 264.

8. Shobhna A, Guha SK, Neogi DK. Mucocutaneous manifestations of HIV infection. Indian Journal of Dermatol Vereral Leprol March April 2004; 70(2) 82-86.
9. Worldwide HIV & AIDS statistics UNAIDS (2009, November) 'AIDS epidemic update' – Last update June 30, 2010. Available from [www.avert.org/aidsindia.htm](http://www.avert.org/aidsindia.htm).
10. UNAIDS (2009) 'AIDS epidemic updates.
11. Ministero Del Lavoro, della salute delle politiche sociali (2007) ' Dati Epidemiologici').
12. South African National HIV prevalence, HIV incidence, Behaviour and communication Survey, 2008" Human Science Research Council.
13. Recoupling antenatal clinic-based surveillance and population- based survey estimates of HIV prevalence in sub- Saharan Africa" UNAIDS/WHO, August 2003.
14. UNAIDS (2009) ' Report on Gobal AIDS epidemic'.
15. Sinaoes E.A et al (1987) 'Evidence for HIV- III infected in prostitutes in Tamil Nadu (India), Indian Journal of Medical Research April; 85: 335-8.
16. NACO (2007) HIV Sentinel Surveillance and HIV estimation in India 2007: A technical brief.



17. National Family Health survey (NFHS-3) 2005-06 September 2007.
18. WHO/UNAIDS/UNICEF (2009) 'towards universal access: Scaling up priority HIV/AIDS interventions in the health Sectors.
19. European study group on Heterosexual transmission of HIV comparison of female to male and male to female transmission of HIV in 563 stable couples. *BMJ* 1992; 304: 809- 813.
20. Holmberg SD, et al. Biological factors in the sexual transmission of human immunodeficiency virus. *J Infect Dis* 1989; 160: 116 – 125.
21. Grant RM, et al. Infectivity of the human immunodeficiency virus: Estimates from a prospective study of homosexual men. *J Infect Dis* 1987; 156: 189 – 193.
22. RAPID ADVICE – Use of antiretroviral drugs for treating pregnant women and preventing HIV infection in infants. Available from: [http://www.who.int/hiv/pub/mtct/rapid\\_advice\\_mtct.pdf](http://www.who.int/hiv/pub/mtct/rapid_advice_mtct.pdf). [Cited in 2010].
23. Singhal. P; Naswa.S; and Marfatia, Y.S. Pregnancy and sexually transmitted viral infections. *Indian journal of sexually Transmitted Diseases and AIDS* 2009; Vol 30 (2): 71 – 77.
24. Preventing mother to child transmission of HIV (PMTCT) Available from: <http://www.Avert.Org/motherchild.htm> [ Cited in 2010].
25. Chern F, Par A K , Piscitelli SC. Update on preventing vertical transmission of HIV Type 1. *AM J Health syst Pharm* 2000; 57: 1616 – 23.

26. Clinical feature of human immunodeficiency viruses infection.  
Available from: <http://virology-online.com/presentations/index.htm>.  
[Cited in 2010].
27. Henderson D K, et al. Risk for occupational transmission of human immunodeficiency virus type 1 (HIV -1) associated with clinical exposure: A prospective evaluation, *Ann Intern Med* 1990; 113: 740-746).
28. Centres for disease control and prevention and transmission of HIV through bone transplantation: Case report and public health recommendations. *MMWR* 1988; 37: 597 – 599.
29. Uday Joshi, Ajay Wanchu, Pradeep Bamberg, Natural History and classification of HIV disease sexually transmitted infections. Elsevier first edition 2005, 628 – 629.
30. Uday Joshi, Ajay Wanchu, Pradeep Bamberg, Natural History and classification of HIV disease sexually transmitted infections. Bhushan Kumar and Somesh Gupta (eds) . Elsevier, A division of Reed. Elsevier India Private Limited, First edition 2005, 632 – 637.
31. Deshpande, A. Systemic Manifestations of HIV Infection. *IADVL Textbook of Dermatology*, 3<sup>rd</sup> edition, Vol. 2: 1975 – 198.
32. Cooper DA, et al. Characterization of T lymphoma responses during primary infection human immunodeficiency virus. *J Infect Dis* 1988; 157: 889 -896.

33. Pedersen C, Lindhardt BO, Jensen BL, et al. Clinical course of primary HIV infection consequences for subsequent course of infection. *Br Med J*. 1989; 299: 154 – 157.
34. Lark SJ, Saag MS, Decker WD, et al. High titers of cytopathic virus in the plasma of patients with symptomatic primary HIV infection. *N. Engl J Med* 1991; 329: 954 – 960.
35. Besnier JM et al. Symptomatic HIV- 2 Primary infection *Lancet* 1990; 335: 798.
36. Mariar Jk, Kamath RR, Clinical Presentation of HIV infection. Sexually transmitted Diseases and HIV/ Aids. Vinod. K Sharma (edt). Published by Vinod Vasishtha for Viva Books Private Limited Second edition 2009; 116 – 138.
37. Hollander H, et al. Human Immuno deficiency associated meningitis: Clinical course and correlation. *AM J Med* 1987; 83: 813 – 816.
38. Lang W et al. Patterns of T lymphocyte changes with human immunodeficiency virus infection: From sero conversion to the development of AIDS, *J Acquire Immun Defic Syndr* 1993; 6: 63 – 69.
39. Hemp GF, et al Projection of AIDS morbidity and mortality in San Francisco. *J Am MED ASSOC* 1990; 263: 1497 – 1501.
40. Markovitz MD. Infection with human immunodeficiency virus type 2, *Ann Intern Med* 1993; 118: 211-218.

41. Pantales G, et al Evolutionary pattern of human Immunodeficiency virus replication and distribution in lymph nodes following primary infection: Implication for antiviral therapy Nat Med 1998; 341- 345.
42. Moss AR et al. Seropositivity for HIV and the development of AIDS or AIDS related condition: Three years follow-up of San Francisco general Hospital Cohort. BMj 1988; 296: 745 – 750.
43. Crowe SM, et al. Predictive value of CD<sub>4</sub><sup>+</sup> lymphocyte numbers for the development of opportunistic infections and malignancies in HIV – infected person. J Acqui Immune Defic Syndr 1991; 4: 770- 776.
44. Raju PVK, Rao GR , Ramani TV, et al. Skin disease : Clinical indicator of Immune status in human immuno deficiency virus (HIV) infection. Int Journal Dermatology; 2005; 44:646-9.
45. Jing, W. and Ismail, R. (1999), Mucocutaneous manifestations of HIV infection: a retrospective analysis of 145 cases in a Chinese population in Malaysia. International Journal of Dermatology, 38: 457–463.
46. Johnson RA. Cutaneous Manifestations of human immunodeficiency virus disease. In: Freedberg IM, Eisen AZ, Wolff K, et al, Editors. Fitzpatrick's Dermatology in general medicine. Sixth Ed. Newyork: Mc Graw Hill; 2003. Pg 2138 – 2150.
47. Thappa DM. Cutaneous manifestations of HIV infection. In: RG Valia, Ameet R Valia Ed. IADVL text book of dermatology. Third edition; Bhalani Publishing House; Vol 2 Pg 1950 – 1974.

48. Walsh TJ, Dixon DM (1996). "Deep Mycoses". In Baron S et al. eds. (via NCBI Bookshelf). Baron's Medical Microbiology (4th ed.). Univ of Texas Medical Branch.
49. MedlinePlus Encyclopedia Vaginal yeast infection.
50. Gottlieb MS, Schroff R, Schanker HM, Weisman JD, Fan PT, Wolf RA, Saxon A. Pneumocystis carinii pneumonia and mucosal candidiasis in previously healthy homosexual men: evidence of a new acquired cellular immunodeficiency. N Engl J Med 1981; 305:1425-31.
51. Masur H, Michelis MA, Greene JB, Onorato I, Stouwe RA, Holzman RS, Wormser G, Brettman L, Lange M, Murray HW, Cunningham-Rundles S. An outbreak of community-acquired Pneumocystis carinii pneumonia: initial manifestation of cellular immune dysfunction. N Engl J Med 1981; 305:1431-8.
52. Klein RS, Harris CA, Small CB, Moll B, Lesser M, Friedland GH. Oral candidiasis in high-risk patients as the initial manifestation of the acquired immunodeficiency syndrome. N Engl J Med 1984; 311:354-8.
53. Dodd CL, Greenspan D, Katz MH, Westenhouse JL, Feigal DW, Greenspan JS. Oral candidiasis in HIV infection: pseudomembranous and erythematous candidiasis show similar rates of progression to AIDS. Aids 1991; 5:1339-43.
54. Katz MH, Greenspan D, Westenhouse J, Hessol NA, Buchbinder SP, Lifson AR, Shiboski S, Osmond D, Moss A, Samuel M, et al.

Progression to AIDS in HIV-infected homosexual and bisexual men with hairy leukoplakia and oral candidiasis. *Aids* 1992; 6:95-100.

55. Tavitian A, Raufman JP, Rosenthal LE. Oral candidiasis as a marker for esophageal candidiasis in the acquired immunodeficiency syndrome. *Ann Intern Med* 1986; 104:54-5.

56. Moore RD, Chaisson RE. Natural history of opportunistic disease in an HIV-infected urban clinical cohort. *Ann Intern Med* 1996; 124:633-42.

57. White MH. Is vulvovaginal candidiasis an AIDS-related illness? *Clin Infect Dis* 1996; 22 Suppl 2:S124-7.

58. Schmidt-Westhausen AM, Bendick C, Reichart PA, Samaranayake LP. Oral candidosis and associated *Candida* species in HIV-infected Cambodians exposed to antimycotics. *Mycoses* 2004; 47:435-41.

59. Sanchez-Vargas LO, Ortiz-Lopez NG, Villar M, Moragues MD, Aguirre JM, Cashat-Cruz M, Lopez-Ribot JL, Gaitan-Cepeda LA, Quindos G. Oral *Candida* isolates colonizing or infecting human immunodeficiency virus-infected and healthy persons in Mexico. *J Clin Microbiol* 2005; 43:4159-62.

60. Levin NA. Beyond spaghetti and meatballs: skin diseases associated with the *Malassezia* yeasts. *Dermatol Nurs*. Jan-Feb 2009;21(1):7-13, 51; quiz 14.

61. Potter BS, Burgoon CF Jr, Johnson WC. Pityrosporum folliculitis. Report of seven cases and review of the Pityrosporum organism relative to cutaneous disease. *Arch Dermatol*. Mar 1973;107(3):388-91.
62. Aytimur D, Sengöz V. Malassezia folliculitis on the scalp of a 12-year-old healthy child. *J Dermatol*. Nov 2004;31(11):936-8.
63. Johnson RA. Dermatophyte infections in human immune deficiency virus (HIV) disease. *J. Am. Acad. Dermatol*. 43(5 Suppl.),S135–S142 (2000).
64. Burkhart CN, Chang H, Gottwald L. Tinea corporis in human immunodeficiency virus-positive patients: case report and assessment of oral therapy. *Int. J. Dermatol*. 42(10), 839–843 (2003).
65. Jarvis JN, Dromer F, Harrison TS, et al; Managing cryptococcosis in the immunocompromised host. *Curr Opin Infect Dis*. 2008 Dec;21(6):596-603.
66. [Shirley RM, Baddley JW](#); Cryptococcal lung disease. *Curr Opin Pulm Med*. 2009 May;15(3):254-60.
67. [www.mycology.adelaide.edu.au/Mycoses/Opportunistic/Cryptococcosis](http://www.mycology.adelaide.edu.au/Mycoses/Opportunistic/Cryptococcosis)

68. Wheat LJ, Chetchotisakd P, Williams B, Connolly P, Shutt K, Hajjeh R. Factors associated with severe manifestations of histoplasmosis in AIDS. *Clin Infect Dis*. 2000 Jun;30(6):877-81.
69. Sathapatayavongs B, Batteiger B.E, Wheat J, Slama T.G, Wass J.L. Clinical and laboratory features of disseminated histoplasmosis during two large urban outbreaks. *Medicine (Baltimore)*. 1983 Sep;62(5):263-70.
70. Wheat L.J, Connolly-Stringfield P.A, Baker R.L, Curfman M.F, Eads M.E, Israel K.S, Norris S.A, Webb D.H, Zeckel M.L. Disseminated histoplasmosis in the acquired immune deficiency syndrome: clinical findings, diagnosis and treatment, and review of the literature. *Medicine (Baltimore)*. 1990 Nov;69(6):361-74.
71. Cotran R.S, Kumar V, Fausto N, Robbins S.L, Abbas A.K (2005). Robbins and Cotran Pathologic Basis of Disease. St. Louis: Elsevier/Saunders. pp. 754–5.
72. Wheat J. Histoplasmosis in the acquired immunodeficiency syndrome. *Curr Top Med Mycol*. 1996 Dec;7(1):7-18.
73. Duong T.A. Infection due to *Penicillium marneffei*, an emerging pathogen: review of 155 reported cases. *Clin Infect Dis* 1996; 23:125-30.



74. [Supparatpinyo K, Khamwan C, Baosoung V, Nelson KE, Sirisanthana T. Disseminated \*Penicillium marneffei\* infection in southeast Asia. Lancet 1994; 344:110-3.](#)
75. [Sirisanthana T, Supparatpinyo K, Perriens J, Nelson KE. Amphotericin B and itraconazole for treatment of disseminated \*Penicillium marneffei\* infection in human immunodeficiency virus-infected patients. Clin Infect Dis 1998; 26:1107-10.](#)
76. [Wortman PD. Infection with \*Penicillium marneffei\*. Int J Dermatol 1996; 35:393-9.](#)
77. [Singh N, Yu VL, Rihs JD. Invasive aspergillosis in AIDS. South Med J 1991; 84: 822-7.](#)
78. Strick LB, Wald A, Celum C. Management of herpes simplex virus type 2 infection in HIV type 1-infected persons. Clin Infect Dis 2006; 43:347.
79. McClelland RS, Lavreys L, Katingima C, Overbaugh J, Chohan V, Mandaliya K, Ndinya-Achola J, Baeten JM. Contribution of HIV-1 infection to acquisition of sexually transmitted disease: a 10-year prospective study. J Infect Dis 2005; 191:333-8.
80. Augenbraun M, Feldman J, Chirgwin K, Zenilman J, Clarke L, DeHovitz J, Landesman S, Minkoff H. Increased genital shedding of herpes simplex virus type 2 in HIV-seropositive women. Ann Intern Med 1995; 123:845-7.

81. Wright PW, Hoesley CJ, Squires KE, Croom-Rivers A, Weiss HL, Gnann JW, Jr. A prospective study of genital herpes simplex virus type 2 infection in human immunodeficiency virus type 1 (HIV-1)-seropositive women: correlations with CD4 cell count and plasma HIV-1 RNA level. *Clin Infect Dis* 2003; 36:207-11.
82. Corey L, Wald A, Celum CL, Quinn TC. The effects of herpes simplex virus-2 on HIV-1 acquisition and transmission: a review of two overlapping epidemics. *J Acquir Immune Defic Syndr* 2004; 35:435-45.
83. Schwartz JJ, Myskowski PL. Molluscum contagiosum in patients with human immunodeficiency virus infection: A review of twenty-seven patients. *J Am Acad Dermatol* 1992;27:583-588.
84. Friedman-Klein AE, Lafleur FL, Gendler E, et al. Herpes zoster: A possible early clinical sign for development of acquired immunodeficiency syndrome in high-risk individuals. *J Am Acad Dermatol* 1986;14:1023-1028.
85. Melbye M, Grossman RJ, Goedert JJ, et al. Risk of AIDS after herpes zoster. *Lancet* 1987;1:728-731.
86. Colebunders R, Mann JM, Francis H, et al. Herpes zoster in African patients: A clinical predictor of human immunodeficiency virus infection. *J Infect Dis* 1988;157:314-318.

87. Van de Perre P, Bakkers E, Batungwanayo J, et al. Herpes zoster in African patients: An early manifestation of HIV infection. *Scand J Infect Dis* 1988;20:277-282.
88. Dermatologic Manifestations of HIV HIV InSite Knowledge Base Chapter March 1998.
- 89.. Young LS, Rickinson AB. Epstein-Barr virus: 40 years on. *Nat Rev Cancer* 2004; 4: 757.
90. Cohen JI. Epstein-Barr virus infection. *N Engl J Med* 2000; 343: 481.
91. Greenspan JS et al. Replication of Epstein-Barr virus within the epithelial cells of oral “hairy” leukoplakia, an AIDS-associated lesion. *N Engl J Med* 1985; 313: 1564.
92. Walling DM et al. Epstein-Barr virus coinfection and recombination in non-human immunodeficiency virus-associated oral hairy leukoplakia. *J Infect Dis* 1995; 171: 1122.
93. Ryan KJ, Ray CG (editors) (2004). *Sherris Medical Microbiology* (4th ed.). McGraw Hill. pp. 556; 566–9. ISBN 0838585299.
94. Bottieau E, Clerinx J, Van den Enden E, et al. (2006). "Infectious mononucleosis-like syndromes in febrile travelers returning from the tropics" *J Travel Med* 13 (4): 191–7. doi:10.1111/j.1708-8305.2006.00049.x. PMID 16884400.

95. Kaufman RH, Adam E. Herpes simplex virus and human papilloma virus in the development of cervical carcinoma. Clin Obstet Gynecol 1986;29:678-692.
96. Douglas Jr JM, Rogers M, Judson FN. The effect of asymptomatic infection with HTLV-III on the response of anogenital warts to intralesional treatment with recombinant alpha-interferon. J Infect Dis 1986;154:331-334.
97. Motti PG, Dallabetta GA, Daniel RW, et al. Cervical abnormalities, human papillomavirus, and human immunodeficiency virus infections in women in Malawi. J Infect Dis 1996;173:714-717.
98. Petry KU, Kochel H, Bode U, et al. Human papillomavirus is associated with the frequent detection of warty and basaloid high-grade neoplasia of the vulva and cervical neoplasia among immunocompromised women. Gynecol Oncol 1996;60:30-34.
99. Kohn SR. Molluscum contagiosum in patients with acquired immunodeficiency syndrome. Arch Ophthalmol 1987;105:458.
100. Smith KJ, Skelton III HG, Yeager J, et al. Molluscum contagiosum: Ultrastructural evidence for its presence in skin adjacent to clinical lesions in patients infected with human immunodeficiency virus type I. Arch Dermatol 1992;128: 223-227.
101. Lee WM. Hepatitis B virus infection. N Engl J Med 1997;337:1733-45.

102. Levine OS, Vlahov D, Koehler J, et al. Seroepidemiology of hepatitis B virus in a population of injecting drug users: association with drug injection patterns. *Am J Epidemiol* 1995;142:331-41.
103. Beasley RP, Trepo C, Stevens CE, Szmuness W. The e antigen and vertical transmission of hepatitis B surface antigen. *Am J Epidemiol* 1977;105:94-8.
104. Rodriguez-Mendez ML, Gonzalez-Quintela A, Aguilera A, Barrio E. Prevalence, patterns, and course of past hepatitis B virus infection in intravenous drug users with HIV-1 infection. *Am J Gastroenterol* 2000;95:1316-22.,
105. Scharschmidt BF, Held MJ, Hollander HH, et al. Hepatitis B in patients with HIV infection: relationship to AIDS and patient survival. *Ann Intern Med* 1992;117:837-8.
106. Homann C, Krogsgaard K, Pedersen C, Andersson P, Nielsen JO. High incidence of hepatitis B infection and evolution of chronic hepatitis B infection in patients with advanced HIV infection. *J Acquir Immune Defic Syndr* 1991;4:416-20.,
107. Alter HJ, Seeff LB. Recovery, persistence, and sequelae in hepatitis C virus infection: a perspective on long-term outcome. *Semin Liver Dis* 2000;20:17-35.,

108. Bodsworth NJ, Cooper DA, Donovan B. The influence of human immunodeficiency virus type 1 infection on the development of the hepatitis B virus carrier state. *J Infect Dis* 1991;163:1138-40.
109. EASL International Consensus Conference on hepatitis C. Paris, 26-27 February 1999. Consensus statement. *J Hepatol* 1999; 31 Suppl 1:3-8.
110. National Institutes of Health Consensus Development Conference Panel statement: management of hepatitis C. *Hepatology* 1997; 26:2S-10S.
111. Hoofnagle JH. Hepatitis C: the clinical spectrum of disease. *Hepatology* 1997; 26:15S-20S.
112. Dieterich DT, Purow JM, Rajapaksa R. Activity of combination therapy with interferon alfa-2b plus ribavirin in chronic hepatitis C patients co-infected with HIV. *Semin Liver Dis* 1999; 19 Suppl 1:87-94.
113. Huemer HP, Prodinger WM, Larcher C, Most L, Dierich MP. Correlation of hepatitis C virus antibodies with HIV-1 seropositivity in intravenous drug addicts. *Infection* 1990; 18:122-3.
114. Quaranta JF, Delaney SR, Alleman S, Cassuto JP, Dellamonica P, Allain JP. Prevalence of antibody to hepatitis C virus (HCV) in HIV-1-infected patients (nice SEROCO cohort). *J Med Virol* 1994; 42:29-32.

115. Zylberberg H, Pol S. Reciprocal interactions between human immunodeficiency virus and hepatitis C virus infections. *Clin Infect Dis* 1996; 23:1117-25.
116. Thomas DL, Shih JW, Alter HJ, Vlahov D, Cohn S, Hoover DR, Cheung L, Nelson KE. Effect of human immunodeficiency virus on hepatitis C virus infection among injecting drug users. *J Infect Dis* 1996; 174:690-5.
117. Sonnerborg A, Abebe A, Strannegard O. Hepatitis C virus infection in individuals with or without human immunodeficiency virus type 1 infection. *Infection* 1990; 18:347-51.
118. Stubbe L, Soriano V, Antunes F, et al. Hepatitis C in the EuroSIDA cohort of European HIV-infected patients: prevalence and prognostic value. In: Program and abstracts of the XII International AIDS Conference; June 28-July 3, 1998; Geneva. Abstract 22261.
119. Bodsworth NJ, Cunningham P, Kaldor J, Donovan B. Hepatitis C virus infection in a large cohort of homosexually active men: independent associations with HIV-1 infection and injecting drug use but not sexual behaviour. *Genitourin Med* 1996; 72:118-22.
120. Fiore RJ, Potenza D, Monno L, Appice A, DiStefano M, Giannelli A, LaGrasta L, Romanelli C, DiBari C, Pastore G. Detection of HCV RNA in serum and seminal fluid from HIV-1 co-infected intravenous drug addicts. *J Med Virol* 1995; 46:364-7.

121. Wyld R, Robertson JR, Brettle RP, Mellor J, Prescott L, Simmonds P. Absence of hepatitis C virus transmission but frequent transmission of HIV-1 from sexual contact with doubly-infected individuals. *J Infect* 1997; 35:163-6.
122. Wejstal R. Sexual transmission of hepatitis C virus. *J Hepatol* 1999; 31 Suppl 1:92-5.
123. Pineda JA, Rivero A, Rey C, Hernandez-Quero J, Vergara A, Munoz J, Aguado I, Santos J, Torronteras R, Gallardo JA, et al. Association between hepatitis C virus seroreactivity and HIV infection in non-intravenous drug abusing prostitutes. *Eur J Clin Microbiol Infect Dis* 1995; 14:460-4.
124. Zanetti AR, Tanzi E, Newell ML. Mother-to-infant transmission of hepatitis C virus. *J Hepatol* 1999; 31 Suppl 1:96-100.
125. Thomas DL, Villano SA, Riester KA, Hershow R, Mofenson LM, Landesman SH, Hollinger FB, Davenport K, Riley L, Diaz C, Tang HB, Quinn TC. Perinatal transmission of hepatitis C virus from human immunodeficiency virus type 1-infected mothers. Women and Infants Transmission Study. *J Infect Dis* 1998; 177:1480-8.
126. Tovo PA, Palomba E, Ferraris G, Principi N, Ruga E, Dallacasa P, Maccabruni A. Increased risk of maternal-infant hepatitis C virus transmission for women coinfecting with human immunodeficiency



- virus type 1. Italian Study Group for HCV Infection in Children. Clin Infect Dis 1997; 25:1121-4.
127. Garcia-Samaniego J, Soriano V, Castilla J, Bravo R, Moreno A, Carbo J, Iniguez A, Gonzalez J, Munoz F. Influence of hepatitis C virus genotypes and HIV infection on histological severity of chronic hepatitis C. The Hepatitis/HIV Spanish Study Group. Am J Gastroenterol 1997; 92:1130-4.
128. Romeo R, Rumi MG, Donato MF, Cargnel MA, Vigano P, Mondelli M, Cesana B, Colombo M. Hepatitis C is more severe in drug users with human immunodeficiency virus infection. J Viral Hepat 2000; 7:297-301.
129. Benhamou Y, Bochet M, Di Martino V, Charlotte F, Azria F, Coutellier A, Vidaud M, Bricaire F, Opolon P, Katlama C, Poynard T. Liver fibrosis progression in human immunodeficiency virus and hepatitis C virus coinfecting patients. The Multivirc Group. Hepatology 1999; 30:1054-8.
130. Weinke T, Scherer W, Rohde I, et al. Increased carriage rate of Staphylococcus aureus among HIV patients [poster]. Presented at the VI International Conference on AIDS. San Francisco, 1990;Th.B.529.
131. Berger TG, Jacobson MA, Becker B, et al. Nasal carriage rate of Staphylococcus aureus (SA) in AIDS and ARC patients [abstract]. In:

Twenty-ninth Interscience Conference on Antimicrobial Agents and Chemotherapy. Houston, 1989.

132. Dunkerley GR, Older J, Onwochei B, et al. Pyomyositis. *Am Fam Physician* 1996;54:565-569.
133. Obuch ML, Maurer TA, Becher B, et al. Psoriasis and human immunodeficiency virus infection. *J Am Acad Dermatol* 1992;27:667-673.
134. Watts RA, Hoffbrand BI, Paton DF, et al. Pyomyositis associated with human immunodeficiency virus infection. *Br Med J* 1987;294:1524-1525.
135. Raphael SA, Wolfson BJ, Parker P, et al. Pyomyositis in a child with acquired immunodeficiency syndrome. *Am J Dis Child* 1989;143:779-781.
136. Gaut P, Wong PK, Meyer RD. Pyomyositis in a patient with the acquired immunodeficiency syndrome. *Arch Intern Med* 1988;148:1608-1610.
137. World Health Organization. Global tuberculosis control-surveillance, planning, financing. Geneva, Switzerland: WHO Report 2007.
138. CDC. Guidelines for the investigation of contacts of persons with infectious tuberculosis: recommendations from the National Tuberculosis Controllers Association and CDC. *MMWR* 2005;54(No. RR-15).

139. Hirsch HH, Kaufmann G, Sendi P, Battegay M. Immune reconstitution in HIV-infected patients. *Clin Infect Dis* 2004;38:1159-66.
140. Breen RA, Smith CJ, Cropley I, et al. Does immune reconstitution syndrome promote active tuberculosis in patients receiving highly active antiretroviral therapy? *AIDS* 2005;19:1201-6.
141. Perlman DC, El-Sadr WM, Nelson ET, et al. Variation of chest radiographic patterns in pulmonary tuberculosis by degree of human immunodeficiency virus-related immunosuppression. *Clin Infect Dis* 1997;25:242-6.
142. Shafer RW, Kim DS, Weiss JP, Quale JM. Extrapulmonary tuberculosis in patients with human immunodeficiency virus infection. *Medicine* 1991;70:384-97.
143. Whalen C, Horsburgh CR, Hom D, et al. Site of disease and opportunistic infection predict survival in HIV-associated tuberculosis. *AIDS* 1997;11:455-60.
144. Kourbatova EV, Leonard MK, Jr., Romero J, et al. Risk factors for mortality among patients with extrapulmonary tuberculosis at an academic inner-city hospital in the US. *Eur J Epidemiol* 2006;21:715-21.
145. From Guidelines for Prevention and Treatment of Opportunistic Infections in HIV-Infected Adults and Adolescents. National Institutes

of Health, the Centers for Disease Control and Prevention, and the HIV Medicine Association of the Infectious Diseases Society of America. MMWR Vol. 58, No. RR-4. April 10, 2009.

146. Chaisson RE, Moore RD, Richman DD, Keruly J, Creagh T. Incidence and natural history of Mycobacterium avium-complex infections in patients with advanced human immunodeficiency virus disease treated with zidovudine. The Zidovudine Epidemiology Study Group. Am Rev Respir Dis 1992; 146:285-9.
147. Nightingale SD, Byrd LT, Southern PM, Jockusch JD, Cal SX, Wynne BA. Incidence of Mycobacterium avium-intracellulare complex bacteremia in human immunodeficiency virus-positive patients. J Infect Dis 1992; 165:1082-5.
148. Chin DP, Hopewell PC, Yajko DM, Vittinghoff E, Horsburgh CR, Jr., Hadley WK, Stone EN, Nassos PS, Ostroff SM, Jacobson MA, et al. Mycobacterium avium complex in the respiratory or gastrointestinal tract and the risk of M. avium complex bacteremia in patients with human immunodeficiency virus infection. J Infect Dis 1994; 169:289-95.
149. Palella FJ, Jr., Delaney KM, Moorman AC, Loveless MO, Fuhrer J, Satten GA, Aschman DJ, Holmberg SD. Declining morbidity and mortality among patients with advanced human immunodeficiency virus

infection. HIV Outpatient Study Investigators. N Engl J Med 1998; 338:853-60.

150. Phillips P, Kwiatkowski MB, Copland M, Craib K, Montaner J. Mycobacterial lymphadenitis associated with the initiation of combination antiretroviral therapy. J Acquir Immune Defic Syndr Hum Retrovirol 1999; 20:122-8.
151. Sheppard DC, Sullam PM. Primary septic arthritis and osteomyelitis due to Mycobacterium avium complex in a patient with AIDS. Clin Infect Dis 1997; 25:925-6.
152. Miller RS, Thomas SJ, Hospenthal DR, Oster CN. Isolated Mycobacterium avium complex osteomyelitis in a patient with AIDS. In: Program and abstracts of the 35th Annual Meeting of the Infectious Diseases Society of America; September 13-16, 1997; San Francisco. Abstract 574.
153. Alisky JM, Schlesinger L. Isolated cavitary pulmonary Mycobacterium avium complex infection in a patient with AIDS. Clin Infect Dis 1998; 27:1542-3.
154. Hocqueloux L, Lesprit P, Herrmann JL, de La Blanchardiere A, Zagdanski AM, Decazes JM, Modai J. Pulmonary Mycobacterium avium complex disease without dissemination in HIV-infected patients. Chest 1998; 113:542-8.

155. Race EM, Adelson-Mitty J, Kriegel GR, Barlam TF, Reimann KA, Letvin NL, Japour AJ. Focal mycobacterial lymphadenitis following initiation of protease-inhibitor therapy in patients with advanced HIV-1 disease. *Lancet* 1998; 351:252-5.
156. Koehler JE, Quinn FD, Berger TG, et al. Isolation of *Rochalimaea* species from cutaneous and osseous lesions of bacillary angiomatosis. *N Engl J Med* 1992;327:1625-1631.
157. Cockerell CJ, LeBoit PE. Bacillary angiomatosis: A newly characterized, pseudoneoplastic, infectious, cutaneous vascular disorder. *J Am Acad Dermatol* 1990;22:501-512.
158. LeBoit PE. Bacillary angiomatosis: A systemic opportunistic infection with prominent cutaneous manifestations. *Semin Dermatol* 1991;10:194-198.
159. Cockerell CJ, Whitlow MA, Webster GF, et al. Epithelioid angiomatosis: A distinct vascular disorder in patients with the acquired immunodeficiency syndrome or AIDS-related complex. *Lancet* 1987;2:654-656.
160. Knobler EH, Silvers DN, Fine KC, et al. Unique vascular skin lesions associated with human immunodeficiency virus. *J Am Med Assoc* 1988;260:524-527.

161. LeBoit PE, Berger TG, Egbert BM, et al. Epithelioid haemangioma-like vascular proliferation in AIDS: Manifestation of cat-scratch disease bacillus infection? *Lancet* 1988;1:960-963.
162. Koehler JE, LeBoit PE, Egbert BM, et al. Cutaneous vascular lesions and disseminated cat-scratch disease in patients with the acquired immunodeficiency syndrome (AIDS) and AIDS-related complex. *Ann Intern Med* 1988;109:449-455.
163. Rudikoff D, Phelps RG, Gordon RE, et al. Acquired immunodeficiency syndrome-related bacillary vascular proliferation (epithelioid angiomatosis): Rapid response to erythromycin therapy (letter). *Arch Dermatol* 1989;125:706-707.
164. Milam M, Balerdi MJ, Toney JF. Epithelioid angiomatosis secondary to disseminated cat scratch disease involving the bone marrow and skin in a patient with acquired immune deficiency syndrome: A case report. *Am J Med* 1990;88:180-183.
165. Schwartzman WA, Marchevsky A, Meyer RD. Epithelioid angiomatosis or cat scratch disease with splenic and hepatic abnormalities in AIDS: Case report and review of the literature. *Scand J Infect Dis* 1990;22:121-133.
166. Van der Wouw PA, Hadderingh RJ, Reiss P, et al. Disseminated cat-scratch disease in a patient with AIDS. *AIDS* 1989;3:751-753.

167. Jimenez-Acosta F, Pardo RJ, Cohen RJ, et al. Bacillary angiomatosis of acquired immunodeficiency syndrome: Case report and literature review. *J Am Acad Dermatol* 1990;22:525-529.
168. Cairo I, Hulsebosch HJ, van der Wouw PA. Bacillary angiomatosis. *Br J Dermatol* 1991;125:393-394.
169. Spach DH. Review: Bacillary angiomatosis. *Int J Dermatol* 1992;31:19-24.
170. Schwartzman WA. Infections due to *Rochalimaea*: The expanding clinical spectrum. *Clin Infect Dis* 1992;15:893-900.
171. Szaniawski WK, Don PC, Bitterman SR, et al. Epithelioid angiomatosis in patients with AIDS. *J Am Acad Dermatol* 1990; 23:41-48.
172. Webster GF, Cockerell CJ, Friedman-Kien AE. The clinical spectrum of bacillary angiomatosis. *Br J Dermatol* 1992; 126:535-541.
173. Cockerell CJ, Whitlow MA, Webster GF, et al. Epithelioid angiomatosis: A distinct vascular disorder in patients with the acquired immunodeficiency syndrome or AIDS-related complex. *Lancet* 1987;2:654-656.
174. Milam M, Balerdi MJ, Toney JF. Epithelioid angiomatosis secondary to disseminated cat scratch disease involving the bone marrow and skin in a patient with acquired immune deficiency syndrome: A case report. *Am J Med* 1990;88:180-183.



175. Mui BSK, Mulligan ME, George WL. Response of HIV-associated disseminated cat scratch disease to treatment with doxycycline. *Am J Med* 1990;89:229-231.
176. Webster GF, Cockerell CJ, Friedman-Kien AE. The clinical spectrum of bacillary angiomatosis. *Br J Dermatol* 1992; 126:535-541.
177. Spach DH, Panther LA, Thorning DR, et al. Intracerebral bacillary angiomatosis in a patient infected with human immunodeficiency virus. *Ann Intern Med* 1992;116:740-742.
178. Schinella RA, Greco MA. Bacillary angiomatosis presenting as a soft-tissue tumor without skin involvement. *Hum Pathol* 1990;21:567-569.
179. Herts BR, Rafii M, Spiegel G. Soft-tissue and osseous lesions caused by bacillary angiomatosis: Unusual manifestations of cat-scratch fever in patients with AIDS. *Am J Radiol* 1991;157:1249-1251.
180. Mabey D, Peeling RW. Lymphogranuloma venereum. *Sex Transm Infect* 2002;78:90–2.
181. Scieux, C, Barnes, R, Bianchi, A, et al. Lymphogranuloma venereum: 27 cases in Paris. *J Infect Dis* 1989; 160:662.
182. Behets, FM, Brathwaite, AR, Hylton-Kong, T, et al. Genital ulcers: Etiology, clinical diagnosis, and associated human immunodeficiency virus infection in Kingston, Jamaica. *Clin Infect Dis* 1999; 28:1086.

183. Ndinya-Achola, JO, Kihara, AN, Fisher, LD, et al. Presumptive specific clinical diagnosis of genital ulcer disease (GUD) in a primary health care setting in Nairobi. *Int J STD AIDS* 1996; 7:201.
184. Rolfs RT, Joesoef MR, Hendershot EF, Rompalo AM, Augenbraun MH, Chiu M, Bolan G, Johnson SC, French P, Steen E, Radolf JD, Larsen S. A randomized trial of enhanced therapy for early syphilis in patients with and without human immunodeficiency virus infection. The Syphilis and HIV Study Group. *N Engl J Med* 1997; 337:307-14.
185. Hook EW, 3rd. Syphilis and HIV infection. *J Infect Dis* 1989; 160:530-4.
186. Hook EW, 3rd, Marra CM. Acquired syphilis in adults. *N Engl J Med* 1992; 326:1060-9.
187. Gourevitch MN, Selwyn PA, Davenport K, Buono D, Schoenbaum EE, Klein RS, Friedland GH. Effects of HIV infection on the serologic manifestations and response to treatment of syphilis in intravenous drug users. *Ann Intern Med* 1993; 118:350-5.
188. Hutchinson CM, Hook EW, 3rd, Shepherd M, Verley J, Rompalo AM. Altered clinical presentation of early syphilis in patients with human immunodeficiency virus infection. *Ann Intern Med* 1994; 121:94-100.
189. Kent ME, Romanelli F (February 2008). "Reexamining syphilis: an update on epidemiology, clinical manifestations, and management".

Ann Pharmacother 42 (2): 226–36. doi:10.1345/aph.1K086. PMID 18212261.

190. Fleming DT, Wasserheit JN. From epidemiological synergy to public health policy and practice: the contribution of other sexually transmitted diseases to sexual transmission of HIV infection. Sex Transm Infect 1999;75:3-17.,
191. Rottingen JA, Cameron DW, Garnett GP. A systematic review of the epidemiologic interactions between classic sexually transmitted diseases and HIV: how much really is known? Sex Transm Dis 2001;28:579-97.
192. Buchacz K, Patel P, Taylor M, et al. Syphilis increases HIV viral load and decreases CD4 cell counts in HIV-infected patients with new syphilis infections. AIDS 2004;18:2075-9.,
193. Koefoed K, Gerstoft J, Mathiesen LR, Benfield T. Syphilis and human immunodeficiency virus (HIV)-1 coinfection: influence on CD4 T-cell count, HIV-1 viral load, and treatment response. Sex Transm Dis 2006;33:143-8.,
194. Palacios R, Jimnez-Oate F, Aguilar M, et al. Impact of syphilis infection on HIV viral load and CD4 cell counts in HIV-infected patients. J Acquir Immune Defic Syndr 2007;44:356-9.
195. Kreiss, J. K., R. Coombs, F. Plummer, K. K. Holmes, B. Nikora, W. Cameron, E. Ngugi, J. O. Ndinya-Achola, and L. Corey. 1989. Isolation

- of human immunodeficiency virus from genital ulcers in Nairobi prostitutes. *J. Infect. Dis.* 160:380–384.
196. Plummer, F. A., M. A. Wainberg, P. Plourde, P. Jessamine, L. J. D’Costa, I. A. Wamola, and A. R. Ronald. 1990. Detection of human immunodeficiency virus type 1 (HIV-1) in genital ulcer exudates of HIV-1-infected men by culture and gene amplification. *J. Infect. Dis.* 161:810–811.
  197. D A Lewis, C A Ison; Testing guidelines for individual sexually transmitted infections; *Sex Transm Infect* 2006;82:iv19-iv20 doi:10.1136/sti.2006.023127.
  198. Sadick N, Kaplan MH, Pahwa SG, et al. Unusual features of scabies complicating human T-lymphotropic virus type III infection. *J Am Acad Dermatol* 1986;15:482-486.
  199. Funkhouser ME, Omohundro C, Ross A, et al. Management of scabies in patients with HIV disease. *Arch Dermatol* 1993;129:911-913.
  200. Rau RC, Baird IM. Crusted scabies in a patient with acquired immunodeficiency syndrome. *J Am Acad Dermatol* 1986;15:1058-1059.
  201. Glover A, Young L, Goltz AW. Norwegian scabies in acquired immunodeficiency syndrome: Report of a case resulting in death from associated sepsis. *J Am Acad Dermatol* 1987;16:396-399.

202. Drabick JJ, Lupton GP, Tompkins K. Crusted scabies in human immunodeficiency virus infection. *J Am Acad Dermatol* 1987; 17:142.
203. Patil Ashwini S, Farah M, Tankhiwale N S, Powar R M, et.al, DEMODICIDOSIS IN PATIENTS WITH AIDS A CASE REPORT. *INDIAN J SEX TRANSM DIS* 2004; VOL. 25 NO. 2, 79.
204. Mathes BM, Douglass MC. Seborrheic dermatitis in patients with acquired immunodeficiency syndrome. *J Am Acad Dermatol* 1985;13:947-951.205.
205. Obuch ML, Maurer TA, Becher B, et al. Psoriasis and human immunodeficiency virus infection. *J Am Acad Dermatol* 1992;27:667-673.
206. Duvic M, Johnson TM, Rapini RP, et al. Acquired immunodeficiency syndrome-associated psoriasis and Reiter's syndrome. *Arch Dermatol* 1987; 123:1622-1632.
207. Green MS, Prystowsky JH, Cohen SR, et al. Infectious complications of erythrodermic psoriasis. *J Am Acad Dermatol* 1996;34:911-914.208.
208. Winchester R, Bernstein DH, Fischer HD, et al. The co-occurrence of Reiter's syndrome and acquired immunodeficiency. *Ann Intern Med* 1987;106:19-26.209.
209. Kaplan MH, Sadick N, McNutt NS, et al.dermatologic findings and manifestations of acquired immunodeficiency syndrome (AIDS). *J Am Acad Dermatol* 1987;16:485-506.210.

210. Farthing CF, Staughton RCD, Payne CM. Skin disease in homosexual patients with acquired immune deficiency syndrome (AIDS) and lesser forms of human T cell leukaemia virus (HTLV III) disease. *Clin Exp Dermatol* 1985;10:3-12.
211. Koehler JE, Quinn FD, Berger TG, et al. Isolation of *Rochalimaea* species from cutaneous and osseous lesions of bacillary angiomatosis. *N Engl J Med* 1992;327:1625-1631.
212. Schwartzman WA. Infections due to *Rochalimaea*: The expanding clinical spectrum. *Clin Infect Dis* 1992;15:893-900.
213. Colebunders R, Mann JM, Francis H, et al. Generalized papular pruritic eruption in African patients With human immunodeficiency virus infection. *AIDS* 1987;1:117-121.
214. Dominey A, Rosen T, Tschen J. Papulonodular demodicidosis associated with acquired immunodeficiency syndrome. *J Am Acad Dermatol* 1989;20:197-201.
215. Ghadially R, Sibbald RG, Walter JB, et al. Granuloma annulare in patients with human immunodeficiency virus infections. *J Am Acad Dermatol* 1989;20:232-235.
216. James WD, Redfield RR, Lupton GP, et al. A papular eruption associated with human T cell lymphotropic virus type III disease. *J Am Acad Dermatol* 1985;13:563-566.

217. Shapiro RS, Samorodin C, Hood AF. Pruritus as a presenting sign of acquired immunodeficiency syndrome. *J Am Acad Dermatol* 1987;16:1115-1117.
218. Jaffe D, May LP, Sanchez M, et al. Staphylococcal sepsis in HIV antibody seropositive psoriasis patients. *J Am Acad Dermatol* 1991;24:970-972.
219. Rosenthal D, LeBoit PE, Klumpp L, et al. Human immunodeficiency virus-associated eosinophilic folliculitis. A unique dermatosis associated with advanced human immunodeficiency virus infection. *Arch Dermatol* 1991;127:206-209.220.
220. Holmberg K, Meyer RD. Fungal infections in patients with AIDS and AIDS-related complex. *Scand J Infect Dis* 1986;18:179-192.
221. Gordin FM, Simon GL, Wofsy CB, et al. Adverse reactions to trimethoprim-sulfamethoxazole in patients with the acquired immunodeficiency syndrome. *Ann Intern Med* 1984;100:495-499.
222. Ong ELC, Mandal BK. Multiple drug reactions in a patient with AIDS. *Lancet* 1989;2:976-977.223.
223. Des Jarlais DC, Marmor M, Thomas P, et al. Kaposi's sarcoma among four different AIDS risk groups. *N Engl J Med* 1984;310:1119.
224. Friedman-Kien AE, Saltzman BR, Cao YZ, et al. Kaposi's sarcoma in HIV-negative homosexual men. *Lancet* 1990;335:168-169.

225. Chang Y, Cesarman E, Pessin MS, et al. Identification of herpesvirus-like sequences in AIDS-associated Kaposi's sarcoma. *Science* 1994;266:1865-1869.
226. Cesarman E, Chang Y, Moore PS, et al. Kaposi's sarcoma-associated herpesvirus-like DNA sequences in AIDS-related body-cavity-based lymphomas. *N Engl J Med* 1995;332:1186-1191.
227. Buonaguro FM, Tornesello ML, Beth-Giraldo E, et al. Herpesvirus-like DNA sequences detected in endemic, classic, iatrogenic and epidemic Kaposi's sarcoma (KS) biopsies. *Int J Cancer* 1996;65:25-28.
228. Chang Y, Ziegler J, Wabinga H, et al. Kaposi's sarcoma-associated herpesvirus and Kaposi's sarcoma in Africa. *Arch Int Med* 1996;156:202-204.
229. Lefrere JJ, Meyohas MC, Mariotti M, et al. Detection of human herpesvirus 8 DNA sequences before the appearance of Kaposi's sarcoma in human immunodeficiency virus (HIV)-positive subjects with a known date of HIV seroconversion. *J Infect Dis* 1996;174:283-287.
230. Luppi M, Barozzi P, Maiorana A, et al. Frequency and distribution of herpesvirus-like DNA sequences (KSHV) in different stages of classic Kaposi's sarcoma and in normal tissues from an Italian population. *Int J Cancer* 1996;66:427-431.
231. Noel J-C, Hermans P, Andre J, et al. Herpesvirus-like DNA sequences and Kaposi's sarcoma. *Cancer* 1996;77:2132-2136.



232. Lemlich G, Schwam L, Lebwohl M. Kaposi's sarcoma and acquired immunodeficiency syndrome. Post-mortem findings in 24 cases. *J Am Acad Dermatol* 1987;16:319-325.
233. Janier M, Vignon MD, Cottenot F. Spontaneously healing Kaposi's sarcoma in AIDS. *N Engl J Med* 1985;312:1638-1639.234.
234. Harnly ME, Swan SH, Holly EA, Kelter A, Padian N. Temporal trends in the incidence of non-Hodgkin's lymphoma and selected malignancies in a population with a high incidence of acquired immunodeficiency syndrome (AIDS). *Am J Epidemiol.* 1988 Aug;128(2):261-7.
235. Kristal AR, Nasca PC, Burnett WS, Mikl J. Changes in the epidemiology of non-Hodgkin's lymphoma associated with epidemic human immunodeficiency virus (HIV) infection. *Am J Epidemiol.* 1988 Oct;128(4):711-8.
236. Hamilton-Dutoit SJ, Pallesen G, Franzmann MB, Karkov J, Black F, Skinhoj P, Pedersen C. AIDS-related lymphoma. Histopathology, immunophenotype, and association with Epstein-Barr virus as demonstrated by in situ nucleic acid hybridization. *Am J Pathol.* 1991 Jan;138(1):149-63.237.
237. Beral V, Peterman T, Berkelman R, Jaffe H. AIDS-associated non-Hodgkin lymphoma. *Lancet.* 1991 Apr 6;337(8745):805-9.

238. Baumgartner JE, Rachlin JR, Beckstead JH, Meeker TC, Levy RM, Wara WM, Rosenblum ML. Primary central nervous system lymphomas: natural history and response to radiation therapy in 55 patients with acquired immunodeficiency syndrome. *J Neurosurg.* 1990 Aug;73(2):206-11.
239. Formenti SC, Gill PS, Lean E, Rarick M, Meyer PR, Boswell W, Petrovich Z, Chak L, Levine AM. Primary central nervous system lymphoma in AIDS. Results of radiation therapy. *Cancer.* 1989 Mar 15;63(6):1101-7.
240. Gill PS, Levine AM, Meyer PR, Boswell WD, Burkes RL, Parker JW, Hofman FM, Dworsky RL, Lukes RJ. Primary central nervous system lymphoma in homosexual men. Clinical, immunologic, and pathologic features. *Am J Med.* 1985 May;78(5):742-8.241.
241. Knowles DM, Chamulak GA, Subar M, Burke JS, Dugan M, Wernz J, Slywotzky C, Pelicci G, Dalla-Favera R, Raphael B. Lymphoid neoplasia associated with the acquired immunodeficiency syndrome (AIDS). The New York University Medical Center experience with 105 patients (1981-1986). *Ann Intern Med.* 1988 May;108(5):744-53.
242. Ziegler JL, Beckstead JA, Volberding PA, Abrams DI, Levine AM, Lukes RJ, Gill PS, Burkes RL, Meyer PR, Metroka CE, et al. Non-Hodgkin's lymphoma in 90 homosexual men. Relation to generalized

lymphadenopathy and the acquired immunodeficiency syndrome. N Engl J Med. 1984 Aug 30;311(9):565-70.

243. Kaplan LD, Abrams DI, Feigal E, McGrath M, Kahn J, Neville P, Ziegler J, Volberding PA. AIDS-associated non-Hodgkin's lymphoma in San Francisco. JAMA. 1989 Feb 3;261(5):719-24.244.

244. Lobo DV, Chu P, Grekin RC, et al. Nonmelanoma skin cancers and infection with the human immunodeficiency virus. Arch Dermatol 1992;128:623-627.

245. Sitz KV, Keppen M, Johnson DF. Metastatic basal cell carcinoma in acquired immunodeficiency syndrome-related complex. JAMA 1987;257:340-343.

246. Maurer TA, Vin Christian K, Kerschmann RL, et al. Cutaneous squamous cell carcinoma in HIV-infected patients - a study of epidemiologic risk factors, human papillomavirus and p53 expression. Arch Dermatol 1997;133(5):577-83.

247. Crane GA, Variakojis D, Rosen ST, et al. Cutaneous T-cell lymphoma in patients with human immunodeficiency virus infection. Arch Dermatol 1991;127:989-994.

248. Nahass GT, Kraffert CA, Penneys NS. Cutaneous T-cell lymphoma associated with the acquired immunodeficiency syndrome. Arch Dermatol 1991;127:1020-1022.

249. Penneys NS, Hicks B. Unusual cutaneous lesions associated with acquired immunodeficiency syndrome. *J Am Acad Dermatol* 1985;13:845-852.
250. Jovanovic M, Kihiczak G, Robert A, Schwartz. Hidradenitis Suppurativa Available from:  
<http://emedicine.medscape.com/article/1073117-overview>. [last accessed on 2010 Jun 23] [last updated on 2010 May 12].
251. Rapini Ronald P, Bologna JL, Jorizzo Joseph L. *Dermatology*. Vol. 2. St. Louis: Mosby; 2007.
252. Ravi Khambhati, Priyanka Singhal, YS Marfatia et al. Hidradenitis suppurativa in AIDS. *Indian J of sexually transmitted diseases* 2010; 31(1):45-46.
253. Thappa DM. Mucocutaneous manifestations of HIV infection and AIDS. In: Kumar B, Gupta S, editors. *Sexually transmitted infections*. 1st ed. New Delhi: Elsevier, 2005. p. 673-93.
254. Colven R, Spach DH. Generalised cutaneous manifestations of STD/HIV infection: typical presentations, differential diagnosis and management. In: Holmes KK, Mardh PA, Sparling PF, et al, editors. *Sexually transmitted diseases*. 3rd ed. New York: McGraw-Hill; 1999. p. 873-86.

255. Diven DG, Newton RC, Ramsey KM. Heightened cutaneous reactions to mosquito bites in patients with acquired immunodeficiency syndrome receiving zidovudine. *Arch Intern Med* 1988;148:2296.
256. Penneys NS, Nayar JK, Bernstein H, et al. Chronic pruritic eruption in patients with acquired immunodeficiency syndrome associated with increased antibody titers to mosquito salivary gland antigens. *J Am Acad Dermatol* 1989;21:421-425.257.
257. Toback AC, Longley J, Cardullo AC, et al. Severe chronic photosensitivity in association with acquired immunodeficiency syndrome. *J Am Acad Dermatol* 1986;15:1056-1057.
258. Torssander J, Karisson A, Manson LM, et al. Dermatophytosis and HIV infection: a study in homosexual men. *Acta Derm Venereol.* 1988;68:53-6.
259. Prose NS, Abson KG, Scher RK. Disorders of the nail and hair associated with human immunodeficiency virus infection. *Int J Dermatol.* 1992; 31: 453-7.
260. Leonidas JR. Hair alteration in black patients with acquired immunodeficiency syndrome. *Cutis.* 1987;39:537-8.
261. Kichelow T, Schmidt U, Ingato S. Changes in the hair of black patients with AIDS. *J Infect Dis.* 1988;157:394-5.

262. Straka B, Whitaker DL, Morrison SH, et al. Cutaneous manifestation of acquired immunodeficiency syndrome in children. *J Am Acad Dermatol.*1988;18:1089- 102.
263. Casanova JM, Pugi T, Rubio M. Hypertrichosis of the eyelashes in acquired immunodeficiency syndrome [letter]. *Arch Dermatol.*1987;123:1599-601.
264. Schnewetter RS, Nelson EB. Alopecia areata and the acquired immunodeficiency syndrome-related complex [letter].*Ann Intern Med.* 1986;104:287.
265. Lafeuillade A, Quilichini R, Chaffnojon P, et al. Alopecia universalis in a homosexual man seropositive for human immunodeficiency virus, *J Acquir Immune Defic Syndr.* 1990;3:1019.
266. Farthing CP, Brown SE, Straughten RCD, et al. A colour atlas of AIDS. London:Wolfe Medical Publications;1986.
267. Duvic M, Rapini R, Hoots W. human immunodeficiency virus associated vitiligo: expression of autoimmunity with immunodeficiency? *J Am Acad Dermatol.*1987;17: 656-62.
268. Sehgal VN, Jain S. Onychomycosis –clinical perspective. *Int J Dermatol.*2000;39:241-9.
269. Criton et al. Dermatological manifestations of human immunodeficiency virus infected/acquired immunodeficiency patients

in a referral hospital in Central Kerala. Indian J Dermatol Venereol Leprol 1995; 61 :89-90.

270. Muhlemann MF, et al. Early warning skin signs in AIDS and persistent generalized lymphadenopathy. Br J Dermatol 1986; 144: 419-424.
271. Goodman DS, et al. Prevalence of cutaneous diseases in patients with AIDS/AIDS related complex. J Am Acad Dermatol 1987; 17: 210-220.
272. Matis WL, et al. Dermatologic findings associated with human immunodeficiency virus infection. J Am Acad Dermatol 1987 ; 17: 746-751.
273. Valle SL. Dermatologic findings related to HIV infection in high risk individuals. J Am Acad Dermatol 1987; 17: 951-961.
274. Alesi E, et al. Mucocutaneous markers in patients infected with human immunodeficiency virus. J Am Acad Dermatol 1988; 19: 290-297.
275. Kar HK, et al. Mucocutaneous disorders in HIV positive patients. Indian J Dermatol Venereol Leprol 1996; 62 : 283-285.
276. Kumarasamy N, et al. Dermatologic manifestations among human immunodeficiency virus patients in South India. Int J Dermatol 2000 ;39:192-195.
277. Jindal N, et al. HIV seroprevalence and HIV associated dermatoses among patients presenting with skin and mucocutaneous disorders. Indian J Dermatol Venereol Leprol 2009; 75(3): 283-286.

278. Singh A, Thappa DM, Hamide A. The spectrum of mucocutaneous manifestations during the evolutionary phases of HIV disease: an emerging Indian scenario. *J Dermatol*. 1999 May;26(5):294-304.
279. Kar HK, Narayan R, Gautam RK, Jain RK, Doda V, S. Mucocutaneous disorders in HIV positive patients. *Indian J Dermatol Venereol Leprol* 1996;62:283-5.
280. Ajay.S et al.Non infectious cutaneous manifestations of HIV/AIDS.Indian Journal of Sexually Transmitted Diseases.2007;Vol 28(1):19.
281. Singh .H et al.Dermatological Manifestations in HIV infected patients at a Tertiary care Hospital in aTribal region of Chhattisgarh,India. *Indian J Dermatol* Octo-december 2009;54(4):338-341.
282. Crump JA, Tyrer MJ, Lloyd-Owen SJ, Han LY, Lipman MC, Johnson MA. Miliary TB with paradoxical expansion of intracranial tuberculomas complicating HIVinfection in a patient receiving HAART. *Clin Infect Dis* 1998;26:1008-9.
283. Martineuk F, Rao SD, Rea TH, Glickman MS, Rom JW, Cabrera A, *et al*. Leprosy as IRIS in HIV positive persons *Emerg Infect Dis* 2007;13:1438.
284. Mehta S, Padhir B, Shah B. Leprosy presenting as IRIS. *Indian J STDs* 2008;29:96-7.



285. Nair SP, Moorthy KP, Suprakasan S. Clinico-epidemiological study of HIV patients in Trivandrum. Indian J Dermatol Venereol Leprol 2003;69:100-3.
286. Sharma A, Vora R, Modi M, Sharma A, Marfatia Y. Adverse effects of antiretroviral treatment. Indian J Dermatol Venereol Leprol 2008;74:234-7.
287. Bhandary PG, Kamath NK, Pai GS, Rao G. Cutaneous manifestations of HIV infection. Indian J Dermatol Venereol Leprol 1997;63:35-7.

## **PROFORMA**

OP No:

DATE:

Name : \_\_\_\_\_

Age :

Sex :

Address :

Occupation :

Income:

Complaints :

Duration:

1.

2.

3.

### ***History of Sexual exposure /Risk to STD***

#### ***Present History:***

Evolution and spread of lesion  
H/o recurrence  
H/o Mucosal involvement  
H/o prior drug intake  
H/o fever/ weight loss/ diarrhoea  
H/o altered taste/ dysphagia

***Past History:***

***Family history:***

Similar illness in family

***Treatment history:***

***Personal history:***

***General examination:***

***Systemic examination:***

***Dermatological examination:***

Skin:

Type of lesion

Distribution

Mucosa:

Oral

Genital

Scalp:

Hair and nail:

Palms and Soles:

SKIN DISEASES			
Infective	Bacterial	Bacterial folliculitis	
		Boil	
		Impetigo	
		Skin abscess	
		Syphilis(1° & 2°)	
		Tuberculosis	
		Atypical mycobacterium	
		Bacillary angiomatosis	
	Fungal	Dermatophytosis	
		Pityriasis versicolor	
		Candidiasis	
		Cryptococcosis	
		Penicilliosis	
	Viral	Herpes Zoster	
		Herpes Simplex	
		Molluscum Contagiosum	
		Wart	
	Arthropod	Scabies	
Inflammatory		Cutaneous drug eruption	
		Eosinophilic folliculitis	
		Seborrhoeic dermatitis	
		Psoriasis	
		Atopic eczema	
		Xerosis,ichthyosis and asteatotic dermatitis	
		Pruritic papular eruption	
\Neoplastic		Kaposi's sarcoma	
		Non-Hodgkin's Lymphoma	
Miscellaneous		Lipodystrophy syndrome	
		Conditions involving nails and hairs	

## INVESTIGATION

### ***Blood:***

Hb

TC

DC

ESR

Platelet count

### ***Blood VDRL :***

***LFT*** :  
Billirubin... Total:  
Direct:  
SGOT :  
SGPT :  
ALP :  
Sr Albumin :  
Globulin :

### ***Urine Examination :***

### ***Mantoux Test :***

### ***CD4 Count :***

### ***Scraping for Fungus :***

### ***Staining :***

### ***Biopsy :***

### ***Culture :***

### **Follow up:**

## **ABBREVIATIONS**

AIDS	Acquired immunodeficiency syndrome
HIV	Human immunodeficiency virus
KS	Kaposi's sarcoma
ART	Anti retroviral therapy
IDU	Intra venous drug use
STD	Sexually transmitted disease
ARV	Antiretroviral drugs
MTCT	Mother to child transmission
RT PCR	Reverse transcriptase polymerase chain reaction
CD	Cluster differentiation
OHL	Oral hairy leukoplakia
MAC	Mycobacterium avium complex
CMV	Cytomegalovirus
PCP	Pneumocystis carinii pneumonia
OPC	Oropharyngeal candidiasis
HSV	Herpes simplex virus
EBV	Epstein barr virus
VZV	Varicella zoster virus
HPV	Human papilloma virus

HBV	Hepatitis B virus
HCV	Hepatitis C virus
TB	Tuberculosis
BA	Bacillary angiomatosis
OI	Opportunistic infection
HS	Hydradenitis suppurativa
MC	Molluscum contagiosum
PR	Pityriasis rosea
HZ	Herpes zoster
TV	Tinea versicolor
PPE	Pruritic papular eruption
PSE	Photo sensitive eczema
AV	Acne vulgaris
LP	Lichen planus
DM	Diabetes mellitus
HTN	Hypertension
IRIS	Immune reconstitution inflammatory syndrome

---

---

# *Master Chart*

---

---



SI NO	AGE	SEX	LOCATION	OCCUPATION	RISK TO STD	PAST HISTORY	FAMILY HISTORY		ART	DERMATOLOGICAL EXAMINATION								SKIN DISEASES				CD4 COUNT	HOPST
							SPOUSE	CHILDREN		SKIN		MUCOSA			HAIR	NAIL	PALM	SOLES					
										TYPE OF LESION	DISTRIBUTION	ORAL	GENITAL	SCALP									
1	40	M	CBE	UNSK	EMC	NIL	NR	NR	ART	Vesicles	Both UL	Glossitis	N	Silvery White Scale	N	N	N	N	H 2, Psoriasis	234	-		
2	31	F	CBE	UNSK	PMC	NIL	R	NR	ART	Papules with central umbilication	Right face , eye lid,	N	N	N	N	N	N	N	MC, plane wart	178	V.plana		
									Flat topped papules	Fore head, neck & back													
3	37	M	CBE	SK	EMC	NIL	R	NR	No	N	-	White hairy plaque on the right lateral side of tongue	N	N	N	N	N	OHL	150	-			
4	42	M	CBE	SK	EMC	NIL	NR	NR	No	N	-	Glossitis	N	N	N	N	N	Oesophageal Candidiasis	90	-			
5	31	M	CBE	SK	MSM	NIL	R	NR	ART	papules, central umbilication	Face	N	N	N	N	N	N	M.C	64	-			
6	33	M	CBE	UNSK	PMC & EMC	NIL	NR	NR	No	shiny nodules, stuck on appearance	Face, Ear,	N	N	N	N	N	N	Histoid hansen	370	histoid			
7	42	M	POL	SK	PM	NIL	R	NR	No	Groups of vesicles, clear fluid	left UL	N	N	N	N	N	N	H 2	270	-			
8	45	M	CBE	SK	PMC	NIL	R	R	ART	N	N	N	N	N	HPG	N	N	Onychomycosis	112	-			
9	30	F	CBE	SK	EMC	NIL	NR	NR	No	Groups of vesicles with clear fluid	Right thigh	N	N	N	N	N	N	H 2	290	-			
10	55	M	TIR	UNSK	Denies	NIL	R	NR	ART			Multiple ulcer with erythematous base on buccal muocsa	N	N	N	N	N	Aphthous ulcer	200	-			
11	45	M	CBE	UNSK	EMC&PMC	NIL	NR	NR	ART	Wheals	Back	N	N	N	N	LM	N	Urticaria, LM	211	-			
12	29	F	TIR	HW	EMC	NIL	NR	R	No	papules with Excoriation	Face, UL, back & legs	N	N	N	N	N	N	PPE	180	-			
13	33	M	CBE	SK	EMC&PMC	NIL	R		No	central clearing & raised borders	multiple papules	N	N	N	N	N	N	T. barbae, PPE	134	-			
14	34	F	CBE	SK	Denies	NIL	R	NR	ART	papules with Excoriation	fore arm & legs	N	N	N	N	N	N	PPE	220	-			
15	29	F	TIR	SK	PMC	NIL	R	R	ART	central clearing & raised borders	left of abdomen	N	N	N	N	N	N	T. corporis	421	-			
16	40	F	ANR	UNSK	EMC&PMC	NIL	R	NR	ART	papules with Excoriation	fore arms	N	N	N	N	N	N	PPE	180	-			
17	37	F	CBE	SK	EMC	NIL	R	No	ART	Groups of vesicles with clear fluid	left UL & upper back	N	N	N	N	N	N	H2	133	-			
18	34	F	SLM	HW	EMC&PMC	PT	R	NR	ART	Multiple pustules & sinuses	axillae & gluteal region	N	N	N	N	N	N	Hidradenitis suppurativa	406	-			
19	37	M	CBE	SK	EMC&PMC	NIL	R	R	No	erythematous plaques silvery scales	elbows, scalp & knees	N	N	N	N	N	N	psoriasis	421	Psoriasis			
20	30	F	CBE	HW	PMC	PT	NR	NR	ART	vesicles, hyper pigmented patch	all fingers, cheeks	N	N	N	N	N	N	pompholyx, melasma	494	-			
21	35	F	POL	HW	BT	NIL	NR	NR	No	Multiple papules	fore arms & legs	White linear plaque over lateral part of tongue	N	N	N	N	N	OHL, PPE	180	-			
22	26	M	CBE	UNSK	BT	NIL	NR	NR	No	Groups of vesicles with clear fluid	left thigh & back	N	N	N	N	N	N	H2	260	-			
23	40	M	TIR	UNSK	Denies	NIL	R	NR	ART	Multiple papules & erosions	Legs	N	N	N	N	N	N	PPE	127	-			
24	28	F	CBE	UNSK	BT	PT	R	R	ART	Dry scaly hypo pigmented patches	forearms & legs	N	N	N	N	N	N	Xerosis, Asteatotic eczema	122	-			
25	52	M	CBE	UNSK	EMC&PMC	TYPH	R	NR	ART	Multiple papules & erosions	forearms & legs	N	N	N	N	N	N	PPE	210	-			
26	50	M	CBE	UNSK	PM	NIL	R	NR	No	multiple papules	Face	N	N	N	N	N	N	PPE	130	-			
27	34	M	ERD	SK	EMC	HTN	R	NR	ART	Scaly plaque	right wrist	N	N	Fine greasy yellowish scale	N	N	N	Seborrheic dermatitis, Xerosis	408	-			
28	47	F	CBE	HW	BT	TB, LN	NR	NR	ART	Multiple papules & erosions	fore arms & legs	N	N	N	N	N	N	PPE	160	-			
29	37	F	CBE	SK	PMC	NIL	R	NR	ART			N	Multiple Shallow ulcers with polycyclic boardsers	N	N	N	N	Herpes Simplex	474	-			
30	39	M	CBE	SK	PMC	NIL	R	R	ART	Multiple pustules& sinuses	Axillae	N	N	N	N	N	N	Hidradenitis suppurativa	282	-			
31	67	M	TIR	SK	EMC&PMC	NIL	NR	NR	ART	scaly plaque	forearms & legs	Curdy white plaque on tongue	N	N	N	N	N	Oral Candidiasis, Ichthyosis	80	-			
32	30	M	SLM	UNSK	PM	NIL	UNM	-	ART	Warty papules	penis & scrotum	N	N	N	N	N	N	Common Wart	544	-			
33	40	F	CBE	HW	EMC	PT	NR	NR	No			white plaque over tongue	N	N	N	N	N	Oral Candidiasis	234	-			
34	29	F	TIR	HW	EMC&PMC	NIL	R	NR	ART	Abscess with discharge	left lower back	N	N	N	N	N	N	N	Skin abscess	123	-		
35	34	F	CBE	SK	PM	NIL	R	NR	No	Multiple papules	Face & neck	N	N	N	N	N	N	PPE	126	-			
36	58	M	CBE	UNSK	EMC&PMC	NIL	NR	NR	No	Groups of vesicles with clear fluid	left chest & back	N	N	N	N	N	N	H2	184	-			
37	38	F	KUR	SK	Denies	NIL	R	R	ART	hyper pigmented patch	Fore head & back	N	N	N	N	N	N	PSE	444	-			
38	40	M	CBE	SK	BT	NIL	R	R	ART	multiple pustules	scrotum	N	N	N	N	N	N	Skin abscess	216	-			
39	38	F	CBE	HW	EMC	NIL	R	R	ART	Multiple papules	forearms & legs	N	N	N	N	N	N	PPE	96	-			
40	32	F	TIR	HW	EMC&PMC	NIL	R	NR	ART	hypopigmented macules & patches	neck & back	N	N	N	N	N	N	TV	260	-			
41	33	M	TIR	SK	PM	NIL	R	NR	No	multiple pustules	gluteal & perianal region	N	N	N	N	N	N	folliculitis	308	-			
42	24	F	CBE	HW	1st Husband	NIL	NR	NR	No	plaques with collarette of scales	forearms, back & legs	N	N	N	N	N	N	PR	618	-			
43	36	F	CBE	UNSK	Denies	NIL	R	NR	ART	Groups of vesicles with clear fluid	Right UL	N	N	N	N	N	N	H2	97	-			
44	35	M	POL	SK	PM	PT	UNM	-	ART	Groups of vesicles with clear fluid	Left mandibular & neck	N	N	N	N	N	N	H2	421	-			
45	42	M	CBE	SK	EMC&PMC	NIL	R	NR	ART	Multiple papules	Fore arm	N	N	N	N	N	N	PPE	130	-			
46	47	F	CBE	UNSK	Denies	NIL	R	-	ART	Multiple papules	forearms & legs	N	N	N	N	N	N	PPE	196	-			
47	45	F	CBE	UNSK	BT	NIL	NR	NR	ART	N		N	Curdy white discharge	N	N	N	N	VVC	283	-			
48	30	F	TIR	HW	1st Husband	NIL	NR	R	ART	Multiple papules	forearms, legs & back	N	N	N	N	N	N	PPE	157	-			
49	54	M	CBE	SK	EMC&PMC	NIL	NR	NR	ART	Multiple erythematous Papules	All over the body	N	N	N	N	N	N	Nevirapine rash	213	-			
50	30	F	SLM	HW	BT	NIL	NR	NR	ART	hyper pigmented patch	both cheeks	N	Curdy white discharge	N	N	N	N	Melasma, VVC	394	-			
51	37	M	POL	SK	PM	PT	R	NR	ART	Lichenified Scaly plaque	left leg	N	N	N	N	LM	N	Eczema, LM	507	-			



52	40	F	TIR	HW	EMC	NIL	NR	NR	ART	Dry scaly patches	forearms, chest & abdomen	N	N	N	N	N	N	N	Xerosis	188	-	
53	29	F	TIR	UNSK	EMC&PMC	PT	R	NR	ART	papules, Pustules & comedones	Face	N	N	N	N	N	N	N	AV	439	-	
54	32	M	CBE	UNSK	PM	NIL	NR	NR	ART	Multiple papules	forearms, legs & face	N	N	N	N	N	N	N	PPE	156	-	
55	42	M	PKD	UNSK	EMC&PMC	NIL	R	NR	ART	central clearing & raised borders	Left thigh & buttocks	N	N	N	N	N	HPG	N	T. corporis, Onychomycosis	427	-	
56	25	F	TIR	SK	BT	NIL	NR	NR	ART	papules & hypopigmented patches	forearms, legs & back	N	N	N	N	N	N	N	PPE & PSE	225	-	
57	42	M	SLM	SK	PM	PT	-	-	ART	Multiple erythematous Papules	Chest, back, abdomen & UL	N	N	N	N	N	N	N	Chicken pox	512	-	
58	41	M	CBE	SK	PM	NIL	-	-	ART	hyper pigmented Scaly plaque	dorsum of right hand	N	N	N	N	N	N	N	Eczema	469	-	
59	36	M	CBE	SK	EMC	NIL	NR	NR	No	erythematous plaques, silvery scale	scrotum	Angular Chelitis	N	N	N	N	N	N	Psoriasis, Angular Chelitis	386	Psoriasis	
60	32	F	CBE	SK	Denies	NIL	UNK	NR	ART	central clearing & raised borders	axillae & groins	N	N	N	N	N	N	N	T. corporis & T. cruris	664	-	
61	32	M	CBE	SK	EMC	PT	NR	NR	No	papules, Pustules & comedones	face & back	N	N	N	N	N	N	N	AV	230	-	
62	38	M	SLM	UNSK	EMC&PMC	PT	NR	NR	ART	erosions	lower lip	erosions over buccal mucosa	N	N	N	N	N	N	Herpes Simplex	216	-	
63	30	M	CBE	SK	PM	PT	UNM	-	No	multiple verrucous papules	right thumb	N	N	N	N	N	N	N	Common Wart	589	Wart	
64	33	M	POL	UNSK	EMC&PMC	PT	NR	NR	ART	central clearing & raised borders	L forearm, face & right leg	N	N	N	N	N	N	N	Common Wart	249	-	
65	38	F	POL	UNSK	Denies	NIL	R	NR	ART	violaceous papules & plaques	UL,LL,chest & back	erosions over buccal mucosa	N	N	N	N	N	N	LP	320	LP	
66	36	M	CBE	SK	EMC&PMC	NIL	UNM	-	ART	erosions & crusting	lower lip	N	N	N	N	N	N	N	Herpes Simplex	673	-	
67	42	F	CBE	UNSK	EMC	NIL	R	NR	No	vesicles with erosions & crusting	right leg & sacral area	N	N	N	N	N	N	N	H2	210	-	
68	31	F	CBE	HW	EMC&PMC	NIL	R	NR	No	multiple verrucous papules	dorsum of both hands	N	N	N	N	N	N	N	Common Wart	207	-	
69	31	F	CNR	UNSK	EMC&PMC	NIL	R	NR	ART	multiple papules	face & both forearms	N	N	N	N	N	LM	N	PPE,melanonychia	203	-	
70	35	F	TIR	UNSK	Denies	NIL	R	NR	ART	hyperpigmented patch	both UL & face,both cheeks	N	N	N	N	N	N	N	PPE,melasma	243	-	
71	45	F	POL	UNSK	EMC&PMC	DM	R	NR	ART	excoriations & hyperpigmentation	bothUL,LL,chest&back	N	N	N	N	N	N	N	scabies	426	-	
72	42	M	CBE	UNSK	PMC	NIL	R	NR	ART	multiple papules	face & both forearms	N	N	N	N	N	N	N	PPE	180	-	
73	40	F	CBE	UNSK	Denies	TB LN	NR	NR	ART	multiple papules with umbilication	lips & face	N	N	N	N	N	N	N	MC	271	-	
74	35	M	SLM	UNSK	EMC	NIL	R	NR	No	N		erosions over glans penis	N	N	N	N	N	N	Herpes Simplex	210	-	
75	43	M	CBE	SK	PMC	HD	R	NR	ART	Hyper pigmented Scaly patch	both lower legs	N	N	N	N	N	N	N	Xerosis	337	-	
76	37	M	TIR	UNSK	EMC	PT	R	NR	ART	multiple papules	both fore arms, legs & foot	N	N	N	N	N	N	ITR	N	PPE, Candidiasis	190	-
77	30	M	CBE	SK	PMC	NIL	R	R	ART	erythematous plaque, thickened N	Right forearm, above right eye, back & scalp	N	N	N	N	N	N	N	Bor Tub & reaction type 1	215	Bor Tub, reaction	
78	43	M	TIR	UNSK	EMC&PMC	NIL	UNM		ART	Annular scaly patch multiple papules	Anterior neck face	white plaque over tongue	N	N	N	N	N	N	Seborrheic dermatitis, PPE, oral candidiasis	200	-	
79	28	M	TIR	SK	BT	PT	NR	NR	ART	Multiple hyper pigmented papules	left forehead	N	N	N	N	N	N	N	LP	680	LP	
80	50	M	POL	UNSK	BT	NIL	UNM		No	depigmented macules & patches	UL & LL, lips, h&s & scrotum	Glossitis	N	N	N	N	N	DPIG	N	Vitiligo	90	-
81	33	F	CBE	UNSK	EMC&PMC	NIL	R	NR	No	vesicles & pustules with crusting	left side of the face	N	N	N	N	N	N	N	H2	240	-	
82	34	M	POL	SK	BT	PT	R	NR	No	N		white plaque over tongue	N	N	N	N	N	N	Oral Candidiasis	220	-	
83	35	F	POL	HW	EMC&PMC	NIL	R	NR	No	Multiple vesicles & erosions	Left angle of mouth	N	N	N	N	N	N	N	Herpes Simplex	113	-	
84	34	F	CBE	HW	BT	NIL	R	NR	ART	papules, hyperpigmented patches	Fore arm, legs & back, cheeks & nose	N	N	N	N	N	LM	N	PPE, melasma, melanonychia	76	-	
85	43	F	TIR	HW	EMC&PMC	NIL	R	NR	No	N		Multiple Shallow ulcers with polycyclic borders	N	N	N	N	N	N	Herpes Simplex	220	-	
86	36	M	TIR	UNSK	EMC	PT	NR	NR	ART	central clearing & raised borders	gluteal region	N	N	N	N	N	N	N	T. corporis	472	-	
87	34	M	TIR	UNSK	EMC	PT	NR	NR	ART	N		white plaque over tongue	N	N	N	N	N	N	Oral Candidiasis	68	-	
88	28	F	TIR	HW	EMC&PMC	PT	R	NR	ART	N		Multiple Shallow ulcers with polycyclic	N	N	N	N	N	N	Herpes Simplex	94	-	
89	37	F	ERD	UNSK	PM	NIL	UNM	-	ART	grouped vesicles & pustules	right side of chest & axilla	Glossitis	N	N	N	N	N	N	H2	378	-	
90	45	M	TIR	UNSK	PMC	NIL	NR	NR	ART	grouped vesicles & pustules	left thigh medial aspect & leg	Glossitis	N	N	N	N	N	N	H2	46	-	
91	31	F	CBE	UNSK	EMC&PMC	NIL	R	NR	No	grouped vesicles & pustules	left thigh	Glossitis	N	N	N	N	N	N	H2	207	-	
92	30	F	CBE	UNSK	PM	NIL	R	R	No	multiple papules	bohy fore arms, back, legs & foot	N	N	N	N	N	N	N	PPE	249	-	
93	49	M	POL	UNSK	EMC	PT	NR	NR	ART	central clearing & raised borders	back	N	N	N	N	N	N	N	T. corporis	302	-	
94	70	M	TIR	UNSK	EMC&PMC	NIL	R	NR	No	central clearing & raised borders	both groin	N	N	N	N	N	N	N	T. cruris	658	-	
95	25	F	ERD	UNSK	BT	NIL	R	NR	No	erythematous plaques, silvery scale	Scalp, back of the ear, neck & back	N	N	N	N	N	N	N	Psoriasis	628	Psoriasis	
96	39	M	CBE	SK	PM	NIL	UNM	-	ART	central clearing & raised borders	both UL, legs & back	N	N	N	N	N	N	N	T. corporis	89	-	
97	32	M	CBE	SK	EMC&PMC	NIL	R	NR	No	multiple hypopigmented patches	both forearms,back & anterior neck	N	N	N	N	N	N	N	PSE	547	-	
98	40	F	CBE	HW	EMC&PMC	NIL	R	NR	ART	N		Multiple Shallow ulcers with polycyclic borders	N	N	N	N	N	N	Herpes Simplex	169	-	
99	35	M	CBE	SK	I V drug	PT	UNM	-	ART	multiple papules	both forearms & legs	N	N	N	N	N	N	N	PPE	140	-	
100	40	F	CBE	HW	EMC&PMC	PT	R	NR	No	multiple papules with umbilication	right eyelid, left cheek, nose & right shoulder	N	N	N	N	N	N	N	MC	68	-	

## KEY TO THE MASTER CHART

UNSK	Unskilled workers
SK	Skilled workers
HW	House wife
EMC	Extra marital contact
MSM	Male having sex with male
PTB	Pulmonary Tuberculosis
R	HIV reactive
NR	HIV nonreactive
UNM	Unmarried
Unkn	Unknown HIV status
P+	Pallor present
UL	Upper limb
LL	Lower limb
T.barbae	Tinea barbae
T. corporis	Tinea corporis
M	Male
F	Female
CBE	Coimbatore
POL	Pollachi
TIR	Thirpur
ANR	Annoor
SLM	Salem

KUR	Karur
ERD	Erode
PKD	Palakad
CNR	Coonoor
PM	Promiscuous
BT	Blood Transfusion
TYPH	Typhoid
TBLN	Tuberculous Lymphadenitis
HD	Hansen's Disease
N	Normal
VVC	Vulvo Vaginal Candidiasis
LM	Longitudinal Melanonychia
HPG	Hyper pigmentation
ITR	Intertrigo
DPIG	Depigmentation
Bor Tub	Borderline Tuberculoid