

ORAL LESIONS IN HIV SERO POSITIVE PEDIATRIC
PATIENTS AND ISOLATION AND SPECIATION OF ORAL CANDIDA

Dissertation submitted to
THE TAMILNADU Dr.M.G.R.MEDICAL UNIVERSITY
In partial fulfillment for the Degree of
MASTER OF DENTAL SURGERY


BRANCH IV
ORAL AND MAXILLOFACIAL PATHOLOGY
SEPTEMBER 2006

CERTIFICATE

This is to certify that this dissertation titled **“ORAL LESIONS IN HIV SEROPOSITIVE PEADIATRIC PATIENTS AND ISOLATION AND SPECIATION OF ORAL CANDIDA”** is a bonafide record of work done under our guidance during the study period between 2003-2006.

This Dissertation is submitted to THE TAMILNADU Dr. M.G.R. MEDICAL UNIVERSITY, in partial fulfillment for the Degree of **MASTER OF DENTAL SURGERY - ORAL AND MAXILLOFACIAL PATHOLOGY, BRANCH IV.** It has not been submitted (partial or full) for the award of any other degree or diploma.



Dr.T. R. Saraswathi, M.D.S., M.Sc (Lon)
Professor and HOD,
Department of Oral &
Maxillofacial Pathology

Ragas Dental College & Hospital

Dr. T.R. SARASWATHI
Chennai. **M.D.S., M.Sc. (London)**
Professor of Oral Pathology & Microbiology
RAGAS DENTAL COLLEGE & HOSPITAL
Chennai-600 119



Dr.M.Uma Devi M.D.S

Associate Professor,
Department of Oral &
Maxillofacial Pathology

Ragas Dental College & Hospital
Chennai.

DEPT. OF ORAL PATHOLOGY
RAGAS DENTAL COLLEGE & HOSPITAL
MADRAS



Dr. K.Ranganathan, M.D.S., M.S. (Ohio)
Professor

Department of Oral &

Maxillofacial Pathology, **M.D.S., M.S.(OHIO)**

PROFESSOR,
Ragas Dental College & Hospital

Department of Oral and Maxillofacial Pathology,
Chennai. Ragas Dental College & Hospital,
2/102, ECR, Chennai-119


Dr.S.Ramachandran M.D.S

Principal

Ragas Dental College & Hospital
Chennai.

PRINCIPAL
RAGAS DENTAL COLLEGE & HOSPITAL
CHENNAI

Acknowledgement

I would like to take this opportunity to sincerely thank **Dr. T.R.Saraswathi, Professor and HOD**, Department of Oral and Maxillofacial Pathology, Ragas Dental College, for her valuable guidance, support and encouragement throughout my post graduate curriculum.

Words seem less to express my heartfelt gratitude to **Dr. K. Ranganathan, Professor**, Department of Oral and Maxillofacial Pathology, Ragas Dental College, for his perseverance in motivating me throughout my study period.

I extend my sincere thanks to **Dr. S. Ramachandran, Principal**, Ragas Dental College & Hospital, for granting me permission to use the facilities of the institution during the course.

My sincere thanks to **Dr. M. Uma Devi, Associate Professor** and **Dr. Elizabeth Joshua, Reader**, Department of Oral and Maxillofacial Pathology, Ragas Dental College, who had helped with their valuable advices and immense support where ever and whenever needed.

I earnestly thank **Dr. S. Nalinkumar, Dr. S. Balasundaram, Dr. T. Rooban, Lecturers**, Department of Oral and Maxillofacial Pathology, Ragas Dental College, for their constant encouragement throughout the completion of this work.

My hearty thanks to **Dr. C. S. Lakshminaryanana** and **Dr. R. Janakavalli, Professors**, Department of Microbiology, Ragas Dental College, who had helped with their valuable advices and immense support where ever and whenever needed.

I am grateful to **Mrs. Hemalatha, Bio-statistician and Ms. Kavitha, Research Assistant**, Ragas Dental College, Chennai, for their active role in helping me through with this study.

A warm token of appreciation to **Mr. Rajan and Mr. Mariyappan Lab Technician** of our department, for all the help rendered.

I wholeheartedly thank all my batch mates **Fatima, Badari, Rajini and Devi** for their support.

I would also like to extend my thanks to **Mrs. Rupa and Mrs. Vimala** for helping me with my computer works

I wholeheartedly thank my brother **karthik and Raja**, my sister **Shobana**, my sister-in-law **Dr.Sivagami** and my friends **Dr.Sriram and Dr.Sasikala** for there help and support throughout this study.

Last but never the least; I would like to specially thank my **husband**, my **in-laws** my **parents** for their love, trust, support and encouragement all through.

I wholeheartedly dedicate my work to the **children** affected with HIV disease.

Above all I thank the **Almighty** for guiding me through my ups and downs in life.

CONTENTS

S. No.	INDEX	PAGE.NO
1.	INTRODUCTION	1
2.	AIMS & OBJECTIVES	4
3.	REVIEW OF LITERATURE	5
4.	MATERIALS & METHODS	47
5.	RESULTS	55
6.	TABLES & GRAPHS	61
7.	PHOTOGRAPHS	82
8.	DISCUSSION	100
9.	SUMMARY & CONCLUSION	111
10.	BIBLIOGRAPHY	113
11.	ANNEXURE	134

Introduction



The world has never seen a comparable complex public health hazard as that which it is currently experiencing in dealing with the effects of Human immunodeficiency virus infection (HIV) /Acquired immunodeficiency syndrome (AIDS) pandemic. The impact of HIV disease on children is not limited to their increasing rates of infection, but also to the fact that in 10 years time over 40 million children are expected to be orphaned as a result of AIDS⁴⁵. HIV infection is posing a life long threat to children, with over 500,000 infected as of 2005^{138,139}.

Three important factors influencing epidemiology of pediatric HIV infection are: (1) The prevalence of HIV among women in childbearing age (2) The availability and effective use of antiretroviral and prophylactic therapy for children (3) Institution of antiretroviral medications during pregnancy. Almost half of all infected individuals are women of childbearing age^{25, 45}. Little or no antiretroviral medications are available for these women. Also children in developing countries do not have access to life-saving drugs. In contrast the picture is very different in the developed countries as testing pregnant women for HIV infection and institution of antiretroviral medications during pregnancy for HIV-infected women are becoming common practices^{25, 45}.

Vertically acquired HIV infection accounts for 85% of all reported pediatric cases world wide^{25, 45}. The vertical transmission can occur in several ways: maternal bodily fluids during labour and delivery, breast feeding and through the placenta early in gestation^{25, 45}. These are multiple determinants of transmission and include maternal viral load, viral phenotype, obstetric factors and maternal immune response^{25, 45}.

Following the initial report in 1982 of HIV infection in children it became evident that the clinical characteristics of HIV infection in children were different from those of

adults. In 1987, CDC published a classification system for children infected with HIV. The classification system categorized clinical manifestation of HIV infection in children based on limited data available early in epidemic¹⁹. New knowledge about the progression of HIV disease among children warranted revision of the 1987 classification system to reflect the disease process better. In 1994, CDC convened a working group of public health service to revise of the pediatric HIV infection classification system. They system classified pediatric HIV infection into exclusive categories based on three parameters a) Infection status b) Clinical status and c) Immunologic status¹⁹.

In children, individual sign and symptoms are often non-specific. Unlike adults, vertically infected children have an immature immune system and consequently present with a shorter incubation period and more rapid and fulminate disease process (Rosenberg and Fauci, 1994). Clinical presentation of orofacial lesions in patients with HIV infection is strongly associated with immune suppression^{25, 45}.

Due to the profound immunosuppression HIV infected pediatric patients are more susceptible to opportunistic infections particularly fungal infections like candidiasis, cryptococcosis, histoplasmosis and aspergillosis¹¹⁰. Of these candidiasis is the most common infection and occurs in 63% of the pediatric population⁵⁶.

Pseudomembranous candidiasis is the most common type (Valdez et al and Santos et al) followed by erythematous type and angular cheilitis⁴⁵. *Candida albicans*, *Candida glabrata*, *Candida tropicalis*, *Candida dubliniensis* and *Candida krusei* have been associated with HIV infection^{15, 54, 66, 111}. The conventional methods available to isolate and subtype them involve significant technical expertise and are time consuming. Newer technique like CHROM agar help to identify different species^{15, 66}.

Oral lesions of HIV in adults are relatively well described in the literature but comparative data on pediatric HIV infection is limited particularly in developing countries like India ^{25, 44}.

Aims & Objective

HYPOTHESIS:

1. Oral lesions are a major feature of HIV seropositive pediatric patients.
2. Candidiasis in HIV infection is due to *Candida albicans*.

AIMS AND OBJECTIVES:

1. To identify and document oral lesions in HIV seropositive pediatric patients.
2. To isolate candida from both symptomatic and asymptomatic HIV seropositive pediatric patients
3. To speciate and quantitate candida in both symptomatic and asymptomatic HIV seropositive pediatric patients.

Review of Literature

“Pediatrics is a branch of medicine which is concerned with the health of infants, children and adolescents, their growth and development, and their opportunity to achieve full potential as adults.” By Richard E.Behrman ¹⁴¹

Pediatric dentistry definition was changed in July 1994 by the American dental association council, as “ It is an age defined speciality that provides both primary and speciality comprehensive preventive and therapeutic oral health care for infants and children through adolescence, including those with special health care needs”¹⁴⁰

PEDIATRIC HIV INFECTION

Over the past decade, the global pandemic of HIV has spread to every continent, with nearly 13million cases worldwide. Of these cases 1 million have occurred in children. Since the first childhood case was reported in 1983 the number of children infected with the HIV virus has grown almost exponentially. Pathogenesis of pediatric HIV is different from that of adult and it depends on multiple factors which include high viral load and lower CD4 cell count which reflect the maternal diseases⁴⁵.

Geographical distribution:

Kamal H and Rathore MH (1997)⁶³ pediatric HIV infection continues to be a challenge for the medical community. It is an evolving entity and our knowledge of HIV is increasing rapidly with newer finding. Florida is the second highest number of pediatric AIDS cases among developed countries.

Grant AD and Cock KM (2001)⁴⁹ the epidemiology and burden of HIV in the developing world are different than the HIV status in developed countries. Homosexual

transmission is common route of transmission of HIV in developed countries were as vertical transmission (children) and heterosexual transmission is the common mode of transmission seen in the developing countries. HIV 2 infection is the common type of HIV seen in developed countries.

Rothrock SG (2004)¹¹³ over the past decade, the global pandemic HIV has spread to every continent, with nearly 13 million cases world wide. Classification system in child is based on the CD4 count level and the diagnosis is made only when the children is more than 12 months of age. The common clinical presentation varies according to the endemic areas.

Mahal A and Rao B (2005)⁸² India now appears on the brink of significant AIDS epidemic. More consideration is given to the clinical aspect of the diseases, but one of the major cause of spread of HIV infection in India is adverse household level economic status. They concluded that household-level economic status has an impact on HIV infection in developing countries like India.

Global AIDS Epidemic/ UNAIDS (2005)¹³⁸ More than 1,900 children worldwide are infected with HIV each day. In 2005, an estimated 4.8 million people (range: 4.2-6.3 million) became newly infected with HIV -- 630,000 of them were children (range: 570,000--740,000). The vast majority of them were infected antepartum (20% before childbirth; during pregnancy); intrapartum (40% during childbirth), or breastfeeding (40%). Today, some 37.8 million people (range: 34.6-42.3 million) are living with HIV -- 2.1 million (range: 1.9-2.5 million) of them are children under the age of 15. In 2003, 2.9 million people (range: 2.6-3.3 million) died of AIDS -- 490,000 (range: 440,000-580,000) were children. This amounts to approximately 1,350 AIDS deaths in children per day.

Worldwide, over 20 million people have died from AIDS since the first cases were identified in 1981. There are children orphaned by AIDS in almost every country of the world. Children orphaned by AIDS range in age from a few days or months old to 18 years of age. In countries with low-level and concentrated epidemics, it is impossible to reliably estimate the number of children orphaned by AIDS, or to determine what percentage they represent of all orphans. By 2010, this number is expected to climb to more than 18 million.

NACO India (2005)¹³⁹ Out of 1111608 HIV infected patients in our country, about 4854 are children and they are between the age group of 0-14 years.

Classification:

With the identification of causative agent of AIDS a broad spectrum of clinical manifestations has been attributed to infection with HIV. With the expectation of the CDC (Center for Diseases Control) surveillance definition for AIDS, no standard definition for other manifestations of HIV infection has been developed for children^{19,29}.

First classification was published in 1987 based on the clinical presentation this classification system has been developed primarily to categorize clinical presentations in adult patients and may not be entirely applicable to infants and children. With new knowledge about the progression of HIV disease among children warranted revision of the 1987 classification system to better reflect the disease process. New classification is based on infection status, clinical status and immunologic status of the HIV infected children^{19, 29}.

CDC 1987²⁹ Framed the first classification for HIV infected pediatric patients in to three groups which were based entirely on the clinical presentation

CDC 1994¹⁹ with the additional knowledge about the progression of HIV diseases among children, a new classification was framed which categorizes the HIV infected children according to infection status, clinical status and immunological status.

Marnino LM, Tova PA, Gabiano C *et al*(2000)⁸⁴ They compared the CDC pediatric classification system with the long time course of prenatal HIV type I infection, the studied 366 prenatal patients starting from birth at least every three months for mortality, manifestations etc. They observed that clinical status was comparable with the CDC classification but the immune status of infants and patients in categories B showed better prognosis than other categories.

Age distribution:

Kamal H and Rathore MH (1997)⁶³ Most of the children affected are between the age group of 4-7 years.

NACO India (2005)¹³⁹ Out of 1111608 HIV infected patients in our country, about 4854 are children and they are between the age group of 0-14 years.

Pathogenesis:

Kamal H and Rathore MH (1997)⁶³ pediatric HIV infection continues to be a challenge for the medical community. HIV infection progress in two general patterns in HIV infected patients; first mode is rapid progression when severe immunodeficiency develops in the first year of life in 15-20% of children. The remaining 75% to 80% have a form of disease that progress slowly and more similar to that of adults.

Church JA (2000)²⁶ HIV infection in children is different from that of an adult; it has an bimodal pattern of progression and there is no specific CD4 that defines the condition unlike for patients over 13 years of age. HIV test can not do for children with in

18months of life since most of the children born to HIV infected mothers will be positive till one year of life. They are more pronounced to bacterial infections than adults.

Banerjee U (2005)⁴ Several analyses of data from pediatric registries and retrospective studies have suggested that the progression of the acquired immunodeficiency syndrome (AIDS) follows two patterns in children who are infected with the human immunodeficiency virus by their mothers. In the first year of life, severe immunodeficiency develops and the other pattern is a form of disease that progresses more slowly and is probably similar to that observed in adults. They studied the influence of clinical and biologic characteristics of HIV-infected mothers at the time of delivery on the progression of disease and death in 162 infected children. They observed that infants whose HIV infection is maternally acquired, the rate of disease progression varies directly with the severity of the disease in the mother at the time of delivery.

Godbole S and Mehendale S (2005)⁴⁶ since the first report of HIV infection in India in 1986, the virus has spread all over the country although there are geographic variations. It is estimated that 5.1million people are infected with HIV. Both HIV serotypes 1 and 2 exist in India and HIV 1 C is the commonest subtype reported.

Route of transmission and prevention:

Most children who are infected with HIV acquire the virus through mother-to-child transmission. Without any intervention, overall mother-to-child transmission (MTCT) rates range between 25% and 45% in developing countries, and between 16% and 20% in Europe and North America¹¹⁴. The prevalence and duration of breast-feeding, prematurity, and the maternal viral load, as well as the different methods used to classify infant infection status and calculate transmission rates, may account for the differences in

reported perinatal HIV-1 transmission rates around the world. MTCT can occur during pregnancy – in utero or labour and delivery – intrapartum, and through breast-feeding – postpartum¹¹⁴. The absolute risk for in utero transmission is estimated to be approximately 5% to 6%, and for intrapartum transmission, approximately 13% to 18%. In many developing countries where breast-feeding is almost universally practiced, postpartum transmission through HIV-1 contaminated breast milk has been widely documented¹¹⁴.

Rutherford GW, Oliva GE, Grossman M *et al*(1987)¹¹⁵ the transmission of HIV infection from infected mothers to infants either utero or perinatally has been established. The rate of transmission in developed and developing countries varies. Prenatal transmission can be avoided by educating the mother and with the availability of ART drugs.

Wara DW (1995)¹³⁵ approximately 2% of people with AIDS in United States are children. More than 90% of children acquire HIV infection through vertical transmission. Administration of antiretroviral therapy during the delivery or 6 weeks after delivery is the major way to prevent HIV infection in children.

Kamal H and Rathore MH (1997)⁶³ pediatric HIV infection continues to be a challenge for the medical community. The predominant mode of transmission is through vertical transmission.

Raeza Dm (1999)¹⁰⁸ compared the HIV infected children whose mothers were treated with antiretroviral drug with children whose mother were not treated with antiretroviral drugs. They screened 216 Italian patients and estimated the probability of

developing severe diseases or severe immune suppression. They found that 37.2% of first group had low chance of developing diseases than the other group of patients.

Jain A and Davis MM (2001)⁶⁰ 95% of HIV infected children are living in developing countries. The major mode of transmission in them is vertical transmission. This can be prevented by administration of antiretroviral drugs intravenously during delivery or 6 weeks after birth.

Hermione EG (2002)⁵³ 40 million people were infected with HIV infection and majority were in South Africa. The common mode of transmission was vertical transmission and in breast fed children it is estimated to be 25-45% when compared to non breast fed children.

Black E and Robert CG (2002)¹³ Breast feeding continues to be the norm in low income countries, but the period of exclusive breast feeding after birth is often short. WHO recommended 6 months of breast feeding is needed to protect the child from endemic diseases but with the recognition that HIV can be transmitted from infected mothers to their infants through breast milk. In order to prevent HIV transmission affordable and safe infant formula food, withholding breast milk is recommended.

Steinbrook R (2002)¹²¹ most of the children who are infected with HIV infection were through perinatal transmission. With the administration of Antiretroviral drug, the perinatal transmission can be prevented.

Godbole S and Mehendale S (2005)⁴⁶ Mother to infants transmission is 36-48% in India. It has been reported that 63% of multi-transposed thalassaemic HIV infected children became symptomatic in infancy with a 9% fatality rate within 14 months of age.

Antiretroviral therapy is given to the pregnant women from the last 6weeks and delivered by elective caesarians section.

Investigations:

Clogg D, Delage G, Halperin S (1993)²⁷ when the patient develop symptoms like diarrhea, unknown fever, lymphadenopathy, hepatomegaly, the child should be tested for HIV infections and it is usually done for those patients who are more than 18 months of age since children born to HIV infected mothers will be positive if tested within one year of age; so there are possibility of false positive results.

Villalobos TI (1999)¹³¹ significant changes have occurred in management of HIV infection in children since the first case was reported in 1983. But it still continues to be one of the leading causes of death in children. It progresses in bimodal way and the major mode of transmission is by vertical transmission. Antibody testing in infant is usually done after 18months of age. Perinatally administration of antiretroviral drug will help to reduce the transmission of HIV infection from the mother to child.

Church JA (2000)²⁶ HIV infection in children is different form that of an adult; it has an bimodal pattern of progression, there is no specific CD4 that defines the condition, in patients over 13 years of age. HIV test can not be done for children with in 18months of life since most of the children born to HIV infected mother will be positive till one year of life. They are more pronounced to bacterial infections than adults.

Weinberg A and Pott GB (2003)¹³⁶ they correlated CD4 count, cell mediated immunity in 12 patients who were on antiretroviral therapy. They found that there is an significant correlation between the degree of CD4 count and the effect of antiretroviral therapy.

Ramesh SP (2005)¹⁰⁴ Even though the prognosis of HIV is decided by plasma virus load set point, the rate of decline in CD4 count, increase in plasma virus load and the HIV associated opportunistic infections. HIV specific CD4 helper response and HIV-specific CTL responses clearly emerge as the most important host factors that may decide the rate of disease prognosis.

ORAL LESION IN HIV PEDIATRIC

Infection with HIV results in profound immunosuppression and render the host susceptible to the development of various opportunistic infections and neoplasms⁹¹. Compared with adult, the progression of HIV infection is more rapid and severe in infants and children due to the ongoing development of different organ system and an immature immune system that is less resistant to infection²². Oral lesions are frequently the first symptoms in HIV infected children. Early detection of HIV related oral lesions could be used to diagnose HIV infection, elucidate progression of the disease, predict immune status, and provide timely therapeutic intervention^{107, 91}. Using the frame work of EC-Clearinghouse and WHO a consensus classification of oral lesion associated with pediatric HIV infected patients was formed in 1994⁹⁷

Ferguson FS, Berenten B, Nachman S (1995)³⁵ studied oral manifestations in 58 HIV infected patients and found that pseudomembraneous candidiasis was observed in 29% of cases, parotid gland swelling is seen in 23.5% of cases, gingival inflammation was seen in 5.2% of cases and hairy leukoplakia was seen in 3.2% of cases. They found that incidence of dental caries was more in patients with decreased immune status.

Leggott PJ (1995)⁷⁴ stated that in adults, oral lesions are frequently noted among HIV infected children. The most common fungal infection observed was oral candidiasis seen in 11%-72% in symptomatic patients and 11%-20% in asymptomatic patients. Presence of oral candidiasis indicate the immunosuppression state of the children. Other fungal infections associated with HIV infected patients are cryptococcosis, histoplasmosis, geotrichosis and aspergillosis. The common viral lesion seen in them are herpes simplex

virus (24%), herpes zoster and oral hairy leukoplakia caused by Epstein-bar virus. The neoplasms among the children are kaposi sarcoma, non- Hodgkins lymphoma which is less prevalent when compared to adult HIV infected patients.

Broder HL, Catalanotto FA, Reisine S *et al*(1996)¹⁷ did a longitudinal study to examine the compliance rate among HIV positive patients; HIV negative patients and HIV- positive siblings. 105 patients were screened. The major complaint in them was dental caries, oral pain and gingivitis. Each patient was followed for every 6 months. They found that the children with HIV and their siblings have significantly lower compliance than the regular patients. This is indicated the need for improving our understanding to care for HIV infected children.

Chigurupati R, Raghavan SS, Deborah A (1996)²⁵ reviewed the common oral manifestations observed in HIV infection pediatric patients. Oral candidiasis, herpetic eruptions, oral hairy leukoplakia, oral ulcers, linear gingival erythema, cervical lymphadenopathy were the common oral lesions seen in HIV infected children.

Howell RB, Jandinski JJ, Palumbo P *et al*(1996)⁵⁷ studied the oral manifestation in 60 HIV positive children in USA and correlated the prevalence of oral lesion with the CD4 count. Oral candidiasis in 32% of cases, conventional gingivitis in 45% of patients, linear gingival erythema in 38% of cases and periodontitis was observed in 8% of cases. They observed a significant difference between the prevalence of oral candidiasis, healthy gingival and periodontitis and the CD4 count but there was no relationship between the linear gingival erythema, conventional gingivitis and the CD4 count. They concluded that with the decline in the CD4 count there is a definite increase in prevalence and severity of candidiasis and gingivitis.

Ramos F, Hiltons JS, Greenspan JS *et al*(1996)¹⁰⁷ retrospective study on 492 perinatally infected HIV pediatric patients in California. They were screened in order to find the prevalence of oral facial soft tissue manifestations in HIV infected children and normal children and also to identify the risk factor for occurrence of oral lesions. 91 HIV infected children and 185 HIV negative children were taken. Oropharyngeal candidiasis was seen in 67%, parotid gland enlargement was seen in 19%, herpes simplex virus in 3% of patients. They conclude that the occurrence of oropharyngeal candidiasis in children is due to presence of vaginal candidiasis during delivery and this lesion could be used as one of the indicators for risk factor determination in HIV infected children.

Toro AD, Berkowitz R, Meyerowitz C *et al*(1996)¹²⁷ screened 28 HIV infected patients in New York to find the prevalence of oral lesion in them. Pseudomembranous candidiasis was seen in 27.8% of patients, ulcer in 7.1%, delayed tooth development in 7.1% of cases, parotid swelling in 5.5% and petechiae was seen in 39.3% of cases.

Lucianse RR, Peacock CS, Hounnou A *et al*(1998)⁷⁷ screened 40 HIV positive Brazilian pediatric patients to find the prevalence of oral lesion in them. Cervical lymphadenopathy was the most common lesion observed in them followed by pseudomembranous candidiasis in 22% of patients, angular cheilitis in 9.8% of cases, erythematous candidiasis in 4.9% of cases and ulcer in 4.9% of patients.

Reddy BV, Ranganathan K, Kumarasamy N *et al*(1998)¹⁰⁹ screened 13 HIV positive pediatric patients in Chennai. The prevalent oral lesions observed were Pseudomembranous candidiasis, erythematous candidiasis, chronic gingivitis, aphthous ulcers, parotitis, lymphadenopathy. The common systemic lesions were pulmonary

tuberculosis, herpes zoster, lymphadenopathy, lower respiratory tract infections and staphylococcal skin infections.

Vieria AR, Riberiro LP, Modesto AC *et al*(1998)¹³⁰ studied the gingival health in 43 HIV positive patients in Brazil. They found that the severity of gingival diseases is more in patients with severe immunosuppression state and had high prevalence of dental caries.

Arendorf T and Holmes H (2000)³ studied the various oral manifestation seen in HIV infected adult patients. They are different in the developed and developing countries but this data is not available for HIV infected pediatric patients. Malnutrition and nutritional deficiencies, especially protein energy malnutrition is common in patients infected with HIV but pneumocystis carinii is common in the developed countries.

Baransch A, Safford M, Catalanotto FA *et al*(2000)⁵ did a longitudinal study for two years in New York, to compare the various oral manifestations in HIV positive and HIV negative patients. 104 HIV positive patients were screened. Pseudomembraneous candidiasis was seen in 19% of patients, atrophic candidiasis was seen in 9%, linear gingival erythema in 22%, median rhomboid glossitis in 12%, conventional gingivitis in 7%, necrotizing periodontitis in 3.8% and hairy leukoplakia in 2%. They concluded that oral candidiasis was the common oral lesion observed in HIV infected children and it can be used to assess the disease progression and immune status but it is a poor indicator for mortality.

Dos LD, Fernanda G, Riberiro LP *et al*(2000)³⁰ screened 80 HIV infected Brazilian pediatric patients in order to correlate the oral lesions with the degree of immunosuppression. They observed 38% of oral lesions in patients with low CD4 count.

The common oral lesion observed in them was oral candidiasis in 22.5% patients, 17.5 % had gingivitis, parotid gland enlargement was observed in 8.8% of cases, herpes simplex was seen in 1.3% of cases and hairy leukoplakia was observed in 1.3% of cases.

Eldridge K and Gallagher JE (2000)³³ screened 30 HIV positive children and 20 HIV negative children in London to evaluate dental caries prevalence in these groups. They observed that the prevalence of dental caries in positive children is 60% more than non infected children and this is because of unfavorable dental behaviors like consumption of extrinsic sugar in night, use of sugar based medications, low fluoride intake, late commencement of tooth brushing and poor dental attendance.

Flanagan MA, Barasch A, Koenigsberg SR *et al*(2000)³⁹ studied the prevalence of oral manifestation in 38 HIV infected pediatric patients treated with antiretroviral therapy. Oral candidiasis in 36 % of cases, conventional gingivitis in 50% of patients, linear gingival erythema in 32% of case, median rhomboid glossitis in 8%, parotitis in 3% of cases, herpes labialis and hepetic gingivitis in 3% of cases are the common lesions observed in their study. They concluded that there is no significant difference in prevalence of oral lesion in patients with HAART and without HAART.

Gelbier M, Lucas VS, Zervous NE *et al*(2000)⁴⁴ studied the prevalence of dental caries and gingival diseases in 35 HIV positive patients in London. Dental caries was more common in deciduous tooth than in permanent tooth and 60% of patient had gingivitis. Other common oral lesions observed in their study were pseudomembraneous candidiasis, erythematous candidiasis and one case of hyperplastic candidiasis.

Gomez FJ, Petru JF, Hilton AJ *et al*(2000)⁴⁷ did a retrospective study in 40 perinatally HIV infected children in California to describe the incidence and prevalence

of oral manifestations in them. They found that the incidence of oral candidiasis was 43% and was positively associated with the low CD4 count and occurrence of plaque, and they observed that in patients with severe immunosuppression there was delayed tooth eruption and high incidence of dental caries.

Hicks MJ, Flaitz CM, Carter AB *et al*(2000)⁵⁵ did a descriptive longitudinal clinical study in 73 HIV infected children to determine caries in primary and permanent dentition and compared it with CD4 immune status. They observed that primary caries increases with decrease in CD4 count and the caries free state decrease with increase in age and decrease in immune status. This is due to administration of high carbohydrate diet in HIV infection patients in order to improve their health status and the use of sugar rich medication.

Konzinetz CA, Carter B, Simon C *et al*(2000)⁷⁰ assessed the prevalence of oral lesion in 73 HIV positive pediatric patients in Brazil. The predominant lesion observed was cervical lymphadenopathy seen in 51% of cases, hairy leukoplakia in 3% of cases, parotid gland enlargement was seen in 12% of cases, oral candidiasis was seen in 41% of cases, and xerostomia was seen in 44% of cases. They also observed that the severity of oral lesion increases with the decreases in immune status.

Oralloda WS and Talmitis NI (2000)⁹⁵ screened 762 HIV positive pediatric patients for oral lesions. The common oral lesion observed were 18.42% oral candidiasis, 28.9% angular cheilitis, conventional gingivitis in 13.1%, herpes simplex in 5.2%, hairy leukoplakia, recurrent ulcers and condyloma in 2.63%. Enamel hypoplasia was seen in 23.6% of cases.

Schoen DH, Murray PA, Nelson E *et al*(2000)¹¹⁷ A longitudinal study was done to compare the periodontal diseases in 68 HIV infected and 53 household peers. They found that occurrence of linear gingival erythema is more common in the HIV positive group.

Tofsky N, Nelson EM, Lopez RN *et al*(2000)¹²⁶ studied the prevalence of dental caries between 104 HIV positive and 67 HIV negative pediatric patients in New York population. They found that the incidence of caries is 17% higher than the negative group and the incidence of caries is more in patients between the age group of 6-11 years and in deciduous teeth. This is due to unfavorable dental habits and also due to delay in eruption of permanent teeth.

Flatiz C, Wullbrands B, Sexton J *et al*(2001)³⁶ studied the prevalence of oral lesions in 173 HIV infected Romanian pediatric patients. The most common oral lesion observed was oral candidiasis in 29 % of cases, ulcers in 15% of cases, parotid gland enlargement in 9% of cases, necrotizing ulcerative gingivitis in 5% of cases, linear gingival erythema in 4% of cases, labial molluscum contagiosum in 3% of cases, oral wart in 2% of cases, hairy leukoplakia in 2% of cases and herpes zoster in 1% of patients. Dental caries was present in 46% of cases.

Hauk MJ, Moss ME, Weinberg GA *et al*(2001)⁵¹ assessed the relationship between delayed tooth eruption and the progression of pediatric HIV infections to AIDS in 70 perinatally infected children in New York. They did an analysis between the dental age and chronological age and found that the clinical symptom status was strongly associated with the delayed tooth eruption in 60% of cases but there was no significant

association between CD4 level and delayed tooth eruption. They concluded that the delayed tooth eruption is due to the severity of symptoms and not due to CD4 depletion.

Kozinetz CA, Matusa R, Cazacu A *et al*(2001)⁷¹ did a cross-sectional study in Romania to observe the predominant oral lesion seen in 762 HIV positive patients. Lymphadenopathy 100%, otitis media 97%, pneumonia 50%, candidiasis 68%, lymphoid interstitial pneumonia 50%, recurrent herpetic eruptions 50%, recurrent bacterial infection 97%, kaposi sarcoma in 2 cases.

Birnbaum W, Hodgson TA, Reichart PA *et al*(2002)¹² studied the oral manifestation of HIV infection has been considered to be of value in assessing diseases progression in the developed country, however, the potential use of oral lesions as prognostic markers in developing countries is yet to be investigated this is due to less availability of data from the developing countries. With the introduction of HARTT therapy a vast change in prevalence of oral lesions. There is regression in the occurrence of oral candidiasis, kaposi sarcomas and oral hairy leucoplakia. However there is no change in the prevalence of oral condylomata and herpes simplex infections. Further research should be conducted in developing countries to know the real status of HIV in the world.

Gomez FR (2002)⁴⁸ stated that oral lesions are early and common clinical indicators and progression markers of HIV infection. The common oral lesions are oral candidiasis, of which pseudomembranous candidiasis was common followed by erythematous candidiasis and hyperplastic candidiasis. The prevalence of other lesions like parotid gland enlargement is 10-30% and herpes simplex is 1.7-24%. Periodontal lesions commonly seen in HIV infected children are linear gingival erythema, necrotizing

ulcerative gingivitis, necrotizing ulcerative periodontitis and necrotizing ulcerative stomatitis. Dental caries is common in these patients due to drugs and due to immunosuppression. Rare lesions seen in the pediatric group are oral hairy leukoplakia, kaposi sarcoma and non-Hodgkins lymphoma.

Patton LL, Phelan JA, Gomez FJ *et al*(2002)⁹⁷ reviewed the common oral lesions between HIV positive adults and pediatric patients. The common lesion in both children and adults are Non-CNS opportunistic infections, Chronic mucocutaneous candidiasis, Neural abnormalities, Chronic fever and diarrhea, Diffuse adenopathy, Hepatomegaly, Chronic eczema, renal diseases and cardiomyopathy. The lesion common in childrens than in adults are recurrent bacterial infections, chronic interstitial pneumonia, acquired microcephaly and failure to thrive.

Teo CG (2002)¹²⁴ stated that in the global terms, the two principal viral associated oral diseases in HIV infected patients are oral hairy leukoplakia and kaposi sarcoma. Both are prominent in America, Europe and Australia but appear to be less among patients in south Asia and Far East. In Africa AIDS associated kaposi sarcoma is commonly encountered but the prevalence figure for OHL varies considerably.

Mark WK (2003)⁸³ did a cross-sectional study from the year 1990-1994 in 158 patients, the common oral lesions observed in his study were, oral candidiasis in 117 patients, herpetic eruptions in 20 patients, aphthous ulcer in 23 patients, parotid enlargement in 9 patients. He stated that variety of infectious, neoplastic and inflammatory conditions can produce cutaneous or oral lesions in HIV infected patients. Oral hairy leukoplakia, bacillary angiomatosis, kaposi sarcoma are common lesion observed exclusively in HIV infected patients, herpes simplex virus, varicella-zoster

virus, molluscum contagiosum, candidiasis, scabies dermatitis, aphthous ulcers, periodontal diseases, staphylococcal infections are the lesions that occur with severity in HIV infection.

Okunseri C, Badner V, Wiznia A *et al* (2003)⁹⁴ screened 102 HIV infected pediatric patients in New York and compared with the CD4 levels. 69% had oral lesions and 31% were disease free. The common oral lesions observed were conventional gingivitis 20.6%, pseudomembranous candidiasis 2.9%, depapillation of tongue 13.7%, median rhomboid glossitis 1%, bilateral parotid gland enlargement 2%, lymphadenopathy 1%, linear gingival erythema in 2.9% and dental caries in 2.9%. Patients with low CD4 count had more gingival lesions than the other two groups, which was statistically significant. They concluded that children with low CD4 count had more oral lesions.

Pongsiriwet S, Lamaroon A, Kanjanavanit S *et al*(2003)¹⁰² described the prevalence of oral lesions and dental caries in 40 HIV infected Thailand pediatric patients. Oral candidiasis was the most common oral lesion observed in 45% of cases and the Pseudomembraneous candidiasis was the common variant of candidiasis observed in 32.5% of cases, erythematous candidiasis in 25 % of patients, angular cheilitis in 4 patients, linear gingival erythema in 20% of cases and recurrent aphthous ulcer was seen in 5% of cases. Dental caries was seen more in the patients between the age group of 6-9 years.

Reichart PA (2003)¹¹⁰ said that the most common fungal infection in HIV infected patients is oral candidiasis and is strongly associated with HIV infection. It occurs in 9-90% of cases and the most common variants are pseudomembraneous candidiasis and erythematous candidiasis. Common oral bacterial lesions seen in HIV

infection are periodontal lesions like linear gingival erythema, necrotizing ulcerative gingivitis and necrotizing ulcerative periodontitis. Kaposi sarcoma predominately occurs on the palate and tongue and is observed in 60% of adult HIV infected patients and rare in HIV infected pediatric group. With the introduction of HARRT therapy the oral manifestations such as oral candidiasis, gingivo-periodontitis and kaposi sarcoma are rarely seen.

Nadioo S and Chikte U *et al*(2004)⁹¹ studied the various oral manifestation in 169 HIV infected hospitalized patients in South Africa and compared them with the institutional population. They found pseudomembraneous candidiasis in 50%, erythematous candidiasis in 29%, angular cheilitis in 10%, hairy leukoplakia in 1 case, cervical lymphadenopathy in 18%, and parotid gland enlargement in 7 cases. The prevalence of these lesions are four times more in hospitalized patients than in institutional patients but the prevalence of oral ulcer is more in institutional patients.

Glick M (2005)⁴⁵ Although many clinical features are common to both adult and children, lesions like failure to thrive, abnormal growth rate, lymphoid interstitial pneumonia, invasive and recurrent bacterial infections, parotitis are pronounced only among the pediatric population. The common malignancies in children are non-Hodgkins lymphoma and leiomyosarcoma. Kaposi sarcoma is common in adults but it is rare in children. The common oral lesions are oral candidiasis, parotid gland enlargement, lymphadenopathy. The prevalence of orofacial manifestation differs among geographic regions and this is due to the level of medical care provided to the HIV infected children.

SYSTEMIC LESIONS AND ITS PREVALENCE IN HIV PEDIATRIC PATIENTS

HIV infection has become one of the greatest pandemics ever. Young infants may present with sign and symptoms of HIV infection that strongly suggest intrauterine infection; other children may show no outward signs of HIV for more than 10 years ²⁶. The common clinical presentation seen in HIV infected pediatric patients are chronic diarrhea, delayed development, failure to thrive, hepatomegaly, lymphadenopathy, lymphomas, opportunistic infections, recurrent otitis media, sinusitis, pneumonia, severe molluscum contagiosum or condylomas, splenomegaly, herpetic infection and other viral infections²⁶. The clinical presentation varies depending upon the severity of immunosuppression^{2, 91, 57}.

Theuer CP (1989)¹²⁵ Tuberculosis is a frequent complication of human immunodeficiency virus (HIV)-induced immunosuppression. The diagnosis of extrapulmonary tuberculosis in patients with evidence of HIV infection qualifies as a criterion of the acquired immunodeficiency syndrome. Demographic characteristics of patients with tuberculosis and HIV infection vary by region and reflect the degree to which patients with Mycobacterium tuberculosis infection adopt behaviors that put them at risk for HIV infection. Treatment is effective for tuberculosis in HIV-seropositive patients, Isoniazid prophylaxis is recommended for HIV-infected patients with positive tuberculin skin tests.

Jones DS (1992)⁶² studied 44 HIV infected children in Palm Beach country to estimate the prevalence of tuberculosis in them. They observed 36% of children were infected with tuberculosis and had pulmonary type of tuberculosis and also there was a increase in number of tuberculosis patients each year. They concluded that, largest effect

of the HIV epidemic on tuberculosis in children appeared to be indirect, through an increase in the number of adults with active tuberculosis serving as potential sources of tuberculosis infection for children.

Chan SB (1996)²⁴ studied the presentation of tuberculosis in 12 HIV infected pediatric patients in New York, the frequent presenting symptoms were fever (75%) and tachypnea (33%). Extrapulmonary TB was present in 3 cases (25%) and 4 cases (33%) of pulmonary tuberculosis. He concluded that children with AIDS and TB most frequently present with atypical manifestations of TB. A high index of suspicion is needed to correctly diagnose TB in this group of children. Early diagnosis is important because most respond well when treated appropriately.

Lucas SB, Peacock CS, Hounnou A *et al*(1996)⁷⁶ studied clinical presentations in 78 HIV infected pediatric patients in Abidjan. They observed pneumocystis carinii pneumonia, measles, pyogenic meningitis were the most common systemic lesions among the HIV positive patients and prevalence of tuberculosis, lymphocytic interstitial pneumonia and encephalitis were also seen in HIV positive patients.

Nielsen K, Mcsherry G, Petru A *et al*(1997)⁹² screened 143 perinatally HIV infected pediatric patients in New Jersey. Recurrent bacterial infections, lymphoid interstitial pneumonia, wasting syndrome, mycobacterium avium infections, disseminated candida infections, pneumocystis carinii pneumonia, disseminated herpes simplex infections, disseminated cytomegalovirus infection, tuberculosis, cryptococcosis were the common clinical presentations seen in the HIV infected patients.

Reddy BV, Ranganathan K, Kumarasamy N *et al*(1998)¹⁰⁹ screened 13 HIV positive pediatric patients in Chennai. The common systemic lesion were pulmonary

tuberculosis, herpes zoster, lymphadenopathy, lower respiratory tract infections, staphylococcal skin infections.

Spira R, Lepage P, Msellati P *et al*(1999)¹¹⁹ screened 218 HIV positive pediatric patients in Rwanda to assess the various systemic manifestations in HIV infected and uninfected pediatric patients. Oral candidiasis, chronic parotitis, hepatomegaly, generalized dermatitis, chronic fever, chronic diarrhea, lymphoid interstitial pneumonia, splenomegaly, lymphadenopathy, severe pneumonia, failure to thrive and chronic cough were the prevalent systemic presentations seen in their study.

Dray SR, Lepage P, Dabis F (2000)³¹ studied the common systemic presentation in HIV pediatric patients in Africa. The common lesion observed were tuberculosis, which is the major cause for morbidity in the country. Common viral infections seen in them were measles, herpes zoster and herpes simplex infection. Pneumonia and influenza were the common bacterial infection observed in Africa and the common opportunistic infection was candidiasis. They conclude that the rate of morbidity and mortality in Africa can be reduced if the availability of antiretroviral drugs is increased and efficacy measures should be taken to reduce the perinatal transmission of HIV infection.

Lodha R, Singhal T, Jain Y *et al*(2000)⁷⁵ studied various clinical presentation seen in 27 HIV positive pediatric patients in New Delhi (India). The common clinical presentation seen in there study was failure to thrive in all patients, fever in 95.4% of patients, recurrent and persistent lower respiratory tract infection in 86.4% of cases, diarrhea in 45.5% of patients, lymphadenopathy was seen in 40% of cases. Other

systemic lesions observed were hepatomegaly, oral candidiasis, splenomegaly, disseminated TB and bronchiectasis.

Agarwal M, Koppikar GV, Ghildiya Ri *et al*(2001)² studied the clinical presentation in 821 HIV positive pediatric patients in Mumbai (India). Most of the patient in the study were between the age group of 1-3 years and the predominant clinical presentation observed in their study was chronic diarrhoea and disseminated tuberculosis. They concluded that the clinical presentation seen in HIV infected patients could be an additional pick up for detection of new HIV positive pediatric patients.

Palme ID (2001)⁹⁶ studied risk factors associated with seropositivity for HIV in Ethiopian children with clinical TB. HIV prevalence among children with clinical TB was 11.2%. High educational status of mothers, low age, loss of one or two parents and earlier Calmette-Guerin bacillus (BCG) vaccination of the child were factors independently related to HIV infection. They concluded that the higher education of parents, higher income and better living conditions may be the risk factors associated with TB seen in HIV infected pediatric patients.

Merchant RH, Oswal JS, Bhagwat RV *et al*(2001)⁸⁷ studied various systemic lesions in 285 HIV positive pediatric patients from various urban areas in Mumbai (India). Vertical mode of transmission was the most common mode acquiring HIV infection in their study. Most of the children infected were between the age group of 2-5years of age. The most common clinical presentation are protein energy malnutrition in 127 patients, pulmonary and extrapulmonary tuberculosis seen in 29.4% of cases, hepatomegaly in 28.7% of cases, generalized lymphadenopathy in 67 patients, skin lesion in 22.10% of cases. Other lesions observed were chronic diarrhea, oral thrush, unknown

pyrexia, chronic lung disease, chronic parotitis, otitis media, recurrent lower respiratory tract infection, pneumocystis carinii pneumonia were the common lesion observed in their study.

Puthanakit T and Sirisanthana V (2003)¹⁰⁵ in their retrospective study of 122 Thailand pediatric HIV positive patients found that there was a decline in the number of cases reported with pneumonia but there is a marked increase in the incidence of TB in their country and this could be due to availability of antiviral drugs.

Matid LH, Marcopito LF, Succi RC et al(2004)⁸⁶ studied the clinical presentation in 914 HIV infected pediatric patients in Brazil. Multiple bacterial infection, pneumocystis carinii pneumonia, bacterial meningitis and interstitial lymphocytic pneumonia were the common presentations seen in their study.

Swaminathan (2004)¹²² said that tuberculosis (TB) is the most common opportunistic infection in human immunodeficiency virus (HIV)-infected people worldwide. HIV-positive children are at risk of diagnostic error as well as delayed diagnosis of TB because of overlapping clinical and radiographic features with other lung diseases like Acute pneumonias and chronic lung diseases such as bronchiectasis and lymphocytic interstitial pneumonitis. TB manifestations are more severe in HIV-positive children and progression to death is more rapid than in HIV-negative children. He studied 62 children HIV positive children in Chennai, majority of them present clinically with pulmonary and extrapulmonary tuberculosis.

Aghamohammadi A, Farhoudi A, Moin M et al(2005)¹ screened 65 HIV positive Iranian pediatric patients. The most common systemic presentation in them was

otitis media, diarrhea, pneumonia, sinusitis, respiratory diseases and recurrent bacterial infections.

Bavedekar SB and Agarwal R (2005)⁸ aimed to study the various systemic lesion in HIV infected patients and to find out the possible risk factor in them. They screened 115 HIV positive children in a hospital at Mumbai. Chronic fever, chronic diarrhea, severe malnutrition, persistent cough, oral thrush, generalized lymphadenopathy, generalized dermatitis, hepatomegaly, disseminated tuberculosis, were the common systemic infection observed in their study group. They found that oral thrush, generalized dermatitis and generalized lymphadenopathy were the significant independent clinical risk factors for predicting HIV seropositivity.

Kumarasamy N, Vallabhaneni S, Flanigan TP *et al*(2005)⁷³ 67 to 87 per cent of pediatric HIV infection is by Vertical transmission. Perinatally infected children become symptomatic by five years of age. Failure to thrive is the most common clinical condition associated with pulmonary and extra pulmonary tuberculosis. The most frequent opportunistic infection, oral candidiasis, hepatosplenomegaly, recurrent respiratory tract infection, *Pneumocystis carinii* pneumonia, chronic lung disease, persistent generalized lymphadenopathy, chronic diarrhoea, pyrexia of unknown origin, chronic hypertrophic parotitis, chronic otorrhoea, bacterial skin infection, and PPE were noted. HIV epidemic grows and, it is important for primary care physicians to learn to suspect and test for HIV infection. Early detection of HIV optimizes chemoprophylaxis for opportunistic infections and provides an opportunity for secondary HIV prevention, with the availability of HAART; treatment can vastly reduce morbidity and mortality in Indian patients.

CANDIDA IN HIV INFECTED PATIENTS

Oropharyngeal candidiasis may occur in up to 90% of human immunodeficiency virus (HIV)-infected patients during the course of the disease³² Progressive cell-mediated immunodeficiency with decrease of CD4+ lymphocyte count to ≤ 200 cells/mm³ is a major risk factor for colonization with *Candida* species and development of candidiasis⁷⁴. Clinically, OPC in HIV infection has been classified as exhibiting pseudomembranous and erythematous variants, or angular cheilitis

Epstein JB, Pearsall NN, Truelove EL (1980)³⁴ studied the CFU count in HIV positive adults and found that patients with candidiasis had >400 colony-forming units per ml of saliva, whereas carriers of candida albicans had <400 colony-forming units per ml. Thus, quantitative cultures of saliva may aid in the diagnosis of oral candidiasis.

Challacombe SJ (1994)²³ stated that candida infection in human is complex and both humoral immunity and cell mediated immunity place a major role. Humoral immunity is protective by salivary antibodies and serum antibodies, which prevents adhesion of the fungi. Cell mediated immunity plays a role particularly in chronic hyperplastic candidiasis.

Lynch DP and Teen M (1994)⁷⁸ Candida albicans is ubiquitous dimorphous yeast and has the potential to cause human diseases under specific circumstances and conditions. The usual presentation is pseudomembraneous candidiasis and erythematous candidiasis.

Soll DR, Morrow B, Srikantha T (1994)¹¹⁸ stated that candida albicans and related species switch frequently and reversibly between a number of general phenotypes usually discriminated by colony morphology. They isolated two genes PEP1 and Op4,

which are responsible for this morphological shift and these genes are isolated from the HIV infected patients.

Cannon RD, Holmes AR, Mason AB *et al* (1995)²² *Candida albicans* is frequently isolated from the human mouth, yet few carriers develop clinical signs of candidiasis. Oral candidiasis presents clinically in many forms. This reflects the ability of the yeast to colonize different oral surfaces and the variety of factors, which predispose the host to candida colonization and subsequent infection. Colonization of the oral cavity appears to be facilitated by several specific adherence interactions between *C. albicans* and oral surfaces, which enable the yeast to resist host clearance mechanisms.

Monteil R and Madinier I *et al*(1997)⁸⁸ observed that *C.albicans* and *C.krusei* are the common candidal species isolated from HIV negative patients.

Sweet SP (1997)¹²³ stated that candida is a harmless commensal of oral cavity. They are virulent in patients whose immune status is low as in case of HIV infection. Pathogenecity depends on the hyphal formation, thigmotrophism, protease secretion, adherence and phenotypic switching.

Masur H (1999)⁸⁵ the most common oppurtiunistic infection in HIV infected patients is oral candidiasis, which can be used to asses the immune status of the patients. It is usually treated using cotrimazole and it shows various degrees of resistance.

Bartie KL, Williams DW, Wilson MJ *et al* (2000)⁶ They studied the ability of candida albicans isolates to invade an in vitro oral tissue model and they correlated it with the infection origin particularly to hyperplastic candidiasis (CHC). Reconstituted human oral epithelium was infected with *C. albicans* isolated from normal oral mucosa, CHC, non-CHC oral candidiasis and squamous cell carcinoma (SCC; n ¼ 4). Differential

patterns of invasion were evident and, whilst consistent for a given isolate, did not relate to the infection origin of the isolate. Two principal patterns of invasion were evident and described as either a 'localised' or a 'uniform' distribution of invading hyphae. Several isolates also exhibited superficial infection with limited hyphal invasion. In conclusion, the use of the in vitro tissue model allowed the assessment of the invasive capabilities of isolates of *C. albicans*. However, the apparent differences in invasive characteristics did not appear to be related to the clinical origin of isolates.

Krautgarner WD, Hanning M, Weitgasser R *et al* (2001)⁷² stated that candida attaches to the epithelium or to any keratinized structure in the body by two ways either with fimbria or gets attached superficially. Fimbria mediated adhesion enables colonization of the epithelial surface and by invasion of the superficial epithelial cells via hyphae.

Maartens G (2002)⁷⁹ said that various opportunistic infections associated with HIV infections in sub-Saharan Africa differ markedly in their incidence from those in industrialized countries. Tuberculosis, microsporidiosis, pneumocystis carinii are the commonest cause of morbidity and mortality.

CANDIDA IN HIV PEDIATRIC PATIENTS AND TREATMENT:

Fungal infections in HIV infected individuals are associated with advancement of disease. In pediatric HIV infections, symptomatic children have a significantly higher incidence of clinical candidiasis and persistent drug resistant candidiasis than do asymptomatic HIV infected children¹⁰³. Candida is a harmless commensal of oral cavity they are virulent in patients whose immune status is low as in case of HIV infection. Pathogenicity depends on the hyphal formation, thigmotaxis, protease secretion, adherence and phenotypic switching⁷⁸. When the sign and symptoms are atypical, clinical diagnosis is verified by microscopic examination and culture¹¹⁸. The yeast identification depends on the physician; the timely identification of the organisms by a laboratory can aid in making the correct diagnosis⁶⁹. The usual species isolated from HIV pediatric patients are *Candida albicans*, *Candida glabrata*, *Candida tropicalis*, *Candida parapsilosis* and *Candida krusei*⁹³.

Viscoli C, Castagnola E, Fioredda F *et al*(1991)¹³³ stated that fluconazole, a new triazole derivative, was evaluated in a pilot study of 34 episodes of candidiasis in 24 children. Clinical and microbiological success was achieved in 30 of 34 cases. Fluconazole might represent an effective alternative to amphotericin B in the treatment of candidiasis in children. Comparative trials are necessary to assess optimal dosages and efficacy.

Deborah G (1994)⁵⁰ Oral candidiasis is a pathognomonic sign of immunocompromised patients. It occurs in two forms in oral cavity as the pseudomembranous and erythematous form. Preferred treatment for oral candidiasis is cotrimoxazole, candida isolated from HIV positive patients develop resistance soon.

Kolokotronis A, Kioses V, Antoniadis D, Mandraveli K (1994)⁶⁹ They relate the relationship between oral candidiasis and hairy leukoplakia, circulating CD4 cells and serum anti p24 antibodies in 43 HIV positive patients. They found that these two lesions occur when the immune status of the patient is low and absence of antip24 antibodies influenced by low CD4³.

Pfaller M A, Houston A, Coffmann S (1996)¹⁰⁰ CHROMagar Candida is a new differential culture medium that allows selective isolation of yeasts and simultaneously identifies colonies of *Candida albicans*, *C. tropicalis*, and *C. krusei*. They evaluated the use of this medium with 316 yeast isolates including 247 isolated directly on CHROMagar from clinical material. A total of 43 of the 234 positive cultures contained mixtures of yeast species. Twenty (47%) of these mixed cultures were detected only on CHROMagar. CHROMagar is extremely useful in making a rapid presumptive identification of common yeast species. This capability plus the ability to detect mixed cultures of *Candida* spp. promises to improve and streamline the work flow in the mycology and clinical microbiology laboratory.

Hick MJ, Carter AB, Rossman SN et al(1998)⁵⁴ determined the prevalence of fungal organisms in 27 HIV infected pediatric patients and correlated it with the severity of immunosuppression state. They found that the amount of fungal organisms isolated from severely immunosuppressed patients were more than the other two groups.

Velegraiki A, Nicolatous O, heodoridou M et al (1999)¹²⁹ screened 4 HIV positive pediatric patients who had linear gingival erythema. They could to isolate *C.dubliniensis* from 3 patients. They concluded that *C.dubliniensis* could be the cause for

linear gingival erythema seen in these patients and could be a variant of erythematous candidiasis.

Pelletier R, Peter J, Antin C *et al*(2000)⁹⁸ Oropharyngeal candidiasis (OPC) is a common opportunistic infection in human immunodeficiency virus (HIV)-infected patients and other immunocompromised hosts. Cotrimazole troches are widely used in the treatment of mucosal candidiasis. The authors investigated the potential emergence of resistance to cotrimazole in a prospectively monitored HIV-infected pediatric population receiving this azole. They compared MICs in macrodilution and microdilution assays. They further analyzed the correlation between these in vitro findings and the clinical response to antifungal therapy in 87 HIV-infected children. They conclude that resistance to cotrimazole develops in isolates of *C. albicans* from HIV-infected children, that cross-resistance to other azoles may develop concomitantly, and that this resistance correlates with refractory mucosal candidiasis.

Reichart Pa, Samarnayaka LP, Philipsen HP *et al*(2000)¹¹¹ in there studies stated that since erythematous candidiasis posses only blastospores they are difficult to grow in laboratory conditions.

Nailum ER and Cittukr FG (2001)⁹⁰ oral candidiasis is an early sign of illness or disease progression in HIV/AIDS and other immunocompromised states. Emergence of new candida species, drug resistance and immature immune systems add to the complexity of this condition, especially in children. Candida species accounts for 40% of normal oral flora. Pseudomembranous candidiasis, erythematous candidiasis and hyperplastic candidiasis are the common candidal carriage seen in HIV infected patients. Linear gingival erythema is considered to be one of the type of candidiasis.

Campisi G, Pizzo G, Milici ME et al(2002)²⁰ assessed the candidal carriage rate in HIV infected patients and correlated with the CD4 cell count. Carriage rate was 61.9% and 29.3% in HIV positive individual and there was a significant correlation between the candidal carriage rate and the CD4 count.

Priscilla DL, Milan EP, Martinez R et al(2002)¹⁰⁴ the authors studied the prevalence of candida in 130 positive patients, used chromagar to identify them and found that candida albicans was the common species to be isolated.

Starr JR and White TC (2002)¹²⁰ Little is known about carriage of *Candida albicans*, the predominant pathogenic yeast in oral infection, in children. They cultured buccal mucosal and gingival swabs from 150 normal Portuguese children to investigate the prevalence of *C. albicans* at baseline (before dental treatment), post-treatment, and 12, 24, and 36months post-baseline. The children, aged 8 to 11years at baseline, had no systemic disease or clinical symptoms of oral candidiasis and there was decrease in the amount of candida before and after treatment.

Vargas KG and Joly S (2002)¹²⁸ Candida samples were taken from 54 HIV positive patients and studied the yeast carriage, intensity of carriage and genotypes overtime. They found the intensity of carriage was significantly increased in symptomatic positive patients than in the negative patients. They isolated candida albicans and noted that there was a change in the species of candida with elapse of time. They concluded that commensal strain colonizing in HIV positive patient can undergo alterations prior to producing an episode of thrush.

Bosa VL, Birman EG, Cury AE *et al*(2003)¹⁵ studied oral fungal microbiota in 30 HIV infected pediatric patients and compared them with the HIV negative patients using sugar assimilation test, germ tube test, carbon and nitrogen assimilation test. *C.albicans* and *C.parpsilosis*, *C.tropicalis* were the common species isolated from the HIV positive patients and *C.albicans*, *C.guilliermondii* were the common species isolated from the HIV negative pediatric group.

Kim JO, Garofalo L, Shelly DB *et al*(2003)⁶⁶ isolated *Candidia dubliniensis* from 14 HIV positive patients out of 205 samples using API system. The *Candida dubliniensis* is a recently described specie that share many phenotypic and morphological features with *Candida albicans*.

Reichart PA (2003)¹¹⁰ stated that oral candidiasis (OC) is a frequent oral manifestation of HIV infection and is a marker for disease and occurs as pseudomembranous, erythematous or rarely hyperplastic variant; angular cheilitis is also seen. *Candida albicans* is frequently isolated but other species such as *C. krusei* and *C. dubliniensis* are emerging. Linear gingival erythema, necrotizing ulcerative gingivitis and necrotizing ulcerative periodontitis have been described in HIV-infected patients. AIDS-associated Kaposi's sarcoma (KS) predominantly occurs on the palate, the gingiva and the dorsum of the tongue. Histopathologically, oral KS is identical to classical KS. Oral KS has been treated surgically, using laser, radiotherapy and intralesional injections with chemo- and immunotherapy. After introduction of highly active antiretroviral therapy (HAART) oral manifestations, such as OC, gingivo-periodontitis and KS are rarely seen.

Portela MB, Souza IPR, Costa EB *et al* (2004)¹⁰³ they isolated candida species from 52 HIV positive pediatric patients from the subgingival area using CHROMagar. *Candida albicans* was the common species of *Candida* isolated. *Candida glabrata*, *Candida tropicalis*, *Candida dubliniensis* were the other common species isolated.

Salobrena AC, Cepeda LG, Laura C *et al* (2004)¹¹⁶ investigated the temporal changes in the prevalence of oral candidiasis and they found that oral candidiasis was prevalent in this study group. No significant variations in incidence were noted after HAART therapy. They found that candidiasis was the common fungal disease in HIV patients and they do not decrease significantly after HAART.

Villar CC, Kashleva H, Bagtzoglous DA *et al* (2004)¹³² *Candida albicans* with the true hypha can attach with the normal or injured epithelium. By stimulating the release of cytokines they cause injury to the epithelium. They conclude saying that *Candida* with true hypha is responsible for causing clinical lesion.

Hung C, Yang Y, Lauderdale TL *et al* (2005)⁵⁸ explained the *Candidal* colonization in HIV infected outpatients in Taiwan. The authors conducted a prospective cohort study of *Candida* colonization and its risk factors. 50% of the patients were colonized with *Candida* species. They found that antibiotic treatment and lower CD4 counts (<200 cells/mm³) increased the rate of oropharyngeal candidiasis in HIV-infected patients, while antiretroviral therapy protected patients from the development of candidiasis.

TECHNIQUES FOR ISOLATION AND IDENTIFICATION OF CANDIDA SPECIES:

There are a variety of methods available for identifying yeast from clinical specimens. The germ tube morphology studies and carbohydrate utilization and commercially available methods eg. CHROMagar, API 20, Uni-yeast Tek are used to identify the yeast morphology⁹. Enzymatic and fluorogenic test are conventional methods. These systems are commercial systems, which give quick results⁶⁴. Each method has its advantages and limitations and frequently more than one method may be required to identify an organism to the species level.

Katsura Y and Uesaka I (1974)⁶⁴ estimated the severity of clinical candidal lesion by estimating the free dispersed germ tube in the serum. They found that more the density of germ tube in the serum more will be the severity of the clinical lesion. This test is useful in estimating the seropositivity of deep seated candidiasis.

Fleming WH, Hopkins JM, Land GA (1977)⁴⁰ used new medium named as corn meal agar that provides rapid presumptive identification of *Candida albicans*. *C. albicans* is differentiated from other yeasts by the sequential production of germ tubes and chlamydospores. In a comparison with cornmeal agar control plates, there was an increase of chlamydospore-forming strains of *C. albicans* and a decrease in the time required for chlamydospore formation. This system helps to identify different candidal species.

Berardinelli S and Opheim DJ (1985)¹¹ used a new germ tube induction medium, composed of three parts Rabbit Coagulase Plasma with EDTA and two parts Tryp-Soy broth and this was effective for the presumptive identification of *Candida*

albicans. This medium was safer to use, more accurate, and less expensive than other commercial germ tube induction media. This medium helps to identify *Candida albicans*.

Fung JC, Donta ST, Tilton RC (1986)⁴² Eighty-three serum specimens from 24 patients infected with *Candida albicans* were with the Candida Detection System (CAND-TEC). The medical records of each patient were reviewed for clinical evidence of *Candida* colonization or disease. CAND-TEC showed high titer in patients with disseminated candidiasis. This technique appears to be a useful, rapid, and noninvasive means of laboratory diagnosis of systemic candidiasis.

Perry JL, Miller GR, Carr DL (1990)⁹⁹ isolated a total of 706 yeast strains and isolated were evaluated in parallel by the *Candida albicans* screen test and germ tube in comparison with the API20C yeast identification system. Germ tube was correctly identified in 419 samples. Germ tube negative was seen in *Candida tropicalis* and *Candida parapsilosis*. Sensitivity and specificity of both the systems is 98%.

Odds FC and Benaerts R (1994)⁹³ used CHROMagar candida which is a novel, differential culture medium that is claimed to facilitate the isolation and presumptive identifications of candidal species. Out of 726 samples, which were incubated for 48hrs in 37degree centigrade. *C.tropicalis* produced blue colonies on the agar plate, *C.krusei* produced pink colonies, *C.albicans* produced green colonies. The major disadvantage of this medium is that it can identify only few variants of candidal species.

Beighton D, Ludford R, Clark DT et al (1995)¹⁰ used a new differential medium, CHROMagar Candida, for the isolation of clinically important yeasts. They wanted to determine its usefulness in facilitating the study of oral yeasts. They recovery of yeasts on the medium was not significantly different from the recovery on Sabouraud

dextrose agar. *Candida (Torulopsis) glabrata*, *Candida parapsilosis*, *Candida magnoliae*, *Candida lusitanae*, *Candida famata*, *Candida kefir*, and *Saccharomyces cerevisiae* were readily distinguished from *C. albicans* and *C. tropicalis* isolates. One of the major disadvantage is that number of species identified is very less and it is very difficult to differentiate *Candida albicans* from *Candida dubliniensis*. But still it is a very useful medium for the study of yeasts associated with dental diseases.

Kirkpatrick WR, Revankar SG, Mcatee RK *et al* (1995)⁶⁷ stated that *Candida dubliniensis* has phenotypic characters similar to that of *Candida albicans*. The authors screen 63 HIV positive patients for *Candida dubliniensis* and they used chrom agar. They could isolate *Candida dubliniensis* in 3 patients.

Crist AE, Johnson LM and Burke PJ (1996)²⁸ The Microbial Identification System was evaluated for the identification of 550 clinically isolated yeasts. The organisms evaluated were fresh clinical isolates identified by methods routinely used in our laboratory (API 20C and conventional methods) and included *Candida albicans* (*n* 5 294), *C. glabrata* (*n* 5 145), *C. tropicalis* (*n* 5 58), *C. parapsilosis* (*n* 5 33), and other yeasts (*n* 5 20). Of the 550 isolates tested, 374 (68.0%) were correctly identified to the species level, with 87 (15.8%) being incorrectly identified and 89 (16.2%) giving no identification. The most frequently misidentified yeast was *C. glabrata*, which was identified as *S. cerevisiae* 32.4% of the time. On the basis of these results, the MIS, with its current database, does not appear suitable for the routine identification of clinically important yeasts.

Heelan JS, Siliezar D, and Coon K (1996)⁵² observed that the germ tube production is a method for the presumptive identification of *Candida albicans* has been in use for many years. Methods have recently been developed for detecting the production of the enzymes L-proline aminopeptidase and b-galactosaminidase by yeast isolates grown in culture. Both enzymes are produced by *C. albicans*; other yeasts may produce either L-proline aminopeptidase or b-galactosaminidase but not both enzymes. One hundred thirty-three clinical yeast isolates, including 55 *C. albicans*, 27 *Candida tropicalis*, 22 *Torulopsis (Candida) glabrata*, and 29 other yeast isolates were tested by the germ tube production method and three tests for enzyme production, with the API 20C method used as a “gold standard.” All three enzymatic methods evaluated provided more objective and rapid nonmicroscopic alternatives to the germ tube test and may be used to accurately distinguish *C. albicans* from other yeasts

Pfaller M A, Houston A, Coffmann S (1996)¹⁰⁰ used CHROMagar Candida a new differential culture medium that allows selective isolation of yeasts and simultaneously identifies colonies of *Candida albicans*, *C. tropicalis*, and *C. krusei*. They evaluated the use of this medium with 316 yeast isolates including 247 isolated directly on CHROMagar from clinical material. Over 95% of stock and clinical isolates of *C. albicans*, *C. tropicalis*, and *C. krusei* were correctly identified on the basis of colony morphology and pigmentation on CHROMagar. Additionally, CHROMagar also allowed the identification of *C. (Torulopsis) glabrata* at a similar level of accuracy. This capability plus the ability to detect mixed cultures of *Candida* species promises to improve and streamline the work flow in the mycology and clinical microbiology laboratory.

Campbell CK, Davey KG, Holmen AD *et al*(1999)¹⁹ compared the efficiency of commercial yeast identification system (API system) with the conventional system for 145 candidal samples. They found that false positive results were more in commercial system than the conventional system.

Gales C, Pfaller A, Houston AK, Joly S *et al*(1999)⁴³ Tried to Identify *Candida dubliniensis* based on Temperature and Utilization of Xylose and a-Methyl-D-Glucoside as determined with the API 20C AUX and Vitek YBC Systems. To have a better understanding of the role of *Candida dubliniensis* in clinical infections, it is essential that microbiology laboratories can identify this species rapidly and accurately in clinical specimens. *C. dubliniensis* has been reported to lack the ability to utilize xylose (XYL) and a-methyl-D-glucoside (MDG) and to grow poorly or not at all at 45°C, whereas *Candida albicans* isolates utilize XYL and MDG and usually grow well at 45°C. they tested 66 isolates of *C. dubliniensis* and 100 isolates of *C. albicans* with both the API 20C AUX and Vitek YBC systems to evaluate the ability of the XYL and MDG tests contained within each of these systems to distinguish between the two species. Clinical microbiology laboratories could use lack of growth at 45°C and a negative XYL test with either the API 20C AUX or Vitek yeast identification system to provide a presumptive identification of *C. dubliniensis*. A negative MDG test result with either system would also be helpful but may misclassify *C. albicans* as *C. dubliniensis*, especially when the API 20C AUX system is used.

Koehler AP, Chu K, Elizabeth T, Houang S and Cheng AB (1999)⁶⁸ cornmeal identified the candidal species by using the morphological features were as CHROMagar identified them with the help of different colours for different species. For the

identification of *Candida* species corn meal agar, CHROMagar and API system can be used.

Pincus D H, Coleman D C, Pruitt W R *et al*(1999)¹⁰¹ These authors tested the sensitivity between conventional techniques and the commercial available products for isolation of *C.dubliniensis* in 210 candidal samples. They found that the sensitivity of commercial system (API 20C AUX, ID32 C, RapID Yeast Plus, VITEK YBC, and VITEK 2 ID-YST systems) is more and rapid than the conventional system and the differentiation between the *C.albicans* and *C.dubliniensis* is good in commercial system than the conventional system.

Wadlin JK, Hanko G, Stewart R *et al*(1999)¹³⁴ Two-hundred and one yeast isolates were compared with three commercial systems RapID Yeast Plus System with 3 commercial system namely: Innovative Diagnostic Systems, Norcross, Ga.; API 20C Aux; bioMerieux-Vitek, Hazelwood, Mo.; and Vitek Yeast Biochemical Card, bioMerieux-Vitek against an auxinographic and microscopic morphologic reference method for the ability to identify yeasts commonly isolated in clinical microbiology laboratory. The RapID Yeast Plus System was significantly better than either API 20C Aux (193 versus 167 correct identifications) or the Vitek Yeast Biochemical Card (193 versus 173 correct identifications; $P \leq 0.003$) for obtaining correct identifications to the species level without additional testing. There was no significant difference between results obtained with API 20C Aux and the Vitek Yeast Biochemical Card system. The API 20C Aux system did not correctly identify any of the *Candida krusei* isolates ($n = 23$) without supplemental testing and accounted for the major differences between the API 20C Aux

and RapID Yeast Plus systems. Overall, the RapID Yeast Plus System was easy to use and is a good system for the routine identification of clinically relevant yeasts.

Brown DM, Rizk MJ, Falkler Wa *et al*(2000)¹⁸ They used immune system and suppressed cellular immunity in children HIV infection to provide disease progression. They isolated candida in 47 patients using rinse technique. CHROMagar, ATCC 49256, sugar assimilation test were used to identify the Candida species. They found that Candida glabrata, is the common species identified. Candida dubliniensis were isolated in 3 patients.

Hidalgo HF, Orenga S, Lebeau B *et al*(2001)⁵⁶ used Candida ID system, a new chromogenic medium for the identification of *Candida albicans* (blue colonies) and preliminary identification into a group of four species (pink colonies). They compared it with Albicans ID2 and Sabouraud gentamycin chloramphenicol. Out of 446 fungal strains, Candida ID allowed the isolation of more species than Albicans ID 2 (95.5% versus 91.2%).

Kim JO, Garofalo L, Blecker DS *et al*(2003)⁶⁶ They studied the candida dubliniensis retrospectively from the samples that are previously identified as Candidia abicans. They studied about 183 samples and isolated this species in 5 of the patients but there was no significant clinical relevance. They concluded that further investigation might help to find the relevance of these species in pediatric group.

Materials & Methods

STUDY DESIGN: Prospective study, 150 consecutive HIV seropositive patients over a period of one year were enrolled by using convenience sampling technique.

STUDY SUBJECTS: HIV seropositive pediatric patients from Government TB sanatorium, Tambaram, Government Institute of Children Health, Egmore, YRG Care VHS, Taramani and Ragas Dental Collage and Hospital, Uthandi, constituted the study group. 150 patients between 6 months to 15 years of age who were confirmed HIV seropositive either by ELISA / Western blot / Tridot, tests were included. Informed verbal consent was taken from the patient / guardian for clinical examination, photography and for collecting salivary samples. All the clinical details were noted in a preformatted case sheet. Systemic lesions were diagnosed based on the clinical diagnosis given by the pediatrician of the respective hospital. All oral lesions were diagnosed based on the diagnostic criteria formulated by EC Clearing House (Annexure III)

SAMPLE COLLECTION: Salivary samples for candida evaluation were collected from the oral cavity from both symptomatic and asymptomatic HIV seropositive pediatric patients using swab technique (Samaranayake swab technique)

PROCEDURE: *Step 1:* Sterile disposable cotton swab was used to collect samples. In symptomatic patients the sample was collected from the lesional area. In asymptomatic patients the sample was collected from the dorsum of the tongue.

Step 2: The collected sample was inoculated in the Sabourauds Dextrose Agar (SDA) and incubated at 37 °C for 48 hours.

Step 3: The morphology of the colonies and the Colony Forming Unit (CFU) are determined.

Step 4: Germ-tube test was performed to identify the pseudohypha forms, which indicates that the yeast formed is candida albicans.

Step 5: The colonies are selected randomly from the Sabouraud Dextrose Agar plate and inoculated in the CHROMagar and incubated at 37 °C for 48 hours. The color of the colonies was noted.

Step 6: Species that could not be identified by CHROMagar were subjected to cornmeal test. In this test, the samples were incubated at 37 °C for 48 hours. The morphology of the species was studied under light microscope.

MATERIALS:***SAMPLE COLLECTION:***

1. Sterilized disposable cotton swab.

GERM TUBE TEST AND PREPARATION OF REAGENTS:

2. Disposable Petri dish 15ml size
3. Conical flask 300ml
4. Distilled water 5liters
5. Chloramphenicol capsules
6. Bunsen burner
7. Autoclave
8. Physical balance
9. Disposable 15ml vials
10. Human serum 10 ml
11. Microscopic glass slide
12. Cover slip
13. Light microscope
14. Petri dish 15ml
15. Bacterial loop
16. Conical flask 300ml

REAGENTS:

1. Sabourauds Dextrose Agar (SDA 15 grams)
2. CHROMagar Candida
3. Cornmeal Agar

METHODS:

Specimen Collection:

All the oral candidial samples were collected from seropositive patients using disposable cotton swabs. (*Figure 24*)

SDA agar composition and preparation:

Mycological peptone	_	10gm / L
Dextrose	_	40gm / L
Agar	_	15gm / L

- 65 gm of SDA agar was suspended in 1000 ml of distilled water and heated to boiling to dissolve the medium completely. The medium was sterilized by autoclaving at 15 lbs pressure, 121 °C for 15 minutes, then poured into sterile Petri dishes.
- After 48 hrs of incubation of sample streak on the medium at 37°C, the positive cultures showed individual colonies that were cream / pale brown, smooth / glabrous, moist / membranous appearance. (*Figure 25 & 26*)
- Quantification of colonies was done by calculating the number of colony forming units per ml (CFUs).
- These colonies were smeared on the slides, stained (Gram stain) and examined microscopically, they showed characteristic round to ovoid yeast forms of candida.

Germ-tube Test:

- Representative colony were taken in an inoculation loop and dissolved in disposable plastic vials containing 2ml of human serum.
- This colony were incubated for 2 to 4 hours at 37°C
- The vial was shaken well, using disposable micropipettes 10microliters / ml of the solution was taken, one wet smear and one smear stained by Grams stain was made.

(Figure 27 & 28)

- The smear was studied under microscope for presence of pseudohyphae and true hyphae

Interpretation:

Pseudohyphae: filamentous, cylindrical outgrowth from the yeast cells with no constriction present at the base. It helps to differentiate *C.albicans* from the other species of candida.

CHROMagar Candida Composition and Preparation:

Agar	—	15 gm / L
Peptone	—	10.2 gm / L
Chromogenic Mix	—	22gm / L

- CHROMagar Candida powder was dissolved in distilled water in the proportion of 47.7 gm/ L and heated to boiling to dissolve the medium completely. Large bubbles replace foam in about 2 minutes, and it should not be heated to more than 100°C. The media was cooled in water bath and poured into sterile Petri dishes.
- After 48 hours of incubation at 37°C, presumptive identification of yeast isolates was done based on the color of the colonies. **(Figure 29 & 30)**

Interpretation:

- | | | |
|-----------------|---|----------------|
| • Green | — | C. albicans |
| • Blue | — | C. tropicalis |
| • Pink | — | C. krusei |
| • White to pink | — | Other species. |

Corn meal agar test:**Composition:**

- | | |
|-----------------|---------|
| Cornmeal | : 8gm |
| Agar | : 4gm |
| Distilled water | : 200ml |
| Tween 80[1%] | : 2gm |

The above mentioned ingredients were mixed in a conical flask and autoclaved at 121°C for 15 minutes and poured into petri plates. Candida species were identified according to the microscopic morphological features on the cornmeal Tween80 agar.

- An isolate from SDA was taken and inoculated by making 3 parallel cuts about half an inch apart at 45° into the cornmeal culture plate.
- The plate was incubated at 30°C for 48 hours. After 48 hours, heavy inoculum of yeast was streaked across the plate. A glass slide and cover slip were placed over it and examined under 10X at the edge of the cover slip. (**Figure 31**)
- Candida species were identified based on the microscopic morphological features.

Interpretation:

Candida albicans: Chlamydospores present, abundant pseudohyphae, some true hyphae, clusters of blastospores. (*Figure 33*)

Candida krusei: Extensive branched pseudomycelium with chain of elongated cells giving tree like appearances, clusters and chains of blastospores along with pseudohyphae.

Candida tropicalis: No pseudohyphae, often radiating with clusters of blastoconida at center. (*Figure 34*)

Candida parapsilosis: Branched chains of elongated cells with clusters of blastospores along them, occasional giant cells. (*Figure 32*)

Statistical Analysis

- Data entry, database management and analysis was done using SPSS version 10.0.5.
- Chi-square test was utilized to find out the statistical significant difference between gender in age, religion, birth status, route of transmission, HIV status of father, mother and siblings, pattern of feeding, neonatal jaundice, past medication, present medication, CD4 count, systemic lesions, oral lesions, clinical candidal type, candidal status and candidal species.
- Clinical candidal type by age, candidal species by site and candidal species by gender difference also found by chi-square test.
- Student t-test was applied to find out the mean CFU count difference between candidal status, gender and hemoglobin.

Results



150 pediatric patients were enrolled in this study. Of the 150 patients, 82 (55.7%) were males and 68 (45.3%) were females. 87 (58.0%) were between the age group of 6-12 years [45 (54.9%) males and 42 (61.8 %) females]. 2 (1.3 %) patients were less than 12 months of age. **(Table 1 Graph 1)**

Birth status of 148 patients was recorded. 9 (6.0%) had history of premature birth; 139 (92.7%) had full term birth status. Birth status of 2 (1.3%) patients was not available as they were orphans. **(Table 1 Graph 2)**

143 (95.3%) patients had acquired HIV infection via vertical transmission. 6 (4.0%) had a history of blood transfusion. For one (0.7%) patient who was an orphan the route of transmission was not available **(Table 1, Graph 3)**

HIV status of the parents were available for 150 patients. 117 (78%) children, the mother and the father were HIV positive. 6 (4.0%) children acquired HIV infection via blood transfusion and HIV status was not ascertained for the parents of 2 patients. The HIV status of the parents of 150 children were as follows: 118 (78.7%) fathers and 148 (98.7%) mothers were positive. **(Table 1, Graph 4)**

Of the 55 patients siblings for whom HIV status was available, 15 (27.3%) siblings tested negative for HIV infection and 12 (21.8 %) tested positive. **(Table I, Graph 5)**

Feeding pattern the children was recorded in 128 (85.3%) patients. 81 (54%) children were breast fed, 12 (8%) were only bottle fed and 35 (23.3%) were both breast and bottle fed. **(Table 1)**

Of the 150 children, neonatal jaundice was noted in 32 (39%) males and 29 (42.6%) females. **(Table 1)**

The past medical history revealed that 78 (52%) patients received ATT drugs and 11 (7.3%) were given alternative medications (Siddha & Homeopathy medicine). One (0.7%) patient had received ART treatment for 6 months. (**Table 2, Graph 6**)

At the time of examination, 126 (84%) were taking antibiotics, 123 (82%) were taking multivitamins and 76 patients (50.7%) were on Iron supplements. 74 (72.5%) patients were on ATT, 68 patients (45.3%) were taking Antifungal therapy, 13 (8.7%) patients were taking Acyclovir and 61 (40.7%) patients were receiving ART drugs. (**Table 3, Graph 7**)

Immune status of 150 patients showed that 37 (39.4%) were moderately immune suppressed, 34 (36.2%) had severe immune suppression and 23 (24.5%) had no immune suppression. (**Table 4, Graph 8**)

Systemic lesions were observed in 150 pediatric patients. Lymphadenopathy (**Figure 1**) was the most common systemic lesion seen in 125 (83.3%) [69 (84.1%) males and 56 (82.4%) females]. Tuberculosis (TB) was the next most prevalent lesion seen in 91 patients (60.7%). Of which pulmonary tuberculosis (PTB) was the most common presentation. Of the 32 patients (21.3%) with PTB, there were 23 males (28.1%) and 9 females (13.2%) ($p=0.02$). Out of 68 (45.4%) patients with cold abscess (**Figure 2 & Figure 3**), 67 patients (44.7%) had cold abscess of the cervical group of lymph nodes [40 (48.8%) were males and 27 (39.7%) were females] and only one female patient had cold abscess involving the axillary group of lymph node. Primary complex was seen in 38 (25.3%) patients [males 18 (22%), females 20 (29.4%)], 73 patients (48.7%) had otitis media [males 40 (48.8%), females 33 (48.5%)], mumps in 37 patients (24.7%) [males 17 (20.7%), females 20 (29.4%)], parotitis (**Figure 4**) was seen in 28 (18.7%) patients

[males 17(20.7%), females 11(16.2%)] impetigo (**Figure 5**) was seen in 4(2.7%) patients and scabies (**Figure 6**) was seen in 23 (15.3%)[males 14(17.1%), females 9(13.2%)]. Puritic eruptions (**Figure 12**) was seen in 77 (51.3%) of patients [male 46(56.1%) and females 31(45.6%)], Oropharyngeal Candidiasis (**Figure 7**) was documented in only 4 (5.9%) female patients ($p= 0.04$). Vaginal Candidiasis was seen in 4 (5.9%) female patients. Herpetic eruption (**Figure 8**), Herpes Zoster was observed in 6 (4%) of patients [males 2(2.4%) and females 4 (5.9%)] (**Figure 9 & 10**), warts and bronchitis had equal prevalence in both the genders [Male 1 (1.5%), Female 1 (1.5%)]. There was one case of molluscum contagiosum (**Figure 11**) 1 (1.2%) and it was in a male patient. (**Table 5, Graph 9**)

Oral lesions were noted in all the 150 pediatric patients. Oral candidiasis was the most common lesion seen in 97 patients (64.7%) [males 54 (65.4%), females 43 (63.2%)]. The most prevalent type of candidiasis was pseudomembranous candidiasis (PC) (**Figure 13 & 14**) and it was seen in 85 (56.7%) [males 44 (53.7%), females 41(60.3%)]. Angular cheilitis (AC) (**Figure 17**) was the next common candidial type seen in 36 patients (24%) [males 25(30.5%), females 11 (16.2%)] ($p=0.054$). erythematous candidiasis (EC) (**Figure 15**) was seen in 33 (22%) [males 16(19.5%), female 17(25%)], PC and EC was seen in 11(7.3%)[males 7 (8.5%), females 4 (5.9%)] and 2(1.3%) patients had hyperplastic candidiasis (HC) (**Figure 16**) [male 1(1.2%), female 1(1.5%)]. Conventional gingivitis was the next common lesion noted in 14 patients (9.3%) [males 6(7.3%), females 8 (11.8%)]. There were 12 (8.0%) cases of pigmentation (**Figure 18 & 19**) [males 9(11%), females 3(4.4%)], 9(6%) cases of depapillation of the dorsum of the tongue (**Figure 21 & 22**) [males 8(8.5%), females 2 (2.9%)]. OHL (**Figure 20**) was seen

in 8 patients (5.3%) [males 5(6.1%), females 3(4.4%)] and ulcers were seen in 8 patients (5.3%) [males 4(4.9%), females 4 (4.9%)]. Kaposi's sarcoma was seen in one male patient. (**Table 6, Graph 10**)

The distribution of clinical candidal type observed in 87 (58%) patients between the age group of 6-12 are PC in 46 (52.9%) patients, EC in 20 patients (23%), HC in 1 patient (2.1%), AC in 19 (21.8%) patient and a combination of PC and EC in 10 (11.5%) patients. The clinical candidal type observed in 61 (40.7%) patients between the age group of 1-5years were, PC 37(60.7%) patients, EC 12(19.7%) patients, HC 1(1.6%) patients, AC in 16 (26.2%) of patients and PC and EC was seen in 1 (1.6%). Only 2 (1.6%) patients in our study were less than 12 months of age and the clinical variant of candidal type observed in this age group was AC in one patient (50%) and PC and EC in one patient (50%). (**Table 7 & Graph 11**)

Out of 150 patients, candida samples were collected from 122 patients who fulfilled the inclusion criteria. Of the 122, 66(54%) were males and 56 (45.9%) were females.

Out of 122 patients for whom the candida samples were obtained, 36 (29.5%) were clinically asymptomatic for candida infections and 86 (70.5%) were clinically symptomatic. (**Table8, Graph 12**)

The candidal species isolated from 122 patients were *C.albicans*, *C.tropicalis* and *C.krusei* (**Figure 29**). *C.albicans* was isolated in 32 patients (26.2%) [males 17 (25.8%), females 15 (26.8%)]. *C.tropicalis* was isolated in 24 (19.7%) [males 11 (16.7%), females 13 (23.2%)] *C.krusei* was identified in 5 (4.1%) patients[4 (6.1%) were male and 1 (1.8%) was a female]. Mixed colonies of *C.albicans* with *C.krusei* (**Figure 30**) were isolated from

2 patients (1.6%) [males 1(1.5%), females 1 (1.8%). C.albicans with C.tropicalis were isolated in 8 patients (6.6%) [males 3(4.5%), females 5(8.9%)]. Mixed colonies of non-specific species with C.albicans was isolated from 4(3.3%) patients [males 2(3%), females 2(3.6%)] and along with C.tropicalis was seen in 2(1.6%) and both were male patients. Mixed colonies of C.krusei with C.tropicalis (Figure 30) was isolated from 2 patients (1.6%) [male 1(1.5%), female 1(1.8%)] Non-specific species (**Figure 30**) were isolated in 8 patients (6.6%) [male 5(7.6%), females 3(5.4%)]. (**Table 9, Graph 13**) . Cornmeal test was done for the 8 nonspecific species isolated from CHROMagar.

Of the 36 (29.5%) asymptomatic patients, Candida samples for all of them were taken from dorsum of the tongue. The species isolated were C.albicans 6 (16.7%), C.tropicalis 6(16.7%) and C.krusei 2 (5.6%). Mixed colonies of C.tropicalis with a non specific species was isolated from one (2.8%) patient. (**Table 10 & 11, Graph14& 15**) The mean Colony Forming Unit (CFU) in this group was 6.269 ± 3.06 .

The clinical presentation of candidal infection in 86 (70.5%) symptomatic patients were as follows, 54 patients had PC on the dorsum of the tongue. The candidal species isolated were C.albicans in 20 patients (37%), C.tropicalis in 11 patients (20.4%), C.krusei in 3 patients (5.6%) and non specific species in 7(13%) patients. 2 patients who had PC on the lateral surface of the tongue, the species isolated was C.albicans 2(100%). Out of 30 patients who had PC on the dorsum of the tongue and EC on the hard palate, 4 patients had EC only on the hard palate. The candidal species isolated in these samples was C.albicans in one patient and C.tropicalis in other patients (50%). 26 patients who had both PC and EC the species isolated were C.albicans in 3(11.5%), C.tropicalis in 6 patients (23.1%), mixed colonies of C.albicans with C.krusei in 2 patients (7.7%) and

with *C.tropicalis* in 8 patients (30.8%), nonspecific species with *C.albicans* in 4 patients (15.4%) and with *C.tropicalis* in 1(3.8%) were isolated. 2(7.7%) patients had mixed colonies of *C.krusei* with *C.tropicalis* ($p=0.00$). (**Table 10 & 11, Graph 14& 15**) The mean CFU in the symptomatic group was 16.06 ± 3.17 .

There was a statistical significant difference in the mean CFU count between the symptomatic and asymptomatic patients ($p=0.00$). (**Table 12, Graph 16**)

The mean CFU count of candida for the 122 patients was 14.70 ± 5.05 in females and 12.09 ± 5.30 in males ($p= 0.076$). (**Table 13, Graph 17**)

The mean CFU for clinical candidal type were, HC (17.80 ± 2.26), PC (16.31 ± 3.09), PC and EC was (16.05 ± 3.34). EC had the least mean CFU count of (14.62 ± 3.12). (**Table 14, Graph 18**)

The patients with severe immunosuppression had a mean CFU count of 4.81×10^3 cfu/ml. In patients with no suppression the CFU count was 6.35×10^3 cfu/ml and in moderately suppressed immune patients the CFU count was 4.21×10^3 cfu/ml. (**Table 15, Graphs19**)

In our study, patients with normal hemoglobin level had CFU count of 13.61 ± 5.62 and in patient who are clinically anaemic the CFU count was 15.1 ± 3.57 . (**Table 16, Graph 20**)

Tables & Graphs

Table 1: HIV infected pediatric patients - Demographic characteristics (n= 150)

Variables		Male n=82	(%) 45.7%	Female n=68	(%) 45.3%	p value	Total n=150	(%)
Age	<12 months	1	1.2	1	1.5	0.675	2	1.3
	1 – 5 years	36	43.9	25	36.8		61	40.7
	6 – 12 years	45	54.9	42	61.8		87	58.0
Religion	Hindu	76	92.7	55	80.9	0.083	131	87.3
	Christian	5	6.1	12	17.6		17	11.3
	Muslim	1	1.2	1	1.5		2	1.3
Birth status	Full term	77	93.9	62	91.2	0.295	139	92.7
	Premature	5	6.1	4	5.9		9	6.0
	Not known	-	-	2	2.9		2	1.3
Route of transmission						0.459		
	Vertical	78	95.1	65	95.6		143	95.3
	Blood	4	4.9	2	2.9		6	4.0
	Unknown	-	-	1	1.5		1	0.7
HIV status of Father						0.269		
	Positive	61	87.1	56	94.9		118	78.7
	Negative	5	7.1	1	1.7		6	4.7
	Not tested	4	5.7	2	3.4		6	4.7
	Total	70	100	59	100		129	100
HIV status of Mothers						0.703		
	Positive	81	98.8	67	98.5		148	98.7
	Negative	1	1.2	1	1.5		2	1.3
HIV status of Siblings						0.696		
	Positive	5	17.2	7	26.9		12	21.8
	Negative	9	31.0	6	23.1		15	27.3
	Not tested	4	13.8	2	7.7		6	10.9
Pattern of Feeding						0.988		
	Bottle	6	7.3	6	8.8		12	8.0
	Breast	45	54.9	36	52.9		81	54.0
	Combination	19	23.2	16	23.5		35	23.3
Neonatal jaundice		32	39.0	29	42.6	0.739	61	40.7

Graph 1: HIV infected pediatric patients - Age and gender distribution



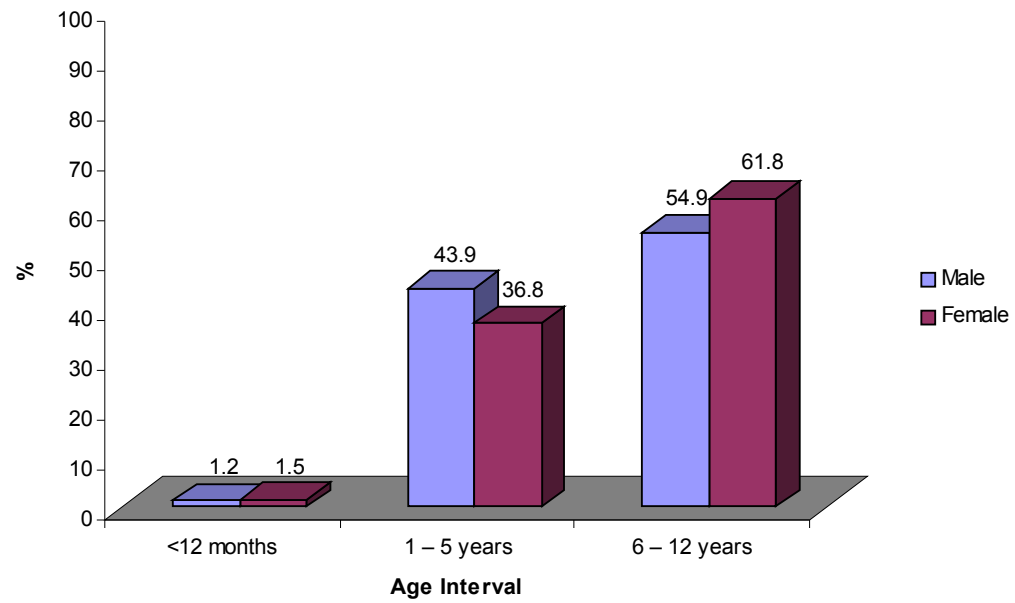

Graph 2: HIV infected pediatric patients - Birth Status



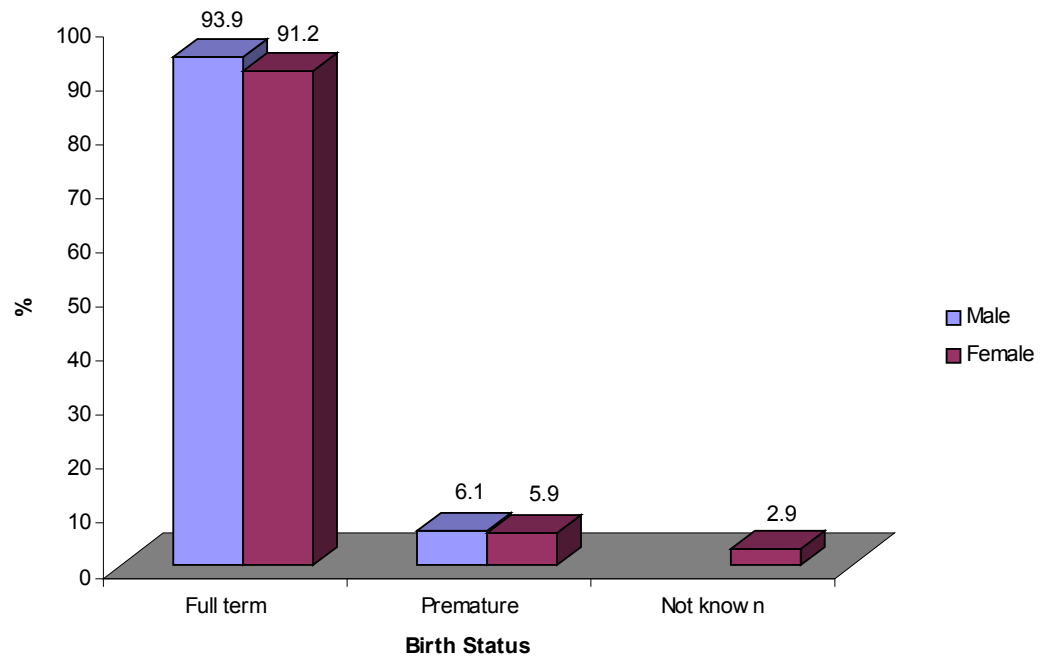

Graph 3: HIV infected pediatric patients - Route of Transmission



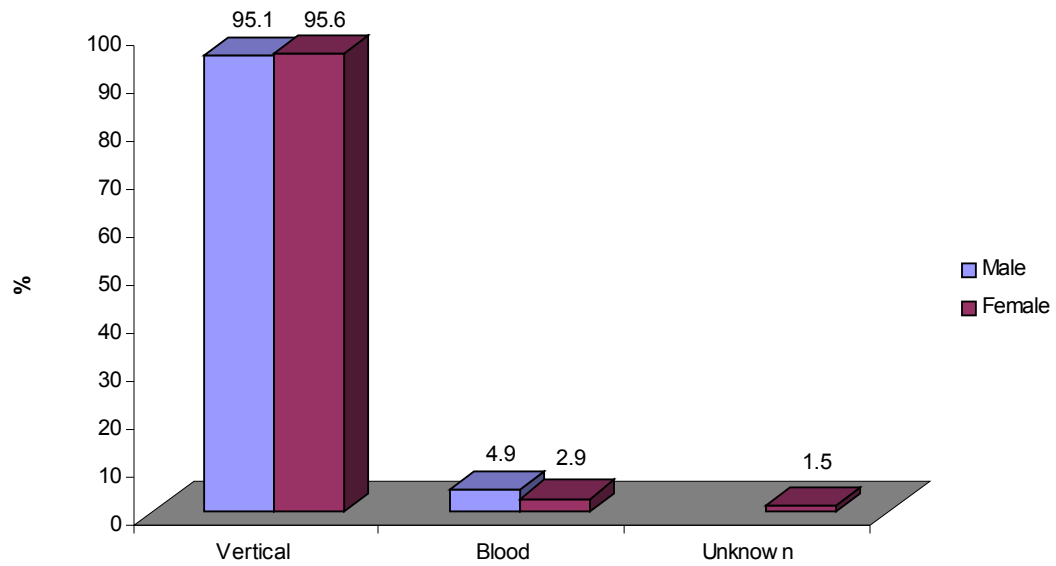

Graph 4: HIV infected pediatric patients - HIV status of Parents



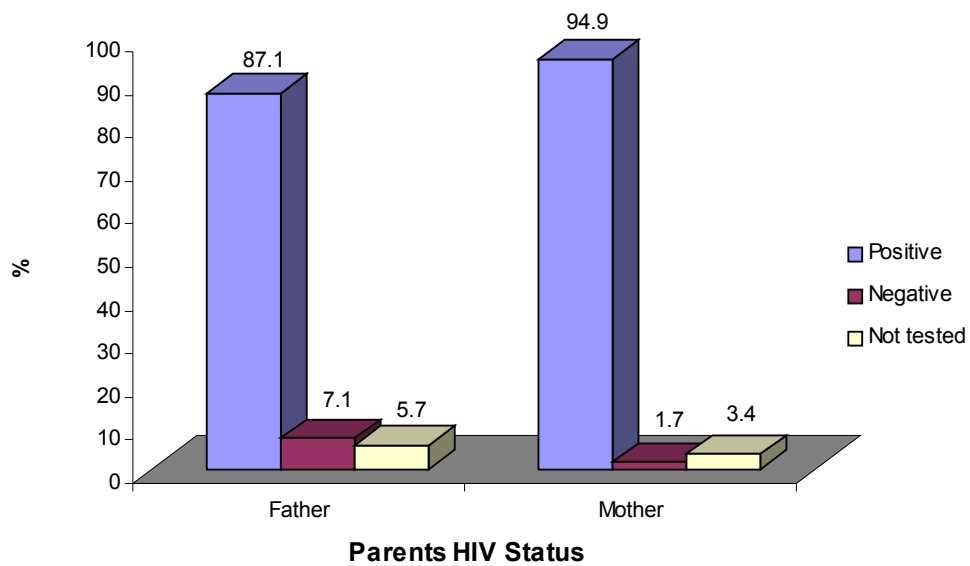

Graph 5: HIV infected pediatric patients - HIV status of the siblings

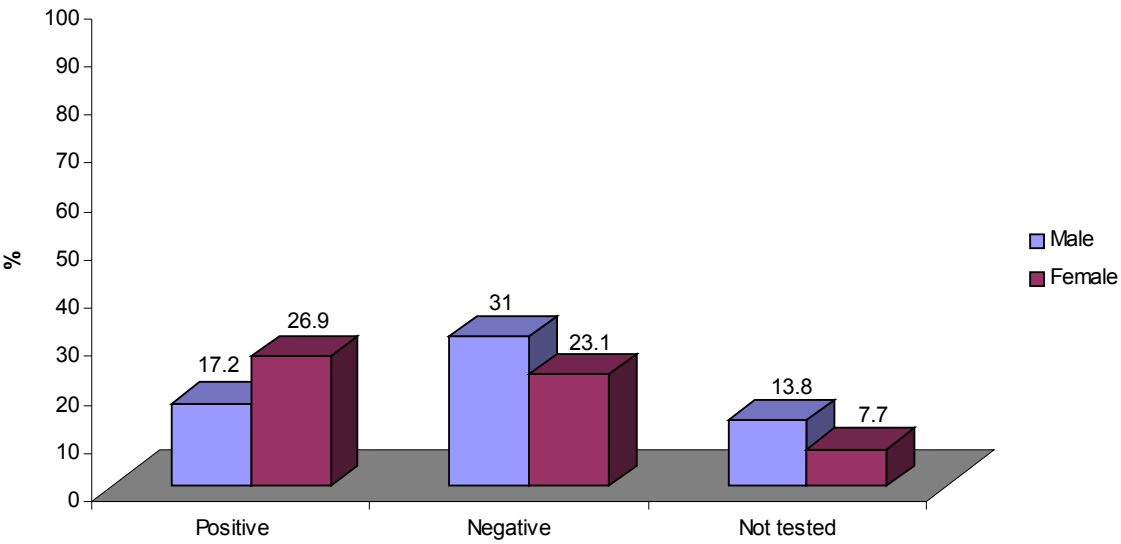

Table 2: HIV infected pediatric patients - Past medication (n=150)

Past medication	Male n=82	(%)	Female n=68	(%)	p value	Total n=150	(%)
Anti tuberculous treatment	40	48.8	38	55.9	0.229	78	52.0
ART	-	-	1	1.5		1	0.7
Others: Antibiotics	1	1.2	-	-		1	0.7
Not known	32	39.0	27	39.7		59	39.3
Alternative medications	4	4.9	2	2.9		6	4.0
Homeopathy Siddha	5	6.1	-	-		5	3.3

**** Since 6month before the date of examination**

Graph 6: HIV infected pediatric patients - Past medication

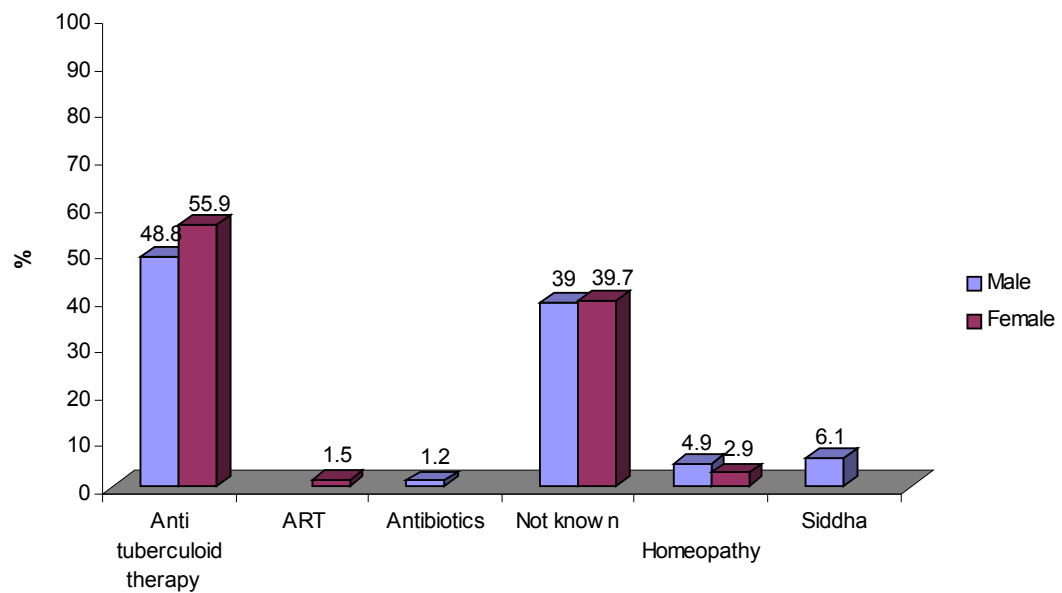

Table 3: HIV infected pediatric patients - Present medication (n=150)

Present medication	Male n=82	(%)	Female n=68	(%)	P value	Total n=150	(%)
Antibiotics	69	84.5	57	83.8	0.565	126	84.0
Multivitamin	64	78.0	59	86.8	0.203	123	82.0
Antifungal dugs	36	43.9	32	47.1	0.412	68	45.3
Iron supplement	41	50.0	35	51.5	0.494	76	50.7
Anti tuberculous treatment	38	69.1	36	76.6	0.505	74	72.5
Anti viral drugs (Acyclovir)	5	6.1	8	11.8	0.174	13	8.7
ART	32	39.0	29	42.6	0.388	61	40.7

**** At the time of examination**

Graph 7: HIV infected pediatric patients - Present medication

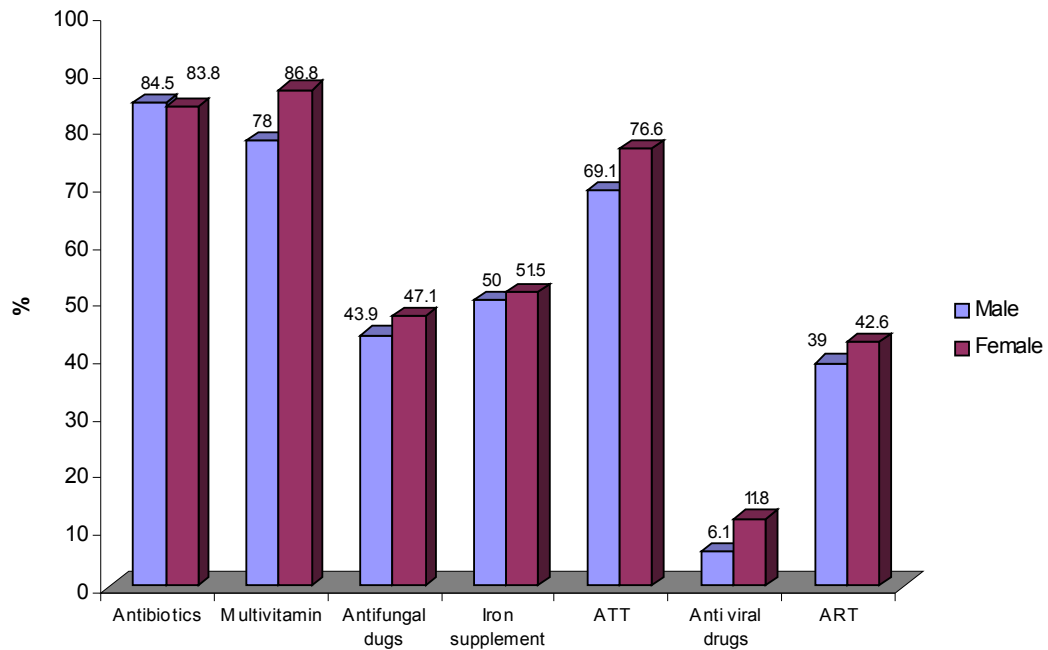

Table 4: HIV infected pediatric patients - Immune status (n=150)

CD4 COUNT		Male n=82	(%)	Female n=68	(%)	P value	Total n=150	(%)
CD4	No suppression	14	27.5	9	20.9	0.634	23	24.5
	Moderate	18	35.3	19	44.2		37	39.4
	Sever	19	37.3	15	34.9		34	36.2

Graph 8: HIV infected pediatric patients - Immune status

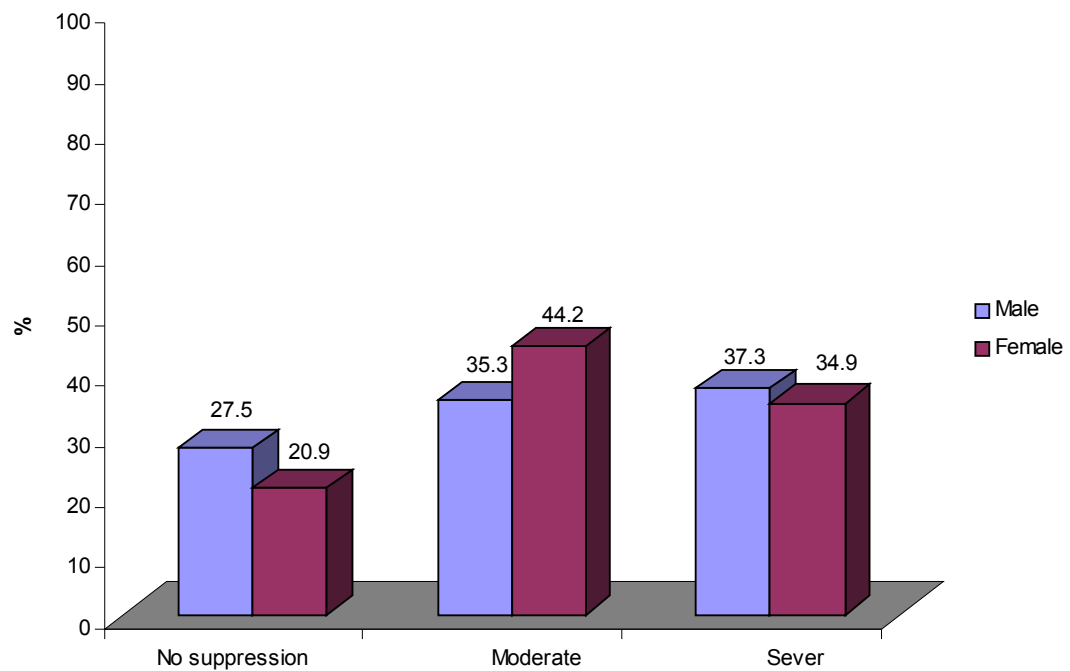

Table 5: HIV infected pediatric patients - Prevalence of systemic lesions (n=150)

Systemic lesions	Male n=82	(%)	Female n=68	(%)	p value	Total n=150	(%)
Lymphadenopathy	69	84.1	56	82.4	0.828	125	83.3
Tuberculosis (TB)	50	61.0	41	60.3	1.000	91	60.7
Pulmonary TB	23	28.1	9	13.2	0.02*	32	21.3
Primary complex	18	22.0	20	29.4	0.347	38	25.3
Cold abscess	40	48.8	27	39.7	0.323	67	44.7
<i>Cervical TB</i>	1	1.2	-	-	1.000	1	0.7
<i>Axillary TB</i>							
Measles	49	59.8	39	57.4	0.868	88	58.7
Otitis media	40	48.8	33	48.5	1.000	73	48.7
Puritic eruption	46	56.1	31	45.6	0.132	77	51.3
Upper respiratory tract infection	32	39.0	22	32.4	0.495	54	36.0
Mumps	17	20.7	20	29.4	0.256	37	24.7
Parotitis	17	20.7	11	16.2	0.532	28	18.7
Scabies	14	17.1	9	13.2	0.650	23	15.3
Pneumonia	10	12.2	7	10.3	0.799	17	11.3
Herpes Zoster	2	2.4	4	5.9	0.257	6	4
Vaginal candidiasis	-	-	4	5.9	0.04*	4	2.7
Impetigo	4	4.9	-	-	0.127	4	2.7
Oral pharyngeal candidiasis	-	-	4	5.9	0.04*	4	2.7
Systemic candidiasis	1	1.2	1	1.5	1.000	2	1.3
Bronchitis	1	1.2	1	1.5	1.000	2	1.3
Herpetic eruption	1	1.2	1	1.5	1.000	2	1.3
Common wart	1	1.2	1	1.5	1.000	2	1.3
Molluscum Contagiosum	1	1.2	-	-	1.000	1	0.7
Any systemic lesion	82	100	68	100	1.000	150	100

* p value < 0.05 Statistically significant

Graph 9: HIV infected pediatric patients - Prevalence of systemic lesions

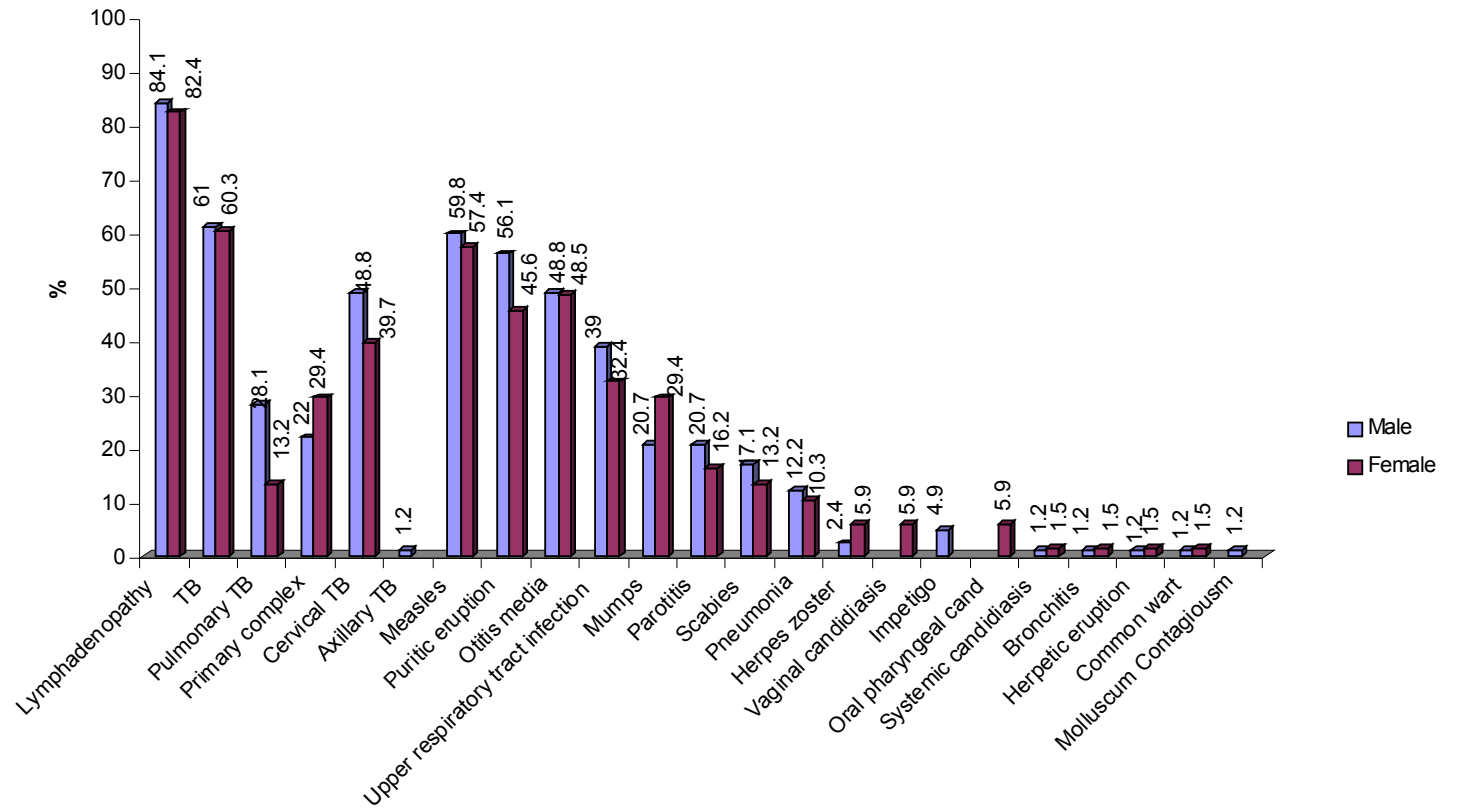

Table 6: HIV infected pediatric patients - Prevalence of oral lesions (n=150)

Oral lesions	Male n=82	(%)	Female n=68	(%)	p value	Total n=150	(%)
Oral candidiasis	54	65.4	43	63.2	0.864	97	64.7
<i>PC</i> *	44	53.7	41	60.3	0.508	85	56.7
<i>EC</i> *	16	19.5	17	25.0	0.436	33	22.0
<i>PC + EC</i> *	7	8.5	4	5.9	0.755	11	7.3
<i>HC</i> *	1	1.2	1	1.5	1.000	2	1.3
<i>AC</i> *	25	30.5	11	16.2	0.054	36	24.0
Pigmentation	9	11	3	4.4	0.226	12	8.0
Others (Depapillation)	8	8.5	2	2.9	0.11	9	6.0
Gingivitis	6	7.3	8	11.8	0.406	14	9.3
Oral hairy leukoplakia	5	6.1	3	4.4	0.73	8	5.3
Ulcer	4	4.9	4	4.9	1.000	8	5.3
Kaposi's sarcoma	1	1.2	-	-	1.0	2	1.3
Any oral lesion	82	100	68	100	1.000	150	100

***PC** – Pseudomembraneous candidiasis

EC – Erythematous candidiasis

HC – Hyperplastic candidiasis

AC – Angular chelitis

PC + EC – Pseudomembraneous candidiaisis & Erythematous candidiasis

Graph 11: HIV infected pediatric patients - Prevalence of oral lesions

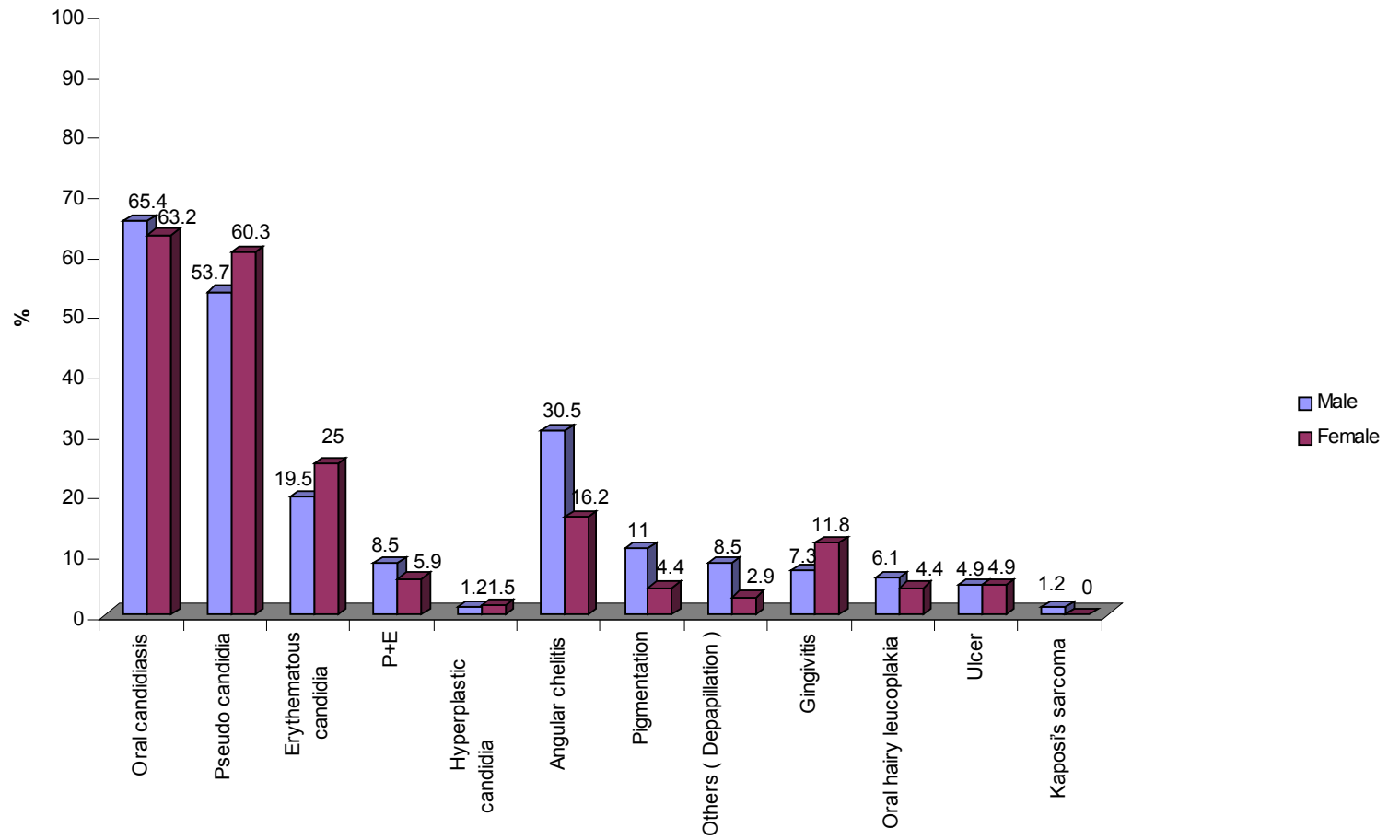

Table 7: HIV infected pediatric patients - Clinical candida type by age (n=150)

	Age								p value
Clinical Candidal Type	<12 month		1-5 years		6-12 years		Total		
	n	%	n	%	n	%	n	%	
PC	2	100	37	60.7	46	52.9	85	56.7	0.29
EC	1	50	12	19.7	20	23	33	22	0.56
HC	0	0	1	1.6	1	1.1	2	1.3	0.95
AC	1	50	16	26.2	19	21.8	36	24	0.56
PC & EC	0	0	1	1.6	10	11.5	11	7.3	0.71
OC	2	100	41	67.2	54	62.1	97	64.7	0.46

Graph 13: HIV infected pediatric patients - Clinical candida type by age



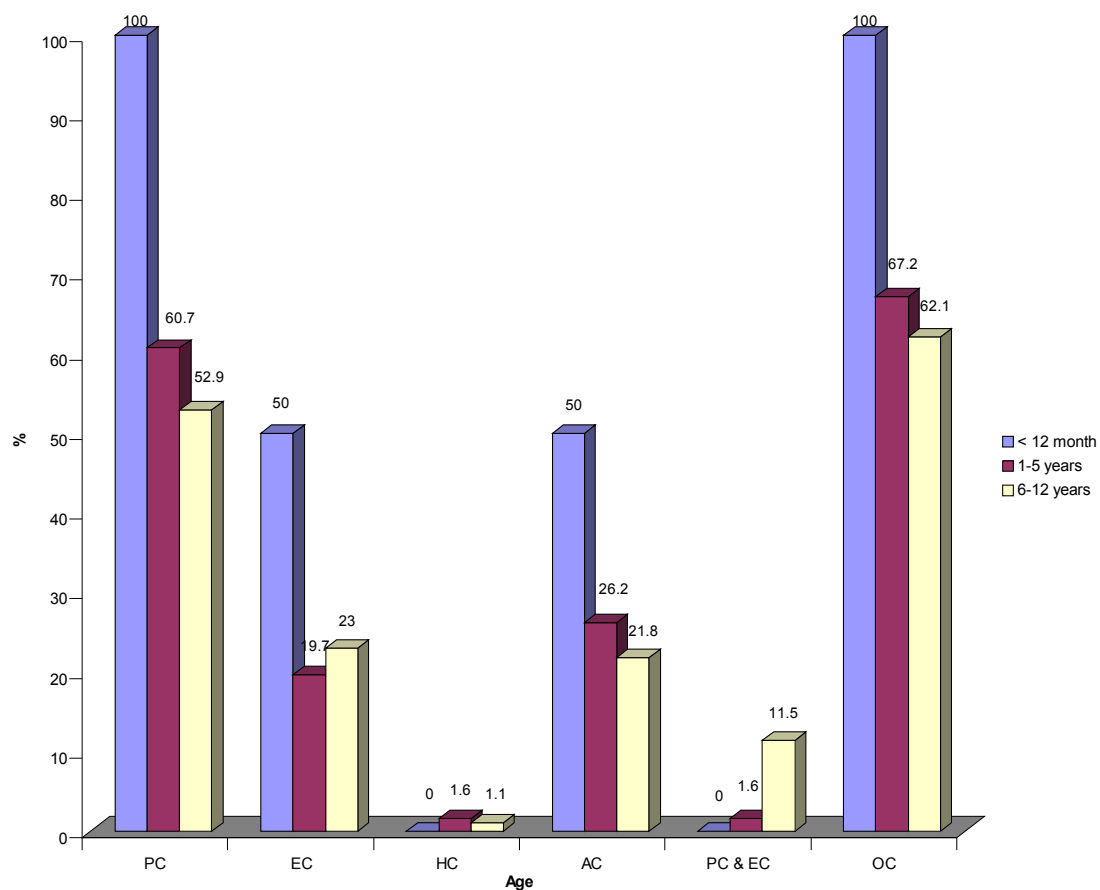

Isolation and speciation of oral candida in HIV infected pediatric patients (n=122)

Table 8: Isolation and speciation of oral candida - Clinical candida status by gender

Candidia	Male n=66	(%)	Female n=56	(%)	P value	Total n=122	(%)
Asymptomatic	20	30.3	16	28.6	0.497	36	29.5
Symptomatic	46	69.7	40	71.4		86	70.5

Graph 14: Isolation and speciation of oral candida - clinical candida status by gender

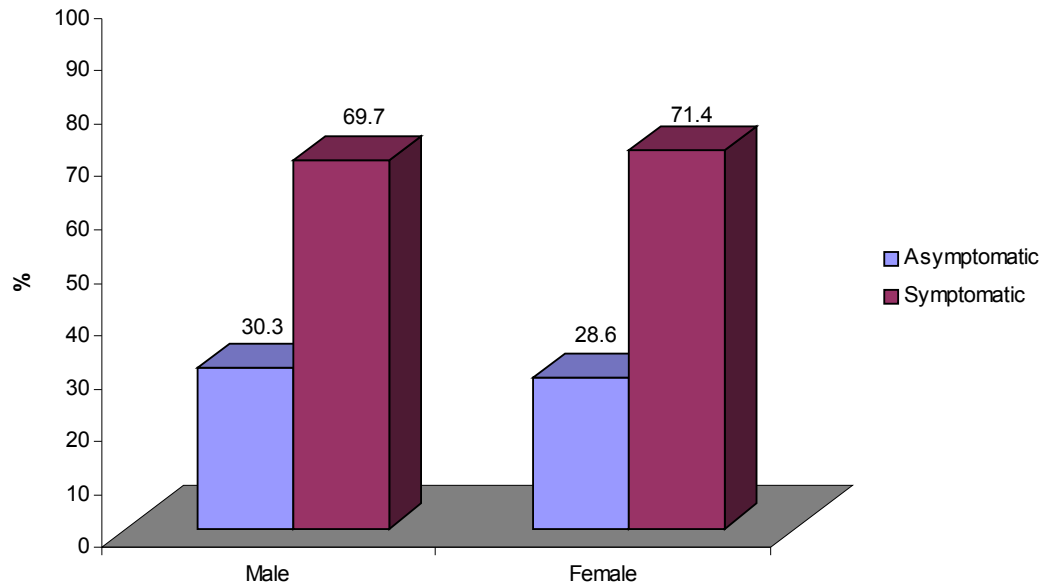

Table 9: Isolation and speciation of oral candida - Candida species by gender (n=122)

Species / Gender	Male n=66	(%)	Female n=56	(%)	P value	Total n=122	(%)
C.albicans	17	25.8	15	26.8	0.833	32	26.2
C.tropicalis	11	16.7	13	23.2		24	19.7
C.krusei	4	6.1	1	1.8		5	4.1
C.albicans + krusei	1	1.5	1	1.8		2	1.6
C.albicans + tropicalis	3	4.5	5	8.9		8	6.6
Others + albicans	2	3.0	2	3.6		4	3.3
Others+ tropicalis	2	3.0	-	-		2	1.6
C.krusei + C.tropicalis	1	1.5	1	1.8		2	1.6
No	20	30.3	15	26.8		35	28.7
Others (nonspecific species)	5	7.6	3	5.4		8	6.6
TOTAL	66	100	56	100		122	100

Graph 15: Isolation and speciation of oral candida - candida species by gender

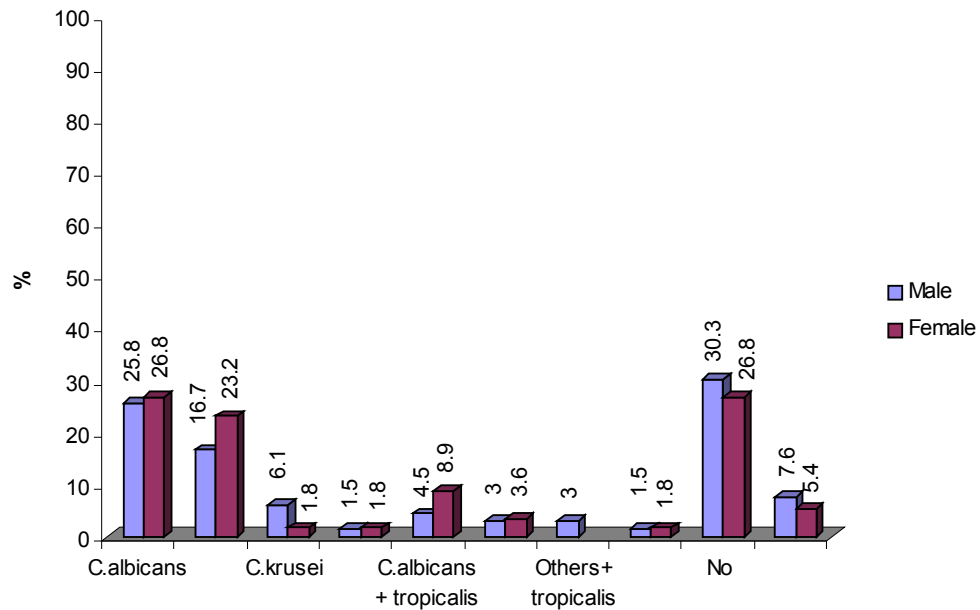

Table 10: Isolation and speciation of oral candida - candida species by site (n=122)

SPECIES / SITE	Dorsum + palate		Lateral tongue		Hard palate		Dorsum tongue		Total	
	n	%	n	%	n	%	n	%	n	%
C.albicans	3	11.5	2	100	1	25.0	26	28.9	32	26.2
C.tropicalis	6	23.1	-	-	1	25.0	17	18.9	24	19.7
C.krusei	-	-	-	-	-	-	5	5.6	5	4.1
C.albicans + krusei	2	7.7	-	-	-	-	-	-	2	1.6
C.albicans + tropicalis	8	30.8	-	-	-	-	-	-	8	6.6
Others + albicans	4	15.4	-	-	-	-	-	-	4	3.3
Others+ tropicalis	1	3.8	-	-	-	-	1	1.1	2	1.6
C.krusei + C.tropicalis	2	7.7	-	-	-	-	-	-	2	1.6
No	-	-	-	-	2	50	33	36.7	35	28.7
Others (nonspecific species)	-	-	-	-	-	-	8	8.9	8	6.6
TOTAL	26	100	2	100	4	100	90	100	122	100

P value : 0.00**

Graph 16: Isolation and speciation of oral candida - candida species by site

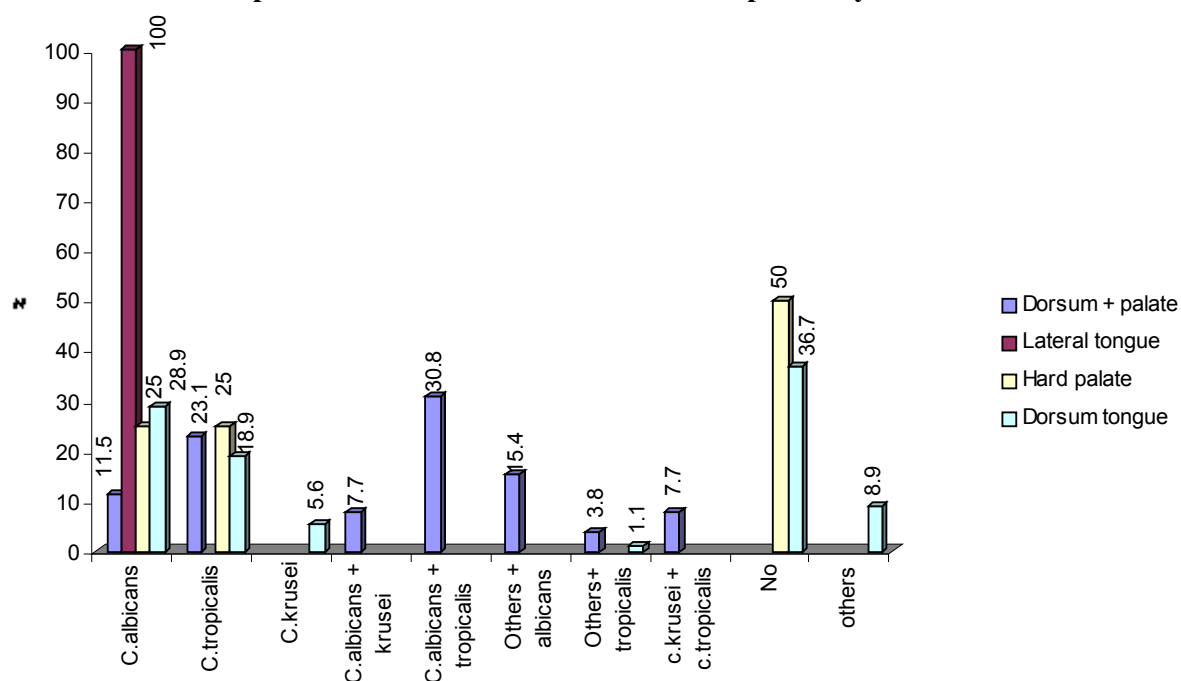

Table 11: Isolation and speciation of oral candida - Candida species on the dorsum of tongue in symptomatic and asymptomatic group (n=122)

Candida species	<u>Candidiasis</u>				Total	
	Asymptomatic		symptomatic			
	n	%	n	%		
C.albicans	6	16.7	20	37.0	26	28.9
C.tropicalis	6	16.7	11	20.4	17	18.9
C.krusei	2	5.6	3	5.6	5	5.6
Others + C.tropicalis	1	2.8	-	-	1	1.1
No	20	55.6	13	24.1	33	36.7
Others (nonspecific species)	1	2.8	7	13.0	8	8.9
TOTAL	36	100	54	100	90	100

p value : 0.022

Graph 17: Isolation and speciation of oral candida- Candida species on the dorsum of tongue in symptomatic and asymptomatic group

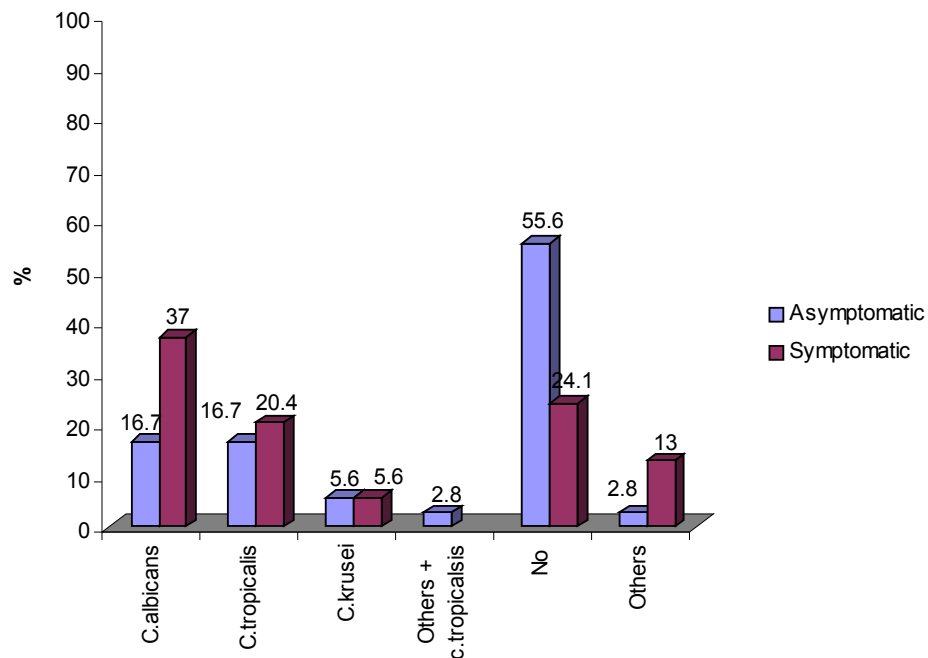

Table 12: Isolation and speciation of oral candida - Mean CFU

CANDIDIA	CFU x10 ³ units/ml	Std. deviation	p value
Asymptomatic (n=26)	6.269	3.06	0.000**
Symptomatic (n=82)	16.06	3.17	

**P value: <0.01

Graph 18: Isolation and speciation of oral candida - Mean CFU

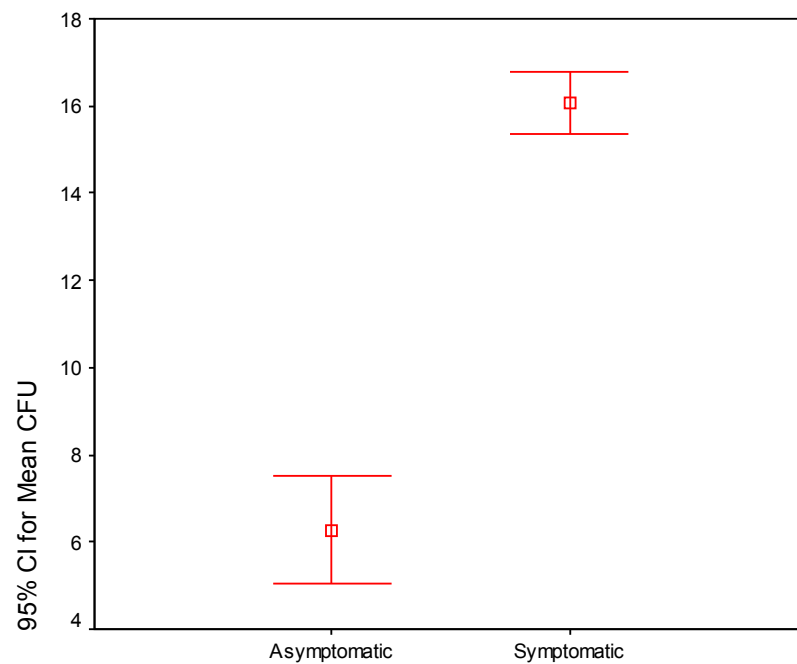

Table 13: Isolation and speciation of oral candida - Mean CFU count by gender

Sex	CFU x10 ³ units/ml	Std. deviation	p value
Male (n=60)	12.90	5.30	0.076
Female (n=48)	14.70	5.05	

Graphs 19: Isolation and speciation of oral candida - Mean CFU count by gender

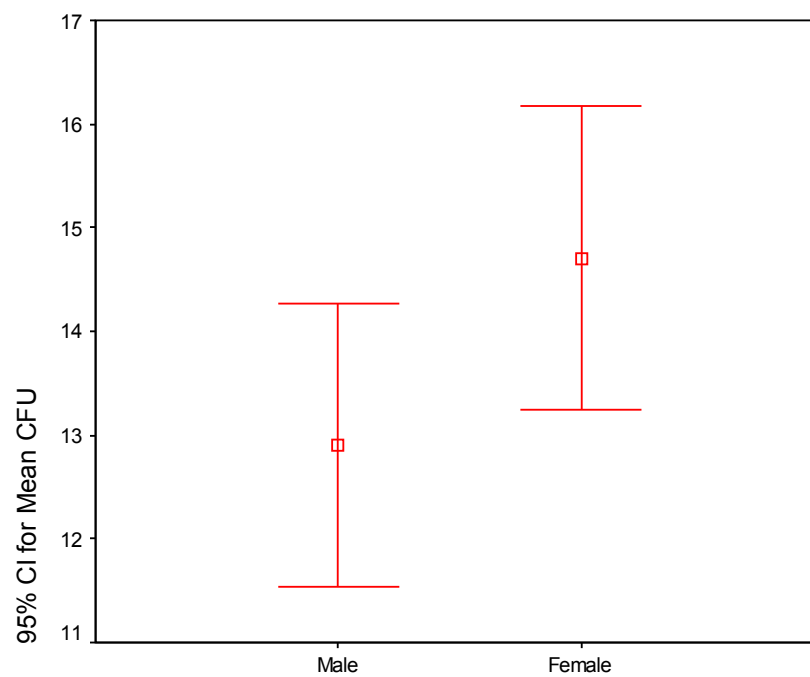

Table 14: Isolation and speciation of oral candida - Mean CFU by clinical candida type

Type / CFU	n	CFU x10 ³ units/ml	Std. deviation	p value
PC	40	16.31	3.09	0.449
EC	9	14.62	3.12	
HC	2	17.80	2.26	
PC &EC	31	16.05	3.34	
Total	82	16.06	3.17	

Graph 20: Isolation and speciation of oral candida- Mean CFU by clinical candida type

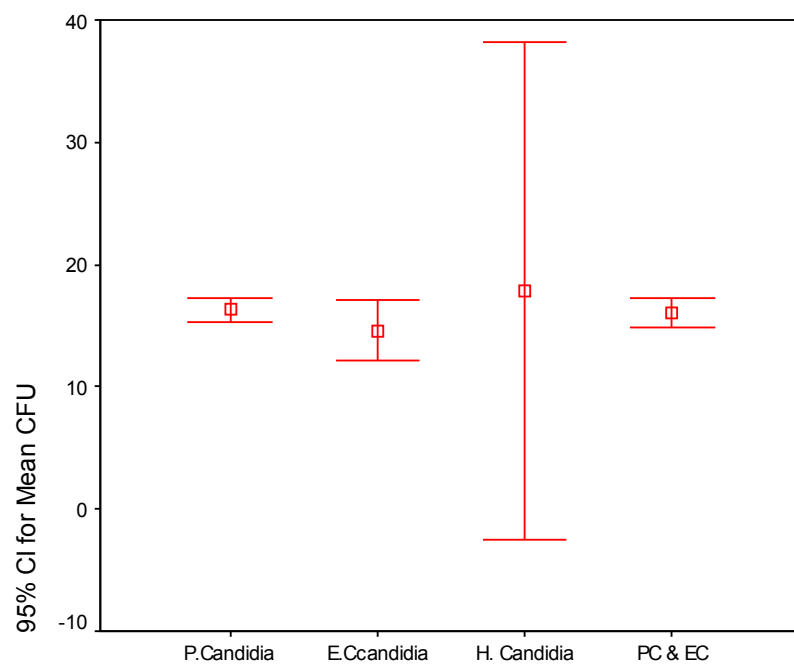

Table 15: Isolation and speciation of oral candida - Mean CFU by immunological status (n=122)

CD4	n	CFU	p value
No suppression	17	6.35	0.241
Moderate suppression	25	4.21	
Severe suppression	29	4.81	

Graph 21: Isolation and speciation of oral candida - Mean CFU by immunological status

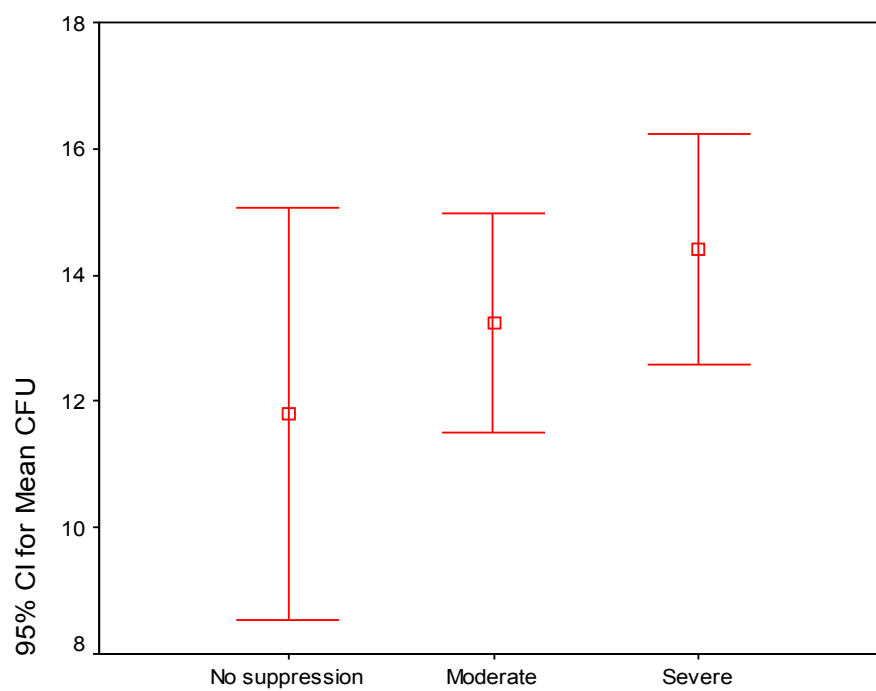

Table 16: Isolation and speciation of oral candidiasis - Mean CFU by hemoglobin status (n=122)

Hemoglobin	N	Mean CFU	Std. Deviation	P value
Normal	60	13.61	5.62	0.15
Anemic*	45	15.1	3.57	

* Hemoglobin level $\leq 9\text{mg/dl}$

Graphs 22: Isolation and speciation of oral candida - Mean CFU by hemoglobin status



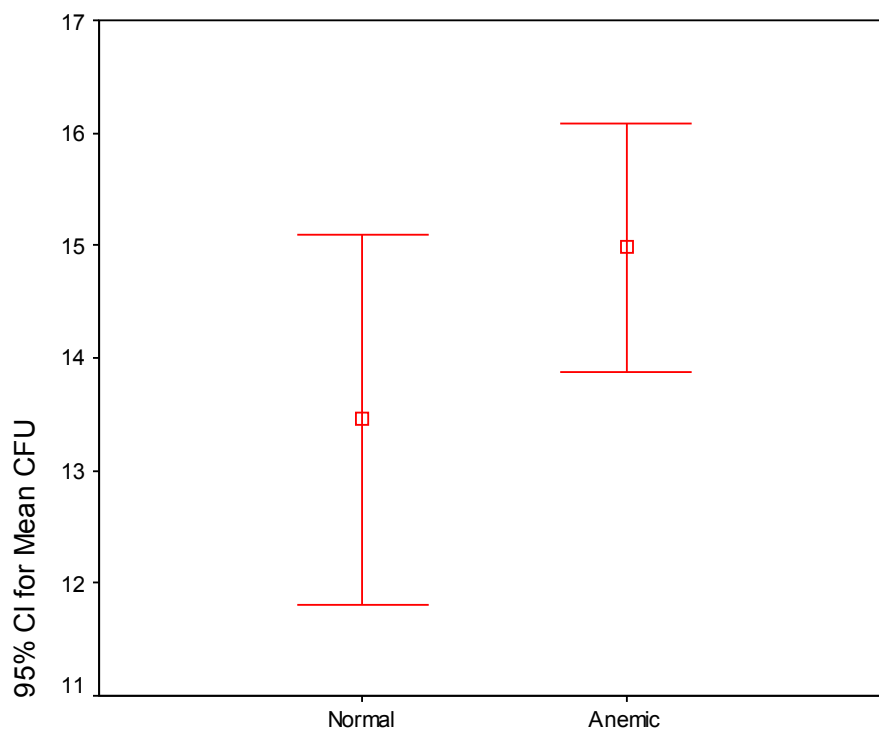

Hemoglobine level less than 9mg/dl

Photographs

Figure 1: Lymphadenopathy



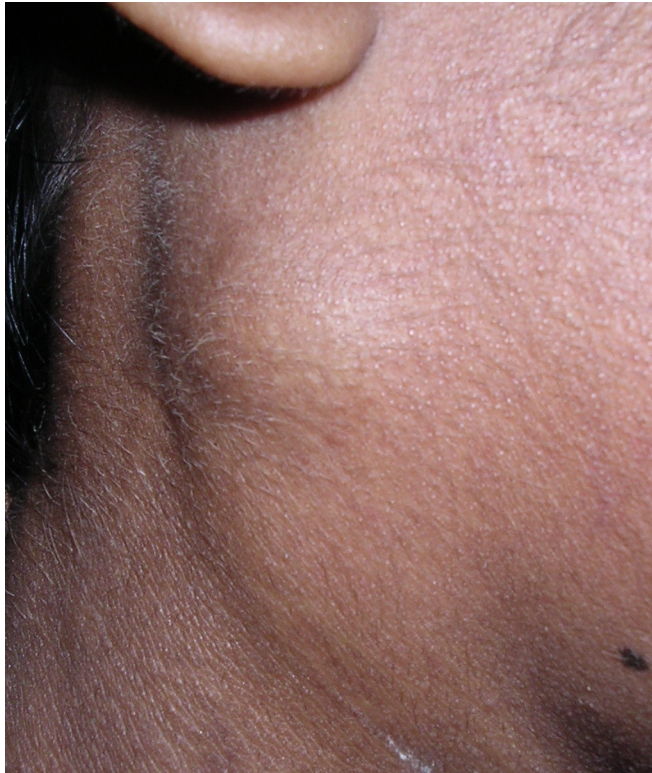

Figure 2: Cold abscess



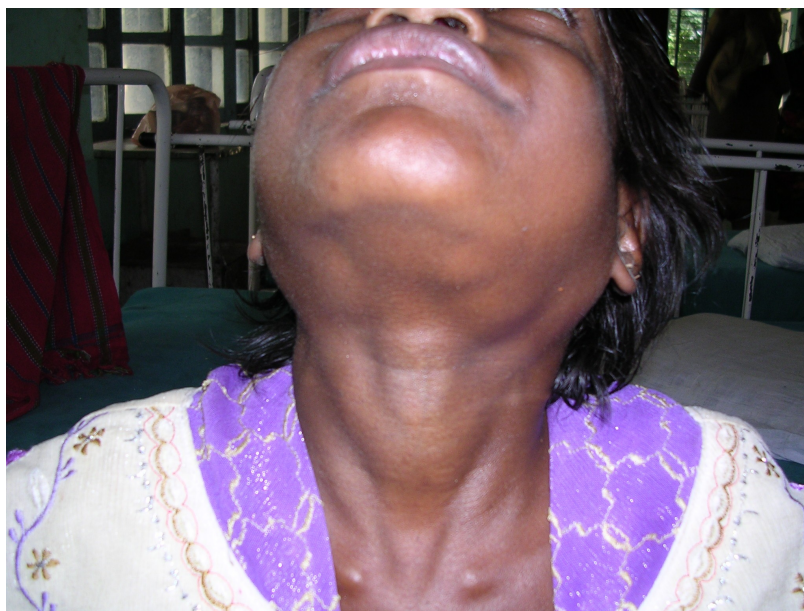

Figure 3: cold abscess



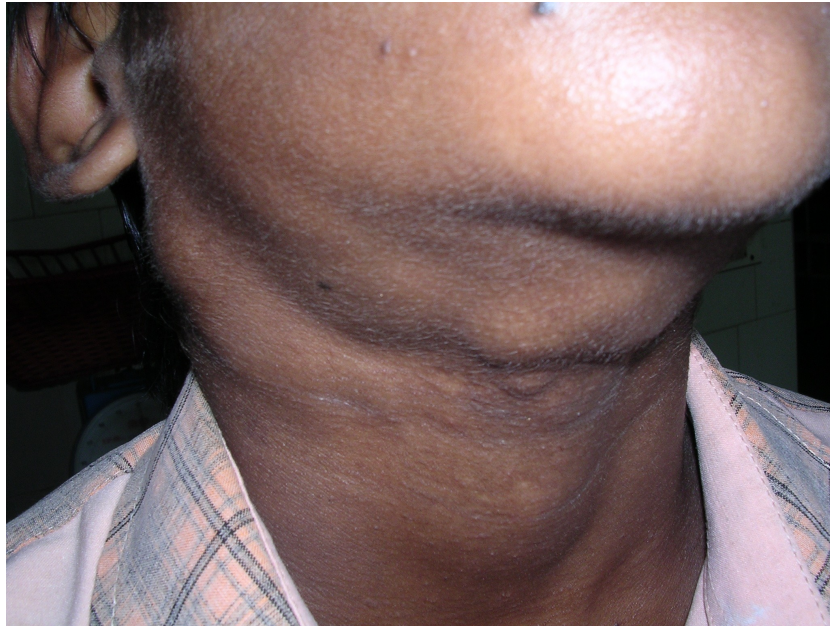

Figure 4: Parotid gland enlargement



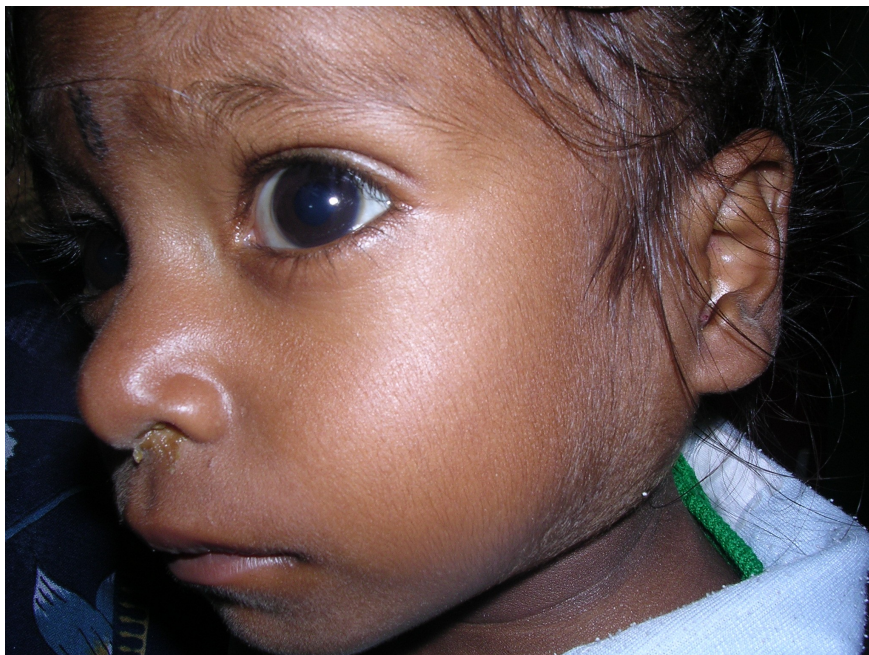

Figure 5: Impetigo



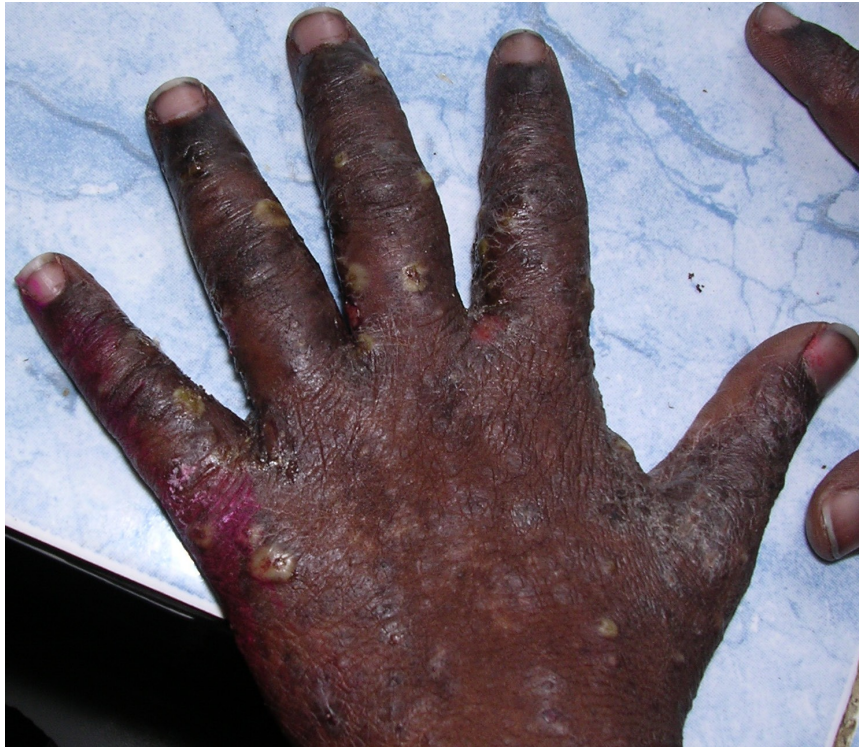

Figure 6: Scabies



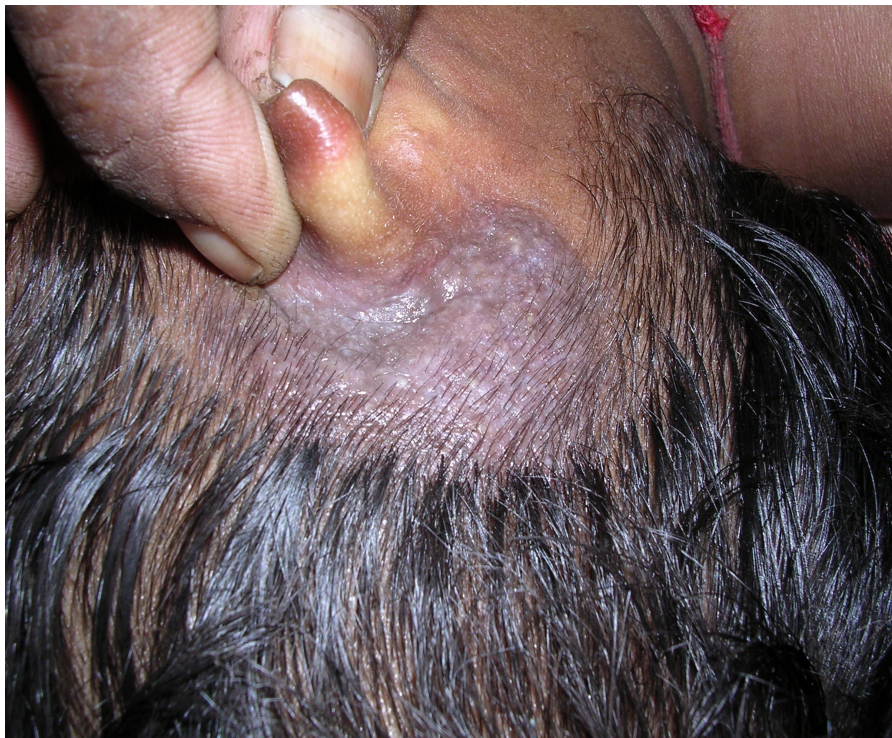

Figure 7: Oropharyngeal candidiasis



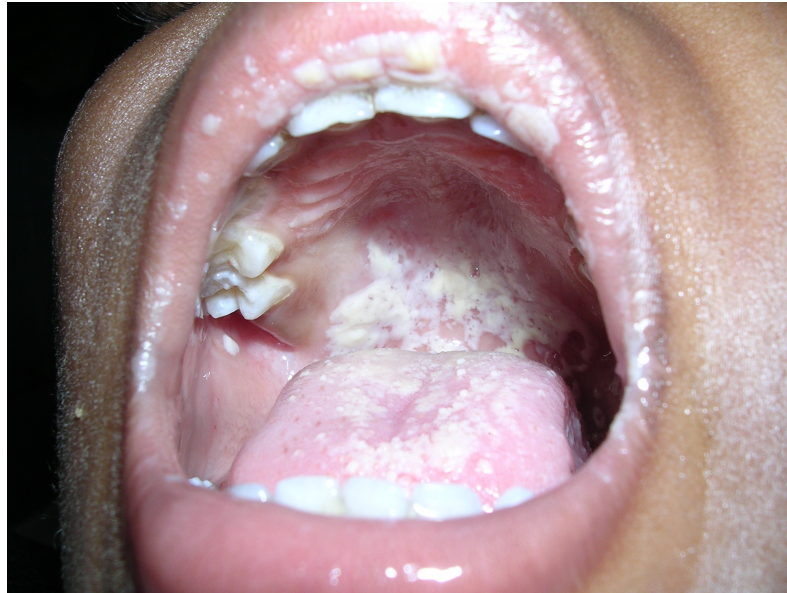

Figure 8: Herpetic eruptions



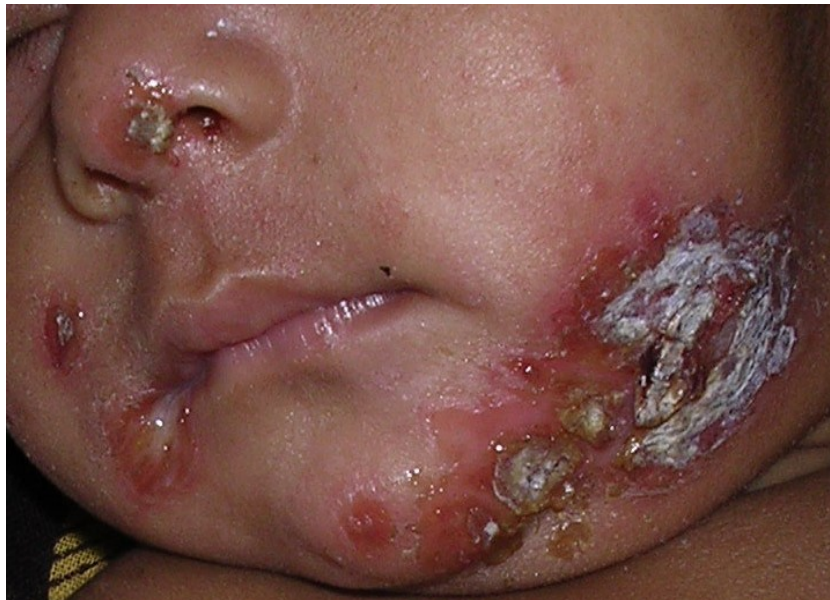

Figure 9: Herpes zoster



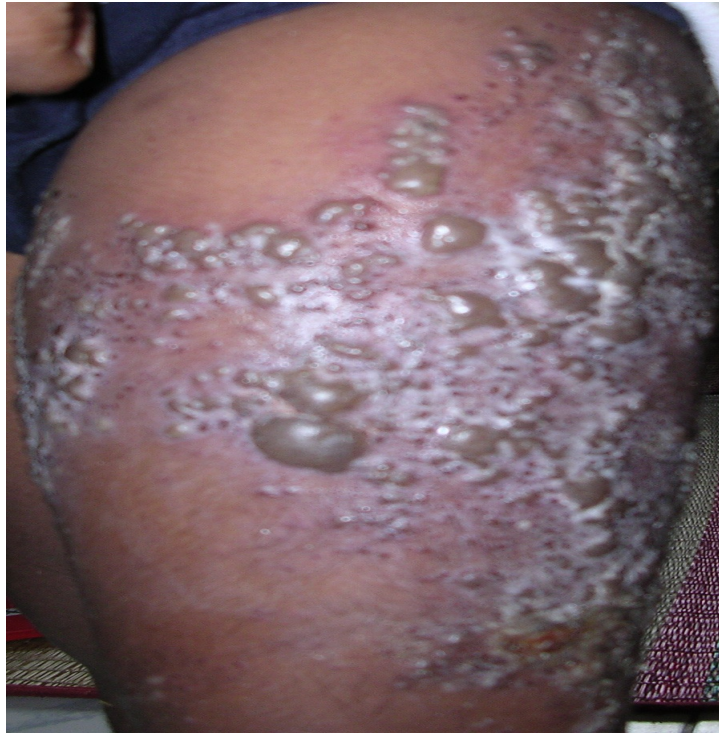

Figure 10: Herpes zoster



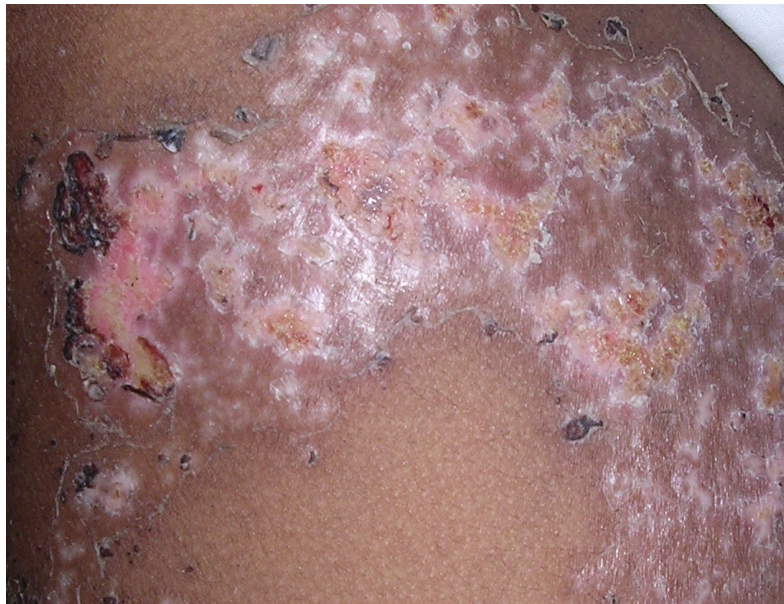

Figure 11: Molluscum Contagiosum



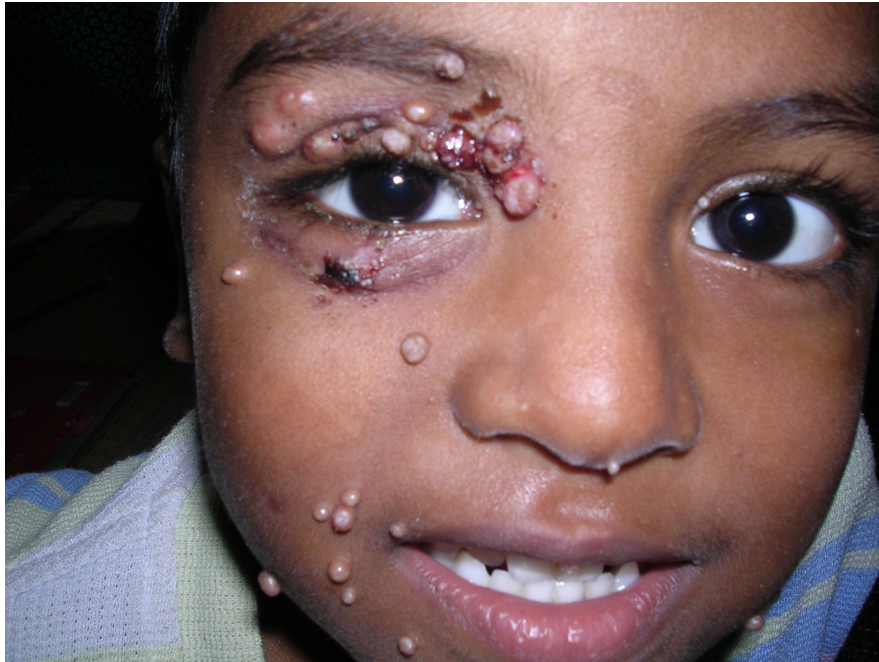

Figure 12: Puritic Papillary Eruption



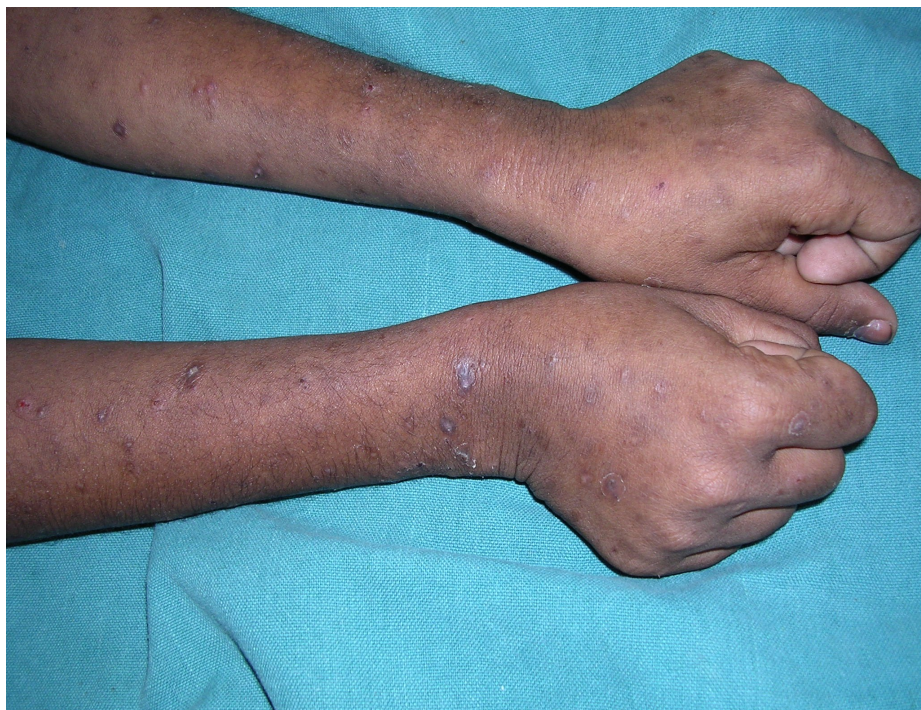

Figure 13: Pseudomembranous candidiasis



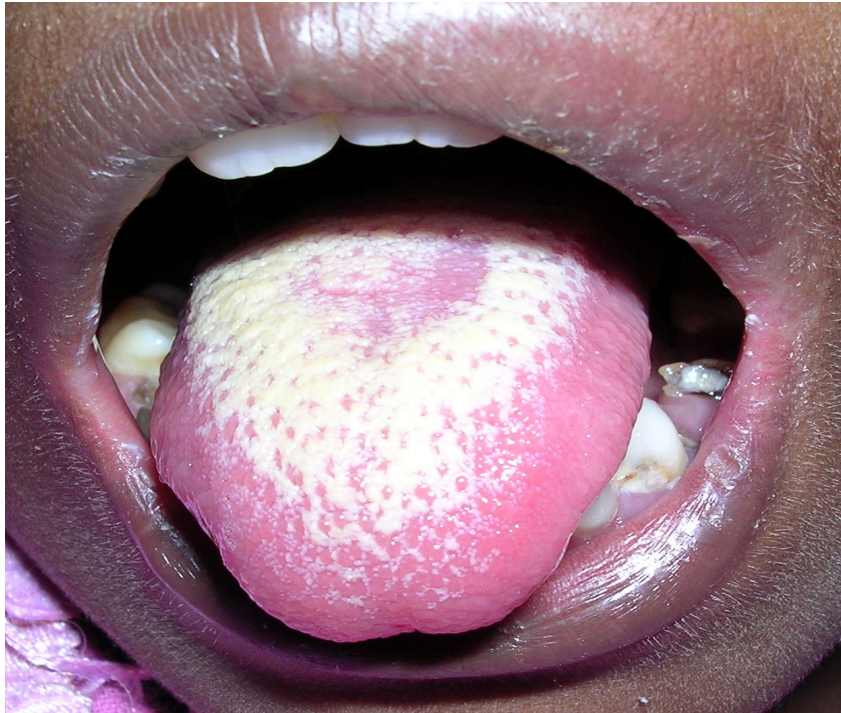

Figure 14: Pseudomembranous Candidiasis



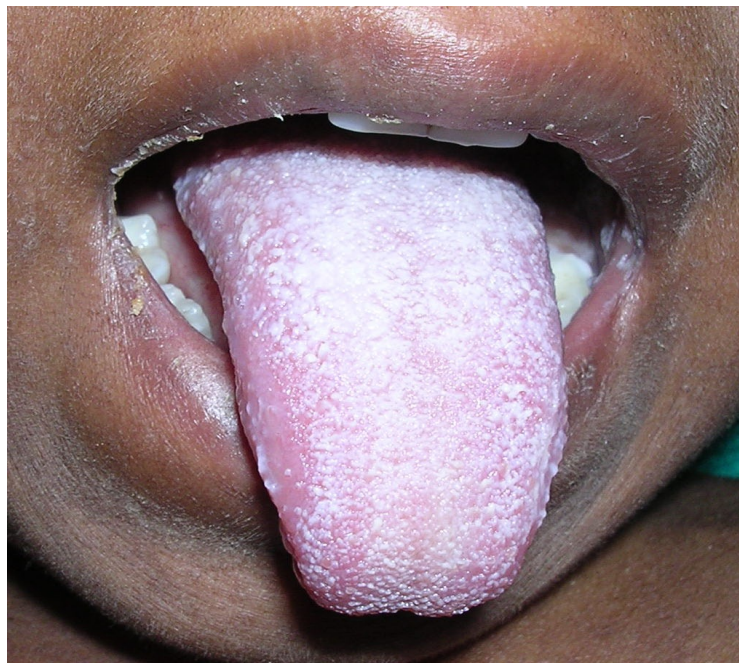

Figure 15: Erythematous candidiasis



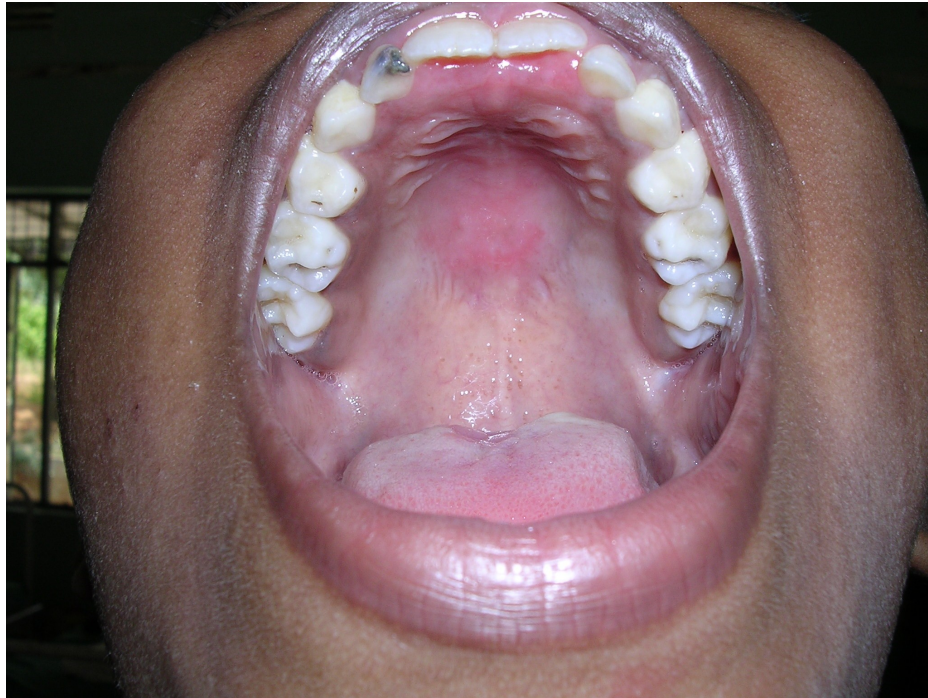

Figure 16: Hyperplastic Candidiasis



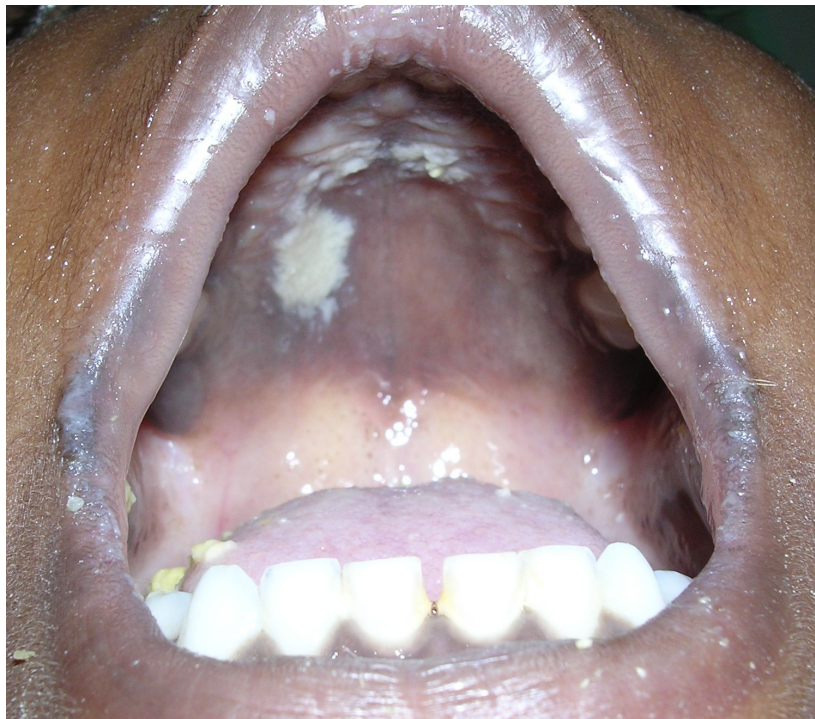

Figure 17: Angular Chelitis



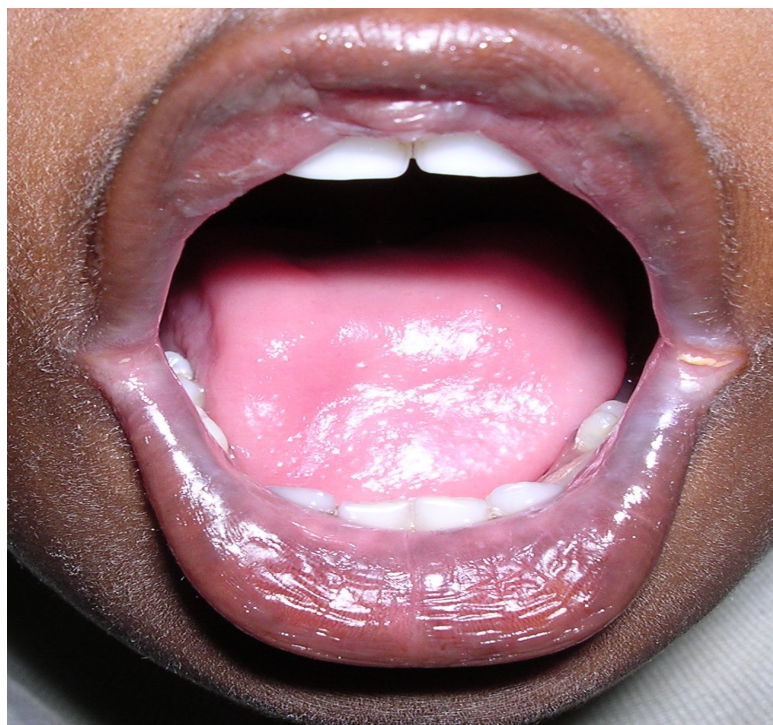

Figure 18: Pigmentation



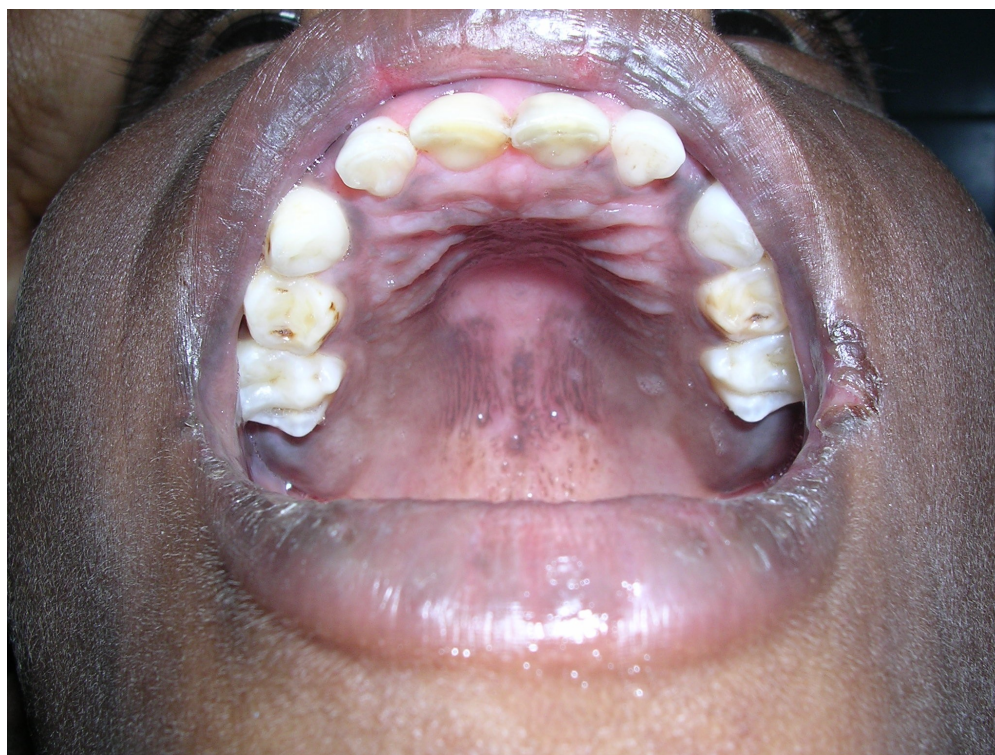

Figure 19: Pigmentation



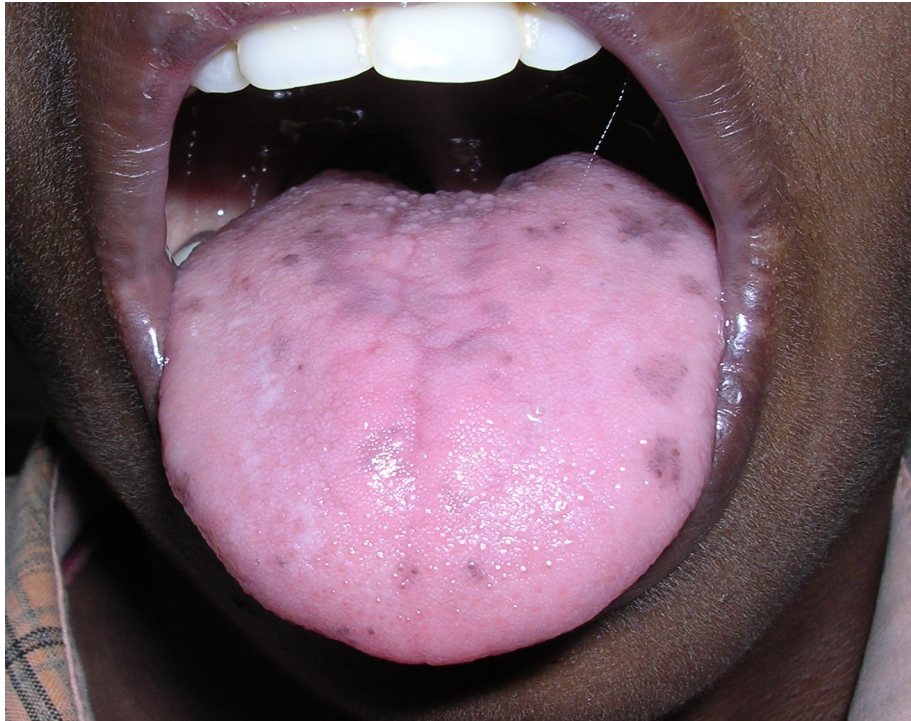

Figure 20: Oral Hairy leukoplakia



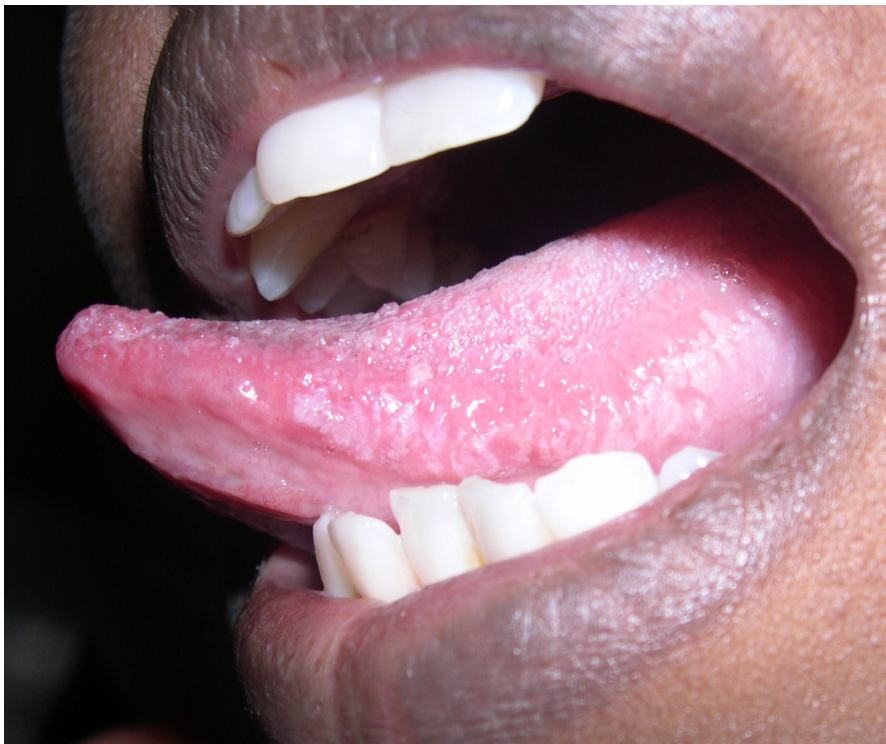

Figure 21: Central depapillation of tongue



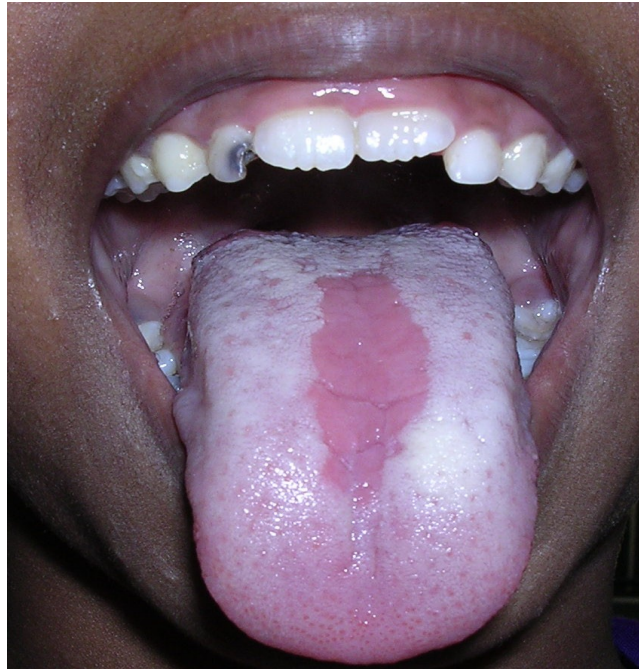

Figure 22: Complete depapillation of tongue



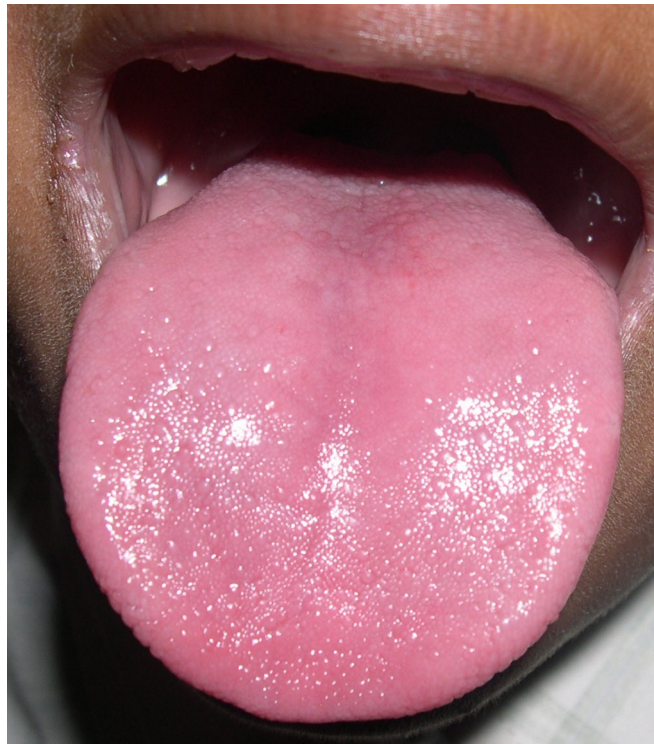

Figure 23 : Dental caries



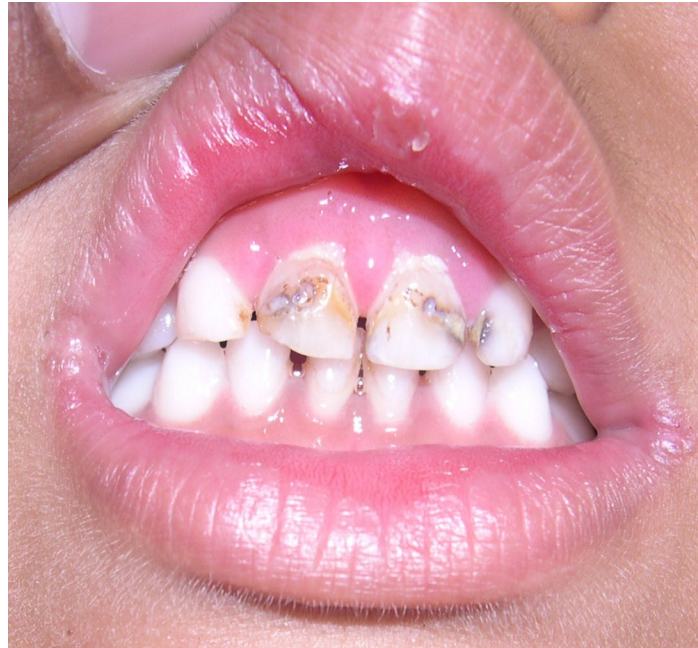

Figure 25 : Candidal colonies on SDA agar



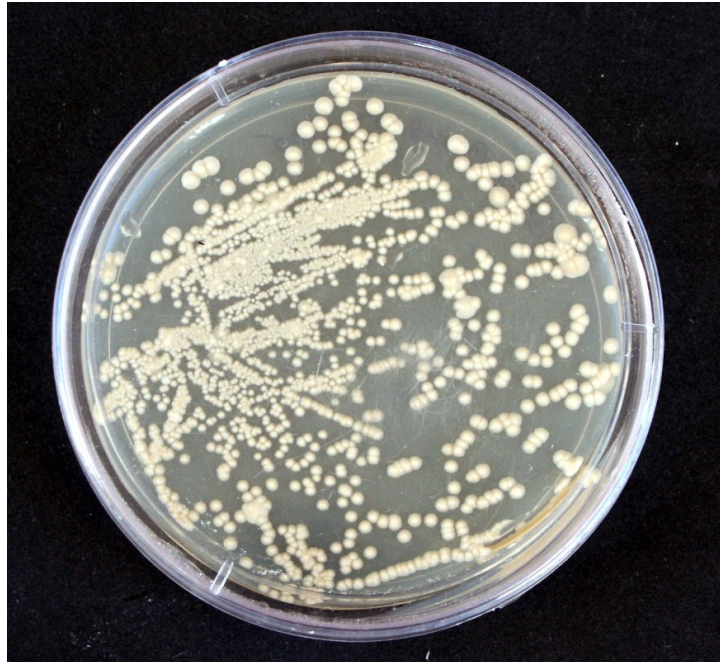

Figure 26: Subculture of candida in SDA agar



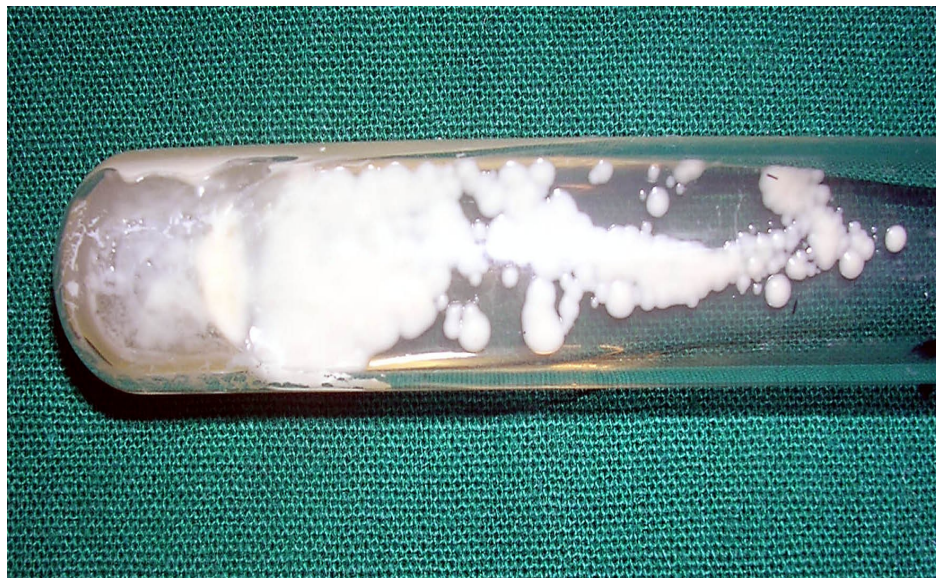

Figure 27: Candidal hypha-methyl violet stain

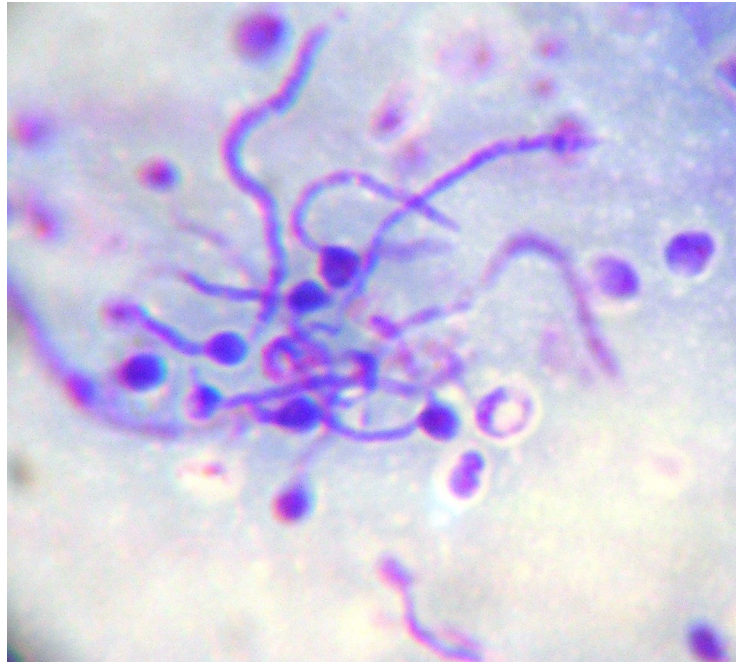

Figure 28: Germ tube test – candidal Hypha x oil immersion



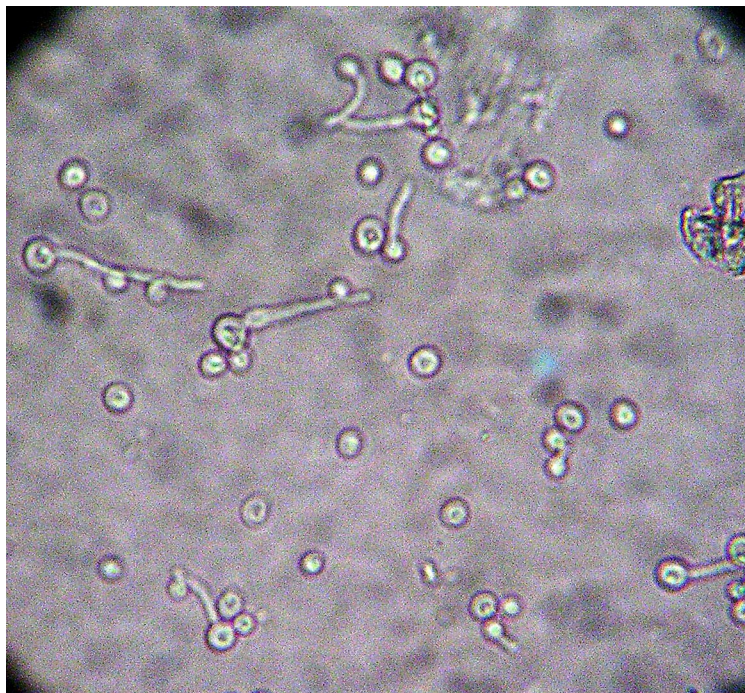

Figure 29: Candidal species – CHROMagar



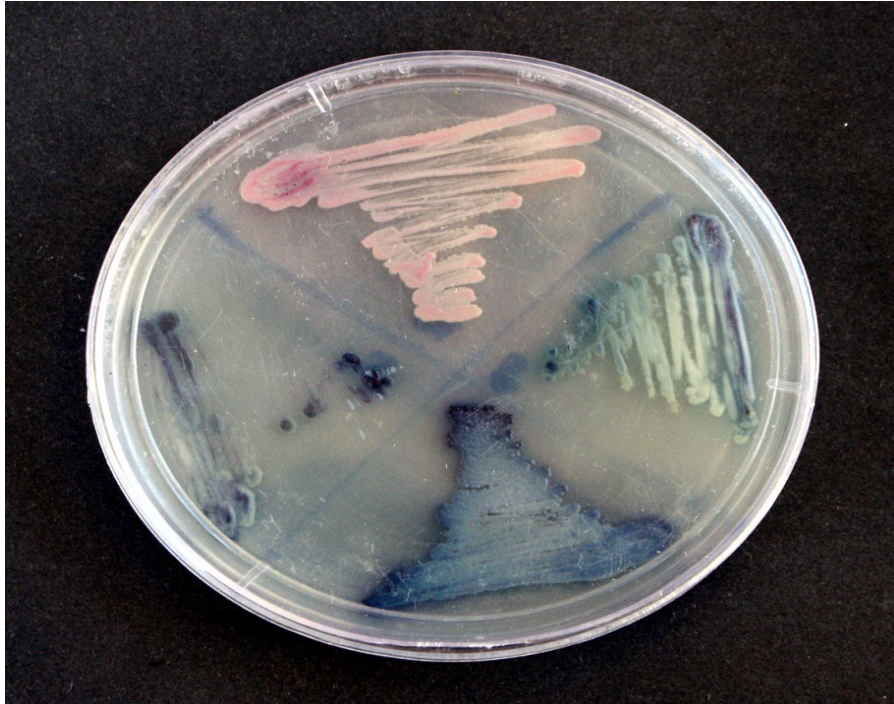

Figure 30: Candidal species - CHROMagar



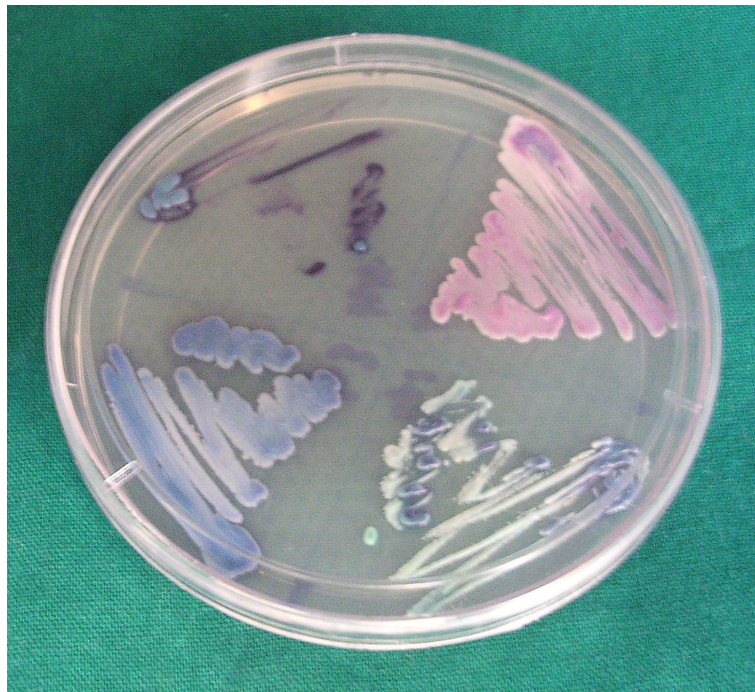

Figure 30: Candidal species – CHROMagar



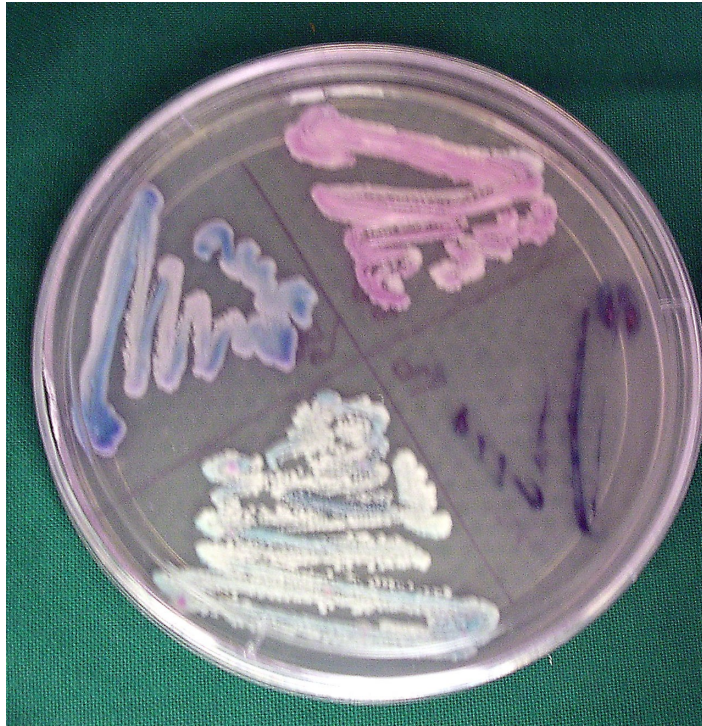

Figure 31: Candidal colonies on Cornmeal agar

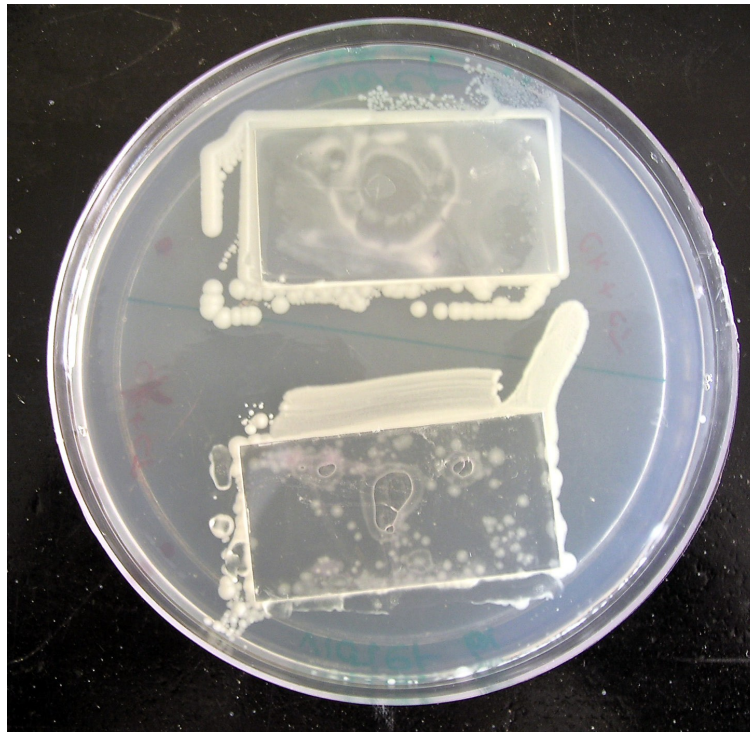

Figure 32: Cornmeal agar- *C. parapiilosis* 40x

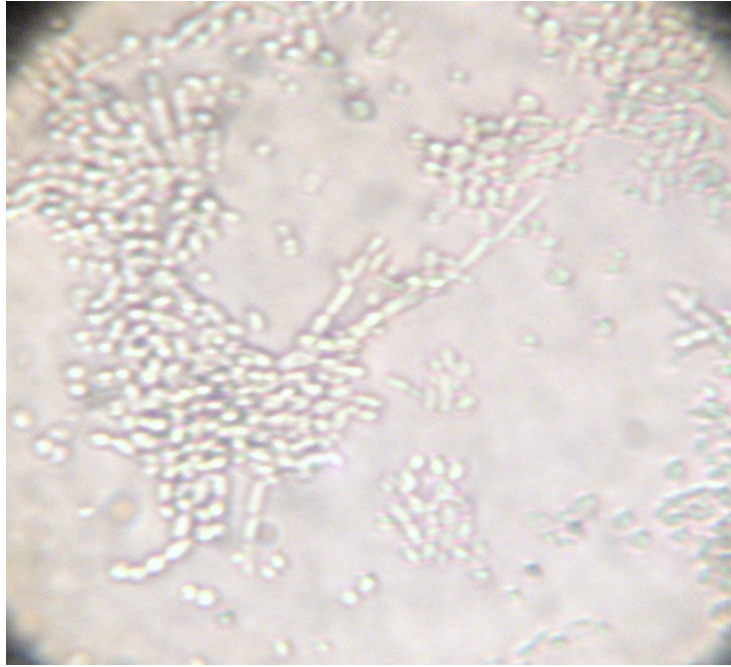

Figure 33: Cornmeal agar- *C. albicans* 10x

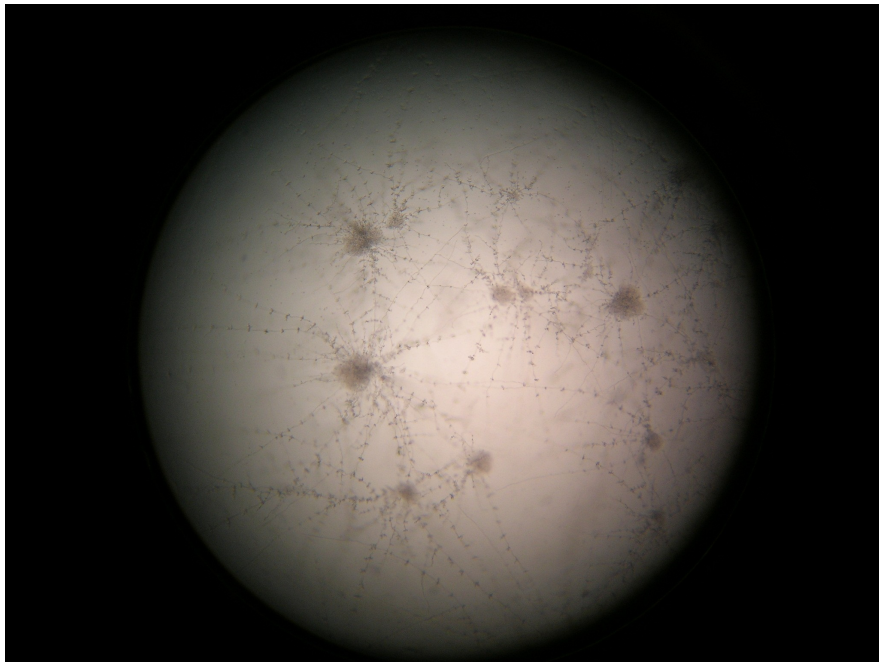

Figure 34: Cornmeal agar- *C. tropicalis* 10x



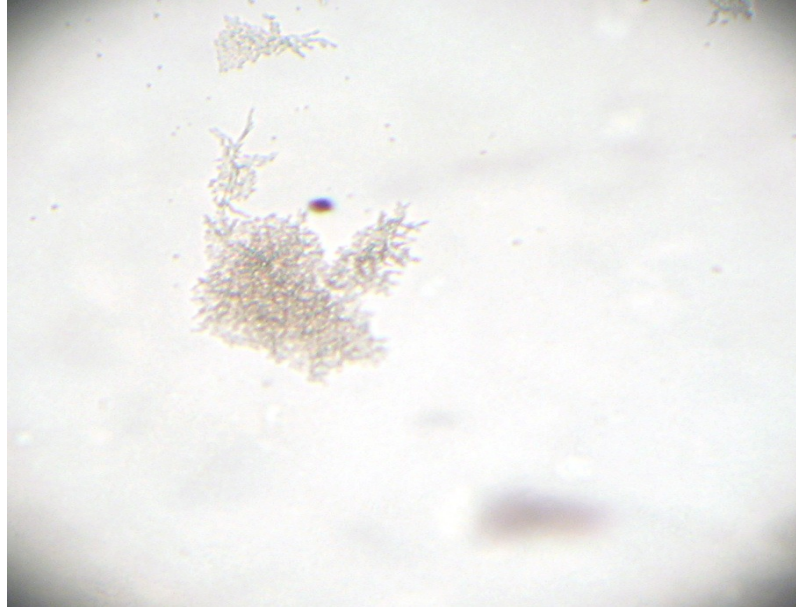

Discussion

HIV infection and AIDS are spreading rapidly among the pediatric population since the report of the first case in 1982⁵⁷. Over 20 million people have died from AIDS since the first case was identified in 1981. Today, about 37.8 million people (range: 34.6-42.3 million) are living with HIV; 2.1 million (range: 1.9-2.5 million) of them are children under the age of 15. More than 1,900 children worldwide are infected with HIV each day. In 2005 of 2.9 million people (range: 2.6-3.3 million) who died of AIDS, 490,000 (range: 440,000-580,000) were children. This amounts to approximately 1,350 AIDS deaths in children per day, worldwide. World wide 12 million children have lost one or both parents to AIDS. By 2010, this number is expected to rise to more than 18 million. In the developed countries there are only a few hundred or a few thousand orphans but in the developing countries there are millions and this difference is due to the accessibility to ART in the developed countries. In India the estimated number of children infected with HIV infection is 120,000¹³⁸.

Oral lesions are common in adults with HIV infection and have diagnostic and prognostic significance¹⁰⁹. Although oral manifestations of HIV infection in adults have been well established, little is known about oral lesions in children, especially Indian children.

In this study we studied systemic and oral manifestations in 150 children infected with HIV. The male and female ration was 1.7:1. This is similar to the reports by **Lucas SB et al 1996**⁷⁶ in their study of 78 pediatric patients in Abidjan population and **Matida LH et al 2004**⁸⁶ in their study of 914 pediatric patients in Brazil.

In our study, though there was no significant difference in distribution of children

in different age groups, more than 50% were in the 6-12 year age group. This finding was similar to the reports of **Kozinetz CA et al 2001**⁷¹ from 62 patients in Romania and **Agarwal M et al 2001**² on 821 patients in India, and observed that the prevalence of HIV infection in this cohort was more in children between the age group of 7-12 years.

HIV can be transmitted perinatally from a mother to her new born infant (vertical transmission) in three ways: (1) transplacentally during pregnancy; (2) during delivery, as the infant passes through the birth canal (estimated to be 40% of the cases); or (3) postnatal, during breast feeding. Ninety four percent of pediatric HIV infections are acquired perinatally, and the vast majority are acquired during delivery^{45, 48}. In developing countries majority of children are infected with HIV either in antepartum (20% before childbirth); intrapartum (40% during childbirth), or breastfeeding (40%)¹³⁸.

In our study the predominant mode of acquiring HIV infection was by vertical transmission during the time of delivery and this finding was consistent with that of **Hermione EG et al in 2002**⁵³ who reported that 70% of their patients acquired HIV infection through vertical transmission. **Merchant RH et al 2001**⁸⁷ reported vertical transmission in 247 (86.99%) cases and stated that vertical transmission was the major mode of HIV infection seen in India.

Breast feeding is the second major mode of vertical transmission seen among the pediatric group in the developing countries^{13, 45}. In our study 81 (54%) children were breast fed and the mean duration was 2.5 years from the time of birth. It has been reported that the overall risk of transmission of HIV from mother to child is 15-25% for non breast-feeding mother, and 25-45%, for breast-feeding mother⁵³. In our study, also breast-feeding may have contributed to a mode of vertical transmission.

Infection with HIV results in profound immunosuppression rendering the host susceptible to various infections and neoplasms⁹¹. In non - infected children the CD4 cell count is higher than in the adults, but declines over the first 6 years of life to approach adult levels, by the age of 6 years ⁴⁵. The disease progression in HIV infected child is rapid and fulminating since most of the immune system is still in the developing stage².

Based on the immune categories, age of the children and clinical categories, CDC has classified the children with HIV infection, into three categories . In our study 25% were in category I (No suppression), 39.4% were in category 2 (moderate suppression) and 36.2% were in category 3 (severe immune suppression).

Clinical features of HIV infection are common to both adults and children, but some are more typical and pronounced among the pediatric population ⁴⁵. Failure to thrive, which is associated with an abnormal growth rate, may affect as many as 50% ⁴⁵ to 95% ^{119, 75}. Tuberculosis^{2, 8, 75, 92} and generalized lymphadenopathy^{8,2,71,119} are the common systemic lesions seen in pediatric children infected with HIV in the developing world. Other conditions more commonly found among children are lymphoid interstitial pneumonia^{45,92} invasive and recurrent bacterial infections^{45,86,92,102}, pneumocystis carinii pneumonia^{76,86,102}, respiratory tract infection^{71,75,76}, otitis media⁷¹, bacterial septicemias¹⁰², parotitis⁴⁵, CMV¹⁰², meningitis⁸⁶, chronic diarrhea^{2,8}, persistent cough^{2,8}, severe malnutrition^{2,8}, generalized dermatitis^{2,8,118}, disseminated herpes simplex⁹², splenomegaly¹¹⁸, hepatomegaly^{2,8,71} and neoplasms namely lymphoma^{45,92} and leiomyosarcoma⁴⁵.

In this study all the 150 patients had one or more systemic lesions, the most common lesion observed in our study was lymphadenopathy in 125 patients (83.3%).

Similar to reports by **Spira R et al 1999¹¹⁹ (Rwanda)** in 347 children, **Naidoo S et al 2004⁹¹ (South Africa)** in 169 children and **Kozinetz et al in 2001⁷⁰ (Brazil)** in 73 children, showed lymphadenopathy as the most common lesion in 91.1%, 92% and 51% respectively.

In our study 61% of the children presented with tuberculosis (TB) and this include both pulmonary tuberculosis (PTB, 21.3%), primary complex 25.3% and extra pulmonary tuberculosis (ETB 45.4%). **Swaminathan S 2004¹²² (chennai)**, in his study of 87 patients reported disseminated TB in 34% and pulmonary TB in 37% of cases. **Lodha R et al 2000⁷⁵ (New Delhi)**, reported disseminated TB in 27.3% of patients in their study of 27 HIV patients. **Bavdekar SB et al 2005⁸ (Mumbai)** observed disseminated TB in 22.7% of cases out of 115 patients, **Kozinetz et al in 2001⁷¹ (Romania)** and **Palme IB et al in 2001⁹⁶ (Ethiopia)** reported that 11.2% of children in their study had pulmonary tuberculosis. In the study done by **Jones DS et al in 1997⁷¹ (New Jersey)** and **Chan SP et al in 1996²⁶ (New York)**, the prevalence of PTB was 21% and 55% respectively. In our study extra pulmonary variants of tuberculosis observed were cold abscess in 45.4% of patients. There is no other similar report to our knowledge from the developing countries, which has detailed the occurrence of variants of extra pulmonary TB. In our study we also observed that there was a significant difference in the occurrence of TB between gender.

Measles was the next common systemic lesion in our study and it was seen in more than 50% of the children. Similar prevalence rate have been reported by **Lucas SB et al 1996⁷⁶ (Abidjan)** in 19% of pediatric patients and was more common in children greater than 15 months of age in their study.

Other opportunistic infections seen in our study were otitis media in 48.7% of cases, upper respiratory tract infection (URTI) in 36% of cases and mumps in 24.7% of cases, **Kozinetz et al in 2001⁷¹(Romania)** have reported otitis media in 97% of 762 HIV infected children.

In our cohort study the cutaneous lesions observed were scabies (15.3%), impetigo (2.7%) and pruritic eruption in 52.1% of cases. **Bavdekar et al 2005⁸ (Mumbai)** in their study of 115 pediatric patients have reported generalized dermatitis which also included pruritic eruption and eczema in 83.3% of patients. There was only one case of molluscum contagiosum in our study and this entity was also reported by **Faitz C et al 2000³⁶(Romania)** in 3% of 173 pediatric patients and by **Merchant RH et al 2001(India)⁸⁷** in 3 cases out of 285 patients in their study.

Parotid gland enlargement may be caused by infiltration of CD8 cells which are cytotoxic to HIV infected cells and have the ability to destroy the virus, probably explaining the slower progression in children with such pathology⁴⁵. In our study we found 18.7% of patients had parotid gland enlargement. Parotid gland enlargement was also reported by **Dos LD et al 2000³⁰** and **Luciane RR et al 1998⁷⁷** in Brazil, but the prevalence was 9% and 7.3% respectively. Other authors have also reported parotid gland enlargement in their study ^{36, 70, 71,106,126} -

Herpetic eruption of the perioral areas was observed in 2 patients (1.3%) in our study and this finding was similar to that reported by **Dos LD et al 2000³⁰ (Brazil)** in their study of 80 pediatric patients and **Romos F et al 1996¹⁰⁷ (USA)** in their study of 492 pediatric patients.

In our study, 4 (18.7%) children had perioral warts. **Flatiz et al 2000³⁶ (Romania)** observed oral warts in 2% of 172 pediatric patients in their study and one case has been reported by **Magalhaes et al 2001⁸¹(Brazil)** in their study of 38 pediatric HIV infected patients. To our knowledge this is the first report from in India , which of oral warts in HIV infected pediatric patients.

Systemic candidiasis was seen in 2 cases (1.3%). Oropharyngeal candidiasis and vaginal candidiasis were seen in 4 cases each. The 4 patients with oropharyngeal candidiasis developed dysphagia. Our clinical observation of dysphagia in patients with oropharyngeal candidiasis was consistent with that reported by **EiHachem et al 1998³² (Brazil)** in their study of 85 HIV infected Brazilian children.

Oral mucosal lesions are one of the earliest clinical indicators of HIV infection and progression in children⁴⁸. Presentations of orofacial lesion in patients with HIV infection are strongly associated with immune suppression ⁴⁸. The occurrence of oral lesions is probably geographically site-specific, because the frequency of specific oral lesions differ regionally.⁴⁸

In our study the most common oral lesion was oral candidiasis, seen in 64.7% of the patients and this finding was similar to the reports of **Romos F et al 1996¹⁰⁷ (California)**. In their study of 495 patients, where they observed oral candidiasis in 67% of cases and **Naidoo S et al 2004⁹¹ (South Africa)** in their study of 169 patients who reported oral candidiasis in 63% of their cohort. **Lodha R et al 2000⁷⁵ (India)** in their study of 27 HIV infected children observed OC in 36.4 % of cases and the low prevalence of oral candidiasis in their study was due to small sample size.

Of the variants of OC in our study PC was observed in 56.7% of children and this was the predominant clinical type of candidiasis. This finding was similar to the findings of **Naidoo S et al 2004⁹¹(South Africa)** and **Romos F et al 1996¹⁰⁷ (California)** who reported 50% and 47% of PC in their respective studies. Other authors have also reported oral candidiasis as the most common lesion in their studies ^{8,30, 47,55, 70, 71,75,77, 100,108,126}.

The prevalence of AC (24%) in our study was slightly higher compared to the studies reported by **Naidoo S 2004⁹¹(South Africa)**, **Luciane RR et al 1998⁷⁷ (Brazil)** and **Pongsiriwes et al 2003 ¹⁰²(Thailand)** and this was due to malnourishment which was prevalent in the lower socioeconomic status of our cohort.

EC was observed in 22% of our patients, and this finding was similar to reports of **Naidoo S 2004⁹¹(South Africa)**, who reported EC in 20% of their pediatric seropositive patients. **Luciane RR et al 1998⁷⁷ (Brazil)**, **Pongsiriwes et al 2003 ¹⁰²(Thailand)**, **Barash A et al 2000⁵ (Roman)** are few others who reported low prevalence of EC compared to our study and this was due to smaller sample size in their study.

We observed HC in 2 cases and this finding was similar to that of **Naidoo S 2004⁹¹** and **Flanagan et al 2000³⁹** who also reported HC in their study group.

Combined lesions of PC and EC was observed in 7.3% of cases in our study and this finding was consistent with that of **Flanagan et al 2000⁴⁴ (New Jersey)**.

Next common oral lesion in our study group was conventional gingivitis, observed in 9.3%, of the patients, we did not come across linear gingival erythema. Conventional gingivitis has also been reported by **Barash A et al 2000⁵(Roman)**, **Luciane RR et al 1998⁷⁷ (Brazil)**, **Gomez FJ et al 2000 ⁴⁷ (USA)** **Schoen DN et al 2000¹¹⁷ (USA)** and **Flaitz C et al 2000³⁶ Romania)** and the prevalence is similar to that

of our study. **Howell RB 1996⁵⁷ (USA), Gelbier M et al 2000⁴⁴ (London) and Carvalho L et al 2005³⁰ (Brazil)** not only reported a high prevalence of conventional gingivitis, but also found an association between conventional gingivitis and immunosuppression.

In our study we observed OHL in 5.3% of patients. **Flaitz C et al 2000³⁶ (Romania)** in their study of 173 patients have reported OHL in 2% of their patients. **Naidoo S 2004⁹¹ (South Africa)** reported OHL in 1% of 169 pediatric patients. **Barash A et al 2000⁵ (USA) and Kozinetz C et al 2000⁷⁰ (USA)** have reported OHL in 2% of their study group. **Pongsiriwes et al 2003¹⁰² (Thailand)** observed OHL in 22.5% of cases in their study. This high prevalence of OHL in their study was due to the fact that OHL is widely prevalent in Thailand, due to high prevalence of EB virus.

Kaposi's sarcoma is the most common neoplasm developing among HIV infected adults and is rare in children⁴⁵. In our study we observed Kaposi's sarcoma of the palate in one case. **Kozinetz C et al 2001⁷¹ (Brazil)** had a similar observation.

One of the unique finding in our study was the oral pigmentation present in 12 patients (8%). Pigmentation was seen on the dorsal surface of tongue, hard palate and on the buccal mucosa. In our study, children who presented with oral pigmentation were on iron supplements. The existing anemic in these children could have been the contributing factor to oral pigmentation in these children.

6% of patients had depapillation of the dorsum of tongue, and these lesion were positive for candida albicans. **Flanagan et al 2000³⁹ (New Jersey)** observed similar lesion in 8% of pediatric patient cases in their study of 37 HIV infected pediatric patients.

In our study we observed oral ulcers in 8 patients (5.3%) which were clinically suggestive of aphthous ulcers and was seen predominantly on the buccal mucosa, This

finding was similar to the reports of **Toro AD et al 1996¹²⁷(New York)** and **Luciane RR et al 1998⁷⁷ (Brazil)** who reported oral ulcers in 5% of their cases.

Candida albicans is a normal commensal of the oral cavity. The normal candidal carriage rate in healthy adult ranges from 3% to 48% and in healthy children it is 45% to 65%⁸⁸. Lowest candidal carriage rates are seen in neonates which is estimated to be 9% to 16%⁷⁸.

In our study we attempted to isolate and identify the candida species in 122 children, with and without clinical candidiasis referred to as symptomatic and asymptomatic respectively. Of the 122 patients 86 (70.5%) patients, were found with a diagnosis with clinical candidiasis (symptomatic for candida) . Of these 86 symptomatic patients, we were unable to isolate candida from 13 patients. When we analyzed these results, we found that these 13 patients had a clinical diagnosis of EC, **Reichart PA et al in 2000¹¹¹** in their study explained that, in their experience, cases which presented as EC clinically when subjected to laboratory investigation did not show any growth on the primary the culture medium. This could be due to the fact that EC possess only blastopore, which is difficult to grow in the laboratory.

In our study there were 36 patients who were asymptomatic for candidiasis clinically. **Bosco et al 2003¹⁵ (Brazil)** in their study of 30 HIV infected patient stated that there is an association between the level of immune suppression and candidiasis. **Hicks JM et al in 1998⁵⁴ (London)** in 27 HIV pediatric patients found that yeast and fungal organisms were isolated more from patients with severe immune suppression state. We were able to isolate candida in 16 patients and in 20 patients we could not demonstrate

the growth. The possible reason of this could be due to the fact that most of the patients, in whom candida could not be isolated, had high CD4 count.

Candida was speciated by CHROMagar technique⁹³. The common species isolated were *C.albicans*, *C.tropicalis*, *C.krusei*, mixed colonies of *C.albicans* with *C.krusei* and *C.albicans* with *C.tropicalis*. Other species (which could not be typed with CHROM agar) and mixed colonies of other species with *C.albicans* & with *C.tropicalis* were also speciated. In our study, *C.albicans* was the predominant species isolated, followed by *C.tropicalis* and this finding was consistent with that of **Bosco VL et al in 2003¹⁵ (Brazil)** who isolated *C.albicans* as predominant species in 23% patients. Mixed colonies of *C.albicans* with *C.topicalis* & *C.krusie* were the next prevalent combination of candidal species isolated in our study. There was an equal prevalence of mixed colonies of other species with *C.albicans* and with *C.tropicalis*.

8 cases of non specific species which was isolated by CHROMagar in our study were identified as *C.parapsilosis* in two cases, mixed colonies of *C.tropicalis* with *C.parapsilosis* in 6 samples with cornmeal agar. **Bosco VL et al in 2003¹⁵ (Brazil)** isolated *C.parapsilosis* in 30 HIV positive pediatric patients using sugar assimilation test. **Kim JO et al 2003⁶⁶ (Philadelphia)** isolated *C.dubliniensis* from 205 patients using API 20C system, this finding illustrates that CHROMagar technique is not sensitive to subtype all candidal species^{10,93}.

Of the 90 children for whom the samples were collected from the dorsum of tongue, hard palate and the lateral surface of tongue. *C.albicans* was the most predominant species isolated in 29% of them and the next prevalent species isolated was *C.tropicalis* in 19.0% of the patients.

In our study, in both symptomatic and asymptomatic HIV positive pediatric children the predominant species isolated was *C.albicans* and *C.tropicalis*. There was a significantly lower prevalence of candida in asymptomatic than in symptomatic patients.

CFU count of candida in asymptomatic HIV infected adult patients was estimated to be $<4 \times 10^3$ units/ml and for symptomatic patients it is $>4 \times 10^3$ units/ml ¹¹¹. To our knowledge CFU count of candida is not established in HIV infected children.

In our study the CFU count of candida was calculated for all the samples as described by **Samarnayaka et al 1990**. In our study CFU count in asymptomatic patients was 6.3×10^3 CFU /ml and in symptomatic patients was 16.0×10^3 CFU /ml and there was a statistically significant difference in CFU count between the two groups. The CFU count in our pediatric population appears to be high when compared to the CFU count in adult this difference may be due to the immature immune system seen in pediatric population.

Bosco et al 2003¹⁵(Brazil) in 30 children observed that CFU count was high in severely immunosuppressed patient compared to children with lower degree of immunosuppression. Though we observed a difference in the CFU count of candida between the children with varying degree of immunosuppression, the difference was not statistically significant.

Summary & Conclusion

- A total of 150 HIV seropositive pediatric patients were screened for oral and systemic lesions. Candidal samples were collected for 122 patients using swab technique and CFU was estimated. Candidal species were isolated by using CHROMagar.
- Out of 150 patients, 82 (55.7%) were males and 68 (45.3%) were females and majority of them were between the age group of 6-12 years.
- 139 patients (92.7%) had full term birth status and about 9(6%) patients had history of premature birth status and for the rest of the patients birth status was not known .
- The most common route of transmission in our study was vertical transmission which was seen in 143 patients (95.3%) and only 6 (4%) patients acquired HIV infection through blood transmission.
- 54% of patients were breast fed while bottle feeding was seen in 8% of patient and rest of the patients had combination of both.
- The most common systemic lesion observed in our study was lymphadenopathy followed by tuberculosis, pulmonary tuberculosis was seen in 21.3% and extra pulmonary tuberculosis was seen in 45.4% of cases. The latter manifested in the form of Cold abscess.
- Measles, otitis media, mumps and parotid gland enlargement were the other systemic infections observed in our study group. Oral pharyngeal candidiasis and Systemic candidiasis was observed in 4 (2.7%) patients.
- The common skin lesions seen in our study were scabies, impetigo, herpetic eruption, perioral wart and molluscum contagiosum.

- All the 150 HIV infected children had at least one systemic and oral lesion at the time of examination.
- The common oral lesion observed was Oral candidiasis of which PC was the most predominant, followed by AC, EC, HC and combination of PC and EC.
- Conventional gingivitis, pigmentation, depapillation of tongue, oral hairy leucoplakia, oral ulcer patients and Kaposi's sarcoma were other oral lesions observed in our study.
- Samples for candida were collected from 36 asymptomatic and 86 symptomatic patients by using swab technique
- CHROMagar was used to identify the candidal species. *C.albicans* was the common species isolated from both symptomatic and asymptomatic patients. The prevalence of Candida species is more in symptomatic patients than the asymptomatic patients which was statistically significant.
- *C.tropicalis*, mixed type of colonies of *C.albicans* with *C.krusei* and *C.tropicalis* and non-specific species with *C.albicans* and *C.tropicalis* were also identified.
- CFU count was calculated using Samarnayaka technique. The mean CFU was increased in symptomatic than in asymptomatic patients and was statistically significant.

In conclusion, all the children in this study presented with at least one oral lesion. We state that systemic and oral mucosal lesions are a feature of HIV infection in the pediatric population. Furthermore, additional studies investigating the association between oral lesion and CD4 counts in a large sample size would be beneficial for developing prognostic markers for HIV infected children in our country.

Bibliography

1. **Aghamohammadi A, Farhoudi A, Moin M**

Clinical and immunological features of 65 Iranian patients with common variable immunodeficiency.

Clinical and Diagnostic Laboratory Immunology 2005; 12: 825–832.

2. **Agrawal M, Koppikar GV, Ghildiya RI**

Seropositivity rate for HIV infection in hospitalized children on selective screening. *Indian Pediatric* 2001; 38: 267-71

3. **Arendorf T and Holmes H.**

Oral manifestations associated with Human Immunodeficiency Virus infection in developing countries – are there differences from developed countries?

Oral Diseases 2000; 6: 133-35.

4. **Banerjee U**

Progress in diagnosis of opportunistic infections in HIV/AIDS.

Indian J Med Res 2005; 121: 395-406.

5. **Baransch A, Safford M, Catalanotto FA, Fine DH, Katz RV.**

Oral soft tissue manifestations in HIV positive Vs HIV negative children from an inner city population: A two year observational study,

Pediatric Dentistry 2000; 22: 215-230.

6. **Bartie KL, Williams DW, Wilson MJ, Potts AJ, Lewis MA.**

Differential invasion of *Candida albicans* isolates in an in vitro model of oral candidosis. *Oral and immunology* 2004; 19: 293-296.

7. **Bauer HH.**

Demographic characteristics of HIV. How did HIV spread?

Journal of Scientific Exploration 2005; 19: 1-34.

8. **Bavdekar SB and Agarwal R.**

Clinically directed selective screening for HIV Infection in hospitalized children.

Indian Pediatrics. 2005; 42: 1191-97.

9. **Beheshti F, Smith AG, Krause GW.**

Germ tube and Chlamydospore formation by *Candida albicans* on a new medium.

JCM 1975; 2: 345-348.

10. **Beighton D, Ludford R, Clark DT, Brailsford S, Pankhurst CL, Tinsley G F.**

Use of CHROMagar *Candida* medium for isolation of yeasts from dental samples.

JCM 1995; 33: 3025–3027.

11. **Berardinelli S and Opheim D J**

New germ tube induction medium for the identification of *Candida albicans*.

JCM 1985; 22: 861-862.

12. **Birnbaum W, Hodgson TA, Reichart PA, Sherson W.**

Prognostic significance of HIV-associated oral lesions and their relation to therapy. *Oral diseases* 2002; 8:110-114.

13. **Black E and Robert CG.**

Optimal duration of exclusive breast feeding in low income countries.

BMJ 2002; 25:1252-1253.

14. **Blanche S, Mayaux M, Rouzioux C, Teglas J.**

Relation of the course of HIV infection in children to the severity of the disease in their mother at delivery. *N Engl J Med* 1999;320:1649-1654.

15. Bosco VL, Birman EG, Cury AE, Paula CR.

Yeast from the oral cavity of children with AIDS: exoenzyme production and antifungal resistance. *Pesqui. Odontol.Bras* 2003;17: 521-27.

16. Bowman P I and Ahearn DG.

Evaluation of commercial systems for the identification of clinical yeast isolates. *JCM* 1976; 4: 49-53.

17. Broder HL., Catalanotto FA., Reisine S, Variagiannis E.

Compliance is poor among HIV infected children with unmet dental needs, *Pediatric dentistry* 1996; 5:18-23.

18. Brown DM, Rizk M J, Falkler Wa, Baqui AA.

Identification of candida dubliniensis in study of HIV seropositive pediatric dental patients. *Pediatric Dentistry* 2000; 22: 234-8.

19. Caldwell MB, Oxtoby MJ, Simonds RJ, Lindegren M, Martha F.

1994 revised classification system for human immunodeficiency virus infection in children less than 13 years of age. *MMWR*, 1994;43:1-10.

20. Campbell CK, Davey K G, Holmes A D, Szekely A, Warnock DW.

Comparison of the API Candida System with the AUXACOLOR System for identification of common yeast pathogens. *JCM* 1999; 37: 821–823.

21. Camprisi G, Pizzo G, Milici ME

Candidal carriage in oral cavity of Human ImmunoDeficiency Virus – infected Subjects. *Oral Surg Oral med Oral path* 2000; 93:281-6.

22. Cannon RD, Holmes AR, Mason AB, and Monk BC.

Oral Candida: Clearance, Colonization, or Candidiasis?
J Dent Res 1995; 74: 1152-1161.

23. Challacombe SJ.

Immunologic aspects of oral candidiasis.
Oral Surg Oral med Oral path 1994; 78: 202-210.

24. Chan SB

Clinical manifestation and outcome of tuberculosis in children with acquired immunodeficiency syndrome. *Pediatr Infect Dis J* 1996;15:443-7.

25. Chigurupati R, Raghavan SS, Deborah A.

Pediatric HIV infection and its oral manifestation a review.
Pediatric dentistry 1996; 18: 106-113.

26. Church JA.

HIV disease in children. *Journal of postgraduate medicine* 2000; 107: 1-17.

27. Clogg D, Delage G, Halperin S.

HIV antibody testing in children.
Canadian medical association journal 1993; 148: 759-761.

28. Crist A E, Johnson LM, Burke P J.

Evaluation of the microbial identification system for identification of clinically isolated yeasts. *JCM* 1996; 34: 2408–2410.

29. Current trends: Classification system for Human Immunodeficiency Virus infection in children under 13 years of age. *MMWR* 1987; 36: 235-6.
30. **Dos LD, Fernanda G, Riberiro LP, Hugo R**
Oral manifestations related to immunosuppression degree in HIV positive children. *Brazilian journal of pediatric dentistry* 2000; 2: 762-769.
31. **Dray-Spira R, Lepagea P, Dabis F.**
Prevention of infectious complications of pediatric HIV infection in Africa. *AIDS* 2000; 14:1091-1099.
32. **Eihachem M, Bernardi S, Pianosi G.**
Mucocutaneous manifestations in children with HIV infection and AIDS
Pediat.Dermatol 1998; 15 : 429-34
33. **Eldridge K and Gallagher JE.**
Dental caries prevalence and dental health behaviour in HIV infected children.
Int journal of pediatric dentistry 2000; 10: 19-26.
34. **Epstein J B, Pearsall NN, Truelove EL.**
Quantitative relationships between *Candida albicans* in saliva and the clinical status of human subjects. *JCM* 1980;12: 475-476.
35. **Ferguson FS, Berentsen B, Nachman S.**
Experiences of a pediatric dental program for HIV positive children: oral manifestations and dental diseases observed in 58 children.
Oral manifestations of HIVI 1995; Edition 2: 240-246.

36. Flaitz C, Wullbrands B, Sexton J, Bourdon T, Hicks J

Prevalence of orodental findings in HIV infected Romanian children.

Pediatric Dentistry 2001; 23: 44-50.

37. Fidel PL, Jose A, Sobel JD

Candida glabrata: Review of epidemiology, pathogenesis and clinical diseases with comparison to C.albicans . *Clinical microbiology Reviews 1999; 12: 80-96.*

38. Flatiz C M, Hick M J, Carter AB, Rossmann SN, Demmler G J.

Saliva collection technique for cytologic, microbiologic and viral evaluation in pediatric HIV infection. *Journal of Dentistry for children 1998; 318-324.*

39. Flanagan MA, Barasch A, Koenigsberg SR., Fine D, Houtp M.

Prevalence of oral soft tissue lesions in HIV infected minority children treated with highly active antiretroviral therapies. *Pediatric Dentistry 2000; 22: 287-291.*

40. Fleming WH, Hopkins JM, Land GA.

New culture medium for the presumptive identification of Candida albicans and Cryptococcus neoformans. *JCM 1977; 5: 236-243.*

41. Flint S, Glick M, Patton L, Tappuni A, Shirlaw P, Robinson P

Consensus guidelines on quantifying HIV-related oral mucosal disease.

Oral diseases 2002; 2: 115-119.

42. Fung JC, Donta ST, Tilton RC.

Candida detection system (CAND-TEC) to differentiate between Candida albicans Colonization and Disease. *JCM 1986; 24: 542-547.*

43. Gales AC, Pfaller A, Houston AK, Joly S, Sullivan DJ, Coleman DC, Soll DR.

Identification of *Candida dubliniensis* based on temperature and utilization of Xylose and a-Methyl-D-Glucoside as determined with the API 20C AUX and Vitek YBC Systems. *JCM* 1999; 37: 3804–3808.

44. Gelbier M, Lucas VS, Zervou NE, Roberts G J, Novelli V.

A preliminary investigation of dental disease in children with HIV infection.
Int Journal of pediatric dentistry 2000; 10: 13-18.

45. Glick M.

Orofacial disorders in children with HIV disease.
The dental clinics of north America 2005; 4:259-271.

46. Godbole S and Mehendale S.

HIV/AIDS epidemic in India: risk factors, risk behaviour & strategies for prevention & control. *Indian J Med* 2005; 121.

47. Gomez FJ, Petru JF, Hilton AJ, Greenspan JS.

Oral manifestations and dental status in pediatric HIV infection.
Int journal of pediatric dentistry, 2000; 10: 3-11.

48. Gomez FR

Dental considerations for the pediatric AIDS/HIV patients
Oral diseases 2002; 8: 49-54.

49. Grant AD and Cock MK.

ABC of AIDS and HIV infection and AIDS in the developing world
BMJ 2001; 322: 7300-06.

50. Greenspan D.

Treatment of oral candidiasis in HIV infection.

Oral surg Oral med Oral pathol 1994; 78: 211-215.

51. Hauk MJ, Moss ME, Weinberg G A, Berkowitz RJ.

Delayed tooth eruption associated with severity of HIV infections.

Pediatric dentistry 2001; 23: 260-262.

52. Heelan J S, Siliezar D, Coon K.

Comparison of rapid testing methods for enzyme production with the germ tube method for presumptive identification of *Candida albicans*.

JCM 1996, 34: 2847–2849.

53. Hermione EG.

Pediatric HIV in 2002 a treatable and preventable infection,

Journal of clinical virology 2002: 107-119.

54. Hicks M J, Carter BA, Rossmann SN, Demmler GJ, Simon CL, Cron SG.

Detection of fungal organisms in saliva from HIV infected children: a preliminary cytologic analysis. *Pediatric dentistry* 1998; 20: 162-168.

55. Hicks MJ, Flaitz C M, Carter AB, Cron SG,

Dental caries in HIV infected children a longitudinal study.

Pediatric dentistry 2000; 22: 359-364.

56. Hidalgo HF, Orenga S, Lebeau B, Pelloux H.

Evaluation of *Candida* ID, a new chromogenic medium for fungal isolation and preliminary identification of some yeast species. *JCM* 2001; 39:1647–1649.

57. Howell RB, Jandinski JJ, Palumbo PP.

Oral soft tissue manifestations and CD4 lymphocyte count in HIV infected children. *Pediatric dentistry*, 1996, 18:117-120.

58. Hung C, Yang Y, Lauderdale TL, McDonald LC, Hsiao CF.

Colonization of Human Immunodeficiency Virus- infected outpatients in Taiwan with *Candida* species. *JCM* 2005; 43: 1600–1603.

59. Huppert M, Gloria Happer, Sung H, Delanerolle V.

Rapid method for identification of yeasts. *JCM* 1975; 2: 21-34.

60. Jain A and Davis MM.

Recent advances. *BMJ* 2001; 322-324.

61. Jin Y, Yip HK, Samaranayake YH, Yau JY ,Samaranayake LP.

Biofilm-forming ability of *Candida albicans* is unlikely to contribute to high levels of oral yeast carriage in cases of Human Immunodeficiency Virus Infection. *JCM* 2003; 41: 2961–2967.

62. Jones DS

Pediatric tuberculosis and human immunodeficiency virus infection in Palm Beach County, Florida. *Am J Dis Child*. 1992;146:1166-70.

63. Kamal H and Rathore MH.

Pediatric HIV Infection. *Jacksonville Medicine* 1997; 334-338.

64. Katsura Y and Uesaka I.

Assessment of germ tube dispersion activity of serum from experimental Candidiasis: a new procedure for serodiagnosis.

Infection and Immunity 1974; 9: 788-793.

65. Kellogg JA, Bankert D A, Chaturved V.

Limitations of the current microbial identification system for identification of clinical yeast isolates. *JCM* 1998; 36:1197–1200.

66. Kim JO, Garofalo L, Blecker DS, McGowan KL.

Candida dubliniensis Infections in a pediatric population: Retrospective identification from clinical laboratory isolates of Candida albicans .

JCM 2003; 41: 3354–3357.

67. Kirkpatrick W R, Revankar SG, Mcatee RK.

Detection of Candidia dubliniensis in oropharyngeal samples from human Immunodeficiency virus infected patients in north America by primary CHROMagar Candida screening and susceptibility testing of isolates.

JCM 1995; 36: 3007-3012.

68. Koehler A P, Chu K, Elizabeth T, Houang S, Cheng AB.

Simple, reliable and cost effective yeast identification scheme for the clinical laboratory. *JCM* 1999; 37:1794-1797.

69. Kolokotronis A, Kioses V, Antoniadis D, Mandraveli K.

Immunological status in patients infected with HIV with oral candidiasis and hairy leukoplakia. *Oral surg Oral med Oral pathol* 1994; 78: 41-46.

70. Kozinerz CA, Carter B, Simon C, Hicks J.

Oral manifestations of pediatric vertical HIV infections.

AIDS patient care and STDs, 2000; 14: 89-94.

71. Kozinerz CA, Matusa R, Cazacu A.

The burden of pediatric HIV/AIDS in Constanta, Romania: a crosssectional study
BMC Infectious Diseases 2001; 1:7-15.

72. Krautgartner WD, Hannig M, Weitgasser R, Stoiber W.

Candida attachment to the oral epithelium.
Oral Microbiology Immunology 2002; 17: 60–64.

73. Kumarasamy N, Vallabhaneni S., Flanigan TP, Mayer KH.

Clinical profile of HIV in India. *Indian J Med Res* 2005; 121:27

74. Leggott PJ.

Oral manifestations in Pediatric HIV infection.
Oral manifestation of HIV 1995; 2: 234-239.

75. Lodha R, Singhal T, Jain Y, Kabra SK.

Pediatric HIV infection in a tertiary care center in North India: early impressions.
Indian Pediatr. 2000; 37-40.

76. Lucas SB, Peacock CS, Hounnou A, Brattegaard K.

Disease in children infected with HIV in Abidjan. *BMJ* 1996; 312:335-338.

77. Luciane RR, Costa S., Villena R S., Sucasas P S, Birman E G.

Oral finding in pediatric AIDS : A case control study in Brazilian children,
Journal of dentistry for children 1998; 186-190.

78. Lynch DP, Memphis, Teen.

Oral Candidiasis : History, classification and clinical presentation.
Oral surg Oral med Oral pathol 1994;78: 188-193.

79. Maartens G.

Opportunistic infections associated with HIV infection in Africa.

Oral diseases 2002; 2: 1601-5665.

80. Machado ES., Lambert JS, Afonso AO, Cunha SM.

Overview of genotypic and clinical profiles of human immunodeficiency virus type 1-infected children in Rio de Janeiro, Brazil.

Annals of the Brazilian Academy of Sciences 2004; 76: 727-741.

81. Magalhaes MG, Bueno DF, Serra E, Goncalves R.

Oral manifestations of HIV positive children

J. Clin. Pediatr Dent 2001; 25: 103-6

82. Mahal A and Rao B.

HIV/AIDS epidemic in India: An economic perspective.

Indian J Med Res 2005; 121: 582-600.

83. Mark WB.

Cutaneous and oral manifestations of pediatric HIV infections.

Elsevier publication: 3rd edition 2003; 347-57

84. Marnino LG, Tova PA., Gabiano C, Zappa M.

Predictive value of HIV pediatric classification system for the long term course of perinatally infected children. *Int Journal of epidemiology* 2000; 29: 237-42

85. Masur H.

USPHS/ IDSA Guidelines for prevention of opportunistic infections in persons infected with human immunodeficiency virus. *MMWR* 1999; 48: 1-8.

86. Matida L H, Marcopito L F, Succi RC, Marques HH.

Improving survival among Brazilian children with perinatally- acquired AIDS.

BJID 2004; 8: 419-423.

87. Merchant RH, Oswal JS, Bhagwat RV, Karkare J.

Clinical profile of HIV infection. *Indian Pediatr.* 2001; 38: 239-246.

88. Monteil RA, Madinier L, Fichoux Y.

In vitro antifungal resistance of oral *Candida albicans* strains in non-AIDS patients. *JCM* 1997; 12: 126-128.

89. Mueller BU, Kline MW, Pizzo PA.

Antiretroviral treatment. *Pediatric AIDS* 2003: 463-486.

90. Naidoo S and Chikte U.

Oral candidiasis in pediatric HIV patients.

Brazilian dental journal. 2001; 12: 281-289.

91. Naidoo S and Chikte U.

Orofacial manifestations in pediatric HIV: comparative study of institutionalized and hospital outpatients. *Oral diseases* 2004; Vol. 10: 13-18.

92. Nielsen K, McSherry G, Petru A, FerederickT.

A descriptive survey of pediatric Human Immunodeficiency Virus–infected long-term survivors . *Journal of pediatrics* 1997; 99:1-7.

93. Odds FC and Benaerts R.

CHROMagar candida, a new differential isolation medium for presumptive identification of clinically important candida species. *JCM* 1994 :1-11.

94. **Okunseri C, Badner V, Wiznia A Rosenberg M.**
Prevalence of oral lesion and percent CD4⁺ T-Lymphocytes in HIV infected children on Antiretroviral Therapy.
AIDS patients care and STDs 2003; 17:452-38
95. **Oralloda WS and Talmitis NI.**
Oral manifestation of HIV positive children.
Journal of clinical pediatric dentistry, 2000; 25; 861-862.
96. **Palme ID**
Risk factors for Human Immunodeficiency Virus infection in Ethiopian children with tuberculosis. *Pediatr Infect Dis J.* 2001;20:1066-72.
97. **Patton LL, Phelan JA, Ramos-Gomez FJ, Nittayananta W.**
Prevalence and classification of HIV-associated oral lesions
Oral diseases 2002; 2: 47-52
98. **Pelletier R, Peter J, Antin C, Gonzalez C, Wood L, Walsh TJ.**
Emergence of resistance of *Candida albicans* to Clotrimazole in Human Immunodeficiency Virus-Infected children: In vitro and clinical correlations,
JCM 2000;38: 1563–1568.
99. **Perry J L, Miller Glendon R, Carr DL.**
Rapid, colorimetric identification of *Candida albicans*. *JCM* 1990; 28: 614-615.
100. **Pfaller MA, Houston A, and Coffmann S.**

Application of CHROMagar Candida for rapid screening of clinical specimens for *Candida albicans*, *Candida tropicalis*, *Candida krusei*, and *Candida (Torulopsis) glabrata*. *JCM* 1996; 34: 58–61.

101.Pincus DH, Coleman D C, Pruitt W R, Padhye AA, Salkin I F.

Rapid identification of *Candida dubliniensis* with commercial yeast identification systems. *JCM* 1999; 37: 3533–3539.

102.Pongsiriwet S, Iamaroon A, Kanjanavanit S.

Oral lesions and dental caries status in perinatally HIV infected children in northern Thailand. *Int Journal of pediatric dentistry* 2003; 13: 180-185.

103.Portela MB, Souza IPR, Hagler AN, Soares RM, Santos AL.

Differential recovery of *Candida* species from subgingival sites in Human Immunodeficiency virus positive and healthy children from Rio de Janeiro, Brazil. *JCM* 2004; 42: 5925-5927.

104.Priscilla DL, Milan EP, Martinez R, Telles FQ.

Multicenter Brazilian study of oral candida species isolated from AIDS patients. *AIDS* 2002;97: 253-257.

105.Puthanakit T and Sirisanthana V.

Common problems in HIV-infected children: 5th WHO Intercountry Workshop on *Clinical Management of HIV/AIDS*, 2003; 14-29.

106.Ramesh S and Paranjape.

Immunopathogenesis of HIV infection . *Indian J Med Res* 2005;121:32-43

107.Ramos F., Hiltons J F., Canchola AlJ., Greenspan D.

Risk factors for HIV related orofacial soft tissue manifestations in children.
Pediatric dentistry 1996; 18:121-128.

108.Raeza DM.

Rapid disease progression in HIV-1 perinatally infected children born to mothers receiving zidovudine monotherapy during pregnancy. *AIDS* 1999; 8: 927-933.

109.Reddy BV, Ranganathan K, Kumarasamy N.

Oral and maxillofacial lesions among Human Immunodeficiency Virus (HIV) positive children in Chennai, South India. *JIDA* 1998; 69:260-263

110.Reichart PA.

Oral manifestations in HIV infection: fungal and bacterial infections, Kaposi's sarcoma. *Med Microbiol Immunol* 2003; 192: 165–169.

111.Reichart PA, Samaranayake LP, Philipson HP.

Pathology and clinical correlation in oral candidiasis and its variants
Oral Disease 2000; 68: 5-9.

112.Repentigny L, Lewandowski D, Jolicoeur P.

Immunopathogenesis of Oropharyngeal Candidiasis in Human Immunodeficiency Virus infection. *Clinical Microbiology Reviews* 2004; 17: 729–759.

113.Rothrock SG.

Infants and children with HIV. *AIDS*: 2000; 18: 327-328.

114.Rouet F, Sakarovitch C, Msellati P, Narcisse K.

Pediatric viral Human Immunodeficiency Virus Type 1 RNA Levels, timing of infection, and disease progression in African HIV-1-Infected children

Pediatrics 2003; 112-119.

115.Rutherford GW, Oliva GE, Grossman M, Green JR, Wara DW.

Guidelines for the control of perinatally transmitted Human Immunodeficiency Virus Infection and care of infected mothers, infants and children.

The Western Journal of Medicine – 1987; 147: 91-104.

116.Salobrena AC, Cepeda LG, Laura C, Samaranayake LP.

The effect of antiretroviral therapy on the prevalence of HIV associated oral candidiasis in a Spanish cohort.

Oral surg Oral med Oral pathol and Radiology 2004; 3:97-112.

117.Schoen D H, Murray P A., Nelson E, Catalanotto FA., Katz R V, Fine DH.

A comparison of periodontal disease in HIV infected children and household peers a two year report. *Pediatric dentistry* 2000; 5: 365-369.

118.Soll DR, Morrow B, Srikantha T, Vargas K, Wertz P.

Developmental and molecular biology of switching in *Candida albicans*

Oral surg Oral med Oral pathol and Radiology 1994; 78 – 83.

119.Spira R, Lepage P, Msellati P.

Natural history of human immunodeficiency virus type 1 infection in children:

A five-year prospective study in Rwanda. *Pediatric* 1999; 104: 37-40

120.Starr JR.

Persistence of oral *Candida albicans* carriage in healthy Portuguese school children followed for 3 years.

Oral Microbiology Immunology 2002; 17: 304–310.

121.Steinbrook R.

Preventing HIV Infection in Children *N Engl J Med* 2002; 346:24-30

122.Swaminathan.

Tuberculosis in HIV-infected children. *Paediatr Respir Rev.* 2004; 5: 225-30.

123.Sweet SP.

Selection and pathogenicity of *Candida albicans* in HIV infection.

Oral Diseases 1997; 1: 588-595.

124.Teo CG.

Viral infections in the mouth. *Oral diseases* 2002 ;2: 67-70

125.Theuer CP.

Tuberculosis in patients with Human Immunodeficiency Virus Infection.

The Western Journal of Medicine 1989; 150:6-10.

126.Tofsky N, Nelson E M, Lopez R N, Catalanotto FA, Fine DH, Karz RV.

Dental caries in HIV infected children versus household peers two-year findings. *Pediatric dentistry* 2000; 22:207-214.

127.Toro AD, Berkowitz R, Meyerowitz C, Frenkel LM.

Oral findings in asymptomatic and symptomatic HIV infected children.

Pediatric dentistry 1996; 2 :114-116.

128.Vargas KG, Joly S.

Carriage frequency, intensity of carriage and strains of oral yeast species vary in the progression to oral candidiasis in Human Immunodeficiency Virus positive individuals. *JCM* 2002; 40: 341-350.

129.Velegraki A, Nicolatou O, Theodoridou M, Mostrou G, Legakis NJ.

Paediatric AIDA related linear gingival erythema a form of erythematous candidiasis. *J Oral Pathol Med* 1998; 28:178-82.

130.Vieira A R, Riberiro LP, Modesto AC, Gloria F, Vienna R.

Gingival status of HIV positive children and the correlation with caries incidence and immunologic profile. *Pediatric dentistry*1998; 20: 3-7

131.Villalobos TI.

Pediatric HIV infection. *Jacksonville Medicine*1999.

132.Villar CC, Kashleva H, Bagtzoglou D A.

Role of Candida albicans polymorphism in interactions with oral epithelial cells. *Oral and immunology*, 2004; 19-23.

133.Viscoli C, Castagnola E, Fioredda F, Ciravegna B, Barigione G, Terragna

Fluconazole in the treatment of Candidiasis in immunocompromised children. *Antimicrobial Agents and Chemotherapy* 1991;35: 365-367 .

134.Wadlin J K., Hanko G, Stewart R, Pape J, Nachamkin I

Comparison of three commercial systems for identification of yeasts commonly Isolated in the Clinical Microbiology Laboratory. *JCM* 1999; 37: 1967–1970.

135.Wara DM.

Pediatric HIV infection. Oral manifestation of HIVI 1995;
Quintessence Publ. Co., Inc. Edition 2: 229- 232.

136.Weinberg A, Pott GB.

Immunity to Human Immunodeficiency Virus (HIV) in children with chronic HIV infection receiving Highly Active Antiretroviral Therapy.

Clinical and Diagnostic Laboratory Immunology 2003; 10: 821–825.

137.Williams DM.

Classification and diagnostic criteria for oral lesions in HIV infection.

J Oral Pathol Med 1993;2:289-91.

138.www.UNAIDS.com

139.www.NACO.com

140.www.ADA.com

141.www.internalmedicine.com

Annexure

Annexure I

1994 Revised classification system for pediatric HIV disease based on clinical manifestations

Category N : *Not symptomatic*

No signs or symptoms as a result of HIV infection or only one of the conditions listed in category A

Category A : *Mildly symptomatic*

Children with two or more of the following conditions but none of the conditions listed in Category B or Category

Lymphadenopathy (>0.5 cm at more than two sites or bilateral at one site)

Hepatomegaly

Splenomegaly

Dermatitis

Parotitis

Recurrent or persistent upper respiratory infection, sinusitis, or otitis media

Category B: *Moderately symptomatic*

Children who have symptomatic conditions , other than those listed in for category A or Category C, that are attributed to HIV infection

Anemia (8g/dl), neutropenia (1000 cells/ mm^3), or thrombocytopenia ($<100,000$ cells/ mm^3) persisting for 30 days or longer

Bacterial meningitis, pneumonia, or sepsis (single episode), candidiasis, oropharyngeal persisting for more than 2 months in children older than 6 months

Cardiomyopathy

Cytomegalovirus infection with onset before age 1 month

Diarrhea, recurrent or chronic

Hepatitis

Herpes simplex virus (HSV) stomatitis, recurrent (>two episodes within 1 year)

HSV bronchitis, pneumonitis, or esophagitis with onset before the age 1 month

Herpes zoster infection involving at least two distinct periods or more

Leiomyosarcoma

Lymphoid interstitial pneumonia or pulmonary lymphoid hyperplasia complex

Nephropathy

Nocardiosis

Fever lasting less than 1 month

Toxoplasmosis with onset before age 1 month

Varicella, disseminated

Category C: *Severely symptomatic*

Children who have any condition listed in the 1987 surveillance case definition for AIDS with the exception of LIP

Annexure II

1994 Revised classification system for pediatric HIV disease based on CD4 cell count and percentage (CDC)

Immune Category	<12 momths		1-5 years		6-12 years	
	CD4 cells/mm ³	%	CD4 cells/mm ³	%	CD4 cells/mm ³	%
Category 1: No suppression	>1500	25	>1000	>25	>500	>25
<u>Category 2</u> Moderate suppression	750-1499	15-24	500-999	15-24	200-499	15-24
Category 3: <i>Severe suppression</i>	<750	<15	<500	<15	<200	<15

Annexure – III

Classification and diagnostic criteria for oral lesions in HIV infection

EC Clearinghouse

Group 1: Lesions strongly associated with HIV infection

Candidiasis

Erythematous

Pseudomembranous

Hairy leukoplakia

Kaposi's sarcoma

Non-Hodgkin's lymphoma

Periodontal disease

Linear gingival erythema

Necrotising (ulcerative) gingivitis

Necrotising (ulcerative) Periodontitis

Group 2: Lesions less commonly associated with HIV infection

Bacterial infections

Mycobacterium avium-intracellulare

Mycobacterium tuberculosis

Melanotic hyperpigmentation

Necrotising (ulcerative stomatitis

Salivary gland disease

Dry mouth due to decreased salivary flow rate

Unilateral or bilateral swelling of major salivary glands

Thrombocytopenic purpura

Ulceration NOS (not otherwise specified)

Viral infections

Herpes simplex virus

Human papillomavirus (wart-like lesions)

Condyloma accuminatum
Focal epithelial hyperplasia
Verruca vulgaris
Varicella-zoster virus
Herpes zoster
Varicella

Group 3: Lesions seen in HIV infection

Bacterial infections

Actinomyces israelii
Escherichia coli
Klebsiella pneumoniae

Cat-scratch disease

Drug reactions (ulcerative, erythema multiforme, lichenoid, toxic epidermolysis)

Epithelioid (bacillary) angiomatosis

Fungal infection other than candidiasis

Cryptococcus neoformans
Geotrichum candidum
Histoplasma capsulatum
Mucoraceae (mucormycosis / zygomycosis)
Aspergillus flaws

Neurologic disturbances

Facial palsy
Trigeminal neuralgia

Recurrent aphthous stomatitis

Viral infections

Cytomegalovirus
Molluscum contagiosum

Annexure IV

Classification of Orofacial Lesions Associated with Pediatric HIV infection patients using the framework of the EC-Clearinghouse and WHO (1994)

Group 1: Lesions commonly associated with paediatric HIV infection.

- Candidiasis

 - Erythematous

 - Pseudomembranous

 - Angular cheilitis

- Herpes simplex virus infection

- Linear gingival erythema

- Parotid enlargement

- Recurrent aphthous ulcers

 - Minor

 - Major

 - Herpetiform

Group 2: Lesions less commonly associated with paediatric HIV infection.

- Bacterial infections of oral tissues

- Periodontal diseases

 - Necrotizing (ulcerative) gingivitis

 - Necrotizing (ulcerative) periodontitis

 - Necrotizing (ulcerative) stomatitis

- Seborrheic dermatitis

- Viral infections

 - Cytomegalovirus

- Human papillomavirus

- Molluscum contagiosum

- Varicella-zoster virus

Herpes-zoster

Varicella

Xerostomia

Group 3: Lesions strongly associated with HIV infection but rare in children.

Neoplasms

Kaposi's sarcoma and non-Hodgkin's lymphoma

Oral hairy leukoplakia

Tuberculosis-related ulcers