

**“A COMPARATIVE STUDY BETWEEN LOCKING
COMPRESSION PLATE AND NON LOCKING
COMPRESSION PLATE IN THE TREATMENT OF
INTRAARTICULAR CALCANEAL FRACTURE”**

**DISSERTATION SUBMITTED FOR
MASTER OF SURGERY DEGREE EXAMINATION
(BRANCH – II, ORTHOPAEDIC SURGERY)
MARCH-2015**



**THE TAMILNADU
DR.M.G.R MEDICAL UNIVERSITY
CHENNAI. TAMILNADU**

CERTIFICATE

This is to certify that the work entitled **“A comparative study between locking compression plate and nonlocking compression plate in the treatment of intrarticular calcaneal fracture”** which is being submitted for M.S. ORTHOPAEDICS, is a bonafide work of **DR.S. ESWARAPANDI**, post graduate student in the Department of Orthopaedics, Tirunelveli Medical College, Tirunelveli.

DEAN

Tirunelveli Medical College,
Tirunelveli.

CERTIFICATE

This is to certify that the work entitled **“A comparative study between locking compression plate and nonlocking compression plate in the treatment of intrarticular calcaneal fracture”** which is being submitted for M.S. ORTHOPAEDICS, is a bonafide work of **DR.S. ESWARAPANDI**, post graduate student in the Department of Orthopaedics , Tirunelveli Medical College, Tirunelveli.

He has completed the necessary period of stay in the department and has fulfilled the conditions required for submission of this thesis according to the university regulations. The study was undertaken by candidate himself and observations recorded have been periodically checked by us.

Recommended and forwarded

Prof. Dr. Elangovan Chellapa
M.S. Ortho, D. ortho,
Professor and Head,
Department Of Orthopaedics,
Tirunelveli Medical College,
Tirunelveli.



TIRUNELVELI MEDICAL COLLEGE

TIRUNELVELI,

STATE OF TAMILNADU, INDIA

PIN CODE:627011

Tel: 91-462-2572733, 2572734 Fax: 91-462-2572944

Estd:1965

Under the Directorate of Medical Education, Government of Tamilnadu.



Institutional Ethical Committee

Certificate of Approval

This is to certify that the Institutional Ethical Committee of this College unanimously approves the Thesis /Dissertation/ Research Proposal submitted before this committee by Dr. S. Eswarapandi, PG in Ortho, Department of ORTHO, Tirunelveli Medical College /Hospital, Tirunelveli titled **"COMPARATIVE STUDY BETWEEN LOCKING COMPRESSION PLATE AND NONLOCKING COMPRESSION PLATE IN THE TREATMENT OF INTRAARTICULAR CALLANEAL FRACTURE"** registered by the IEC as 270/ORTHO/IEC/2012 dated. 14.12.2012. The Investigator is hereby advised to adhere to all the stipulated norms and conditions of this ethical committee.

Issued on this Date

14.12.2012

Under Seal



[Signature]
Secretary

Secretary,
Ethical Committee,
Tirunelveli Medical College,
Tirunelveli-11.

MTS MBlaze

Turnitin Document Viewer - Google Chrome

Turnitin

https://turnitin.com/div?o=452805585&u=1030975158&s=&student_user=1&lang=en_us

The Tamil Nadu Dr.M.G.R.Medical ...

Turnitin

Originality

GradeMark

PeerMark

Turnitin

11%
5 MILLAR

OUT OF 0

Match Overview

1

www.ejbs.org

Internet source

3%

2

www.aofas.org

Internet source

1%

3

www.jpsonline.org

Internet source

1%

4

www.jjonline.com

Internet source

1%

5

colle.ges.ksu.edu.sa

Internet source

1%

6

www.dixip.com

Internet source

1%

7

footandanklefixation.com

Internet source

<1%

8

www.fellows-rose.ac.uk

Internet source

<1%

Check for your papers.

Assignment. If resubmissions are late has passed, you will also be

Submit

View

Class F

NOW VIEW

Welcome


Hover

This is your allowed time able to view

TNM G

“A COMPARATIVE STUDY BETWEEN LOCKING COMPRESSION PLATE AND NON LOCKING COMPRESSION PLATE IN THE TREATMENT OF INTRAARTICULAR CALCAEAL FRACTURE”

DISSERTATION SUBMITTED FOR
MASTER OF SURGERY DEGREE EXAMINATION
(ORTHOPAEDIC SURGERY)
MARCH-2015



THE TAMILNADU
DR.M.G.R MEDICAL UNIVERSITY
CHENNAI TAMILNADU

5:44 PM

10/14/2014

DECLARATION

I **Dr.S.Eswarapandi**, solemnly declare that the dissertation titled “**A COMPARATIVE STUDY OF LOCKING COMPRESSION PLATE AND NONLOCKING COMORESSION PLATE IN THE TREATMENT OF INTRAARTICULAR FRACTURES OF CALCANEUM**” has been prepared by me. This is submitted to “**The Tamilnadu Dr. M.G.R. Medical University, Chennai**”, in partial fulfilment of the regulations for the award of MS degree Orthopaedics.

Place : Tirunelveli

Dr. S.ESWARAPANDI

Date

ACKNOWLEDGEMENT

At the very outset I would like to thank **Dr. L.D. ThulasiRam M.S** the Dean, Tirunelveli Medical College for permitting me to carry out this study in this hospital.

I am greatly indebted to my beloved chief, **Prof . Dr. Elangovan Chellapa MS Ortho, D.Ortho**, Professor and Head of the Department of Orthopaedic Surgery, Tirunelveli Medical College for his invaluable help, encouragement and guidance rendered to me in preparing this dissertation.

I am grateful to **Prof. Dr. Manikandan MS. Ortho** in guiding me to prepare this dissertation.

I am most indebted and take immense pleasure in expressing my deep sense of gratitude to **Prof. Dr. Thanikaimani MS Ortho, Prof. Dr. N. Thanappan MS.Ortho** for their easy accessibility and timely suggestion which enabled me to bring out this dissertation.

I also take this oppourtunity to thank **Dr. Sureshkumar, Dr. Maheshwaran, Dr.Senthil Kumar, Dr. Arogya Ammayan, Dr. Babu Aloy, Dr. Abraham James, Dr. Abul Kasim, Dr. Chandrasekar, Dr. Sundarapandian** Assistant Professors, Department Of Orthopaedics, Tirunelveli medical college, for their timely help and guidance given to me during all stages of the study.

Last but not least, I express my gratitude to the patients for their kind co-operation.

A COMPARATIVE STUDY BETWEEN LOCKING COMPRESSION PLATE AND NONLOCKING COMPRESSION PLATE IN THE TREATMENT OF INTRAARTICULAR CALCANEAL FRACTURE

ABSTRACT

Background:

In a prospective study we analysed intra-articular calcaneal fracture treatment by comparing results and complications related to fracture stabilization with locking and nonlocking compression plates.

Materials and Methods:

Our study 23 osteosynthesis(20 patients) of intra articular calcaneal fracture using the standard extensile lateral approach from July 2012 to July 2014.10 operation using locking plate,10 operation using nonlocking compression plate.In the Sanders type 4 fractures,reconstruction of the calcaneal shape was attempted .The patients were evaluated by the AOFAS Ankle Hindfoot Score.

Results:

Wound healing complication,late subtler arthritic changes high in nonlocking compression plate.preoperative size of Bohlers,Gissanes angle correlated with post operativ and one year follow up clinical and radiological results in both groups.There were no late complications in locking compression plate group.All the late complication occur in the nonlocking

compression group. The overall results according to the AOFAS ankle Hindfoot Score were LCP group better than the NONLOCKING group.

Conclusion:

Open reduction and internal fixation of intraarticular calcaneal fractures has become a standard surgical method. Fewer complications and better results related to treatment with locking compression plates confirmed in comparison to nonlocking ones were noted for all Sanders type of intraarticular calcaneal fractures

CONTENTS

	TITLE	PAGE NO:
1.	Introduction	1
2.	Aim of the Study	3
3.	Materials and Methods	42
4.	Results	61
5.	Statistical Analysis	64
6.	Discussion	96
7.	Limitations	99
8.	Conclusion	100
9.	Bibliography	

ANNEXURES:

A. Master chart

B. Proforma

C. AOFAS - Ankle Hind Foot Score

E. Anti Plagiarism certificate

F. Ethical committee approval certificate.

INTRODUCTION

The calcaneum or Os Calcis is a unique bone, with a unique mechanism of fracture. The most frequently fractured bone of the foot is the calcaneum. Calcaneal fractures commonly occur in young active male and industrial workers⁹. The burden to the society is significant with the socioeconomic impact being substantial in the terms of days away from work and recreation.

Till the end of 19th century calcaneal fractures were treated nonoperatively with rest and limb elevation⁸.

The advent of advanced imaging modalities that kindled desire of restoring the distorted anatomy of this bone. The operative treatment of calcaneal fractures includes percutaneous k-wire, percutaneous screw, non-locking compression plate and locking compression plate.

The controversy between the operative and nonoperative interventions remains ongoing subsequent analysis and other related publications has pushed the pendulum towards the surgical option¹⁴.

More high level research is needed towards determining exactly which operative exposures, techniques, instrumentations and other parameters are ideal. The advent of CT scan provides information regarding size and number of fracture fragments, sustentaculum displacement relative to the supromedial fragment, posterior facet congruity, lateral malleolus

impingement on the tuberosity²² and hence a newer classification system with prognostic significance.

In our study we have tried to compare the outcome between the locking compression plate and nonlocking compression plate in the treatment of intrarticular calcaneal fractures admitted during the period from july 2012 to july 2014 at Tirunelveli medical college hospital, Tirunelveli.

AIM

To compare the clinical, radiological and functional outcome between the locking compression plate and nonlocking compression plate in the treatment of intra articular calcaneal fractures.

EPIDEMIOLOGY

Calcaneal fractures represent only 2% of all fractures of adult population⁶ and 75% fractures of foot and the extraarticular fractures represent upto 60% of calcaneal fracture in children and their incident has been reported to be 25% to 40% of adult calcaneal fractures⁹.

ANATOMICAL CONSIDERATIONS

The Os Calcis is described as an irregular bone ,predominantly cancellous in structure and enveloped in the a shell of thin cortical bone. It represents the largest bone of the seven tarsal bones.

Calcaneum possess six surfaces and articulate with two bones talus and cuboid. The anterior surface articulate with the cuboid, its saddle in shaped.

Anterior Surface

It is the smallest surface. It is obliquely placed and saddle shaped. Its articular facets articulates with cub

Posterior Surface

The Posterior surface is divided into three parts, the proximal area which is separated from tendo Achilles by a bursa and fibro fatty tissue, the middle part which gives attachment to the Achilles tendon and the distal part which is the subcutaneous weight bearing surface.

SUPERIOR SURFACE (FIG 1)

The superior surface articulates with the talus. The superior surface is divided into posterior, middle and anterior facets. Posterior facet is inclined to the sagittal plane at 45 degree and the middle facet articulates with the talar head and neck and it lies on the sustentaculum tali. Anterior facet located over the anterior end of the superior surface and articulates with anterior talar facet and it rests on the beak of calcaneum. Between the posterior and middle facets lies the calcaneal sulcus which together with the similar groove on the talus forms the sinus tarsi. Sinus tarsi lodges the artery of the sinus tarsi and the intraosseous talocalcaneal ligament. Anterior to the anterior facet the bifurcate ligament is attached and lateral to it is the origin of extensor digitorum brevis.

The posterior subtalar joint which is the primary weight bearer is located in the middle of the superior surface. It is supported by the strong compression trabeculae under the surface of compression trabeculae called the thalamic portion of the bone. Posterior subtalar joint is saddle shaped joint and supports the eversion inversion of the foot.

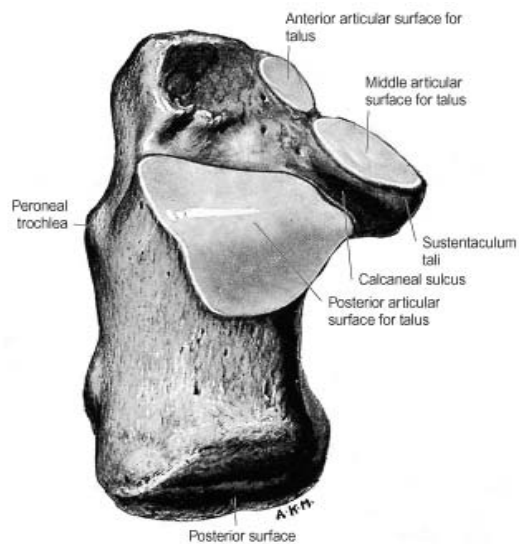

Fig 1:Superior Surface

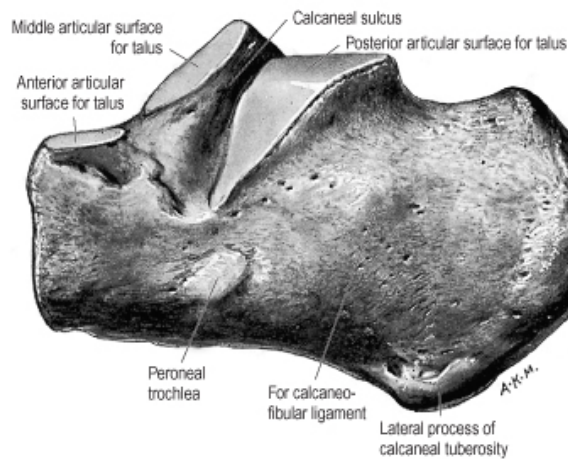

Fig 2: Lateral Surface

Lateral Surface (fig 2).

This surface is subcutaneous and flat and palpable beneath under lateral malleolus. An elevation located 2cm distal to lateral malleolus is peroneal tubercle. Peroneal tubercle serves as an insertion for peroneal retinaculum. Calcaneal tubercle is above and behind the trochlea it gives attachment to calcaneofibular ligament. peroneus longus and brevis tendon is

separated by the peroneal trochlea to which the inferior peroneal retinaculum is attached

Medial Surface (Fig 3)

On the anterosuperior aspect of its medial surface is larger and stronger, sustentaculum tali groove for tibialis posterior tendon and flexor hallucis longus, is inferior to the sustentaculum tali. The flexor accessories medial head is inserted to the distal to this groove. The intraosseous ligamen, plantar calcaneo navicular ligament, anterior fibers of the deltoid ligament and the medial talocalcaneal ligament holds the talus medial to the calcaneum

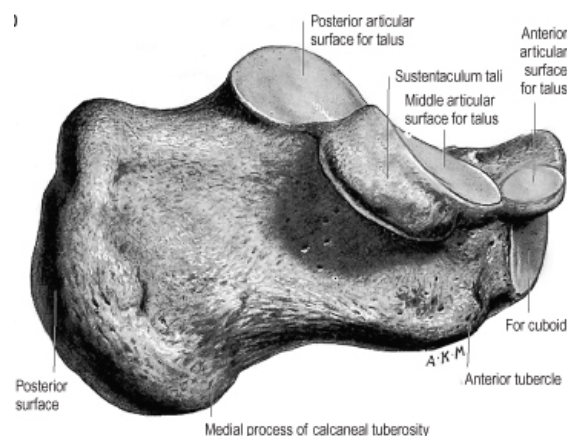

Fig 3: Medial Surface

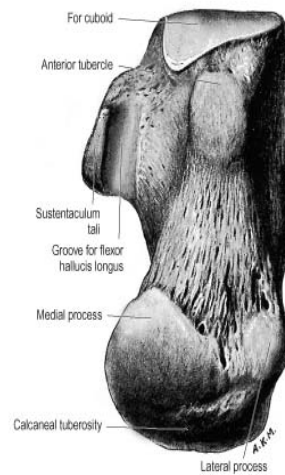

Fig 4: Inferior Surface

Inferior Surface (Fig 4)

On the plantar or inferior surface at its posterior end lies the calcaneal tubercle. Whose medial process gives the origin of the abductor hallucis and flexor digitorum brevis, its lateral process to abductor digiti quinti and the central part to plantar aponeurosis and quadratus plantar muscle

SOFT TISSUE RELATIONS

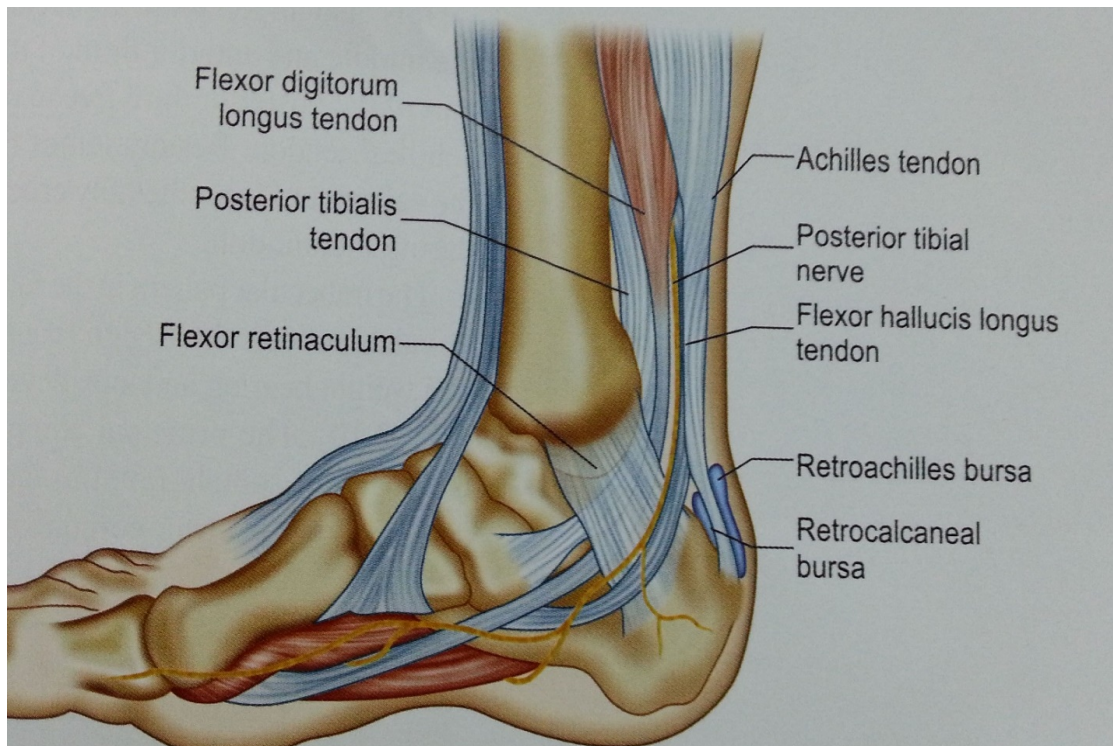

Fig 5 .Soft tissue in relation to the medial surface of the hind foot

The interosseous talocalcaneal and cervical ligaments and medial root of inferior extensor retinaculum are attached to the calcaneal sulcus. The nonarticular area in the distal part of the posterior facet gives attachment to the extensor digitorum brevis, inferior extensor retinaculum and bifurcated y ligament⁶.

The sustentaculum gives attachment to flexor retinaculum. The plantar calcaneo ligament is attached to the medial margin⁹.

The long plantar ligament originates between the medial and lateral process. It extends to the tubercle distally. The lateral head of the flexor accessories is attached to the lateral margin of long plantar ligament.

BLOOD SUPPLY⁹

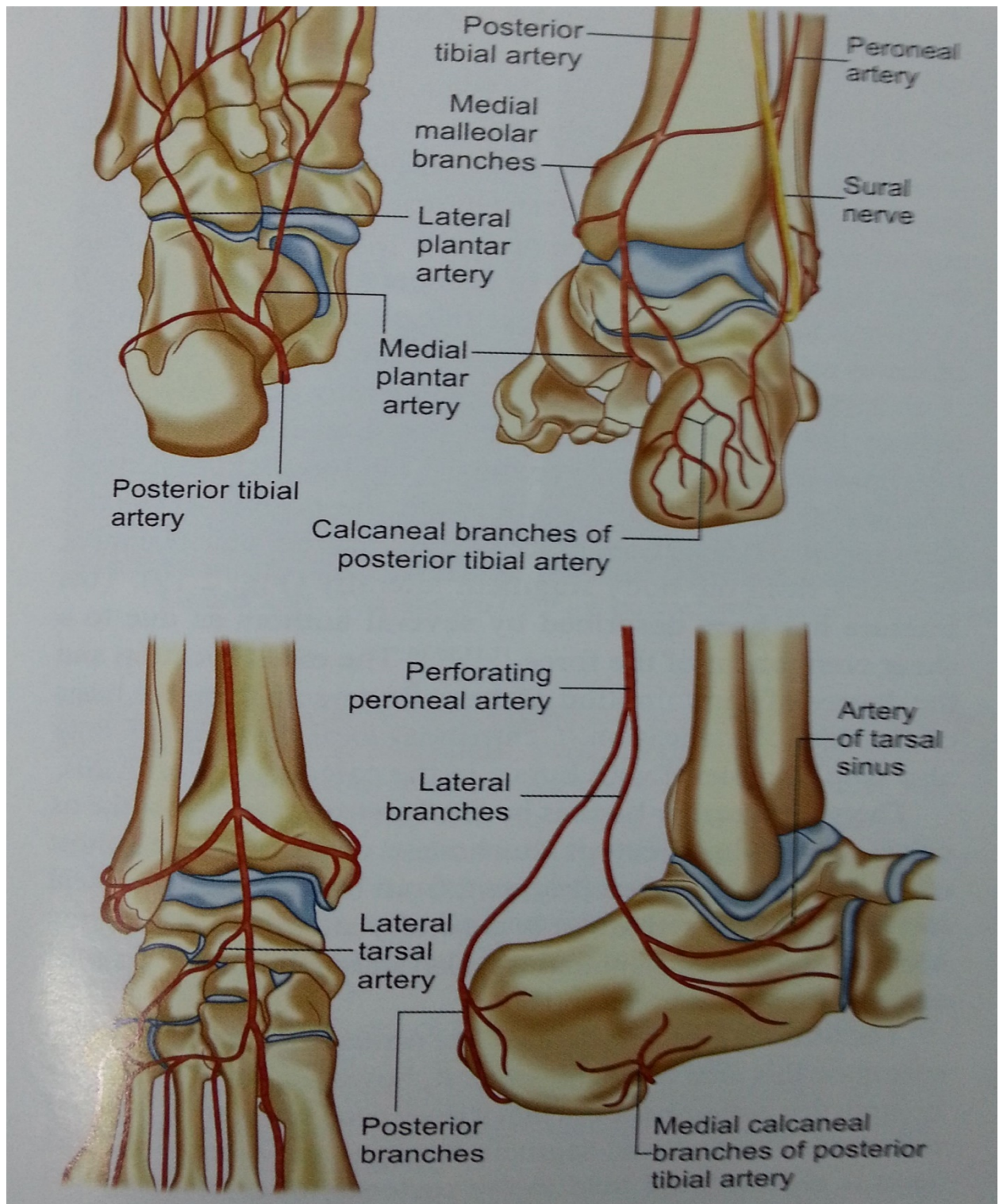

Fig 6. Blood supply of foot showing calcaneal supply

Avascular necrosis of the calcaneum is rare compared to that of the talus due to profuse muscular, tendinous, ligamentous attachments.

Vascular anastomosis from

1. Posterior tibial artery gives branches to medial and lateral plantar arteries.
2. Anterior tibial artery gives branches to medial and lateral malleolar arteries.
3. Perforating branch of the peroneal artery.

NERVE SUPPLY

The branches of tibial, sural and deep peroneal nerves innervates the calcaneum⁶.

OSSIFICATION

Calcaneum ossifies from one primary during the third month of intrauterine life. One secondary center which appears at six to eight years ,at 14- 16 years secondary centre fuses⁶.

MECHANISM OF INJURY

Calcaneal fractures with intraarticular involvement and displacement can occur due to high velocity injury which usually is due to fall from height. In this mode of injury the patient's weight is concentrated on the heels on axial loading. Other mode of injuries like high velocity injuries are due to motor vehicle accidents. Axial load injuries are associated with spine and pelvic injuries. The pattern of comminution and the location of the fracture lines are dependant on the position of foot at the time of impact, the forces of impact and bone quality.

According to Carl et al two primary fracture lines were consistently observed. One line divided the calcaneum to medial and lateral portion. The other fracture line divided the calcaneum into anterior and posterior portions, starting laterally from angle of Gissane running medially. These two fracture lines resulted in a variety of tongue and joint depression type fractures

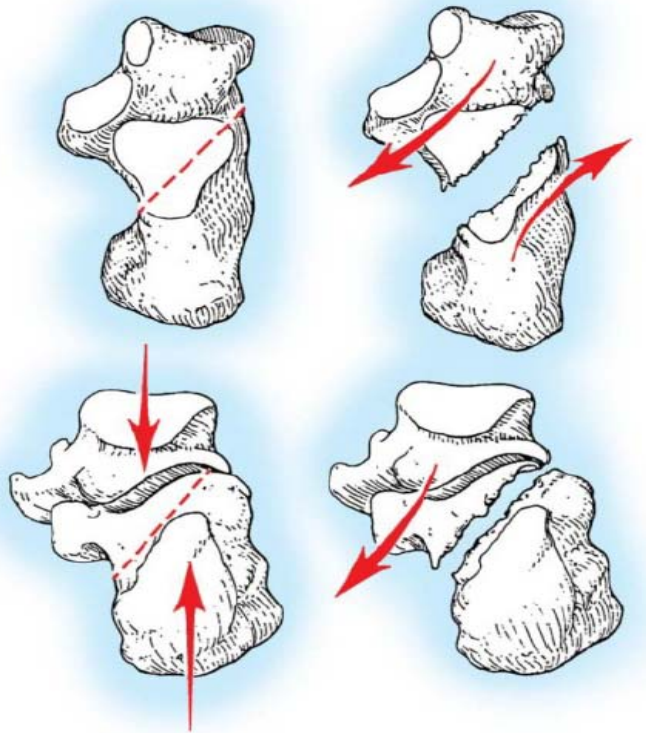

Fig 7.1: The primary fracture line.

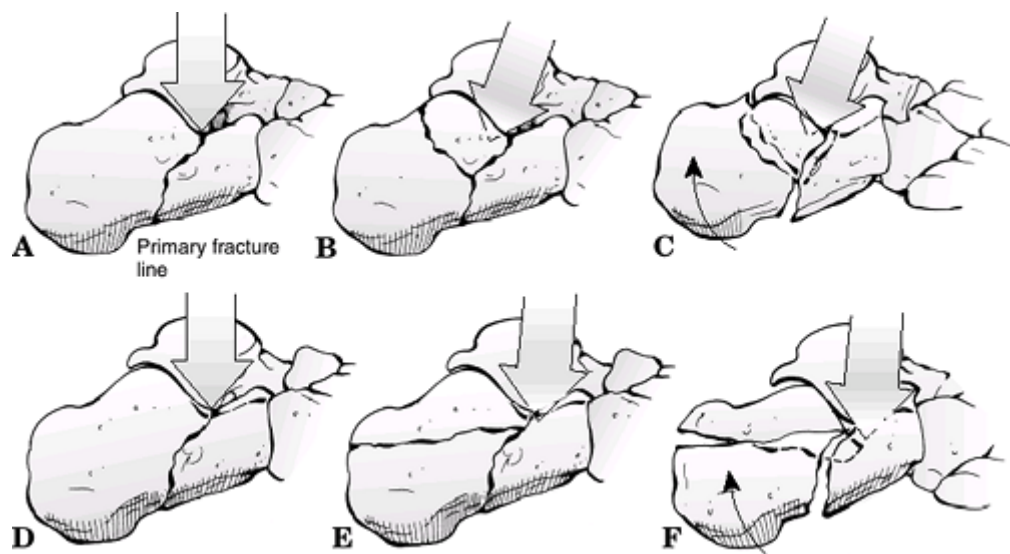

Fig 7.2: Mechanism Of Injury. A-C Joint depression type. D-F Tongue type

CLASSIFICATION

Calcaneal fractures initially classification based on conventional radiographs but posed difficulties in planning treatment. Nowadays CT based classifications, treatment has improved.

ESSEX-LOPRESETI (1952)

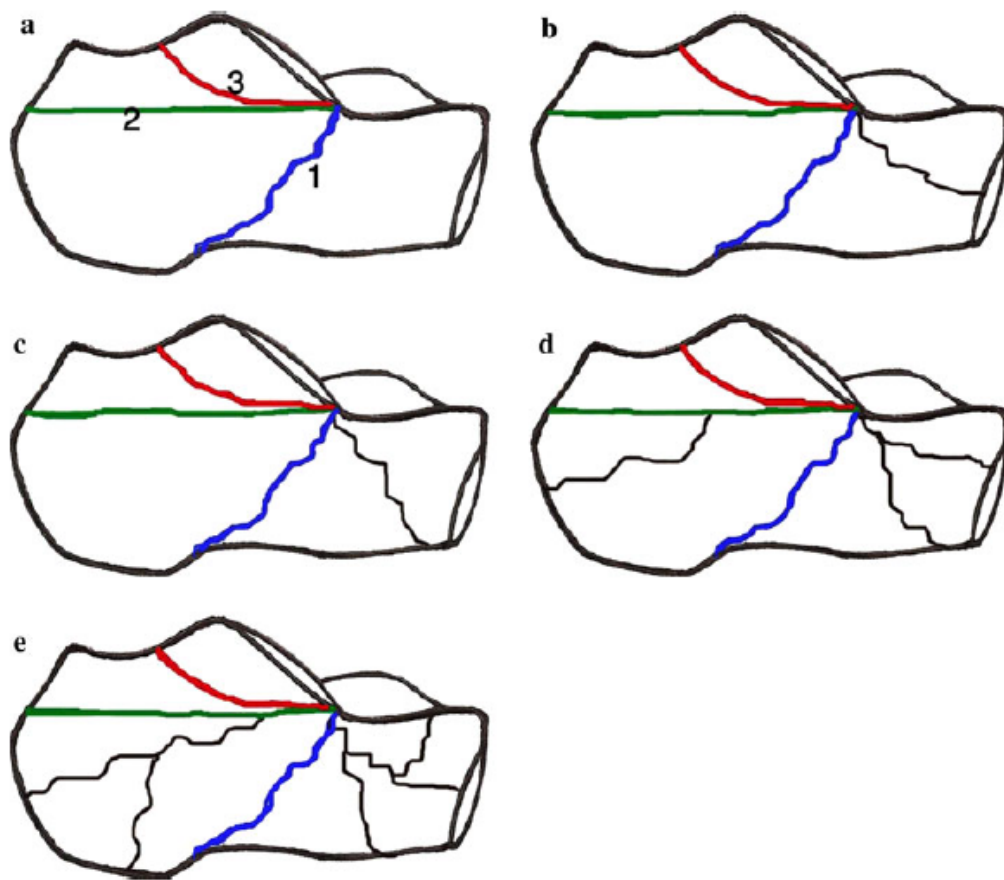

Fig 8: Essex- Lopresti Classification. Line 1 represents primary shear fracture, Line 2 –secondary compression fracture giving the tongue fragment, Line 3- secondary compression fracture of the joint depression type.

TONGUE TYPE FRACTURE: the articular fragment remain attached to the tuberosity fragment.

JOINT DEPRESSION TYPE: The articular fragment was separate from the adjacent tuberosity.

SHOEUR AND REMY (1975) : based on the number of articular bony fragments.

FIRST DEGREE: undisplaced shear type fractures with separation of joint surfaces .

SECOND DEGREE: includes secondary fracture lines and a minimum of three fragments , of which two should include the articular surface.

THIRD DEGREE: Highly communitated fractures.

CROSBY AND FITZGIBBONS

TYPE I –Undisplaced

TYPE II - Displaced

TYPE III - Communitated

SANDERS (CT Based)

This classification refers to intra-articular fractures and was developed in 1993 after following 120 patients for a minimum of 1 year. It utilizes the axial and coronal hindfoot CT cuts. The planes of reconstruction are the semicoronal(perpendicular to posterior facet) and the axial (parallel to the sole of foot). The cut showing the widest part of the undersurface of the posterior facet of the talus is taken into consideration and this is divided into three equal columns by two lines (A & B). Another line C that is drawn from the medial edge of the posterior facet of the talus, divides the corresponding calcaneus from the sustentaculum. Thus the entire calcaneus is divided into four segments : lateral, central, medial and sustentaculum segments. Four types of fractures are then described according to the number and location of the fracture fragments(fig 9).

TYPE I– Undisplaced fractures with less than 2mm displacement regardless of fracture lines

TYPE II- Two part fractures of the posterior facet. Based on the location of the primary fracture line.It is further divided into three types IIA, IIB, IIC.

TYPE III- Three part fractures of the posterior facet. Usually centrally depressed fragment further its divided into three types based on the primary fracture line. Types IIIAB, IIIAC, IIIBC.

TYPE IV – Highly comminuted 4 parts articular fragment. Often had more than four articular fragments

Universally Sander classification is most commonly used. In our study we have followed sanders for planning our treatment.

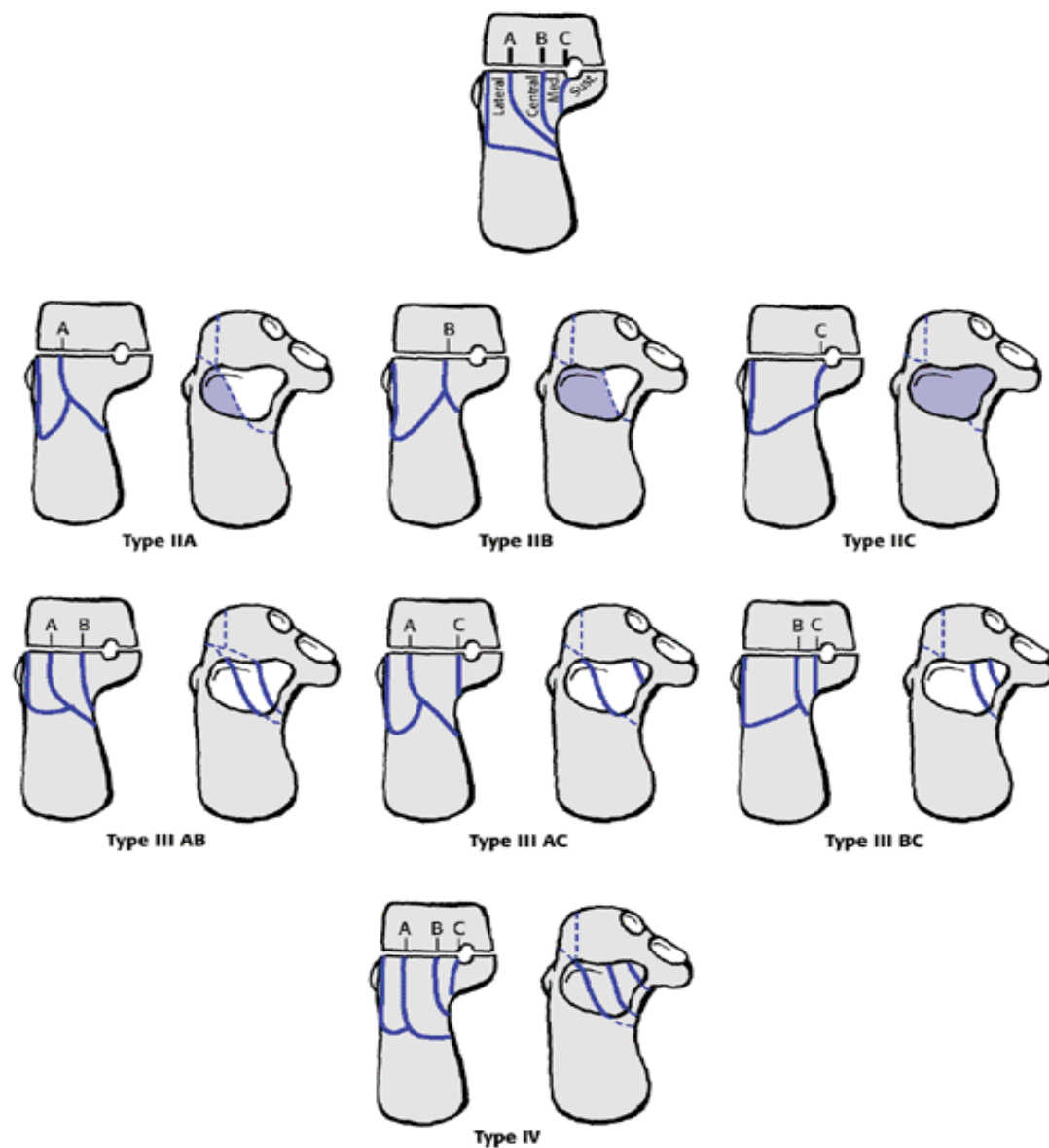

Fig9: Sander's classification.

RADIOLOGICAL ANATOMY

Calcaneum is an important bone as it transmits the body weight to the ground and also helping the calf muscle action by creating a strong lever. Traction trabeculae extending from the inferior cortex of calcaneum converges over the compression trabeculae supporting the posterior and anterior articular facets.

The area under the thalamic segment of the bone with relatively sparse trabeculae called neutral triangle (refer fig 10). This area is considered to be of little significance in the pathological anatomy of fractures. But when the posterior subtalar joint is depressed the vacuous neutral triangle might fail to support the articular surface even after it has been elevated to its original state. The adjuvant is in favour of grafting in the region in the depressing fractures affecting this area.

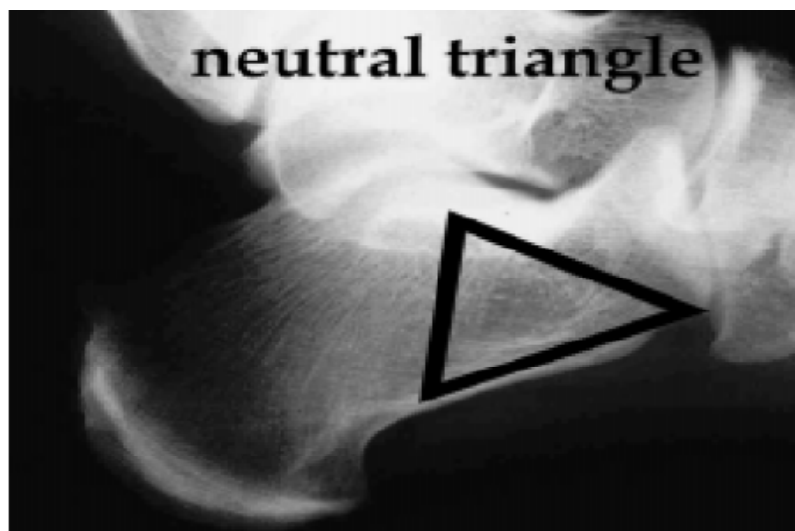

Fig 10: The Neutral Triangle

Lateral view of the radiograph of the calcaneum is used to identify two important angles one is bohler angle otherwise called tuber angle of bohler(refer fig 11) usually between 20 to 40 degree, formed by two lines first line starts from the highest point on the anterior process of the calcaneum to highest point on the posterior facet. The second lines tangential to the superior edge of the tuberosity. Decreases in this angle it indicates the weight bearing surface of the calcaneum has collapsed and shifting the body weight anteriorly

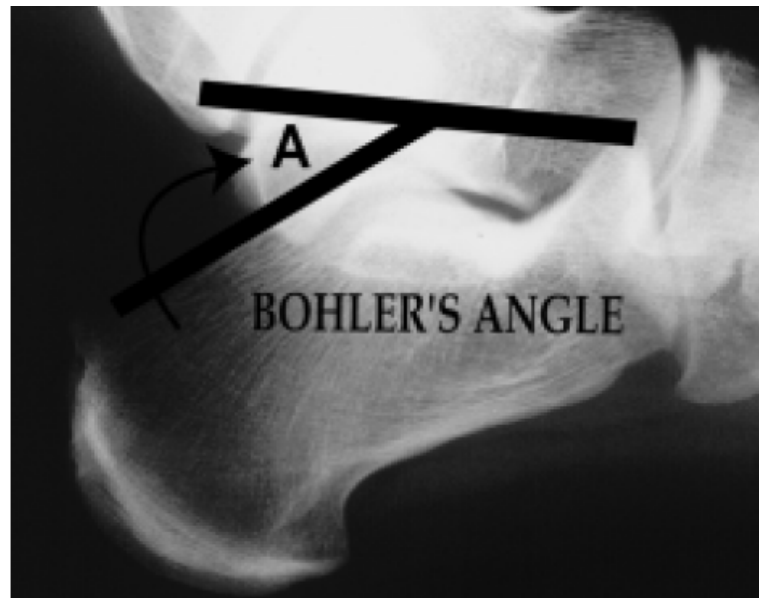

Fig 11: Bohler's angle.

Second angle, cruciate angle of gissane (refer fig 12) is seen directly inferior to the lateral process of the talus it is represented by two strong cortical struts that extend laterally and form an obtuse angle. The first strut extend along the lateral border of the posterior facet, the second extends anteriorly to the beak of the calcaneum. Normal gissane angle 90 to 110 degree.



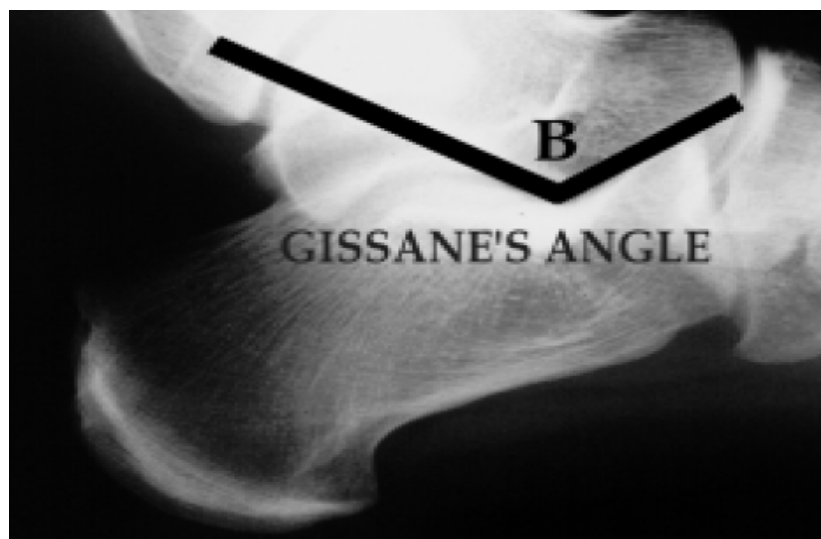

Fig 12: The Gissane's Angle.

McLaughlin pointed out that reduction or reversal of this angle indicates only the degree of the proximal displacement of the tuberosity and therefore the angle can be decreased in both the extraarticular, intraarticular fractures thus limiting its usefulness.

RADIOGRAPHIC EVALUATION:

The initial evaluation of the fracture should be done with plain radiographs. This includes anteroposterior, lateral and Harris axial views. If articular involvement is diagnosed CT scanning should be performed. Many special radiographic views like Mortise view, Broden view and Anthonson's oblique view were described.

The lateral view confirms the diagnosis and classifies fractures according to Essex-Lopresti into joint depression type or tongue type.

The Harris axial view of the heel visualizes the joint surface, loss of height, increase in width and angulation of the tuberosity fragment. Axial view is taken with ankle dorsiflexed by means of a bandage held by the patient and the x-ray tube tilted 45 degrees from the foot with its axis parallel to the posterior compartment of the joint.

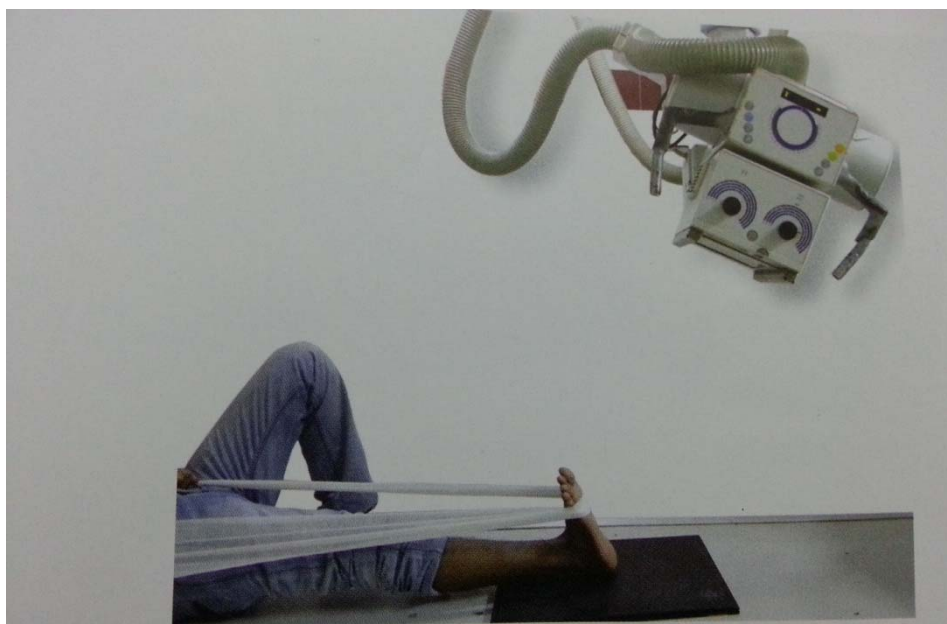

Fig 13 –Axial Harris view



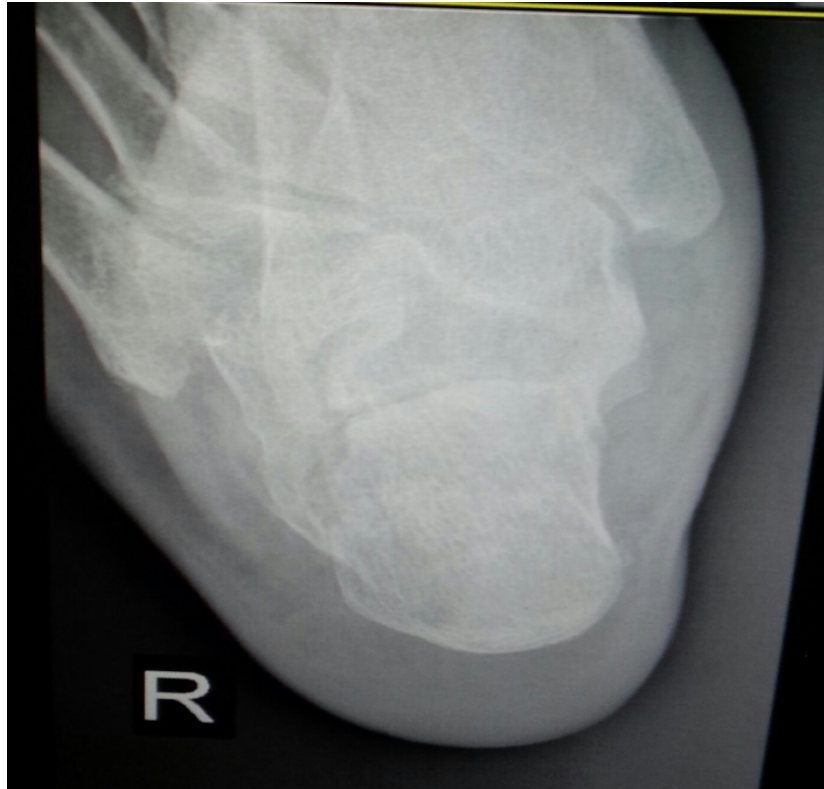

Fig 14 – AXIAL VIEW

Broden's view is a reproducible means of demonstrating the posterior facet on radiographs. It is obtained with foot in neutral position and leg internally rotated 30-40 degrees. The x-ray beam is centered over the lateral malleolus and radiographs made with the tube angled 40,30,20,10 degrees cephalad. The 10 degree view shows the posterior portion of the facet and 40 degrees shows the anterior portion. Intraoperative fluoroscopic visualization of Broden projection is helpful in verifying the reduction of posterior facet.



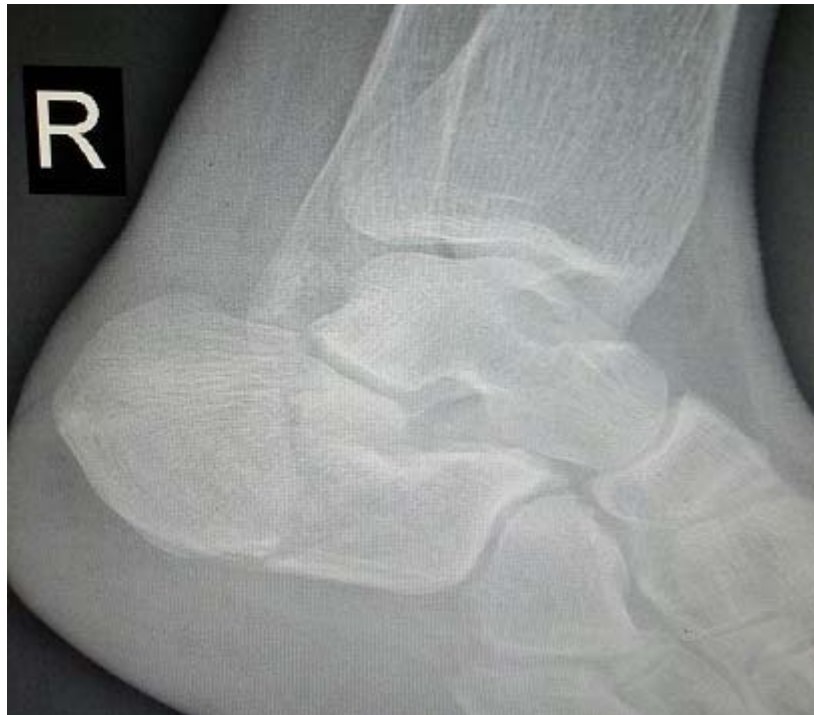

Fig 16.BRODEN'S VIEW - 10⁰



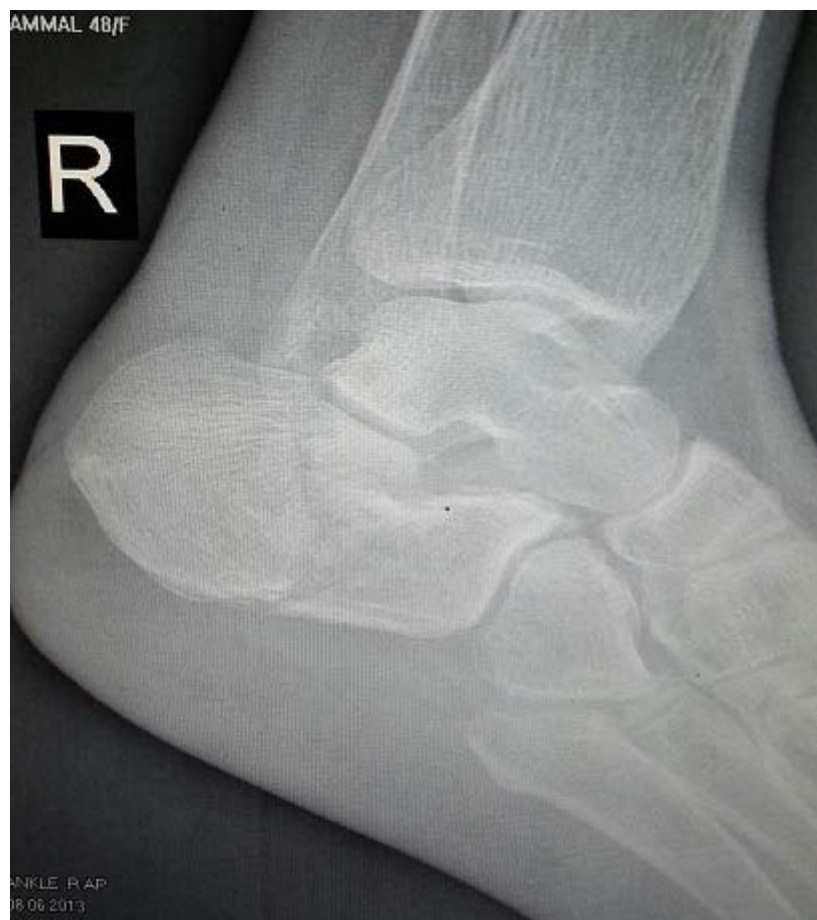

Fig 17.BRODEN'S VIEW- 20⁰



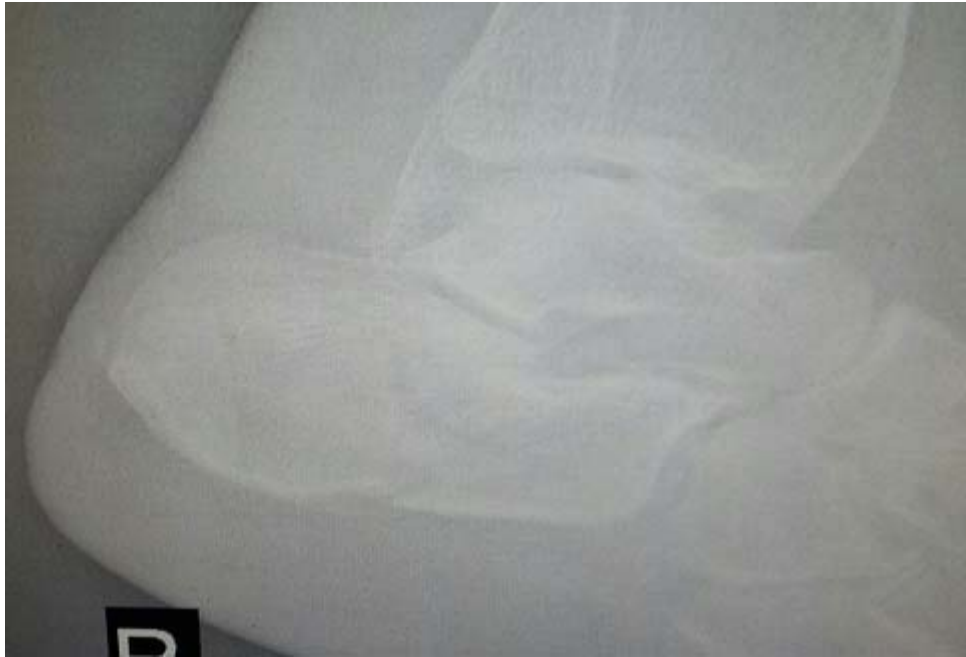

Fig 18.BRODEN'S VIEW- 40°

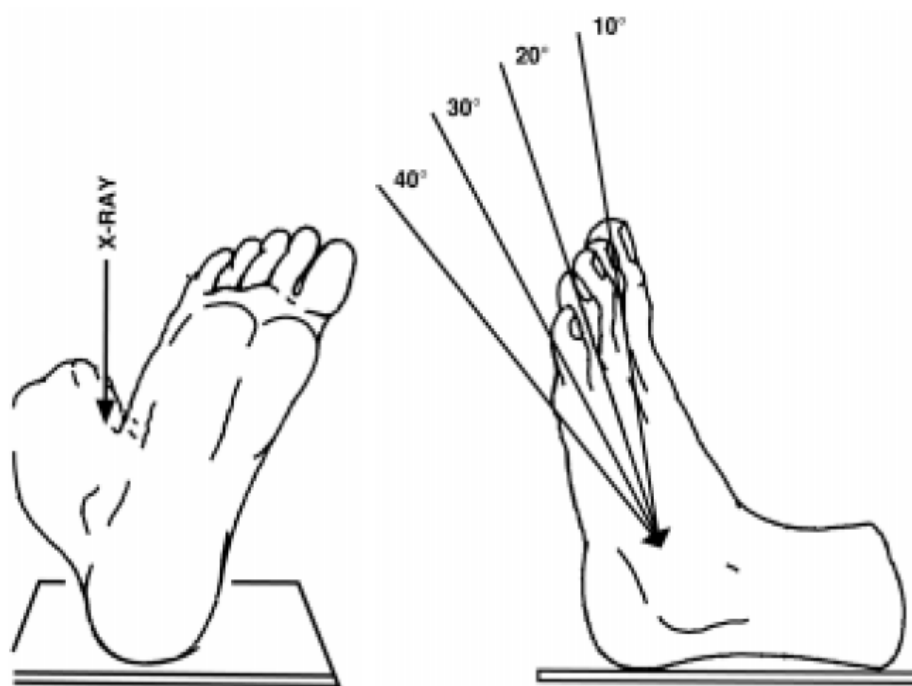

Fig 19: Broden's view

CT SCAN

CT scanning provides excellent information regarding the number of fractures on the posterior facet and its location. It offers data for diagnosis, classification and treatment. CT images (Fig 20,21) should be obtained in the axial, 30 degree semicoronal, and sagittal planes with three-dimensional reconstruction.

Axial views gives information about calcaneocuboid joint, the anteroinferior aspect of the posterior facet, and the sustentaculum. Coronal views shows the posterior facet, sustentaculum, shape of the heel overall. Sagittal views shows the posterior facet, the calcaneal tuberosity and the anterior process. Though three dimensional CT scanning is an interesting modality the definition of articular surface is not sufficient for pre-operative planning.

CT evaluation has allowed classification systems to offer prognostic significance. By reducing the need for multiple views of the heel, it reduces the radiation dose and discomfort to the patient.

In our series we have used the anteroposterior, lateral and Harris axial views along with CT imaging for classification and preoperative planning.



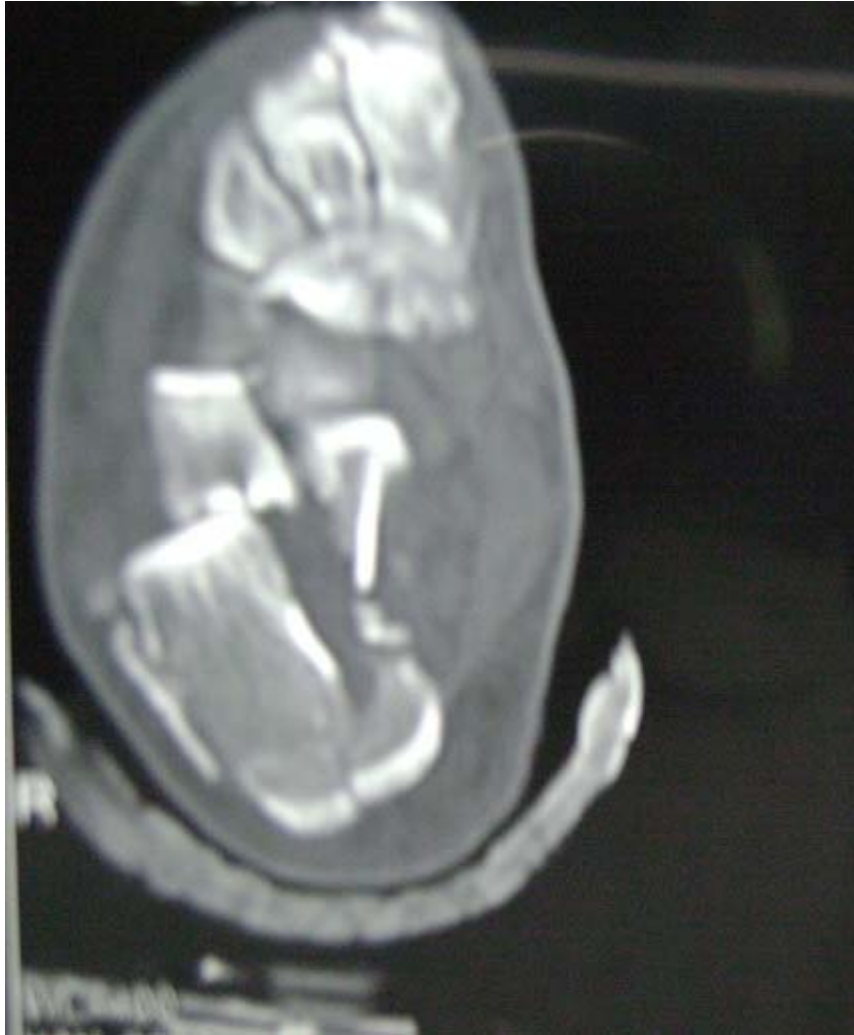

Fig 20.CT-INTRAARTICULAR FRACTURE.



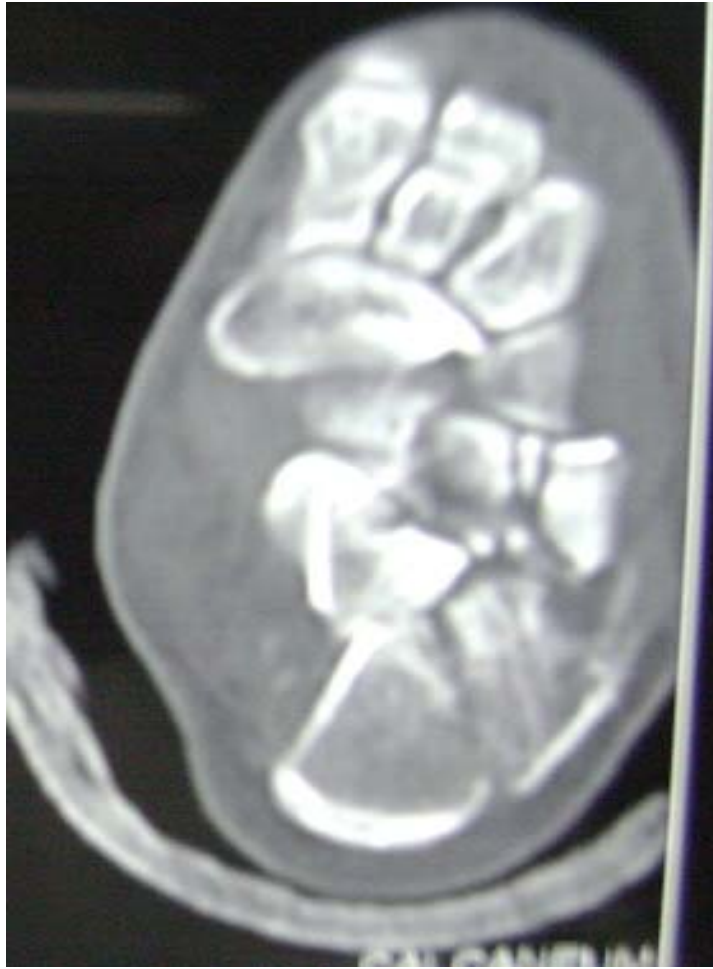

Fig 21.COMMUNITED FRACTURE.

TREATMENT OPTIONS

CONSERVATIVE TREATMENT

SURGICAL MANAGEMENT

A. CONSERVATIVE TREATMENT

INDICATIONS:

1. Undisplaced or minimally displaced extraarticular fractures
2. Undisplaced intraarticular fractures.
3. Anterior process fractures with less than 25% involvement of the calcaneocuboid articulation.
4. Fracture in patients with other comorbid conditions which are prohibiting the surgery.
5. Elderly patients who are household ambulator
6. Chronic smokers, uncontrolled diabetes and peripheral vascular diseases.

The nonoperative treatment consists of initial rest, ice, compression, elevation regime followed by a supportive splint. After the swelling subside the prefabricated fracture boot, with the ankle locked in the neutral flexion to prevent the equinus contracture. Apply the elastic compression stocking to minimise the dependant edema. Early subtalar and ankle joint range of motion exercise are initiated. Weight bearing restriction are maintained for upto 10 to 12 weeks until radiographic union is confirmed. After three months gradual progressing weight bearing is started as tolerated.

A. SURGICAL MANAGEMENT:

1. Minimally invasive technique
2. Open reduction internal fixation with plate osteosynthesis
3. Ligamentotaxis
4. Primary arthrodesis

1. MINIMALLY INVASIVE METHOD

INDICATION :

- a. Communitted fracture or impending soft tissue compromise
- b. Peripheral vascular disease.
- c. Heavy smoker
- d. Uncontrolled diabetes

IMPLANT :

- a. K-wire
- b. Cancellous screw

TECHNIQUE

Small incision over the fracture fragments, reduced by Essex-Lopressti manoeuvre, this manoeuvre entails indirect reduction of the fracture by leveraging with a K-wire/ Steinman pin or a Schantz screw inserted into the posterior tuberosity fragment like a joystick. The manoeuvre has its role in tongue type fractures, particularly , Sander's type IIC, in which this fragments contains the whole posterior facet, displaced in

entirely. However , it can also be used in type IIB as well as more complex fractures, with or without other maneuver.

ADVANTAGE

- a. Postoperative wound complication is less.
- b. Tongue type fractures can be managed.

DISADVANTAGE

- a. In case of communitied fractures, subtalar congruity couldnot be obtained.

2. PLATE OSTEOSYNTHESIS

Open reduction internal fixation with plate osteosynthesis is the standard operative treatment for intraarticular calcaneal fractures.

APPROACH: Extensile Lateral Approach

Advantage of the approach is excellent exposure of the subtalar joint and anatomical reduction of the fracture fragment under vision.

IMPLANT :

- A. Nonlocking compression plate with 3.5mm cancellous screw
- B. Locking compression plate with locking compression screw

These can also be used :-

- a. One third tubular plate
- b. Cervical h plate
- c. 3.5mm recon plate
- d. Recon y plate
- e. Tentacle calcaneal plate

ADVANTAGE

- a. Early mobilization
- b. Prevent the post operative collapse

3. LIGAMENTOTAXIS

Reduced fracture fragments by FORGON principles of ligamentotaxis.

Skeletal traction over the three bony points(tuberosity of calcaneum, talus and cuboid)

Under fluoroscopy control depress the fracture fragments elevated percutaneously by k wires and fixed with lag screw.

ADVANTAGE

- a. Re-establishing the calcaneal morphology
- b. Talocalcaneal relationship resulting in restoration of ankle and transverse dorsal joint range of motion

4. PRIMARY ARTHRODESIS

Only indication is Sander's Type IV fractures

TECHNIQUE

Posterior facet is denuded of its cartilage in both the surface after adequate reduction of the calcaneal tuberosity and joint surface, then the graft is placed. The fusion is stabilized by 6.5mm cancellous screw, screw directed from axially through the OsCalcis into talar dome. Upto three months nonweight bearing walking.

BONE GRAFTS AND SUBSTITUTES

Pioneer of the bone graft in calcaneal fractures **PALMER**.

Graft is being used to fill the defect and maintain the neutral angle with rotation even upto 90 degree relation to the subtalar joint when axial load depress the posterior facet.

120 cases operated by Sander's Et al¹⁷ without grafting not even single case developed in postoperative collapse. Overall the decision to use bone grafts and substitutes based on the

- a. Patient status
- b. Functional needs
- c. Fracture pattern
- d. Type of fixation
- e. Available materials

TIME OF SURGERY

The most commonly accepted course is to wait until the swelling resolves and the blisters are reepithelized before proceeding with the surgery.

The great deal of swelling of foot and ankle with blistering of skin. Soft tissue damage aggravated by surgery and a difficult postoperative wound closure due to skin edema, so increase the risk of skin necrosis and infection. These are the factors, operative treatment undertaken within three weeks of fracture within early consolidation, if after 3 weeks fracture fragment reduction will be difficult.

Resolve of the swelling is marked by the “ **WRINKLETEST** “ it presents as skin wrinkles over the lateral aspect of foot and ankle with dorsiflexion and eversion.



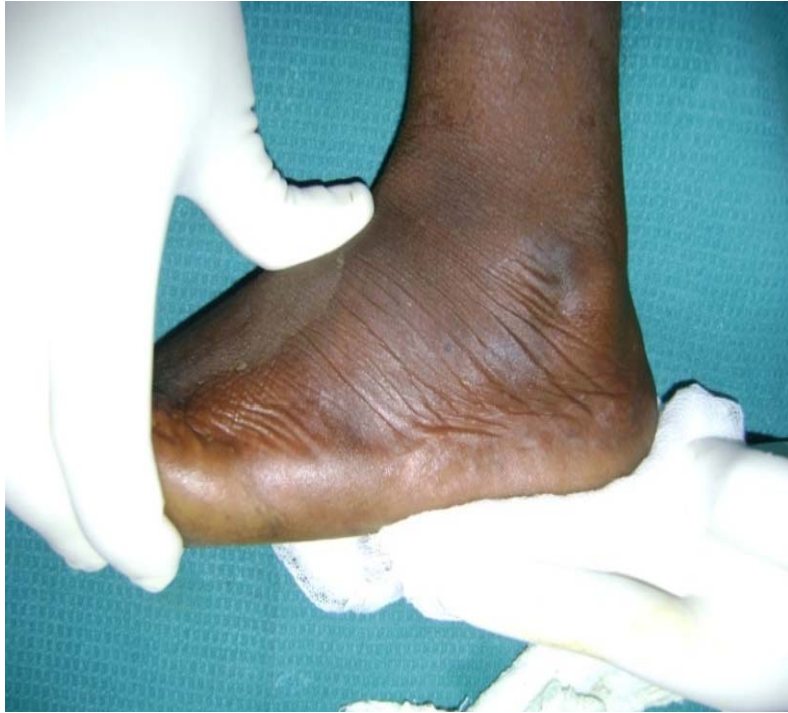

Fig 22: The Wrinkle Test

VARIOUS SURGICAL APPROACHES⁹

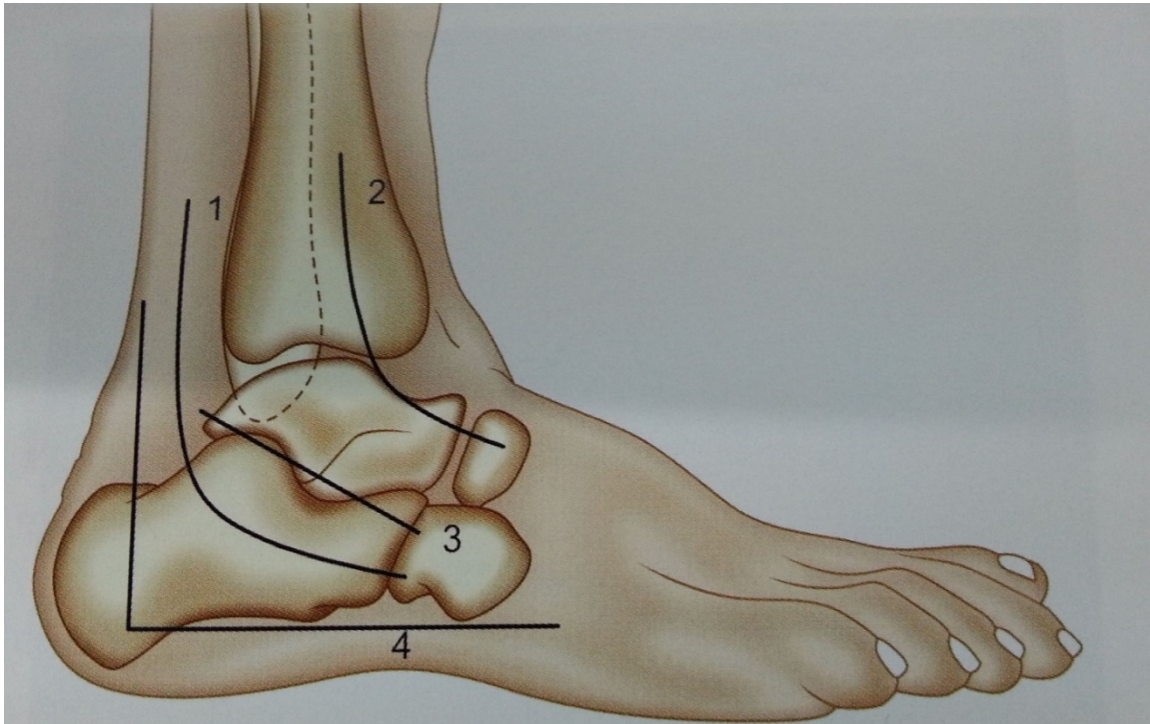

Fig 23 Extensile Lateral approach Vs Sinus Tarsi approach

1- Sural nerve, 2- superficial peroneal nerve, 3- sinus tarsi approach, 4- extensile lateral approach

CALCANEAL OPERATIVE APPROACHES

1. The Palmer approach
2. Sinus tarsi approach
3. Small lateral approach
4. Extensile sinus tarsi approach
5. Geel and Flemister approach
6. Posterior plantar approach
7. Straight lateral subtalar approach
8. Extended lateral transcalcaneal approach
9. Sustentaculum approach
10. Medial approach
11. Carr's modification of medial approach
12. Gallie's approach
13. Cincinnati University approach
14. Combined medial and lateral approach
15. Ollier approach

EXTENSILE LATERAL APPROACH

Described by **FERNANDEZ**

Standard approach for surgical fixation of displaced intraarticular calcaneal fractures.

It provides excellent exposure to subtalar joint, anterior process, lateral wall and calcaneal tuberosity. Adequate visualisation of these structures facilitates the anatomic reduction of articular surface and the restoration of normal calcaneal morphology.

These are the primary goal of surgical treatment

LOCKING COMPRESSION PLATE

With the advent of locking plate concept by Wagner and A.O group, the concept was extended for use in foot and ankle. The plate is applied through the lateral extensile approach and fragment screw provide bicortical and (or) unicortical fixation. The threaded locking holes offer a fixed angle construct to buttress the articular surfaces of the calcaneum and permit multiple points of fixation to buttress small fragments. The locking holes provide 15 degree of angulation when using 2.7 mm cortical screws and 5 degree of angulation when using 3.5 mm cortical system. This locking calcaneal plate is side specific, made of titanium and comes in two sizes of 69mm and 76mm variation of this concept have been marketed by different implant manufactures. The calcaneal locking plate seems to fulfil all the requisites desired in calcaneal fracture fixation. It has specific proven

advantages with better hold in bone, lower profile, versatility in screw placement, avoiding or minimizing the need for graft or bone substitutes and allowing for earlier weight bearing. This is evidenced by the study of Race et al¹⁹.

COMPLICATIONS

Divided into early complications and late complications

EARLY COMPLICATIONS

1. Primary healing with superficial wound infection
2. Deep wound complication with osteomyelitis
3. Compartment syndrome
4. Sural nerve injury
5. Implant related

LATE COMPLICATIONS

1. Arthritis
2. Malunion
3. Nonunion
4. Nonreduction in tuberosity
5. Heel exostosis
6. Reflex sympathetic dystrophy

WOUND INFECTION

Superficial wound infection is the most common complication. Treated with conservatively using saline dressing and oral antibiotic.

In cases of deep infection repeated wound debridement is tried and free tissue transfer is attempted if needed. Implant removal in case of diffuse osteomyelitis is present.

SURAL NERVE INJURY

Operative treatment associated with nerve injury mostly with sural nerve presents with neuroma or loss of sensation in the affected region. But in extensile lateral approach this would be avoided.

COMPARTMENT SYNDROME

The literature document an incident 1-17% of patients who develop compartment syndrome following calcaneal fracture. But Indian literature does not report cases of compartment syndrome after calcaneal fractures⁹.

ARTHRITIS

Subtalar arthritis is the most common form of arthritis seen in calcaneal fractures. Calcaneocuboid joint arthritis can also occur in calcaneal fractures.

It was diagnosed by intrarticular injection of local anaesthetics which relieves the pain.

Treatment conservative measures like footwear modification, NSAIDs, walking aids. If these measures are not relieving the pain, subtalar arthrodesis is next line of management.

MALREDUCION OF TUBEROSITY

Malposition can occur in both locking compression plate and nonlocking compression plate resulting in varus angulation of hindfoot. When the patient stands on toes the fibular fragment become more pronounced and the treatment consists of lateral shoe wedges or corrective osteotomy.

HEEL EXOSTOSIS

Plantar aspect of the heel develop painful bony prominence due to fracture healing. Treatment consist of the use of heel pads or operative removal. In 1921 COTTON first described the operative management of heel exostosis by avoiding a plantar incision⁷.

REFLEX SYMPATHETIC DYSTROPHY (COMPLEX REGIONAL PAIN SYNDROME)

There is two types **CRPS Type I** – not limited to the single peripheral nerve distribution, but associated with edema, changes in the skin blood flow.

CRPSType II – more commonly associated with open surgery or open injury in lateral side affecting sural nerve⁹. In case of medial side injuries tibial nerve is affected. Diagnosis is based mainly on clinical examination.

Treatment – physiotherapy, analgesics, antidepressant, sympathetic blockade.

CALCANEAL MALUNION

In 1921, **COTTON** identified calcaneal malunion in heel. This malunion would produce lateral wall abutment, peroneal impingement and heel malalignment⁷. In case of heel malalignment extraarticular osteotomy is done giving good results.

CLASSIFICATION OF CALCANEAL MALUNION (STEPHEN'S AND SANDER'S CLASSIFICATION)⁹

TypeI – Large lateral wall exostosis with or without marginal subtalar arthrosis.

TypeII – Lateral wall exostosis combined with subtalar arthritis involving the whole of subtalar joint.

TypeIII- Type II + Malpositioned heel either in varus or valgus.

TYPE I	PERONEAL TENOLYSIS, LATERAL EXOSTECTOMY
TYPE II	TENOLYSIS, EXOSTECTOMY,SUBTALAR ARTHRODESIS
TYPE III	ABOVE MEASURES WITH ADDITIONAL OSTEOTOMY OF THE CALCANEAL BODY.



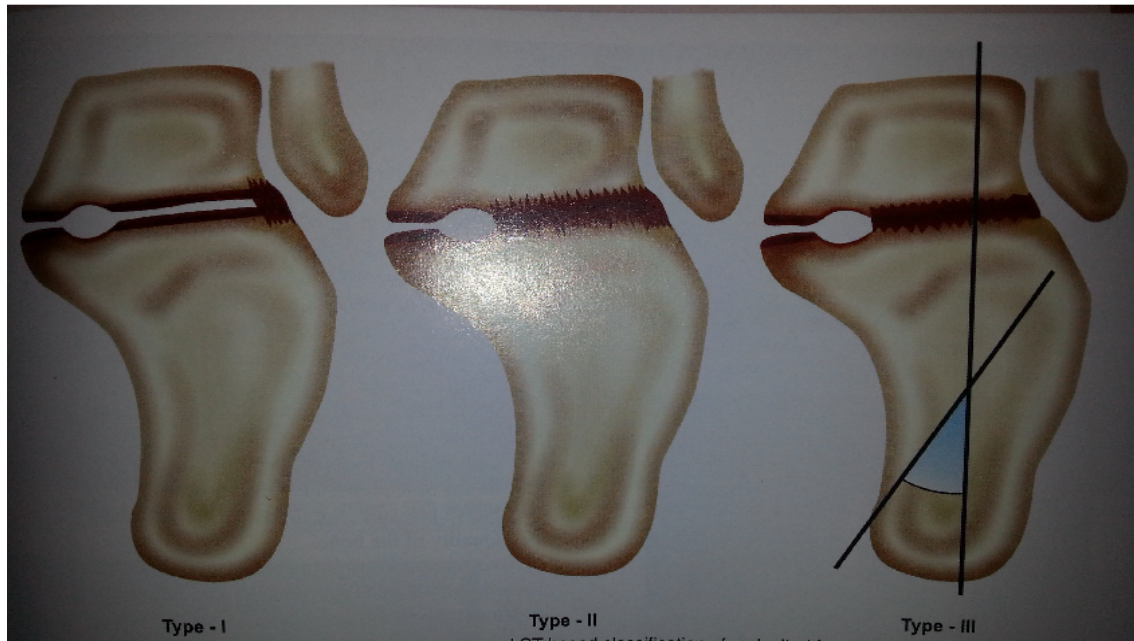

Scanned by CamScanner

Fig 24: Stephens and Sanders classification of calcaneal Malunion

MATERIALS AND METHODS

In our institution 20 patients with 23 fractures with displaced intra-articular calcaneal fractures were selected for this prospective study. The study period is from July 2012 to July 2014. Out of these patients 3 patients had bilateral intra-articular calcaneal fractures. 17 fractures occurred in men and 3 fractures occurred in women.

10 patients were treated with Locking Compression Plate and 10 patients were treated with non-locking compression plate based on our inclusion and exclusion criteria .Only sanders II, III, and IV part fractures were included in the study.

MODE OF INJURY:

Fall from height : 11

Road traffic accidents : 9

ASSOCIATED INJURIES:

Out of 20 patients 5 patients had associated injuries, 3 patients had spine injuries without neurological deficit. one patient had Intertrochantric fracture another patient had subtrochantric fracture.

The locking compression plate group had 3 cases associated with other injuries. one case a fracture subtrochanter Seinsheimer's classification type IIB for whom Proximal Femoral Nail was performed and 2 cases of

spine fractures one being a D12 anterior wedge compression fracture and other L2 wedge compression fracture, both patients without neurological deficit.

The NonLocking Compression plate group had 2 associated injuries. Of these 1 patient had spine injuries (L1 Anterior Wedge Compression fracture) without neurological deficit. One patient had intertrochanteric fracture treated with Dynamic Hip Screw.

No other systemic injuries were associated with these fractures.

INCLUSION CRITERIA:

1. Age group between 20-60 years
2. Non diabetic or under strict glycemic control.
3. Sanders' type II-IV.
4. Closed fractures, compound fracture grade I.
5. Dislocated calcaneal fracture (posterior articular facet stepoff >2mm, significant shortening, loss of height, widening of calcaneum (decrease the Bohler's angle and increase the Gissane angle, valgus deviation >10 degree , varus deviation >5degree.)
6. Presenting within 3 weeks of injury.
7. If associated with other fractures.

EXCLUSION CRITERIA:

1. Age <20- >60 years.
2. Severe uncontrolled diabetes mellitus/severe medical problems/severe soft tissue injury.
3. Sander's type I
4. Grade II & III compound fracture
5. Associated vertebral fracture with neurological deficit.
6. Non-reducible dislocation of the calcaneum which needs subtalar arthrodesis.
7. >21 days of injury.

AGE AND SEX DISTRIBUTION:

10 patients were operated with Locking Compression Plate of which 9 were male and one female. The Non-locking compression plate group which consists of 8 patients, out of these 2 fractures occurred in female.

PRE-OPERATIVE ASSESSMENT:

All patients were evaluated using the Computerised Tomography (CT) method and classified using SANDERS classification.

X-RAYS:

1. Standard ANTEROPOSTERIOR AND LATERAL VIEWS

AXIAL VIEW{HARRIS VIEW}

CT : Axial and coronal views

ANTI-DEMA MEASURES like :-

- Elevation of Limb
- Posterior Plaster splint
- Antibiotics
- Anti-inflammatory drugs
- Daily dressing in cases of abrasion.

IMPLANTS REQUIRED:

1. Calcaneal Locking compression Plate with locking compression screw
(4mm cancellous locking compression screw)
2. Calcaneal nonlocking compression plate with 3.5mm cancellous screw.



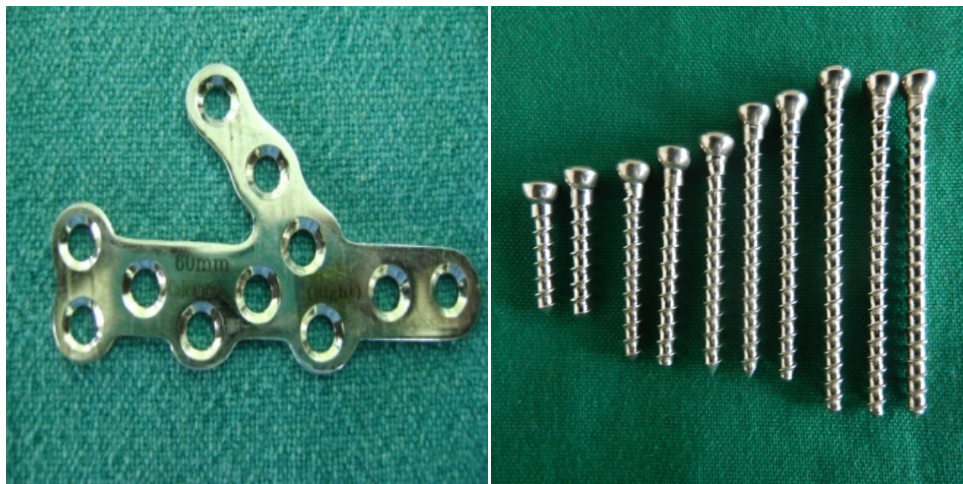

Fig 25a: Non-locking plates and 3.5mm cancellous screws.

Fig 25b: Locking plates and screws

BONE GRAFT SUBSTITUTES:

G Bone

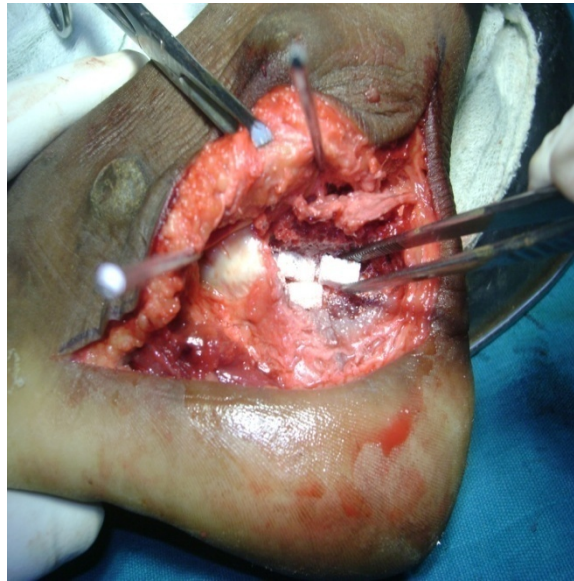

Fig26: Filling the void with 'G bone'.

Synthetic granules are of synthetic calcium hydroxyapatite in low crystalline form. It is a mixture of hydroxyapatite, tricalcium phosphate and other form of calcium such as calcium carbonate and bicalcium phosphate. The body absorbs it fast.

G-bone derived from bovine bone which has been sintered at a very high temperature of $+500^{\circ}\text{C}$. It does not carry any risk of transmission of diseases.

TIMING OF SURGERY:

All patients were operated within three weeks of injury, ranging from 10-19 days from the time of fracture, if the soft tissue condition was satisfactory. The mean duration was 14 days. In one patient, calcaneum was

operated 7 days later, after the fixation of intertrochanteric fracture. In another case subtrochanteric fracture was operated, PFN placed and after 6 days calcaneal fracture was treated.

ANAESTHESIA AND POSITION:

Surgery was done in standard radiolucent table with patient in lateral position . Spinal anaesthesia was used in all patients. Image intensifier was placed opposite to the surgical site for free movement. Pneumatic tourniquet inflated to 300 mm of Hg was used in all patients to minimize blood loss and to achieve a clear operative field for visualization of subtalar joint and accurate reduction of posterior facet.

SURGICAL TECHNIQUE:

An extensile lateral approach was used in all patients. The land marks are lateral malleolus, calcaneocuboid joint and base of fifth metatarsal. Incision made in a right angled fashion with the vertical limb started 4 cm above the lateral malleolus between fibula and tendoachilles and extended downwards till the skin colour between the lateral ankle and sole changed. The angle of incision should be obtuse to prevent skin necrosis. The horizontal limb is extended distally up to the calcaneo cuboid joint.(fig 27&28).

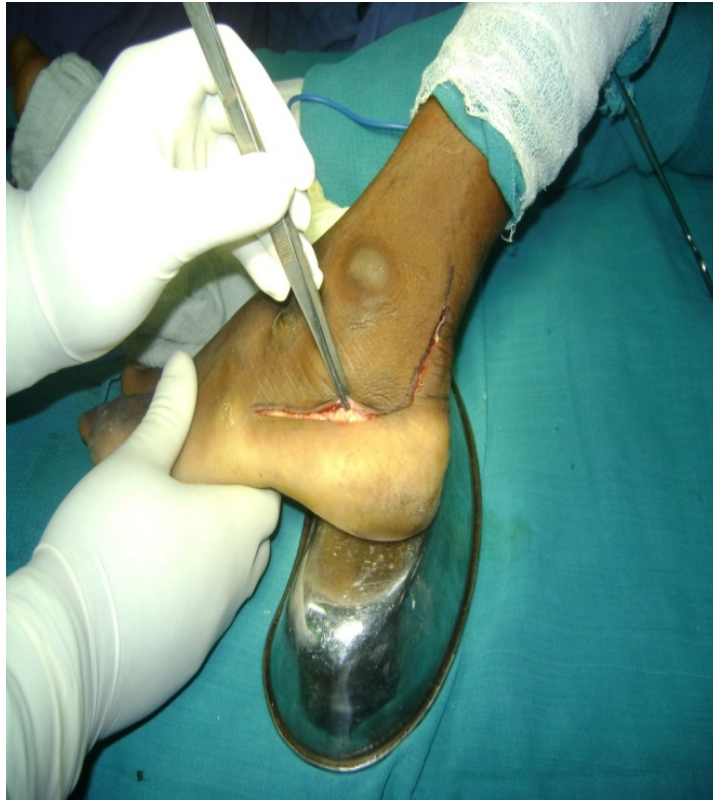

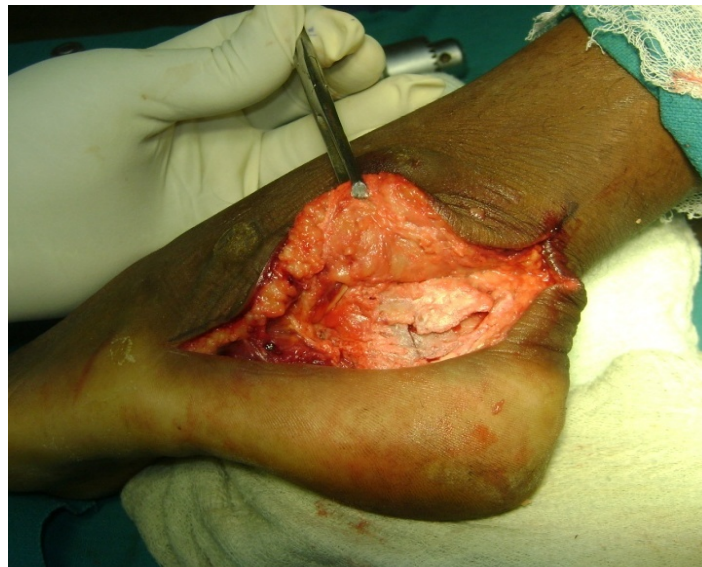

Fig 27 &28: Skin incision using extensile lateral approach.

The wound is then dissected deep onto the periosteum. Once the bone is reached over the lateral wall of the calcaneum, a full thickness flap is thus raised along with the periosteum by sharp dissection until subtalar joint is exposed.

The sural nerve lies approximately 1.5cm anterior to the insertion of Achilles tendon is cautiously retracted and raised along with the flap.

It crosses the line of incision at its proximal and distal part. Retractors should be avoided as it tears the skin from subcutaneous layer, which leads to postoperative skin necrosis.

The flap is retracted by means of two or three k wires placed either over talus, lateral malleolus and cuboid until the subtalar joint and calcaneocuboid is visualized (fig29). The peroneal tendons are dissected from the peroneal tubercle and subluxated over the lateral malleolus and held with k wire over lateral malleolus.



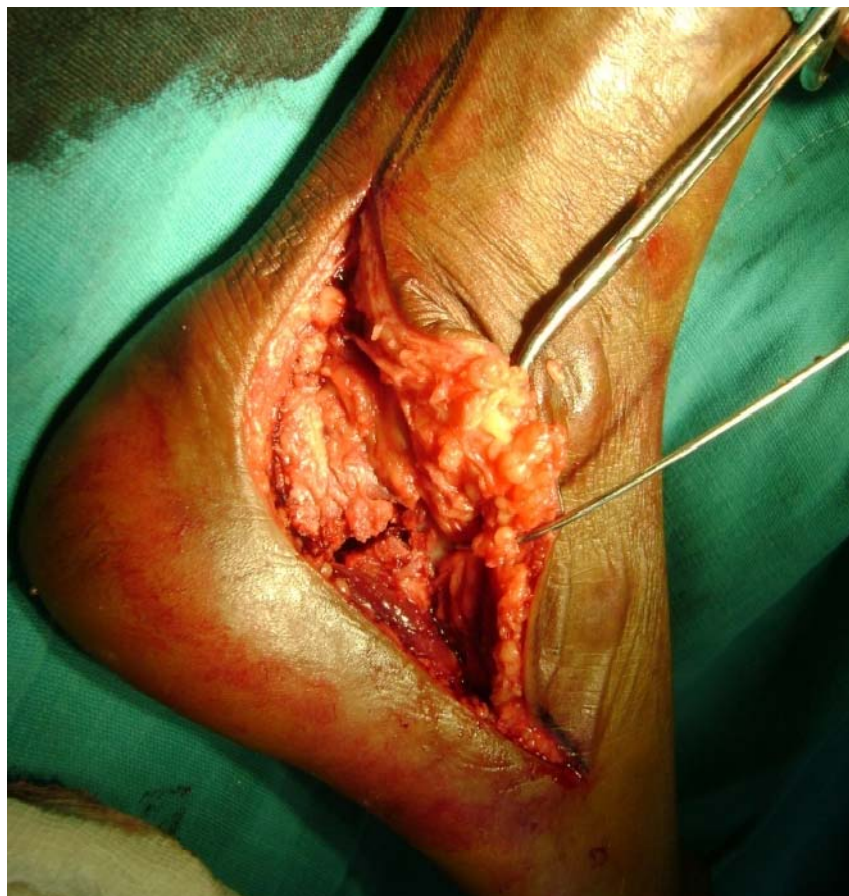

Fig 29: Retraction by k wires

REDUCTION TECHNIQUE:

The lateral wall of the calcaneum is elevated with a curved osteotome. The depressed posterior facet lies within the neutral triangle. The articular fragment is elevated by a small periosteal elevator or by an osteotome (fig 30 & 31).

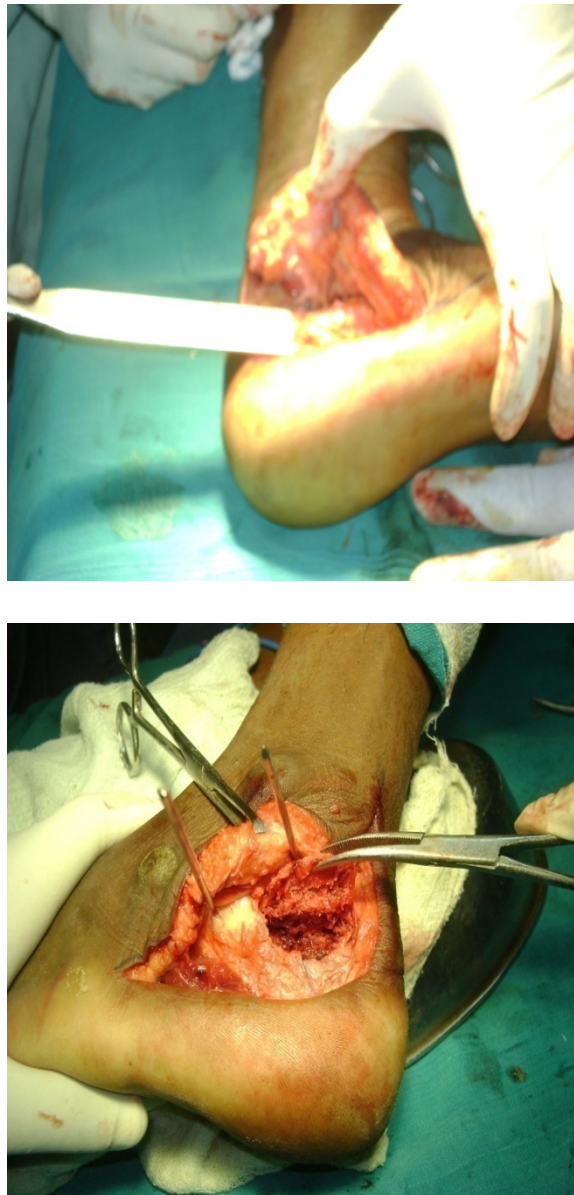

Fig30&31: lateral wall opened by a curved osteotome.

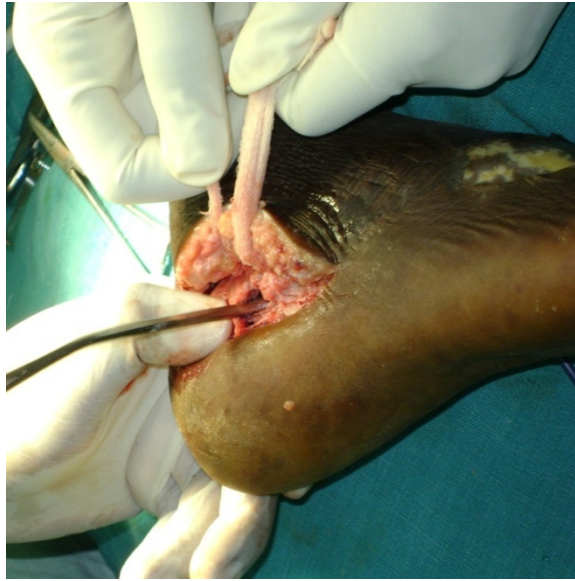

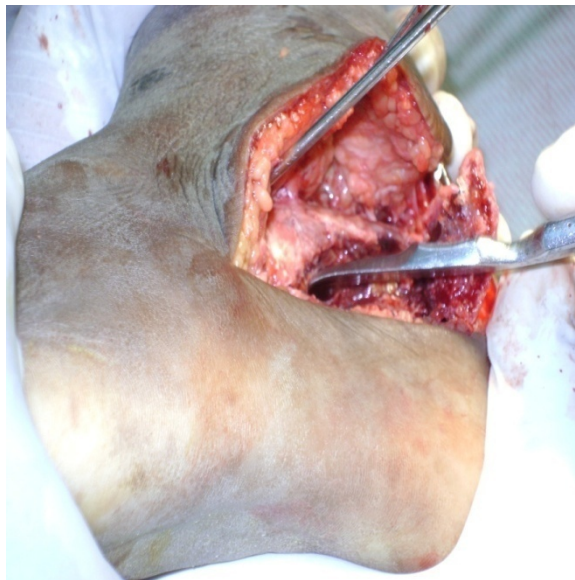

Fig 32 & 33: Reduction maneuver

At this stage reduction of the tuberosity is done if in varus angulation. A schanz screw or a 3 mm k wire is passed from the posteroinferior corner of the calcaneal tuberosity. Reduction can be aided by a periosteal elevators or osteotome placed through the void beneath the articular surface and the tuberosity is pulled plantarward and distracted medially. This corrects the

varus angulation and provisionally fixed with axially directed 2.5mm k wires

The posterior facet reduction is done under direct vision. In cases with severe crush injuries the articular surface may be rotated to 90-180 degrees and lies within the void in the neutral triangle, we elevated the fragment using cervical spine inter-body spreader gently and held in position by means of k wires (fig35). Intra-operative radiographic assessment of Bohler's and Gissane's angle is done.

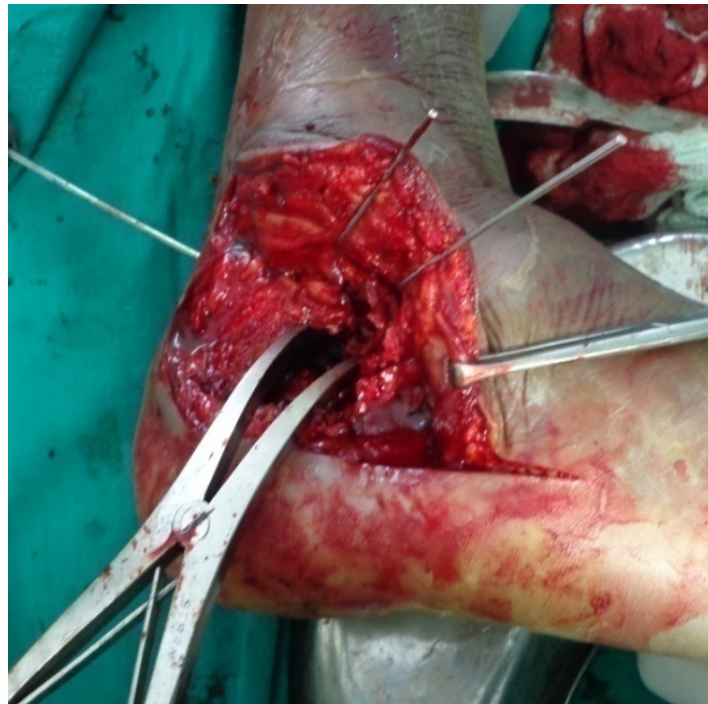

Fig 35: Reduction of posterior facet using cervical spine inter-body spreader

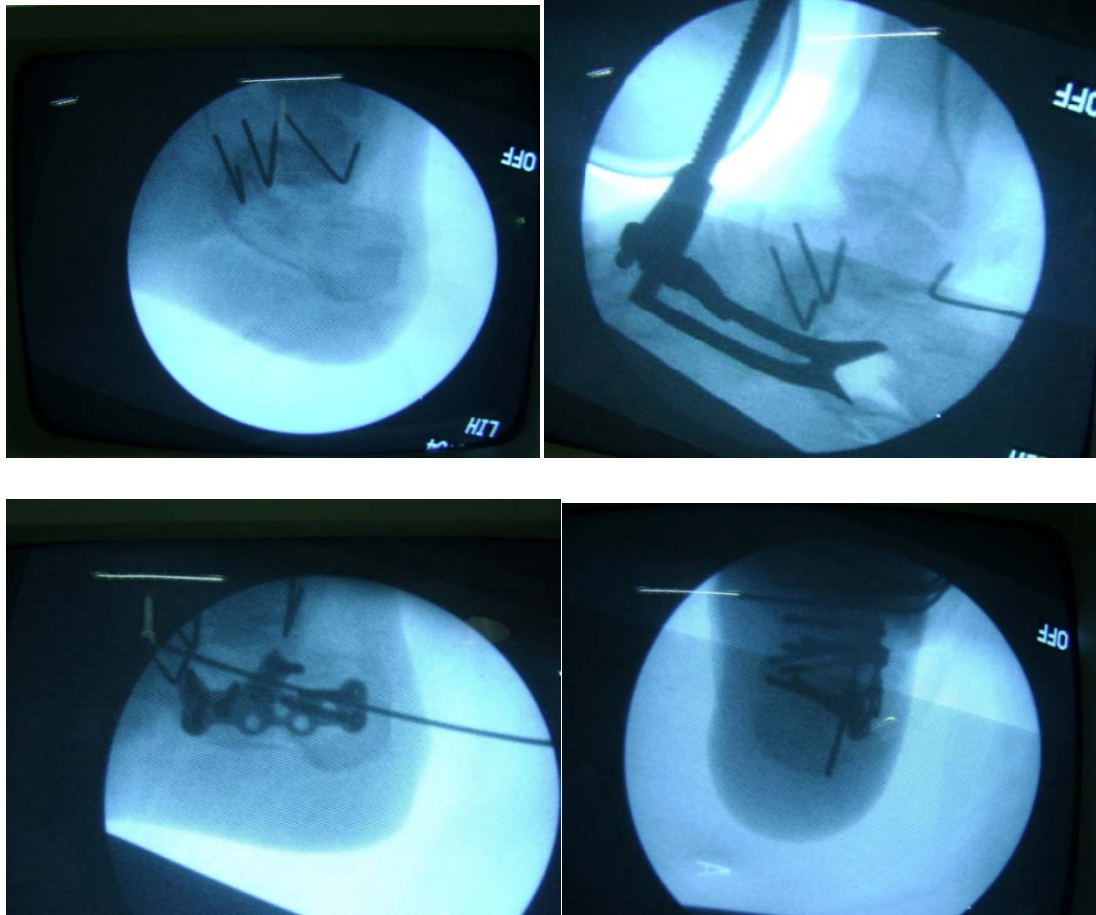

Fig 36: Intra-operative images

The reduction of posterior facet results is a large void which is filled with bone graft or bone graft substitutes and impacted. Graft impaction prevents postoperative collapse of the posterior facet.



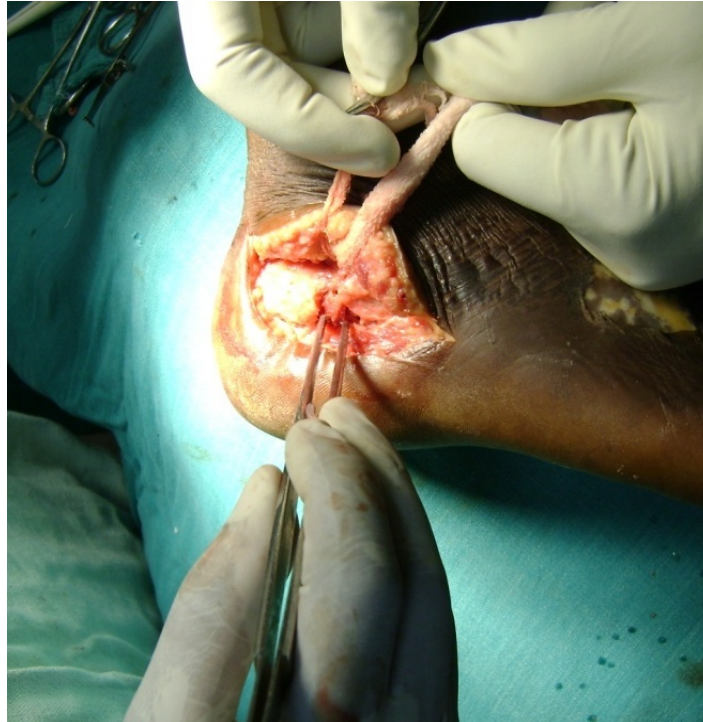

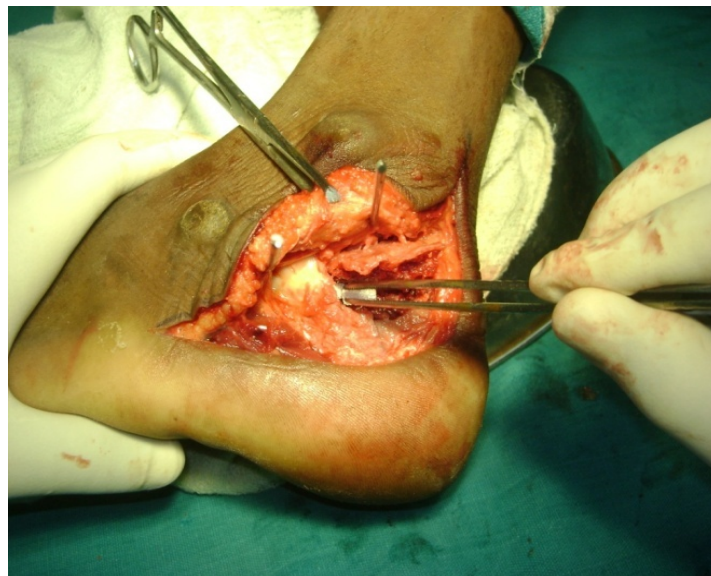

Fig37&38: Defect filled with autograft or G bone.

The lateral wall remnant is then placed and the low profile calcaneal plate is positioned. The plate is secured by 4mm cancellous screws

over the anterior process, posterior tuberosity and the thalamic portion which lies beneath the facet.

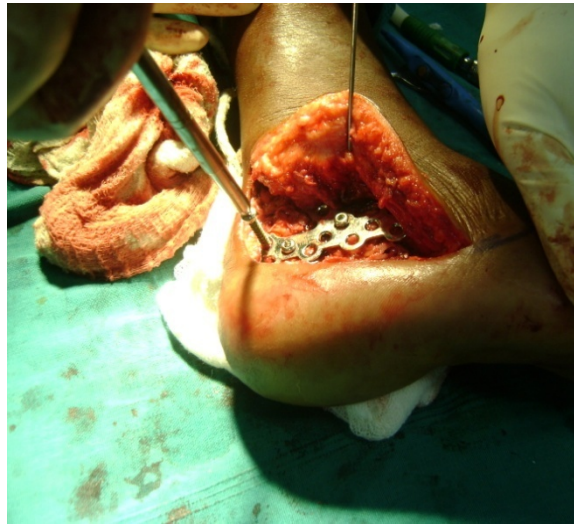

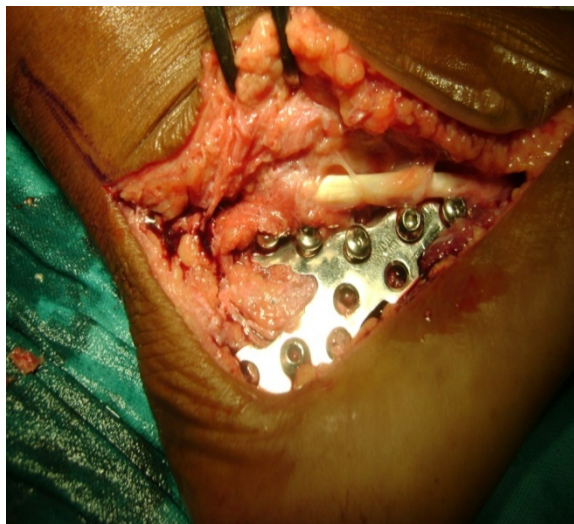

Fig 39&40: Fixation with calcaneal plate.

Bending of the plate is not done as the plate is low profile; it contours with placement of screws. We used suction drain in all cases passing through the tip of the vertical limb. The flap is sutured using '0' vicryl from the apex to proximal and distal ends and temporarily clamped and tied in uniform tension. The skin is sutured with '3'o silk. A compression bandage is applied

and tourniquet released. The limb is immobilized in a posterior plaster splint in 90 degrees.



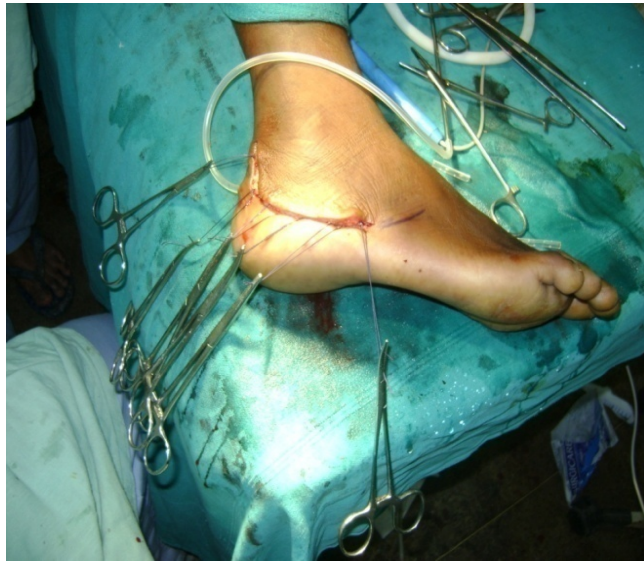

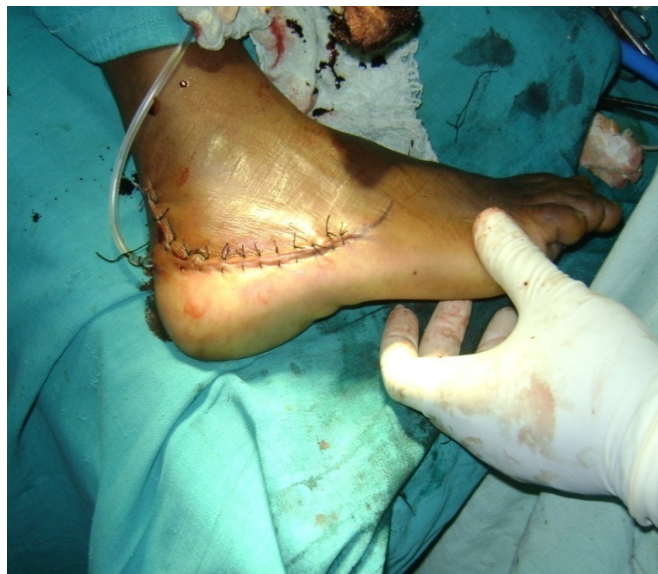

FIG41&42: wound closure

POSTOPERATIVE PROTOCOL:

All patients were immobilized with below knee posterior plaster splint and limb elevated. Drain is removed after 48 hrs and first EOT done on 3rd or 4th day under sterile conditions. We maintained operated foot in below knee slab until suture removal which is done at 18th to 21st postoperative days.

Patients with serous discharges or signs of skin necrosis had a dressing change at 9th or 10th day and further dressings as per skin conditions. Range of motion exercise were started in patients with satisfactory wound, after suture removal.

In case of non-locking compression plate, all patients were kept on posterior plaster splint with non-weight bearing until 10 weeks and partial weight bearing upto 30% body weight is allowed until 12 weeks. Full weight bearing is allowed after 12 weeks.

In case of locking compression plate this will be two weeks earlier. In bilateral calcaneal fractures two weeks later.



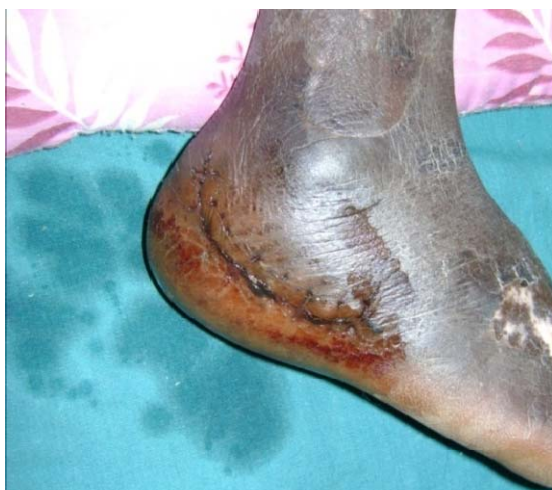

Fig 43: After suture removal.

FOLLOW UP PROTOCOL

All patients were regularly followed up once a month for three months, after that three months interval followup was maintained. At discharge, end of 3 months, 6 month and after one year following x-rays were taken; standard anteroposterior, lateral, and axial views.

In all the patients following radiological parameters were assessed:-

- Bohler's angle
- Gissan's angle
- Calcaneal height
- Calcaneal width

Functional evaluation was done us AOFAS-Ankle Hind Foot scale.

All operated cases were followed for minimum period of one year.

1 YEAR FOLLOWUP(Fig 44)



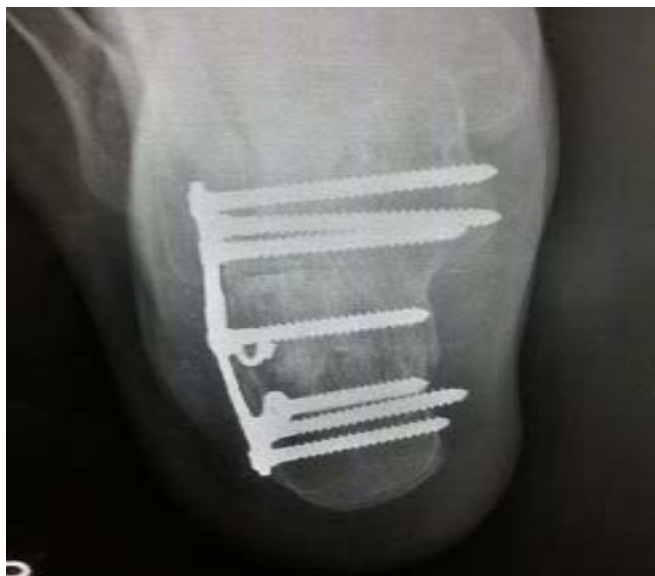

Fig 44

RESULTS

Our study includes 20 patients with 23 fractures. 10 patients [GROUP A] were operated with Locking Compression plate osteosynthesis and 10 patients [GROUP B] underwent non-locking compression plate treatment. The mean age group of all patients in locking compression plate group was 31.3 years (21-40) and in the non-locking compression plate group was 29.4 years (21-50). The age group 31-40 dominates the series accounting for 60% among LCP and 40% of non-locking compression cases.

Bilateral fractures accounts for 3 patients (15%) were operated LCP. Left calcaneum constitutes 40% and right calcaneum constitutes 60% in the remaining patients.

Calcaneal fractures caused by fall from height includes 11 fractures (55%) and by Road Traffic Accident includes 9 fractures (45%) overall. In the LCP group 6 fractures (60%) are caused by fall from height and 4 fractures (40%) by RTA. In the non-LCP group 5 fractures (50%) are caused by fall from height and 5 fractures (50%) by RTA.

Among the fractures, LCP group Sanders II was 3 fractures (30%), type III was 3 fractures (30%) and type IV was 4 fractures (40%). The NLCP group has Sanders type II in 5 fractures (50%), type III in 4 fractures (40%) and type IV in one fracture (10%). Sanders type IV dominated in the LCP group and type II in the NLCP group.

The average time from injury to surgery was 14 (range 10-19) days. An Extensile lateral approach is used in all patients. All patients were grafted

with autogenous graft in 4 patients(20%) and G-bone in 16cases(80%) fracture union achieved in all patients.

The mean preoperative Bohler's angle is 12.3(8-16 degrees) whereas the mean postoperative Bohler;s angle at the time of discharge 28.6degree ,one year follow up is 28.2(24-32 degrees). Preoperative Gissane's angle averages 133.4(128-141 degrees) and postoperative Gissane's angle at the time of diccharge 118.6degree,one year followup averages 119.88 degrees (116-124 degrees). The Bohler's angle and Gissane's angle was maintained and there was insignificant postoperative collapse of the angles after LCP group.

The non-LCP group had a mean Bohler's angle of 14.7 degrees (10-18 degrees) which had a decrease during the follow up period.At the time of discharge28.3degree,one year followup 20.7degree and the Gissane's angle is 131.2(128-136 degrees),at the time of discharge 117.3degree and mean during follow up is 126.6 (120-136 degrees).There was a followup period decrease in the Bohler's angle and a increase in the Gissane's angle in the non LCP group.

In our study,at end of one year radiological parameters which includes the Bohlers angle, Gissane angle among the LCP group when compared with non-LCP group is statistically significant. Even though calcaneal height and width better in LCP group compared to Non-LCP group but statistically insignificant.

Fracture union was achieved in all patients (100%). At the end of one year followup both LCP and NLCP had decrease in calcaneal height and width when compared to at the time of discharge. But this measures NLCP group compared to LCP group was statistically insignificant.

The mean range of movements at the end of one year includes dorsiflexion 17.94 degrees, plantarflexion 25.8 degrees which is 72% and 74.2% of normal among the LCP group and dorsiflexion of 16.88 degrees and plantar flexion 24.6 degrees which corresponds to 70% and 74% of the normal among the non-LCP group.

The average subtalar range of movements is inversion 12.4 degrees and eversion 9.4 degrees in the operated foot and inversion of 11.2 degrees and eversion of 9.1 degrees in the non LCP foot.

The AOFAS – Ankle Hindfoot Score at the end of one year is excellent in 4 cases(40%), good in 3 cases(30%), fair in 1 cases(10%) and poor in 2 cases(20%) among the LCP group whereas among the non-LCP group excellent score in two patient (20%), good in 2 patients(20%), fair in 2 patients(20%) and poor in 4 patients(40%).

The individual fracture patterns, based on Sander's classification. LCP group is better than non operative group with respect to AOFAS- ANKLE HINDFOOT SCORE, when compared is **statistically insignificant**.

The average score is 82.70% among the patients who underwent LCP and 73.46% among the patients treated operatively.

STATISTICAL ANALYSIS

TABLE: 1

DISTRIBUTION OF AGE BETWEEN LCP AND NLCP GROUP

S.NO	AGE(IN YEARS)	LCP (N=10)		NON LCP(N=10)	
		N	%	N	%
1.	BELOW 30	3	30	6	60
2.	31- 40	6	60	4	40
3.	41AND ABOVE	1	10	0	-
	TOTAL	10	100	10	100

From the above table it is very clear that majority of the LCP group cases [60%] belongs to the age group of 31-40 years. Similarly majority of the non-LCP [60%] also belongs to the age group of below 30 years.

TABLE: 2
DISTRIBUTION OF FRACTURES BASED ON SANDERS
CLASSIFICATION

S.NO	SANDERS	LCP		NON LCP		TOTAL	
		N	%	N	%	N	%
1.	TYPE II	3	30	5	50	8	40
2.	TYPE III	3	30	4	40	7	35
3.	TYPE IV	4	40	1	10	5	25
	TOTAL	10	100	15	10	20	100

Among the fractures LCP group sanders II was 3 fractures (30%), type III was 3 fractures (30%) and type IV was 4 fractures (40%). The NLCP group has sanders type II in 5 fractures (50%), type III in 4 fractures (40%) and type IV in 1 fractures (40%). Sanders type IV dominated in the LCP group and type II in the NLCP group.

TABLE: 3**COMPARISON OF AOFAS – ANKLE HINDFOOT SCORE**

S.NO	ANKLE HINDFOOT SCORE	LCP		NON OPERATIVE		STATISTICS
		N	%	N	%	
1.	EXCELLENT	4	40	2	20	CHI-SQUARE 1.867
2.	GOOD	3	30	2	20	
3.	FAIR	1	10	2	20	
4.	POOR	2	20	4	40	

The AOFAS - Ankle Hind Foot Score at the end of one year is excellent in 4 cases(40%),good in 3 cases(30%),fair in 1 case(10%) and poor in 2 cases(20%) among the LCP group whereas among the non-LCP group excellent score in 2 patients (20%),good in 2 patients(20%),fair in 2 patients(20%) and poor in 4 patients(40%).The difference between the LCP and NonLCP cases with respect to AOFAS Hind Foot Score is **statistically not significant.** since the 't' (1.867)value and is insignificant at P value> 0.05 level.

TABLE: 4

**TABLE SHOWING COMPARISION OF AOFAS-ANKLE HIND
FOOT SCORE BETWEEN LCP AND NLCP CASES.**

S.NO	VARIABLE	LCP (N=10)		NON LCP (N=10)		't' VALUE
		mean	SD	mean	SD	
1.	AOFAS- ANKLE HINDFOOT SCORE	82.53	14.88	73.47	17.18	1.599

The above table shows comparison between LCP and non-LCP group by 't' test which shows that it is **statistically insignificant.**

TABLE: 5

COMPARISION OF AOFAS-ANKLE HIND FOOT SCORE BASED

ON INDIVIDUAL FRACTURE PATTERNS.

S. NO	SANDERS	VARIABLES	N	MEAN	SD	't' VALUE	'p' VALUE
1	TYPE II	LCP	3	80.6667	61.60	1.372*	0.219
		NONLCP	5	61.60	22.70	Not Significant	
2.	TYPE III	LCP	6	64.33	22.50	0.557	0.602
		NON LCP	6	57.25	11.18	Not Significant	
3.	TYPE IV	LCP	7	62.00	21.10	1.017	0.384
		NON LCP	1	38.00	24.698	Not Significant	

P.<0.05

The individual fracture patterns,based on Sander's classification.LCP group is better than Non- LCP group with respect to AOFAS- ANKLE HINDFOOT SCORE, when compared is **statistically insignificant**(P>0.05)

TABLE:6
RADIOLOGICAL PARAMETERS AT ONE YEAR

ASSESSED ANGLE	GROUP A (LCP)	GROUP B (NLCP)
	Mean	Mean
BOHLER’S ANGLE		
Before operative surgery	12.3	14.7
After operative surgery	28.6	28.3
3 months	28.5	28.0
6 months	28.3	24.2
1 year	28.2	20.7
GISSANE’S ANGLE		
Before operative surgery	133.4	131.2
After operative surgery	118.6	117.3
3 months	118.4	119.6
6 months	118.4	121.4
1 year	119.8	126.6
CALCANEAL HEIGHT		
Before operative surgery	41.7	42.0
After operative surgery	47.3	47.12
3 months	47.1	46.5

6 months	47.1	46.2
1 year	47.0	46.2
CALCANEAL WIDTH		
Before operative surgery	55.4	55.1
After operative surgery	49.1	49.3
3 months	49.3	49.7
6 months	49.3	50.1
1 year	49.7	50.9

TABLE 7

TABLE SHOWING COMPARISON OF RADIOLOGICAL

PARAMETERS

S.NO	VARIABLES		N	SD	't' VALUE	'p' VALUE
1.	FOLLOW UP BOHLER	LCP	10	3.33	8.452*	.000*
		NON LCP	10	1.69		
2.	FOLLOW UP GISSANE	LCP	10	4.477	3.977*	.001*
		NON LCP	10	5.581		
3.	FOLLOW UP HEIGHT	LCP	10	1.716	.115	.909
		NON LCP	10	2.097		
4.	FOLLOW UP WIDTH	LCP	10	2.945	1.092	0.289
		NON LCP	10	3.190		

In our series the radiological parameters which includes the Bohler's angle, Gissane's angle among the LCP group when compared with the non-LCP group is **statistically significant** $P < 0.05$. Even though calcaneal height and width better in LCP group compared to NLCP group with respect to AOFAS – Ankle Hindfoot score, statistically insignificant at p value < 0.05 .

TABLE-8
COMPARISSION OF VARIOUS STUDY

	Our Study	RAK, V, IRA D, et al	ZEMAN P, et al
Design	Prospective, Randomized	Retrospective	Retrospective
Total no of patient	20	76	30
Study period	2012 – 14	2004 – 07	2005 – 07
Time of surgery (days)	14	81	12
Approach (Extensile Lateral)	Yes	Yes	Yes
Bongraft or bone substitutes	100%	82% Non locking 10% Locking	40%
Superficial skin infection LCP Non LCP	10% 20%	3% 17%	21% ---
Deep infection LCP Non LCP	-- 10%	-- 12%	-- --
Radiological parameters	LCP better maintained than Non LCP	LCP better than Non LCP	Better LCP
AOFAS-ANKLE HIND FOOTSCORE	LCP better than Non LCP	LCP better than Non LCP	Better LCP

TABLE 9
EARLY COMPLICATIONS

Complications	LCP	Non – LCP
Superficial Skin Infections	1	2
Deep infections (Osteomyelitis)	0	1
Implant Removal	0	1

TABLE 10
LATE COMPLICATION

Complications	LCP	Non – LCP
Subtalar Arthritis	0	2
Impingement	0	1

COMPLICATIONS

The LCP group had complications in One patients accounting for 10% due to superficial infection which was treated conservatively.

The non-LCP group had complications in 3 fractures (30%). Two cases had superficial skin infection which was treated conservatively. One patient had deep infection which was treated i.v antibiotics, it was not controlled. Later osteomyelitis was developed and implant was removed at the end of 4th month. In one year followup two patients had subtalar arthritic

changes present in the followup X-ray. One patient had heel pad pain, impingement treated by analgesics and foot wear change.



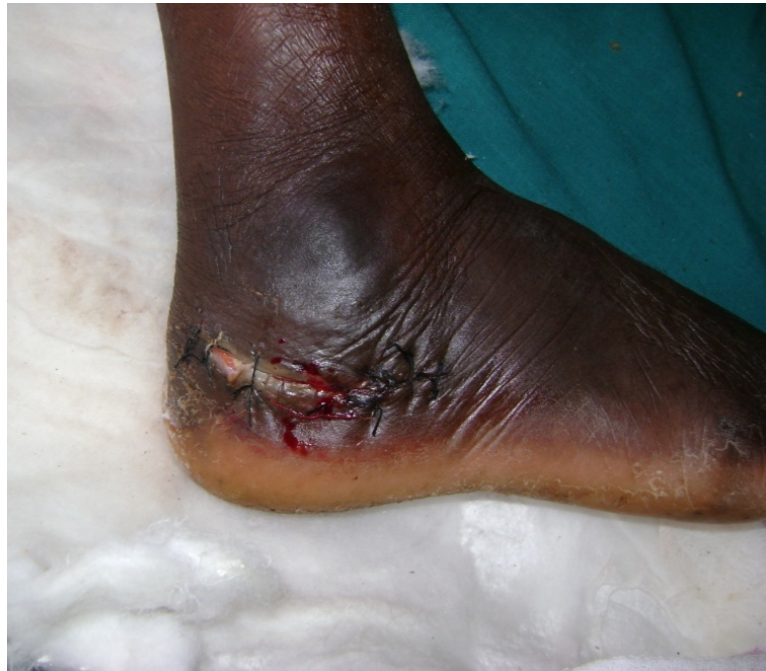

Fig 45: Skin Necrosis

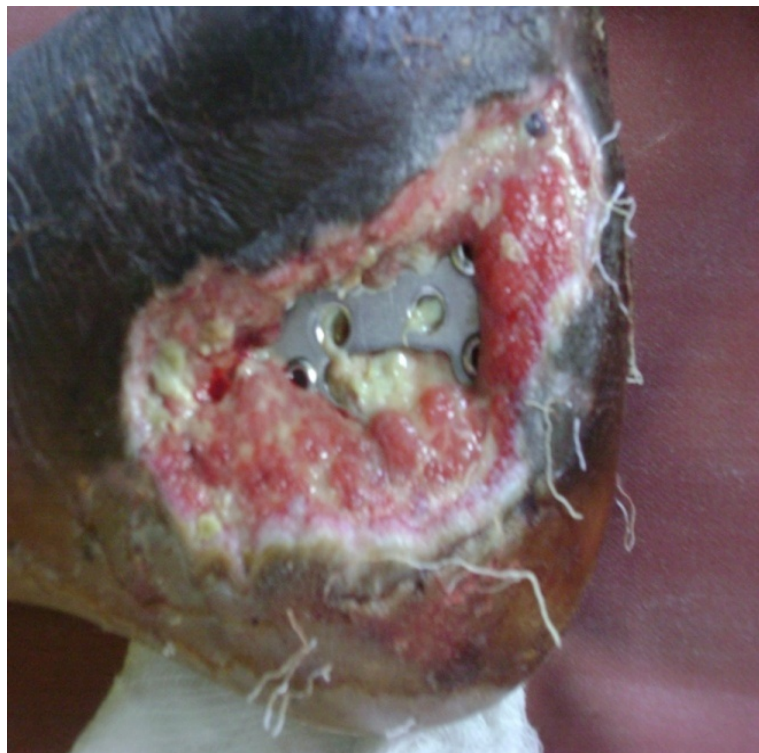

Fig 46: Plate Exposed raw area.

SEX RATIO



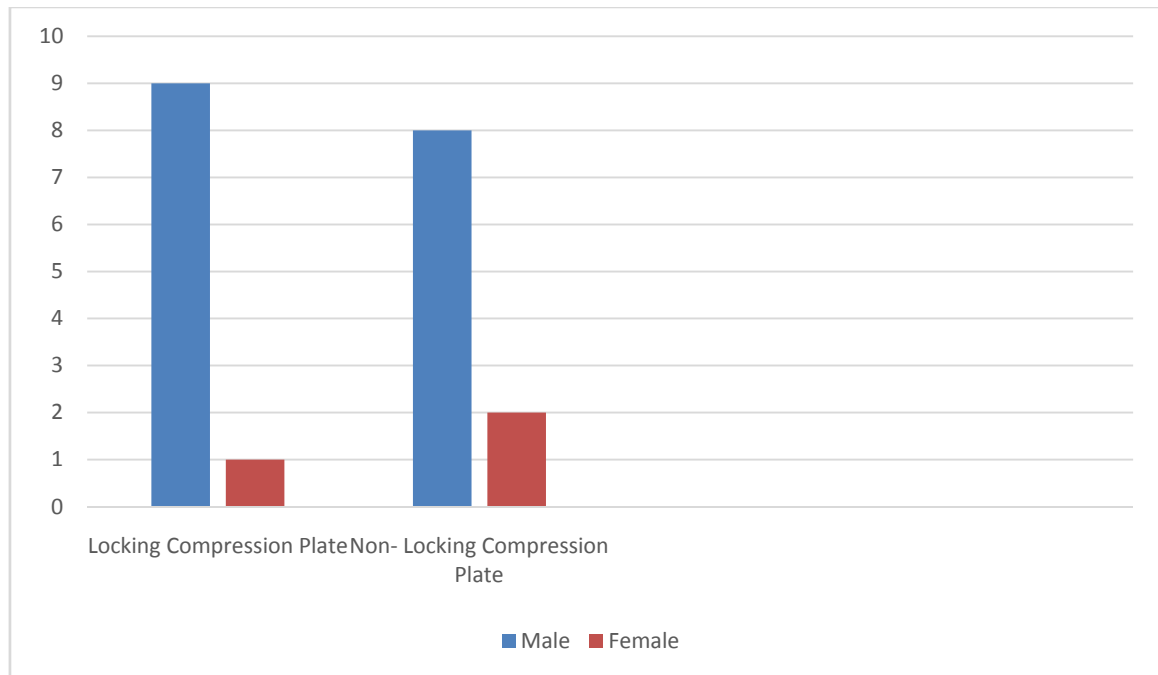

MODE OF INJURY

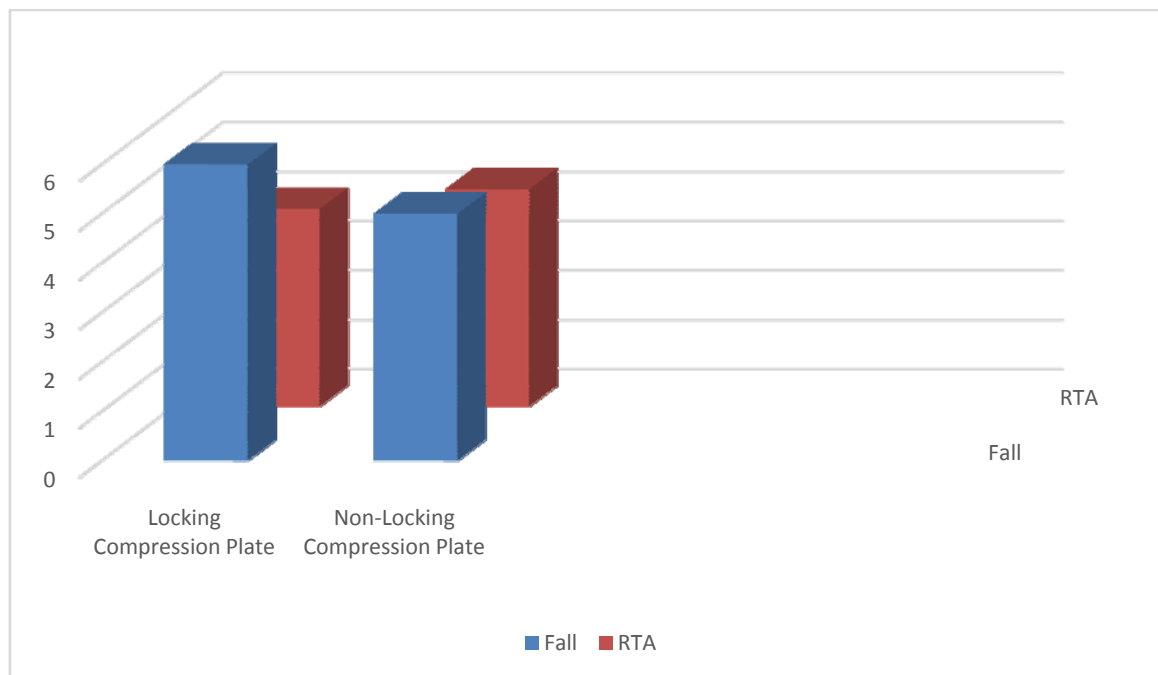

FRACTURES BASED ON SANDER’S CLASSIFICATION



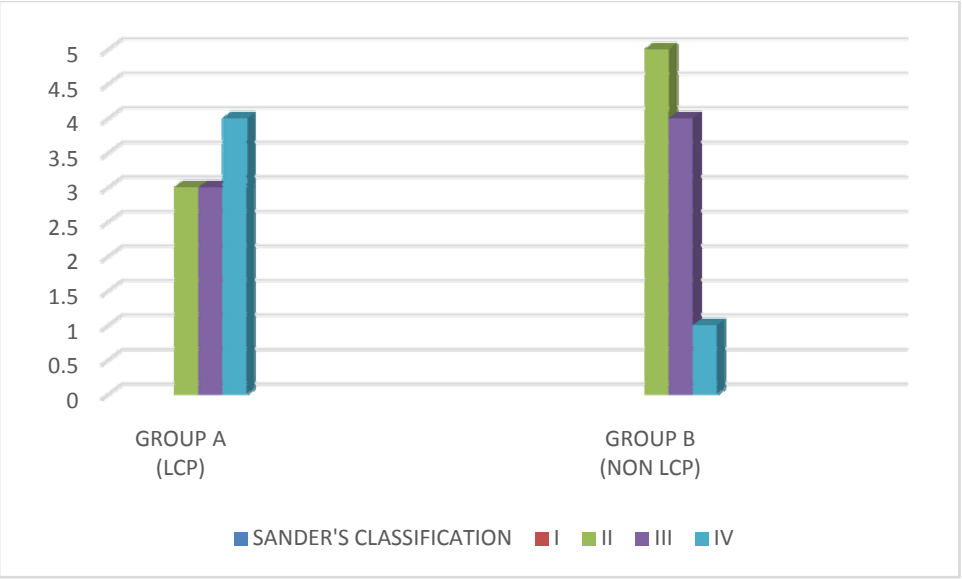

COMPLICATIONS

EARLY COMPLICATION





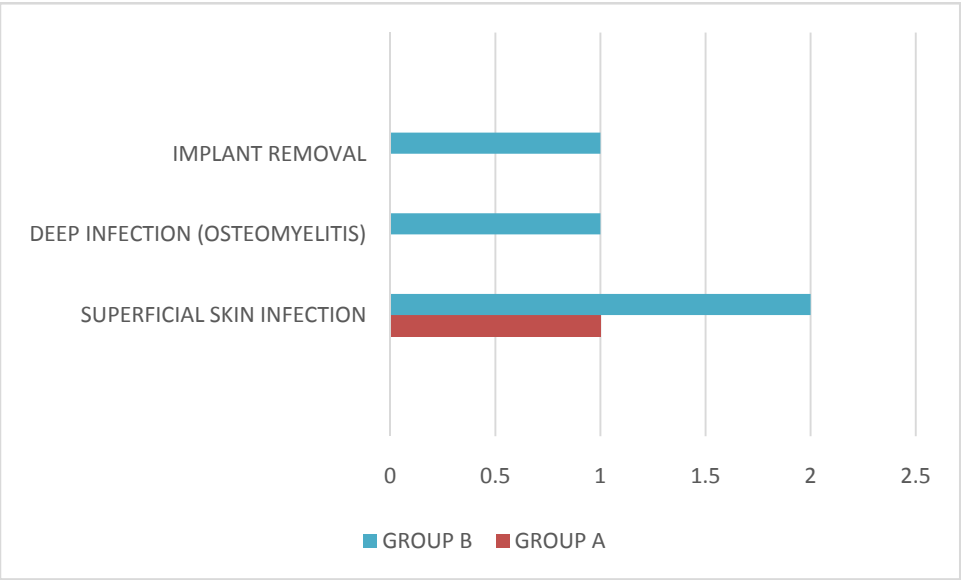

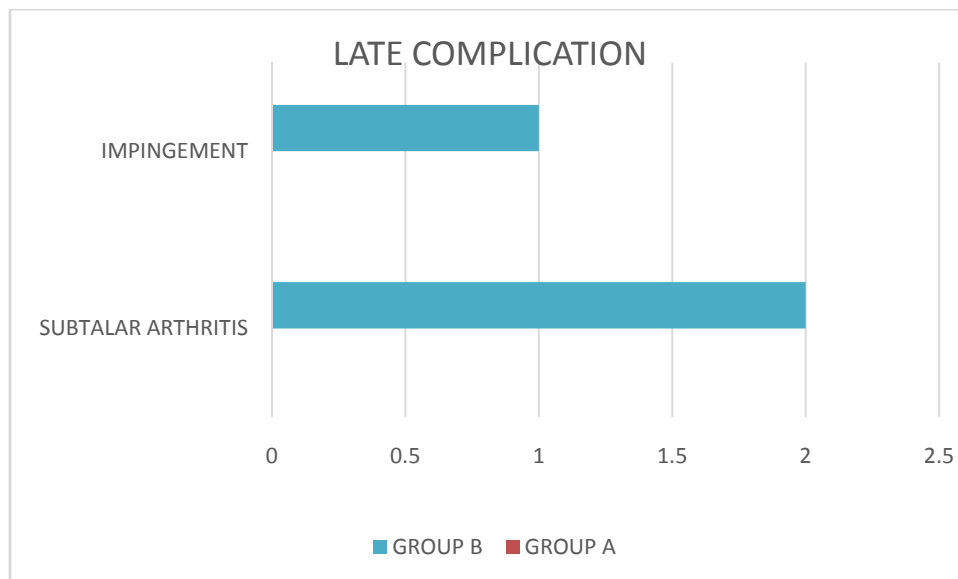

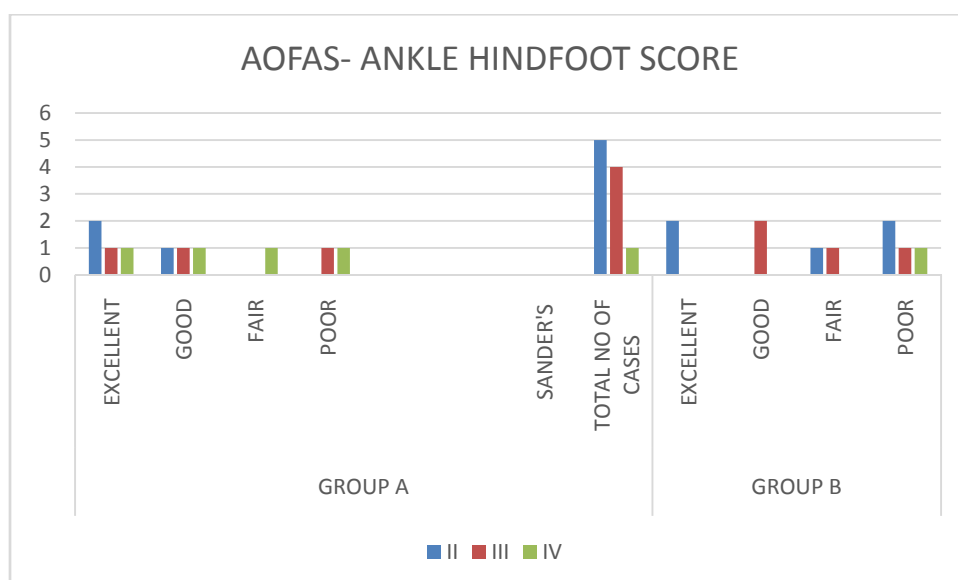

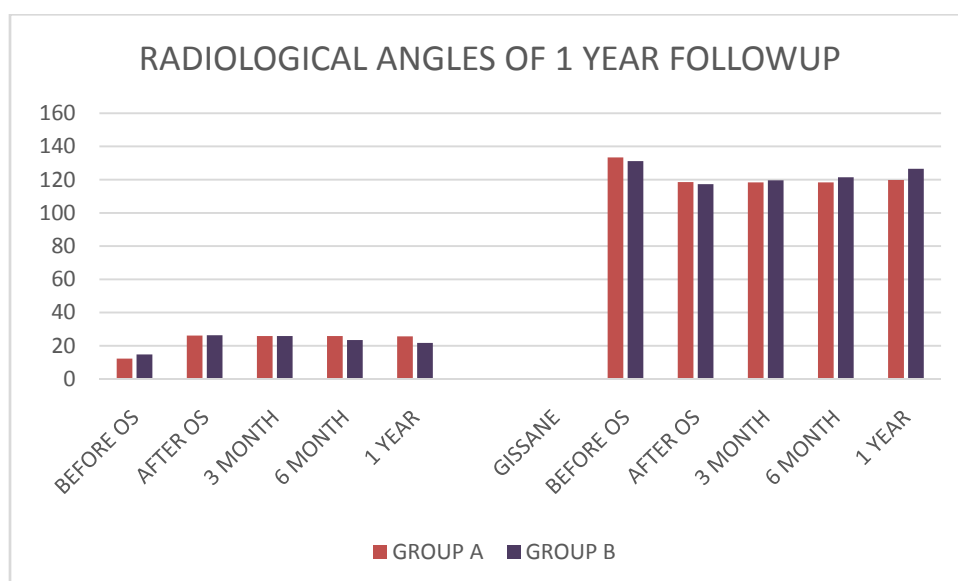

OPERATIVE CASES WITH LCP -1

PRE OP-XRAY/CT



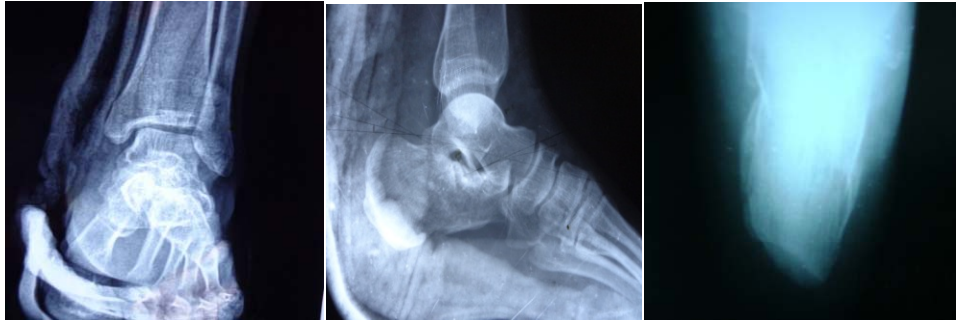

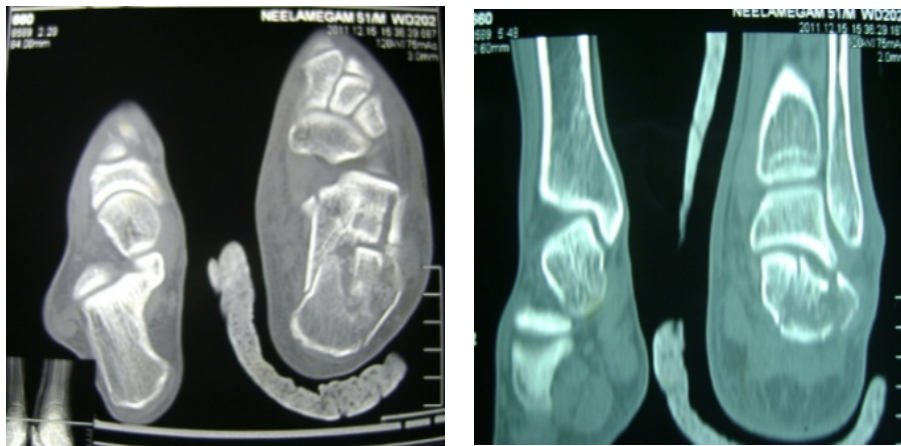

INTRA OPERATIVE



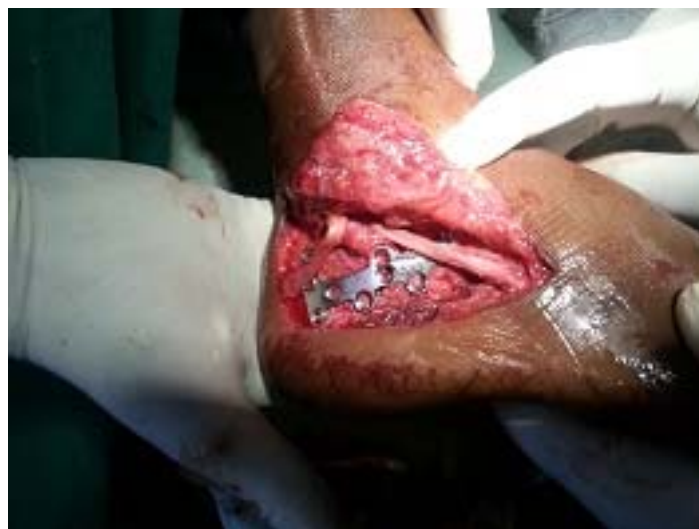

POST OPERATIVE X-RAYS



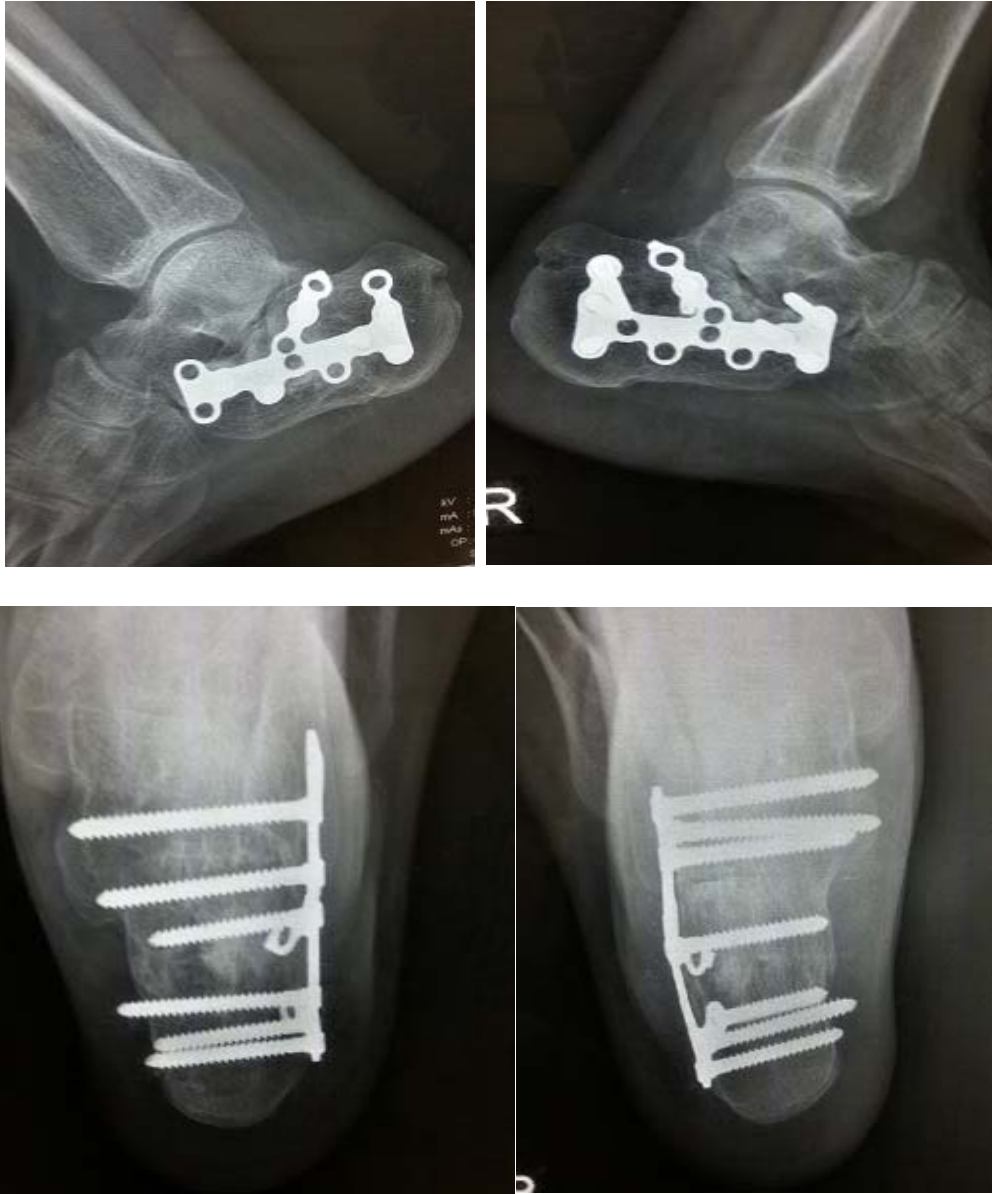

AT THE TIME OF SUTURE REMOVAL



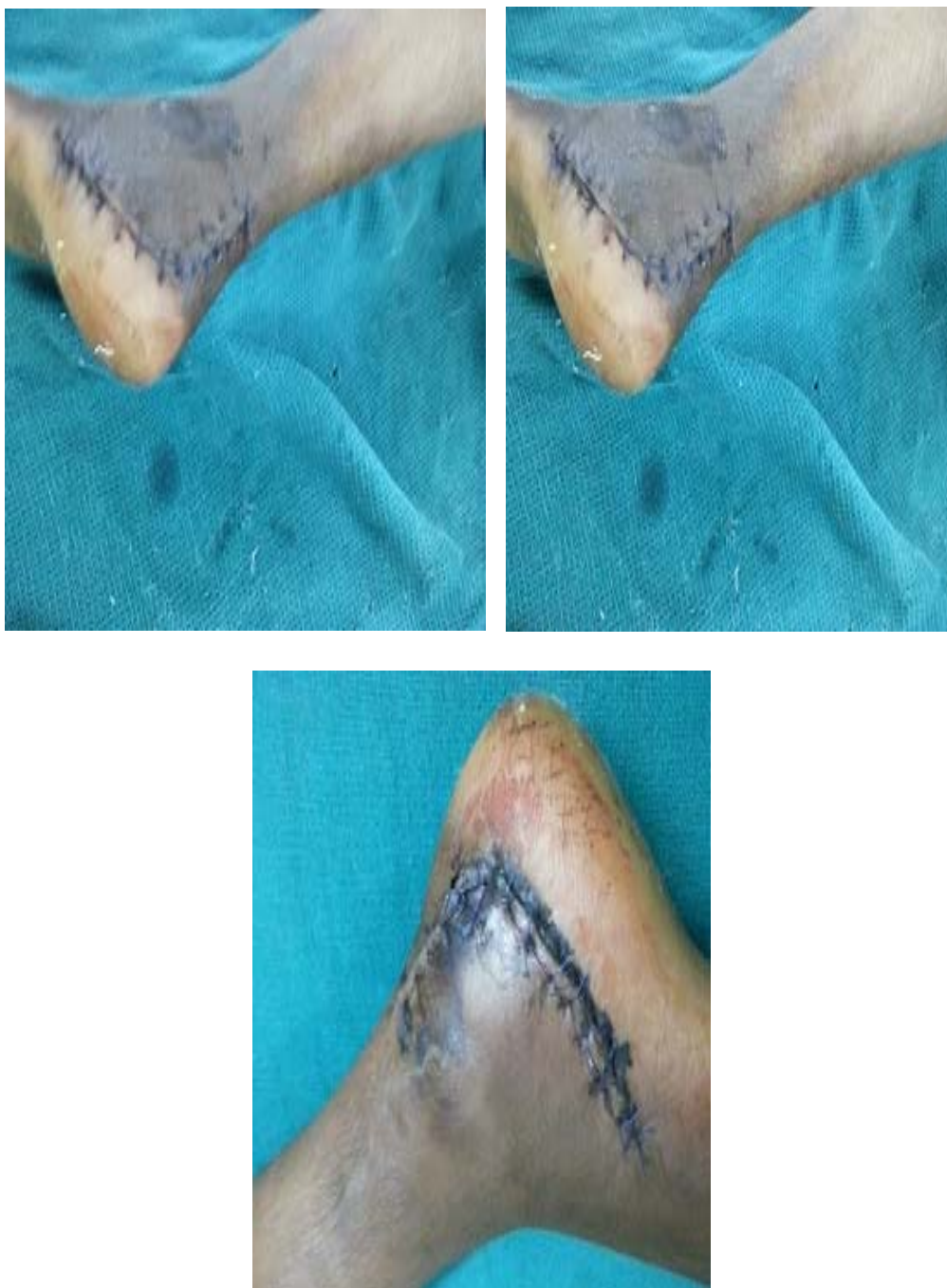

MOVEMENTS



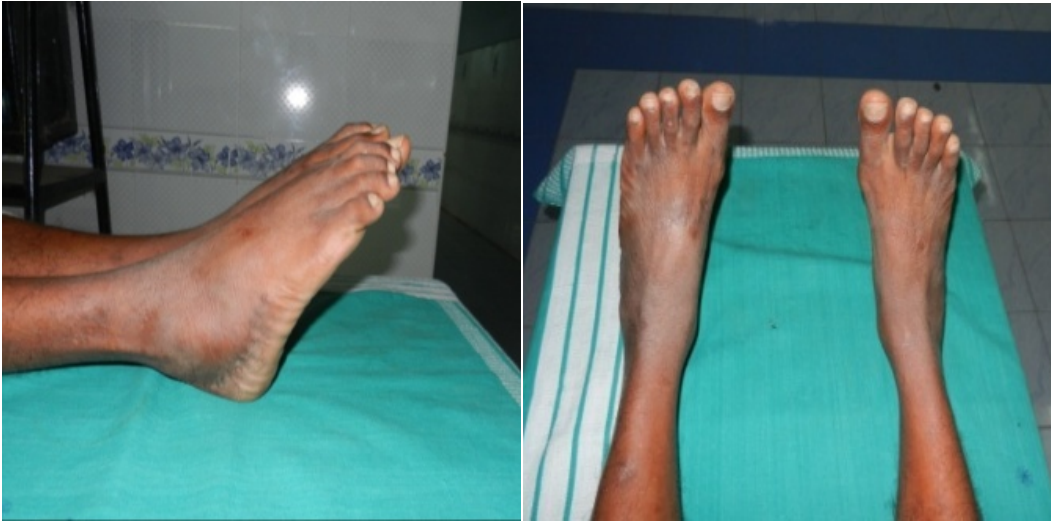

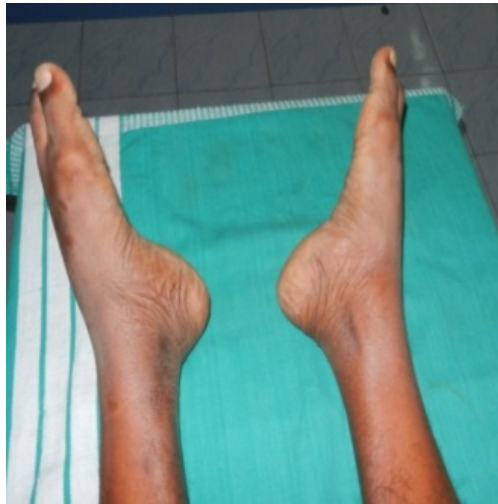

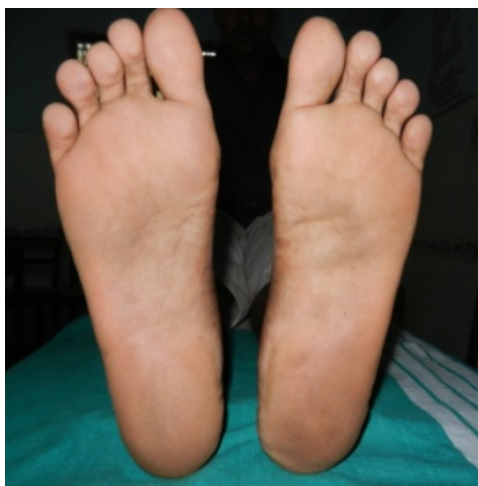

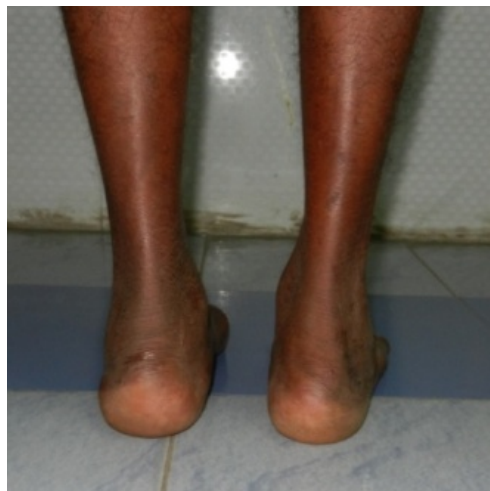

OPERATIVE CASES FOR LCP -2

PRE-OP



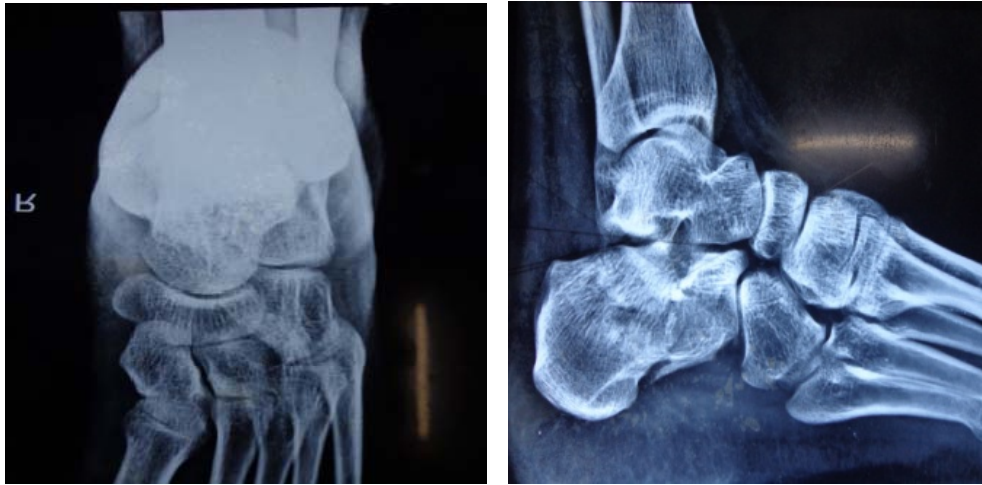

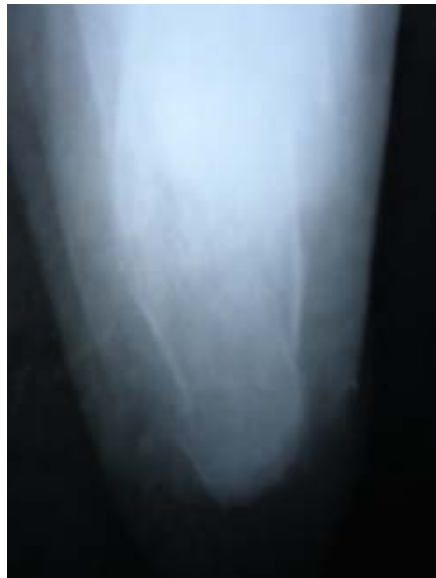

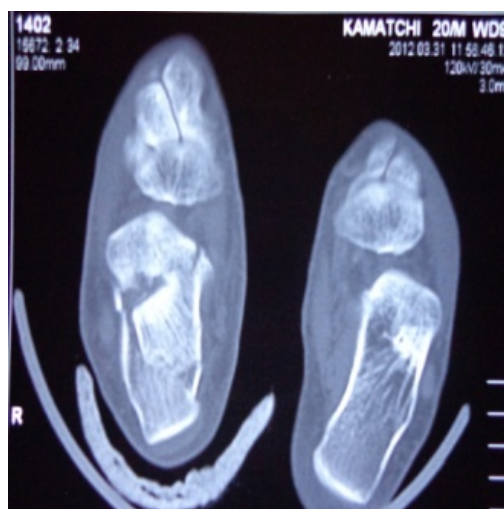

INTRAOPERATIVE



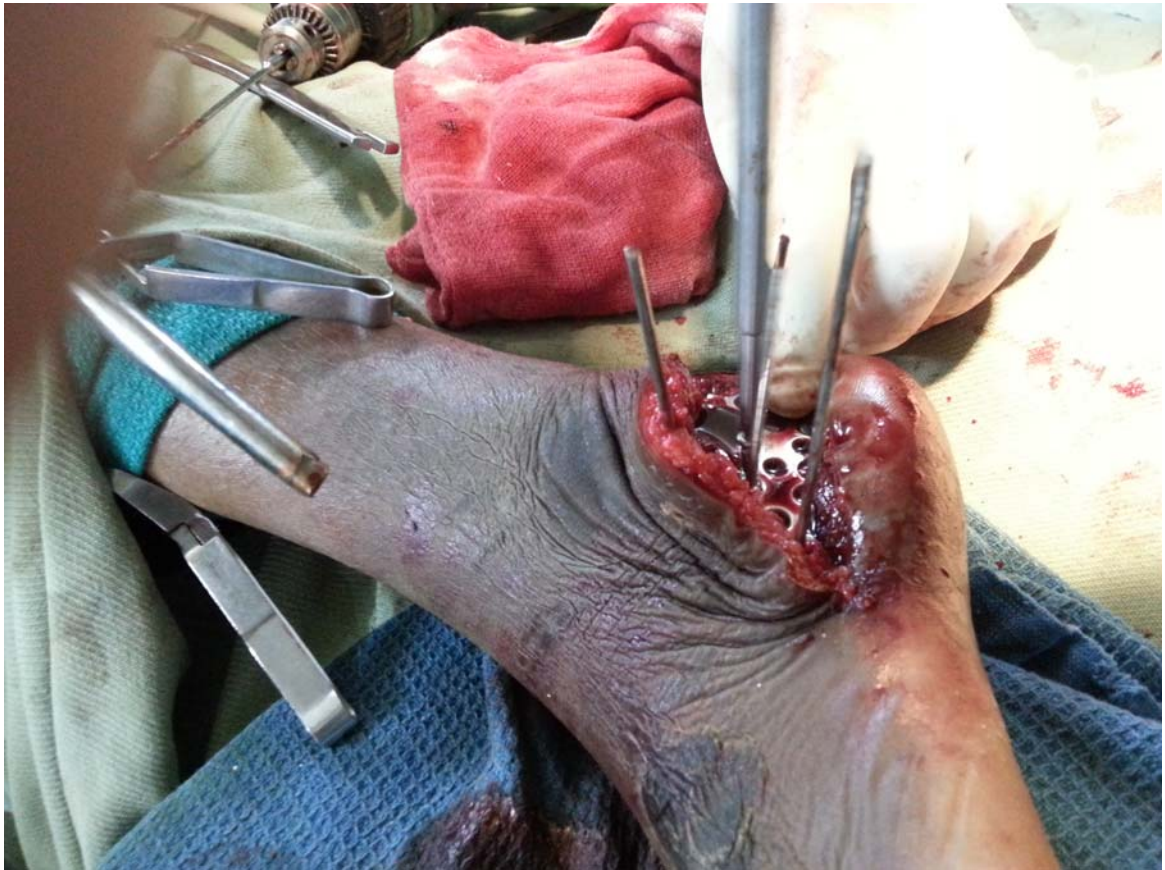

AFTER 1 YEAR



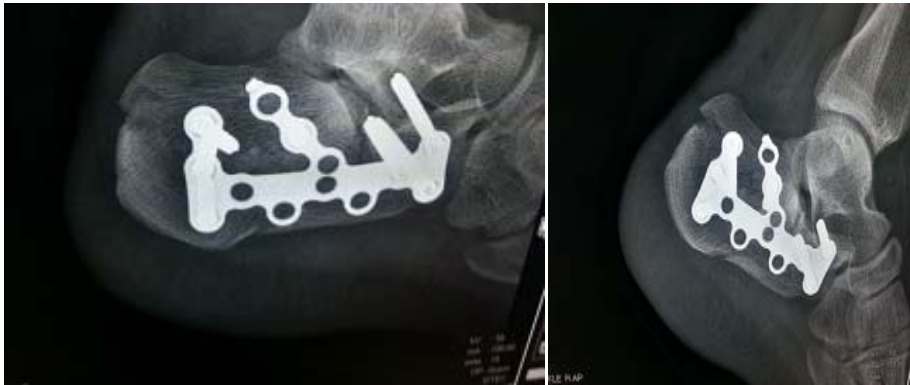

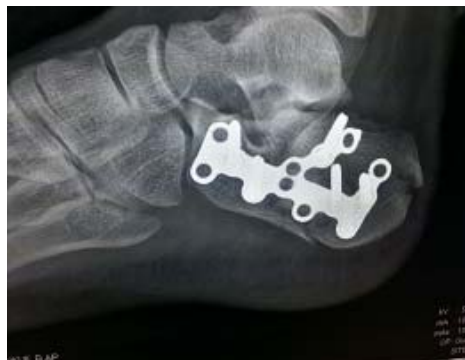

MOVEMENTS



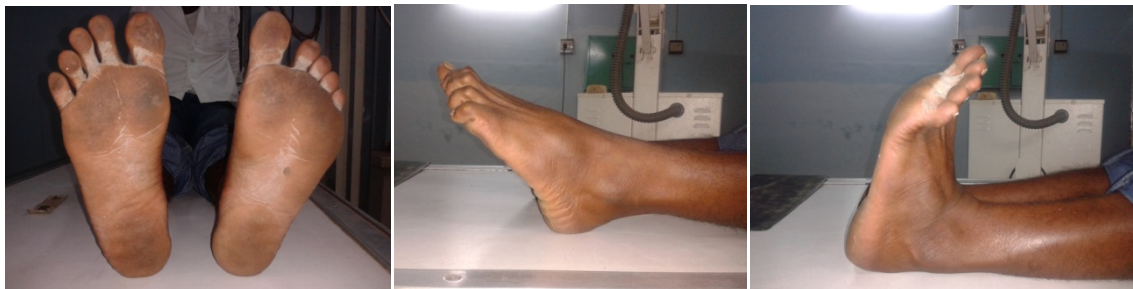

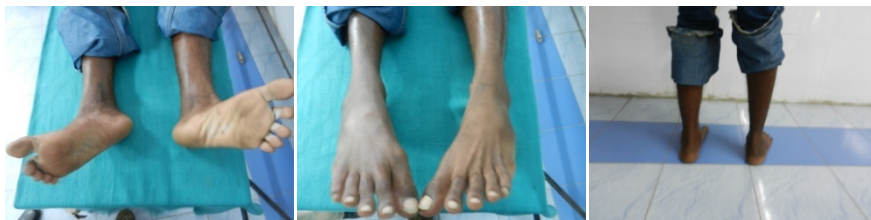

OPERATIVE CASES FOR LCP- 3

PRE-OP



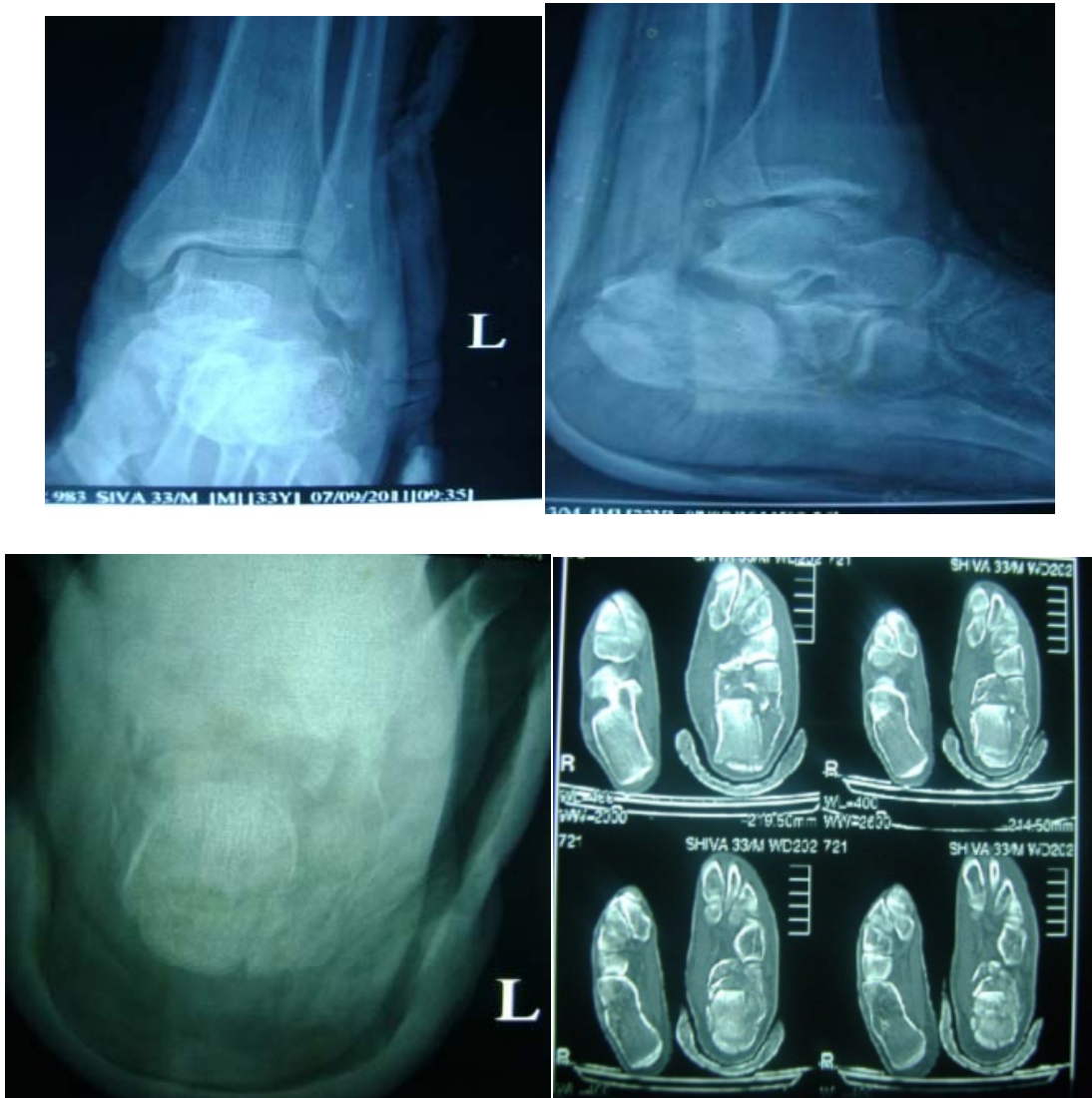

INTRA-OP



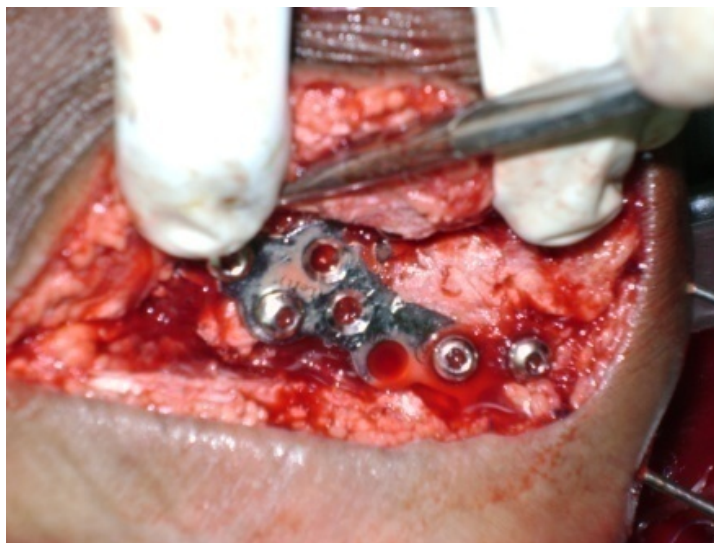

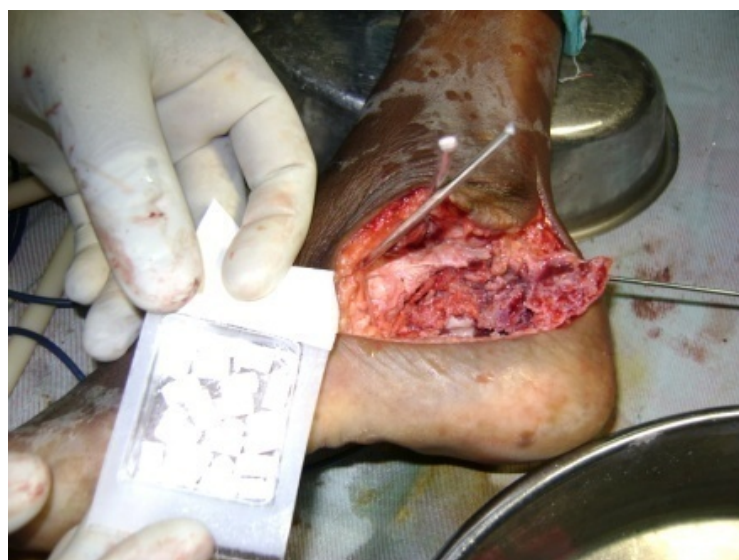

POST-OP X-RAYS



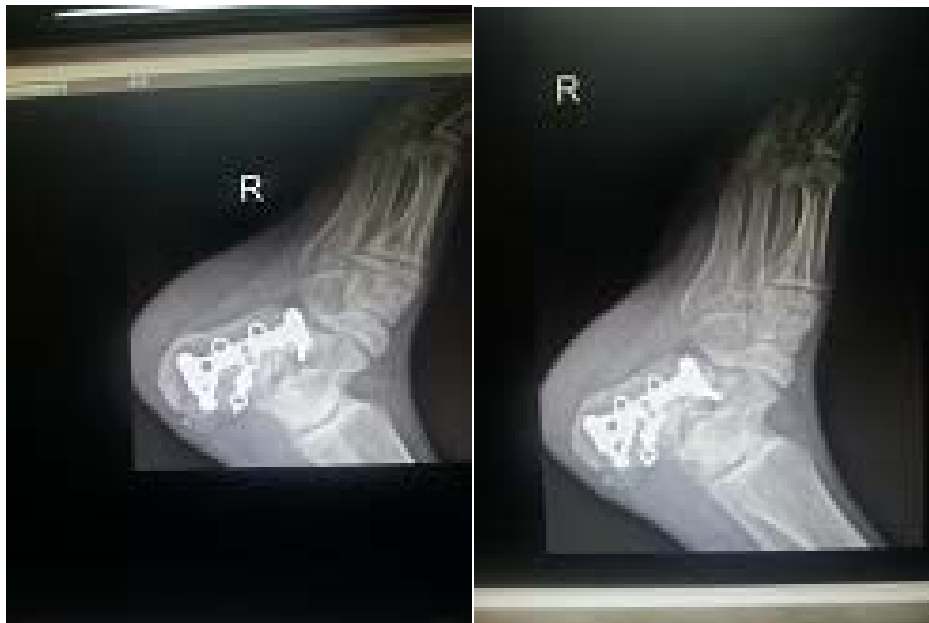

AT 1 YEAR FOLLOWUP

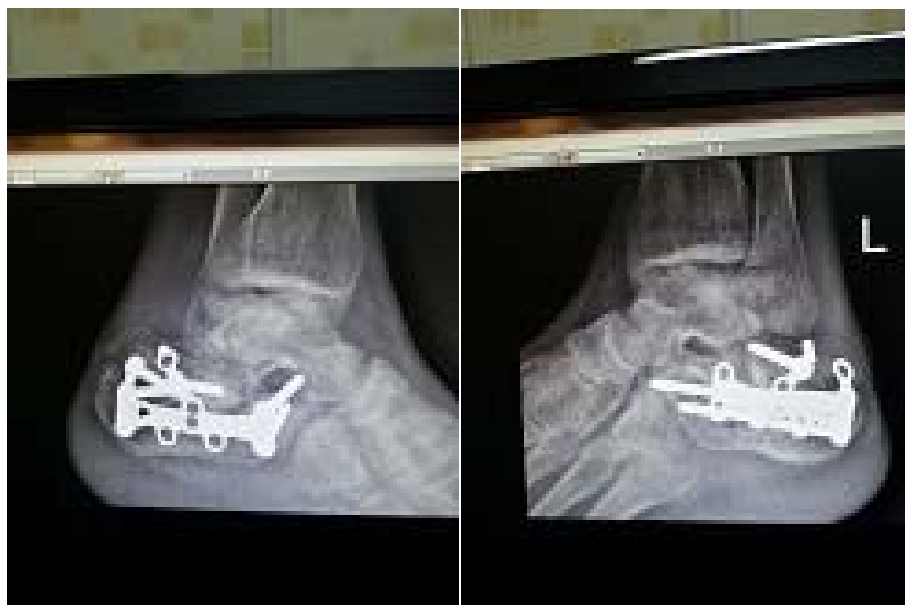

MOVEMENTS AND MEASUREMENTS

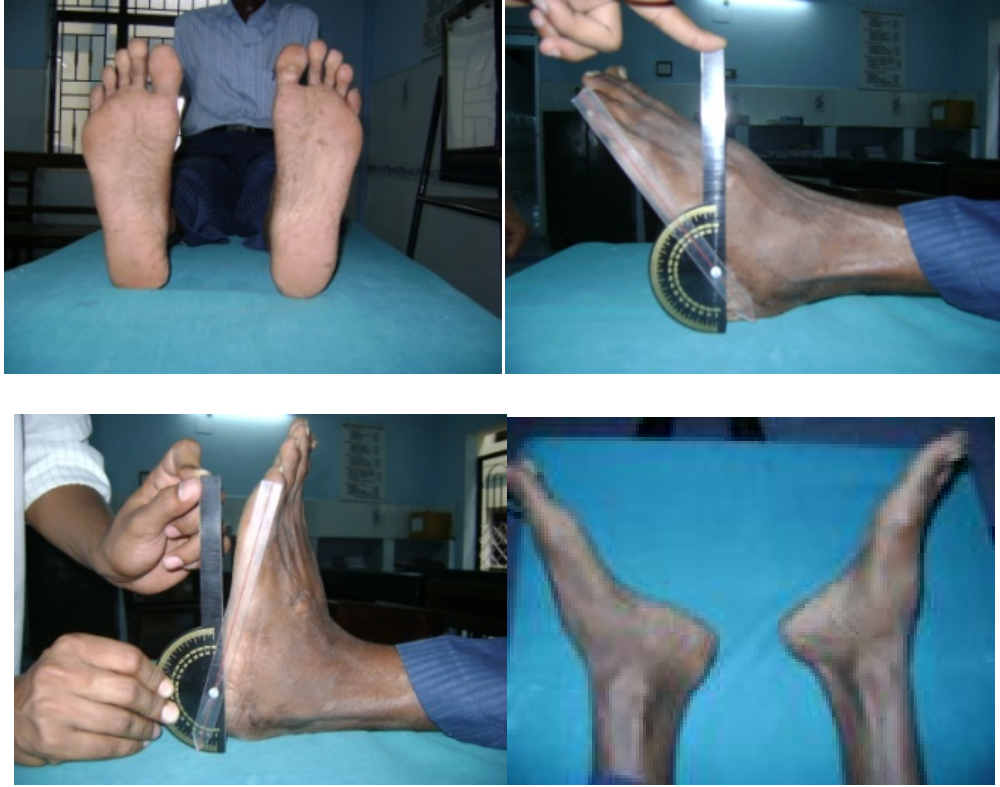

OPERATIVE CASES FOR NLCP - 1

PRE-OP



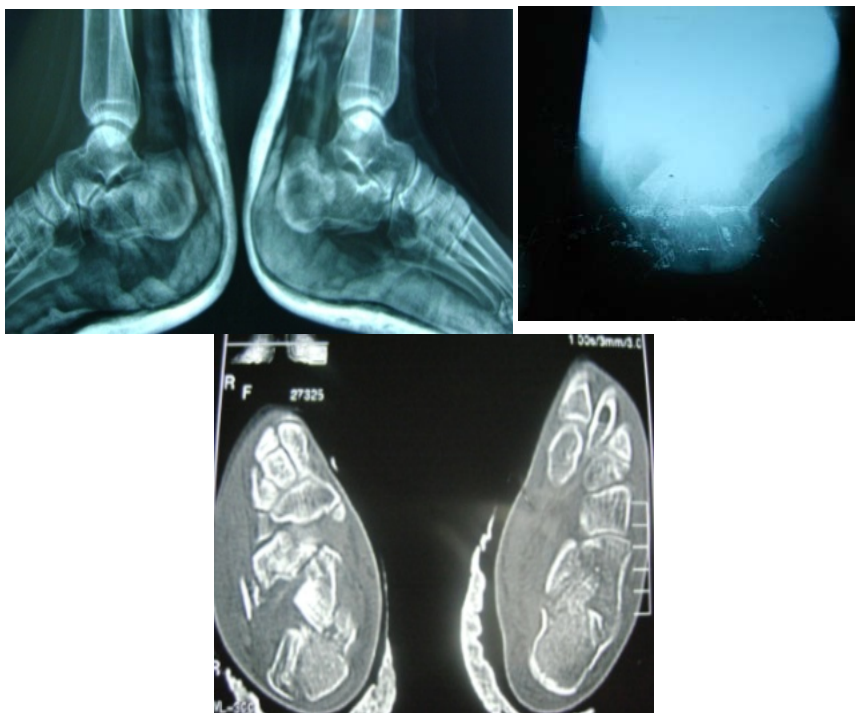

INTRA-OP



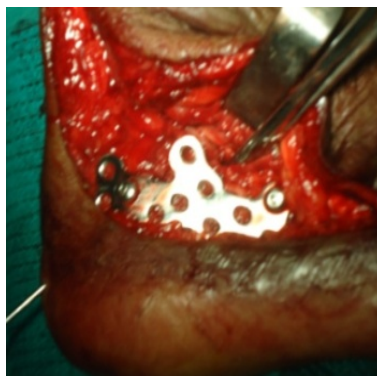

POST-OP



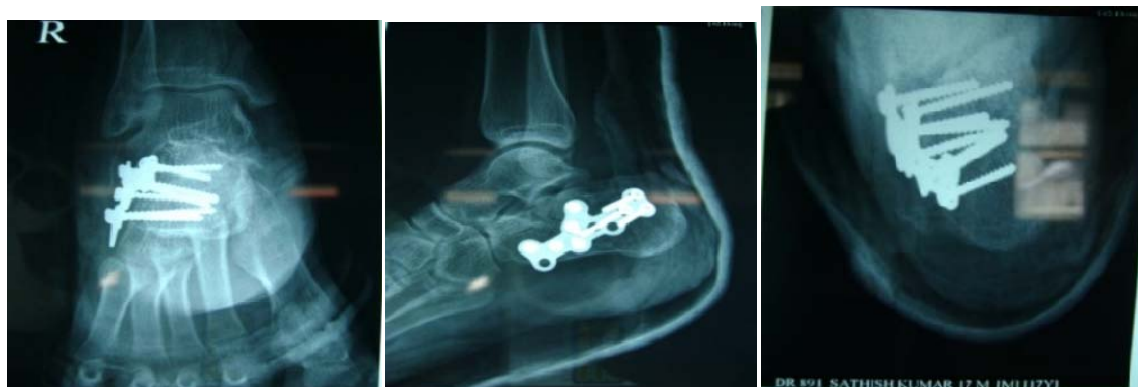

AT 6 MONTHS



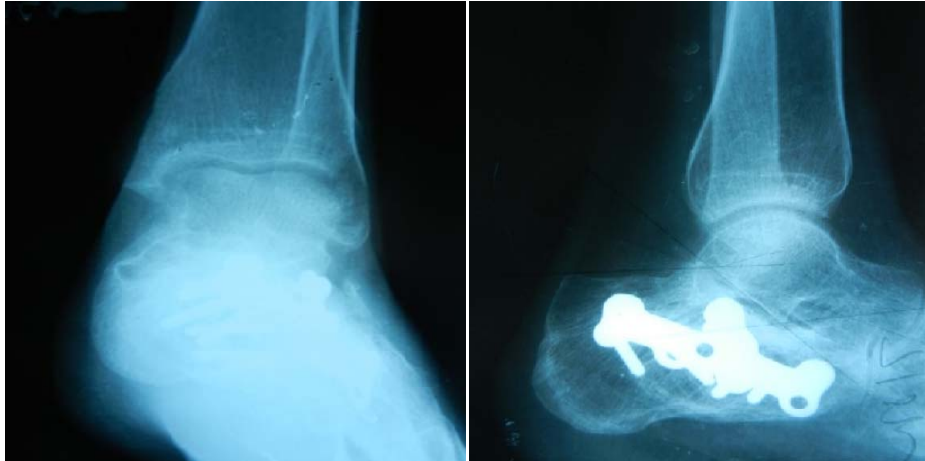

AT 1 YEAR



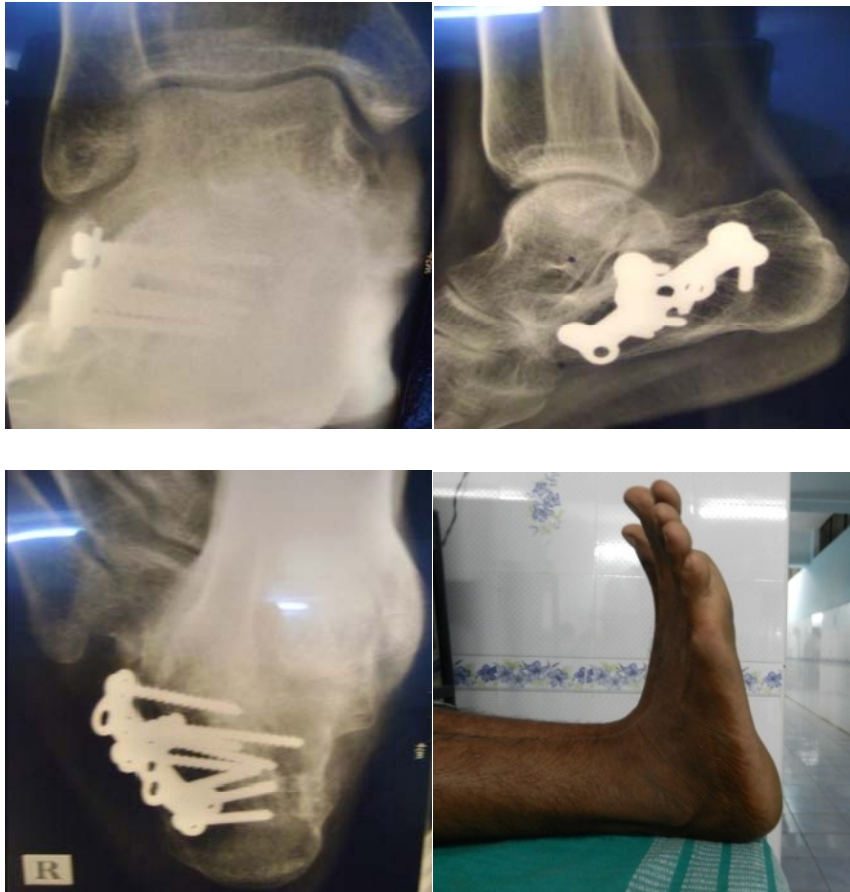

MOVEMENTS

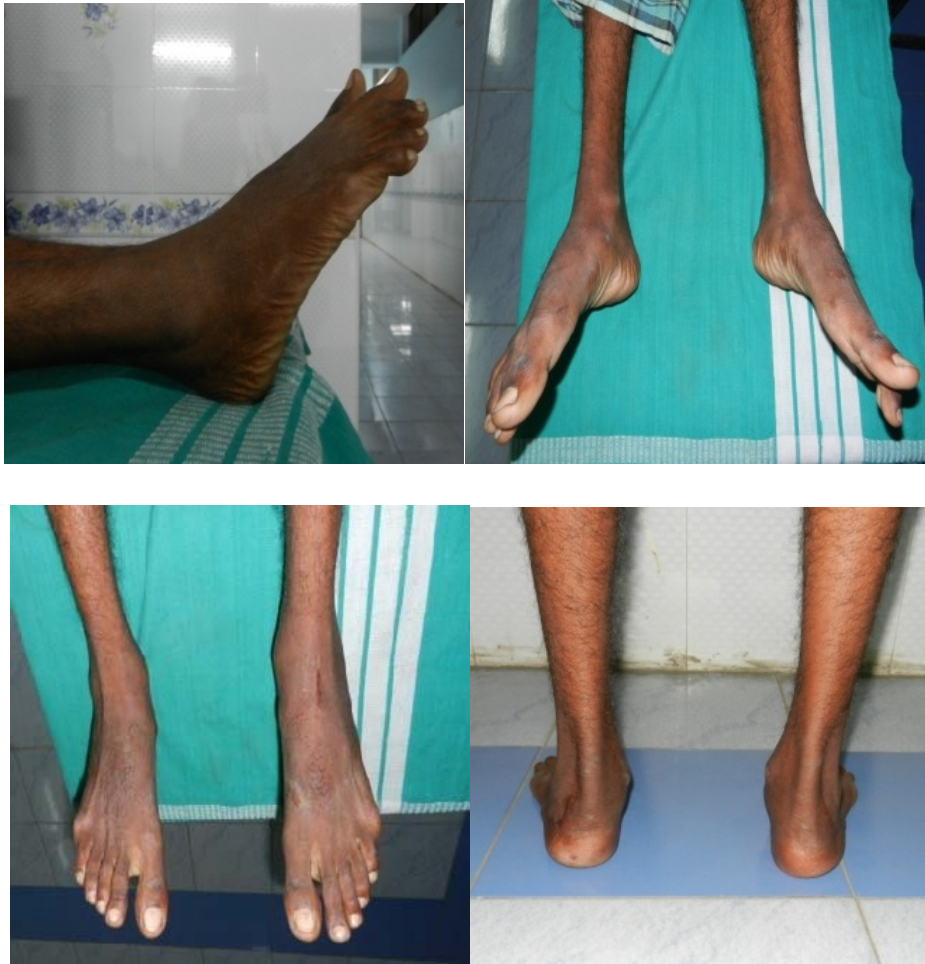

OPERATIVE CASE FOR NLCP- 2

PRE-OP CT & X-RAY



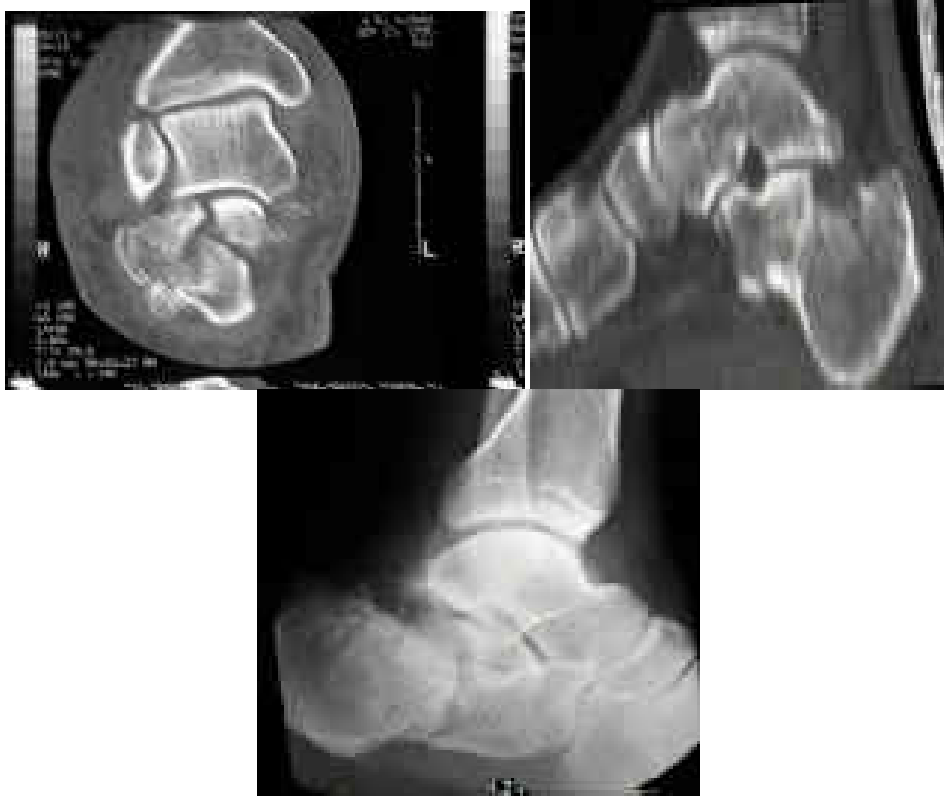

INTRAOPERATIVE



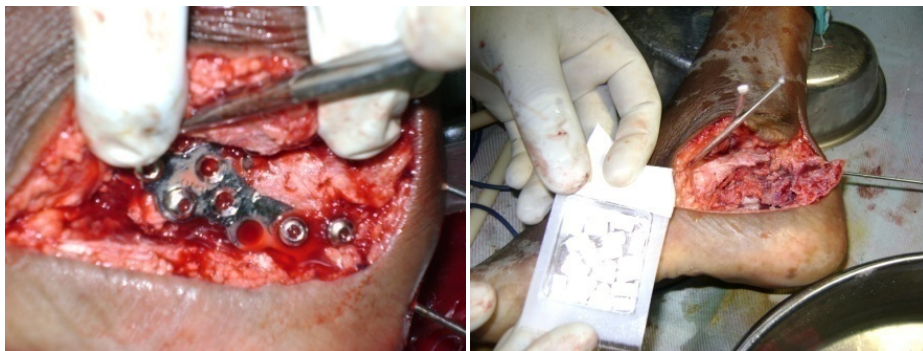

POST-OP



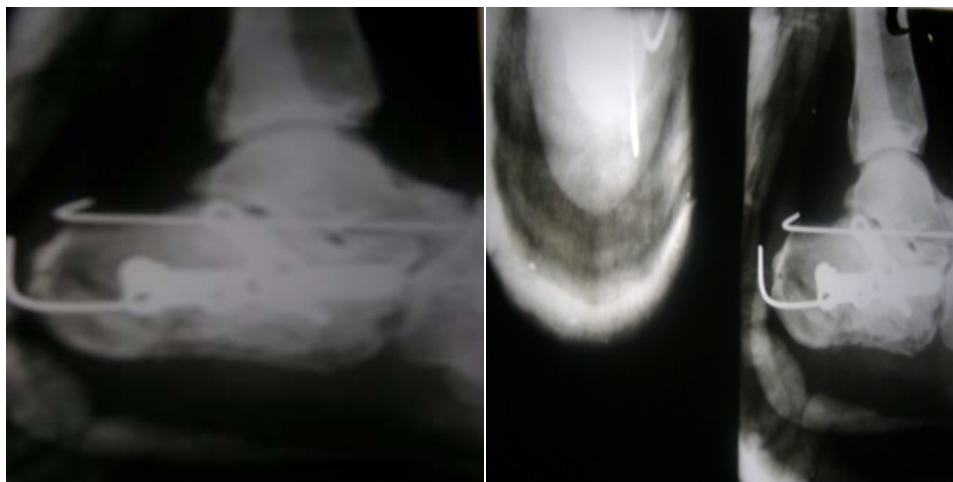

AFTER 1 YEAR



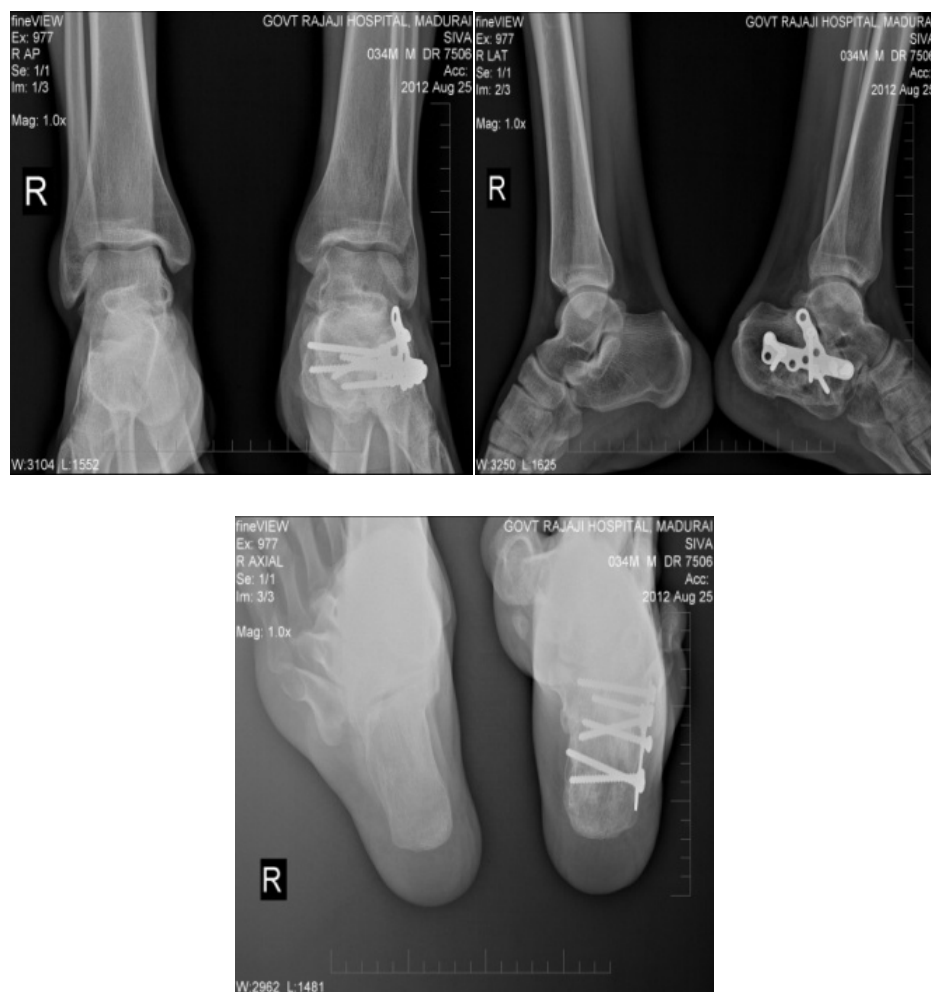

ARTHRODESIS



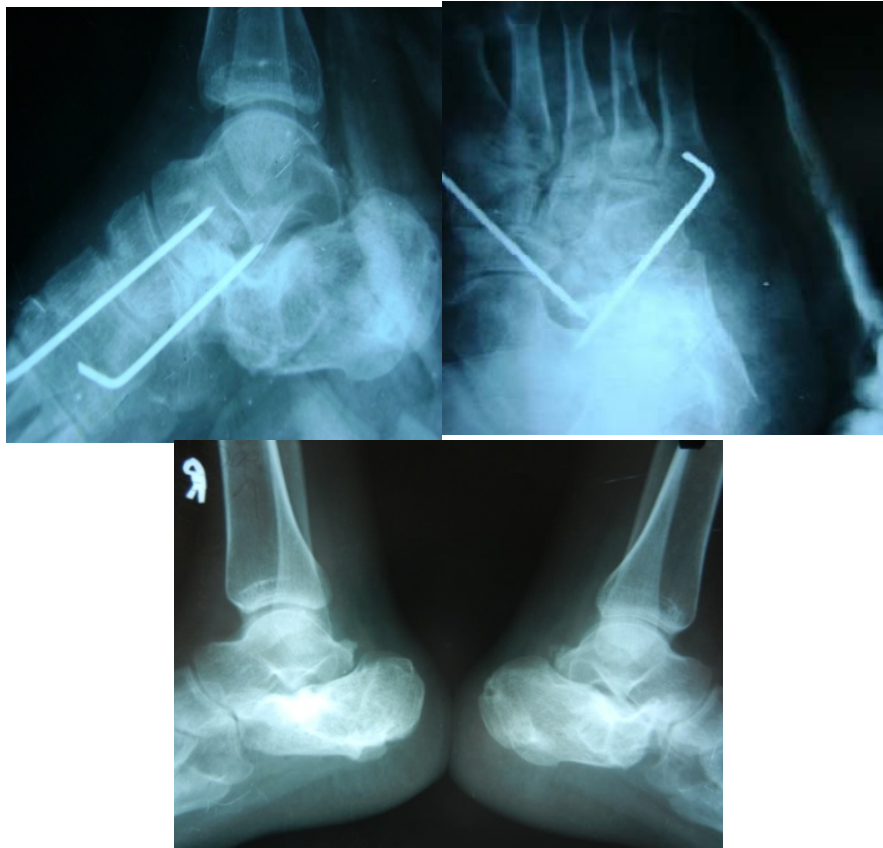

AFTER 18 MONTHS



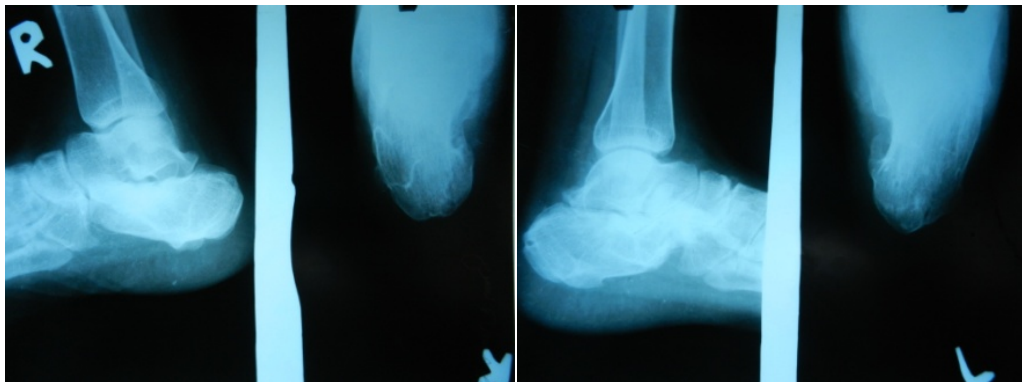

MOVEMENTS



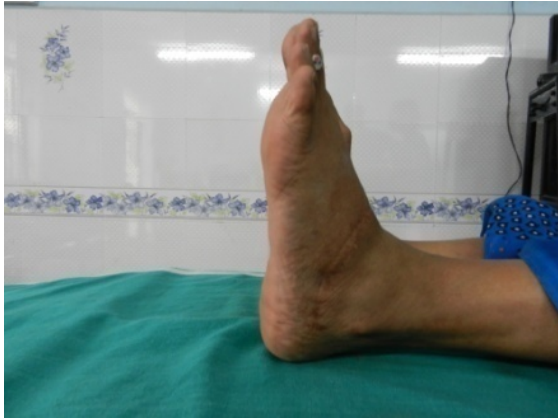

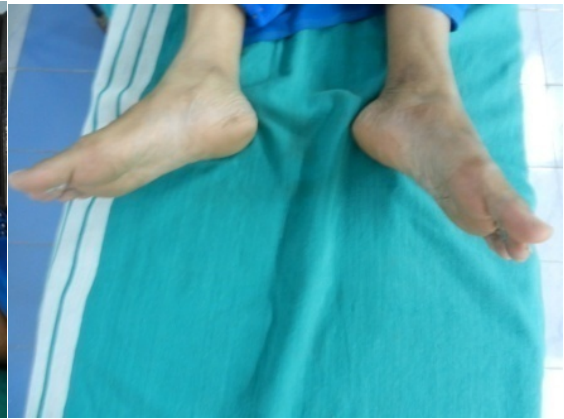

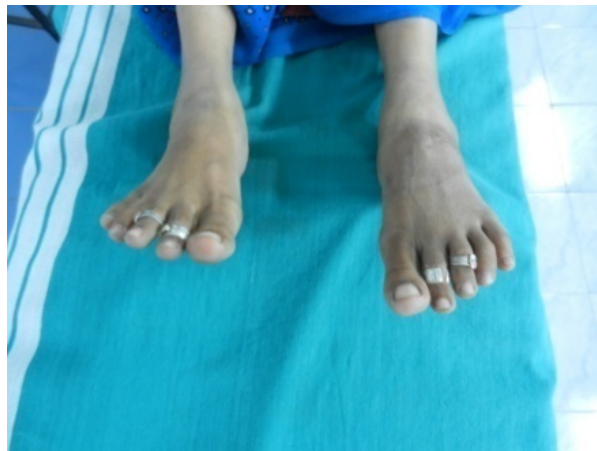

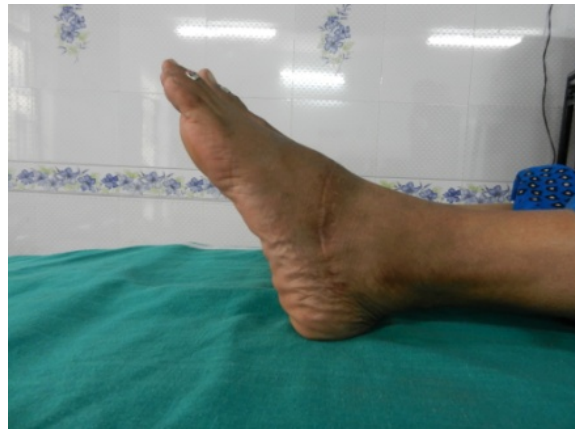

DISCUSSION

In the last decade open reduction and internal plate fixation of intraarticular calcaneal fractures has become a standard surgical method with low complication rate and better quality of life after the surgery¹⁻²⁵.

Our study group were treated with locking compression plate with locking compression screw and non locking compression plate with 3.5mm cancellous screw. 80% of the patient were treated with bone graft substitute 'G' bone 20% patient treated with autograft. Autograft patient had another scar incision and chances for wound complication. 'G' bone is the better bone substituent and does not carry any infection and disease, prevent the long term tuberosity collapse and maintain calcaneal height and width.

Excellent results in Extensile Lateral approach with plate osteosynthesis it was supported by many studies^{19,10}.Skin related complication was very less in this approach.

Buckley and meek et al¹⁰ in their comparative study of 34 cases stated that operative treatment yields better outcome provided a anatomical reduction of subtalar joint is achieved in this approach.

Our study with Muller et al regarding comminution. we confirmed the benefit of LCP implanting over the NonLCP for all Sander's type of intraarticular fractures .The most comminuted fractures in Sanders IV shows

excellent and good results with LCP plate osteosynthesis than with non- LCP treatment.

The most difficult part is to bring the anatomical reduction in Sander's Type IV. It is mostly comminuted and subtalar joint congruity maintained in intra operative period was difficult¹⁹. 4 patients had this type of fracture in the study 3 treated with LCP, one patient with Non-LCP. No patient had any skin complications

The number of patients came for postoperative followup in this period was very low.

We have evaluated the radiological parameters at the end of one year, Bohler's angle, Gissane's angle which has statistically significant ,but calcaneal height,width which has statistically insignificant results when LCP group compared with the non LCP group.

Restoration of Bohler's angle and Gissane's angle is associated with excellent results in Locking plate in our study. This fact, proved and verified by a lot of authors, confirmed the role of Bohler's angle size as a predictive factor for subsequent late complications.^{10,11}

The AOFAS- Ankle Hindfoot score which evaluates pain, functional ability, cosmesis and range of movements LCP group is better than non - LCP group but statistically insignificant.

When comparison is based on individual fracture patterns with respect to AOFAS Ankle Hindfoot Score, Sanders classification fractures LCP group is better¹⁹ than non –LCP group but it is statistically insignificant.

Sanders type III and severely comminuted type IV fractures LCP group is better. Our study type IV fractures experiences poor results in NLCP. This may be due to subtalar restriction and arthritis, soft tissue impingement and smashed heel pad syndrome¹⁹. Since the fractures are randomised and the NLCP group only one patient had Sander's Type IV, we need more number of patients and followup.

In our study, the AOFAS- Ankle Hindfoot score is 80.666 in LCP group and 71.66 in Non-LCP group. We followed a standard operative protocol, but done by different surgeons and grafting was done in all cases.

LIMITATIONS

- Our study is limited by less number of patients and a randomized
- Our sample size is small and the mean follow up period is a short and many studies have shown improvement in functional outcome after one year of follow up.
- More over plate osteosynthesis is done by different surgeons and the observer is not blinded.

CONCLUSION

- Open reduction Internal fixation remains the gold standard treatment for displaced fractures of the calcaneum, since it restores the congruity of the subtalar joint and restores the normal anatomy of the bone.
- Accurate anatomical restoration of the posterior facet is associated with excellent outcome and it should be the primary aim in reduction techniques.
- CT imaging is an essential in pre-operative evaluation of fractures, classification and in planning treatment.
- The complications associated with wound healing can be overcome by extensile lateral approach, delayed intervention after subsidence of edema and meticulous soft tissue handling.
- Bone grafting and bone graft substitutes is recommended in all cases with a void and to prevent post-operative collapse.
- To conclude open reduction and internal fixation with LC plate osteosynthesis provides **excellent and statistically significant results** when compared to non-LCP patients were noted for all intra-articular calcaneal fractures.
- Sander's type IV and severely comminuted intrarticular fractures are not considered to be the contraindication to surgery.

- In Sander's type IV and severely comminuted fractures, though the outcome LCP group is better than non-LCP group is **statistically insignificant** due to short period of follow-up.
- LCP group patient early mobilization with weight bearing walking comparatively in non LCP group patients, implant related complications was less.
- Since the functional outcome of operated patients tends to improve even after one year, we recommend a longer period of follow up of these patients for significant results when compared to the non-LCP group.

BIBLIOGRAPHY

1. Susan Nolshikawa. Campbell's Operative Orthopaedics. 12th edition. .
P 4139-4157
2. Robert Bucholz W, James Heckman D, Charles M, Court –Brown
Paul Tornetta. Rockwood and Greens Fractures in Adults. Seventh
Edition. Philadelphia: Lippincott Williams & Wilkins; 2010. P
2064-2109
3. Michael W. Chapman, Joseph M. Lane, Roger A. Mann , Richard A.
Marder et al. Chapman's Orthopaedic Surgery. 3rd edition. Lippincott
Williams & Wilkins 2001. P 2966-2981
4. Wilson J N FRCS, Watson-Jones Fractures and Joint Injuries. Seventh
Edition. Elsevier; 2009.P 1022-1034.
5. Suresh Sivanathan , Eugene Sherry , Patrick Warnke, Mark D Miller .
Mercers Textbook of Orthopaedics and Trauma. Tenth Edition.
Hodder Arnold ; P 398-402
6. Standring S, Ellis H, Healy C.Grays anatomy. The anatomical basis of
clinical practice. Thirty ninth Edition. Elseiver Churchill livingstone
2005.P1513-1514.
7. Sanders R. Current concepts Review. Intra-articular fractures of the
calcaneus: J Bone Joint Surg 2000; 82:225-50.

8. Paul M, Peter R, Hoffmeyer. Fractures of the calcaneum. J Bone Joint surg Am.2004; 86-B: 1142-45.
9. Mandeep S Dillion Fractures of the calcaneus P25-34, P 39-48,62-72
10. Buckley R, Tough S, McCormack R, et al. Operative compared with non operative treatment of intra-articular calcaneal fractures: a prospective, randomized controlled multicenter trial. J Bone Joint surg Am.2002 Oct; 84 A(10): 1733-1745
11. Buckley RE, Meek RN. Comparison of open versus closed reduction of intra-articular calcaneal fractures. J Orthop Trauma.1992;6(2):212-22
12. Brauer AC, Braden J, Michael K, Donaldson C, Buckley R. An economic evaluation of operative compared with non-operative treatment of intraarticular calcaneal fractures. J Bone Joint surg Am.2005 Dec; Vol 87-A,P2741-2749.
13. Gaskil T, Schweitzer K, Nunley J. Comparison of surgical outcome of intraarticular calcaneal fractures by age. J Bone Joint surg Am. 2010 Dec.Vol.92-A; 2884-2889.
14. Lamglait E, Cronier P, Talha A, Massin P. Internal fixation of articular calcaneus fractures with AO 3.5mm Reconstruction plate- Review of 181 cases ; J Bone Joint surg Am. Br 2009; Vol 91-B ,Supp -79

15. Potter MQ, Nunley JA. Long Term Functional outcomes after operative treatment for intra-articular fractures of the calcaneus. J Bone Joint surg Am.2009; Aug91(8):1854-1860
16. Jain V, Kumar R, Mandal DK, Osteosynthesis for intra-articular calcaneal fractures. J of orthop surg 2007;51(2):P 144-148
17. Sanders R, Fortin P, De Pasquale T, Walling A. Operative treatment in 120 displaced intra-articular calcaneal fractures. Clin Orthop Rel Research; May 1993; 290:P 82-95
18. Luc Besse J, Chotel A, Lerat J, Moyen B. Calcaneal intra-articular fracture osteosynthesis. Clinical and radiological prospective study of 31 cases. Foot and Ankle Surgery12 (2006); P 19-27.
19. Rak V, Ira D, Masek M. Operative treatment of intra-articular calcaneal fractures with calcaneal plates and its complications. Indian journal of orthopaedics July-September 2009;vol 43;issue 3 :P271-279
20. Essex-Lopresti P. The mechanism, reduction technique, and results in fractures of os calcis,1951-1952.Clinical orthopaedic and related research 1993;290:P 3-16
21. Kitaoka H, Schaap E, Chao E. Displaced intra-articular fractures of calcaneus treated non-operatively. J BoneJoint surg Am. Oct 1994 ;76-A;p1531-1540.

22. Tanaka H K, Laing PW, Functional outcome following operative fixation of intra-articular calcaneal fractures. The journal of bone and joint surgery Br 2003 vol 85-B;Supp II 128
23. Zwipp H, Rammelt S, Barthel S. Osteosynthesis for displaced intra-articular calcaneal fractures. Clinical orthopaedic and related research 1993;290:76-86
24. Yang Y, Zhao H, Zhao J, Yu G. Treatment of displaced intra-articular calcaneal fractures with or without bone grafts. A systematic review of literature. Indian journal of orthopaedics. March 2012; vol 46: Issue 2; P130-137.
25. Mostafa FM, Gamal E, Hassanin E, Abdellatif S. Surgical treatment of displaced intra-articular calcaneal fracture using a single small lateral drrt6approach. Strat Traum Limb Recon 2010; 5:P87-95.
26. Dewall M, Henderson CE, Mckinley T, Phelps T,Dolan L et al. Percutaneous reduction and fixation of displaced intra-articular calcaneal fractures. J orthop Trauma 2010; 22:P466-476.
27. Pendse A, Davethwar RN, Bhatt J, Shivkumar. Outcome after open reduction and internal fixation of intra-articular fractures of the calcaneum without the use of bone grafts.Indian journal of orthopaedics April 2006; vol 40: Number 2:P111-114.

28. Paley D, Hall H. Intra-articular fractures of the calcaneus: a critical analysis of results and prognostic factors. *J Bone Joint Surg Am.* 1993; 75A:P342-354.
29. Radnay SC, Clare PM, Sanders R. Subtalar fusion after displaced intra-articular calcaneal fractures: Does initial operative treatment matters?. *J Bone Joint Surg Am.* 2009 March;91(3):P541-546.
30. Herscorci J, Widmaier J, Scaduto J, Sanders W. Operative treatment of calcaneal fractures in elderly patients. *J Bone Joint Surg Am.* 2005; 87(6):P1260-1264.
31. Poeze M, Verbruggen J, Peter RG. The relationship between the outcome of operatively treated calcaneal fractures and institutional fracture load. A systematic review of literature. *J Bone Joint Surg Am.* May 2008; 90(5):P1013-1021.
32. Richter M, Droste P, Goesling T, Krettek C. Polyaxially-locked plate screws increase stability of fracture fixation in an experimental model of calcaneal fracture. *J Bone Joint Surg Am.* 2006; vol-88:P1257-1263.
33. Hospodar P, Guzmann C, Johnson P, Richard U. Treatment of displaced calcaneal fractures using a minimally invasive sinus tarsi approach. *Trauma update*; November 2008:Vol 31.

34. Tomesan T, Biert J, Frolke JPM. Treatment of displaced intra-articular calcaneal fractures with closed reduction and percutaneous screw fixation. *J Bone Joint Surg Am.* May 2011; 93(10):P920-928.
35. Daftary A, Hains AH, Baumgaertner M. Fractures of the calcaneus: A Review with emphasis on CT. *Radiographics* 2005; 25:1215-1226.
36. Thordarson DB, Krieger LE. Operative vs. Non-operative treatment of intra-articular calcaneal fractures: a prospective randomized trial. *Foot Ankl Int* 1996; 17:2-9.
37. Stephenson JR. Surgical treatment of displaced intra-articular fractures of the calcaneus. *Clin Orthop Relat Res* 1993;290;68-75.
38. Song KS, Kang CH, Min BW. Preoperative and postoperative evaluation of intra-articular calcaneal fractures based on CT. *J Orthop Trauma* 1997; 11:435-40.
39. Stephenson JR. Surgical treatment of displaced intra-articular fractures of the calcaneus with combined medial and lateral approach. *. Clin Orthop Relat Res* 290;68-75.1993.
40. Tornetta p. Open reduction and internal fixation of calcaneus using minifragment plates. *J Orthop Trauma* 10.63-67, 1993.
41. Zwipp H, Tscherne H. Osteosynthesis of displaced intra-articular fractures of the calcaneus. *Clin Orthop Relat Res* 1993; 290:76-86.

42. Redfern DJ, Oliveira ML, Campbell JT, et al. A Biomechanical Comparison of locking and nonlocking plate for the fixation of calcaneal fractures. *Foot ankle Int.* Mar 2006;27(3); 196-201
43. Blake MH, Owen JR, Sanford TS et al, Biomechanical evolution of a locking and nonlocking reconstruction plate via an osteoporotic calcaneal fracture model. *Foot Ankle Int*,2011;32(4) 432-6
44. Staffel K, Booth G, Rohri SM et al, A Comparison of conventional V/s locking plate in intra-articular calcaneal fractures. A Biomechanical study in human cadavers. *Clin Biomech*,2000, 22(1) 100-5
45. Illert J et al, Stability of locking and non locking plates in an osteoporotic calcaneal fracture model. *Foot ankle Int.*2011, Mar 32(3),307-13
46. Zeman P, Zeman J, Matejka J, Kondela K. Longterm result of calcaneal fracture treatment by ORIF using calcaneal locking compression plate from an extensile lateral approach, *A cta chir ortho traumatol cech* 2008 Dec 75(6) 457-64

ANNEXURE: I

ANKLE-HINDFOOT SCALE(100 POINTS TOTAL)

I. PAIN(40 POINTS)

1.	None	40
2.	Mild,occasional	30
3.	Moderate, daily	20
4.	Severe almost always present	0

II.FUNCTION: (50 POINTS)

a. ACTIVITY LIMITATIONS, SUPPORT REQUIREMENT

1.	No limitations, no support	10
2.	No limitation of daily activities, limitation of recreational activities, no support	07
3.	Limited daily and recreational activities, cane	04
4.	Severe limitation of daily and recreational activities,walker,crutches,wheelchair, brace	0

b. MAXIMUM WALKING DISTANCE,BLOCKS:

1.	Greater than 6	5
2.	4—6	4
3.	1-3	2
4.	Less than 1	0

c. WALKING SURFACES

1.	No difficulty on any surface	5
2.	Some difficulty on uneven terrain, stairs, inclines, ladders	3
3.	Severe difficulty on uneven terrain, stairs, inclines, ladders	0

d. GAIT ABNORMALITY

1.	None, slight	8
2.	Obvious	4
3.	Marked	0

e. SAGITTAL MOTION (FLEXION PLUS EXTENSION)

1.	Normal or mild restriction (30 degree or more)	8
2.	Moderate restriction (15-19 degree)	4
3.	Severe restriction (less than 150)	0

a. HINDFOOT MOTION (INVERSION PLUS EVERSION)

1.	Normal or mild restriction(75%-100% normal)	6
2.	Moderate restriction(25%-74%normal)	3
3.	Marked restriction (less than 25% normal)	0

b. ANKLE – HINDFOOT STABILITY (ANTEROPOSTERIOR, VARUS-VALGUS)

1.	Stable	8
2.	Definitely unstable	0

b. ALIGNMENT (10 POINTS)

1.	Good, plantigrade foot, midfoot well aligned	15
2.	Fair, plantigrade foot, some degree of midfoot malalignment observed, no symptoms	8
3.	Poor, nonplantigrade foot, severe malalignment, symptoms	0

ASSESS WOUND HEALING

SUBTALAR ARTHRITIS

CALCANEAL MALPOSITION/ MALUNION

LATERAL/TALOTIBIAL IMPINGEMENT SYNDROME

BONE GRAFT REQUIREMENT

ANNEXURE II:

PROFORMA

NAME:

AGE:

SEX:

ADDRESS:

I.P NO:

UNIT:

DOA:

DOS:

WARD:

MODE OF INJURY:

SIDE:

ASSOCIATED INJURIES:

SANDERS CLASSIFICATION:

ESSEX LOPRESTI CLASSIFICATION:

PAST MEDICAL HISTORY:

INVESTIGATION:

URINE: ALBUMIN, SUGAR, DEPOSITS

BLOOD: HB, UREA, SUGAR, CREATININE, GROUPING
&TYPING,VCTC

ECG:

X-RAYS: AP,LATERAL VIEW AND HARRIS AXIAL VIEW OF ANKLE

CHEST PA VIEW

CT CALCANEUM: AXIAL, CORONAL WITH 3 D RECONSTRUCTION

INITIAL MANAGEMENT: BK SLAB,LIMB ELEVATION,NSAIDS

OPERATIVE GROUP /NON OPERATIVE GROUP:

SURGERY AND IMPLANTS:

DATE OF SURGERY:

TIME INTERVAL:

PLATE AND SCREWS:

OPERATIVE TIME:

COMPLICATIONS:

SKIN NECROSIS:

MALUNION:

ARTHRITIS:

NEUROLOGICAL:

PERONEAL TENDINITIS:

HEEL EXOSTOSIS:

OTHERS:

LEFT

Month	Ankle dorsiflexion	Ankle plantarflexion	Inversion	Eversion	AOFAS Ankle HIND FOOT SCORE

RIGHT

Month	Ankle dorsiflexion	Ankle plantarflexion	Inversion	Eversion	AOFAS Ankle HIND FOOT SCORE

MASTER CHART

LCP CASES

SAMPLE	AGE	SEX	MODE OF INJURY	SANDERS	ASSOCIATED INJURY	TIME OF SURGERY (D)	PRE OP BOHLER	POST OP BOHLER	PRE OP GISSANE	POST OP GISSANE	PRE OP HEIGHT	POST OP HT	PRE OP Width	POST OP Width	GRAFTING	UNION	COMPLICA	AHF	SCALL	LATE COM	FOLLOW PERIOD	IMPLANT	EXIT
1	21 M	FALL	III			12	13	32	128	120	42	46	54	49 G BONE	**		EXCELLENT						
2	35 M	FALL	II	SPINE		10	15	28	135	122	44	48	57	50 G BONE	**		EXCELLENT						
3	33 M	RTA	IV			14	12	28	138	124	43	48	60	51 G BONE	**		FAIR						
4	25 M	RTA	II			17	16	32	141	120	40	48	58	50 BONE GRAFT	**		EXCELLENT						
5	37 M	RTA	IV			13	13	26	130	118	39	45	51	48 G BONE	**		GOOD						
6	31 F	FALL	IV			15	12	28	132	122	41	46	53	49 G BONE	**		POOR						
7	36 M	RTA	III	SUBTROCHANTERIC	F	10	8	32	134	118	38	45	56	51 BONE GRAFT	*	SUPERFICI	POOR						
8	42 M	FALL	IV			18	10	24	136	116	40	47	61	50 G BONE	**		EXCELLENT						
9	30 M	FALL	II			19	12	26	128	120	46	48	52	49 G BONE	**		GOOD						
10	23 M	FALL	III	SPINE		11	11	26	132	118	44	49	52	50 G BONE	**		GOOD						

Non-LCP CASES

SAMPLE	AGE	SEX	MODE OF INJURY	SANDERS	ASSOCIATED INJURY	TIME OF SURGERY (D)	PRE OP BOHLER	POST OP BOHLER	PRE OP GISSANE	POST OP GISSANE	PRE OP HEIGHT	POST OP HT	PRE OP Width	POST OP Width	GRAFTING	UNION	COMPLICA	AHF	SCALL	LATE COM	FOLLOW PERIOD	IMPLANT	EXIT
1	25 M	FALL	II			12	14	22	132	124	44	46	56	52 G BONE	**	SUPERFICI	EXCELLENT						
2	34 M	FALL	II	SPINE		16	16	20	130	122	42	48	58	51 G BONE	**		POOR		SUBTALAR ARTHRITIS				
3	37 M	FALL	III			18	18	22	128	128	43	50	54	51 BONE GRAFT	**		GOOD						
4	23 M	RTA	III			14	17	21	134	126	42	46	60	53 G BONE	**		GOOD						
5	21 F	FALL	II			13	15	20	130	136	40	46	50	50 G BONE	**		POOR						
6	40 M	RTA	II	INTER TROCHANTERIC		14	16	22	132	120	38	46	61	51 G BONE	**	SUPERFICI	EXCELLENT						
7	28 M	RTA	III			15	13	20	128	122	46	48	56	51 G BONE	**		POOR		SUBTALAR ARTHRITIS				
8	26 F	FALL	II			17	12	20	136	128	44	48	50	50 G BONE	*	DEEP INF	FAIR		PLATE EXPOSED AFTER 4 MONTHS				
9	29 M	RTA	III			19	10	18	128	124	39	46	54	50 BONE GRAFT	**	OSTEOMY	FAIR						
10	31 M	RTA	IV			11	16	22	134	136	42	48	52	50 G BONE	**		POOR		SUBTALAR ARTHRITIS				