

A STUDY ON INFECTED NON UNION TIBIA MANAGED BY ILIZAROV FIXATION

Dissertation submitted to

**THE TAMILNADU DR.MGR MEDICAL UNIVERSITY
CHENNAI- 600032**

*in partial fulfilment of the regulations
for the award of the degree of*

M.S (ORTHOPAEDIC SURGERY)

BRANCH II



**GOVT. KILPAUK MEDICAL COLLEGE
CHENNAI- 600 010**

APRIL- 2016

CERTIFICATE

This is to certify that this dissertation entitled '**A STUDY ON INFECTED NON UNION TIBIA MANAGED BY ILIZAROV FIXATION**' is a record of bonafide research work done by **Dr.A.KARTHIKEYAN**, post graduate student under my guidance and supervision in fulfilment of regulations of The Tamilnadu Dr. M.G.R. Medical University for the award of M.S. Degree Branch II (Orthopaedic Surgery) during the academic period from 2013 to 2016, in the Department of Orthopaedics, Govt. Kilpauk Medical College, Kilpauk, Chennai – 600 010.

Prof. K. Raju,
M.S.Ortho., D.Ortho.,
Professor
Department of Orthopaedics
Govt. Kilpauk Medical College
Chennai-600010

Prof. N. Nazeer Ahmed
M.S.Ortho., D.Ortho.,
Professor and HOD
Department of Orthopaedics
Govt. Kilpauk Medical College
Chennai-600010

Prof.R.NARAYANABABU., M.D., D.C.H.
The DEAN,
Govt. Kilpauk Medical College,
Chennai-600010

ACKNOWLEDGEMENT

My heartfelt gratitude to my teacher, mentor and guide **Prof.K.Raju, M.S. (Ortho),D.Ortho.**, Professor of Orthopaedics, for his esteemed guidance and valuable suggestions, under whom I have the great honour to work as a graduate student.

I would like to express my gratitude and reverence to **Prof.N.Nazeer Ahmed, M.S.(Ortho), D.Ortho.**, Professor and Head of the Department of Orthopaedics, Govt. Kilpauk Medical College, for his invaluable help and guidance.

I sincerely thank **Prof.S.Anbazhagan, M.S.(Ortho), D.Ortho.**, Professor of Orthopaedics, Govt. Royapettah Hospital, Chennai, and **Prof.R.Balachandran, M.S. (Ortho), D.Ortho.**, Professor of Orthopaedics, Government Royapettah Hospital, for their expert guidance and constant support.

I owe much to my Assistant Professors **Dr.G.Mohan M.S. (Ortho),Dip.N.B (Ortho), MNAMS, Dr.C.AnantharamanM.S. (Ortho), Dr.R.Karushanmugakarhikeyan., M.S.(Ortho), Dr.SamuelGnanamM.S. (Ortho), Dr.S.S.SukumaranM.S.**

(Ortho).,D.Ortho., Dr.Arunmozhirajan., M.S.(Ortho)., Dr.Prabhakarsingh., M.S.(Ortho)., D.C.H., Dr.S.Prabhakar, M.S.Ortho., D.Ortho., who stood by me in every step of this study, and without whose guidance, help and motivation this study would not have been completed. I express my sincere thanks to them for their everlasting support and encouragement.

I thank **Prof.R.NARAYANA BABU M.D., DCH.,** Dean, Govt. Kilpauk Medical College, Chennai-10 for permitting me to utilize the hospital facilities for this study.

I thank my colleagues and friends who helped me throughout the study with valuable suggestions, comments and assistance with enthusiasm.

My sincere thanks to our Ward & Operation Theatre Staff Members, Staff Members of the Department of Anaesthesia and Radiology for their endurance and help in this study.

My sincere thanks to all the Patients for participating and their extreme cooperation in conducting this study.

DECLARATION

I **Dr.A.KARTHIKEYAN**, solemnly declare that the dissertation, '**A STUDY ON INFECTED NON UNION TIBIA MANAGED BY ILIZAROV FIXATION**' is a bonafide work done by me in the Department of Orthopaedics, Govt. Kilpauk Medical College, Chennai under the guidance of **Prof. K. Raju, M.S.Ortho., D.Ortho.**, Professor of Orthopaedic Surgery, Govt. Kilpauk Medical College, Chennai-600010.

This dissertation is submitted to "**THE TAMILNADU DR. M.G.R MEDICAL UNIVERSITY**", towards partial fulfilment of regulations for the award of **M.S.DEGREE BRANCH II (Orthopaedic Surgery)**.

Place: Chennai

Signature

Date:

(Dr.A.KARTHIKEYAN)

INSTITUTIONAL ETHICAL COMMITTEE
GOVT. KILPAUK MEDICAL COLLEGE,
CHENNAI-10

Protocol ID. No.12/02/2015 **Dt:01/02/2015**

CERTIFICATE OF APPROVAL

The Institutional Ethical Committee of Govt. Kilpauk Medical College, Chennai reviewed and discussed the application for approval "A Study on infected non union tibia managed by ilizarov fixation"- For Project Work submitted by Dr.A.Karthikeyan, Post Graduate in MS (Ortho), Govt. Kilpauk Medical College, Chennai.

The Proposal is APPROVED.

The Institutional Ethical Committee expects to be informed about the progress of the study any Adverse Drug Reaction Occurring in the Course of the study any change in the protocol and patient information /informed consent and asks to be provided a copy of the final report.


CHAIRMAN,

Ethical Committee

Govt. Kilpauk Medical College, Chennai



[illegible]



Digital Receipt

This receipt acknowledges that Turnitin received your paper. Below you will find the receipt information regarding your submission.

The first page of your submissions is displayed below.

Submission author: 221312152 . Ms. Orthopaedics DR...
 Assignment title: TNMGRMU EXAMINATIONS
 Submission title: A STUDY ON INFECTED NON UNIO..
 File name: thesis_very_NEW.docx
 File size: 13.35M
 Page count: 88
 Word count: 11,021
 Character count: 58,032
 Submission date: 30-Sep-2015 02:44PM
 Submission ID: 573935441



CONTENTS

Sl. No.	Title	Page No.
1.	Introduction	1
2.	Aim and Objectives	2
3.	Review of Literature	3
4.	Materials and Methods	56
5.	Surgical Techniques	59
6.	Observation	62
7.	Results	70
8.	Discussion	73
9.	Statistical Analysis	76
10.	Conclusion	80
11.	Illustration of Cases	81
	Bibliography	
	Master Chart	
	Annexure	

INTRODUCTION

India has the highest road traffic accident rates in the world .Lower limbs are involved more than 45%. Tibia is more prone to injuries. High energy tibial fractures are associated with compartment syndrome, vascular,neural injuries.Closed fractures have less infection rate than open fractures.

Infected non union of tibia affects functionalability,economic hardship and loss of self esteem to the patient.Infected non-union has been defined as a state of failure of union for 6-8 months with persistent infection at the fractured site ⁽¹⁾. Infected tibial non-union is common in clinical practice ⁽²⁾ and there are usually some co existingproblems of bone and soft tissue loss,deformities,limb length inequalities and polybacterial infection ⁽³⁾. The treatment of infected tibial non-union has still been a challenge for orthopaedic surgeons ⁽⁴⁾.

A Breakthrough technique invented by Gavriil Abramovich Ilizarov using ring fixator. The stability of the fixation allows weight bearing,ambulation and joint mobilisation.Progressive bone Histiogenenesis following corticotomy and bone transport helps in bring bone gaps eradicating infection and promoting fracture union ⁽⁵⁾

AIM AND OBJECTIVES

1. To evaluate cases of infected non-union tibia and their management using ilizarov fixation.
2. To analyse the fracture healing pattern.
3. To analyse the clinical and radiological outcome of the above procedure

REVIEW OF LITERATURE

HISTORY:

GAVRIIL ABRAMOVICH ILIZAROV was born in the small town of Beloveghsk in the western part of Whit Russia(1921).

In 1939,he was accepted to the Simpheropol Medical School in Russian region of Crimea. Dr.Ilizarov graduated from the school in 1944.

In 1950, he was promoted to the position of a staff physician in the hospital for the war invalids in small Siberian city of Kurgan, over 2000 km east of Moscow.

The Ilizarov ring was first in the world with two k-wires in crossing direction.He use a careful bone cut with slow gradual traction and almost always there was a new bone formation.

Early 1960, Dr.Ilizarov reported the first successful lengthening of upto 25cm of the shortened lower extremities.

Ilizarov's statements that "in the fire of the distraction regenerate burns the infection".

SURGICAL ANATOMY

A full knowledge of both anatomy and topography of the leg is essential in planning and operating the lower extremities.

Medial and lateral condyles of the tibia are felt better in a flexed knee.

Tibial tuberosity is the bony prominence in the front of the upper part of tibia, 2.5cm distal to the knee joint line.

Head of the fibula lies posterolaterally at the level of tibial tuberosity. It serves as a guide to common peroneal nerve which winds around the posterolateral aspect of the neck of fibula.

Shin is the subcutaneous anterior border of tibia. It is sinuously curved and extends from the tibial tuberosity to anterior margin of the medial malleolus.

Medial surface of the tibia is subcutaneous except in the uppermost part.

Medial malleoli is the bony prominence on the medial side of the ankle. It is formed by a downward projection from the medial surface of the lower end of tibia.

Lateral malleolus is a bony prominence on the lateral side of ankle. It is formed by the lower end of the fibula. It is larger but narrower than the medial malleolus. The posterior borders of two malleoli are in the same coronal plane, but the anterior border of lateral malleolus is about 1.5cm behind that of medial malleolus.

Gastrocnemius and the underlying soleus forms the flesh prominence of the calf. These muscles become prominent when heel is raised as standing on toes.

Tendocalcaneus is the strong, thick tendon of these muscles, it is attached below the posterior surface of calcaneus.

ANTERIOR COMPARTMENT

The muscles of the anterior compartment of the leg are tibialis anterior, extensor hallucis longus, extensor digitorum longus, extensor digitorum brevis, peroneus tertius. Deep peroneal nerve is the nerve of anterior compartment of the leg. This is one of the two terminal branches of common peroneal nerve.

ANTERIOR VIEW OF TIBIA AND FIBULA



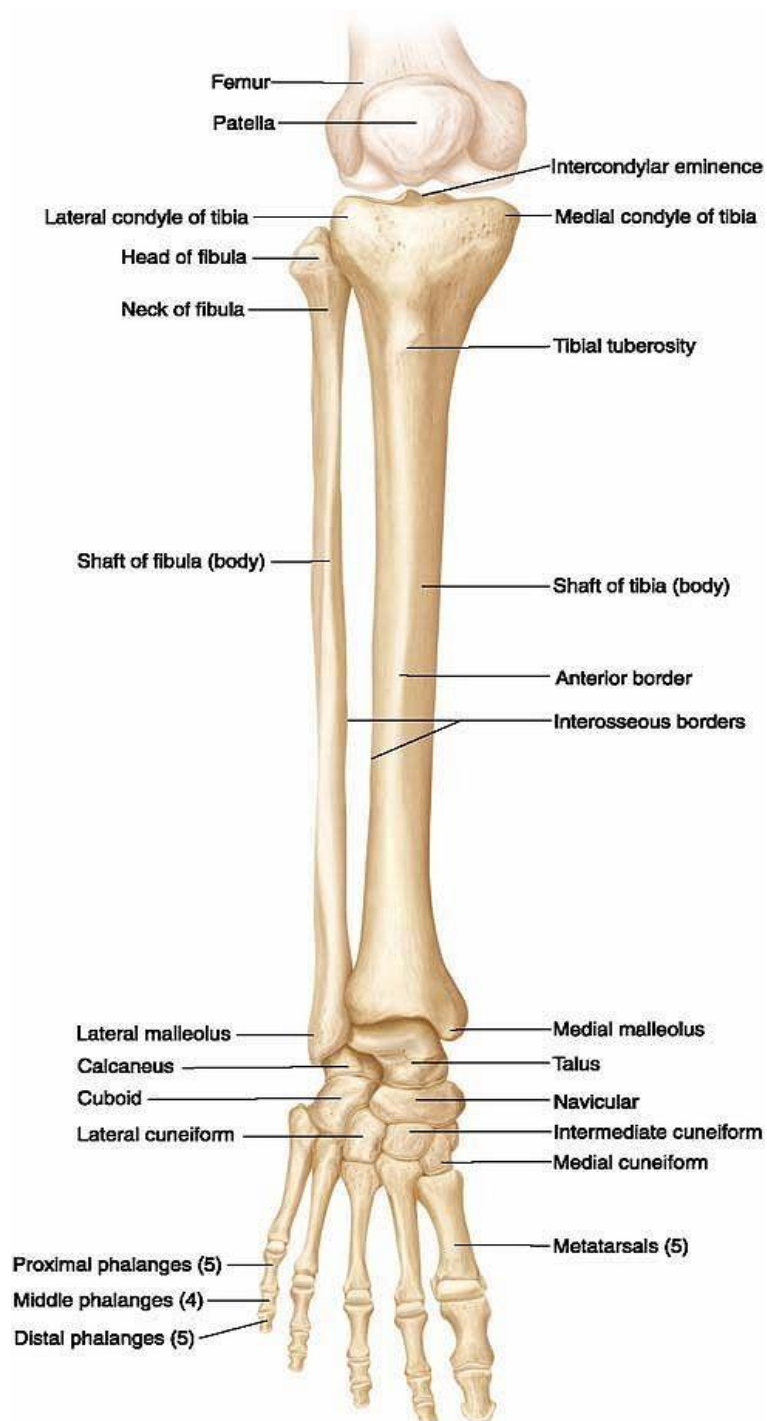

POSTERIOR VIEW OF TIBIA AND FIBULA



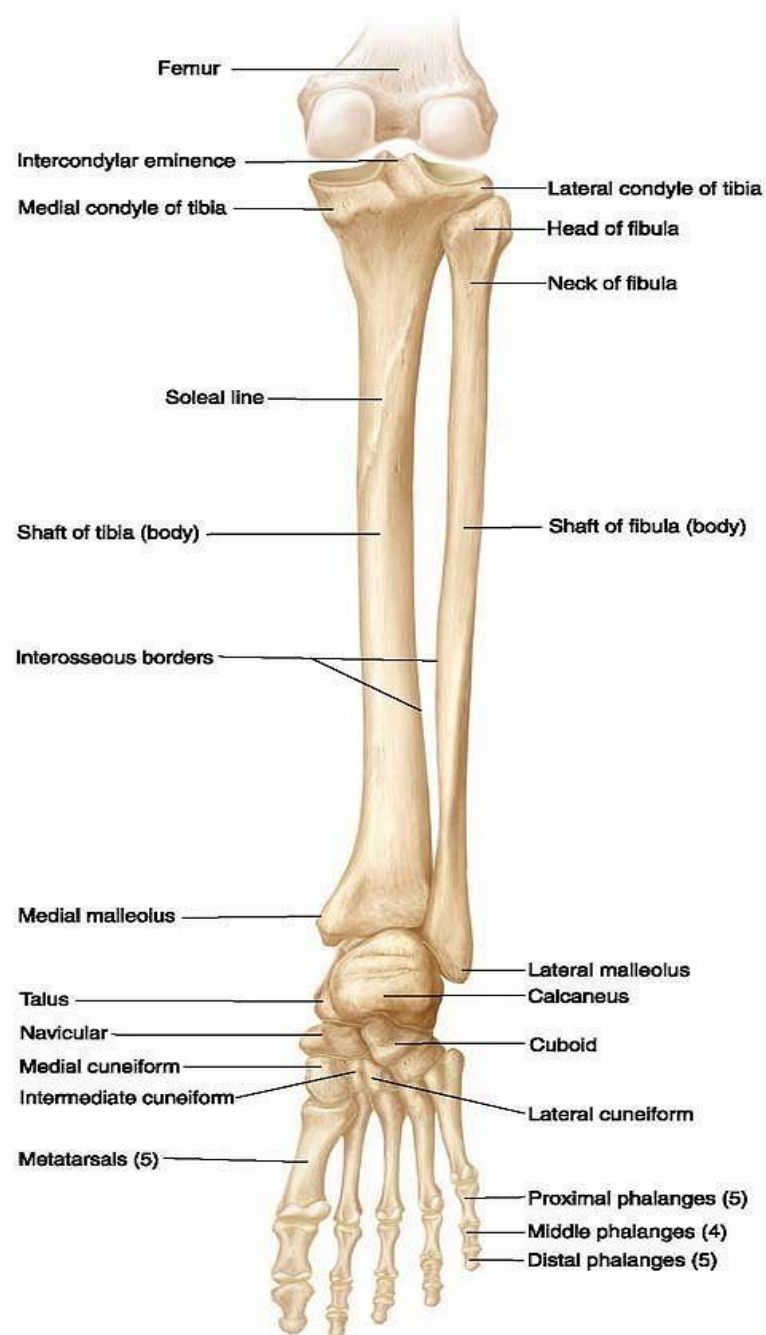

LATERAL OR PERONEAL COMPARTMENT

Lateral compartment of the leg is bounded anteriorly by the anterior intermuscular septum, posteriorly by the posterior intermuscular septum, medially by the lateral surface of fibula and laterally by the deep fascia. The muscles of the compartment are peroneus longus and brevis. Superficial peroneal nerve is the nerve of lateral compartment.

SUPERFICIAL POSTERIOR COMPARTMENT

Gastrocnemius, Soleus and plantaris are in the superficial posterior compartment. Plantar flexion of the foot is the function of this compartment.

DEEP POSTERIOR COMPARTMENT

Deep posterior compartment contains Tibialis posterior, Flexor hallucis longus, Flexor digitorum longus and popliteus. Plantar flexion of foot and toes and inversion of foot are the main functions. Posterior tibial artery is the main arterial supply.

ANTERIOR MUSCLE ATTACHMENT



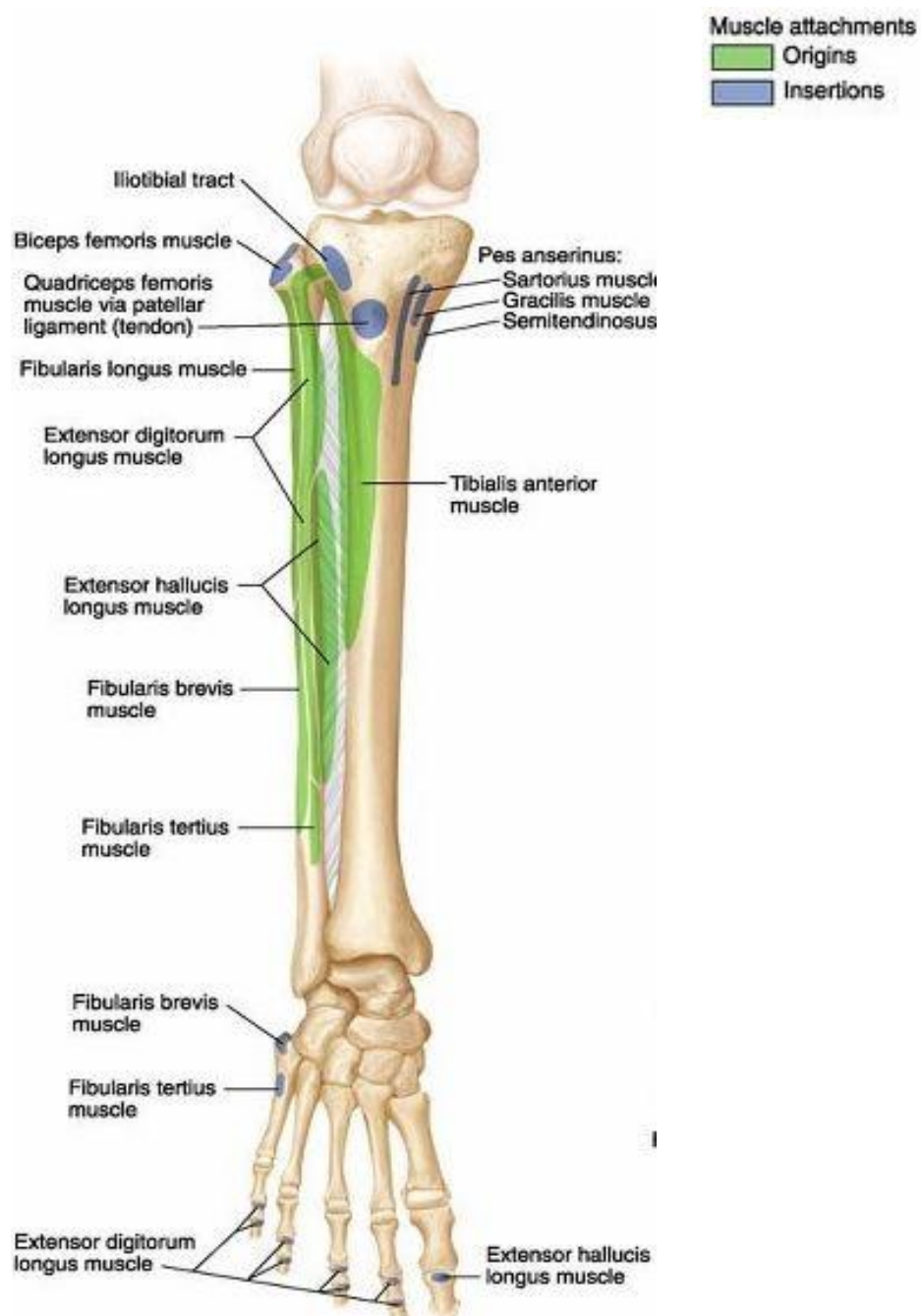

POSTERIOR MUSCLE ATTACHMENT

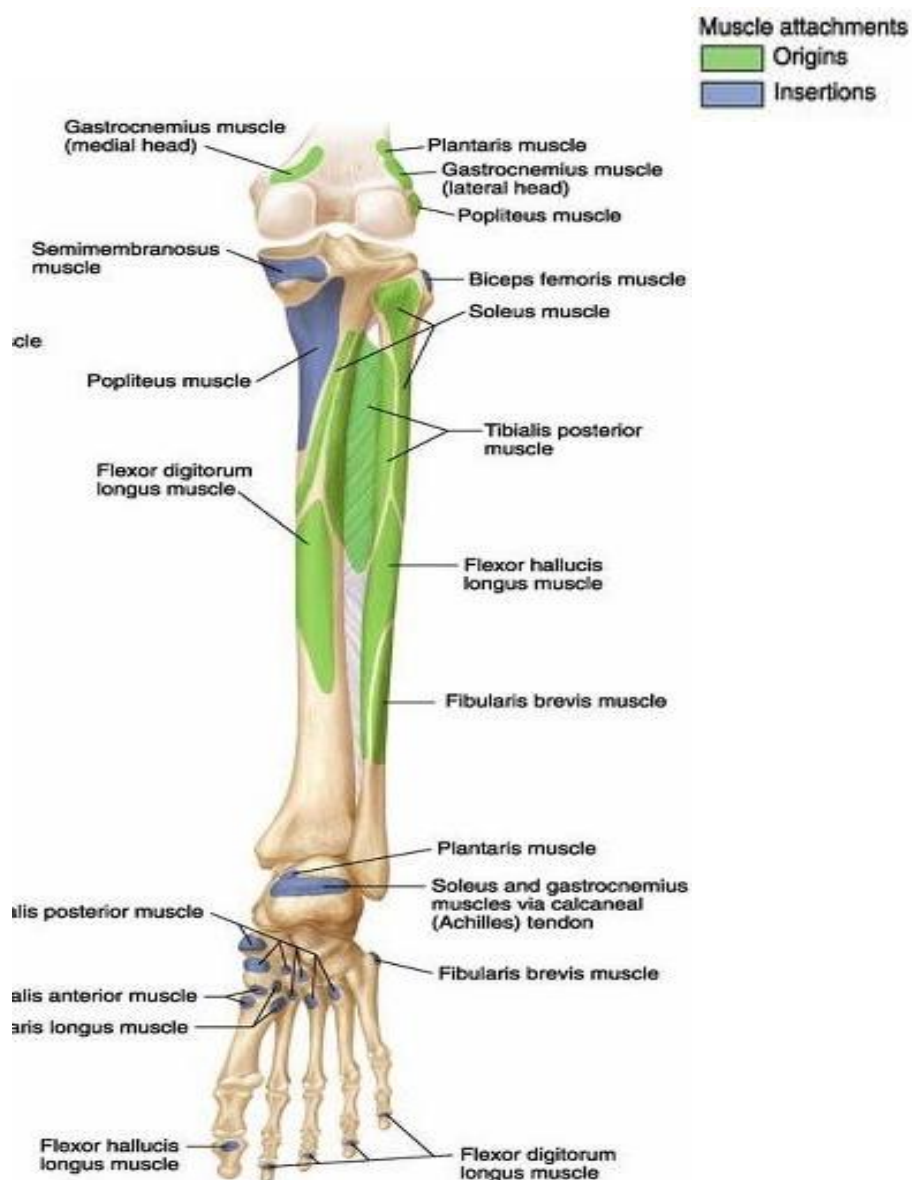

BLOOD SUPPLY: (6)

1. Principle nutrient artery is the largest nutrient artery in the body. It is a branch of the posterior tibial artery which enters the bone on its posterior surface at the upper end of vertical ridge. Dividing into three ascending and one descending branch which gives off branches to endosteal surface.
2. The periosteum receives its blood supply from the anterior tibial artery. Periosteal arterioles enter through diaphyseal cortex.
3. Metaphyses are supplied by metaphyseal arteries.
4. Epiphyses are supplied by epiphyseal arteries.

The lower third of tibia is more prone for infection and non-union because of decreased blood supply and inadequate muscle cover.

A. Orientation



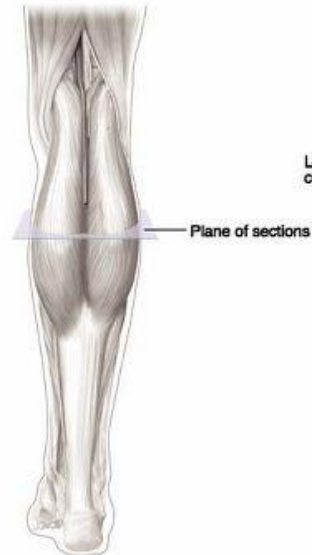

B. Compartments of the leg



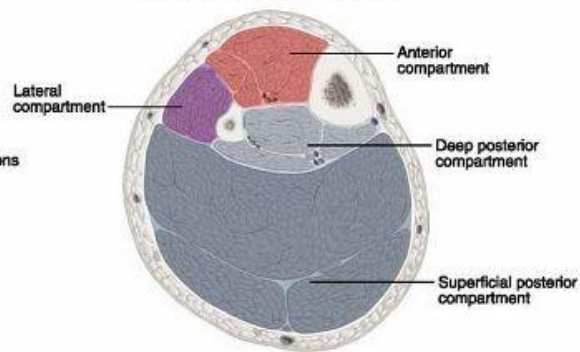

C. Cross section



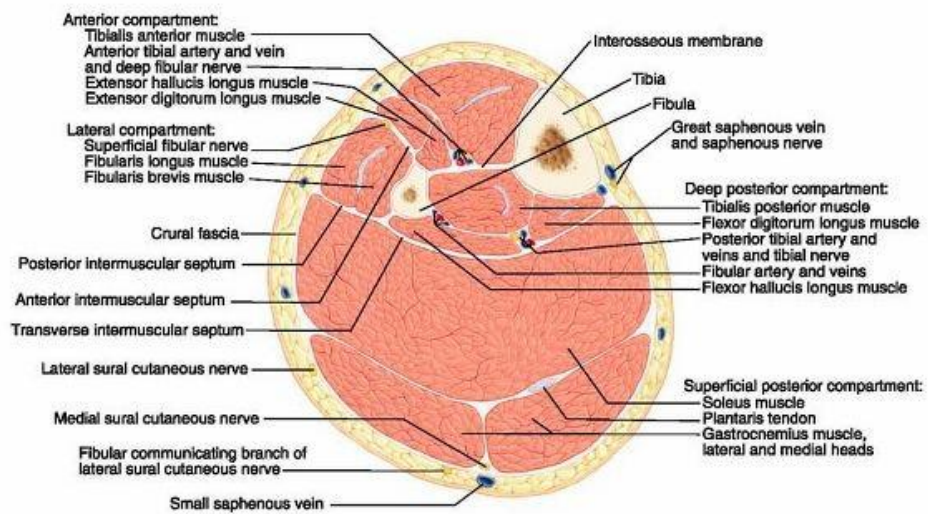

BRINKAR DEFINITION OF NON-UNION

A fracture is said to have “gone on to nonunion” when the normal biologic healing processes cease to the extent that solid healing will not occur without further treatment intervention. The definition is subjective, with criteria that result in high interobserver variability. The literature reveals a myriad of definitions of nonunion.

Food and Drug Administration (FDA) defines a non-union as a fracture that is at least 9 months old and has not shown any signs of healing for 3 consecutive months^(7,8) Müller’s⁽⁹⁾ definition is failure of a (tibia) fracture to unite after 8 months of nonoperative treatment. These two definitions are widely utilized, but their arbitrary use of a temporal limit is flawed⁽¹⁰⁾ For example, several months of observation should not be required to declare a tibial shaft fracture with 10 cm of segmental bone loss a nonunion. Conversely, how does one define a fracture that continues to consolidate but requires 12 months to heal?⁽¹¹⁾

We define nonunion as a fracture that, in the opinion of the treating physician, has no possibility of healing without further intervention. We define delayed union as a fracture that, in the opinion of the treating physician, shows slower progression to healing than anticipated and is at risk of nonunion without further intervention. To understand the

biological processes and clinical implications of fracture nonunion, an understanding of the normal fracture healing process is required. The following section reviews the local biology of fracture healing, requirements for fracture union, and types of normal fracture repair.

PARAMETERS FOR INFECTED NONUNION OF TIBIAL FRACTURE: ⁽¹²⁾

Exposed bone that has no vascularised coverage for more than 6 weeks.

1. Purulent drainage.
2. Positive bacterial culture from the wound.
3. Histological evidence of necrotic bone contains empty lacunae.

Patient's history and physical examination is must for infected non-union of tibia. An history of open fracture associated with pain and movement at fracture site in the presence of soft tissue swelling and previous surgery, all these suggest infection even in the absence of active drainage, systemic symptoms or elevated laboratory parameters.

CAUSES: ⁽¹³⁾

Infected non-union of tibia can develop:

- a) After an open fracture
- b) After a previous open reduction and internal fixation (ORIF)
- c) Sequale of chronic hematogenous osteomyelitis.

The most common cause of infected non-union is open fracture.

Tibia is most commonly involved.⁽¹⁴⁾

PATHOPHYSIOLOGY OF POSTTRAUMATIC**OSTEOMYELITIS: ^(15,16,17)**

Osteomyelitis is a most common complication of open fractures and associated with severe soft tissue injury. Even after years of quiescence, osteomyelitis has tendency to recur. It has been proposed that cure is not an appropriate word to osteomyelitis, that the best can hope to accomplish is arrest.

The stages are:

- a. Entry of pathogens
- b. Establishment of infection
- c. Interference in host reaction to infection

- d. Damage to the host
- e. Persistence of infection

a)Entry of pathogens:

Skin and mucus membranes are mechanical barriers that normally protect the host. Osteomyelitis is an infrequent complication in closed fractures. The incidence of osteomyelitis is much higher in open fractures. From the environment bacteria have the opportunity to enter the wound directly.

Farm injuries – *Clostridium perferinges*, fresh water injuries – *Aeromonas hydrophilia*, *pseudomonas aueroginosa* and salt water injuries – *Vibrio*, *Erysipelothria* infections are common contamination. Most common post traumatic osteomyelitis are caused by hospital acquired pathogens such as coagulase positive staphylococci, enteric Gram negative bacilli and *pseudomonas aueroginosa*.

b) Establishment of infection:

The bacteria in a wound is not sufficient to cause infection. Approximately 60% to 70% of open fractures are contaminated by bacteria.

Factors involved in establishment of infection are:

1. Damage to the soft tissue and bone – there is 30 – 40% risk of infection in type 3B open fractures. Damaged soft tissue and bone express potential binding sites for bacteria such as collagen.
2. Blood supply are compromised – necrosed tissue act as foreign body.
3. Implant used for stabilization – more foci for colonization of bacteria.

Bacteria attached to host surface are ability to produce biofilm (protective covering over bacteria under which colonies thrive). Biofilm forms strong bond with glycoproteins of the tissue substrate. Biofilm protects bacteria from antibiotics, inhibits phagocytosis and impairs T lymphocytes and b lymphocytes function.

c) Interference in host reaction to infection:

Acute inflammatory reaction is the initial host response to infection which fights against the bacteria. Trauma has been reported to delay the inflammatory response, depress cell mediated immunity, function of

polymorphonuclear leukocytes including chemotaxis, superoxide production and microbial killing.

The prosthetic implant inside the body at the site of infection can inhibit the efforts of host defence mechanisms.

Dean et al found that Cr and Ti inhibit mitogen stimulated T cell and B cell proliferation, production of IL-2 and INF gamma.

d) Damage to host:

The primary role of initial inflammatory response is to destroy bacteria and control the spread of infection. Proteolytic enzymes released by phagocytes also can damage the surrounding tissue.

Osteopenia may predispose the patient to pathologic fractures. If a fracture is present, bone resorption prevent or delay its healing.

Bacterial products lipopolysaccharide of Gram negative bacteria and surface associated protein of Staph.aureus are stimulators of bone resorption.

The most important mediators of bone resorption are proinflammatory cytokines – IL-1 beta, IL-6 and INF alpha released in

acute inflammatory response to injury and infection. Systemic infection may cause osteomyelitis but are not common.

e)Persistence of infection:

Local tissue damage, fracture instability, deranged host immune system, formation of biofilm and bacteria with surface adherence.

NON UNION RELATED TO HOST FACTORS

Host factors play an important role in fracture healing

1. Smoking
2. Diabetes
3. Other factors

1.SMOKING

Cigarette smoking is an important factor to cause delayed union and non-union. Exposure to second hand smoke and history of previous smoking has been shown to delay bone healing. Smoking increases the risk of infection and osteomyelitis. Persistent infection, non-union, amputation like complications are three times higher in the smokers compared with the non-smokers. Smoking reduces the periosteal bone morphogenetic protein (BMP) gene expression.

2.DIABETES

Diabetes decreases the cellular proliferation. Diabetes decreases the callus strength. Uncontrolled diabetes increases the risk for delayed union and non-union. Diabetes also increases the risk of infection and decreases the soft tissue healing. Haemoglobin A1c greater than 7% were significantly associated with bone healing complications.

3.OTHER FACTORS

- NSAID's found to increase the risk of non-union (odds ratio 3)
- Irradiated bone or bone with tumor are high risk for delayed or non union
- Long term use of bisphosphonates can lead to impaired healing and stress fracture.

INVESTIGATIONS

1. Hematologic investigation
2. Radiographic investigation
3. Bone scan
4. Tissue biopsy

1.Hematologic investigation:

A raising leukocyte level or Westegren erythrocyte sedimentation rate can be consistent with ongoing deep bony infection,they are not necessarily diagnostic ⁽¹⁸⁾. Normal level may seen even in active discharge. Evaluation of glucose tolerance, renal function and liver function should be considered before beginning operative reconstruction.

2.Radiographic investigation:

Cortical irregularity,periosteal reaction, alteration in normal mineralization,presence of a bony sequestrum, presence of an ununited fracture and association with previously implanted metal internal fixation devices. ⁽¹⁹⁾

3.Bone scan:

The triple phase technetium 99 MDP bone scan (Methyl diphosphate) can help to distinguish an inflammatory condition from a deep bony infection ⁽²⁰⁾

The 67-Gallium citrate isotope can accumulate at the site of infection or inflammation, an increase in the permeability of the local vascular structure and microorganism. 67-gallium scan must be

substantially greater in uptake than the technetium 99 MDP. Then the bone scan is suggestive of deep bony infection.

Another diagnostic test is labelled leukocytes with 111-inidium. Inidium was compared with technetium and gallium scans, the overall sensitivity rate 83%, with a specificity rate of 86% and an accuracy rate of 83%.

4. Tissue biopsy:

This is the most convenient and accurate method to identify ongoing deep bony infection.

CLASSIFICATION OF INFECTED NONUNION TIBIA

1. Weiland's ⁽²¹⁾(on extent of infection)-

Type 1- Bone exposed and soft tissue infection present.

Type 2- Circumferential cortical & endosteal infection present.

Type 3- - Circumferential cortical & endosteal infection with segmental bone loss present.

2. Gordon & Chiu's (on severity of underlying bone damage.)⁽²²⁾

A- Tibial defect & nonunion without substantial bone loss

(< 3cm)

B- Tibial defect >3cm with intact fibula

C- Tibial defect >3cm with nonunion fibula

3. University of Texas classification-(location of infection and immune competence of the host)

1- Intramedullary

2- Superficial

3- Local

4- Diffuse with segmental bone loss.

Host immune system

Type A- Healthy with adequate soft tissue cover;

Type B- With local or systemic compromise;

Type C- Severely compromised, contraindicated for surgical reconstruction.

4. May et al ⁽¹²⁾ -

- Type 1 - An intact tibia & fibula that can withstand functional loads. The skeletal involvement is unicortical & debridement can be done without any threat to skeletal integrity.
- Type 2 - An intact tibia with bone graft needed for structural support.
- Type 3 - A tibial defect ≤ 6 cm with intact ipsilateral fibula.
- Type 4 - A tibial defect > 6 cm with intact ipsilateral fibula.
(The defect > 6 cm can not be bridged successfully by autograft alone)
- Type 5 - A tibial defect > 6 cm & no usable fibula.

5 Dror Paley-

A1- Mobile atrophic, Bone loss < 1 cm ,

A2- A2.1- Stiff hypertrophic without deformity, bone loss < 1 cm

A2.2- Stiff hypertrophic with deformity, bone loss < 1 cm

B1- Osseous defect >1cm, length maintained

B2- Bone loss >1cm, shortening present

B3- Both osseous defect & bone loss with shortening.

5. Jain et al ⁽¹³⁾

Type A - Infected nonunion of long bones with nondraining (quiescent) infection, with or without implant in situ.

Type B - Infected nonunion of long bones with draining (active) infection. Both are classified further into two subtypes: 1) nonunion with a bone gap smaller than 4 cm or 2) nonunion with a bone gap larger than 4 cm.

TREATMENT BASED ON CLASSIFICATION

According to Jain et al ⁽¹³⁾ -

Type A1 - (Quiescent infection with bone defect less than 4cm)-
Single-Stage debridement and bone grafting with fracture stabilization are the methods of choice.

- Type B1 - (Draining infection with bone defect less than 4cm)-
Adequate debridement, fracture stabilization, and
second- stage bone grafting gives desirable results
- Type A2 - (Quiescent with bone defect > 4cm) and
- Type B2 - (Draining infection with bone defect > 4cm)–
Debridement And Distraction histiogenesis is
preferred.

According to Dror Paley's classification- (Modified by Maurizio Catagni Classification. ⁽²³⁾

CLASSIFICATION	PATHOLOGY	TREATMENT
A1	Mobile atrophic non-union with bone loss less than 1 cm	Excision of the atrophic ends and bifocal osteosynthesis
A2.1	Stiff hypertrophic without deformity and bone loss less than 1 cm	Monofocal osteosynthesis
A2.2	Stiff hypertrophic without deformity and bone loss less than 1 cm	Monofocal osteosynthesis and correction of deformity
B1	Osseous defect more than 1 cm with length maintained	
B1.1	Defect 1cm to 5 cm	Bifocal osteosynthesis

B1.2	Defect more than 5cm	Trifocal osteosynthesis
B1.3	Defect more than 8-10 cm	Trifocal osteosynthesis and transport using chromed longitudinal olive wire
B2	Bone loss more than 1cm with shortening	
B2.1	Shortening less than 5cm	Bifocal osteosynthesis of tibia with fibular osteotomy
B2.2	Shortening more than 5cm	Trifocal osteosynthesis with fibular osteotomy
B3	Both osseous defect and bone loss with shortening	Bone transport is done till non-union site is docked and then lengthening continued in order to eliminate shortening

COMPONENTS AND INSTRUMENTS OF ILIZAROV

APPARATUS

The ilizarov fixator is a device which works as a compression and distraction apparatus. The frame of the fixator can be assembled in almost any unlimited number of variations and combinations depending on the task at hand. It is of no surprise that this system has been called as “HUMAN ERECTOR”

DROR PALEY

The ilizarov apparatus has two types of components:

a. Primary component:

Standard parts that connect the skeleton to the frame such as transosseus wires,rings and wire fixation bolts.

b. Secondary components:

Parts used to construct the frame of the apparatus such as threaded rods, telescopic rods,connecting plates,hinges,posts,nuts,bolts and various wrenches.

EQUIPMENTS REQUIRED

1. Rings
2. Connecting Bolts
3. Nuts
4. Rods
5. Connecting plates
6. Threaded socket and bushing
7. Supports,Posts and Half Hinges
8. Wire fixation bolts
9. Wire fixation buckles

10. Washers

11. Wrenches

12. Wires

13. Wire tensioner

Ring: ⁽²⁴⁾

The ilizarov ring has three main functions:

1. Supports k wires and half pins
2. Two or more rings connected to form a frame of the apparatus
3. Bear supplementary parts of the frame necessary for dynamic bone treatment

HALF RING

Frame size is selected to allow 2 to 3 cms clearance between inner edges of rings and skin ⁽²⁵⁾. Stainless steel half rings are available in 80,100,110,120,130,140,150,160,180,200,220 and 240mm inner diameters. Stainless steel rings are available in 130,150,160 and 180mm inner diameters. omega rings in stainless steel have 120,130 and 150mm inner diameters.



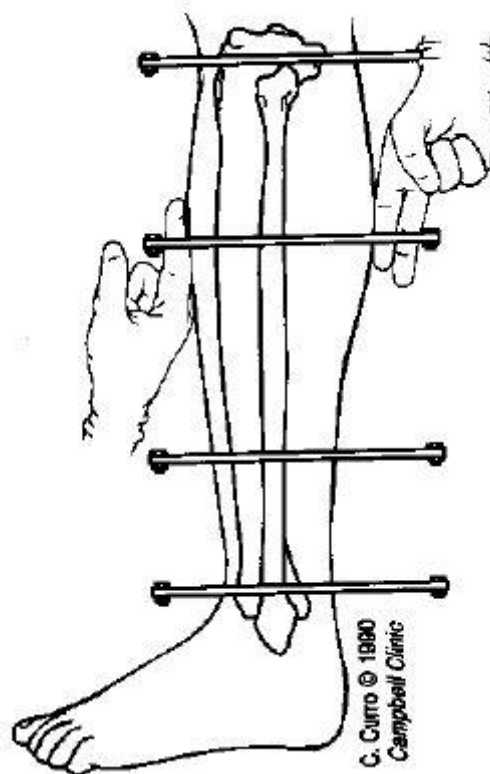

Two to three cm clearance typical tibial mounting with frame.



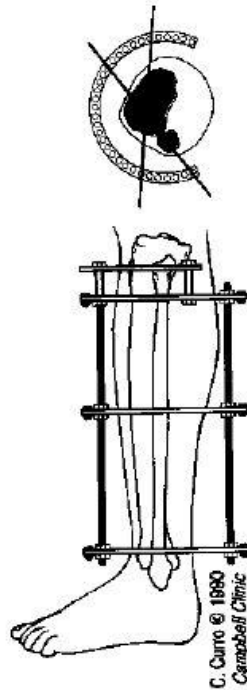

Utilizing a 5/8 ring to allow full knee flexion

Connecting bolts:

There are three types of connecting bolts in a set. Common features are the threaded legs 6mm in diameter with a pitch equal to 1mm between each thread and a standard 10mm hexagonal head, 4mm thick. The bolts differ from each other in length, being 10, 16 and 30mm. ⁽²⁶⁾

BOLT



Nuts:

The smallest component of the set in a 10mm nut, which serves multiple purposes in the frame assembly. It is used to:

- a. Stabilize the connecting rod
- b. Tighten the connecting bolts
- c. Tighten the wire fixation bolt
- d. Act as driven force for the ring in a distraction-compression movement
- e. Lock the socket and/or bushing onto a threaded rod
- f. Affix the pulling wire of a distraction device
- g. Achieve fixed positioning of a male support
- h. Secure hinge clearance
- i. Secure a gap on the threaded rod

There are three types of hexagonal 10mm nuts, a full or 6mm nut, a three quarter or 5mm nut and a half or 3mm nut.

NUT



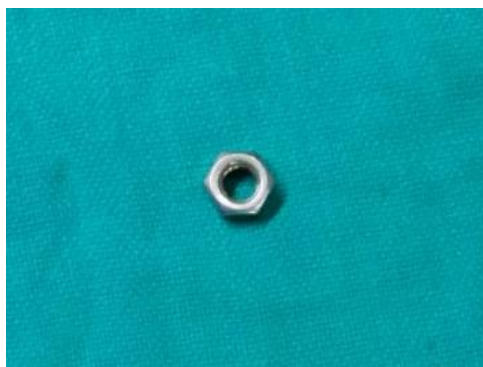

Rods :

The main type of connector in the ilizarov system is the 6mm diameter stainless steel threaded rod. The threaded rods come in 10 lengths, 60,80,100,120,150,200,250,300,350 and 400mm.

All rods share the same pitch which equals 1mm. This is important because it signifies that one full turn of the lock nut corresponds to a change also equal to 1 mm.

The graduated telescopic rod is an invention of ASAMI-Italy. This graduated telescopic rod system locks after the surgeon turns the device one-quarter turn, which corresponds to one-fourth of desired distraction or compression. To turn the device beyond 0.25mm, the safety level must be released.

ROD



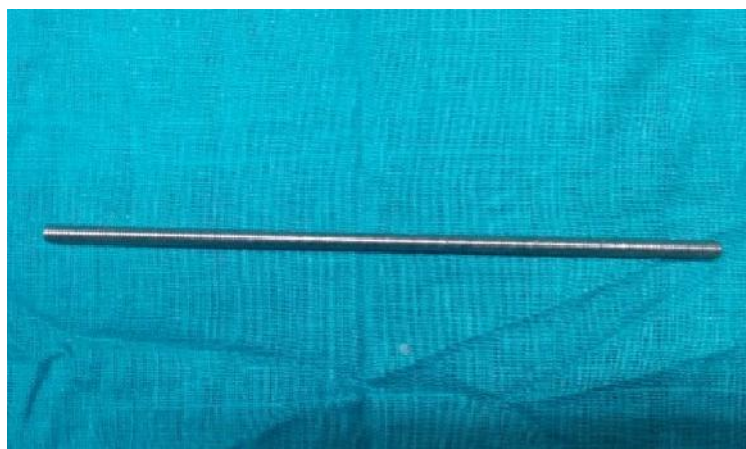

Connecting plates :

Are used in

- 1) The ilizarov apparatus to be reinforced on either a temporary or permanent basis.
- 2) In the assemblage of the oval ring for the foot component; for large frames and deformity correction.
- 3) To connect two or more components on different planes.

5 types of connection plates

- 1) Short connection plates
- 2) Long connection plates
- 3) Connection plate with threaded end
- 4) Twisted connection plate
- 5) Curved connection plate

Threaded sockets and bushing :

The threaded rods can be reinforced and lengthened by adding two types of connection, a threaded socket and a bushing. Both of these components can serve many purposes, but they mainly function as axillary connectors between two rods. Both of these parts are cylindrical

with a hollow vertical canal, and both have a perpendicular, threaded hole running through the centre from side to side. But they differ in other features and chiefly their function in the frame.

The bushing is a short cylinder with a smooth, unthreaded aperture running through it. A perpendicular threaded hole dissects the centre of the bushing, which serves different purposes but is particularly useful for the attachment of additional frame components.

THREADED SOCKET



SUPPORTS, POSTS AND HALF HINGES

Supports, posts and half hinges are axillary parts of great importance because they facilitate a variety of frame construction . Their advantages

- i) They can be placed virtually at any location

- ii) They can be turned 360 degrees around their axis
- iii) They can be fixed in any desirable position. They also serve as an additional reinforcement for many components.



MALE SUPPORT



MALE HALF-HINGE



FEMALE SUPPORT

WIRE FIXATION BOLTS

Two types of bolts are used, the cannulated wire fixation bolts and slotted wire fixation bolts. Both types of wire fixation bolt permit introduction of a K-wire into a hole or slot and also the fixation of a k-wire between the ring wall and the bolt head.



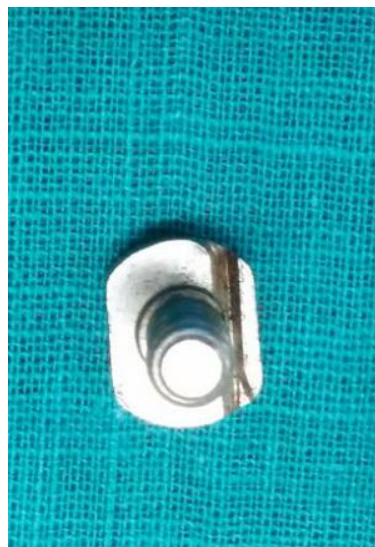

WIRE FIXATION BOLT

WIRE FIXATION BUCKLES

Their principal advantage is that they can be used in ring locations where there are no accessible holes. For example, they may be placed over the junction of two half-rings or between two holes.

WASHERS

Six types of washers are

- 1) The 1.5mm thick, 12mm diameter washer with two flat surfaces.

The diameter of the washer is equal to that of the nut and the bolt-head, enabling its use on ring holes situated next to each other.

- 2) The 2mm thick, 14-mm diameter washer with two flat surfaces.

This washer is used mostly with the wire fixation bolts and for support-port pairs adjustment.

- 3) The 2-mm thick, 20 mm diameter washer with two flat surfaces.

This washer is used only for adjustment of a threaded rod to the femoral arch

- 4) The 3-mm thick, 14-mm diameter washer with one flat and one

slotted surface. After this washer is used to adjust the wire-fixation bolt to the plane of an introduced k-wire.

- 5) The 4-mm thick, 14mm diameter washer with one flat surface and

one slotted surface.

- 6) The 3-mm thick, 12mm diameter conical washer-couple. This washer has a particular purpose, which is to adjust parts positioned in an angulation of up to 15 degrees.



WASHERS

WRENCHES

They are important for tightening nut and bolt. It is important to emphasize that tightening always must be performed simultaneously with two wrenches. One wrench is attached to a motionless part and the second is attached to the part being tightened.



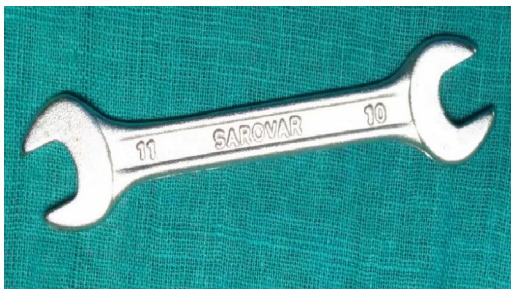

WRENCHES

WIRES

- a) 1.5mm trocar – pointed wire
- b) 1.5mm bayonet – pointed wire
- c) 1.8mm trocar – pointed wire
- d) 1.8mm bayonet – pointed wire
- e) 1.5mm olive (stopper) wire
- f) 1.8mm olive wire

The bayonet point wire used in diaphyseal cortex, the trocar point used in primarily cancellous bone. Olive (stopper) wire is mainly used for interfragmentary compression.



K-WIRE



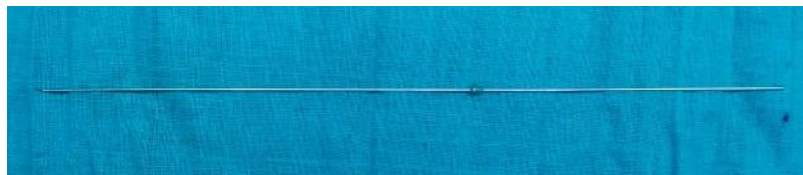

K-WIRE WITH STOPPER

WIRE TENSIONER

The quality of bone healing and(or) bone regenerate development depends on the strength of wire tension.

The range of the wire tensioning strength in 50 to 130 kg

- 1) Wire on half ring: 50 to 70 kg
- 2) Drop wire, depending on the size of the supporting posts: 50 to 80 kg
- 3) Single wire on a ring: upto 100 kg
- 4) Two or three wires on a ring in a young patient: 110 kg for each wire
- 5) Two or three wires on a ring in an adult patient: 120 to 130 kg for each wire.
- 6) Wire with an olive stopper: 100 to 110 kg
- 7) Wire with olive stoppers used for interfragmentary compression, depending on bone condition: 50 kg



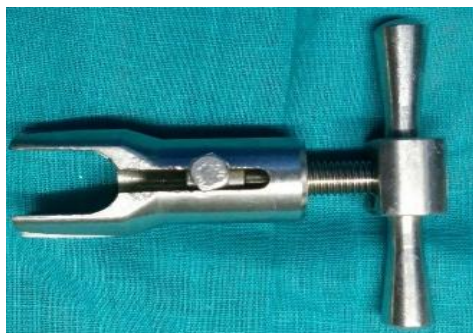

WIRE TENSIONER

OTHER COMPONENTS

Half pins, half pin fixation bolts and rancho cubes are other components in ilizarov system.



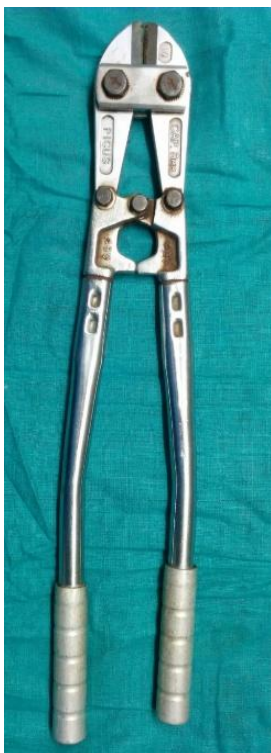

BIOMECHANICS OF THE ILIZAROV EXTERNAL FIXATOR

The frame connected to the bone, the resultant frame of fixator replicates the cylindrical shape of the tubular cortical bone shell, with greater diameter. This design allows the fixator frame to accommodate high axial, torsion and compression loading.

With the fixator in place, the mechanical action of compression or distraction can be performed in many different directions; in any position fixator maintains proper bone fragment stability, important for achievement of tissue growth and regeneration.

The number of the rings is the most important factor for the frame stability increased number brings about more stable construction. The optimal number of rings for lower extremity is four. The rings have to be allocated by two to each bony segment above and below fracture or non-union. Biomechanical principles have shown that, for the strength and stiffness of frame, the distance between two neighbouring rings must be not greater than that of the diameter of the ring.

It is preferable that the rings of the frame are of the same size. As a rule, k-wire span must be at least 3cm to prevent possible ring pressure in case of the soft tissue swelling.



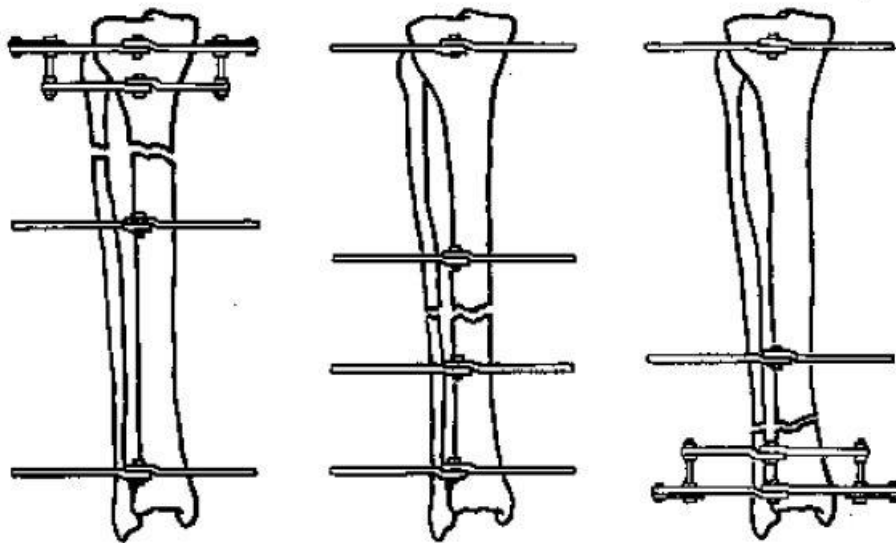

RING PLACEMENT RELATIONSHIP TO FRACTURE LOCATIONS

BIOMECHANICS OF THE ILIZAROV METHOD

Professor ilizarov coined for this a law a term “tension-stress effect” and formulated it thus: “slow, steady traction of tissues caused them to become metabolically activated resulting in an increase in the proliferative and biosynthetic function”

Ilizarov was the first to observe that under the influence of forces of particular rate and frequency the motion of distraction produces effect of neogenesis and growth of virtually all the local tissues involved: bone,

muscles, tendons, fascia, vessel's walls, nerve's intercalary growth of existing trunks and growth of new nerve fibres and the skin.

The second important biologic law: the shape forming processes acting upon bone tissue are dependent upon the magnitude of the applied load and adequacy of blood supply.

The basic function of the ilizarov fixator is to hold the bony fragments in alignment, while allowing axial dynamization at the fracture site.

Goodship⁽²⁷⁾, demonstrated that induced axial micromotion at the fracture site can accelerate fracture healing.

Biomechanics of ilizarov fixator has been extensively studied clinically and experimentally by G.A.Ilizarov, B.Flemming, Dror Paley, M.Pope⁽²⁸⁾ and many others.

THE ILIZAROV CORTICOTOMY⁽²⁹⁾

The surgical methods of limb lengthening date back to codivilla's first report in 1903⁽³⁰⁾ numerous configurations of osteotomies have been tried. These include step-cut, oblique, spiral and transverse^(30,31,32,33). A

spiral osteotomy offers even greater cortical apposition and surface area (34,35).

It is important not to transect the periosteum transversely and if possible to close the sleeve of the periosteum after the osteotomy is performed.⁽³⁶⁾

It remains a mystery as to when exactly the term corticotomy first came into published use by ilizarov. The first published use by ilizarov of the word corticotomy this author could locate was in 1982⁽³⁷⁾ in one of the internal publications of ilizarov's institute.

The word compactotomy has been used to describe metaphyseal level corticotomies; corticotomy is reserved for diaphyseal level corticotomies.⁽³⁸⁾

The timing of onset of distraction (latency period) ^(39,40). The conclusion from these studies is that a latency before distraction of approximately 1 week is beneficial to the new bone formation. Similarly a rate of distraction of at least 4 times per day also optimize the situation.

DISTRACTION OSTEOGENESIS

The regenerative processes depends upon two main factors- the adequacy of the local blood supply and the stimulating effect of microvibration of the tensioned k wires. Quality and quantity of the newly formed bone depends upon several factors

- The rigidity of the bone fragment fixation
- The degree of damage of the bone marrow , the periosteal, soft tissues and the nutrient blood vessels at the level of osteotomy
- The speed of distraction (rate)
- The distribution of forces on the bone circumference

Ilizarov observation have shown that the rate of distraction by 0.5mm per day often drives to premature consolidation of the lengthened bone and that of 2.0mm per day often result in delay of a new bone tissue formation. Ilizarove established the optimum distraction rate as 1.0mm per day divided by four times with a rate of 0.25mm performed every 6 hours.



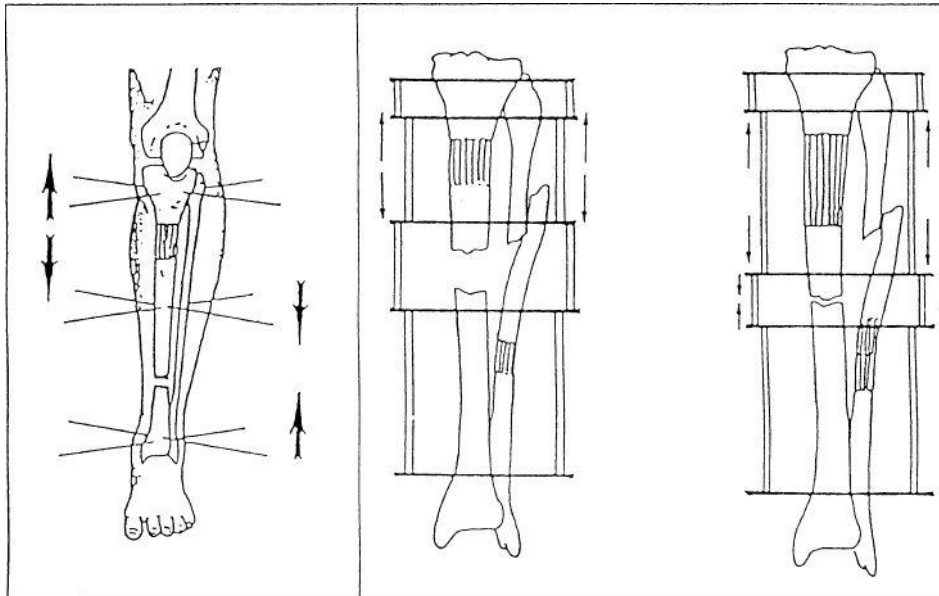

BONE TRANSPORTATION OSTEOSYNTHESIS

METHOD OF COMPRESSION OSTEOGENESIS

The same technique used to produce distraction also are applicable for compression but in reverse direction. Slow rhythmic movement of one bone fragment towards the other. Parameters are speed, rhythm, distribution of forces on bone circumferences, rigidity of the bone fragment fixation, degree of damage of the bone marrow, the periosteal, soft tissues and the nutrient blood vessels at the level of non-union. Depending upon the type of non-union speed and rhythm are also different.

PHYSIOTHERAPY DURING ILIZAROV FIXATION

Graduated gait training begins the first postoperative day . The patient should be encouraged to bear as much weight as tolerable on the operated limb with the aid of crutches or a walker.

During the course of postoperative fixator management , a patient's walking ability decreases , the surgeon must immediately determine the cause if the patient stops walking , bone density decreases.

Intensive physiotherapy is also necessary to prevent the joint contractures . Ankle equinus and knee flexion contractures are the two most common types of deformities that occur with lower limb elongation.

Fixed position orthoses or elastic band the foot to the fixator used in the management of patients.

Night positioning

The 7 or 8 hours that an individual spends in bed . The foot must be supported and prevented from dropping into planter fixation ,knee joint should be gently forced into full extension .

METHOD OF UNIFIED DESIGNATION OF EXTERNAL FIXATION (MUDEF): ⁽⁴¹⁾

The type of transosseus element their levels and their crossing positions, the levels of the external supports of the fixator and the biomechanical relationship between the supports must be strictly regulated (normalized). The standard and additional symbols were used in MUDEF

With the use of a minimal number of symbols, MUDEF of long bones provides a comprehensive description of the type and spatial orientation of the transosseus elements, the order and direction of their crossing and the form (geometry) and dimensions of the external supports, as well as the biomechanically indicated relationship between the supports.

MUDEF also has the following advantages:

1. Study of the method of external fixation: - accurate recording of the whole algorithm of the operation and avoids failure of the methods due to inaccuracy and mistakes during its implementation

2. Elimination of pin induced damage to neurovascular structures
3. Estimating and detailing of complications

With the help of the coordinates each segment of the extremity is divided vertically (into levels) and horizontally (into positions).

Vertically each segment of the extremity is divided into eight basic and equally spaced levels designated by Roman Numerals from I to VIII. Each transverse section at each level is divided into 12 equal radiating sectors (similar to a clock-face). The sectors are defined by positions 1 to 12.

COMPLICATION

Complication of the Ilizarov Technique can be classified as

1. General Complication ,related to method
2. Specific Complication,related to technique
3. inflammatory complication

Dror paley⁽⁴²⁾ reported in 46 patient treated for bone transport for Limblengthening were joint subluxation, muscle contracture, axial deviation, neurological injury, vascular injury, premature

consolidation ,delayed consolidation,non union, pin site problems,implant failure and joint stiffness.Late complications are loss of length,late bowing and refracture.

THE ILIZAROV FIXATOR USE IN INFECTED NON UNION TIBIA

There are many reports of treatment of infected non-union of long bones using Ilizarov fixator available in the literature.

In 1988 Dror Paley,catagini,catanco et al⁽⁴³⁾ published their results.They reported 25 cases,13 of which were infected.All patients achieved union.Three of the infected patients had drainage at follow up.Four patients had residual deformity of more than 7.One patient had limb length inequality of more than 2.5 cm.According to that ASAM,system of grading the result 13 had excellent,5 were good,2 were fair and none were poor.

In 1991 Green et al⁽⁴⁴⁾ reported 17 patient in which 9 had septic non-union.Sixteen of these patients eventually united.Seven patients required bone grafting.Six was at the non-union site.One was at the Corticomy Site.One patient had amputation for persistent non-union.

In 1991 Cataneo, Cataginin and Johnson ⁽⁴⁵⁾ reported 28 patients with infected non union of the Tibia. In 23 patients infection was eradicated. Three had refractures at the non-union site due to premature removal of the frame. Twenty one had good functional rating.

In 1995 Dandrions et al ⁽⁴⁶⁾ reported 28 infected non-union of the Tibia treated with Ilizarov fixator. Fourteen patients had excellent bone union, eight were good one fair and five poor results.

Cierny et al ⁽⁴⁷⁾ comparing treatment of segmental tibial defect conventional and ilizarov methodologies. In this group final result were the same. The ilizarov group proved faster, safer, less expensive and easier to perform.

In 2006 Mehmet kocaoglu et al ⁽⁴⁸⁾ studied 13 patients with Segmental bone defect of Femur and Tibia. Two stage of surgical treatment. First being debridement with antibiotic bead insertion. Second stage after 6 weeks bone transport using intramedullary nail and an ilizarov ring fixator. Study result showing reduced significantly the external fixation index and radiological consolidation index.

In 2007 El-Rosay et al ⁽⁴⁸⁾ studied 21 Patients 11 infected non union and 10 open fractures. They are treated by debridement, active

shortening and relengthening after corticotomy. All fractures united and no deep infection.

In 2013 Mohamed Shahid, Abid Hussain, Phillipa Bridgeman, Deepa Bose⁽⁴⁹⁾ studied 12 patients. All was united. The mean time to union was 46 weeks. Six had an obvious limp. One had an appreciable ankle equinus and four had soft tissue dystrophy. Two patients had pin site infection.

In 2014, Peng Yin, Qun Zhang⁽⁵¹⁾ retrospectively reviewed 66 patients with infected non union Tibia using the Ilizarov fixator. 6 patients were lost to follow up. All the patients achieved bone union and no recurrence of infection. According to ASAMI 44 excellent, 15 good, 5 fair, 2 poor, bone results and 24 excellent, 26 good, 10 fair and no poor functional results.

CRITERIA FOR FIXATOR REMOVAL

On radiodiagnosis the first new bone shadow can be seen as early as 3-4 weeks after distraction is begun. The best way to evaluate regenerate development is to verify in computed tomographic (CT) scan. It is also to evaluate the regenerate sonographically.

Dynamizes the immobilized bone fragments and the regenerate between them by loosening the nuts all the sides of the connecting rod

attachments . the patient continues to apply the axial loading to the bone for 15-20 days more before the apparatus is removed.

Four most important factors in ilizarov fixator removal technique

- 1) The tension of all wires must be released before they are cut .
- 2) All olive wires must be removed by extraction towards the stopper.
- 3) Extraction of the wires with large pliers must be done strictly in the direction of the wire position and orientation in the bone .
- 4) Removal of the half –pins requires careful turning of the T- shaped hand drill.

Radiographic evaluation of healing in the operating room with anteroposterior and lateral films absolutely necessary .only after such evaluation can the decision to apply or not apply a cast be made.

MATERIALS AND METHODS

This is the prospective study to evaluate the 20 patients with infected non-union tibia managed by Ilizarov fixation at Government Kilpauk Medical College Hospital for a period between August 2013 to August 2015.

INCLUSION CRITERIA

1. Non-union (Brinker's definition)
2. Persistent discharge of atleast 3 months
3. Diaphyseal fractures non-union
4. Psychologically stable patients

EXCLUSION CRITERIA

1. Acute fractures
2. Patients with pathological fractures
3. Patients unable to take self care

INVESTIGATION DETAILS

1. Radiological : plain x ray of the affected limb in two standard projections
2. Complete hemogram

3. Renal function test
4. Pus culture and sensitivity
5. Bleeding and clotting time
6. Screening for infection – HIV,HBV,Syphilis
7. Chest x ray and Electocardiogram

The outcome is evaluated by using ASAMI score:

BONE RESULTS:

Excellent	Union,no infection, deformity<7', limb length discrepancy <2.5 cm
Good	Union + any two of the following: a) Absence of infection b) Deformity <7' c) Limb length inequality <2.5cm
Fair	Union + only one of the following: a) Absence of infection b) Deformity <7' c) Limb length inequality <2.5cm
Poor	Non-union/refracture/union + infection + deformity >7' + limb length inequality >2.5cm

Functional results:

Excellent	Active, no limp, minimum stiffness (loss of 15° knee extension/ 15° dorsiflexion of ankle), no reflex sympathetic dystrophy (RSD), insignificant pain.
Good	Active with one or two of the following: <ul style="list-style-type: none"> a) Limp b) Stiffness c) RSD d) Significant pain
Fair	Active with three or all of the following: <ul style="list-style-type: none"> a) Limp b) Stiffness c) RSD d) Significant pain
Poor	Inactive (unemployment or inability to return to daily activities because of injury)
Failures	Amputation

SURGICAL TECHNIQUE

PRE-OPERATIVE EVALUATION:

In the preoperative period all the patients were examined clinically and radiologically. Pus from discharging sinus sent for culture and sensitivity and socioeconomic status of the patient was assessed.

CLINICAL EXAMINATION:

1. Personal history, 2. Family history, 3. Previous surgical history,
4. General health condition of the patient.

X-RAY:

x-ray of the affected leg – anteroposterior view and lateral view including knee and ankle joint taken in all the patients.

TEMPLATING:

Pre-operative templating made by using x-ray. Opposite extremity length is important for limb length and selection of ring size.

SURGICAL TECHNIQUE

After administration of spinal anaesthesia, patient was placed in supine position on radiolucent table with sandbag under the thigh and another under the heel. The affected limb painted and draped from mid-thigh to foot.

Non-union site was exposed. Debridement done from the skin, fascia and muscles. Sequestrum was removed. If previous implants inside were removed, non-union site bone ends were excised till fresh bleeding visible. In our patients if gap found to be less than 2cm acute docking was made.

First ring placed below the knee joint and parallel to the joint line. First K-wire passed through the head of fibula and fixed with ring using wire fixation bolt. Second K-wire passed anterolateral to posteromedial, both K-wires were tensioned before fixing the ring. Whenever necessary additional schanz pins were used.

The distal ring was fixed just above the ankle joint. The intermittent rings were fixed with K-wires or olive wires, according to pre-operative templating. In our study corticotomy was done in 8 patients. Whenever required fibula osteotomy was done. Using c-arm the position of K-wires and non union site were checked, compression was given at the non union site if required. To avoid pin tract infection, we used betadine dressing for each pin tract.

POST-OPERATIVE FOLLOW UP:

All the patients were taught about pin site care and physiotherapy. In patients whom corticotomy was done, distraction started on 7th to 10th

day at the rate of 1mm/day – 0.25mm/6th hourly. Once pain subsides patient is mobilized with the help of a walker. All patients were discharged at a period of 2 weeks. In the patients whom corticotomy was done were discharged once they were able to do distraction on their own. All our patients were reviewed every 2 weeks and following parameters were reviewed – X-ray, wire breakage, joint stiffness, pain on walking, pin site infection, distal neurovascular deficit. The ring was removed after consolidation.

OBSERVATION

AGE DISTRIBUTION

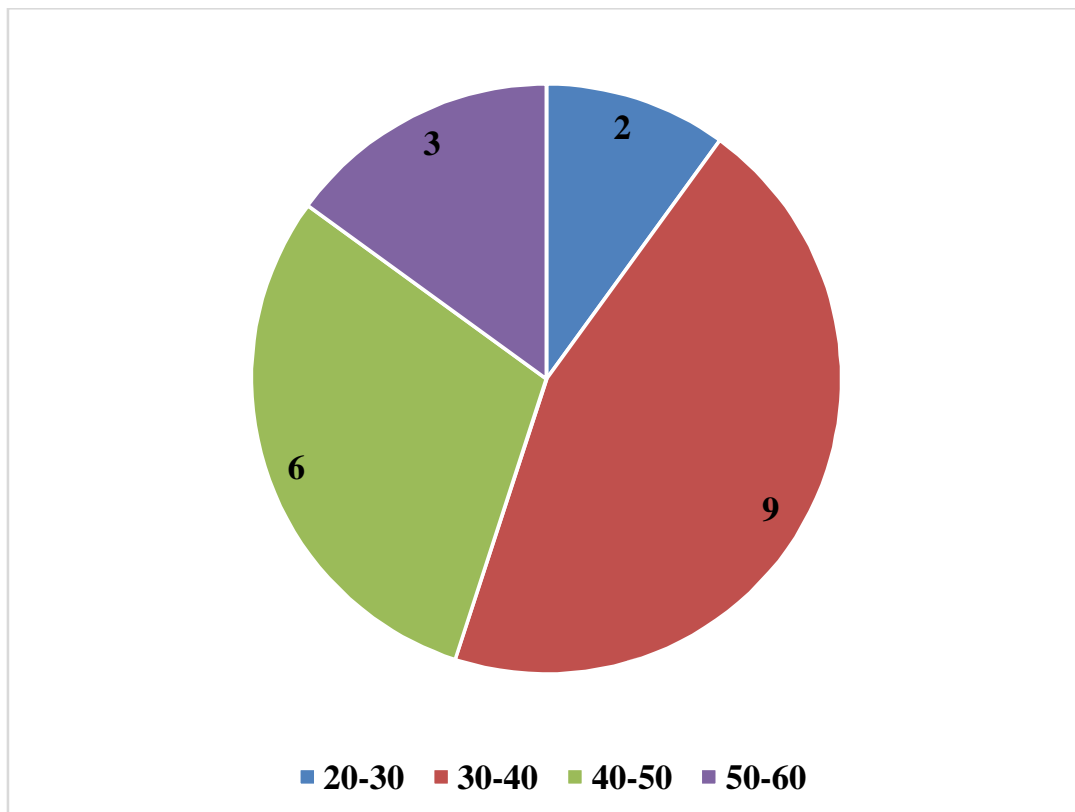

TABLE - I

AGE GROUP	NO.OF CASES	PERCENTAGE
20-30	2	10%
30-40	9	45%
40-50	6	30%
50-60	3	15%

SEX DISTRIBUTION

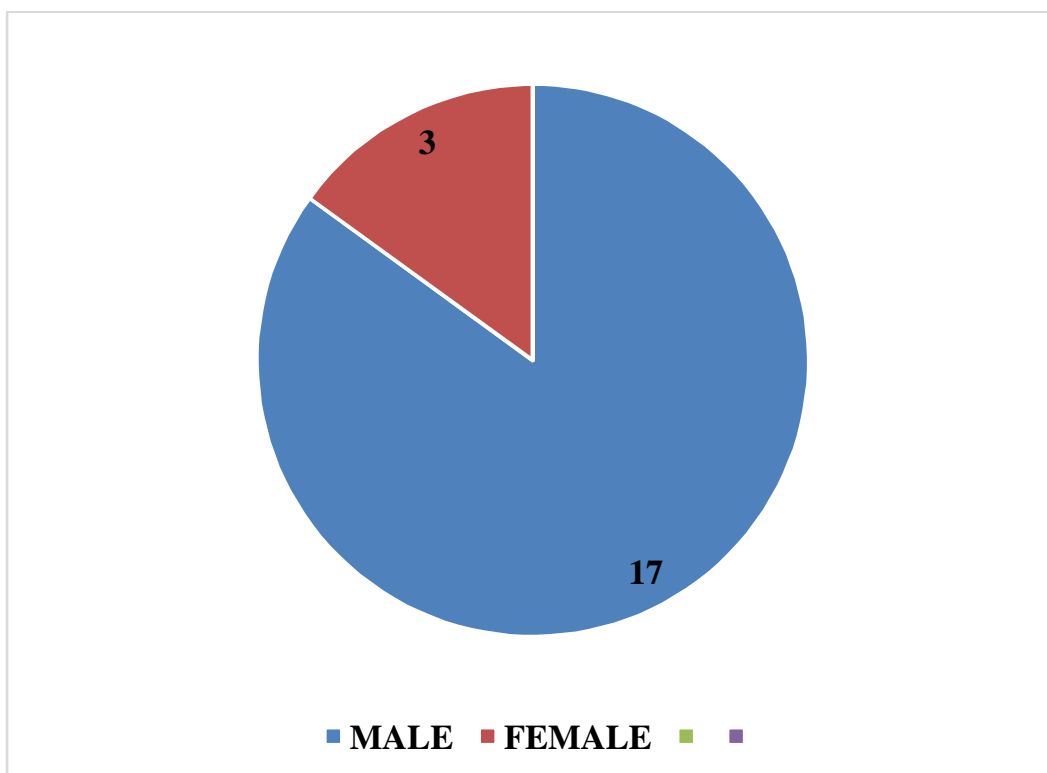

TABLE - II

SEX	NO OF CASES	PERCENTAGE
MALE	17	85%
FEMALE	3	15%

MODE OF INJURY

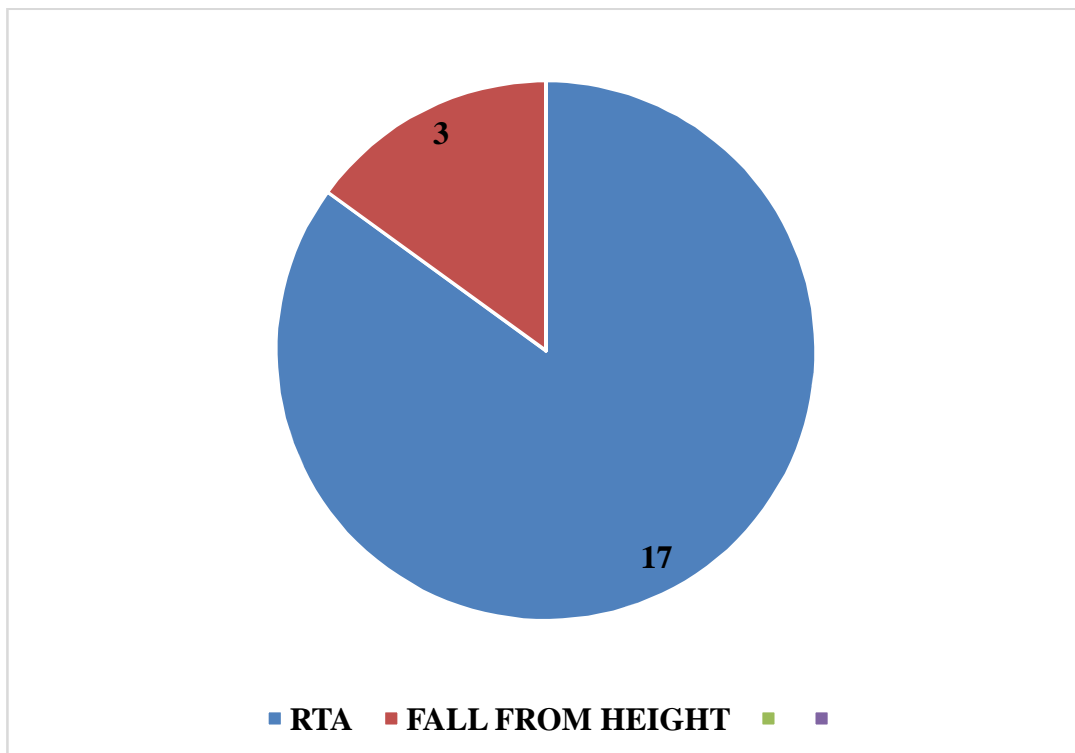

TABLE - III

MODE OF INJURY	NO OF CASE	PERCENTAGE
RTA	17	85%
FALL FROM HEIGHT	3	15%

SIDE OF AFFECTED LIMB

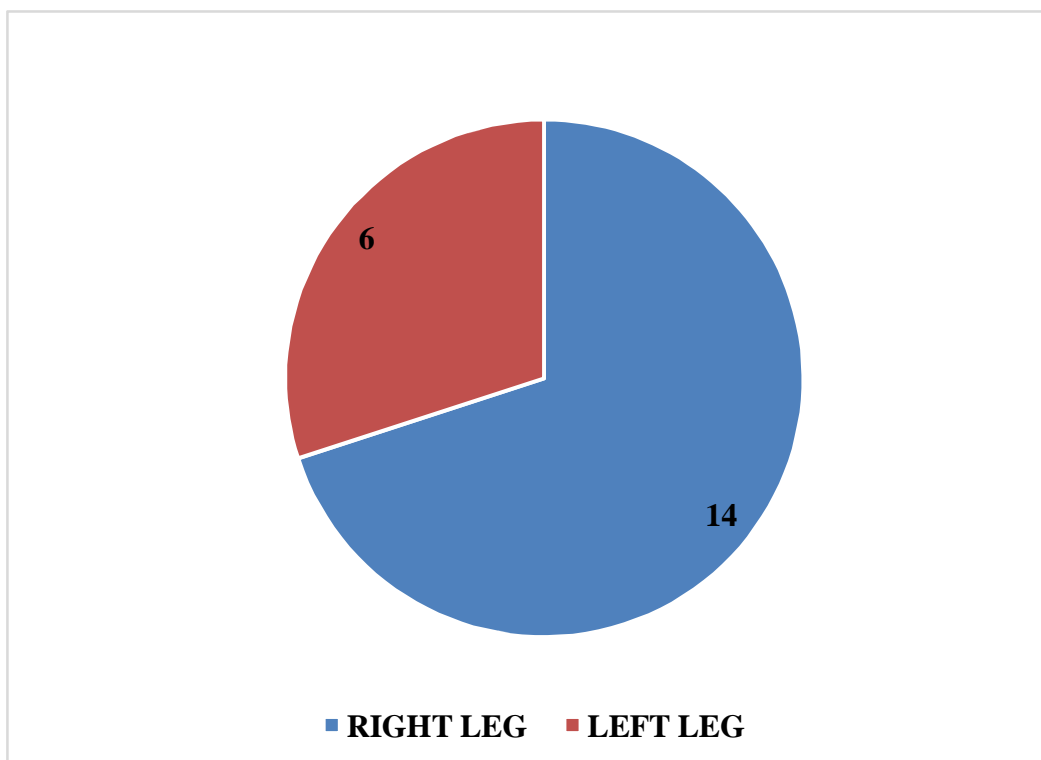

TABLE - IV

S.No	SIDE INVOLVED	No. OF PATIENTS
1	RIGHT LEG	14
2	LEFT LEG	6

SEGMENT INVOLVED

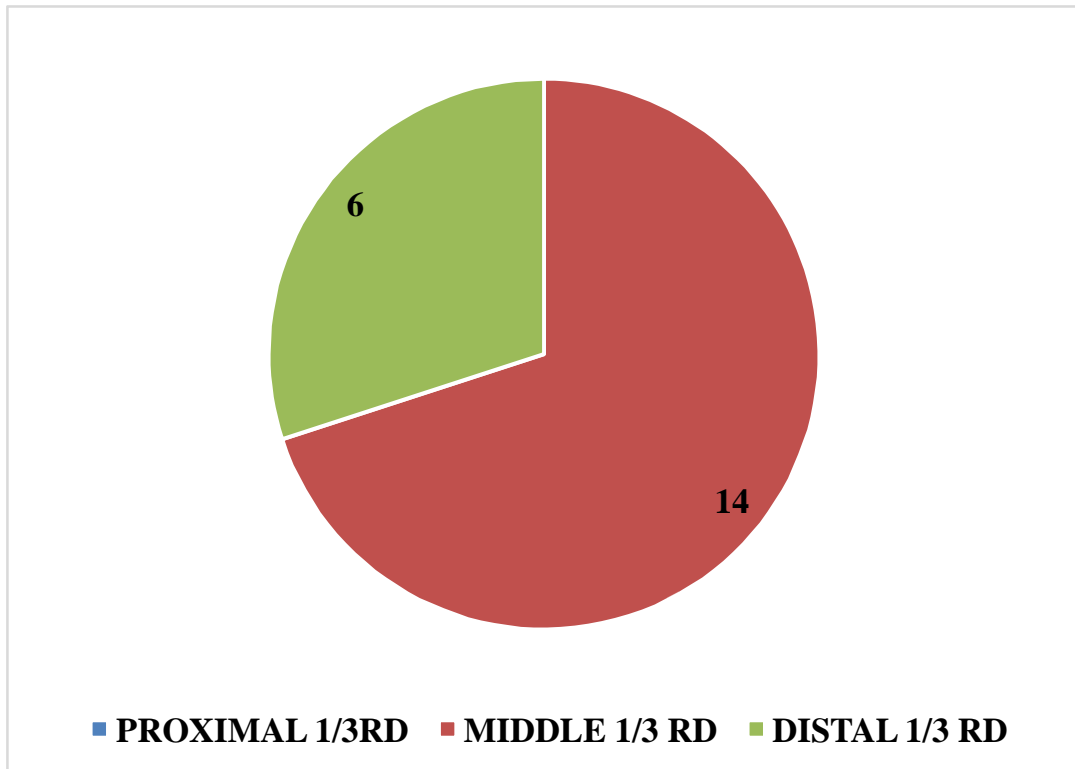

TABLE V

SEGMENT INVOLVED	No.OF PATIENTS
PROXIMAL TIBIA	0
MIDDLE TIBIA	14
DISTAL TIBIA	6

TYPE OF FRACTURE



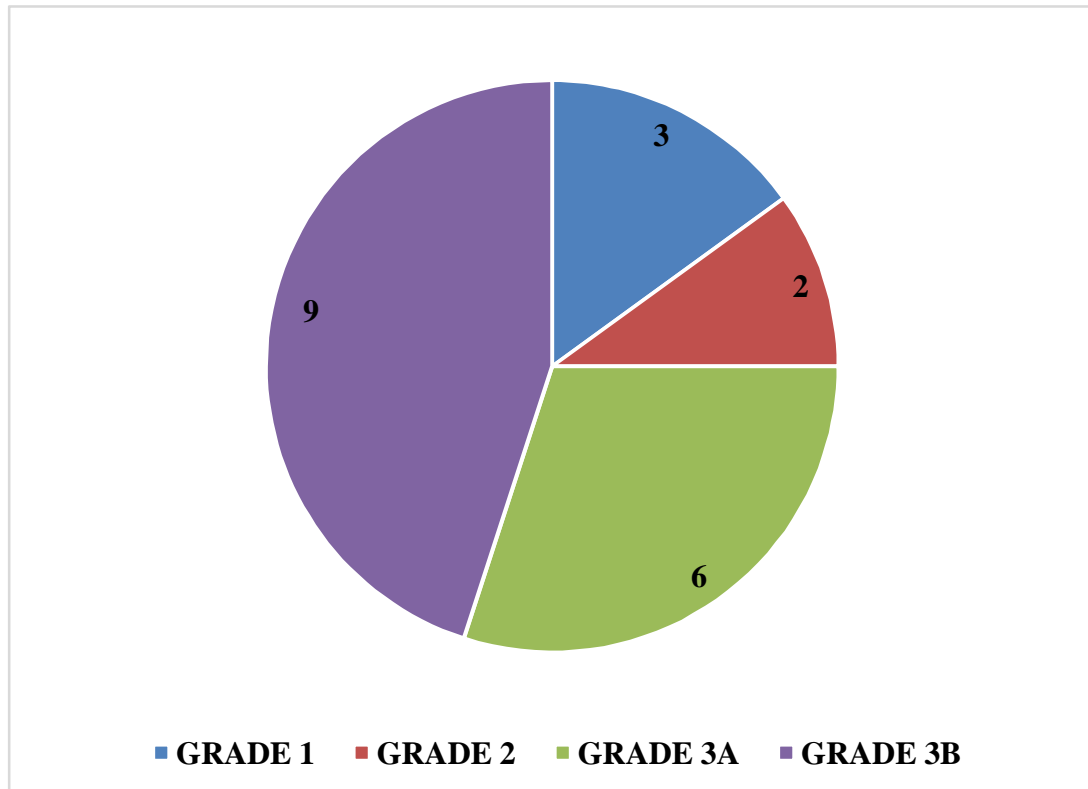

TYPE OF FRACTURE:

GUSTILLO CLASSIFICATION:

GRADE	No.OF CASES	PERCENTAGE
GRADE I	3	15%
GRADE II	2	10%
GRADE III A	6	30%
GRADE III B	9	45%

We used AO classification

PROXIMAL 1/3 TIBIA(41)	MIDDLE 1/3 TIBIA (42)	DISTAL 1/3 TIBIA (43)
NIL	42.C3	43.A1
	42.C2	43.A3
	42.C2	43.A1
	42.B3	43.A1
	42.C2	43.A3
	42.B3	43.A2
	42.C2	
	42.B3	
	42.C2	
	42.C2	
	42.C3	
	42.B3	
	42.C2	
	42.B3	

- ❖ Majority of injured patients were males (85%)
- ❖ Highest number of patients were in their 3rd to 5th decade (75%)
- ❖ RTA was the most common mode of injury (85%)
- ❖ Majority of the injured patients were in Gustillo type III B (45%)
- ❖ Type 42.C2 of AO classification was the most common type out of 20 patients
- ❖ We encounter mostly middle third tibia fracture (14 patients)
- ❖ The shortest follow up period was 4 MONTHS and the longest follow up period was 12 MONTHS
- ❖ We encountered pin tract infection for two patients
- ❖ We did proximal tibial corticotomy for 8 patients

RESULTS

In our study 20 patients were followed up. Outcome was analysed based on:

1. Union
2. Complication
3. External fixation index (EFI)
4. Radiological consolidation index (RCI)
5. Bone results
6. Functional results

1. UNION:

In our 20 cases, union was achieved in 20 cases. One patient had refracture. Union time ranged between 2 to 7 months. Smoking, persistent infection, patient himself not able to walk, these factors affects the union. Early docking of the non union site were observed to shorten the union time.

2. COMPLICATIONS:

- i) Refracture – one patient
- ii) Pin site infection – six patients
- iii) Joint stiffness – six patients

- iv) Infection at non union site – six patients superficial infection
one had deep infection

Infections were controlled by suitable antibiotics as per culture sensitivity and regular dressing.

3. EXTERNAL FIXATION INDEX(EFI):

The EFI is defined as duration of external fixation in days per amount of length in cm. In our 20 patients, distractive osteosynthesis was done in 8 patients. In our study, external fixation index was 98 days/cm.

EFI in smokers	111 days/cm
EFI in non-smokers	88 days/cm

4. RADIOLOGICAL CONSOLIDATION INDEX (RCI):

Radiological consolidation index is defined as appearance of consolidation of atleast 3 cortex in anteroposterior and lateral views in days/length in cm. in our study radiological consolidation index was 33 days/cm.

RCI in smokers	38/cm
RCI in non-smokers	27/cm

5. BONE RESULTS:

13 patients (65%) had excellent, 6 patients (30%) had good and 1 patient (5%) had poor results. Union was achieved in all 20 patients. Out of 20 patients 6 had infection and none had deformity >7 degree and none Limb length discrepancy >2.5 cm.

6. FUNCTIONAL RESULTS:

7 patients (35%) had excellent, 12 patients (60%) had good and 1 patient (5%) had fair results. The problems observed after functional assessment were:

1. Noticeable limping - 5 patients
2. Joint stiffness - 6 patients

DISCUSSION

Infected non union is a challenging clinical problem even after decades of orthopaedic advancement in terms of fracture fixation , soft tissue management and antibiotic therapy.

Infection of the fracture site hinders the process of fracture healing. Hence effective control of the infection is warranted.

Debridement plays the first definitive step in the control of infection fixation of the fracture is then planned using ilizarov external fixator.

This study is about infected non union of tibia managed by ilizarov ring fixator. We have analysed the outcome by

1. Union time
2. complications
3. external fixation index
4. radiological consolidation index
5. bone and functional results

1. UNION TIME:

Union time ranged between 2-7 months. The mean union time of non union tibia by using ilizarov external fixator was nearly six months in study by G.K.Dendrinios et al(46) in 1995. Smoking is the main modifiable factor that mainly affects union rates, so all my patients were advised to quit smoking.

2. COMPLICATIONS:

Infection is one of the major complications in our study. Six patients had either pin tract infection or non union site infection or both. Infection were controlled by suitable antibiotics as per culture sensitivity and regular dressing. Limb edema was controlled by proper limb elevation. In patients who underwent distraction osteosynthesis distal joint stiffness were noticed because muscle responds poorly to distraction rate. Joint stiffness was observed in 6 cases which was improved by suitable physiotherapy. One patients had refracture. No serious vascular or neurological complications were noted. 28 infected non union of tibia studied by G.K.Dendrinios et al(46) had 3 non union 1 refracture, 13 joint stiffness, 11 axial deviation.

3. EXTERNAL FIXATION INDEX:

In our study external fixation index was 98days/cm, it was longer in smokers because smoking cause vasoconstrictive effect of nicotine that inhibits tissue differentiation, angiogenic response which is necessary in early stages of healing. Osteoblast function is inhibited by nicotine. Smoking affects union time and radiological consolidation index and external fixation index. In a study by Bobroff et al(52) in treatment of large bone defects in tibia, 2month/cm is the mean, 1.45 month/cm in non-smokers and 2.6month /cm in smokers.

4. RADIOLOGICAL CONSOLIDATION INDEX:

Corticotomy was done for 8 patients. Bone grafting was not done in any cases. Radiological consolidation index is influenced by smoking. In our study RCI was 32 days per cm in smokers 38 days per cm and non smokers 27 days per cm.

5. BONE AND FUNCTIONAL RESULTS:

According to ASAMI score

RESULTS	Our results 20 patients		Dendrinios et al 28 pts		Lalit et al 23 pts	
	Bone	Functional result	Bone	Functional result	Bone	Functional Result
Excellent	65%	35%	50%	25%	66.7%	26.7%
Good	30%	60%	28.5%	47%	13.3%	40%
Fair	-	5%	3.5%	14%	-	10%
Poor	5%	-	18%	14%	20%	23.3%

STATISTICAL ANALYSIS

Crosstabs

BONE RESULT * GUSTILO ANDERSON

Crosstab

Count		GUSTILO ANDERSON				Total
		I	II	IIIA	IIIB	
BONE RESULT	1	3	0	5	5	13
	2	0	1	0	5	6
	4	0	1	0	0	1
Total		3	2	5	10	20

Chi-Square Tests

	Value	df	Asymp. Sig. (2-sided)
Pearson Chi-Square	16.154 ^a	6	.013
Likelihood Ratio	15.004	6	.020
N of Valid Cases	20		

a. 11 cells (91.7%) have expected count less than 5. The minimum expected count is .10.

FUNCTIONAL RESULT * GUSTILO ANDERSON

Crosstab

Count		GUSTILO ANDERSON				Total
		I	II	IIIA	IIIB	
FUNCTIONAL RESULT	1	1	1	2	3	7
	2	2	1	3	6	12
	3	0	0	0	1	1
Total		3	2	5	10	20

Chi-Square Tests

	Value	df	Asymp. Sig. (2-sided)
Pearson Chi-Square	1.294 ^a	6	.972
Likelihood Ratio	1.668	6	.948
N of Valid Cases	20		

a. 11 cells (91.7%) have expected count less than 5. The minimum expected count is .10.

Crosstabs

UNION TIME * DIAGNOSIS Crosstabulation

Count

		DIAGNOSIS		Total
		INU-D3	INU-M3	
UNION TIME	2m	1	1	2
	3m	3	5	8
	4m	2	5	7
	6m	0	2	2
	7m	0	1	1
Total		6	14	20

Chi-Square Tests

	Value	df	Asymp. Sig. (2-sided)
Pearson Chi-Square	1.888 ^a	4	.756
Likelihood Ratio	2.701	4	.609
N of Valid Cases	20		

a. 9 cells (90.0%) have expected count less than 5. The minimum expected count is .30.

Crosstabs

UNION TIME * COMORBIDITY Crosstabulation

Count

		COMORBIDITY					Total
		1.	2.	3,4	3.	4.	
UNION TIME	2m	1	1	0	0	0	2
	3m	5	0	0	2	1	8
	4m	4	1	0	2	0	7
	6m	2	0	0	0	0	2
	7m	0	0	1	0	0	1
Total		12	2	1	4	1	20

Chi-Square Tests

	Value	df	Asymp. Sig. (2-sided)
Pearson Chi-Square	27.470 ^a	16	.037
Likelihood Ratio	15.772	16	.469
N of Valid Cases	20		

a. 25 cells (100.0%) have expected count less than 5. The minimum expected count is .05.

Crosstabs

UNION TIME * SMOKING Crosstabulation

Count

		SMOKING		Total
		1	2	
UNION TIME	2m	0	2	2
	3m	4	4	8
	4m	4	3	7
	6m	0	2	2
	7m	1	0	1
Total		9	11	20

Chi-Square Tests

	Value	df	Asymp. Sig. (2-sided)
Pearson Chi-Square	4.993 ^a	4	.288
Likelihood Ratio	6.874	4	.143
N of Valid Cases	20		

a. 10 cells (100.0%) have expected count less than 5. The minimum expected count is .45.

Crosstabs

BONE RESULT * CORTICOTOMY Crosstabulation

Count

		CORTICOTOMY		Total
		NO	YES	
BONE RESULT	1	8	5	13
	2	3	3	6
	4	1	0	1
Total		12	8	20

Chi-Square Tests

	Value	df	Asymp. Sig. (2-sided)
Pearson Chi-Square	.929 ^a	2	.628
Likelihood Ratio	1.279	2	.527
N of Valid Cases	20		

a. 4 cells (66.7%) have expected count less than 5. The minimum expected count is .40.

BONE RESULT * CORTICOTOMY

Crosstab

Count

		CORTICOTOMY		Total
		NO	YES	
BONE RESULT	1	8	5	13
	2	3	3	6
	4	1	0	1
Total		12	8	20

Chi-Square Tests

	Value	df	Asymp. Sig. (2-sided)
Pearson Chi-Square	.929 ^a	2	.628
Likelihood Ratio	1.279	2	.527
N of Valid Cases	20		

a. 4 cells (66.7%) have expected count less than 5. The minimum expected count is .40.

FUNCTIONAL RESULT * CORTICOTOMY

Crosstab

Count

		CORTICOTOMY		Total
		NO	YES	
FUNCTIONAL RESULT	1	4	3	7
	2	8	4	12
	3	0	1	1
Total		12	8	20

Chi-Square Tests

	Value	df	Asymp. Sig. (2-sided)
Pearson Chi-Square	1.746 ^a	2	.418
Likelihood Ratio	2.083	2	.353
N of Valid Cases	20		

a. 5 cells (83.3%) have expected count less than 5. The minimum expected count is .40.

CONCLUSION

- * Ilizarov system allows early ambulant thus decreasing chances of osteoporosis and soft tissue dystrophy.
- * Average union rate was found out to be 3.5 months and was influenced by communiton, infection, non union type, smoking and fracture pattern.
- * In our case Ilizarov fixator provides 100% union rate.
- * Compliance of the patients is the major factor that influences the result of the study.
- * Even through ilizorov ring fixator is an external fixator still it can be concealed by proper dressing so that patient can continue his / her regular day to day activity.
- * Ilizarov ring fixation is the safest, simplest, most economical and effective method for management of infected non union tibia.

ILLUSTRATIVE CASES

1.CASE 1:

Munusamy 45/M. A case of fracture both bone right leg with plating done. He came with deformed leg exposing hardware and discharging sinus and was diagnosed as infected non-union right leg for which ilizarov fixation was done after removing the plate.

Ilizarov events:

Pre operative limb length discrepancy – 4cm

Rings used	-	5
Corticotomy	-	yes
Latency	-	7 days
Rate of transport	-	1mm/day
Rhythm	-	0.25mm 6 th hourly
Total Duration	-	12months

Preoperative Xray



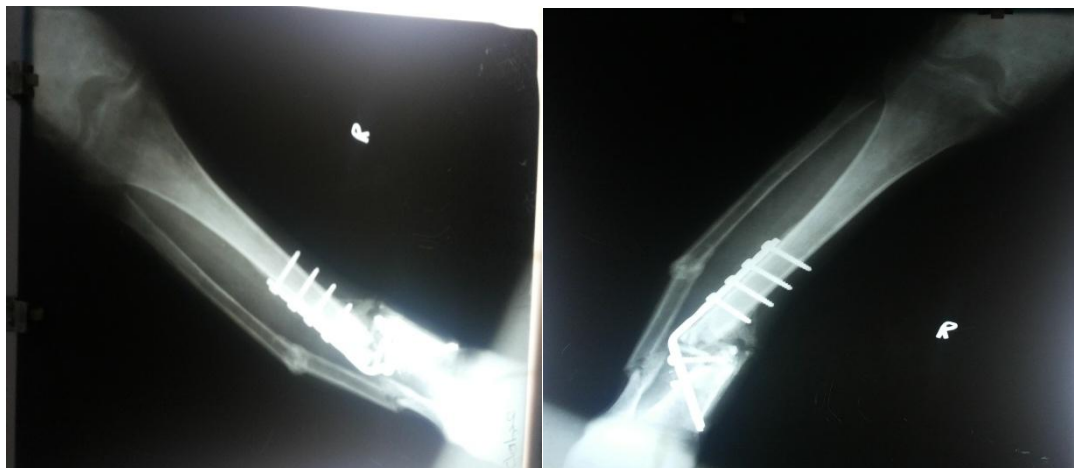

Preoperative Clinical Picture



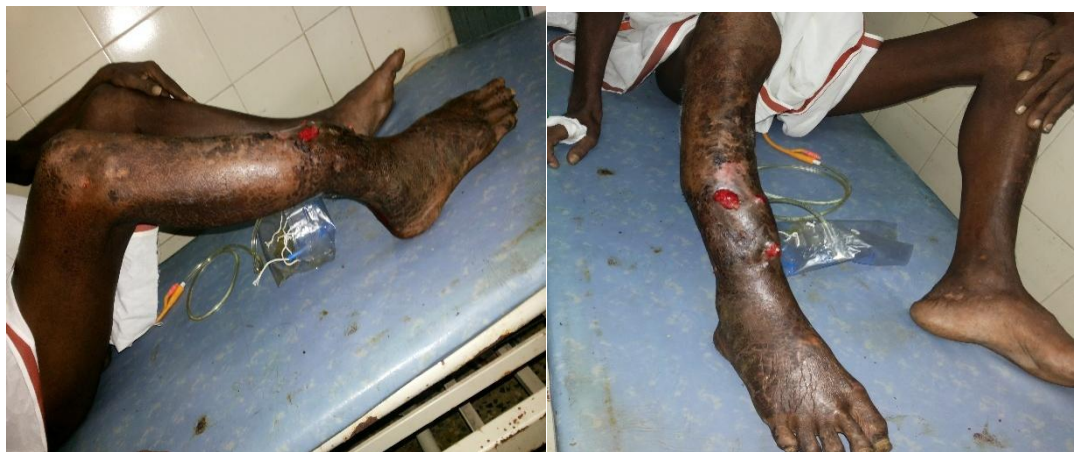

Postoperative Xray



2 month followup



4 month followup



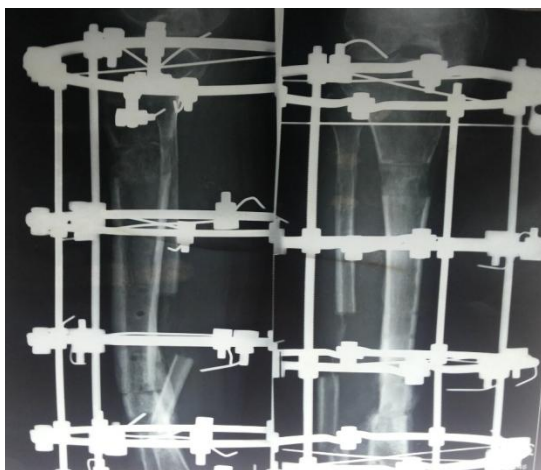

6 month followup



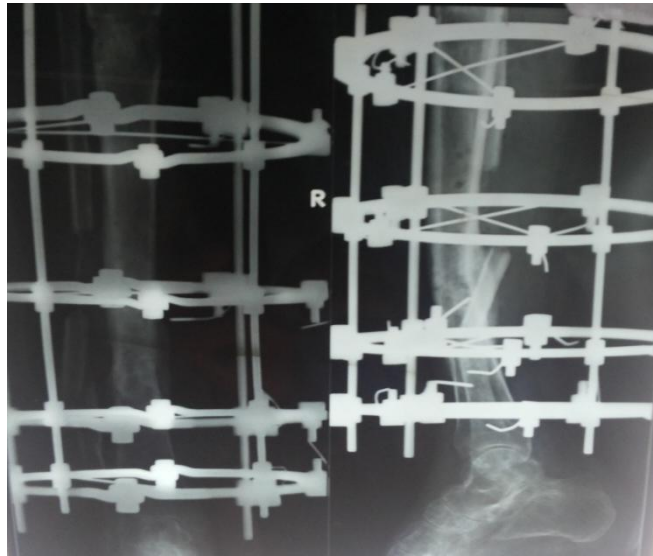

After Ilizarov Ring Removal



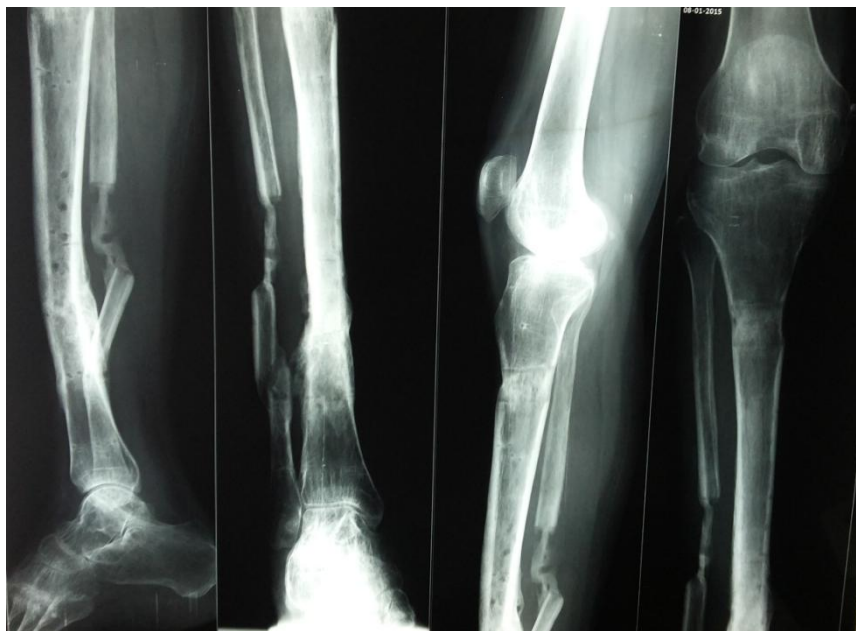

CLINICAL PICTURES



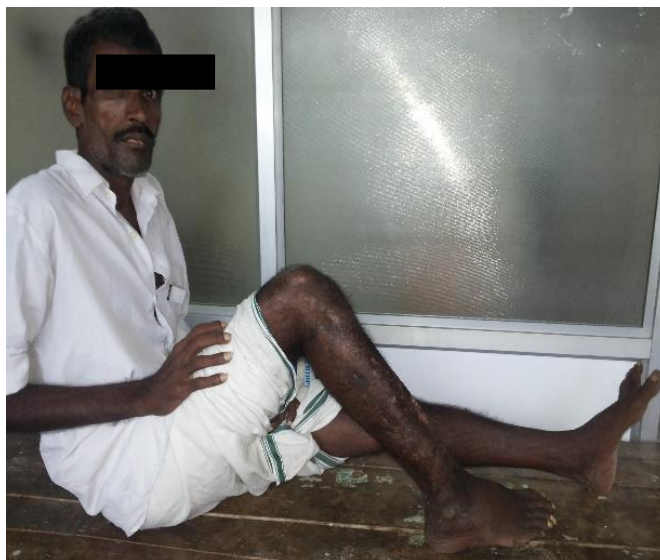

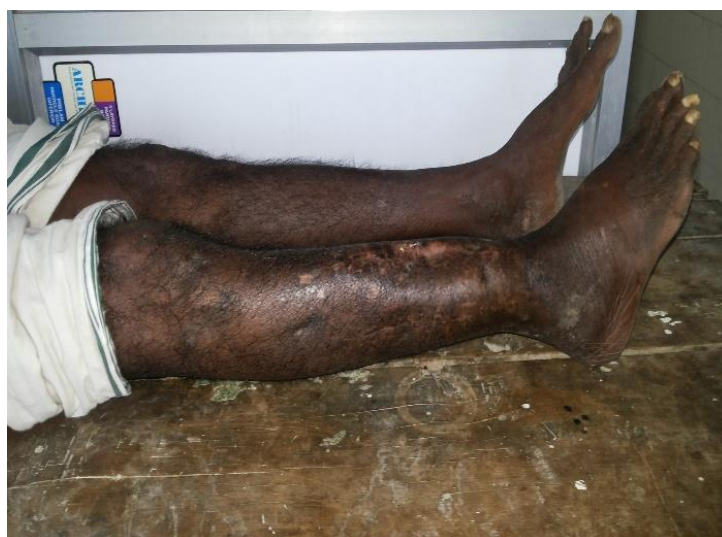

2. CASE NO. 7

Kumar 35/M. Patient had road traffic accident 4 years before and sustained Grade IIIB compound fracture both bone right leg with closed right femur fracture and Grade II compound fracture both bone left leg. Now he presented with united right femur and left leg fractures and infected non-union of right both bone leg at middle and distal third junction. Ilizarov fixation done for right leg.

Ilizarov events:

Pre operative limb length discrepancy – 3 cm

Rings used	-	4 rings
Corticotomy	-	proximal tibial level
Latency	-	7 days
Rate of transport	-	1mm/day
Rhythm	-	¼ turn 6 th hourly
Total Duration	-	9 months
Secondary procedures	-	Nil
Complications	-	Nil

Pre-op X-ray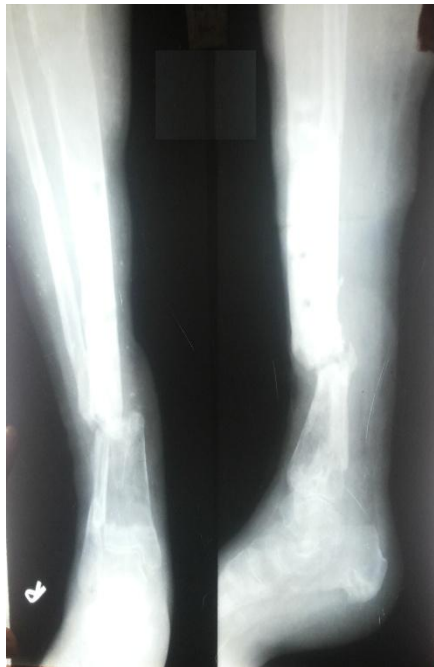 **Immediate Postoperative Xray**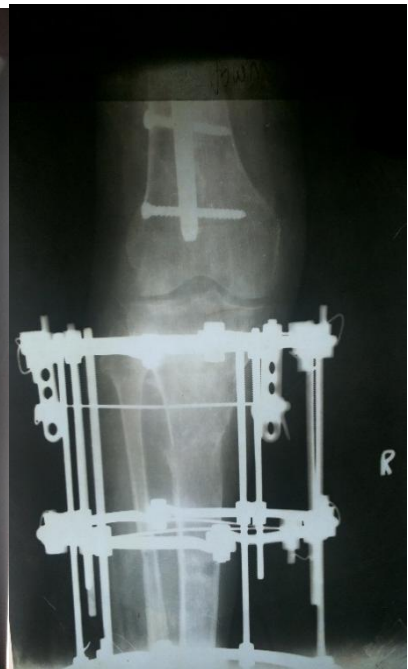 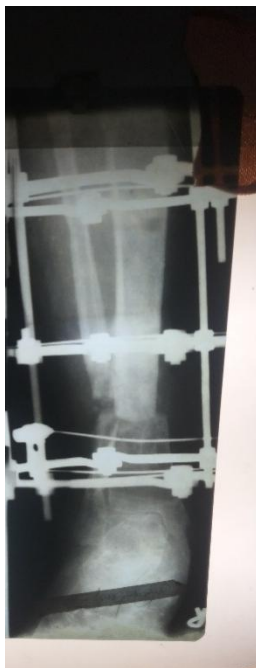 **Immediate Postoperative Xray**

1 month Followup Xray



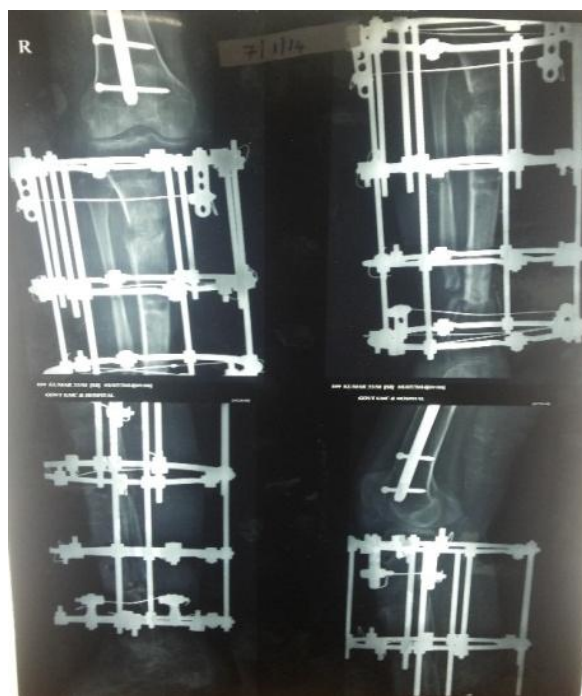

2 month followup Xray

6 month followup Xray



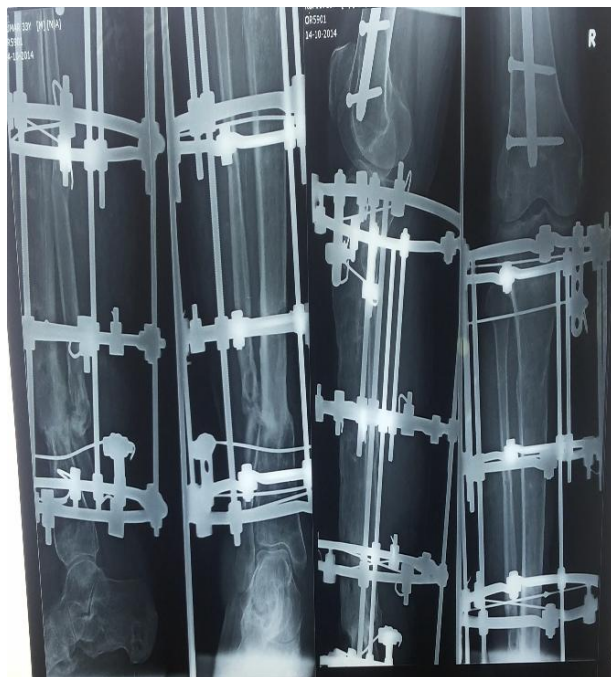

Xray after ring removal



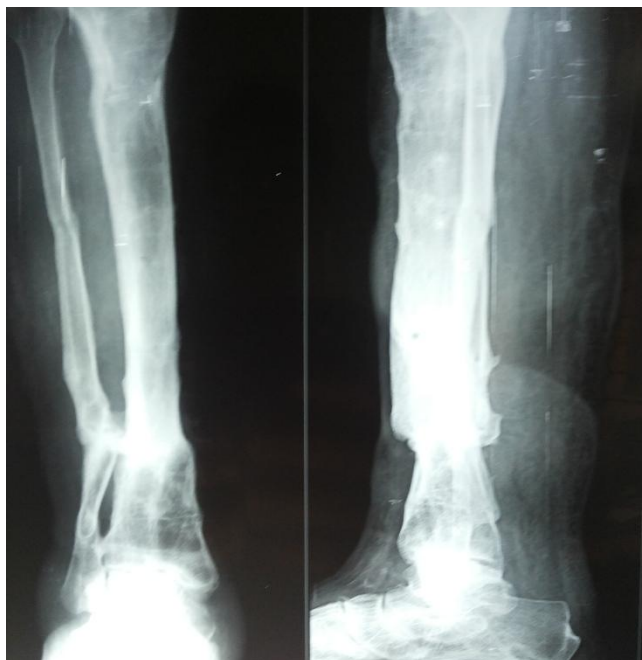

CLINICAL PICTURES



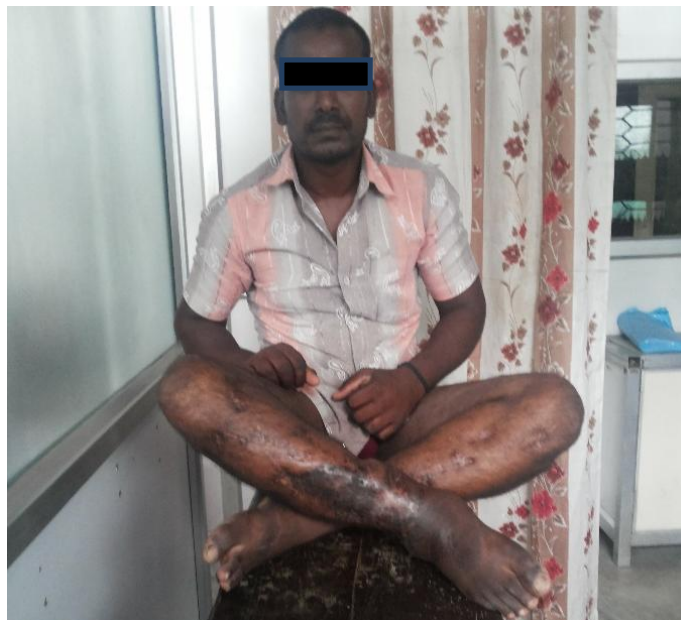

3.CASE NO 11:

Shankar 48/M. Patient had road traffic accident 2 years before and diagnosed as Grade I compound fracture both bone left leg for which IMIL nailing was done after 15 days. Infected distal screws removed. After 1 year he was diagnosed as infected non-union both bone left leg distally. Ilizarov was done.

Ilizarov events:

Pre operative limb length discrepancy	– Nil
Rings used	- 3 rings
Corticotomy	– Not done
Total Duration	- 4 months
Secondary procedures	– Nil
Complications	– Nil

Preoperative Clinical Pictures



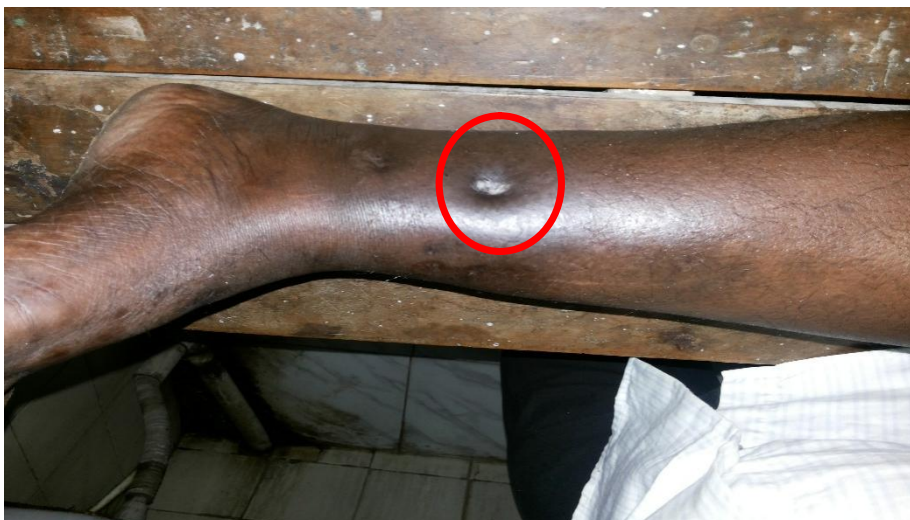

Preoperative Xrays



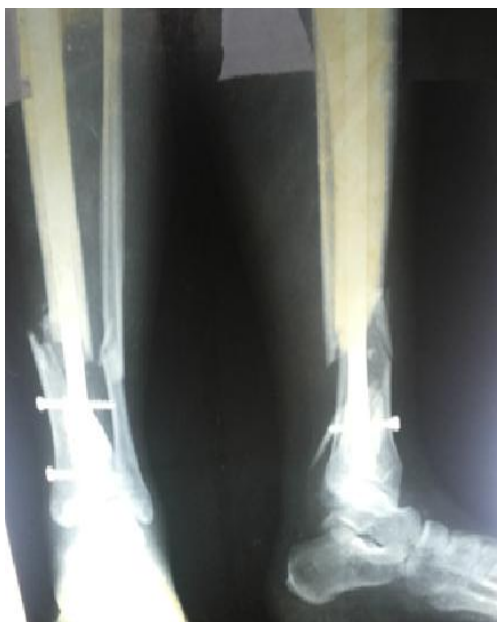

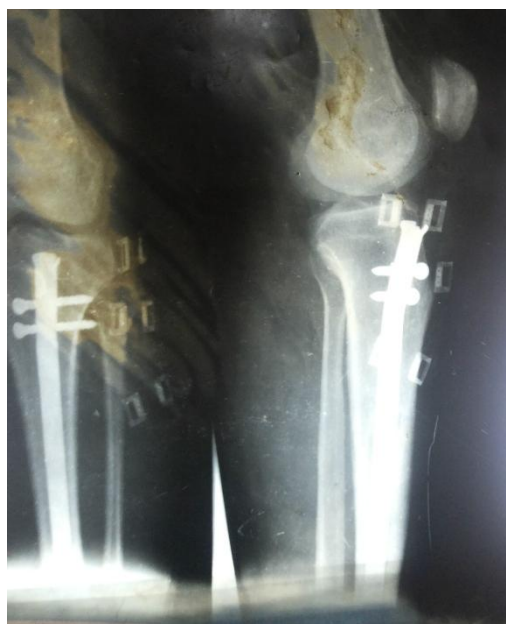

Immediate Postoperative Xray



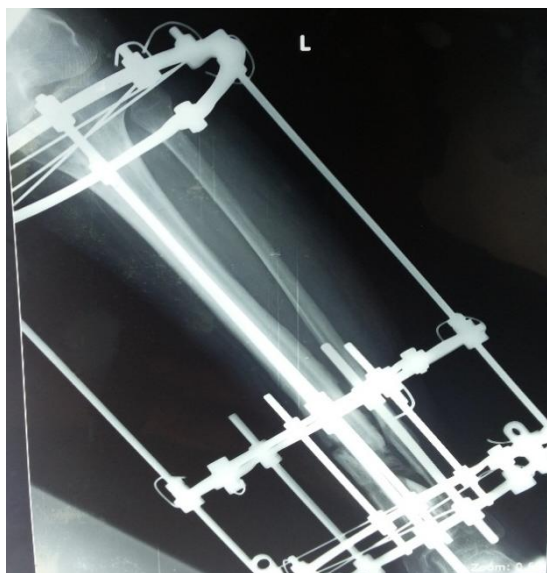

1 month followup Xray



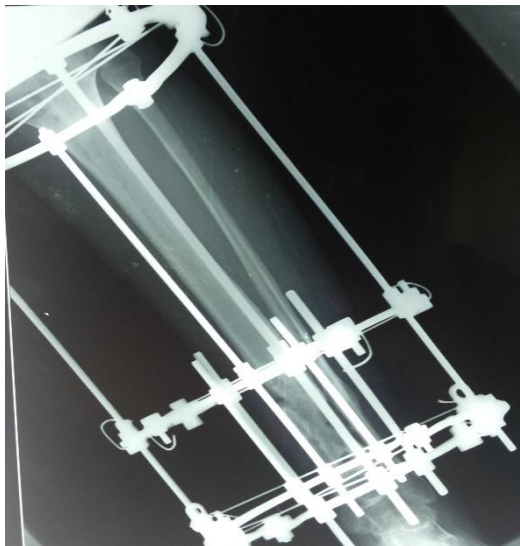

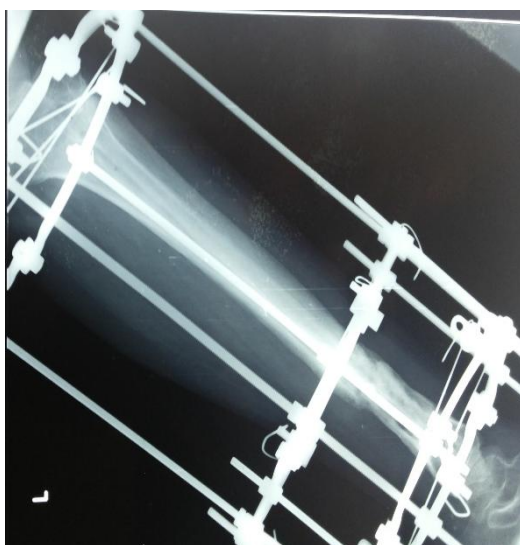

2 month folowup Xray



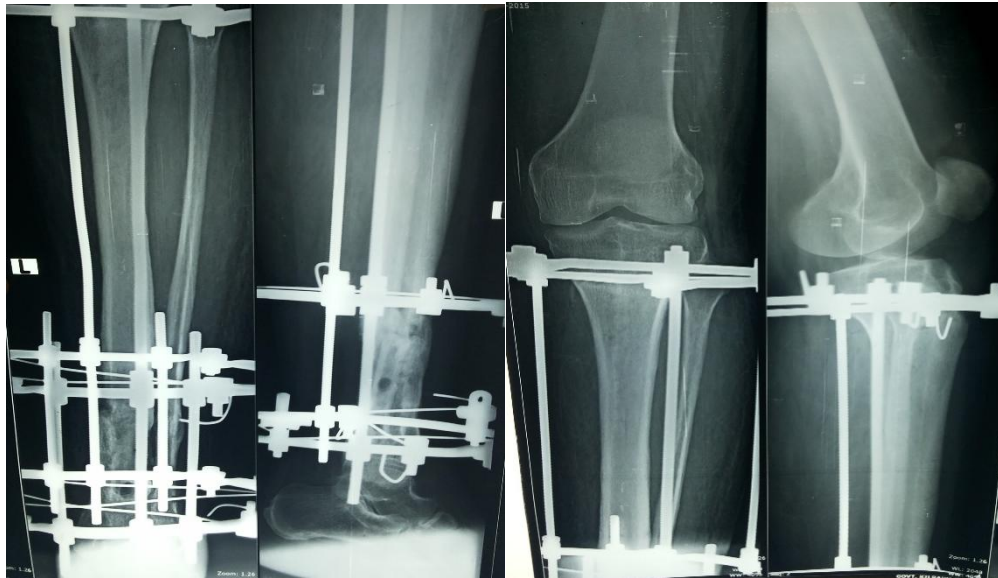

After Ilizarov Fixator Removal Xray



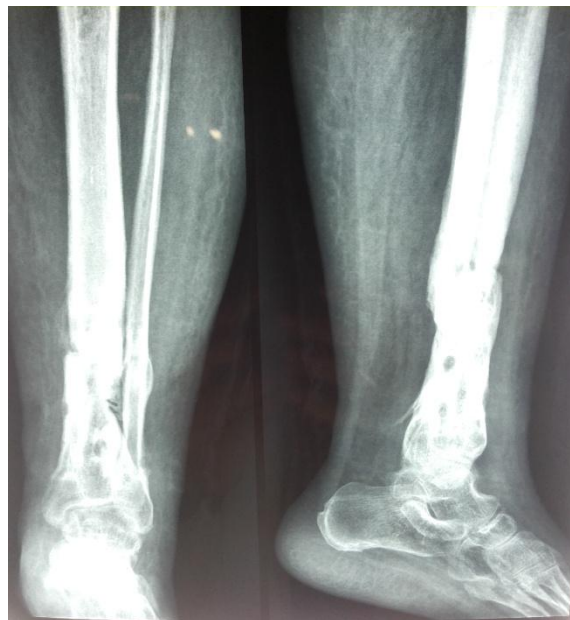

CLINICAL PICTURES



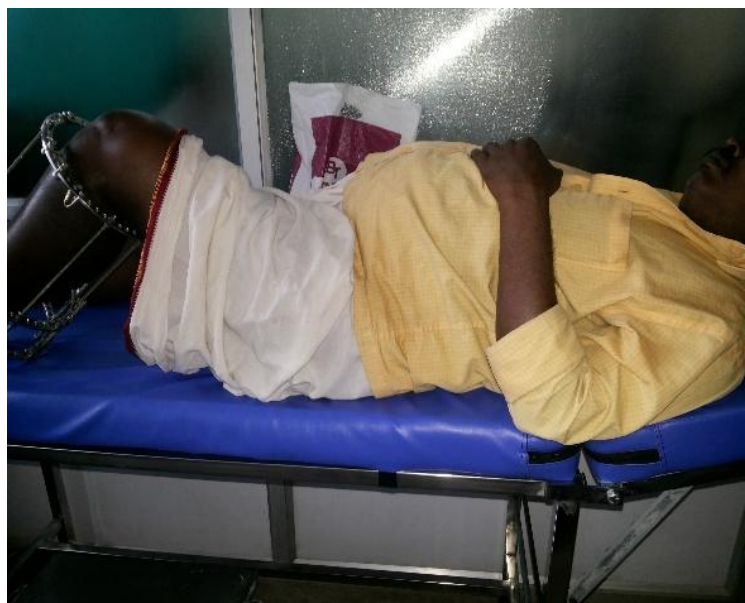

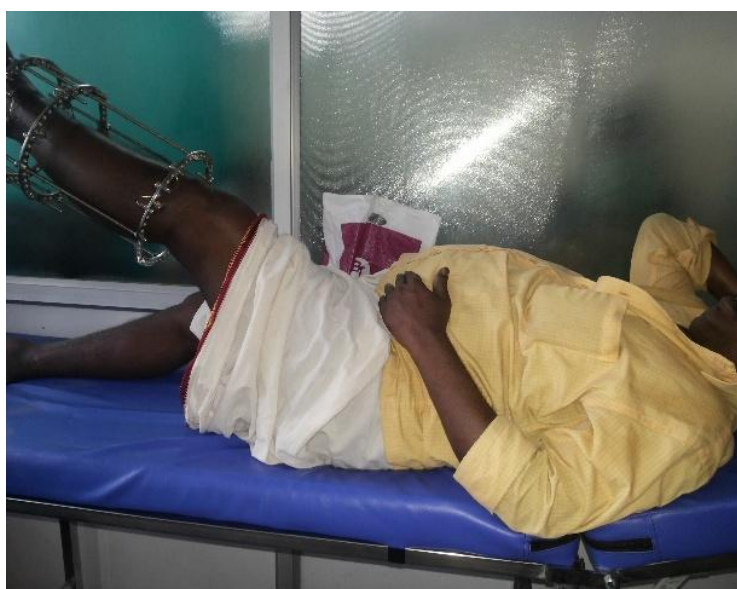

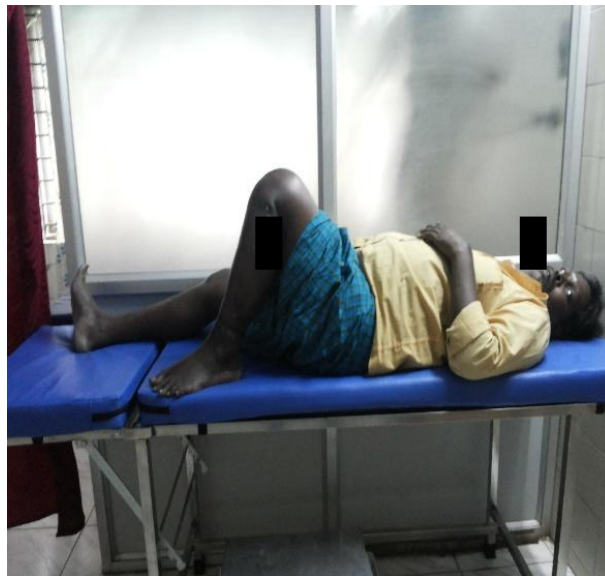

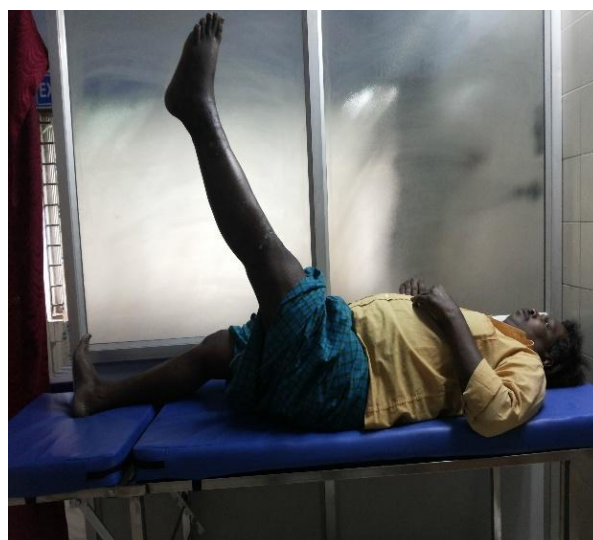

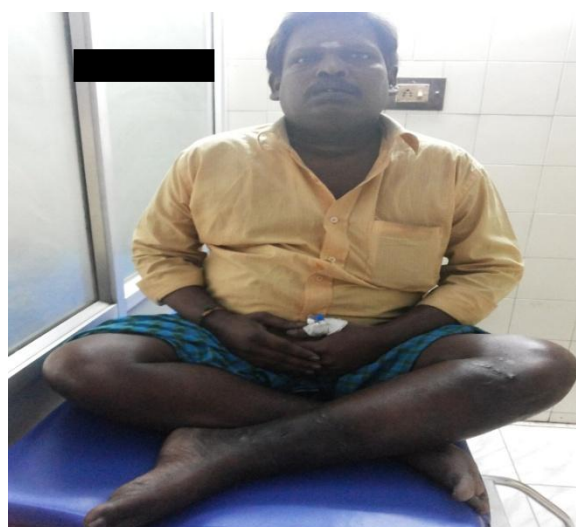

4.CASE 4:

Nithya kumar, 34/M. Patient had road traffic accident and diagnosed as Grade II compound fracture both bone right leg for which ORIF with IM/IL nailing done for right tibia. After 2 months IMIL nail was replaced with antibiotic coated IM/IL nail as it gets infected. Later on he was diagnosed as infected non-union both bone right leg. Antibiotic coated IMIL nail was removed and Ilizarov fixation was done.

Ilizarov events:

Preoperative limb length discrepancy	-	Nil
Rings used	-	4 rings
Corticotomy	-	Not done
Total Duration	-	6months

PRE OPERATIVE X-RAY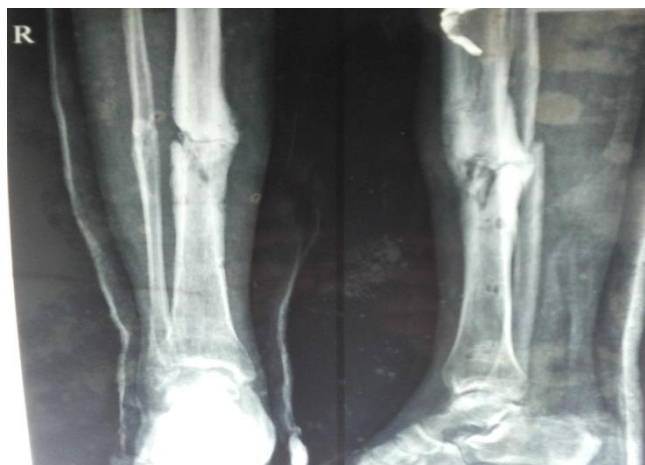 **IMMEDIATE POSTOPERATIVE XRAY** **2 MONTH POSTOPERATIVE XRAY**

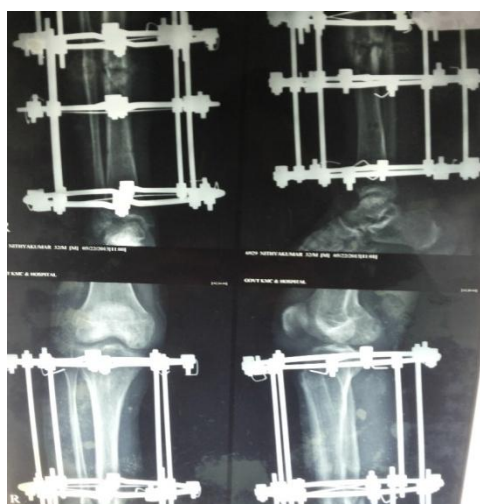

5 MONTH POSTOPERATIVE



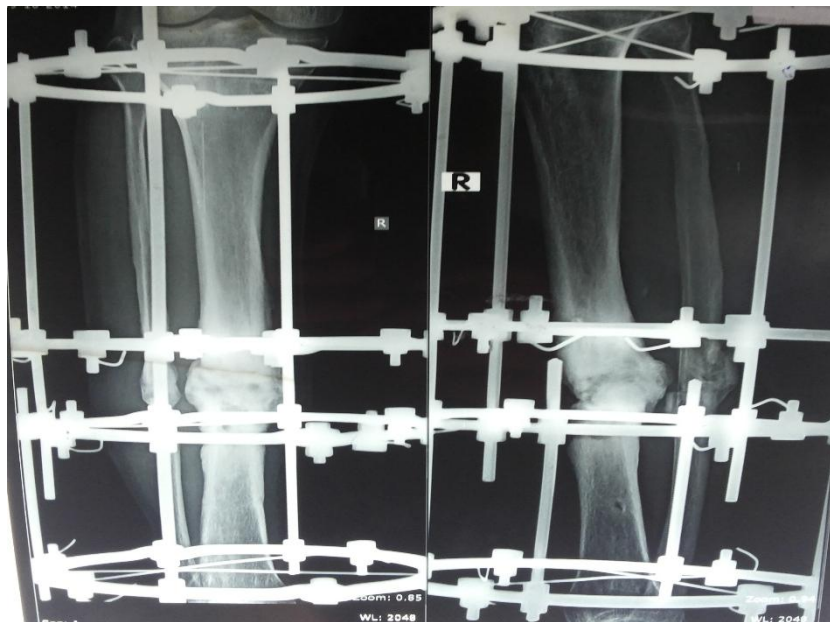

AFTER ILIZAROV FIXATOR REMOVAL



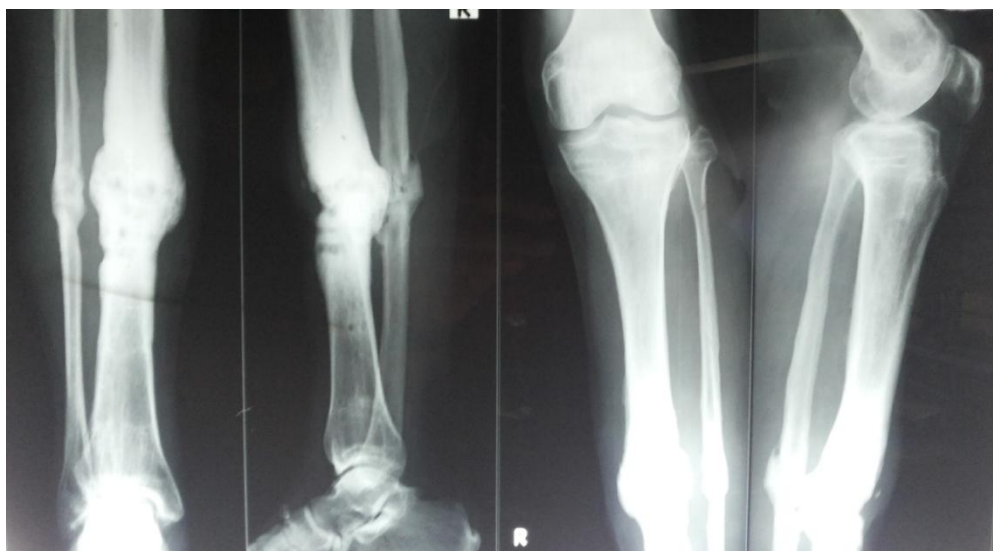

CLINICAL PICTURES



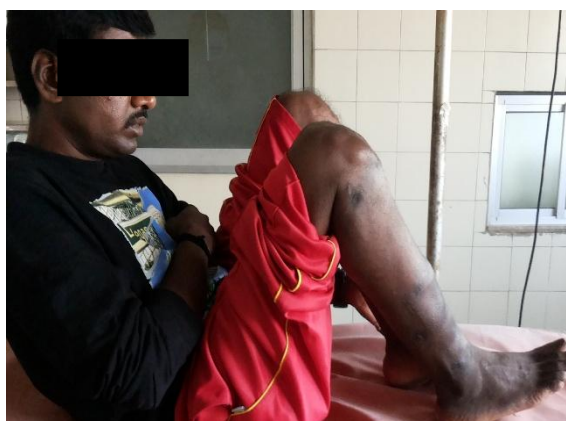

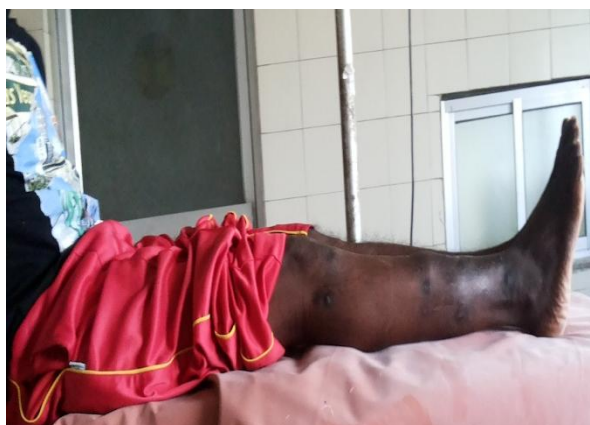

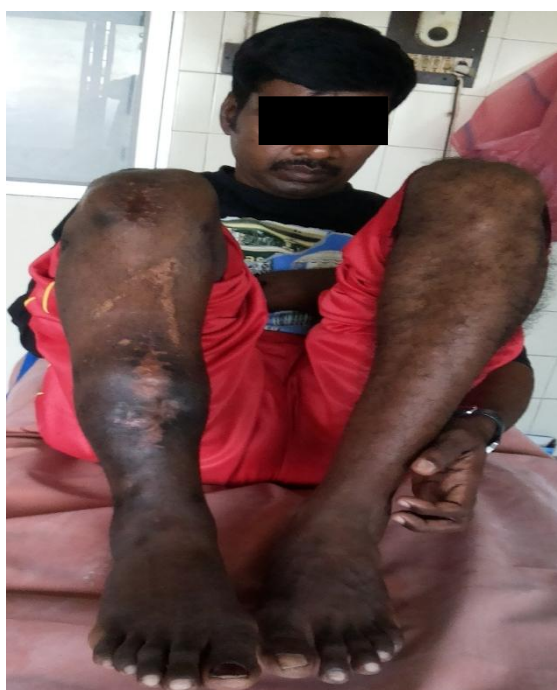

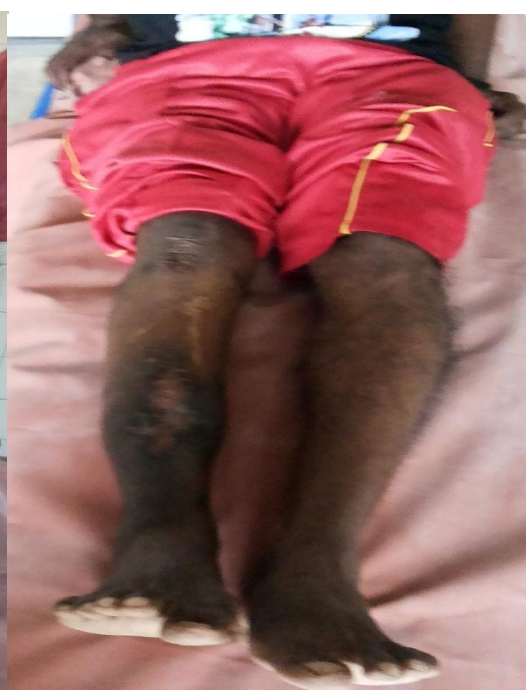

BIBLIOGRAPHY

1. Wheelers CR .Infected tibial non-union .In wheelers Internet Textbook of Orthopaedics. Available from <http://www.wheelersonline.com/ortho/tibianonunion> -42k
2. XuK ,FuX ,LiYM et al.A Treatment for large defects of the tibia caused by infected non-union Ilizarov method with bone segment Extension .Ir J med Sci. 2013 ;182:1007-1012
3. Jain AK, Sinha S .Infected non-union of the Long Bones .Clinorthop Relat Res 2005;464:57-65
4. Selhi HS ,Mahindra P,Yamin Met al.outcome in patients with an infected non-union of the Long Bones treated with a Reinforced Antibiotic Bone Cement Rod .J orthop Trauma 2012;26:184-188
5. Dinesh-Shankar AN ,Anoop A short term follow up and results of gap non-union tibia (including infected) with ILizarov Technique. Jorthop 2004;1:5
6. Operative Principles of Ilizarov ASAMI Group
7. Haverstock, B.D.; Mandracchia, V.J. Cigarettesmoking and bone healing: Implications in foot andankle surgery. J Foot Ankle Surg 37:69–74, 1998.
8. Taylor, J.C. Delayed union and nonunion of fractures. In Crenshaw, A.H., ed. Campbell's Operative Orthopaedics, 8th ed. St. Louis, MO, Mosby, 1992, pp. 1287–1345

9. Müller, M.E.; Allgöwer, M.; Schneider, R. Manual of Internal Fixation: Techniques Recommended by the AO Group. Berlin, Springer-Verlag, 1979.
10. Goulet, J.A.; Templeman, D. Delayed union and nonunion of tibial shaft fractures. Instr Course Lect 46:281–291, 1997.
11. Ring, D.; Psychoyios, V.N.; Chin, K.R.; et al. Nonunion of nonoperatively treated fractures of the radial head. ClinOrthopRelat Res 398:235–238, 2002.
12. MAY Jr JW, Jupiter JB, Weiland AJ – clinical classification of posttraumatic tibial osteomyelitis – JBJS(A) 1989 71A; 1422-1428
13. AK Jain, SkandSinha – Infected non-union Of long bones – CORR 2005;431;61-65
14. WOOD MB, COONEY WP – Vascularised bone segment transfers for management of chronic osteomyelitis – OCNA 1984,15;461-472
15. DEAN T TSUKAYAMA – Pathophysiology of post traumatic osteomyelitis – CORR 1999,360;22-29
16. BUXTON TB, RISING JP, HOMER JA et al: Binding of staphylococcus aureus bone pathogen to Type I collagen , Microbpathol 8;441-448, 1990
17. GRISTINA, A.G. PAUL TN, N QUENTIN - Mechanism of musculoskeletal sepsis – OCNA 1991 July; vol 22; 363-371

18. CONVEY DC,ALBRIGHT JA – Clinical significance of ESR in Orthopaedic Surgery – JBJS 1987,69A;148-151
19. GAINES VD – The Radiology of osteomyelitis – radiology 1983
20. ESTHERHAI Jr JL,ALAVIA – Sequential Tc 99m/Gallium scintigraphic evaluation of subclinical osteomyelitis complicating fracture union – JOR 1985,3;219-225
21. WEILAND AJ;Current concepts review;Vascularised free bone transplants. JBJS 63A;166-169;1981
22. GORDON L, CHIV EJ – Treatment of infected non-union and segmental defects of tibia with staged microvascular muscle transplantation and bone grafting – JBJS 70A;377-386,1988
23. MAURIZIO CATAGNI et al – Classification and treatment of non-union – Operative principles of ilizarov by ASAM
24. J.CHARLES TAYLOR, MD,Techniquesorthop 1990,5(4);13-18,1990
25. PALEY D: The biomechanics of the ilizarov external fixator. Ilizarov techniques for the treatment of non-unions, bone defects, osteomyelitis, fractures, adult limb length discrepancy and deformity, presented at the University of Maryland Advanced Ilizarov Method course; May 16-18,1988;Washington DC Ilizarov surgical technique – 2010, page 40

27. GOODSHIP A.E, KENWRIGHT J, The influence of induced micromotion upon the healing by experimental tibial fractures; JBJS,67B;650-655;1985
28. FLAMING, J PALEY, D.KRISTIANSEN, T.POPE: A Biomechanical analysis of ilizarov external fixator, ClinOrthop M; 241:95, 1939
29. DROR PALEY MD, FRCS – Techniques orthop 1990;5(4), 1990
30. CODIVILLA A on the means of lengthening in the lower limbs, muscles and tissues which are shortened through deformity. Am J Ortho Surg 1903;2:353-369
31. ABBOTT LC, SAUNDER JB – The lengthening of tibia and fibula: A preliminary report on further development of principles and techniques. Ann Surg 1939;110:961-991
32. ANDERSON WV – Leg lengthening – JBJS 1952 B; 34:150
33. KAWAMURA B,HOSONO S, TAKAHASHI T – The principles and techniques of limb lengthening. Intiortho 1981;69-83
34. ILIZAROV GA, PERELITZKICH PF, BARABASH AP – Closed directed longitudino-oblique or spiral osteoclasia of the long tubular bones (experimental study). OrtopTraumatolProtez, 1978;11: 20-23
35. ILIZAROV GA, PERELITZKICH PF – Regeneration of diaphyseal bone tissue in lengthening after closed directed oblique or screw shaped osteoclasia, OrtopTraumatolProtez 1978;11;89-93

36. DEBASTIANI G, ALDEGHERI R, RENGHI – BRIVIO L, TRIVELLA G – Limb lengthening by callus distraction (callotaxis). J PaediatrOrthop 1987;7;129-134
37. ILIZAROV GA – Possibilities of guiding regenerative and shape forming process in bone and soft tissues: Problems of transosseusosteosynthesis in Traumatology and Orthopaedics. Kurgan International Publication 1982, 16.
38. PALEY D – current techniques of limb lengthening, PedOrthop; 1988;8;73-92
39. SHTIN VP, NIKITENO ET – Basing the term of beginning of distraction in operative lengthening of the leg in experiment. OrtopTraumatolmProtez 1974; 35:5,48-51
40. STUART A GREEN MD – Techniques Orthop 1990; 5 (4): 61-65
41. The Basic Principles of External Fixation Using Ilizarov Device – LEONID N. SOLOMIN: 2008;page 28,108.
42. PALEY D – Problems, Obstacles and complications of limb lengthening by ilizarov technique – CORR 1990, 250; 81-104
43. PALEY D, CATAGNI MA, ARGNANI F – Ilizarov treatment of tibial non-unions with bone loss – CORR 241;146-166;1989
44. GREEN SA, JACKSON JM, WALL DM – Management of segmental defects by ilizarov intercalary bone transport method – CORR 280;136-142;1992

45. CATTANEO R, CATAGNI MA, JOHNSON EE – The treatment of infected non-unions and segmental defects of the tibia by method of ilizarov – CORR 280;143-152;1992
46. DENDRINOS GK, KANTOS S – The use of ilizarov technique for treatment of non-union of tibia with infection – JBJS 77A;835-847;1995
47. CIERNEY G, ZORN KE – segmental tibial defects – Comparing conventional and ilizarov methodologies. CORR 301;118-123;1994
48. M.A.EL – ROSASY – Acute shortening angre lengthening in the management of bone and soft tissue loss in complicated fracture of tibia – JBJS; 89B;80-88;2007
49. Clinical outcomes of ilizarov method after an infected tibial non-union – Archives of Trauma Research 2013 August;2(2):71-5
50. Functional outcome of infected non-union tibia fracture treated by ilizarov fixation – International Journal of Scientific study- October 2014 – vol 2;issue 7
51. The treatment of infected tibial non-unionby bone transport using the ilizarov external fixator and a systematic review of infected tibialnon-union treated by ilizarov method – ActaOrthopaedicaBelgica. Vol 80;3;2014.

52. Gene D Bobroff, Stuart Gold – Ten Year Experience with use of ilizarov bone transport for tibial defects – Bulletin of Hospital for joint diseases, Vol.61, 101 – 103, 2003 – 2004.
53. Lalit Maini, Manish Chadha, BK Dhaon – The Ilizarov method in infected non union of fractures – Inj. 31; 509 – 517, 2000.

MASTER CHART

CASE	NAME	AGE	SEX	MODE OF INJURY	SIDE	FRACTURE AT THE TIME OF INJURY	GUSTILO ANDERSON	PRE-OP SHORTENING	COMORBIDITY	DIAGNOSIS	KNEE-ROM	ANKLE DF
1	MUNUSAMY	45	1	1	1	43A1	IIIB	4CM	1	INU-D3	100	5
2	ANTONY RAJ	56	1	1	1	43A3	IIIA	2CM	1	INU-D3	90	10
3	SARAVANA	43	1	1	1	42B3	IIIB	NO	1	INU-M3	100	10
4	NITHYA KUMAR	38	1	1	1	43B3	II	NO	3	INU-M3	100	10
5	GOMATHI	40	2	2	1	42C2	IIIA	NO	1	INU-M3	120	15
6	VINOTH	35	1	1	2	43B3	IIIB	NO	2	INU-M3	90	10
7	KUMAR	36	1	1	1	43A1	IIIB	3CM	1	INU-D3	90	5
8	YUVARAJ	45	1	1	1	42C2	IIIB	NO	4	INU-M3	60	5
9	BABU	39	1	2	1	42B3	I	NO	2	INU-M3	70	10
10	RAMAN	32	1	1	2	42C2	IIIB	3CM	3	INU-M3	90	15
11	SHANKAR	37	1	1	2	43A1	I	NO	1	INU-D3	100	10
12	VIJAYA DEVI	33	2	1	1	42C2	IIIA	NO	1	INU-M3	80	10
13	DEVA	27	1	1	2	43A3	IIIB	3CM	3	INU-D3	80	5
14	RAJA	49	1	1	1	42C2	IIIB	NO	1	INU-M3	80	10
15	MURUGAN	36	1	1	2	42C3	IIIB	2CM	1	INU-M3	90	5
16	SELVAM	42	1	1	1	42C3	IIIA	NO	1	INU-M3	90	15
17	SARALA	53	2	2	1	42C2	I	NO	3,4	INU-M3	100	10
18	PALANIAPPAN	38	1	1	1	43A2	IIIB	4CM	1	INU-D3	80	5
19	MARIMUTHU	24	1	1	1	43B3	IIIA	4CM	3	INU-M3	90	5
20	MOORTHY	51	1	1	2	42C3	II	NO	1	INU-M3	80	10

CASE	NAME	ANKLE PF	DEFORMITY	INFECTIVE ORGANISM	NO OF PREVIOUS SURGERIES	TYPE OF NONUNION	ADD SURGERY	CORTICOTOMY	BI/UNIFOCAL	FRAME	CONSOLIDATION	UNION TIME	TOTAL DUARTION	SMOKING
1	MUNUSAMY	10	AP-15	1,2	2	B2	0	YES	1	5	1	4m	12m	2
2	ANTONY RAJ	15	NO	3	2	B2	1	YES	1	5	1	3m	9m	1
3	SARAVANA	20	VARUS-12	0	1	A2.1	0	NO	0	4	0	3m	4m	1
4	NITHYA KUMAR	15	NO	0	2	A2.1	0	NO	0	4	0	3m	6m	2
5	GOMATHI	10	VALGUS-7	1,4	1	A1	0	NO	0	4	0	4m	6m	2
6	VINOTH	20	NO	0	1	A2.1	0	NO	0	4	0	4m	6m	1
7	KUMAR	10	NO	0	3	B2	0	YES	1	4	1	3m	9m	2
8	YUVARAJ	15	NO	5	1	A2.1	0	NO	0	4	0	3m	4m	1
9	BABU	10	VARUS-12	0	1	A2.1	0	NO	0	4	0	2m	4m	2
10	RAMAN	20	NO	3	1	B1	0	YES	1	5	1	3m	9m	1
11	SHANKAR	20	NO	0	3	A2.1	0	NO	0	3	0	2m	4m	2
12	VIJAYA DEVI	15	NO	0	1	A2.1	0	NO	0	4	0	4m	5m	2
13	DEVA	10	NO	3	3	B2	1	YES	1	5	1	4m	10m	1
14	RAJA	15	VARUS-6	0	2	A1	0	NO	0	4	0	3m	4m	2
15	MURUGAN	10	NO	2,4	1	B2	0	YES	1	5	1	4m	12m	1
16	SELVAM	15	NO	3	2	A2.1	0	NO	0	4	0	6m	8m	2
17	SARALA	10	VARUS-12	3	2	A1	0	NO	0	4	0	7m	8m	1
18	PALANIAPPAN	15	NO	0	2	B2	1	YES	1	5	1	3m	9m	2
19	MARIMUTHU	20	NO	3	1	B2	0	YES	1	5	1	4m	12m	1
20	MOORTHY	20	NO	0	3	A2.1	0	NO	0	4	0	6m	8m	2

CASE	NAME	REFRACTU	REVERSE CONSOLID	PIN SITE IT	UNITED	INFECTION	DEFORMIT	LLD	BONE RES	ACTIVE	LIMP	KNEE ROM	ANKLE DF	ANKLE PF	RSD	PAIN	FUNCTION
1	MUNUSAMY	2	YES	2	1	2	1	2	1	2	2	90	15	20	2	2	1
2	ANTONY RAJ	2	YES	2	1	2	1	2	1	2	1	80	10	15	2	2	2
3	SARAVANA	2	NO	1	1	1	1	2	2	2	2	100	15	10	2	2	2
4	NITHYA KUMAR	1	NO	1	1	2	1	2	4	2	2	120	15	30	2	2	1
5	GOMATHI	2	NO	2	1	2	1	2	1	2	2	120	15	20	2	2	1
6	VINOTH	2	NO	2	1	2	1	2	1	2	1	110	15	15	2	2	2
7	KUMAR	2	YES	2	1	2	1	2	1	2	2	90	10	20	2	2	1
8	YUVARAJ	2	NO	1	1	1	1	2	2	2	2	100	15	5	2	2	2
9	BABU	2	NO	2	1	2	1	2	1	2	1	100	15	15	2	2	2
10	RAMAN	2	YES	2	1	1	1	2	2	2	2	80	5	10	2	2	2
11	SHANKAR	2	NO	2	1	2	1	2	1	2	2	120	20	30	2	2	1
12	VIJAYA DEVI	2	NO	2	1	2	1	2	1	2	1	100	15	15	2	2	2
13	DEVA	2	YES	1	1	2	1	2	1	2	1	80	10	10	2	1	3
14	RAJA	2	NO	2	1	2	1	2	1	2	2	110	15	20	2	2	1
15	MURUGAN	2	YES	1	1	1	1	2	2	2	2	60	5	5	2	2	2
16	SELVAM	2	NO	2	1	2	1	2	1	2	1	100	20	20	2	2	2
17	SARALA	2	NO	2	1	2	1	2	1	2	2	110	15	15	2	1	2
18	PALANIAPPAN	2	YES	1	1	1	1	2	2	2	2	60	5	10	2	2	2
19	MARIMUTHU	2	YES	2	1	2	1	2	1	2	2	100	15	20	2	2	1
20	MOORTHY	2	NO	2	1	1	1	2	2	2	2	80	5	15	2	2	2

KEY TO MASTER CHART

1. NAME
2. AGE
3. SEX 1-MALE; 2-FEMALE
4. MODE OF INJURY 1-RTA; 2-FALL FROM HEIGHT
5. SIDE 1-RIGHT; 2-LEFT
6. FRACTURE – MULLER AO CLASSIFICATION

41-PROXIMAL FRACTURES

42-DIAPHYSEAL FRACTURE

42A-SIMPLE FRACTURES; A1-SPIRAL; A2-OBLIQUE; A3-
TRANSVERSE

42B-WEDGE FRACTURE; B1-SPIRAL; B2-BENDING
WEDGE; B3-FRAGMENTED WEDGE

42C-COMPLEX FRACTURE; C1-SPIRAL; C2-SEGMENTAL;
C3-IRREGULAR

43-DISTAL FRACTURE

43A-EXTRA-ARTICULAR FRACTURE; A1-SIMPLE; A2-
WEDGE; A3-COMPLEX

43B-PARTIAL ARTICULAR FRACTURE; B1-PURE SPLIT;
B2-SPLIT-DEPRESSION; B3-MULTIFRAGMENTARY
DEPRESSION

43C-COMPLEX ARTICULAR FRACTURE; C1-
METAPHYSEAL SIMPLE; C2-METAPHYSEAL
MULTIFRAGMENTARY; C3-ARTICULAR
MULTIFRAGMENTARY

7. GUSTILO ANDERSON CLASSIFICATION

TYPE I – WOUND <1CM LONG. NO EVIDENCE OF DEEP
CONTAMINATION.

TYPE II – WOUND > 1CM LONG, NO EXTENSIVE SOFT
TISSUE DAMAGE

TYPE III A – LARGE WOUND, GOOD SOFT TISSUE
COVERAGE

TYPE III B – LARGE WOUND EXPOSED BONE
FRAGMENTS, EXTENSIVE STRIPPING OF PERIOSTEUM

TYPE III C – LARGE WOUND WITH MAJOR ARTERIAL
INJURY

8. PRE-OPERATIVE SHORTENING 1- 1CM ; 2- 2CM; 3- 3CM; 4-
4CM; 5- 5CM

9. COMORBIDITIES 1-NIL; 2-ASTHMA; 3-DM; 4-HT

10.DIAGNOSIS INU-INFECTED NON-UNION

11.KNEE RANGE OF MOVEMENTS

12.ANKLE DORSIFLEXION(DF)

13.ANKLE PLANTARFLEXION(PF)

14.DEFORMITY-DEF

15.INFECTION; 0-NO GROWTH; 1-E.COLI; 2-KLEBSIELLA; 3-STAPH AUREUS; 4-ENTEROCOCCUS; 5-MRSA

16.NO OF PREVIOUS SURGERY: 1, 2, 3.

17.TYPE OF NON-UNION: DROR PALEY CLASSIFICATION

18.ADDED SURGERY: 0-NO; 1-SSG.

19.CORTICOTOMY

20.UNIFOCA/BIFOCA – 0-NIL;1-UNI;2-BIFOCA

21.FRAME

22.CONOLIDATION

23.UNION TIME IN MONTHS(M)

24.TOTAL DURATION IN MONTHS(M)

25.SMOKING: 1-YES; 2-NO.

26.REFRACTURE - 1 YES; 2 NO.

27.REVERSE CONSOLIDATION

28.PIN SITE INFECTION: 1-YES;2-NO

29.UNITED: 1-YES;2-NO

- 30.INFECTION: 1-PRESENT;2-ABSENT
- 31.DEFORMITY: 1-<7 DEGREES; 2->7DEGREES
- 32.LLD-LIMB LENGTH DISCREPANCY: 1->2.5CM; 2-<2.5CM
- 33.BONE RESULT: 1-EXCELLENT; 2-GOOD; 3-FAIR; 4-POOR
- 34.ACTIVITY: 1-INACTIVITY; 2-ACTIVE
- 35.LIMP: 1-NOTICEABLE; 2-NON-NOTICEABLE
- 36.KNEE ROM
- 37.ANKLE DORSIFLEXION
- 38.ANKLE PLANTARFLEXION
- 39.RSD-REFLEX SYMPATHETIC DYSTROPHY 1-YES; 2-NO
- 40.PAIN: 1-PRESENT; 2-ABSENT
- 41.FUNCTIONAL RESULTS: 1-EXCELLENT; 2-GOOD; 3-FAIR;
4-POOR

PATIENT EVALUATION PROFORMA

Name :

Age / Sex :

IP number :

Address :

Contact Number :

Date of Admission :

Date of Surgery :

Date of Discharge :

Occupation :

Education :

Socioeconomic Status :

HISTORY:

1. Mode of injury : Road traffic accident / Pedestrian struck injury /

Fall from height

2. Presenting complaints :

a. Pain – site / duration

b. Swelling – site / extent

c. Deformity

d. Disturbances in function of knee and ankle – movements /
sensations

e. Other associated injuries – head injury / limb injuries / spine
injuries

3. Comorbid illnesses :

Diabetes mellitus		Hypertension		Coronary heart disease	
Renal disorder		Seizures /Neurological disorder		Hepatic disorder	
Dyslipidaemia		Endocrine disorder		Tuberculosis	
Bronchial Asthma		Chronic Obstructive lung diseases		Neoplastic disorders	

4. Drug history : Steroids / Disease modifying anti-rheumatoid drugs /
Immunosuppressants

PAST HISTORY:

➤ Any similar injuries

- Previous surgeries or hospitalisations
- Any major illnesses

PERSONAL HISTORY:

Diet	Vegetarian / Mixed
Marital Status	Married / Single
Bowel and Bladder habits	Regular / Altered
Habits	Smoking / Alcohol / Tobacco / Drug Addictions / Others

OBSTETRIC & GYNAECOLOGY HISTORY:**TREATMENT HISTORY:****FAMILY HISTORY:****CLINICAL EXAMINATION:****GENERAL EXAMINATION:**

☞ Appearance	:	☞ Built	:
☞ Pallor	:	☞ Icterus	:
☞ Cyanosis	:	☞ Clubbing	:
☞ Pedal Edema	:	☞ Lymphadenopathy	:

VITALS:

1. Pulse :
2. BP :
3. Respiratory rate :
4. Temperature :

SYSTEMIC EXAMINATION:

- ☞ Cardiovascular system :
- ☞ Respiratory system :
- ☞ Abdomen :
- ☞ Central Nervous System :

REGIONAL EXAMINATION

RIGHT /LEFT LEG

OTHER INJURIES**X – RAY FINDINGS**

3D CT RIGHT/LEFT KNEE JOINT WITH PROXIMAL TIBIA (If needed)

INVESTIGATIONS:

Hb%		TC		DC	P L B E M
ESR		BT/CT		RBS	
UREA		S.CREATININE		ELECTROLYT ES	Na ⁺ K ⁺
HBsAg		HIV		VDRL	
CXR		ECG		URINE ROUTINE ALBUMIN SUGAR DEPOSITS	
Blood G & T					

FINAL DIAGNOSIS:
INITIAL TREATMENT GIVEN:

PLANNED SURGERY :

PROCEDURE NOTES

POST OP PERIOD:

FOLLOW UP (After discharge)	CLINICAL FINDINGS	X-RAY FINDINGS	ADVICE
FIRST WEEK			
SECOND WEEK			
FIRST MONTH			
SECOND MONTH			
THIRD MONTH			
SIXTH MONTH			
NINTH MONTH			
ONE YEAR			
ONE YEAR SIX MONTHS			
TWO YEAR			

OUTCOME:

