

# **“FUNCTIONAL OUTCOME ANALYSIS OF ILIZAROV RING FIXATOR AS DEFINITIVE FIXATION OF OPEN TIBIAL FRACTURES”**

*Dissertation submitted to*

**THE TAMILNADU DR.M.G.R.MEDICALUNIVERSITY**

**CHENNAI-TAMILNADU**

*In partial fulfillment of the regulations  
for the award of the degree of*

**M.S. DEGREE  
BRANCH - II**

**ORTHOPAEDIC SURGERY**



**KILPAUK MEDICAL COLLEGE**

**CHENNAI – 600 010**

**APRIL 2016**

# **CERTIFICATE**

This is to certify that this dissertation titled **“FUNCTIONAL OUTCOME ANALYSIS OF ILIZAROV RING FIXATOR AS DEFINITIVE FIXATION OF OPEN TIBIAL FRACTURES”** is a Bonafide record of work done by **Dr.DURAISAMY EZHILMARAN**, during the period of his postgraduate study from August 2013 to August 2015 under guidance and supervision in the Department of Orthopaedics, Govt. Royapettah hospital and Govt. Kilpauk Medical College Chennai-10., in partial fulfillment of the requirement for M.S. Orthopaedic Surgery degree examination of The Tamilnadu Dr. M.G.R. Medical University to be held in April 2016.

**Prof.N.Nazeer Ahmed**  
**M.S.Orth.,D.Orth,**  
**Professor & Head**  
**Department of Orthopaedics**  
**Govt.Kilpauk Medical College**  
**Hospital, Chennai-10**

**Prof.S.Anbazhagan**  
**M.S.Orth.,D.Orth,DNB(Orth)**  
**Professor**  
**Department of Orthopaedics**  
**Govt.Royapettah Hospital ,**  
**Govt,Kilpauk medical college**  
**Chennai-10.**

**Prof.R.NarayanaBabu, M.D.,D.Ch,**  
**Dean, Govt.Kilpauk Medical College,**  
**Chennai-10.**

## DECLARATION

I declare that this dissertation entitled “**FUNCTIONAL OUTCOME ANALYSIS OF ILIZAROV RING FIXATOR AS DEFINITIVE FIXATION OF OPEN TIBIAL FRACTURES**” submitted by me for the degree of M.S. is the record of work carried out by me during the period of August 2013 to August 2015 under the guidance of **Prof. S.Anbazhagan, M.S. Ortho., D. Ortho**, Professor, Department of Orthopaedics, Govt. Royapettah hospital and Govt. Kilpauk Medical College, Chennai. This Dissertation is submitted to **The Tamilnadu Dr.M.G.R. Medical University**, Chennai, in partial fulfillment of the University regulations for the award of degree of M.S. ORTHOPAEDICS (BRANCH-II) examination to be held in April 2016.

Place: Chennai  
Date: 30/9/2015

**Signature of the Candidate**  
**(Dr. Duraisamy Ezhilmaran)**

## ACKNOWLEDGEMENT

I express my thanks and gratitude to our respected Dean **Prof.NarayanaBabu M.D., D.Ch.** Govt. Kilpauk Medical College Hospital, Chennai – 10, for having given permission for conducting this study and utilize the clinical materials of this hospital.

I express my sincere thanks to Professor and Head of the department **Prof.S.Nazeer Ahmed, M.S Ortho, D.Orth.** Department of Orthopaedics, Govt, Kilpauk medical college, Chennai.

I express my sincere thanks and I am extremely grateful to my Unit Chief, ***Prof.S.ANBAZHAGAN M.S.Ortho.,D.Ortho,*** Professor, Department of Orthopaedics, Govt.Royapettah hospital ,Govt. Kilpauk Medical College, Chennai, whose blessings had elevated me to this level, to conduct the study successfully. I am extremely lucky to have this noble hearted professor as my chief without whose valuable suggestions, expert guidance and constant encouragement this study would not have been possible..

I would like to express my gratitude and reverence to the very Kind, Encouraging and caring teacher ***Prof. R. Balachandar, M.S.Ortho., D. Ortho.*** Professor, Department of Orthopaedics, Govt.Royapettah hospital and Govt, Kilpauk Medical College for his support.

My sincere thanks ***Prof.K.Raju,M.S.Ortho.,D.Ortho*** for their encouragement and support.

I would be failing in my duty if I don't thank my teachers who are the cornerstones of my career,

***Dr.Thirunarayanan,M.S Ortho., D.A***

***Dr.D.R.Ramprasath, M.S Ortho., D.Ortho***

***Dr.B.Thanigai Arasu,M.S Ortho***

***Dr.R.Amarnath, M.S Ortho***

I thank all Anesthesiologists and staff members of the theatre and wards for their endurance during this study. I am grateful to all my postgraduate colleagues for helping in this study.

Last but not least, my sincere thanks to all our patients , without whom this study would not have been possible.

# **CONTENTS**

<b>Sl.</b>	<b>NO TITLE</b>	<b>PAGE NO</b>
1.	INTRODUCTION	1
2.	AIM OF THE STUDY	3
3.	REVIEW OF LITERATURE	5
4.	ANATOMY	9
5.	CLASSIFICATION	13
6.	MATERIALS AND METHODS	26
7.	IMPLANTS AND INSTRUMENTS	30
8.	BIOMECHANICS OF ILIZAROV METHOD	35
9.	BIOMECHANICS OF FRACTURE TREATMENT	38
10.	OBSERVATION AND ANALYSIS	40
11.	RESULTS AND DISCUSSION	64
12.	CONCLUSION	72
13.	BIBLIOGRAPHY	
14.	PROFORMA	
15.	MASTER CHART	

# ***INTRODUCTION***

## INTRODUCTION

The most common long bone fractured is the tibia because of its location and less soft tissue coverage open fractures are more common in tibia than any other bone, in India where industrial safety norms are not followed and traffic rules are very poor. Because of that increasing road traffic accident the level of open tibia fractures incidence are so high.

Complications of Open tibial fractures often develop because of infection, inappropriate mechanical and biological environment, the usually confronted complications are combination of infection,

Nonunion, Malunion bone and soft tissue loss.

The treatment modality, outcome and prognosis are highly depends on the amount of soft tissue loss and injury, severity of the injury, degree of Communion, fragments displacements, mode of injury, amount of bone loss.

Ideal management of Open tibial fracture remains controversial.

To restore of optimum function modern day management is fully focused on through wound debridement and immediate stabilization and tissue protection

Various modality of treatment

- 1) Conservative management with traction or casting
- 2) External fixation



- 1) AO external fixator
- 2) Hybrid External fixator
- 3) Rail External fixator
- 3) Interlocking Intra medullary nailing
- 4) Plate Osteo synthesis

Various modality of treatment has various advantages and disadvantages, In India like developing countries where patient present late to the hospital and all proper facilities not always available for Early management, so usually Open Tibial fractures are managed with AO External Fixator, it lead on to high failure rate because of early pin loosening and not provide good Stability. Because this made us to look to the Ilizarov ring fixator is an alternative Option for management of Open tibial fractures

Most often Ilizarov Ring fixator has been reserved as a bail out option for complications arising out of open tibial fractures, we have used Ilizarov Ring Fixator as a Primary modality of treatment in treating open tibial fractures.

Our study is to enlighten the important role of Ilizarov ring fixator for Grossly communitied open tibial fractures. It is a method of minimally invasiveexternal fixation system using small diameter transosseous Ilizarov wires which Are tensioned and fixed to circular rings and rods, Ilizarov ring fixator provides good stable fixation in multidirectional and multiplane and it facilitate the cyclic micro motion at the fracture site for bone healing, Various modality of treatment exist at present, but these methods are results in many complication for open tibial fractures with contamination, Boneloss, Infection ,Soft tissue

injuries. Ilizarov ring fixator is the ideal management for open metaphyseal, open diaphysis highly contaminated open tibial fractures with severe soft tissue injuries with poly trauma.

## ***AIM OF OUR STUDY***

## **AIMS AND OBJECTIVES**

- 1) To Evaluate 25 cases of open tibial fracture which have been treated with Ilizarov Ring Fixator as per fracture pattern
- 2) To Analyse the functional outcome following definitive fixation of these injuries using Tucker's criteria

# ***REVIEW OF LITERATURE***

## **REVIEW OF LITERATURE**

The management of open tibial injuries gradually evolved due to,

- 1) Better understanding of surgical and functional anatomy and biomechanics of the tibia.
- 2) Identification and treatment of associated injuries.
- 3) The advent of External fixation devices.
- 4) Advancement in neurovascular surgery.
- 5) Aggressive soft tissue management.

In 2010 Naveed Wani reported series of Sixty patients (51 males, nine females; age range 20–62 years with mean age 32.8 years) with type II (11 patients), type IIIA (13) and type IIIB (36) tibial diaphyseal fractures underwent emergency debridement and minimal bone fixation (with external fixator), followed by definite fixation with the IEF after three to five days. He concluded that All fractures united with an average union time of 21.1 weeks (standard deviation [SD] 3.18) in type II, 21.7 weeks (SD 3.57) in IIIA and 24.9 weeks (SD 5.14) in IIIB fractures. The best results will be achieved by Early application of the Ilizarov fixator constitutes an excellent management of open tibial fractures, especially types II, IIIA and IIIB, due to good functional and radiological results. Despite the technical difficulties and some complications (which are mostly minor) IEF may be the preferred method in open tibial fractures, especially types II and III

In 1992, Schwartzman reported about 18 tibial fractures were treated using the Ilizarov method and apparatus. Injuries included four closed fractures and 14

open fractures, There were three Grade I open, four Grade II open, and seven Grade III open tibial fractures,in all these patient The average time from application of the device to complete fracture healing was 5.6 months, with a range of 3.25 to 13 months, his results indicate that the Ilizarov method is indeed a useful adjunct in the orthopedic armamentarium for the treatment of either open or closed tibial fractures. No practical contraindications to the use of the Ilizarov device in the management of tibial fractures were encountered.

In 2003 G. Hosny reported about 34 open tibial diaphyseal fractures,all the cases was debrided and the bone fixed with Ilizarov device. Out of 34 patient 30 patients were available for evaluation with a mean follow-up after fracture union of 40.5 (24–80) months. He encountered Two fractures were grade I, 16 grade II, six grade IIIA, five grade IIIB and one grade IIIC. Where ever soft tissue cover needed ,the Soft-tissue healing was achieved through split-thickness skin grafting, pedicle flaps and Z-plasty, delayed primary closure, , he stated that all fractures were united with an average 5.6 (3–15.4) months. He described 28 patients had excellent and good functional outcome, one was fair and one was had poor outcome, he conclusion was Despite numerous complications arises with the use of Ilizarov external fixator but it provides definitive fracture stability .

Matt D. A. Fletcher reported that Accepted management of diaphyseal fractures associated with significant tissue loss is rigid intramedullary stabilisation with free or rotational musculocutaneous flap coverage. Circular external fixation is a powerful tool in the management of limb trauma and with

recent advances has been developed to provide multiple techniques for which even massive tissue loss can be addressed without the need for free tissue transfer. Gradual and acute shortening, acute fracture deformation and gradual lengthening with restoration of deformity combined with distraction tissue histiogenesis can provide the surgeon with an array of options which can be precisely tailored to the particular personality of a severe open diaphyseal fracture.

Ebrahim Hasankhani ,Mahamad Taghi Payvandi, Ali Birjandinejad did study between march 1999 and feb 2002. They treated 25 patients with complex open tibial fractures by using ilizarov ring fixator .**It include** IIIA, type IIIB , and type IIIC in 19, 9, and 4 patientsrespectively,there Conclusion was the Ilizarov ring external fixator is an effective a salvage procedure in the treatment of complex open tibial fractures and it allows for the simultaneous treatment of infection, ,bone loss, deformity. Non-union.

Muharrem Inan ,Mehmet Halici,Irfan Ayan,Mehmet Tuncel,Sinan Karaog lu, in their study they compared the radiographic results and clinical outcome of unreamedtibialNailing (UTN) and Ilizarov external fixation (IEF) for the treatment of type IIIA open fractures of the tibia,in this study they divided the 60 patients in to two groups, Thirty two of open type IIIA tibial shaft fractures were treated with an IEF and twenty nine with unreamed IL IM Nailing, The average time-to-bone healing was 19 weeks (range 14–23 weeks) for IEF and 21 weeks (range 16–36 weeks) for UTN; The results of the current study showed that IEF technique had a notable incidence of pin-tract infection, joint contracture, and



shortening related to treatment of the delayed union. The UTN technique had the disadvantage of a posttraumatic osteomyelitis and delayed union requiring additional surgery. We believe that the decision to use IEF or UTN should be made on a case-by-case basis.

Robert Rozbruch reported series of Twenty-five patients with bone and soft-tissue defects associated with tibial fractures and nonunions. The average soft-tissue and bone defect after debridement was 10.1 (range, 2–25) cm and 6 (range, 2–14) cm respectively. It was treated by Ilizarov ring fixator. They also found that The Ilizarov method can be successfully used to reconstruct the leg with tibial bone loss and an accompanying soft-tissue defect. This limb salvage method can be used in patients who are not believed to be candidates for flap coverage. One also may consider using this technique to avoid the need for a flap. Gradual closure of the defect is accomplished resulting in bony union and soft-tissue closure.

# ***ANATOMY***

## RELEVANT ANATOMY OF LEG

### Tibia

The tibia is the main bone of the leg, forming what is more commonly known as the shin. Tibia expands at the proximal and distal ends and articulating at the **knee** and **ankle** joints respectively. Tibia is the second largest bone in the body; this is due to its function as a **weight bearing** structure. The bony landmarks of the tibia, the region anatomy, and look at any clinical correlations which are all most important for surgical approach.

### Proximal

The proximal end of tibia is **widened** by the medial and lateral **condyles**, it aiding in weight bearing. The condyles form a flat surface, known as the **tibial plateau**. The tibial plateau structure articulates with the femoral condyles to form the major articulation of the knee joint. **Intercondylar eminence** is located between the condyles, this consists of two tubercles and a roughened area. This area is the main site of attachment for the ligaments and the menisci of the knee joint. The tibial intercondylar eminence fit into the **intercondylar fossa** of the femur.

On the anterior surface of the proximal tibia, just inferior to the tibial plateau, the **tibial tuberosity** is situated. This is where the patella ligament attaches.

## Shaft

The tibial shaft has three borders and three surfaces; anterior, posterior and lateral. Anatomically and clinically important borders/surfaces are described here

**Anterior border** – The start of the anterior border is marked by the tibial tuberosity. It is palpable down the anterior surface of the leg as the shin. Here, the periosteal covering of the tibia is susceptible to damage, presenting clinically as bruising.

**Posterior surface** – This is marked by a ridge of bone called the soleal line. It runs infer medially, eventually blending with the medial border of the tibia. It is here where part of the soleus muscle originates

**Lateral border** – It also known as interosseus border. Interosseous membrane attached to this border and bind to both bones



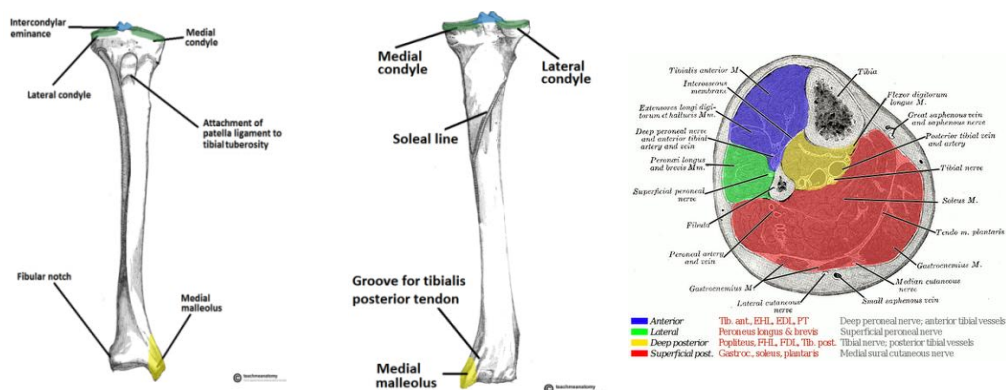

**Fig.1 Anterior Surface. Fig.2 Posterior Surface Fig.3Cut Section**

## Distal

The distal end of the tibia also **widens** to help with weight bearing. On the medial side there is a bony projection continuing inferiorly– this is called the **medial malleolus**. Medial malleolus articulates with the tarsal bones to form

part of the ankle joint. Tibialis posterior muscle attaches to the groove of the posterior surface of the tibia, .Laterally, on the distal end, there is a notch, where the fibula is bound to the tibia. It is known as the **fibular notch**.

### **Compartments of leg**

**Compartments:** The leg is divided into four osseo fascial compartments by Interosseous membrane of the leg , Transverse intramuscular septum, Anterior intramuscular (crural) septum

#### **Anterior compartment:**

Muscular-Tibialis anterior , Extensor digitorum longus Extensor hallucis longus, Peroneus tertius, Neurovascular-Deep peroneal nerve, Ant.tibial artery and vein

#### **Lateral compartment**

Muscular- Peroneus brevis, Peroneus long us ,Neurovascular-Superficial peroneal nerve

#### **Superficial posterior compartment**

Muscular-Gastrocnemius muscle, Plantaris, Soleus muscle ,Neurovascular-Sural nerve

#### **Deep posterior compartment**

Muscular-Tibialis posterior, Flexor digitorum longus , Flexor hallucis longus, Popliteus ,Neurovascular-Tibial nerve, Posterior tibial artery and vein The anterior compartment muscles Collectively they act to **dorsiflex** and **invert** the foot at the ankle joint. The EHL and EDL will extend the toes. The muscles in this compartment are innervated by the **deep peroneal nerve** (L4-L5), and blood supply is provide by anterior tibial artery

### **Muscles in the posterior compartment of the leg**

The posterior compartment of the leg contains seven muscles, it has organized in two layers, Superficial and deep. Fascia which separate the layers the compartment presents in the posterior aspect of leg, All the muscles in this area of posterior leg act to plantarflex and invert the foot. They are innervated by the posterior tibial nerve, a terminal branch of the sciatic nerve.

### **Lateral compartment**

There are two muscles in the lateral compartment of the leg; **eversion** is the common anatomical function of the muscles. Only a few degrees of eversion is possible. The work of these muscles is to **fix** the medial margin of the foot during running, and preventing **excessive inversion**.

### **Classification of open tibial fractures**

Evaluation is usually possible Only at the end of debridement.

**Gustilo–Anderson classification :Table :1**

Type	Wound	Level of Contamination	Soft Tissue Injury	Bone Injury
I	<1 cm	Clean	Minimal	Minimal Comminution
II	>1 cm- <10cm	Moderate	Without extensive /skin flaps/avulsions	Moderate comminution
III				
A	Usually >10 cm	High	Extensive but coverage of bone possible	Segmental/severely comminuted even wound with 1cm size
B	Usually >10 cm	High	Extensive but coverage of bone not possible Periosteal stripping	Moderate to severe comminution
C	Usually >10 cm	High	Very severe loss of coverage plus vascular injury requiring repair; may require soft tissue reconstructive surgery	Moderate to severe comminution



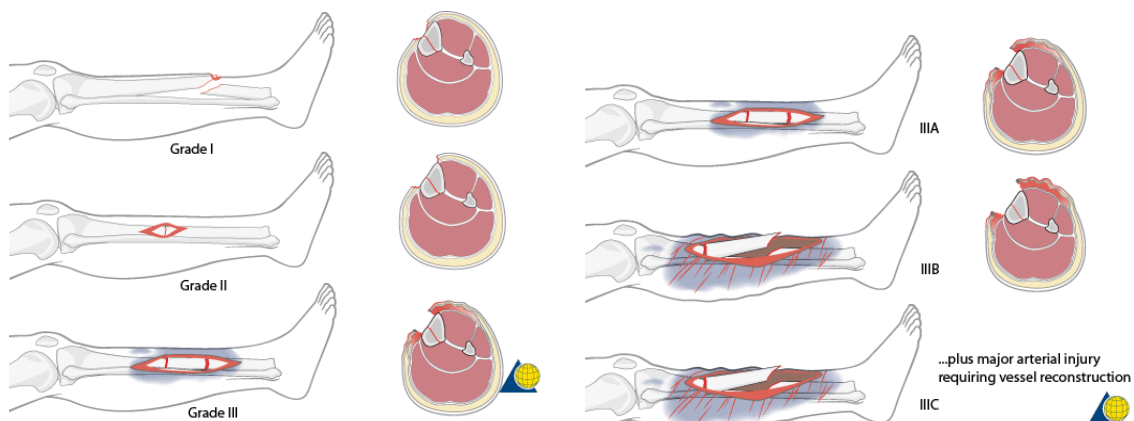

## **TSCHERNE CLASSIFICATION OF OPEN SOFT-TISSUE INJURIES**

### **Grade I**

Skin is lacerated by a bone fragment from the inside.

- ❖ No or minimal contusion of the skin,
- ❖ Simple fractures are the result of indirect trauma

### **Grade II**

- ❖ Skin laceration with a circumferential
- ❖ Skin or soft-tissue contusion
- ❖ Moderate contamination.
- ❖ Direct trauma .

### **Grade III:**

- ❖ Extensive soft tissue damage,
- ❖ Major vessel and/ or nerve injury.
- ❖ Severe bone comminution belongs in this group.
- ❖ Farming accidents, high-velocity gunshot wounds,
- ❖ Compartment syndrome

### **Grade IV**

- ❖ Subtotal and total amputations.
- ❖ Subtotal amputations are defined



## AO CLASSIFICATION OF OPEN TIBIAL FRACTURES

### AO soft-tissue classification: Table -2

<b>Open skin lesions (IO)</b>	
IO 1	Skin breakage from inside out
IO 2	Skin breakage from outside in < 5 cm, Contused edges
IO 3	Skin breakage from outside in > 5 cm, Increased contusion, devitalized edges
IO 4	Considerable, Full-thickness contusion, Abrasion, Extensive Open degloving, Skin loss
IO 5	Extensive degloving



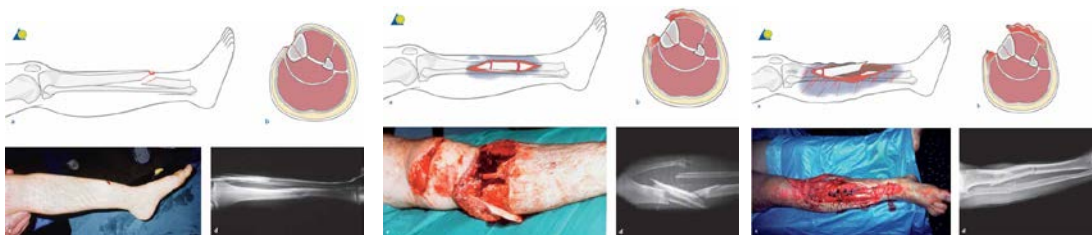

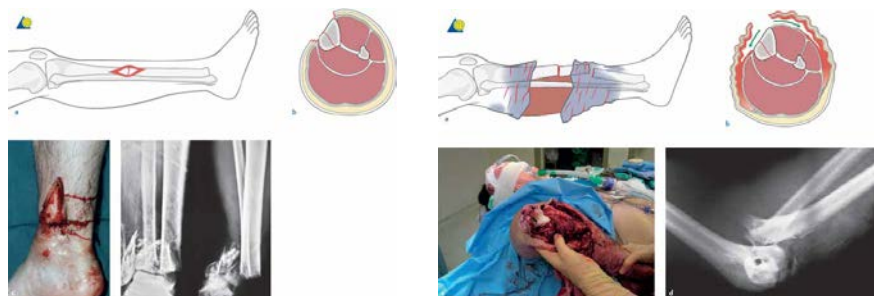

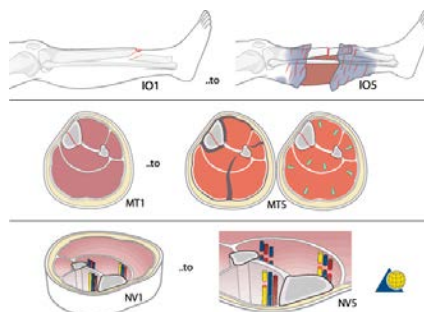

## Muscle involvement



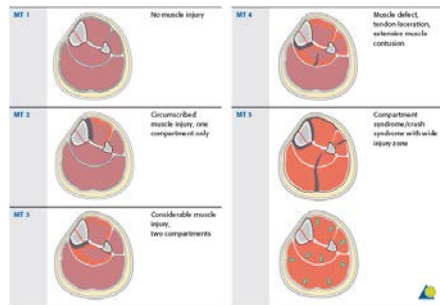

## Neurovascular



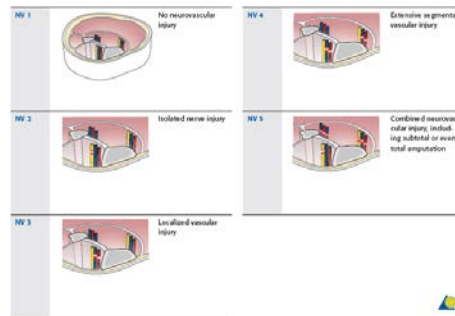

### Ganga Hospital Open Injury Severity Score: Table -3

A high sensitivity and specificity for salvage in type IIIB injuries and which can predict clinical outcome

Covering structures: skin and		Skeletal structures: bone and joints	
Wounds without skin loss		Transverse/oblique fracture/butterfly	
Not over the fracture	1	Fragment <50% Circumference	1
Exposing the fracture	2	Large butterfly fragment >50% circumference	2
Wounds with skin loss		Comminution/segmental fractures without bone loss	3
Not over the fracture	3	Bone loss <4 cm	4
Over the fracture	4	Bone loss >4 cm	5
Circumferential wound with skin loss	5		

<b>Functional tissues: musculo tendinous (MT) <i>And nerve units</i></b>	
Partial injury to MT unit	1
Complete but repairable injury to MT units	2
Irreparable injury to MT units/partial compartment/complete injury to posterior tibial nerve	3
Loss of one compartment of MT units	4
Loss of two or more compartments/subtotal amputation	5
Comorbid conditions: add 2 points for each Condition present	
Injury–debridement interval >12 hours	
Sewage or organic contamination/farmyard injuries	
Age >65 years	
Drug-dependent diabetes mellitus/cardiorespiratory	
Diseases leading to increased anaesthetic risk	
Polytrauma involving chest or abdomen with injury	
Severity score>25	
Fat embolism,Hypotension with systolic blood pressure <90 mmhg At presentation	
Another major injury to the same limb/compartment syndrome	

**Outcome: Table -4**

<b>Total scores:</b>	
Group 1	Scored less than 5;
Group II	6–10;
Group III	11–15:
Group IV	16 or more

Group IV group III - underwent amputation.

A threshold score of 14 -high sensitivity and specificity to predict amputation.

The score have better predictive rates than the Mangled Extremity Severity Score (MESS) for predicting amputation,

**Table-5. AO Classification of Diaphyseal Fracture**

**Proximal Fracture**

**41-A EXTRAARTICULAR FRACTUE**

**41A1 AVULSION**



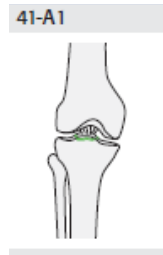

**41A2 METAPHYSEAL SIMPLE**



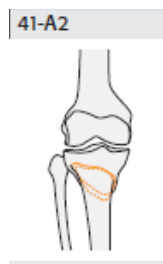

**41A3 METAPHYSEAL MULTIFRAGMENTARY**



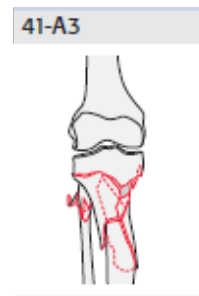

**41B PARTIAL ARTICULAR FRACTURE**

**41B1 PURE SPLIT**



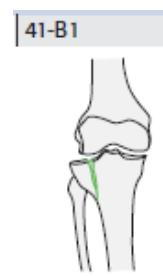

**41B2 PURE DEPRESSION**



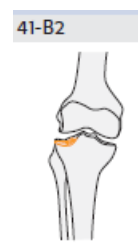

41B3 SPLIT DEPRESSION



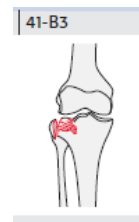

41C COMPLETE ARTICULAR FRACTURE

41C1 ARTICULAR SIMPLE METAPHYSEAL SIMPLE



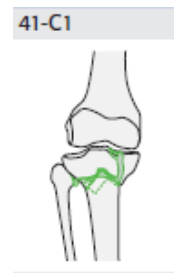

41C2 ARTICULAR SIMPLE, METAPHYSEAL

MULTIFRAGMENTARY



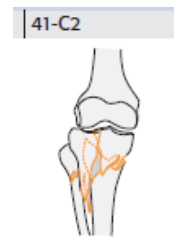

41C3 ARTICULAR MULTIFRAGMENTARY



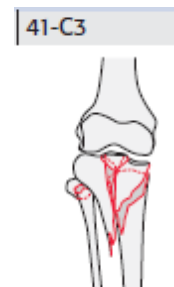

DIAPHYSEAL FRACTURE

42A SIMPLE FRACTURE

42A1 SPIRAL



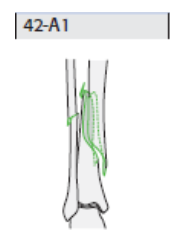

42A2 OBLIQUE



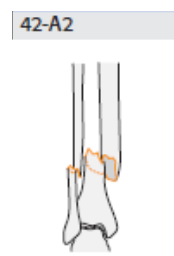

42A3 TRANSVERSE

42-A3



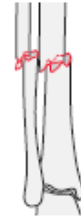

42B WEDGEFRACTURE

42-B1



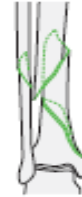

42B1 SPIRAL

42-B2



42B2 BENDING

42-B3



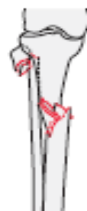

42B3 FRAGMENTED

42-C1



42C COMPLEX FRACTURE

42C1 SPIRAL

42-C2



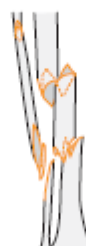

42C2 SEGMENTED

42C3 IRREGULAR



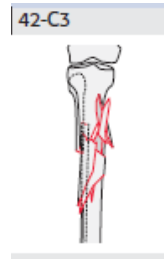

## DISTAL FRACTURE

43A EXTRAARTICULAR#



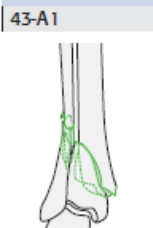

43A1 SIMPLE

43A2 WEDGE



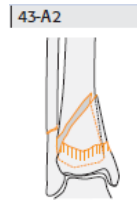

43A3 COMPLEX



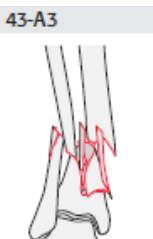

43B PARTIAL ARTICULAR FRACTURE



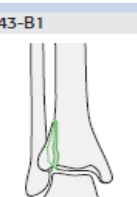

43B1 PURE SPLIT

43B2 SPLIT DEPRESSION





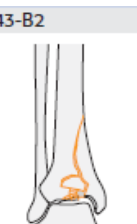

43B3 MULTIFRAGMENTARY DEPRESSION

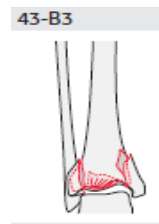

COMPLETE ARTICULAR#

43C1 ARTICULAR SIMPLE ,METAPHYSEAL SIMPLE



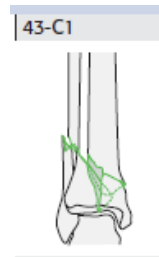

43C2 ARTICULAR SIMPLE,METAPHYSEAL



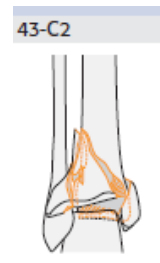

43C3 ARTICULAR MULTIFRAGMENTARY



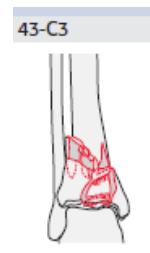

**Table 6. Winquist and Hansen classification**

This is based on fracture comminution ,it was used before for routine placement of statically locked IM nail,used for classify the communiton in open tibial fracture.

Winquist and Hansen classification	
Type 1	Minimal or no comminution
Type 2	Cortices of both fragments at least 50% intact
Type 3	50% to 100% cortical comminution
Type 4	Circumferential comminution with no cortical contact

**Table 7. The most common wire and pintract infections are classified by dahl et al.**

**Dahl et al classification**

GRADE	CHARACTER	TREATMENT
<b>GRADE 0</b>	Pin site is normal other than marginal erythema	Weekly pin care
<b>GRADE I</b>	Marginal inflammation	Daily pin care
<b>GRADE II</b>	Inflamed pin site with serous discharge	Daily pin care with antibiotics
<b>GRADE III</b>	Inflamed pin site with purulent discharge	Daily pin care with antibiotics
<b>GRADE IV</b>	Osteolysis of near and far cortex	Pin removal with irrigation and antibiotics and care
<b>GRADE V</b>	Osteolysis of near and far cortex with sequestrum	Pin removal with irrigation and antibiotics and care with stabilize the construct

**Table 8. Checketts and Otterburn's grading system**

<b>Grades Characteristics</b>	<b>Infection</b>	<b>Treatment</b>
Grade-I	Slight discharge Improved pin site care,Redness around the pins	
Grade-II	Redness of the surrounding skin Improved pin site care, Pain and tenderness in the soft tissue, Discharge of pus.	Oral antibiotics
Grade-III	Similar To Grade-II Affected pin or pins resisted and external Fail to improve with intensive local fixation can be continued.	Treatment and antibiotics.
Grade-IV	Severe soft tissue involvement External fixation must be abandoned.Affecting more than one pin, Associated loosening of the pin	Daily pin care with antibiotics
Grade-V	Clinical appearance same as grade-iv External fixation must be abandoned, Bone involvement,Radiographs show osteomyelitis	Pin removal with irrigation and antibiotics and care
Grade VI	Sequestrumformation within the bone Curettage of the pin tract,A persistent sinus develops	Pin removal with irrigation and antibiotics and care with stabilize the construct

Grade I- III = Minor infections. Grade IV- VI = Major infections

# ***MATERIALS AND METHODS***

## **MATERIALS AND METHODS**

### **Purpose of the study**

- 1) To Analyze the functional outcome following fixation in open tibial fracture using Ilizarov ring fixator
- 2) To Study the influence of associated injuries in deciding the timing of definitive fixation.

**Data collection and methods:** collection of data as per the proforma with consent from the patients admitted in the Orthopaedic department, Govt.Royapettah hospital ,Kilpauk medical college , Chennai.

### **Inclusion criteria**

- Patients in the age group of above 18 years
- Both male and female patients
- Patients with compound fractures of tibia
- Poly trauma patients with compound fractures of tibia
- Associated with neuro vascular injuries
- All grade of gustilo anderson classification (1 to 3c)
- Compound fractures of tibia < 7days
- Associated head injury
- All pattern of fractures of tibia

### **Exclusion criteria**

- Age less than 18 years
- Pathological fractures

- Compound fracture >7 days
- Crush injuries
- Associated with Compartment syndrome

## **Methodology**

All the trauma patient in the government Royapetth hospital AB casualty will be immediately initiated on ATLS protocol by using this airway, breathing, circulation are restored and maintained. In the emergency room blood pressure, pulse rate and oxygen saturation (spo2) are serially monitored. Once the patient is stabilized thermodynamically search for any other injuries are present

Once patient is stabilized in emergency room the shifted to radiographs and appropriate xrays are taken, entire knee and leg with ankle joint are imaged with xrays. Those patients are diagnosed of having fracture tibia with open injuries in the leg were immediately splinted with Above knee slab and proper dressing applied for the open wound,

The basic investigations like complete blood count, renal function test, chest xray, ECG were done immediately. If any derangement in the hemodynamic status blood transfusion arrangement were made.

All open injuries were initially managed by giving through wound debridement in the emergency theatre, appropriate and prophylactic antibiotics were given before and after surgery. Tetanus toxoid vaccine was started. Depending upon the status of the wound and level of contamination, size of the wound external fixator were applied as a temporary fixation.

In patients undergoing external fixator as a temporary fixation were converted to definitive fixation with ilizarov ring fixator with 5 days of injury, after application of ilizarov ring fixator, soft tissue cover was flap cover effectively given with flap cover or split skin graft.

In all Patients with open tibial fractures are categorized in to

- 1) Stable
- 2) borderline
- 3) unstable
- 4) in extremis

In all the stable and borderline patients who become stable after resuscitation were classified according to the Gustilo Anderson classification for open injuries and their extremities splinted and temporary fixation was done

In all patients who are unstable and extremis patients the life threatening injuries managed immediately with damage control orthopaedics and managed in ICU care until they become stable. In our study we only opted the patients who has been undergone ilizarov ring fixator as definitive fixation for open tibial fractures with in 5 days of injuries

The management plan for given patients was made according to the size of the wound, grade of open fracture, fracture pattern and location of fracture and the associated injuries

Once patients was stabilized with ilizarov ring fixator as definitive management, the patient was subjected for knee and ankle mobilization, weight bearing with walker according to associated injuries and condition of the patient.

Serial follow up was made with AP and Lateral view x-rays were taken at 4 weeks ,6 weeks,3 months,6 months and one year for to know the bone union and functional outcome of patients were analyzed using tuckers criteria

Total of twenty eight patients were included in our study out of those patients we lost follow up of two patients and one patient undergone fixator removal during course of treatment because of poor compliance of patient and they were excluded from our study

Final study encompasses of 25 patients with open tibial fractures who were classified according to the Gustilo Anderson classification . All the stable patients and polytrauma patients undergoing emergency procedures and Damage control Orthopaedics were analysed with standard parameters as follows and taken up for definitive fixation once they satisfy all the criteria as follows,

- ❖ Stable hemodynamics ( systolic b.p. > 100 mm hg diastolic b.p>70mmhg)
- ❖ Stable oxygen saturation at room temperature (spo2 92% ) (
- ❖ Temperature should not be less than 32 degree c (t)
- ❖ No requirement of inotropic support
- ❖ Urine output - > 1 ml /kg/hr (Bag monitoring/ i/o char
- ❖ Requirement of fluids ( should not exceed 3l or 5 units of blood/24 hrs period (i Bg an No coagulation disturbances (normal bt/ct/platelet count> 1 lakh /cu.mm) ( co H)



## **Implants and instruments**

**External fixator:** External fixators are emergency and temporary stabilization device for open injuries and it is the valuable tool in damage control orthopaedics, in our study total number of emergency temporary external fixator was 15 cases out of 25 cases. external fixator was applied after through wound debridement, for distal most fracture of tibia we used t clamps .

**AO external fixator :** External fixator consist following implants which we used for our study

- 1) Ao clamp, 2) Ao rod, 3) 4.5 mm Schanz pin, 4) 5.5 mm Schanz pin, 5) tube to tube clamp 6) t clamps
- In our study all open tibial fractures are taken to emergency theatre under proper anesthesia through wound debridement done which was followed by external fixator application in sequential manner. We only used normal saline for wound debridement ,strictly avoided the hydrogen peroxide and beta dine to protect the soft tissue and bone damage from them. Daily saline soaked dressing was made for all patients until soft tissue reconstruction was made.

## **Ilizarov ring fixator**

The ilizarov ring fixator consist of various components:

- ❖ Rings and Arches, Ring Connections, Connectors
- ❖ Instrumentation: Wiretensioner, Wrenches, Wirebender, Wirecutter, drillbit, handdrill, Electrical drill,

## **Rings and arches**

The Ilizarov device is a circular external fixator the principal component is a ring with flat surface with multiple holes

### **Types of rings**

Half rings, Complete full rings, Five eight rings, Half rings with curved ends, Arches

**Half rings:** The ilizarov apparatus contains 12 sizes of half rings. it measured in its internal diameter in millimeters, generally used sizes for adult is 80, 100, 110, 120, 130, 140, 150, 160, 180, 200, 220, 240mm, for paediatric patient 80 to 140mm sizes are generally used. each hole diameter is 8mm and the distance between the holes 4mm in diameter

**Full rings:** Full rings are slightly lighter than half rings and it has six more holes which can be used for different purposes, such as introduction of a connected plate, a threaded rod or hinges. the full rings are difficult to remove if for some reason there is tissue swelling.

### **Five eight rings**

Five eight rings mainly used near knee and ankle,

- 1) Provide more place for two cross wires
- 2) Soft tissue damage cases it is used in the middle frame
- 3) My cutaneous flaps and large deep incisions as in compartment it is useful

### **Half rings with curved ends**

These the modification of 5/8 rings with ends are curved outwards ,its mainly used in deltoid region, it is not so strong as full rings but three point connection to the adjacent rings permits it to bear necessary loading stresses.

- 1) Open fractures of tibia and femur
- 2) Proximal and Distal Humerus – Preserve elbow and shoulder motion

### **Ring connections : Bolts, Nuts**

#### **Bolts:**

Three sizes of bolts are available for fixing the half rings each other and rods to ring.

- 1) 10mm: Connecting half Pins, Sockets, Bushings and rods
- 2) 16mm: Connecting plates and posts
- 3) 30mm: Connecting three or more parts produce gap between two parts

#### **Nuts:**

Three variants of nuts are available for different uses.

- A) 6mm thick nut is also known as full nut
- B) 5mm thick nut is also known as  $\frac{3}{4}$  nut
- C) 3mm thick nut is also known as  $\frac{1}{2}$  nut

#### **Connectors:**

Wires, Rods, Slotted cannulated rods, Telescoping rod with partially threaded shaft, Partially threaded rods, Graduated telescopic rod, Wires, Wire fixation bolts, Wire fixation buckles, Plates, Connecting plate with threaded end, Curved plate, Threaded sockets, Bushings, Support posts, Washers, Half hinges

## Wires:

Wires are the main part of the ilizarov apparatus, wire placement is the crucial step and determine the treatment and final results.

Despite its unimpressive appearance ilizarov used the kirschner wire .

Advantages of k wire:

- 1) K wire damage very little soft tissue and compact bone and bone marrow
- 2) Because of its elasticity it dampens the vibration and prevent the soft tissue and bone destruction
- 3) Minimum external contamination because of its small diameter
- 4) Easy to remove and penetration holes are very small

Types of wires used by ilizarov

- 1) K- wire with point bayonet tip

Mainly used in cortical bone

- 2) K- wire with trochar tip

Mainly used in cancellous bone

- 3) K- wire with bayonet tip with stopper

Mainly used to hold the displaced bone fragments



**Sizes:**

1.8mm      adult

1.5mm      children

All types of wires made in Length: 300mm,370mm,400mm

**Wire fixation bolts:**

Bolts are fixed to the K wires on the flat surfaces of rings, it is 6 mm diameter at the head and 18mm diameter at threaded leg. commonly two types are used

- 1)      Cannulated wire fixation bolt 2mm hole just below the bottom of head with this hole 0.5mm groove to accommodate K wire.
- 2)      Slotted wire fixation bolt

Have a slot on the side on the base of head

**Connecting rods:**

**Wire tensioner:** Russian manual method

Ilizarov wire tensioner, Dynamometer

**Patient positioning for Ilizarov ring fixator application**

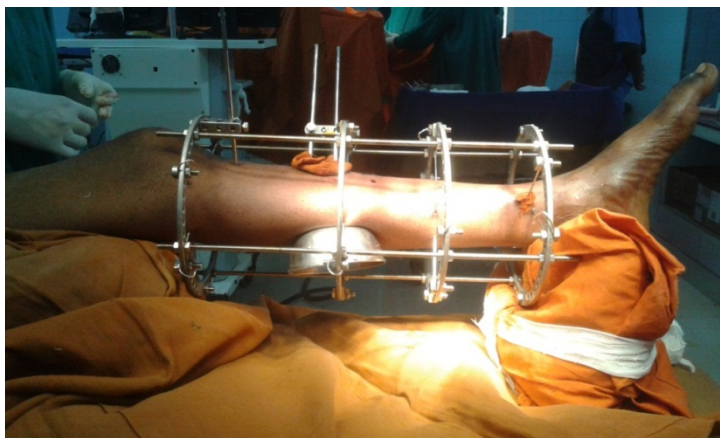

**Figure-4**

Patient was positioned in such a way that the other limb was just positioned over the table. Two pillows were used for this kind of limb position: one placed under the thigh and one under the heel. We designed a stand for the position of the limb for applying the Ilizarov ring fixator. Instead of pillows, it is more comfortable than the pillows. In the last 20 cases, we used those stands.



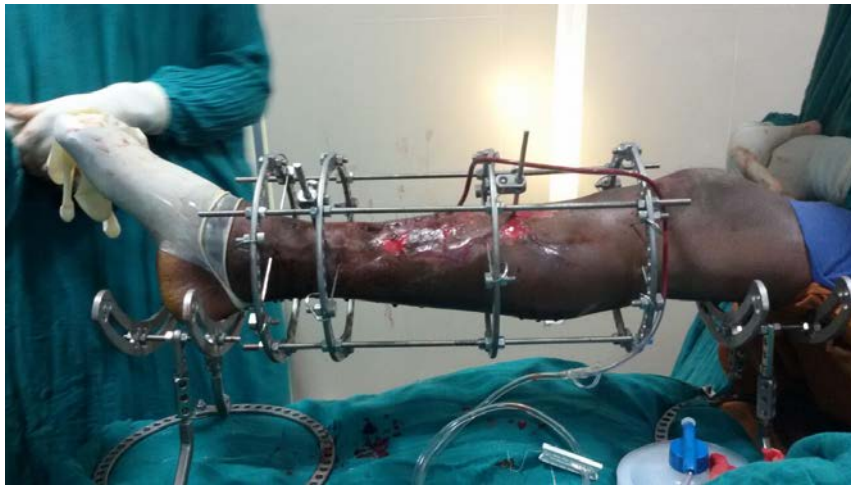

**Figure-5**

### **Biomechanics of Ilizarov method**

The biomechanics of Ilizarov are more or less based up on the biological law of the tissue genesis and growth which was discovered by Ilizarov.

#### **The first biological law is**

##### **Tension stress effect :**

**"slow and steady traction of tissues caused them to become metabolically activated, resulting in an increase in the proliferative and biosynthetic function."**

The tension stress effect permits the development and formation of new tissues when used in conjunction with the Ilizarov ring fixator attached to the

bone fragments.the gradual traction applied ,On living tissue creates stresses on living tissue,stress that stimulate the regeneration and growth of tissues structures.the generative process highly depend upon the adequacy of the local blood supply.the main principle force responsible for tissue genesis is neovascularization.

Early bone formation occurs by the intramembranous ossification and is located parallel to the force applied.

**From this second biological law arises:** The shape forming process acting upon bone tissue are dependent upon The magnitude of the applied load and adequacy of blood supply.the most important condition is preservation of local blood supply,the nutrient artery in the bone marrow which is the responsible for two third of cortical blood supply, one third of blood supply comes from periosteal arterioles.so preservation of both blood supply is crucial for regeneration.

The Ilizarov ring fixator different from other external fixator is

- 1) Careful approach
- 2) Attention to preservation of the frame application
- 3) Manipulation of the bone fragments
- 4) Blood less surgery
- 5) Facilitate to achieve good anatomical reduction without wide skin opening

The early mobilization of the patient can be initiated and limb function can be preserved with ilizarov ring fixator beside that activation of local blood

circulation ,axial loading on the limb fixed with the frame stimulates micro motion of the tensioned ilizarov wires .it seems puzzling thin wire which withhold enormous stress provided by the axial load on limb over a course of several months of treatment and it can also bear the distraction and compression forces without breaking and cut through the bone tissues.

The unique ilizarov ring fixator system produces a much lower axial stiffness and axial loading force, which distribute the load to all parts of the frame then do the uniplanar and biplanar fixators.

The optimal biomechanical characteristics for the bone stabilization achieved by these wire and ring combination of ilizaorv method. The wire is one of the main component of the fixator system which determine the treatment and final results by bone fragment alignment along with all the other necessary position of the fragment correction.

Half pin usage is contradicts the ilizarov principles of the stiffness and elasticity achieved through small diameter tensioned wires.

The tensioned wires are remarkably resistant and in addition they have enough elasticity so as to allow proper biological stimulus to bone healing. The restricted elasticity of the tensioned wires allows for cyclic micro motion at the fracture or osteotomy site. This was shown to activate the piezoelectric phenomena in the cells of bonemarrow, in compact bone, in the newly developed regenerate. This has been considered to be a stimulatory to bone healing, if the soft tissue are stimulated by elastic micromotion, the nerve impulse are activated, and help control the passage of electrically charged ions through the



cells activating their ion channels. because of tensioning effect of the wires, the bone is continuously loaded unlike a plate or any other type of internal fixation. this limited elasticity type has particular advantage. it generates more callus formation and maturation. Dr. Ilizarov considered this mechanism to be an analog to the mechanism of the fetal growth plate activity. the exact mechanism of existing micromotion –cellular development is not completely known.

The main and obligatory rule is that wire fixation to a ring must be properly and well tensioned that is the part of biomechanics of the Ilizarov method.

The strength of wire tensioning determines the quality of bone healing and bone regenerate development. Increased Ilizarov wire tensioning provides,

The suitable balance in the stability and flexibility of the construction of frame.

The exact strength of tensioning depends up on

- 1) Frame construction
- 2) Local bone condition
- 3) Functional wire loading

Over the long course of treatment only stable frame construct and tensioned wire can sustain the required loading force and perform the task.

### **Biomechanics for the fracture treatment**

Frame cannot be assembled in advance like in bone transport because the various fracture patterns and fragment displacement is so much diverse so preassembled frame construction is not suitable for all cases.

The Ilizarov circular ring fixator system application can be considered alternative to skeletal traction and application of cast. The cylindrical shape of the Ilizarov ring fixator system replicates the cylindrical shape of the tubular cortical bone, cylindrical shape of this fixator is very suitable for all necessary manipulation for the fixation and reduction of all bone fragments. Main difference of biomechanics in fracture treatment with the correction procedures consists of speed of fragments manipulation. Few cases straightaway stabilization and fracture reduction can be achieved but in some cases significant fragment displacement corrected by subsequently tensioning the off center wires.

#### **Advantages of Ilizarov Ring fixator for fracture management**

- 1) Anatomical reduction can be achieved
- 2) Stable fixation provided by applying multi planar directed wires
- 3) Correcting the deformity with olive wires
- 4) Early mobilization and weight bearing can be allowed
- 5) Easy approach to wound in compound fractures
- 6) Secondary corrections can be possible

# ***OBSERVATION AND ANALYSIS***

**Chart 1. Age and Sex Distribution**



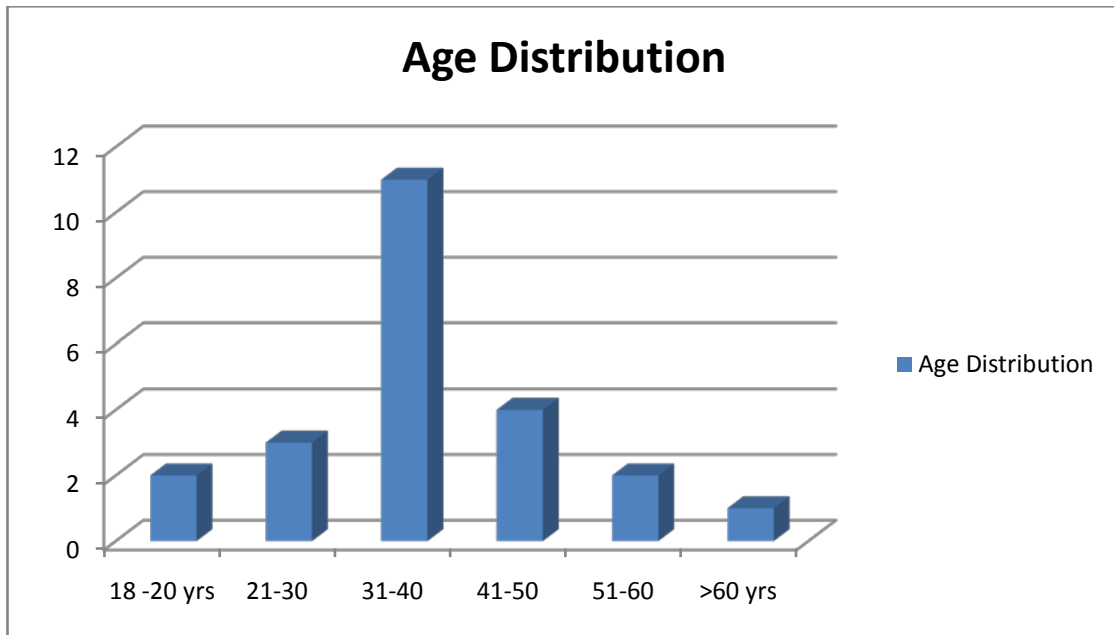

**Chart 2**



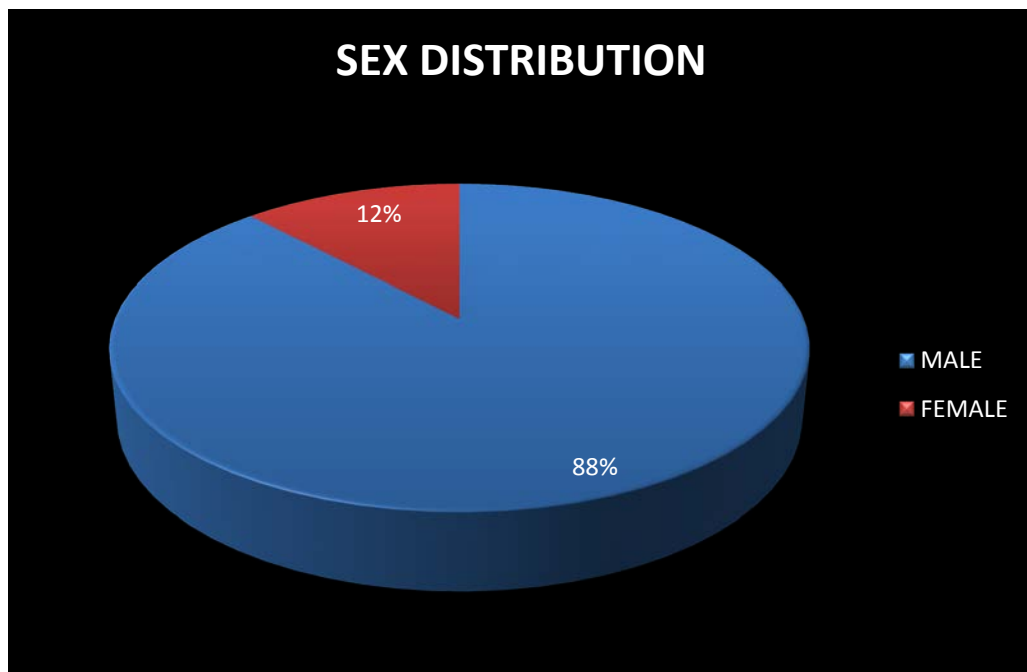

The study encompasses of patients in the age group between 20 and 60 years. Most of patients in the age group between 30 to 40 years, they fall in working group of population.

Most of the patient in our study is male, they are the main source of income for their families.

**Table .9 Age and sex distribution**

S.No	Age	Male	Female	Total	Percentage
1	18-20 YRS	2	0	2	9%
2	21-30 YRS	3	0	3	13%
3	31-40 YRS	12	1	13	48%
4	41-50 YRS	2	2	4	17%
5	51-60 YRS	2	0	2	9%
6	>60 YRS	1	0	1	4%
TOTAL				25	100 %

**Chart 3 Side of injury**

In our study total number of patients are 25, 18 patient had open tibial fracture on right side(72%) ,7 patient had open tibial fracture on left side(28%)



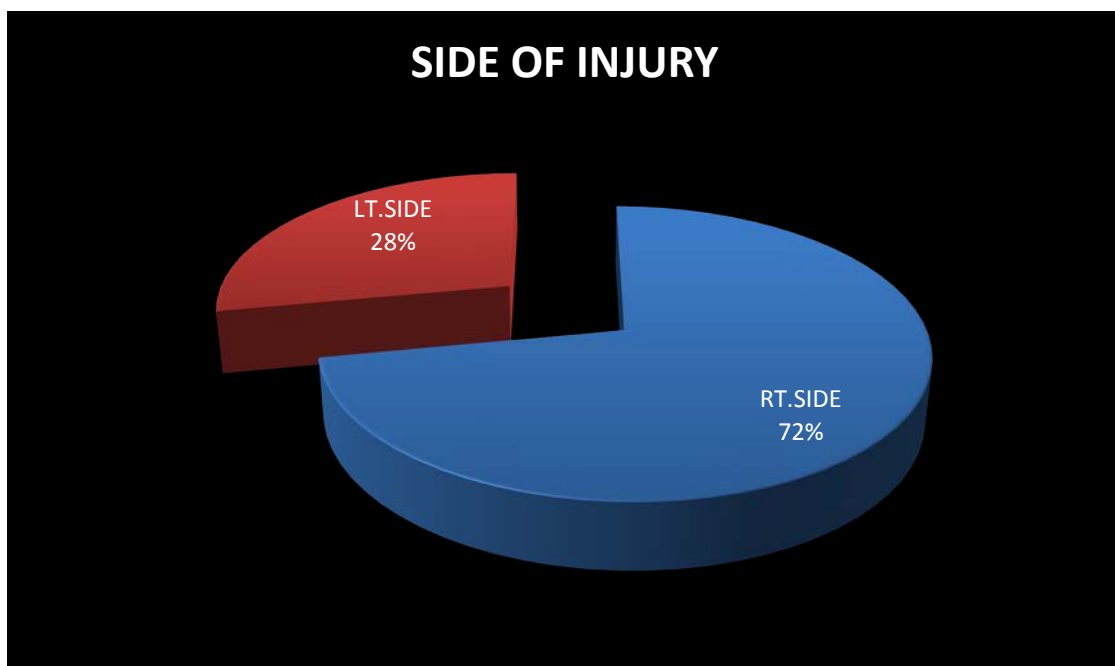

#### CHART.4 MODE OF INJURY

In our study we had thirteen patients who sustained open fracture of tibia due to high velocity trauma with two wheeler collision. Eight patients were fractured due to hit by a two wheeler or four wheeler in which the patient was a pedestrian. Two patients' sustained open tibial fractures due to four wheeler accidents and two patients had fracture due to fall from height.



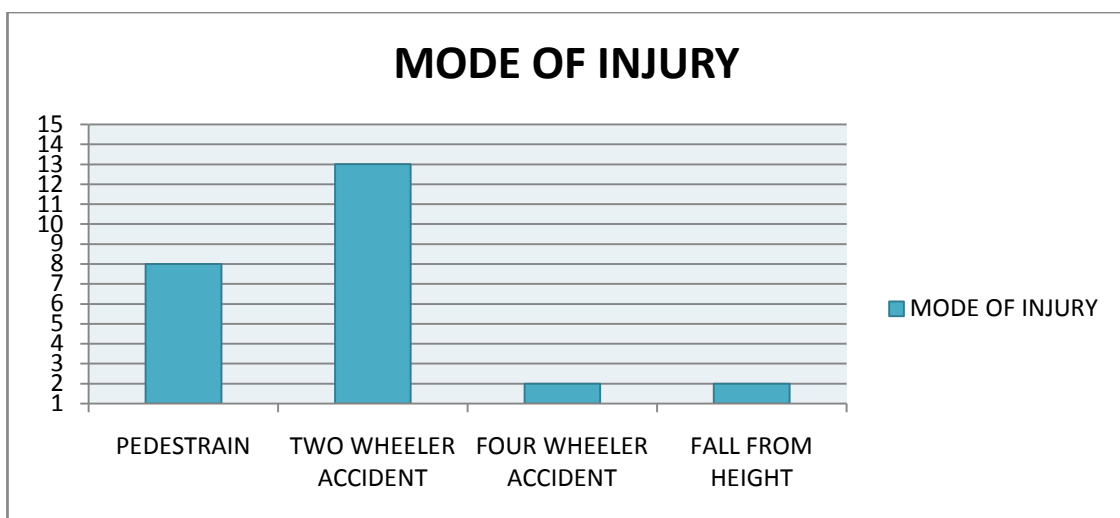

In our study majority of the patient had open tibial fracture because of two wheeler accidents

**Table 10. Distribution of types of fracture**

TYPES	COMPOUND
ISOLATED TIBIA	3
BOTH BONE	22
TOTAL	25

Out of 25 cases considered in the study, 22 cases had both bone fracture with compounding, 3 cases only tibia was fractured with compounding, we followed Gustilo-Anderson classification system for compounding fractures,.

These compound injuries range from grade 1 compound to grade 3B injuries. We have not encountered patient with grade 3C compound injuries in our study.

#### **Chart 5. Distribution chart open tibial fractures**

In our study we 13 cases were GRADE IIIA compound fractures and 5 cases were GRADE III B and 6 cases were GRADE II, only 1 case was GRADE I compound fracture.



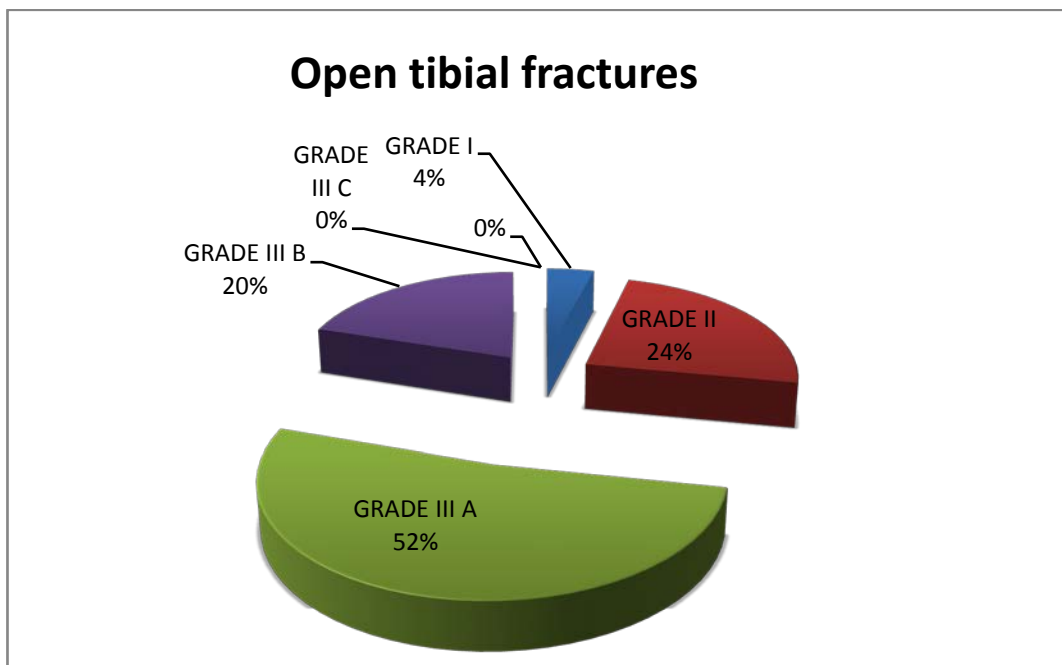

Out of 25 open tibial fractures in 3 cases only the tibia was fractured and fibula was intact.

**Chart 6. Distribution chart Isolated open tibial fractures**



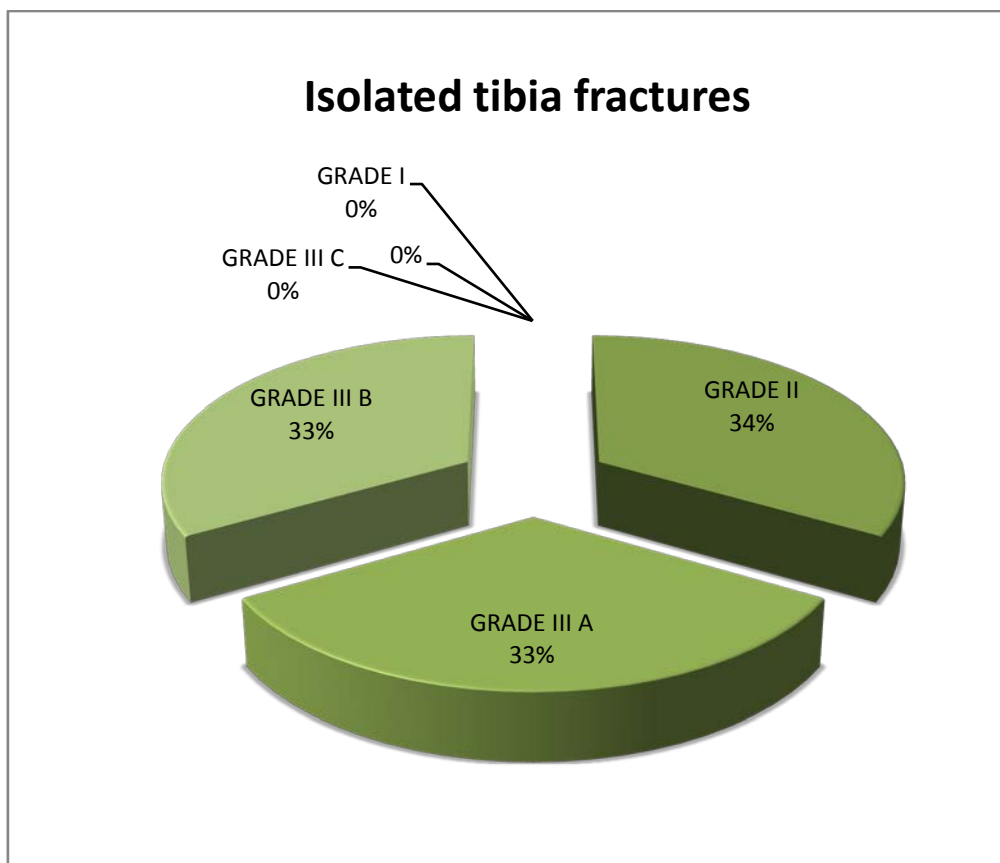

**Chart 7. Tibia fractures – intra-articular and extra-articular Distribution**



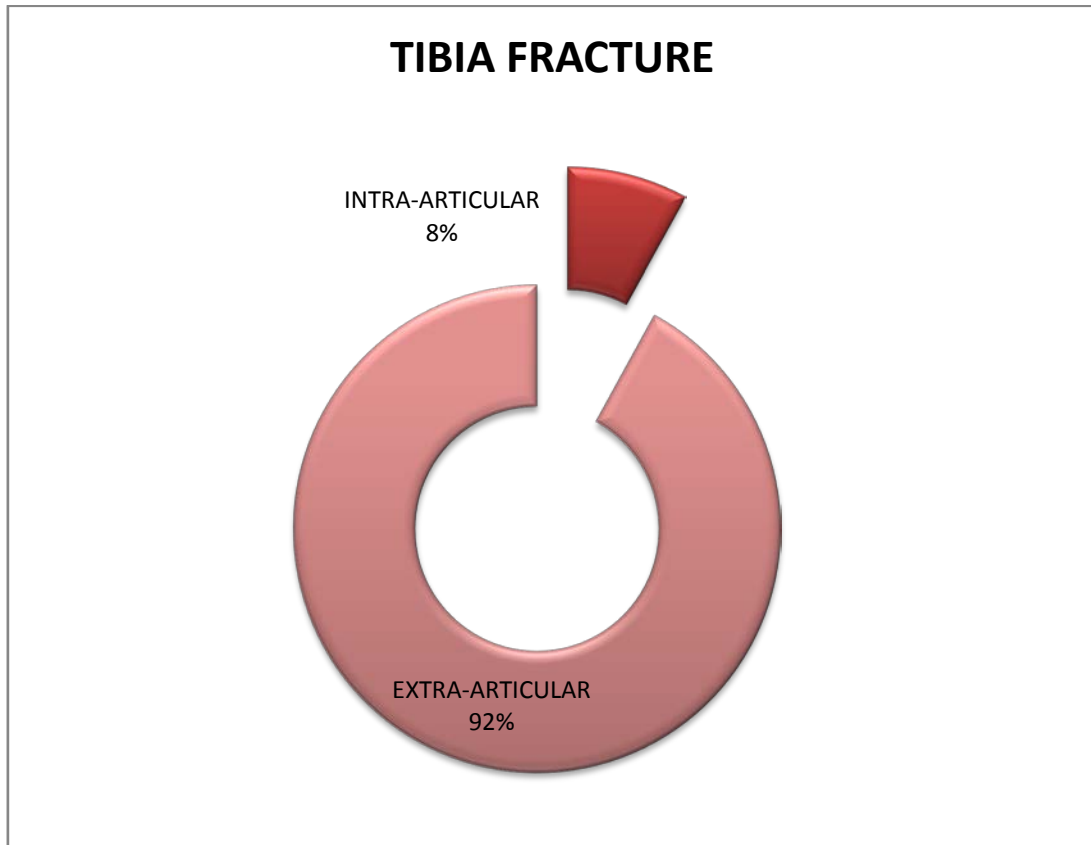

Among 25 Cases of open tibial fractures, 2 cases were intra-articular fractures accounting for 8% of open tibia fractures. 23 cases were extra-articular fractures accounting for 92% of open tibial fractures.

**Chart 9. Site of open tibial fractures**



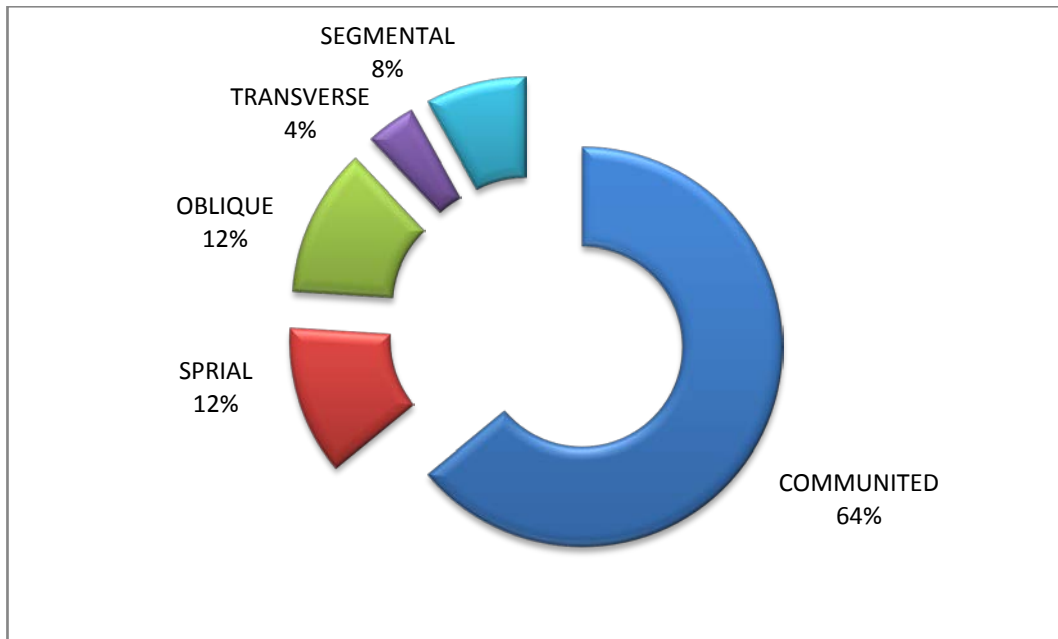

Various pattern of tibial fractures we encountered in our study, majority of cases we encountered with severe communitation it account for 16 cases (64%) 2 cases were segmental pattern ,1 transverse fracture and 3 oblique and 3 spiral type of fractures we encountered in our case studies

**Chart 10. Site of open Tibial Fracture**



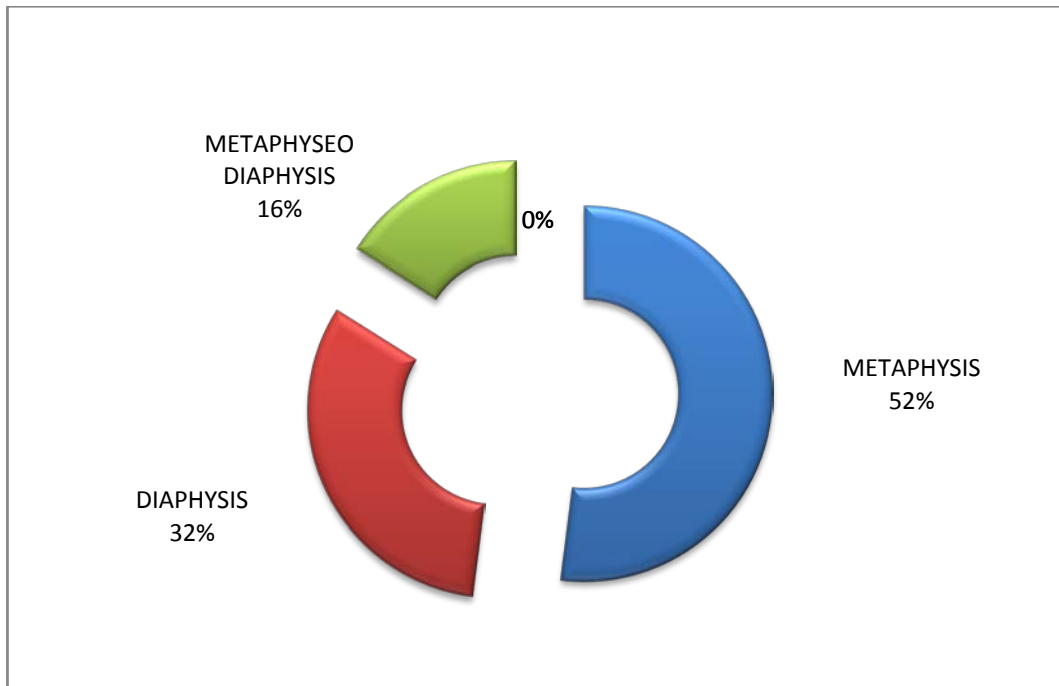

Among 25 cases of open tibial fractures , 8 cases were confined to diaphyseal region (22%), 13 cases were confined to metaphyseal region and 4 were metaphyseodiaphyseal fractures (78%)

**Chart 11. AO Classification**



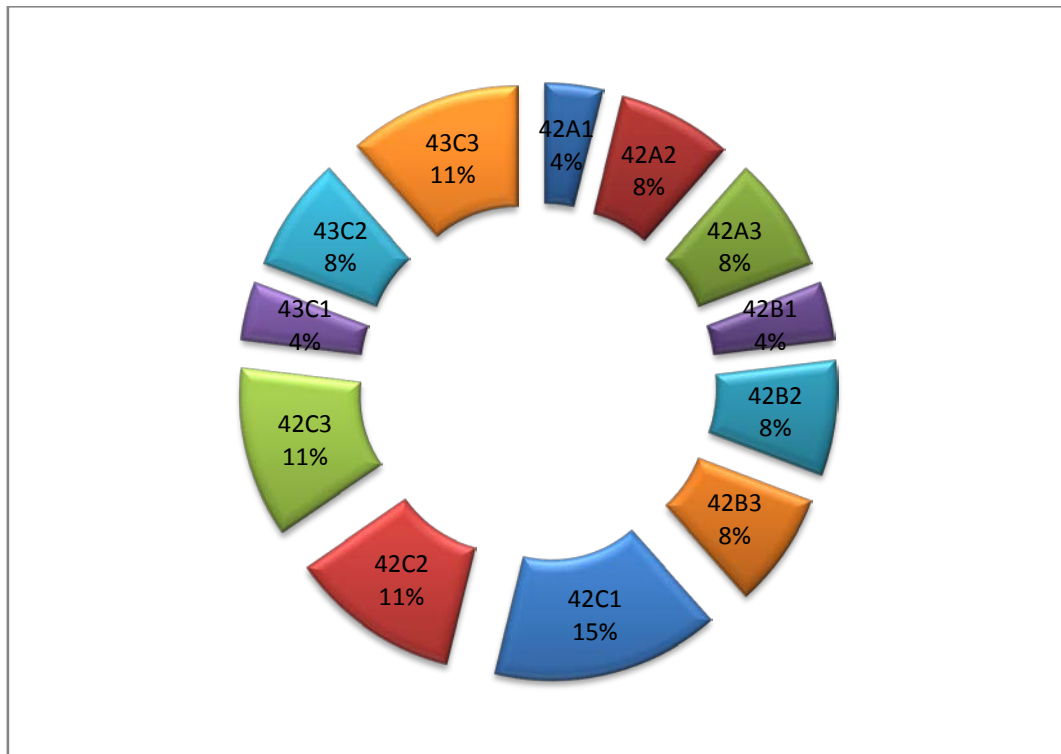

Among 25 cases in our study various type of open tibial fractures are present in that most of the cases are fall on 42C1 type of fractures in AO classification

**Chart 12. Type of Fixation**



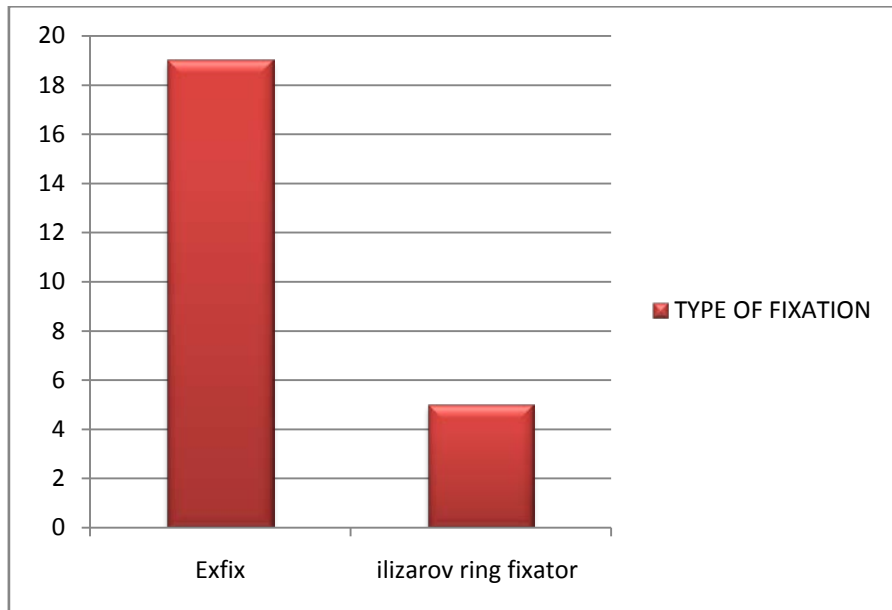

Among 25 Open tibial fracture cases, 19 cases were managed initially with external fixators, 6 cases were directly managed with ilizarov ring fixator. In the external fixation category 2 cases we applied knee spanning exfix and other cases are managed with tibial exfix. External fixator is only for temporary fixation. All the cases have been converted to ilizarov ring fixator only patient assessed..

**Chart 13. Ilizarov Ring Fixator**



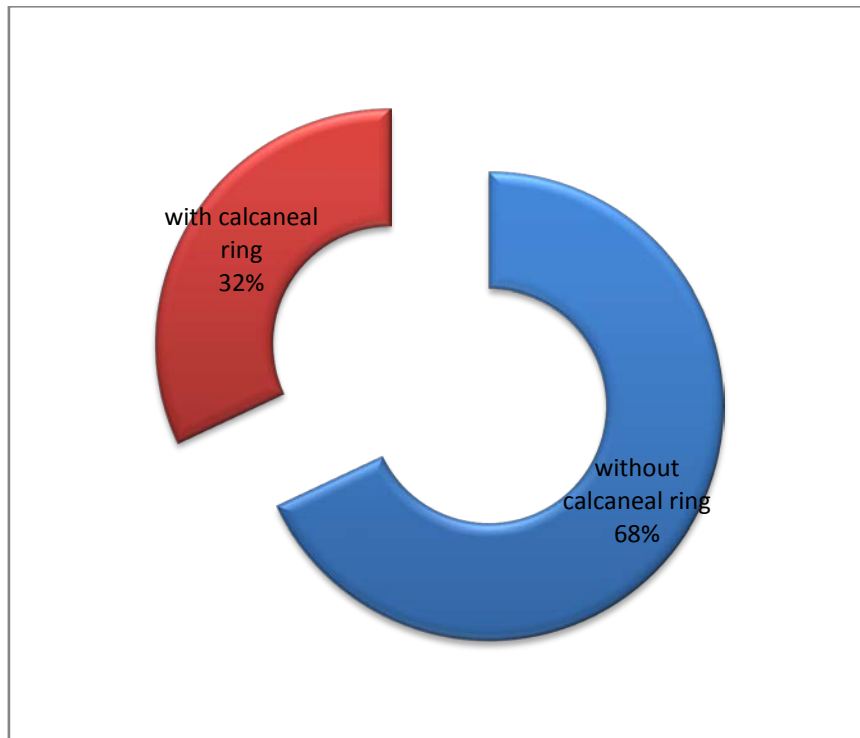

In our study most of the distal tibial fractures with articular involvement calcaneal ring was applied, few distal fracture where more than one ring can't be applied we added calcaneal ring for stable construct. in our study among 25 cases we applied for 8 cases.

**Chart 14. Wound Debridement**



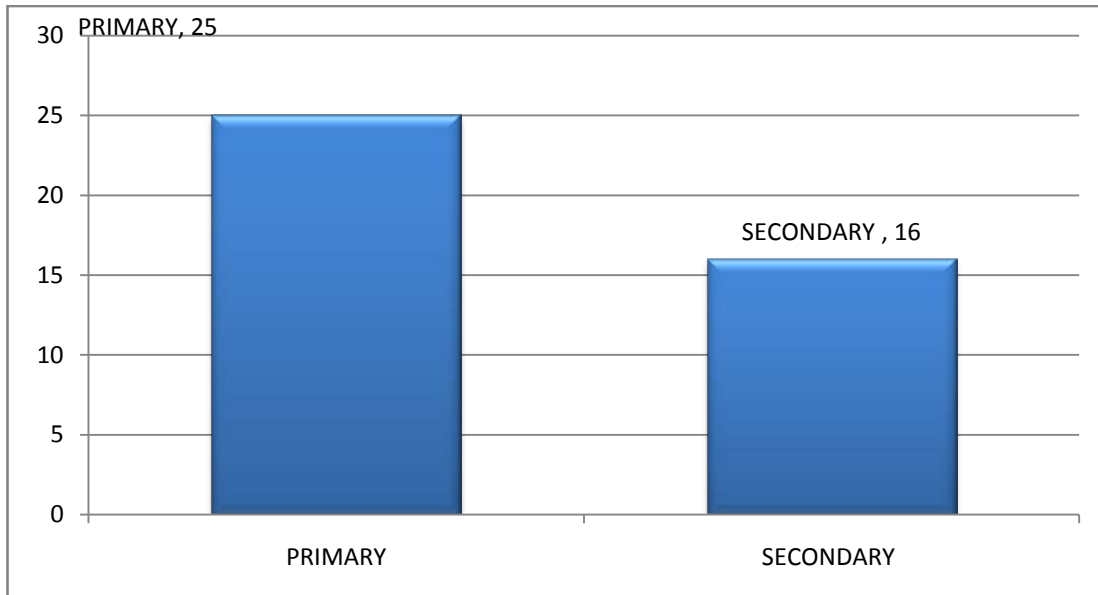

In our study we have done through wound debridement in all cases on the day of admission in emergency operation theater. Most the cases we applied external fixator system, few cases we have done only wound debridement and primary closure those cases are directly managed with definitive fixation by ilizarov ring fixator

Among 25 open tibialfractures,16 cases under went secondary wound debridement on the day of application of ilizarov ring fixator .

**Table 11. Day of Definitive Fixation**

<b>S.No</b>	<b>Timing of fixation</b>	<b>Number of cases</b>
<b>1</b>	Within 2 days of injury	<b>5</b>
<b>2</b>	3 day after injury	<b>12</b>
<b>3</b>	4 day after injury	<b>3</b>
<b>4</b>	5 day after injury	<b>5</b>
	Total	<b>25</b>

Once the patient has been initially stabilized ,classified and assessed ,the definitive fixation was done depending upon the fracture type. All the open tibial fractures in our studies are fixed with ilizarov ring fixator with 5 days of injury

**Table 12. Associated Injuries**

<b>S.No</b>	<b>Fracture</b>	<b>Number of cases</b>	<b>Management</b>
1 1	Contralateral Lower Limb:	1	Closed IMIL nailing
	Contralateral femur fracture		
	Contralateral tibia fracture	1	Closed IMIL nailing
2 2	Contralateral upper limb:	2	Ligamentotaxis using wrist spanning exfix
	Distal radius fracture		
	Ipsilateral upper limb:		



3	# Both Bone Forearm	1	ORIF with PO
	Distal humerus fracture	1	ORIF with PO
	Metacarpal fracture 2 <sup>nd</sup> ,3 <sup>rd</sup>	1	K wire fixation
	Clavicle fracture	2	Conservative – 1 ORIF with PO -1
4	Ipsilateral lower limb:	2	Conservative - 1
	Calcaneal fracture		
	Bimalleolar fracture ankle	1	ORIF with PO for fibula CRIF with malleolar Screw fixation for Medial malleolus
		12	
	<b>TOTAL</b>	12	

In our study we had 15 cases associated with other bone fractures ,associated fractures are fixed once open tibial fracture is fixed with ilizarov ring fixator

**Table Post Operative Complications**

<b>S.No</b>	<b>Complications</b>	<b>Number of cases</b>
<b>1</b>	<b>PinsiteInfection</b>	<b>10</b>
<b>2</b>	<b>Delayed union</b>	<b>4</b>
<b>3</b>	<b>Non – union</b>	<b>Nil</b>
<b>4</b>	<b>Malunion</b>	<b>1</b>
<b>5</b>	<b>Shortening</b>	<b>2</b>
<b>6</b>	<b>Ankle stiffness</b>	<b>1</b>
<b>7</b>	<b>Knee stiffness</b>	<b>3</b>
<b>8</b>	<b>Equinus</b>	<b>1</b>
<b>9</b>	<b>Deep venous thrombosis</b>	<b>Nil</b>
	<b>Total</b>	<b>22</b>

Among 25 cases in our study 10 cases had pin site infection,4 cases with delayed union and 1 case with non-union , in 1 case with Malunion occurred. We have not encountered fat embolism and DVT in our study.

**Chart 15. Pinsite Infection –Dahl Et Al**



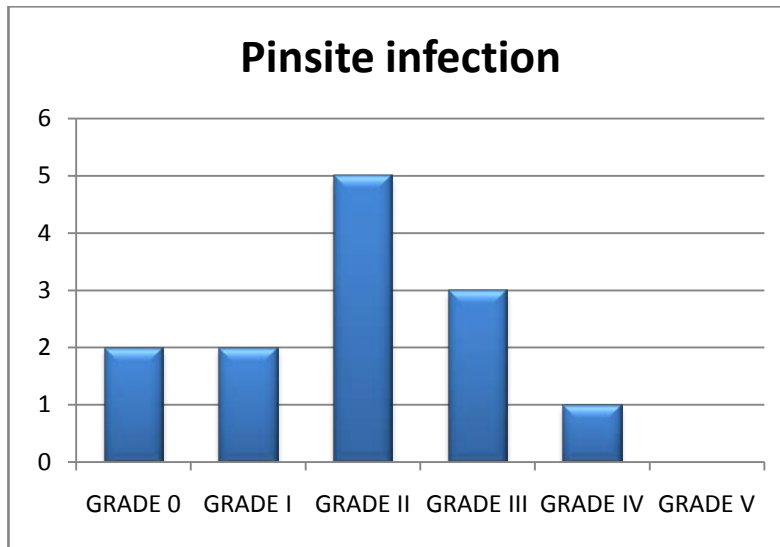

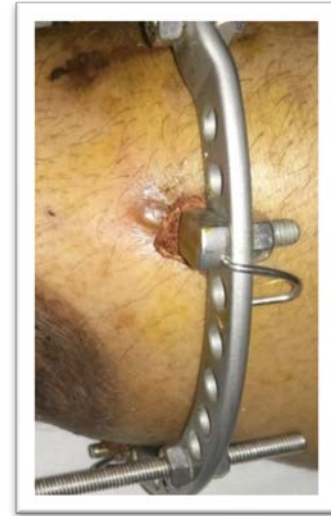

Grade 0 has been managed with weekly pin care was advised

Grade I has been managed with frequent pin care ,it consist daily cleansing with mild soap ,half strength hydrogen peroxide and normal saline,

Grade II,III has been managed with antibiotics and daily pin site care

Grade IV has been managed by offending pin was removed immediately ,local soft tissue was debrided with peroxide and astringent irrigation was done, until the radiolucency appear on the plain radiograph pin site care was continued.

We haven't encountered Grade V pin site infection in our study.

**Table no.14. Delayed Union**

<b>S .No</b>	<b>Segment of the bone</b>	<b>Management</b>
1	Metaphysis	Bone marrow injection
2	Diaphysis	Bone grafting
3	Diaphysis	Bone grafting
4	Diaphysis	Enbloc resection and bone transport
5	Diaphysis	Bone marrow injection

Out of 25 cases of open tibial fractures we encountered delay union in 5 cases. 2 cases were managed with bone marrow injection on 3<sup>rd</sup> month, 2 cases were managed with bone graft on 3<sup>rd</sup> month. In one case we have removed the devitalized bone fragments and sclerotic fragments. corticotomy and bone transport done, length was achieved. Delay union most often occurred in the diaphysis segment .

### **Non union**

We didn't encountered any nonunion in our study.

### **Malunion**

Malunion occurred in one metaphyseal fractures of tibia treated with plating and one metaphyseal fracture of femur treated with plating. No specific intervention was done in these patients.

**Table No.15. Shortening**

<b>S .No</b>	<b>Shortening</b>	<b>No.of cases</b>	<b>Management</b>
1	<1cm	1	Shoe rise
2	1-2.5 cm	1	Shoe raise
3	>2.5cm	Nil	Nil

In our study out of 25 open tibial fractures two cases with shortening of limb, one case had 1cm shortening and other case was with 1.5cm shortening those cases are managed with shoe rise.

### Chart 16. Pin Realignment

Pin realignment has been done for few cases for graft flap cover, pin site infection,



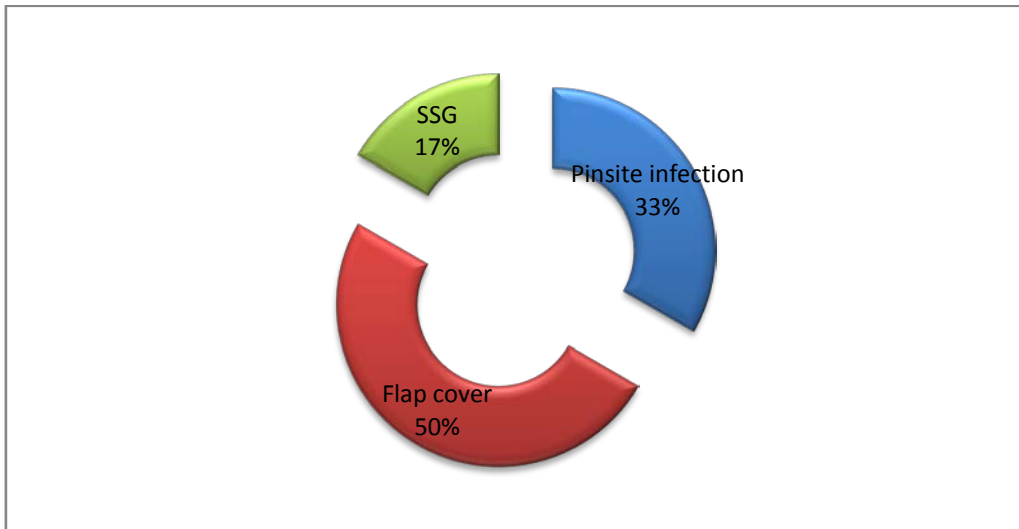

For various reason we has been removed the pin and reapplied in different sites. Most of the time we have exchanged the position of the pin for flap cover application (33%)

**Table 16. Bony union period**

S.No.	Time period	No.of cases	Percentage
1	< 4 weeks	0	0%
2	4 weeks – 6 weeks	1	4%
3	6 weeks – 3	7	28%
4	3 months – 6	12	48%
5	6 months – 1 year	5	20%
	Total	25	100%

In open tibial fracture cases, the average time taken for union ranged from 12 – 16 weeks. Union was delayed in few cases with infection and in cases

severe comminution and fragment loss. Which all managed with additional procedures; all the cases had union in our study without infection. We found that clinical union was 4- 6 weeks earlier than then radiological evidence. Prolong Wound exposure and stripped periosteum and grade 3b cases we found that union was delayed compare to grade 2 and grade3a patients.

### **KNEE - RANGE OF MOTION**

The knee and ankle range of motion was an one of the important criteria in the functional assessment after bony union. The maximum range of knee motion recorded in our study ranged from 0 degree to 90 degrees. Beyond 90 degree patient couldn't able to move because of proximal most ring which restrict the further movements. The minimum range of knee motion recorded in our study ranged from 0 – 30 degrees. The average range of motion at knee joint in our of study of 25 patients ranged from 50 - 90 degrees ,out of 25 cases three cases we had knee stiffness at 30 degree which was corrected by aggressive physiotherapy while on ring fixator itself.

### **ANKLE- RANGE OF MOTION**

The ankle range of motion was initiated on the next day. The maximum range of ankle motion recorded in our study ranged from 0 to 35 degree of dorsiflexion and 0 to 25 degree of plantar flexion, the minimum range of ankle motion recorded in our study ranged from 0 to 10 degree of dorsiflexion and o to 10 degree of plantar flexion, except one patient all the patient regained full range of motion after ring removal with aggressive physiotheraphy.one patient had

equines deformity which was corrected by foot assembly, hinges and distraction rod which are connected in the same ring fixator

**Chart 17. Weight bearing-Chart**



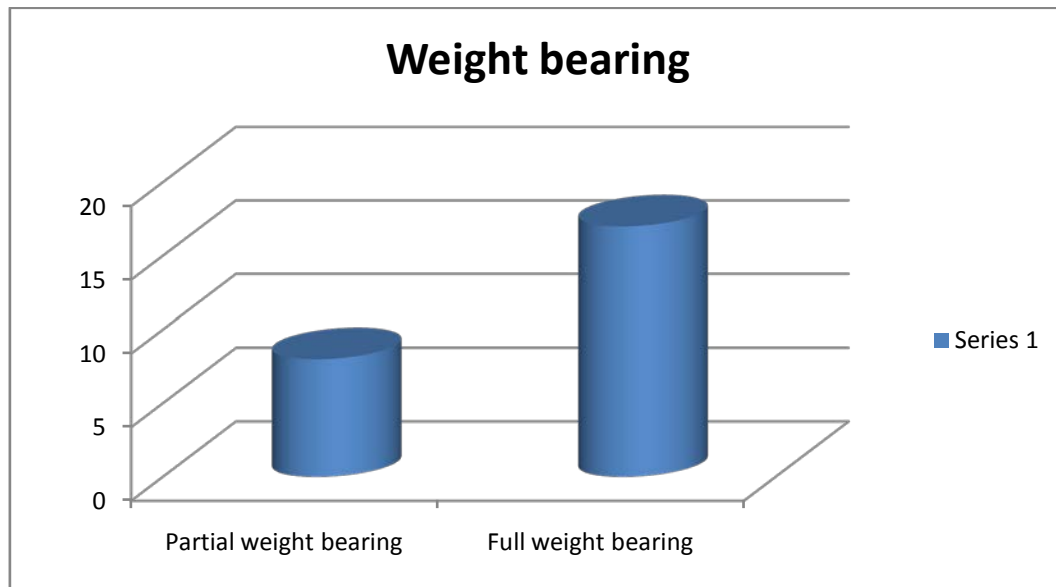

In our study we advised partial weight bearing with walker until wound get settle. Once wound was healed, advised for full weight bearing periodically we measured the weight which beared on fractured leg with ilizarov ring fixator .

In our study 18 patients can able to bear full weight after 2 months without any pain and discomfort, they can able to walk without any support. They are very much comfortable too. Union rate in those patients were achieved earlier than the partial weight bearers. We conclude that full weight bearing can be possible and it will enhance the fracture healing prevent the knee stiffness. We did nt encounter any wire breakage and bending of construct.





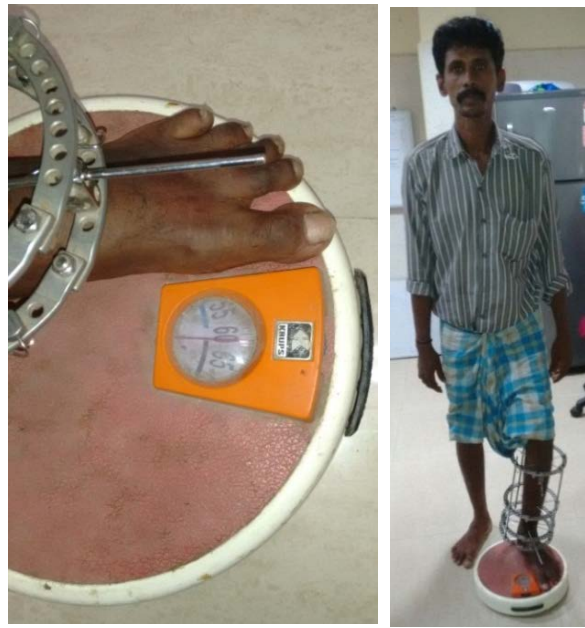

**Figure 6,7**

# **SOFT TISSUE COVER:**



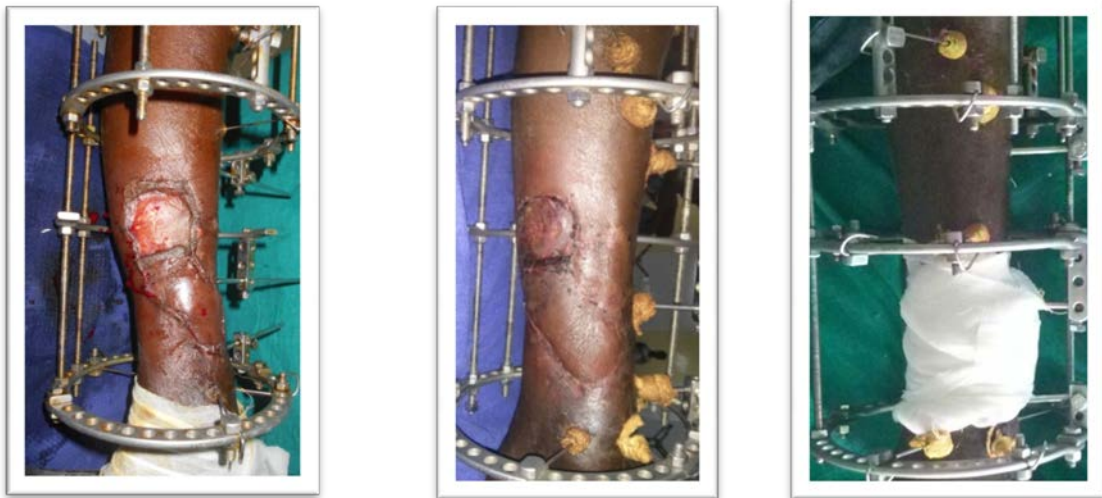

**Figure-8, 9, 10**

Whom ever needed soft tissue cover which has been given in proper way by using ilizarov ring fixator itself,it has been shown in those pics.

**Chart 18 Additional Procedure**



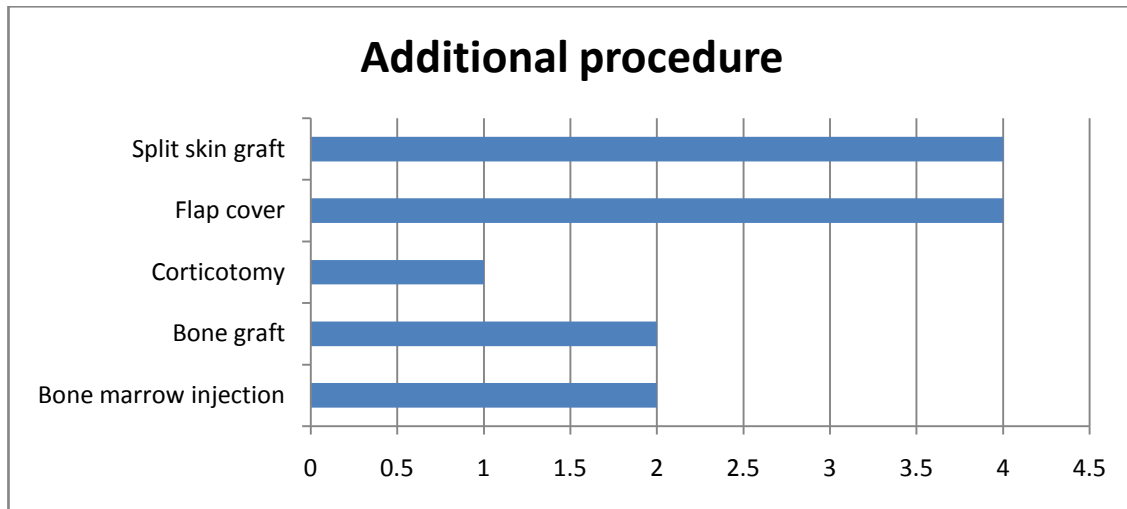

### **Fixator removal**

In our study union was achieved in all cases ,the earliest evidence of radiological union at the fracture site was observed after 2 months of surgery.

**In our study we considered union when both clinical and radiological criteria was established,Clinical criteria**

- 1) absence of pain at rest
- 2) absence of pain on movement with the patient bearing full weight on the limb, the fixator attached but dynamised.

### **Radiological criteria**

- 1) Presence of bridging callus in atleast three planes

When both criteria is fulfilled we remove the external. The period of dynamization in our study was 1 month

Earliest ring removal at 6<sup>th</sup> month and for 3 cases we removed the ring fixator after 8 months because of segment fracture and one case was delay in

union, one case we did bone transport so we waited for to consolidate the regenerate.

**Figure-11**



**Figure-12**

**Chart-19 Fixator Removal**



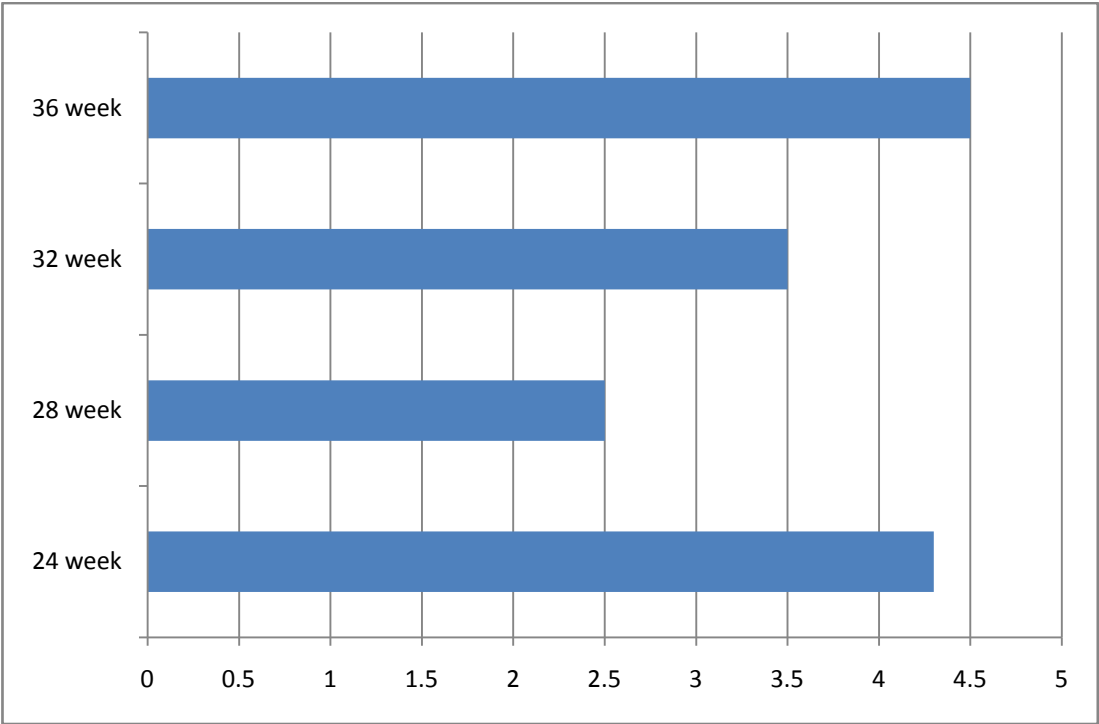

# ***RESULTS AND DISCUSSION***

## DISCUSSION

In our study comprises of 25 cases of open tibial fractures and all the patients were managed with wound debridement and ilizarov ringfixator as definitive fixation according to the protocol as mentioned in the methodology. The functional outcome of all the patient assessed after bony union using tucker's criteria.

### FUNCTIONAL OUTCOME MEASUREMENT

**Table No .17. Tucker's Criteria**

<b>S.No</b>	<b>Outcome</b>	<b>No.of cases</b>	<b>Percentage</b>
<b>1</b>	<b>Excellent</b>	<b>5</b>	<b>20.52%</b>
<b>2</b>	<b>Good</b>	<b>9</b>	<b>33.33%</b>
<b>3</b>	<b>Fair</b>	<b>8</b>	<b>29.63%</b>
<b>4</b>	<b>Poor</b>	<b>3</b>	<b>16.52%</b>
<b>Total</b>		<b>25</b>	<b>100%</b>

**Chart 21. Tucker's Criteria**



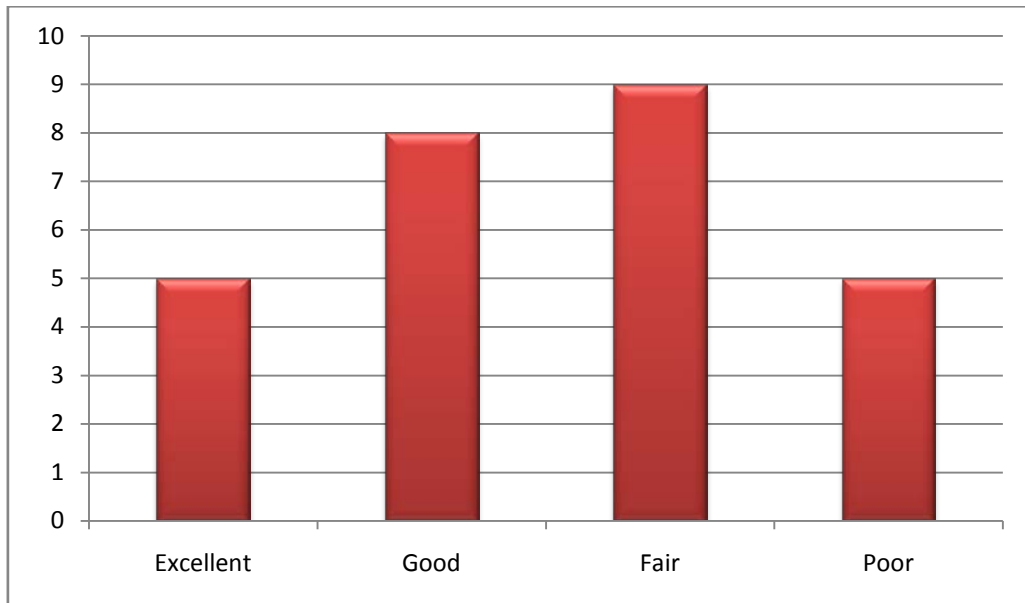

According to tuckers criteria maximum number of the patient we had excellent to good functional outcome,

## CASE 1



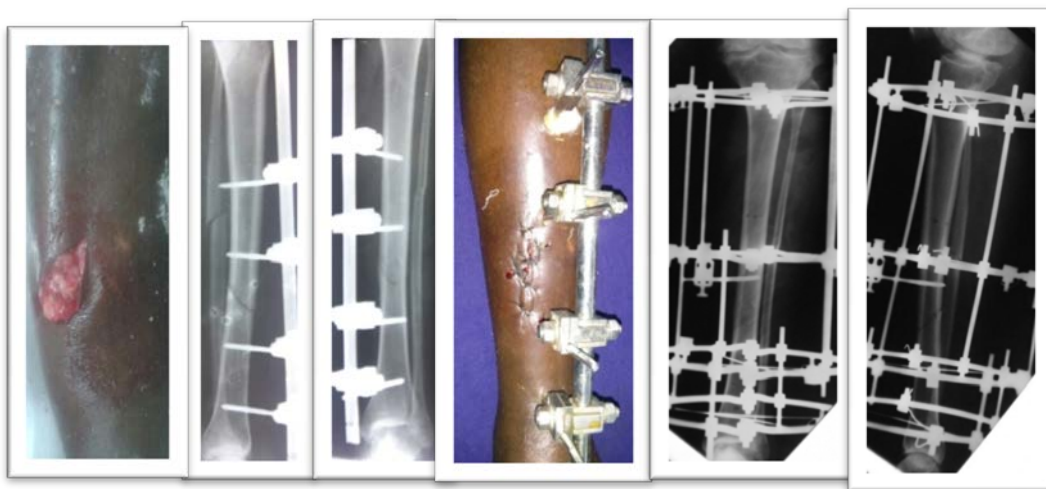

Pre-Op

On External Fixator

Immediate Post Op



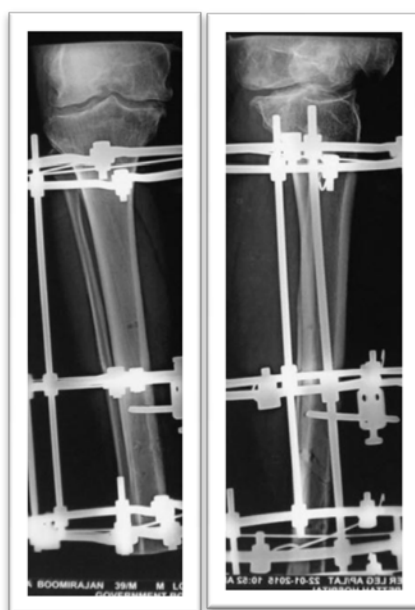

After 6 Weeks



3 Months



5 Months



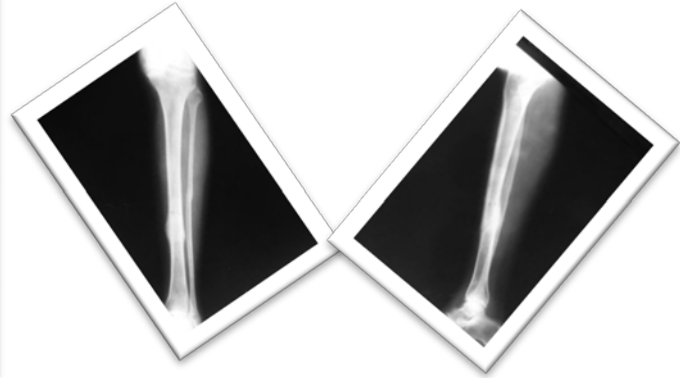

6 Months

### CLINICAL OUTCOME





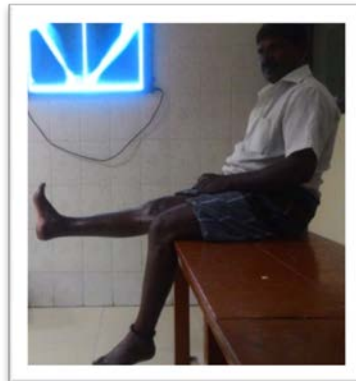

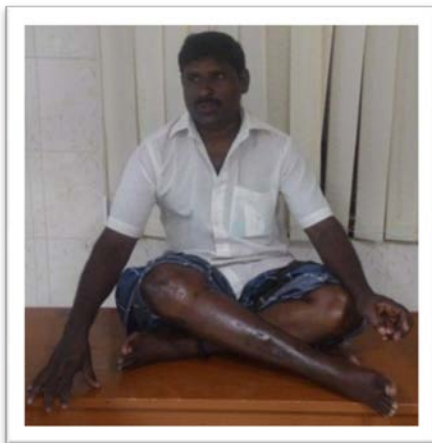

## CASE-2



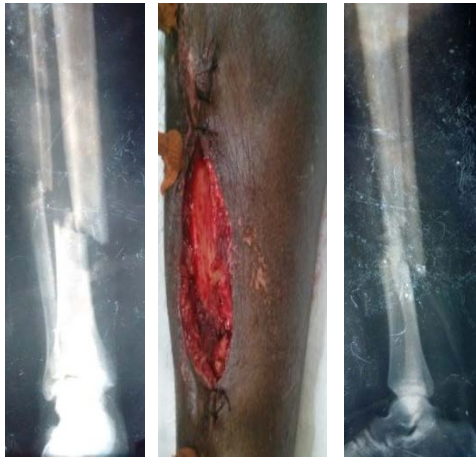

Pre-Op

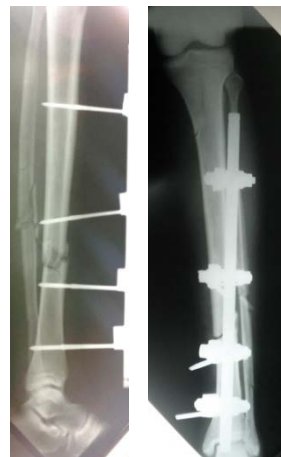

On External Fixator



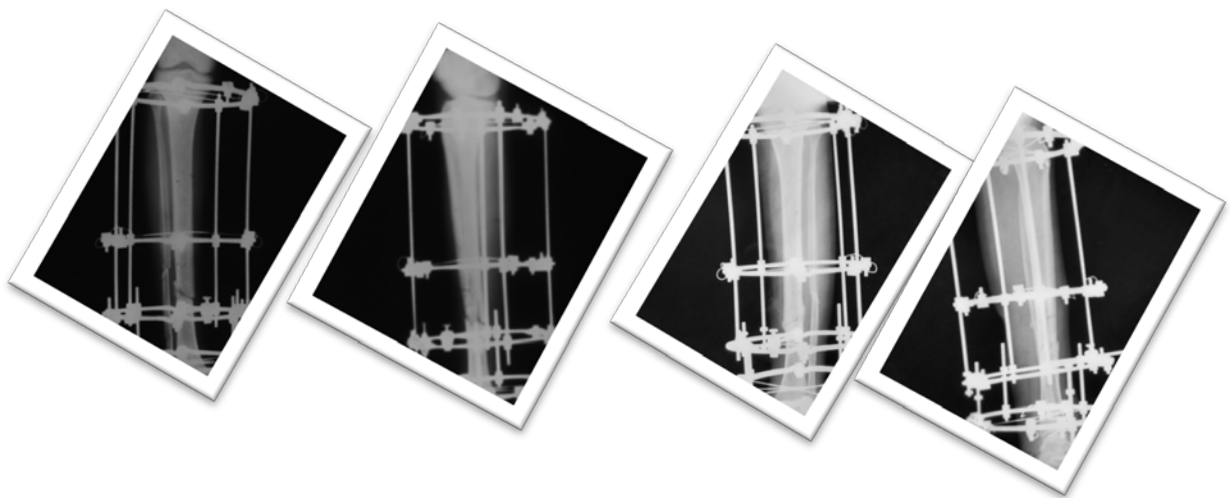

Immediate Post Op

6 Weeks

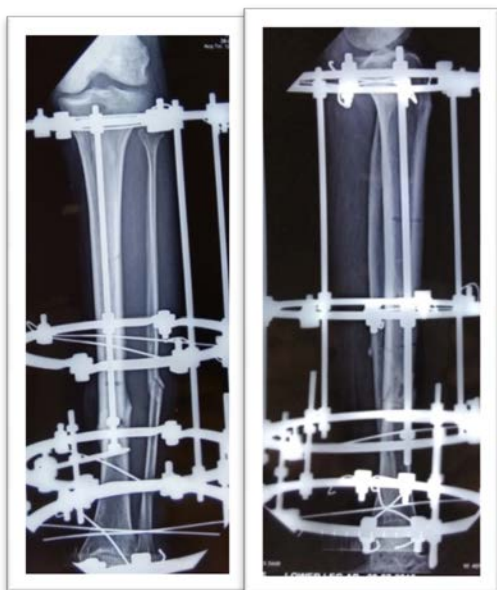

3 Months



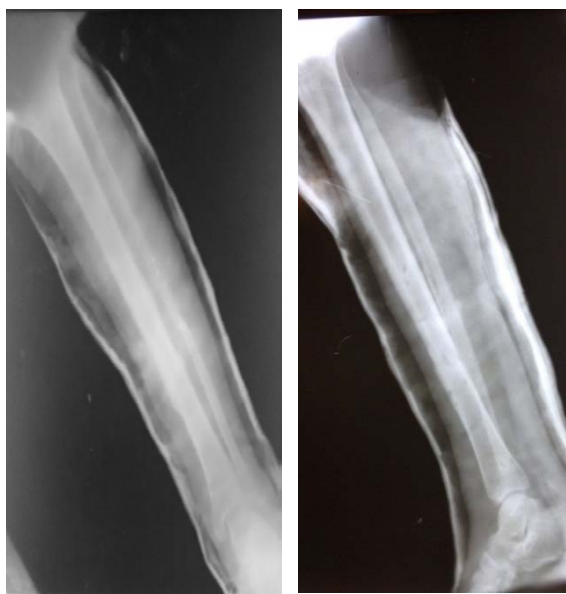

5 Months

### CLINICAL OUTCOME



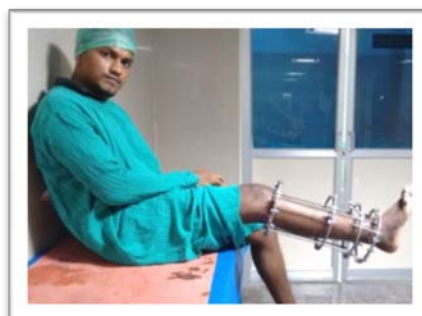

## **RESULTS**

### **EXCELLENT OUTCOME CATEGORY**

There were five patients in our study had excellent outcome, three patients had grade 2 injury and had wound debridement and definitive fixation with ilizarov ring fixator with 2 days. two patient had grade 3a open injury and fixed with ilizarov ring fixator on day 4. All these patients were started on early mobilization and partial to full weight bearing. None of these patients had infection. All these patients had no pain or any deformity. no obvious pinsite infection, average period of ring fixator was 4 – 6 months, all these patients returned back to their pre-trauma works with ring fixator itself. The knee range of motion was from 0-90 degrees in two patients, 0 – 80 degrees in two patients and 0 – 70 degrees in one patient on fixtor, after removal all patients gained full range of motion

### **GOOD OUTCOME CATEGORY**

There were nine patient with good functional outcome in that two patients were grade two open fractures and fixed with ilizarov ring fixator as definitive procedure on third day and five patients were grade 3 a open injury fixed on day 3 .and two patients were grade 3b compound injury which we fixed on day five, all gained near full range of movement after removal of fixator, whom need plastic cover which has given by the plastic surgeon as early as possible.

### **FAIR OUTCOME CATEGORY**

There were eight patient had fair functional outcome, one patient was grade 2 injury which we fixed on fifth day becaz of assessment delay and he is

old age fall on more than 60 ,external fixator was converted to ilizarov ring fixator.four patient had grade 3 a injury and fixed on day three.three cases were grade 3 b injury which got operated on day three.all patients had good union and range motion were near normal range,delayed union in few cases..which were united after bone grafting .

### **POOR OUTCOME CATEGORY**

There were three patients had poor functional outcome according to tuckers criteria,one was grade 3 a it was fixed with ilizarov on day four.two patients were got fixed on day five..

**COMPARISON TABLE WITH OTHER STUDIES:TABLE -19**

<b>Study</b>	<b>Total no case</b>	<b>Excellent</b>	<b>Good</b>	<b>Fair</b>	<b>Poor</b>
Naveedwani et al 2010	60	48	10	2	0
Pirabdullatifqureshi	30	15	10	3	2
Janakrathod	10	8	2	0	0
SM Esmaelinejad et al	60	49	9	2	11
Mahmoud A El-Rosasy	96	50	36	6	4

## ***CONCLUSION***

## CONCLUSION

Open tibial fractures are more complex injuries, in our study most of the patients fall in working group of population from 25 to 40 yrs and majority of the patients were males. In our study most of the injuries are belonged to type 111 a gustilo Anderson classification which is open tibial fractures size more than 10 cm or irrespective of wound with segmental or severe comminution. so type 3a open tibial fractures are more common in these age group. associated injuries were more common among these group. it may range from ipsilateral limb injuries to other system injuries requiring intensive primary survey in these patients.

The functional outcome of open tibial fractures are highly depends in many factors The type of fracture

- 1) Degree of comminution
- 2) Shaft /intra-articular fractures
- 3) Type of initial procedure,
- 4) Timing of fixation of both the fractures,
- 5) Timing of initiating knee and ankle mobilization,
- 6) Associated complications,
- 7) Other associated injuries and their management .

The ilizarov ring fixator is a versatile instrument in the armentarium of an orthopaedic surgeon. in developing countries like india where all facilities for ILIM Nailing and plastic surgery are not always present it holds great promise in the management of open tibial fractures. in our protocol of wound debridement

and initial temporary stabilization with an external fixator, followed by ilizarov ring fixator within five days. ilizarov ring fixator is an effective form of management associated with good bony and functional outcome at the same time reducing the load in emergency management. ilizarov ring fixator allows early weight bearing, good functional outcome, attainment of adequate limb length, it allows wound coverage, corrects the deformity. complications associated with the ilizarov ring fixators are minor and usually do not require any intervention which can be managed with this ilizarov ring fixator itself. we highly recommend ilizarov ring fixator as a definitive fixator in all types of open tibial fractures.

**0To achieve the good functional outcome certain principle should be followed which given below**

- 1) Adequate wound debridement with normal saline
- 2) Proper external fixation with AO
- 3) Proper antibiotics before and after surgery
- 4) Proper alignment of fracture fragments
- 5) Proper wire insertion which we have given in detail
- 6) Post op care
- 7) Daily Pin site dressing
- 8) Knee and Ankle mobilization exercise
- 9) Allow for full weight bearing
- 10) Adequate nutrition

**This ten points for to achieve the good functional outcome in open tibial fractures**



## **Method of insertion of trans osseous wires**

The topographic anatomy of the leg is very important while use of trans osseous wire for Ilizarov method, awareness ultimately avoid the injury of nerves and artery



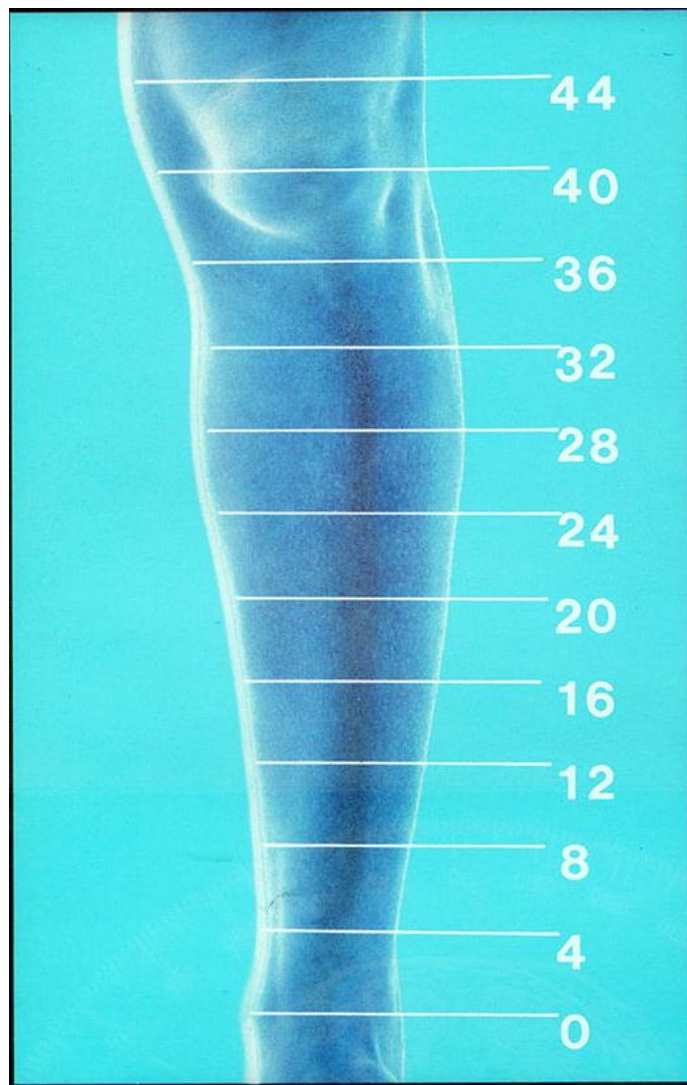

## Levels of the anatomical cuts of the lower extremity expressed in centimeters

### Cut 0

First transverse cut made just above the ankle joint. it correspond proximal to tip of the lateral malleolus, in this level both malleolus can be palpated



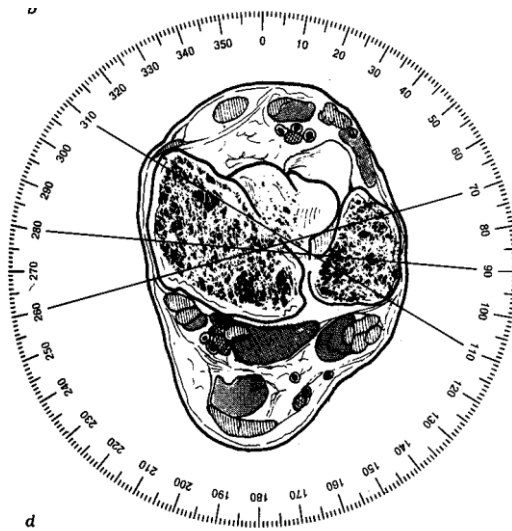

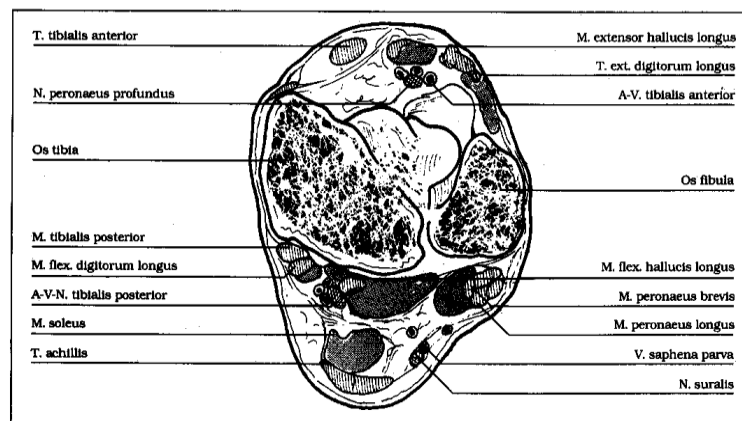

The anterior tibia A.V and the Deep peroneal nerve lie between EHL and EDL at approximately the 10 “o” clock position. The posterior tibial A.N is located in the posteromedial quadrant from 230 to 240 between FDL And FHL, Sural nerve is seen between the peroneal muscles and the Achilles tendon in the postero lateral quadrant. The most of the structures are present anterior and posterior to tibia so many locations are available for applying the wires.

**First wire** - transverse wire will be applied from 90 to 280 direction.it will be parallel to the knee joint line.

**Second wire** - Trans fibular wire will be applied from 110 to 310 direction, when immobilizing the tibio fibular articulation the foot should be positioned on dorsiflexion this will allow complete range of ankle motion.

**Third wire** –Medial phasing wire will be applied from 260 to 70 direction. All wire directions are shown in the picture.

## Cut 2

This section is 2 t" proximal to ankle joint

Ant. tibial artery and deep peroneal nerve are at 10 between the anterior tibial tendon and EHL ,the posterior tibial artery and nerve are at 230 Among the FDL, FHL and soleus.



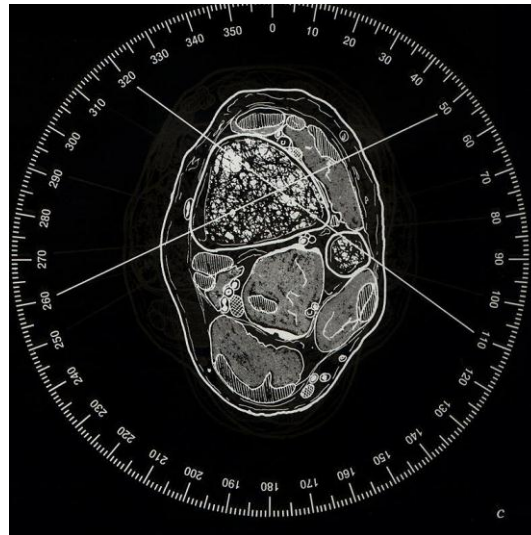

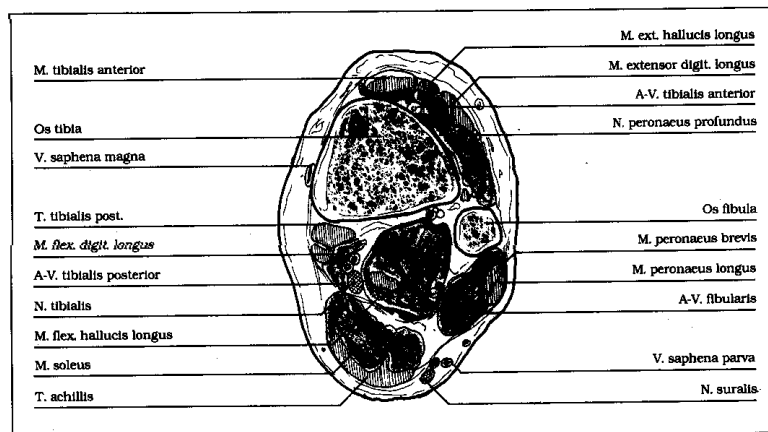

The lesser saphenous .v and sural nerve runs just lateral to the Achilles tendon, at this level 70 angle of wire divergence can be achieved. Two wires can be applied at this level one is medial phasing wire (260 to 50) and transverse wire (100 to 310).

## Cut 8



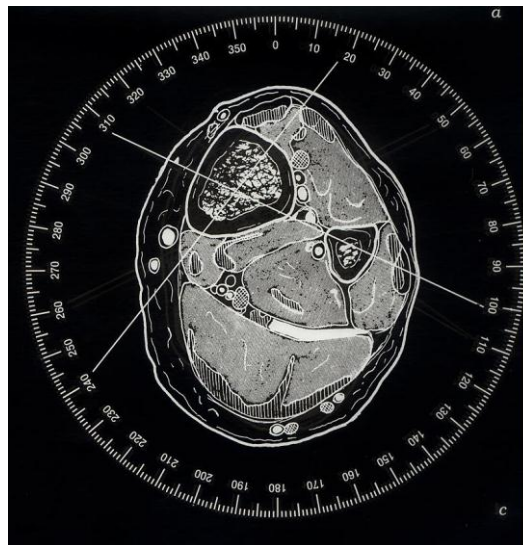

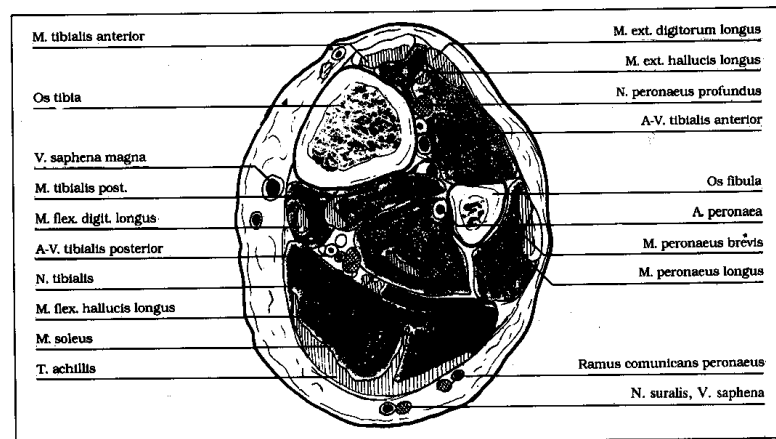

This section cut is performed “4t” from the ankle joint

The deep peroneal nerve is situated just anterior to the anterior tibial A.V. these structures are between 30 to 40 and covered by the EHL Muscle.

The posterior tibia A.V. and tibial N. have migrated laterally to assume a more central position under the soleus muscle. The peroneal artery is of significant size at this level and runs along the medial border of the fibula where it remains for its entire course within the leg. In subcutaneous plan the sural nerve, lesser and greater saphenous vein and communicating branch of peroneal nerve are present,

Two wires can be passed freely without damaging the vessels one is transverse wire (110 to 310) and another wire is medial phasing(20 to 240)

## Cut 12

This section is “6t” from the ankle joint.

The anterior tibial A.V and Deep peroneal nerve have assumed a more posterior position, now lying adjacent to the interosseous membrane these are covered by the ant. tibial muscle and FHL muscle.

The posterior tibial A.V. and tibial N are situated centrally between the soleus Muscle and the deep posterior compartment.in this section two wires can be applied the transfibular wire (100 to 310)and medial phasing wire(50 to 280).

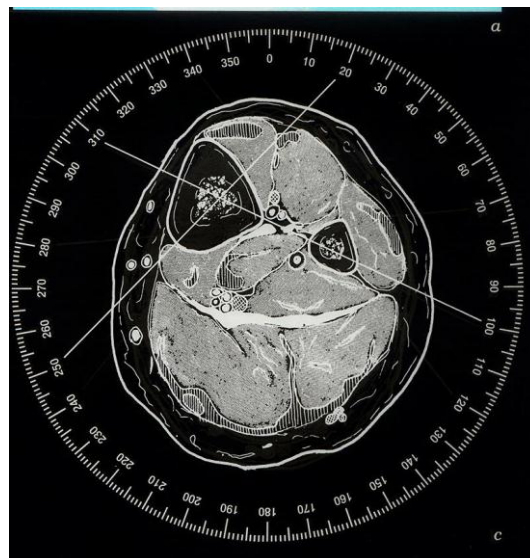

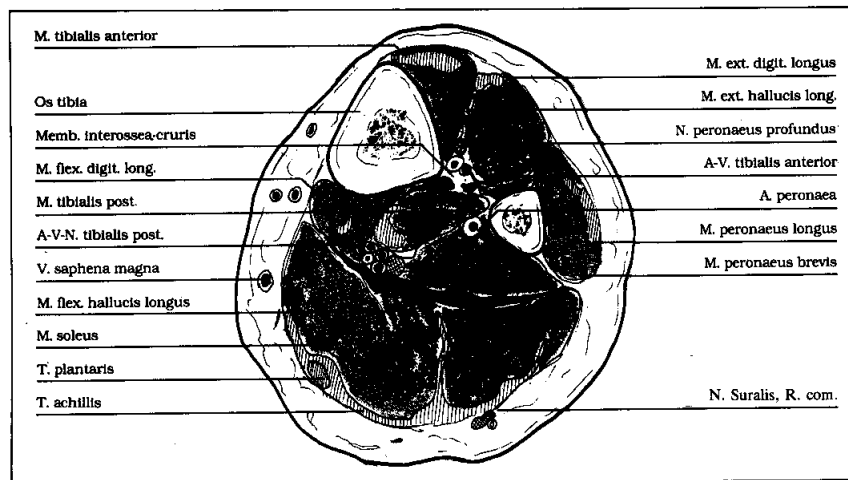

## Cut 16

This level is “8t” proximal to the ankle joint ,it is just inferior to the midpoint between knee and ankle.





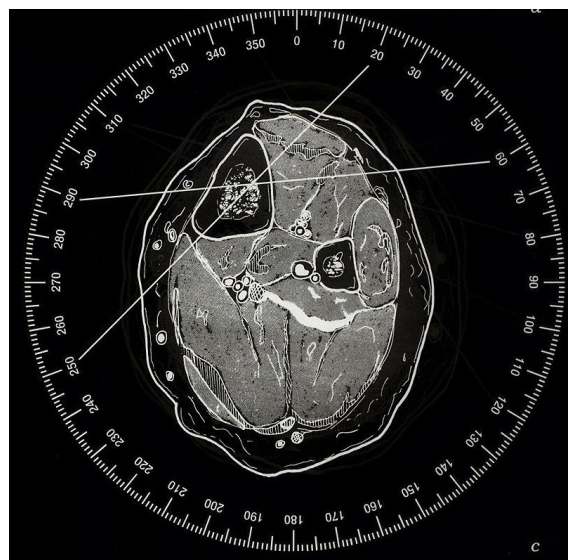

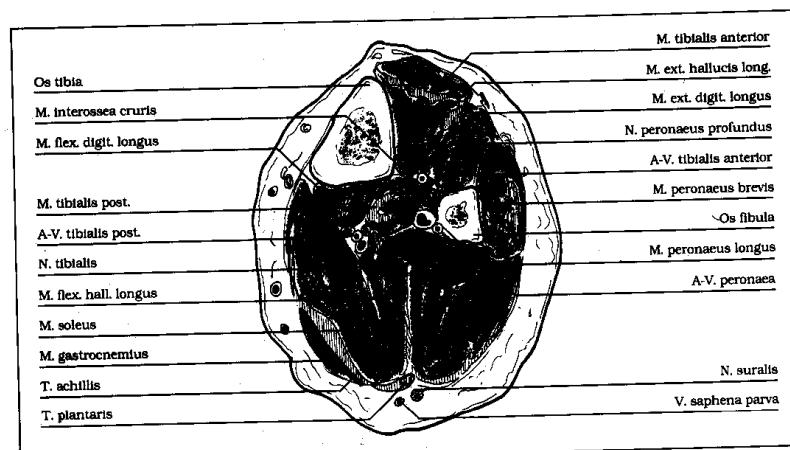

The posterior bundle is at the point of convergence of the soleus muscle. The posterior tibial muscle and the flexor digitorum longus muscle. The peroneal Artery continues just medial to the fibula and the saphenous nerve and vein are in a position similar to the previous cut.

Transverse wire (290 to 60)

Medial phasing wire (250 to 20)

If fibula fixation is required this can be performed (110 to 310)



## Cut 20



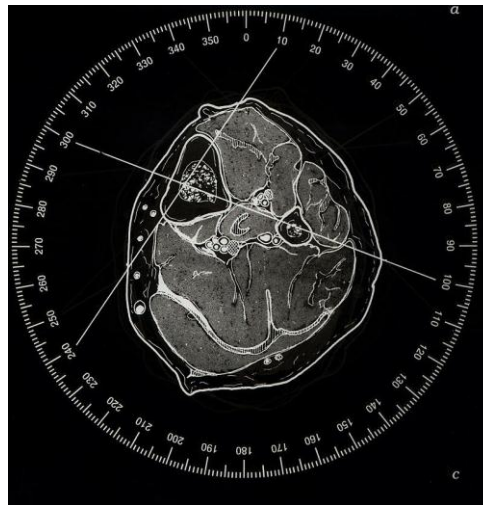

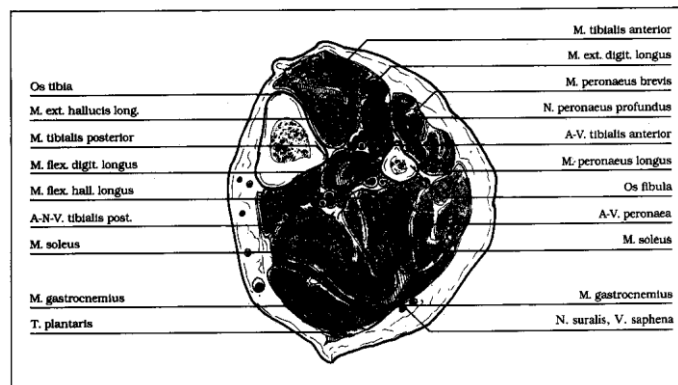

This section is located “8” distal to the knee joint, this cut is just proximal to the tibial midsection

The anterior tibial A.V and deep peroneal nerve continue their course along the interosseous membrane.

The posterior tibial A.V and tibial N run posterior and lateral to the tibia at the confluence of the soleus, posterior tibial M and flexor digitorum longus muscle. The wire placement is same as before section

## Cut 24

This section is taken “6t” distal to the knee joint, the major neurovascular bundle lie in the space between tibia and fibula, the anterior tibial A.V and deep peroneal nerve are centered on top of the interosseous membrane and lie in the sagittal plane from 10 to 17.



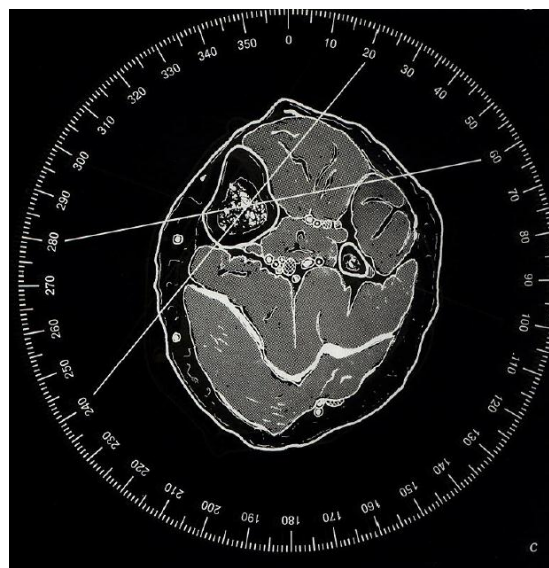

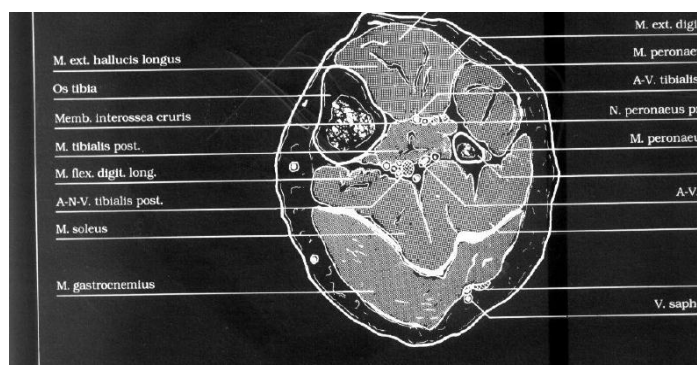

The posterior tibial vessels and tibial nerve are sandwiched between soleus and posterior tibial .M, Only two wires can be applied Transverse wire (280 to 60) Medial phasing fire (20 to 240).

## Cut 28

This section is taken “4t” distal to the knee joint The major neurovascular structures proximally, a more central location is noted, the anterior bundle lies anterior to the interosseous membrane. The posterior neurovascular bundle is just dorsal to the posterior tibial muscle, the gastrocnemius has split into its medial and lateral heads.



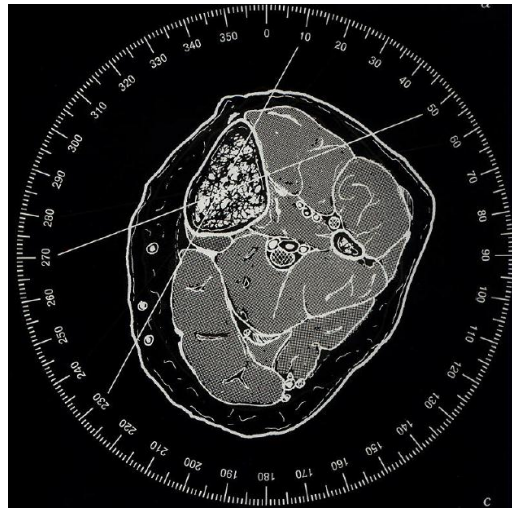

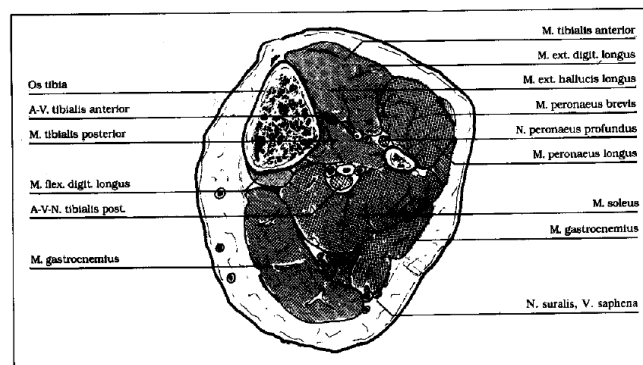

The sural nerve and the lesser saphenous vein run between these two heads, fixation of both bone is prohibited at this level by the numerous vital structures situated between tibia and fibula. Tibial fixation can be carried out in zone of 220 to 60 .the lateral limit of this safe zone is peroneal nerve and posteriorly gastrocnemius

## Cut 32

This section is “2t” from the articular surface of the knee and located at the lower portion of the tibial tubercle. The saphanenous V.N and medial branch of the inferior geniculate. A run between these muscles of the pes anserine. This section is just above the bifurcation of the popliteal artery

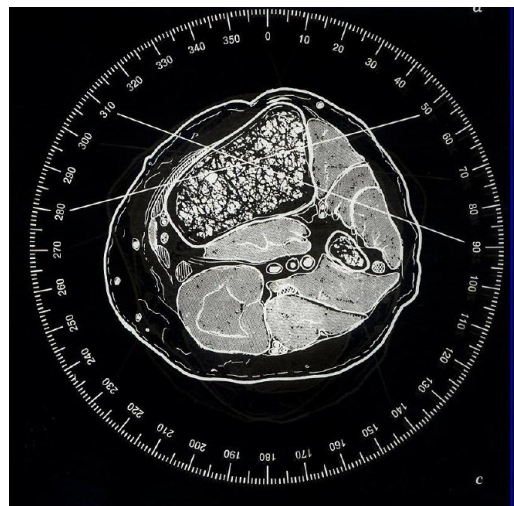

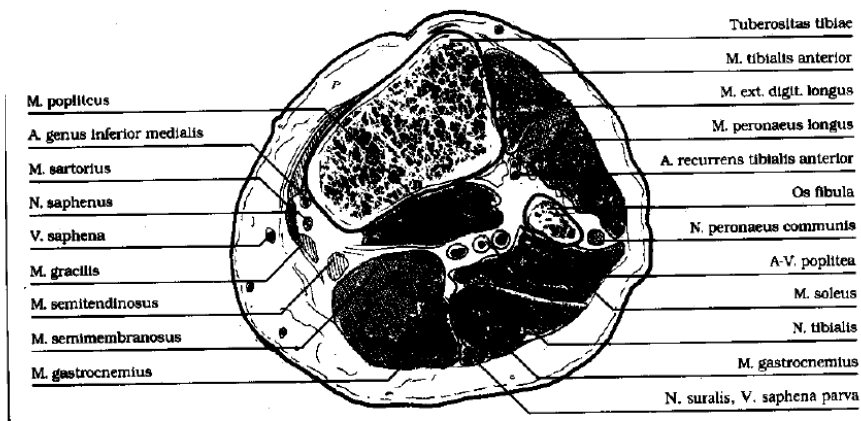

This A.V runs posteriorly with the tibial N, separated from the tibia by the posterior tibial and politeus Muscle. The common peroneal N is located directly lateral to the fibula as it passes from posterior to anterior. The sural nerve remains between the heads of the gastrocnemius.

Tibial fixation can be carried out with wires(50 to 280) and (90 to 310), in addition transfibular wire can be applied (220 to 10).

### Cut 36

This cut section is just inferior to the knee joint it transverse medial and lateral tibial plateau, the major neurovascular structures are posterior and slightly lateral with exception of lateral common peroneal nerve and the medial saphenous nerve.





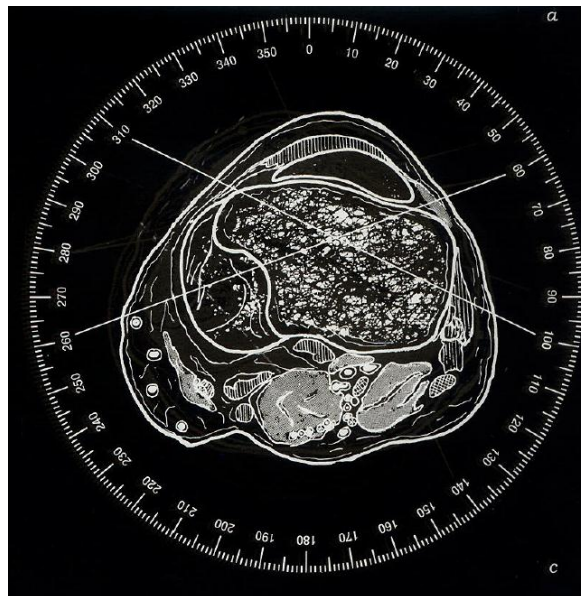

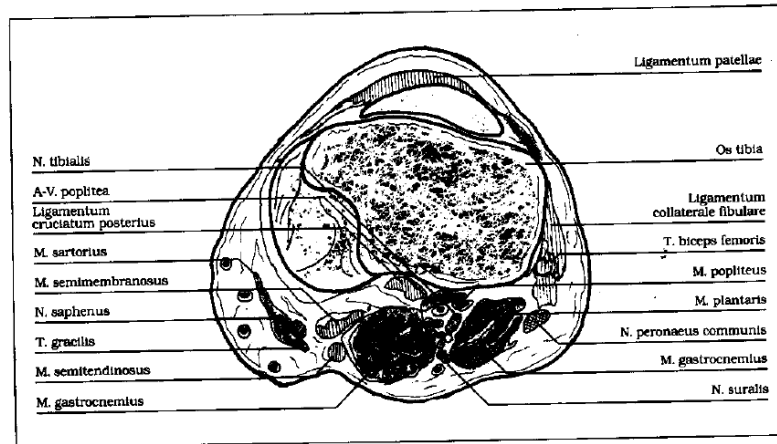

The posterior surface of the tibia provides sites of attachment for the posterior cruciate ligament and popliteus muscle, behind these structure, and in front of the two portion of the gastrocnemius lie the popliteal A. V and tibial N, the surel N continues between the two heads of the gastrocnemius. Medial and lateral access potals can be used, the wire should be placed in optimal divergence (100-360), (60 -260)

# ***BIBLIOGRAPHY***

## **BIBLIOGRAPHY**

- 1) Nicol SA(1974)Closed and open management of tibial fractures  
ClinOrthopRelat Res 105:144-153
- 2) GustiloRB,MarkowRL,Templeman D(1990) Cureent concept review :the  
manangement of open tibial fractures ,J Bone Joint Surg Am 72:299-303
- 3) BilatC,LeuteneggerA,Ruedi T (1994) Osteosynthesis of 245  
tibialfractures,early and late complications.injury 25:349-358
- 4) GustiloRB,MendozaRM,Williams DN(1984)Problems in the  
manangement of type 3(severe)open fractures:a new classification of type  
3 open fractures ,J Trauma 24:742-746
- 5) TuckerHL,KendraJC,Kinnebrew TE(1992)Management of unstable open  
and closed fractures using ilizarovmethod.ClinicalOrthop 280:125-135
- 6) Court –brown CM,RimmerS,Prakash U et al(1998)The epidemiology of  
open long bone fractures.injury 29:529-534
- 7) EsterhaiJL,Queenan J(1991)Mangement of softtissue Wounds associated  
with type III open fractures.OrthopClin North Am 22:427-432
- 8) GiannoudisPV,PapakostisdisC,KouvidisG,Kanakaris NK(2009)The Role  
of plating in the operative treatment of severe open tibial shaft fractures:a  
systemic review.int OrthopRelat Res 241:89-94
- 9) Bach AW,Hansen ST Jr(1989)Plates versus external fixation in severe  
open tibial shaft fractures.A randomized trial with external fixation Eur J  
OrthopSurg Trauma 11:231-235



- 10) Papaioannuou,N, Mastrokalos, D. Papagelopoulos PJ et al  
(2001)Nonunion after primary treatment of tibia fractures with external fixation .Eur J OrthopSurg Trauma 11:231-235
- 11) Finkemeier CG, Schmidl A H, Kyle RF, Templeman DC(2000)  
Aprospective, randomized study of intramedullary nails inserted with and without reaming for treatment of open and closed fractures of the tibialshaft.JOrthop Trauma 14:187-193
- 12) Hupel TM ,Weinberg JA ,AksenovSA,Schemitsch EH(2001)Effect of unreamed ,limited reamed and standard reamed intrameduallry nailing on cortical bone porosity and new bone formation ,J Orthop Trauma 15:18-27
- 13) Kuhn S,HansenM,Rommens PM(2007)Extending the indication of intrameduallry nailing of tibialfractures.Eur J Trauma EmergSurg 2:159-168
- 14) Maurer ,MerkowRL,Gusitilo RB(1989)Infection after intramedullary nailing of severe open tibial fractures initially treated with external fixation.J Bone JooombsRintSurg Am 71(6):835-838
- 15) Joshi D,AhmedA,KrishnaL,Lal Y (2004) Unreamed interlocking nailing in open fractures of tibia.JOrthopSurg 12(2):216-221
- 16) LalitM, Manish C, JashanV, Kapoor S, Mehtani A, Dhaon BK (2000).  
The ilizarov method in infected nonunion of fractures injury 31(7):509-517

- 17) Ilizarov GA (1989) Experimental studies of bone elongation. In: Coombs R, Green S, Sarmiento A (eds) External fixation and Functional bracing. Orthotext, London p 375.
- 18) Hosny G, Fadel M (2003) Ilizarov external fixator for open fractures of the tibial shaft. *Int Orthop* 27(5):303-306
- 19) Sidharthan S, Sujith A, Rathod AK, Pathak RH (2005) Management of high energy tibial fractures using the ilizarov apparatus, *Internat J Orthop Surg* 2(2)
- 20) Ziran BH, Darowish M, Klatt BA, Agudel JF, Smith WR (2004) Intramedullary nailing in open tibia fractures: a comparison of two techniques. *Int Orthop* 28(4):235-238
- 21) Inan M, Tuncel M, Karaoglu S, Halici M (2002) Treatment of type II, type III open tibial fractures with ilizarov external fixation, *Aceta Orthop Traumatol Turc* 36(5):390-396
- 22) Dagher F, Roukoz S (1991) Compound tibial fractures with bone loss treated by ilizarov technique. *J Bone Joint Surg Br* 73:316-321
- 23) Dendrios GK, Kontos S, Cyritis E (1995) Use of Ilizarov technique for nonunion of tibia associated with infection. *J Bone Joint Surg Am* 77(6):835-846
- 24) Cierny G, Byrd HS, Jones RE (1983) Primary versus delayed soft tissue coverage for severe open tibial shaft fractures, *Clin Orthop* 178:54-63

- 25) ShtarkarH,DavidR,stoleroJ,GrimbergB,Soundry M(1997) Treatment of open tibial fractures with primary suture anilizarovfixation.ClinOrthop 335:268-274
- 26) Delong WG Jr,BornCT,WeiSY,PetrikME,Ponzio R Schwab CW(1999)Aggressive treatment of 119 open fracture wounds.J Trauma 46:1049-1054
- 27) Olsen SA,FinkemeierCG,Moehring HD(2001)Open Fractures in:Bucholz RW, Heckman JD(eds).Rockwood and green's fractures in adults,5<sup>th</sup>edn,Lippincott Williams &wilkins,pp 285-318
- 28) ThayurRM,BalasundaramR,Manjunath KS et al (2008)outcomes of ilizarov ring fixation in recalcitrant infected tibialnonunions- a prospective study.J Trauma manag outcomes 2:6.doi:10.1186/1752-2897-2-6
- 29) InanM,HaliciM,AyanI,TuncelM,Karaoglu S(2007)Treatment of type III A open fractures of tibial shaft with ilizarov external fixator versus unreamedtibial nailing ,Arch Orthop Trauma Surg 127(8):617-623
- 30) Wani .N,Asifbaba,KangooK,Mir M,(2011)Role of early ilizarov ring fixator in the definitive management of type II,IIIA,IIIB Open tibial shaft fractures.InternationalOrthopaedics(SICOT)(2011)35:915-923
- 31) AslanA,UysalE,Ozmeric A.(2014)A Staged Surgical treatment outcome of type 3 open tibialfractures.ISDNOrthopaedicsvol 2014,article ID 721041,7 Pages

- 32) S.B.Naique,M.Pearse,J.Nanchahal.(2006).Mangement of open tibial fractures.Vol.88-B,No.3,2006
- 33) Griffin.M,Malahias.M,Hindocha.S,Khan.W ,Update on the management of compound lower limb fractures,The open orthopaedics Journal,2012,6,suppl 3:M4)518-524
- 34) Ivan Golubovic,GorenStevanovic,PredragStojiljkovic,Lower leg severe open fracture casued by traffic accident-treatment by external skeletal fixation:casereport.Scientific Journal of the faculty of medicine in nis 2012,29(2):103-109
- 35) Pir Abdul latif,AsadullahMakhdoom,Ayooblaghari.M,ilizarov external fixtor in the management of fractures of tibia.The journal of Pakistan Orthopaedic association Vol 18,No 1,Feb 2006
- 36) Rathod.J,Shah.T,Prognosis of open tibial type 3B tibia fractures by ilizarov technique :A Prospective Study.National Journal of community medicine.Vol 3.Issue 3
- 37) HelfetDI,Howey. T,Dispasquale T et al.The treatment of open and or unstable tibia fractures with an unreamed double locked tibianail.Ortho Rev 1994;223(suupl):9-17
- 38) IlizarovGA.The treatment of fractures.In:Perosseous osteosynthesis, Berlin,Springer-Verlag; 1992:369-452
- 39) HansenST.The Type IIIctibialfracture.J Bone Joint Sur 1987;69A:799-800 40) CaudelRJ,SternPJ,Severe open fractures of the tibia.J Bone Joint Surg 1987;69A:801-807

# ***ANNEXURE***

## **PROFORMA**

### **“FUNCTIONAL OUTCOME ANALYSIS OF ILIZAROV RING FIXATOR AS DEFINITIVE FIXATION OF OPEN TIBIAL FRACTURES”**

Patient's name:

Age:

Sex:

Occupation:

Address:

Contact no:

I.p.no:

Date of injury:

Mode of injury:

Date of admission:

Investigations: Complete Haemogram ,  
Blood Urea,Sugar,Sr.Creatinine  
Bleeding time and clotting time

Ecg

Chest x-ray  
Plain x-ray Ap and lateral view of the Affected limb

Diagnosis: (Using Gustio Anderson classification)

Treatment:

Date of Temporary fixation :

Date of Definitive fixation:

Associated injuries:

Treatment given for Associated injuries:

Time Delay for temporary fixation and debridement:

Time Delay between Definitive fixations:

Implants used:

Intra operative complications:

Post-operative complications:

Post-operative knee mobilisation started at:

Follow up: Evaluated with AP and lateral plain radiographs for evidence of bony union at

- Immediate post op
- 4 weeks post op
- 8 weeks post op
- 3 months post op
- 6 months post op

Functional Assessment using TUCKER'S criteria: Graded as Excellent, Good, Fair and Poor.

## **ANNEXURE – 2**

Tucker's criteria:

- ❖ Full knee extension
- ❖ Knee flexion >125
- ❖ Ankle range of motion >75% of normal
- ❖ Limb length discrepancy <1cm
- ❖ No angulation >7
- ❖ No rotation >7
- ❖ Absence of infection

Results:

- ❖ Excellent -union with all criteria
- ❖ Good -union with one criteria missing
- ❖ Fair -union with 2 criteria missing
- ❖ Poor -union with 3 criteria missing or nonunion



## **ANNEXURE – 3**

### **Patient Consent Form**

#### **“FUNCTIONAL OUTCOME ANALYSIS OF ILIZAROV RING FIXATOR AS DEFINITIVE FIXATION OF OPEN TIBIAL FRACTURES”**

Study detail: Prospective design

Study centre: Govt.Royapettah Hospital, Chennai

Patient's name, age, sex:

Date & place:

Identification number:

I confirm that i have understood the purpose and procedure of the above study. I have the opportunity to ask questions and all my questions and doubts have been answered to my complete satisfaction.

I understand that my participation in the study is voluntary and that i am free to withdraw at any time without giving reason, without my legal rights being affected.

I understand that the ethical committee and the regulatory authorities will not need my permission to look at my health records, both in respect of the current study and any further research that may be conducted in relation to it, even if i withdraw from the study i agree to this access. However i understand that my identity would not be revealed in any information released to third parties or published, unless as required under the law. I agree not to restrict the use of any data or results that arise from this study.

I hereby consent to participate in this study.

I have been clearly explained about the atls protocol and damage control orthopaedics which may be applied as required.

I hereby give permission to undergo complete clinical examination and diagnostic tests including haematological, radiological tests and to undergo the surgical procedure which is individualised based on the fracture pattern.

Patient's name with signature/lt thumb impression

## ANNEXURE – 4

### நோயாளி ஒப்புதல் படிவம்

ஆராய்ச்சியின் விவரம் :

ஆராய்ச்சி மையம் :

நோயாளியின் பெயர் :

நோயாளியின் வயது :

பதிவு எண் :

நோயாளிகீழ்க்கண்டவற்றுள்கட்டங்களை ( ✓ ) செய்யவும்

1. மேற்குறிப்பிட்டுள்ள ஆராய்ச்சியின் நோக்கத்தையும் பயனையும் முழுவதுமாக புரிந்துகொண்டேன் மேலும் எனது அனைத்து சந்தேகங்களையும் கேட்டு அதற்கான விளக்கங்களையும் தெளிவுபடுத்திக் கொண்டேன். ☐
2. மேலும் இந்த ஆராய்ச்சிக்கு எனது சொந்த விருப்பத்தின்பேரில் பங்கேற்கிறேன் என்றும் மேலும் எந்த நேரத்திலும் எவ்வித முன்னறிவிப்புமின்றி இந்த ஆராய்ச்சியிலிருந்து விலக முழுமையான உரிமை உள்ளதையும், இதற்கு எவ்வித சட்ட பிணைப்பும் இல்லை என்பதையும் அறிவேன். ☐
3. ஆராய்ச்சியாளரோ, ஆராய்ச்சி உதவியாளரோ, ஆராய்ச்சி உபயத்தாரோ, ஆராய்ச்சி பேராசிரியரோ, ஒழுங்குநெறிசெயற்குழு உறுப்பினர்களோ எப்போது வேண்டுமானாலும் எனது அனுமதியின்றி எனது உள்நோயாளி பதிவுகளை இந்த ஆராய்ச்சிக்காகவோ அல்லது எதிர்கால பிற ஆராய்ச்சிகளுக்காகவோ பயன்படுத்திக்கொள்ளலாம் என்றும், மேலும் இந்த நிபந்தனை நான் இவ்வாராய்ச்சியிலிருந்து விலகினாலும் தகும் என்றும் ஒப்புக்கொள்கிறேன் ஆயினும் எனது அடையாளம் சம்பந்தப்பட்ட எந்த பதிவுகளும் (சட்டபூர்வமான தேவைகள் தவிர) வெளியிடப்பட மாட்டாது என்ற உறுதிமொழியின்படியில் இந்த ஆராய்ச்சியிலிருந்து கிடைக்கப்பெறும் முடிவுகளை வெளியிட மறுப்பு தெரிவிக்க மாட்டேன் என்று உறுதியளிக்கின்றேன். ☐
4. இந்த ஆராய்ச்சிக்கு நான் முழுமனதுடன் சம்மதிக்கின்றேன் என்றும் மேலும் ஆராய்ச்சிக்கு முவினர் எனக்கு அளிக்கும் அறிவுரைகளைத் தவறாது பின்பற்றுவேன் என்றும் இந்த ஆராய்ச்சிகாலம் முழுவதும் எனது உடல் நிலையில் ஏதேனும் மாற்றமோ அல்லது எதிர்பாராத பாதகமான விளைவோ ஏற்படுமாயின் உடனடியாக ஆராய்ச்சிக்கு முவினரை அணுகுவேன் என்றும் உறுதியளிக்கின்றேன். ☐
5. இந்த ஆராய்ச்சிக்குத் தேவைப்படும் அனைத்து மருத்துவப்பரிசோதனைகளுக்கும் ஒத்துழைப்புத் தருவேன் என்று உறுதியளிக்கின்றேன். ☐
6. இந்த ஆராய்ச்சிக்கு யாருடையவற்புருத்தலுமின்றி எனது சொந்த விருப்பத்தின்பேரிலும் சுய அறிவுடனும் முழுமனதுடனும் சம்மதிக்கின்றேன் என்று இதன் மூலம் ஒப்புக்கொள்கிறேன். ☐

நோயாளியின் கையொப்பம் / பெருவிரல்கை ரேகை

ஆராய்ச்சியாளரின் கையொப்பம்

இடம்:

தேதி:

## ANNEXURE – 5

INSTITUTIONAL ETHICAL COMMITTEE  
GOVT. KILPAUK MEDICAL COLLEGE,  
CHENNAI-10

Protocol ID. No.07/04/2015 Meeting held on 09/04/2015

CERTIFICATE OF APPROVAL

The Institutional Ethical Committee of Govt. Kilpauk Medical College, Chennai reviewed and discussed the application for approval "Functional outcome analysis of Ilizarov ring fixator as definitive fixation of open tibial fractures" – For Dissertation Purpose submitted by Dr.Duraisamy Ezhilmaran, Post Graduate in MS (Ortho), Govt. Kilpauk Medical College / GRH, Chennai.

The Proposal is APPROVED.

The Institutional Ethical Committee expects to be informed about the progress of the study any Adverse Drug Reaction Occurring in the Course of the study any change in the protocol and patient information /informed consent and asks to be provided a copy of the final report.



A handwritten signature in pink ink, appearing to read "Duraisamy Ezhilmaran", written over the printed name of the Chairman.

CHAIRMAN,

Ethical Committee

Govt. Kilpauk Medical College, Chennai

A handwritten signature in black ink, appearing to read "Duraisamy Ezhilmaran", written below the printed name of the Chairman.

The Tamil Nadu Dr.M.G.R.Medical...TNMGRMU EXAMINATIONS - DUE 30-...

OriginalityGradeMarkPeerMark

FUNCTIONAL OUTCOME ANALYSIS OF  
BY 221312151.M.S ORTHO DURAISAMY EZHILMARAN

turnitin20%  
SIMILAROUT OF 0

Match Overview

18www.ncbi.nlm.nih.gov  
Internet source<1%

19Al-Hadithy, N., and A. ...  
Publication<1%

20Submitted to Northwes...  
Student paper<1%

21Rudloff, Matthew I.. "F...  
Publication<1%

22Submitted to Cranfield ...  
Student paper<1%

23www.v2evren.com.tr  
Internet source<1%

24"Abstracts", European ...  
Publication<1%

25"Poster Presentation A...  
Publication<1%

Introduction

PAGE: 1 OF 81

Text-Only Report

# *Introduction*



## Digital Receipt

This receipt acknowledges that **Turnitin** received your paper. Below you will find the receipt information regarding your submission.

The first page of your submissions is displayed below.

Submission author: 221312151.m.s Ortho DURAISAMY...  
Assignment title: TNMGRMU EXAMINATIONS  
Submission title: FUNCTIONAL OUTCOME ANALYSI...  
File name: thesisss.docx  
File size: 64.77K  
Page count: 91  
Word count: 8,308  
Character count: 45,679  
Submission date: 24-Sep-2015 04:48PM  
Submission ID: 571739545

### *Introduction*

Master chart

Case	Name	Age	Sex	Mode of injury	R/L	Ao fracture pattern	G.a Classification	Time to arrival	Time to ao fixation	IRF	sec. debride ment	Duration on ao	Duration on IRF	Duration on function al cast	Fracture union	Complications										Functional outcome
																	Pin tract infection	Pain	Delay Union	Non Union	Limb length-shortening	Deformity	Equinus	Movement		
															Knee									Ankle		
1	Amsaveni	45	F	RTA	Left	42A1	Grade 3a	6 Hrs	Not done	3d	Not done	Not done	6 Months	1 month	5month	Yes	Yes	Nil	Nil	Nil	Nil	Nil	Full	full	Not done	Excellent
2	Arumugam	49	M	RTA	Right	42A2	Grade 3a	4 HRS	Done	3d	Done	3 days	7 Month	1month	6 <sup>th</sup> month	Yes	No	Yes	Nil	Nil	Nil	Nil	Full	Full	BM injection	Excellent
3	Boominathan	40	M	RTA	Right	42A2	Grade 3 a	5hrs	Done	3d	Done	3days	6months	1 moth	5 <sup>th</sup> month	Yes	No	Nil	Nil	Nil	Nil	Nil	Full	Full	Nil	Excellent
4	Diwakar	22	M	RTA	Right	43A3	Grade3b	8hrs	Done	5d	Done	5 days	5months	1 month	5 <sup>th</sup> month	Yes	No	Nil	Nil	Nil	Nil	Nil	Full	Full	SSG	Excellent
5	Duraivel	32	M	RTA	Right	42B1	Grade 3a	6 HRS	Done	2d	Done	2 days	8 Months	1 month	7 <sup>th</sup> month	No	YES	Yes	NIL	Yes	NIL	Yes	Full	Full	BM injection	Fair
6	Ismail	40	M	RTA	Left	43A3	Grade3a	24 hrs	Done	5d	Done	5 days	8months	2 month	6 <sup>th</sup> month	Yes	No	Yes	Nil	Nil	Nil	Nil	Full	Full	bone graft	Good
7	Johnson	35	M	RTA	Right	42B2	Grade 3a	6hrs	Done	3d	Done	3 days	7months	2 months	5 months	No	Yes	Yes	Yes	Nil	Nil	Nil	Full	Full	Bone graft with ssg	Good
8	Kanniammal	50	F	RTA	Left	42B3	Grade3a	4 hrs	Done	5d	Done	5 days	7months	1month	6months	No	Nil	Nil	Nil	yes	Nil	Nil	Neal full	Near full	flap cover	Fair
9	Karthick	35	M	RTA	Right	42B2	Grade3a	6 hrs	Done	3d	Done	3 days	6 months	15 days	5 <sup>th</sup> month	Yes	Nil	Nil	Nil	Nil	Nil	Nil	Full	Full	Nil	Good
10	Lakshmanan	55	M	Fall from height	Right	42B3	Grade 3b	7hrs	Done	5 d	Done	5 day	6month	1month	5thmont h	No	Yes	Nil	Nil	Nil	Nil	nil	Full	Full	Flap cover	Good
11	Madhuvanan	35	M	RTA	Right	42C1	Grade2	3hrs	Notdone	3d	Notdone	Not done	5month	1 month	6 <sup>th</sup> month	Yes	Yes	Nil	Nil	Nil	Nil	nil	Full	Full	Nil	Excellent
12	Madurai	65	M	RTA	Right	42C2	Grade 3b	5hrs	Done	4 d	Done	4 days	9 month	2 month	7 <sup>th</sup> month	Yes	Yes	Nil	Nil	Nil	Nil	Nil	Full	Full	Ssg and flap cover	Good
13	Mayakrishnan	25	M	RTA	Left	42C2	Grade 2	4hrs	Done	3 d	Done	3 days	6 month	1month	5thmont h	No	Nil	Nil	Nil	Nil	Nil	Nil	Full	Full	Nil	Good
14	Md.ali	35	M	Fall from height	Left	42C2	Grade 1	2hrs	Not done	4d	Not done	Not done	7 month	1 month	4 <sup>th</sup> month	No	Nil	Nil	Nil	Nil	Nil	Nil	Near full	Near full	Nil	Fair
15	Narayanan	22	M	RTA	Right	42C3	Grade 3b	2hrs	Done	2 d	Not done	Nil	6 month	1 month	5 <sup>th</sup> month	Yes	yes	Nil	Nil	Nil	Nil	Nil	Full	Full	Nil	Fair
16	Rajamanikandan	32	M	RTA	Right	42C3	Grade 2	3 hrs	Not done	2 d	Not done	Not done	6 month	1 month	5 th month	No	Nil	Nil	Nil	Nil	Nil	Nil	Full	Full	Nil	Fair
17	Ramakrishnan	38	M	RTA	Right	43C3	Grade 3a	3hrs	Done	3 d	Done	3 days	7 month	1 month	6 <sup>th</sup> month	Yes	nil	Nil	Nil	Nil	Nil	Nil	Full	Full	Ssg	Fair
18	Sakthivel	35	M	RTA	Right	42C3	Grade 3a	5hrs	Done	4 d	Done	4 days	6 month	1 month	5 <sup>th</sup> month	No	nil	Nil	Nil	Nil	Nil	Nil	Full	Full	Nil	Good
19	Sanguabala	40	M	RTA	Right	43C2	Grade 2	4hrs	Not done	5d	Not done	5 days	6 month	15 days	5 <sup>th</sup> month	No	yes	Nil	Nil	Nil	Nil	Nil	Full	Full	Nil	Good
20	Sekar	32	M	RTA	Right	43C3	Grade 3b	2 hrs	Done	3 d	Done	3 days	7 month	1 month	6 <sup>th</sup> month	No	yes	Nil	Nil	Nil	Nil	Nil	Full	Full	Flap cover	Poor
21	Siva	24	M	RTA	Left	43C2	Grade 3a	1 hrs	Done	3d	Done	3 days	12 month	1 month	7 <sup>th</sup> month	Yes	yes	Nil	Nil	Nil	Nil	Nil	Full	Full	Bone transport corticotomy	Good
22	karthikeyan	35	M	RTA	Left	43C1	Grade 2	2 hrs	Not done	3 d	Not done	Not done	6 month	1 month	5 <sup>th</sup> month	Yes	yes	Nil	Nil	Nil	Nil	Nil	Full	Full	Nil	Fair
23	Mohamed	55	M	RTA	Right	43B1	Grade 2	6 hrs	Not done	3 d	Not done	3 days	6 month	1 month	5 <sup>th</sup> month	Yes	yes	Nil	Nil	Nil	Nil	Nil	Full	Full	Nil	Poor
24	Pasupathy	60	M	RTA	Right	42C2	Grade 3a	3 hrs	Done	2 d	Done	2 days	7 month	1 month	6 <sup>th</sup> month	Yes	yes	Nil	Nil	Nil	Nil	Nil	Full	Full	Nil	Poor
25	Lakshmi	48	M	RTA	Right	42C2	Grade3a	2hrs	Done	2 d	Not done	2 days	8 month	1 month	7 <sup>th</sup> month	Yes	il	Nil	nil	Nil	Nil	Nil	Full	Full	Nil	Fair