

DISSERTATION ON
A PROSPECTIVE STUDY COMPARING THE FUNCTIONAL
OUTCOME, RADIOLOGICAL OUTCOME AND GAIT
ANALYSIS BETWEEN LATERAL SURGICAL APPROACH
AND POSTERIOR SURGICAL APPROACH IN THE
TOTAL HIP REPLACEMENT

SUBMITTED TO
THE TAMILNADU
DR. M.G.R. MEDICAL UNIVERSITY
CHENNAI, TAMILNADU

*In Partial fulfillment of the regulations
for the award of the degree of*

M.S. (ORTHOPAEDIC SURGERY)
BRANCH II



MADRAS MEDICAL COLLEGE
CHENNAI

APRIL 2016

CERTIFICATE

This is to certify that this dissertation titled “**A Prospective Study Comparing The Functional Outcome, Radiological Outcome And Gait Analysis Between Lateral Surgical Approach And Posterior Surgical Approach In Total Hip Replacement**” is a bonafide work done by **Dr.P.SIVAKUMAR**, in the Institute of Orthopaedics and Traumatology, Madras Medical College and Rajiv Gandhi Government General Hospital, Chennai during the period from Jan 2014 - May 2015, in partial fulfillment of the rules and regulations of the Tamil Nadu Dr. M.G.R. Medical University for the award of M.S. Degree Branch-II (Orthopaedic Surgery).

PROF.DEEN MUHAMMED ISMAIL,
D.Ortho., M.S.Ortho.,
Director I/C
Professor of Orthopaedic surgery,
Institute of Orthopaedics and Traumatology
Madras Medical College and
Rajiv Gandhi Government General Hospital,
Chennai-600003.Tamilnadu.

PROF.V.SINGARAVADIVELU,
D.Ortho., M.S.Ortho., Ph.D.,
Professor of Orthopaedic surgery,
Institute of Orthopaedics and Traumatology
Madras Medical College and
Rajiv Gandhi Government General Hospital,
Chennai-600003.Tamilnadu.

Prof. Dr. R.VIMALA, M.D.,
Dean,
Madras Medical College,
Rajiv Gandhi Govt. General Hospital,
Chennai – 600003.

DECLARATION

I, **Dr.SIVAKUMAR.P** declare that the dissertation entitled “**A Prospective Study Comparing The Functional Outcome, Radiological Outcome And Gait Analysis Between Lateral Surgical Approach And Posterior Surgical Approach In Total Hip Replacement**” submitted by me for the degree of **M.S DEGREE BRANCH - II ORTHOPAEDIC SURGERY** is the record work carried out by me during the academic period of Jan 2014 to May 2015 under the guidance of my respected Chief **Prof.V.SINGARAVADIVELU M.S Ortho, D.Ortho, Ph.D.**, Professor Orthopaedics, Madras Medical College, Chennai 600 010.

This dissertation is submitted to the TamilNadu Dr.M.G.R Medical University, Chennai in partial fulfillment of the university regulations for the award of degree of **M.S DEGREE BRANCH-II ORTHOPAEDIC SURGERY** examination to be held in April 2016.

Station: Chennai

Signature of the Candidate

Date:

(Dr.SIVAKUMAR.P)

ACKNOWLEDGEMENT

I express my heartfelt gratitude to the Dean, **Prof.Dr. R. VIMALA M.D.**, Madras Medical College & Rajiv Gandhi Government General Hospital, Chennai for permitting me to do this study.

It is my proud privilege to express my sincere thanks to my beloved and kind hearted Chief **Prof. DEEN MUHAMMED ISMAIL, D.Ortho. M.S (Ortho), D.Ortho** Professor and Director (I/C), Institute of Orthopaedics and Grammatology Madras Medical College & Rajiv Gandhi Government General Hospital, Chennai for his total support in all my endeavors and giving me timely guidance which helped me in conducting the study.

I am grateful to my beloved mentor and guide, **Prof.V.SINGARAVADIVELU, D.Ortho., M.S.Ortho., Ph.D.**, Professor of Orthopaedic surgery, Institute of Orthopaedics and Traumatology, Madras Medical College and Rajiv Gandhi Government General Hospital, Chennai for motivation, advice and valuable criticism, which enabled me to complete my work.

My sincere thanks and gratitude to, **Prof.A.PANDIASSELVAN. M.S Ortho., D.Ortho.** Professor, Institute of Orthopaedics and Traumatology, for his valuable advice and support.

I sincerely thank **Prof.NALLI R.UVARAJ M.S.Ortho., D.Ortho.,** for his advice, guidance and unrelenting support during the study and I also thank **Prof.Sudhir, Prof.Karunakaran, Prof.Manimaran** for valuable support.

I sincerely thank **Dr.Suresh anandan, Dr.Kaliraj, Dr.Muthukumar, Dr.Prabhakaran. Dr.Pazhani, Dr.Senthilsailesh, Dr.Kannan, Dr.Nalli R.Gopinath, Dr.Kingsly, Dr.Muthalagan, Dr.Rajganesh, Dr.Sarathbabu,** Assistant Professors of this department for their valuable suggestions and help during this study.

I also thank all anaesthesiologists and staff members of the theatre and wards for their support during this study.

I am grateful to all my post graduate colleagues for their support in this study. Last but not the least, my sincere thanks to all our patients, without whom this study would not have been possible.

CONTENTS

S.NO	TITLE	PAGE
1	INTRODUCTION	1
2	AIMS AND OBJECTIVES	3
3	APPLIED ANATOMY	4
4	BIOMECHANICS	7
5	REVIEW OF LITERATURE	18
6	MATERIALS AND METHODS	33
7	RESULTS	45
8	DISCUSSION	59
9	LIMITATION	68
10	CONCLUSIONS	69
11	CASE ILLUSTRATIONS	70
12	BIBLIOGRPHY	
13	ANNEXURES	
	1) PROFORMA	
	2) CONSENT FORM	
	3) HARRIS HIP SCORE	
	4) RIVERMEAD VISUAL GAIT ASSESSMENT FORM	
	5) ETHICAL COMMITTEE APPROVAL	
	6) PLAGIARISM SCREEN SHOT	
	7) DIGITAL RECEIPT	
	8) MASTER CHART	

INTRODUCTION

INTRODUCTION

Total hip replacement refers to replacement of a diseased hip joint with an artificial acetabulum and head of femur. It is indicated for arthritis of the hip joint and fracture neck of femur. The extraordinary success of total hip replacements has led to a progressive increase in the number of replacement surgeries done. The clinical research towards various components of hip replacement has led to rapid development but the choice of approach remains surgeon dictated.

The primary aim of total hip arthroplasty is to create a stable, functional and painless hip. The success of total hip arthroplasty depends on the ability of the surgeon to achieve adequate surgical exposure and minimizing complications so as to achieve optimal implant position.

Now a days, the most widely performed approaches for the total hip replacement are the abductor muscle splitting lateral approach and the posterior approach.

There is a difference of opinion among orthopaedic surgeons regarding the best surgical approach for total hip replacement. The proponents of the posterior approach claim better exposure, less blood

loss and easy implant positioning without abductor damage but the proponents of lateral approach site a lower rate of dislocation.

As in literature, none of the studies have provided conclusive evidence on the superiority of one approach over the other, the best approach for a surgeon would be the one that he is very familiar with.

AIMS

AND

OBJECTIVES

AIMS AND OBJECTIVES

The objective of the present study is to analyse the Functional outcome, Radiological outcome and Gait in patients, who underwent total hip replacement through lateral surgical approach and posterior surgical approach in the Institute of Orthopaedics and Traumatology, Madras Medical College and Rajiv Gandhi Government General Hospital, Chennai.

The aim of the study is to prospectively compare the Functional outcome, Radiological outcome and Gait analysis between lateral surgical approach and posterior surgical approach in total hip replacement.

APPLIED ANATOMY

APPLIED ANATOMY

The main function of the hip joint is to provide stability and mobility. This allows the lower limb movement in three motion planes. Another important function of the hip joint is to act as shock absorber to the upper body. It provides stability during activities of weight bearing and also while standing.

The hip joint is a type of ball and socket joint. It joins two bones- “femur and the pelvis.” Acetabulum is a cup shaped depression on either side of the pelvis. The ball and socket of the hip joint is formed by the head of the femur(ball) fitting in to the acetabulum (Socket). This arrangement allows the lower limb three planes of movement that is to move the leg backwards and forwards, to rotate the leg left and right and to move the from side to side.

The acetabulum is at the confluence of ischium, ilium and pubis. It is formed from ossification of the triradiate cartilage during development. It is lined on all sides with cartilage except inferiorly. While weight bearing movement are taking place, this provides cushioning effect to the bones and also provides the joint with minimal friction to rotate in all planes of movement freely and smoothly. The weight bearing upper posterior wall of the acetabulum is especially

heavy, whereas the anterior wall is usually less developed. The acetabular fossa located at the centre of the acetabulum is the thinnest portion of the floor of the acetabulum. Beyond this area damage may be rendered if acetabulum is deepened. In the osteoarthritic hip, this area is thickened and further deepening is possible here. The acetabulum is deepened by the fibrocartilagenous labrum attached to its rim.

The femur is connected to the pelvis by a complex ligament system, which are essential for stability and keeping the hip within its normal movement planes.

The muscles around the hip have two functions. They have to work synergistically and provide the hip with the power to move in all the directions. The muscles also stabilize the entire lower limb during activities of weight-bearing.

Gluteus maximus originates from posterior iliac crest and inserts on the fascia lata and posterior proximal femur. The Gluteus medius and gluteus minimus are broad fan-shaped muscles that originate from the lateral iliac wing and insert onto the greater trochanter. Together, these muscles abduct the hip and prevent lateral sway of the trunk during gait. A knowledge of the gross anatomy of the hip is of paramount importance

for the surgical approach and the technique in relation to orientation and insertion of the prosthetic components.

HIP JOINT



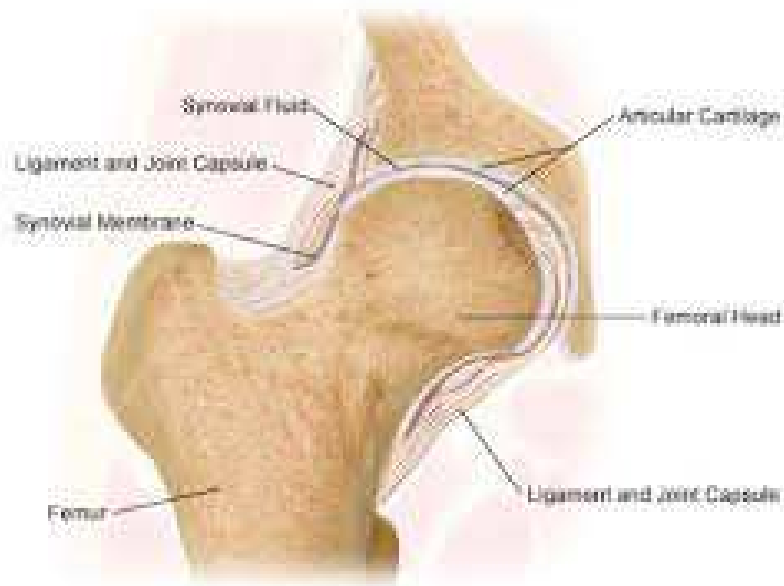

LIGAMENTS OF HIP JOINT



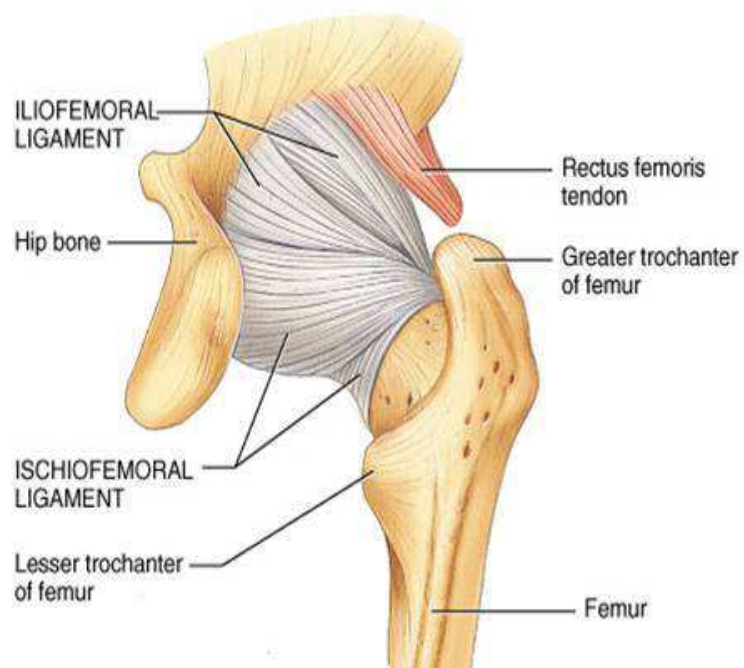

BIOMECHANICS
OF
HIP

BIOMECHANICS

It is important to know the biomechanics of the hip joint as the factors which affect the hip must be understood to prevent the complication and further deterioration of the hip joint.

For the better understanding of the forces that act on the hip, the weight of the body has been compared to a load that is applied to a lever arm that extends from the centre of gravity of the body to the centre of the head of the femur. The abductor muscle force, which acts on a lever arm that extends from the centre of the head of the femur to the lateral part of the greater trochanter, will exert a greater moment to tilt the pelvis, while walking and running, to the same side and an equal moment to hold the pelvis level, when in a one-legged stance. As the “ratio of the length of the lever arm of the body weight to that of the abductor musculature is approximately 2.5: 1, the force of the abductor muscles must approximate 2.5 times the body weight while maintaining the pelvis at level when standing on one leg. The estimated load on the on the head of the femur during the stance phase of gait is equal to the sum of the forces created by the abductor musculature and the weight of the body and is at least thrice the body weight. The load on the femoral head during straight leg raising is also estimated to be the same^[1,2,3].”

The forces on the hip joint act in the coronal plane and also in the sagittal plane to bend the stem posteriorly, because the center of gravity of the body which is in the midline just anterior to the second vertebral body of the sacrum, is posterior to the hip joint axis. During flexion of the loaded hip, as while ascending and descending stairs, arising from a chair or an incline or lifting, the forces acting in this direction are increased.

Forces against the prosthetic head of the femur are directed from a polar angle between 15 and 25 degrees anterior to the sagittal plane of the prosthesis, during the gait cycle. During straight leg raising and stair climbing, the resulting force is applied at a point even further anterior on the femoral head. Retroversion or posterior deflection of the femoral component are caused by such forces.

Hip joint stress may be reduced by changes in the mechanism of the joint, such as leaning on the affected side, increasing the weight-bearing surface of the joint and decreased weight of the patient. Another method of altering the mechanism is the use of a cane on the opposite side.

Total hip prosthesis is expected to perform a mechanical function by transmission of weight load and also transmission of motion. Not only must low frictional resistance be maintained between a joint but also the

torsional force transmitted from the prosthetic femoral head to the socket must be resisted for a successful arthroplasty.

Prosthetic components of total hip arthroplasty must withstand several years of cyclical loading that is equal to 3 to 5 times the weight of the body and at times 10 to 12 times while jogging and running. Increased physical activity and increased body weight will add to the loosening, and hence hip replacement patient should not do these activities.

Forces Acting About The Hip

Forces acting about the hip need to be considered in both the sagittal and coronal planes, in both double and single leg stance.

Double leg stance:

“In the sagittal plane the centre of gravity is located directly above the centre of the femoral heads. No turning moment is therefore generated about the hip; as a result, no muscular forces are required to maintain equilibrium. If the body leans backwards slightly and the centre of gravity moves posterior with respect to the centre of the femoral head, the anteriorly located iliofemoral ligament becomes taut and helps to maintain equilibrium. In the coronal plane the load of the body weight

minus the weight of the legs is distributed equally over the two hip joints, generating equal joint reaction forces(JRF).”

Single leg stance:

“When a single-leg stance is adopted, as occurs during walking, the hip joint acts as a fulcrum in a first-class lever system. The hip therefore allows the body to pivot about its centre with respect to the stance leg. If a single leg is considered to be one-sixth of the body weight, then, with single-leg stance, the remaining five-sixths of the body weight generates a turning moment about the hip. In order to maintain balance, the hip abductors (HAs) contract, generating a counter-moment to maintain equilibrium. The length of the lever arm of the HAs is approximately half the length of the lever arm of the body weight. A HA force almost twice the body weight is therefore required to maintain balance. This force, in combination with the body weight, generates a JRF of almost three times the body weight. The JRF is angled at approximately 14 degree towards the midline, exactly following the primary compressive trabeculae of the femoral head. JRFs can be approximately calculated by summing the HA force and five-sixths of the body weight. However, as the HA force is angled at approximately 20 degree with respect to body weight, accurate calculation of the JRF requires resolution of the HA force into its horizontal and vertical vectors. The vertical component of the HA force is

then combined with the body weight component as they act in the same direction. Pythagorean theorem can then be used to combine this summed vertical vector with the horizontal vector of the HA force to accurately calculate the JRF.”

BIOMECHANICS OF HIP JOINT



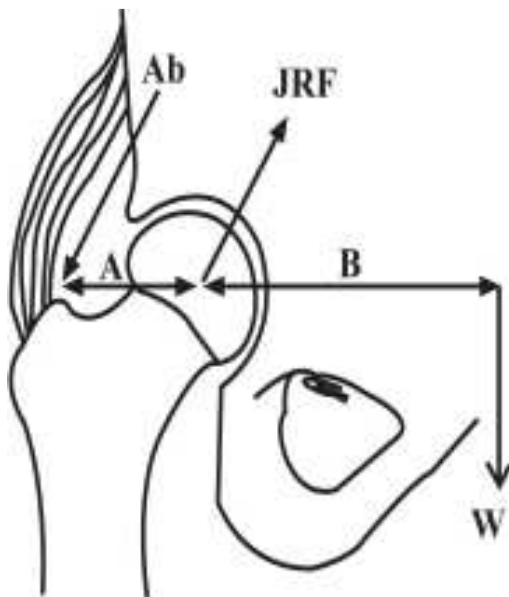

Ab - Abductor force

A - Abductor moment arm

B - Moment arm of body weight

JRF - Joint reaction force

W - Body weight

GAIT

“Human gait is bipedal, biphasic, forward propulsion of centre of gravity, in which there is alternate sinuous movement of head and body, with least expenditure of energy”.

Normal walking requirements are

1. Equilibrium-ability to assume upright posture and maintain balance.
2. Locomotion-ability to initiate and maintain rhythmic stepping.
3. Musculoskeletal integrity-normal bone joint and muscle function.
4. Neurological control-visual, auditory vestibular and sensory motor input

GAIT ANALYSIS

Gait analysis is a Study of human locomotion. Walking consists of a series of gait cycles. A single gait cycle is known as a STRIDE.

GAIT CYCLE

A single gait cycle or stride is defined as a period when one foot contacts the ground to when that same foot contacts the ground again.

Each stride has 2 phases - the Stance Phase which occupies 60% of the gait cycle and the Swing Phase which occupies 40% of the gait cycle.

STANCE PHASE OF GAIT

When the foot is in contact with the ground.

Stance phase has 5 parts: 1.Initial Contact (Heel Strike) 2.Loading

Response (Foot Flat) 3.Midstance 4.Terminalstance (heel raise)
5.Pre-Swing (toe off)

SWING PHASE

When the foot is not contacting the ground. It is the Limb advancement phase. 3 parts of swing phase are: Initial swing, Mid swing and Terminal swing.

GAIT PARAMETERS

Step length Distance between two feet during double limb support. It is measured from the heel of one foot to heel of contralateral foot Stride length -distance one limb travels during the stance and swing phase.

It is measured from the point of foot contact at the beginning of stance phase to the point of contact by the same foot at the end of swing phase
Step time –Amount of time used to complete one-step length

Cadence - Number of steps taken per minute

Walking velocity - Distance travelled per minute

Actions of the Hip Joint During Gait

Acceleration and Heel Strike

“Restraining the forward movement of the lower limb occurs during this interval through the eccentric contractions of hamstring and gluteus maximus muscles acting on the hip joint. This restraining action leaves the hip in a flexed position. The gluteus medius and gluteus minimus contract concentrically abducting the reference limb from a weight bearing position. This involves moving the iliac crest of the reference limb away from the midline (abduction). The iliac crest moves instead of the femur because at heel strike, the foot of the reference limb is in contact with the ground and in a weight bearing position. The femur can not move so the muscles act on the iliac crest which can move. Concomitantly, the non weight bearing hip is hiked upward counterbalancing the effect that gravity wants to exert on the non

reference limb which is about to attain a non weight bearing position. Without the concentric contraction of the hip abductors on the weight bearing reference limb, the opposite hip would tilt downward making it very difficult to swing the limb forward in order to take a step. This type of gait is called Trendelenburg Gait”

Heel Strike to Mid-stance:

“The torso is being pulled over the center of the reference limb as the non-reference limb swings forward. This puts the hip in a neutral position without any direct actions of muscles acting on the hip.”

Mid-stance to Toe Off:

“The non-reference limb is in a non weight bearing stage and is swinging forward as a step is taken. This process drags the torso in front of the reference limb forcing the hip joint of the weight bearing reference limb into an extended position. Once again, this occurs without the direct action of the muscles acting on the reference limb.”

Toe Off to Acceleration :

“During this interval, the reference limb goes from a weight bearing to a non-weight bearing position as the reference limb begins to swing forward ahead of the torso as a step is being taken. Powerful

concentric contractions of the hip flexors, mainly the iliopsoas muscle with help from the adductor muscles bring the hip into a position of flexion. The hip adductors also help the swinging limb move in an inward direction.

This enables the foot to be placed under the pelvis rather than in a position that would be parallel with the shoulder.”

REVIEW
OF
LITERATURE

REVIEW OF LITERATURE

The first surgeon to think that the hip joint could be artificially replaced was Carnochan in 1840. Mould arthroplasty was first introduced in 1925 by Dr. Marius N Smith-Petersen^[4,5] from Boston. He was used reactive synovial like membrane that he found in a piece of glass in the workman's backyard. Dr. Jean Judet along with his brother, Dr. Robert Judet^[6] of Paris (1938), tried to replace the arthritic surfaces of the hip joint using an acrylic like material. The first reported Total hip replacement was done in Germany in 1890 by Gluck^[7] using ivory ball and socket joint. In 1919, Delbet treated femoral neck fractures using a rubber femoral head. The first hip arthroplasty was performed by Phillip Wiles^[8] (1938). McKee and Farrar^[9] of Norwich, used a total hip prosthesis with a metal acetabular cup and the Thompson prosthesis of chromium alloy in 1951. In 1966, Ring^[10] used a prosthesis, which consisted of a metal acetabular cup, which was screwed into the pelvis.

By the early 1960s the complications of infections, loosening, poor metallurgy and foreign body reactions were clearly demarcated. The true revolution for these came in 1958, when Charnley^[11,12] analysed effective methods of replacing both the head of the femur and acetabulum. After analysing animal joint lubrication he developed a concept of low friction arthroplasty. An important part of Charnley's

concept is medialization of cup (centralization of head) and lateralization of trochanter, which increase the length of lever arm of abductor and thereby decreases the force acting on joint which reduces friction and frictional torque and decreases the chances of wear and loosening. But due to his concept subchondral bone at acetabulum is violated which has increased acetabular loosening.

The original technique Charnley^[11,12] used was the anterolateral surgical approach with, anterior dislocation of the hip anterior dislocation of the hip and osteotomy of the greater trochanter, with the patient in the supine position. This approach is unpopular among hip surgeons as reattachment of the separated greater trochanter, posed several problems. Amstutz^[13] modified the Charnley's technique. The difference was that the patient was placed in the lateral position in this technique and osteotomy of the greater trochanter was done through the anterolateral approach. In the Muller technique, the patient is placed in the lateral position through the anterolateral approach the anterior part of the abductor mechanism only is released.

The role of greater trochanter osteotomy in hip replacement is still a debate among some hip surgeons. Those who advocate trochanteric osteotomy argue that surgical exposure is unsurpassed. It is particularly useful in difficult primary arthroplasties such as acetabular protrusion,

stiff hips, hip dysplasia, and posttraumatic cases, as well as in revision arthroplasties. Furthermore, advancement of the abductor mechanism during trochanteric reattachment allows adjustment of soft tissue tension after Total Hip Arthroplasty, thereby avoiding instability.

The demerits of trochanteric osteotomy are greater blood loss, increased operating time, wound haematoma, delayed postoperative weight bearing, trochanteric bursitis, non union of trochanter and breakage of wire^[14].

Numerous surgeons have modified the lateral approach. All modifications of this technique for Total Hip Arthroplasty have a common element: the hip is approached through the interval within the gluteus medius muscle and the tensor fascia lata, some portion of the abductor mechanism is released from the greater trochanteric region, and the femoral head is anteriorly dislocated. The various anterolateral approaches differ in the technique recommended to mobilize the abductors from the greater trochanter.

In 1954 McFarland and Osborne^[15] introduced “ a new surgical approach to the hip joint. This approach was based on their anatomical observation that the vastus lateralis and gluteus medius were in functional continuity with the thick tendinous periosteum covering the greater

trochanter of the femur. The patient is placed lateral position and the vastus lateral is and gluteus medius are detached from their posterior borders and the combined muscle moved forward like a bucket handle. This procedure involves normally detaching thin shell of bone or some spicules of bone from the lateral aspect of the trochanter which is then moved forward.”

Hardinge^[16] (1982) described “a new surgical approach which was based on the anatomical fact that the gluteus medius muscle is inserted in to the greater trochanter by a strong tendon which is wide in its anterior half.

At the junction of the middle and posterior one thirds of the gluteus medius, incision is made in line with the fibers of the muscle. Distally, the incision is made along the anterolateral surface of the femur anteriorly in line with the fibers of the vastus lateralis . The major change described by Hardinge¹⁵ was to leave the posterior portion of the gluteus medius, with its thickest insertion point, undisturbed from the greater trochanter. Avulsion of the repair of the anterior portion of the abductors or direct injury to the superior gluteal nerve may result in residual abductor weakness and limp following this surgical approach.”

In the Dall^[17] modification of this approach “anterior portion of the abductors with an attached thin wafer of bone is removed from the anterior edge of the greater trochanter in order to facilitate their later repair. Bony reattachment of the anterior portions of these muscles facilitates better abductor function.”

Mallory Frndak in 1993 modified the Hardinge^[16] approach “by placing the abductor split more anteriorly and directly over the femoral head and neck of the femur.”

Learmonth^[18] in 1996 described “a modified lateral approach to the hip which exploits the functional continuity of gluteus medius and vastus lateral is and their dense crescentic attachment to the greater trochanter. The gluteus medius is detached and mobilised with gluteus minimus as one unit and it is not incised or split. This facilitates Gluteireattachment and helps to preserve abductor function.”

The anterolateral approach first described by Bardenhauer and later improved by Watson Jones^[19] exposes the hip between the Tensor fascia lata and Gluteus medius interval. After incising superior, anterior and inferior portions of the capsule, hip is dislocated anteriorly. The anterolateral approach is not commonly used now.

The earliest account of a posterior exposure is that of von Langenbeck^[20] (1874), “The gluteus maximus muscle was split in the direction of a line extending from the palpable posterior superior iliac spine to the tip of the Trochanter, in line with the fibers of muscle.”

The Langenbeck approach had been modified by Kocher^[21] in 1907. All Kocher’s incisions served the fundamental principle *primum non nocere*; they were designed to pass between adjacent nerve territories. In the hip joint the tissues were separated between the territories of the superior and inferior gluteal nerves between the gluteus minimus, gluteus medius and tensor fasciae latae on one hand and gluteus maximus on the other. He shifted the approach to anterior border of the greater trochanter and added a distal limb along the line of the shaft of the femur; the upper limb passed obliquely backwards towards the posterior superior spine along or near the upper border of the gluteus maximus. Kocher’s approach was designed to improve the exposure of the acetabulum for the treatment of tuberculosis.

Gibson^[22] in 1950 modified Kocher’s approach. He improved the exposure of the hip by adding release of the two main abductors of the hip namely gluteus medius and minimus muscles.

Moore's approach^[23] (1959) was named "the southern exposure." He divided Gluteus maximus fibres by blunt dissection and cut the short external rotators to expose the capsule. The Gluteus medius is not disturbed by this approach. This is the standard posterior approach most commonly used in practice.

The advantages of the posterior approach^[24] are that it is almost bloodless, rapid and attended by less incidence of shock. The tensor fasciae latae and gluteus maximus, which are so important for the hip joint stability, are not weakened and hence the operation causes no instability.

In posterior fracture-dislocations of the hip joint, direct exposure of the site of the injury is gained. When operation is required to secure replacement of a slipped upper femoral epiphysis the posterior part of the joint with the displaced epiphysis is exposed readily. The approach is ideal for exposure of the sciatic nerve in the buttock, and for dealing with injuries of the gluteal arteries. In arthrodesis of the hip joint the anterior flap may be retracted to allow access to the ilium, which may be required for use as a graft, and the field of implantation of the graft is displayed with the least possible trauma.

Roberts et al.(1984),Vicar et al.(1984),Robinson et al.(1980)^[25,26,27]. reported that the complications following total hip arthroplasty in relation to both approaches are

1. Nerve injuries – sciatic nerve injury is common in posterior approach whereas superior gluteal nerve injury may occur following lateral approach
2. Heterotopic ossification- commoner with lateral approach when compared with posterior.
3. Dislocation – commoner with posterior approach when compared with lateral approach ^[25,26,27].

Acetabular Cup Position:

Dislocation is the dangerous complication of total hip replacement its reported incidence ranges from 0.6% -7.0%.Ali Khan, Brakenbury and Reynolds (1981)^[28] reported that most common surgical error that leads to dislocation was improperly placed acetabular cup. This supports an earlier statement by Lewinnek et al.(1976)^[29] who identified definite association between anterior dislocation and anteversion of the cup. CT scan is the most accurate method of finding the acetabular cup version and inclination following the total hip replacement.

ACETABULAR VERSION



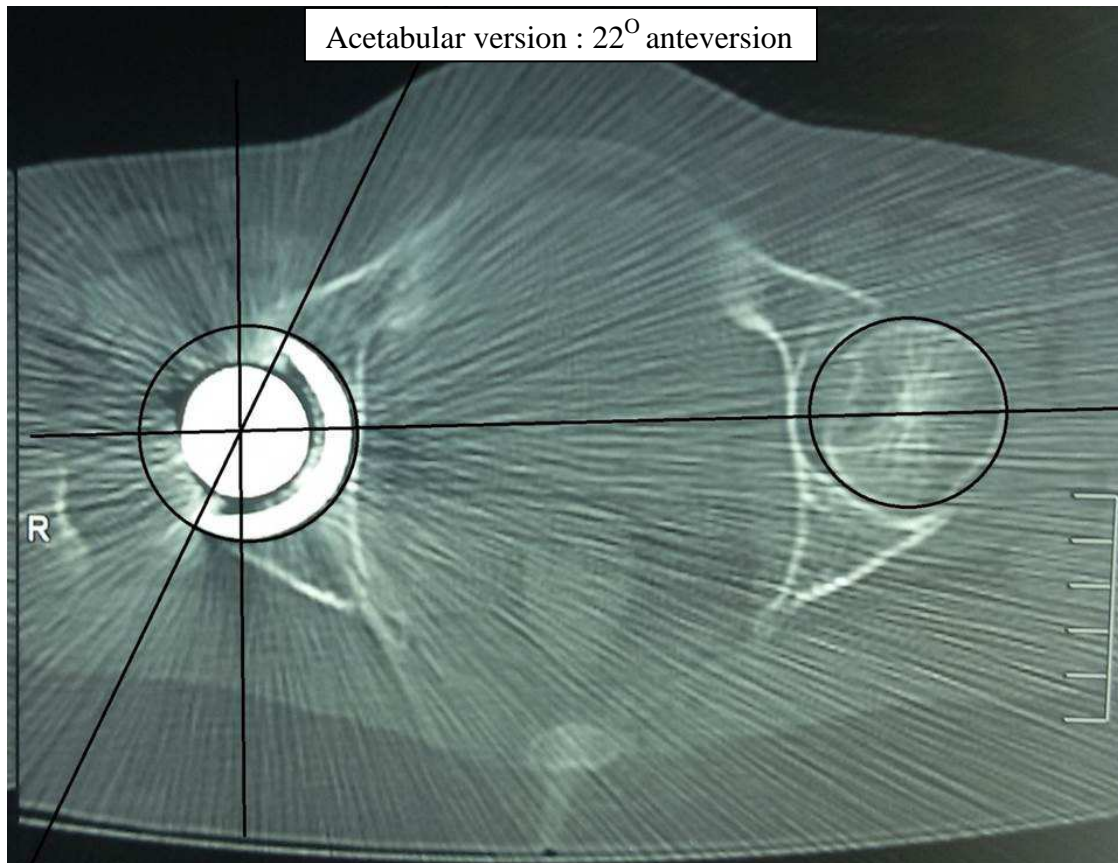

ACETABULAR INCLINATION



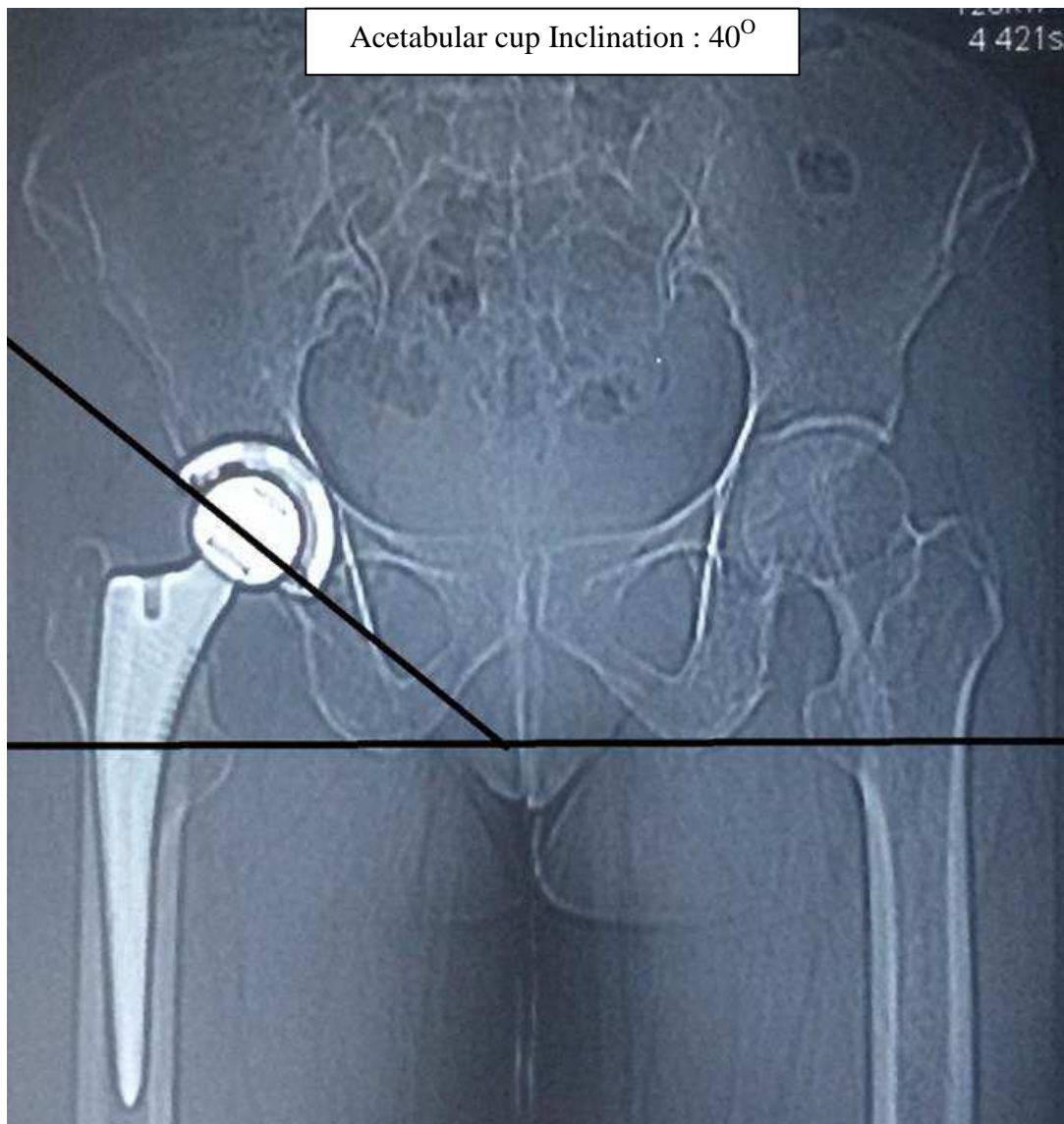

FEMORAL OFFSET

Femoral offset, one of the components of the abductor moment arm, Influences the functions of hip abduction. Increasing the abductor moment arm after total hip arthroplasty has several advantages.

The relationship between the femoral offset or abductor moment arm and other parameters like range of motion, stability of the hip joint and strength of the abductor muscle has been dealt with in many previous reports.

“Greater femoral offset will increase the abductor moment arm and this increase will reduce the abductor force needed for walking.”

Definition of femoral offset “The perpendicular distance from the long axis of the femur to the center of rotation of the femur (femoral head center).”

Charnley (1979)^[12] considered it to be a factor under the control of the surgeon at the time of hip replacement surgery; the more lateral position of the femur with greater offset was said to increase the range of motion and decrease the incidence of impingement of the femur on the pelvis. An increase in femoral offset (and hence of the lever arm of the abductor muscles) will also, theoretically, increase the strength and

mechanical advantage of the abductors. Finally, a greater femoral offset will increase stability by improving soft tissue tension and preventing impingement. The surgeon can achieve increased offset during surgery by selecting high offset femoral prostheses and/or a low neck shaft angle prostheses. Surgeons can achieve good biomechanical function of the hip by restoring adequate femoral offset and through proper implant reconstruction^[30].

Impingement is either bone on bone or stem on cup. Stem on cup is caused by very small horizontal offset and incorrect matching of the cup and stem position. Incorrect reconstruction of the vertical offset causes bone on bone impingement.

FEMORAL OFFSET



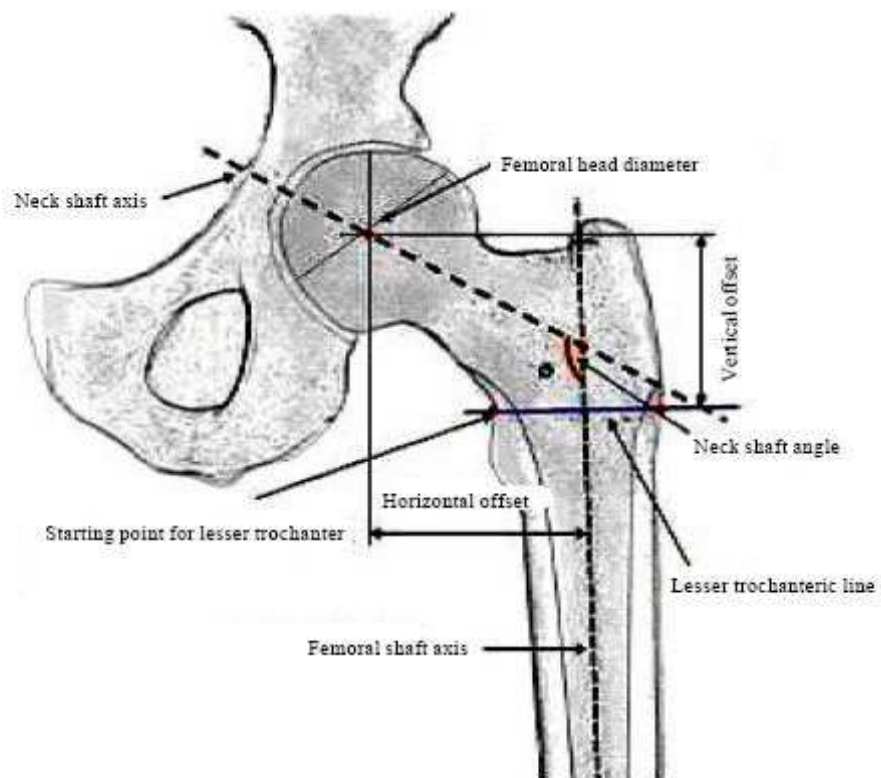

TRENDELENBURG TEST

Trendelenburg gait is a study of biomechanics and the gluteus medius and minimus muscles. In 1897 Friedrich Trendelenburg described a test which he found useful in determining the hip abductor muscle function integrity, with specific reference to progressive muscular atrophy and congenital dislocation of the hip (Rang 1966). “The examiner observes the angle between the pelvis (the line joining the iliac crests) and the ground while standing behind the patient.” Hardcastle and Nade^[31] in 1985 described the various responses of Trendelenburg test.

During the clinical assessment of patients it is important to do functional assessment of a joint. Because of limitation of space, Observation of the gait is not performed frequently. In a confined space, functional assessment of the hip abductor is done by the Trendelenburg test, and is a much more valuable clinical sign than many other static tests.

In this study we used the response as classified by Dr.V.S.Pai^[32] from New Zealand in 1996.

TRENDELENBURG TEST



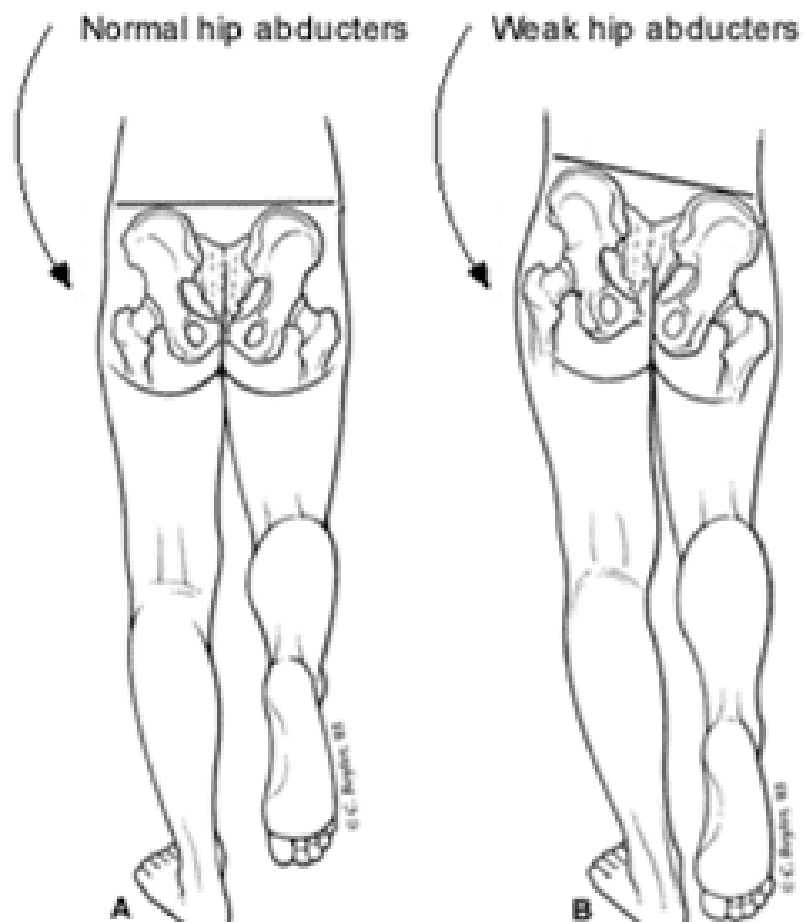

MATERIALS

AND

METHODS

MATERIALS AND METHODS

A prospective study was done in patients undergoing total hip replacement from January 2014 to May 2015 in the Institute of orthopaedics and Traumatology, Rajiv Gandhi Government General hospital, Chennai.

20 patients were included in the study out of which 9 were male and 11 were females.

INCLUSION CRITERIA

1. Age more than twenty years
2. Unstable hip
3. Arthritis hip

EXCLUSION CRITERIA

1. Age less than twenty years
2. Infection
3. Neurological disease or history of sciatica with neurological signs.
4. Revision Total hip arthroplasty
5. Psychiatric illness

Diagnosis included chronic arthritis secondary to primary osteoarthritis, a vascular necrosis, inflammatory conditions namely Ankylosing spondylitis, Rheumatoid arthritis, and non union neck of femur.

10 patients underwent lateral muscle splitting approach and 10 underwent posterior gluteal splitting approach by 2 senior arthroplasty surgeons who have vast experience in the specific surgical approach they perform.

LATERAL APPROACH

The modified Hardinge^[33] approach was used in 10 cases.

“For lateral approach, under spinal anaesthesia, patient was positioned in lateral position with the affected side up and stabilised with pubic support. Posteriorly directed lazy-J incision centered over the greater trochanter was made. The fascia lata in line with the skin incision and centered over the greater trochanter was divided. The tensor fasciae latae was retracted anteriorly and the gluteus maximus was retracted posteriorly. Exposing the insertion of the gluteus medius and the origin of the vastus lateralis. The tendon of the gluteus medius was incised obliquely across the greater trochanter leaving the posterior half still attached to the trochanter. The incision carried proximally in line with

the gluteus medius fibers at the junction of the anterior and middle One thirds of the muscle. Distally, the incision was carried posteriorly in line with the fibers of the vastus lateralis down to bone along the anterolateral surface of the femur. The tendinous insertions of the anterior portions of the gluteus minimus and vastus lateralis muscles was elevated. The thigh was abducted to expose the anterior capsule of the hip joint. The capsule is incised and hip dislocated. During closure, tendon of the gluteus medius is repaired with non absorbable braided sutures.”

LATERAL APPROACH

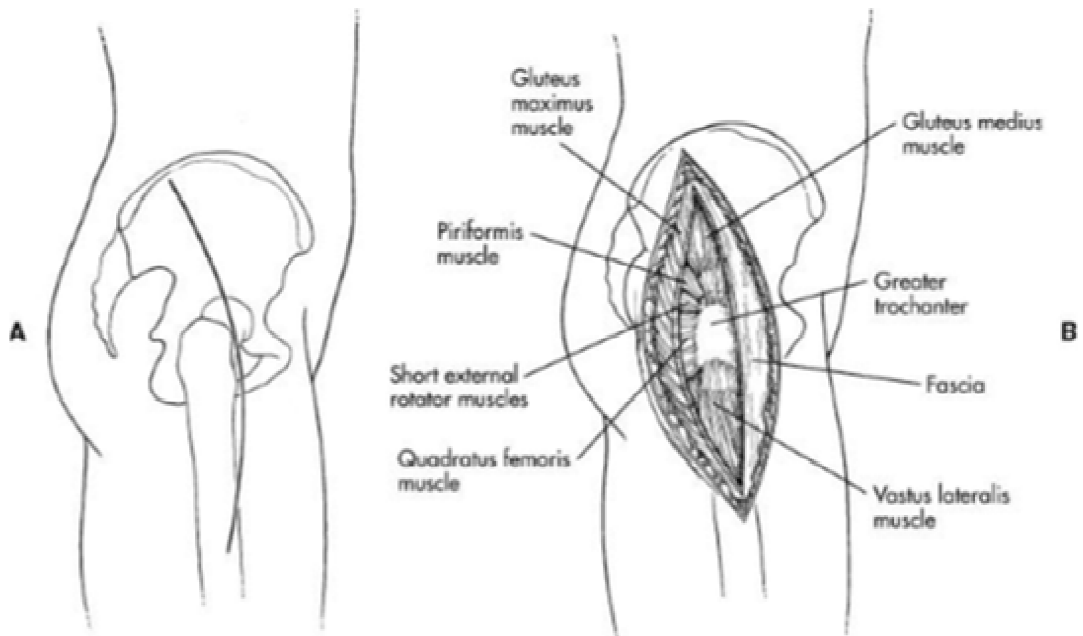

POSTERIOR APPROACH

The posterior approach^[23] was used in 10 cases.

In Posterior approach^[23] “ under spinal anaesthesia, patient was positioned in lateral position with the affected side up and stabilised with pubic support. The incision was started approximately 10 cm distal to the posterior superior iliac spine and extend it distally and laterally parallel with the fibers of the gluteus maximus to the posterior margin of the greater trochanter. Then the incision was directed distally 10 to 13 cm parallel with the femoral shaft. The deep fascia was exposed and divided in line with the skin incision. Fibers of the gluteus maximus was separated by blunt dissection and care was taken not to disturb the superior gluteal blood vessels in the proximal part of the exposure. The proximal fibers of the gluteus maximus retracted proximally and the greater trochanter exposed. The distal fibers were retracted distally and their insertion into the linea aspera in line with the distal part of the incision was partially divided. Next, the short external rotators were divided at their femoral insertion and the muscles were retracted medially. The posterior part of the joint capsule is now well exposed and was incised it from distal to proximal along the line of the femoral neck of the femur to the rim of the acetabulum. The thigh and knee were flexed at 90 degrees, internally rotated, and the hip was dislocated posteriorly.”

POSTERIOR APPROACH



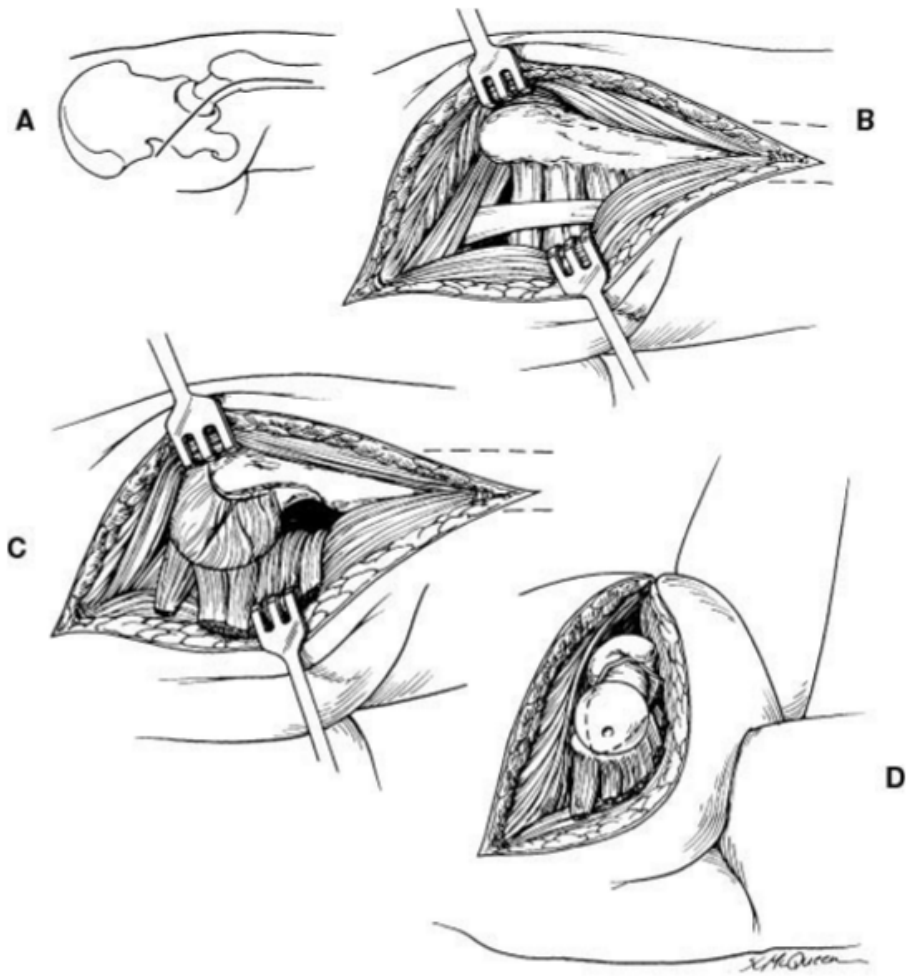

The femur and acetabulum are reamed to appropriate sizes and the prosthesis is inserted. Fixed suture length method was used intraoperatively to assess the correction of limb length discrepancy.

Beginning on the next day morning of surgery, all patients received Low molecular weight heparin and mechanical prophylaxis for thromboembolism in the form of ankle foot pump exercises and calf muscle squeezing. Postoperatively, all patients followed a physical therapy regimen while in bed, including isometric knee extension and hip abduction, beginning on the first postoperative day.

Ambulation also was permitted on the second postoperative Day after drain removal and radiograph. All Patients treated with uncemented arthroplasties were allowed full weight bearing with crutches, beginning on the second postoperative day. Compliance of patients was excellent in all groups. All these patients were examined 3 months postoperatively for assessment.

The functional outcome of hip surgery is assessed using Harris Hip Score (HHS)^[34], which has a maximum of 100 points.

The domains include pain (44 points), Function (47 points), Deformity (4 points) and Range of motion (5 points).

Function is subdivided into activities of daily living – 14 points and gait – 33 points.

A Score of 90-100 means excellent results, 80-90 being good, 70-79 fair, and below 70 poor. It is assessed after surgery to determine functional outcome.

A Score of 90 to 100 means excellent results, 80 to 90 being good, 70 to 79 fair, and below 70 poor. It is assessed after surgery to determine functional outcome.

RADIOLOGICAL ASSESSMENT

Measurement of acetabular version on CT scan

In this study we used following methods which were modification from Murray's concept^[35], to measure acetabular version. In CT axial view the largest section of the acetabular component was selected. We then drew circles along the margin of the implant or of the acetabulum. To set the true centre of both hips we have drawn a first line that connect the centre of both the hip joints and a second line perpendicular to the first. Finally, we drew a third line from the most anterior point of the component to most posterior point. We then measured the angle between

the second and third lines and calculated the version. The version from CT scan was regarded as the reference standard for acetabular version^[36].

Anteroposterior pelvic and hip radiographs were taken postoperatively with the ankles 20 cm apart and the feet 15 degrees internally rotated.

The horizontal offset and vertical femoral offset ratio was measured by a single observer from each radiograph. Horizontal femoral offset is “the distance between the centre of rotation of the head of the femur and a line bisecting the long axis of the femur.” Vertical femoral offset is “the distance from the centre of rotation of the head of the femur to top of the lesser trochanter.”

The femoral offset ratio is deduced by dividing the normal hip joint horizontal and vertical femoral Offset by the replaced hip joint horizontal and vertical femoral Offset.

To assess limb length discrepancy, the limb length was measured from the anterior superior iliac spine to the medial malleolus using inch tape.

Trendelenburg test was done postoperatively to assess the abductor muscle strength.

In this study we use the response as classified by Dr.V.S.Pai^[32] from New Zealand in 1996. According to him, the response is classified as

1. “1. Normal – if the pelvis on the non stance side is elevated high up and maintained for 30 seconds.
2. Elevation of the pelvis on the non stance side present but not maximal
3. Pelvis is elevated on the non stance side but not maintained for 30 seconds
4. No elevation of the pelvis on the non stance side
5. Drooping of the pelvis
6. Non valid response – presence of hip pain, uncooperative patient .”

In this study 1 and 2 were considered normal Responses 3, 4, 5 and 6 were considered positive.

VISUAL GAIT ANALYSIS was assessed postoperatively using Rivermead visual gait analysis (RVGA) method described by S.E.Lord et al.^[37] from Rivermead rehabilitation centre, Oxford, UK IN 1998.

The RVGA comprises “2 observations of the arms covering both stance and swing of gait, and 18 observations of the trunk and lower limb:

11 observations of the stance phase and 7 of the swing phase of gait. The observations apply to only one side at a time.”

“A four-point scale was used to quantify the degree of abnormality for each of the component items: 0 - normal, 1 -mild, 2 -moderate and 3-severe. A global score can be calculated by summing the total numbers of deviation scores, range from 0 (normal gait) to 59 (grossly abnormal gait).”

Patient is viewed from the front, side, and behind . The following are noted

1. The head position.
2. Shoulders - depressed, elevated, protracted, or retracted.
3. Amount of arm swing -increased, decreased or normal
4. The trunk -backward or forward lurch or a list to the L or R
5. The pelvis -hiked, level, fixed, or dropped
6. The hip -an adducted or abducted posture extension, flexion, rotation, circumduction.
7. The knee - flexion, extension, and general stability
8. The foot - proper push off and pronation and supination.

Clinical records from hospital charts were evaluated for complications such as wound drainage, hematoma, dislocation, infection,

deep venous thrombosis, pulmonary embolus, neurologic and vascular problems.

All variables in this study were entered into the database and computed using SPSS version 20.0 for windows programme and were analyzed statistically, comparing the posterior approach patients with the lateral approach patients.

The statistical analysis involved comparing means of various parameters with resultant p values that are given with 95% confidence intervals.

RESULTS

RESULTS

Total hip replacement were performed in 20 patients of which 10 patients underwent Lateral approach ^[33] and 10 patients underwent posterior approach^[23].The mean age was 50.1 years (27– 71) in the lateral approach group. The mean age was 52.6 years (40– 70) in the posterior approach group. All patients underwent uncemented total hip replacement with same type of implants.

In posterior surgical approach group 80% of patients were 40 -60 years of age, in the lateral approach group 40% of patients were less than 40 years and 30% were more than 60 years.

In posterior surgical approach group 70% of patients were females, 30% were males and in the lateral approach group 40% of patients were males and 60% were females.

Sex Distribution



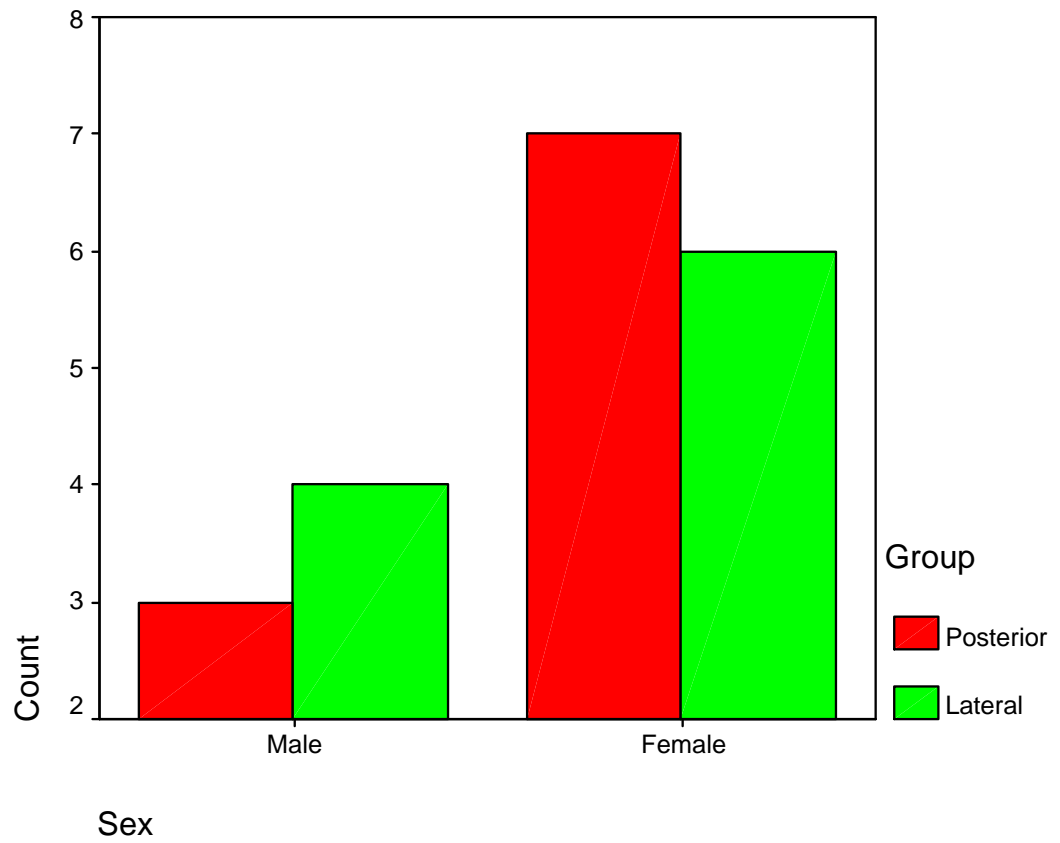

Procedure duration was assessed during the surgical procedure in both lateral surgical approach group patients and posterior surgical approach group patients. The mean Procedure duration in posterior approach group was 80 min and mean Procedure duration in lateral approach group was 110.50 min. The Procedure duration in posterior approach group was shorter than the lateral approach group. It is not statistically significant (P value:0.001).

Procedure Duration

Procedure Duration (min)	Group	N	Mean	Std. Deviation	Std. Error Mean	T-Test P Value
	Posterior	10	80.00	16.330	5.164	0.001
	Lateral	10	110.50	13.427	4.246	

Blood loss was assessed during the surgical procedure in both lateral surgical approach group patients and posterior surgical approach group patients. The mean Blood loss in posterior approach group were 287.0 ml and mean Blood loss in lateral approach group were 308ml. There is less blood loss in posterior approach group than the lateral approach group, even though it is not statistically significant (P value:0.571).

Blood Loss

Blood loss (ml)	Group	N	Mean	Std. Deviation	Std. Error Mean	T-Test P Value
	Posterior	10	287.00	103.928	32.865	.571
	Lateral	10	308.00	49.171	15.549	

Limb Length Discrepancy was assessed post operatively in both lateral surgical approach group patients and posterior surgical approach group patient clinically. The mean limb length Discrepancy in posterior approach group were 0.020 and in lateral approach group were 0.120. There is better correction of limb length discrepancy in posterior approach group than the lateral approach group, even though it is not statistically significant (P value:0.147).

Limb Length Discrepancy

Limb length Discrepancy Post Op	Group	N	Mean	Std. Deviation	Std. Error Mean	T-Test P Value
	Posterior	10	.020	.0632	.0200	.147
	Lateral	10	.120	.1989	.0629	

Horizontal and vertical femoral offset ratio were evaluated postoperatively, in both lateral surgical approach group patients and posterior surgical approach group patients using the radiography. The mean Horizontal and vertical femoral offset ratio in posterior approach group were 0.980 and 0.990 respectively and mean Horizontal and vertical femoral offset ratio in lateral approach group were 0.980 and 1.060. Although there is better vertical femoral offset ratio in posterior approach group than the lateral approach group, there is no difference in mean horizontal offset ratio. Although it is not statistically significant.

Femoral Vertical offset ratio

Femoral Vertical offset ratio	Group	N	Mean	Std. Deviation	Std. Error Mean	T-Test P Value
	Posterior	10	.990	.0316	.0100	.064
	Lateral	10	1.060	.1075	.0340	

Femoral Horizontal offset ratio

Femoral Horizontal offset ratio	Group	N	Mean	Std. Deviation	Std. Error Mean	T-Test P Value
	Posterior	10	.980	.0422	.0133	1.000
	Lateral	10	.980	.0422	.0133	

Evaluation of acetabular cup version was performed postoperatively, in both lateral surgical approach group patients and posterior surgical approach group patients using the computerised tomography. The mean acetabular cup version in posterior approach group were 24.50 and mean acetabular cup version in lateral approach group were 27.10. There is better acetabular cup version in posterior approach group than the lateral approach group, eventhough it is not statistically significant (P value : 0.667).

ACETABULAR CUP VERSION

Acetabular cup Version	Group	N	Mean	Std. Deviation	Std. Error Mean	T-Test P Value
	Posterior	10	24.50	13.377	4.230	.667
	Lateral	10	27.10	13.195	4.173	

Evaluation of acetabular cup inclination was performed postoperatively, in both lateral surgical approach group patients and posterior surgical approach group patients using the computerised tomography. The mean acetabular cup inclination in posterior approach group were 39.50 and mean acetabular cup inclination in lateral approach group were 38.30. There is better acetabular cup inclination in posterior approach group than the lateral approach group, eventhough it is not statistically significant (P value:0.746).

ACETABULAR CUP INCLINATION

Acetabular cup Inclination	Group	N	Mean	Std. Deviation	Std. Error Mean	T-Test P Value
	Posterior	10	39.50	9.789	3.096	.746
	Lateral	10	38.30	6.129	1.938	

Evaluation of gait was performed at the end of 3 months postoperatively, in both lateral surgical approach group patients and posterior surgical approach group patients. The mean Rivermed gait score in posterior approach group were 2.50 and mean Rivermed gait score in lateral approach group were 3.20. There is better improvement of gait in posterior approach group than the lateral approach group, even though it is not statistically significant (P value:0.711).

RIVERMEAD VISUAL GAIT SCORE AT 3 MONTHS POST OP

Rivermead visual gait score at 3 months post op	Group	N	Mean	Std. Deviation	Std. Error Mean	T-Test P Value
	Posterior	10	2.50	5.276	1.668	.711
	Lateral	10	3.20	2.616	.827	

Functional outcome were assessed postoperatively in both the lateral surgical approach group patients and posterior surgical approach group patients using the Harris Hip Score system^[34]. Among the posterior approach group patients 30% of patients had excellent outcome, 60% of patients had good outcome, 10% had poor outcome. Among the lateral approach group patients 20% of patients had excellent outcome, 60% of patients had good outcome, 20% had fair outcome. Among the excellent outcome patients 60% of the patients were posterior approach group. Patients from the posterior approach group had better functional outcome than the lateral approach group patients, even though it is not statistically significant (P value: 0.362).

Harris Hip Score at 3 months post op

			Group		Total	Pearson Chi-Square Tests P value
			Posterior	Lateral		0.362
Harris Hip Score at 3 month post op	Excellent	Count	3	2	5	
		% within excellent	60.0%	40.0%	100.0%	
		% within Group	30.0%	20.0%	25.0%	
	Good	Count	6	6	12	
		% within good	50.0%	50.0%	100.0%	
		% within Group	60.0%	60.0%	60.0%	
	Fair	Count	0	2	2	
		% within fair	.0%	100.0%	100.0%	
		% within Group	.0%	20.0%	10.0%	
	Poor	Count	1	0	1	
		% within poor	100.0%	.0%	100.0%	
		% within Group	10.0%	.0%	5.0%	

Harris Hip Score at 3 months post op

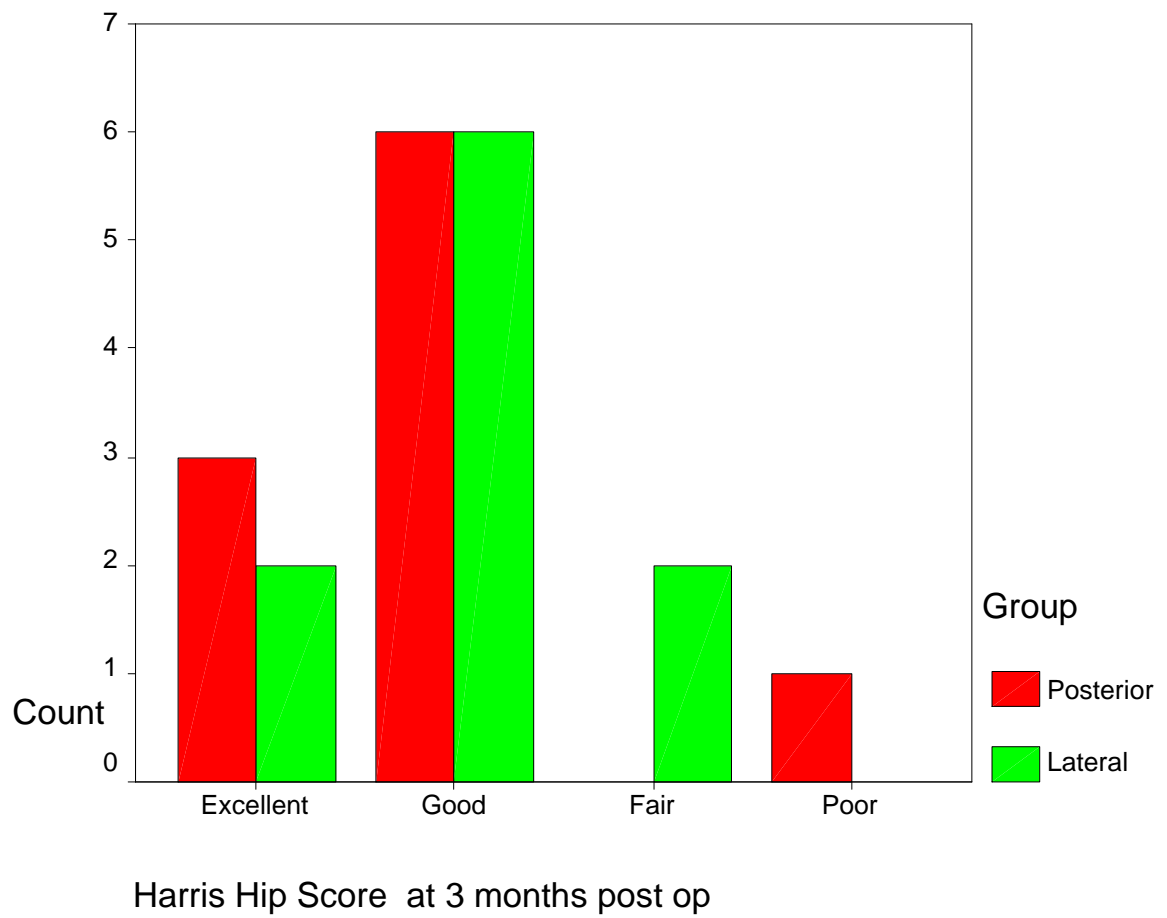

Complications were assessed intraoperatively and postoperatively in both the lateral surgical approach group patients and posterior surgical approach group patients. Among the lateral approach group patients 30% of patients developed trendelenburg test positive and none of the posterior approach group patients had trendelenburg test positive. one patient had posterior dislocation in the posterior approach group patients but no dislocation were encountered in the lateral approach group patients.

COMPLICATIONS

			Group		Total	Pearson Chi-Square Tests P value
			Posterior	Lateral		
Complication	Nil	Count	9	7	16	0.119
		% within Complication	56.3%	43.8%	100.0%	
		% within Group	90.0%	70.0%	80.0%	
	Trendelenburg test Positive	Count	0	3	3	
		% within Complication	.0%	100.0%	100.0%	
		% within Group	.0%	30.0%	15.0%	
	Posterior dislocation	Count	1	0	1	
		% within Complication	100.0%	.0%	100.0%	
		% within Group	10.0%	.0%	5.0%	

COMPLICATIONS



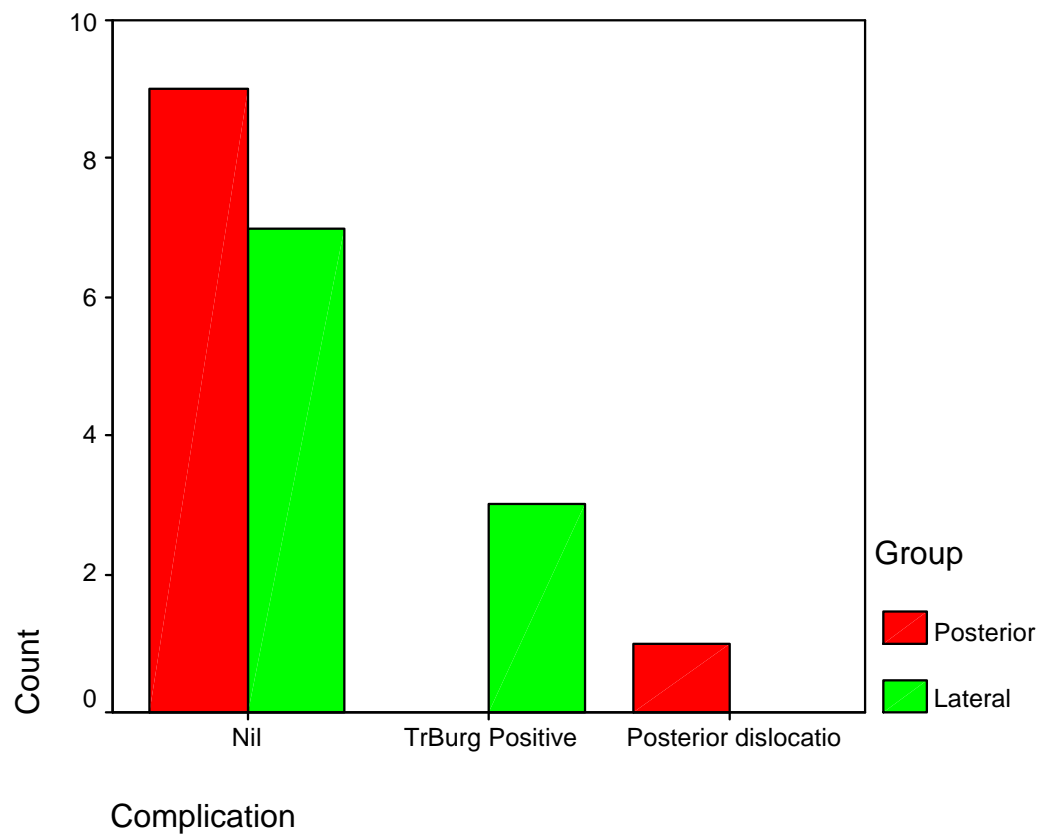

DISCUSSION

DISCUSSION

Surgical exposure is fundamental to the end result in hip arthroplasty.

In total hip arthroplasty ,many surgical approachescan be used. The two most commonly used approaches are “the posterior^[23] and the lateral (Modified Hardinge type)^[33] approaches”.

These two approaches were studied because they are the two most frequently performed approaches and they provide goodsurgical exposure for total hip arthroplasty.

Although several studies have been done to compare the merits of these two approaches, no study has been able to demonstrate the superiority of one over the other.

The issues involved in selecting a surgical approach are addressed in this study.

Woo (1982)^[38]; Paterno (1997); Li(1999)reported-“ The posterior approach is generally considered to be easy to perform, using less extensive tissue dissection, which gives shorter operation times, and less blood loss. It allows a good exposure of the femur that may reduce the risk of femoral fracture during the procedure. It is considered to be

associated with less problems with gait since the abductor muscles are not dissected. However, it is often more difficult to see the acetabulum and increased rates of dislocation have been reported. It also has higher incidences of sciatic nerve injury and femoral stem loosening.”

In our prospective study of both the approaches, it was found that the operative time and blood loss to favour posterior group, even though blood loss was statistically insignificant, operative time shows statistical significance.

The advantages of the lateral approach are that it provides adequate exposure of both proximal femur and acetabulum^[39], thereby allowing proper acetabular cup positioning and decreased incidence of hip dislocation^[40,41]. There is also decreased incidence of sciatic nerve injury, because the nerve is away from the surgical field and also preserves the posterior joint capsule. However, the disadvantages are that there are increased chances for the superior gluteal nerve^[42,43] and the gluteus medius muscle to get injured. This may result in delayed recovery of strength of the abductor musculature and cause Trendelenburg gait.

Schuhand Zieler^[44]reported – “abductor muscle avulsions were present in 3.5 % of 372 patients after primary total hip arthroplasty. Total hip arthroplasty through lateral or anterolateral approach is popular in Europe and North America. Transgluteal approaches necessitate violation of the trochanteric attachment of the hip abductors. Although avulsion of hip abductors following hip arthroplasty is not common, it is nonetheless a debilitating condition. It can give rise to intractable pain, limp, inefficient gait pattern and lead to instability of hip and tiredness.”

Our study assessed gait visually using the Rivermead visual gait assessment form for comparing the gait following total hip replacement. Though there is a more improvement in the posterior group compared to the lateral, which is statistically insignificant.

Miozzari HH, Dora C, Clark JM, Nozzle HP (2010)^[45]reported- “Trans-osseous repair using nonabsorbable sutures to reattach the abductor mechanism to the greater trochanter seems to be the favoured option.”

In our study abductor muscles were reattached to the greater trochanter using non-absorbable braided sutures.

The main aim of total hip arthroplasty is to improve the function and decrease pain. Barber^[46] in 1996 compared “28 total hip replacement

operated on using the posterior approach versus 21 hips using the direct lateral approach. Uncemented implants were used in both approaches. At 2 years follow-up, one hip dislocation was recorded in posterior approach group due to retroverted acetabular version. A Trendelenburg test as well as a limp score and an abductor power score were recorded without significant differences between groups. This is the only study which assessed Harris hip score and found both groups improved their postoperative score to obtain the same mean score of 94 at the end of 2 years and found it is not significant.”

In this study we used Harris hip score to evaluate the postoperative outcome. We assessed at the end of 3 months for comparing the early functional outcome between the lateral and posterior approaches. Though there is a significant improvement in the overall functional outcome in posterior approach group, it is of doubtful significance.

Mulliken et al.^[47] (1998)-“ review of 770 total hip replacements via the lateral approach, found a 10% incidence of moderate or severe limp at 2 years, but there was no comparative posterior approach group.”

Baker and Bitounis (1989)^[42]-“ found more positive postoperative Trendelenburg tests after the lateral approach than after the posterior one

and considered that this weakness was due to detachment of the gluteal flap, although they did not quantify abductor strength.”

Ramesh et al.^[48] 1996, Baker and Bitounis 1989 reported “violation of the ‘safe zone’ (Comstock et al. 1994)^[49] within 5 cm of the greater trochanter may damage the superior gluteal nerve and thus further risk of abductor muscle weakness^[46].”

However, as Kenny et al.^[50] (1999) found “ the role of nerve injury in the production of postoperative abductor weakness is not clear as EMG evidence of acute nerve injury does not correlate with the clinical findings of weak abduction.”

Baker^[42](1989), Barber^[46](1996) and Downing^[51](2001)studied “The presence of a postoperative Trendelenburg gait and found no significant difference between posterior versus direct lateral surgical approach.”

In our prospective study of both the approaches, it was found that 3 patients in lateral approach group had trendelenburg test positive and whereas none in the posterior approach had it positive. The postoperative Trendelenburg test seems to favour posterior group but this is statistically insignificant.

Baker^[42](1989) and Weale^[52] (1996) studied Nerve palsy or injury and compared “22 participants operated on by the posterior approach to 20 operated on by the direct lateral one. Incidence of nerve injury (sciatic, obturator, femoral nerves) was reported at 4 weeks from operation. He used electromyographic study. Baker observed only superior gluteal nerve palsies. A significant difference between posterior versus direct lateral surgical approach was found in favour of less nerve injuries with the posterior approach. However, when looking at each type of nerve palsy separately, no significant difference was found between each type of surgical approach.”

Downing^[51](2001) compared “49 total hip arthroplasties done by the posterior approach versus 51 hips by the direct lateral approach for 100 participants. All participants had cemented stems, but the type was different in each group. Follow-up was done at 3 and 12 months. Twenty seven participants were lost to follow-up. Four participants had a hip dislocation, 1/49 (2.0%) in the posterior approach group versus 3/51(5.9%) in the direct lateral approach group. The difference was not statistically significant between the groups. Trendelenburg tests were reported at 12 months from surgery without difference between groups.”

In our study group complications were assessed intra operatively and postoperatively in both the lateral surgical approach group and

posterior surgical approach group. One patient had posterior dislocation in the posterior approach group but no dislocations were encountered in the lateral approach group. On analysing the cause for dislocation it was found that dislocation was due to the retroverted acetabular cup (5 degree of retroversion). This complication can be prevented by stabilising the patient in proper lateral position with pubic support, identifying the transverse acetabular ligament (TAL) and using the TAL as a guide for acetabular cup placement. The acetabular component is aligned parallel to the plane between the TAL and the acetabular labrum and the results showed a very low rate of dislocation. The acetabular cup is too anteverted, if the bone and TAL is well seen anteriorly, cup is retroverted if the TAL is not seen anteriorly and bone is seen posteriorly.

Callanan et al.^[53] reported that “The orientation of the acetabular cup in a primary THA is important to low dislocation rates, liner fracture, and wear. While several studies suggest optimal orientation ranges, most indicate acceptable anteversion from 0 to 30 degree and acceptable inclination from 30 to 50 degree. Cup angles that stray outside the optimal ranges are linked to those complications, the most common being dislocation of the prosthesis. Dislocations affect an estimated 1% to 5% of THAs performed. Cup orientations that fall within the acceptable ranges have much lower incidence of all types of dislocations. High

angles of inclination (55–69) are linked to higher rates of dislocation and recurrent dislocations. Highly anteverted cups correlate with an increased incidence of anterior dislocation while retroverted cups correlate with an increased risk of posterior dislocation. A commonly used range of acceptable angles is the safe zone established by Lewinnek et al.^[29] (5–25 degree of anteversion and 30–50 degree of abduction), which is based on an increased dislocation risk for angles outside of these ranges.

Archbold et al^[54] recommended “a technique in which the acetabular component is aligned parallel to the plane between the TAL and the acetabular labrum and their results showed a very low rate of dislocation. However, in this study no assessment of post-operative acetabular component orientation was made.”

In our prospective study of both the approaches, it was found that the acetabular cup version and inclination slightly seems to favour posterior group but this is statistically insignificant.

Limb length discrepancy, vertical and horizontal offset, If not corrected during total hip replacement can adversely affect the functional outcome of the surgery. Conventional methods of intraoperative limb length measurement are based on the distance between 2 reference points marked on the pelvis and femur. Charnley et al. (1979)^[55] reported- “The

greater trochanter is used as an intraoperative landmark for leg-length assessment.”

The location of the reference point on the pelvis varies in each case. The reference can be iliac fixation pins, intra operative callipers, infracotyloid pins, and fixed suture lengths. Della Valle CJ et al.^[56] reported that-“For these devices to work properly, the operating table must be level with the floor and the position of the hip must be reproduced precisely in all planes before and after reconstruction is performed”.

In our study, in the posterior approach group intraoperative limb length measurements were assessed using fixed suture length method. In the posterior approach group, 30% of the patient had release of the gluteus maximus insertion to obtain normal horizontal offset, This was assessed intraoperatively using the piriformis attachment in the piriformis fossa as a guide. We were able to get better limb length correction, verticle offset and Horizontal offset in posterior approach group than lateral approach group.

LIMITATION

LIMITATIONS

There are a few limitations in our study namely

1. It is not randomized and not double blinded.
2. Sample size is small.
3. Selection bias – patients in both groups are not matched.
4. Short term follow up.

CONCLUSION

CONCLUSION

According to our study, equally good results can be obtained in total hip replacement surgery using either the lateral approach or the posterior approach. The good results in both the groups may be due to the experience of the surgeons who performed their usual approach. In this study the functional outcome, Radiological outcome and gait are equally good in both lateral and posterior approach.

It was observed that fixed suture method in the posterior approach group was able to achieve excellent vertical femoral offset and correction of limb length discrepancy. Likewise, malpositioning of the acetabular cup can be prevented by using the transverse acetabular ligament (TAL) as a guide for acetabular cup placement.

Postoperative abductor weakness has many causes and we believe good surgical technique and awareness of the anatomy of the nerve supply are key factors in preserving good abductor strength.

CASE ILLUSTRATION

Case : 1

46 years male presented with fracture neck of femur Rt. Underwent uncemented total hip arthroplasty through posterior approach.

Duration of surgery	:	65 min
Blood loss	:	200 ml
Harris Hip Score	:	Excellent
Rivermead visual gait score at 3 months	:	0/59
Postoperative Limb length discrepancy(LLD):		Nil
Trendelenburg test	:	Negative

Pre operative X-Ray



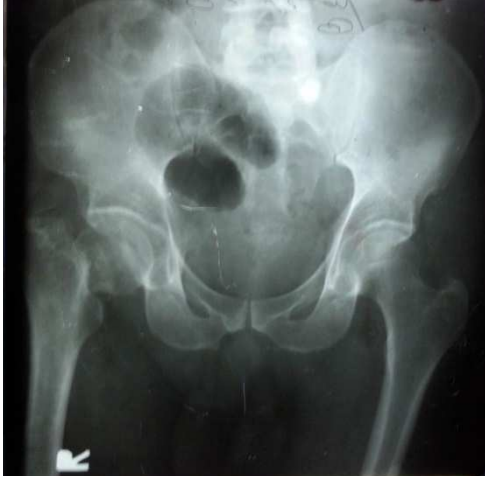

Post operative X-Ray



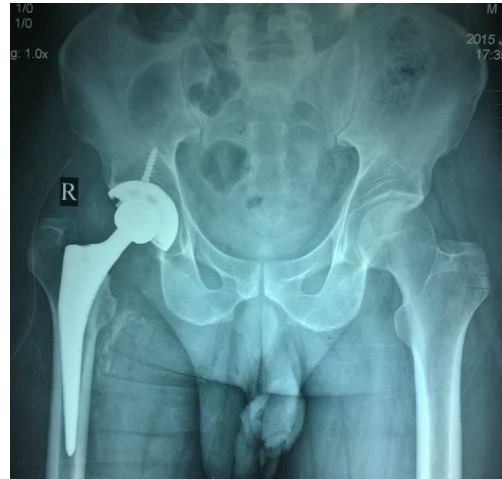

Acetabular Inclination-42*



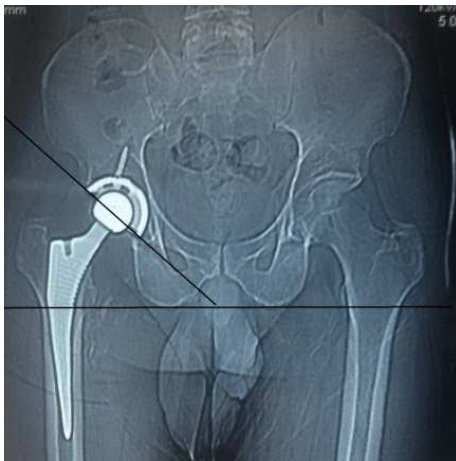

Acetabular version-21*



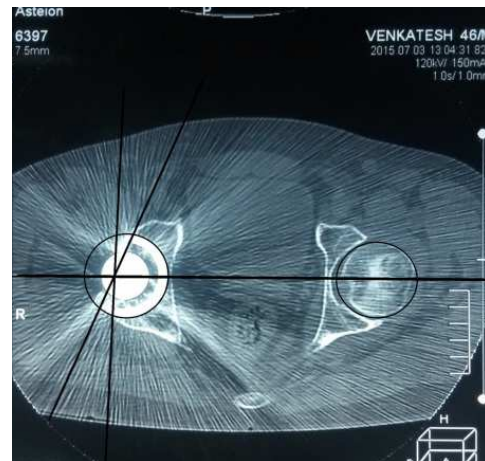

Pre operative shortening-1.2cm



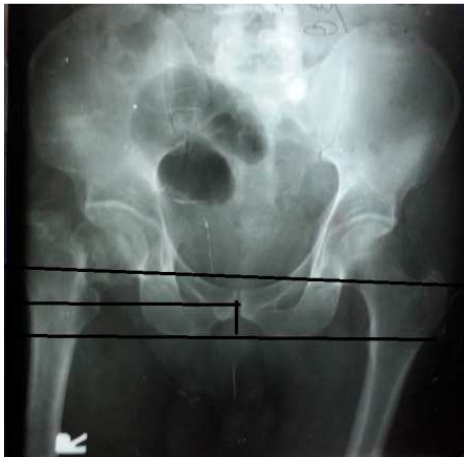

Post operative LLD-Nil



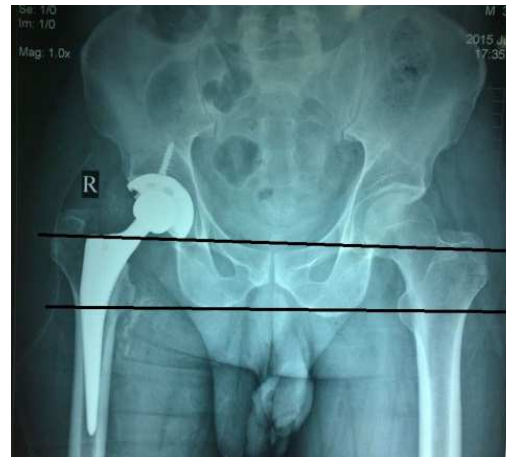

Post operative Horizontal and vertical offset ratio:1



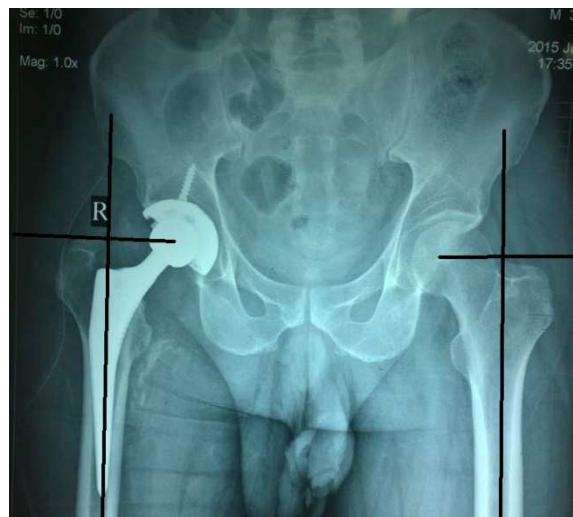

Patient position



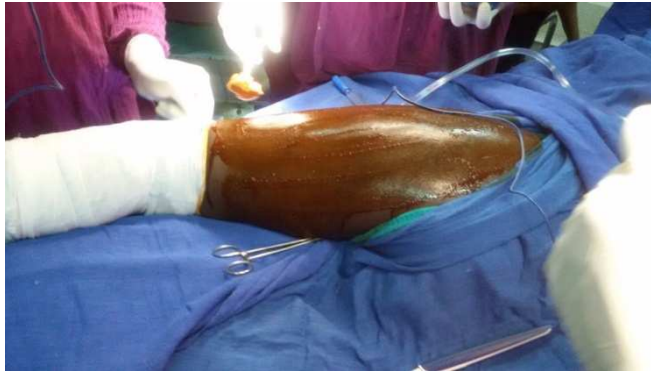

Intraoperative pictures



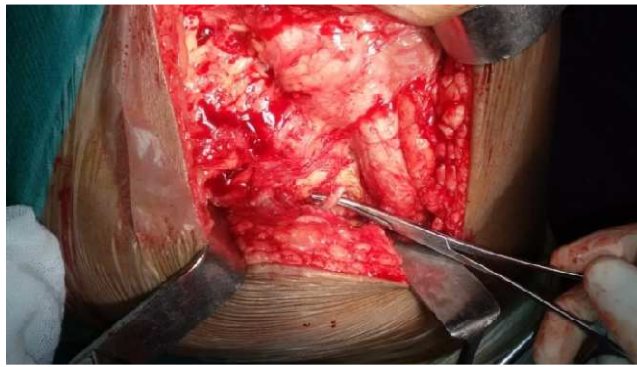

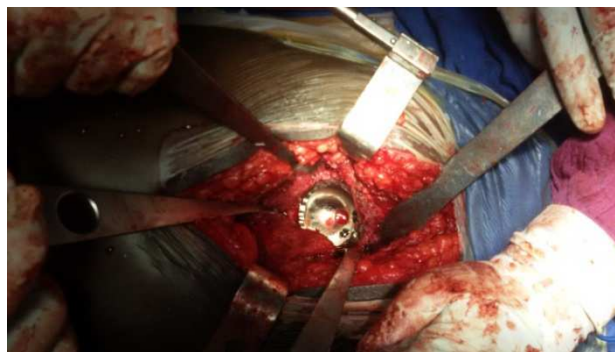

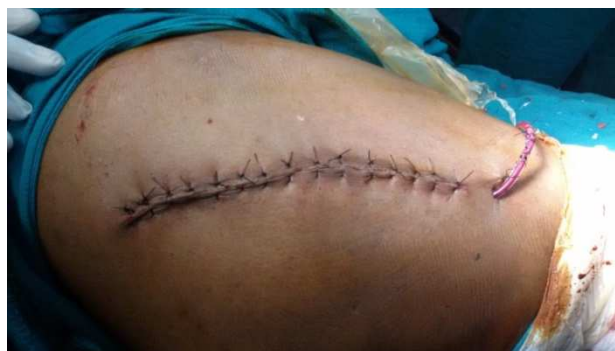

Case:2

**43 years male fracture neck of femur Lt.underwent uncemented total
hip arthroplasty through posterior approach.**

Duration of surgery	:	75 min
Blood loss	:	220 ml
Harris Hip Score	:	Excellent
Rivermead visual gait score at 3 months	:	0/59
Preoperative shortening	:	1cm
Postoperative Limb length discrepancy	:	Nil
Trendelenburg test	:	Negative

Pre operative x-Ray



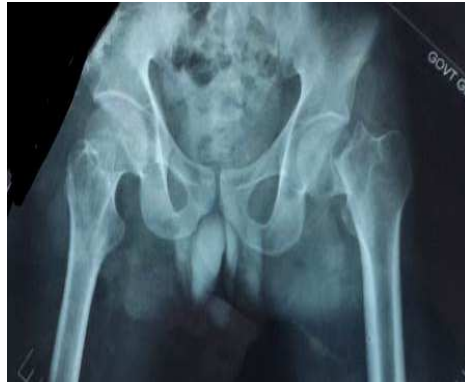

Post operative X-Ray



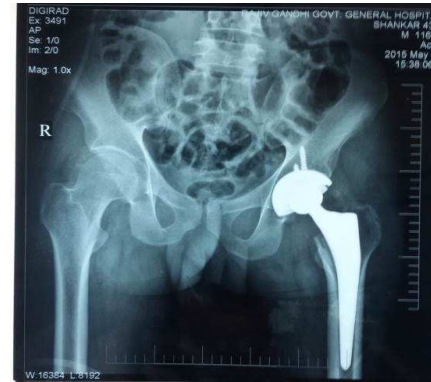

Acetabular inclination : 45*



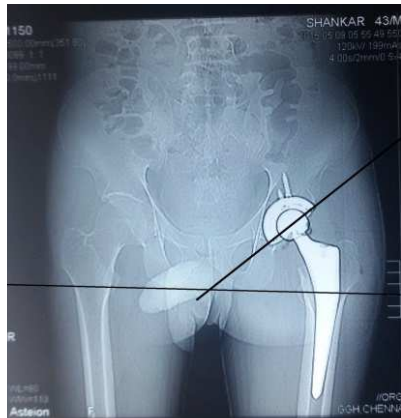

Acetabular version:22*



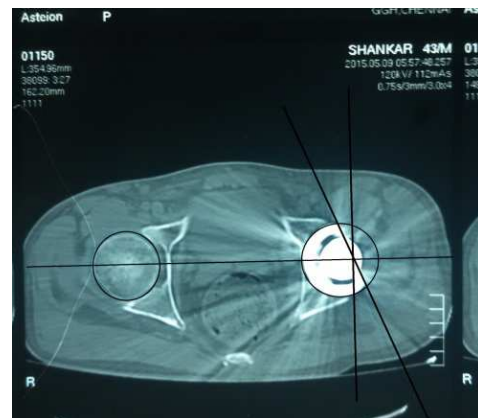

Horizontal offset Ratio and Verticle Offset Ratio:1



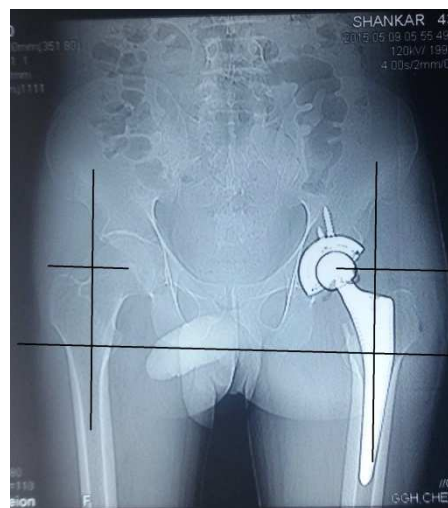

Intraoperative pictures



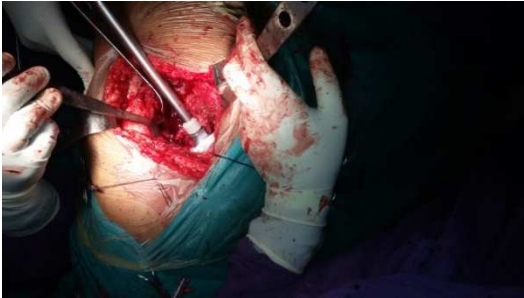

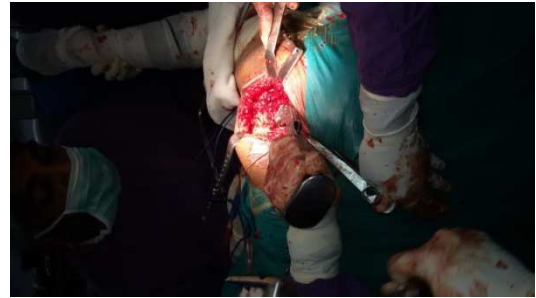

Clinical pictures



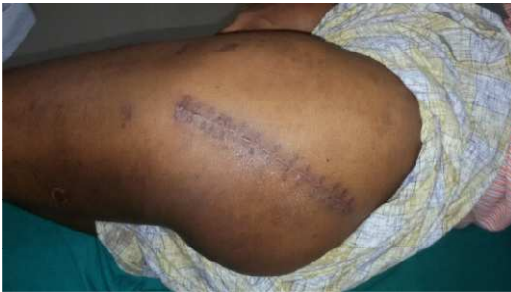

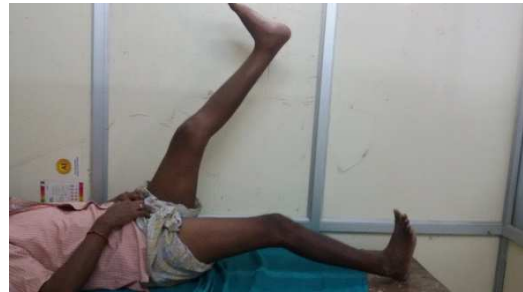

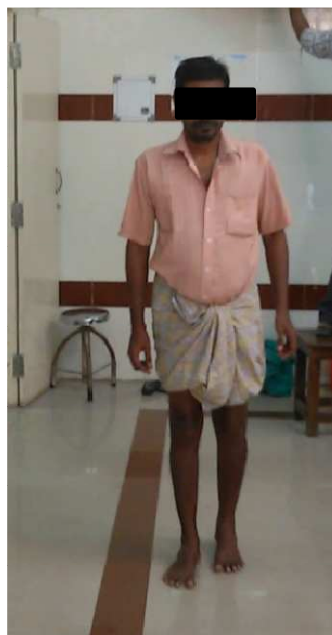

Case : 3

27years male presented with chronic arthritis Rt. hip underwent uncemented total hip arthroplasty through lateral approach.

Duration of surgery	:	110 min
Blood loss	:	300 ml
Harris Hip Score	:	Excellent
Rivermead visual gait score at 3 months	:	5/59
Preoperative shortening	:	0.8cm
Postoperative Limb length discrepancy	:	0.5cm of shortening
Trendelenburg test	:	Negative

Pre operative x-Ray



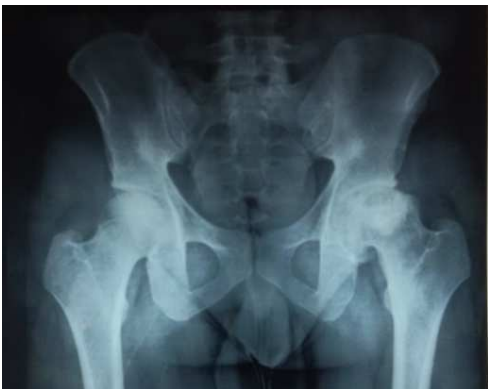

Post operative X-Ray



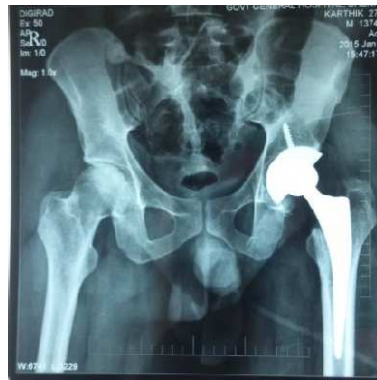

Acetabular inclination-48*



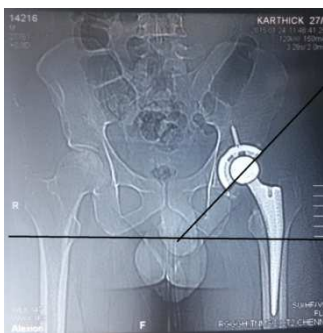

Acetabular version:16*



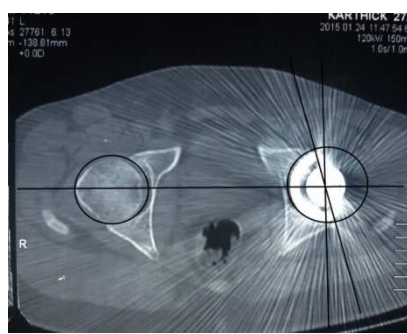

Horizontal offset Ratio:1,Verticle Offset Ratio:1.05



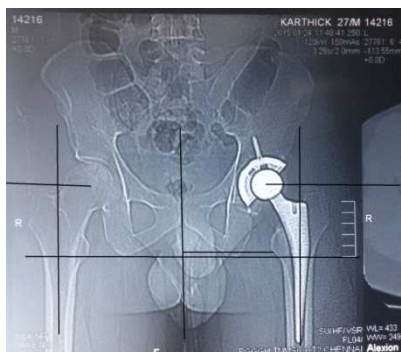

Intraoperative Pictures



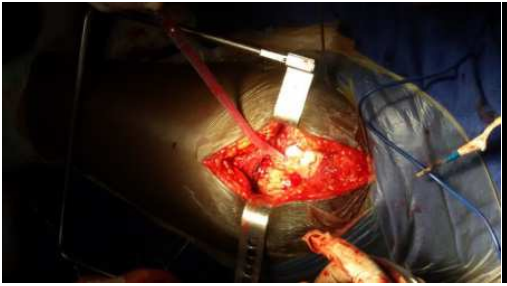

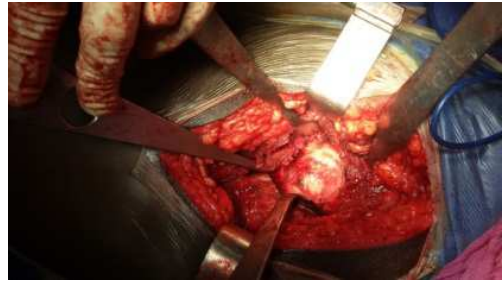

Post operative scar



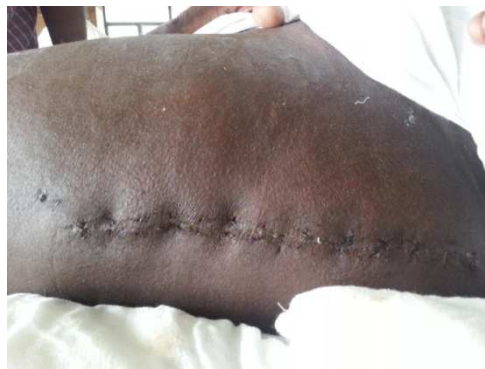

Clinical pictures



Case : 4

60 years male presented with fracture non-union neck of femur Rt.

**underwent uncemented total hip arthroplasty through
lateral approach.**

Duration of surgery	:	110 min
Blood loss	:	350 ml
Harris Hip Score	:	Good
Rivermead visual gait score at 3 months	:	6/59
Preoperative shortening	:	2.3 cm
Postoperative Limb length discrepancy	:	Nil
Trendelenburg test	:	Positive

Preoperative X-Ray

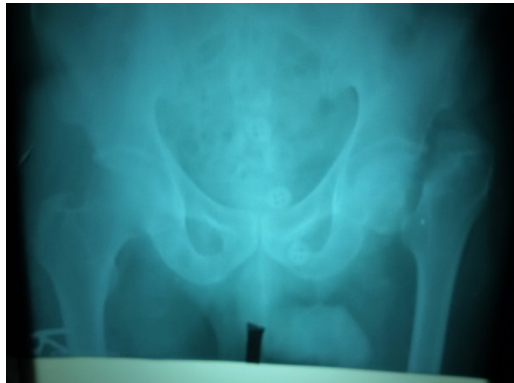

Postoperative X-Ray

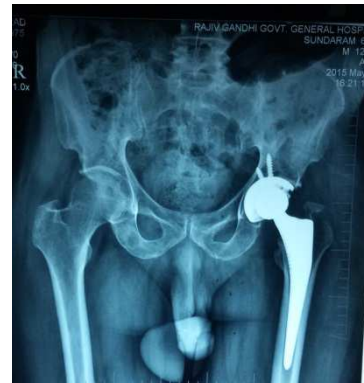

Acetabular inclination :38*

Acetabular version:31*



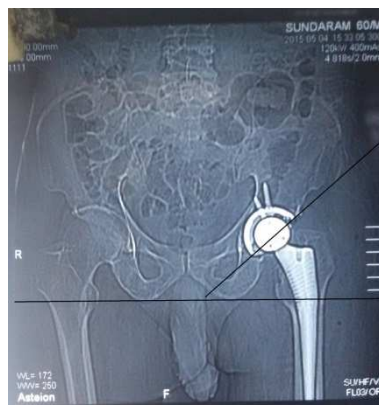

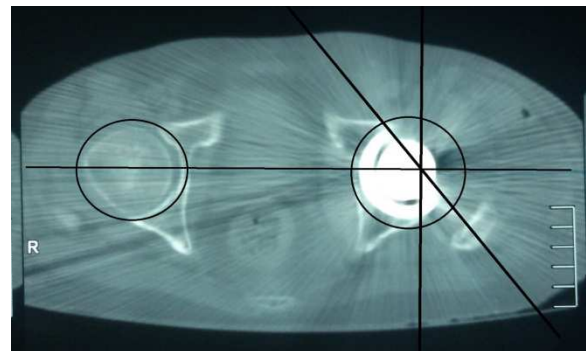

Horizontal offset Ratio and Verticle Offset Ratio:1



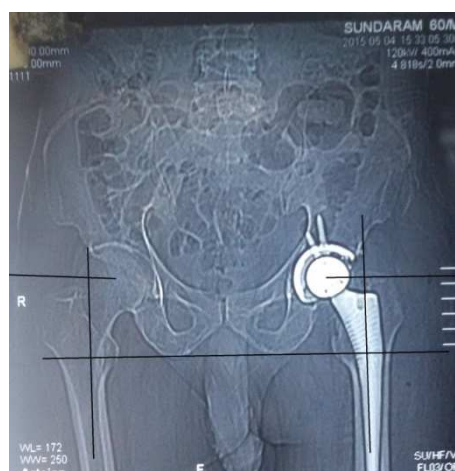

Clinical pictures



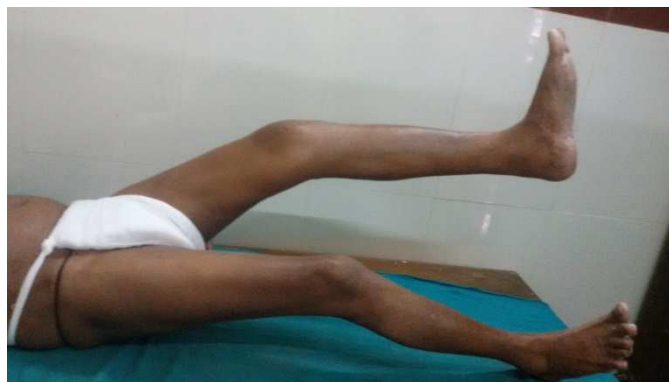

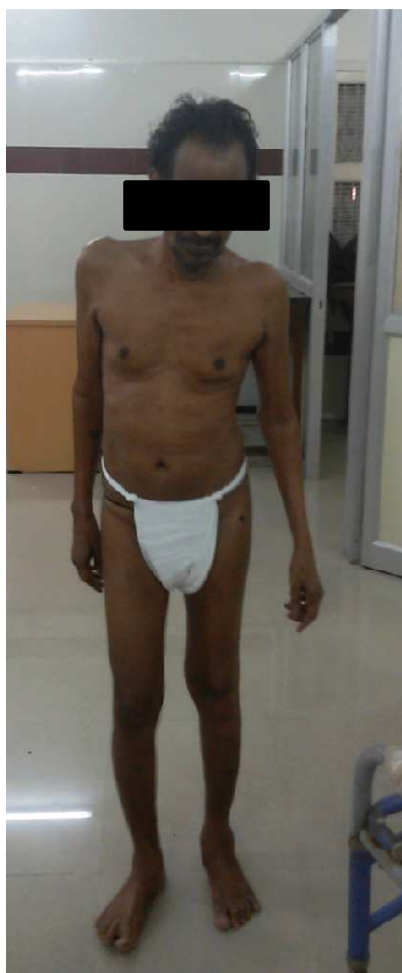

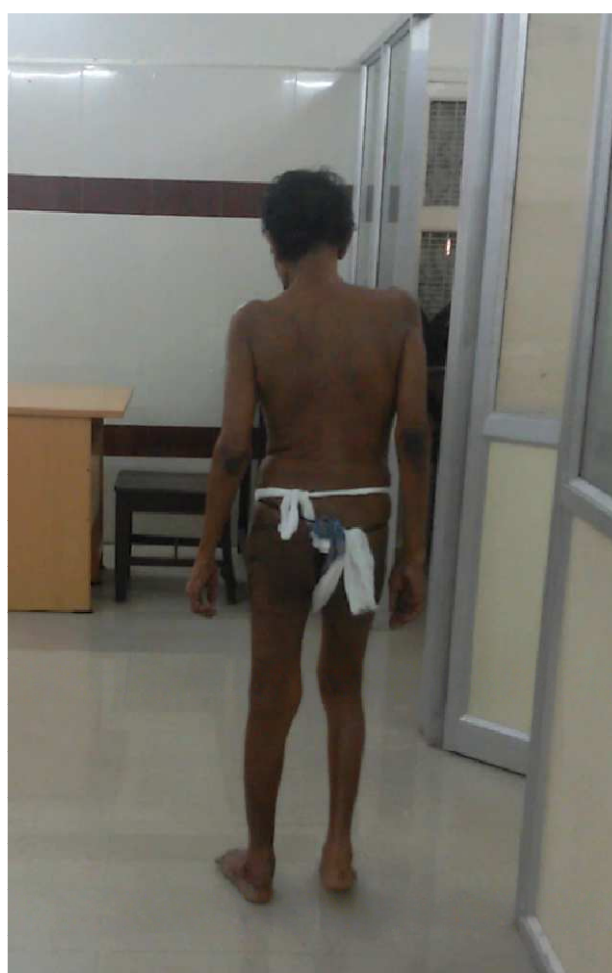

BIBLIOGRAPHY

BIBLIOGRAPHY

1. Pauwels F. Gesamte / te Abhand / ungen zur funktionellen Anatomie Berlin : Springer Verlag, 1965. Translation with additions : Biomechanics of the locomotor apparatus. Berlin : Springer Verlag, 1980.
2. Pauwels F. 1976. Biomechanics of the normal and diseased hip: Theoretical foundation, technique and results of treatment. Berlin: Springer-Verlag.
3. S. Zimmera, W. G. Hawkes, J. I. Hudson et al, "Outcomes of surgical management in patients aged 65 years and older: cemented versus cementless femoral components and lateral or anterolateral versus posterior anatomical approach," J. Orthop. Res, vol. 20(2), pp. 182- 191, 2002.
4. Smith-Petersen MN: Approach to and exposure of the hip joint for mold arthroplasty, J Bone Joint Surg 31A:40, 1949
5. Smith-Petersen MN. Evolution of mould arthroplasty of hip joint. J Bone Joint Surg Br 1948; 30:59-75.
6. Judet J, Judet R. The use of an artificial femoral head femoral head for arthroplasty of the hip joint. J Bone Joint Surg Br 1950; 32:166-173.

7. Rang M. Anthology of Orthopaedics. Edinburgh, London, New York: Churchill Livingstone; 1966.
8. Wiles P. The Surgery of the osteo-arthritic hip. Br J surg. 1957;45:488–497.
9. McKee GK and Watson-Farrar J, Replacement of arthritic hips by the McKee-Farrar prosthesis. J Bone Joint Surg [Br] 1966; 48: 245-59.
10. Ring PA, Complete replacement arthroplasty of the hip by the ring prosthesis. J Bone Joint Surg Br 1968;50: 720-31.
11. Charnley, J. : Total hip replacement by low friction arthroplasty. Internal Publication No. 23. Centre for Hip Surgery. Wrightington Hospital. January 1970
12. Charnley J. Low Friction Arthroplasty of the Hip – Theory and Practice. Berlin: Springer-Verlag; 1979.
13. Amstutz HC, Maki S. Complications of trochanteric osteotomy in total hip replacement. J BoneJoint Surg[Am] 1978; 60-A :214-6.
14. Muller ME. Total Hip replacement: Planning Technique and Complications In: Surgical Management of Degenerative arthritis of the Lower Limb. Heidelberg: Lea and Febiger; 1975,

15. McFarland B, Osborne G: Approach to the hip: A suggested improvement on Kocher's method. *J Bone Joint Surg* 36B:364–271, 1954.
16. Hardinge K. The direct lateral approach to the hip. *J Bone Joint Surg Br* 1982;64-B:17–9.
17. Dall.D. Exposure of the hip by anterior osteotomy of the greater trochanter: a modified anterolateral approach. *J Bone Joint Surg [Br]* 1986;68-B:382-6.
18. Learmonth ID, Allen PE. The Omega Lateral Approach to the hip .*J Bone Joint Surg [Br]* 1996;78-B:559-61.
19. Watson-Jones R: Fractures of the neck of the femur, *Br J Surg* 23:787, 1935-1936.
20. Langenbeck, 1874. Langenbeck B von: Über die Schussverletzungen des Huftgelenks. *Arch Klin Chir* 1874; 16:263.
21. Kocher T. Chirurgische operationslehre, vol. 5. 5th edition.Jena, Germany7 Gustav Fischer; 1907
22. Gibson A. A posterior exposure of the hip. *J Bone Joint Surg Br* 1950;32:183– 6.
23. Moore AT. In: American Academy of Orthopaedic Surgeons editor (s). *Instructional Course Lectures. Vol. 16*, St Louis: CVMosby, 1959.

24. Gore DR, Murray SP, Sepic SB, Gardner GM: Anterolateral compared to posterior approach in total hip arthroplasty: Difference in component positioning, hip strength, and hip motion. Clin Orthop 165:180–187, 1982
25. Roberts, J. M., Fu, F. H., McClain, E. J., and Ferguson, A. B., Jr.: A comparison of the posterolateral and anterolateral approaches to total hip arthroplasty. Clin. Orthop. 187:205, 1984.
26. Robinson, R. P., Robinson, H. J., Jr., and Salvati, E. A.: Comparison of the transtrochanteric and posterior approaches for total hip replacement. Clin. Orthop. 147:143, 1980.
27. Vicar, A. J., and Coleman, C. R.: A comparison of the anterolateral, transtrochanteric, and posterior surgical approaches in primary total hip arthroplasty. Clin. Orthop. 188: 152, 1984.
28. Ali Khan MA, Brackenbury PH, Reynolds IS. Dislocation following total hip replacement. J Bone Joint Surg Br. 1981;63:214–8.
29. Lewinnek, G. E.; Lewis, J. L.; Tarr, R.; Compere, C. L.; and Zimmerman, J. R.: Dislocations after total hip-replacement arthroplasties. J Bone Joint Surg Am. 1978;60(2): 217-20.

30. McGrory B J, Morrey B F, Cahalan T D, An K N, Cabanela M E. Effect of femoral offset on range of motion and abductor muscle strength after total hip arthroplasty. J Bone Joint Surg (Br) 1995; 77 (6): 865-9.
31. Hardcastle P, Nade S. The significance of the Trendelenburg test. J Bone Joint Surg 1985;67-B:741–6.
32. Pai VS :Significance of the Trendelenburg test in total hip arthroplasty. Influence of lateral approaches.J Arthroplasty. 1996 Feb;11(2):174-9.
33. Frndak PA, Mallory TH, Lombardi Jr AV: Translateral surgical approach to the hip. The abductor muscle “split”. Clin Orthop 295:135–141, 1993
34. Harris WH. Traumatic arthritis of the hip after dislocation and acetabular fractures: treatment by Mold arthroplasty. An end-result study using a newmethod of result evaluation. J Bone Joint Surg [Am] 1969;51-A:737–55.
35. Murray DW. The definition and measurement of acetabular orientation. J Bone Joint Surg [Br] 1993;75-B:228–232.
36. Olivecrona H, Weidenhielm L, Olivecrona L, et al. A new CT method for measuring cup orientation after total hip arthroplasty: a study of 10 patients. Acta Orthop Scand 2004;75:252–260.

37. Lord S.E, Halligan P.W, Wade D.T: Visual gait analysis: the development of a clinical assessment and scale. Clin Rehabil 1998; 12; 107
38. Woo RYG, Morrey BF. Dislocations after total hip arthroplasty. J Bone Joint Surg 1982;64-A:1295–306.
39. Hoppenfeld S, DeBoer P, Buckley R. Surgical exposures in orthopaedics: the anatomic approach. Philadelphia, PA: Lippincott Williams and Wilkins; 2009.
40. Masonis JL, Bourne R. Surgical approach, abductor function, and total hip arthroplasty dislocation. Clin Orthop Relat Res. 2002; 405:46–53.
41. Kwon MS, Kuskowski M, Mulhall K, et al. Does surgical approach affect total hip arthroplasty dislocation rates? Clin Orthop Relat Res. 2006;447:34–8.
42. Baker AS, Bitounis VC. Abductor function after total hip replacement .An electromyographic and clinical review. J Bone Joint Surg 1989;71- B:47-50.
43. Khan T, Knowles D. Damage to the superior gluteal nerve during the direct lateral approach to the hip: a cadaveric study. J Arthroplasty. 2007;22:1198–200.
44. Schuh A, Zeiler G (2003) Rupture of the gluteus medius tendon. Zentralbl Chir 128:139

45. Miozzari HH, Dora C, Clark JM, Nozzle HP (2010) Late repair of abductor avulsion after the trans gluteal approach for hip arthro- plasty. *J Arthroplasty* 25(3):450–457
46. BarberTC,Roger DJ,Goodman SB, Schurman DJ. Early outcome of total hip arthroplasty using the direct lateral vs the posterior surgical approach. *Orthopedics* 1996;19:873–5.
47. Mulliken BD, Rorabeck CH, Bourne RB, et al. A modified direct lateral approach in total hip arthroplasty: a comprehensive review. *J Arthroplasty* 1998; 13:737–47.
48. Ramesh M, O’Byrne JM, McCarthy N, et al. Damage to the superior gluteal nerve after the Hardinge approach to the hip. *J Bone Joint Surg Br* 1996;78(6): 903– 6.
49. Comstock C, Imrie S, Goodman S B. A clinical and radiographic study of the “safe area” using the direct lateral approach for total hip arthroplasty. *J Arthroplasty* 1994; 9(5): 527-31.
50. Kenny P, O’Brien C P, Synott K, Walsh M G. Damage to the superior gluteal nerve after two different approaches to the hip. *J Bone Joint Surg (Br)* 1999; 81 (6): 979-81.
51. Downing ND, Clark DI, Hutchinson JW, Colclough K, Howard PW. Hip abductor strength following total hip arthroplasty - A prospective comparison of the posterior and

lateral approach in 100 patients. *Acta Orthop Scand* 2001; 72:215–20.

52. Weale AE, Newman P, Ferguson IT, Bannister GC. Nerve injury after posterior and direct lateral approaches for hip replacement. A clinical and electrophysiological study. *J Bone Joint Surg* 1996;78-B: 899–902.
53. Callanan, M. C.; Jarrett, B.; Bragdon, C. R.; Zurakowski, D.; Rubash, H. E.; Freiberg, A. A.; and Malchau, H.: The John Charnley Award: risk factors for cup malpositioning: quality improvement through a joint registry at a tertiary hospital. *Clin Orthop Relat Res.* 2011;469(2):319-29.
54. Archbold HAP, Mockford B, Molloy D. The transverse acetabular ligament: an aid to orientation of the acetabular component during primary total hip replacement. *J Bone Joint Surg Br.* 2006;88:883–6.
55. Charnley J. Low friction arthroplasty of the hip: theory and practice. New York: Springer; 1979.
56. Della Valle CJ, Cesare PE. Complications of total hip arthroplasty. *Bull N Y Univ Hosp Joint Dis.* 2002;16:134–42.

ANNEXURE

PROFOMA

Name: Age: Sex: Ip No:

DIAGNOSIS:

SURGERY:

APPROACH:

DURATION:

BLOOD LOSS:

COMPLICATION:

GLUTEUS MAXIMUS MUSCLE:

Released/Not released

CAPSULE :

Repaired/Not Repaired

FUNCTIONAL OUTCOME:

Harris Hip score:

3rd month:

RADIOLOGICAL OUTCOME:

Horizontal OffSet Ratio

Postoperative:

Verticle OffSet Ratio:

Postoperative:

Abduction Angle:

Version Of Acetabular Cup:

Leg length:

Preoperative:

Postoperative:

VISUAL GAIT ANALYSIS:

Rivermed Visual Assessment Score:

3rd months:

CONSENT FORM

Name of the patient;_____ Date:_____

S/W/D Of:_____

Theses No:_____Address:_____

_____.

Phone No:

1. I,_____ S/W/D Of:_____ ,
resident of _____
Have been informed by the doctor that the clinical diagnosis of my disease is _____
2. I have been further informed by the doctor that the treatment planned for my disease is_____.
3. I have been given the options to ask for any second opinion regarding the diagnosis and treatment.
4. I have been informed that after surgery, I will not be able to squat on the ground and sit cross legged.
5. The risks of the surgery have been discussed with me in the language I understand. The major risks which have been discussed include :
A: Infection
B: Deep Vein Thrombosis and Pulmonary Embolism
C: Anaesthetic Risks
6. I have been given the opportunity to ask all questions and I have been satisfactorily answered
7. I am aware that in the practice of medicine , other untoward/unexpected risks or complications not discussed may occur. I further understand that during the course of the proposed surgical procedure , unforeseen conditions may be revealed necessitating the performance of additional rectifying /modifying surgery.
8. The translation of the above has been made explained to me in the language I best understand

Date of surgery: _____ Signature Of The Patient/Authorizing Person (With Relation)

Witness 1:

Witness 2:

Harris Hip Score	Hip ID:
	Study Hip: <input type="checkbox"/> Left <input type="checkbox"/> Right
	Examination Date (MM/DD/YY): / /
	Subject Initials: | | |
	Medical Record Number:

Interval: _____

Harris Hip Score	
Pain <i>(check one)</i>	Stairs
<input type="checkbox"/> None or ignores it (44)	<input type="checkbox"/> Normally without using a railing (4)
<input type="checkbox"/> Slight, occasional, no compromise in activities (40)	<input type="checkbox"/> Normally using a railing (2)
<input type="checkbox"/> Mild pain, no effect on average activities, rarely moderate pain with unusual activity; may take aspirin (30)	<input type="checkbox"/> In any manner (1)
<input type="checkbox"/> Moderate Pain, tolerable but makes concession to pain. Some limitation of ordinary activity or work. May require Occasional pain medication stronger than aspirin (20)	<input type="checkbox"/> Unable to do stairs (0)
<input type="checkbox"/> Marked pain, serious limitation of activities (10)	Put on Shoes and Socks
<input type="checkbox"/> Totally disabled, crippled, pain in bed, bedridden (0)	<input type="checkbox"/> With ease (4)
Limp	<input type="checkbox"/> With difficulty (2)
<input type="checkbox"/> None (11)	<input type="checkbox"/> Unable (0)
<input type="checkbox"/> Slight (8)	Absence of Deformity (All yes = 4; Less than 4 =0)
<input type="checkbox"/> Moderate (5)	Less than 30° fixed flexion contracture <input type="checkbox"/> Yes <input type="checkbox"/> No
<input type="checkbox"/> Severe (0)	Less than 10° fixed abduction <input type="checkbox"/> Yes <input type="checkbox"/> No
Support	Less than 10° fixed internal rotation in extension <input type="checkbox"/> Yes <input type="checkbox"/> No
<input type="checkbox"/> None (11)	Limb length discrepancy less than 3.2 cm <input type="checkbox"/> Yes <input type="checkbox"/> No
<input type="checkbox"/> Cane for long walks (7)	Range of Motion (*indicates normal)
<input type="checkbox"/> Cane most of time (5)	Flexion (*140°) _____
<input type="checkbox"/> One crutch (3)	Abduction (*40°) _____
<input type="checkbox"/> Two canes (2)	Adduction (*40°) _____
<input type="checkbox"/> Two crutches or not able to walk (0)	External Rotation (*40°) _____
Distance Walked	Internal Rotation (*40°) _____
<input type="checkbox"/> Unlimited (11)	Range of Motion Scale
<input type="checkbox"/> Six blocks (8)	211° - 300° (5) 61° - 100 (2)
<input type="checkbox"/> Two or three blocks (5)	161° - 210° (4) 31° - 60° (1)
<input type="checkbox"/> Indoors only (2)	101° - 160° (3) 0° - 30° (0)
<input type="checkbox"/> Bed and chair only (0)	Range of Motion Score _____
Sitting	Total Harris Hip Score _____
<input type="checkbox"/> Comfortably in ordinary chair for one hour (5)	
<input type="checkbox"/> On a high chair for 30 minutes (3)	
<input type="checkbox"/> Unable to sit comfortably in any chair (0)	
Enter public transportation	
<input type="checkbox"/> Yes (1)	
<input type="checkbox"/> No (0)	

THE RIVERMEAD VISUAL GALT ASSESSMENT FORM

Patient: _____

Scoring: 0 = normal Deviations: 1 = mild 2 = moderate 3 = severe (please circle)

Upper Limb Position

- | | | | | | |
|---|--|---|---|---|---|
| 1 | Shoulder Depressed/Retracted/Elevated | 0 | 1 | 2 | 3 |
| 2 | Elbow flexed $\leq 45^\circ$ (=0) 45° to 90° (=1) $>90^\circ$ (=2) | 0 | 1 | 2 | |

Stance Phase

For trunk deviations, 0 = midline

- | | | | | | | | | |
|-----|--|-----------|---|---|---|---------|---|---|
| 3 | Trunk flexed/extended | 3 | 2 | 1 | 0 | 1 | 2 | 3 |
| | Inclined: | ← | | | | → | | |
| | | backward | | | | forward | | |
| 4 | Trunk side flexed | 3 | 2 | 1 | 0 | 1 | 2 | 3 |
| | Direction: | ← | | | | → | | |
| | | left | | | | right | | |
| 5 | Trunk and pelvis: lateral displacement | 3 | 2 | 1 | 0 | 1 | 2 | 3 |
| | Amount: | ← | | | | → | | |
| | | excessive | | | | reduced | | |
| 6 | Contralateral drop pelvis | | | | 0 | 1 | 2 | 3 |
| 7 | Hip extension decreased | | | | 0 | 1 | 2 | 3 |
| 8 | with backward rotation | | | | 0 | 1 | 2 | 3 |
| 9A | Knee flexion excessive: at initial contact | | | | 0 | 1 | 2 | 3 |
| 10A | throughout range | | | | 0 | 1 | 2 | 3 |
| | or | | | | | | | |
| 9B | Knee extension excessive: at initial contact | | | | 0 | 1 | 2 | 3 |
| 10B | throughout range | | | | 0 | 1 | 2 | 3 |
| 11A | Ankle in excess plantar flexion | | | | 0 | 1 | 2 | 3 |
| | or | | | | | | | |
| 11B | Ankle in excess dorsi flexion | | | | 0 | 1 | 2 | 3 |
| 12 | Inversion excessive | | | | 0 | 1 | 2 | 3 |
| 13 | Plantar flexion decreased at toe-off | | | | 0 | 1 | 2 | 3 |

Swing Phase

For trunk deviations, 0 = midline

- | | | | | | | | | |
|----|---------------------------------|----------|---|---|---|---------|---|---|
| 14 | Trunk flexed | 3 | 2 | 1 | 0 | 1 | 2 | 3 |
| | Direction: | ← | | | | → | | |
| | | backward | | | | forward | | |
| 15 | Trunk side flexed | 3 | 2 | 1 | 0 | 1 | 2 | 3 |
| | Direction: | ← | | | | → | | |
| | | left | | | | right | | |
| 16 | Hike pelvis (elevation) | | | | 0 | 1 | 2 | 3 |
| 17 | Backward rotation pelvis | | | | 0 | 1 | 2 | 3 |
| 18 | Decreased hip flexion | | | | 0 | 1 | 2 | 3 |
| 19 | Decreased knee flexion | | | | 0 | 1 | 2 | 3 |
| 20 | Ankle in excess plantar flexion | | | | 0 | 1 | 2 | 3 |

Any other deviations noted.....	0	1	2	3
.....	0	1	2	3

Reference limb _____

Walking aid _____

AFO _____

Total score _____/59 Date _____

INSTITUTIONAL ETHICS COMMITTEE
MADRAS MEDICAL COLLEGE, CHENNAI-3

EC Reg No.ECR/270/Inst./TN/2013

Telephone No. 044 25305301

Fax : 044 25363970

CERTIFICATE OF APPROVAL

To

Dr.Sivakumar P

Postgraduate M.S.(Orthopaedics)

Madras Medical College

Chennai 600 003

Dear Dr.Sivakumar P,

The Institutional Ethics Committee has considered your request and approved your study titled **"A prospective study comparing the functional outcome, radiological outcome and gait analysis between lateral surgical approach and posterior surgical approach in the total hip replacement" No.29052015.**

The following members of Ethics Committee were present in the meeting held on 12.05.2015 conducted at Madras Medical College, Chennai-3.

- | | |
|---|----------------------|
| 1. Prof.C.Rajendran, M.D., | : Chairperson |
| 2. Prof.R.Vimala, M.D., Dean, MMC, Ch-3 | : Deputy Chairperson |
| 3. Prof.B.Kalaiselvi, M.D., Vice-Principal, MMC, Ch-3 | : Member Secretary |
| 4. Prof.B.Vasanthi, M.D., Prof. of Pharmacology, MMC | : Member |
| 5. Prof.P.Ragumani, M.S., Professor of Surgery, MMC | : Member |
| 6. Prof.Saraswathy, M.D., Director, Pathology, MMC, Ch-3 | : Member |
| 7. Prof.K.Srinivasagalu, M.D., Director, I.I.M. MMC, Ch-3 | : Member |
| 8. Thiru S.Rameshkumar, B.Com., MBA | : Lay Person |
| 9. Thiru S.Govindasamy, B.A., B.L., | : Lawyer |
| 10. Tmt.Arnold Saulina, M.A., MSW., | : Social Scientist |

We approve the proposal to be conducted in its presented form.

The Institutional Ethics Committee expects to be informed about the progress of the study and SAE occurring in the course of the study, any changes in the protocol and patients information/informed consent and asks to be provided a copy of the final report.

Member Secretary, Ethics Committee


MEMBER SECRETARY
INSTITUTIONAL ETHICS COMMITTEE
MADRAS MEDICAL COLLEGE
CHENNAI-600 003

Turnitin Document Viewer - Google Chrome

https://www.turnitin.com/dv?o=575107249&u=1043678687&s=&student_user=1&lang=en_us

The Tamil Nadu Dr.M.G.R.Medical... TNMGRMU EXAMINATIONS - DUE 30-...

Originality GradeMark PeerMark

A PROSPECTIVE STUDY COMPARING THE FUNCTIONAL OUTCOME
BY SIVAKUMAR PERUMAL

turnitin 10% SIMILAR OUT OF 0

Match Overview

1 www.careformyoints.c... 2%
Internet source

2 Harkess, James W., a... 1%
Publication

3 Nicholas D Downing, "... 1%
Publication


4 Hip Arthroscopy and H... 1%
Publication

5 www.slideshare.net 1%
Internet source

6 jmat.mat.or.th <1%
Internet source

7 Rajpura, Asim, and TI... <1%
Publication

8 Submitted to City Univ... <1%
Student paper

DISSERTATION ON
A PROSPECTIVE STUDY COMPARING THE FUNCTIONAL OUTCOME
,RADIOLOGICAL OUTCOME AND GAIT ANALYSIS BETWEEN
LATERAL SURGICAL APPROACH AND POSTERIOR SURGICAL
APPROACHE IN THE TOTAL HIP REPLACEMENT
18
SUBMITTED TO
THE TAMILNADU
DR. M.G.R. MEDICAL UNIVERSITY
CHENNAI, TAMILNADU
WITH FULLFILMENT OF THE REGULATIONS
FOR THE AWARD OF THE DEGREE OF
M.S. (ORTHOPAEDIC SURGERY)
BRANCH II

MADRAS MEDICAL COLLEGE
CHENNAI

PAGE: 1 OF 88

03:10 03-10-2015



Digital Receipt

This receipt acknowledges that Turnitin received your paper. Below you will find the receipt information regarding your submission.

The first page of your submissions is displayed below.

Submission author: Sivakumar perumal
Assignment title: TNMGRMU EXAMINATIONS
Submission title: A PROSPECTIVE STUDY COMPAR..
File name: plagiarism_final.docx
File size: 642.99K
Page count: 86
Word count: 9,734
Character count: 52,628
Submission date: 03-Oct-2015 02:46AM
Submission ID: 575107249

DISSERTATION ON
A PROSPECTIVE STUDY COMPARING THE FUNCTIONAL OUTCOME
RADIOLOGICAL OUTCOME AND GAIT ANALYSIS BETWEEN
LATERAL SURGICAL APPROACH AND POSTERIOR SURGICAL
APPROACHES IN THE TOTAL HIP REPLACEMENT

SUBMITTED TO
THE TAMILNADU
DR. M.G.R. MEDICAL UNIVERSITY
CHENNAI, TAMILNADU
WITH FULFILMENT OF THE REGULATIONS
FOR THE AWARD OF THE DEGREE OF
M.S. (ORTHOPAEDIC SURGERY)

BRANCH II



MADRAS MEDICAL COLLEGE
CHENNAI

April 2016

MASTER CHART

Master chart for posterior approach in total hip arthroplasty

S. N O	Name & IP NO	Diagnosis	Procedur e	Approach	Duratio n	Blood loss	Limb Length Discrepancy		Femoral offset ratio		Acetabular Version	Acetabular Inclination	Capsule		Gluteus Maximus		Rivermead visual gait score at 6 week post op	Harris Hip Score at 3 months post op	Complication	
							Pre operative	Post operative	Verticle offset	Horizontal offset			Repaire d	Not Repaire d	Release d	Not released			Trendelen buerg sign	other
1	Vadamalai50/M /55912	Chronic arthritis Lt.Hip	THR	posterior	1hr45 min	450 ml	2.1cm	Nil	1.0	1.0	16*	30*	Repaired	Released		2/59	good			
2	Chandraboss 40/M 44836	Chronic arthritis Rt.Hip	THR	posterior	1hr50 min	400 ml	2.3cm	Nil	1.0	1.0	35*	36*	Repaired	Released		4/59	Good			
3	Venkatesh 46/M 53136	Fracture NOF Rt.	THR	posterior	1hr0 5min	200 ml	1.2cm	Nil	1.0	1.0	21*	42*	Repaired	Not released		0/59	Excellent	Nil		
4	Mukthiyar 58/F, 61296	Chronic arthritis Lt.Hip	THR	Posterior	1hr3 0min	450 ml	1cm	0.2cm	0.9	0.9	45*	25*	Repaired	Released		0/59	Good	Nil		
5	Chellamalai,46/F	Fracture NOF Rt.	THR	posterior	1hr 10min	200 ml	0.5cm	Nil	1.0	1.0	26*	48*	Repaired	Not released		0/59	Excellent	Nil		
6	Shankar 43yrs/M, 29863	Fracture NOF Lt.	THR	posterior	1hr 15min	220 ml	1.0cm	Nil	1.0	1.0	22*	45*	Repaired	Not released		0/59	Excellent	Nil		
7	Maragathammal 60 yrs/F, 35903	Fracture NOF Lt.	THR	posterior	1hr 10min	250 ml	0.8cm	Nil	1.0	0.9	22*	30*	Repaired	Not released		2/59	good	Nil		
8	Valliyamalai 70 yrs/F, 36176	Fracture NOF Lt.	THR	posterior	1hr 10min	200 ml	0.9cm	Nil	1.0	1.0	-5*	49*	Repaired	Not released		17/59	poor	Posterior dislocation		
9	Perundeivi 60 yrs/ F 86190	Fracture NOF Lt.	THR	posterior	1hr 20min	250 ml	0.5cm	Nil	1.0	1.0	29*	55*	Repaired	Not released		0/59	Good	Nil		
10	Sekar 53/M, 61307	Fracture NOFRt.	THR	posterior	1hr 05min	250 ml	0.5cm	Nil	1.0	1.0	34*	35*	Repaired	Not released		0/59	good	Nil		

Master chart for lateral approach in total hip arthroplasty

	Name & IP NO	Diagnosis	Procedure	Approach	Duration	Blood loss	Limb Length Discrepancy		Femoral offset ratio		Acetabular Version	Acetabular Inclination	Capsule		Gluteus Maximus		Rivermead visual gait score at 6 week post op	Harris Hip Score at 3 months post op	Complication	
							Pre Operative	Post operative	Verticle offset	Horizontal offset			Repaired	Not Repaired	Released	Not released			Trere de nbu rg sign	others
1	KAMATCHI 71yrs/F, 23330	Fracture NOF Lt.	THR	Lateral	1hr40 min	400 ml	1.5cm	Nil	1.0	1.0	39*	46*	Repaired		Not Released		7/59	fair	Nil	
2	Rajathy 70yrs/F, 41442	Fracture NOF Rt.	THR	Lateral	1hr50 min	350 ml	2.0cm	Nil	1.0	1.0	10*	40*	Repaired		Not Released		6/59	fair	TrBurg +ve	
3	Sundaram 60yrs/F, 33792	Fracture NOF Rt.	THR	Lateral	1hr50 min	350 ml	2.3cm	Nil	1.05	1.0	31*	38*	Repaired		Not Released		5/59	Good	TrBurg +ve	
4	Karthick 27Yrs/M	Fracture NOF Rt.	THR	Lateral	1hr50 min	300 ml	0.8cm	0.5cm	1.0	1.0	16*	48*	Repaired		Not Released		5/59	Excellent	Nil	
5	Karunakaran 27/M, 88774	Fracture NOF Lt.	THR	Lateral	1hr35 min	250 ml	2.1cm	Nil	1.3	0.9	17*	39*	Repaired		Not Released		2/59	Excellent	Nil	
6	Surendran 48yrs/M, 57327	Chronic arthritis hip Lt.	THR	Lateral	2hr10 min	300 ml	1.5cm	Nil	1.0	1.0	17*	39*	Repaired		Not Released		0/59	Good	Nil	
7	EASWARL 40/F 60264	Chronic arthritis hip Rt.	THR	Lateral	2hrs	300 ml	0.8cm	Nil	1.0	1.0	17*	39*	Repaired		Not Released		4/59	Good	TrBurg +ve	
8	rajeshwari 55/F 166378	Fracture NOF Lt.	THR	Lateral	1hr50 min	300 ml	1.8cm	0.4cm	1.2	0.9	34*	36*	Repaired		Not Released		0/59	Good	Nil	
9	salamma 65/f82437	Fracture NOF Lt.	THR	Lateral	1hr30 min	230 ml	1.0cm	Nil	1.0	1.0	45*	30*	Repaired		Not Released		3/59	Good	Nil	
10	KALAIYA RASI 38/F 64937	Chronic arthritis hip Rt.	THR	Lateral	2hr10 min	300 ml	1.5cm	0.3cm	1.1	1.0	45*	28*	Repaired		Not Released		0/59	Good	Nil	