

**A PROSPECTIVE STUDY ON SHORT TERM
FUNCTIONAL OUTCOME ANALYSIS OF
INTERNAL FIXATION OF DISTAL ULNA FRACTURES
WITH CONCOMITANT DISTAL RADIUS FRACTURES**

Dissertation submitted to

**M.S. DEGREE-BRANCH II
ORTHOPAEDIC SURGERY**



**THE TAMILNADU DR. M. G. R. MEDICAL UNIVERSITY
CHENNAI-TAMILNADU**

APRIL 2013

CERTIFICATE

This is to certify that this dissertation titled **“Short Term Functional Outcome Analysis of Internal Fixation of Distal Ulna Fractures with Concomitant Distal Radius Fractures”** is a bonafide record of work done by **DR. S. BALASUBRAMANIAM**, during the period of his Post graduate study from May 2011 to November 2012 under guidance and supervision in the **INSTITUTE OF ORTHOPAEDICS AND TRAUMATOLOGY**, Madras Medical College and Rajiv Gandhi Government General Hospital, Chennai-600003, in partial fulfillment of the requirement for **M.S.ORTHOPAEDIC SURGERY** degree Examination of The Tamilnadu Dr. M.G.R. Medical University to be held in April 2013.

Dr. KANAGASABALM.D.
Dean

Madras Medical College & Rajiv
Gandhi Government General Hospital,
Chennai -600 003.

PROF.M.R.RAJASEKAR. M.S.ortho., D.ortho
Director

Institute of Orthopaedics and traumatology
Madras Medical College & Rajiv Gandhi
Government General Hospital
Chennai -600 003.

DECLARATION

*I declare that the dissertation entitled “**SHORT TERM FUNCTIONAL OUTCOME ANALYSIS OF INTERNAL FIXATION OF DISTAL ULNA FRACTURES WITH CONCOMITANT DISTAL RADIUS FRACTURES**” submitted by me for the degree of M.S is the record work carried out by me during the period of **May 2011 to November 2012** under the guidance of **PROF.M. R. RAJASEKAR M.S.ORTHO.,D.Ortho.,** Associate Professor of Orthopaedics, Institute of Orthopaedics and traumatology, Madras Medical College, Chennai. This dissertation is submitted to the Tamilnadu Dr.M.G.R. Medical University, Chennai, in partial fulfillment of the University regulations for the award of degree of M.S.ORTHOPAEDICS (BRANCH-II) examination to be held in April 2013.*

*Place: Chennai
Date:*

*Signature of the Candidate
(Dr. S.BALASUBRAMANIAM)*

*Signature of the Guide
Prof. Dr. M. R. RAJASEKAR M.S.Ortho., D.Ortho.,
Director
Institute of Orthopaedics and Traumatology,
Madras Medical College, Chennai.*

ACKNOWLEDGEMENT

I express my thanks and gratitude to our respected Dean **Dr. KANAGASABAI M.D.**, Madras Medical College, Chennai – 3 for having given permission for conducting this study and utilize the clinical materials of this hospital.

I have great pleasure in thanking **Prof. Dr.M.R.RAJASEKAR M.S,Ortho., D.Ortho.** Director, Institute of Orthopaedics and Traumatology, for this guidance and constant advice throughout this study.

My sincere thanks and gratitude to, **Prof. N.DHEEN MUHAMMED ISMAIL.M.S.Ortho.,D.Ortho.,** Additional Professor, Institute Of Orthopaedics and Traumatology, for his constant inspiration and advise throughout the study.

My sincere thanks and gratitude to, **Prof. Dr.V.SINGARAVADIVELU. M.S.Ortho., D.Ortho.** Associate Professor, Institute Of Orthopaedics and Traumatology, for his guidance and valuable advice provided throughout this study.

My sincere thanks and guidance to **Prof. Dr.A.PANDIASSELVAN. M.S.Ortho., D.Ortho.** Associte Professor, Institute Of Orthopaedics and Traumatology, for his valuable advice and support..

I am very much grateful to **Prof. Dr. R. SUBBIAH.M.S.Ortho., D.Ortho.** for his unrestricted help and advice throughout the study period.

I sincerely thank **Prof. Dr. NALLI R. UVARAJ .M.S.Ortho., D.Ortho.** for his advice, guidance and unrelenting support during the study.

My sincere thanks and gratitude to my guide **Dr. S. Shanmugasundaram M.S.Ortho.** for his constant advice and guidance provided throughout this study.

I sincerely thank **Dr. Senthilsailesh, Dr. Manimaran, Dr. Karunakaran, Dr. Prabhakaran, Dr. Kannan, Dr. Velmurugan, Dr. Kingsly, Dr. Mohammed Sameer, Dr. Kaliraj, Dr. Nalli R. Gopinath, Dr. Muthalagan, Dr. Pazhani, Dr. Hemanthkumar,** Assistant Professors of this department for their valuable suggestions and help during this study.

I thank all anaesthesiologists and staff members of the theatre and wards for their endurance during this study.

I am grateful to all my post graduate colleagues for helping in this study. Last but not least, my sincere thanks to all our patients, without whom this study would not have been possible.

CONTENTS

S.NO	TITLE	PAGE NO
1.	INTRODUCTION	1
2.	AIM OF THE STUDY	3
3.	HISTORICAL REVIEW	4
4.	APPLIED ANATOMY	11
5.	MECHANISM OF INJURY	24
6.	MATERIALS AND METHOS	28
7.	OBSERVATION AND RESULTS	48
8.	DISCUSSION	60
9.	CONCLUSION	70
10.	ILLUSTRATIONS	71
11.	BIBLIOGRAPHY	
12.	MASTERCHART	
13.	PROFORMA	

INTRODUCTION

Fractures of distal radius are most common fractures of the upper extremity forming about 17 % of all fractures. Distal radial fractures have a bimodal age distribution, consisting of a younger patients sustaining injury due to relatively high-energy trauma and an elderly patients sustaining low energy trauma. Around 50-70 % of the distal radius fractures are associated with distal ulna fractures following a rise in the high energy trauma in recent years. The treatment of distal radius fracture has seen a tremendous evolution from cast immobilization through Kirschner wire fixation to internal fixation with various plates. The significance of distal ulna fractures is often not appreciated and treated inadequately in comparison to its larger counterpart; the radius.

The goals of the treatment of distal radius fractures are to restore joint line congruity, joint stability and alignment with minimal soft tissue dissection to allow for early mobilization and establishment of good function, but this early mobilization cannot be undertaken confidently without a stable distal ulna and distal radio ulnar joint.

The evolution of three column concept of the distal radius and ulna enlightened the importance of the distal ulna and the necessity of its fixation along with its counterpart. Cadaver studies and biological loading studies of the wrist showed the higher transmission of load across the ulnar side and hence the concepts in the fixation of the distal ulna came forth.

Ulnar-sided injuries of the wrist have received more attention recently for their potential negative impact on the outcome of distal radius fractures. Some studies have revealed that inappropriate treatment of distal ulna fractures with appropriately treated distal radius fractures resulted in distal radio ulnar joint instability and hence poor functional outcome at later years. There have been proponents for both operative and non-operative methods. Various studies are coming forth with various fixation techniques being described for distal ulna fractures with concomitant distal radius fractures. Good functional results were reported with either modality in low energy fractures in elderly but the ideal treatment for high energy injuries with associated distal ulna fractures is still being debated.

This justifies a separate review on internal fixation of distal ulna fracture with concomitant distal radius fractures.

AIM OF THE STUDY

To analyse the short term Functional Outcome following internal fixation of distal ulna fractures with concomitant distal radius fractures done in our Institute of Orthopaedics and Traumatology, Madras medical College and Rajiv Gandhi Government General Hospital between the period of May 2011 and November 2012.

HISTORICAL REVIEW

Fractures of the distal radius have been extensively studied in literature for over two centuries. Hippocrates in the early eighteenth century diagnosed any displacement of the wrist following injury as dislocation due to the absence of fracture symptomatology like crepitus, paradoxical mobility, edema etc.

Pouteau², a French surgeon at the end of 18th century made clear that they were almost always mistakenly diagnosed as wrist dislocations, when in the reality they were fractures of the distal end of radius.

Abraham colles³ an Irish surgeon in 1814 described the dorsally displaced distal radius fracture that bears his name. He stated “One consolation only remains, that the limb will at some remote period again enjoy perfect freedom in all of its motions and be completely exempt from pain: the deformity, however, will remain undiminished through life”

Dupuytren¹, a French surgeon in 1834, based on numerous post mortem anatomical studies, proved that the majority of the injuries in doubt were actually fractures, mainly dorsally displaced.

Barton from USA⁵ in 1838 defined the transected type of fracture, by implementation of force when the hand is at volar flexion, with the line of

the fracture passing obliquely intraarticularly, detaching and separating a volar intraarticular fragment, with only part of the dorsal margin to participating.

Smith, Irish surgeon in 1847⁴ described fracture with anterior displacement, as a result of falling with the hand in volar flexion that was named after him.

Jones (1915)⁶ suggested a closed manipulation technique for reduction by increasing the deformity, giving traction and immobilizing in reduced position.

Connolly (1995)⁸ reduced the fractures by reversing the original mechanism of injury.

Anderson and O’Niel (1944)²¹ described the principles of ligamentotaxis for the use of external fixators in distal radius fractures. The external fixator acts as a neutralization device and to maintain traction.

Charnley et al in 1950⁹ described three point contact for cast immobilization. The three points were dorsally over the dorsal fragment, volarly and dorsally over the forearm and volarly over the distal aspect of proximal fragment.

Lambotte in 1964¹² proposed pinning of radial styloid for maintaining purchase in distal radius fractures.

Ellis in 1965 studied Open reduction and internal fixation of unstable Smith's or volar Barton fracture with T shaped plate which was devised by him.

Agee (1993)²¹ stated that volar translation of the hand brings back volar tilt.

Frykman (1967)¹⁷ first described distal ulna fractures associated with distal radius fractures. He reported that fall on the outstretched hand with the wrist joint in 40° to 90° of extension produces dorsally displaced distal radius fracture. He established an eponymous classification system, which defines the fracture as intra-articular or extra-articular. It also describes the involvement of radiocarpal and distal radioulnar joints along with the presence or absence of ulnar styloid process fracture.

Melone (1984)²¹ proposed a classification by describing four components of the radiocarpal joint and five patterns in intra articular fractures.

Sarmiento and associates (1975)¹⁰ recommended plaster immobilization in supination, if distal radioulnar joint was found to be involved.

Kapandji in 1976¹³ proposed two pin intrafocal pinning.

Weber in 1987¹¹ described the bending mechanism and its relation to the fracture pattern of the distal radius. He also stated that collapse of the fracture is unavoidable due to pull of flexor and extensor tendons.

John M. Rayhack in 1989 and again in **1991**¹⁴ proposed the technique of ulnar- radial wiring to immobilize the distal radio-ulnar joint supplementing the ligamentotaxis.

John k.Bradway (1989)¹³ retrospectively reviewed results in 16 patients treated by open reduction and internal fixation and concluded that internal fixation is the treatment of choice for displaced, comminuted intra articular fractures.

Bartosh and Saldana in 1990¹⁵ stated that the technique of closed traction and reduction will not accurately restore palmar tilt due to thick palmar ligaments as compared to dorsal ligaments.

James shaw et al in 1990³⁸ conducted a biomechanical study and opined primary repair of displaced ulnar styloid avulsion fractures is essential for a stable distal radio ulnar joint.

Metz and Gilula in 1993²² stated that, all distal radius fractures should undergo postero-anterior and lateral view x-rays.

Rikkli et al in 1996¹⁶ described the three column concept of the wrist. He stated that the ulnar column serves as an axis of rotation for forearm and important load transmitter next to the middle column.

Louis W. Catalano III, et al. (1997)²⁴ did a retrospective study to determine the long term functional and radiographic outcomes in a series of

young adults treated with open reduction and internal fixation and concluded that outcome of a distal radial fracture is largely determined by its type.

Fitoussi F, et al. (1997)²⁵ in their study of 34 patients with intra-articular fractures of the distal radius treated with open reduction and internal fixation with buttress plate and screws, concluded that the potential for restoration of normal alignment and stability of fixation are the main advantages of internal fixation with plates.

Carter PR, et al. (1998)²⁶ evaluated a new method of internal fixation of unstable distal radius fractures using an anatomically pre shaped, rigid dorsal low profile plate with recessed screw holes along with autogenous bone graft and concluded that patients with unstable fractures benefited with the new plate.

Jakob M, et al. (2000)²⁷ conducted a study on 76 patients and recommended a double plating method with 2 mm titanium plates, for dorsally displaced fractures, where open reduction is indicated to restore congruency and extra-articular anatomy. It is reliable in providing stable internal fixation and allowing early function.

Megan et al (2002)³¹ demonstrated that the ulnar styloid fractures with significant displacement, associated with distal radius fractures increased the risk of later distal radioulnar joint instability.

Louis W.Catalano, et al.(2004)²⁸ assessed the articular displacements of distal radius fractures and stated that current operative indications include fractures with radiocarpal or distal radioulnar joint step or gap deformities greater than 1-2mm, gross distal radioulnar joint instability or those with extensive metaphyseal comminution. In general, there is tendency to lean toward operative fixation in younger, more active patients.

Ring D et al in 2004³⁵ stated condylar blade plate fixation of unstable distal ulna fractures associated with distal radius fractures gave good alignment and satisfactory results.

Nana AD et al (2005) [23] gave guidelines for acceptable reduction with parameters including radial inclination, radial height, palmar tilt and articular incongruity.

Szabo (2006)[18] stated that, in addition to the triangular fibrocartilage complex (TFCC), further stability to distal radio ulnar joint is provided by pronator quadratus, extensor carpi ulnaris, joint capsule and interosseous membrane.

Walz et al in 2006³⁶ described minimally invasive fixation of distal ulna fractures associated with distal radius fractures using elastic stable intramedullary nailing.

Haugstvedt JR et al in 2006³⁴ studied the relative contributions of the ulnar attachments of the TFCC to the distal radioulnar stability and proclaimed its significance.

Schnall Stephen B et al (2006)²⁹ evaluated the advantages of newer method of internal fixation with fracture specific implants and stated that they provided stable fixation with good functional outcome.

RohitArora et al (2007)³⁰ analyzed internal fixation with 2.4 mm locking compression plate and claimed superior stability with maximum number of screws in metaphyseal segment.

Dennison DG in 2007³⁷ stated that open reduction and internal locked plate fixation of unstable distal ulna fractures with concomitant distal radius fracture gave good to excellent alignment and motion with near symmetrical grip strength with minimal transient morbidity.

Belloti et al in 2010³² demonstrated poor outcomes of distal radius fractures associated with ulnar styloid fractures left untreated following a randomized control study.

Brian foster et al in 2012³³ studied a new technique of intrafocal pin placement for distal ulna fractures associated with distal radius fractures.

APPLIED ANATOMY

The word wrist is derived from the word 'WRAESTON' meaning to twist.

The wrist joint proper includes distal 4-5cms of radius, distal ulna and proximal row of carpus. It encompasses radio carpal joint, ulno carpal joint and distal radio ulnar joint.

Skeletal anatomy:

The distal radius consists of the (a) metaphysis, (b) scaphoid facet, (c) lunate facet, and (d) sigmoid notch. The distal articular surface of the radius is concave in both the sagittal and coronal planes, and is normally declined 10 - 15° palmarly and 15 - 25° ulnarly. There are two fossae or facets that articulate with the proximal surfaces of the scaphoid and lunate. The scaphoid fossa is triangular pointing radially, and is larger than the more quadrangular lunate fossa, located on the ulnar side of the radius. The metaphysis is flared distally in both the AP and the lateral planes with thinner cortical bone lying dorsally and radially. The significance of the thinness of these cortices is that the fractures typically collapse dorsoradially. In addition, the bone with the greatest trabecular density lies in the palmar ulnar cortex. The fact that this bone is thicker even in

osteoporotic cadaver specimens may explain the success of internal fixation techniques, which take advantage of this superior bone. Distally, the radius has a somewhat trapezoidal shape. The radial styloid rotates palmarly 15 degrees off the axis of the radius, which makes capture difficult from a dorsal approach. The strongest bone is found under the lunate facet of the radius. The line of force passes down the long finger axis through the capitolunate articulation and contacts the radius at this location⁴¹. The palmar ulnar corner is often referred to as the keystone of the radius. It serves as the attachment for the palmar distal radioulnar ligaments and also for the stout radiolunate ligament.



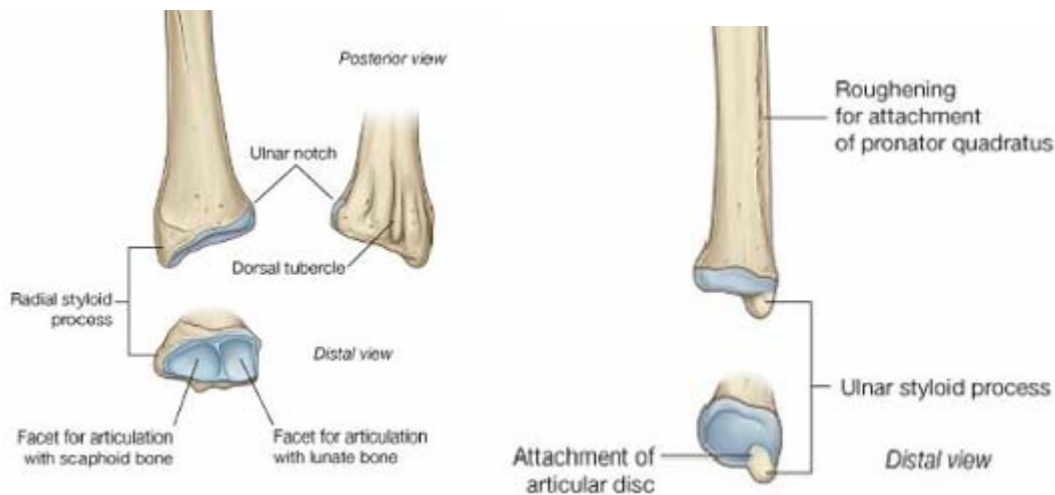

Skeletal anatomy of distal radius and distal ulna

The distal ulna consists of ulnar head and styloid process. The ulnar head is the distal end of the ulna articulating with the sigmoid notch of the distal radius. The ulnar head acts as the pivot around which the distal radius rotates

during the rotational movements of the forearm. The ulnar styloid is another important element of the bony anatomy of the DRUJ. It is a continuation of the subcutaneous ridge of the ulnar shaft and stands as a strut on the end of the ulna to stabilize the ulnar soft tissues of the wrist. The sheath of the extensor carpi ulnaris, the ulnocarpal ligaments: ulno lunate, ulnotriquetralulnocapitate ligaments, and the triangular fibrocartilage all attach to the distal ulna and help maintain the congruency of the DRUJ; most of these attachments are at the base of the ulnar styloid.

Rikkli et al proposed the three column concept of the wrist, each of which is subjected to different forces and must be addressed as discrete elements¹⁶.

The radial column consists of the scaphoid fossa and the radial styloid. Due to the radial inclination of 22 degrees, impaction of the scaphoid on the articular surface results in a shear moment on the radial styloid causing failure laterally at the radial cortex. The radial column, therefore, is best stabilized by buttressing the lateral cortex.

The intermediate column consists of the lunate fossa and the sigmoid notch of the radius. The intermediate column is the keystone of the radius in maintaining the articular congruity and the function of the distal radioulnar joint. Failure of the intermediate column occurs as a result of impaction of

the lunate on the articular surface with dorsal comminution. A direct buttress of the medial aspect of the radius stabilizes the column.

The ulnar column consists of the ulna styloid, but also should include the TFCC and the ulnocarpal ligaments. Significant forces of around 50% are transmitted across the ulnar column, especially while making a tight fist^{16,38}.



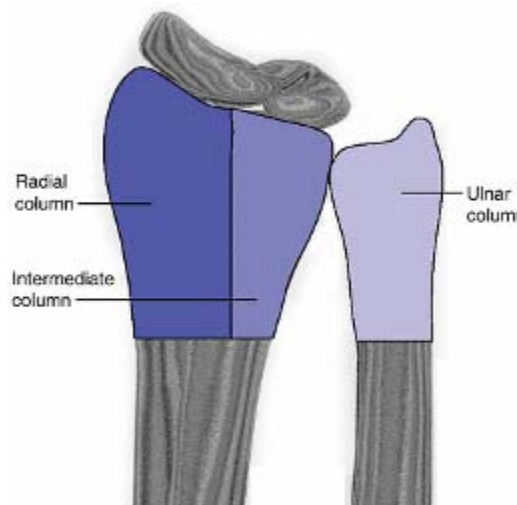

Three columns of the distal radius and ulna

Ligamentous anatomy:

The extrinsic ligaments of the wrist play a major role in the use of indirect reduction techniques. The palmar extrinsic ligaments are attached to the distal radius, and these ligaments are relied on to reduce the components of a fracture using closed methods. There are two factors about these ligaments that make them significant for reduction. First, the orientation of

the extrinsic ligaments from the radial styloid is oblique relative to the more vertical orientation of the ligaments attached to the lunate facet¹⁵.

The second significance of the ligamentous anatomy is due to the relative strengths of the thicker palmar ligaments when compared with the thinner dorsal ligaments. In addition, the dorsal ligaments are aligned in Z manner, which makes them lengthen at lesser force than the palmar ligaments. The significance is that distraction will result in the palmar ligaments becoming taut before the dorsal ligaments. Thus, the palmar cortex is brought out to length before the dorsal cortex. It is for this reason that it is difficult to achieve reduction of the normal 12 degrees of palmar tilt using distraction alone¹⁵.

The ulnotriquetral, ulnocapitate and ulnolunate ligaments also are considered part of the TFCC. They share a common origin from the region of the ulnar styloid base and fan out past the triangular fibrocartilage to insert on the triquetrum, capitate and lunate, respectively. The ligaments are important stabilizers of the ulnar corner of the wrist and resist palmar and ulnar displacement of the carpus, particularly in power grip^{34,38}.

LIGAMENTS OF THE WRIST

Anterior (palmar) view



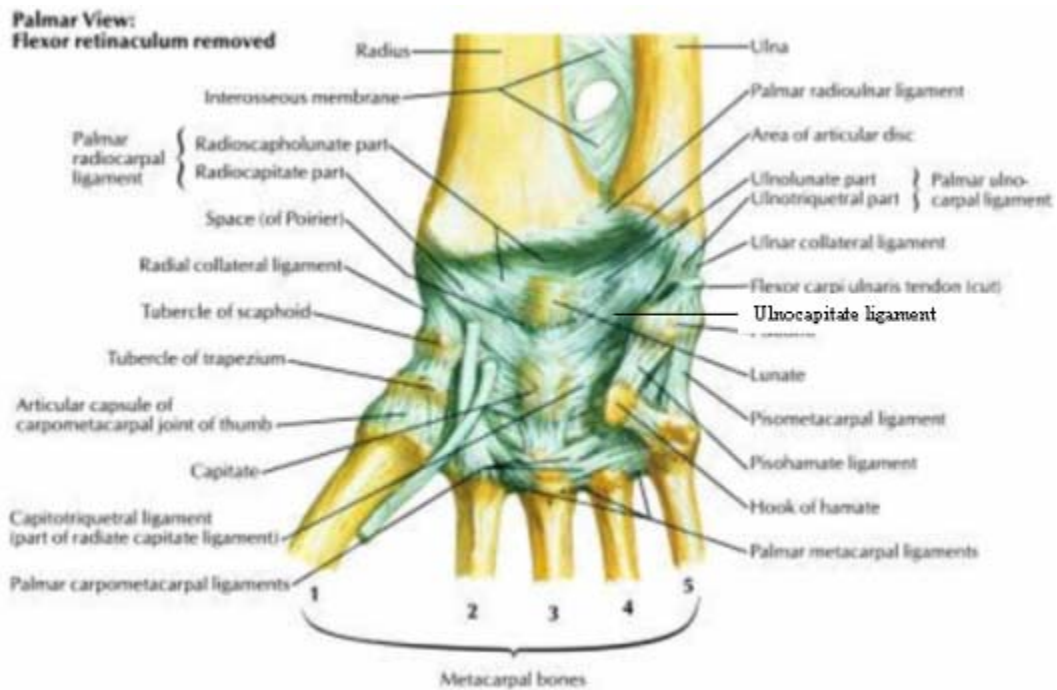

posterior (dorsal) view

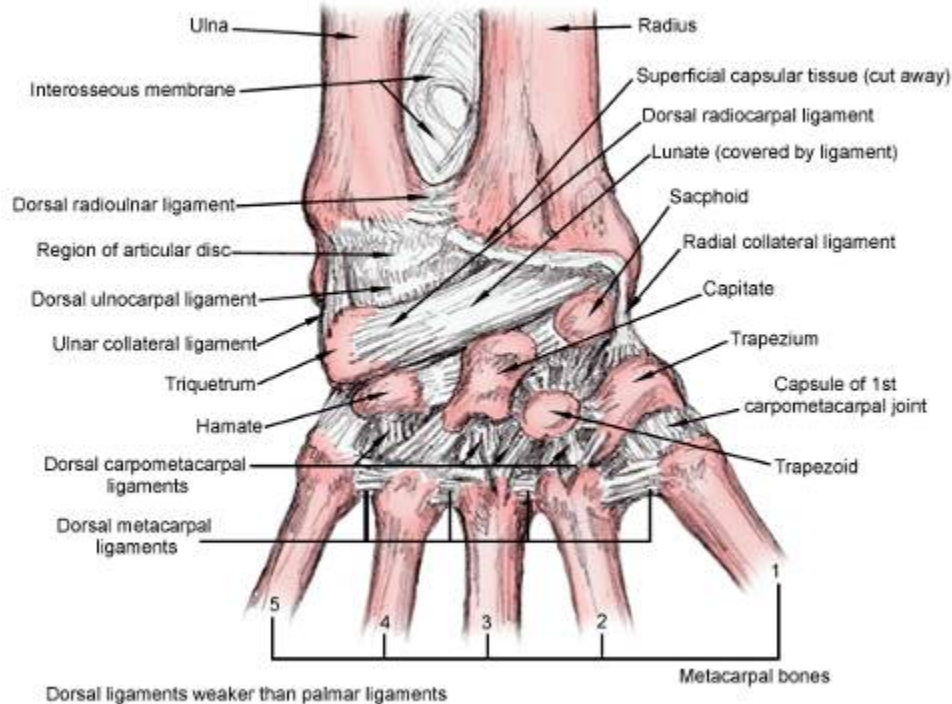

One of the most important structures is the triangular fibrocartilage complex (TFCC), a term coined by Palmer and Werner. It arises from the ulnar aspect of the lunate fossa of the radius and courses ulnarward to insert into the base of the ulnar styloid. It also flows distally, where it is joined by fibers arising from the ulnar aspect of the ulnar styloid and inserts distally into the triquetrum, hamate, and base of the fifth metacarpal. In the center of the complex is the triangular fibrocartilage (TFC) proper³⁴. The periphery of the TFC is thickest, usually measuring 5 mm, and is the portion best suited to bear tensile loads. The rim is well vascularized and therefore has good healing potential.



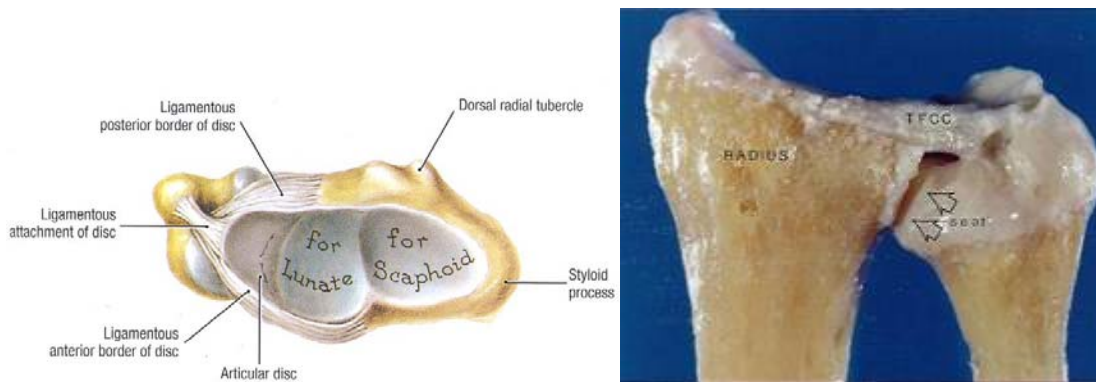

Triangular fibro cartilage and its components

Triangular Fibro cartilage Complex and its components



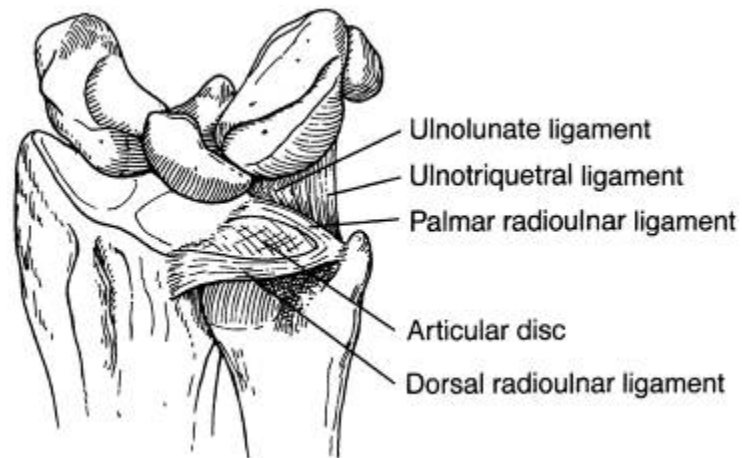

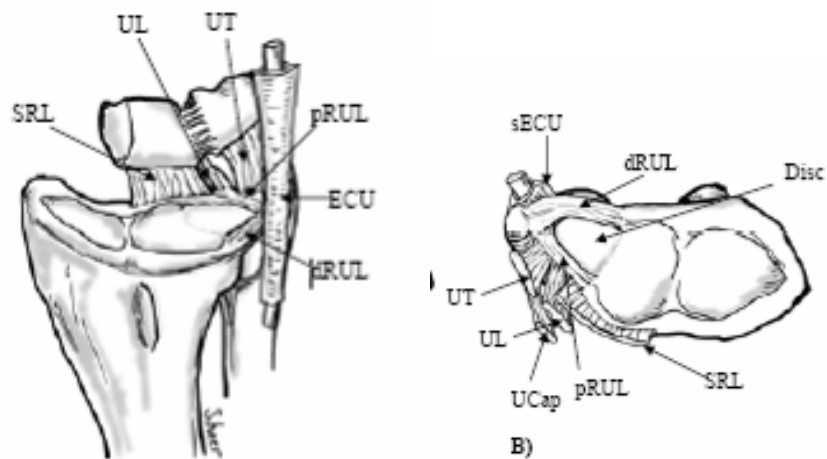

<p>UL- Ulnolunate ligament UT- Ulnotriquetral ligament pRUL & dRUL – Radioulnar ligament UCap – Ulnocapitate ligament ECU- Extensor carpi ulnaris</p>

Muscular anatomy:

The muscles of importance in the distal end of radius are pronator quadratus and extensor carpi ulnaris which are the two dynamic stabilizers of the distal ulna. The pronator quadratus has a superficial head, which is a prime mover for forearm pronation, and a deep head, which helps stabilize the DRUJ. The pronator quadratus actively stabilizes the joint by coapting the ulnar head in the sigmoid notch, particularly in pronation, and passively stabilizes the joint by viscoelastic forces in supination.

The ECU musculotendinous unit has unique features that lend additional stability to the DRUJ complex. Spinner and Kaplan³⁹ and Taleisnik et al demonstrated how the ECU is maintained in its position over the dorsal distal ulna by a separate fibroosseous tunnel deep to and separate from the extensor retinaculum and its significance in distal radioulnar stability by the bowstring effect. Brachioradialis is inserted into the radial styloid raising concern in comminuted fractures where radial styloid is seen as a separate fragment.

The flexor tendons related to the anterior aspect of the distal radius are flexor carpi radialis, palmaris longus, individual tendons of flexor digitorum superficialis and profundus.

The other extensor tendons on the dorsal aspect of the distal radius are abductor pollicis longus, extensor pollicis brevis, extensor carpi radialis brevis and longus, extensor pollicis longus and extensors to digits and indicis.

Flexor Tendons, Arteries and Nerves at Wrist





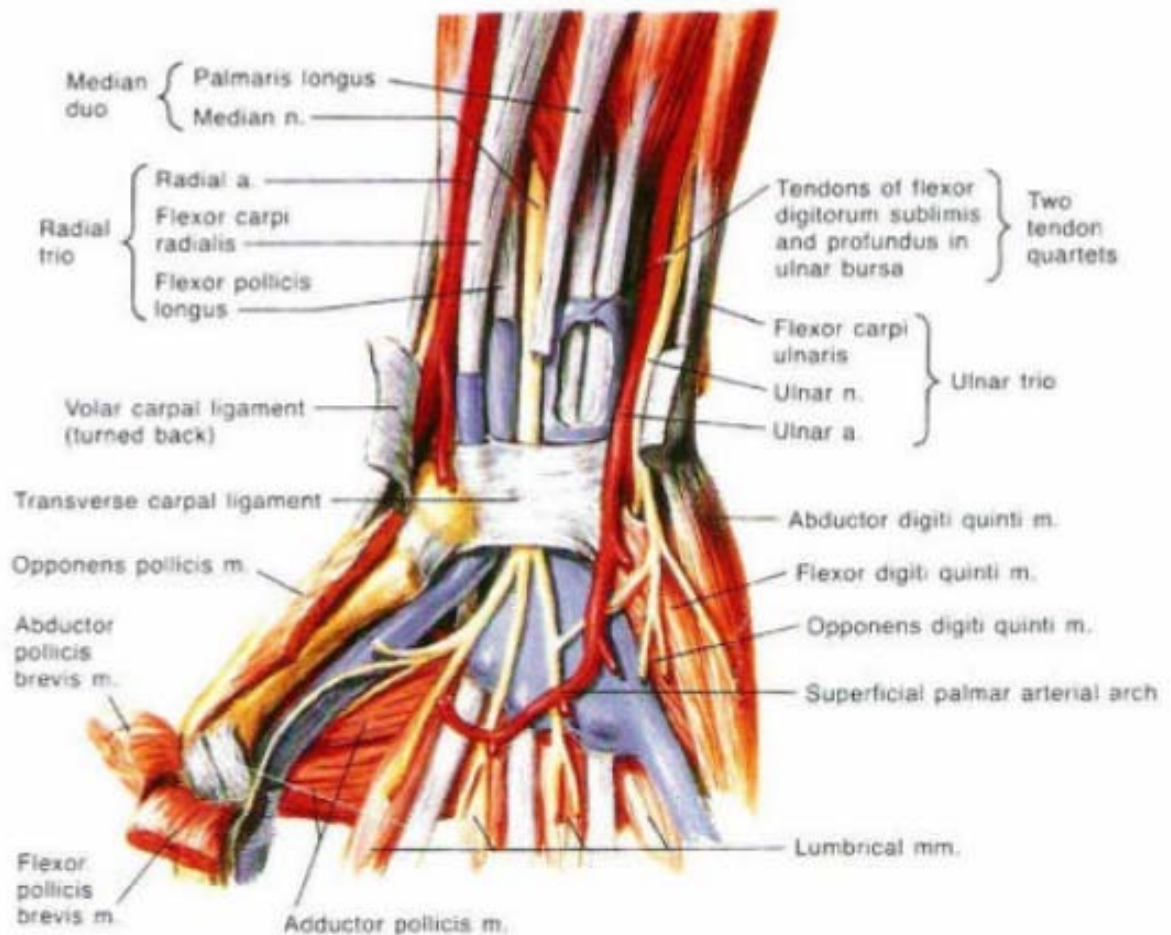

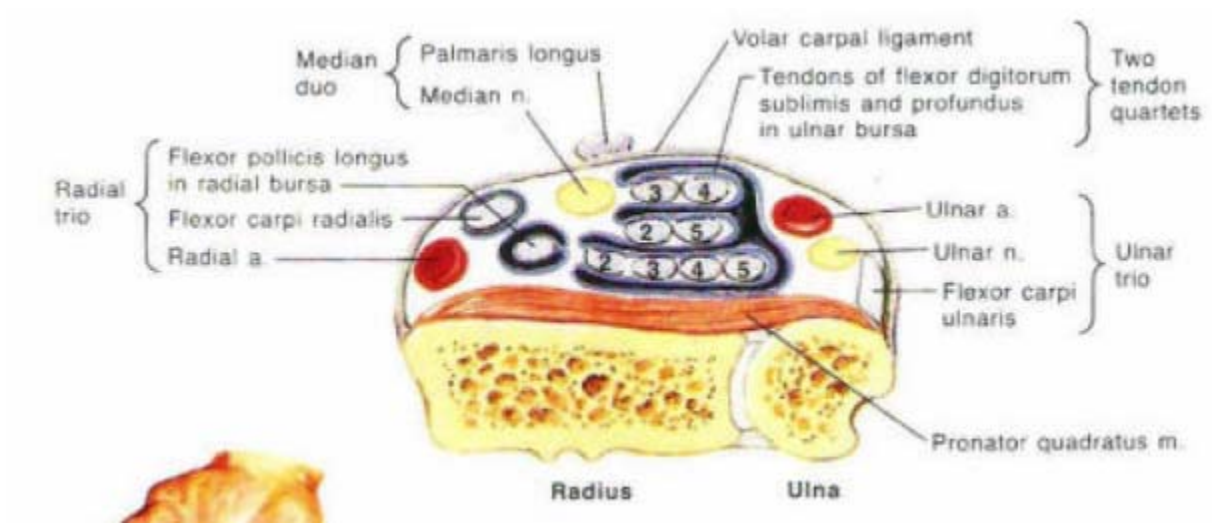

Anterior relations to the Distal Radius and Ulna

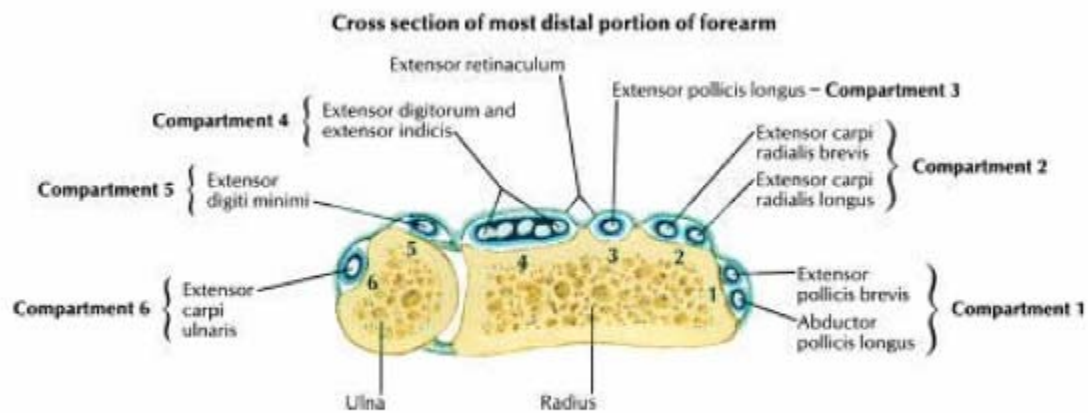

Posterior relations to the Distal Radius and Ulna

Neuro vascular anatomy:

The radial artery lies anterior to the pronator quadratus muscle and the distal end of the radius lateral to the flexor carpi radialis muscle. It leaves the forearm by winding lateral to the wrist. The radial pulse can be felt by gently palpating the radial artery against the underlying muscle and bone.

The ulnar artery often remains tucked under the anterolateral lip of the flexor carpi ulnaris tendon and enters the hand by passing lateral to the pisiform bone and superficial to the flexor retinaculum of the wrist, and arches over the palm.

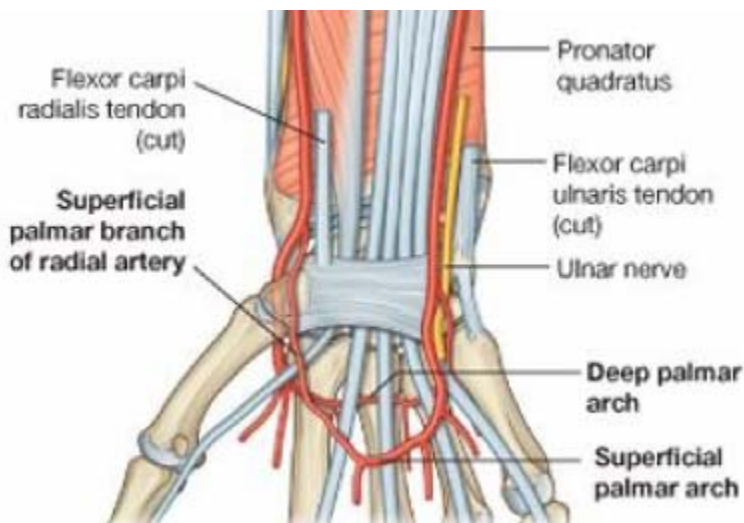

The median nerve becomes more superficial in position at the level of the distal radius, lying between the tendons of the palmaris longus and flexor

carpi radialis muscles. It leaves the forearm and enters the palm of the hand by passing through the carpal tunnel deep to the flexor retinaculum.

The ulnar nerve lies lateral to flexor carpi ulnaris nerve and enter the hand by passing superficial to the flexor retinaculum, medial to ulnar artery and immediately lateral to the pisiform bone.

The superficial branch of the radial nerve lies on the lateral aspect of the wrist in close association with the brachioradialis tendon.



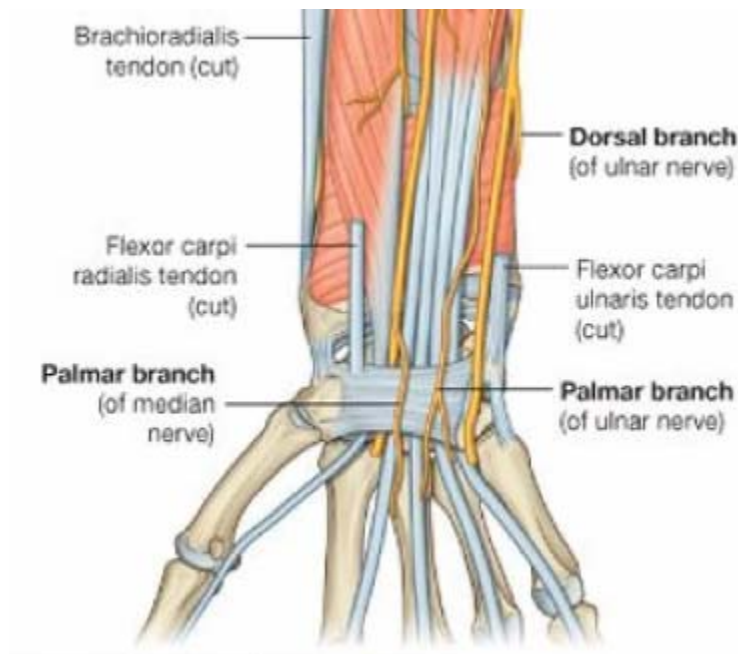

MECHANISM OF INJURY

Distal radius fractures usually occur after a fall on an outstretched hand with wrist in dorsiflexion. The type is determined by the rate, magnitude and the direction of the load. The position of the hand at the time of the injury and the bone quality also determines the fracture pattern to some extent.

Shearing forces over the distal radius by the carpal bones at an inclined angle during the fall leads to partial articular fractures. Volar and dorsal Barton fractures are due to such shear forces exerted by the lunate over the distal radius during fall on outstretched hand. Radial styloid fracture occurs by the scaphoid eccentrically loading on the radial column of the distal radius^{5,41}. These fracture types are not usually associated with ulnar styloid fractures.

Avulsion types of fractures occur by the indirect transmission of the tensile forces exerted over the bone by the ligaments⁴¹. Volar radio carpal ligaments or the radial collateral ligament do avulse the bony fragments as the force dictates. These fractures do rarely cause ulnar styloid fractures.

A fall on the outstretched hand with the wrist joint in 40° to 90° of extension produces a dorsally displaced distal radius fracture^{11,17}. The radius probably fractures first in tension on its palmar surface, followed by compression on

the dorsal surface, resulting in dorsal comminution. This is explained by the bending or incurvation theory. Loading at 70° to 90° of dorsiflexion results in highly comminuted distal radius fractures, while those at lower angles (20° to 40°) of extension results in minimal comminution. Dorsiflexion more than 90° at the time of impact results in carpal injuries¹¹. The ulnar styloid fracture component of the Colles' fracture results from a force transmitted through an intact triangular fibrocartilage complex at a higher magnitude of force and at higher degrees of dorsiflexion. It is usually associated when the dorsal displacement is 32° or more from the anatomical position.

DRUJ mechanisms:



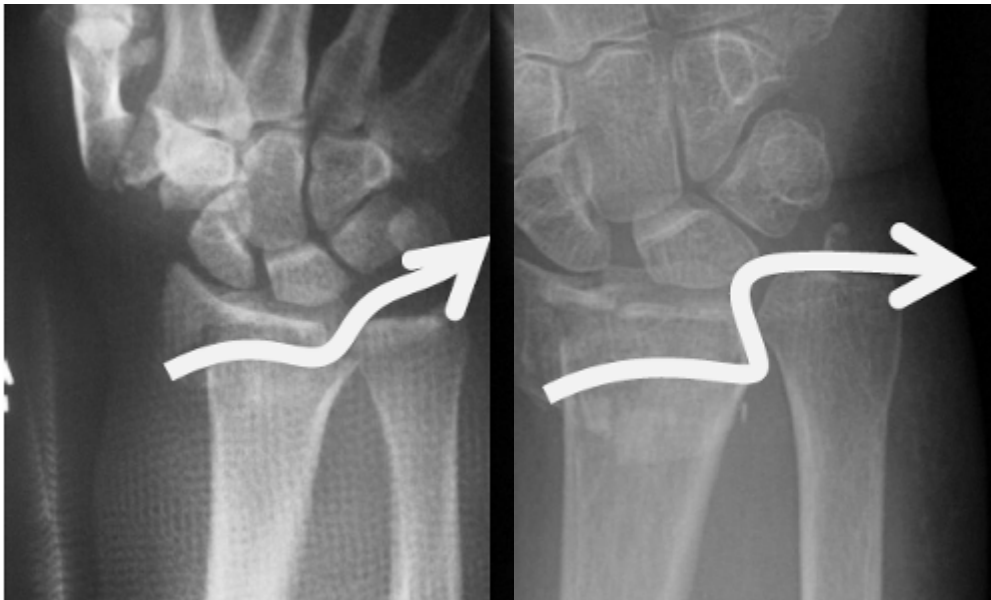

TFCC tear

Basistyloid fracture

The progressive dorsal angulation and displacement but with less magnitude leads to extensor carpi ulnaris subsheath rupture followed by ulnar styloid tip fracture due to ulnotriquetral ligament avulsion. With greater magnitude of force the palmar ulnocarpal ligaments namely ulnotriquetral, ulnolunate and ulnocapitate ligaments pulls forcefully exceeding the bowstringing of ECU leading to basal fracture of ulnar styloid process starting from the palmar side¹⁸.



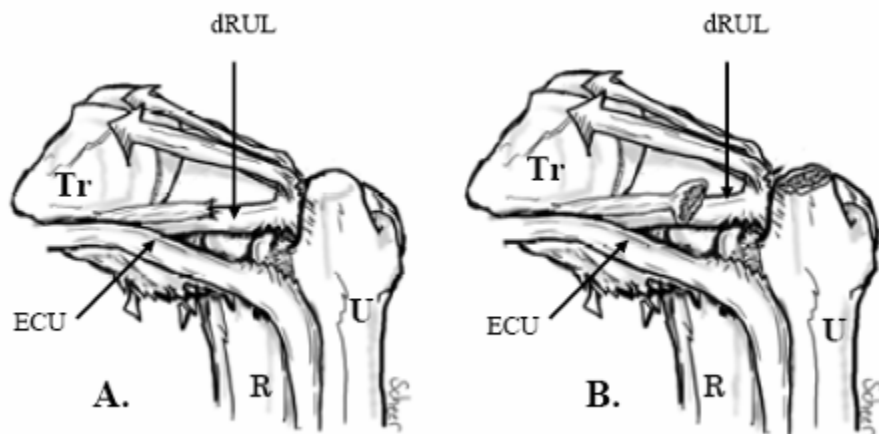

ECU subsheath rupture

A: ulnar styloid intact. B: Ulnar styloid tip fracture



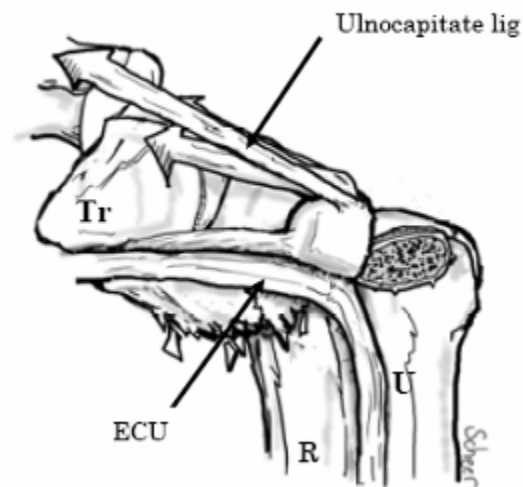

Base of ulnar styloid process fracture

Compression forces are predominant in high-energy, axial loading injuries and lead to impaction of articular fragments⁴¹. These types of fractures are usually associated with interosseous membrane rupture in case of pure axial force and base of ulnar styloid fracture if dorsal angulation force is associated.

MATERIALS AND METHODS

This study was designed to review the Short Term Functional and Radiological outcomes of the treatment of fracture both bones distal forearm by Internal fixation of both the distal ulna and distal radius.

From May 2011 to Nov 2012, 28 consecutive fractures of distal ulna with distal radius in skeletally matured patients were managed primarily by internal fixation with Locking compression plate, Kirschner wire, External fixator, Ellis plate, T plate, tension band wiring, Lag screw or a combination of these. The criteria for patient selection were as follows;

INCLUSION CRITERIA:

1. Age more than 18 years.
2. Fractures involving both the distal radius and distal ulna within 5 cm for the joint line.
3. Muller's type II B (unstable) and type III B (potentially unstable) distal ulna fractures.
4. Fractures under Frykman classification II, IV, VI, VIII
5. Closed fractures.
6. Associated distal radius fracture.

EXCLUSION CRITERIA:

1. Age less than 18 years.
2. Isolated distal ulna or distal radius fractures.
3. Undisplaced fracture.
4. All open fractures.
5. Neglected fractures more than 3 weeks.
6. Severe co-morbidities.
7. Unco-operative and unwilling patient.
8. H/O previous wrist pathology or malunited distal radius fracture.

Patients of both sexes were recruited in the study according to the devised inclusion and exclusion criteria.

PATIENT EVALUATION:

Patients presenting in the Emergency department and the Outpatient department were admitted for thorough evaluation. Detailed history taking was done to ascertain the duration of injury, mode of injury, co morbid illness, and history of previous surgeries and for ruling out any kind of head injury or other system involvement.

Detailed and thorough clinical evaluation was done for the patient as a whole and the limb in specific. General examination of the patient and complete skeletal survey evaluating the clavicle, chest, whole spine, pelvis and all long bones was done. Systemic examination of cardiac, respiratory, abdominal and neurological functions was done.

The involved limb is evaluated for the injuries pertaining to skin in the form of abrasions, contusion, lacerations, punctured wounds etc. Diagnosis of fracture was done clinically with the help of tenderness, swelling, deformity and abnormal mobility (rarely). Vascular examination of the distal forearm, hand and palpation of radial artery and ulnar artery pulses in particular were done. Neurological examination of all peripheral nerves is done with particular attention to Median nerve considering its propensity to get injured because of its anatomical position.

Careful evaluation of the features of impending or established compartment syndrome was done for ruling out those fractures from the study. Specialist opinion to rule out other injuries was got. All eligible patients fulfilling our inclusion criteria were subjected to further radiological evaluation.

RADIOLOGICAL EVALUATION:

Standard posteroanterior and lateral views²² were taken to assess fracture pattern and to assess the parameters like palmar tilt, radial height, radial inclination, displacement and involvement of radiocarpal and distal radio ulnar joints.

- 1. Radial angulation or inclination** – angle between the distal radial articular surface to a line drawn at right angles axis of the radial shaft. Average is about 23 degrees (range 15 to 25 degrees).
- 2. Radial length** – distance between two perpendicular lines to the long axis of the radius, one at the tip of the radial styloid process and the other at the surface of ulnar head. Average is 11 mm (8 to 18 mm).
- 3. Ulnar variance** – is the vertical distance between the distal ends of the medial corner of the radius and the lateral corner of the ulnar head.
- 4. Radial Shift (Width)** – is the amount of displacement of the distal fragment. It is measured between the longitudinal axis of the centre of radius and the lateral point of the radial styloid.
- 5. Palmar tilt** – is the relative angle of the distal radial articular surface in relation to the radial shaft in coronal plane. This averages about 11 degrees.



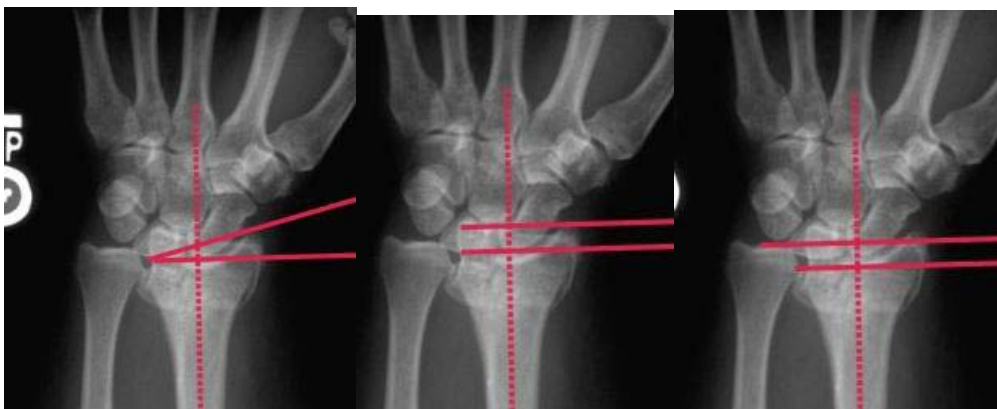

Radial inclination

Radial height

Ulnar variance



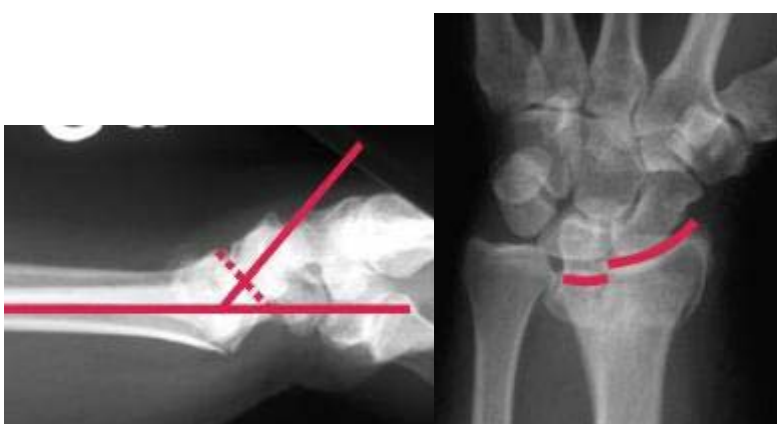

Palmar tilt (Dorsal tilt illustrated)

Articular step



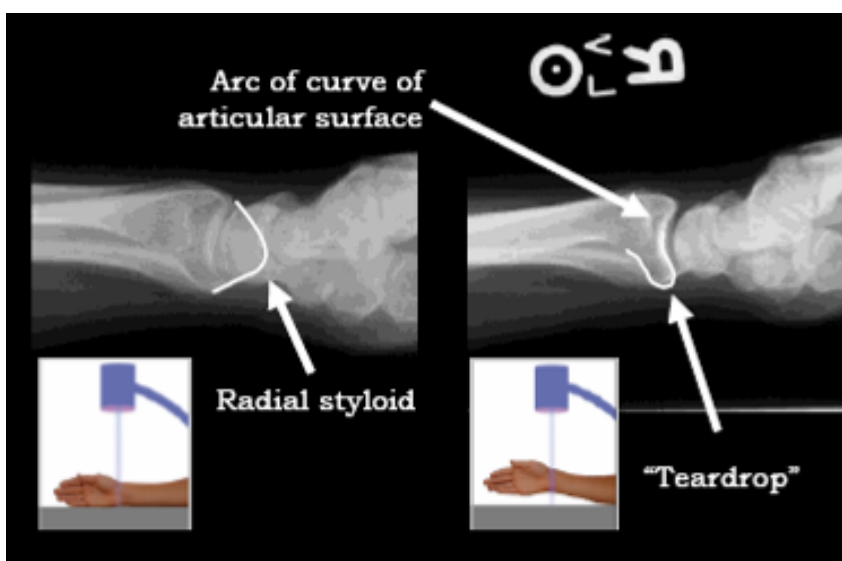

Standard and tilted lateral views

The tilted lateral view⁴⁰ was also taken which is a lateral view taken with a pad under the hand to incline the radius 22° toward the beam. It eliminates the shadow of the radial styloid and provides a clear tangential view of the lunate facet in assessing the depression of the palmar lunate facet.

Oblique views with the wrist in 45° supination and pronation help in visualizing the fracture lines more clearly.

X rays taken with the wrist in manual traction are the most accurate in describing the fracture pattern. Traction restores the gross anatomy of the limb and reduces overlap.

Computed Tomography:

CT scans have joined the armamentarium of investigations in distal radius fractures. They provide the best assessment of articular surface depression, comminution and displacement. In few numbers of cases with suspicion of severe comminution and displacement CT of Wrist with 3D reconstruction was done. Radiographic classification was done.

CLASSIFICATION:

Various classifications had been described in the literature for the distal radius fractures. We considered the classifications that included the distal ulna for practical purposes of our study.

Frykman first described distal ulna fractures associated with distal radius fractures. He established an eponymous classification system¹⁷, which defines the fracture as intra-articular or extra-articular. It also describes the involvement of radiocarpal and distal radioulnar joints along with the presence or absence of ulnar styloid process fracture. This system does not quantitatively assess the degree of comminution, shortening and the initial impact. Hence, the prognostic value is low in suggesting a treatment..

Type Fracture

- I Extraarticular radial fracture
- II Extraarticular radial fracture with an ulna fracture
- III Intraarticular fracture of the radiocarpal joint without an ulna fracture
- IV Intraarticular radial fracture with an ulna fracture
- V Fracture of the radioulnar joint
- VI Fracture into the radioulnar joint with an ulnar fracture
- VII Intraarticular fracture involving radiocarpal and radioulnar joints
- VIII Intraarticular fracture involving radiocarpal and radioulnar joints with an ulnar fracture



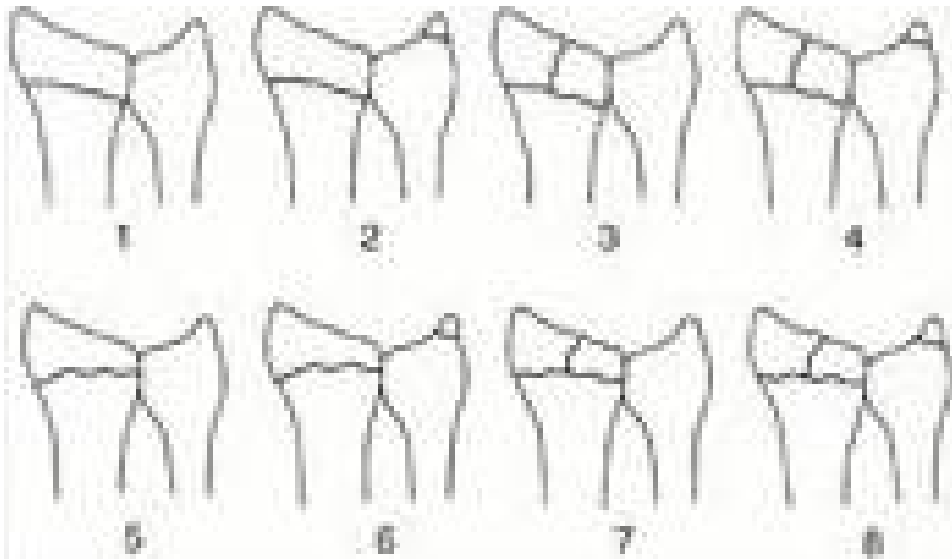

Frykman classification of Distal Radius fractures.

Fernandez proposed a mechanism-based classification system that would address the potential for ligamentous injury and thereby assist in treatment recommendations⁴¹.

Type I: Metaphyseal bending fractures with the inherent problems of loss of palmar tilt and radial shortening relative to the ulna (DRUJ injuries).

Type II: Shearing fractures requiring reduction and often buttressing of the articular segment.

Type III: Compression of the articular surface without the characteristic fragmentation; also includes the potential for significant interosseous ligament injury.

Type IV: Avulsion fractures or radiocarpal fracture dislocations.

Type V: Combined injuries with significant soft tissue involvement due to the high-energy nature of these fractures.



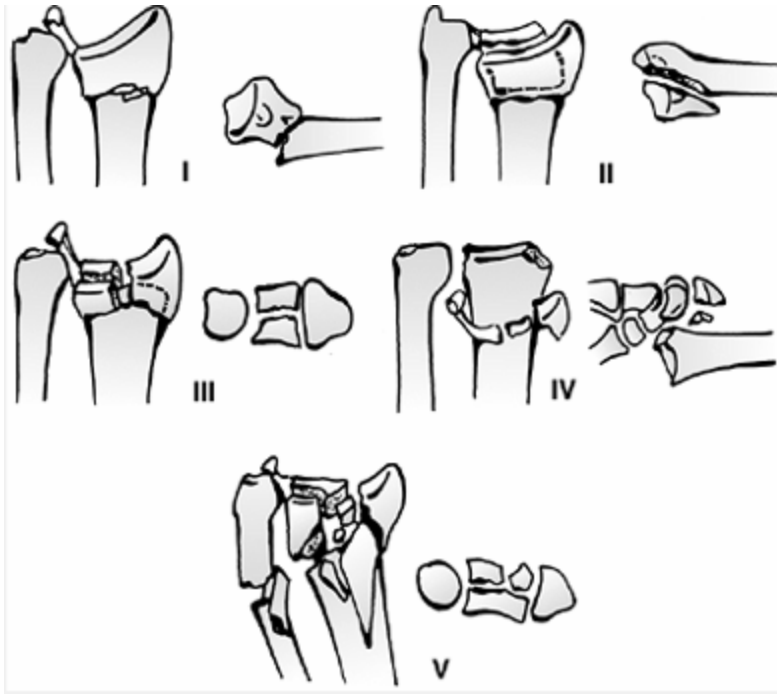

AO developed the Comprehensive Classification for Long Bone Fractures.

The distal radius and ulna are designated as 23 and is further classified into three types as given below.

23A – Extra-articular Fracture

A1 – Extra-articular fracture of the ulna, radius intact.

A2 – Extra-articular fracture of the radius, simple and impacted.

A3 - Extra-articular fracture of the radius, multifragmentary.

23B – Partial articular fracture wherein the fractures involve only part of the articular surface, while rest of that surface remains attached to the diaphysis.

B1 – Partial articular fractures of the radius, sagittal.

B2 – Partial articular fracture of the radius, dorsal rim (Barton).

B3 – Partial articular fracture of the radius, volar rim (reverse Barton).

23C – Complete articular fracture, wherein, the articular surface is disrupted and completely separated from the diaphysis.

C1 – Complete articular fracture of the radius, articular simple, metaphyseal simple.

C2 – Complete articular fracture of the radius, articular simple, metaphyseal multifragmentary.

C3 – Complete articular fracture of the radius, multifragmentary.

Modified AO Classification







It is simplified to 5 Intra-articular fractures

A – Extra-articular, B – Partial articular, B1 : Radial Styloid, B2 : Dorsal rim fractures, B3 : Volar rim fractures, B4 : Die Punch fractures, C – Complete articular

The only modification to the AO system was the addition of the "die-punch" fracture to the partial articular fractures group.



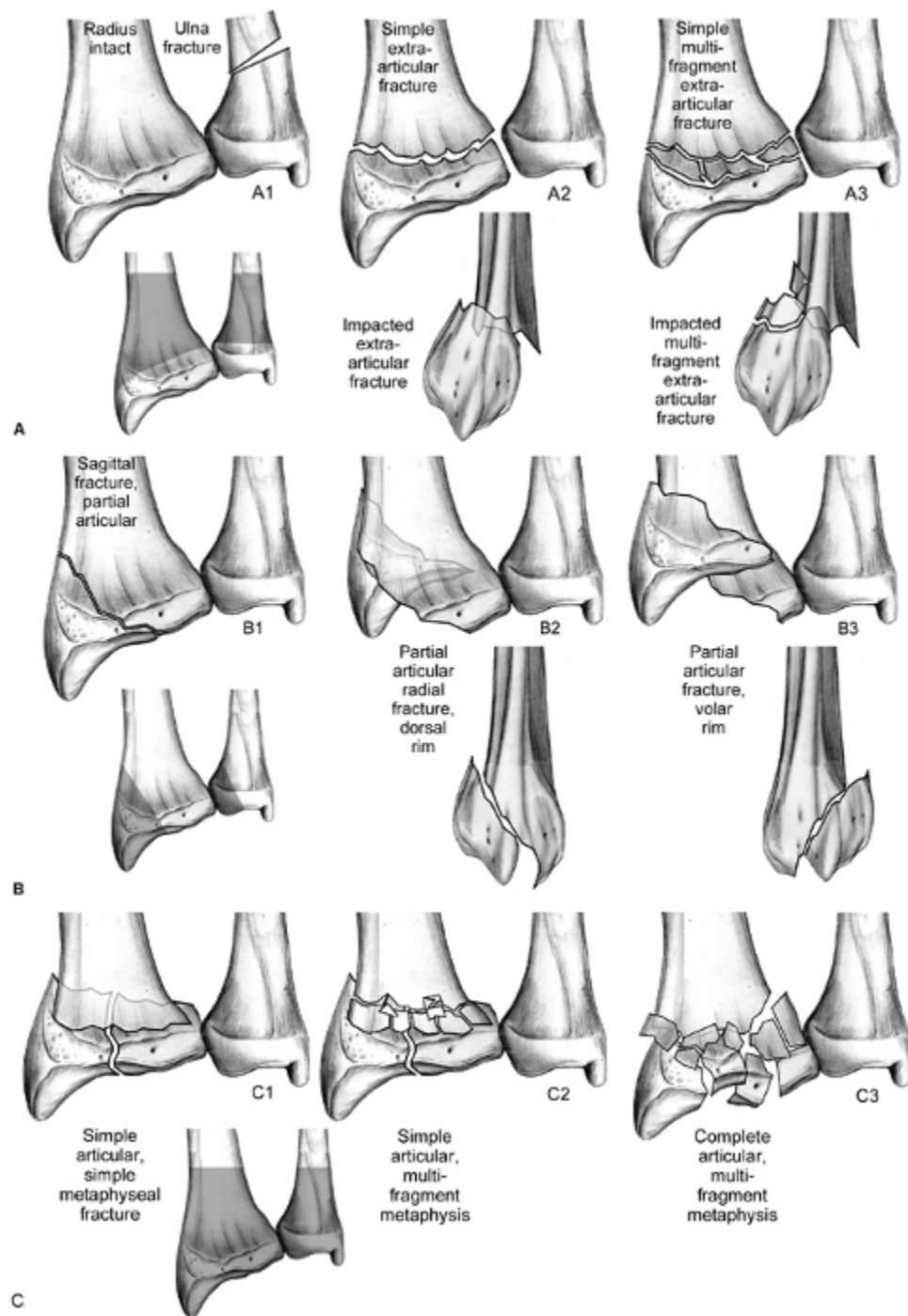

Muller's classification for Distal Ulna fractures.

	Pathoanatomy of the lesion	
Type I stable (following reduction of the radius the distal radioulnar joint is congruous and stable)	 <p>A Fracture Tip ulnar styloid</p>	 <p>B Stable fracture Ulnar neck</p>
Type II unstable (subluxation or dislocation of the ulnar head present)	 <p>A Tear of triangular fibrocartilage complex and/or palmar and dorsal capsular ligaments</p>	 <p>B Avulsion fracture Base of the ulnar styloid</p>
Type III Potentially unstable (subluxation possible)	 <p>A Intra-articular fracture of the sigmoid notch</p>	 <p>B Intra-articular fracture of the ulnar head</p>

PREOPERATIVE WORKUP:

The limb was stabilized in an Above Elbow slab temporarily and limb elevated to reduce the pain and swelling. Further investigations were done for anaesthetist opinion and assessment obtained. All patients included in the study were subjected to the described surgical procedure, after surgical fitness was obtained.

SURGICAL PROCEDURE:

All internal fixations were performed in the Institute of Orthopedics and Traumatology, Rajiv Gandhi Government General Hospital & Madras Medical College, Chennai. The fractures were treated with internal fixation with or without external fixation for both the distal radius and ulna.

PREOPERATIVE PLANNING

The choice of a particular procedure for each case depended on the fracture pattern, reducibility and stability and quality of bone. The armamentarium of plates for distal radius were T buttress plate, side specific Ellis plate, 3.5 mm locking compression plate, 2.4 mm Locking compression plate, external fixator and Kirschner wires. The choice of implants for distal ulna were 1 mm Kirschner wires, 24G SS wire for tension banding and 1/3rd tubular locking plate.



Various implants 2.4mm LCP, T plate, Ellis plate, 3.5mm LCP, Kirschnerwire.

PATIENT POSITIONING

Patient was positioned supine on the radiolucent table with side arm-board. Image intensifier was positioned under the arm-board so as to visualise the distal radius, distal ulna and the articular surface in AP and lateral views.

SURGICAL TECHNIQUE:

All procedures were performed under general or regional anaesthesia (supraclavicular or interscalene block). Our standard practice was preoperative prophylactic intravenous cefotaxime and usage of diathermy for haemostasis.

The standard volar approach was undertaken to fix the fragments of the distal radius. In cases where the radial column fragment was initially approached, the plane between the radial artery and the flexor carpi radialis was used. For the intermediate column fragment under the lunate facet, plane between the flexor carpi radialis tendon and the median nerve was

used. The distal and lateral borders of pronator quadratus were erased and retracted ulnarward.



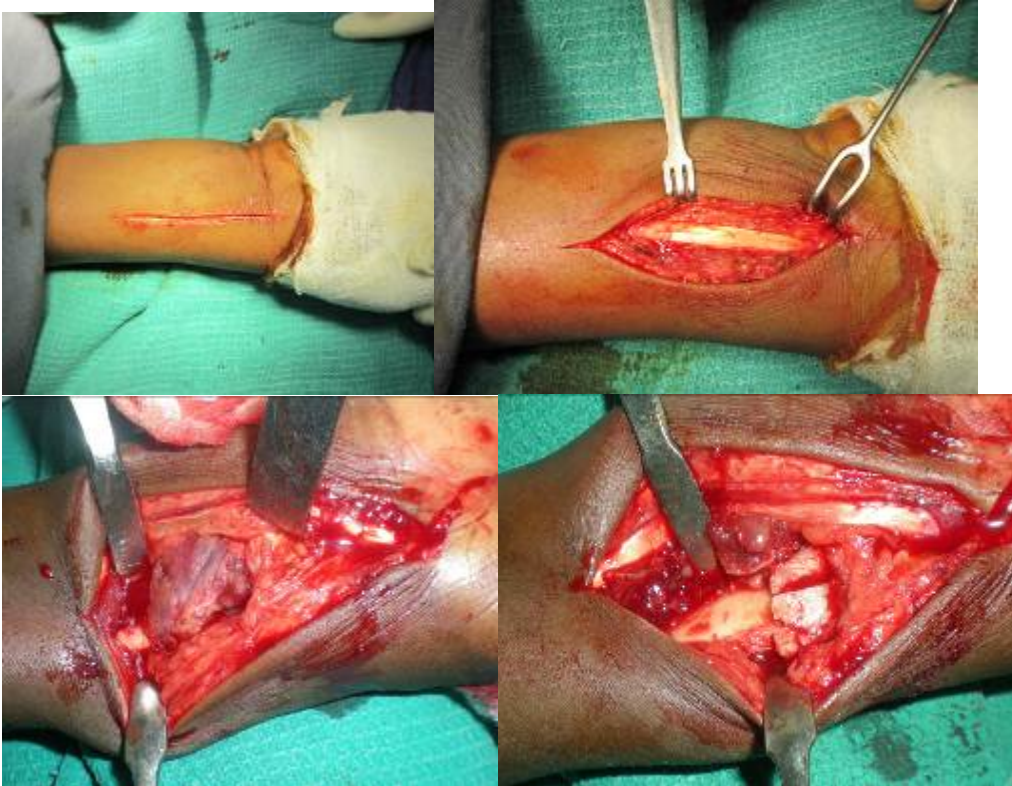

Intra operative pictures of the Exposure of the Distal Radius

The standard subcutaneous approach was used for the distal ulna for fixation. The surgical plane was between the extensor carpi ulnaris and the flexor carpi ulnaris.

Closed reduction and external fixation was done for those with skin conditions not permitting for open reduction.

Open reduction was performed using intrafocal leverage, traction, and temporary fixation with Kirschner wires followed by definitive fixation with the implants of choice.

In cases which had a displaced radial styloid or fragments too small for other means of fixation, was fixed with Kirschner wires augmented with external fixator or cast immobilization.

Open reduction and internal fixation with T or Ellis buttress plate and screws was done for comminuted fractures with good bone quality. It was also indicated for case which had >2 mm residual articular step-off after reduction.

Locking compression plates with 2.4 mm or 3.5 mm screws were used for comminuted fractures with relatively poor bone quality.



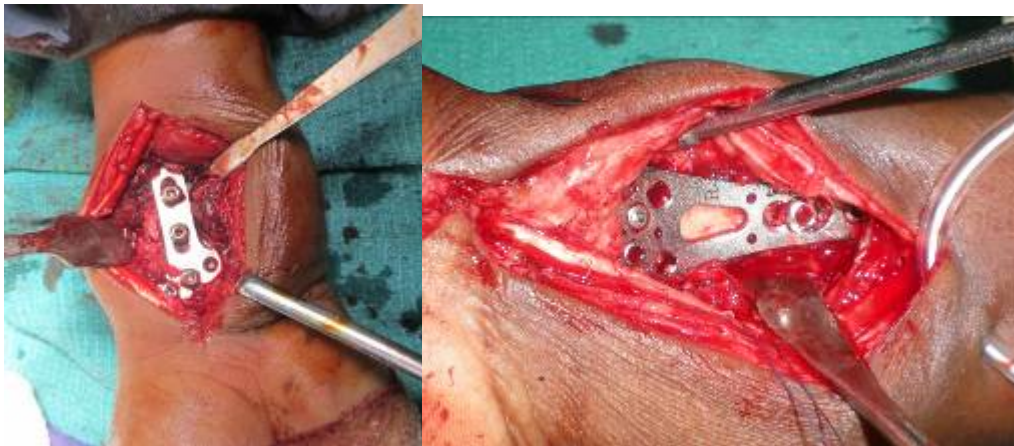

Intra operative picture of Distal Radius with Ellis and LCP

Base of ulnar styloid fractures were fixed with 2 mm lag screw or Tension band wiring with two 1 mm Kirschner wire and 24G SS wire.

Ulnar head fractures were treated with 1/3rd tubular Locking plate.



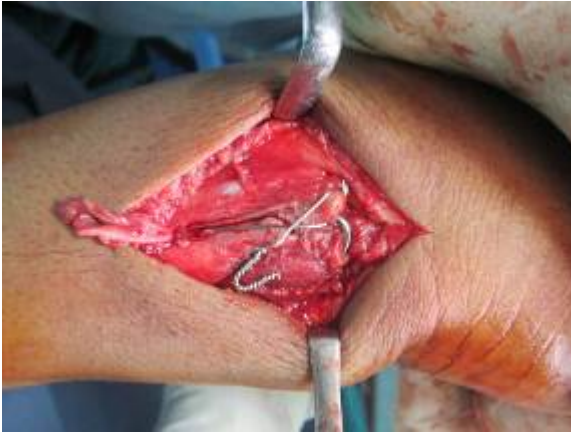

Intra operative picture of Tension Band Wiring of Distal Ulna

POSTOP PROTOCOL:

All patients were given I.V third generation cephalosporin during induction which was continued for 3-5 days post operatively. The hand and forearm was initially placed in a compressive dressing extending from hand to below elbow and elevated for forty-eight to seventy-two hours to reduce swelling. All patients were encouraged to begin an early active range of motion of the wrist and hand as tolerated. The patients fixed with Kirschner wire alone were immobilized with below elbow cast for three to six weeks based on the bone quality and mobilized thereafter. Sutures were removed on the twelfth post-operative day. Patients were not allowed to lift heavy weight for twelve to sixteen weeks.

POSTOP RADIOLOGICAL EVALUATION:

Standard posteroanterior and lateral views were taken to assess fracture pattern and to assess the parameters like palmar tilt, radial height, radial inclination, residual deformity. The 22° tilted lateral view was also taken to assess any residual depression of the palmar lunate facet.

The radiological evaluation was performed with

Sarmiento's modification of Lindstrom's criteria.

Result	Deformity	Residual dorsal tilt in degrees	Radial shortening in mm	Loss of radial inclination in degrees
Excellent	No or insignificant	0	< 3	< 5
Good	Slight	1 – 10	3 – 6	5 – 9
Fair	Moderate	11 – 14	7 – 11	10 – 14
Poor	Severe	> 14	> 11	> 14

FOLLOWUP EVALUATION:

All patients were reviewed by a single observer. Clinical assessment included time to return to work, presence of wrist pain, range of motion, loss

of alignment and radial height and grip strength using gripometer. Radiographs were reviewed monthly for fracture union and to assess fracture alignment. Bony union was defined in both clinical and radiological terms with radiological evidence of bridging trabeculae across the fracture site and disappearance of the fracture line in both posteroanterior and lateral views and clinical evidence of normal activities without pain.

The functional outcome of the patients were evaluated with Mayo Wrist Score.

Mayo Wrist Score

Section 1: Pain intensity

No pain	– 25
Mild occasional	– 20
Moderate, tolerable	– 15
Severe, intolerable	– 0

Section 2: Functional status

Returned to regular employment-	25
Restricted employment	- 20
Able to work, but unemployed	- 15
Unable to work because of pain	- 0

Section 3: Range of motion

3a: % of normal side	3b: If other hand injured	
100 %	> 120*	- 25
75-99 %	90-120*	- 15
50-74 %	60-90*	- 10
25-49 %	30-60*	- 5
0-24 %	< 30*	- 0

Section 4: Grip strength - % of normal

100 %	- 25
75-100 %	- 15
50-75 %	- 10
25-50 %	- 5
0-25 %	- 0

OBSERVATION AND RESULTS

The following observations were made in the study.

AGE INCIDENCE:

Patients' age ranged from 18 to 82 years. Average: 42.8 yrs

Age in Years	Number of patients
18-20	2
21-30	7
31-40	5
41-50	2
51-60	9
61-70	2
71-80	0
81-90	1
Total no of patients	28



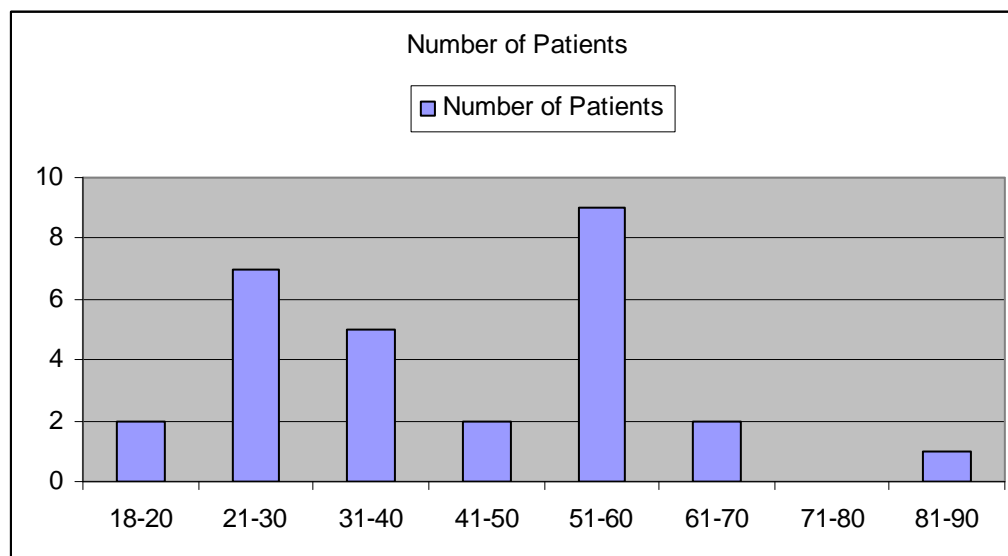

SEX INCIDENCE:

In our series Males predominated with the ratio of 2.1:1



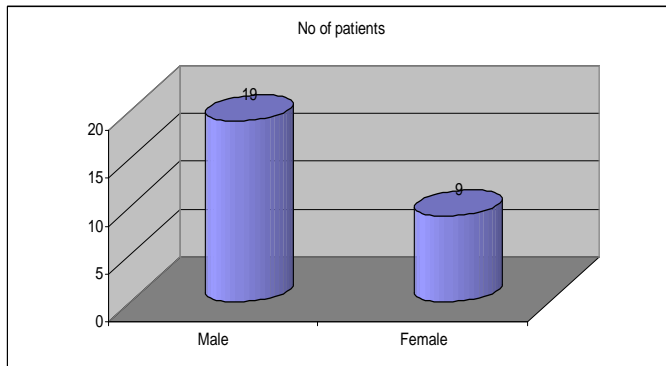

Sex	Number of patients
Male	19
Female	9

SIDE OF INJURY

In our study 15 patients had Left sided injury accounting for 54% of the total patients.

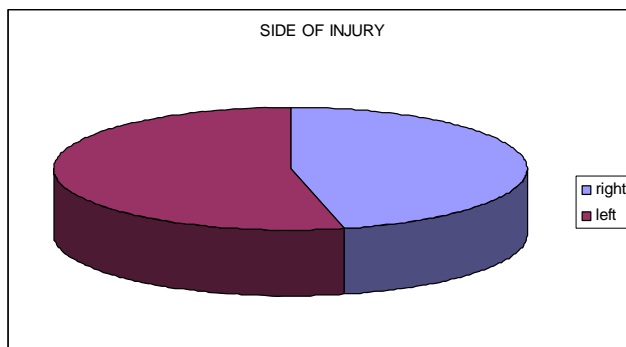

Side	Number of patients
Right	13
Left	15

MODE OF INJURY

In our series **RTA** was the predominant mode of injury.

Mode of injury	Number of patients
RTA	18
Fall on outstretched hand	8
Fall from height	2



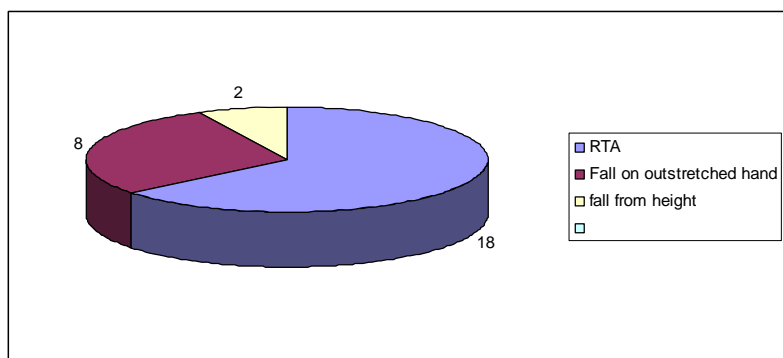

FRACTURE CLASSIFICATION

Muller's classification	
Type II B	17
Type III B	11
Frykman classification	
Type II	8
Type IV	8
Type VI	6
Type VIII	6

In our study Muller's type II B fractures predominated in 61 % of patients.

Frykman's type II fractures was found more common in old age above 50 years and type IV, VI and VIII were found among younger patients.

Only 8 of the 28 patients presented with significant co-morbid illness in the form of Diabetes Mellitus or Systemic Hypertension which were adequately controlled prior to surgery.

All patients belonged to lower socioeconomic strata of the society with moderate built and nourishment.

All closed fractures presented within 3 days from the time of injury.

Twelve patients had associated skeletal injuries which were treated appropriately.

Associated injuries	Number of patients
# Shaft of femur ipsilateral	2
# Both bones Leg ipsilateral	2
# L1	1
C5C6 subluxation without neurological injury	1
# pubic rami	1
# Olecranon ipsilateral	1
Crush injury contralateral arm	1
Crush injury leg contralateral	1
Compartment syndrome of hand ipsilateral	1
# Proximal Humerus contralateral	1

None of the patients had any other major organ involvement.

Neurovascular status was intact in all the patients under study.

The average delay in surgery in our study was 4.4 days and the range was 12 hours to 18 days.

Tourniquet was used in eight patients and hemostasis was achieved in all patients using diathermy before closing the surgical wound.

23 patients were approached by standard subcutaneous approach for distal ulna. Five patients were treated by closed reduction technique with Kirschner wire alone.

17 patients were treated with **tension band wiring** for ulnar styloid fractures and 5 patients were treated with 1/3rd tubular locking plate. One patient was fixed with lag screw.

All the patients were approached by standard volar approach for distal radius except for three, where closed reduction was done and external fixator was applied and augmented with Kirschner wire or screws.

Nine patients were stabilized with side specific Ellis plate for distal radius fracture. Seven were treated with Locking compression plate and three with T buttress plate. Six patients were fixed with Kirschner wire only.

Distal ulna fracture	
Tension band wiring	17
1/3 rd tubular locking plate	5
Kirshner wire	5
Lag screw	1
Distal radius fracture	
Ellis plate	9
Locking compression plate	7
T buttress plate	3
Kirshner wire	6
External fixator	3

Average duration of surgery was one hour and ten minutes with range being 40 minutes to 1 hour and 50 minutes.

Average loss of blood during the surgery was 200 ml ranging between 100 to 450 ml.

Bone grafting was **not done** in any of the cases in spite of the higher degree of comminution in high number of patients as all of them had good bone in the volar intermediate column¹⁶.

The reduction of both the distal radius and distal ulna were confirmed with the image intensifier during the fixation and ensured before closure of the surgical site.

Drain was not used in any of our patients.

Mobilization of the wrist and the hand were initiated from the 2nd post-operative day as tolerated by the patient except for those fixed with External fixator or Kirschner wires alone. Those patients fixed with K wires were initially given below elbow cast and was mobilized by 3-6 weeks, after the removal of the cast.

RESULTS:

The mean follow up was 8.8 months, range being 4 months to 18 months. 25 of the 28 patients had regular follow-up. Two patients are lost to follow-up after 2 months of surgery due to social reasons. One patient in his ninth decade expired in the second post-operative month following myocardial infarction. Hence results of only 25 patients were analyzed.

UNION:

All the patients had good union. The mean time of union was 13 weeks with a range of 10 to 18 weeks with a majority of 52% healed by 12 weeks. Rest of the 12 cases took a longer duration. No case of delayed union was reported. Longer duration to union is noted in patients of older age with relatively poor bone quality.

MALUNION:

Two patients who were treated with kirschner wire alone following closed reduction had malunion with significant dorsal angulation with negative palmar tilt.

RADIOLOGICAL OUTCOME:

Sarmiento's modification of Lindstrom's criteria:

Result	Deformity	Residual dorsal tilt in degrees	Radial shortening in mm	Loss of radial inclination in degrees	Mean
Excellent	21	24	21	19	21.25 (85%)
Good	2	1	3	4	2.5 (10%)
Fair	-	-	1	2	0.75 (3%)
Poor	2	-	-	-	0.5 (2%)



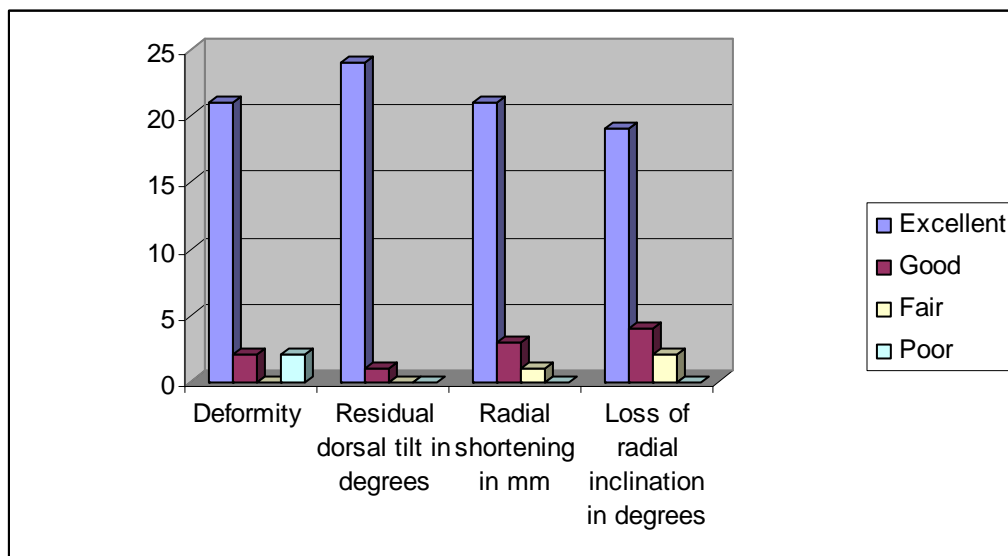

85% of our patients had excellent radiological outcome based on Sarmiento's modification of Lindstrom's criteria. 10% had good results and less than 1% had fair or poor results radiologically.



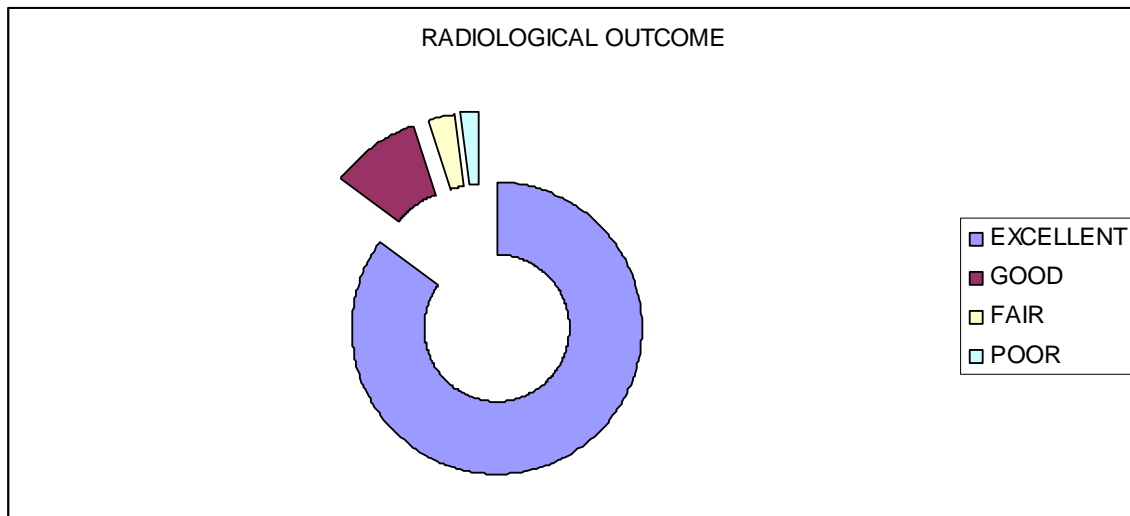

Mean range of motion were flexion 70 degrees (60-80*); extension 60 degrees (55-85*); pronation 70 degrees (55-80*); and supination 65 degrees (45-75*); ulnar deviation 25 degrees (20-35*) and radial deviation 15 degrees (10-20*). Grip strength was assessed using gripometer and was on average 85% compared to the opposite normal side with range being 55% to 100%. Rotational movements were on lower side of our observed range in two patients who had malunion. Grip strength and range of motion was found decreased among the older people who were relatively less co-

operative for the physiotherapy and those treated with K-wires alone and immobilized in cast for a reasonable period of time.

COMPLICATIONS:

Two of our patients had malunion.

Four of our patients had prominent wires that were felt subcutaneously on the ulnar side. None of the four had any functional disturbance or pain because of the same.

Stiffness of the wrist joint and the hand was noted in four patients who were reluctant in mobilizing and attending physiotherapy sessions. Two patients who were immobilized in cast postoperatively had transient stiffness which was overcome with aggressive physiotherapy resulting in good range of motion thereafter.

One of our patients had superficial infection which warranted early removal of K-wire leading to malunion. The infection was controlled by removal of K-wire and antibiotics.

None of the patients in the present study presented with Iatrogenic Neurovascular injury or Implant breakage during the period of follow-up.

None of the patients had distal radio ulnar instability during the period of follow up.

FUNCTIONAL OUTCOME:

Mayo Wrist Score

Result	Number of patients
Excellent	13(52%)
Good	6 (24%)
Satisfactory	4 (16%)
Poor	2 (8%)



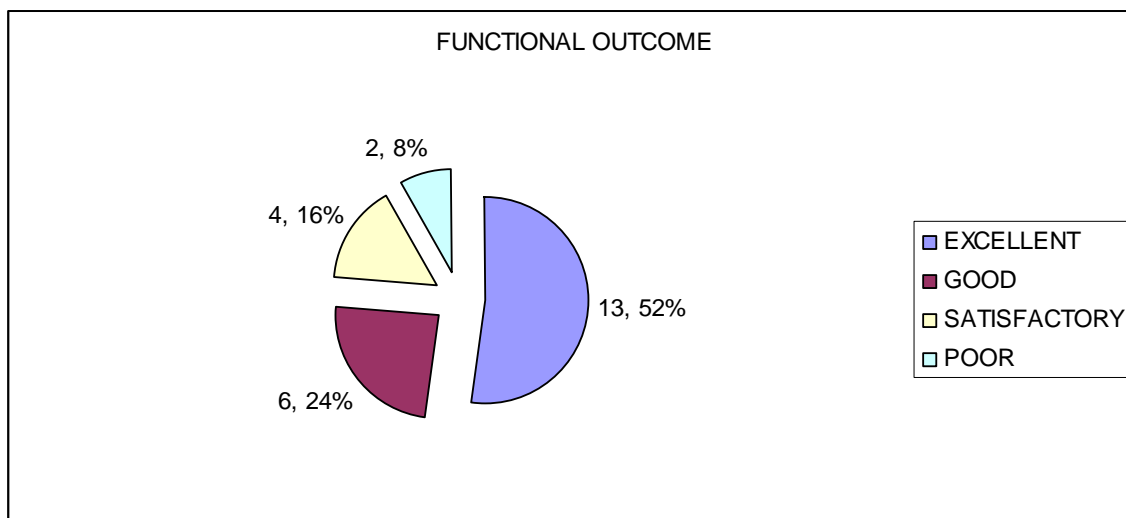

DISCUSSION

The distal radius fractures had been known and evaluated for centuries. The incidence of distal radius fractures is 17 % of all fractures and 75% of forearm fractures as reviewed in various literatures²⁴. The incidence of the intra articular fractures increasing due to rising road traffic accidents. Around 50 - 70% of the distal radius fractures are associated with distal ulna fractures, the exact incidence have not been reviewed in the literature. More than 40% (range 21–61%) of distal radius fractures have an associated ulnar styloid fracture^{31,42,43}. This increases to 86% if the radial fracture is intra-articular⁴⁴. In our study 20 of 28 cases (72%) of distal ulna fractures and 14 of 17 (82%) ulnar styloid process fractures were associated with intra articular distal radius fractures.

The average age was 52 years according to Dennison et al, 73.6 years according to Walz et al where they had given two various fixation techniques for the ulnar head and neck fractures. In our study the average age for ulnar head and neck fractures were 63.5 years. The comparison for average age for distal radius fractures is tabulated below.

	Minimum age in years	Maximum age in years	Average age in years
John K Bradway et al	18	75	40
Jupiter et al	16	76	42
Louis Catalano III et al	17	42	30
Our study	18	82	43

The average age of 43 years in our study is comparable to Bradway et al and Jupiter et al who had an average age of 43, 40 and 42 respectively. The average age for ulnar head and neck fractures with associated distal radius fractures was 63.5 years and is comparable to 73.6 years according to Walz et al.

Our study had a male preponderance with 19 cases of 28 cases and is comparable to various studies given below.

	Males (%)	Female (%)
John K Bradway et al	56	54
Jupiter et al	60	40
Louis Catalano III et al	67	33
Our study	68	32

The higher incidence among males in our study is comparable to Jupiter et al and Louis catalano et al which were 68%, 60% and 67% respectively. The higher incidence among the males would be due to higher involvement in road traffic accidents.

In our study left side (non-dominant) was involved in 54% of cases and is comparable to Walz et al, Louis Catalano et al and Bradway et al's study as given below by tabulation.

	Right side (%)	Left side (%)
John K Bradway et al	50	50
Jupiter et al	61	39
Louis Catalano III et al	48	52
Walz et al	48	52
Our study	46	54

In our study Road traffic accidents dominated with 64% and is comparable to Jupiter et al and Walz et al study.

	RTA (%)	Fall on outstretched hands	Others
John K Brad way et al	31	69	-
Jupiter et al	67	33	-
Louis Catalano III et al	10	67	14
Walz et al	70	30	-
Our study	64	28	8

More number of cases in our study is because of RTA and of younger age. This could be explained by fall on outstretched hand in older age causes extra articular fractures with minimal displacement and without involvement of the ulnar side, which were not included in our study.

The type of fracture could not be compared with any series as we have omitted the Frykman's types I, III, V, VII. As comparable to other study more intra articular fractures are seen among the younger individuals. Though numerous classifications have been described for distal radius none

of them included the associated distal ulna fractures and graded the severity accordingly.

Various techniques and implants have been used for treating the distal radius fractures. From the days of cast application for all the cases the era changed to pinning and casting followed by external fixator application and indirect reduction of the fracture by the principle of ligamentotaxis. Later buttress plates of various shapes were used for internal fixation^{24,28}. The next breakthrough was with the Locking plates which had better anchorage and stability even in the metaphyseal bone²⁸. With advancement came the fracture specific smaller plates and anchorage pins²⁹. The variable angled 2.4mm locking plates are the newer choice with maximum number of screws in the metaphyseal region in the desired direction of anchorage.

In our study 68% of the distal radius were stabilized by open reduction and internal fixation as compared to Bradway et al's 69% and Louis Catalano et al's 71%. The rest were fixed with pinning or external fixator as comparable to other studies.

The importance of the distal ulna came to be known after the three column concept was proposed by Rikklit et al¹⁶. Later many biomechanical and clinical studies were undertaken for knowing the ulnar column and its significance³⁸. It became evident that more load transmission occurred

across the ulnar column especially while making fist, which is a basic requisite for a good functional outcome.

Fixation of the ulnar column was stressed for better function of the wrist and to avoid late distal radio ulnar instability^{31,32}. Many studies revealed negative outcomes of distal radius fixation with untreated distal ulna fractures. Hence the classification of the distal ulna fractures came to vogue. Even separate classification for ulnar styloid fractures were proposed by Fernandez et al. The level of fracture has implications for management. The ulnar styloid fracture at the tip can be treated conservatively as only few ulnotriquetral fibres would be disrupted. The base of the styloid fractures with greater displacement along the line of the distal radius are to primarily fixed to achieve osteosynthesis to prevent later complications.

The clinical assessment of the distal radio ulnar joint becomes difficult in the emergency room setting. It can be assessed under anaesthesia after rigid fixation of the distal radius.

MRI at the acute stages will be deceiving due to edema and hemarthrosis. Further MRI seems to have less sensitivity in picking up the TFCC tears.

Primary fixation of the distal ulna fractures along with distal radius fixation gives less morbidity to the patients than later complications like distal radio ulnar instability and reconstructive procedures for those^{35,37,38}.

Many new fixation techniques have started to emerge for distal ulna fixation. Kirschner wire pinning was initiated along with distal radius pinning³⁸. Improved biomechanical understandings of the TFCC complex and the ligaments of the wrist led to the implementation of tension band wiring⁴³ of the ulnar styloid fractures and this provided for early mobilization of the wrist. Later special plates like condylar blade plate³⁸, hooked locking compression plate for distal ulna were invented and the biomechanical properties of them were studied. Elastic intramedullary nails were also used for fixing distal ulna fractures and claimed to be superior³⁶.

Various studies of fixation for distal ulna are coming forth. Whatever be the implant used for attaining the osteosynthesis of the distal ulna, it is important to understand the pathomechanics behind the fracture of the distal ulna or the base of the styloid process fracture.

In our study the average palmar tilt was 4.56° degrees (range -5° to 11°), radial height was 9.1mm (4-11mm) and radial inclination was 20.2° (10-23°).

	Palmar tilt In degrees	Radial height in mm	Radial inclination in degrees
Ring D et al	8	-	21
Dennison et al	8	10	20
Our study	4.6	9.1	20.2

The average range of motion is comparable to other studies as tabulated below.

	Flexion in degrees	Extension in degrees	Pronation in degrees	Supination in degrees	Ulnar deviation in degrees	Radial deviation in degrees	Grip strength % of opposite side
Ring D et al	48	52	76	70	-	-	64
Denni son et al	59	59	67	72	-	-	97
Our study	71	60	69	65	24	16	86

Good functional results have been reported with any modality of treatment in low energy fractures in elderly but the ideal treatment for high energy injuries with associated distal ulna fractures is still being debated. The goals of the treatment are anatomical reduction of the articular surface and achieving distal radio ulnar congruity and early mobilization.

In our study we had 52% of excellent results based on Mayo wrist score and are comparable to other studies as tabulated below.

	Excellent	Good	Fair	Poor
John K Bradway et al	44	12	44	-
Jupiter et al	63	20	17	-
Dennison et al	80	20	-	-
Ring D et al	24	60	16	-
Our study	52	24	16	8

Complications were minimal and are comparable with standard studies. We had four patients with prominent wires, one case with superficial infection and four patients with wrist and hand stiffness. Walz et al reported a complication of spontaneous nail extrusion in one patient. Dennison et al

reported one case of superficial infection and prominent implants in two patients.

In our study none had distal radio ulnar instability comparable to Dennison et al study of distal ulna fixation with concomitant distal radius fractures, Ring D et al study of condylar blade plate fixation for distal ulna for 24 patients and Walz et al study of distal ulna fixation with elastic nails.

Primary internal fixation of distal ulna along with distal radius facilitates early mobilization and hence earlier return to activities with good range of movements, especially rotations.

CONCLUSION

From our study, we conclude that

- Primary fixation of the distal ulna fractures along with distal radius fractures is essential for good functional outcome and to avoid distal radio ulnar instability.
- Necessity of new classification for distal radius fractures associated with distal ulna fractures is evident for planning the management and for prognostic evaluation.
- Conservative management or internal fixation with Kirschner wires alone is not sufficient.
- Stable fixation of the distal ulna fractures can be obtained using tension band wiring or lag screw for ulnar styloid process fractures and 1/3rd locking tubular plate for ulnar head and neck fractures.
- Hence the evidence for primary Distal Ulna fixation is more compelling. However long term follow up is needed to further validate our findings.

CASE ILLUSTRATIONS

CASE 1

Radhakrishnan 23yrs/Male

Pre op x-ray



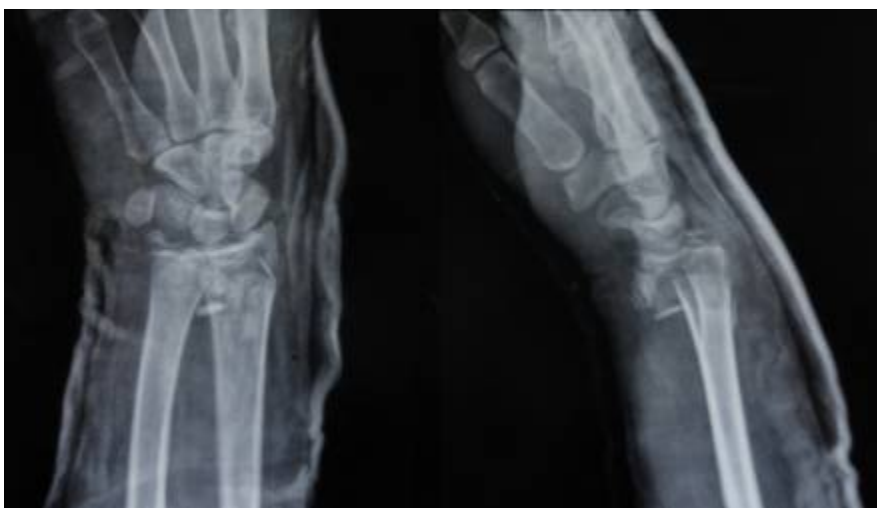

Post op x-rays



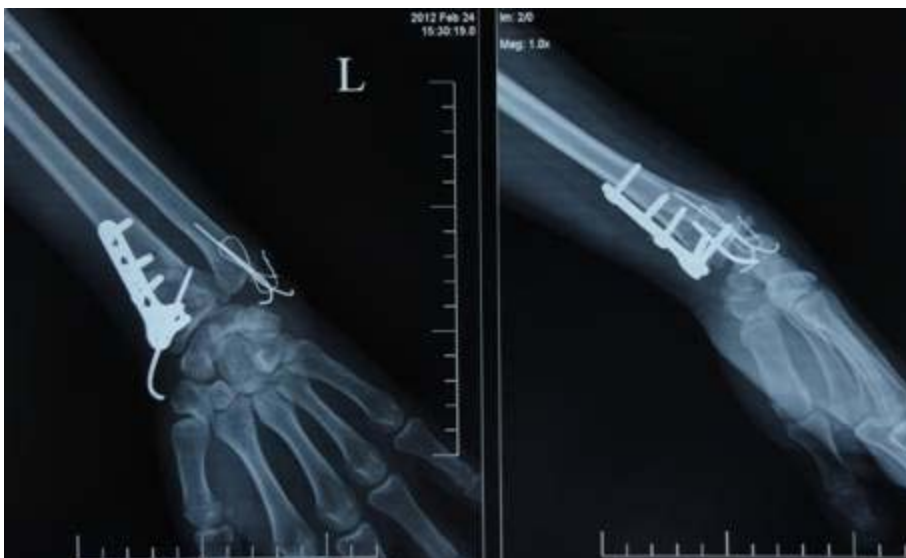

15 months follow up



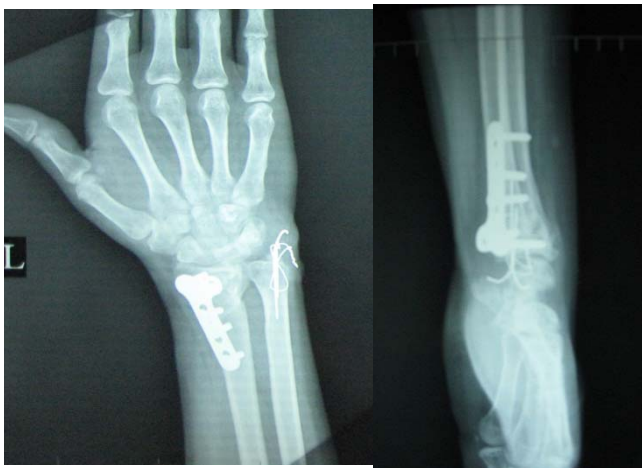

Clinical photos



CASE 2:**Arumugam 38yrs/ Male**

Pre op x-rays



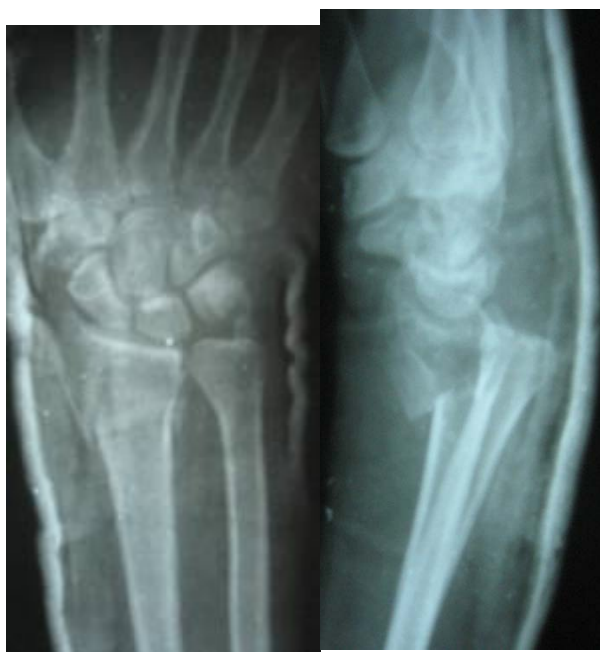

Post op x-rays



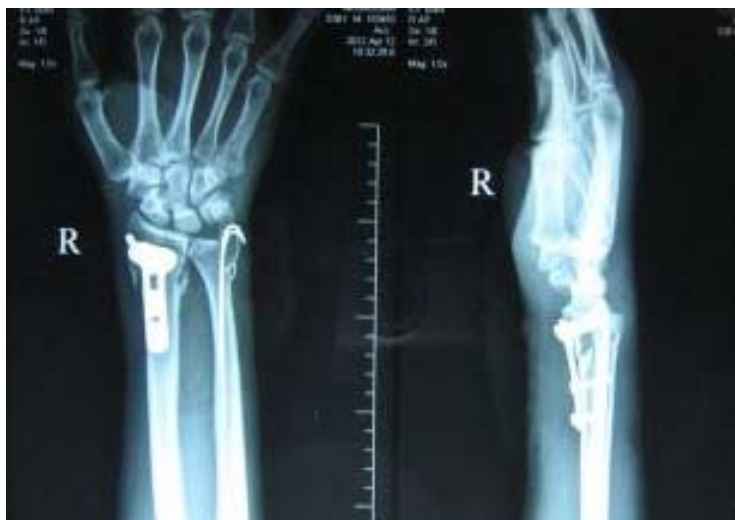

6 months follow up



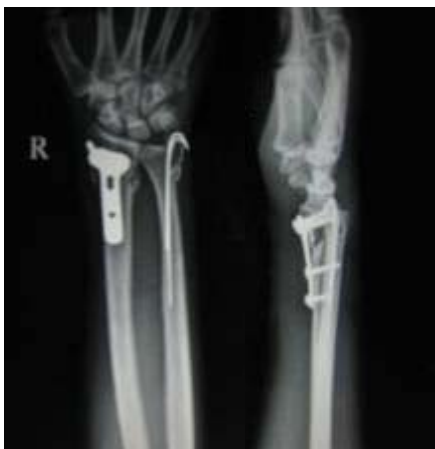

Clinical photos

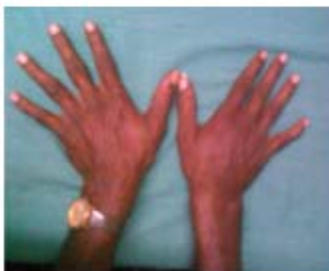

CASE 3:**Balaji 25 yrs/ Male**

Pre op x-rays



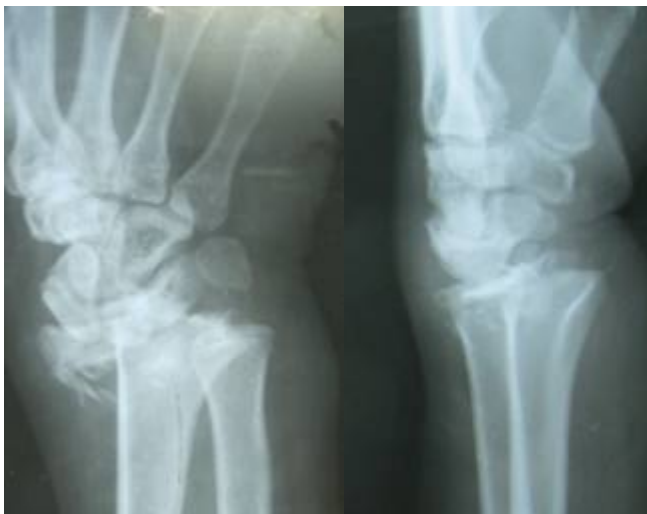

Pre op CT



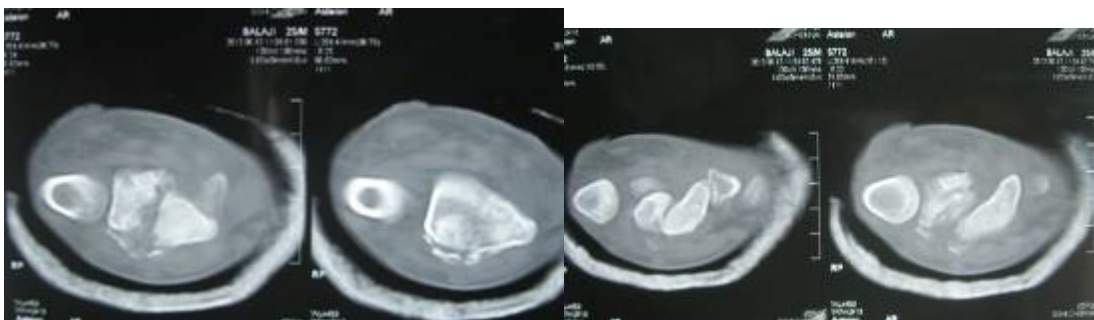

Post op x-rays



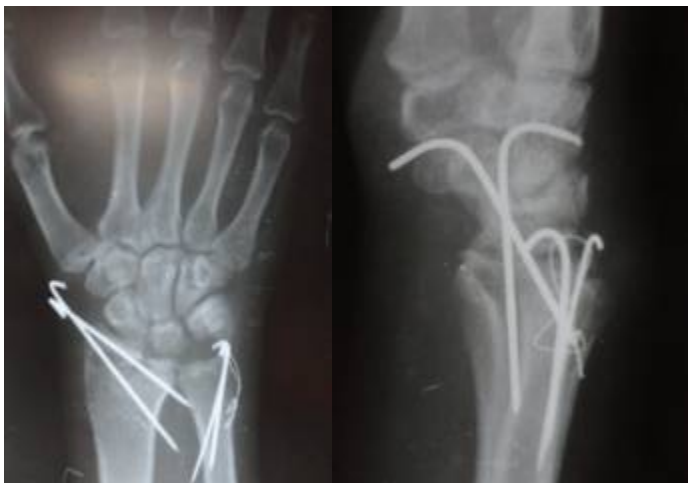

5 months follow up



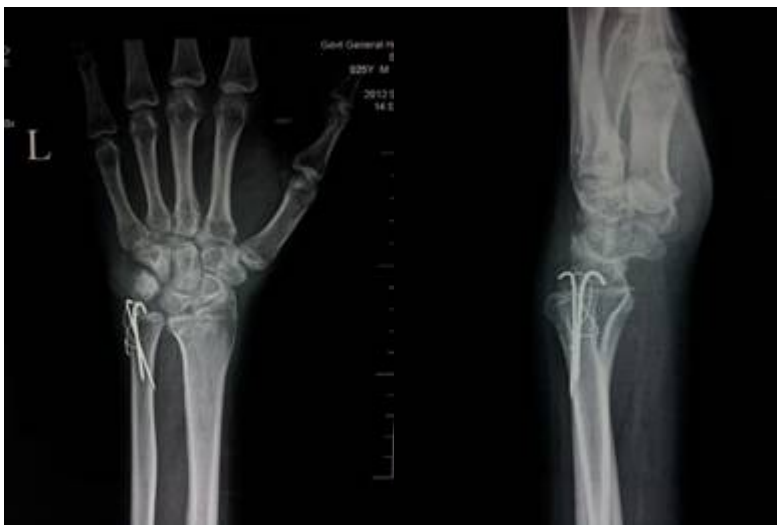

Clinical photos

CASE 4:**Sivaram 35yrs/ Male**

Pre op x-rays



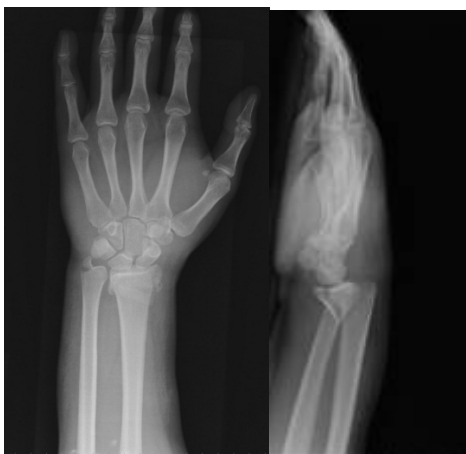

Post op x-rays



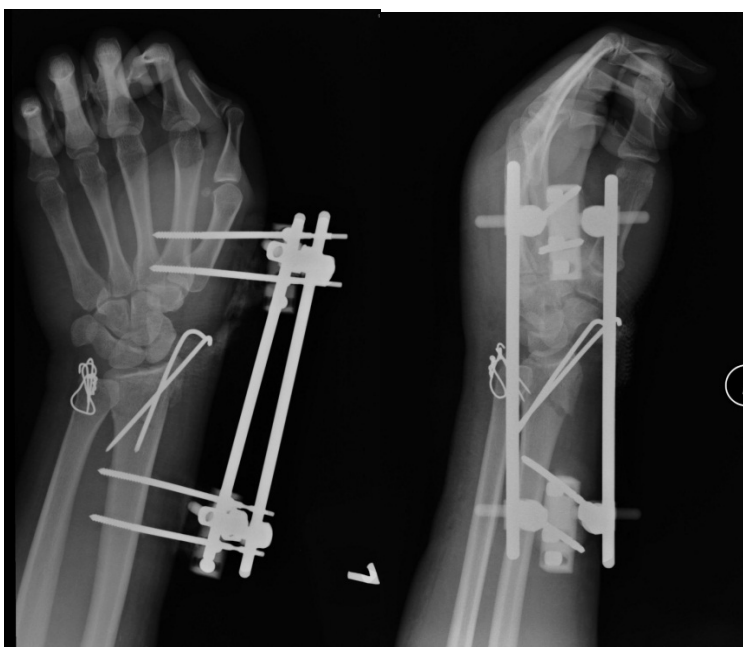

5 months follow up



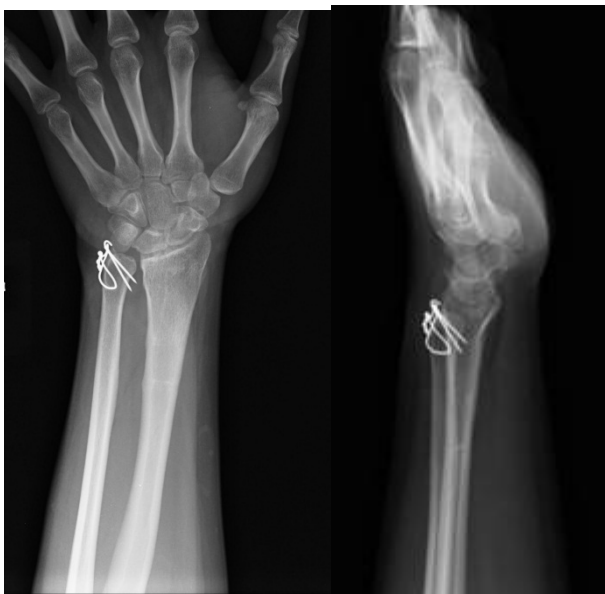

Clinical photos

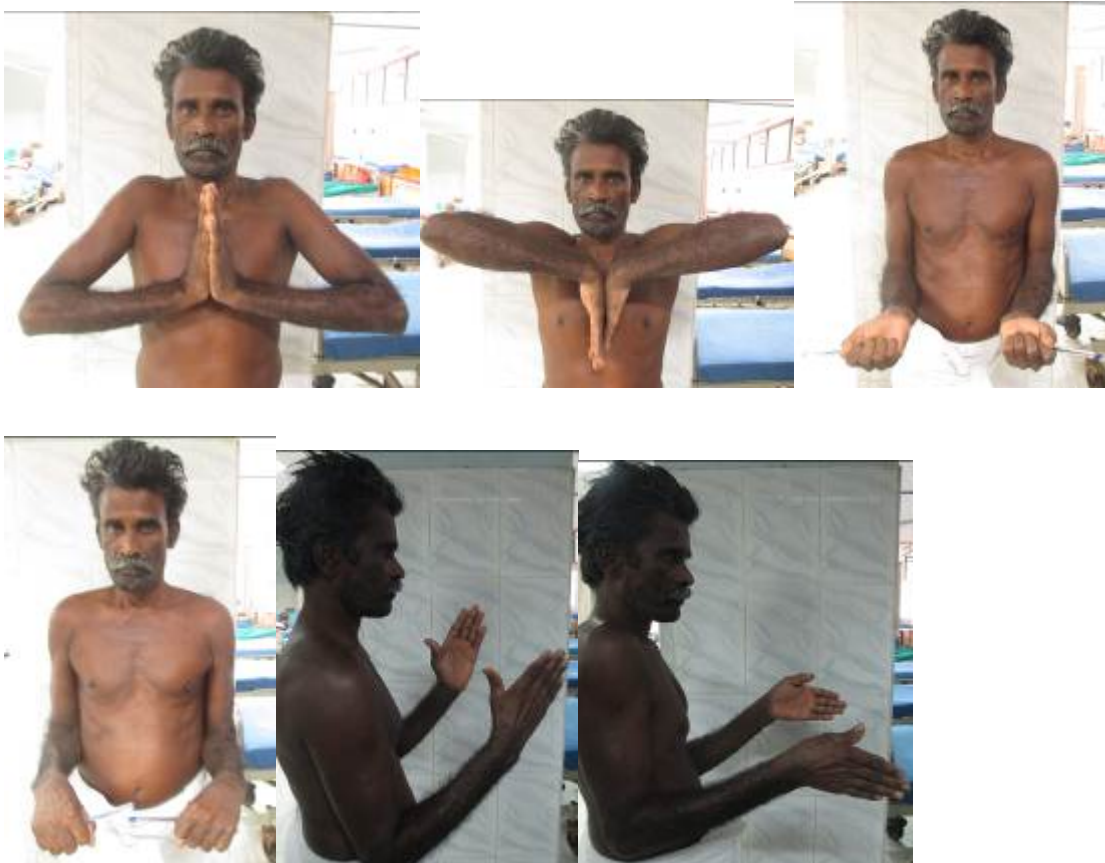

CASE 5:**Murugan 46/M**

Pre op

Post op

5 months follow up

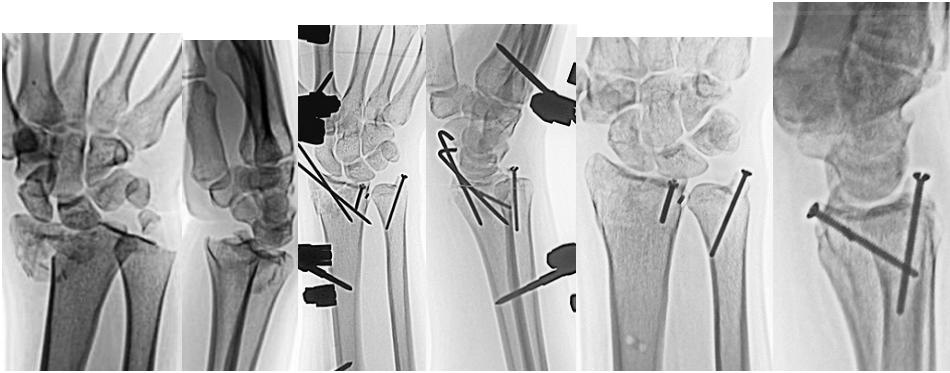

**CASE 6:****Bhavani 24 yrs/ Female**

Pre op

Post op



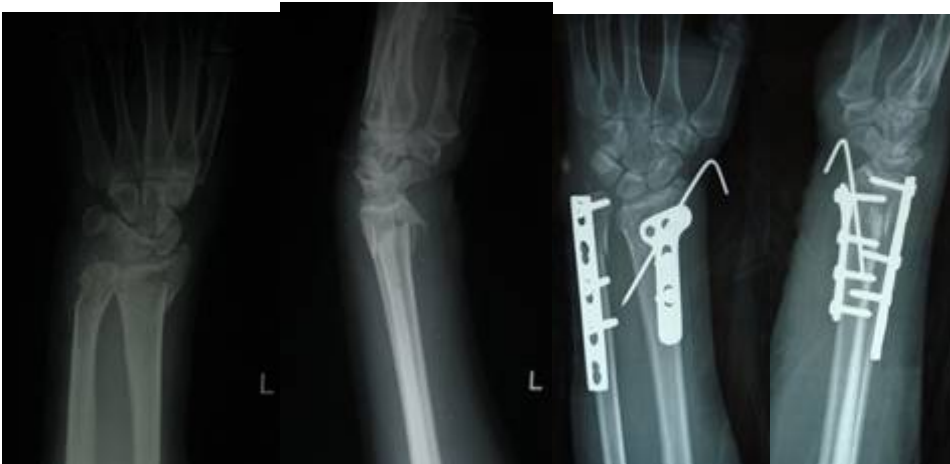

BIBLIOGRAPHY

1. Dupuytren G. On the injuries and diseases of bones, selections from the collected edition of the clinical lectures. *Translation F LeGros Clark, Sydenham Society, London 1847.*
2. Pouteau C. Oeuvres posthumes. PhD Pierres, *Paris 1784, tome second.*
3. Colles A. On the fracture of the carpal extremity of the radius. *Edinburgh Med J 1814; 10:181-186.*
4. Smith RW. A treatise on fractures in the vicinity of joints and on certain forms of accidental and congenital dislocations. *Hodges and Smith, Dublin 1847.*
5. Barton JR. Views and treatment of an important injury of the wrist. *The Medical Examiner 1838;1: 365-368.*
6. Jones R (ed): *Injuries of joints. London, England, Henry Frowde & Hodder & Stoughton, 1915, p 110*
7. Bohler L (ed): *The Treatment of Fractures. Vienna, Austria, W Maudrich, 1929.*
8. Connolly J. *Fractures and Dislocations. Closed Management. Philadelphia: WB Saunders, 1995*

9. Charnley J. The mechanics of conservative treatment. In: The closed treatment of common fractures. *London: Greenwich Medical Media; 2003. p. 43–59.*
10. Sarmiento A, Pratt GAW, Berry NC, Sinclair WF: Colles' fractures: Functional Bracing in supination. *J Bone Joint Surg* 1975;57A:311-317.
11. Weber ER: A rationale approach for the recognition and the treatment of Colles' fracture. *Hand Clin* 1987;3:3 – 21.
12. Castaing J: Recent fractures of the inferior extremity of the radius in the adult (French). *Rev Chir Orthop* 50:582-696, 1964.
13. Kapandji A: Bone fixation by double percutaneous pinning. Functional treatment of non-articular fractures of the distal radius [French]. *Ann Chir Main* 30:903-908, 1976.
14. Rayhack J, Langworthy J, Belsole R: Transulnar percutaneous pinning of displaced distal radial articular fractures. Presented at the American Society for surgery of the Hand Annual meeting. *Orlando, FL, October 3, 1991*
15. Bartosh RA, Saldana MJ. Intrarticular fractures of the distal radius: a cadaveric study to determine if ligamentotaxis restores radiopalmar tilt. *J Hand Surg [Am]* 1990;15(1):18-21

16. Rikli DA, Regazzoni P. Fractures of the distal end of the radius treated by internal fixation and early function. A preliminary report of 20 cases. *J Bone Joint Surg Br* 1996;78(4):588–92.
17. Frykman GK. Fracture of the distal radius including sequelae shoulder hand finger syndrome. Disturbance in the distal radioulnar joint and impairment of nerve function. A clinical and experimental study. *Acta Orthop Scand Suppl* 1967;108:1–155.
18. Szabo RM. Distal radioulnar joint instability. *J Bone Joint Surg [Am]* 2006;88(4):884–94.
19. Anderson R, O’Neil G: Comminuted fractures of the distal end radius. *Surg Gynecol Obstet* 1944; 78: 434-440.
20. Agee JM: External Fixation: Technical advances based upon multiplanar ligamentotaxis. *Orthop Clin North Am* 1993;24:265-274
21. CP. Articular fractures of the distal radius. *Orthop Clin North Am* 1984;15:217–36.
22. Metz VM, Gilula IA: Imaging techniques for distal radius fractures and related injuries. *Orthop. Clin. North Am.* 24:217-228,1993
23. Nana AD, Joshi A, Lichtman DM. Plating of the distal radius. *J Am Acad Orthop Surg* 2005;13:159–71.

24. Catalano L W III, Cole RJ, Gelberman RH, Evanoff BA, Gilula LA, Borrelli J Jr. Displaced intra articular fractures of the distal aspect of the radius. *J Bone Joint Surg* 1997; 79-A (9): 1290-1302.
25. Fitoussi F and Chow S P, "Treatment of displaced intra articular fractures of the distal end of radius with plates". *J Bone Joint Surg (A)* 1997 ; 79-A (9): 1303-11
26. Carter PR, Frederick HA, Laseter GF. Open reduction and internal fixation of unstable distal radius fractures with a low profile plate: a multicentric study of 73 fractures. *J hand Surg (Am)* 1998 ; 23-A (9): 300-307
27. Jacob M, Rikli DA, Regazzoni P. Fractures of distal radius treated by internal fixation and early function. *J Bone Joint Surg* 2000 ; 82-B (3): 340-344
28. Catalano L W III, Barron OA, Glickel SZ. Assessment of articular displacement of distal radius fractures. *Clin Orthop* 2004; 1(423): 79-84
29. Schnall, Stephen B et al. fixation of distal radius fractures using a fragment specific system. *Clin Orthop* 2006: (445): 51-57
30. Rohit Arora, Marttin Lutz, Alfred Hennerbichler, Dietmar Krappinger. Complications following internal fixation of unstable distal radius fractures with palmar locking plate. *J Ortho Trauma: may 2007 vol 21: number 5.*

31. Megan M. May, Jeffrey N. Lawton, Philip E. Blazar. Ulnar styloid fractures associated with distal radius fractures: Incidence and implications for distal radioulnar joint instability. *Journal of Hand Surgery*. Nov 2002;27(6): 965-971
32. Belloti J. C., Moraes V. Y., Albers M. B., Faloppa F., Dos Santos J. B. Does an ulnar styloid fracture interfere with the results of a distal radius fracture? *J Orthop Sci*, 2010;(15):216-22
33. Brian J Foster, Randy R Bindra. Intrafocal pin plate fixation of distal ulna fractures associated with distal radius fractures. *J of hand surgery*. Feb 2012: 37(2): 356-359
34. Haugstvedt JR, Berger RA, Nakamura T, Neale P, Berglund L, An KN. Relative contributions of the ulnar attachments of the triangular fibrocartilage complex to the dynamic stability of the distal radioulnar joint. *Journal of Hand Surgery* 2006 Mar;31(3):445-51.
35. Ring D, McCarty LP, Campbell D, Jupiter JB. Condylar blade plate fixation of unstable fractures of the distal ulna associated with fracture of the distal radius. *J Hand Surg Am*. 2004 Jan;29(1):103-9.
36. Walz M, Kolbow B, Möllenhoff G. Fracture of the distal ulna accompanying fracture of the distal radius. Minimally

invasive treatment with elastic stable intramedullary nailing.

Unfallchirurg. 2006 Dec;109(12):1058-63.

37.Dennison DG. Open reduction and internal locked fixation of unstable distal ulna fractures with concomitant distal radius fracture. *Journal of Hand Surgery*. 2007 Jul-Aug;32(6):801-5.

38.James A. Shaw, Anthony Bruno, Emmanuel M. Paul. Ulnar styloid fixation in the treatment of posttraumatic instability of the radioulnar joint: A biomechanical study with clinical correlation. *Journal of Hand Surgery*. Sep 1990;15(5): 712-720

39.Spinner M, Kaplan EB. Extensor Carpi Ulnaris. Its Relationship to Stability of the Distal Radio-Ulnar Joint. *Clin Orthop* 1970;68:124.

40.Lundy D, Quisling S, Lourie G, et al. Tilted lateral x-rays in the evaluation of intra-articular distal radius Fractures. *J Hand Surg* 1999;24(2):249-256.

41.Fernandez DL. Fractures of the distal radius: operative treatment. *Instr Course Lect* 1993;42:73-88.

42.J. Logan Æ T. R. Lindau. The management of distal ulnar fractures in adults: a review of the literature and recommendations for treatment. *Strat Traum Limb Recon* (2008) 3:49–56

43. Geissler WB, Freeland AE, Savoie FH, McIntyre LW, Whipple TL (1996)

Intracarpal soft-tissue lesions associated with an intraarticular fracture of the distal end of the radius. *J Bone Joint Surg* 78A(3):357–365

44. Knirk JL, Jupiter JB (1986) Intra-articular fractures of the distal end of the

radius in young adults. *J Bone Joint Surg* 68A(5):647– 659

MASTER CHART

S.no	Name	Age	Sex	IP no.	Side Of injury	Mode of injury	Frykman classification	Muller classification	Associated injuries	Time delay for surgery in days	Surgical procedure		Follow up (months)	Radiological findings			Complications	Mayo wrist score	Functional outcome	Radiological outcome
											Ulna	Radius		Palmar tilt (*)	Radial height (mm)	Radial inclination (*)				
1	Radhakrishnan	23	M	7616	L	RTA	VI	II B	# shaft of femur	7	TBW	T plate	18	5	10	21		95	Excellent	Excellent
2	Jeevarthinam	82	M	6836	L	RTA	II	III B		18	1/3 LCP	Ellis	Expired							
3	Sivaram	35	M	7813	L	RTA	VI	II B		1	TBW	Ex fix k wire	17	11	11	23		100	Excellent	Excellent
4	Bhavani	24	F	9178	L	Fall from height	VI	III B	# L1	9	1/3 LCP	Ellis	Lost							
5	Arumugam	38	M	10985	R	RTA	II	II B		4	TBW	Ellis	17	5	11	21	Prominent wire	100	Excellent	Excellent
6	Murugan	46	M	29176	R	RTA	IV	II B		3	Screw	Ex fix screw	15	8	11	23		95	Excellent	Excellent
7	Balaji	25	M	48173	R	RTA	IV	II B	# pubic rami	3	TBW	K Wire	13	5	10	22	Superficial infection	95	Excellent	Excellent
8	Rathy	55	F	47942	R	RTA	VIII	III B	# olecranon	1	K wire	Ex fix k wire	Lost							
9	Mohandas	19	M	64217	R	RTA	VI	II B	Crush injury lt arm	1	TBW	Ellis	10	10	10	22		95	Excellent	Excellent
10	Mohan	18	M	64232	L	RTA	II	III B	Compartment syndrome left	1	K wire	K wire	10	0	5	20	Malunion	45	Poor	Good
11	Chandrasekar	52	M	62857	L	RTA	VI	II B		2	K wire	K wire	10	0	10	20		95	Excellent	Excellent
12	Pappammal	55	F	64917	L	FOOH	II	III B		6	1/3 LCP	T plate	9	0	6	10	Stiffness	65	Satisfactory	Excellent
13	Nicholas	21	M	68380	R	RTA	IV	II B		2	TBW	Ellis	9	8	10	20	Prominent wire	85	Good	Excellent
14	Veeraraghavan	55	M	85624	R	RTA	VIII	III B	Crush injury rt leg	4	TBW	LCP	8	5	8	20		85	Good	Excellent
15	Krishnamoorthy	47	M	97203	L	RTA	IV	II B	C5C6 subluxation	6	TBW	LCP	8	5	10	15		90	Good	Excellent

MASTER CHART

S.no	Name	Age	Sex	IP no.	Side Of injury	Mode of injury	Frykman classification	Muller classification	Associated injuries	Time delay for surgery in days	Surgical procedure		Follow up (months)	Radiological findings			Complications	Mayo wrist score	Functional outcome	Radiological outcome
16	Munusamy	70	M	97158	L	FOOH	VIII	III B		15	K wire	K wire	7	-5	4	10	Malunion stiffness	60	Poor	Fair
17	Balaji	24	M	106876	L	RTA	VIII	II B	# proximal humerus rt	2	TBW	K wire	7	10	11	23		95	Excellent	Excellent
18	Rani	55	F	103060	R	FOOH	II	III B		7	TBW	Ellis	7	0	8	20	Stiffness	80	Satisfactory	Excellent
19	Lakshmi	58	F	99487	R	FOOH	II	III B		5	1/3 LCP	T plate	6	5	8	13		75	Satisfactory	Excellent
20	Settu	32	M	98551	L	RTA	IV	II B		1	TBW	Ellis	6	6	10	22		95	Excellent	Excellent
21	Meenakshi	60	F	99006	R	FOOH	II	II B		6	TBW	LCP	6	3	10	18		90	excellent	Excellent
22	Selvi	32	F	102759	L	Fall from height	IV	II B	# both bone rt leg	2	TBW	Ellis	6	3	10	22		95	Excellent	Excellent
23	Kandasamy	60	M	105896	R	FOOH	IV	IIB		4	TBW	LCP	6	9	10	22		85	Good	Excellent
24	Manjula	58	F	99172	L	FOOH	II	III B		6	K wire	K wire	5	0	6	14	Stiffness	75	Satisfactory	Good
25	Krishnan	28	M	109665	R	RTA	VIII	II B	# SOF	1	TBW	LCP	5	5	10	21	Prominent wire	95	Excellent	Excellent
26	Kannammal	68	F	101794	L	FOOH	VI	III B		5	1/3 LCP	LCP	4	5	8	20		85	Good	Excellent
27	Murugan	32	M	108896	R	RTA	IV	II B	# both bones leg	1	TBW	LCP	4	5	10	21		95	Excellent	Excellent
28	Ramesh	29	M	118957	L	RTA	VIII	II B		2	TBW	Ellis	4	6	10	20	Prominent wire	85	Good	Excellent

PROFORMA

PRE OPERATIVE EVALUATION:

Name:

Age/ Sex:

IP No:

Mode of injury:

Time from injury to admission:

Co-morbid illness:

Associated injuries:

Muller's classification:

Frykman's classification:

Radiological evaluation on presentation:

Palmar tilt

Radial inclination

Radial height

Deformity

Articular step

CT finding:

SURGICAL EVALUATION:

Time from injury to surgery:

Time from admission to surgery:

Duration of surgery:

Position:

Anaesthesia:

Approach:

Radius:

Ulna:

Type of fixation:

Radius:

Ulna:

Blood loss:

Post op immobilization (if any):

POST OPERATIVE EVALUATION:

Follow up period:

Wound status/ Infection:

Wrist pain:

Distal neuro vascular status:

Union:

Time to union:

Wrist range of motion:

Grip strength:

Radiological evaluation:

Palma tilt:

Radial inclination:

Radial height:

Deformity:

Return to employment: