

**A PROSPECTIVE STUDY OF  
FUNCTIONAL OUTCOME OF CLOSED SUBTROCHANTERIC  
FRACTURES MANAGED BY DYNAMIC CONDYLAR SCREW AND  
RECONSTRUCTION NAIL**

*Dissertation submitted to*  
**THE TAMILNADU DR.M.G.R. MEDICAL UNIVERSITY**

Chennai.

With fulfillment of the regulations  
for the award of the degree of  
**MS (ORTHOPAEDIC SURGERY)**

**BRANCH – II**



**KILPAUK MEDICAL COLLEGE**

**CHENNAI**

**MARCH – 2010**

## CERTIFICATE

This is to certify that Dr.R. KARTHIK RAJA, post graduate student(2007-2010) in the Department of Orthopedic Surgery, Government Royapettah Hospital, Kilpauk Medical College, has done dissertation on

**‘A COMPARATIVE STUDY OF FUNCTIONAL OUTCOME OF CLOSED  
SUBTROCHANTERIC FRACTURES MANAGED BY DYNAMIC CONDYLAR SCREW  
AND RECONSTRUCTION NAIL**

under my guidance and supervision in partial fulfillment of the regulation laid down by the’ THE TAMILNADU DR MGR MEDICAL UNIVERSITY, CHENNAI 32’  
for M.S.(Orthopaedic Surgery) degree examination to be held in March 2010.

**Prof Dr. N.O.Samson M.S.Ortho,D.Ortho**  
Associate Professor  
Department of Orthopedic Surgery  
Govt. Royapettah Hospital  
Kilpauk medical College  
Chennai.

**Prof K.Nagappan M.S.Ortho,D.Ortho**  
Professor and HOD  
Department of Orthopedic Surgery  
Govt. Royapettah Hospital  
Kilpauk Medical College  
Chennai.

**PROF.DR.V.KANAGASABAI M.D.,**  
Dean  
Kilpauk Medical College and Hospital  
Chennai 10.

## ACKNOWLEDGEMENT

I express my utmost gratitude to **Prof. Dr.V. KANAGASABAI M.D**, Dean, Kilpauk Medical College, Chennai for providing me an opportunity to conduct this study. I also express my sincere thanks to **Prof. Dr.G.Rajendran, MD.**, Superintendent, Government Royapettah Hospital, Chennai -14 for permitting me to use the hospital facilities for my study to the full extent.

I would like to express my gratitude and reverence to the head of the department of orthopedics, **Prof. K.NAGAPPAN, M.S.(Ortho), D.Ortho.**, Government Royapettah Hospital and Kilpauk Medical College, Chennai, for his invaluable help and guidance.

I express my sincere thanks and I am extremely grateful to my Unit Chief, **Prof. N.O.SAMSON JEBAKUMAR M.S. (Ortho), D.Ortho.**, Government Royapettah Hospital Chennai, whose guidance and help has elevated me to this level, to conduct the study successfully. I sincerely thank his expert guidance and constant encouragement to conduct this study.

I wish to express my sincere gratitude and thanks to **Prof. K. SANKARALINGAM M.S.,D.ortho, DNB (Ortho)**, Additional Professor, Department of Orthopedic Surgery, Kilpauk Medical College, and Prof **K.V.**

**CHANDRASEKARAN M.S.Ortho,D.ortho.**, Associate Professor, Department of Orthopedic Surgery, Kilpauk Medical College and Hospital for their support and encouragement.

I am deeply indebted to my guide and Assistant Professor Dr.T.THOLGAPPIAN M.S.(Ortho) who has been my guide not only for this study but for the whole of my postgraduate career as well. He has taken pains to offer valuable suggestions for this study.

I also thank my Assistant Professors Dr.S.SENTHIL KUMAR M.S.(Ortho).,D.Ortho., Dr.P.ELANGO VAN M.S.(Ortho), Dr. V.THIRUNARAYANAN M.S.(Ortho) for their valuable advice and guidance.

I wish to express my thanks to anesthesiologists, postgraduate colleagues, staff members, and theatre staff for the help they have rendered. Finally I thank all my patients who gave full cooperation for this study.

---

## **DECLARATION**

I, Dr. R. KARTHIK RAJA, solemnly, declare that dissertation titled ‘ A COMPARATIVE STUDY OF FUNCTIONAL OUTCOME OF CLOSED SUBTROCHANTERIC FRACTURES TREATED WITH DYNAMIC CONDYLAR SCREW AND RECONSTRUCTION NAIL’ is a bonafide work done by me at government Royapettah Hospital, Kilpauk medical college between 2007 to 2010, under the guidance and supervision of my respected unit chief Prof. N.O.Samson M.S.ortho., D.Ortho.

This dissertation is submitted to THE TAMILNADU DR MGR MEDICAL UNIVERSITY, towards partial fulfillment of regulation for the award of M.S.DEGREE BRANCH II in Orthopedic Surgery.

Chennai

Date

Dr. R. Karthik Raja

# CONTENTS

<b>Chapter No.</b>	<b>Title</b>	<b>Page No.</b>
1.	<b>INTRODUCTION</b>	<b>1</b>
2.	<b>AIM OF THE STUDY</b>	<b>2</b>
3.	<b>SURGICAL ANATOMY</b>	<b>3</b>
4.	<b>BIOMECHANICS</b>	<b>5</b>
5.	<b>EVOLUTION OF TREATMENT</b>	<b>7</b>
6.	<b>REVIEW OF LITERATURE</b>	<b>10</b>
7.	<b>CLASSIFICATION</b>	<b>15</b>
8.	<b>MANAGEMENT</b>	<b>21</b>
9.	<b>OPERATIVE TECHNIQUE</b>	<b>28</b>
10.	<b>MATERIALS AND METHODS</b>	<b>37</b>
11.	<b>ILLUSTRATIVE CASES</b>	<b>41</b>
12.	<b>RESULTS</b>	<b>47</b>
13.	<b>DISCUSSION</b>	<b>49</b>
14.	<b>CONCLUSION</b>	<b>54</b>
15.	<b>BIBLIOGRAPHY</b>	<b>56</b>
16.	<b>ANNEXURE</b>	<b>63</b>

# INTRODUCTION

Fractures of the femur are commonly encountered in Orthopaedic practice. Of all femur fractures, 7% - 34% occur in the subtrochanteric region<sup>1</sup>.

Subtrochanteric femur fractures have demanded special consideration in Orthopaedic Traumatology, given the higher rate of complications associated with their management.

The intense concentration of deforming forces and decreased vascularity of the region have challenged orthopaedicians with problems of malunion, delayed union, nonunion and implant failure.

Recently, better understanding of fracture biology, reduction techniques, image intensification and biomechanically improved implants allow for subtrochanteric fractures to be addressed with consistent success.

## **AIM OF THE STUDY**

- ❖ To compare and evaluate the outcome of traumatic Subtrochanteric fractures managed with Dynamic Condylar Screw and Reconstruction Nail at Government Royapettah Hospital / Kilpauk Medical College, Chennai during the period from June 2007 to December 2009.



## **SURGICAL ANATOMY**

The subtrochanteric region is described as the area extending below the inferior border of lesser trochanter to the junction of the proximal and middle one third of the femur approximately about 7.5cm from lesser trochanter.

The transition between the cancellous bone of the intertrochanteric region to thick cortical bone in the diaphysis makes the subtrochanteric area, the most attenuated area of cortical bone with the narrowest cortical wall thickness.

The greater trochanter is a large bony eminence at the proximal femur that provides insertion of the powerful hip abductors (gluteus medius and minimus) and short external rotators (piriformis, gemellus superior, gemellus inferior and obturator internus) of hip.

The lesser trochanter is a posteromedial bony eminence at the inferior aspect of the intertrochanteric ridge that provides attachment to the iliacus and psoas hip flexors. Iliacus and psoas act on the proximal fragment of a subtrochanteric femur fracture.

The action of these muscles on the proximal fragment results in a flexed, abducted, and externally rotated proximal fragment.

The distal fragment is shortened and adducted by the hamstrings and hip adductors, resulting in an overall varus and anterior apex deformity at the fracture site.

Surgical exposure of subtrochanteric region involves either splitting the vastus lateralis or reflecting it from lateral intermuscular septum.

During surgical exposure, there may be profuse bleeding from perforating branches of the profunda femoris artery.

The major neural structures like sciatic and femoral nerves are rarely involved in closed injuries in the subtrochanteric region.

# BIOMECHANICS

Joint reaction forces at the hip result from the compressive forces of the body's weight and most importantly the forces generated by the muscles that cross the hip<sup>1</sup>.

Subtrochanteric posteromedial femoral cortex 1-3 inches below the lesser trochanter is the most highly stressed region of the body, with forces exceeding 1200 lb/in<sup>2</sup> in a 200 lb individual<sup>6</sup>.

Strain – gauge studies in vivo (Schatzker et al 1980) confirmed Pauwel's and the AO/ASIF contention that the bending forces cause the medial cortex to be loaded in compression and the lateral cortex in tension<sup>7</sup>.

These high compressive forces medially explain the high instance of implant failure and complications in these fractures<sup>2</sup>. Thus, we have to restore the medial buttress if not the internal fixation devices are subjected to bending stresses, and the loads are concentrated in this high stress area<sup>8</sup>.

On restoration of the medial buttress, the internal fixation devices act as a tension band on the lateral femoral cortex.

Medial buttress is important to minimize implant stress and fatigue failure<sup>9</sup>,  
<sup>10, 11, 12</sup> and hence restoration of medial cortex should be given the foremost  
importance in treatment of subtrochanteric fractures.

# EVOLUTION OF TREATMENT

## NON OPERATIVE TREATMENT

In 1891- Allis<sup>13</sup> analyzed the deforming forces and difficulty in obtaining satisfactory reduction in subtrochanteric fracture with longitudinal traction.

In 1967- femoral cast bracing was popularized by Sarmiento<sup>14</sup> (1960 – 1970). According to Sarmiento, cast bracing is not indicated for proximal femoral fractures.

In 1978- Velasio<sup>15</sup> reported upto fifty percent of unsatisfactory results with femoral cast bracing (significant shortening, varus, valgus deformity and persistent peroneal nerve palsy).

In 1981-The use of 90–90 traction, followed by modified cast brace<sup>16, 17</sup> with pelvic band to prevent this angulation has been reported by De Lee<sup>18</sup>, Rockwood *et al.* in 1981.

## OPERATIVE TREATMENT

In 1940 – 1950 – Jewett<sup>19</sup> Nail was probably the most frequently used device for subtrochanteric fracture. Because of uncontrolled fracture impaction there is increased failure rate, and hence Jewett Nail was slowly discontinued (Teitge 1976).

In 1967- Zickel<sup>21, 66</sup> introduced an intramedullary device that provides supplementary internal fixation by means of a screw into the head and neck fragments.

In 1976 - Kunderna, recommended Ender's condylocephalic Nail. It is best suited for simple transverse or oblique fractures with little comminution. But it is of little use in extensive comminution and segmental loss cases, incidentally which accounts for majority of subtrochanteric fractures<sup>7</sup>.

In 1980- Schatzker<sup>22</sup> and Wadell used 95° condylar plates which was biomechanically more suited for these fractures.

In 1985 - Grosse and Kempf reported a large series of patients treated by closed nailing with the locked intramedullary nail<sup>23, 24</sup>. Locked intramedullary nail is the best example of biological internal fixation. It provides both rotational and axial stability<sup>7</sup>. But with 1<sup>st</sup> generation locked intramedullary nail, securing proximal locking was very difficult.

In 1986 - Russell – Taylor reconstruction nail<sup>25</sup> was introduced as a device that would address all the subtrochanteric fractures. This secures the proximal locking by means of 2 screws which must enter the femoral neck and head.

In 1989 –The indirect method of reduction using 95° condylar plate and femoral distractor produced better fracture healing as evidence shown by Kinast<sup>26</sup>

*et al.* The Dynamic condylar screw has found increased application in subtrochanteric fractures, especially in very proximal fractures (A.O. Manual, III Edition 1991)<sup>27</sup>.

In 1992 - Wiss and Brien<sup>28</sup> clearly showed that the centromedullary nail could be used with a very high rate of success with fractures at or below the lesser trochanter.

In 1997, Synthes introduced Proximal Femoral Nail, best suited for subtrochanteric fracture with lesser trochanter involvement. Because of the tapering nature of the nail<sup>7</sup>, there is decreased chance of post surgical femoral shaft fractures.

In 1998 – Rantanen<sup>29</sup> J. Aro compared gamma nail and intramedullary hip screw.

In 2000 - Van Doorn<sup>30</sup>, R., Staper J.W. used long gamma nail for subtrochanteric fractures. In 2000-Kulkarni SS, Moran CG.<sup>31</sup> studied the use of dynamic condylar screw for subtrochanteric fractures.

In 2003- Vaidya SV., Dholakia DB., Chatterjee A.<sup>32</sup> demonstrated the use of a dynamic condylar screw and biological reduction techniques for subtrochanteric femur fracture.

# REVIEW OF LITERATURE

## 1. INCIDENCE

Subtrochanteric fractures account for approximately 7% to 34%<sup>1, 2</sup> of all proximal femoral fractures. According to Boyd and Griffin<sup>38</sup>, Subtrochanteric fractures represent 26.7% in their series of 300 hip fractures. According to Comfort and Velasco, in their retrospective analysis, there was a bimodal age distribution for these fractures (63% occurred in patients between 51 – 70 yrs and 24% between 17 and 50 yrs).

## 2. MECHANISM OF INJURY

In younger patients the fracture is more commonly caused by high energy trauma<sup>15, 33</sup>, such as road traffic accident. In older age groups, the fracture occurs with low energy trauma<sup>15, 33</sup> such as simple fall. The third group is those with subtrochanteric fractures occurring as a result of pathological state of the bone (primary neoplastic process or metastatic bone disease).

When subtrochanteric fracture is due to low energy trauma, it

1. Frequently occurs in more osteoporotic bone with wide medullary canal and thin cortices (old age group).
2. Is usually minimally comminuted.
3. Is usually spiral in configuration.
4. Is accompanied with less damage to soft tissue.



When a subtrochanteric fracture is due to high energy trauma, it has the following features:

- Seen in younger age group.
- Comminution over large area of proximal femur.
- Associated with significant soft tissue damage (even in closed injuries).
- Frequently compromise the vascularity of the fracture fragments.
- Mode of violence: Direct lateral force to the proximal thigh (like a side impact from road traffic accident) or axial loading failure in subtrochanteric region.
- Usually results in transverse, short oblique or spiral fractures with comminution.
- Significant hemorrhage into the soft tissues (Traumatologist should be attentive to the possible complications of haemorrhage and also compartment syndrome).

### **3. ANATOMIC AND FUNCTIONAL CONSEQUENCES OF INJURY**

The normal femoral neck shaft angle<sup>2</sup> is  $127^{\circ} - 130^{\circ}$ , which is decreased in Subtrochanteric fracture. Due to this, the distance between the head and the shaft is increased, which increases the moment arm and the bending forces across the fracture and may produce varus collapse<sup>2</sup>. If this deformity is not properly corrected this will cause a significant limp and an abductor lurch because of

shortened working length of the abductor muscles. Hence the goals of subtrochanteric fracture management are:

1. Restoration of normal length and rotation of femur.
2. Correction of femoral head and neck angulations to restore adequate tension to abductor muscles.

#### **4. COMMONLY ASSOCIATED INJURIES**

##### **Associated injuries with low energy trauma:**

- Significant associated injuries are unusual.
- Contusions and abrasions are most common.
- Cranial and vertebral injuries must be considered (due to age factor).

##### **Associated injuries with high energy trauma:**

- Mostly associated with polytrauma (Total system examination is warranted).
- Mostly associated with injuries to the pelvis, long bones, spine and viscus (Bergman)<sup>34</sup>.
- Associated injuries to cranium, thorax and abdomen may require surgical treatment (Wadell)<sup>11</sup>.

- There is a high incidence of ipsilateral Patellar and tibial fractures.

## **5. DIAGNOSIS**

### **History**

Determine whether the fracture occurred from high or low energy trauma.

### **Physical examination**

- Shortened extremity
- Swollen thigh
- Rotation of the foot results from loss of continuity at the fracture site.
- Inability to move the hip
- Neurologic and vascular deficits are unusual unless associated with penetrating injury usually seen with high energy trauma.
- Prominence of proximal fragment as a result of flexion, abduction and external rotation.

In addition, in low energy trauma, consider the possibility of a pathologic fracture secondary to neoplasm or metabolic bone disease.

### **Radiographic imaging**

Radiographic evaluation consists of:

- 1) Anteroposterior and cross- table Lateral radiographs centered on the hip.
- 2) Anteroposterior and Lateral Radiographs of entire femur
  - to assess any other fractures in the femur more distally
  - to assess the most proximal extent of the fracture
  - to assess involvement of piriformis fossa
  - to detect any trochanteric extension of the fracture.
- 3) Full length views of the unaffected femur from hip to knee are essential to see the diameter of medullary canal, the curvature of the femoral shaft and the neck-shaft angle.

# CLASSIFICATION

The ideal classification for any fracture should have the following qualities.

It should:

1. Guide treatment plan
2. Indicate prognosis and complications that may occur
3. Aid in communication
4. Facilitate documentation

The introduction of various classification systems gives some insight into the evolution of treatment options and uncertainty regarding the treatment and prognosis of this complex fracture.

- 1) Fielding and Magliato
- 2) Seinsheimer's classification
- 3) Russell – Taylor classification
- 4) AO Classification
- 5) Boyd and Griffin

## FIELDINGS CLASSIFICATION<sup>35</sup>

It is a pure anatomical classification that describes the position of major fracture line with respect to the lesser trochanter<sup>36</sup>.

Type I : At the level of lesser trochanter.

Type II : Between 2.5 cm and 5 cm below the lesser  
Trochanter

Type III : From 5cm to 7.5cm below the lesser  
trochanter

Transverse fractures fits well with the classification. In the case of oblique and comminuted fractures, it should be classified according to, where the major portion of the fracture occurs. Usually, fractures at the upper level have a better prognosis for union than those at the lower level.

### **SEINSHEIMER CLASSIFICATION<sup>37</sup>**

It is based on the number of fragments and the location and configuration of the fracture line. It mainly takes into account the factors affecting the stability of the fracture<sup>36</sup>.

Type I : Non displaced or those with less than 2 mm of  
displacement

Type II : Two part fractures

II a : Transverse

II b : Spiral configuration with lesser trochanter  
attached to proximal fragment.



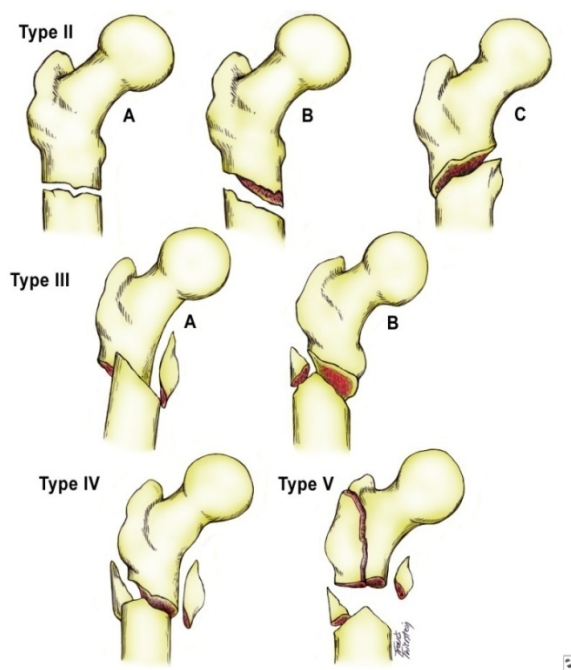

**SCEINSHEIMER CLASSIFICATION**



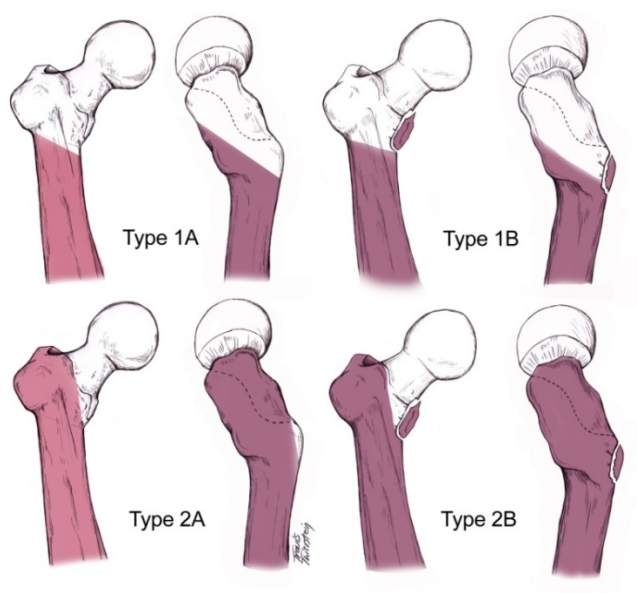

**RUSSEL AND TAYLOR CLASSIFICATION**

- II c : Spiral configuration with lesser trochanter attached to distal fragment.
- Type III : Three part fractures.
  - III a : Three part spiral configuration with lesser trochanter a part of the third fragment.
  - III b : Three part spiral configuration with the third part a butterfly fragment.
- Type IV : Comminuted with four or more fragments.
- Type V : Subtrochanteric-Intertrochanteric configuration

This classification offers guidelines for management and prognosis. According to Rockwood and Green<sup>36</sup>, this Seinsheimer classification is the most useful of the available subtrochanteric fracture classifications in clinical practice to assist with decision making and predicting prognosis.

## **RUSSELL – TAYLOR CLASSIFICATION<sup>33</sup>**

It is based on the integrity of the piriformis fossa and lesser trochanter.



Type I : Fractures do not extend into piriformis fossa

I a : Comminution and fracture line extend from below lesser trochanter to femoral isthmus

I b : Comminution and fracture line involve area of lesser trochanter to isthmus.

Type II : Fractures extend proximally into greater Trochanter and involve piriformis fossa.

II a : Without significant comminution or fracture of lesser trochanter.

II b : With significant comminution of medial femoral cortex and loss of continuity of lesser trochanter

But now, after better understanding of the entry point anatomy and availability of implants with improved designs, integrity of the piriformis fossa to nailing is of least important.

## **AO CLASSIFICATION**

Subtrochanteric area<sup>29</sup> is defined as a part of diaphysis delineated superiorly by a transverse line passing through the inferior edge of lesser trochanter medially and distally by a transverse line 3 cm distal to the lesser trochanter.

## **BOYD AND GRIFFIN CLASSIFICATION<sup>38</sup>**

This classification includes all fractures from extracapsular part of the neck to a point 5 cm distal to the lesser trochanter.

Type – I : Fracture extending along the  
intertrochanteric line.

Type – II : Comminuted fractures, the main fracture  
being along the intertrochanteric line but with  
multiple fractures in the cortex.

Type – III : Fractures that are basically subtrochanteric with at least  
one fracture passing across the proximal end of the shaft just distal to or  
at the lesser trochanter.

Type – IV : Fractures of the trochanteric region and the  
proximal shaft with fracture in at least two planes.

Type III and Type IV will have subtrochanteric components. Type III and Type IV comprise only one third of trochanteric fractures (Boyd and Griffin series).

## **MANAGEMENT**

Subtrochanteric fractures are one of the difficult fractures to treat. various treatment modalities have been attempted by various surgeons claiming different success rates. Even today the treatment modalities ranges from conservative treatment to the reconstruction Nail<sup>7, 9</sup>, each modality has its own advantages and disadvantages.

### **CONSERVATIVE METHOD OF TREATMENT**

Conservative treatment is indicated in

1. In patients with comorbid conditions which precludes surgical treatment
2. In severely comminuted subtrochanteric fractures.
3. In elderly patients in whom the bone quality is so poor that there is no hope of stable fixation.

In general, conservative treatment includes :

1. Buck's traction
2. External fixation
3. Plaster spica immobilization, cast bracing<sup>14</sup>
4. Russell balanced traction
5. Skeletal traction

## **Traction**

90 – 90 traction was originally devised by Oblatz (1946) as an aid to the operative and early post-operative management of compound fractures of the femur with wounds on the posterior aspect of the thigh, sustained in the battles in North Africa during world war II.

It can be used when a Steinmann pin is placed either through the lower end of femur or the upper end of tibia.

Three methods are used:

1. Using a Tulloch Brown U loop.
2. Using a second Steinmann pin (lower end of Tibia)
3. Using a below knee plaster cast.

According to De Lee<sup>18</sup> (1982) skeletal traction is applied through lower femoral pin and appropriate adjustments are made under radiographic control, until satisfactory reduction is obtained (less than 5° varus or valgus angulation, 25% contact between fracture fragments on both views, overriding of less than 1 cm). After 3-4 weeks, once the symptoms subside, the limb is abducted to prevent, varus angulation. After early radiological evidence of union, patient is placed in a cast brace with pelvic band. Then weekly radiographic evaluation is necessary to prevent displacement and for documentation.

## **OPERATIVE METHOD OF TREATMENT**

### **Dynamic Hip Screw**

The Dynamic hip screw<sup>22, 29, 39</sup> is a telescoping device consisting of a cannulated lag screw which has a short head with deep threads and blunt tip. It permits deeper insertion of the screw without fear of later penetration of the joint. It allows controlled collapse at the fracture site. Compression hip screws are designed to obtain intrinsic stability by load sharing until the union is complete.

The ability of the screw shaft to slide in the collar of the plate allows :

1. Impaction at the fracture site.
2. Prevent collapse of medial buttress and varus displacement.

To get sliding effect, the plate must not be fixed with screws into the proximal fragment; valgus reduction, medial displacement of the shaft and insertion of only the lag screw into the proximal fragment promote impaction of the fracture (Ruff and Lubber 1986). This improves weight bearing capacity of the implant by reduction of the moment arm and maximizes bony contact, hence fracture stability, thereby decreasing implant failure. Although problems with varus positioning and fracture healing are largely prevented, extensive shortening due to collapse is still a complication encountered with use of the compression hip screw.

This fixation device has gained popularity because of the strength of the plate and because it allows for the insertion of guide wires, whose position can be checked through image intensifier when inserting the screw into the proximal fragment.

Reconstruction of medial buttress is as important as in any other method of internal fixation. In case of medial comminution, bone graft should be placed medially to relieve stress on the implant and to hasten fracture union.

The proper indication for this device should be those fractures that are comminuted and proximally based but do not extend distally.

### **Fixed angle condylar plates**

It is a single unit which can provide a very stable internal fixation. There are two AO/ASIF angle plates (95° condylar plate and 130° pertrochanteric plate). 130° angle plate is used only for low subtrochanteric fracture. 95° condylar plate<sup>44</sup> is the one most commonly used. The purchase of the plate within the proximal femur is not sufficient by itself. Hence it must be supplemented, atleast with one screw passed through the plate portion into the proximal fragment. Condylar plate do not require radiographic control for insertion but are inserted under direct visual control, using only bony land marks and appropriate templates and guide wires as directional guides. This permits the surgery that can be carried out in on ordinary

operating table. Full manipulation of leg facilitates the reduction and fixation of spiral and oblique fractures and their butterfly fragments. However placement of the 95 degree blade plate is a technically demanding procedure because the surgeon is required to place the blade in three planes simultaneously. Sanders and Regiazzori (1989) reported a 28 – 39 per cent complication rate.

This implant is best suited for those fractures that are slightly more distal in the subtrochanteric region so that an accessory cancellous screw can be inserted beneath the blade into the calcar to achieve a more stable construct.

### **Dynamic condylar screw**

Condylar screw with 95° side plate was developed primarily for the treatment of supracondylar and intercondylar fractures of the femur. This device has been adopted for use in the proximal femur.

Roy Sanders and Pietro from Switzerland, said that because it is essentially a cannulated blade plate that required alignment only in two planes. They were hopeful that the DCS<sup>31, 40, 41</sup> would prove easier to insert and mechanically as effective as 95° condylar plate. After a study of 22 fractures treated with DCS, they concluded that the DCS was an excellent alternative to the 95° condylar plate. Its bending rigidity is two times that of condylar blade plate.



Regazzoni *et al.* (1985) and Tenbiner *et al.* (1983) have showed that relatively bulkier DCS has a higher yield strength (+63%) and superior fatigue strength (+56%) compared with angled plate.

In the proximal femur, 95° implant may be stronger biomechanically than the 130° implants because, it allows additional screw fixation into the proximal fragment. The lag screw has large threads for better and stronger purchase in the proximal fragment.

For transverse, short oblique or long oblique subtrochanteric fracture, with the lesser trochanter avulsed, DCS device is optimal (Sanders and Regazzori (1989).

Redford and Howell in 1992 reported the use of DCS in either pertrochanteric fractures with subtrochanteric extension or subtrochanteric fracture too high for the interlocking nail, with acceptable results.

Biological fixation by indirect reduction gives better results as compared with that of the interlocking nail.

### **Advantages of the DCS**

- 1) DCS was mainly developed as an alternative implant to 95° condylar plate.

- 2) Easier to insert correctly, as it is inserted over a previously positioned guide wire.
- 3) Provides higher stability and firmer fixation and has increased strength and resistance to stress failure.
- 4) Allows early weight bearing and shows a lower complication rate than the static implant.
- 5) The alignment of the plate with the femoral shaft in the anteroposterior plane can be altered by turning the screw in contrast to condylar blade plate.
- 6) It is capable of revising non union, implant failures (DCS screw being intact) by a simple plate exchange alone.
- 7) It allows shorter operating time and hospital stay.

## **INTRAMEDULLARY DEVICES**

### **Condylcephalic Nail**

Indication for this Condylcephalic Nail (Enders Nail)<sup>42</sup> in subtrochanteric fractures is patients with traumatized skin over the proximal hip area that makes incisions for either hip compression screws or closed nailing procedures undesirable.

Transverse or short oblique fractures with minimal comminution are most suitable for this type of fixation.

## Disadvantages

- 1) Post operative traction is needed for several weeks.
- 2) Loss of fixation is frequent complication as it is not a stable fixation.

## **Interlocked Intramedullary nail**

The intramedullary devices<sup>23, 24</sup> have a shorter moment arm and the bending stress on them is less than in extramedullary devices. In fractures of the subtrochanteric region, the medullary canal and the trochanteric area do not provide stable purchase for the proximal fragment. This results in varus angulation of the proximal fragment and frequently rotational instability of the distal fragment.

Interlocking nail is useful in subtrochanteric fractures. For proximal fixation in subtrochanteric fracture, the Zickel nail provides improved fixation. Its use is technically difficult. Technical complications include trochanteric comminution, rotational malalignment of femoral shaft and perforation of head and neck of femur. Zickel nail does not provide distal locking.

The reconstruction (Russell – Taylor)<sup>43, 44</sup> nailing allows length and rotational control even when the lesser trochanter is not intact. Involvement of the piriformis fossa, the entry point for this device, does not contraindicate its use.

First generation interlocking nails<sup>45, 46</sup> can be used in subtrochanteric fractures below the level of lesser trochanter. But when it is used for more proximal fractures, there is increase incidence of implant and proximal screw failures. Further, most first generation nails provided inadequate fixation if the fracture extended above the level of the lesser trochanter. Proximal locking is difficult in these nails.

These problems led to the development of a new generation of interlocked nails that provided better fixation by directing screws into the head of the femur. These implants are called reconstruction<sup>43, 44</sup> or second generation nails. They have an increased wall thickness proximally, stronger and large proximal screws and reliable proximal targeting devices. It has additional 8° of anteversion to facilitate screw into head hence it necessitates separate nail for right and left. 2 screws in the proximal part of the nail.

1. 8 mm bolt low in the femoral neck.
2. 2<sup>nd</sup> 6.4 mm screw in upper aspect.

If the fracture comminution involves the greater trochanter or the region of piriformis fossa, nail with entry point in trochanter is preferred (Gamma nail)<sup>30, 41, 47, 48, 49</sup>. In complex fractures angle blade plate is an alternative.

**Proximal femoral nail :**

PFN is considered to be the second generation ILIM nail , was introduced during 1997 by Synthes company in Czech Republic for treatment of unstable peritrochanteric fractures. PFN is 240 mm in length and is made of 316 LVM stainless steel or titanium. 2 proximal screws can be inserted into the femoral neck through the proximal part of the nail. The tip of the load bearing neck screw should be placed subchondrally into the distal half of femoral head. The other screw is a derotation – proximal pin and should be placed through the upper part of the nail into the proximal half of the femoral neck to prevent rotation of the head and neck fragment. 2 distal interlocking bolts of 4.9 mm size is inserted through the distal part of the nail connecting the lateral and the medial cortex of the shaft. It has both dynamic and static locking .

# OPERATIVE TECHNIQUE

## D.C.S. FIXATION

### ANAESTHESIA

Under general anaesthesia or spinal or epidural anaesthesia.

### POSITION

Patient in supine position on a fracture table.

### PROCEDURE

- Fracture is reduced and confirmed with image intensifier.
- A long lateral Incision is made, skin, subcutaneous tissue fascia lata cut, vastus lateralis is split.
- Guide wire is inserted using 95° guide. Anteversion of the femoral neck is determined by sliding a 'K' wire along the femoral neck.
- Point of entry of guide wire is 2 cm distal to the tip of trochanter, 2 cm proximal to the vastus ridge at the junction of anterior 1/3 and posterior 2/3 of AP diameter of greater trochanter and parallel to the anteversion wire.
- Guide wire is inserted just short of the articular surface in the lower half on the femoral head.
- After checking the correct positioning of the guide pin with image intensifier, the length within the bone is measured directly with measuring device.
- The DCS triple reamer is set to the same length, passed over the guide pin and the hole is drilled and then tapped.

- The lag screw is inserted; at the end of the insertion T handle of the wrench must be parallel to the femoral shaft to allow the plate barrel to slide over the screw shaft.
- 95° plate with barrel is inserted & fixed with 4.5mm cortical screws.If there is comminution, bone grafting is needed.
- Close the wound in layers after keeping drain and achieving haemostasis.

## **RECONSTRUCTION NAIL**

### **ANAESTHESIA**

Under general anaesthesia or spinal or epidural anaesthesia.

### **POSITION**

Patient in supine position on a fracture table.

### **PROCEDURE**

- The entry point for this device is the greater trochanter. The greater trochanter is palpated, and the incision begins at the tip and is extended proximally for about 5 cm.
- Sharp dissection is carried down to and through the fascia lata and the abductor muscles.
- The entry point is at the junction of the anterior and middle thirds of the trochanter.

## RECONSTRUCTION NAIL INSTRUMENTATION





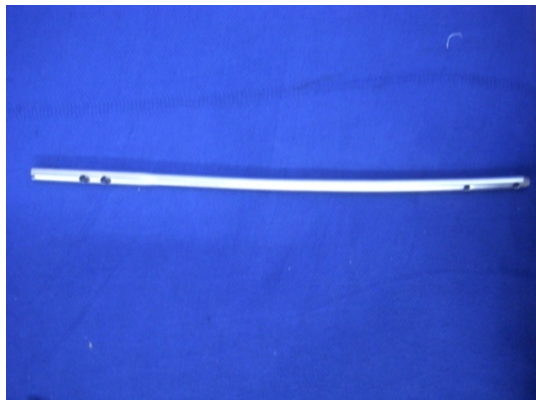

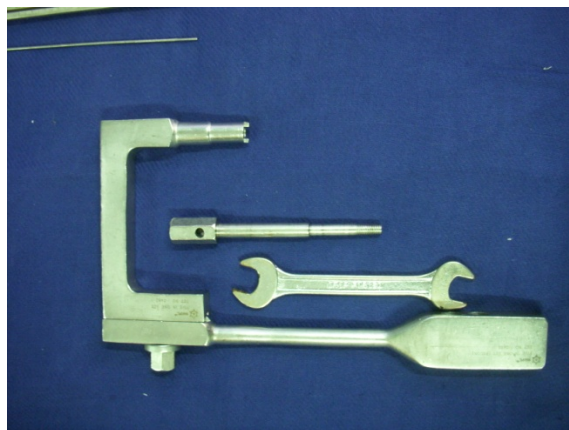

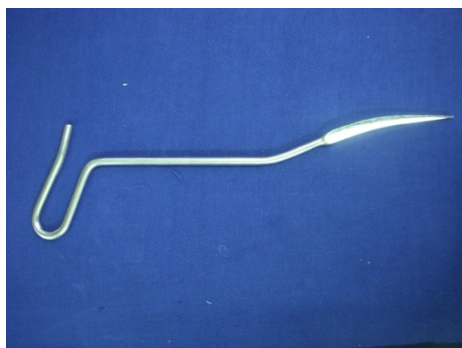

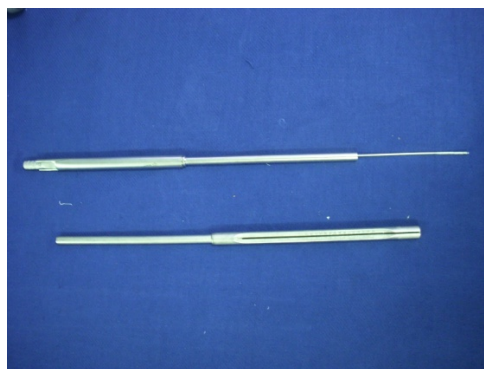

## PRE-OP PREPARATION



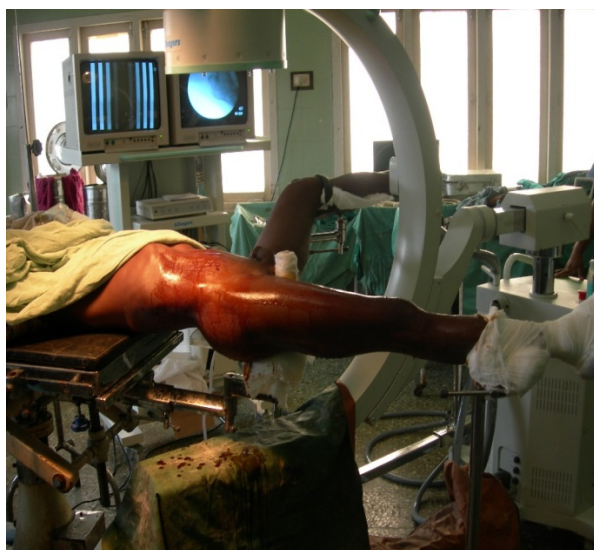

## SKIN INCISION



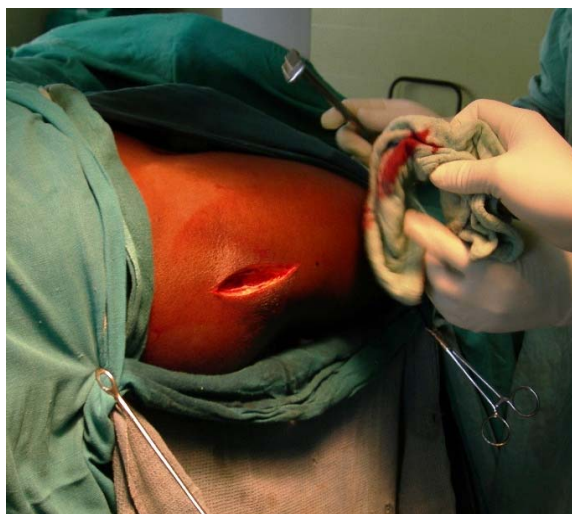

## INTRA-OP PICTURES



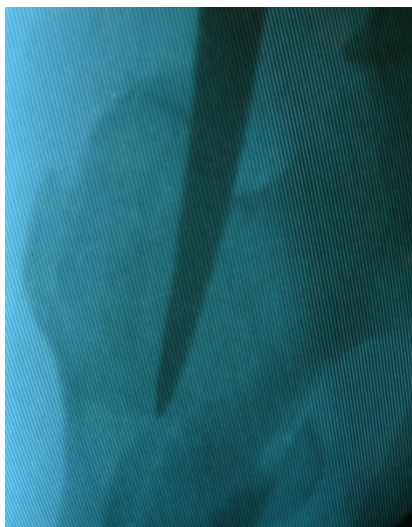

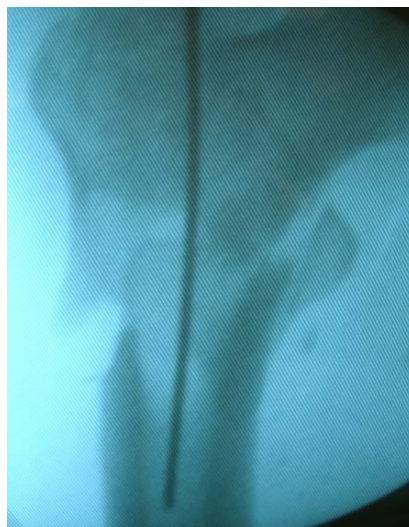

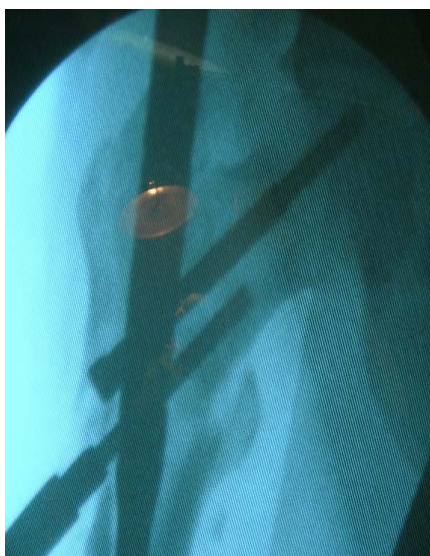

- An awl is used to carefully penetrate the bone at this point under fluoroscopic guidance.
- The flexible reamer ball-tip guide wire is then inserted and passed across the fracture site and into the distal fragment.
- The fracture must be held reduced while the wire is passed to the level of the distal femoral scar.
- The wire is checked for central placement on the AP and lateral views and adjusted as needed.
- The femoral canal must be reamed in 0.5-mm increments up to 2 mm greater than the diameter of the selected nail. Finally the proximal portion of the femur, to just below the lesser trochanter, must be reamed to 17 mm to accommodate the top portion of the rod.
- The target handle is then assembled to the rod, which is placed over the guide wire into the femur
- Placing a percutaneous guide wire across the anterior aspect of the femoral neck and then adjusting the target handle appropriately can set version.
- The ball-tip guide wire is then removed. The proximal tissue protector is then inserted through the target handle down to bone. The awl is next inserted to pierce the lateral femoral cortex.

- The guide wire for the cannulated lag screw is then inserted into the subchondral bone of the femoral head. This is placed inferiorly in the AP plane and posteriorly in the lateral plane.
- The lag screw measuring gauge is placed over the guide wire and the appropriate screw length is determined.
- The step drill is set at the indicated depth. The step drill is placed over the guide pin and through the guide sleeve.
- The lag screw length should be 5 mm more than that measured by the lag screw gauge. This ensures that the lag screw will protrude through the lateral femoral cortex and provide rotational stability. The screw is inserted up to the level of the subchondral bone.
- Another lag screw is inserted in the same manner through the guide sleeve superior to the first screw.
- The distal locking screws are inserted under fluoroscopic control.

## **POST OPERATIVE REHABILITATION**

If the postoperative reduction is stable, then full weight bearing is allowed. If not, continue with toe-touch weight bearing until some sign of consolidation is detected on x-ray. Range of motion in the hip and knee may be started immediately along with resistive exercises for the entire lower limb.

## **COMPLICATIONS**

### **1. Loss of fixation and implant failure<sup>33, 50</sup>**

With the use of hip compression screw in osteopenic bone, risk of implant failure increases. Loss of fixation with interlocking devices is related to not using a static interlocking construct, not evaluating the entry portal into the piriformis fossa for comminuted fractures.

After failure of plate and screw fixation union is achieved by repeat open reduction and reapplication of internal fixation, coupled with autogenous iliac bone grafting.

Aronoff and colleagues recommended IM nailing for failed plates and screws.

### **2. Nonunion**

Non union of a subtrochanteric fracture is generally indicated by an inability to resume full weight bearing in the usual 3 to 6 months period.

Non union is treated with an IM device in a static locking fashion. Bone grafting is needed. Non union with nailing is treated by repeat reaming and nailing with a larger nail.

### **3. Malunion**

Malunion involves three aspects.

**a) Angulation**

Generally Varus angulation of  $<5^{\circ}$  is well tolerated. If more, valgus osteotomy plus repeat internal fixation with bone grafting is indicated.

**b) Leg length**

Shortening is common with malunion in cases with excessive comminution.

**c) Rotation**

If rotation deformity is more, derotation osteotomy may be indicated.

**4) Wound Infection**

Infections if present, are generally evident between the 4<sup>th</sup> and 10<sup>th</sup> postoperative days. It is treated by immediate surgery for drainage and debridement of all necrotic material under the cover of antibiotics. Prolonged antibiotic therapy typically for 6 weeks followed by long term oral antibiotics is indicated.

**5) With Reconstruction nail:**

Superior lag screw cut out, varus deformity, gluteus medius tendon injury and abductor lurch are some of the complications associated with reconstruction nail.

## **MATERIALS AND METHODS**

The purpose of the study is to evaluate the functional outcome of closed subtrochanteric fractures managed surgically in Government Royapettah Hospital/Kilpauk Medical College, Chennai from June 2007 to November 2009.

A total of 20 patients were taken up for the study.

The pre-requisite for the inclusion in the study was a minimum of 6 months follow-up evaluation period. Reduction was considered acceptable when the anatomic configuration of the hip was restored and continuation of the medial cortex was re-established. If neither of these were achieved, the reduction was deemed unacceptable. Union was defined by radiographic criteria consistent with clinical examination or both. The majority of the patients were operated when their general condition was stable, mostly within a week. Few were postponed for their medical problems or associated injuries. Prophylactic antibiotics were given at the time of skin incision.

For both DCS and Reconstruction nail we prefer supine position in fracture table. We prefer lateral approach. We prefer bone grafting for severely comminuted fractures. In case of closed nailing no bone graft is needed.

Post operatively hip is mobilized from 4<sup>th</sup> Post-op day. If there is stable construct i.e., medial cortex continuation is restored, we advised partial weight

bearing usually after 6 weeks. Then after bridging callus formation, full weight bearing is started, usually after 12 weeks. Even partial weight bearing is allowed only after bridging callus formation in unstable injuries.

We have followed Seinsheimer classification in our study.

#### **Age in years**

20 – 30	-	3
31 – 40	-	6
41 - 50	-	4
51 – 60	-	6
61 and above	-	1

#### **Sex**

Male	-	14
Female	-	06

#### **Site of involvement**

Right	-	9
Left	-	11

#### **Seinsheimer classification**

I	-	0
---	---	---



IIA	-	2
IIB	-	5
IIC	-	1
IIIA	-	5
IIIB	-	1
IV	-	4
V	-	2

#### **Mode of injury**

RTA	-	12
FALL	-	8

#### **Associated injury**

Fracture shaft of Humerus	-	1
Head injury	-	3
Colle's fracture	-	2
# Second Metatarsal	-	1

#### **Mode of Treatment**

DCS	-	10
Reconstruction nail	-	10





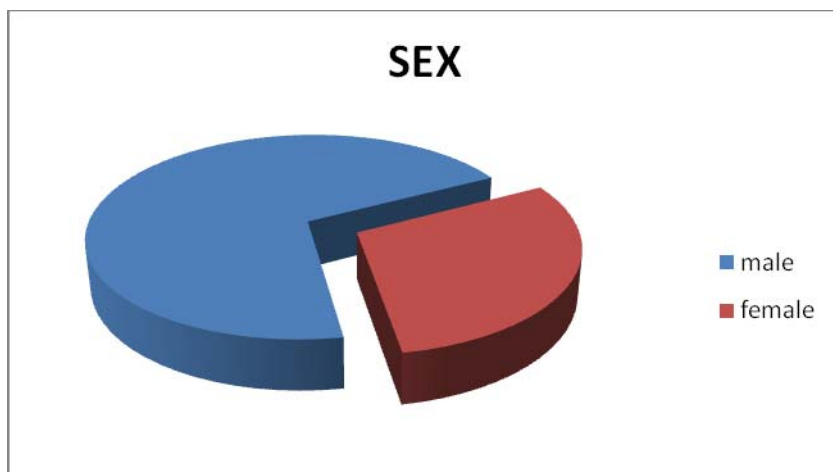

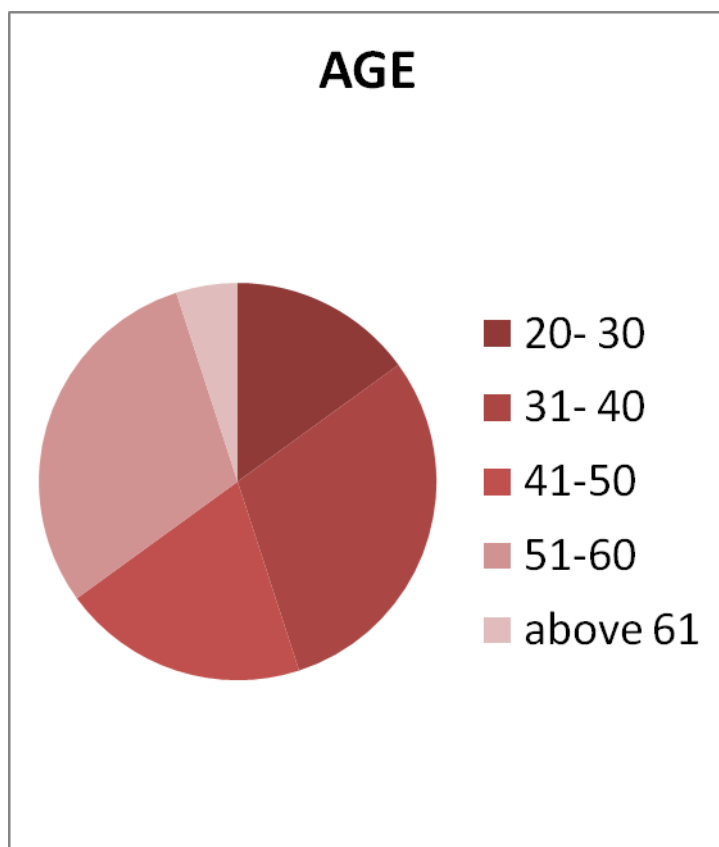

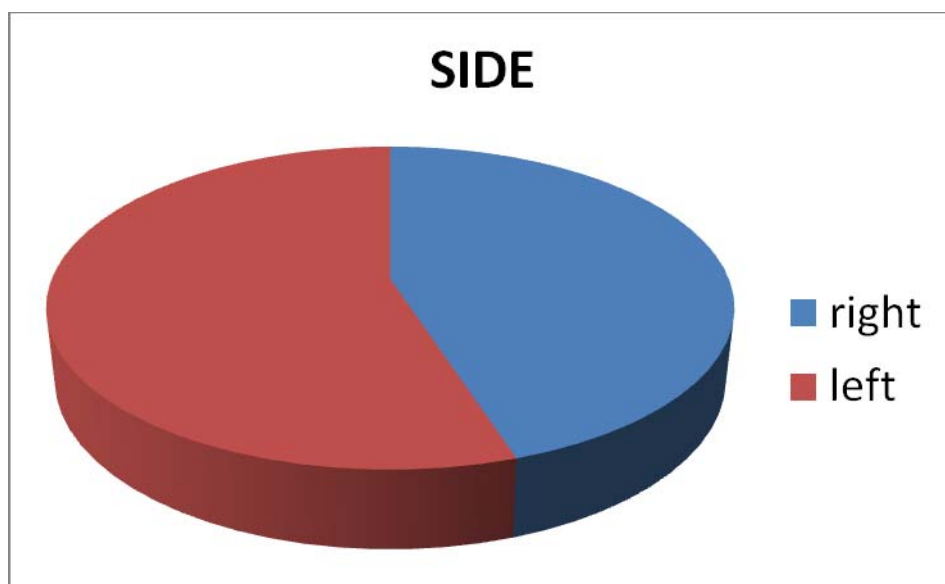

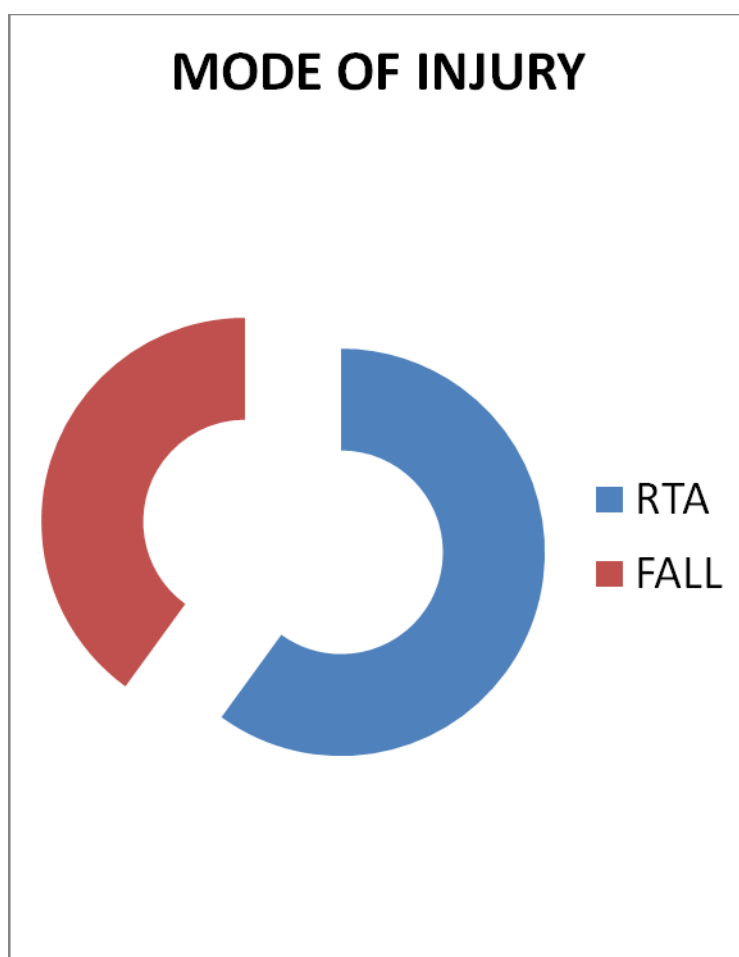

**Time interval**

Within 1 week - 15

2 weeks - 5

**CASE - 1**

Name : Mr. Ashok

Age /Sex : 38/Male

Mode of injury : RTA

Extremity : left

Seinsheimer Diagnosis : II C

Time gap bet. inj. & surgery : 5 days

Procedure : Reconstruction Nail

Post op. period : Uneventful

Non wt. bearing mobilization : 4<sup>th</sup> post op. day

Partial weight bearing : 8weeks

Full weight bearing : 12weeks

At follow up - 18 months

According to traumatic hip score by Sander et al.

Criteria	Score
Pain	8
Walking	10
Function	8
Muscle power	8
Daily activities	8
Shortening	10
Radiological evaluation	10
<b>Total</b>	<b>62</b>
<b>Result</b>	<b>Good</b>

## Case I: Mr. Ashok



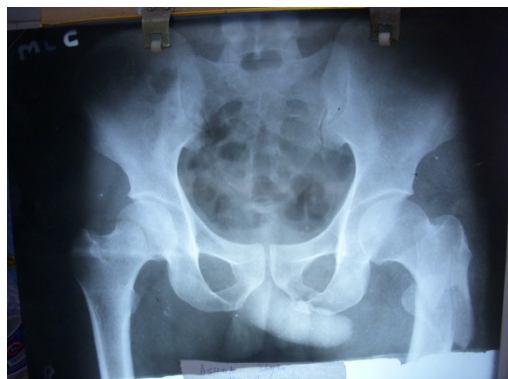

**Preop**



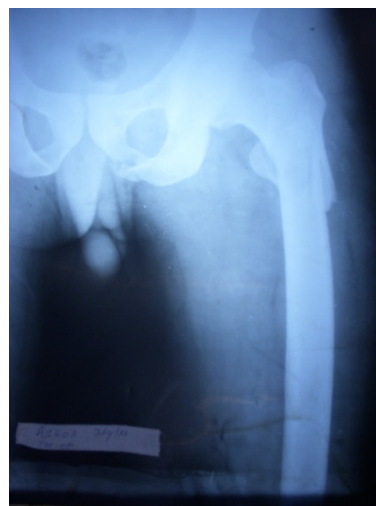

**Pre Op**



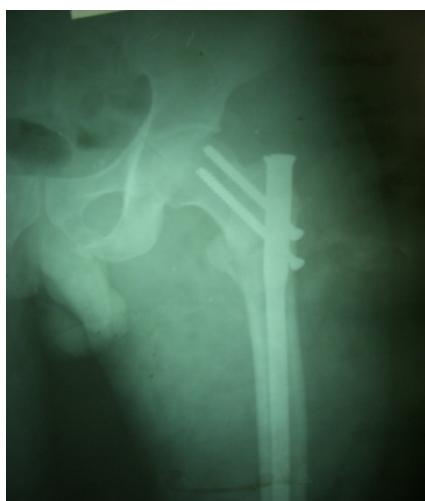

**Immediate Post Op**



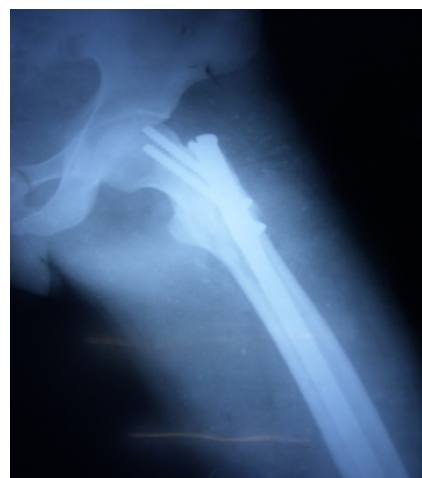

**Immediate Post Op**

## Case I: Mr. Ashok



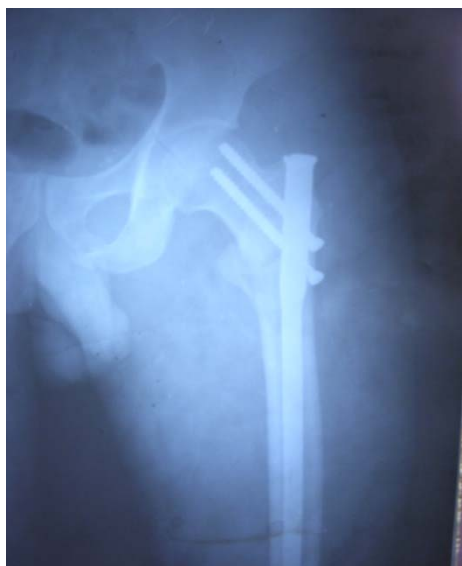

**16 weeks post op – AP**



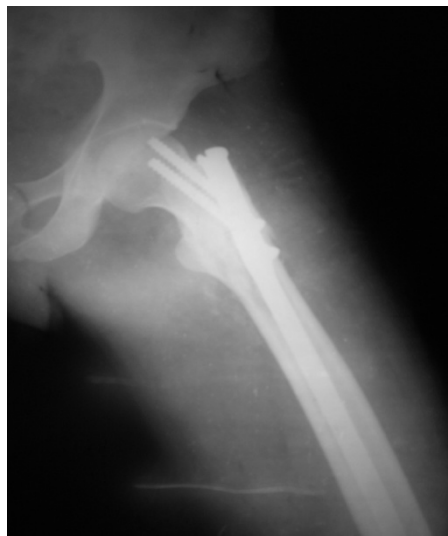

**16 weeks post op – LAT**



**8 months**

**CASE - II**

Name : Mr. Desappan

Age /Sex : 47/M

Mode of injury : RTA

Extremity : Left

Seinsheimer Diagnosis : III A

Time gap bet. inj. & surgery : 3 days

Procedure : Reconstruction Nail

Post op. period : Uneventful

Non wt. bearing mobilization : 5<sup>th</sup> day

Partial weight bearing : 8 weeks

Full weight bearing : 12 weeks

At follow up- 12 months

According to traumatic hip score by Sander et al.

Criteria	Score
Pain	8
Walking	10
Function	10
Muscle power	8
Daily activities	10
Shortening	10
Radiological evaluation	10
<b>Total</b>	<b>66</b>
<b>Result</b>	<b>Excellent</b>



## Case II: Mr. Desappan



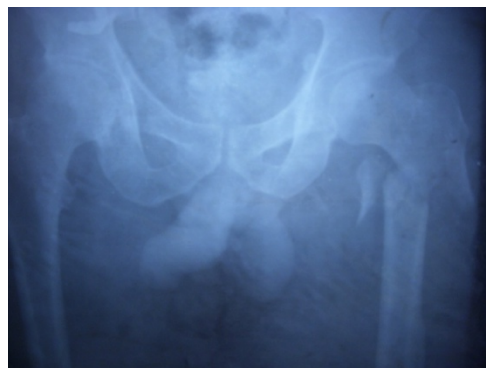

**Pre Op**



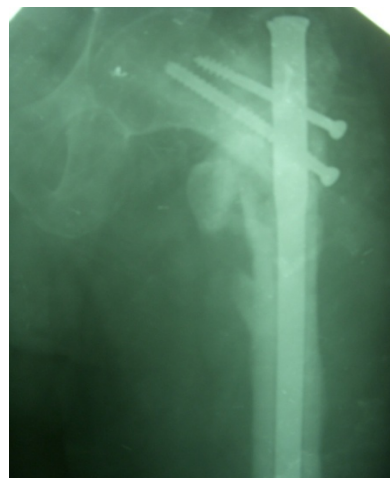

**Immediate Post Op**



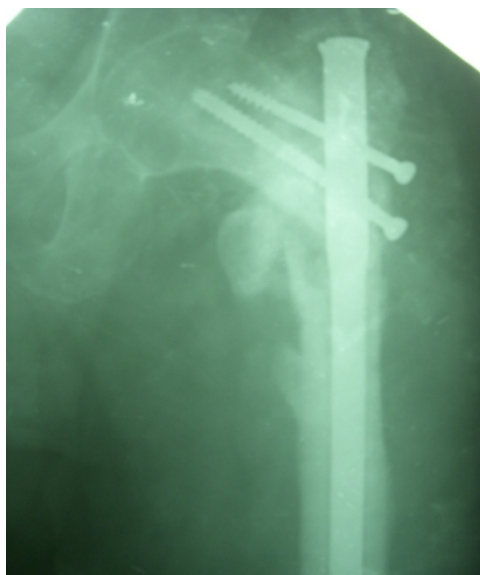

**20 weeks**

**CASE - III**

Name : Mr. Fazil

Age /Sex : 40/M

Mode of injury : RTA

Extremity : Right

Seinsheimer Diagnosis : III A

Time gap bet. inj. & surgery : 3 days

Procedure : Reconstruction Nail

Post op. period : Uneventful

Non wt. bearing mobilization : 4<sup>th</sup> day

Partial weight bearing : 8 weeks

Full weight bearing : 12 weeks

At follow up- 18 months

According to traumatic hip score by Sander et al.

Criteria	Score
Pain	8
Walking	10
Function	10
Muscle power	8
Daily activities	10
Shortening	10
Radiological evaluation	8
<b>Total</b>	<b>64</b>
<b>Result</b>	<b>Good</b>

### Case III: Mr. Fazil



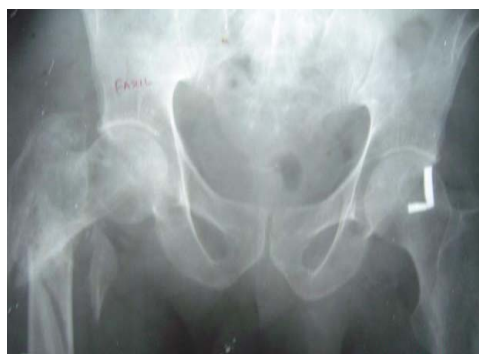

**Pre Op**



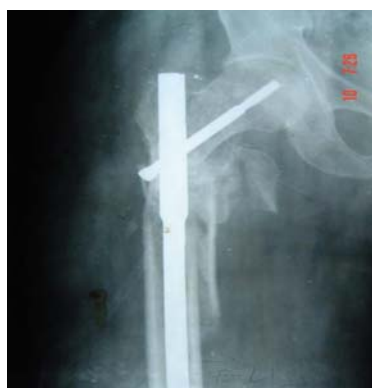

**Post Op**



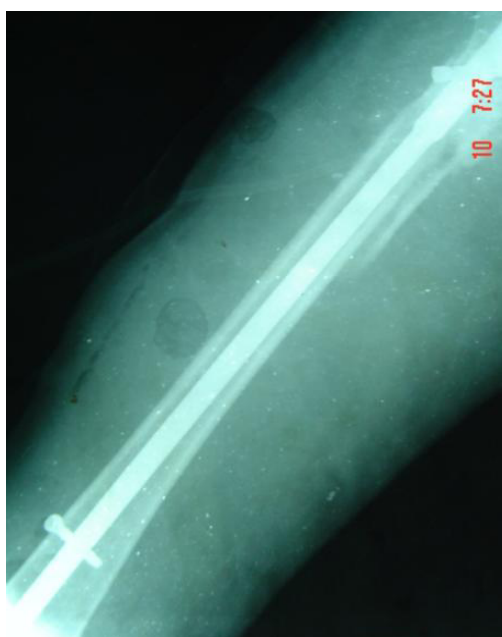

**CASE IV**

Name : Mr. Manirathnam

Age /Sex : 42/M

Mode of injury : RTA

Extremity : Left

Seinsheimer Diagnosis : II B

Time gap bet. inj. & surgery : 5days

Procedure : DCS

Post op. period : Uneventful

Non wt. bearing mobilization : 6<sup>th</sup> day

Partial weight bearing : 10 weeks

Full weight bearing : 16 weeks

At follow up 16 months

According to traumatic hip score by Sander et al

Criteria	Score
Pain	8
Walking	10
Function	10
Muscle power	8
Daily activities	10
Shortening	10
Radiological evaluation	8
<b>Total</b>	<b>64</b>
<b>Result</b>	<b>Good</b>

## Case IV: Mr. Manirathnam



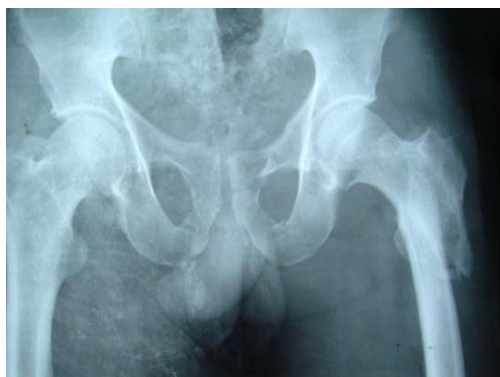

**Preop**



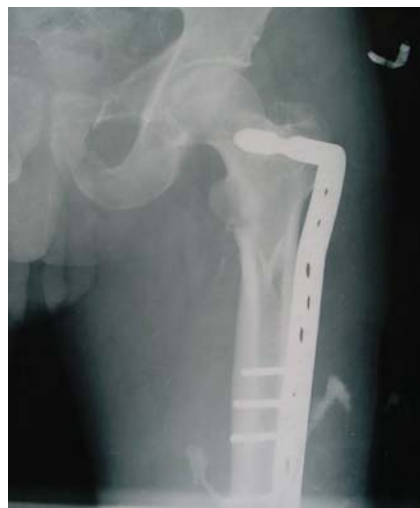

**Immediate Post Op**



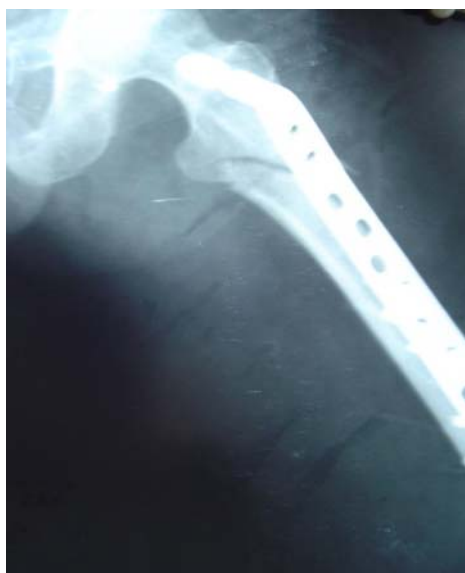

**Immediate post op lat**

**CASE V**

Name : Mrs. Barathy

Age /Sex : 50/F

Mode of injury : Fall

Extremity : Left

Seinsheimer Diagnosis : III A

Time gap bet. inj. & surgery : 8 days

Procedure : DCS

Post op. period : Uneventful

Non wt. bearing mobilization : 6<sup>th</sup> day

Partial weight bearing : 10 weeks

Full weight bearing : 14 weeks

At follow up 10 months

According to traumatic hip score by Sander et al

Criteria	Score
Pain	6
Walking	10
Function	8
Muscle power	8
Daily activities	10
Shortening	10
Radiological evaluation	8
<b>Total</b>	<b>60</b>
<b>Result</b>	<b>Fair</b>

## Case V: Mrs. Barathy



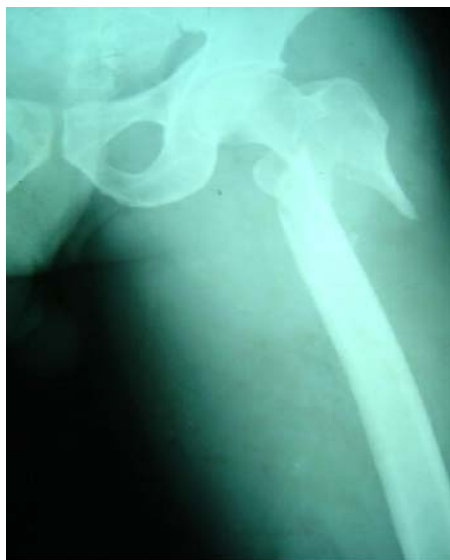

**Pre Op**



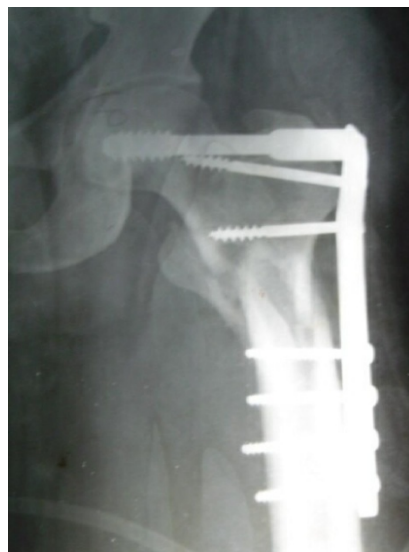

**Immediate Post Op**



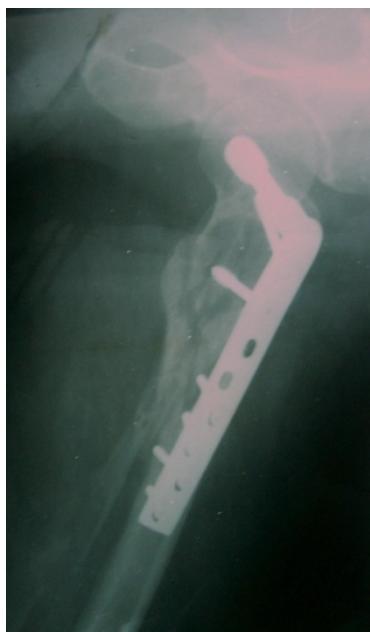

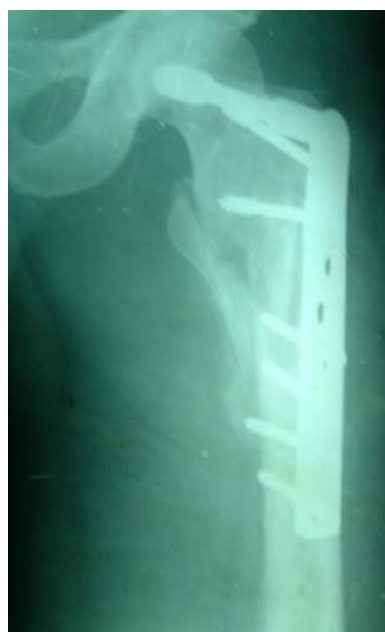

**2 months follow up**

**CASE VI**

Name : Mr. Balakrishnan

Age /Sex : 42/M

Mode of injury : RTA

Extremity : Right

Seinsheimer Diagnosis : III A

Time gap bet. inj. & surgery : 3 days

Procedure : DCS

Post op. period : Uneventful

Non wt. bearing mobilization : 4<sup>th</sup> day

Partial weight bearing : 8 weeks

Full weight bearing : 14 weeks

At follow up 14 months

According to traumatic hip score by Sander et al

Criteria	Score
Pain	8
Walking	10
Function	10
Muscle power	8
Daily activities	10
Shortening	10
Radiological evaluation	8
<b>Total</b>	<b>64</b>
<b>Result</b>	<b>Good</b>



## Case VI: Mr. Balakrishnan



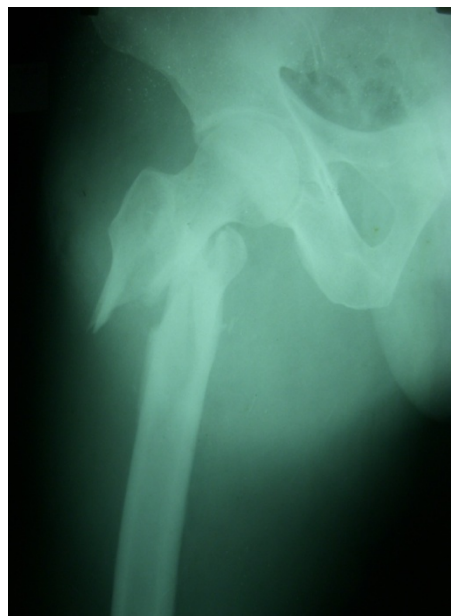

**Pre Op**



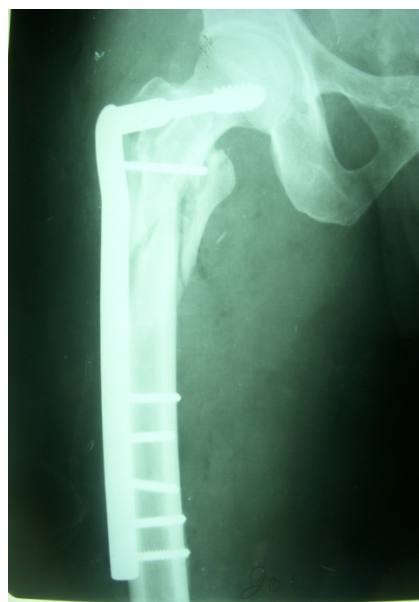

**Immediate Post Op**



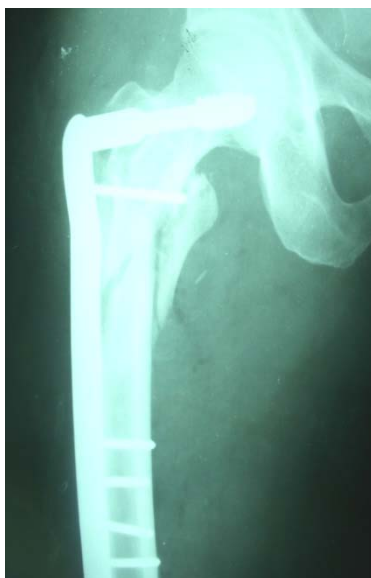

## RESULTS

In our study we have taken 20 patients with 20 subtrochanteric fractures. 10 patients were treated with reconstruction Nail, 10 patients were treated with Dynamic Condylar Screw fixation. Primary bone grafting was done in 4 patients who were treated by open reduction for Seinsheimer type IV and V

On follow up patients were assessed by traumatic hip score by Sander's *et al.,.*

Out of 10 reconstruction nail patients:

Excellent	-	1 (10%)
Good	-	8 (30%)
Poor	-	1 (10%)

Out of 10 DCS operated patients:

Excellent	-	2(40%)
Good	-	6 (40%)
Poor	-	1 (10%)
Failure	-	1(10%)

Out of 20 cases there were 3 cases (15%) of malunion. One patient in recon nail group and two in DCS group. Many patients have occasional pain. Most of them walk without support. Mostly do their normal activities. Almost all patients have normal muscle power.

Nonunion was noted among 3 patients. One in recon nail group and two among DCS group. One failure case in DCS group was due to implant failure secondary to infection for which Implant removal was done and infection control achieved.

## DISCUSSION

Subtrochanteric fractures are one of the challenging fractures to treat because it is subjected to high compressive force medially, high tensile forces laterally and enormous amount of bending forces.

The problems in subtrochanteric fractures are:

- a) Anatomically the area consists of hard cortical bone with different healing characteristics than metaphyseal bone.
- b) Due to high velocity injury, this bone is frequently comminuted.
- c) Biomechanically proximal part of the femoral shaft is an area of high stress concentration.
- d) The deforming forces about the hip, makes closed reduction difficult.

Now most authors advocate internal fixation of these fractures due to improvement in implants.

Due to better understanding and improvement in reduction techniques and advancement in image intensification techniques subtrochanteric fractures have now become simple with the aid of fracture table.

Reconstruction of medial cortex is the most important step in treating subtrochanteric fractures. But in many of these fractures, reconstruction of solid

medial wall is not possible, due to comminution or bone loss. In these cases we must fill that medial gap with autogenous bone graft.

When there is medial comminution, there will be higher bending force on the laterally applied implant than centromedullary devices because centromedullary devices are closer to the line of joint reaction force than laterally placed implants (DCS, DHS, 95° ABP).

In our study, 10 patients were treated with centromedullary devices (Recon Nail), out of which 9 patients(90%) had good to excellent results. Of 10 patients who were treated with laterally placed implants (DCS) out of which 8 patients (80%) had good to excellent results.

EL Santo et al.<sup>41</sup> compared the results of unstable subtrochanteric fractures treated with Gamma Nail and DCS, concluded that there were no significant differences in pain, range of movement or walking ability, but recovery was significantly earlier in the Gamma Nail group. In our study DCS and recon nail showed equally good results. Mean age in their study is 70 years compared to 44.5 years in our study. In our study, we encountered one failure (5%) is due to infection and implant failure in DCS fixation. We had 3 cases of non union one in recon nail group and two in DCS group. Of these two were revised with DCS fixation and bone grafting. We had 3 cases of malunion (30%).

Vaidya et al.<sup>32</sup> evaluated the use of DCS and biological reduction techniques for subtrochanteric fractures and concluded the use of indirect reduction techniques instead of anatomic open reduction has proven to be successful, especially in comminuted fractures. The mean age in our series is 44.8 year compared to 32 years in their series. In all the patients mode of injury was due to fall or RTA compared to 87% in their study. Union was achieved in all case in our study except one case of DCS compared to union in all cases in their study.

Roberts et al.<sup>25</sup> evaluated the biomechanical study of fracture site motion in second generation Intramedullary nailing of subtrochanteric fracture. He concluded that when subtrochanteric fractures are unstable and early weight bearing is desirable, the choice of implant is critical and should be restricted to long intramedullary implants that allow minimal fracture site motion.

Pelet et al. evaluated the results of osteosynthesis of subtrochanteric fractures by blade plate verses gamma nail. He concluded, gamma nail is preferred for subtrochanteric fracture management as it allows early weight bearing. Twenty six patients were treated with Gamma nail and blade plate. In our study, 10 patients were treated with long recon nail and early weight bearing was advised in all, average being of 4-6 weeks. In DCS / blade plate fixation, weight bearing is delayed till bridging callus formation usually after 8 weeks. Fracture healing was acquired at 4 months compared to 4. 2 months in their series.

A study by Neher et al.,<sup>49</sup> in treatment of subtrochanteric fracture using submuscular fixed low angle plate, concluded that submuscular application of fixed low-angle plate devices resulted in anatomic alignment of femoral neck shaft angle while maintaining low rates of implant failure and high rates of union. In their study, time for radiological union was averaged 91 days compared to 102 days in our study, time taken for clinical union was 107 days compared to 120 days in our study.

In a study by Krettek et al. minimally invasive percutaneous plate osteosynthesis (MIPPO) using the DCS in proximal and distal femoral fractures, concluded that the results of MIPPO technique are equal to that of subtrochanteric fractures treated by anatomical reduction and autogenous bone grafting. In their study 12 out of 13 cases healed without a second procedure. There was one implant failure (plate screw breakage) which required repeat fixation in their series similar to one implant failure in DCS group in our study. At follow-up, there were 2 varus deformities more than 5°, compared to 2 varus deformity in our study. There were 2 shortening over 20mm compared to 1 patient with 15mm shortening in our study.

In the management of subtrochanteric fracture for achieving successful outcome, good pre operative planning and execution is necessary.

Recent results indicate short centromedullary devices like PFN, reconstruction nail yield results comparable to DCS. This is essentially a closed procedure. Nowadays with experience, surgeons can use reconstruction nail in severely comminuted cases and obtain good results with little more technical precision.



## CONCLUSION

For the successful management of the subtrochanteric fractures reestablishment of medial cortex with maintenance of length and rotation are the most important factors.

- Centromedullary devices yield comparable results with DCS and being closed procedure this is a very good option nowadays.
- When anatomic reduction is attempted in comminuted fractures where open reduction is done bone grafting is used.
- In grossly comminuted fractures, closed ILIM nails such as reconstruction nail gives equally good results without bone grafting.
- Despite anatomic reduction the mode of failure in the DCS treated patient was due to lag screw cut out, plate or screw breakage. They are disturb the fracture biology and are prone for delayed healing and nonunion.
- This study suggests that reconstruction nail is a reliable implant for subtrochanteric fractures, leading to high rate of bone union and minimal soft tissue damage. Intramedullary fixation has biological and biomechanical advantages.
- But the operation is technically demanding. Gradual learning and great patience is needed in order to make this method truly minimally invasive.

- Reconstruction nail being a load sharing device, rehabilitation can be started early, DCS fixation being load bearing device may be unstable in fractures with posteromedial comminution, delaying rehabilitation.

## BIBLIOGRAPHY

1. **Asheesh Bedi,MD, T.Toan Le,MD.** Subtrochanteric Femur Fractures. *Orthopaedic Clinic of North America* 35(2004) 473 – 483.
2. **Stephen H.Sims,MD.** *Orthopaedic Clinic of North America* vol 33, No 1, Jan 2002.
3. **Campbell's Operative Orthopaedics**, 11th edition, 2008, Vol.III, 52nd Chapter, 3262-3271.
4. **Russell TA, Taylor JC.** Subtrochanteric Fractures of the femur. *Skeletal Trauma*, 2nd edition, Philadelphia, PA: WB Saunders; 1992. Page 1832 - 78.
5. **Sims SH.** Treatment of complex fractures. *Orthopaedic Clinic of North America* 2002. 33(1):1 - 12.
6. **Koch JC:** The Laws of Bone Architecture. *American Journal of Anatomy* 21:177-298, 1917.
7. The Rationale of operative fracture care. Joseph Schatzker, Marvin Tile, 1980.
8. **Fielding JW, Cochran GVB, Zickel RE.** Biomechanical characteristics and surgical management of subtrochanteric fractures. *Orthopaedic Clinic of North America* 5:629 - 650, 1974.
9. **DM Rahme, IA Harris.** Intramedullary nailing versus fixed angle blade plating for subtrochanteric femur fractures: a prospective randomised controlled trial. *Journal of Orthopaedic Surgery* Dec 2007;15(3):278 - 81.
10. **Kinast C, Bolhofner BR, Mast JW, Ganz R.** Subtrochanteric fractures of the femur. Results of treatment with the 95° condylar blade plate. *CORR* 1989;238:122-30.
11. **Waddell JP.** Subtrochanteric fractures of the femur: a review of 130 patients. *J Trauma* 1979;19:582 - 92.

12. **Watson HK, Campbell RD Jr, Wade PA.** Classification, Treatment and complications of the adult subtrochanteric fracture. *J Trauma* 1964;60:457 - 480.
13. **Allis, O.H.** Fracture in the upper third of the femur exclusive of the neck. *Med. News*, 59: 585 – 589, 1891.
14. **Sarmiento, A.** Functional bracing of tibial and femoral shaft fractures. *Clin Orthop* 82: 2 – 13, 1972.
15. **Velasio, R.U., Comfort, T.** Analysis of treatment problems in subtrochanteric fracture of the femur. *J. Trauma* 18: 513 – 522, 1979.
16. **Jeng C., Sponseller PD., Yates A., Paletta G.** Subtrochanteric femoral fractures in children. Alignment after 900 traction and cast application. *Clin. Orthop.* 1997, Aug. (341): 170-4.
17. **Meggitt B.F., Juett D.A., Smith J.D.** Cast-bracing for fractures of the femoral shaft. *J. Bone Joint Surg Br.* 63: 12 – 23, 1981.
18. **DeLee J.C., Clanton T.O., Rockwood C.A., Jr.** Closed treatment of subtrochanteric fractures of the femur in a modified cast brace. *J. Bone Joint Surg. Am.* 63: 773 – 779, 1982.
19. **Jewett, E.L.** New approach for subtrochanteric and upper femoral shaft fracture using a dual flange nail plate: Preliminary report. *Am. J. Surg.* 81: 186 – 188, 1951.
20. **Thomas W.G. Villar R.N.,** Subtrochanteric fractures: Zickel nail or nail plate? *J Bone Joint Surg. Br.* 68: 255 – 259, 1986.
21. **Zickel RE.** Fixation of reverse obliquity fractures of the subtrochanteric and intertrochanteric regions of the femur. *J. Bone Joint Surg. Am.* 2002, Mar. 84-A (3): 494 – 5.
22. **Madsen JE., Naess L., Aune AK., Alho A., Ekeland A., Stromsoe K.** Dynamic hip screw with trochanteric stabilizing plate in the treatment of unstable proximal femoral fractures: a comparative study with the Gamma

- Nail and compression hip screw. *J. Orthop Trauma*, 1998 May 12(4): 241-8.
23. **Brumback R.J., Reilly J.P., Poka A. et al.** Intramedullary nailing of femoral shaft fractures: Part I. Decision – making errors with interlocking fixation. *J. Bone Joint Surg. Am* 70: 1441 – 1452, 1988.
  24. **Ziran, BH., Sharkey Na., Smith TS., Wang G.Chapman MW.** Modified transverse locking nail fixation of proximal femoral fractures. *Clin. Orthop.* 1997, Jun. (339): 82 – 91.
  25. **Roberts CS., Nawab A., Wang M., Voor MJ., Seligson D.** Second generation intramedullary nailing of subtrochanteric femur fractures: a biomechanical study of fracture site motion. *J. Orthop Trauma* 2002, Apr. 16 (4): 231 – 8.
  26. **Kinast C., Bolhofner B.R., Mast J.W., Ganz R.,** Subtrochanteric fracture of the femur: Results of treatment with the 950 condylar blade plate. *Clin. Orthop.* 238: 122 – 130, 1989.
  27. **Muller M.E., Allgower M., Schneider R., et al.** Manual of Internal Fixation 2nd ed. Berlin, Springer – Verlag, 1979.
  28. **Wiss, D.A. Brien, W.W.** Subtrochanteric fractures of the femur: Results of treatment by interlocking nailing. *Clin Orthop* 283: 231 – 236, 1992.
  29. **Rantanen J., Aro, H.T.** Intramedullary fixation of high subtrochanteric femoral fractures: A study comparing two implant designs, the Gamma nail and the intramedullary hip screw. *J. Orthop Trauma* 10: 348 – 359, 1996.
  30. **Van Doorn, R., Stapert, J.W.** The long gamma nail in the treatment of 329 subtrochanteric fracture with major extension into the femoral shaft. *Eur J. Surg.* 166: 240 – 246, 2000.
  31. **Kulkarni SS, Moran CG.** Results of dynamic condylar screw for subtrochanteric fractures. *Injury*, 2003 Feb.34(2): 117 – 22.

32. **Vaidya SV., Dholakia DB., Chatterjee A.** The use of a dynamic condylar screw and biological reduction techniques for subtrochanteric femur fracture. *Injury*, 2003, Feb.34(2): 123-8.
33. **Russel TA, Taylor JC.** Skeletal Trauma. Vol II. Philadelphia: WB Saunders;1992:1499 - 501.
34. **Bergaman G.D., Winkquist R.A., Mayo K.A., Hansen S.T., Jr.** Subtrochanteric fracture of the femur: Fixation using the Zickel Nail. *J. Bone Joint Surg. Am* 68: 1032 – 1040, 1987.
35. **Fielding JW, Magliato HJ.** Subtrochanteric Fractures. *Surg. Gynecol Obstet.* 1966; 122:555-569.
36. **Rockwood and Green's. Subtrochanteric Fractures,** Fractures in Adults, Sixth Edition, 2006. Vol. II, Chapter 46, 1827 to 1844.
37. **Seinsheimer F.** Subtrochanteric Fracture of the Femur. *JBJS America* 60: 300 - 306,1978.
38. **Boyd HB,Griffin LL.** Classification and treatment of trochanteric fractures. *Arch Surg* 58:853 - 866,1949.
39. **Lee PC., Yu SW, Hsieh PH. Su JY., Chen YJ.** Bridge-plating osteosynthesis of 20 comminuted subtrochanteric fractures with dynamic hip screw. *Chang Gung Med. J.* 2002 Dec.25(12): 803-10.
40. **Pai CH.** Dynamic condylar screw for subtrochanteric femur fractures with greater trochanteric extension. *J. Orthop Trauma.* 1996; 10(5): 317 – 22.
41. **Pakuts AJ.** Unstable subtrochanteric fractures – gamma nail versus dynamic condylar screw. *Int. Orthop.* 2003, Aug. 26.
42. **Levy R.N., Siegel M., Sedlin E.D., Siffert R.S.** Complications of Ender-pin fixation in basicervical, intertrochanteric and subtrochanteric fractures of the hip. *J. Bone Joint Surg Am.* 65: 66 - 69.
43. **Kerr PS., Jackson M., Atkins, RM.** Reconstruction nailing for subtrochanteric fractures in the Pagetic femur. *Injury* 1995, Jul. 26(6): 427.

44. **Wheller DL., Croy TJ., Woll TS., Scott MD. Senft DC. Duwelius PJ.** Comparison of reconstruction nails for high subtrochanteric femur fracture fixation. *Clin. Orthop.* 1997, May. (338): 231 – 9.
45. **French B.G., Tornetta P.** Use of an interlocked cephalomedullary nail for subtrochanteric fracture stabilization. *Clin Orthop* 348: 95-100, 1998.
46. **Heiple K.G., Brooks D.S., Sampson B.L., Burstein A.H.A.** Fluted intramedullary rod for subtrochanteric fractures: Biomechanical considerations are preliminary clinical results. *J. Bone Joint Surg. Am.* 61: 730 – 737, 1979.
47. **Barquet A. Francescoli L. Rienzi D., Lopez L.** Intertrochanteric – Subtrochanteric fractures: treatment with the long Gamma nail. *J. Orthop Trauma*, 2000, Jun-Jul:14 (5): 324 – 8.
48. **Goldhagen PR, O'Connor DR, Schwarze D, Schwartz E.** A prospective comparative study of the compression hip screw and the gamma nail. *J. Orthop Trauma.* 1994, Oct.8(5): 367-72.
49. **Rodriguez Alvarez J. Casteleiro Gonzolez C. Laguna Aranda R.Ferrer Blanco M. Cuervo Dehesa M.** Indications for use of the long Gamma nail. *Clin. Orthop.* 1998 May: (350): 62-6.
50. **Boyd A.D., Jr.Wilber J.H.** Patterns and complications of femur fractures below the hip in patients over 65 years of age. *J. Orthop Trauma* 6:167-174, 1992.
51. **Asher, M.A., Tipper, J.W. Rockwood, C.A. Zilber, S.** Compression fixation of subtrochanteric fractures. *Clin Orthop* 117: 202-208, 1976.
52. **Assal M., Zanone X, Peter RE.** Osteosynthesis of metastatic lesions of the proximal femur with a solid femoral nail and interlocking spiral blade inserted without reaming. *J. Orthop Trauma.* 2000 Aug.14(6): 394 – 7.
53. **Bolding C., Seibert FJ., Fankhauser F., Peicha G., Grechenig W., Szyszkowitz.** The proximal femoral nail (PFN) – a minimal invasive treatment of unstable proximal femoral fractures: a prospective study of 55

- patients with a follow-up of 15 months. *Acta Orthop Scand*. 2003, Feb.74(1): 53-8.
54. **Bose WJ., Croces A., Anderson L.D.** A preliminary experience with the Russel-Taylor reconstruction nail for complex femoral fractures. *J. Trauma* 32: 71-76, 1992.
  55. **Cech H., Sosna A.** Principles of the surgical treatment of subtrochanteric fractures. *Orthop Clinic. North Am.* 5: 651-662, 1974.
  56. **Chapman's Orthopaedic Surgery.** Third Edition, 2001, Vol.I, 650 –666.
  57. **Kummer FJ., Olsson O. Pearlman CA, Ceder L., Larsson S., Koval KJ.** Intramedullary versus extramedullary fixation of subtrochanteric fractures. A biomechanical study. *Acta Orthop Scand*. 1998, Dec.69(6): 580-4.
  58. **Last's Anatomy.** Regional and applied. Tenth Edition 2000, 119 – 126.
  59. **Mahomed N., Harrington I., Kellam J., et al.** Biochemical analysis of the Gamma nail and sliding hip screw. *Clin Orthop* 304: 280 – 288, 1994.
  60. **Neher, C. Ostrum R.F.** Treatment of subtrochanteric femur fractures using a submuscular fixed low – angle plate. *Am. J. Orthop*, 2003 Sep.32 (9 suppl): 29 – 33.
  61. **Teitge R.A.** Subtrochanteric fracture of the femur. *J. Bone Joint surg. Am.* 58: 282, 1976.
  62. **Trafton P.G.,** Subtrochanteric - intertrochanteric femoral fractures. *Orthop Clin. North Am* 18: 59 – 71, 1987.
  63. **Van Meeteren MC., Van Rief YE., Roukema JA., Van der Werken C.** Condylar plate fixation of subtrochanteric femoral fractures. *Injury*, 1996, Dec.27(10): 715 – 7.
  64. **Warwick DJ., Crichlow TP., Langkamer VG., Jackson M.** The dynamic condylar screw in the management of subtrochanteric fractures of the femur. *Injury*. 1995, May: 26(4): 241-4.
  65. **Yoshioka Y. Siu D., Cooke D.V.** The anatomy and functional axis of the femur. *J. Bone Joint Surg Am* 69: 873 – 880, 1987.



66. **Zickel R.E.** An Intermedullary fixation device for the proximal part of the femur. *J. Bone Joint Surg. Am.* 58: 866 – 972, 1976.

S.no.	Name	Age	Sex	Mode of injury	Involved side	Assoc Injury	Classification	Interval bet. Inj. & surg.	Mode of treatment	Follow up	Clinical examination at last follow up							Complications	Results	
											Pain	Walking	Function	Muscle power	Daily activities	Shortening	X ray evaluative			Total
1.	Ashok	38	M	RTA	Left	#2 <sup>nd</sup> MT	IIC	5	Recon nail	18	8	10	8	8	8	10	10	62		Good
2.	Desappan	47	M	RTA	Left		IIIA	3	Recon nail	12	8	10	10	8	10	10	10	66		Excellent
3.	Fazil	40	M	RTA	Right		IIIA	3	Recon nail	18	8	10	10	8	10	10	8	64		Good
4.	Ravi	33	M	RTA	Right	#SOHL	IIIA	4	Recon nail	15	6	8	8	8	8	8	8	56	Malunion	Good
5.	Moorthy	24	M	RTA	Right		IIB	5	Recon nail	11	6	8	10	8	7	10	8	57		Good
6.	Suresh	31	M	RTA	Left		IIA	4	Recon nail	8	8	8	10	8	7	8	10	59		Good
7.	Kamatchi	51	F	Fall	Left	Colles# R	IV	7	Recon nail	20	8	10	8	8	5	10	10	59		Good
8.	Kandhasamy	53	M	Fall	Left		IIB	7	Recon nail	14	8	8	8	8	7	10	10	59		Good
9.	Balakrishnan	52	M	Fall	Right		V	8	Recon nail	16	4	6	6	6	5	8	6	41	Nonunion	Poor
10.	Pitchaimmal	61	F	Fall	Right		IV	6	Recon nail	10	6	8	8	8	7	8	8	53		Good
11.	Manirathnam	42	M	RTA	Left	Head inj	IIB	5	DCS	16	8	10	10	8	10	10	10	66		Excellent
12.	Barathy	50	F	Fall	Left		IIIA	8	DCS	10	6	10	8	8	10	10	8	60		Good
13.	Balakrishnan	45	M	RTA	Right	Head inj	IIIA	6	DCS	12	8	10	10	8	9	10	10	65		Excellent
14.	Louismary	54	F	Fall	Right		IIB	8	DCS	18	8	4	2	4	3	2	0	25	Nonunion, Infection	Failure
15.	Santhanam	30	M	RTA	left		IV	4	DCS	12	10	8	10	8	9	8	8	61		Good
16.	Muthukumar	29	M	RTA	Left		V	3	DCS	10	8	8	8	10	9	8	4	55	Malunion	Good
17.	Santhosham	54	F	Fall	Right	Head inj	IIB	8	DCS	16	6	6	8	6	5	6	6	41	Nonunion	Poor
18.	Sekar	40	M	RTA	Right	#BBFA R	IIIB	4	DCS	18	8	8	8	6	7	8	8	53		Good
19.	Subramanian	35	M	RTA	Left		IIA	3	DCS	20	8	10	10	8	7	10	10	63		Good
20.	Gandhi	57	F	Fall	Left	Colles # L	IV	8	DCS	8	6	10	8	8	9	8	4	53	Malunion	Good

## PROFORMA

1. Patients Name :
2. Age :
3. Sex : Male / Female
4. Occupation / Income :
5. Address :
6. Associated Medical Illness : DM/HT/TB/IHD/Any other
7. Mode of Injury :
8. Time & Date of Injury :
9. Time of Arrival to Hospital :
10. Any Associated Injury :
11. Vascular Complications : Yes / No
12. Compartmental Syndrome : Yes / No
13. Seinsheimer Classification  
of Fracture :
14. Initial Management given :

15. Preoperative Antibiotics used :
16. Preoperative Transfusion :
17. Time between arrival  
& Surgery :
18. Date of Surgery :
19. Type of Anesthesia :
20. Surgical Procedure :
21. Difficulty during surgery :
22. Blood loss during surgery :
23. Duration of surgery :
24. Post operative transfusion :
25. DT Removed on :
26. SR Done on :
27. Mobilization started on :
28. Post operative complications :
  - a. Embolism
  - b. Respiratory
  - c. Infection

d. Nerve injury

e. Vascular

29. Limb length equality achieved : Yes / No

30. Partial Wt bearing started on :

31. Full Wt. Bearing started on :

## TRAUMATIC HIP RATING SCORE

(Sanders et al)

No. of points		Criteria
<i>I. Pain</i>	0	Constant; unbearable; uses strong medication frequently
	2	Constant but bearable; uses strong medication occasionally
	4	Little or none at rest; with activities; uses salicylates frequently
	6	When starting, then better, or after a certain activity; uses salicylates occasionally
	8	Occasional and slight
	10	None
<b>II. Walking (Gait)</b>	0	Bedridden
	2	Uses a wheelchair; transfer activities with walker Uses one support, housebound
(Markedly restricted)	4	Uses one support, less than one block Uses bilateral support, short distances
(Moderately restricted)	6	Uses no support, less than one block Uses one support, up to five blocks Uses bilateral support, up to five blocks
(Mildly restricted)	8	Uses no support, limp Uses one support, no limp
(Unrestricted)	10	Uses no support, no appreciable and confined
<i>III. Function</i>		
A. Retired Preinjury	0	Completely dependent and confined
	2	Partially dependent
	4	Independent; can do limited housework;

No. of points		Criteria
		limited shopping
	6	Can do most housework, shops freely; can do desk-type work
	8	Very little restriction, can work on feet
	10	Normal activities
B. Employed Preinjury	0	Unemployed/ retired secondary to injury
	2	Part-time/light duty
	4	Changed jobs secondary to injury
	6	Altered job description somewhat
	8	Returned to work with some disability
	10	Returned to full work
<b>IV. Motion – Muscle Power</b>	0	Ankylosis with deformity
	2	Ankylosis with good functional position
	4	Muscle power poor to fair and of flexion <60 <sup>0</sup> restricted lateral and rotary movement
	6	Muscle power fair to good; arc of flexion as much as 90 <sup>0</sup> restricted lateral/ rotary motion
	8	Muscle power good or normal; arc of flexion >90 <sup>0</sup> ; fair lateral and rotary movement
	10	Muscle power normal; motion normal or almost normal
<i>V. Daily activities</i>		
A. Indian Footwear	0	Unable
	3	With difficulty
	5	With ease
B. Stairs	0	Unable
	2	One at a time

No. of points		Criteria
	4	With railing
	5	Normal
<i>VI. SHORTENING</i>		
	0	Gross - >4cm
	2	>= 3cms to <4cms
	4	>=2cms to <3cms
	6	>=1cms to <2cms
	8	<1cm
	10	No LLD
<b>VII. Radiographic evaluation</b>	0	Nonunion/ plate failure/ arthritis
	2	Delayed union
	4	Varus > 10 <sup>0</sup> , shortening >2.5 cm
	6	Varus >5 <sup>0</sup> but <10 <sup>0</sup> , shortening >1cm but <2.5 cm
	8	Varus <5 <sup>0</sup> shortening < 1 cm
	10	Anatomic reduction
<b>TOTAL SCORE</b>		<b>RESULT</b>
65 – 70		Excellent
45 – 64		Good
35 – 44		Poor
< 35		Failure