

AN OBSERVATIONAL STUDY OF OCULAR MOTOR NERVE PALSIES IN DIABETES MELLITUS

*Dissertation submitted to
The Tamilnadu Dr. MGR Medical University
In partial fulfillment of the regulations for the award of the degree of*

**M.S. DEGREE BRANCH (III)
OPHTHALMOLOGY**



**REGIONAL INSTITUTE OF OPHTHALMOLOGY &
GOVERNMENT OPHTHALMIC HOSPITAL
Madras Medical College and Government General Hospital
CHENNAI – 600003
The Tamil Nadu Dr. MGR Medical University
Chennai - 600032**

March 2009

CERTIFICATE

This to certify that the dissertation entitled “**AN OBSERVATIONAL STUDY OF OCULAR MOTOR NERVE PALSIES IN DIABETES MELLITUS**” is a bonafide original work of **Dr. R. SARAVANAN**, in partial fulfillment of the requirements for **M.S. Degree Branch – III (OPHTHALMOLOGY)** Examination of the Tamilnadu Dr.M.G.R Medical University to be held in March 2009.

Dr. K. NAMITHA
BHUVANESWARI M.S.,D.O.
Paediatric Ophthalmology, Neuro
ophthalmology and Squint Services
RIOGOH, Chennai.

Dr. M. RADHAKRISHNAN
M.S., D.O.
Director & Superintendent
RIOGOH, Chennai.

DR. KALANITI T.P.
Dean
Madras Medical College and
Government General Hospital,
Chennai – 600 003.

ACKNOWLEDGEMENT

I owe my thanks to the Dean, **Dr. T. P, KALANITI, M.D.,** Madras Medical College and Hospital, for granting me permission to conduct this study at the Regional Institute of Ophthalmology and Government Ophthalmic Hospital attached to Madras Medical College and Hospital.

I thank our respected **Prof. Dr. M. RADHAKRISHNAN M.S., D.O.** Director and Superintendent, Regional Institute of Ophthalmology and Government Ophthalmic Hospital, Madras Medical College, for having been very much supportive and encouraging for the conduct of this study

I extend my sincere and heartfelt thanks to **Prof. Dr. K. NAMITHA BHUVANESWARI, M.S., D.O.** for her invaluable help and suggestions throughout my study.

I am grateful to **Dr. B. Zaibunissa M.S., D.O,** and **Dr. B. Pramila M.S.** Asst. Professors, for their valuable guidance, support and encouragement rendered to me during the study.

I am extremely grateful to all the Assistant Professors of Diabetology, Madras Medical College, and Asst. Professor, Diabetology, Govt. Royapettah Hospital for their support during the study.

I thank my study subjects who formed the back bone of the study and without whom this work would not have been possible.

Last but not the least, I thank "God, the Almighty" for being my guiding light all the way.

ABBREVIATIONS

AGE	-	Advanced glycation end products
BP	-	Blood pressure
CT	-	Computerised axial tomography
DAG	-	Diacylglycerol
DM	-	Diabetes mellitus
EOM	-	Extra ocular movements
FBS	-	Fasting blood sugar
HbA1c / GHb	-	Glycosylated haemoglobin A1c
LPS	-	Levator palpebrae superioris
MRA	-	Magnetic resonance angiography
MRI	-	Magnetic resonance imaging
NAD	-	Nicotinamide adenine dinucleotide
NADP	-	Nicotinamide adenine dinucleotide phosphate
NADPH	-	Reduced nicotinamide adenine dinucleotide phosphate

PAI - 1	-	Plasminogen activator inhibitor - 1
PKC	-	Protein kinase C
PPBS	-	Post prandial blood sugar
RAGEs	-	Receptors for advanced glycation end products
ROS	-	Reactive oxygen species
TGF β_1	-	Transforming growth factor β_1
VDRL	-	Venereal disease research laboratory
VEGF	-	Vascular endothelium derived growth factor

CONTENTS

PART – I

1.	INTRODUCTION AND HISTORY	1
2.	DEFINITION AND CLASSIFICATION	3
3.	BIOCHEMICAL MECHANISM OF DIABETIC TISSUE DAMAGE	5
4.	OCULOMOTOR NERVE	15
5.	TROCHLEAR NERVE	23
6.	ABDUCENT NERVE	30
7.	FEATURES & TREATMENT OF OCULAR MOTOR NERVE PALSIES IN DIABETES	34

PART II

8.	AIM OF THE STUDY	38
9.	MATERIALS AND METHODS	39
10.	RESULTS	49
11.	DISCUSSION	57
12.	CONCLUSION	63

PART III

13.	BIBLIOGRAPHY
14.	PROFORMA
15.	MASTER CHART
16.	KEY TO MASTER CHART
17.	LIST OF SURGERIES PERFORMED

INTRODUCTION & HISTORY

A perfect alignment between the motor system of two eyes is responsible for viewing an object as single. The extraocular muscles of both eyes work in co-ordination. When any one or more of these falter, it may manifest as double vision, drooping of eyelids, deviation of eyes or some times with pain. Patients may present to the ophthalmologist for one of these complaints, may be referred by another physician or be seen accidentally while they come for a routine check up. This may be one of the first manifestation of a multisystem disease like diabetes mellitus.

The best early evidence of description of diabetes in world's literature is recorded in *Ebers papyres* dated 1550 BC. Arateus of Cappadocia coined the term '*diabetes*', meaning, "*siphon*", to explain the liquefaction of flesh and bone into urine.

In 400 B.C. *Susrata*, an Indian Surgeon had described the diabetic syndrome as characterised by a "*honeyed urine*".

Diabetic retinopathy was first described in 1869 by Eduard von Jaeger, and specific lesions like – "Microaneurysms and new vessels" – were described by Stephan Mackenzie and Edward Nettleship in 1880.

In 1964, Marchal de calvi associated neuropathy with diabetes and symptoms were clearly reported by Frederide Pavy in 1885. Albuminuria was noted as a common abnormality in diabetic patients by Joslin in 1916.

DEFINITION

Diabetes mellitus is defined as a group of metabolic diseases characterized by hyperglycaemia resulting from defects in insulin secretion, insulin action or both. The chronic hyperglycaemia is associated with long-term damage, dysfunction and failure of various organs, especially the eyes, kidneys, nerves, heart and blood vessels.

CLASSIFICATION OF DIABETES MELLITUS

Type 1 (β -cell destruction usually leading to absolute insulin deficiency)

Autoimmune

Idiopathic

Type 2

Ranges from predominantly insulin - resistant with relative insulin deficiency to a predominantly insulin - secretory defect with or without insulin resistance.

Other specific types

Genetic defects β - cell function

Genetic defects of insulin action

Diseases of exocrine pancreas

Endocrinopathies

Drug-induced or chemical - induced

Infections

Uncommon forms of immune mediated diabetes

Other genetic syndromes sometimes associated with diabetes

Gestational diabetes

BIOCHEMICAL MECHANISMS OF DIABETES TISSUE DAMAGE

- Chronic tissue damage in diabetes is generally related to the severity and duration of hyperglycemia. Other determinants of specific complications include genetic predisposition and hypertension. Tissue damage may continue to evolve even after hyperglycaemia has been improved (hyperglycaemic memory).
- Diabetes particularly affects tissues in which glucose uptake increases during hyperglycaemia, leading to raised intracellular glucose concentrations. High glucose levels may cause cumulative and progressive tissue damage through irreversible alterations of structural proteins and other long-lived molecules, or (e.g. in the retina) through the summation of micro vascular occlusions.
- At cellular level, hyperglycaemia may damage tissues by enhanced glucose flux through the polyol pathway; formation of advanced glycation end-products (AGEs); activation of protein kinase (PKC); and stimulation of the hexosamine pathway. All these mechanisms may stem ultimately from

overproduction of superoxide by mitochondria, which metabolize excess glucose.

- The polyol pathway, whose rate-limiting enzyme is aldose reductase, reduces glucose and several other sugars (e.g. glucose to sorbitol). The pathway operates in tissues that express aldose reductase (e.g. lens, retina, endothelium), particularly during hyperglycaemia. Cellular damage may result from enhanced production of glycating sugars (e.g. methylglyoxal) and thus AGE formation, and/or depletion of reduced glutathione (a scavenger of reactive oxygen species, ROSs), resulting in oxidative damage.

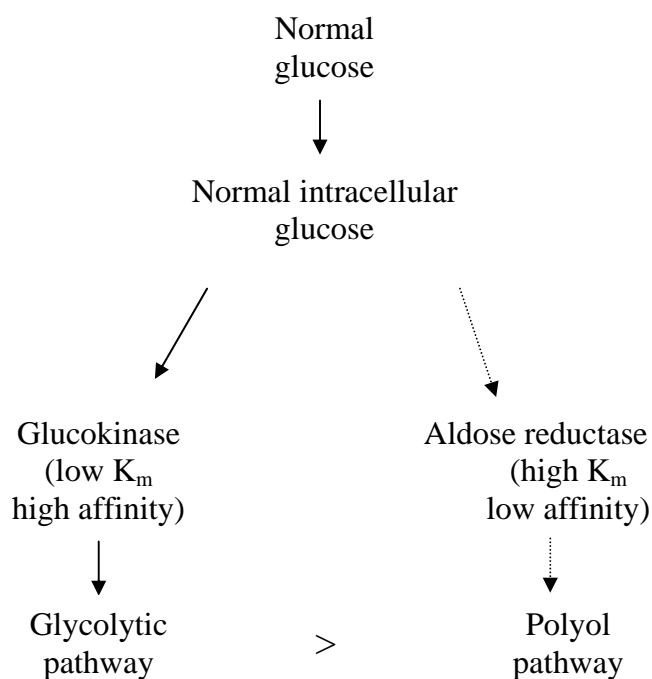

Fig 1 a: The Polyol pathway

The pathway is normally inactive, but becomes active when intracellular glucose levels rise.



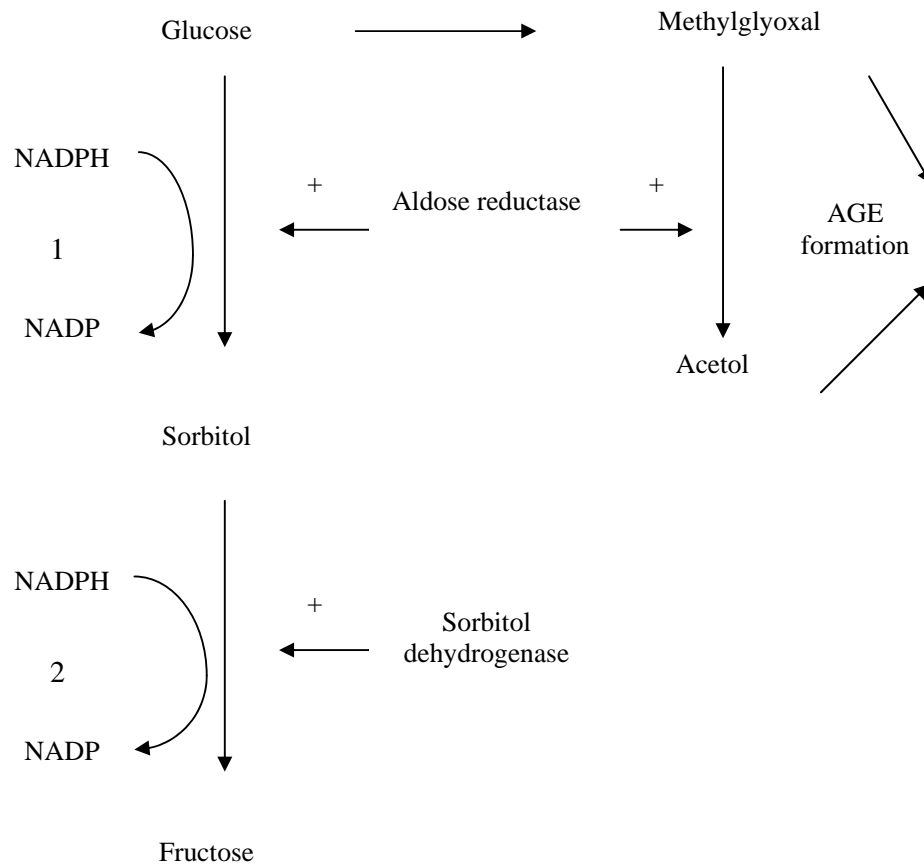

1. ↓ NADPH causes
 - Reduced glutathione depletion
 - Oxidative damage
2. ↑ NADH / NAD⁺ causes
 - Increase Triose phosphates (AGE formation)
 - PKC activation

Fig. 1 b: Polyol Pathway

Consequences of increased glucose flux through polyol pathway include the generation of powerful glycating sugars (methylglyoxal, acetol and triose phosphates), enhanced oxidative damage and protein kinase C (PKC) activation.

- AGEs are the irreversible products of proteins that react with glycating sugars such as 3 - deoxy glucosone, methylglyoxal and the relatively weak glucose. Covalent cross-linking and other changes damage structural proteins (e.g. collagen) and extracellular matrix components, while circulating AGE - modified proteins bind to specific receptors for advanced glycation endproducts (RAGEs) on macrophages and endothelial cells. Macrophages release proinflammatory cytokines, while endothelial cells express procoagulant and adhesion proteins that favour thrombosis and ultimately atheroma formation; endothelial expression of vascular endothelium-derived growth factor (VEGF) also increases vascular permeability.

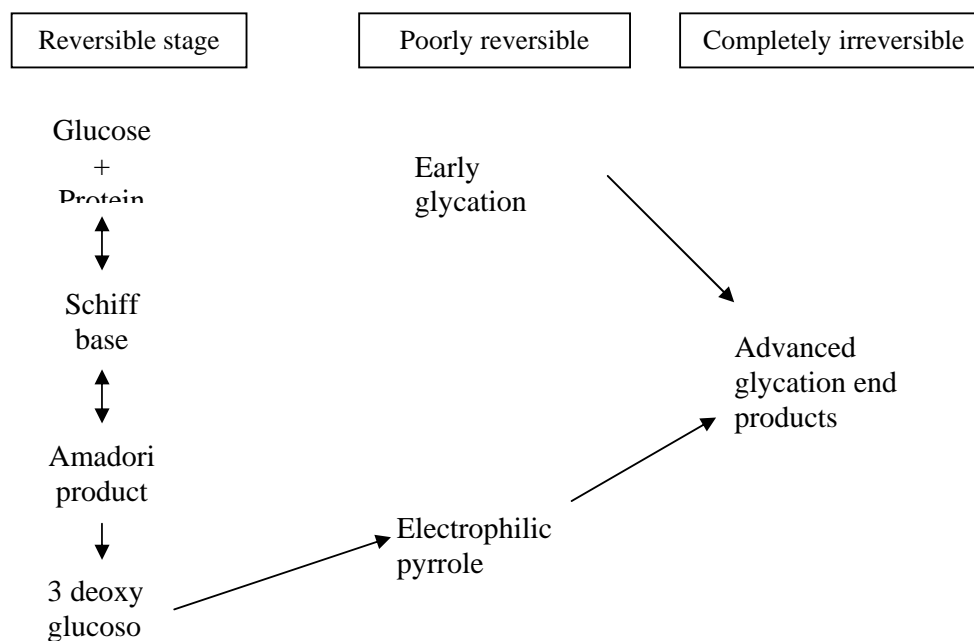

Fig. 2:

Formation of reversible, early, non-enzymatic glycation products and of irreversible advanced glycation end products (AGEs). Through a complex series of chemical reactions, Amadori products can form families of imidazole based and pyrrole - based glucose derived cross - links.

PKC isoforms (especially β and δ) are activated by diacylglycerol (DAG), synthesized de-novo from increased intracellular glucose. This may decrease tissue blood flow (by inhibiting production of the potent vasodilator, nitric oxide) and enhance vascular permeability via increased VEGF expression. Induction of plasminogen activator inhibitor - 1 (PAI - 1) expression may favour thrombosis.

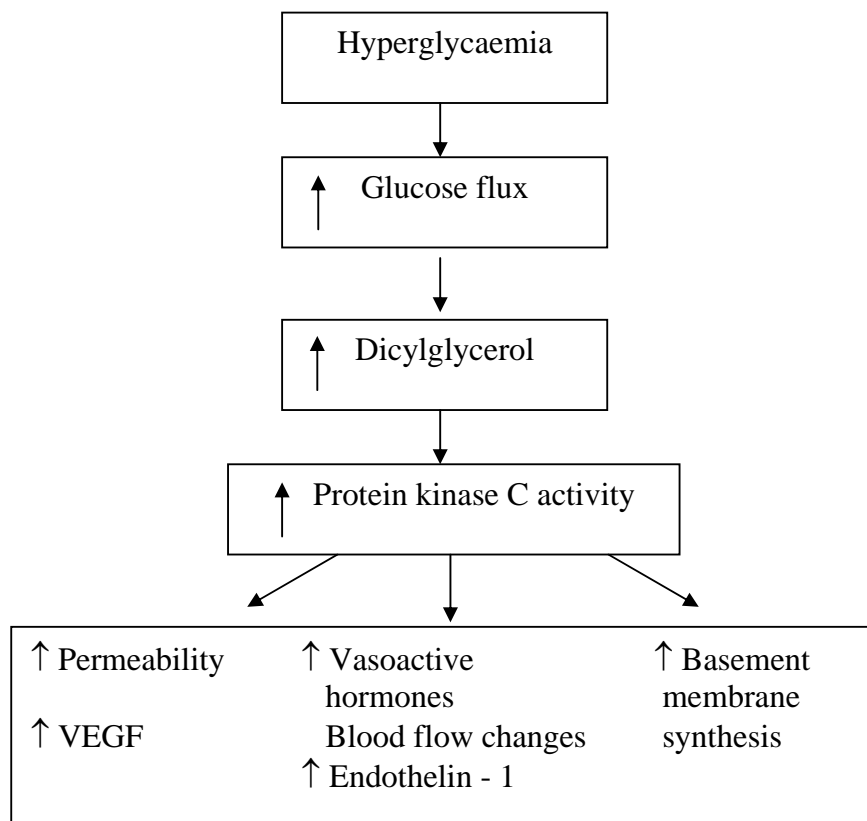

Fig. 3

Activation of protein kinase - C by de-novo synthesis of diacylglycerol, following increased glucose utilization.

- High intracellular glucose levels result in increased production of glucosamine, which by leading to glycation of transcription factors (forming their O - Glc Nacylated derivatives) may enhance transcription of specific genes including PAI - 1 and transforming growth factor β_1 (TGF- β_1).

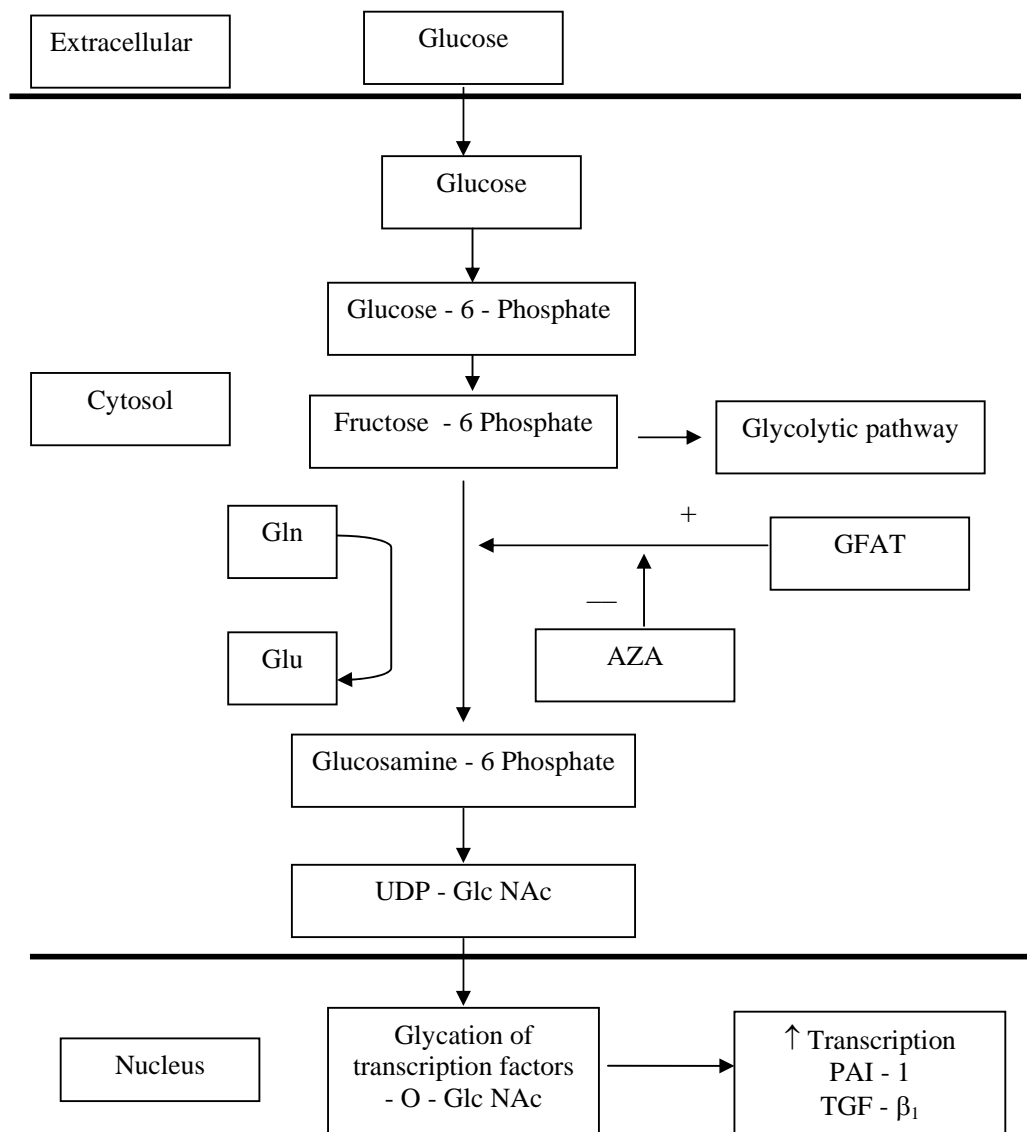

Fig. 4 The Glucosamine pathway

Glucosamine - 6 phosphate, generated from fructose - 6 phosphate and glutamine (Gln), is converted to UDP - N acetyl glucosamine, which can glycate transcription factors and thus enhance transcription of genes including PAI - 1 and TGF β_1 . Glutamine: fructose - 6 phosphate amidotransferase (GFAT), the rate - limiting enzyme is inhibited by azaserine (AZA).

- Excess mitochondrial production of the ROS, superoxide, may cause all the above abnormalities. Superoxide production via the tricarboxylic acid (TCA) cycle is increased by hyperglycaemia; consequences include stimulation of aldose reductase activity, enhanced formation of methylglyoxal and thus AGE, increased DAG synthesis and PKC activation, and hexosamine pathway overactivity.

OCULAR MANIFESTATIONS OF DIABETES MELLITUS

S.No.	STRUCTURE	MANIFESTATIONS
EXTRAOCULAR		
1.	LIDS	Ptosis, Xanthelasma chronic blepharitis Recurrent sty & chalazion
2.	EXTRAOCULAR MUSCLES	Mononeuropathy
3.	LACRIMAL APPARATUS	Decreased tear secretion, increased tear glucose levels
4.	ORBIT	Orbitorhinomucormycosis
OCULAR		
1.	CORNEA	Corneal hypoaesthesia, Recurrent erosions, corneal abrasions, punctate keratopathy, neurotrophic keratitis
2.	IRIS AND PUPIL	Rubeosis iridis, small pupil, neovascular glaucoma
3.	ANGLE STRUCTURES	Open angle glaucoma, secondary glaucoma
4.	LENS	Fluctuating myopia, snowflake cataract, senile cataract
5.	VITREOUS	Posterior vitreous detachment, Asteroid bodies
6.	RETINA	Diabetic Retinopathy, Lipaemia Retinalis, Decreased contrast sensitivity and colour vision
7.	OPTIC NERVE	Anterior ischaemic optic neuropathy, optic atrophy

These are the associated findings in diabetes. We can look for them, so that they aid in clinical diagnosis of ocular motor nerve palsies.

OCULOMOTOR NERVE

ANATOMY

The third cranial nerve is entirely motor in function. It supplies all the extraocular muscles of the eyeball except the lateral rectus and superior oblique. It also supplies the intraocular muscles namely the sphincter pupillae and the ciliary muscles.

FUNCTIONAL COMPONENTS

1. **SOMATIC EFFERENT** - concerned with movements of the eyeball.
2. **GENERAL VISCERAL EFFERENT** (parasympathetic) - for accommodation and contraction of the pupil.
3. **GENERAL SOMATIC AFFERENT** - for carrying proprioceptive impulses from the muscles supplied by the third nerve.

THE OCULOMOTOR NUCLEAR COMPLEX

LOCATION

It is situated in the midbrain at the level of the superior colliculus in the ventromedial part of the central gray matter that surrounds the cerebral aqueduct.

It is a longitudinal column, 10 mm long extending above from the floor of the third ventricle and below it is related to the nucleus of the fourth nerve. There are two motor nuclei.

1. Main motor nucleus of large multipolar neurons
2. Accessory Edinger Westphal nucleus of small multipolar neurons.

The main motor nucleus has the following subnuclei:

1. DORSOLATERAL NUCLEUS - supplies ipsilateral inferior rectus
2. INTERMEDIATE NUCLEUS - supplies ipsilateral inferior oblique

3. VENTROMEDIAL NUCLEUS - supplies ipsilateral medial rectus
4. PARAMEDIAL NUCLEUS - supplies contralateral superior rectus
5. CAUDAL CENTRAL NUCLEUS - supplies bilateral levator palpebrae superioris.

The Edinger Westphal nucleus lies posterior to the main oculomotor nuclear mass. It consists of a median and two lateral parts. It gives rise to preganglionic parasympathetic fibres.

CONNECTIONS OF THE NUCLEUS

1. Cerebral cortex
 - motor cortex of both sides through the corticonuclear tracts.
 - Visual cortex through the superior colliculus.
 - frontal eye field
2. Nuclei of 4th, 6th and 8th cranial nerves through the medial longitudinal fasciculus.
3. Pretectal nucleus of both sides

4. Vertical and torsional gaze centres
5. Cerebellum through the vestibular nuclei.

COURSE AND DISTRIBUTION

It can be divided into four parts

1. The fascicular part
2. The basilar part
3. The intracavernous part
4. The intraorbital part

THE FASCICULAR PART

It consist of efferent fibres that pass from the third nerve nucleus through the red nucleus and the medial and a small lateral root, which unite to form a flattened nerve, which then gets twisted bringing the inferior fibres superiorly and vice versa. Thus the nerve becomes a rounded cord. The nerve then passes between the posterior cerebral and superior cerebellar arteries. Then it runs forward in the interpeduncular cistern (running lateral and parallel to the posterior communicating artery) to reach the cavernous sinus.

THE INTRACAVERNOUS PART

The nerve enters the cavernous sinus by piercing the posterior part of its roof on the lateral side of the posterior clinoid process. It then descends on the lateral wall of the sinus, where it lies above the trochlear nerve. In the anterior part of the cavernous sinus, the nerve divides into superior and inferior divisions which enter the orbit through the middle part of the superior orbital fissure within the annulus of Zinn.

THE INTRAORBITAL PART

In the orbit the smaller superior division ascends on the lateral side of the optic nerve and supplies the superior rectus and levator palpebrae superioris. The larger inferior division divides into three branches.

- i. Nerve to medial rectus passes inferior to the optic nerve.
- ii. Nerve to inferior oblique (longest of the three branches) passes in between the inferior rectus and lateral rectus and supplies the oblique from its posterior border. It gives off the motor root to the ciliary ganglion.
- iii. Nerve to inferior rectus passes and enters the muscle on its upper aspect.

THE FEATURES OF THIRD NERVE PALSY

It may be complete or incomplete and it may be congenital or acquired.

1. Ptosis - due to paralysis of LPS.
2. Deviation - eyeball is turned down, out and slightly intorted due to unopposed action of the lateral rectus and the superior oblique.
3. Ocular movements - restriction of the following movements.
 - i. Adduction - due to paralysis of medial rectus.
 - ii. Elevation - due to paralysis of superior rectus and inferior oblique.
 - iii. Depression - due to paralysis of inferior rectus
 - iv. Extortion - due to paralysis of inferior rectus and inferior oblique.
4. Pupil - is fixed and dilated due to paralysis of sphincter pupillae.

5. Accommodation - completely lost due to paralysis of ciliary muscle.
6. Crossed diplopia - appears on manually raising the eyelid, which occurs due to paralytic divergent squint.
7. Head posture - if the pupillary area is uncovered the head takes a posture consistent with the directions of actions of paralysed muscle i.e. head is turned to the opposite side, tilted towards the same side and chin is slightly raised.

PUPIL SPARING ISOLATED III NERVE PARESIS

The pupillomotor fibres of the III nerve travel in the outer layers of the nerve and are therefore closer to the nutrient blood supply enveloping the nerve. The outer fibres are supplied by the pial plexus whereas the inner fibres are supplied by the vasa nervosum.

So this explains why the diabetics (where the vasa nervosum are affected) have pupillary sparing in 80% and similarly in any ischaemic vascular etiology. In contradiction when compressive lesions involve the III nerve the superficial fibres are affected resulting in pupillary involvement in 90%.

Most patients with ischaemic III nerve paresis demonstrate improvement in motility measurements within one month or may have complete recovery by 3 months (maximum : 6 months).

Cranial imaging like MR scanning – MRI, MRA, Four vessel angiography and Lumbar puncture are recommended if:

- i. The pupil is involved i.e. dilates or becomes dilated in the initial 5 – 7 days after onset.
- ii. No significant improvement in 3 months.
- iii. The patient develops signs of aberrant regeneration of III nerve.
- iv. Other neurologic findings develop.

ABERRANT REGENERATION OF III NERVE

This is seen after trauma and tumour compression of the III nerve, but never after an ischaemic III nerve paresis. If the patient is followed with a presumed diagnosis of ischaemic III nerve palsy and then develops signs of aberrant regeneration, then MR scanning and cerebral angiography are indicated.

TROCHLEAR NERVE

The trochlear nerve is entirely motor in function and supplies only the superior oblique muscle of the eyeball.

PECULIARITIES

- The only cranial nerve to arise from the dorsal aspect of the brain.
- The only cranial nerve to cross completely to the other side i.e. the trochlear nerve arises from the contralateral nucleus.
- The longest and thinnest of all cranial nerves.

FUNCTIONAL COMPONENTS

1. SOMATIC EFFERENT – concerned with the primary, secondary and tertiary actions of superior oblique.
2. GENERAL SOMATIC AFFERENT – carries proprioceptive impulses from the superior oblique. The impulses are relayed to the mesencephalic nucleus of the trigeminal nerve.

NUCLEUS

Situated in the ventromedial part of the central gray matter of the midbrain at the level of inferior colliculus. It is continuous with the III nerve nuclear complex. It belongs to the somatic efferent column of nuclei.

CONNECTIONS OF THE NUCLEUS

1. Cerebral cortex
 - i. Motor cortex – of both sides through the corticonuclear tracts.
 - ii. Visual cortex – through the superior colliculus
 - iii. Frontal eye fields.
2. Nuclei of 3rd, 6th and 8th cranial nerves through the medial longitudinal bundle.
3. Superior colliculi through the descending predorsal bundle.
4. Vertical and torsional gaze centres.
5. Cerebellum through the vestibular nuclei.

COURSE AND DISTRIBUTION

It is divided into

- i. The fascicular part
- ii. The precavernous part
- iii. The intracavernous part
- iv. The intraorbital part

THE FASCICULAR PART

It consists of efferent fibres which after leaving the nucleus, pass posteriorly around the aqueduct in the central gray matter and decussate completely in the anterior medullary velum.

THE PRECAVERNOUS PART

The trochlear nerve trunk emerges from the superior medullary velum just below the inferior colliculus on the dorsal aspect of midbrain. It then winds round the superior cerebellar peduncle and the cerebral peduncle just above the pons. It runs beneath the free edge of the tentorium, and like the III nerve passes between the posterior cerebral and superior cerebellar arteries to appear ventrally lateral to cerebral

peduncle. It then pierces the dura on the posterior corner of the roof of the cavernous sinus to enter into it.

THE INTRACAVERNOUS PART

In the cavernous sinus, the nerve runs forwards in its lateral wall lying below the III nerve and above the first division of the fifth cranial nerve. In the anterior part of the cavernous sinus, it rises, crosses over the III nerve and leaves the sinus to pass through the lateral part of the superior orbital fissure (where it passes superolateral to the annulus of Zinn and medial to the frontal nerve).

THE INTRAORBITAL PART

After entering through the lateral part of the superior orbital fissure, the nerve passes medially above the origin of the LPS and ends by supplying the superior oblique on its orbital surface.

The number of fibres in the intraorbital part of the trochlear nerve are greater than its intracranial part. These extra fibres carrying the proprioceptive impulses from the superior oblique leave the trochlear nerve to join the ophthalmic division of fifth nerve in the cavernous sinus.

FEATURES OF IV NERVE PALSY

1. Hyperdeviation due to weakness of superior oblique. This becomes more obvious when the head is tilted towards ipsilateral shoulder (Park Bielchowsky head tilt test).
2. Ocular movements – depression is limited in adduction. Intorsion is also limited.
3. Diplopia – vertical diplopia occurs on looking down.
4. Abnormal head posture – To avoid diplopia head adopts a posture such that the action of superior oblique is less needed i.e. face is slightly turned to opposite side, chin is depressed and head is tilted towards the opposite side.

PARK-BIELCHOWSKY'S THREE STEP TEST

The medial and lateral rectus muscles do not have a vertical action. Therefore hypertropia of parietic etiology is due to weakness of one or more of the following vertically acting muscles. If the hypertropia is due to weakness of only one of these eight muscles, answering the following three questions identifies the parietic muscle.

1. First step – which is the higher eye?
 - a) If the patient has a right hypertropia then the weak muscle is either a depressor of the right eye (right inferior rectus / right superior oblique) or an elevator of the left eye (left superior rectus / left inferior oblique).
 - b) If the patient has left hypertropia then the weak muscle is either an elevator of the right eye (right superior rectus / right inferior oblique) or depressor of the left eye (left inferior rectus are left superior oblique).
2. Second step – hypertropia worse on right or left gaze?
 - The vertical rectus muscles (superior and inferior recti) have their greatest vertical action (and least torsional action) when the eye is abducted. The oblique muscles (superior and inferior obliques) have their greatest vertical action (and least torsional action) when the eye is adducted.

So in each case.

 - i. Right hypertropia worse on right gaze (right inferior rectus / left inferior oblique).

- ii. Right hypertropia on left gaze (right superior oblique / left superior rectus).
 - iii. Left hypertropia worse on right gaze (left superior oblique / right superior rectus).
 - iv. Left hypertropia worse on left gaze (right inferior oblique / left inferior rectus).
3. Third step – Is the hypertropia worse on head tilt to right or left?
- a. The superior muscles (superior rectus and superior oblique) intort the eye; the inferior muscles (inferior rectus and inferior oblique) extort the eye.
 - b. When the head is tilted to the right, right eye will be intorted by the contraction of the right superior rectus and right superior oblique; these two muscles work together in effecting the intorsion and neutralize each other's vertical action (right superior rectus is an elevator and right superior oblique is a depressor).
 - c. If one of these muscles is the paretic muscle responsible for the hypertropia, then the vertical action will not be neutralized and the hypertropia will be worse on tilting the head to the right shoulder.

ABDUCENT NERVE

It is an entirely motor nerve that supplies the lateral rectus muscles of the eyeball.

FUNCTIONAL COMPONENTS

- i. **SOMATIC EFFERENT** – for lateral movement of the eye.
- ii. **GENERAL SOMATIC AFFERENT** for proprioceptive impulses from the lateral rectus muscle. These impulses ultimately reach the mesencephalic nucleus of the trigeminal nerve.

NUCLEUS

Situated in the lower part of pons, close to the midline beneath the floor of the IV ventricle. It is closely related to the fasciculus of the facial nerve. It consists of two types of multipolar cells-large and small. The large multipolar cells give rise to fibres of the abducent nerve, while the fibres of the small multipolar cells relay in the oculomotor nucleus via the medial longitudinal fasciculus. The small multipolar cells are believed to form the paraabducent nucleus. Since the abducent nucleus belongs to the group of somatic efferent nuclei, it lies in line with the nuclei of IV and III nerves above and the hypoglossal nucleus below.

CONNECTIONS OF THE NUCLEUS

1. Cerebral cortex
 - i. Motor cortex (precentral gyrus) through the afferent corticonuclear fibres from both cerebral hemispheres.
 - ii. Visual cortex, through the superior colliculus.
 - iii. Frontal eye fields
2. Nuclei of III, IV and VIII cranial nerves through the medial longitudinal bundle.
3. Pretectal nucleus of both sides.
4. Horizontal gaze centre through the medial longitudinal bundle.
5. Cerebellum through vestibular nuclei.

COURSE AND DISTRIBUTION

It is divided into

- i. The fascicular part
- ii. The basilar part

- iii. The intracavernous part and
- iv. The intraorbital part.

THE FASCICULAR PART

It consists of efferent fibres which start from the nucleus, pass forward traversing the medial lemniscus and the pyramidal tract. These then emerge by 7-8 rootlets from the junction of pons and medulla just lateral to the pyramidal prominence of medulla. The rootlets join to form one nerve, at varying distances from the origin.

THE BASILAR PART

The nerve then runs forwards, upwards and slightly laterally through the cisterna pontis between the pons and the clivus. The nerve then runs upwards on the back of petrous temporal bone near its apex. At the sharp upper border of the petrous bone, the nerve bends forward at right angles under the petrosphenoidal ligament through the Dorello's canal and enters the cavernous sinus by piercing its posterior wall at a point lateral to the dorsum sellae and superior to the apex of petrous temporal bone.

THE INTRACAVERNOUS PART

In the cavernous sinus, the nerve runs horizontally forward, occupying a position below and lateral to the internal carotid artery. The internal carotid artery is surrounded by the sympathetic plexus. The nerve then leaves the cavernous sinus to enter the orbit through the middle part of the superior orbital fissure through the annulus of Zinn. In the superior orbital fissure, the abducent nerve lies inferolateral to the oculomotor and nasociliary nerves.

THE INTRAORBITAL PART

In the orbit the nerve runs forwards and enters the ocular surface of the lateral rectus muscle just behind its middle portion after dividing into three or four branches.

CLINICAL FEATURES OF SIXTH NERVE PALSY

1. Deviation – In the primary position, the eyeball is convergent due to unopposed action of the medial rectus muscle.
2. Ocular movements – Abduction is restricted.
3. Diplopia – Uncrossed horizontal diplopia occurs, worse towards the action of the paralysed muscle.
4. Head posture – The face is turned towards the action of the paralysed muscle to minimize diplopia.

FEATURES OF OCULAR MOTOR NERVE PALSIES IN DIABETES

- III nerve commonly affected
- More common in elderly
- Pupillary sparing

Because the peripherally situated pupillary fibres supplied by the pial plexus are spared whereas the centrally located fibres supplied by vasa nervorum are affected.

- Usually recover spontaneously and completely in months.
- Can manifest as multiple episodes of transient ophthalmoplegia affecting different muscles of either one or both eyes.
- Ocular motor nerve palsies in diabetes can be painless or painful

DIFFERENTIAL DIAGNOSIS OF PAIN LESS OPHTHALMOPLEGIA

Diabetes

Hypertension

Atherosclerosis

Weber's syndrome

Tumours of orbit

DIFFERENTIAL DIAGNOSIS OF PAINFUL OPHTHALMOPLEGIA

Cavernous sinus thrombosis

Tolosa Hunt syndrome

Mucormyosis

Nasopharyngeal carcinoma

Herpes Zoster

Lymphoma

TREATMENT OF OCULAR MOTOR NERVE PALSIES

Management of Diabetes mellitus mainly consists of

1. Life style modification
2. Tight glycemic control with insulin

Follow up of cases of ocular motor nerve palsy that do not need urgent management, like the posterior communicating artery aneurysm must be at 6 weekly intervals till 6 months or till two consecutive 6 weeks follow-ups reveal no change in motility. Every time diplopia charting, Hess charting, recording of deviations in nine gazes is done. During the meantime, patient is greatly disturbed by diplopia. So some nonsurgical modalities are practiced for symptomatic relief. If no resolution occurs after about 8-12 months then surgery is considered.

1. Prisms - are helpful in providing binocular vision as well as reducing the chances of development of contracture, but are useful only in small angle squints. Fresnel prisms are also used.

2. Botulinum toxin – the ipsilateral antagonist is paralysed by chemodenervation. The effect lasts for about 2-3 months. If necessary the injection can be repeated.
3. Occlusive prisms or opaque contact lens.
4. Surgery – mainly to weaken the antagonist, usually ipsilateral and sometimes also the contralateral antagonist, in addition to strengthening the paralysed muscle. The amount of recession resection varies depending upon which eye habitually fixates (secondary deviation or primary deviation needs to be corrected). Another principle is to restrain the contralateral antagonist by performing retroequatorial myopexy.

In the case of III nerve, the aim is to achieve diplopia free ocular position in primary position and downgaze. The latter should never be compromised for the upgaze. Anyway it is difficult because the III nerve supplies most of the extraocular muscles except two. Moreover aberrant regenerations alter the clinical picture. Each case has to be considered on an individual basis.

In the case of IV nerve, either strengthening of superior oblique or weakening of ipsilateral inferior oblique or contralateral inferior rectus

is done. The results of surgery for both congenital and acquired IV nerve palsy is excellent.

AIM OF THE STUDY

1. To study the ocular motor nerve palsy pattern due to Diabetes Mellitus
2. To study the relationship of glycaemic control in ocular motor nerve palsies.
3. To study the association of diabetic retinopathy and nephropathy in case of ocular motor nerve palsies.
4. To study the recovery pattern.

MATERIALS AND METHODS

The cases studied, included those patients with neurogenic ocular motor nerve palsies who presented to the Regional Institute of Ophthalmology and Govt. Ophthalmic Hospital. All age groups and both sexes were included.

A complete ophthalmological workup was done.

INCLUSION CRITERIA

1. All infranuclear ocular motor nerve palsies with DM

EXCLUSION CRITERIA

All supranuclear, nuclear nerve palsies, myogenic and restrictive neuropathies. Associated combined condition like heart disease, were excluded.

REGISTRATION

Name

Age

Sex

Occupation

Address

HISTORY OF PRESENT ILLNESS

The common complaints were:

- a. Double vision-whether uniocular/binocular, constant/intermittent, fluctuating or not, more for near or distance, whether images were horizontally or vertically separated, whether it is increased on any particular direction, onset and progress.
- b. Pain-headache/preiorbital pain, location, nature, any radiation, aggravating and relieving factors, any association with nausea/vomiting.
- c. Drooping of lids – unilateral/bilateral, total / partial
- d. Defective vision – apart from double vision, any blurring or inability to see due to drooping of lid.
- e. Deviation of eyeball-right/left, eye, duration
- f. Abnormal head posture
- g. Vertigo (sensation of rotation of self/surroundings)

Details of the progress from onset, the treatment undergone to the present state is noted. Any other significant medical/surgical history is also recorded.

PAST HISTORY

H/o diabetes, hypertension, tuberculosis, syphilis, AIDS, malignancy in the present or past.

H/o migraine or neurologic disease

H/o xantheams and vaccination

PERSONAL HISTORY

Diabetes, smoking, alcoholism etc.

GENERAL EXAMINATION

General vital data like pulse, blood pressure, peripheral pulses are noted. Also gives an idea of the health status of the patients.

OCULAR EXAMINATION

- Head posture, facial symmetry are noted.
- Any deviation of eyeball is recorded. Under slit lamp, details of the anterior segment from the lids to the lens are noted.
- Extraocular movements are noted down-both ductions and versions. While looking for EOM, the aberrant innervation patterns are also looked for.
- Pupil size, reaction, any anisocoria is noted.
- A dilated fundus examination and refraction is done. Ptosis and proptosis if present are evaluated.
- Diplopia charting – is done in a dark room. Patient is asked to wear goggles with red in front of the right eye and green before the left eye. A torch light with a stenopaeic slit is used. The patient is asked to look at the torch held 120 cm away and then the torch is moved to various positions. The patient is asked to describe the position of the images. The false image is usually the fainter and farther one. Any tilt of the image and variation in the distance between images at various position is asked for.

- If a superior oblique palsy is suspected, Parks Bielchowsky's 3 step head tilt test is done.
- A forced duction test is performed in doubtful cases to rule out restrictive etiology.
- Tensilon test is performed in some cases to rule out myasthenia gravis.

NEUROLOGIC EXAMINATION

Examination of other cranial nerves

Motor, sensory, cerebellar symptoms and signs.

EXAMINATION OF THYROID

Any neck swelling is looked for

EXAMINATION OF SPINE & BACK

To look for congenital anomalies and neurocutaneous markers.

EXAMINATION OF ENT STRUCTURE

INVESTIGATIONS

Both right and left eye (for all cases)

1. Vision
 - a. Uncorrected (Using Snellen's charts at 6 metres)
 - b. Best corrected
2. Intraocular pressure—with applanation tonometer after topical anaesthesia
3. Detailed slit lamp examination

Lid

Conjunctiva

Cornea

Iris

Pupil

Anterior Chamber

Lens/Pseudophakia/Aphakia

4. Fundus examination-any abnormalities, diabetic retinopathy etc.
5. Diplopia charting
6. Park 3 step test
7. Measurement of deviation-primary & secondary deviation, cover uncover test in various gaze positions, for near and distance as well.
8. Hess charting
9. Exophthalmometry
10. Visual field examination

BLOOD TEST : (For all cases)

Total count

Differential count

Erythrocyte sedimentation rate

Blood sugar – Fasting

Postprandial

In doubtful cases, Glucose tolerance test/Hb A1c

Mantoux intradermal test

Serum cholesterol

Blood VDRL

Rheumatoid factor

RADIOLOGY (in indicated cases)

X ray orbit – fractures/erosions

X ray skull

X ray orbit – fractures/erosion

X ray skull

X ray chest – tuberculosis

X ray PNS – (paranasal sinuses) – mucococle, antral growth, sinusitis, orbit floor fractures.

ORBITAL USG – (in indicated cases)

NEURO IMAGING: (in indicated cases)

CT

MRI

MRA

Cerebral angiography

Specialist opinion (in indicated cases)

Diabetologist

Otorhinolaryngologist

Neurophysician/Neurosurgeon

Radiologist

FOLLOW UP

Recording of patient's complaints-whether stable/improving
worsening.

- Vision
- Pupil assessment
- Extraocular movements

- Diplopia charting
- Fundus
- Examining for signs of pupillary involvement or aberrant regeneration in cases of III N palsy
- Investigations

Blood sugar FBS

PPBS

Hb A1c

BP

Imaging studies, if necessary.

RESULTS

51 cases of diabetic ocular motor nerve palsies were examined.

A prospective study was conducted.

1. AGE DISTRIBUTION

The following table shows the age distribution in the various ocular motor nerves affected due to diabetes.

TABLE – I

Age group	III Nerve	IV Nerve	VI Nerve	Multiple Nerves	Total
21-30	0	0	1	0	1
31-40	1	0	3	0	4
41-50	1	0	7	1	9
51-60	12	0	17	0	29
61-70	4	0	4	0	8
					51

In the study of 51 patients, the patients affected with sixth nerve palsy were maximal (62.74%) followed by III nerve palsy (35.29%) and the least in frequency were multiple ocular motor nerve palsy (1.96%). There were no patient with fourth nerve involvement.

Regarding the age distribution, considering all the nerve palsies in total, the maximum number of patients belonged to 51-60 years age group (56.86%) followed in frequency by 41-50 years age group with 17.6% of patients, 61-70 years age group with 15.68% patients and 31-40 years age group with 7.84% patients. The least number was seen in the age group of 20-30 years (1.96%).

Considering each nerve palsy, with regard to third nerve, the maximum number was in the age group of 51-60 years (23.52%) and followed in frequency by the age group of 61-70 years (7.84%).

With regard to sixth nerve palsy the maximum number was in the age group of 51-60 years. (33.33%) followed by 41-50 years age group (13.7%).

Multiple cranial ocular motor nerves were affected in one patients of the age group 41-50 years.

2. SEX DISTRIBUTION

TABLE - II

Nerve	Male	Female	Total
III	7	11	18
IV	21	11	32
Multiple	1	0	1
Total	29	22	51

In the study there was a slight gender difference, with males out numbering females – 56.8% males against 43.13% females. The incidence of III nerve palsy was higher in the females (21.56%) compared to males (13.7%). With regard to VI nerve palsy, the incidence was higher among males (41.17%) compared to female (21.56%). The patient with multiple nerve palsy was a male patients. The ratio of III nerve to VI nerve involvement among males was 1:3 where as in female it was 1:1.

3. LATERALITY

TABLE - III

Nerve	Right	Left
III	7	11
VI	13	19
Multiple	0	1
Total	20	31

Left eye involvement was common, with 31 out of 51 patients presenting with left side nerve palsy (60.70%). 19 patients of sixth nerve palsy and 11 patient with third nerve palsy were left sided. Multiple cranial nerve palsy patients was affected in the left side. Laterality difference was not statistically significant.

4. GLYCAEMIC CONTROL AND MICROVASCULAR COMPLICATIONS IN III NERVE PALSY

TABLE - IV

HbA1c%	III Nerve	Urine – Alb	Retinopathy
<6	1	0	1
6.1 – 8.0	8	0	2
8.1 – 10.0	8	2	5
> 10	1	1	1

In this study at the time of presentation of the patient to our hospital the glycaemic control was assessed by glycosylated haemoglobin levels. The table shows the incidence of nerve palsy along with the microvascular complications as assessed by urine macro albuminuria for diabetic nephropathy and the retinopathy status assessed by fundus examination. The glycosylated haemoglobin level gives the glycaemic status of the patient during the last three months.

It was observed that, with regard to III nerve palsy with HbA_{1C} less than 6, one patient developed retinopathy. In the group of 8 patients with HbA_{1C} 6.1-8.0 two had retinopathy (25%). With HbA_{1c} between 8.1-10, 5 of 8 patients had retinopathy (62.5%) where as 2 had nephropathy (25%) Only one patient had HbA_{1C} > 10 and had both nephropathy and retinopathy (100%).

5. GLYCAEMIC CONTROL AND MICROVASCULAR COMPLICATIONS IN VI NERVE PALSY

TABLE - V

HbA1c%	VI Nerve	Urine – Alb	Retinopathy
<6	1	0	0
6.1 – 8.0	19	3	6
8.1 – 10.0	7	0	3
> 10	1	1	1

With regard to VI nerve palsy, patients with HbA_{1C} less than six showed no nephropathy or retinopathy. In the group of 19 patients with HbA_{1C} between 6.1-8.0, six patient had retinopathy (31.57%), and 3 patients had nephropathy (15.78%).

7 patients had HbA_{1C} between 8.1-10.0 and of these 3 had retinopathy (42.85%) and none had nephropathy. Only one patient presented with HbA_{1C} of more than 10.0%, and had nephropathy (100%) and retinopathy (100%) both.

One patient with multiple palsy i.e. III & VI nerve involvement had HbA_{1C} of 9% and showed presence of both retinopathy and nephropathy.

6. RECOVERY PATTERN

TABLE - VI

Recovery	III	VI	Multiple	Total
Full	10	20	0	30
Partial	3	7	1	11
No Recovery	1	2	0	3
Lost follow up	4	3	0	7

The recovery pattern of the ocular motor nerve palsy due to Diabetes. Mellitus was varied. The recovery was noted when the patients came for follow up. Follow up was done at 2-3 weekly intervals for 3-4 months.

Few cases (ie. 7 patients) were lost to follow up during their reference to diabetology department and department of neuromedicine. So the recovery could not be documented in these patients. The recovery was noted in 4 months in most cases, which was almost complete in 6 months.

DISCUSSION

1. AGE

In this study 51 cases of Diabetes mellitus with ocular motor nerve palsies were examined. The widest range was associated with sixth nerve palsies in the present series. The majority of patients with either III nerve (23.52%) or VI nerve palsy (33.33%) belonged to 51-60 years age group. In a study of 22 cases of III nerve palsy by Jack. E Goldstein and David G. Cogan the average age was 62 years. The sixth nerve was the commonly affected nerve in this study. Whereas, in literature the third nerve palsy is the most commonly affected followed by the sixth and seventh nerve. And in the third nerve palsy the pupil is usually spared. Cause is thought to be vascular with a localized infarct involving the brain stem nuclei or the emerging nerve root. Older people are mainly affected.

2. SEX

In this study there was an overall slight gender difference with male preponderance 56.86% males compared to 43.13% females. Incidence of third nerve palsy was observed to be higher in females (21.56%) compared to males (13.7%) whereas incidence of sixth nerve

palsy was more among males (41.17%) compared to females (21.56%). The patient with multiple nerve palsy was a male patient. The ratio of III nerve to sixth nerve involvement among males was 1:3. Whereas in females it was 1:1.

In our series the male to female ratio for incidence of III nerve palsy was 1:1.57 and for sixth nerve palsy it was 1.9:1. Comparing with the study by Goldstein and Cogan for third nerve palsy where male to female ratio was 1:1.

3. LATERALITY

In the present series left eye involvement was found to be common (60.78%) 37.25% patients had sixth nerve palsy, 21.56% patients had third nerve palsy and 1.96% was multiple cranial nerve palsy. Bilaterality was not found in our series. The laterality does not seem to have a significance comparing with the study of Goldstein & Cogan where right & left eye were equally affected. There was a left eye preponderance in our study.

4. GLYCAEMIC CONTROL AND MICROVASCULAR COMPLICATIONS IN III NERVE PALSY

Glycosylated Haemoglobin was taken to assess the overall glycaemic control of the patient at the time of incidence of the specific cranial nerve palsy. There is a large body of evidence that Glycated Haemoglobin relates to integrated preceding glycaemic control. It is now recognised that Glycated Haemoglobin is the weighted measure of preceding glycaemia with recent events contributing more than distant ones.

Because of the link established by the DCCT and UKPDS between control as measured by HbA1c and microvascular complications, the magnitude of the HbA1c percentage can be regarded as a risk factor for the development of microangiopathy.

The American Diabetes Association recommends the goal of diabetes therapy should be an HbA1c of $< 7\%$.

In our study only one patient was seen with third nerve palsy with HbA1c of less than 6%. This implies overall good glycaemic control in the past three months but this patient had mild non proliferative diabetic

retinopathy which may be explained by the duration of diabetes being more than 12 years.

There were 8 patients with HbA1c between 6.1% to 8.0% of whom 25% had retinopathy and none had nephropathy. In the group with HbA1c between 8.1 to 10.%, there were 8 patients, of whom 62.5% had retinopathy and 25% had nephropathy.

Only one patient in this series had HbA1c of more than 10% and she had both nephropathy and retinopathy. This implies that the patients with poorer control indicated by higher HbA1c had higher incidence of microvascular complications like nephropathy and retinopathy but there was no correlation between HbA1c and ocular motor cranial nerve palsies.

5. GLYCAEMIC CONTROL AND MICROVASCULAR COMPLICATIONS IN VI NERVE PALSY

With regard to VI nerve only one patient had HbA1c less than 6% and had no evidence of retinopathy or nephropathy. This patient had diabetes for 2 years.

In the group with HbA1c between 6.1% to 8.0% there were 19 patients of whom retinopathy was found in 6 patients (31.8%) and 3 patients had nephropathy (15.78%).

When glycated haemoglobin was in the range of 8.1 to 10%, 7 patients had VI nerve palsy with 3 patients having retinopathy (42.85%) and none had nephropathy. The only patient with HbA1c of more than 10% had both nephropathy and retinopathy. The sole patient with multiple palsy had HbA1c level of 9% with both microvascular complication (i.e. retinopathy and nephropathy) This again went in for favour to imply that glyceamic control did not relate to ocular motor cranial nerve palsies.

6. RECOVERY PATTERN

30 patients (58.8%) showed full recovery of whom 10 had III nerve palsy (55.5%) and 20 had VI nerve palsy (62.5%).

Partial recovery in the series was seen in 21.5% patients of whom 3 suffered with III nerve palsy (16.6%) and 7 with VI nerve palsy (21.87%).

No recovery was seen in 5.88% of total patients of whom one belonged to III nerve palsy (5.55%) and 2 with VI nerve palsy (6.25%).

7 patients were lost to follow up. Patients who showed no recovery by the end of 6 months were further evaluated. In the series recovery pattern was found to be good with more than three fourth of the patients recovering fully or partially.

CONCLUSION

1. The diabetic ocular motor nerve palsies occur in a wide range of age but are more common in the age group of 51 - 60 years.
2. Overall males were affected more than females except in third nerve palsy which showed a slight female preponderance.
3. Left eye involvement was common but was of no significance.
4. Sixth nerve palsy was more common than third nerve palsy.
5. Fourth nerve involvement in diabetes mellitus is comparatively rare & no patients were detected with IV nerve palsy.
6. There was no significant correlation between the level of glycaemic control and incidence of ocular motor nerve palsy though retinopathy and nephropathy were seen to occur more with poorer glycaemic status.
7. More than three fourth of the patients had complete or partial recovery.
8. A careful history, general and complete ophthalmological workup with necessary basic investigations is enough to diagnose patients with diabetic ocular motor nerve palsies. Further evaluation and specialist opinion are necessary when there is deviation from the normal pattern of recovery.

BIBLIOGRAPHY

1. Ashburg AK, Aldedge H, Hershberg R, Ficher CM, Oculomotor palsy in diabetes mellitus a clinico – pathiologicl study. Brain 1970; 93 : 555 – 66.
2. Leslie RDG, Ellis C. clinical Course following diabetic ocular palsy. Post grad Med J 1978; 54 : 791 – 2.
3. Harley RD. Paralytic Strabismus in Children Etiologic incidence and management of the third, fourth and sixth nerve palsies. Ophthalmology 1980 ; 87 : 24 – 43.
4. Richards BW, Jones FR Jr, Younge BR, Causes and prognosis in 4,278 cases of paralysis of the oculomotor trochlear and abducens cranial nerves. AmJ Ophthalmol 1992 ; 113 : 489 – 496.
5. Rucker CW. Paralysis of the third, fourth and sixth cranial nerves. Am I Ophthalmol 1958 ; 46 : 787 – 794.
6. Rucker CW. The causes of Paralysis of the third, fourth and sixth cranial nerves. Am I Ophthalmol 1966 ; 61 : 1293 – 1298.

7. Rush JA, Younge BR. Paralysis of cranial nerves III, IV and VI causes and prognosis in 1000 cases. Arch Ophthalmol 1981 ; 99 : 76 – 79.
8. Siatkowski RM. Third, fourth and sixth nerve palsies In focal points: Clinical modules for Ophthalmologist 1996 ; 14 : 8.
9. Cox TA, Wurster JB, Godprey WA, Primary aberrant oculomotor regeneration due to intracranial aneurysm. Arch Neurol 1979 ; 36 : 570 – 571.
10. Schalz NJ, Sarino PJ, Corbett. JJ. Primary aberrant oculomotor regeneration. A sign of intracavernous meningioma Arch Neurol 1977 ; 34 : 29 – 32.
11. Hopf HC, Gutmann L. Diabetic 3rd nerve palsy : evidence for a mesen cephalic lesion. Neurology : 1990 ; 40 : 1041 – 1045.
12. Waite JH, Beethan WP. The visual mechanism in diabetes mellitus a comparative study of 2002 diabetic and 457 non diabetic for control N.England JMed 1935 ; 212 : 367 – 379, 429 – 443.

13. Zorrilla E, Kozak GP. Ophthalmoplegia in diabetes mellitus : Ann Intern Med 1967 ; 67 : 968 – 976.
14. Weber RB, Daroff RB, Mackay EA. Pathology of oculomotor nerve palsy in diabetics. Neurology 1970; 20: 835 – 838.
15. Jackson WPU. Ocular nerve palsy with severe headache in diabetics BMJ 1955; 408 – 409.
16. Waind APB. Ocular nerve palsy associated with severe headache BMJ 1956 ; 1 : 901 – 902.
17. Lincoff HA, Cogan DG. Unilateral headache and oculomotor paralysis not caused by aneurysm Arch ophthalmol 1957 ; 57 : 181 – 189.
18. King KP Paralysis of the extraocular muscles in diabetes. Arch Intern Med 1959 ; 104 : 318 – 322.
19. Eareekson VO Miller JM. Third nerve palsy with sparing of pupil in diabetes mellitus a subsequent identical lesion of the opposite eye. Arch Ophthalmol 1952 ; 47 : 607 – 610.

20. Green WR. Hackett ER, Schizinger N.S. Neuro Ophthalmologic evaluation of oculomotor nerve palsy paralysis Arch Ophthalmol 1964 ; 72 : 154 – 167.
21. John K. Davidson. Clinical Diabetes Mellitus: A Problem-oriented Approach. Diabetes.2000:626.
22. Jack L. Leahy, Clark NG, William T. Medical Management of Diabetes Mellitus. 2000:483.
23. Jonathan D. Trobe. Neuro-Ophthalmology 2007:11.
24. Aristidis Veves. Clinical Management of Diabetic Neuropathy.1998:172.
25. John Dale Ward, Yoshio Goto. Diabetic Neuropathy.1990:327.
26. Andersen H, Gries FA, Joseph C. Textbook of Diabetic Neuropathy.2002: 70.
27. Rafael E. Vargas Arenas, Oletta JF. Current Trends in Clinical Medicine: Selected Proceedings of the XIth: Manuel Velasco 2002:205.

28. Reddy P Siva, Reddy R Chandrasekar, Satapathy M. Aetiological study of the third, fourth and sixth cranial nerve paralysis . Indian J of Ophthalmol, 1972: 20.
29. Aetiological patterns of ocular motor nerve palsies 56% Menon Vimala, Singh Jagmohan, Prakash Prem Indian Journal of Ophthalmology, Year 1984, Volume 32, Issue 5.
30. Misra Usha Kant, Kalita Jayantee, Nair Pradeep P. Diagnostic approach to peripheral neuropathy. Annals of Indian Academy of Neurology.2008: 11: 2.
31. Jack. E. Goldstein, David G. Gogan. Diabetic Opthalmoplegia. Am J of Ophthalmol: 1960; 592.
32. RamaV,VimalaJ,ChandrasekharM. Ophthalmoplegia. Ind J of Ophthalmol. 1980: 28: 1.
33. Greco D, Gambina F, Maggio F. Ophthalmoplegia in diabetes mellitus: a retrospective study. Acta Diabetol. 2008.
34. Sharpe JA, Wong AM, Fouladvand M. Ocular motor nerve palsies: implications for diagnosis and mechanisms of repair. Prog Brain Res. 2008;171:59-66.

35. Acaroglu G, Akinci A, Zilelioglu O. Retinopathy in patients with diabetic ophthalmoplegia. *Ophthalmologica*. 2008;222(4):225-8.
36. Bayrak AO et al. A case of bilateral simultaneous sixth cranial nerve palsies secondary to diabetes mellitus. *J Neuroophthalmol*. 2006.
37. Semiz S et al .Temporary multiple cranial nerve palsies in a patient with type 1 diabetes mellitus. *Diabetes Metab*. 2002.
38. Singh NP et al. Multiple cranial nerve palsies associated with type 2 diabetes mellitus. *Singapore Med J*. 2006.
39. Daniel M. Jacobson. Pupil Involvement in Patients With Diabetes-Associated Oculomotor Nerve Palsy. *Arch Ophthalmol*, Jun 1998; 116: 723 - 727.
40. Complete Bilateral Relapsing Ophthalmoplegia in a Diabetic Patient. *Eur Neurol*. 1986;25:278–28.

PROFORMA

Name :

Age :

Sex :

Occupation :

Address :

Date : Clinic No. Hospital No.

Complaints :

History:

1. Visual complaints
2. Diplopia, Headache
3. Nausea
4. Vomiting
5. Consciousness
6. Gait
7. Sphincteric control
8. Weakness
9. Injury
10. Personality disturbances

Examination

Visual Acuity :

Right Eye						Left Eye				
	VA UA	Sph	Cyl	Axis	VA	VA UA	Sph	Cyl	Axis	VA
DV										
NV										

Head position : Head tilt / Face turn / Chin / Other skull abnormalities

Eyelids : Ptosis, Retraction, Lidlag, Marcus Gunn Phenomenon

Eye Position : Deviation / Proptosis

Movements : Uniocular & binocular, conjugate or disconjugate

Nystagmus :

	Right Eye	Left Eye
Pupils:		
Fundus:		
Tension:		
Fields:		

Central Nervous System

Higher Functions:

	Right Eye	Left Eye
Crainal Nerves: (1,2,5,7,8,9,10,11,12 & 3,4,6)		
Motor System: Tone, Power, Wasting, Involuntary movements		
Sensory system: Touch, Pain, Temperature, Position & vibration		
Cerebellar System: Co-ordination, Tandem Walking		
Reflexes :		

Hess Screening, Diplopia Charting (Separate Charts Attached)

Lab Investigations

Blood Routine

TC

DC

ESR

X - Ray No & Date

Blood Sugar fasting and post prandial

Urine Routine

Mantoux

VDRL

Special Investigations : (CT, MRI)

Treatment:

Follow up:

KEY TO MASTER CHART

LE: Left Eye

RE: Right Eye

NAD: No Abnormal Diagnosis

Mild NPDR: Mild Non Proliferative Diabetic Retinopathy

Mod NPDR: Moderate Non Proliferative Diabetic Retinopathy

HTR: Hypertensive Retinopathy

POST PRP: Post Pan Retinal Photocoagulation

N: Negative

P: Positive

FBS: Fasting Blood Sugar

PPBS: Postprandial Blood Sugar

Hb1Ac: Glycated haemoglobin

LIST OF SURGERIES PERFORMED

S. No	NAME	AGE/SEX	IP NO	DIAGNOSIS	PROCEDURE
1.	Sivaprakasam	65/M	382619	RE – IMC	RE-SICS/PCIOL
2.	Leelavathy	67/F	382759	BE-IMC L>R	RE-SICS/PCIOL
3.	Sivagamy	70/F	382947	BE-IMC L>R	LE-SICS/PCIOL
4.	Rubavathy	60/F	390756	BE-IMC R>L	RE-SICS/PCIOL
5.	Gopal	42/M	391787	BE-IMC R>L	RE-SICS/PCIOL
6.	Krishnan	70/M	393782	LE- PHACOLYTIC GL	RE-SICS/PCIOL
7.	Savithri	58/F	390999	BE-IMC R>L	RE-SICS/PCIOL
8.	Selvaraj	59/M	396179	LE –IMC	LE-SICS/PCIOL
9.	Elumalai	65/M	399979	RE –IMC LR-PCIOL	RE-SICS/PCIOL
10.	Narayanan	70/M	392147	LE –IMC	LE-SICS/PCIOL
11.	Velusamy	52/M	392436	BE-IMC L>R	RE-SICS/PCIOL
12.	Syed Nazar	65/M	399423	BE-IMC L>R	LE-SICS/PCIOL
13.	Gowri	52/F	399415	LE -MC RE-PCIOL	LE-SICS/PCIOL
14.	John	68/M	399442	BE-IMC R>L	RE-SICS/PCIOL
15.	Ayisha Bee	55/F	399961	BE-IMC R>L	RE-SICS/PCIOL
16.	Devi	65/F	400200	RE –IMC	RE-PHACO/PCIOL
17.	Ananthraman	58/M	400474	RE –IMC	RE-PHACO/PCIOL
18.	Indrani	52/F	400576	RE –IMC	RE-PHACO/PCIOL
19.	Muniammal	60/F	394493	RE-FUNGAL CORNEAL ULCER WITH HYPOPYON	RE-TKP 9MM OVER 8MM
20.	Ravi	17/M	25789	LE CHALAZION	LE – I & C
21.	Kaveri	37/F	27240	RE-PTERYGIUM	EXCISION
22.	Rajammal	35/F	384392	LE-FUNGAL CORNEAL ULCER WITH HYPOPYON	LE – AC WASH WITH AMP – B
23.	Muniappan	59/M	83120	LE-PAN OPHTHALMITIS	LE-EVISCERATION
24.	Shanthi	52/F	376292	RE-ABSOLUTE GLAUCOMA	RE-CYCLOCRYO
25.	Lakshmi	50/F	396830	RE-CHR. DACROCYSTITIS	RE DCR
26.	Babu	09/M	396857	RE-TRAUMATIC ENDOPHTHALMITIS	RE-INTRA VITREAL INJECTION OF BROAD SPECTRUM ANTBIOTICS
27.	Malakondiah	55/M	387906	BE-SEC ACG	RECOMBINED SUR
28.	Girija	45/F	402574	BE-PACG	RE-AG SURGERY
29.	Shankar	32/M	402574	RE-CHR. DACROCYSTITIS	RE – DCR
30.	Jaibunisa	15/F	397265	RE-OLD RHEG.RD	RE-RD SURG (360° ENCIRCLAGE WITH CRYO WITH SRF DRAINAGE)

RIGHT SIXTH NERVE PALSY

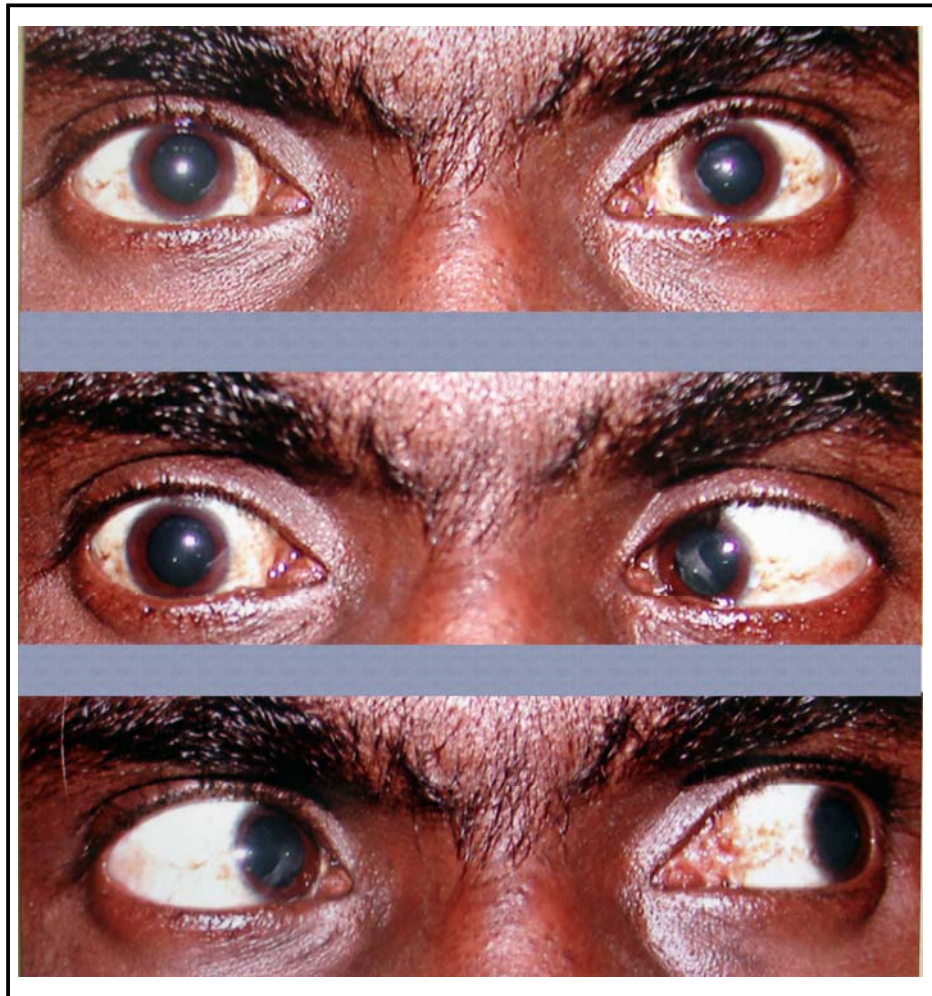

LEFT OCULOMOTOR NERVE PALSY



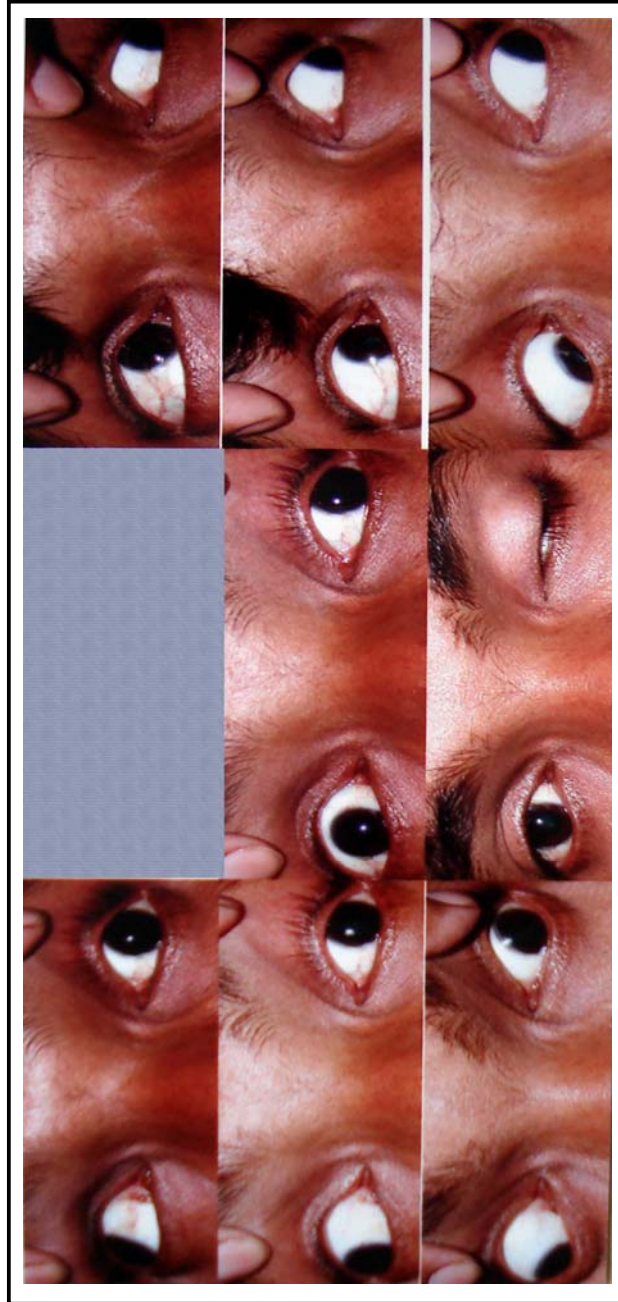

LATERAL VIEW OF THE COURSE OF THIRD NERVE



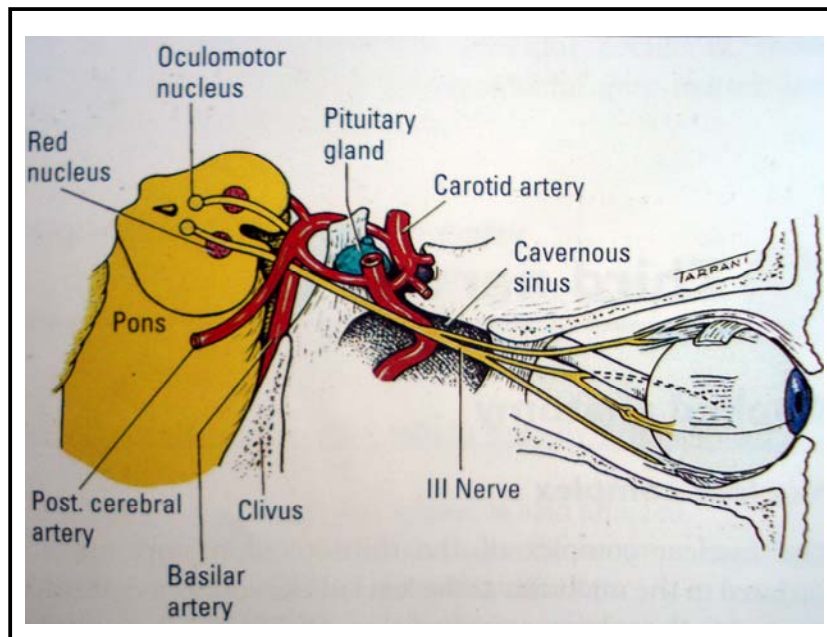

LOCATION OF PUPILLOMOTOR FIBRES WITHIN THE TRUNK OF THE THIRD NERVE



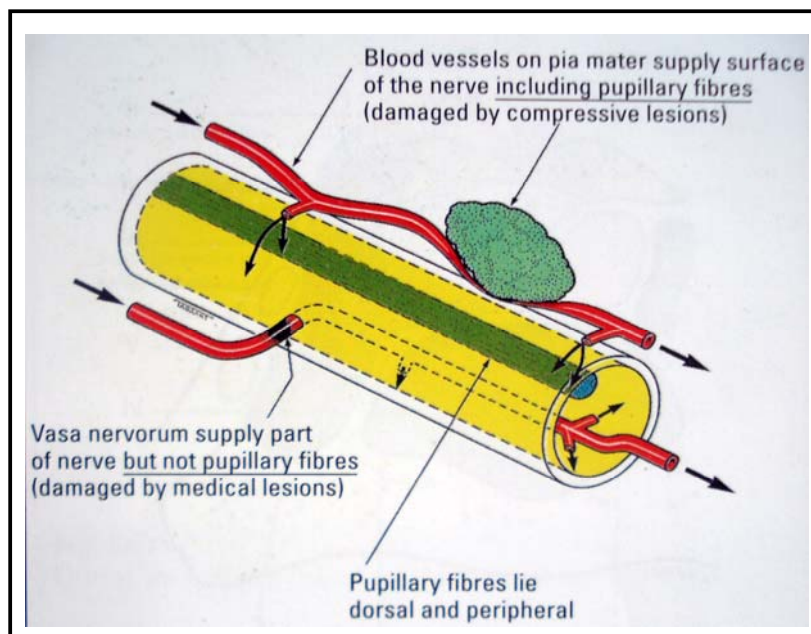

TROCHLEAR NERVE



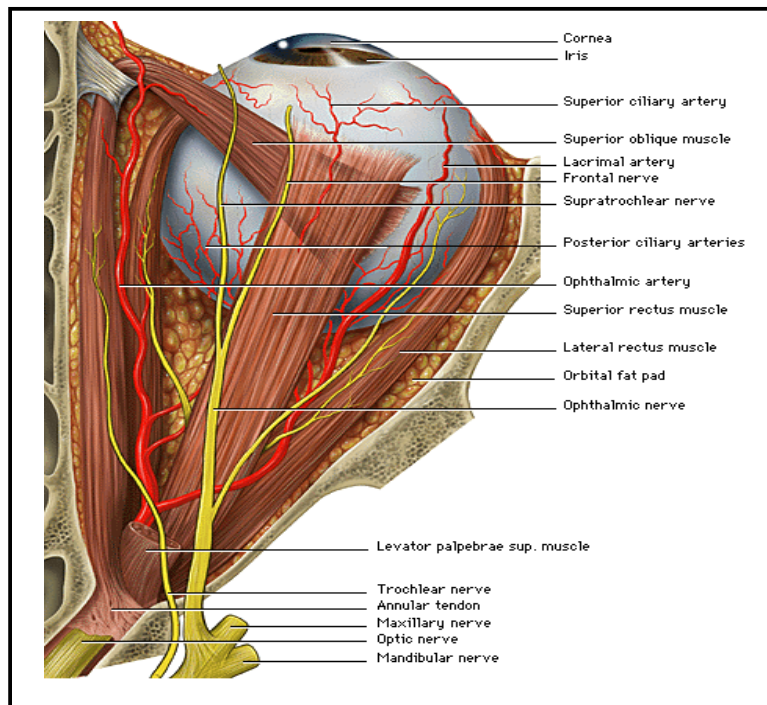

DORSAL VIEW OF THE COURSE OF TROCHLEAR NERVE



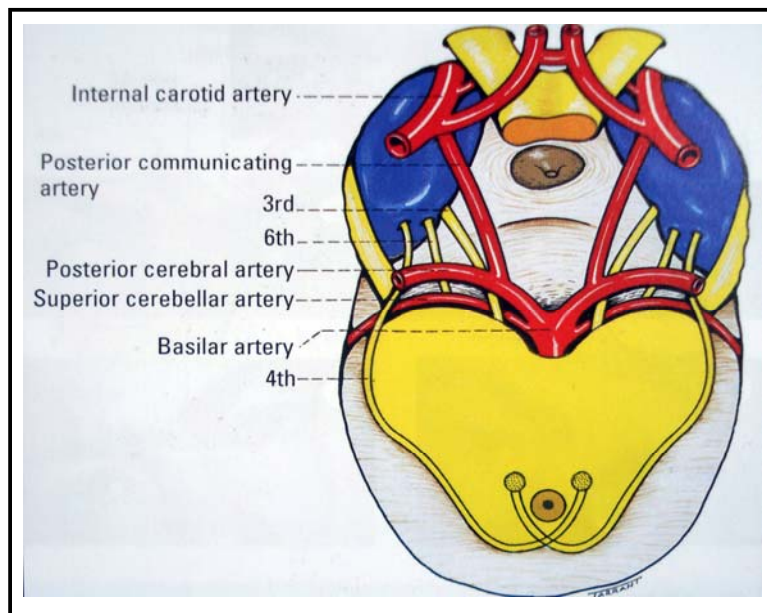

LATERAL VIEW OF THE COURSE OF SIXTH NERVE



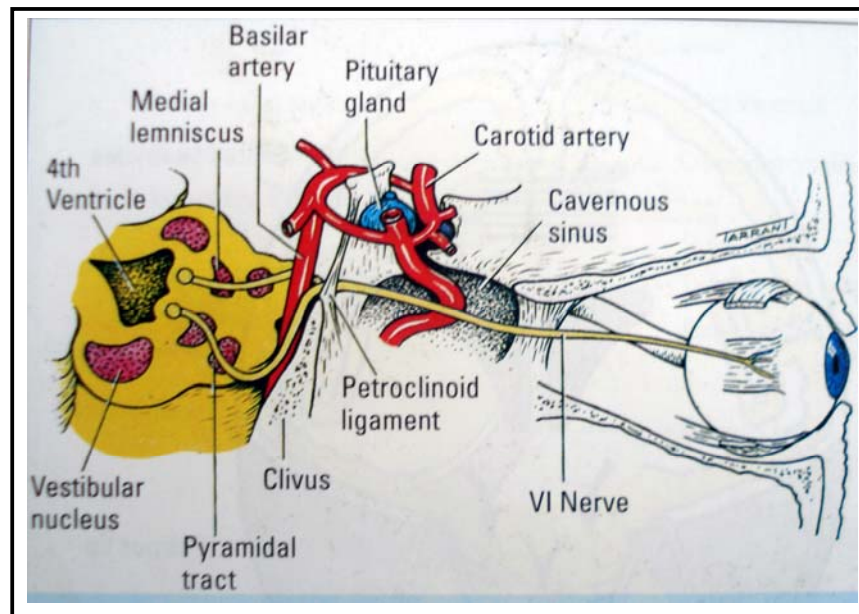

LOCATION OF THE CRANIAL NERVES IN THE CAVERNOUS SINUS VIEWED FROM BEHIND

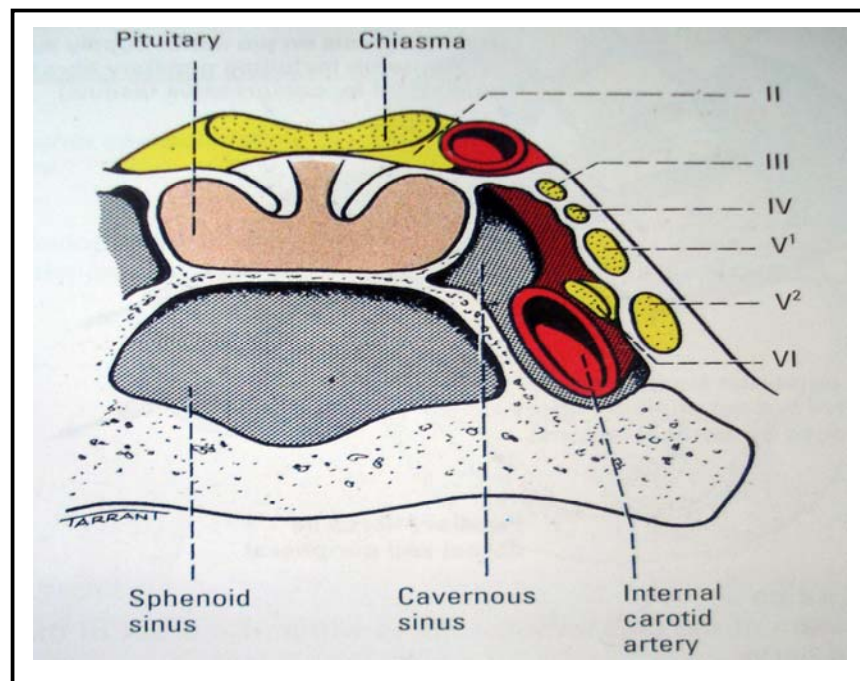

MASTER CHART

S.No	Name	Age	Sex	Laterality	Complaints	FBS	PPBS	Fundus	III N	VI N	Urine Alb	Recovery	HbA1c
1	Durai	55	M	LE	Diplopia	128	165	NAD	N	P	N	Full	6.5
2	Rajalakshmi	48	F	LE	Diplopia	152	212	HTR	N	P	N	Full	7.5
3	Ramachandran	54	M	LE	Diplopia	100	180	NAD	N	P	N	Full	7
4	Krishnan	50	M	RE	Diplopia	132	198	NAD	N	P	N	Lost	8
5	Jayamma	60	F	LE	Drooping	180	270	ModNPDR	P	N	P	Full	10.5
6	Rani	55	F	LE	Drooping	112	224	NAD	P	N	N	Partial	9.5
7	Aftab	50	M	LE	Drooping	145	202	ModNPDR	P	P	P	Partial	9
8	Chinnaiya	53	M	LE	Diplopia	130	165	POST PRP	N	P	P	Full	7.5
9	Indrani	60	F	RE	Diplopia	98	137	NAD	N	P	N	Full	6.5
10	Naduman bee	45	F	LE	Diplopia	136	168	NAD	N	P	N	Full	6.7
11	Chandrasekar	70	M	RE	Diplopia	111	214	NAD	N	P	N	Lost	6
12	Pandurangan	66	M	LE	Diplopia	144	200	Mild NPDR	N	P	P	Partial	7.5
13	Meenakshi sundaram	58	M	RE	Diplopia	106	152	NAD	N	P	N	Full	5.8
14	Vanaja	54	F	LE	Diplopia	178	252	ModNPDR	N	P	N	Partial	9
15	Christie raj	56	M	LE	Drooping	125	186	Mild NPDR	P	N	N	Lost	8.5
16	Kuppammal	44	F	RE	Drooping	212	380	ModNPDR	P	N	P	Full	10
17	Ester	53	F	RE	Drooping	102	156	NAD	P	N	N	Full	6.2
18	Sundarajan	48	M	LE	Diplopia	143	198	ModNPDR	N	P	N	Full	7
19	Natarajan	52	M	RE	Diplopia	322	486	Mild NPDR	N	P	P	No recovery	11
20	Sokkanayaki	65	F	RE	Drooping	80	136	Mild NPDR	P	N	N	Lost	5.5
21	Meenakshi	62	F	LE	Drooping	129	211	Mild NPDR	P	N	N	Full	7
22	Jayalakshmi	52	F	RE	Drooping	165	254	NAD	P	N	N	Full	8
23	Arunachalam	65	M	LE	Diplopia	145	206	Mild NPDR	N	P	N	Full	7.8
24	Lakshmi	23	F	RE	Diplopia	68	110	NAD	N	P	N	Full	6
25	Gopinath	57	M	LE	Diplopia	154	222	HTR	N	P	N	Full	8

26	Rupalingam	56	M	RE	Drooping	118	162	Mild NPDR	P	N	N	Full	8.5
27	Rajammal	60	F	LE	Drooping	200	296	NAD	P	N	N	Lost	9
28	Saraswathi	54	F	LE	Drooping	123	173	HTR	P	N	N	Full	7
29	Krishnachari	50	M	LE	Diplopia	177	256	NAD	N	P	N	Full	7.5
30	Kathamuthu	58	M	RE	Drooping	188	303	NAD	P	N	N	Full	8
31	Gopalakrishnan	66	M	LE	Drooping	218	342	NAD	P	N	N	No recovery	9
32	Meena	38	F	RE	Drooping	175	282	Mild NPDR	P	N	N	Full	9.5
33	Muthusamy	55	M	LE	Diplopia	144	228	NAD	N	P	N	Full	8.4
34	Vijaya	58	F	LE	Diplopia	118	192	NAD	N	P	P	Full	6.5
35	Kala	38	F	RE	Diplopia	106	168	NAD	N	P	N	Full	6
36	Chokalingam	56	M	LE	Drooping	212	200	NAD	P	N	N	Partial	8.5
37	Gopinath	35	M	RE	Diplopia	162	241	NAD	N	P	N	No recovery	7.5
38	Elumalai	70	M	LE	Drooping	149	193	NAD	P	N	N	Lost	6.5
39	Ananad	55	M	LE	Diplopia	176	242	Mild NPDR	N	P	N	Full	7.5
40	Balamani	57	F	RE	Diplopia	128	175	ModNPDR	N	P	N	Partial	8.5
41	Thangarajan	60	M	RE	Diplopia	147	204	Mild NPDR	N	P	N	Partial	9
42	Nagammal	39	F	RE	Diplopia	120	189	NAD	N	P	N	Full	7
43	Panchatcharam	65	M	LE	Diplopia	228	375	NAD	N	P	N	Partial	10
44	Kamala	57	F	LE	Drooping	147	290	Mild NPDR	P	N	N	Partial	7.5
45	Rajasekar	54	M	LE	Diplopia	125	249	NAD	N	P	N	Lost	8.5
46	Sokkammal	58	F	RE	Diplopia	78	118	ModNPDR	N	P	N	Partial	7.5
47	Malakondaiah	60	M	LE	Drooping	101	187	Noview	P	N	N	Full	6.5
48	Vanaja	45	F	LE	Diplopia	197	286	NAD	N	P	N	Full	7
49	Nagapoornam	55	M	LE	Diplopia	129	170	NAD	N	P	N	Full	8
50	Mouiden	55	M	RE	Diplopia	112	137	ModNPDR	N	p	P	Partial	6
51	Ibrahim	50	M	LE	Diplopia	206	311	NAD	N	P	N	Full	9.5

AGE DISTRIBUTION



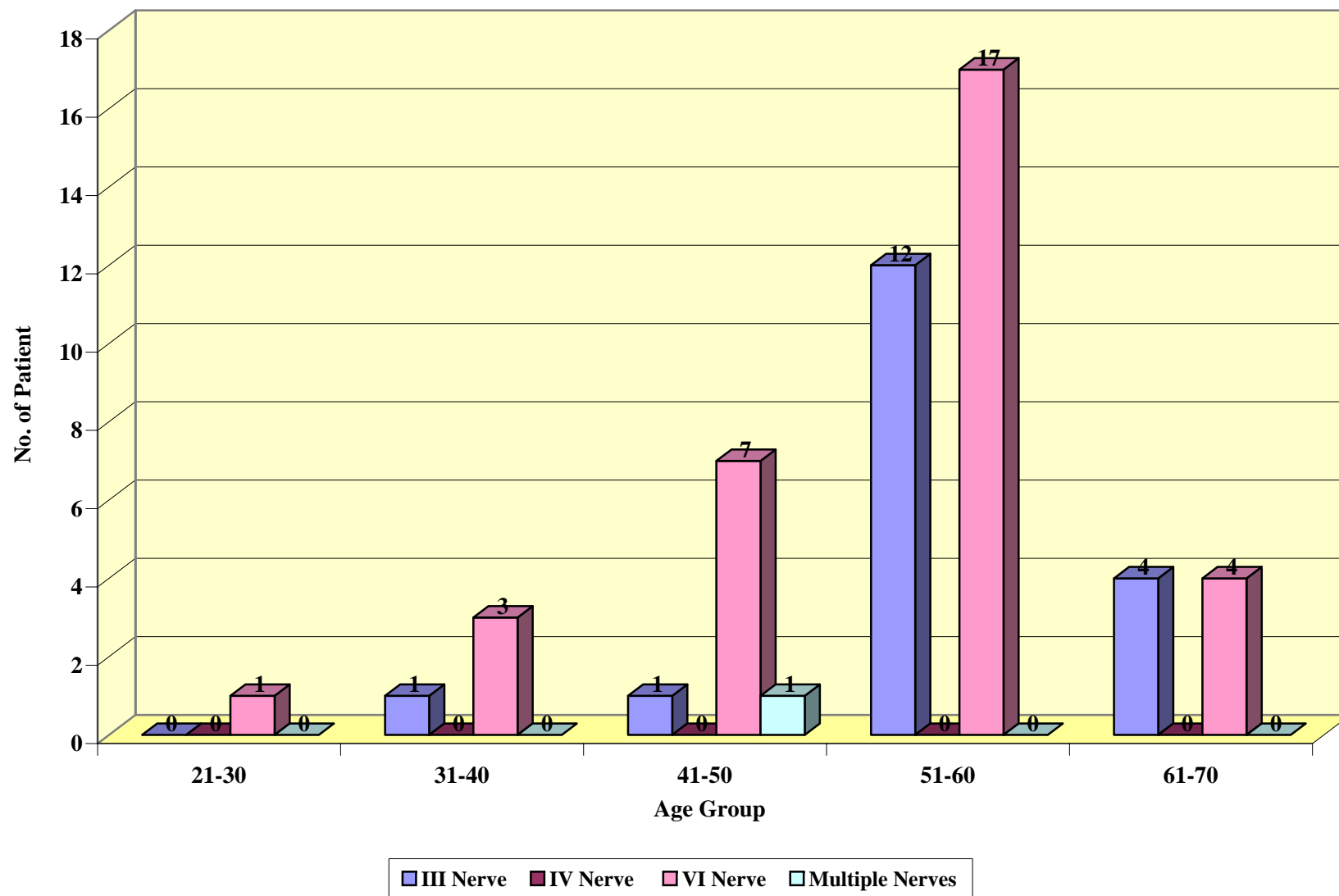

SEX DISTRIBUTION



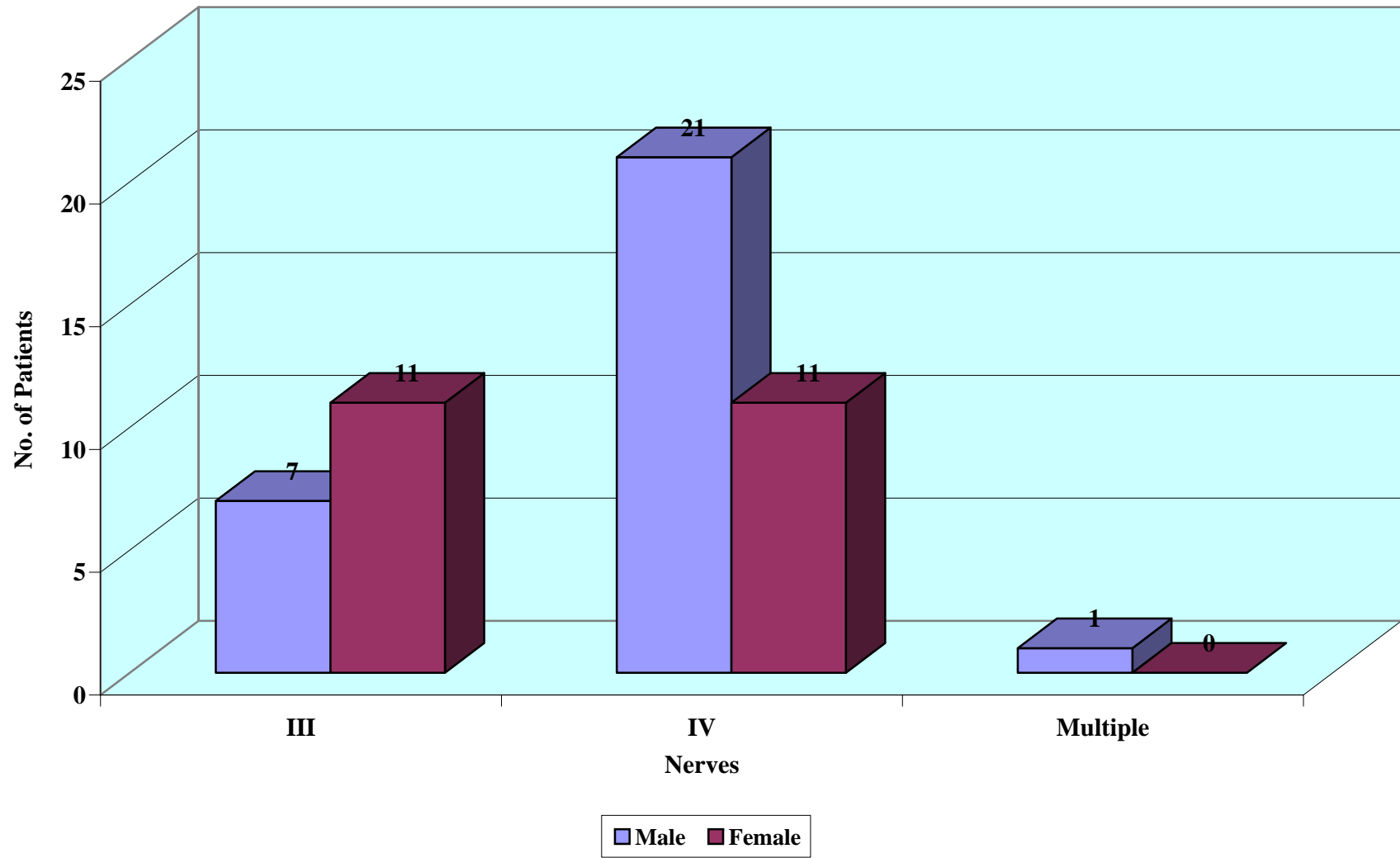

LATERALITY



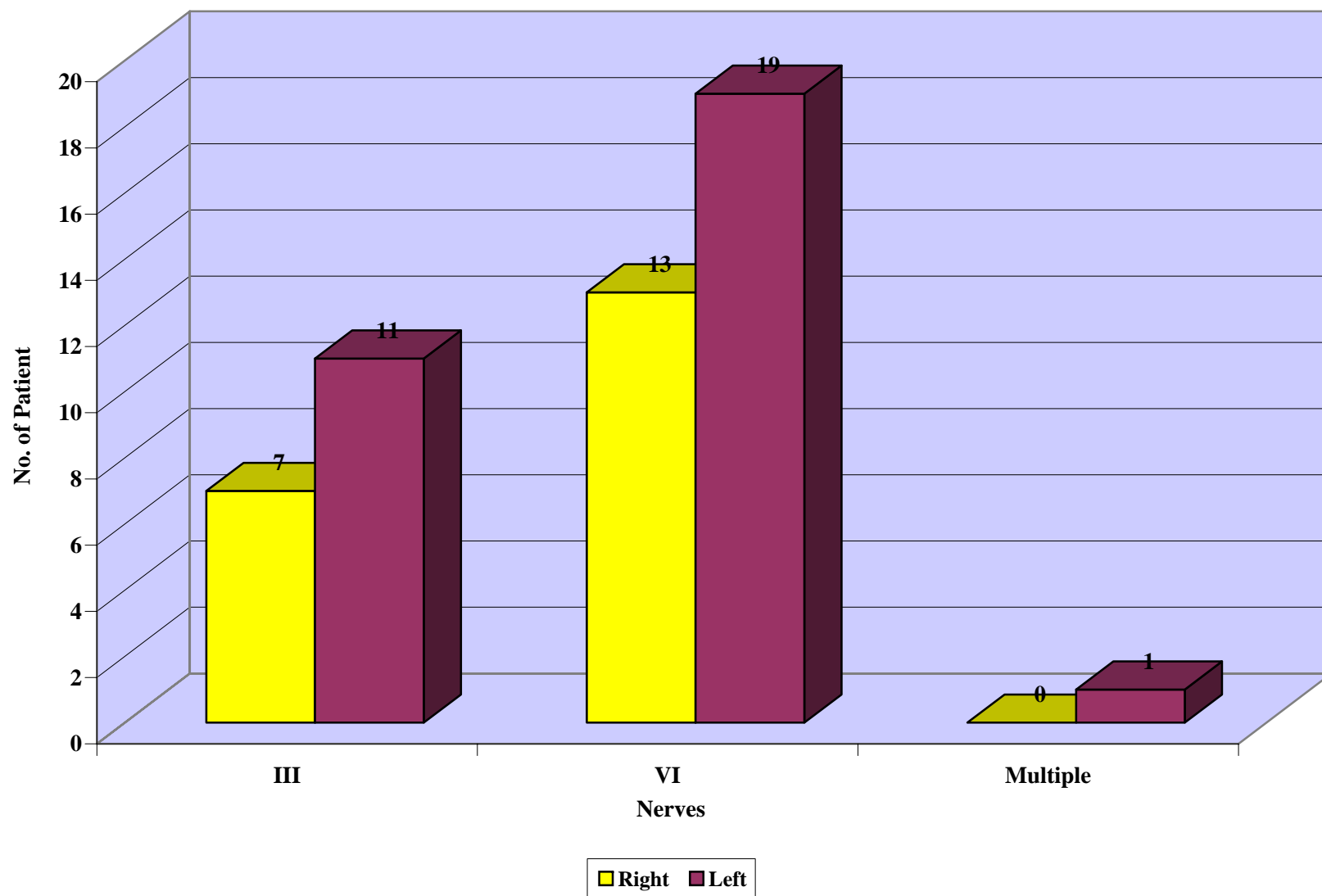

RECOVERY PATTERN



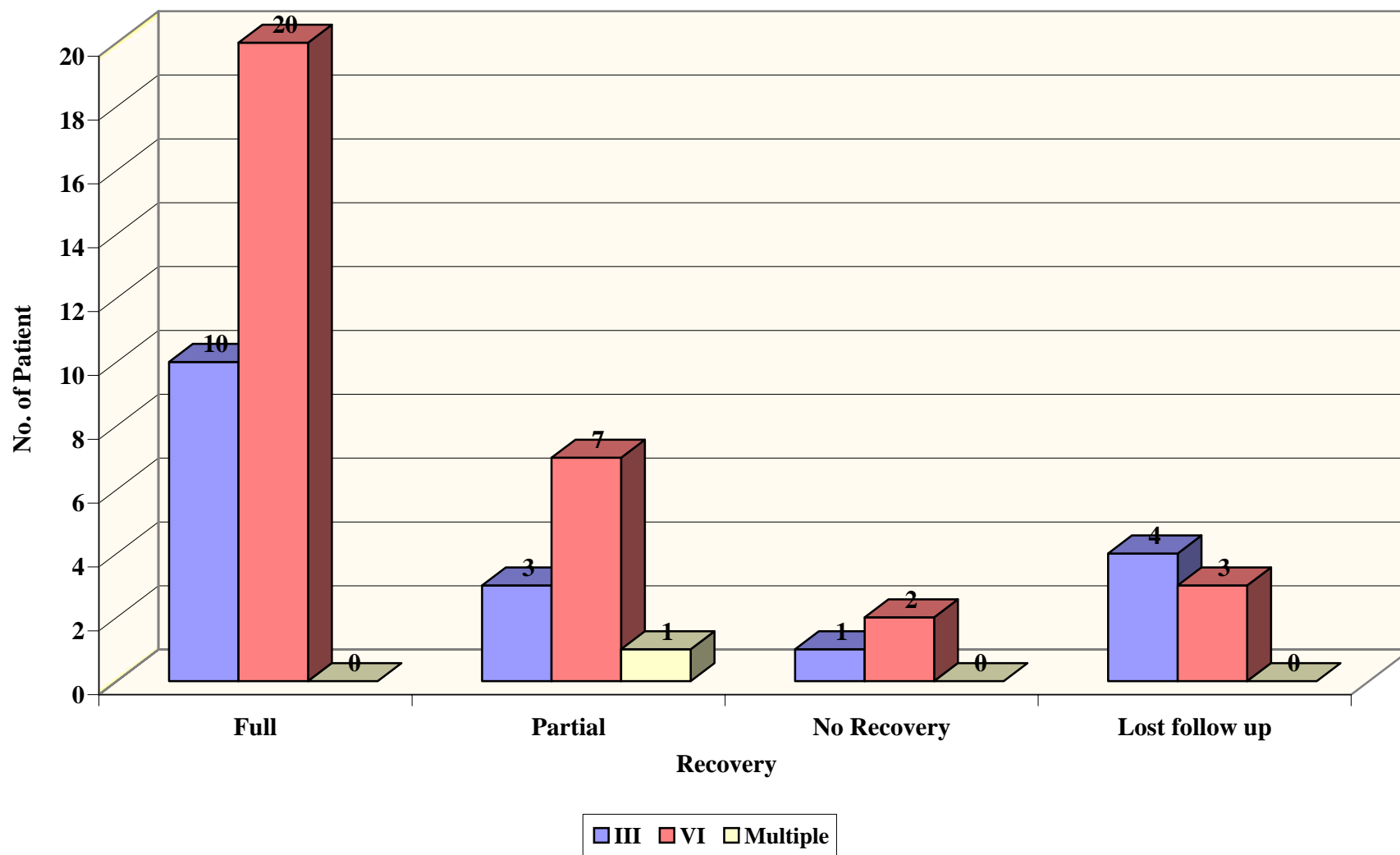

GLYCAEMIC CONTROL AND MICROVASCULAR COMPLICATIONS IN III NERVE PALSY



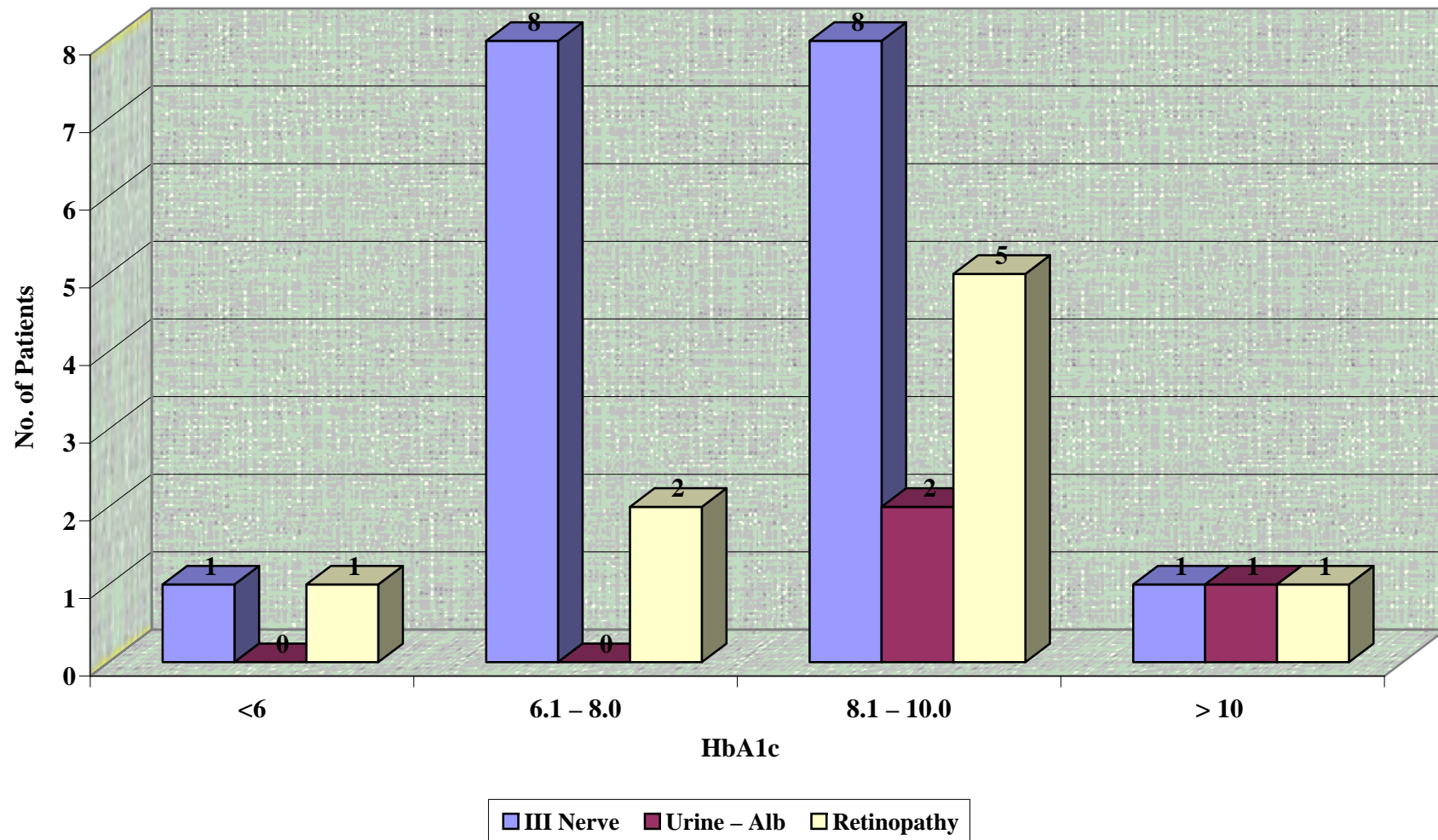

GLYCAEMIC CONTROL AND MICRO VASCULAR COMPLICATIONS IN VI NERVE PALSY

