

DISSERTATION ON

COMPARATIVE STUDY OF DIFFERENT MODALITIES

OF TREATMENT IN NEOVASCULAR GLAUCOMA

Submitted in partial fulfillment of requirements of

M.S.OPHTHALMOLOGY
BRANCH – III

REGIONAL INSTITUTE OF OPHTHALMOLOGY
MADRAS MEDICAL COLLEGE
CHENNAI – 600 003



THE TAMIL NADU DR.M.G.R.MEDICAL UNIVERSITY
CHENNAI
APRIL 2014

CERTIFICATE

This is to certify that the dissertation titled, “**COMPARATIVE STUDY OF DIFFERENT MODALITIES OF TREATMENT IN NEOVASCULAR GLAUCOMA**” is a bonafide record of the research work done by **DR.DEVI.G**, post graduate in the Regional Institute of Ophthalmology & Government Ophthalmic Hospital, Madras Medical College and Research Institute, Chennai-03, submitted in partial fulfillment of the regulations laid down by the Tamil Nadu Dr. M.G.R. Medical University, Chennai for the award of M.S.Ophthalmology Branch III, under my guidance and supervision during the academic years 2011-2014.

PROF.DR.WAHEEDA NAZIR M.S., D.O.,
Professor of Ophthalmology
Head of department of
Glaucoma services
Regional Institute of Ophthalmology
Govt. Ophthalmic Hospital
Egmore, Chennai – 600 008

PROF.DR.K.NAMITHA BHUVANESWARI M.S.,D.O
Director and Superintendent
Regional Institute of
Ophthalmology
Govt. Ophthalmic Hospital
Egmore, Chennai – 600 008

PROF. DR.V.KANAGASABAI, M.D.,Ph.D.,
DEAN
Madras Medical College &
Government General Hospital,
Chennai – 600 003

DECLARATION BY THE CANDIDATE

I hereby declare this dissertation entitled **“Comparative Study Of Different Modalities Of Treatment In Neovascular Glaucoma”** is a bonafide and genuine research work carried out by me under the guidance of Prof.Dr.WaheedaNazir and Prof.Dr.M.R.Chitra.

DATE :

PLACE:

DR.DEVI.G

ACKNOWLEDGEMENT

I express my sincere thanks and gratitude to Prof.Dr.V.Kanagasabai M.D.,PhD., Dean, Madras Medical College, for permitting me to conduct this study.

I am very grateful to Prof.Dr.K.Namitha Bhuvaneswari M.S,D.O., Director and Superintendent, RIOGOH, Chennai valuable support and guidance for the study

I have great pleasure in thanking Prof.Dr.Waheeda Nazir M.S., D.O., Head of Department of Glaucoma services, RIOGOH and Prof.Dr.M.R.Chitra , M.S., D.O., Glaucoma services, RIOGOH who were my unit chiefs and guide in this study for their valuable guidance and constant support at every stage throughout the period of this study.

I thank Prof.Dr.K.Maragatham M.S.,D.O., and Prof.Dr.M.S.Rajaratnam M.S.,D.O, former Directors of the RIOGOH for guiding me in my initial stages at this institute and instilling an interest in the field of Ophthalmology.

I owe a special thanks to Prof.Dr.K.Maragatham M.S.,D.O., former Director and Head of Department of Glaucoma Services , who had inspired me to take up this study and for her able assistance, encouragement and the valuable support and guidance during the conduct of this study.

I am grateful to my unit Assistant Professors, Dr.N.Sharmila M.S., Dr.B.Kalaiselvi M.S., and Dr.Vasumathi.K M.S., for their constant support and guidance throughout my period of study at this Institute.They

have been responsible for all that I have learnt during this period. Their suggestions were invaluable additions to this study.

I am also indebted to all Professors and Assistant professors of this Institute for the help and guidance rendered during my period of study at this Institute. I also place on record my thanks and appreciation of the work and support received from all my colleagues during my study period.

Finally, I am greatly indebted to all my patients for their kind consent and co-operation which made this study possible and without which I would not be the person I am.

INSTITUTIONAL ETHICS COMMITTEE
MADRAS MEDICAL COLLEGE, CHENNAI -3

Telephone No : 044 25305301

Fax : 044 25363970

CERTIFICATE OF APPROVAL

To

Dr.G.Devi,

II nd year MS.Ophthalmology,

MMC,Chennai – 3.

Dear G.DEVI

The Institutional Ethics committee of Madras Medical College, reviewed and discussed your application for approval of the proposal entitled “Comparative study of different modalities of treatment in neovascular glaucoma” No.22032013.

The following members of Ethics Committee were present in the meeting held on 05.03.2013 conducted at Madras Medical College, Chennai -3.

- | | |
|---|---------------------|
| 1. Dr.SivaKumar, MS FICS FAIS | --- Chairperson |
| 2. Prof. R. Nandhini MD | -- Member Secretary |
| Director, Instt. of Pharmacology ,MMC, Ch-3 | |
| 3. Prof. Shyamraj MD | -- Member |
| Director i/c , Instt. of Biochemistry , MMC, Ch-3 | |
| 4. Prof. P. Karkuzhali. MD | -- Member |
| Prof., Instt. of Pathology, MMC, Ch-3 | |
| 5. Prof. A. Radhakrishnan MD | -- Member |
| Prof of Internal Medicine, MMC, Ch-3 | |
| 6. Prof. S. Deivanayagam MS | -- Member |
| Prof of Surgery, MMC, Ch-3 | |
| 7. Thiru. S. Govindsamy. BABL | -- Lawyer |
| 8. Tmt. Arnold Saulina MA MSW | -- Social Scientist |

We approve the proposal to be conducted in its presented form.

Sd/ Chairman & Other Members

The Institutional Ethics Committee expects to be informed about the progress of the study, and SAE occurring in the course of the study, any changes in the protocol and patients information / informed consent and asks to be provided a copy of the final report.

R Nandini 25/3/13
Member Secretary, Ethics Committee

COMPARATIVE STUDY OF DIFFERENT MODALITIES OF TREATMENT IN

BY 22111802 M.S. OPHTHALMOLOGY DEVI G. GOVINDAJAN

turnitin

6%

SIMILAR

OUT OF 9

Originality

GradeMark

PeerMark

Match Overview

1	Melamed, S. "Molleno ... Publication	1%
2	www.surgiewear.org Internet source	1%
3	R STAMPER "Second ... Publication	1%
4	www.aetna.com Internet source	<1%
5	James C. Tsai "Neova ... Publication	<1%
6	P. K. Wishart "Ahmed ... Publication	<1%
7	www.vasaneye.in Internet source	<1%
8	Submitted to Higher Ed ... Student paper	<1%

DISSERTATION ON

COMPARATIVE STUDY OF DIFFERENT MODALITIES
OF TREATMENT IN NEOVASCULAR GLAUCOMA*Submitted in partial fulfillment of requirements of*M.S.OPHTHALMOLOGY
BRANCH – III

REGIONAL INSTITUTE OF OPHTHALMOLOGY

MADRAS MEDICAL COLLEGE

CHENNAI – 600 003



Your digital receipt

This receipt acknowledges that Turnitin received your paper. Below you will find the receipt information regarding your submission.

Paper ID	385558833
Paper title	COMPARATIVE STUDY OF DIFFERENT MODALITIES OF TREATMENT IN NEOVASCULAR GLAUCOMA
Assignment title	Medical
Author	22111802 . M.s. Ophthalmology DEVI G . GOVINDAFAJAN
E-mail	drdevivijayarajms@gmail.com
Submission time	21-Dec-2013 11:17PM
Total words	10472

First 100 words of your submission

DISSERTATION ON COMPARATIVE STUDY OF DIFFERENT MODALITIES OF TREATMENT IN NEOVASCULAR GLAUCOMA Submitted in partial fulfillment of requirements of M.S.OPHTHALMOLOGY BRANCH – III REGIONAL INSTITUTE OF OPHTHALMOLOGY MADRAS MEDICAL COLLEGE CHENNAI – 600 003 THE TAMIL NADU DR.M.G.R.MEDICAL UNIVERSITY, CHENNAI MARCH 2014 CERTIFICATE This is to certify that the dissertation titled, “COMPARATIVE STUDY OF DIFFERENT MODALITIES OF TREATMENT IN NEOVASCULAR GLAUCOMA” is a bonafide record of the research work done by DR.DEVI.G, post graduate in the Regional Institute of Ophthalmology & Government Ophthalmic Hospital, Madras Medical College and Research Institute, Chennai-03, submitted in partial...

COMPARATIVE STUDY OF DIFFERENT MODALITIES OF TREATMENT IN NEOVASCULAR GLAUCOMA

ABSTRACT

AIM : To analyze about comparative effect of Trabeculectomy with Mitomycin C/ Trabeculectomy with Ologen implant/ Glaucoma drainage device surgery in 25 cases of Neovascular glaucoma. To find out best method, control of intraocular pressure, visual outcome, post operative complications. To find out the etiological factors, mode of presentation and associated systemic conditions.

METHODS : In this pilot study, 25 patients of neovascular glaucoma were selected , evaluated and divided into 3 groups.Group1: 10 patients were treated with Trabeculectomy with Mitomycin C. Group 2: 10 patients were treated with Trabeculectomy with Ologen implant. Group 3 : 5 patients were treated with drainage device surgery.All patients were re- examined first post operative day and then end of first week, 6 week and 12week. The control of intraocular pressure , visual outcome , post operative complications were assessed. Effect of different methods of treatment compared and best method of treatment was analysed.

RESULTS:The major aetiological factors causing Neovascular glaucoma are proliferative diabetic retinopathy, central retinal vein occlusion, recurrent anterior uveitis.The mean age of presentation was 59.04 years with male preponderance.Neovascular glaucoma secondary to Central Retinal Vein Occlusion presented earlier than proliferation diabetic retinopathy which was presented relatively later.At most cases had corneal and iris involvement with new vessels extending into the angle with or without synechial angle closure.The mean pre treatment intra ocular pressure was 45.76mmHg. among the three modalities of treatment maximum mean reduction of IOP in the first week was seen in group III (drainage implant surgery). But at the end of 12 weeks of follow up all three groups showed statistically significant reduction of mean IOP. There is no significant gross difference between these groups at the end of 12 weeks. Group I -Trabeculectomy with Mitomycin - c showed more complication compare to other 2 groups, shallow anterior chamber and bleb related complications more common in group I.Group II- Trabeculectomy with ologen implant showed minimal complications.In Group III- drainage device surgery patients had complications like hyphaema, tube contact with cornea and pain intra operative bleeding is more common in neo vascular glaucoma patients.

CONCLUSION:.At the end of 12 weeks of follow up all three groups showed statistically significant reduction of mean IOP. There is no significant gross difference between these groups at the end of 12 weeks.In severely

compromised eyes with Neovascular glaucoma, the main advantage of Keiki Metha Valve implantation is pain relief and avoidance of enucleation in addition to a significant reduction in intra ocular pressure. If the patients would have presented earlier and managed appropriately, this much dreaded complication of painful Neovascular glaucoma could be avoided earlier

KEYWORDS : Neovascularisation, Trabeculectomy , Mitomycin – C , Ologen , Drainage device

CONTENTS

PART - I

S.No	Content	Page No
1.	INTRODUCTION	1
2.	HISTORICAL REVIEW	3
3.	THEORIES OF NEOVASCULO GENESIS	4
4.	CLINICAL COURSE	5
5.	PHASES OF NEOVASCULARISATION OF IRIS AND NVG	7
6.	AETIOPATHOGENESIS OF NVG	8
7.	CLINICAL FEATURES	11
8.	PROPHYLAXIS	13
9.	TREATMENT	14
10.	RECENT ADVANCES	29

PART- II

S.No	Content	Page No
1.	AIM OF THE STUDY	30
2.	REASON FOR THE STUDY	31
3.	MATERIALS AND METHOD	32
4.	ANALYSIS AND DISCUSSION	36
5.	SUMMARY	57
6.	CONCLUSION	60

PART- III

S.No	Content
1.	BIBLIOGRAPHY
2.	PROFORMA
3.	MASTER CHART
4.	INDEX TO MASTER CHART
5.	ABBREVIATIONS

PART I

INTRODUCTION

DEFINITION

Glaucoma may be defined as state of raised IOP which is not compatible with normal health and function of that particular eye (Duke elder).

Glaucoma is a chronic progressive optic neuropathy caused by a group of ocular pathology which lead to characteristic changes in the structure of the optic nerve head, functional visual changes and characteristic corresponding field changes. The most common risk factor is raised intra ocular pressure.

CLASSIFICATION

Clinical classification of glaucoma based on evidence based categories .

1. Glaucoma suspects
2. POAG
3. PACG
4. Glaucoma with secondary ocular pathology

PRIMARY

Bilateral genetically determined condition not associated with known ocular or systemic disorders that account for the reduction in aqueous outflow.

SECONDARY

Usually unilateral and based on the presence of optic neuropathy, in the presence of a secondary ocular pathological process. These processes may include neovascularisation, uveitis, trauma, lens related glaucoma, pigment dispersion, pseudo-exfoliation, etc.

NEOVASCULAR GLAUCOMA

Secondary type of glaucoma is caused by a fibro vascular membrane that develops on surface of iris and the angle. Neovascular glaucoma never occurs as a primary condition but it is always associated with other abnormalities, mostly ischemia.

OTHER NOMENCLATURE

Hemorrhagic Glaucoma: Referring to hyphaema that is present in some cases

Thrombotic Glaucoma: Underlying vascular thrombotic etiology

Congestive Glaucoma: describing acute nature of this condition.

Rubeotic glaucoma:

HISTORICAL REVIEW

In 1906 Coats described the histologic findings of new vessels on the iris in CRVO. 1928, Salus described it in Diabetics. Kurz correlative his clinical observation of fine new vessels in the angle with histological findings of connective tissue along the vessels.

Since the glaucoma is caused by new vessels rather than inconsistently present intraocular bleeding, Weis and Shaffer proposed the term 'Neo vascular glaucoma'. Ashton in 1957 proposed that the pre requisite for neovascularisation was hypoxic metabolism. The fibro vascular membrane across the angle causes a secondary open angle glaucoma and subsequently synechial angle closure, a secondary angle closure glaucoma results. Duke Elder stated that the resulted thrombosis is a disastrous condition and only practical treatment is enucleation. However over the past decade, studies have been made in our understanding of and ability to treat neovascular glaucoma.

THEORIES OF NEOVASCULO GENESIS

Mechanism is not fully understood. Although following theories have been proposed¹.

Retinal hypoxia

Most of the conditions associated with rubeosisiridis involve diminished perfusion of retina. So retinal hypoxia is one of the factor in the formation of new vessels on the iris, angle, retina, and optic nervehead. Ex: CRVO, diabetic retinopathy.

Angiogenesis Factors

VEGF explains ocular neo vascularisation can occur in areas remote from the site of retinal capillary non-perfusion. Muller's cells are the primary source of VEGF in retinal ischemia conditions. VEGF 165 is the most abundant form. This mediates retinal ischemia associated ocular neovascularisation by neutralizing anti VEGF antibodies, thus preventing iris neovascularisation.

Chronic Dilatation of Ocular Vessels

Dilatation of vessels is the stimulus leading to growth of new vessels in response to hypoxia.

Vasoinhibitory Factors

Vitreous and lens are sources of vasoinhibitory factors, which could explain why vitrectomy or lensectomyincreases the risk for rubeosisiridis in diabetic retinopathy RPE cells release inhibitors of neovascularisation.

CLINICAL COURSE

Pre rubeosis stage

Predisposing factors such as diabetic retinopathy/CRVO. Treatment may be induced before rubeosis is detected.

Preglaucoma stage: rubeosisiridis

Characterised by normal IOP unless pre- existing chronic open angle glaucoma is present.

SLE - dilated tufts of pre- existing capillaries and fine randomly oriented vessels on surface of the iris near the pupillary margin. Most commonly first seen in peri pupillary region. In CRVO and diabetic retinopathy it may be first seen in the angle.

Histology - New vessels are characterised by having thin fenestrated walls, arranged in irregular pattern.

Open angle glaucoma stage

All rubeosis does not lead to NVG, they may resolve spontaneously. Incidence of NVG in diabetic patients with rubeosisiridis is 13-41%. In vascular occlusive disease this occurs typically after 8-15 months. This called as 90day glaucoma.

On SLE- AC reaction, sometimes hyphaema is seen. Gonioscopy- angle open and neo vascularisation intense . IOP–elevated.

HPE- fibro vascular membrane covers the angle , anterior surface of iris and even extend into posterior surface

STAGES OF NEOVASCULAR GLAUCOMA



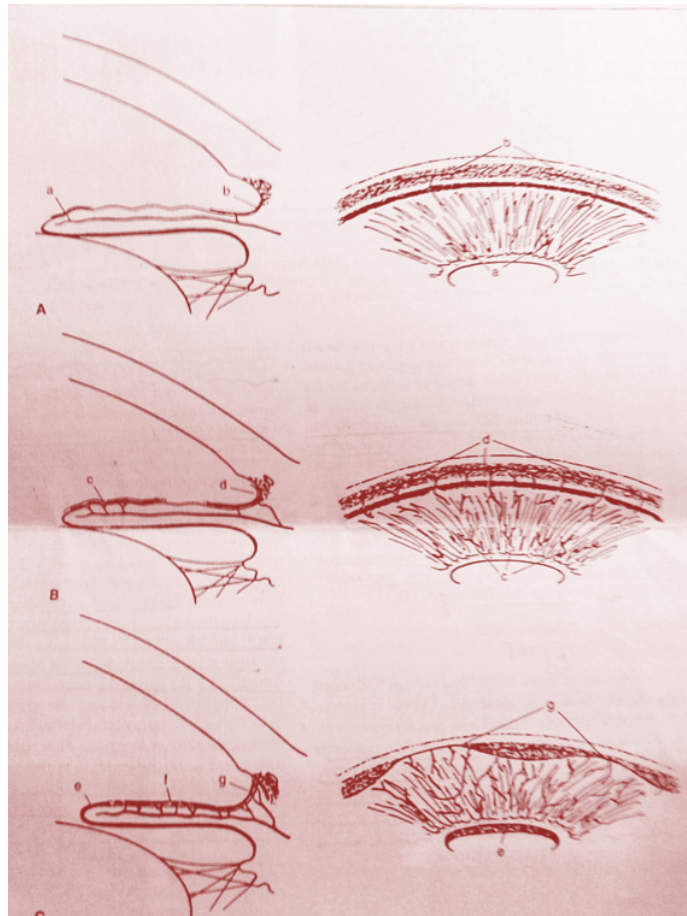

A. RUBEOSIS ATAGE

B. OPEN ANGLE STAGE

C. ANGLE CLOSURE STAGE

Angle closure glaucoma stage

SLE- Iris stroma smooth, glistening and flattened. Ectropion uvea is frequently seen. Gonioscopy – angle- PAS formation with eventually total synechia present.

DIFFERENTIAL DIAGNOSIS

Angle closure glaucoma- acute stage.

Glaucoma associated with anterior uveitis- Eyes with uveitis do not have new vessels but dilatation of normal vessels may be found.

Fuchs heterochromic iridocyclitis- New vessels in angle with filiform haemorrhages on paracentesis with heterochromia present.

D/D Must include other causes of iris distortion and PAS such as ICE syndrome and old trauma.

DIFFERENCE BETWEEN NEW VESSELS AND NORMAL IRIS VESSELS

Normal iris vessels

Never crosses the scleral spur, located in the stroma, typical radial arrangement.

New vessels

Crosses scleral spur, located on surface with irregular arrangement, do not follow radial pattern.

MICROSCOPICALLY

New vessels-thin walled with irregular endothelium, lack of endothelial tight junction and lacks pericytes present. It arises from normal arterioles in the iris and ciliary body and leak fluorescein.

PHASES OF NEOVASCULARISATION OF IRIS AND NVG

1. Early iris neovascularisation

Tiny tufts of new vessels appear at the pupillary margin, difficult to detect .

2. Moderate iris neovascularisation

New vessels extend towards the angle and sometimes joining the dilated vessel at the collerate.

3. Advanced iris neovascularisation with angle neovascularisation

New vessels reach the angle and join the circumferential ciliary body artery. New vessels emanate from this artery and cross over the sclera spur into the trabecular meshwork where arborisation occurs. A fibrovascular membrane accompanying these vessels, all though invisible on gonioscopy mayblock enough of trabecular meshwork to cross the secondary form of open angle glaucoma.

4. Advanced NVG with synechial angle closure with contraction of fibrovascular membrane

This results in PAS and synechial angle closure.

Radial traction along the surface of iris results in ectropion uvea.

AETIO PATHOGENESIS OF NVG

STAGES OF ANGIOGENESIS

1. Increased endothelial cell permeability – VEGF
2. Breakdown of basement membrane and ECM-FGF
3. Endothelial buds through basement membrane and ECM-
VEGF, PGP
4. Endothelial cell migration VEGF, FGF
5. Endothelial cell branching and lumen formation – FGF

MICHALION first postulated - existence of vasoformative factors X which control the normal development of new vessels during embryogenesis. WISE – states retinal capillary lumen obstruction resulted in hypoxia of the retinal cells, which produces a vasopromotive factor. ASHTON – formulated that vasoformative factor which diffuses anteriorly to cause iris angiogenesis.

A vast number of factors have been postulated as being initiators, messengers or mediators of angiogenesis such as, biogenic amines - histamine, Ach, serotonin, PGE1, activatedleucocytes, activated macrophages and angiogenin. There is a fine balance between factors which stimulates and inhibit blood vessel formation which gets altered in hypoxia. Neo vascularisation begins as endothelial budding from capillaries of minor arterial arcadeat the pupillary margin.



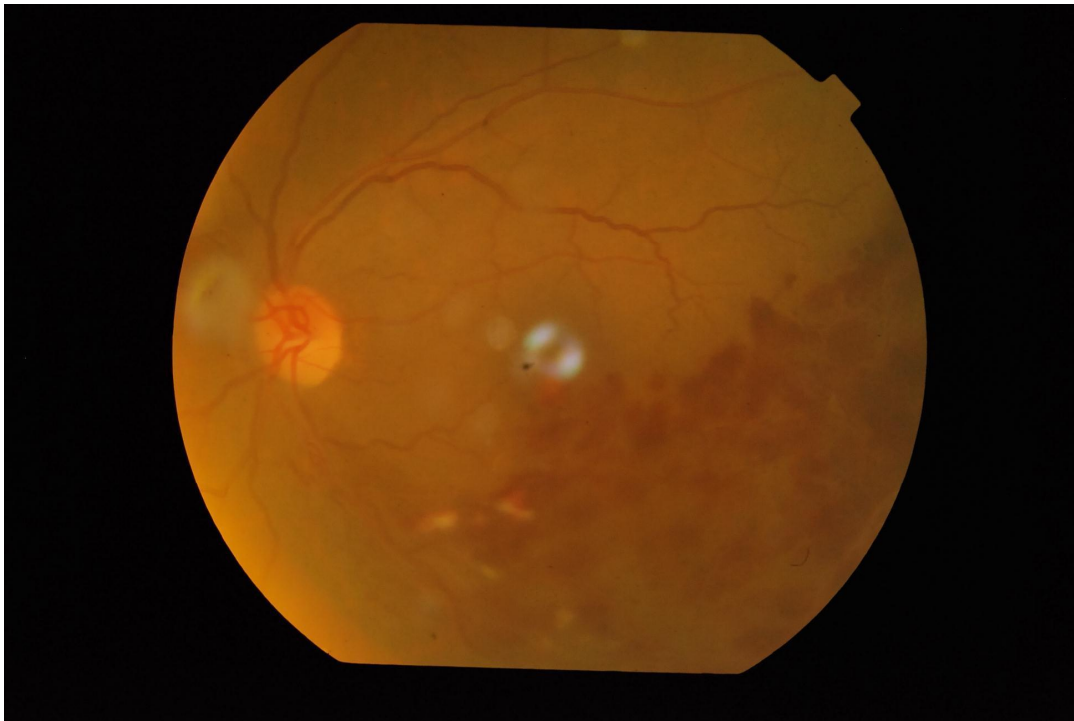

BRANCH RETINAL VEIN OCCLUSION



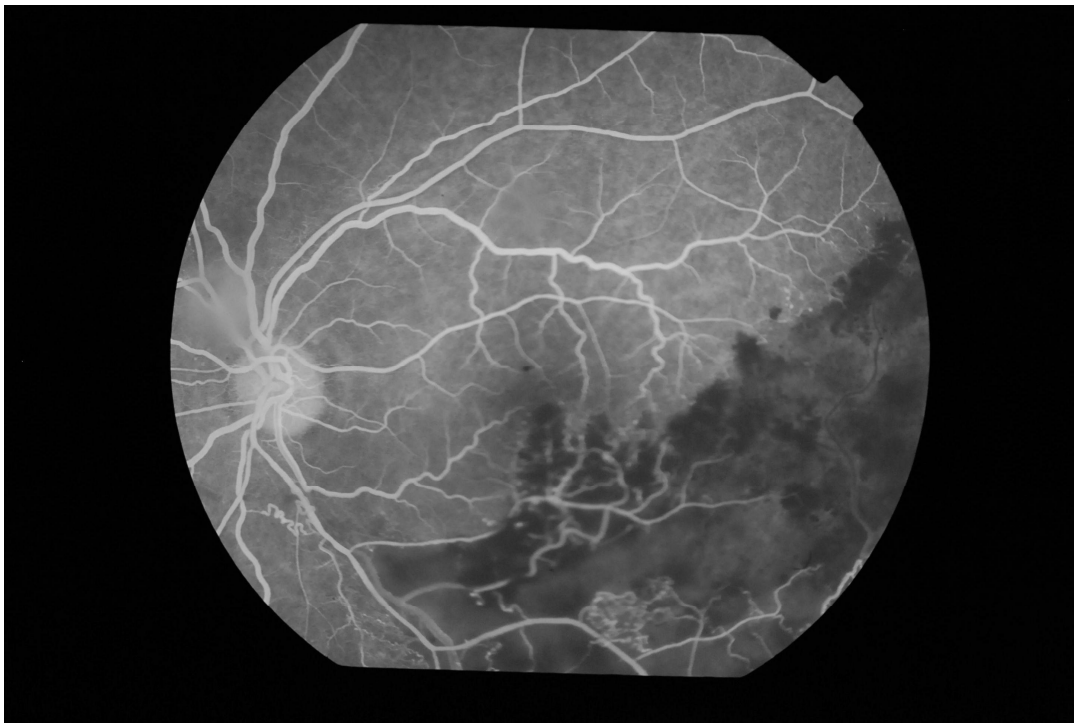

BRANCH RETINAL VEIN OCCLUSION – FFA



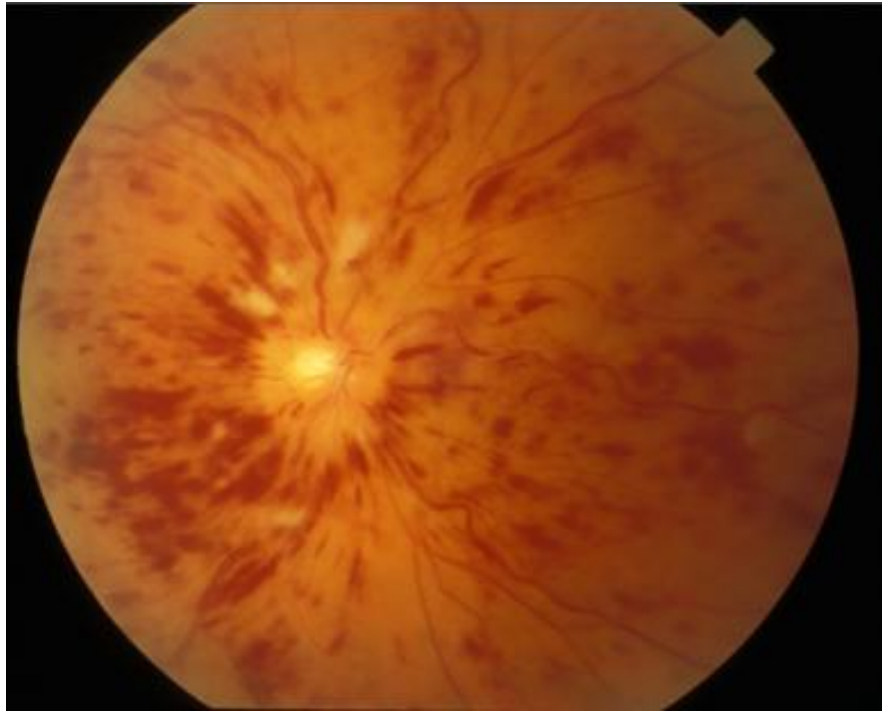

CENTRAL RETINAL VEIN OCCLUSION



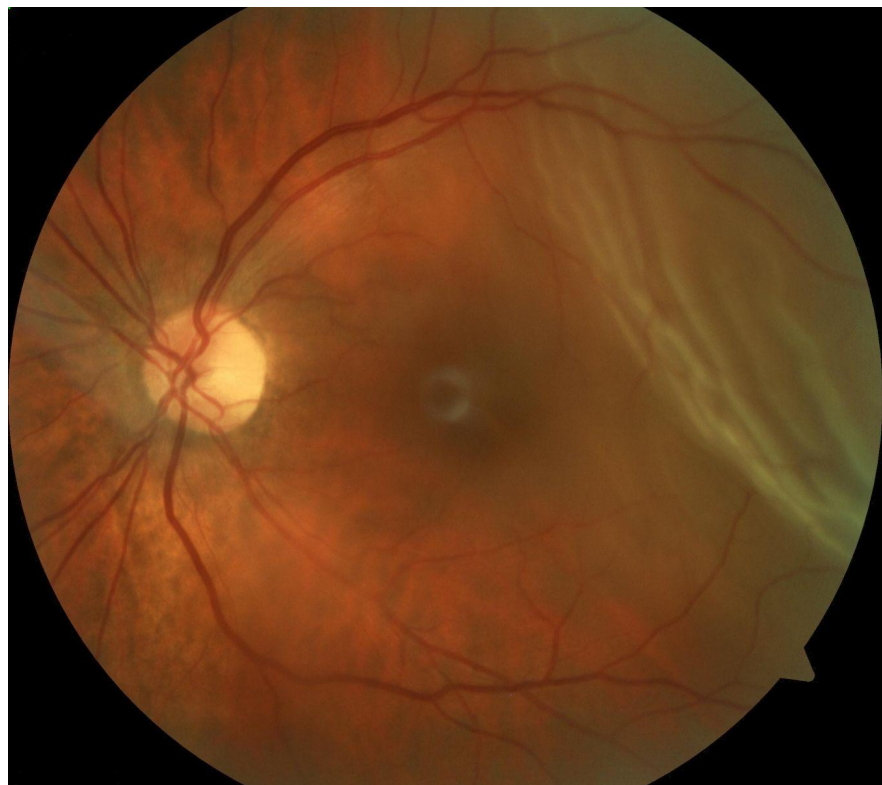

RHEGMATOGENOUS RETINAL DETACHMENT

Fibrovascular membrane is a proliferative myofibroblast. This leads to the development of ectropion uvea, formation of PAS - synechial angle closure.

1. CRVO

Accounts 28% of rubeosis iridis cases. It is either most common or second most common cause of NVG. Optic disc cupping, elevated IOP, HT, DM, Male are the risk factors².

2. DIABETIC (PDR)

One of the most common cause of NVG accounting for 1/3 of case. Incidence of rubeosis iridis after pars planavitrectomy– 25 to 42% whereas NVG 10 to 23%. It occurs mainly in aphakic patients than phakic. Retinal detachment after vitrectomy, cataract surgery also increase incidence of NVG in diabetic patients³.

3. POST CATARACT EXTRACTION NVG

Surgical procedures such as cataract extraction with vitrectomy in DR increase the risk of development of NVG. It is greater in ICCE than ECCE due to easier passage of angiogenesis factor from the posterior to anterior segment due to loss of diffusion barrier. Adequate PRP should be done in any DM patients with early PDR before cataract extraction is performed.



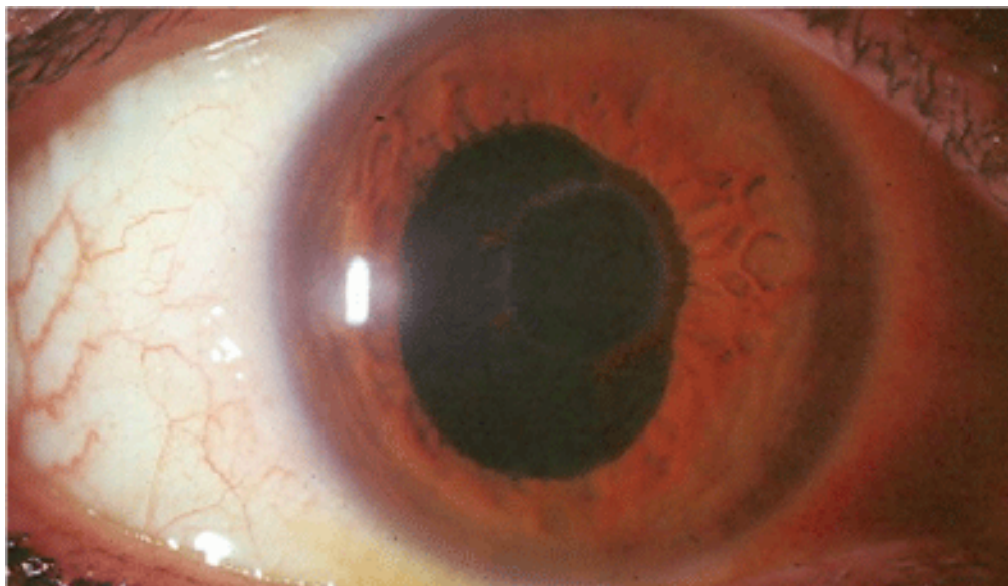

CHRONIC UVEITIS



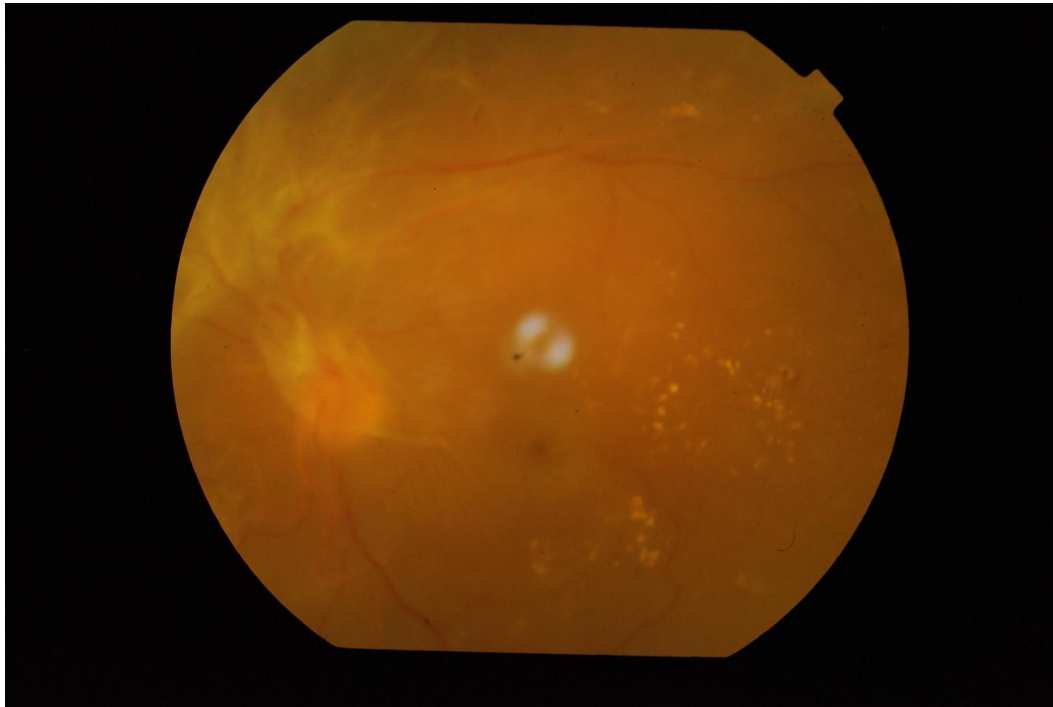

PROLIFERATIVE DIABETIC RETINOPATHY



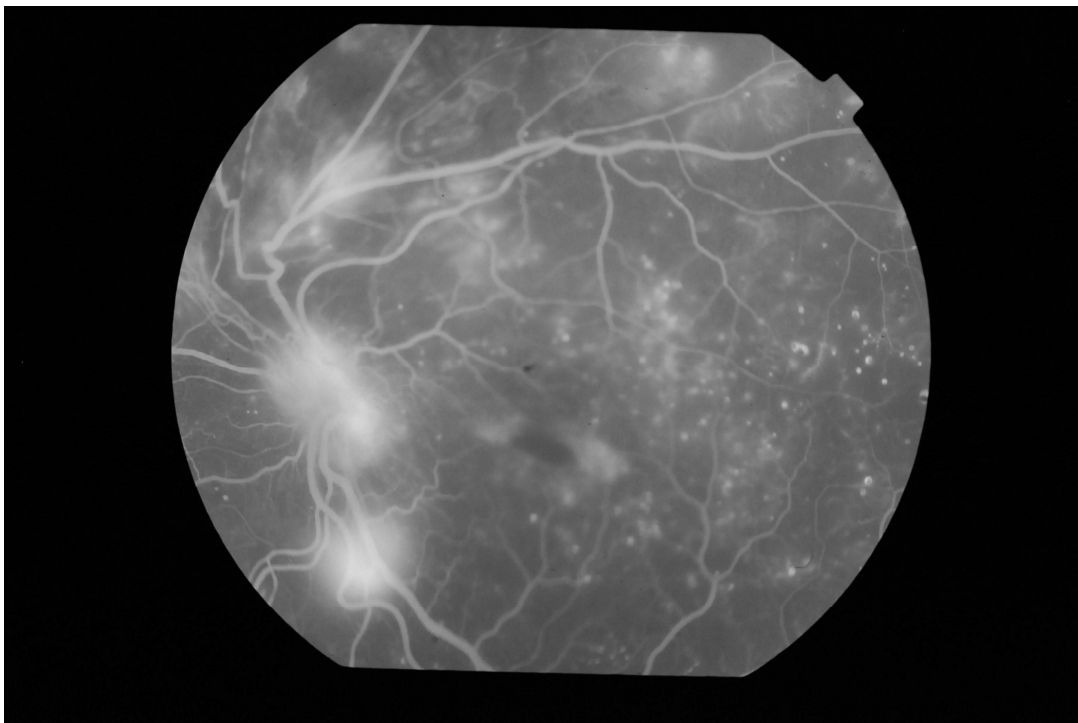

PROLIFERATIVE DIABETIC RETINOPATHY - FFA

4. EXTRA OCULAR VASCULAR DISORDERS

Carotid artery obstructive diseases is probably third most common cause of NVG incidence 13%. Carotid cavernous fistula also cause decrease ocular perfusion leads onto NVG.

5. CRAO

7-15% with CRAO will develop NVG. But some have concomitant carotid artery occlusive disease. Although PRP may have some effect in reducing the incidence of NVG, it is not as such as much as effective in CRVO or DM.

6. INTRAOCULAR TUMORS

Ellett noted the association between untreated malignant melanoma and NVG. Occurrence of iris neovascularisation correlates with increased tumour size, tumour necrosis and extent of RD, and duration of tumour. Children with opaque media and iris neovascularisation or NVG one must consider occult retinoblastoma.

7. UVEITIS

One of the most common cause of iris neovascularisation and NVG. Incidence 11%. It can result in inflammatory membrane that stretches across the angle, the contraction of which results in secondary angle closure glaucoma. Fuchs heterochromic cyclitis vessels are thin walled, fragile, increased tendency to bleed easily,

either spontaneously or as a consequence of sudden lowering of IOP or by gonioscopy.

8. MISCELLANEOUS

Irradiation, sickle cell retinopathy , coats disease....etc

CLINICAL FEATURES

Symptoms :

Pain/ watering / redness / photophobia and defective vision.

Signs:

Conjunctiva – CCC(+)

Cornea – hazy cornea, thickening, oedema, vascularisation, bullae,

Iris – Neovascularisation, loss of pattern, atrophy. Iris neovascularisation at pupillary margin is the earliest sign of NVG.

AC – Flare/ cells / Hyphaema .

Angle – New vessels / Fibrovascular membrane / PAS.

IOP- stony hard. Tension around 40-80mm Hg.

FUNDUS – findings of DR / CRVO / CRAO / Tumours / RD.

VISION- usually Hand movements to NO PL.

GRADING OF NEOVASCULARISATION





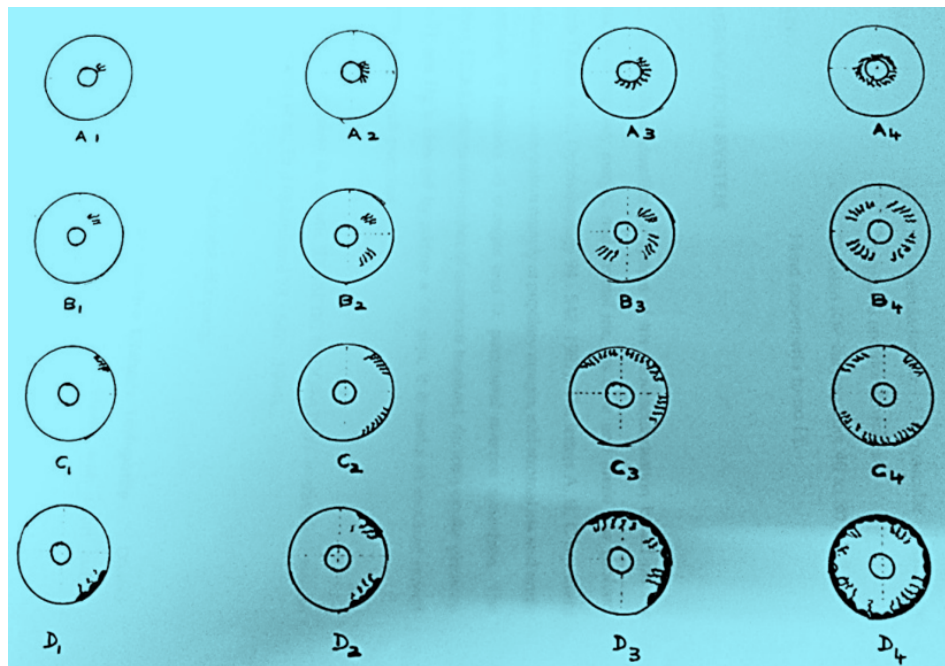

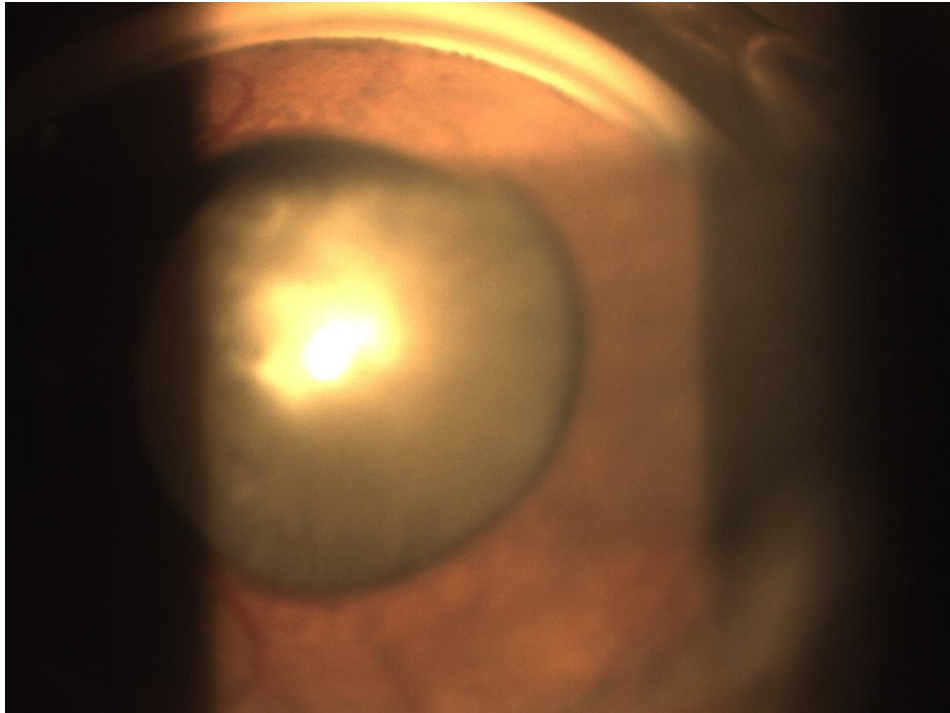

ANGLE NEOVASCULARISATION



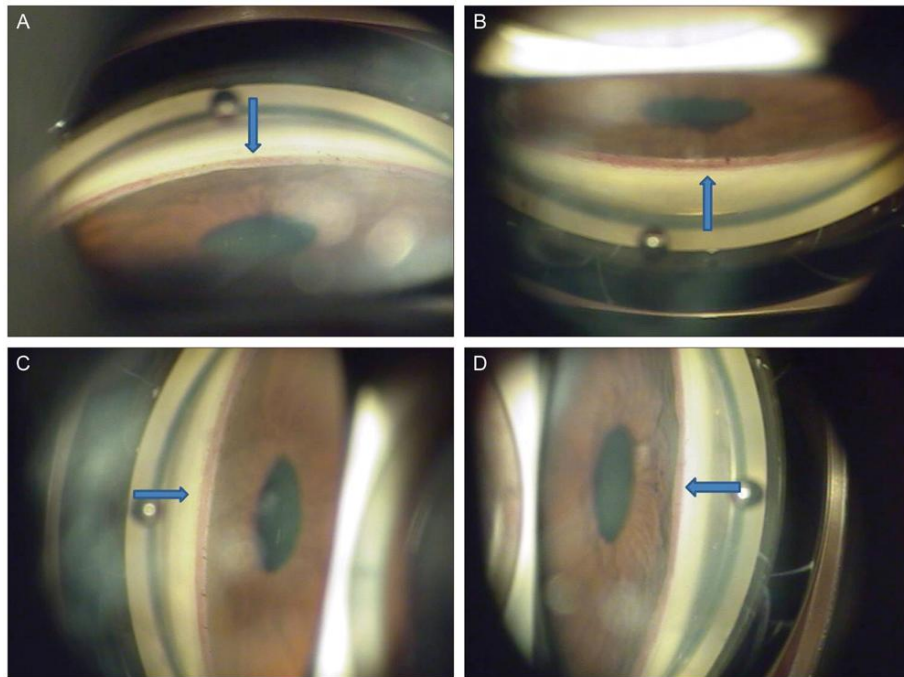

ANGLE NEOVASCULARISATION IN ALL QUADRANTS

CLASSIFICATION AND GRADING OF NEOVASCULARISATION

Grading based on evaluation of pupillary margin, mid stromal iris, iris base and angle .

A – at pupillary margin B – mid stromal iris, C – mid stromal iris and angle, and D indicate PAS. Numbers grade 1,2,3,4 indicates number of quadrants involved. IOP greater than 21 mm Hg is denoted by adding a + sign. Diabetic iridopathy is classified as grade 4.

GRADE 0: No diabetic iridopathy

GRADE 1: Non proliferative diabetic iridopathy (dilated pupillary and stromal capillaries with short lasting fluorescence)

GRADE 2 : Proliferative diabetic iridopathy – new vessel at pupillary margin and or stroma(filling rapidly with the dye and leaking equally, promptly and diffusely).

GRADE 3 : Neovascular glaucoma

INVESTIGATIONS

FFA – to evaluate new vessels and large areas of capillary non perfusion

B SCAN ULTRASOUND – Revealing occult malignancy presenting as NVG and shown to be considered for all cases in which the cause of anterior neovascularisation is unclear and fundus cannot be visualised.

GONIOSCOPY– To evaluate for new vessels and fibrovascular membrane in the angle.

TONOMETRY – To assess IOP.

SLIT LAMP WITH 90D – To evaluate posterior segment

VISUAL FIELDS(if possible)

PROPHYLAXIS (CHANDLER)

Key stone for prevention of NVG is retinal ablation in which by means of photocoagulation or cryotherapy, retinal tissue is destroyed leading to inhibition and even reverse the new vessel proliferation in anterior segment .If media opacities present -retinal cryoablation is the alternate approach- effective in reducing anterior segment vasoproliferation.

GONIO PHOTOCOAGULATION

Meticulous application of small laser burns to the trunk of new vessels as they cross the ciliary body and sclera spur – blanching of fine vascular network.It interrupts a critical tissue response to the angiogenic stimulus while retinal photocoagulation appears to reduce the stimulus itself⁴.

PAN- RETINAL PHOTOCOAGULATION

Is effective in prevention of rubeosis due to CRVO and PDR.

Prophylactic methods are only performed for ischemic CRVO only in the event that anterior segment neovascularisation develops. Central retinal vein occlusion study concluded that PRP is the effective treatment for neovascularisation of anterior segment caused by ischemic CRVO. Even after standard course of PRP, careful monitoring of iris and angle so that further retinal ablation can be done if new vessels develop.

TREATMENT

EARLY STAGE

1. Treatment of the underlying cause⁵
2. MEDICAL TREATMENT : Based on aqueous suppressants such as Carbonic anhydrase inhibitors, beta blockers, apraclonidine
3. Supplementation with Anti- inflammatory therapy – steroids
4. Cycloplegics – 1% atropine to reduce the pain and ciliary spasm
5. Pan Retinal Photocoagulation
6. Endophotocoagulation
7. Pan Retinal Cryotherapy
8. Goniophotocoagulation

PANRETINAL PHOTOCOAGULATION (PRP)

PRP introduced by Meyer Schwickerath in 1955 to treat diabetic retinopathy. Mechanism - panretinal photocoagulation must eliminate the

TREATMENT ALGORITHM OF NVG



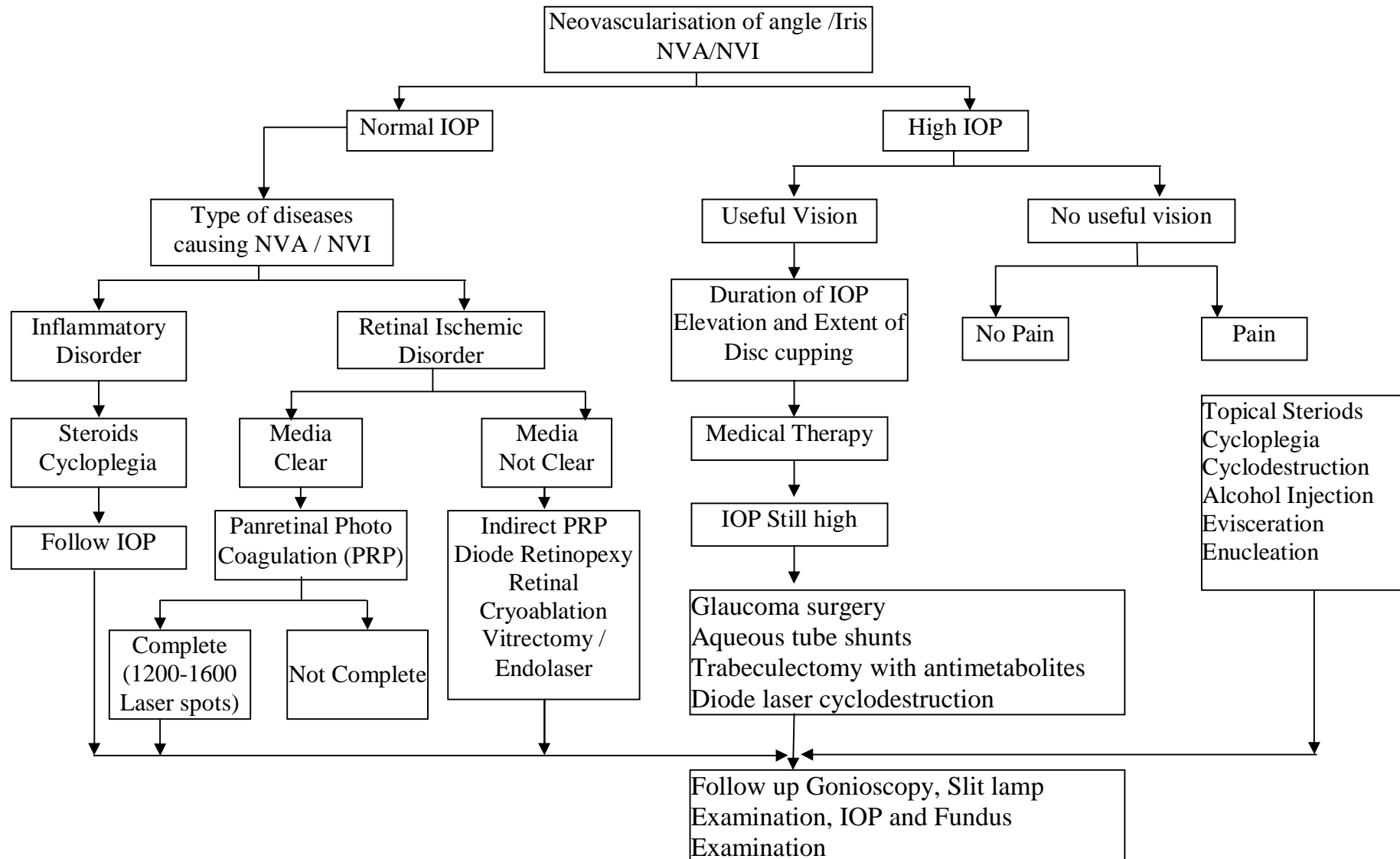

source and /or antagonize the effect of the angiogenesis factor. The effectiveness of various lasers depend on the amount of retina treated than the type of laser employed. Argon laser selectively damages the outer higher oxygen consuming layer namely photoreceptor- retinal pigment epithelium complex. Alteration of retinal pigment epithelium layer in photocoagulation results in increase release of inhibitor of vascular proliferation and neovascularisation. A total of 1200- 1600 burns, 500 microns in size should be applied randomly over the peripheral retina.

When adequate panretinal photocoagulation is performed early in the course of iris neovascularisation there is ample documentation that there is regression of iris vessels in CRVO, diabetics and even in carotid occlusive disease⁶.

Endophotocoagulation: Intraoperatively, endophotocoagulation with argon laser can be just as effective as standard photocoagulation especially during vitrectomy .

Panretinal Cryotherapy: In cases where the dioptric media is too hazy to allow adequate photocoagulation, there is a role for panretinal cryotherapy. A 360 degree peritomy is done and four recti isolated. A 2.5mm retinal cryoprobe with first row of application just anterior to the equator . Three spots between each rectus muscle and two additional rows placed posteriorly. -70 degree C application for 5-10 secs used. Potential complications include traction and exudative retinal detachment and vitreous haemorrhage. This procedure

produces more inflammation and blood retinal breakdown than photocoagulation. Anterior retinal cryoablation is also mode of management which is considered a useful preliminary procedure prior to seton surgery.

Laser Goniophotocoagulation : It is indicated in patients with active and progressive angle neovascularisation despite previous panretinal photocoagulation . Laser goniophotocoagulation is best viewed as an adjunct to panretinal photocoagulation . New vessels are treated as they cross the scleral spur, the ciliary body and base of the iris. The setting include 100-200 microns spot size, 200-600 mV power of 0.2 sec. Duration. Transient iritis and hyphaema may occur.

THERAPEUTIC-LATE STAGE : Late stage of neovascular glaucoma is when synechial angle closure has occurred.

Panretinal Photocoagulation: Though synechial angle closure cannot be reversed, panretinal photocoagulation or parental cryotherapy should still be performed to eliminate the stimulus for new vessel formation. At least 3-4 weeks should elapse between panretinal photocoagulation and filtering surgery.

Medical Therapy : Medications that decrease aqueous production such as topical beta blockers and carbonic anhydrase inhibitors are beneficial but do not lower intra ocular pressure to a normal range in the face of a closed angle .

Osmotic agents can be used intermittently to clear the cornea. The most important medications are 1% atropine and topical steroids.

Conventional Filtering Surgery: Patients with neovascular glaucoma tend to experience early failure of filtering surgery with closure of fistula and scarring of bleb within first few post operative weeks. The presence of active neovascularisation leads to late bleb failure through conjunctival scarring at the filtration site. Intra operative and post operative haemorrhage are major complications.

Before the advent of panretinal photocoagulation, electrocautery iridotomy non penetrating eye diatheramy were performed to control bleeding during surgery. Whatever the surgical procedure, pre-operative panretinal photocoagulation should be performed whenever possible⁷. After adequate panretinal photocoagulation, topical atrophine and steroids, a full thickness procedure such as trephine or guarded procedure such as trabeculectomy may be performed. The results are same regardless of the type of surgery. A preplaced paracentesis allows slow decompression of a firm eye, irrigation of blood from the anterior chamber if necessary and reformation of anterior chamber and filtration bleb at the end of the procedure. Allen showed a success of 67% success being defined as an intra ocular pressure less than 25 mm Hg. Post operatively the filtration bleb tends to be limited in size, less succulent and often has a characteristic ring of conjunctival and episcleral vessels which delineate base of bleb.

Pars plana Trabeculectomy : This can only be performed in an aphakic eye that has undergone a pars plana vitrectomy. The operation is similar to a conventional trabeculectomy but the scleral flap is fashioned over the pars plana. A piece of deep scleral tissue and ciliary body are excised together with any residual vitreous. The risk of haemorrhage is small as the engorged vessels in the anterior segment remain undisturbed. This procedure is usually performed for neovascular glaucoma following pars planavitrectomy in a diabetic eye.

Pharmacological modulation of filtering surgery

5-Fluorouracil and mitomycin - C are used as pharmacological modulators in neovascular glaucoma. It is used in neovascular glaucoma cases for its prevention of impending bleb failure, and to reduce the vascularisation of bleb. It increases the success rate (60% to 90%) in eye that are at risk of failure⁸.

5- Fluorouracil

5- Fluorouracil is a pyrimidine analog. Inhibits the enzyme thymidylatesynthetase thus impending DNA synthesis⁹. Commercially available – 1 ampoule- 500mg in 5ml or 250mg in 2.5ml. Intra operative dose – 50mg/ml. Dose : after surgery 5mg is injected twice daily subconjunctivally for 1 week and then 5 mg once daily in the 2nd week.

Mitomycin C

Mitomycin C is an alkylating ,antitumour antibiotic that interrupts DNA replication. Isolated from *Streptomyces caespitosus*. It inhibits fibroblast proliferation and subsequent scar formation. Dose : Sponge soaked in 0.2 mg/ml. Duration 2-4 min. Available in powder form 1 vial= 2mg or 10 mg.

Indications:

1. Young patients - < 40 yrs
2. Secondary glaucoma- uveitic, NVG, aphakic, post keratoplasty.
3. Failed trabeculectomy.
4. High preoperative IOP > 35 to 40mmhg at presentation.

Complications:

1. Cataract
2. avascular bleb
3. bleb leak
4. Bleb dyesthesia- cystic overhanging or elevated bleb
5. Hypotony- hypotonusmaculopathy, choroidal detachment, shallow anterior chamber.
6. Risk of endophthalmitis.

Mitomycin C has a greater effect on post operative pressure reduction than 5 FU¹¹.



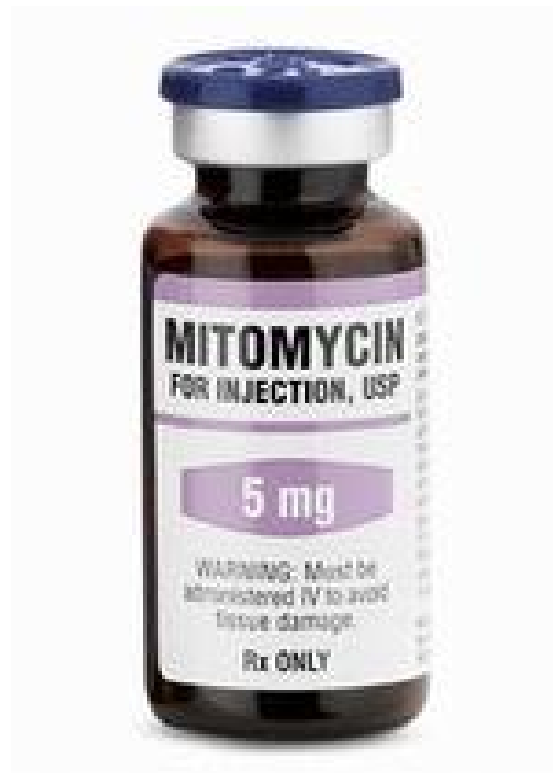

MITOMYCIN



OLOGEN

OLOGEN IMPLANT:

It is a biodegradable (90-180 days) collagen implant-porous matrix of cross linked atelocollagen and glycosaminoglycans. It is available in 6mm×2mm, 10mm×10mm×2mm. Mechanism: modulation of wound healing. Reorganisation of newly formed fibroblast and adjacent extracellular substances. Acts as a spacer between conjunctiva and sclera maintaining the patency of subconjunctival space. It is placed directly over the scleral flap and it influences the healing process.

Advantages: Increases the success rate by reducing the fibrosis¹². It maintains functional bleb with normal conjunctiva. Minimal rejection – as there is no immune response. Ready to use. Easy to handle. Post surgical infection is minimal as the surface immunity of conjunctiva is not altered.

VALVE IMPLANT SURGERY:

One of the major problems in neovascular glaucoma is failure of filtration bleb through conjunctival- Tenon's capsule – episcleral scarring. Setons are synthetic devices that are used in glaucoma surgery to maintain a patent drainage fistula¹³.

Aims : 1. To prevent closure of fistula. 2. To prevent fibrosis of subconjunctival Tenon's tissue bleb site. 3. Provide a shunt for aqueous from the anterior chamber to the suprachoroidal space and sub Tenon space¹⁴.

DIFFERENT SHAPES OF OLOGEN



**ologen[®] CM
Regenerative
approach**



Highly porous scaffold provides spacious biological binding sites for fibroblasts which enables scar-less healthy tissue regeneration

**MMC
Cytotoxic
approach**



Non-selective cell death and apoptosis results in scar-less wound healing with thin avascular epithelium

Various materials including horsehair, silk, tantalum, platinum, supramid, gelatine, silicon have been used as setons.

Types : A. Translimbal aqueous drainage from anterior chamber to anterior chamber to anterior subconjunctival space. Eg. Drupin Denver Valve (Standard).

B. Translimbal aqueous drainage from anterior chamber into a posterior subtenon reservoir. Eg. Molteno implant, Schocket Implant (anterior chamber tube shunt to encircling band) ACTSEB, Joseph Valve, Long Krupin Valve.

C. Aqueous drainage from anterior chamber to supra-choroidal space through a cyclodialysis cleft. Eg. Modified Schocket Implant.

MOLTENO IMPLANT:

Molteno was the first investigator to clinically developed a translimbal implant connected to posterior located collecting reservoir.

Implant : It consists of a silicone tube with an outer diameter of 0.63mm and inner diameter of 0.33 mm that connects to the upper surface of a thin acrylic plate 13mm in diameter which acts as a collecting reservoir. The plate's surface is concave and fits snugly on to the sclera surface between two rectus muscles. Edge of plate has a thickened rim 0.7mm in height that is perforated to permit suturing of the plate to sclera.

Mechanism : The plate promotes the formation of a vascular connective tissue that encapsulates the implant with formation of an aqueous filled cavity.

Advantages : 1. Production of posterior exit of tube from fibrotic obstruction . 2. An increase surface area for drainage of aqueous . 3. Distention of sub tenon space by the collecting reservoir, promoting formation of a large unilocular bleb in a free communication with anterior chamber. 4. Reduced probability of implant eroding through the conjunctiva owing to its sub tenon location. 5. More effective in controlling intra ocular pressure.

Types :

SINGLE PLATE MOLTENO IMPLANT(13mm diameter adult and 9mm diameter paediatric)

DOUBLE PLATE MOLETENO IMPLANT(13mm diameter adult and 9mm diameter paediatric).

KEIKI MEHTA VALVE

Introduced by Keiki Mehta. Very simple and effective device. 3 parts – tube, membrane valve, button. All made of medical grade silicon.

Important features:

1. BP or Body Pressure valve- when pressure of fluid in eye more than pressure of body tissues , valve open and allow fluid. It regulates flow.
2. Peaks on button- keeping conjunctiva and tenon's away from button to facilitate distribution of fluid around. Fluid can pass beyond button also, because there is no limiting ridge around. Effectively it has large absorption area of fluid to get absorbed back.
3. Soft and flexible button with rough upper surface – soft part – easy to implant , rough surface- create large surface and prevent sticking.

Three sizes- regular, small, large.

Procedure : first of all take out the tag inserted in to the valve then flush the shunt with normal saline with 27 gauge needle. No air bubble should be left inside the tubing and patency of shunt is also checked by flushing the tube.

Steps of surgery: A fornix based flap of conjunctiva and tenon is raised in supranasal or supronasal or supertemporal quadrant. Some surgeons prefer a limbus based flap with or without creating a sclera pouch. After ceuterization, plate is tucked into sub tenon space posteriorly and sutured to sclera, with its anterior border 9- 10mm posterior to the limbus. A rectangular half thickness 4×3mm sclera flap is dissected. The long silicone tube is cut bevel upto permit its extension 2-3mm into the anterior chamber. A 21 gauge needle is introduced into the anterior chamber parallel to this plane. Tube is directed through the needle track into anterior chamber. It is secured to the sclera by sutures. The sclera flap is closed and conjunctiva and tenon sutured.

COMPLICATIONS:

INTRAOPERATIVE: Bleeding, button holes, sclera perforation too posterior entrance into the anterior chamber, misdirection of tube in anterior chamber, flattened anterior chamber, suprachoroidal haemorrhage¹⁵.

POSTOPERATIVE: Hyphaema, flattened anterior chamber, prolonged hypotony, tube tip block by iris blood or vitreous, contract of tube with cornea iris or lens, erosion of tube through sclera and conjunctiva late failure from excessive fibrosis.



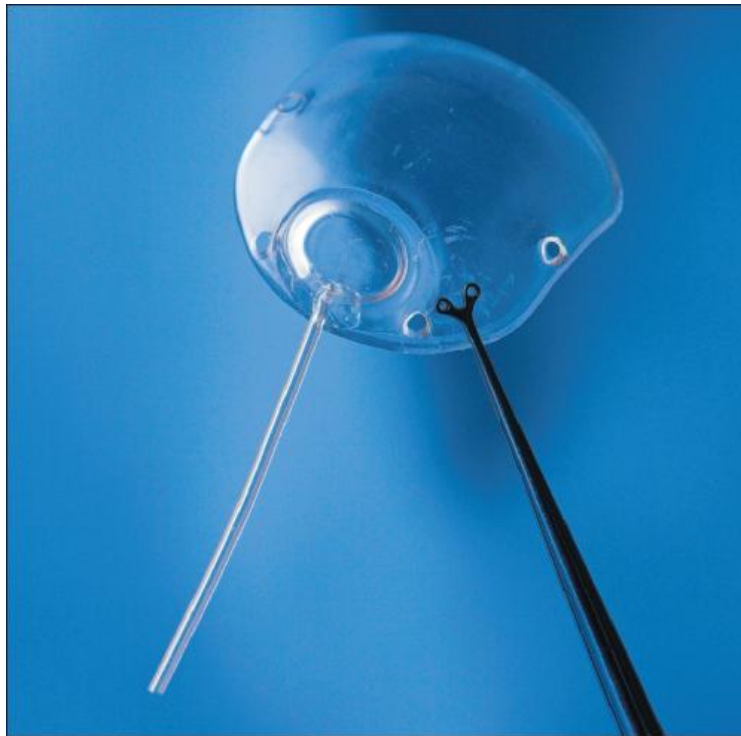

MALTINO IMPLANT



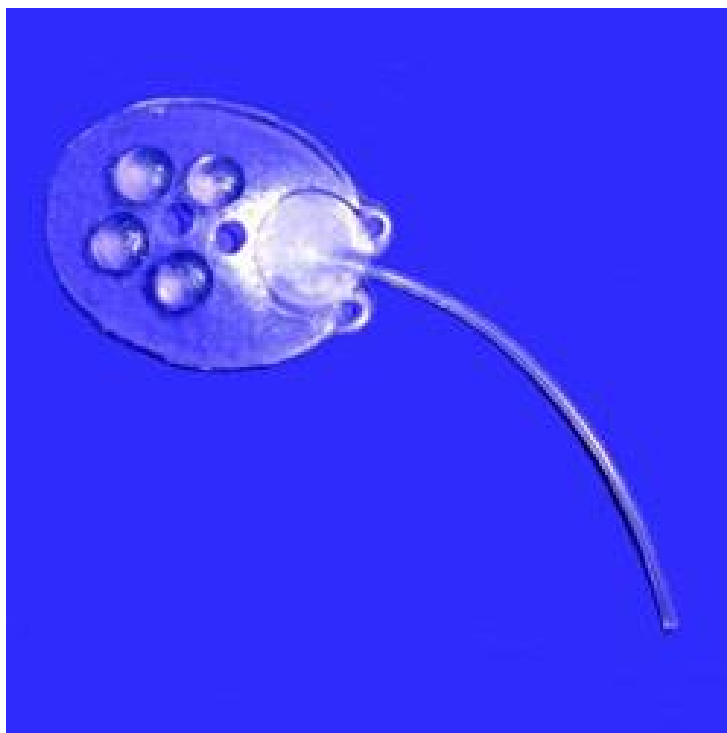

KEIKI MEHTA VALVE

ANTI-VEGF AGENTS

Many case reports have attempted to ascertain the value of intraocular anti-VEGF therapy with bevacizumab as an adjunctive treatment of iris neovascularization associated with glaucoma . These reports in patients with either diabetes or central retinal vein occlusion and associated neovascular glaucoma involved injecting 1.25-mg bevacizumab into the vitreous cavity¹⁶ or 1.0- to 1.25-mg bevacizumab in the anterior chamber before or concomitant with panretinal photocoagulation.

Virtually all treated eyes had significant regression of anterior segment neovascularization within 48 hours, many with a concomitant reduction in IOP. The injected medication was reported to be safe and well tolerated¹⁷. The effect of bevacizumab lasted for a number of weeks, and thereafter, new vessel formation was noted to resume in some eyes. Hence, it is important to proceed with panretinal photocoagulation as soon as practical to help prevent recurrent neovascularization. Intraocular injections of bevacizumab can be repeated, but how often eyes can be reinjected remains to be determined.

END STAGE NEOVASCULAR GLAUCOMA:

When there is total synechial angle closure and no useful vision, control of pain becomes the primary aim.

Medical: Combination of 1% atropine and topical steroids provide enough symptomatic relief.

Cyclodestructive procedures: Cyclodestructive procedures aim to decrease the ciliary process secretion of aqueous humour resulting in decrease intraocular pressure. This is achieved by selective destruction of the epithelial layers of the ciliary process or interruption of the blood supply to the ciliary body. Various modalities include cyclodiathermy, cycloelectrolysis, cycloanaemisation, cyclocryotherapy, trans sclera or trans pupillary laser cycloablation, trans sclera high intensity ultrasound, laser endophotocoagulation, cycloablation and excision of ciliary body.

Cyclodiathermy: involves diathermy application 1.5mm to 3.5mm from the limbus. It is less beneficial, more destructive and long term success is quite limited.

Cycloelectrolysis: introduced by Berens is a technique to create tissue decompensation using sodium hydroxide with galvanic energy to produce chemical dissolution of the ciliary process

Cycloanaemisation: involved disinsertion of horizontal rectus muscles and placement of eight to ten puncture sites at the insertion site to coagulate the long posterior ciliary arteries.

Transpupillary Laser Cycloablation: utilizes argon laser energy applied through a gonioscope to the visible ciliary processes, blanching and pigment disruption being the desired tissue response. Limitations include the need for adequate visualization of ciliary processes and that anterior tip of ciliary process is visualised, leaving a functional portion of untreated posterior ciliary process. Complications include haemorrhage and iritis. Setting includes 50-200 microns spot size, 600-1000 mw power for 0.1- 0.2 sec duration.

Neodymium YAG Transcleral Cyclophotocoagulation: uses 1064nm light which penetrates intact sclera and causes controlled destruction of ciliary processes. Complications include hyphaema, conjunctival oedema, corneal oedema, gas bubbles in anterior chamber, hypotony and vitreous haemorrhage. Setting includes 70 microns spot size, 0.5-4.2 power, 32-40 applications for a duration of 20m sec.

Laser Endophotocoagulation Cycloablation: involves applying argon laser energy to the ciliary body through an endolaser probe after cataract and vitreous surgery and allows to quantitate ciliary ablation.

Transcleral Ultrasound : involves application of a focussed high intensity ultrasonic beam that produces localised heating within the sclera and underlying ciliary body. Complications include scleral thinning, chronic inflammation, corneal changes, post operative pressure rise and phthisis bulbi.

CYCLOCRYOTHERAPY :Cyclocryotherapy was introduced by Bietti in 1950. De Roeth established Cyclocrotherapy as an effective form of treatment in advanced glaucoma.

The mechanism involves freezing of the ciliary processes which results in a marked decrease in the stromal vascularity and extensive disruption of pigmented and non pigmented ciliary epithelium, thereby reducing the aqueous tumour production¹⁸.

Cyclocryotherapy is indicated when medical therapy does not provide relief in end stage neovascular glaucoma. Cyclocryotherapy is contraindicated in neovascular glaucoma secondary to post inflammatory etiology.

The relief of pain is one of the major benefits of cyclocryotherapy and may occur despite persistent corneal oedema and high intra ocular pressure. GRANT attributed the beneficial effect to freezing of corneal nerves.

On Cyclocryotherapy, the area immediately under the probe is frozen and from this point, the freeze expands in all directions. The temperature of the ice ball is not the same at all points. If the temperature at the sclera is -80 degree C the average temperature at the ciliary body is -10 degree C because of the heat supplied by blood flow in ciliary body vessels.

Following retrobulbar anaesthesia, cryoprobe 3.5 – 4mm diameter is applied to the conjunctiva, with the nearest edge 2.5mm from limbus at a temperature of -

80 degree C. The probe is applied over 180 degree of the globe with approximately six equidistant points for a duration of 1 minute. Soluble dexamethasone is injected subconjunctivally in the area of the freeze. Topical steroids and topical 1% atropine are applied along with analgesics.

The full effect of cyclocryotherapy on intra ocular pressure becomes apparent after 4 weeks of treatment.

Complications include hyphaema, iridocyclitis, corneal dellen, synechiae formation, vitreous haemorrhage, macular oedema, choroidal detachment and phthisis bulbi.

RECENT ADVANCES

Verteporfin (Visudyne) is a light-activated drug used in photodynamic therapy (PDT). Once verteporfin is activated by light in the presence of oxygen, highly reactive, short-lived reactive oxygen radicals are generated. Light activation of verteporfin results in local damage to neovascular endothelium, resulting in vessel occlusion. So photodynamic therapy can be used safely and effectively in the early phases of Neovascular glaucoma to achieve angle neovascularisation obliteration and reduction of IOP.

PART II

COMPARATIVE STUDY OF DIFFERENT MODALITIES OF TREATMENT IN NEOVASCULAR GLAUCOMA

AIM OF THE STUDY

To analyze about comparative effect of Trabeculectomy with Mitomycin C/ Trabeculectomy with Ologen implant/ Glaucoma drainage device surgery in 25 cases of Neovascular glaucoma examined in Regional Institute of Ophthalmology, Government Ophthalmic Hospital, Chennai.

PRIMARY OBJECTIVE

To find out best method of treatment in this comparative study.

To assess the control of intraocular pressure, visual outcome, post operative complications in Neovascular glaucoma patients who are under different methods of treatment.

SECONDARY OBJECTIVE

To find out the etiological factors, mode of presentation and associated systemic conditions.

REASON FOR THE STUDY

Though a considerable number of Neovascular glaucoma cases attend various institutions, much importance was not given to analyse these cases because of poor functional recovery. There has been a considerable change in the line of management of Neovascular glaucoma after understanding the aetiopathogenesis in the past decade. Hence this study was suggested to find out the above aim .

MATERIALS AND METHOD

This prospective study was conducted on 25 Patients attending our Glaucoma clinic with Neovascular glaucoma were evaluated in terms of detailed history regarding onset, duration , presenting symptoms, ocular and systemic predisposing factors like diabetes , hypertension , vascular diseases and chronic uveitis was recorded .

A thorough evaluation of patients which included general and ocular examination was performed. Anterior segment examination by slit lamp biomicroscopy, tonometry, gonioscopy, visual acuity recording, fundus examination and in selected cases fundus fluorescein angiography and ultrasound examination was done. For suspected cases of diabetes and patients with family history of diabetes – fasting and post prandial blood sugar, urine for albumin and sugar was done.

INCLUSION CRITERIA:

- a] All patients with neovascular glaucoma of varied etiology.
- b] Patients who accepted treatment .
- c] Patients with vision more than perception of light, raised intraocular pressure, neovascularisation of iris, angle and elsewhere in fundus.
- d] Patients with a follow up period of at least twelve weeks

EXCLUSION CRITERIA:

- a] Patients with primary glaucoma.
- b] Patients with dilated vessels alone in iris without evidence of new vessels .
- c] Patients with other type of secondary glaucoma.

ANTERIOR SEGMENT EXAMINATION

Anterior segment was examined for the following details.

Cornea- keratic precipitates, bullous keratopathy, oedema, haziness and opacity, vascularisation.

Anterior chamber- hyphaema, flare, cells.

Iris – neovascularisation including grading, pattern ,atrophic patches, nodular thickening.

Pupil – reaction, posteriorsnechia, ectropionuveae, inflammatory membrane.

Lens – cataract ,pseudophakia , aphakia.

TONOMETRY

Intraocular pressure was measured with Schiotz tonometer with standard weights, Non contact tonometry, Goldmannapplanation tonometer whenever possible.

GONIOSCOPY

Angle assessment was done with Goldmann single mirror indirect gonioscopes and the following features were noted- grading of the angle by Shaffer's grading, presence and extent of neovascularisation and peripheral anterior synechiae. Grading of neovascularisation was done based on the extent of iris neovascularisation, angle neovascularisation, presence of peripheral anterior synechiae and the number of quadrants involved.

POSTERIOR SEGMENT EXAMINATION

Posterior segment examination was done in both eyes with direct, indirect ophthalmoscope, slit lamp biomicroscopy with 90D lens and goldmann 3 mirror fundus contact lens whenever the clarity of media permitted .

VISUAL FIELD

Visual field charting was not possible in the affected eyes due to poor visual acuity. Central and peripheral charting were done with Bjerrum screen and Automated perimetry in the fellow eye.

ULTRASOUND EXAMINATION

B scan were done in selected patients where posterior segment could not be visualised and assessed for presence of vitreous haemorrhage and retinal detachment .

SYSTEMIC EVALUATION

This included recording of blood pressure, fasting and post-prandial blood sugar, complete blood count, erythrocyte sedimentation rate and urine analysis for sugar and albumin.

MANAGEMENT

Medical treatment was started for all cases which included 0.5% timolol twice daily, oral acetazolamide 250 mg QID, oral glycerol 30ml twice daily(if not diabetic), topical steroids four times daily, 1% atropine (whenever indicated). 25 patients are divided into 3 groups for each method of treatment .

10 patients were treated with Trabeculectomy with Mitomycin C. It is an alkylating, antitumour antibiotic that interrupts DNA replication . Dose – sponge soaked in 0.2mg/ml. Duration 2- 4 min. Available in powder form 1 vial =2mg or 10 mg.

10 patients were treated with Trabeculectomy with Ologen implant. It is a biodegradable collagen implant porous matrix of cross linked atelocollagen and glycosaminoglycons. Its available in 6mm×2mm, 10mm×10mm×2mm. Mechanism: modulation of wound healing. Reorganisation of newly formed fibroblast and adjacent extracellular substances. Acts as a spacer between conjunctiva and sclera maintaining the patency of subconjunctival space. It is placed directly over the scleral flap and it influences the healing process.

5 patients were treated with Glaucoma drainage device implantsurgery(Keiki Mehta valve – Regular size). It provides shunt for aqueous from anterior chamber to suprachoroidal space and subtenon space.

FOLLOW UP PROCEDURES/ VISITS

All patients were re- examined first post operative day and then end of first week, 6 week and 12week. At each visit anterior segment examination by slit lamp biomicroscopy, Tonometry ,Gonioscopy, visual acuity recording, fundus examination were done. The control of intraocular pressure , visual outcome , post operative complications were assessed. Effect of different methods of treatment compared and best method of treatment was found out.

STATISTICAL ANALYSIS

All data were entered into the computer for the suitable statistical analysis. The statistical analysis were carried out by statistical package SPSSPC (STATISTICAL PACKAGE FOR SOCIAL SCIENCE). Paired and independent t- test was applied for the continuous data. One way analysis of variance was applied to find the significance between more than two groups . $p < 0.05$ was considered to be significant.

ANALYSIS AND DISCUSSION

4906 Glaucoma cases were detected in glaucoma clinic, Regional Institute of Ophthalmology, Government Ophthalmic Hospital, Chennai during the period June 2011- June 2013 and 25 cases of Neovascular glaucoma were selected for this study.

AGE INCIDENCE

Age Groups	Frequency	%
41-50	2	8
51-60	15	60
61 and above	8	32

Mean age of presentation was 59.04 years. (Range 41-70 years, S.D = 5.72). The mean age in diabetic Neovascular glaucoma was 58.66 years, Neovascular glaucoma secondary to vein occlusion 61.83 years, Neovascular glaucoma secondary to chronic recurrent uveitis 56 years.

In total the incidence of Neovascular glaucoma was maximum between 51-60 years.

The diabetic Neovascular glaucoma presented at a earlier age compared to Neovascular glaucoma secondary to vein occlusion.

SEX INCIDENCE

Sex	Frequency	%
Male	18	72
Female	7	28

The male to female ratio was 2.5:1 which shows that there was male preponderance of neovascular glaucoma in this study.

AGE AND SEX DISTRIBUTION



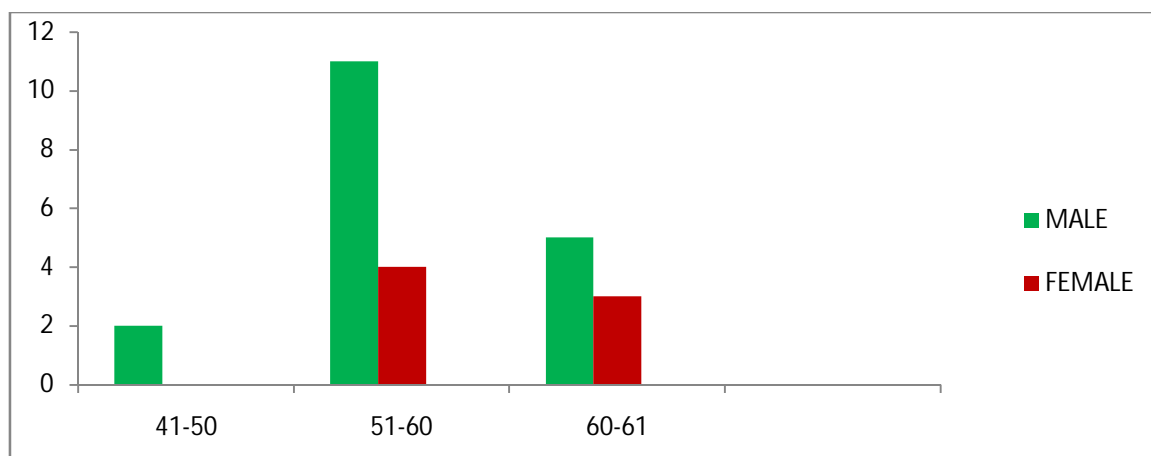

LATERALITY

Eye	Frequency	%
RIGHT EYE	16	64
LEFT EYE	9	36

The right eye was affected more (64%) than the left (36%).

CAUSES OF GLAUCOMA

Causes	Frequency	%
Proliferative Diabetic Retinopathy	12	48
CRVO	6	24
Recurrent anterior uveitis	2	8
Hypertension	1	4
others	4	16

PDR accounted for 48%, CRVO 24%, recurrent anterior uveitis 8%, hypertension 4%, others 16%.. Other causes included post traumatic (2), post-surgical (2) .Nowadays, post traumatic cause emerges significance in developing Neovascular glaucoma.



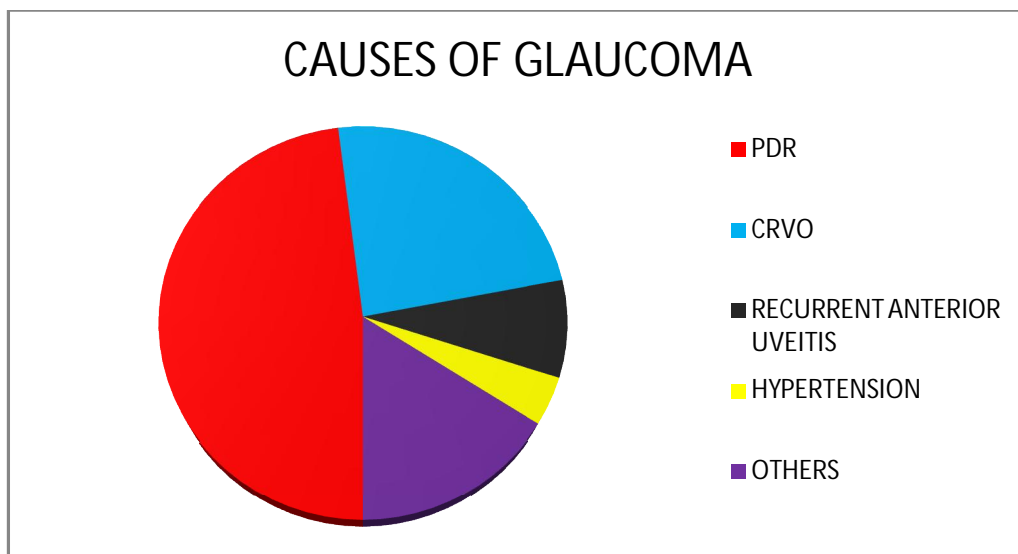

DURATION OF GLAUCOMA ILLNESS

Duration	PDR	CRVO	Uveitis	HT	Others	Total
0-6 months	-	5(20)	1(4%)	-	2 (8%)	8(32%)
7-12 months	5(20%)	1(4%)	1(4%)	1(4%)	1(4%)	9(36%)
> 1 year	7 (28%)	-	-	-	1(4%)	8(32%)

Most of the patients secondary to CRVO presented within 6 months which may be due to rapid development of neovascularisation process. 28% of diabetes presented after a year. This relatively late presentation may be due to less virulent nature of new vessels (TheGlaucomas Bruce Shields).

ANTERIOR SEGMENT

Cornea

Features	Frequency	%
Mild haziness	3	12
Oedema	18	72
Bullous keratopathy	1	4
Vascularisation	1	4
Keratic precipitates	2	8
Opacification	3	12
Iris pigments	3	12

Corneal decompensation was found in most of the cases reflecting the advanced stage of presentation and high intraocular pressure. Keratic precipitates were seen in group where Neovascular glaucoma occurred secondary to uveitis.

Iris

Feature	Frequency	%
Atrophic patches	5	20
Loss of pattern	8	32
Neovascularisation	25	100
Iris bombe	1	4

100% of patients had iris neovascularisation.

GRADING OF NEOVASCULARISATION

Grade	Diabetes No (%)	CRVO No (%)	Uveitis No (%)	HT No(%)	Others No(%)
A4	1(4)	-	-	-	-
B4	3(12)	1(4)	1(4)	-	2(8)
C2	-	1(4)	-	-	-
C3	4(16)	1(4)	1(4)	1(4)	1(4)
D3	-	-	-	-	1(4)
D4	-	3(12)	-	-	-



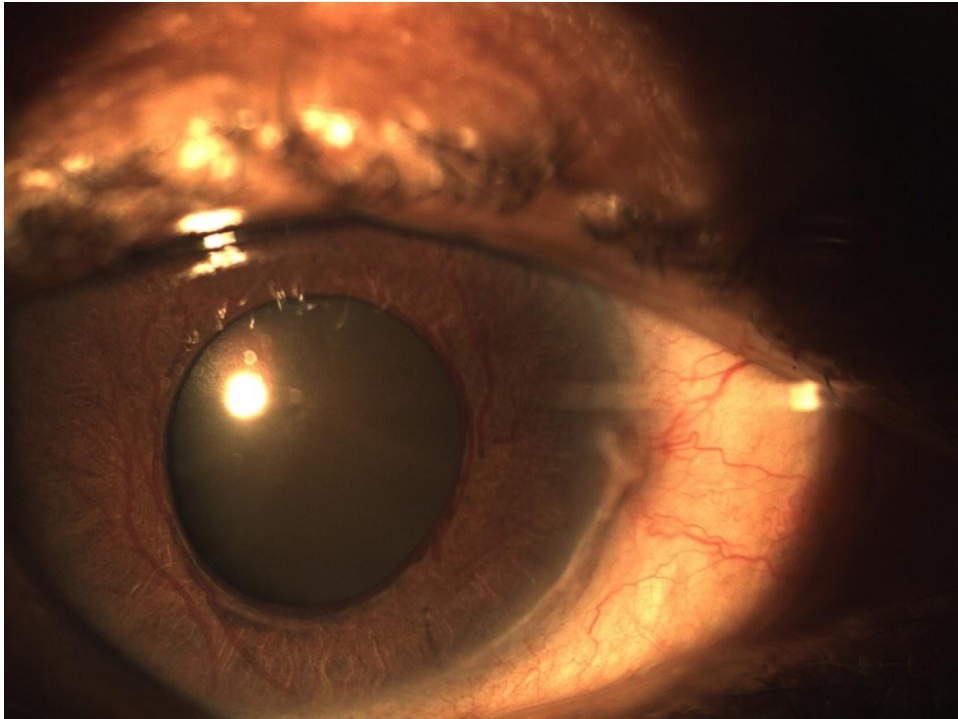

IRIS NEOVASCULARISATION



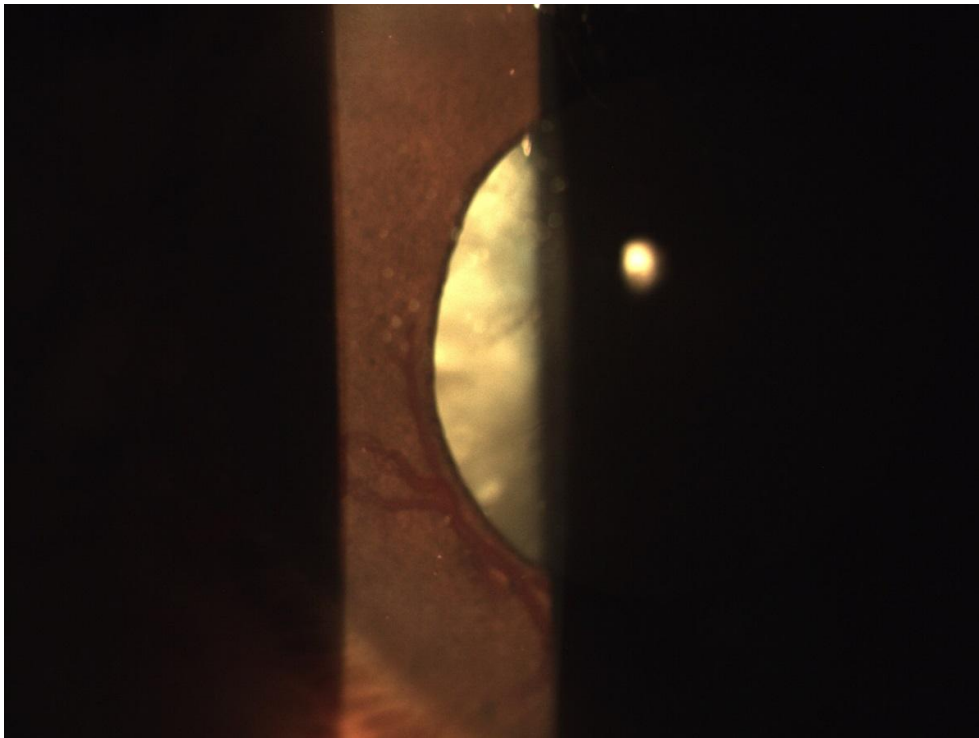

IRIS NEOVASCULARISATION – 7'O CLOCK POSITION

Out of the 25 patients only 21 patients grading was done. 4 patients grading was not possible due to advanced corneal decompensation. 13 patients had grade C and D. This reflects the advanced stage of presentation of Neovascular glaucoma.

Lens

Feature	Diabetes No(%)	CRVO No(%)	Uveitis No(%)	HT No(%)	Others No(%)
Mild haziness	1(4)	-	-	-	-
IMC	6(24)	4(16)	1(4)	1(4)	2(8)
MC	-	1(4)	1(4)	-	-
Aphakia	-	-	-	-	1(4)
PCIOL	4(16)	1(4)	-	-	1(4)
ACIOL	1(4)	-	-	-	-

Out of the 25 patients, 8(32%) were previously operated for cataract.

POSTERIOR SEGMENT EXAMINATION

Feature	Frequency	%
Clear view	1	4
Hazy view	17	68
No view	7	28
Diabetic retinopathy	8	32
CRVO	4	16
Hypertensive retinopathy	4	16

Out of 12 patients of diabetes 4 patients had no view of fundus due to cataractous changes and corneal oedema. 8 patients had evidence of proliferative diabetic retinopathy in both eyes. 2 patients had previous history pan retinal photocoagulation treatment in the fellow eye.

Out of 6 CRVO patients, 1 patient had no view of fundus due to mature cataract, 3 patients had both eyes hypertensive retinopathy changes, 1 patient had BE diabetic retinopathy changes, 1 patient had fellow eye retinal detachment with aphakia, 1 patient had CRVO coexisting with CRAO.

Out of 2 uveitic patients, 1 patient had BE- fundus- no view due to mature cataract. He is a known case of Hansen's disease. Anti leprotic treatment course completed 10 years back. Other patient had BE fundus- hazy view.

In 2post surgical and 2 post traumatic cases fundus - hazy view noted. In 1patient Bscan – shows evidence of vitreous haemorrhage.

VISUAL ACUITY

Vision	PDR	CRVO	Uveitis	HT	Others	Total
	No (%)	No (%)	No (%)	No(%)	No(%)	No(%)
PL	2(8)	3(12)	-	-	4(16)	9(36)
HM	4(16)	1(4)	1(4)	1(4)	-	7(28)
CFCF	1(4)	-	1(4)	-	-	2(8)
>CFCF	5(20)	2(8)	-	-	-	7(28)

Most of the patients having poor vision due to corneal decompensation , glaucoma progression and primary fundus pathology.

PRE TREATMENT INTRA OCULAR PRESSURE

IOP(mmHg)	PDR	CRVO	Uveitis	HT	Others	Total
	No %	No %	No %	No %	No %	No%
31-40	5(20)	2(8)	-	-	1(4)	8(32)
41-50	4(16)	2(8)	2(8)	-	2(8)	10(40)
51-60	1(4)	1(4)	-	1(4)	1(4)	4(16)
61 & above	2(8)	1(4)	-	-	-	3(12)

Mean pre treatment IOP was 45.76mmHg(Range 34to 69 S.D.10.70).

Mean IOP in diabetic group – 44.53mmHg, Mean IOP in CRVO group - 46.92mmHg and Mean IOP in uveitis group - 46.15mmHg.



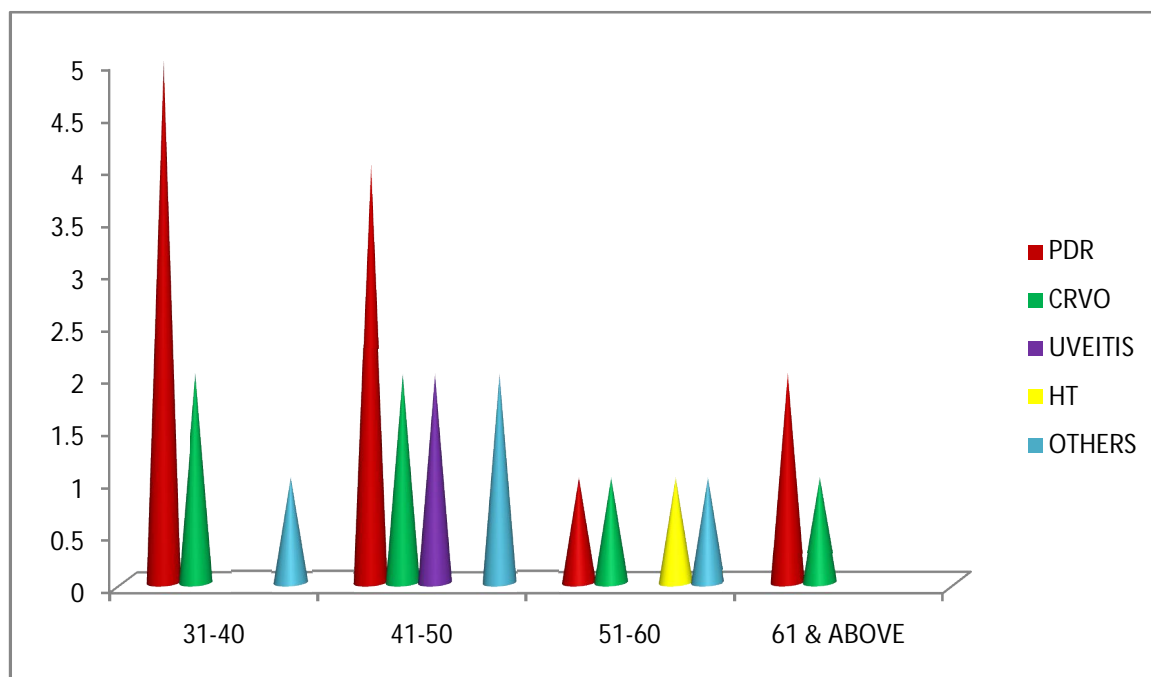

MANAGEMENT

Management	PDR	CRVO	Uveitis	HT	Others	Total
Trabeculectomy with MMC	3	2	1	1	3	10(40%)
Trabeculectomy with Ologen	8	2	-	-	-	10(40%)
Drainage implant surgery	1	2	1	-	1	5(20%)

There was no statistically significant difference between the three management modalities with respect to varied aetiology. Similarly there was no statistically significant difference of age, sex and laterality with respect to the three treatment groups.



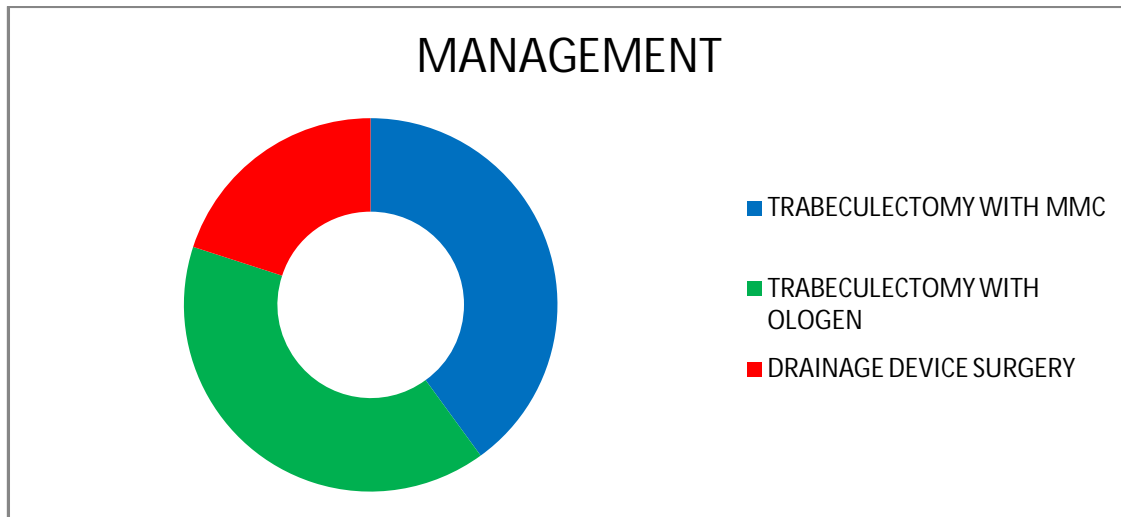

PRE TREATMENT INTRAOCULAR PRESSURE

IOP (mmHg)	Group I Trabeculectomy with MMC	Group II Trabeculectomy with Ologen	Group III Drainage implant surgery
31-40	2	4	2
41-50	5	4	1
51-60	3	1	1
61 & above	-	1	1

The mean pre treatment IOP in Group I was 47.36 mmHg (S.D 8.89 S.E 2.82) in Group II was 43.7mmHg (S.D 10.88 S.E 3.43) and in Group III was 46.72mmHg (S.D 14.98 S.E 6.83). There was no statistically significant difference in the mean IOP between the 3 groups.

POST TREATMENT INTRA OCULAR PRESSURE

Group	Pre- treatment	Mean IOP \pm S.D.(mmHg)		
		1 week	6 week	12 week
I	47.36 \pm 8.89	20.7 \pm 11.47	16.58 \pm 7.64	16.93 \pm 7.43
II	43.7 \pm 10.88	26.8 \pm 6.87	20.7 \pm 7.24	17.4 \pm 4.22
III	46.72 \pm 14.98	17.4 \pm 5.36	17.14 \pm 6.9	20.34 \pm 5.23

Unpaired T-test was undergone. Probability of Group I < 0.0001, Group II < 0.0006 and Group III < 0.0033. There was statistically significant reduction of IOP in all three groups in the follow up period. In aetiological groups also significant reduction of IOP was present (PDR < 0.0001, CRVO < 0.0001).



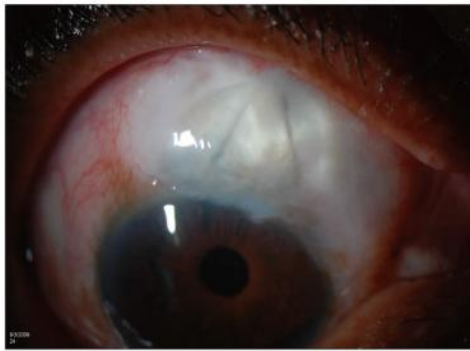

MMC



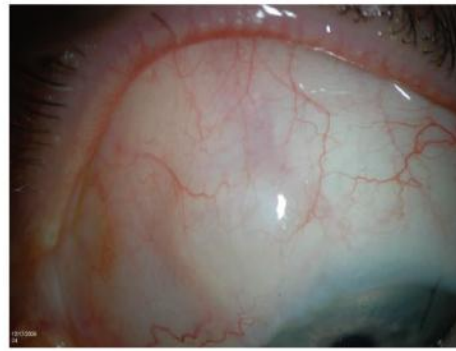

ologen® 6 months



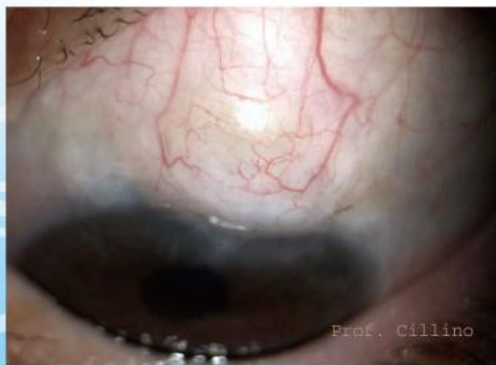

ologen® 24 months



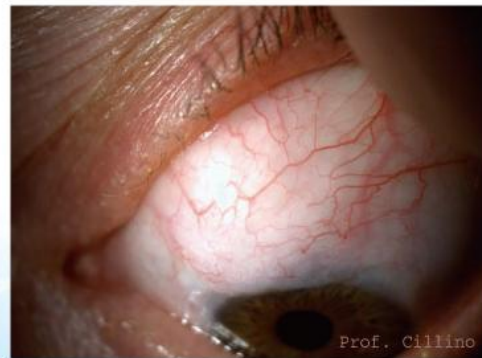

ologen® 32 months

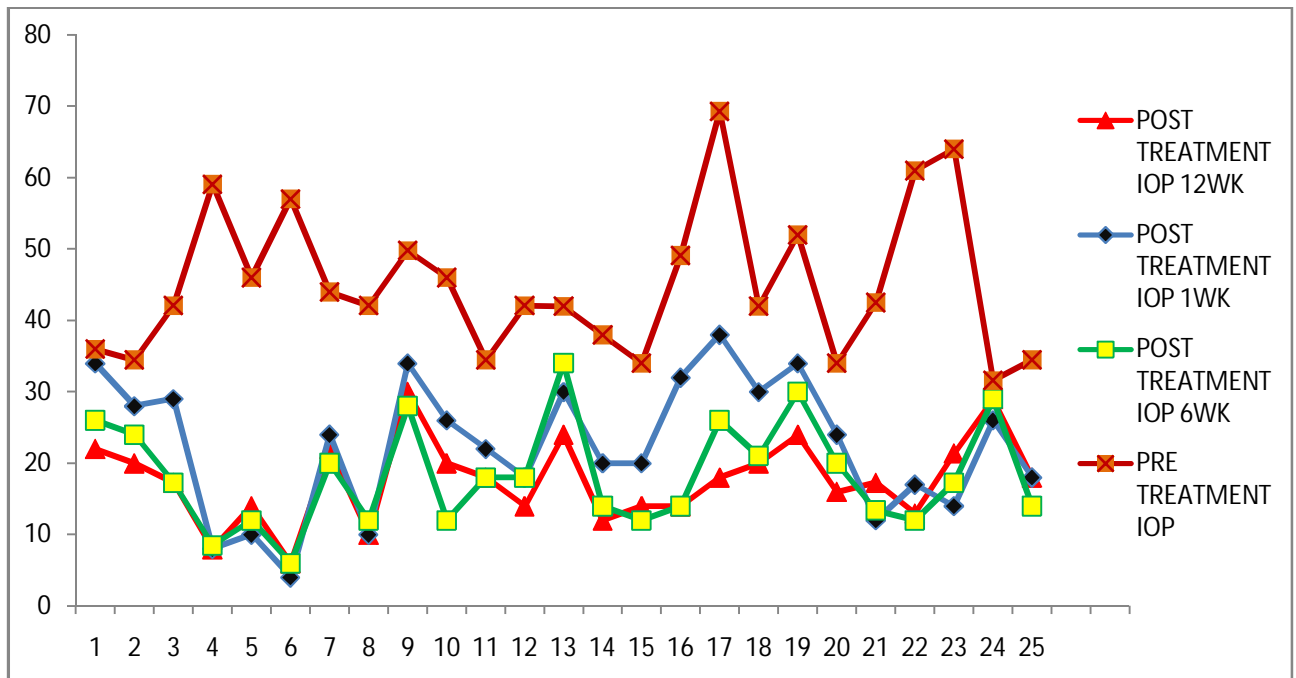

REDUCTION OF IOP IN GROUP I (TRABECULECTOMY WITH MITOMYCIN - C)

IOP(mmHg)	Frequency	Mean	Standard deviation	Standard error
Pretreatment	10	47.36	8.89	2.82
12 weeks	10	16.93	7.43	2.34

This analysis showed that there was significant reduction in the IOP in Group I

(trab with MMC) at the end of 12 weeks $P(<0.0001)^{19,23}$.





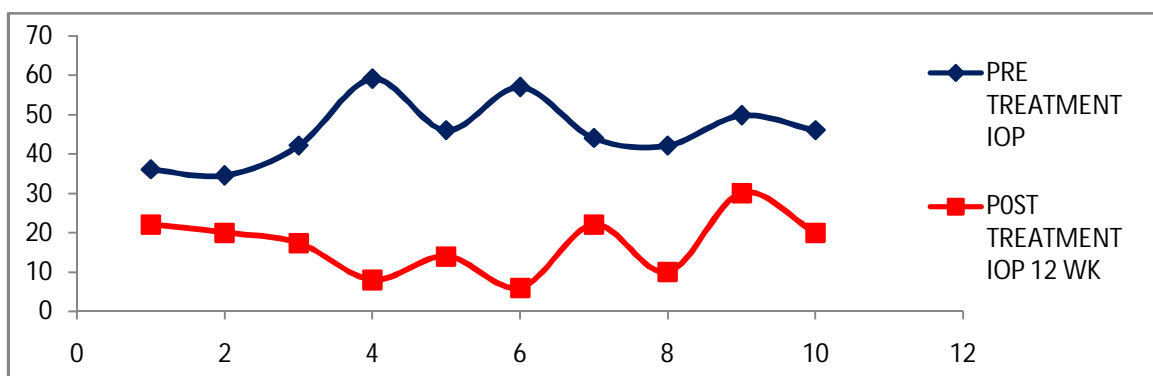

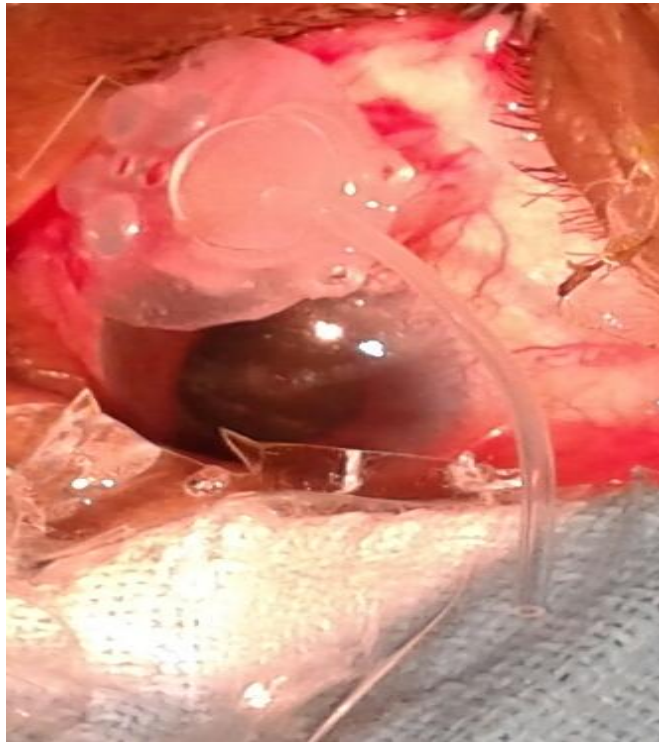

KEIKE MEHTA VALVE



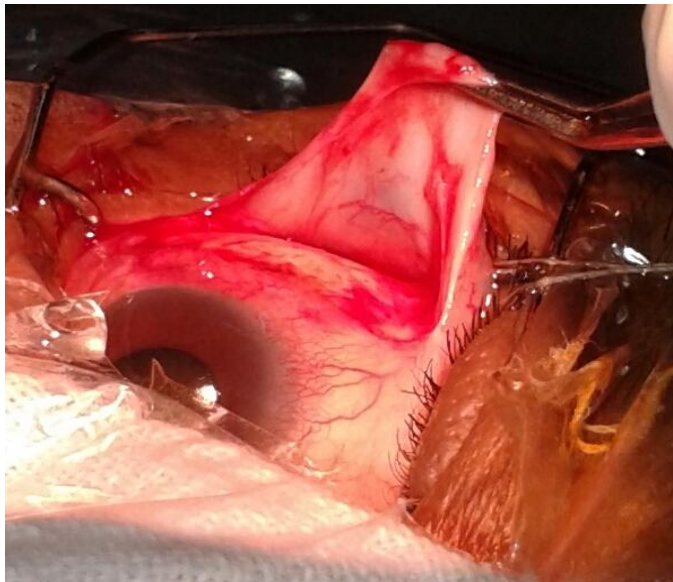

FORNIX BASED FLAP



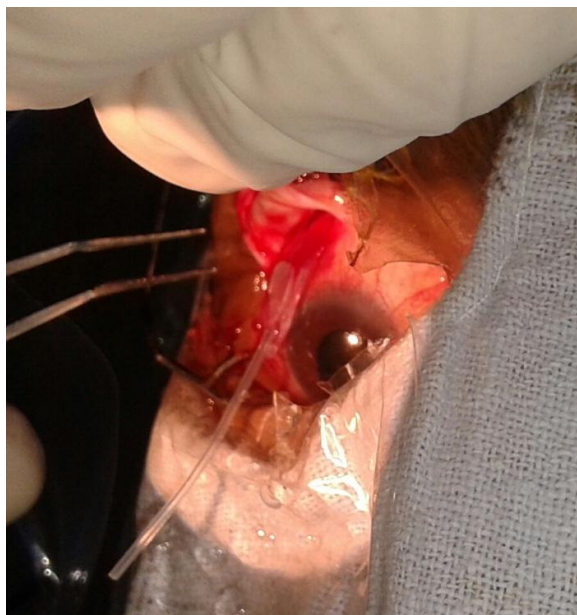

PLACEMENT OF IMPLANT IN SUB CONJUCTIVAL SPACE



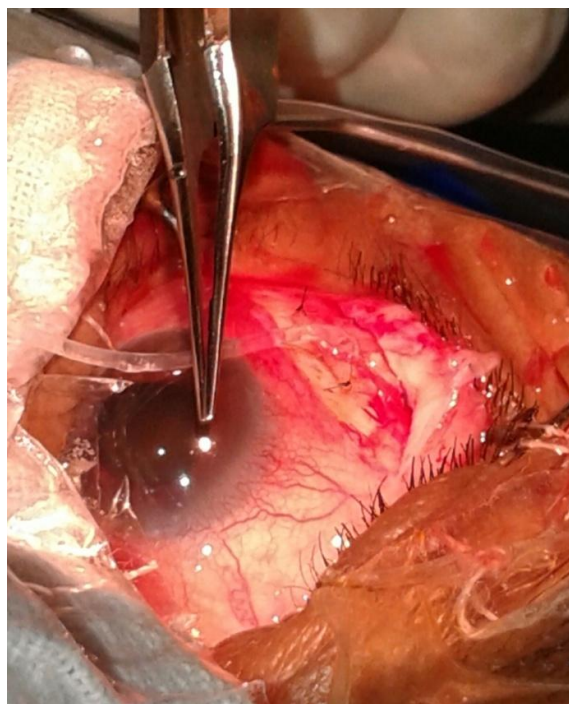

SECURING THE PLATES WITH SCLERAL SUTURES



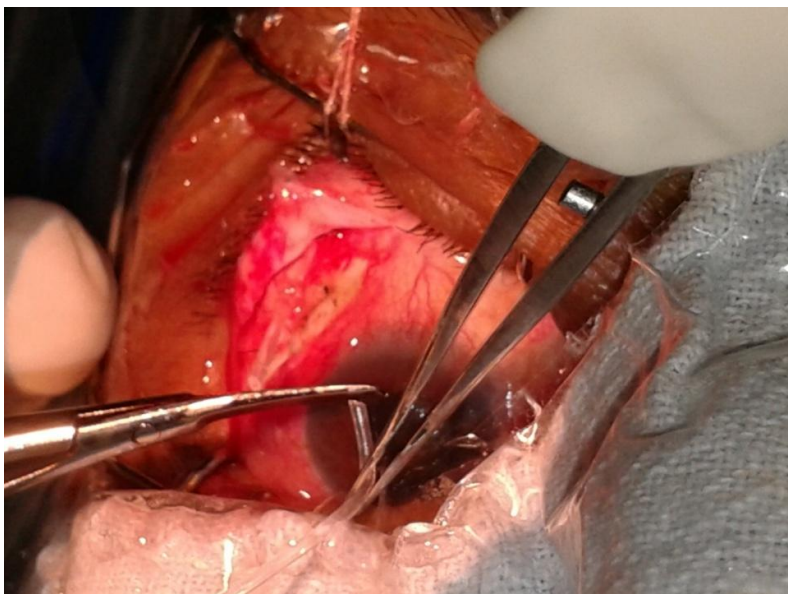

CUTTING OF THE TUBE



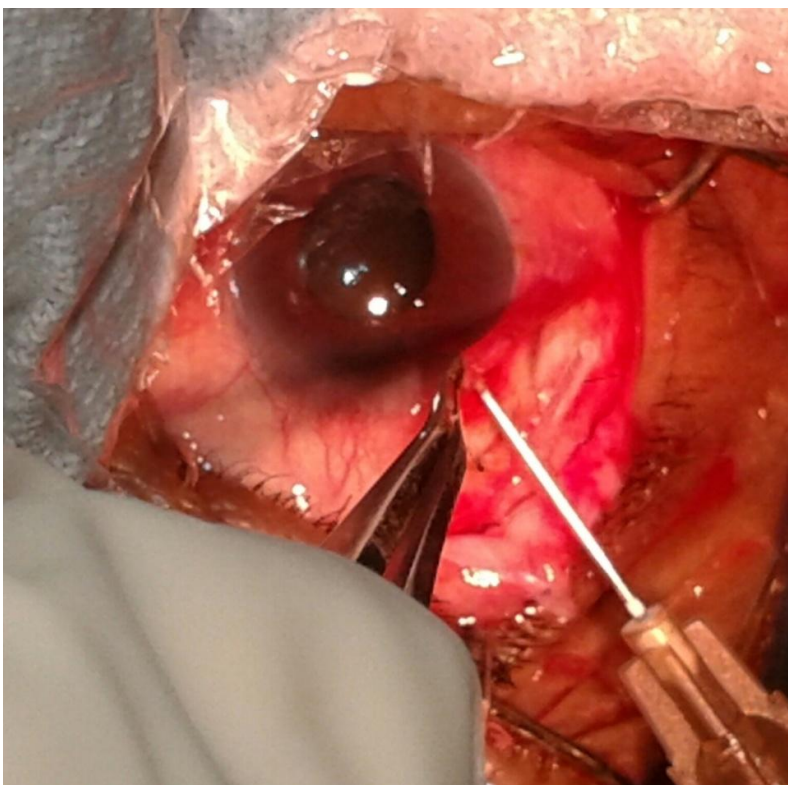

SCLRAL TUNNEL



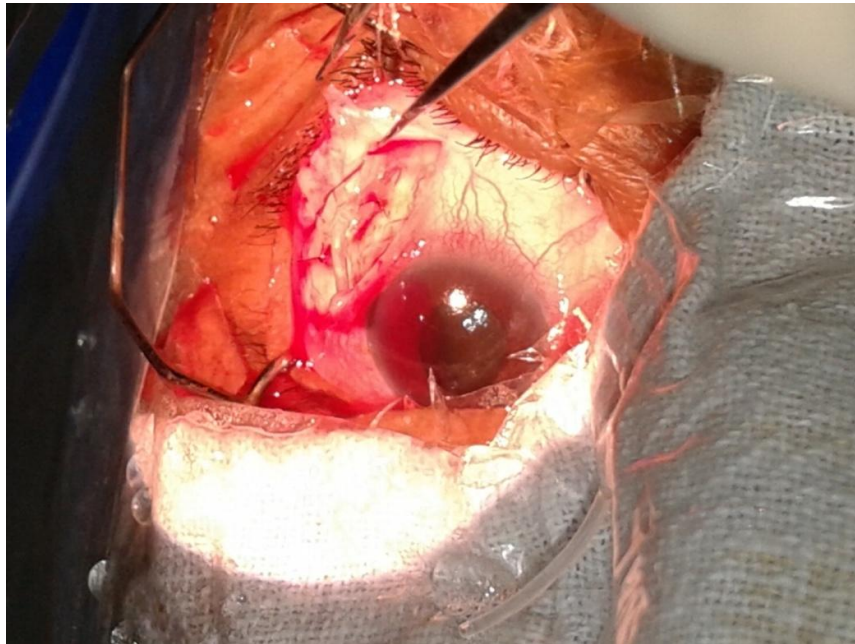

INSERTION OF THE TUBE INTO THE ANTERIOR CHAMBER



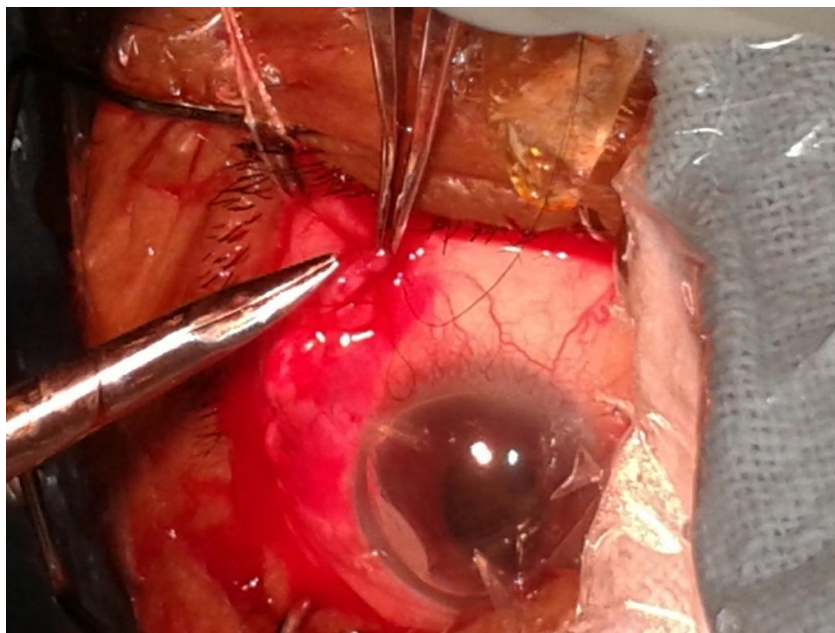

SECURING THE TUBE WITH SUTURE



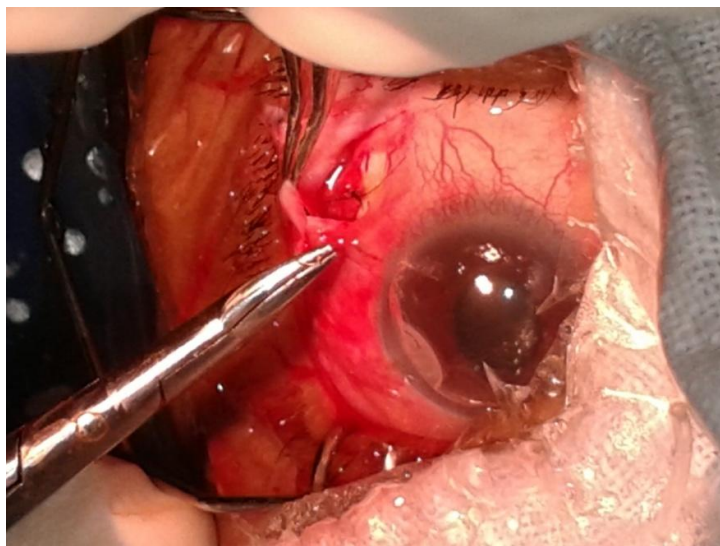

CONJUNCTIVAL SUTURING

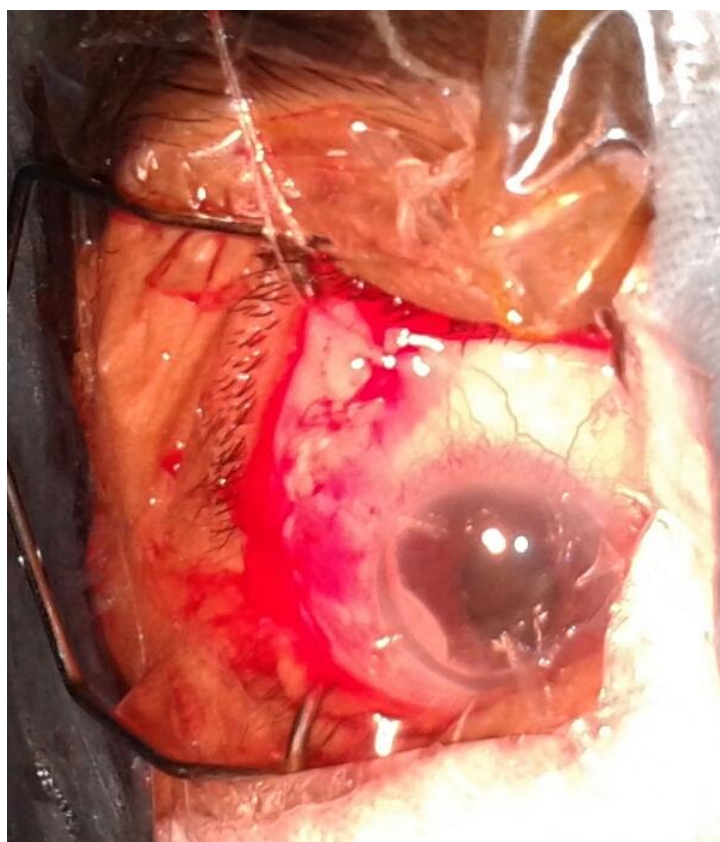

END OF THE SURGERY

REDUCTION OF IOP IN GROUP II (TRABECULECOMY WITH OLOGEN)

IOP(mmHg)	Frequency	Mean	Standard deviation	Standard error
Pre treatment	10	43.7	10.88	3.43
12 weeks	10	17.4	4.22	1.33

This analysis showed that there was significant reduction in the IOP in Group II at the end of 12 weeks $P (<0.0006)^{20}$.

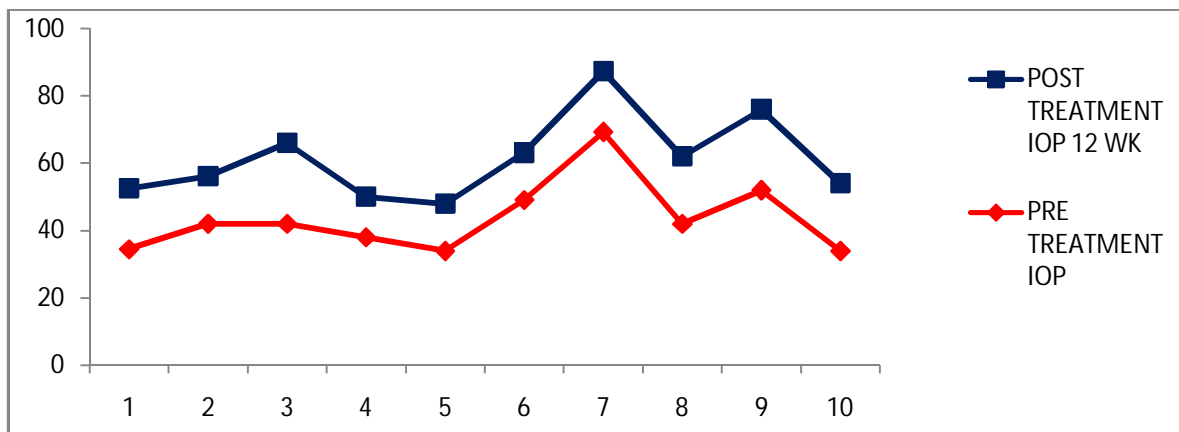

REDUCTION OF IOP IN GROUP III (GLAUCOMA DRAINAGE DEVICE SURGERY)

IOP(mmHg)	Frequency	Mean	Standard deviation	Standard error
Pre treatment	5	46.72	14.98	6.83
12 weeks	5	20.34	5.23	3.45

This analysis showed that there was significant reduction in the IOP in Group III at the end of 12 weeks. $P(<0.0033)^{21}$.

Mean IOP reduction in Group I was 28.3, Group II was 26.3, whereas in Group III was 26.38.



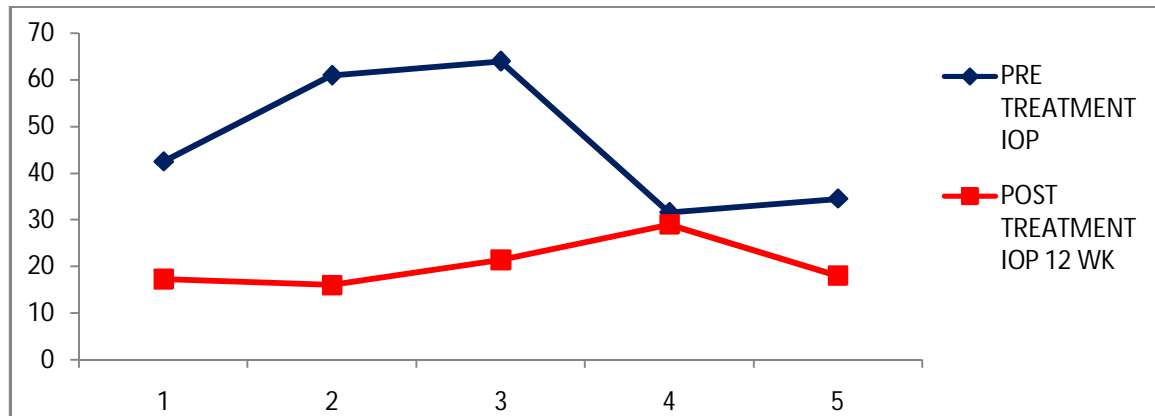

DIFFERENCE IN REDUCTION OF MEAN IOP (%)

Group	Frequency	Mean IOP \pm S.D			S.E
		1 week	6 week	12 week	
I	10	24.96 \pm 17.58	29.08 \pm 14.13	28.73 \pm 13.27	4.23
II	10	16.7 \pm 6.73	24 \pm 8.85	26.3 \pm 10.54	3.32
III	5	29.32 \pm 18.51	29.58 \pm 19.24	26.38 \pm 17.84	8.04

Maximum mean reduction of IOP in 1 week seen in group II. At the end of 12 weeks there was no statistically gross different in reduction of mean IOP in

these three groups. All three groups significantly having reduction of IOP at the end of 12 weeks.

IOP REDUCTION IN AETIOLOGIC GROUPS

Cause	Group I		Group II		GroupIII	
	Pre Treat- ment	Post Treat- ment	Pre Treat- ment	Post Treat- ment	Pre Treat- ment	Post Treat- ment
PDR	38.83 ±6.25	18.16 ±6.78	44.62 ±12.09	26.87 ±11.82	6.05 ±2.12	45 ±2.82
CRVO	51.5 ±7.77	41.5 ±13.43	40 ±2.82	24 ±2.82	49.25 ±20.85	29.55 ±18.45

One way analysis of variance showed that the percentage of mean IOP reduction in these three groups among various causes was not statistically significant. This signifies that the cause does not influence the mean IOP reduction in these three groups and neovascularisation and angle status influence the outcome of treatment.

POST OPERATIVE VISUAL STATUS

Group	No change	Improvement of vision	Diminishment of vision
I	-	-	10(100%)
II	-	2(20%)	8(80%)
III	4(80%)	-	1(20%)

Most of the patients had diminishment of vision post operatively. Only 2 patient showed improvement of vision in Group II. This different modalities of treatment concentrate to reduction in mean IOP not on the vision. Statistically improvement of vision was not significant.

POST OPERATIVE COMPLICATION (GROUP I)

Complication	Frequency	Percentage
Uneventful	1	10%
Shallow AC	5	50%
Flat AC	1	10%
Blebitis	1	10%
Bleb leak	3	30%
Avascular bleb	1	10%
Bleb dyesthesia -	1	

1.Elevated bleb		30%
2.Cystic bleb	1	
3.Overhanging bleb	1	
Ocular hypotony	1	10%
Increased IOP	1	10%
Hyphaema	1	10%
Pain	3	30%
Dry eye	2	20%
FB sensation	2	20%
Blinking problem	2	20%
Chemosis	1	10%

5(50%) patients had shallow anterior chamber. 8 (80%) patients had bleb related complications like bleb leak (3),blebitis (1), avascular bleb (1), elevated bleb (1), cystic bleb (1), overhanging bleb (1). One (10%) patient had ocular hypotony. Ocular hypotony and shallow anterior chamber are most common complication of Mitomycin –c. One (10%) patient had hyphaema²⁴. All these complications were effectively managed by appropriate treatment. Post operative complications were more in this GroupI²⁵ .



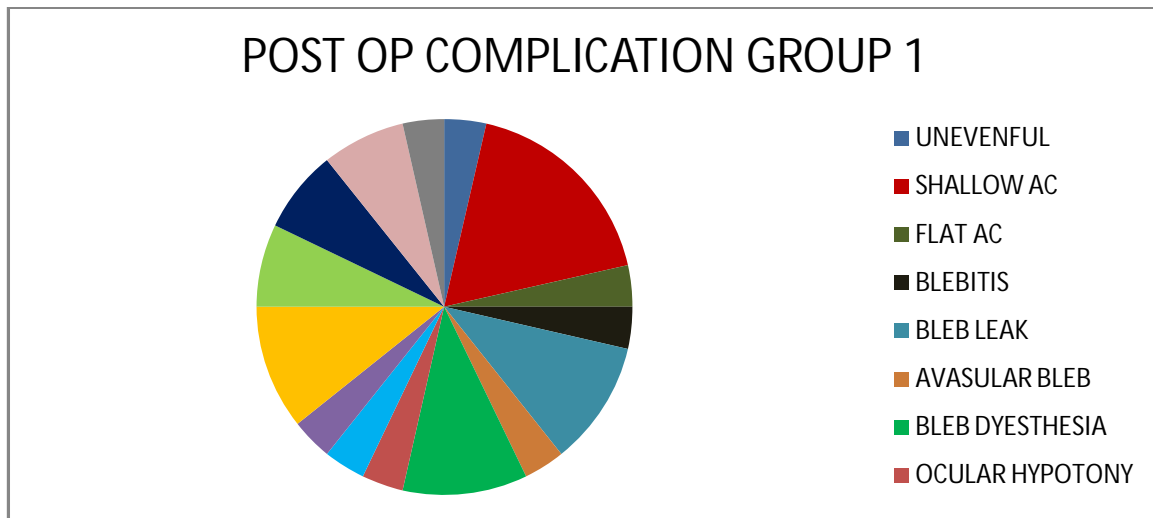

POST OPERATIVE COMPLICATION(GROUP II)

Complication	Frequency	Percentage
Uneventful	6	60%
Pain	5	50%
Uveitis	2	20%
Increased IOP	2	20%
Chemosis	1	10%

Post operative complications were minimal in this group²⁰. Only 2 patients developed post operative mild iritis. This was controlled by topical medication. Five patients had pain in immediate post operative period. This was relieved by analgesic drugs.

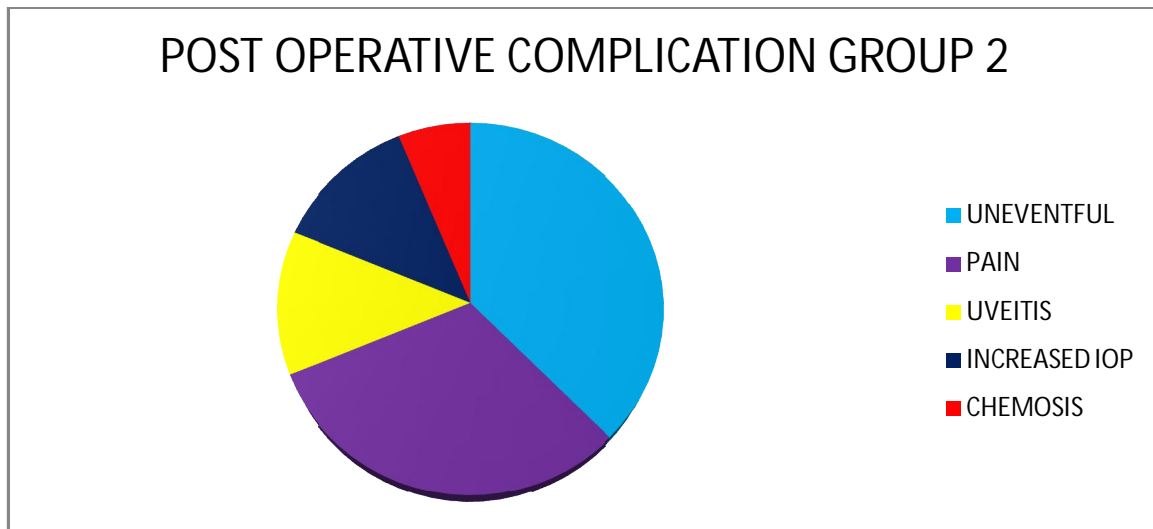

POST OPERATIVE COMPLICATION (GROUP III)

Complication	Frequency	Percentage
Uneventful	2	40%
Shallow AC	1	20%
Tube contact with cornea	1	20%
Uveitis	1	20%
Hyphaema	1	20%
Pain	4	80%

Shallow anterior chamber was found in 20% of patients in the early post operative period. This reflects excessive drainage of aqueous or leak in anterior chamber. This complication is more common in valve less drainage device²⁶.

Reformation of the anterior chamber was achieved with a pressure patch for a longer time (10days).



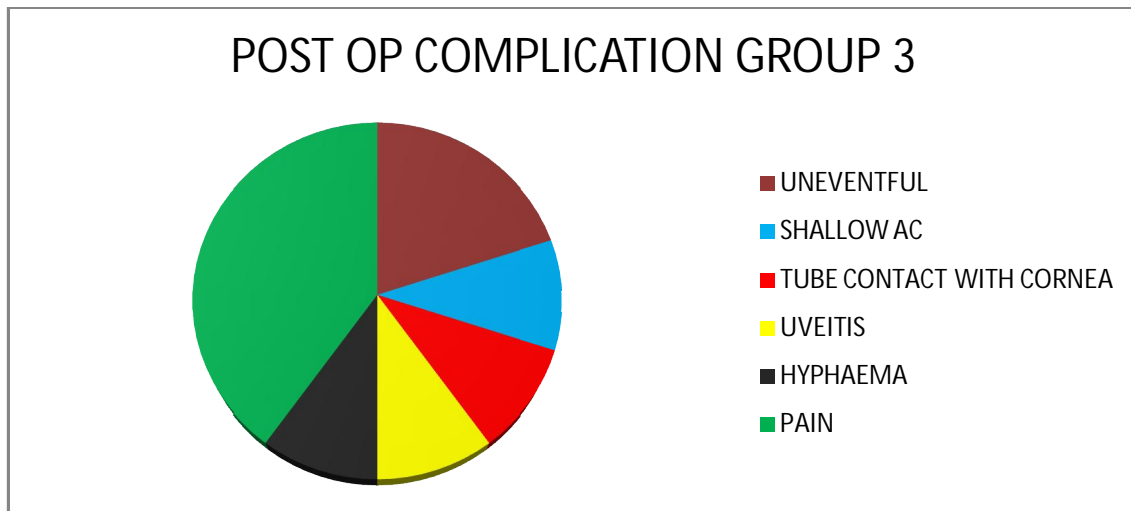

Hyphaema is a well-recognized complication in surgery for neovascular glaucoma. This is mainly due to intra operative bleeding. This was found in 20% of patients in early post operative period.

The cause of tube contact with cornea in one case was due to misdirection of the tube. Proper scleral tunnelling will prevent this type of complication. One patient had minimal post operative iritis. This was managed by topical medication. Four patients had pain in immediate post operative period. This was managed with analgesic drugs.

SUMMARY

This study was conducted in twenty five established cases of Neovascular glaucoma between June 2011- June 2013.

In all cases, detailed examination was done to find out the aetiology of neovascular glaucoma and cases were followed up for a duration of 12 weeks.

The mean age of presentation was 59.04 years with male preponderance (Male: Female ratio 2.5:1)

The patients were divided into five groups with respect to aetiology proliferative diabetic retinopathy -12, CRVO -6, recurrent anterior uveitis-2, hypertension-1, others-4. Post traumatic, post surgical (cataract, retinal detachment surgery) includes in others category. Proliferative diabetic retinopathy was found to be major cause followed by CRVO and uveitis .

The patients with CRVO presented earlier than the other groups.

In this series of Neovascular glaucoma, the cases presented with anterior segment features like oedema, bullous keratopathy, keratic precipitates, iris neovascularisation and posterior segment features like diabetic and hypertensive retinopathy, CRVO, retinal detachment.

Most of the patients had poor visual acuity ranging from PL to 1/60.

The mean IOP was 45.76 mmHg and majority of cases were in the range of 41- 50 mmHg.

In this study 10 cases were subjected into Trabeculectomy with Mitomycin C (Group I), 10 cases subjected into Trabeculectomy with Ologen implant (Group II), 5 cases were underwent Glaucoma drainage device surgery.

There was no significant difference between the three treatment groups with respect to vision, IOP, age, sex, aetiology and laterality of the eyes.

There was a significant reduction in IOP between 3 groups in the follow up period with mean reduction of 28.73, 26.3 and 26.38 in GroupI, GroupII and Group III respectively. Maximum mean reduction of IOP in the first week seen in group III(29.32 mean IOP reduction). At the end of 12 weeks of follow up there was no statistically gross different in reduction of IOP between 3 groups.

There was no statistically significant improvement of vision in any of the 3 groups.

Post-operative complications more in group I (Trabeculectomy with Mitomycin C) shallow anterior chamber was seen in 5 (50%) of the patients. Flat anterior chamber was seen in 1 patient. Bleb related complications like bleb leak (3), blebitis (1) bleb dyesthesia(3), cystic bleb1, overhanging bleb 1, elevated bleb 1) due to the adverse effect of mitomycin drug. Ocular

hypotony was reported in 1 case. Pain, dry eye, foreign body sensation, blinking problem, chemosis like problems also reported in group I.

Post operative complication was minimal in group II. Only 2 patients were developed post operative minimal iritis.

In group III, shallow anterior chamber (1), minimal iritis (1), hyphaema (1), pain (4) present in immediate post operative period. Intra operative bleeding is most common in Neovascular glaucoma patients. Tube contact with cornea reported in 1 case. This may be due to misdirection of the tube while surgery.

CONCLUSION

Though an analysis of a small sample of twenty five cases of neovascular glaucoma in this pilot study, the following could be concluded.

The major aetiological factors causing Neovascular glaucoma are proliferative diabetic retinopathy, central retinal vein occlusion, recurrent anterior uveitis.

The mean age of presentation was 59.04 years with male preponderance (Male to Female ratio 2.5:1).

Neovascular glaucoma secondary to Central Retinal Vein Occlusion presented earlier than proliferation diabetic retinopathy which was presented relatively later.

At most cases had corneal and iris involvement with new vessels extending into the angle with or without synechial angle closure.

The mean pre treatment intra ocular pressure was 45.76mmHg. among the three modalities of treatment maximum mean reduction of IOP in the first week was seen in group III (drainage implant surgery). But at the end of 12 weeks of follow up all three groups showed statistically significant reduction of mean IOP. There is no significant gross difference between these groups at the end of 12 weeks.

Group I -Trabeculectomy with Mitomycin - c showed more complication compare to other 2 groups, shallow anterior chamber and bleb related complications more common in group I.

Group II- Trabeculectomy with ologen implant showed minimal complications.

In Group III- drainage device surgery patients had complications like hyphaema, tube contact with cornea and pain intra operative bleeding is more common in neo vascular glaucoma patients.

Patients with CRVO and uncontrolled diabetic patients came to the ophthalmic surgeon or referred by a general practitioner only when the patient develops painful eye with diabetic retinopathy. In this study 2 patients had PRP in fellow eye. If PRP performed in affected eye previous itself means, they rarely go for Neovascular glaucoma. Recurrent uveitis when treated properly will rarely develop neovascular glaucoma. But these patients reported in this study had inadequate treatment.

If the patients would have presented earlier and managed appropriately, this much dreaded complication of painful Neovascular glaucoma could be avoided earlier.

In severely compromised eyes with Neovascular glaucoma, the main advantage of Keiki Metha Valve implantation is pain relief and avoidance of enucleation in addition to a significant reduction in intra ocular pressure.

PART III

BIBLIOGRAPHY

TEXT BOOKS

1. ARNOLD SORSBY

Modern Ophthalmology Vol. III

2. BECKER- SHAFFER

Diagnosis and therapy of the Glaucomas

3. BRUCE SHIELDS M. ROBERS RITCH THEODORE KRUPIN

The Glaucomas Vol.I & II

4. BRUCE SHIELDS & ROBERT RITCH

The Secondary Glaucomas

5. EUGENE WOLFF

Anatomy of the Eye and Orbit

6. JACK. J.KANSKI

Clinical Ophthalmology

7. SIR STEWART DUKE ELDER

System of Ophthalmology Vol. X and XI

8. PARSONS TEXT BOOK OF OPHTHALMOLOGY

9. SPAETH – TEXT BOOK OF GLAUCOMA

10. ZIA CHAUDHURI, MURUGESAN VANATHI

Post Graduate Ophthalmology.

REFERENCES

1. Loffler KU et al., - Neovascular Glaucoma, aetiology, pathogenesis and treatment Ophthalmologie 2006 Dec 103 (12); 1057-63.
2. Hayreh .SS, Zimmerman .MB – Ocular neovascularization associated with Central & Hemiretinal vein occlusion. Retina 2012, Sep 32 (8); 1553- 65.
3. Goto et al., - Frequency and risk factors for neo vascular glaucoma after vitrectomy in eyes with proliferative diabetic retinopathy J. Glaucoma 2013, Sep 22 (7) ;572 -6.
4. Simmons et al., - The role of Gonio photo coagulation in neovascularization of the anterior chamber angle Ophthalmology 1980 Jan 87 (1); 79-82.
5. Caluguru.D et al.,-Treatment of neovascular glaucoma Ophthalmologia 2012 56 (3); 20-39.
6. Clearkin LG et al., - Recent experience in the management of neovascular glaucoma by Pan retinal photo coagulation and Trabeculectomy eye (Lond) 1987;1 (Pt;3) ;397-400.
7. AJ kawas AA, Shahien EA Hussein AM – Management of neovascular glaucoma with Pan retinal photo coagulation, intravitreal bevacizumab & subsequent Trabeculectomy with Mitomycin C J. Glaucoma 2010 Dec 19(9); 622- 6.

8. Dahan E, Ben Simon GJ et al., - An augmented Trabeculectomy for neovascular glaucoma Ophthalmic surgery lasers imaging 2011. May-Jun 42 (3); 196-201.
9. Mora JS et al., - Trabeculectomy with intra operative sponge 5FU Ophthalmology 1996 Jun 103 (6); 963-70.
10. Poliakoff LA et al., - Is intraocular pressure in the early post-operative predictive of antimetabolite augmented filtration surgery success? J Glaucoma 2005 Dec 14 (6); 497-503.
11. Caca et al., - Trabeculectomy with mitomycin C in neovascular glaucoma patients Ann.Ophthalmol (Skokie) 2008 summer 40 (2); 75-80.
12. Cilinos et al., - Biodegradable collagen matrix implant Vs Mitomycin C as an adjuvant in trabeculectomy 24 month randomized control trial. Eye (Lond) 2011 Dec 25 (12); 1598- 606.
13. Hillek et al., - Drainage device in glaucoma surgery Kliniczna 2004 106(4-5); 670- 81.
14. Minckler DS et al., - Aqueous shunts in glaucoma report by American academy of Ophthalmology, Ophthalmology 2008 Jun 115 (6); 1089-98.
15. Shah MR et al., - Short term outcome of Ahmed glaucoma valve implantation in management of refractory glaucoma in tertiary hospital in oman, Oman J Ophthal 2013 Jan 6 (1); 27-37.

16. Marey HM et al., - Intravitreal bevacizumab with or without Mitomycin C Trabeculectomy in the treatment of neovascular glaucoma. Clin Ophthalmol 2011 -5; 841-5.
17. Fakhraie G – Surgical outcomes of intravitreal bevacizumab and guarded filtration surgery in neovascular glaucoma. J Glaucoma 2010 Mar 19(3); 212-8.
18. Krupin T et al., - Cyclocryotherapy in neovascular glaucoma Am. J Ophthalmol 1978 Jul 86(1); 24-6.
19. Alwitry A et al., - Predictive value of early IOP in Mitomycin C augmented Trabeculectomy. J Glaucoma 2007 Oct- Nov 16 (7); 616 – 21.
20. Marey et al., - Subscleral trabeculectomy with Mitomycin C Vs Ologen for treatment of glaucoma. J Ocul Pharmacol Ther 2013 Apr 29 (3) ;330-4.
21. Gedde SJ et al., - Treatment outcomes in tube Vstrabeculectomy study after 5 years follow up. Am, J Ophthalmol 2012 May 153 (5); 789-803.
22. Bindush R et al., - Efficacy and safety of mitomycin C in primary trabeculectomy- 5 year follow up Ophthalmology 2002 Jul 109 (7) ;1336-41.
23. Mandal AK et al., - Mitomycin C augmented trabeculectomy for neovascular glaucoma- A preliminary report. IJO 2002 Dec 50 (4); 287-83.

- 24.Kojima et al., - Risk factors for hyphaema after trabeculectomy with mitomycinC . J Glaucoma 2013 Jan 31.
- 25.Euswas A, Warrasak S- Long term results of early trabeculectomy with mitomycin C and subsequent posterior segment intervention in the treatment of neovascular glaucoma with hazy ocular media . J MedAssoc Thai 2005 Nov 88(11) ;1582-90.
- 26.Gedde SJ et al., - post operative complications in tube Vstrabeculectomy study during 5 years follow up. Am J Ophthal 2012 may 153 (5); 804 – 814.

CASE PROFORMA

SERIAL NO:

DATE:

OP/IP NO:

NAME:

AGE:

SEX: MALE/FEMALE

ADDRESS:

PRESENTING COMPLAINTS:	ONSET	DURATION	RE/LE
------------------------	-------	----------	-------

Defective vision

Pain

Redness

Watering

H/O DM /HT /SIMILAR ATTACKS

PAST H/O: previous attack

h/o suggestive of CRVO /CRAO/ TRAUMA

h/o surgery/ uveitis

TREATMENT H/O

h/o medications/ laser treatment

FAMILY H/O

Glaucoma, DM, HT

GENERAL EXAMINATION:

OCULAR EXAMINATION:

RE:

LE:

1. LIDS:

2. CONJUCTIVA: Congestion

Chemosis

Circumciliary congestion

3. CORNEA: Edema

Bullous keratopathy

Vascularisation

Thickening

Opacity

Keratic precipitates

Iris pigments

4. ANTERIOR CHAMBER:

Depth

Regular /irregular

Flare & cells

Hyphaema

Exudates

5. PUPILS: Reaction of light

Posterior synechiae

Ectropionuveae

- Neovascularisation
- Inflammatory membrane
- Occlusio papillae
- 6. IRIS:
 - Atrophic patches
 - Loss of pattern
 - Nodules
 - New vessels:
 - Extent
 - Pupillary margin
 - Mid stromal iris
 - Iris base and angle
 - Peripheral anterior synechiae
 - No of quadrants involved
 - 1q,2q, 3q,4q
- 7. GONIOSCOPY : Angle – open /narrow/closed/new vessels/PAS
- 8. LENS: RE: LE:
 - Cataract
 - Iris pigments
 - Phakia
 - Aphakia
 - Pseudo phakia
- 9. ANTERIOR FACE OF VITREOUS: Cells/ strands
- 10. FUNDUS: RE: Media clarity LE:
 - Hard exudates
 - Cotton wool spots
 - Vitreous hemorrhage
 - NVD
 - NVE
 - sub hyaloid

-Vitreous

-Intra retinal

11. TONOMETRY: RE:

LE:

Shiotz

NCT

Applanation

12. VISUAL ACUITY: RE with PH :

LE with PH:

13. VISUAL FIELDS : BJERRUM'S SCREEN

RE:

LE:

(possible cases) AP

14. INVESTIGATION:

BP

Urine - Albumin

Sugar

Fasting and post prandial blood sugar

To R/o uveitis

Total count

Differential count

ESR

Mantoux

VDRL

B SCAN

Vitreous hge/ RD/PVD

Indirect ophthalmoscopy

FFA (if needed)

15. PROVISIONAL DIAGNOSIS:

16. DIAGNOSIS:

17. TREATMENT:

Trabeculectomy with MMC

Trabeculectomy with ologen

Drainage implant surgery

18. FOLLOW UP:

First week - IOP/ Vn /post op complications(if any)

6th week –

12th week –

19. POST OP PERIOD:

Uneventful

Hyphaema

Flat AC

Tube contact with cornea

Hypotony

Supra choroidal hemorrhage

Rejection of implant

Pain

Chemosis

Uveitis

Increased IOP

Cataract

Avascular bleb

Bleb leak

Encysted bleb

Erosion of tube

Endophthalmitis

MASTER CHART

S.No.	NAME	AGE	SEX	EYE AFFECTED	DURATION OF ILLNESS	MOST COMMON SYMPTOM	GENERAL EXAMINATION	CORNEA	AC	PUPIL	PUPILLARY REACTION	IRIS	ANGLE	GRADE OF NEO VASOULARISATION	LENS	FUNDUS	IOP	VISION		BP	BLOOD	CAUSE OF GLAU COMA	STAGE OF GLAU COMA	MANAGEMENT	POST-OP COMPLICATION	1 WK		6wk		12 WK		FELLOW EYE		
																RE	LE	RE	LE	RE	LE						IOP	VN	IOP	VN	IOP	VN		
1	Bamavathy	55	F	R	c	1,2,3	2,4	2	2,8	4	4	2,3,5	2	B4	5b	2,4	2	36	20	HM	1/60 NIP	130/90	159	1	4	1	1,E	34	HM	26	PL	22	PL	4
2	Meenakshi	64	F	R	c	1	2	6	2	4,7	4	3,5	-	-	5a	3	2,4	345	24	1/2 /60 NIP	6/60 with PH 3/60	130/80	224	1	4	1	5,D	28	HM	24	HM	20	PL	6
3	Krishnaveni	65	F	R	b	1	1	2,8	1	3,4	5	5	2,4	C3	2b	2,6	2,6	59,1	42,1	NO PL	HM	160/110	102	6	4	1	4B,7,A,C	29	HM	17,3	PL	17,3	PL	5,10
4	Jayalakshmi	60	F	R	a	1,2,3	1	2,8	3,5	3,4	4	5	3	C3	4	2	1	59,1	12	PL	6/24 with PH 6/9	140/80	120	5	4	1	3,7,D	8	PL	8,5	NO PL	8,5	NO PL	3
5	Shamugam	60	M	L	a	1,2	1	5	1,5	3,4,7	3	5	3	D4	2b	5	2,5	16	46	6/12 with PH 6/9	HM	140/90	106	2,6	4	1	3,7,D	10	PL	12	PL	14	PL	3,5
6	Sundarsanum	68	M	L	a	1	3	5	1	2,3,4,5	4	5	3,4,5	D4	2b	2,6	2,5,6	21,5	57	6/18 NIP	1/60 NIP	180/110	152	2,6	4	1	3,6,8	4	HM	6	NO PL	6	NO PL	5,6
7	Jayakumar	47	M	R	a	1	1	2,8	3	1,4	4	5	1	B4	5a	2	1	44	18	PL	6/24 with PH 6/18	120/80	110	4	4	1	4C,4,B,C	24	NO PL	20	NO PL	22	NO PL	3
8	Munusamy	60	M	L	c	1	1	2	2	3,4,6	3	5,6	3	B4	2b	2	2	12,2	42,1	4/60 NIP	PL	110/70	123	4	4	1	4a,7,A,C	10	NO PL	12	NO PL	10	NO PL	6
9	Mani	52	M	R	a	1,4,5	4	2,7	2	4,6	4	2,3,5	2	B4	2a	3	3	49,8	24,4	HM	HM	130/80	164	3	4	1	2,7	34	PL	28	PL	30	PL	6
10	Srinivasan	65	M	R	c	2	2	2	1	4	3	5	3	C3	5a	2,4,6	2,6	46	12	6/60 with PH 6/12	6/18 with PH 6/9	130/90	182	1,6	4	1	16	26	4/60 with PH	12	4/60 with PH	20	5/60 with PH	3,4,5
11	John Staley	52	M	L	b	2	2	2,6	1,5	4	4	5	-	-	2b	2,4	3	14,5	34,5	1/2 /60 NIP	PL	120/80	124	1	4	2	16	22	PL	18	NO PL	18	NO PL	4,6
12	Jayakumar	56	M	L	c	1	2	2	1,5	4	4	5	3	B4	1	1,4	1,4	14,6	42,1	6/18 with PH 6/12	4/60 with PH 6/60	130/90	118	1	4	2	16D	18	1/2 /60 NIP	18	CFCF	14	CFCF	4
13	Rajendran	50	M	R	b	1	2	2	2	4	4	5	3,4	C3	2b	2,5	2	42	18	PL	6/12 with PH 6/6	130/90	200	1	4	2	D,F,G	30	PL	34	PL	24	NO PL	6
14	Natrajan	67	M	L	a	1,2	3	5	2	4	3	2,5	2,4,5	D4	5a	2,7	2,4,6	12	38	PL	3/60 with PH 6/60	140/100	0,102	2	4	2	16	20	3/60 with PH	14	3/60 with PH	12	3/60 with PH	2,9
15	Nagaboosanam	60	F	R	a	1	2,3	4,6	1	4	3	3,5	-	-	2b	3	2	34	18	1/2 /60 NIP	6/12 with PH 6/9	130/90	182	1	4	2	16	20	1/60 NIP	12	HM	14	HM	4,5,6
16	Sivakumar	55	M	L	b	1,2	2	2	1	3,4	3	5	1,4	C3	5a	2,4	2,4	14	49,1	6/18 with PH 6/12	HM	110/70	116	1	4	2	D	32	HM	14	HM	14	1/2 /60 NIP	3,4
17	Chakkara	59	M	R	b	1	2,3	2	1	4	4	5	1,4	B4	2b	2,4	1,4	69,3	12,2	HM	6/60 P	120/80	302	1	4	2	D	38	HM	26	HM	18	CFCF	4
18	Ekambaram	63	M	R	b	1,5	1	2	1	3,4	3	2,3,5	1	B4	2a	3	2	42	12	PL	6/36 CPH 6/18	130/80	82	2	4	2	16,D,E	30	NO PL	21	NO PL	20	NO PL	6
19	Ponnusamy	56	M	L	b	1,2,5	1	2	1	4,7	3	5	3	C3	5a	2,4	2,4	12	52	3/60 NIP	3/60 NIP	130/90	302	1	4	2	F,G	34	CFCF	30	CFCF	24	CFCF	4
20	Rathinasamy	70	M	L	c	1	2,3	2	1	4	4	5	1	A4	2b	2,4	2,4	16	34	4/60 with PH 6/18	CFCF	130/90	142	1	4	2	16	24	CFCF	20	CFCF	16	1/2 /60 NIP	4
21	Arokiasamy	60	M	R	b	1	1	2,7	4	2,4	4	5	1,4	C3	2b	2	2	42,5	12,4	CFCF	6/18 with PH 6/9	110/70	102	3	4	3	16	12	CFCF	13,4	CFCF	17,3	CFCF	6
22	Kasthuri	62	F	R	c	1	2	3	1	2,4	4	3,5	-	-	2b	3	2	61	17,3	HM	3/60 NIP	130/80	200	1	4	3	8,D	17	HM	12	HM	16	HM	4,6
23	Annam	55	F	R	a	1	1	2	1	3,4	4	3,5	3	C3	2b	2,5	2	64	17,3	PL	3/60 NIP	120/80	104	2	4	3	1,D	14	PL	17,3	PL	21,4	PL	6
24	Ramalingam	57	M	R	b	1	1	2	6	3,4	4	2,3,5	3	D3	2b	3	1	31,6	17,3	PL	6/18 with PH 6/6	130/80	100	5	4	3	12,D,F	26	PL	29	PL	29	PL	6
25	Kalil Basha	58	M	R	a	1	3	2	1	3,4	4	5	3	C2	2b	2	2	34,5	12,2	PL	6/18 with PH 6/12	120/80	335	1,2	4	3	16,D	18	PL	14	NO PL	18	NO PL	4,5

INDEX TO MASTER CHART

1. NAME
2. AGE
3. SEX – M- Male
F- Female
4. Affected eye – Right –R
Left – L
5. Duration of illness
 - a) 0-6 months
 - b) 7-12 months
 - c) >1 year
6. Most common systems
 1. Defective vision
 2. Pain
 3. Redness
 4. Watering
 5. Others
7. General examination
 1. Normal
 2. DM
 3. HT

4. Others

8. Cornea

1. Normal

2. Edema

3. Bullous keratopathy

4. Vascularisation

5. Stromal haze

6. Opacity

7. Keratic precipitates

8. Iris pigments

9. Anterior chamber

1. Normal depth

2. Shallow

3. Deep

4. Irregular

5. Flare and cells

6. Hypheama

7. Exudate

8. ACIOL

10. Pupil

1. Normal

2. Posterior synechiae

3. Ectropionuveae
4. Neovascularisation
5. Inflammatory membrane
6. Occlusio papillae
7. Irregular shape

11. Pupillary reaction

1. Normal
2. Briskly acting
3. Sluggishly acting
4. Not acting
5. Relative afferent papillary defect

12. Iris

1. Normal
2. Atrophic patches
3. Loss of pattern
4. Nodules
5. Neovascularisation

6. Iris bombe

14. Gonioscopy

1. Open
2. Narrow
3. Closed

4. New vessels

5. PAS

6. Membrane

7. Others

13. Grading of neovascularisation

Extent

A. Pupillary margin

B. Mid stromal iris

C. Iris base and angle

D. PAS

1. 1 Quadrant

2. 2 Quadrant

3. 3 Quadrant

4. 4 Quadrant

15. Lens

1. Normal

2. Cataract a) Mature cataract

b) Immature cataract

3. Iris pigments

4. Aphakia

5. Pseudophakia a) PCIOL

b) ACIOL

16. Fundus RE- Right eye

LE-Left eye

1. Normal
2. Hazy view
3. No view
4. Diabetic retinopathy
5. Central retinal vein occlusion
6. Hypertensive retinopathy
7. Retinal detachment
8. Myopic fundus
9. Eales disease
10. Vitreous hemorrhage

17. Intraocular pressure (mmhg)

RE-Right eye

LE-Left eye

18. Vision

RE-Right eye

LE-Left eye

19. Blood pressure

20. Blood sugar in mg %

21. Cause of glaucoma

1. Proliferative diabetic retinopathy
2. Central retinal vein occlusion
3. Recurrent anterior uveitis
4. Post traumatic
5. Post surgical
6. Hypertension
7. Others
 - a) Retinal detachment
 - b) Vitreous hemorrhage
 - c) Eales disease
 - d) Branch retinal vein occlusion

22. Stage of glaucoma

1. Early iris neovascularisation
2. Moderate iris neovascularisation
3. Advanced iris neovascularisation and angle involvement
4. Neovascular glaucoma

23. Management

1. Trabeculectomy with Mitomycin –C
2. Trabeculectomy with Ologen implant
3. Drainage device implant surgery

24. Post operative complication

1. Hyphaema
2. Avascular bleb

3. Bleb leak

4. Bleb dysesthesia a) Cystic bleb

b) Overhanging bleb

c) Elevated bleb

5. Blebitis

6. Ocular hypotony

7. Shallow anterior chamber

8. Flat anterior chamber

9. Cataract

10. Hypotonusmaculopathy

11. Choroidal detachment

12. Tube contact with cornea

13. Occlusion of tube

14. Rejection of implant

15. Endophthalmitis

A) Blinking problem

B) Dry eye

C) Foreign body sensation

D) Pain

E) Chemosis

F) Uveitis

G) Increased IOP

16. Uneventful

25. First week

IOP

Visual acuity

26. 6 week

IOP

Visual acuity

27. 12 week

IOP

Visual acuity

28. Fellow eye status

1. Normal
2. Aphakia
3. Pseudophakia
4. Diabetic retinopathy (Fundus)
5. Hypertensive retinopathy (Fundus)
6. Cataract
7. Iridocyclitis
8. Myopia
9. Vascular occlusion
10. Neovascular glaucoma

ABBREVIATIONS

CRVO – central retinal vein occlusion

FFA – fundus fluorescein angiography

IOP – intra ocular pressure

NVG – neo vascular glaucoma

PDR – proliferative diabetic retinopathy

PRP – pan retinal photo coagulation

SD –standard deviation

SE – standard error