

**“DIAGNOSTIC PERFORMANCE OF COMPUTED
TOMOGRAPHIC CORONARY ANGIOGRAPHY FOR
EVALUATION OF CORONARY ARTERY STENOSIS IN
INDIVIDUALS WITH TYPICAL OR ATYPICAL CHEST PAIN
WITHOUT KNOWN CORONARY ARTERY DISEASE”**

**DISSERTATION SUBMITTED TO
THE TAMIL NADU Dr. M.G.R MEDICAL UNIVERSITY, CHENNAI
IN PARTIAL FULFILLMENT OF THE REGULATIONS FOR THE
AWARD OF DEGREE OF M.D IN RADIODIAGNOSIS.**



BY

DR . SUGANYA SUBBULAKSHMI.J

GUIDE : DR .ELANGO MD DMRD

DEPARTMENT OF RADIOLOGY

PSG INSTITUTE OF MEDICAL SCIENCES AND RESEASRCH

PEELAMEDU, COIMBATORE – 641004

TAMILNADU, INDIA

**“DIAGNOSTIC PERFORMANCE OF COMPUTED TOMOGRAPHIC
CORONARY ANGIOGRAPHY FOR EVALUATION OF CORONARY
ARTERY STENOSIS IN INDIVIDUALS WITH TYPICAL OR ATYPICAL
CHEST PAIN WITHOUT KNOWN CORONARY ARTERY DISEASE”**

**DISSERTATION SUBMITTED TO
THE TAMIL NADU Dr. M.G.R MEDICAL UNIVERSITY, CHENNAI
IN PARTIAL FULFILLMENT OF THE REGULATIONS FOR THE
AWARD OF DEGREE OF M.D IN RADIODIAGNOSIS.**



**BY
DR .SUGANYA SUBBULAKSHMI.J
GUIDE : DR .ELANGO
DEPARTMENT OF RADIOLOGY
PSG INSTITUTE OF MEDICAL SCIENCES AND RESEASRCH
PEELAMEDU, COIMBATORE – 641004
TAMILNADU, INDIA**

CERTIFICATE BY THE GUIDE

This is to certify that the dissertation entitled “**DIAGNOSTIC PERFORMANCE OF COMPUTED TOMOGRAPHIC CORONARY ANGIOGRAPHY FOR EVALUATION OF CORONARY ARTERY STENSOSIS IN INDIVIDUALS WITH TYPICAL OR ATYPICAL CHEST PAIN WITHOUT KNOWN CORONARY ARTERY DISEASE**” is the bonafide original work of **Dr.Suganya Subbulakshmi.J** in the department of Radiodiagnosis, PSG Institute of Medical Sciences and Research, Coimbatore in partial fulfillment of the regulations for the award of degree of M.D in Radiodiagnosis.

Signature of the guide

Dr. Elango .R MD DMRD

Professor of Radiology

Department of

Radiology

P.S.G IMSR,

Coimbatore

CERTIFICATE
PSG INSTITUTE OF MEDICAL SCIENCES AND
RESEASRCH
COIMBATORE

This is to certify that the Dissertation work entitled “**DIAGNOSTIC PERFORMANCE OF COMPUTED TOMOGRAPHIC CORONARY ANGIOGRAPHY FOR EVALUATION OF CORONARY ARTERY STENSOSIS IN INDIVIDUALS WITH TYPICAL OR ATYPICAL CHEST PAIN WITHOUT KNOWN CORONARY ARTERY DISEASE**” is the bonafied work of **Dr.Suganya Subbulakshmi.J** in the department of Radiodiagnosis, PSG Institute of Medical Sciences and Research, Coimbatore in partial fulfillment of the regulations for the award of degree of M.D in Radiodiagnosis.

Dr. B.DevAnand
Professor and HOD
Department of Radiodiagnosis
PSG IMS & R

Dr.S. Ramalingam
Principal
PSG IMS & R

Place : Coimbatore

Date :

ACKNOWLEDGEMENT

Foremost, I would like to express my sincere gratitude to my professor and HOD **Dr. B. Devanand** and my guide **DR .Elango** for his ever friendly co-operation which was present throughout the preparation of this work. This work would not have been possible without his guidance, support and encouragement. **Dr. B. Devanand** will always be a key inspiration to me.

I would like to thank **Dr.S. Ramalingam** Principal of PSG medical college for providing me with the opportunity and resources to accomplish my research

I would like to thank and express my sincere gratitude to **Dr. Rajakumar and Dr. Maheswaran** for providing me with the motivation to complete my research work and helping me with the statistical analysis and proof reading, enabling me to complete this study.



PSG Institute of Medical Sciences & Research

Institutional Human Ethics Committee

Recognized by The Strategic Initiative for Developing Capacity in Ethical Review (SIDCER)
POST BOX NO. 1674, PEELAMEDU, COIMBATORE 641 004, TAMIL NADU, INDIA
Phone : 91 422 - 2598822, 2570170, Fax : 91 422 - 2594400, Email : ihec@psgimsr.ac.in

June 23, 2014

To
Dr J Suganya Subbulakshmi
Postgraduate
Department of Radiology
PSG IMS & R
Coimbatore

The Institutional Human Ethics Committee, PSG IMS & R, Coimbatore -4, has reviewed your proposal on 16th May, 2014 in its expedited review meeting held at IHEC Secretariat, PSG IMS&R, between 10.00 am and 11.00 am, and discussed your study proposal entitled:

"Diagnostic performance of computed tomographic coronary angiography for evaluation of coronary artery stenosis in comparison with conventional angiogram in patients without known coronary artery disease"

The following documents were received for review:

1. Duly filled application form
2. Proposal
3. Informed consent forms
4. Proforma
5. Permission letter from the concerned Head of Department
6. CV
7. Budget

After due consideration, the Committee has decided to approve the study.

The members who attended the meeting at which your study proposal was discussed are as follows:

Name	Qualification	Responsibility in IHEC	Gender	Affiliation to the Institution Yes/No	Present at the meeting Yes/No
Dr P Sathyan	DO, DNB	Clinician, Chairperson	Male	No	Yes
Dr S Bhuvaneshwari	M.D	Clinical Pharmacologist Member - Secretary	Female	Yes	Yes
Dr Sudha Ramalingam	M.D	Epidemiologist Alt. Member - Secretary	Female	Yes	Yes
Dr Y S Sivan	Ph D	Member - Social Scientist	Male	Yes	Yes
Dr D Vijaya	Ph D	Member - Social Scientist	Female	Yes	Yes

The approval is valid for one year.



PSG Institute of Medical Sciences & Research **Institutional Human Ethics Committee**

Recognized by The Strategic Initiative for Developing Capacity in Ethical Review (SIDCER)

POST BOX NO. 1674, PEELAMEDU, COIMBATORE 641 004, TAMIL NADU, INDIA

Phone : 91 422 - 2598822, 2570170, Fax : 91 422 - 2594400, Email : ihec@psgimsr.ac.in

We request you to intimate the date of initiation of the study to IHEC, PSG IMS&R and also, after completion of the project, please submit completion report to IHEC.

This Ethics Committee is organized and operates according to Good Clinical Practice and Schedule Y requirements.

Non-adherence to the Standard Operating Procedures (SOP) of the Institutional Human Ethics Committee (IHEC) and national and international ethical guidelines shall result in withdrawal of approval (suspension or termination of the study). SOP will be revised from time to time and revisions are applicable prospectively to ongoing studies approved prior to such revisions.

Kindly note this approval is subject to ratification in the forthcoming full board review meeting of the IHEC.

Yours truly,


23.6.17

Dr S Bhuvaneshwari

Member - Secretary

Institutional Human Ethics Committee



PLAGIARISM REPORT FROM TURNITIN.COM



Digital Receipt

This receipt acknowledges that Turnitin received your paper. Below you will find the receipt information regarding your submission.

The first page of your submissions is displayed below.

Submission author: 201318101.m.d Radiodiagnosis Su...
Assignment title: TNMGRMU EXAMINATIONS
Submission title: thesis final
File name: suganya_thesis20-9.docx
File size: 335.23K
Page count: 77
Word count: 4,651
Character count: 26,363
Submission date: 28-Sep-2015 07:52AM
Submission ID: 570653049

INTRODUCTION

Chest pain is the presenting symptom for a number of clinical condition. The cause of chest pain must be diagnosed and accordingly treated, especially if the cause is of cardiac origin. Ischemic heart disease is one among the most common and important pathology. The underlying pathology is due to atherosclerosis of the vessels.

Catheter angiogram is considered as gold standard in detecting coronary artery stenosis. It is an invasive procedure and has more complications related to catheter placement and patient recovery. Non invasive imaging of coronaries is possible now due to the development of multi-detector row computed Tomography. Multiple studies have proved that if image quality is adequate then coronary stenosis can be visualized accurately. It provides additional information about the nature of plaque and plaque composition. The plaque can be characterized as vulnerable plaque or stable plaque.

It can also provide non-coronary information like myocardial morphology, valvular morphology and cardiac function as well. It can also effectively rule out other causes of chest pain like aortic dissection/aneurysm

Turnitin Document Viewer - Google Chrome

https://turnitin.com/dv?o=570653049&u=1043011767&s=&student_user=1&lang=en_us

The Tamil Nadu Dr.M.G.R.Medical ...

TNMGRMU EXAMINATIONS - DUE 30-...

thesis final

BY 201318101 M.D.RADIOLOGY SUGANYA SUBBULAKSHMI, J

14% SIMILAR

OUT OF 0

Originality

GraderMark

PearlMark

turnitin

Match Overview

1

www.siam-property.com

Internet source

3%

2

www.scct.org

Internet source

2%

3

intl-circ.ahajournals.org

Internet source

1%

4

"European Society of C...

Publication

1%

5

scct.org

Internet source

1%

6

A. Knez. "Diagnostic ac...

Publication

1%

7

"ECR - Final Program...

Publication

1%

8

Yang, Lin, Lei Xu, U. J...

Publication

10%

INTRODUCTION

Chest pain is the presenting symptom for a number of clinical condition..

The cause of chest pain must be diagnosed and accordingly treated, especially if the cause is of cardiac origin. Ischemic heart disease is one among the most common and important pathology. The underlying pathology is due to atherosclerosis of the vessels.

Catheter angiogram is considered as gold standard in detecting coronary artery stenosis. It is an invasive procedure and has more complications related

PAGE: 1 OF 77

08:04

28-09-2015

TABLE OF CONTENTS

S. NO	CONTENT	PAGE NO
1	INTRODUCTION	1
2	AIMS AND OBJECTIVES	4
3	MATERIALS AND METHODS	6
4	REVIEW OF LITERATURE	13
5	OBSERVATION AND RESULTS	30
6	DISCUSSION	58
7	SUMMARY	64
8	CONCULSION	66
9	LIMITATIONS & RECOMMENDATIONS	68
10	IMAGES	71
11	BIBLIOGRAPHY	80
12	ANNEXURES	84
13	MASTER CHART	88

ABSTRACT

AIM & OBJECTIVE

Primary Aim of the study

1. Detection of coronary artery stenosis with CT coronary angiography in comparison with conventional coronary angiography
2. Correlation of grading of stenosis in CT coronary angiography with conventional coronary angiography

Secondary aim

To assess the normal luminal diameter of coronary arteries on CT coronary angiography in Indian population

MATERIAL AND METHODS

In our prospective cohort study, which includes 20 patients presenting with typical/ atypical chest pain who underwent both CT and catheter coronary angiogram were included in the study. Vessels were analyzed on segment basis for any stenosis if so they were graded accordingly

RESULTS

Stenosis of more than 50% was considered as significant stenosis. Sensitivity, specificity, PPV and NPV for significant stenosis were 93%, 98%, 90% and 98% respectively in our study. Overall sensitivity, specificity, PPV and NPV for detecting stenosis in CT was 87.8%, 97.9%, 92.3% and 96.5% respectively.

CONCLUSION

Based on the study CT coronary angiography is sensitive in detecting clinically significant stenosis provided the quality of the image is adequate.

INTRODUCTION

Chest pain is the presenting symptom for a number of clinical condition.. The cause of chest pain must be diagnosed and accordingly treated, especially if the cause is of cardiac origin. Ischemic heart disease is one among the most common and important pathology. The underlying pathology is due to atherosclerosis of the vessels.

Catheter angiogram is considered as gold standard in detecting coronary artery stenosis. It is an invasive procedure and has more complications related to catheter placement and patient recovery. Non invasive imaging of coronaries is possible now due to the development of multi-detector row computed Tomography. Multiple studies have proved that if image quality is adequate then coronary stenosis can be visualized accurately. It provides additional information about the nature of plaque and plaque composition. The plaque can be characterized as vulnerable plaque or stable plaque.

It can also provide non-coronary information like myocardial morphology, valvular morphology and cardiac function as well. It can also effectively rule out other causes of chest pain like aortic dissection/aneurysm and pulmonary thrombo embolism in the same study. CT is also fast and simple.

We in our prospective study wish to determine the diagnostic efficacy of Multi Detector Computed Tomography coronary angiography considering Catheter angiogram as gold standard and whether CT can replace Catheter angiogram for diagnosis, while the latter can solely be reserved for therapeutic applications.

AIMS & OBJECTIVES

AIM OF THE STUDY:

Primary Aim of the study

1. Detection of coronary artery stenosis with CT coronary angiography in comparison with conventional coronary angiography
2. Correlation of grading of stenosis in CT coronary angiography with conventional coronary angiography

Secondary aim

To assess the normal luminal diameter of coronary arteries on CT coronary angiography in Indian population

MATERIALS AND METHODS

INCLUSION CRITERIA:

- Patients presenting with typical / atypical chest pain undergoing both CT coronary angiogram and catheter angiogram
- Patients who are capable of understanding the study constraints and conform with the guidelines of informed consent

EXCLUSION CRITERIA:

- Pregnancy.
- Patient allergic to iodinated contrast
- Serum Creatinine greater than 1.4 mg/dl
- Cardiac rhythm abnormalities.
- Patients with heart rate >70bpm and in whom beta-blocker, calcium-channel blocker are contraindicated.
- K/C/O Coronary artery disease
- Patient who did not undergo a subsequent catheter angiogram
- Calcium score of more than 600

MATERIAL & METHODS:

A total of 20 consecutive patients (from the year 2013-2014) with chest pain, referred for CTCA and subsequently assessed by catheter angiogram were included.

The study was conducted in the department of radiology at PSG Hospital

Scanning equipment

CECT was performed in multi detector Siemens SOMATOM Definition edge 128 slice scanner.

Pre procedure requirements

1. NPO for 6 hours.
2. 18 gauge intravenous catheter in right antecubital vein
3. Beta blocker (T.Metoprolol 25-100mg) to achieve heart rate of less than 70 beats per minute
4. Sublingual Nitroglycerin spray

Patient positioning

Patient in supine position with arms raised above head and heart centered within the gantry.

Contrast

Intravenous contrast—Non ionic iodinated contrast 370mg iodine /ml injected through pressure injector at a rate of 5.5 ml/sec, with a dosage of 1.0-1.5 ml / kg followed by saline chase of 40ml (5.5ml/sec)

Scanning technique

Retrospective ECG gating is used for image reconstruction

Following series were obtained-

- ▶ Scanogram
- ▶ Plain CT
- ▶ Post contrast study

Scanogram

Scanogram is taken in suspended inspiration.

Plain CT

From the scanogram field of view is chosen.

Plain scan is done in suspended inspiration.

Post contrast

From plain images FOV is chosen accordingly from just distal to coronary ostium till the cardiac apex to give adequate margin for movement during respiration. Image acquisition starts using bolus tracking technique with 6 sec delay before monitoring starts and ROI in descending aorta with a threshold of 100 HU for automatic triggering.

Image reconstruction

From the raw data, 0.65 mm contiguous axial images are reconstructed in multiple phases of the cardiac cycle and best diastole & systole segments are selected. Multiplanar reconstruction (MPR), curved MPR, maximum intensity projection (MIP) and Volume rendering technique (VRT) are created using these axial images as source using SYNGOVIA multi modality work station.

Image analysis

PLAIN

AGASTON scoring system was followed to quantify the amount of atherosclerotic coronary calcification.

Post contrast images

Post contrast axial, MPR, curved MPR, MIP and VRT images were used to analyze the vessel lumen, presence of any plaque and detection and quantification of stenosis if any.

Catheter angiogram was done after 1-2 weeks of CTCA. Catheter angiogram was performed by well trained and experienced cardiologist.

Considering catheter angiogram as gold standard the sensitivity, specificity, positive and negative predictive values of CTCA was evaluated.

In addition to the luminal diameter of vessels, dominance of the coronary circulation anatomical variation if any and calcium score was also noted.

STUDY DESIGN



REVIEW OF LITERATURE

REVIEW OF LITERATURE

ANATOMY

CORONARY ARTERY

Coronary artery is a vasa vasorum that supplies the heart.

The coronary artery arises just superior to the aortic valve and supply the heart

The aortic valve has three cusps –

1. Left coronary cusp
2. Right coronary cusp
3. non-coronary cusp



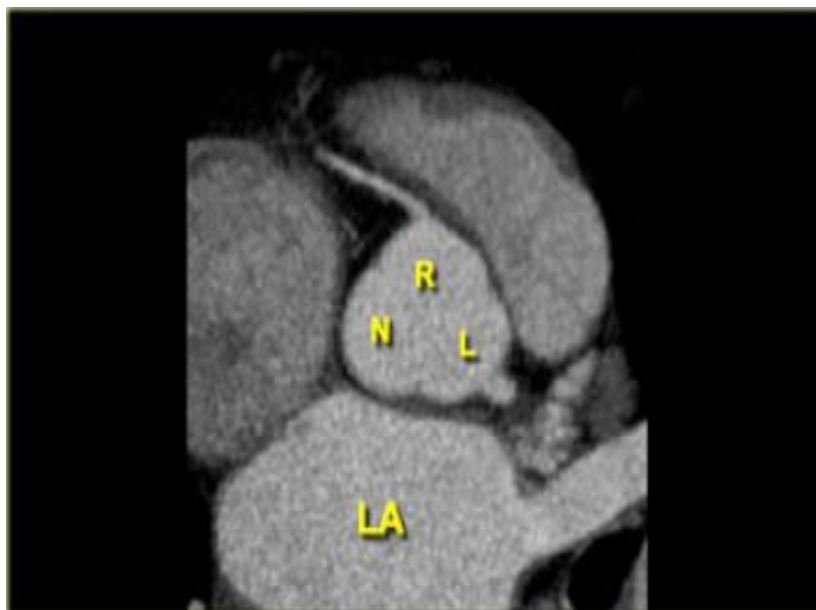

FIG 1 origin of vessels

Right coronary artery

Arises from right coronary cusp.

Courses to the inferior part of septum through the right atrio-ventricular groove

Branches

- Conus branch – 1st branch supplies the RVOT
- Sinus node artery – 2nd branch - SA node
- Acute marginal arteries-Arise at acute angle and runs along the margin of the right ventricle above the diaphragm.
- Posterolateral ventricular branch
- Posterior descending artery :

Area of distribution:

1) Right atrium

2) Ventricles

i) Greater part of right Ventricle except the area adjoining the anterior IV groove.

ii) A small part of the left ventricle adjoining posterior IV groove.

3) Posterior part of the IV septum

4) Whole of the conducting system of the heart, except part of the left br of AV bundle

Left coronary artery

Arises from left coronary cusps

Travels between RVOT anteriorly and left atrium posteriorly.

Almost immediately bifurcate into LAD and LCx

Length – 10-15mm

Left anterior descending artery (LAD):

The LAD courses till the apex through the inter ventricular groove anteriorly.

Branches

1. Diagonal branches D1 and D2

2. Septal branch

3. Conus branch

Area of distribution

1. Septum in its anterior part through the septal branches
2. Left ventricle in its anterior part through the diagonal branches.
3. AV-bundle.

Left circumflex artery (LCx)

LCx lies in between the left atrium and ventricle in the atrio-ventricular groove

Branches

1. Obtuse marginal branches (OM1 and OM2)
2. Ventricular branches
3. Atrial rami

Area of distribution

Lateral wall of the left ventricle.

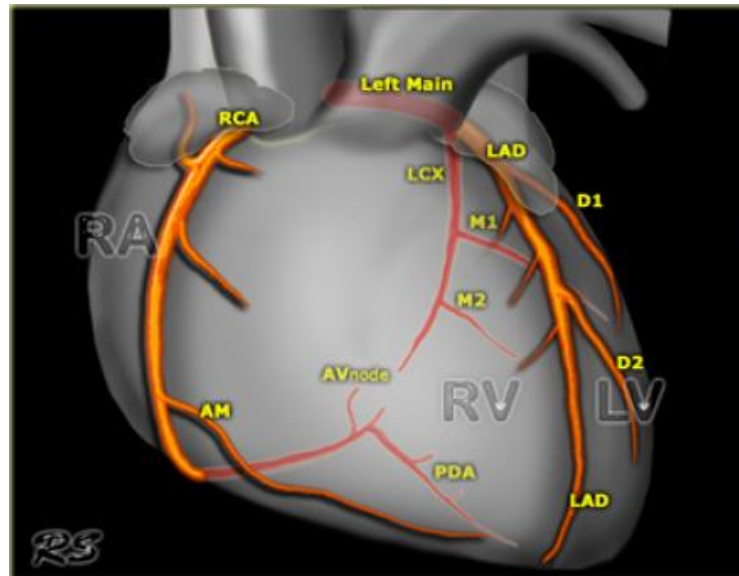

FIG 2 coronary vessels and its branches

Ramus intermedius

In few cases there is one more vessel arising in between LAD and LCx know as the ramus intermedius which acts as a diagonal branch of the LCx.

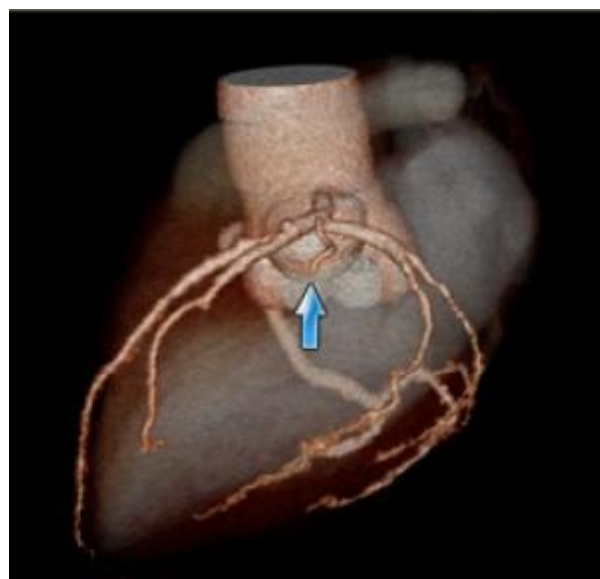

FIG 3 ramus intermedius vessel

Common vessel anomalies

1. Left anterior descending and Left circumflex originating from separate ostia
2. Left anterior descending origin from right sinus instead of left.
3. Right coronary artery origin from the sinus or from aortic wall
4. Right coronary artery origin from left sinus
5. Left main coronary artery origin from right sinus

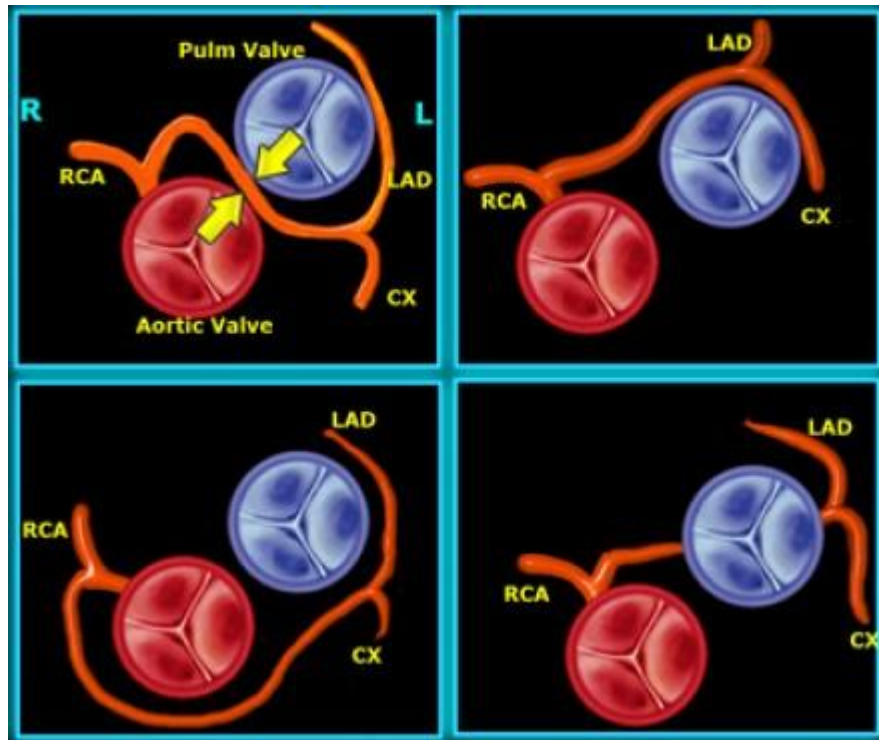

FIG 4 anatomical variations in origin

Dominance

Coronary circulation dominance can be either right dominant or left dominant or co-dominant based on the vessel which gives rise to posterior descending artery and poster lateral ventricular branch. The system is right dominant if PDA and PLVB arise from right coronary artery. Similarly if PDA and PLVB arises from left circumflex then it is said left dominant. If PDA arises from RCA and PLVB from LCx then it is co dominant.[13]

Fig 5. Segmentation of coronary vessels



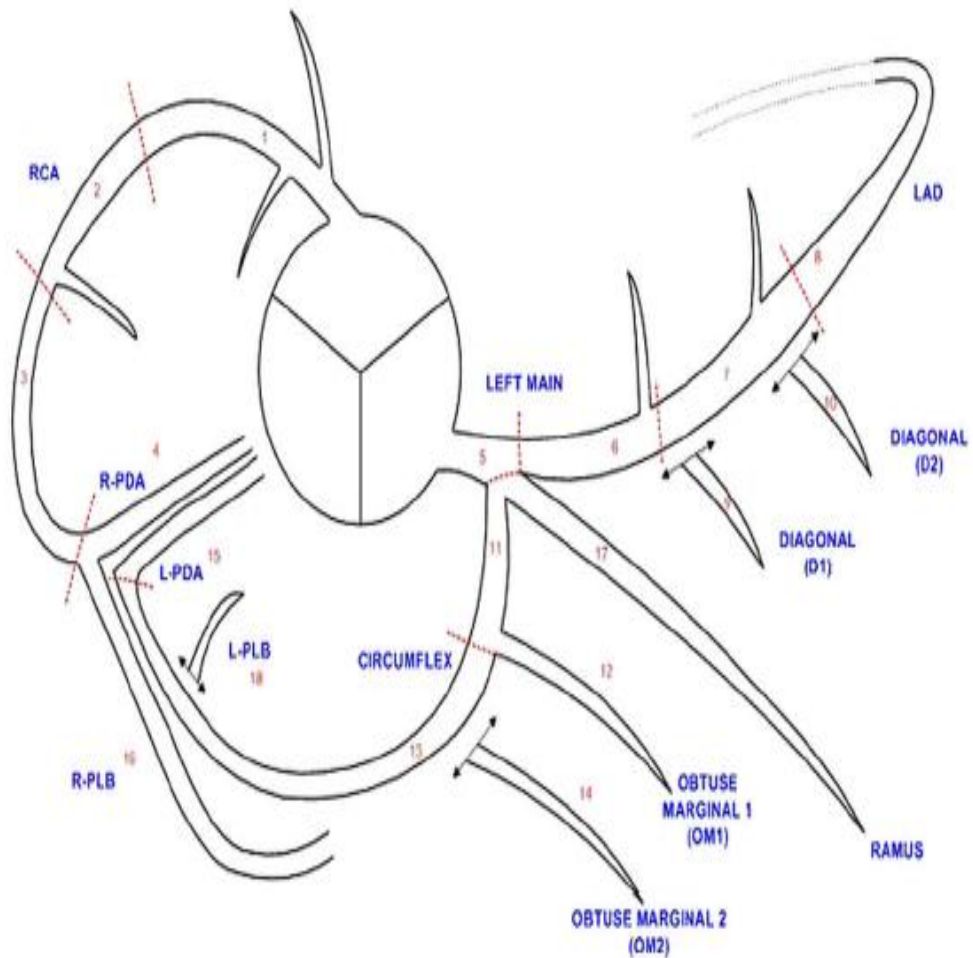

According to Society of cardiovascular computed tomography [SCCT] guidelines 2009 [7] for the interpretation and reporting of Coronary computed tomographic angiography the coronary arteries are divided into 18 segments for standard reporting and communication.

Table 1 Segmentation of coronary vessels

Segment 1	Proximal RCA
Segment 2	Mid RCA
Segment 3	Distal RCA
Segment 4	Right PDA
Segment 5	LMA
Segment 6	Proximal LAD
Segment 7	Mid LAD
Segment 8	Distal LAD
Segment 9	Diagonal 1
Segment 10	Diagonal 2
Segment 11	Proximal Lcx
Segment 12	OM1
Segment 13	Distal Lcx
Segment 14	OM2
Segment 15	Left PDA
Segment 16	Right PLB
Segment 17	Ramus
Segment 18	Left PLB

According to Society of cardiovascular computed tomography guidelines 2009[7] for the interpretation and reporting of CT coronary angiography the recommended quantitative and qualitative grading are as follows

Recommended Quantitative Stenosis Grading

- 0 Normal: Absence of plaque and no luminal stenosis
- 1 Minimal: Plaque with less than 25% stenosis
- 2 Mild: 25%–49% stenosis
- 3 Moderate: 50%–69% stenosis
- 4 Severe: 70%–99% stenosis
- 5 Occluded

Recommended Qualitative Stenosis Grading

- 0 Normal: Absence of
- 1 Minimal: Plaque with negligible impact on lumen
- 2 Mild: Plaque with no flow-limiting stenosis
- 3 Moderate: Plaque with possible flow-limiting disease
- 4 Severe: Plaque with probable flow-limiting disease
- 5 Occluded

Alexander W. Leber et al [1] studied the likelihood of CAD in intermediate risk group using CT coronary angiography. The study assessed the coronary status in intermediate risk group using dual X-ray source MDCT coronary angiography. In this study 90 patients were included out of which diagnostic quality was obtained only in 88 patients. CT angiography was compared with catheter angiography. Catheter angiography showed 18 stenosis which were more than 75 % and twenty four stenosis which were 50-75%. These results were compared with CT angiography. Out of 18 stenosis which were more than 75% 17 were correctly identified and one was underestimated. Out of twenty-four stenosis ranging from 50 to 75%, 17 were correctly graded. Five were overestimated, and three was underestimated. The study showed good correlation between dual source CT and catheter angiography with a slight tendency to overestimate the degree of stenosis. The study showed MDCT can accurately rule out coronary stenosis in intermediate risk group independent of heart rate.

Nico R. Mollet et al [2] studied the role of CT coronary angiography in 52 patients presenting with atypical chest pain, stable or unstable angina pectoris, or non–ST-segment elevation myocardial infarction. Patients with stable sinus rhythm and heart rate less than 70 were included in the study. Patients with heart rate more than 70 were given beta blockers. Patients underwent both CT and catheter angiography. Catheter angiography was taken as standard. CT scans were analyzed by two observers. Stenosis of more than 50% was considered as significant stenosis. Significant coronary stenoses were detected with 99% sensitivity and 95% specificity in comparison with catheter angiography. Except for one patient, all other angiographically normal patients were correctly identified. The study concluded that reliability of CT is high for identifying non significant coronary obstruction. Further patients with significant disease were also correctly diagnosed, except for one case. The study showed good correlation between CT and catheter angiography in the classification of patients having no stenosis or with stenosis.

Stephan Achenbach et al [3] studied the applicability and quality of CT coronary angiogram. Twenty five patients were included in this study in whom catheter angiography was done and significant stenosis was ruled out. Retrospective ECG gating was used for acquisition and images were reconstructed. CT angiography was used to determine the vessel length, contrast-to-noise ratio, and the diameter correlation between CT and catheter angiography. This study concluded that 78% of the vessels were visualized free of motion artifacts; vessel diameters in CT showed good correlation to quantitative catheter angiography. The mean contrast-to-noise ratio was 9.3. They also studied the cardiac phase within yielded optimal image quality, which showed that it varies with patients and different vessels. Optimal image quality was achieved for LMA and LAD in 70% or 80% of the cardiac cycle and 50% for RCA and LCx.

Gilbert L. Raff et al [4] studied the diagnostic accuracy of CT coronary angiography using 64 slice CT scanner. Study included a total of 70 patients who underwent both CT and coronary angiography. Patients with atrial fibrillation, high calcium score and obese patients were excluded from the study. All vessels including those with 1.5mm diameter were analyzed for any lesions. These lesions were compared quantitatively and qualitatively with catheter angiography for each vessel and each segment. Sensitivity, specificity, PPV and NPV for significant stenosis were calculated. Negative predictive value for significant stenosis was 97% . Positive predictive value was 66%. Sensitivity and specificity was 86% and 96% respectively. Sensitivity, specificity, PPV and NPV for artery was calculated which was 91%, 92%, 80%, and 97%, respectively and for patients 95%, 90%, 93%, and 93%, respectively. The effect of calcium score on CT accuracy was analyzed. Results demonstrated that high accuracy was there when calcium score was low and moderate but when AGASTON score was more than 401 there was reduced specificity and negative predictive value. Influence of obesity on accuracy of CT coronary angiography was studied which showed that obesity has significant influence on the accuracy. Also influence of heart rate on multi-detector CT coronary angiography accuracy was studied. When heart rate was within seventy

beats/min there was better accuracy but heart rate of more than 70bpm showed declining sensitivity specificity positive predictive value and negative predictive value (sensitivity declining to 88%, specificity to 71%, PPV to 78%, and NPV to 83%).

Sebastian Leschka et al [5] studied the accuracy of 64 slice multi-detector computed tomography coronary angiography in comparison with catheter angiography. Sixty seven patients with suspected CAD were included in this study and the results were compared with catheter angiography. All vessels were included for the assessing significant stenosis Image quality was graded as excellent, good and adequate and were sixty-one percent, thirty one percent and eight percent respectively and best results were obtained in the proximal coronary arteries. None of the vessel segment was excluded from analysis. Thirty six percent of the forty nine percent calcified vessels had massive calcification causing beam hardening artifacts and impairing the image quality. The overall sensitivity, specificity, PPV and NPV were calculated which were 94%,97%.87% and 99% respectively. Three stenosis were missed due to motion artifact. Patients without coronary artery disease were correctly identified by CT. The study concluded that CT coronary angiography provided high diagnostic accuracy for assessing coronary stenosis.

OBSERVATION AND RESULTS

In this study a total of 20 patients were included. Catheter angiogram detected 41 stenoses. Out of which 36 were detected by CT coronary angiogram and 5 lesions were missed. Three stenosis which were not detected by conventional angiogram were detected by CT.

Table 2: Age wise distribution of study group

Age Group	Frequency	Percentage
40-50	6	30
50-60	12	60
60-70	2	10
Total	20	100

Fig 6: Age wise distribution of study group

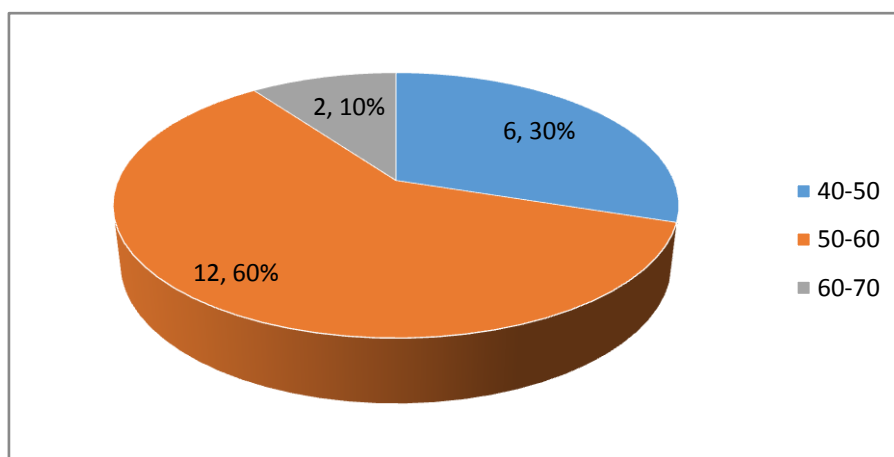

In our study group the mean age was 52.8 with a standard deviation of 7.516.

Table 3: Sex wise distribution:

Sex	Frequency	Percent
Male	19	95
Female	1	5
Total	20	100

Fig 7. Sex wise distribution

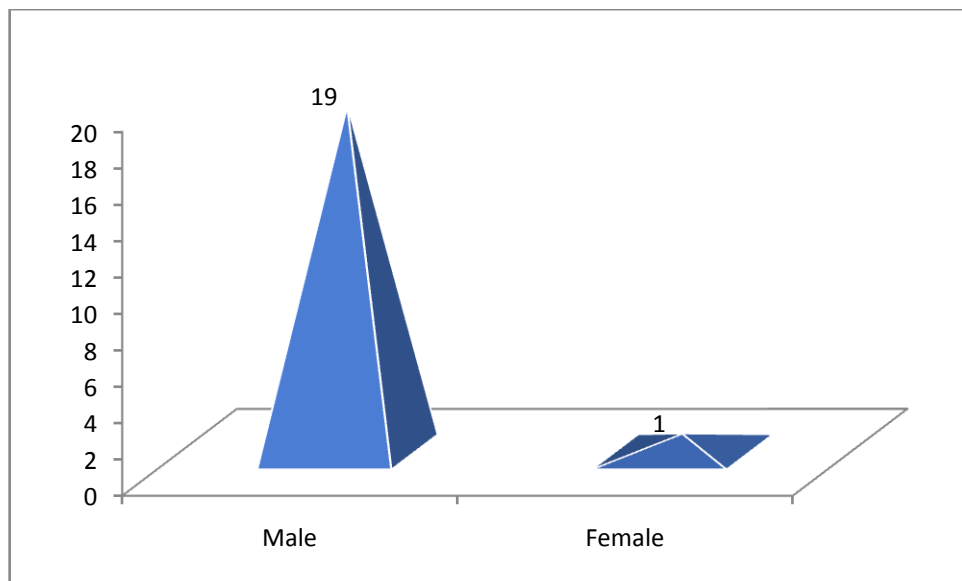

In our study group of 20 patients 19 were male and one was female.

Table 4: Calcium scoring

Score	Frequency	Percentage
0-10	9	45
11 - 100	5	25
100-400	6	30
Total	20	100

Fig 8. Calcification



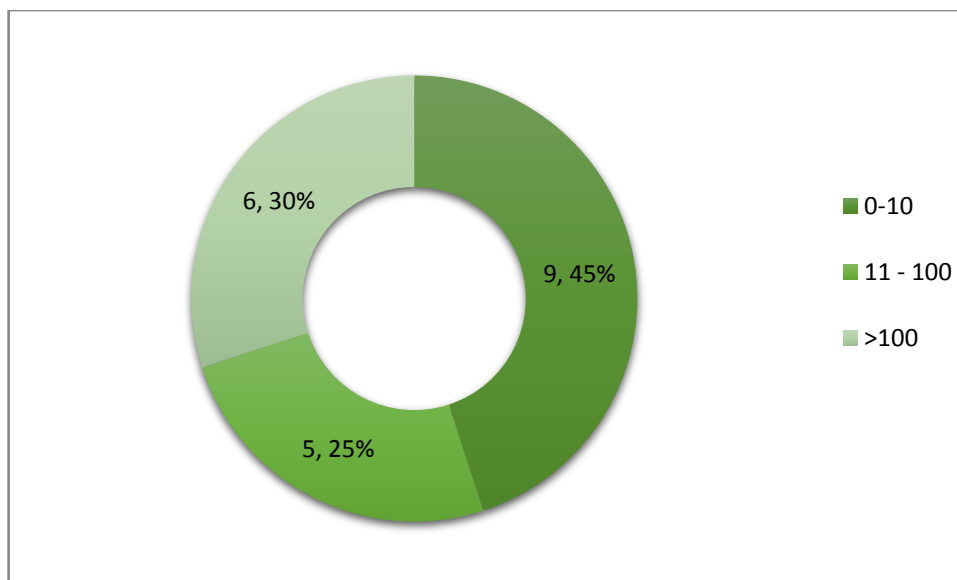

In our study population the mean calcium scoring was 85.825 with a standard deviation of 135.5271

Fig 9:CT Vs Cath in detecting minimal stenosis (<20%)



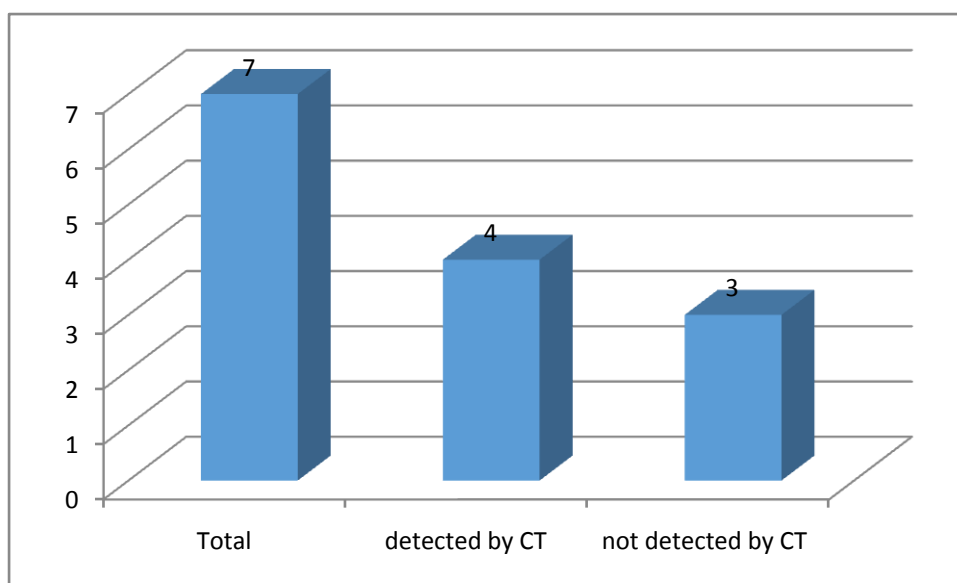

A total of 7 minimal stenosis was detected by catheter angiogram. In this study 4 was detected by CT, 3 were not detected.

**Fig 10: Grading correlation between CT & CATH ANGIO for
minimal stenosis**

**CT grading for the four cases of minimal stenosis diagnosed in
CATH ANGIO**



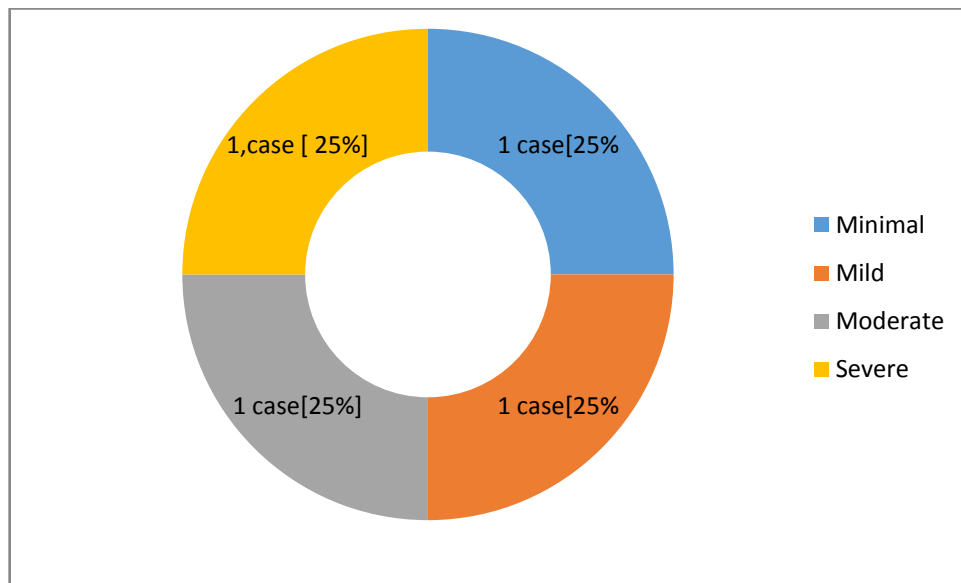

A total of 7 minimal stenosis was detected by catheter angiogram. In this study 4 was detected by CT and 3 were not detected. In four minimal stenosis detected in CT only one was graded as minimal stenosis.

Fig 11.CT Vs Cath in detecting mild stenosis



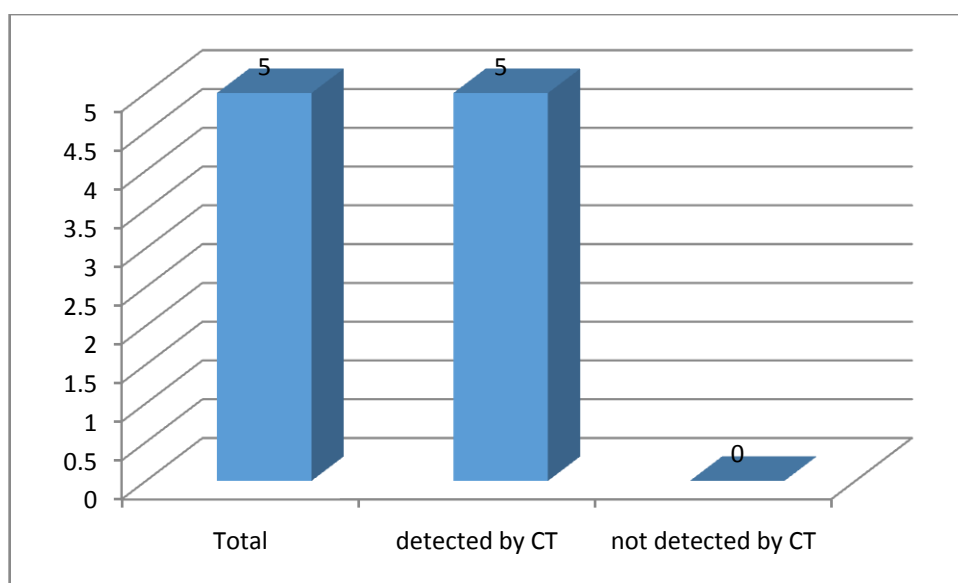

A total of 5 mild stenosis was detected by catheter angiogram. CT coronary angiogram detected all the five mild stenosis accurately.

**Fig12: Grading correlation between CT & CATH ANGIO for
mild stenosis**

**CT grading for the five cases of mild stenosis diagnosed in
CATH ANGIO**



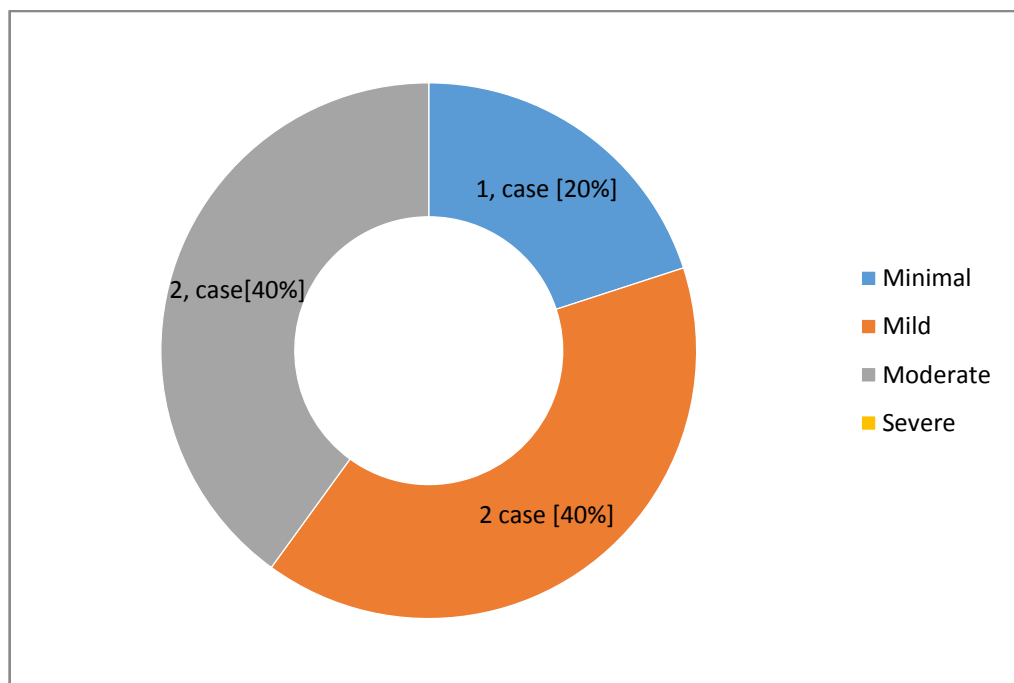

In this study five mild stenosis were detected in CT and only two were correctly graded as mild stenosis

Fig 13.CT Vs Cath in detecting moderate stenosis:



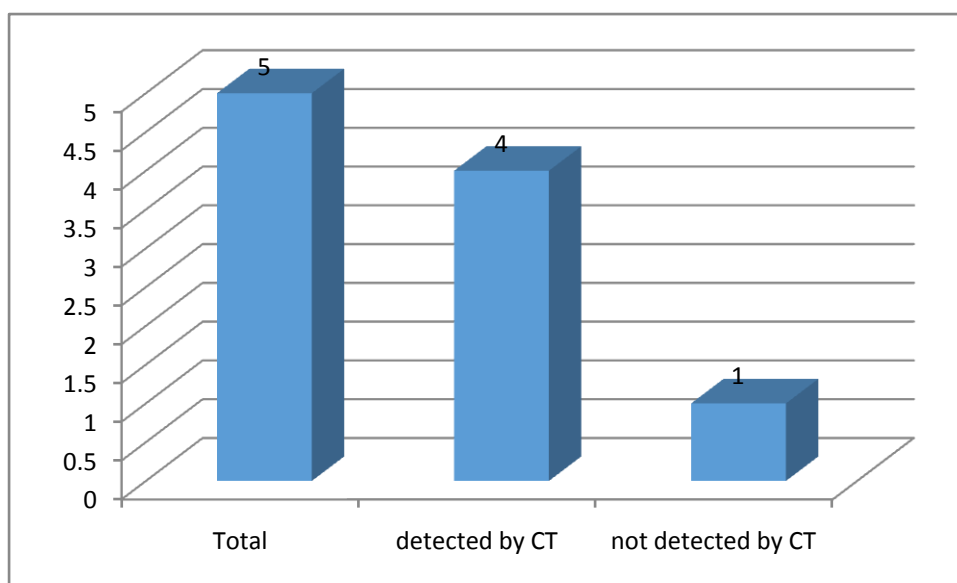

Totally there were 5 moderate stenosis detected in catheter angiogram. Out of this 5 stenosis 4 were accurately detected by CT angiogram and 1 was not detected.

Fig. 14 Grading correlation between CT & CATH ANGIO for moderate stenosis

CT grading for the four cases of moderate stenosis diagnosed in CATH ANGIO



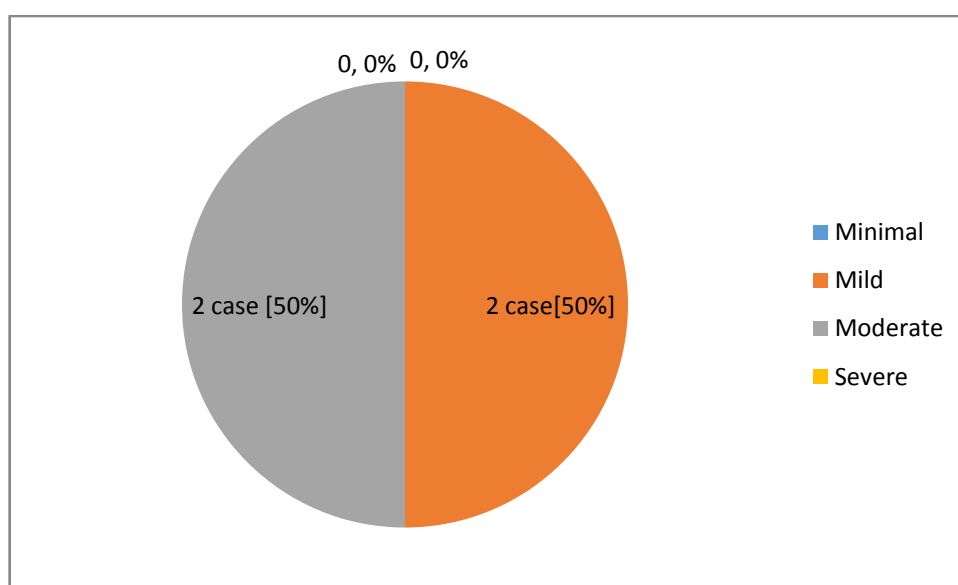

Out of four moderate stenosis detected in CT, two were correctly graded as moderate stenosis.

Fig 15 CT Vs Cath in detecting severe stenosis



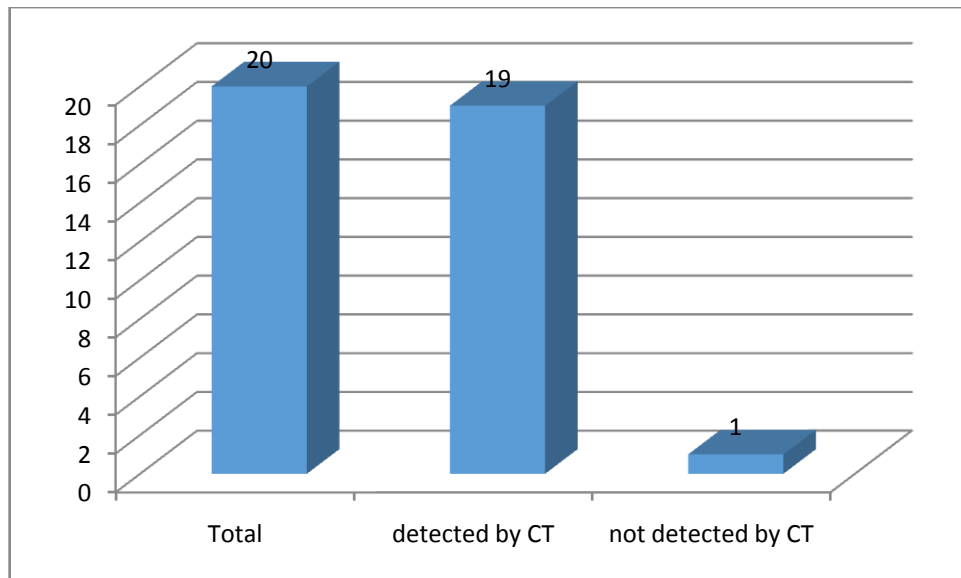

A total of 20 severe stenosis were detected in catheter angiogram. Nineteen cases were accurately detected in CT. One stenosis was not detected in CT due to poor filling of distal LAD.

**Fig 16 Grading correlation between CT & CATH ANGIO for
severe stenosis**

**CT grading for the nineteen cases of severe stenosis diagnosed in
CATH ANGIO**



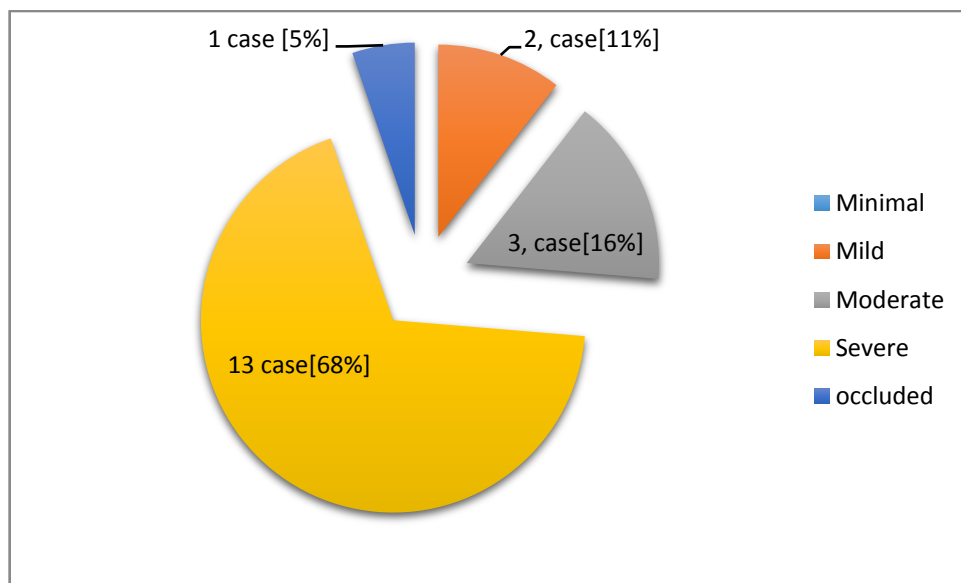

Out of 19 severe stenosis detected in CT, 13 were correctly graded as severe stenosis which corresponds to 68 %

Fig 17 CT Vs Cath in detecting occlusion



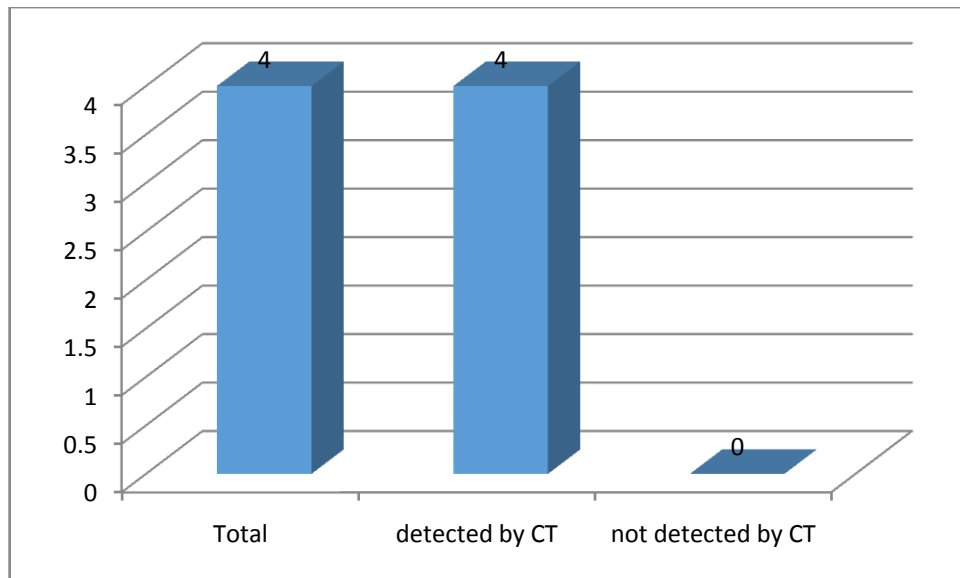

Totally four occluded stenosis were detected both in catheter angiogram and CT coronary angiogram.

**Fig 18 Grading correlation between CT & CATH ANGIO for
occlusion**

**CT GRADING for the four cases of occlusion diagnosed in
CATH ANGIO**



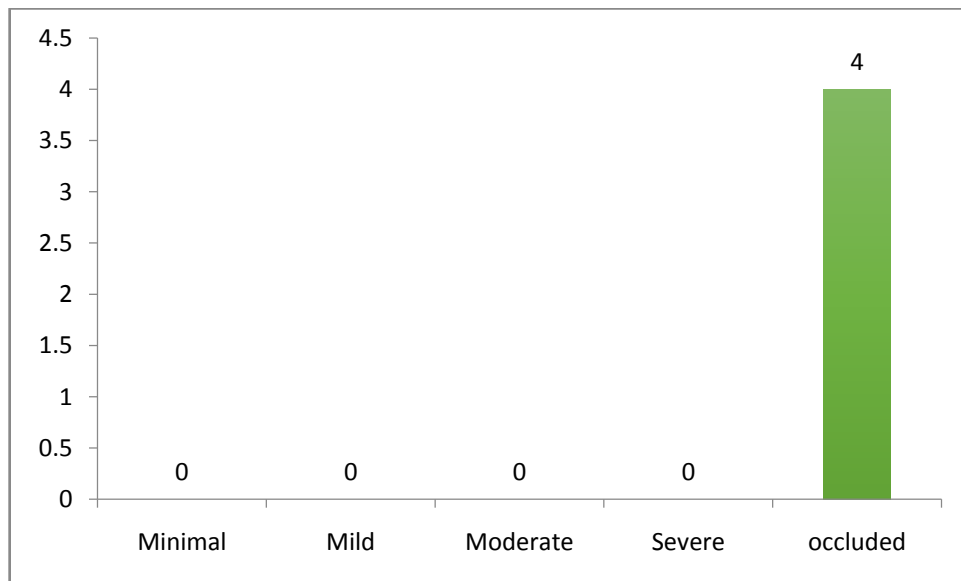

All the four were correctly graded as total occlusion.

Fig 19 Vessel wise distribution of the stenosis



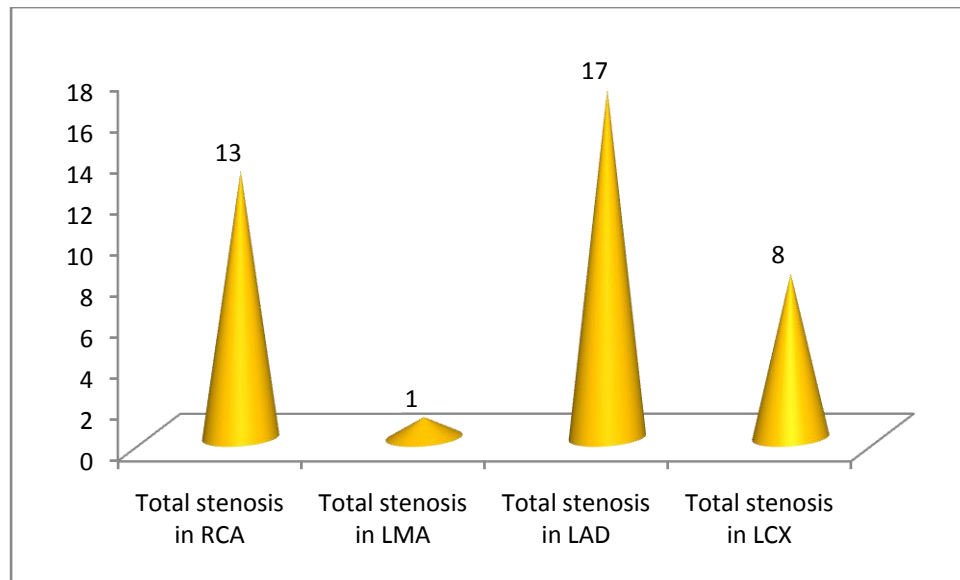

On comparing the stenosis vessel wise, maximal involvement was seen in LAD followed by RCA. The least involved vessel was left main coronary.

Fig 20 Segment wise distribution of stenosis in RCA



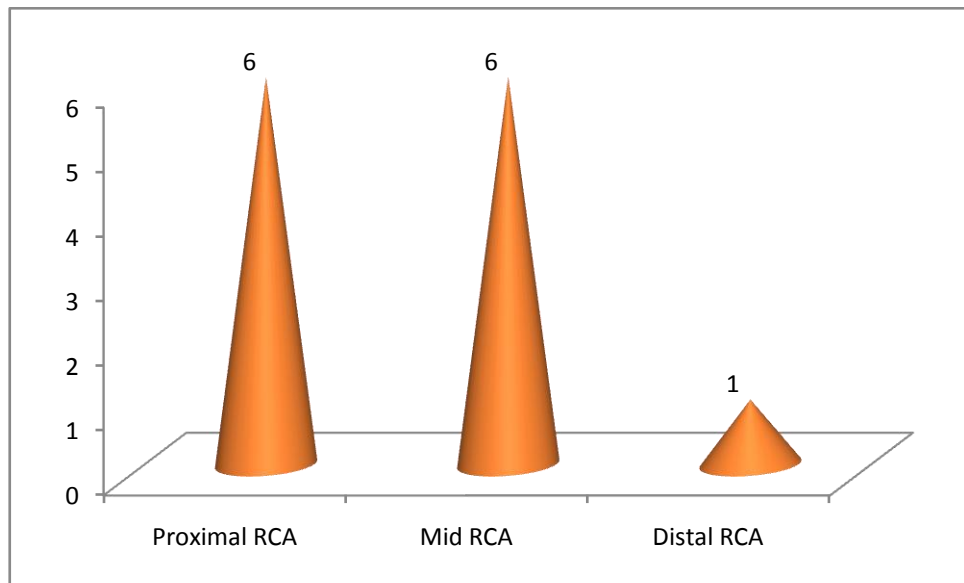

On comparing the segment wise involvement in right coronary artery distal RCA was least affected.

Fig 21 Segment wise distribution of stenosis in LAD



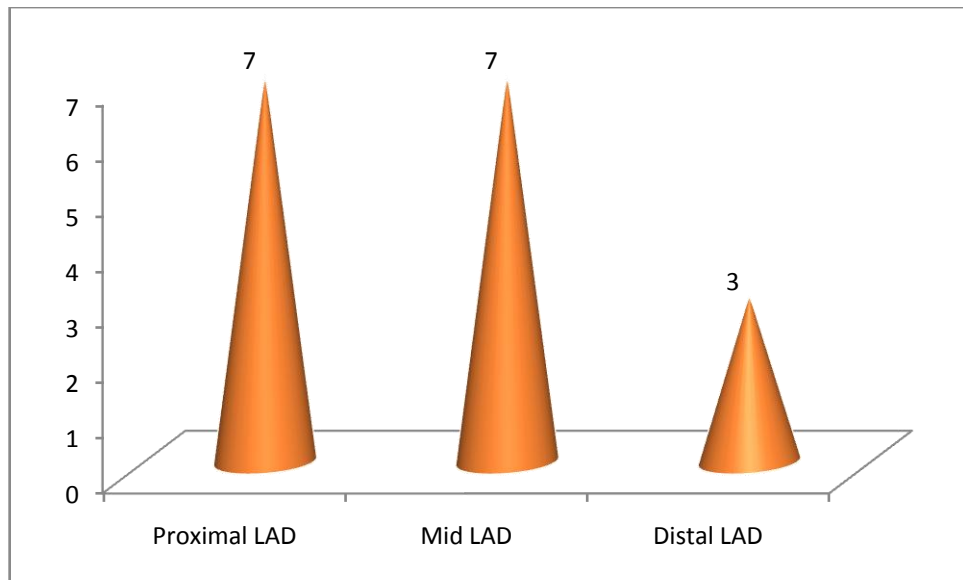

On comparing the segment wise involvement in left coronary artery distal LAD was least affected. The distribution was same in proximal and mid LAD.

Fig 22 Segment wise distribution of stenosis in LCx



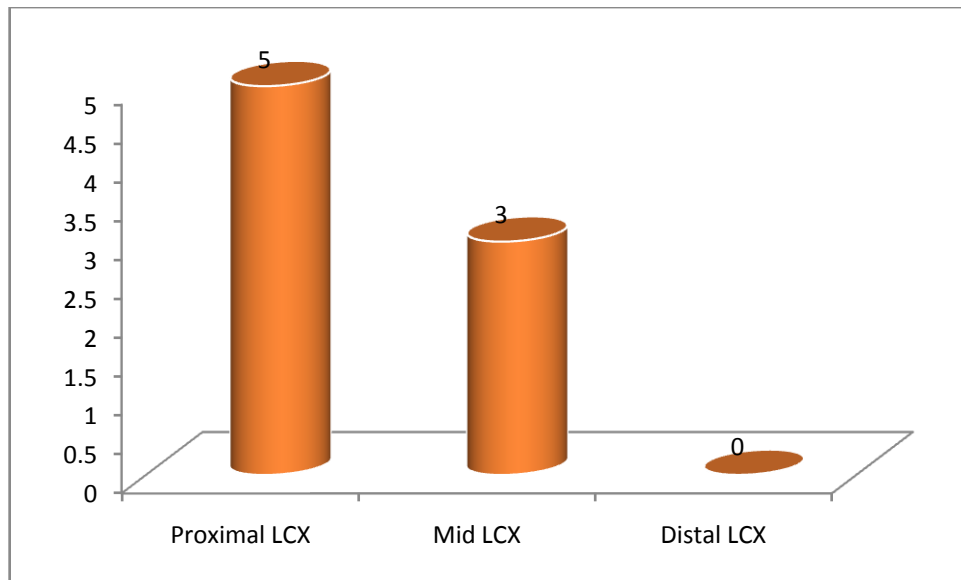

On comparing the segment wise involvement in left circumflex, proximal LCx was involved in 5 out of 8 cases.

Fig 23 Dominance



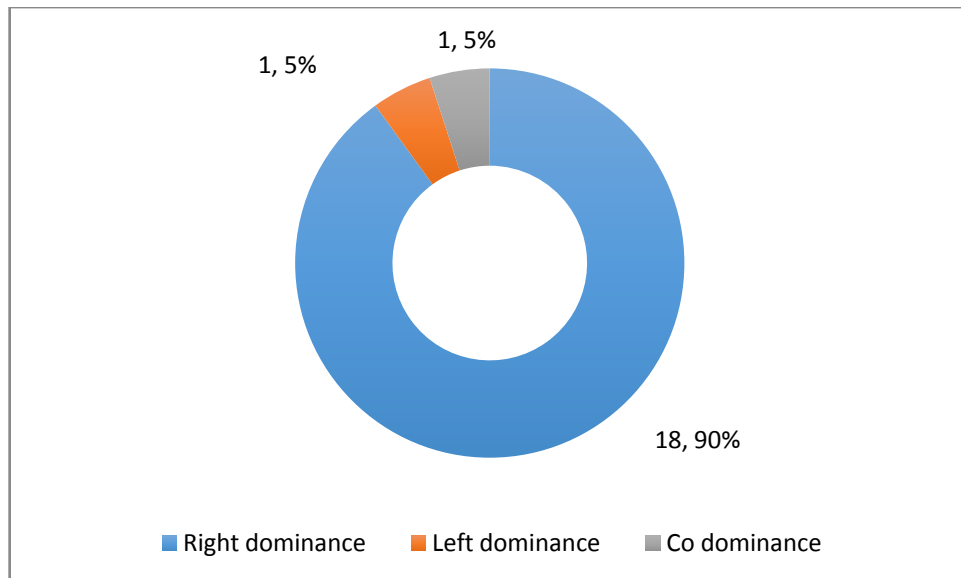

Out of 20 cases included in the study 18 cases which is 90 percent had right circulation. One case was left dominant and the other one was co dominant.

Fig 24 Presence of ramus intermedius



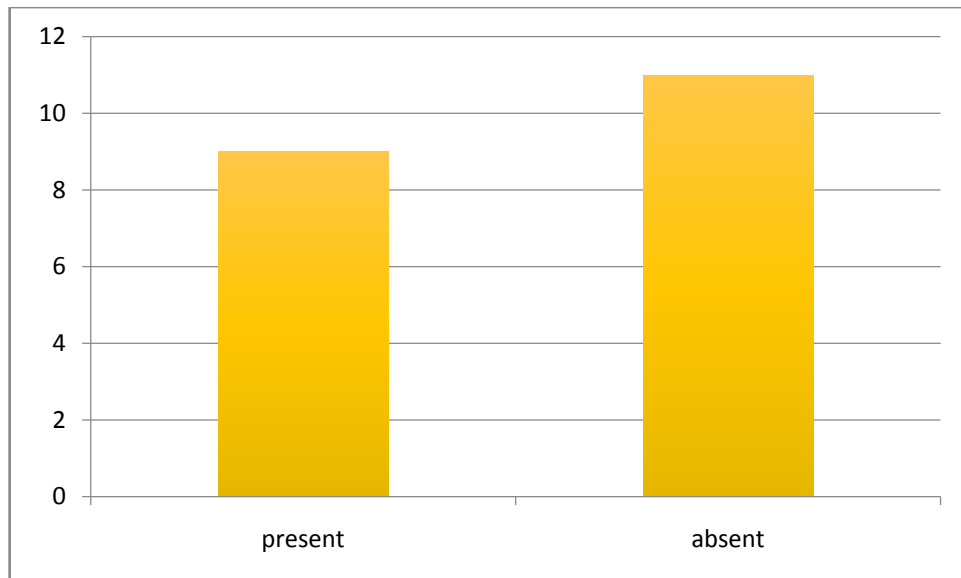

Ramus intermedius was present in 9 out of twenty cases.

Fig 25 Number of vessels with anomalous origin



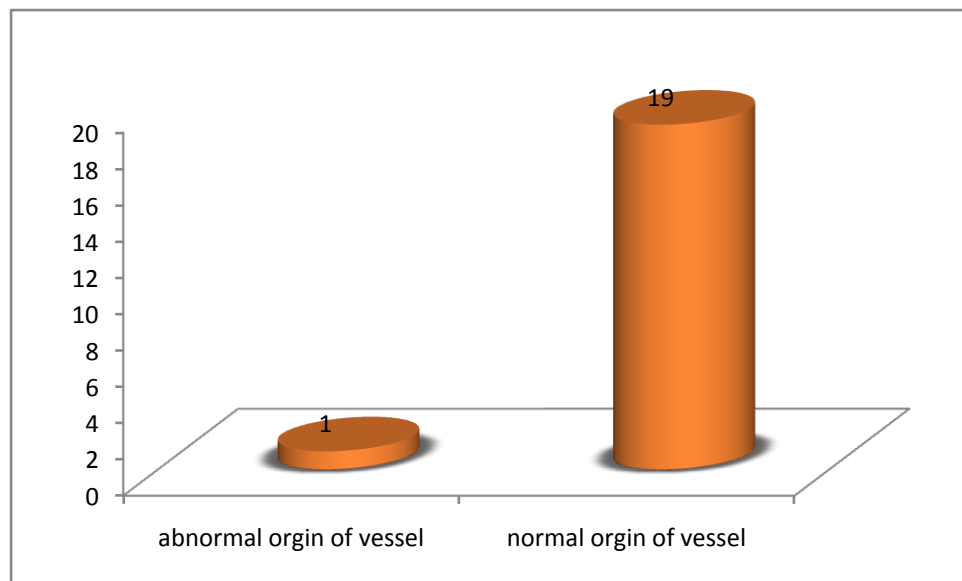

In one patient the left main coronary artery was seen arising from right coronary cusp

Table 5 Segmental luminal diameter of RCA

RCA(mm)	Proximal	MID	DISTAL
1.0-2.0	6	8	14
2.0-3.0	12	10	5
3.0-4.0	2	2	1

Fig 26 Segmental luminal diameter of RCA

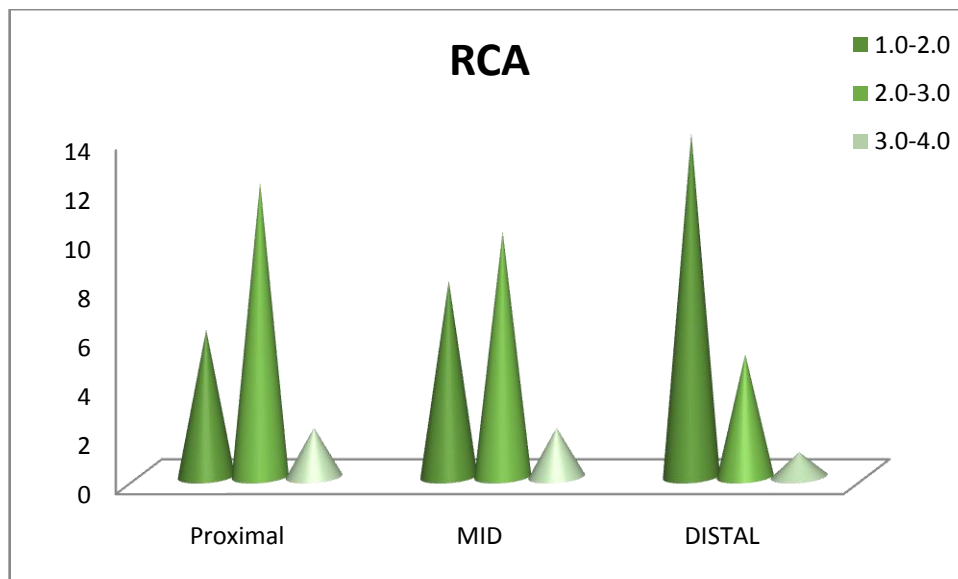

Table 6 Segmental luminal diameter of LAD

LAD(mm)	Proximal	MID	DISTAL
1.0-2.0	4	14	18
2.0-3.0	7	6	2
3.0-4.0	2		

Fig 27 Segmental luminal diameter of LAD

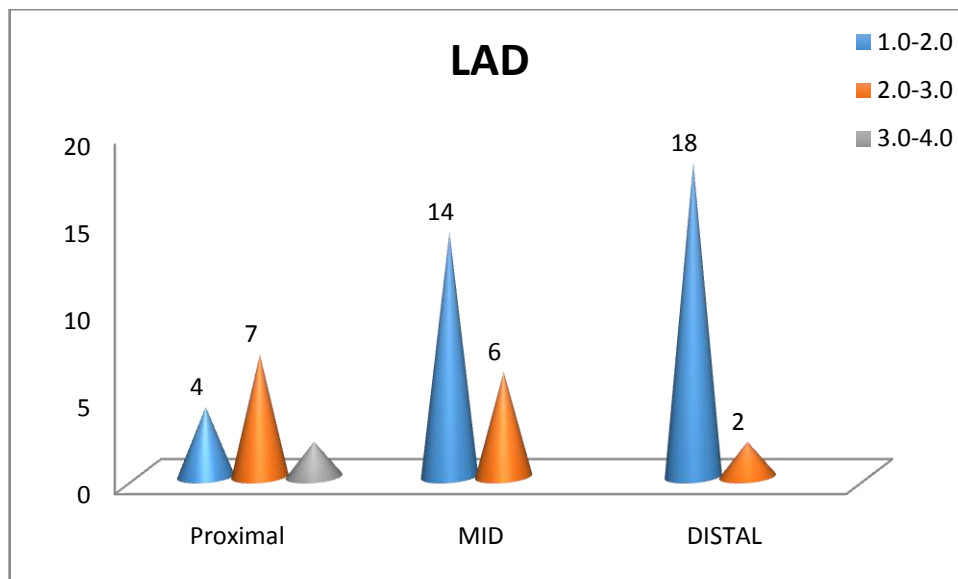

Table 7 Segmental luminal diameter of LCx

LCX(mm)	Proximal	MID	DISTAL
1.0-2.0	10	14	17
2.0-3.0	8	5	3
3.0-4.0	2	1	

Fig 28 Segmental luminal diameter of LCx

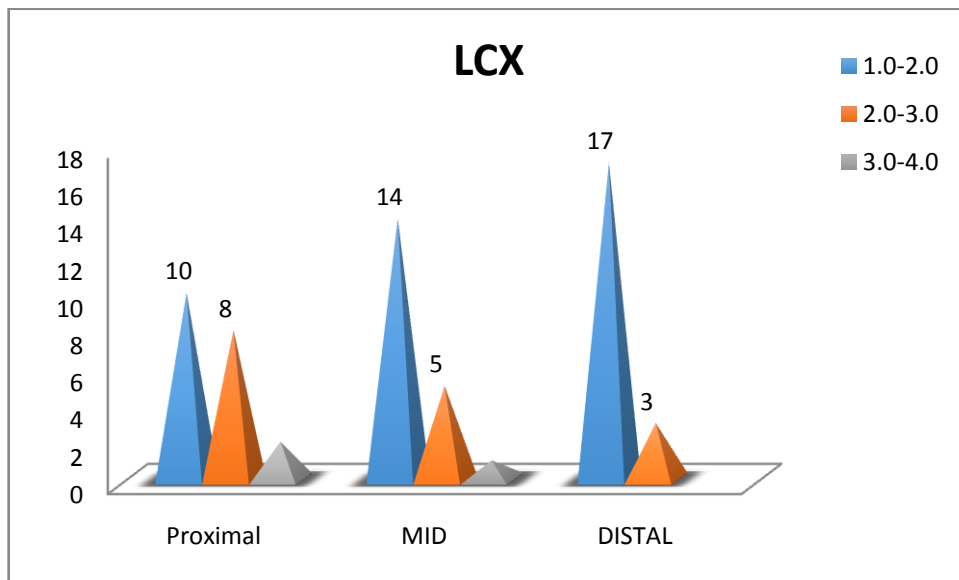

Fig 29 Segmental luminal diameter of LMA

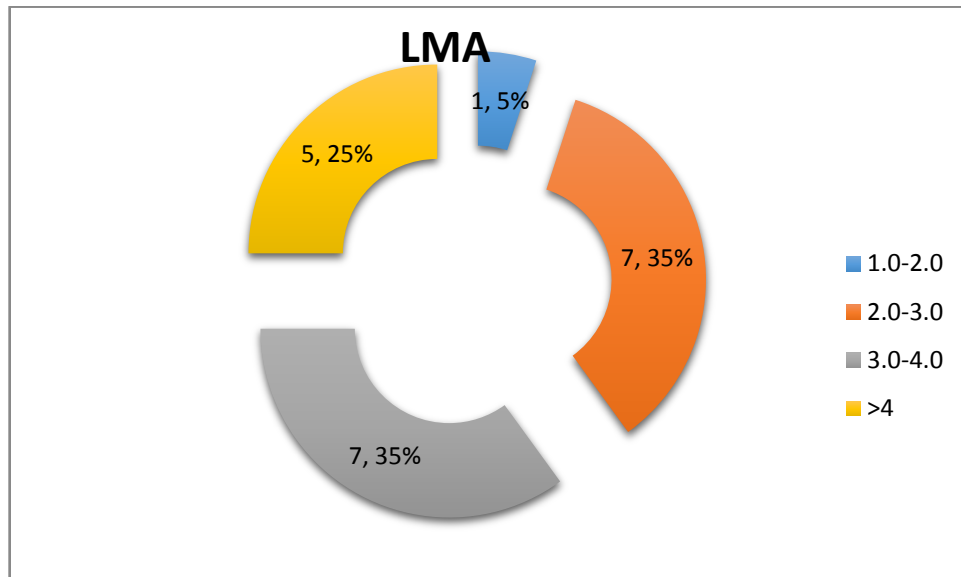

Table 8 Comparison of CT with cath angio in detecting all stenosis

CATH Detected			
	Stenotic Segments	Normal Segments	Total
CT positive	36	3	39
CT negative	5	139	144
Total	41	142	183

Sensitivity 87.80%

Specificity 97.90%

PPV 92.30%

NPV 96.50%

p value <0.05 , significant

Table 9 Comparison of CT with cath angio in detecting clinically significant stenosis

CATH Detected			
	Stenotic Segments	Normal Segments	Total
CT positive	27	3	30
CT negative	2	151	153
Total	29	154	183

Sensitivity 93.00%

Specificity 98.00%

PPV 90.00%

NPV 98.70%

P value <0.05, significant

Correlation between CT Angiogram Grading with CATH angiogram grading

Minimal stenosis:	25%
Mild stenosis:	40%
Moderate stenosis:	40%
Severe stenosis:	68%
Occluded:	100%

DISCUSSION

Our study was conducted in 20 patients. All these twenty patients underwent both CT coronary angiogram and catheter angiogram. Results of CT coronary angiogram were compared with catheter angiogram. First calcium scoring was done for each case. Patients with calcium score of more than 600 were excluded from the study. All the vessels were analyzed on segment to segment basis for any stenosis and if there was any stenosis they were graded accordingly.

Our study included patients from 40 to 70 years of age. The mean age in this group was 52.8. In a total of 20 patients, 12 patients were 50-60 years. Only 10 percentages of the patients were in 60-70 years of age group. Out of the 20 patients 19 were male and one was female.

Calcium scoring was done for each patient. AGASTON scoring was used as standard. Nine patients had calcium scoring of less than 10. Six patients had calcium scoring of more than 100. The mean calcium score in our study was 85.

A total of 41 stenosis were detected in catheter angiogram. CT detected accurately 36 stenosis, 5 were not detected. Out of these 5 cases three were less than 20 percent, one was less than 50 percent and

one was severe stenosis. The severe case which was undetected in CT was noted in the distal LAD segment which showed no filling of contrast. The overall sensitivity, specificity, positive predictive value and negative predictive value were 87.8, 97.9, 92.3 and 96.5 respectively [p value <0.05, significant]

Lesions which were more than 50% were considered as clinically significant. A total of 29 clinically significant lesions were detected in catheter angiogram. Out of these 29 cases 27 cases were detected in CT angiogram. One case which was missed was due to non visualized distal LAD and the other case was due to myocardial bridging. The overall sensitivity, specificity, positive predictive value and negative predictive value were 93%, 98%, 90% and 98.7% for the clinically significant stenosis [p value <0.05, significant]

. Out of 4 totally occluded lesions detected in Catheter angiogram all the 4 were accurately detected in CT coronary angiogram. Sensitivity, specificity, positive and negative predictive value were all 100%

Total of 3 stenosis were detected in CT coronary angiogram which was not detected in catheter angiogram

The Percentage of CT grading correlating with catheter angiogram in this study is 1) minimal grading - 25%, 2) mild grading - 40%, 3) moderate grading - 40%, 5) severe grading - 68% and 6) occluded vessel - 100%

Luminal diameter of each segment was documented. The mean diameter of proximal, mid and distal RCA was 2.5, 2.3 and 2.0 mm respectively.

The mean diameter of proximal, mid and distal LAD was 2.5, 1.9 and 1.6mm respectively. The mean diameter of proximal, mid and distal LCx were 2.2, 1.8 and 1.5mm respectively. The mean diameter of main left coronary artery was 4.0mm. According to the study done by G Y H Lip et al[6] which studied the coronary diameter in Indo-Asian population and Caucasians in catheter angiogram the mean left main coronary diameter was 3.98. Mean proximal, mid and distal LAD were 3.22, 2.77 and 2.26; mean proximal and distal LCx were 3.01 and 2.37 mm; proximal and distal RCA were 2.98 and 1.69. This study compared the diameter on Indo-Asian population with that of Caucasians and found that the Indo-Asian population has smaller luminal diameter on comparison with Caucasians. The diameter of coronary arteries in Indian population is comparable with the diameter of the coronary arteries in the G Y H Lip et al study group.

According to the study done by Nico R. Mollet et al [2] which studied the role of CT coronary angiography in 52 patients presenting with atypical chest pain, stable or unstable angina pectoris, or non-ST-segment elevation myocardial infarction with 64 slice MDCT significant coronary stenosis were detected with 99% sensitivity and 95% specificity 76% positive predictive value and 99% negative predictive value in comparison with catheter angiography. In our study the sensitivity, specificity, PPV and NPV for significant stenosis were 93%, 98%, 90% and 98% respectively.

According to the study done by Alexander W. Leber [1] et al there was 18 stenosis which were more than 75%. Out of this 18 stenosis 17 were detected accurately and one was underestimated. In our study there were totally 24 stenosis which were more than 75%. Out of this 24 stenosis 23 were detected accurately and one was underestimated. The sensitivity and specificity of our study is concordant with this study. In this study there was 9 stenosis which was over estimated and in our study there was 3 stenosis which was over estimated. According to this study the negative predictive value to exclude stenosis of more than 75% was 100% and in our study it was 98% which is concordant. Out of twenty-four stenosis ranging from 50 to 75%, 17 were correctly graded. Five were overestimated, and three

was underestimated. In our study percentage of CT grading correlating with catheter angiogram moderate grading was 40% (two out of 4 lesions). Two lesion was underestimated which is comparable with the study.

According to the study done by Stephan Achenbach et al [3] left main coronary artery was free of visible motion artifact in all cases which is in concordant with our study. In our study also there no motion artifact was encountered in left main coronary.

In the study done by Gilbert L. Raff et al in 70 patients the mean age group was 59 and in our study group the mean age group was. In this study the sensitivity, specificity, PPV and NPV were 97%, 95%, 97% and 95 % respectively. In our study sensitivity, specificity, PPV and NPV were 93%, 98%, 90% and 98% respectively which is comparable

SUMMARY

This was a prospective study in 20 patients who presented with typical/ atypical chest pain and in whom both CT and Catheter angiogram was done.

CT findings were compared with catheter angiogram findings

The study group included 19 male patients and one female patient with age group between 40 and 70 yrs.

Stenosis of more than 50% was considered as significant stenosis. Sensitivity, specificity, PPV and NPV for significant stenosis were 93%, 98%, 90% and 98% respectively in our study

Over all sensitivity, specificity, PPV and NPV for detecting stenosis in CT was. 87.8%, 97.9%, 92.3 %and 96.5% respectively.

CONCLUSION

CONCLUSION

1. CT can be used as a reliable method to quantify the calcium score.
2. CT coronary angiography is sensitive in detecting clinically significant stenosis provided the quality of the image is adequate
3. CTCA is an excellent tool to detect anatomical variants of coronary arteries.
4. CTCA has sensitivity, specificity, PPV and NPV of 93%, 98%, 90% and 98% respectively for detecting clinically significant stenosis
5. The overall sensitivity, specificity, PPV and NPV for detecting all the stenosis (including <50%) were 87.8%, 97.9%, 992.3% and 96.5% respectively.

LIMITATION & RECOMMENDATIONS

LIMITATIONS:

- Small study population, owing to difficulty in collecting patients who underwent both CT and catheter angiogram, as most of the patients are directly subjected to Catheter angiogram.
- Motion artifacts impaired the image quality and there by diagnostic accuracy of CT coronary angiography.
- Poor breath holding can lead to artifacts and affects the image quality and interpretation.
- CT has a tendency to over/ underestimate the degree of stenosis.

RECOMMENDATIONS:

We would propose that all cases of suspected coronary artery disease should undergo CT coronary angiogram so that catheter angiogram can be used only for therapeutic purpose.

CT coronary angiogram should be performed in cases of typical/atypical chest pain.

CT coronary angiogram should be performed in mild to intermediate risk groups of having coronary disease.

CT coronary angiogram is first hand tool for diagnosing anatomical variations.

IMAGES

FIG.30 reconstructed MIP image showing normal RCA



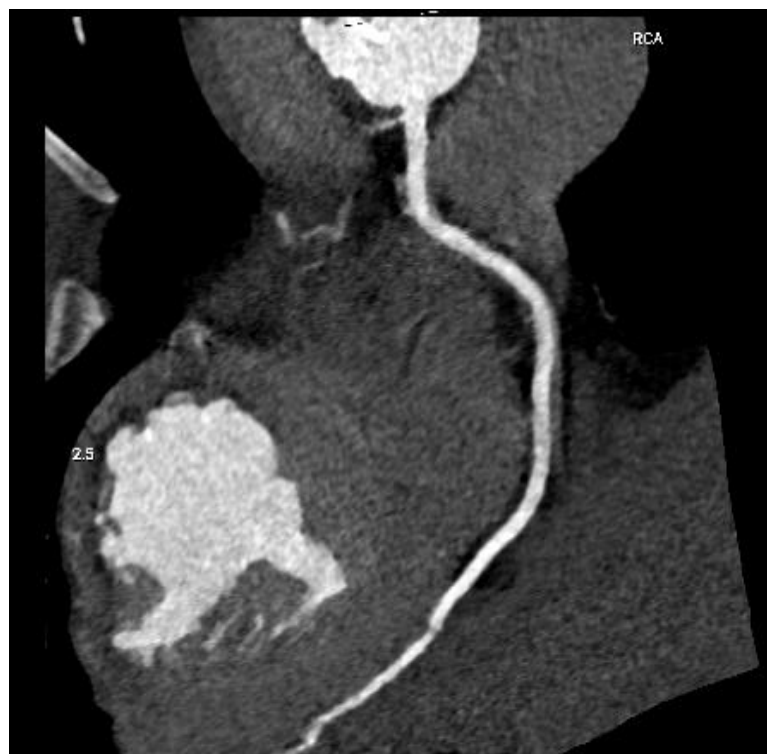

Fig.31 reconstructed MIP image showing normal LAD



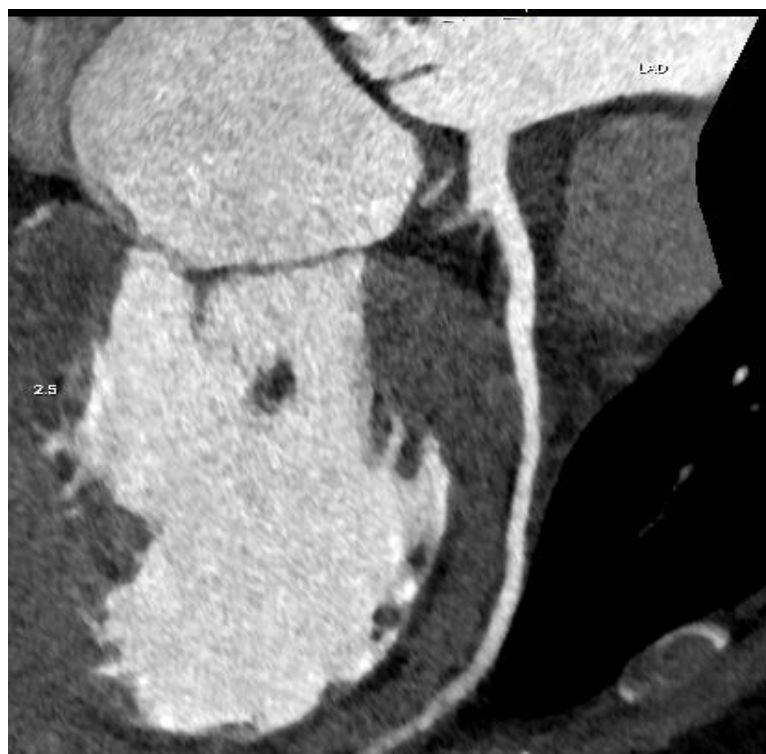

Fig.32 reconstructed MIP image showing normal LCx



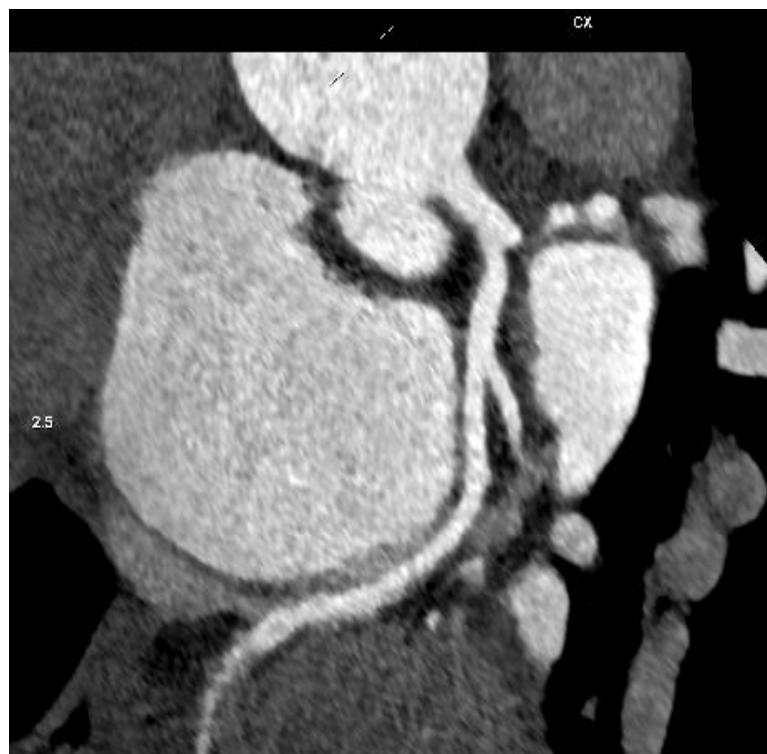

Fig.33 catheter angiogram image of normal RCA

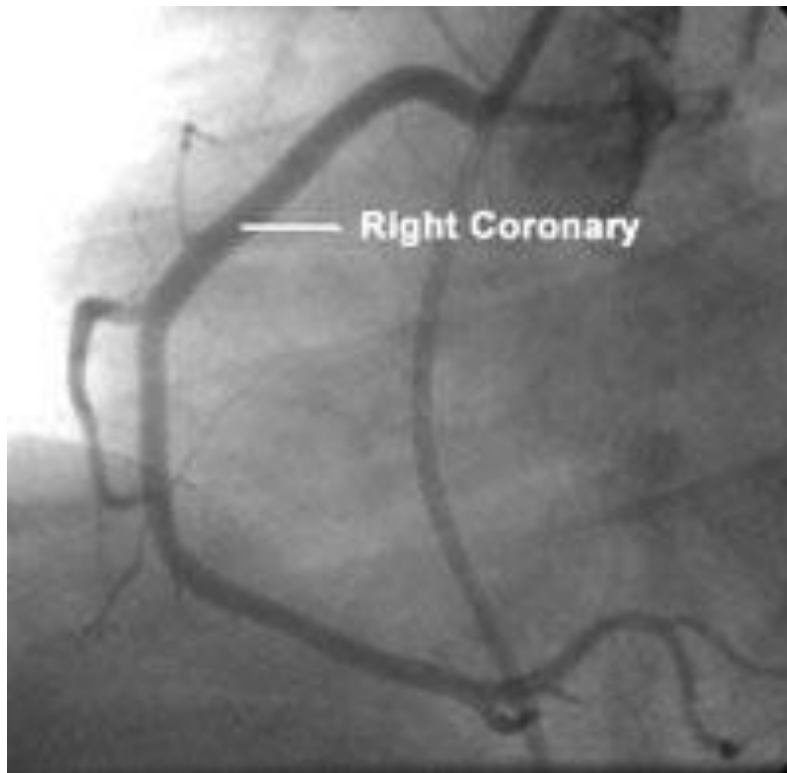

Fig.34 catheter angiogram image of normal LAD and LCx

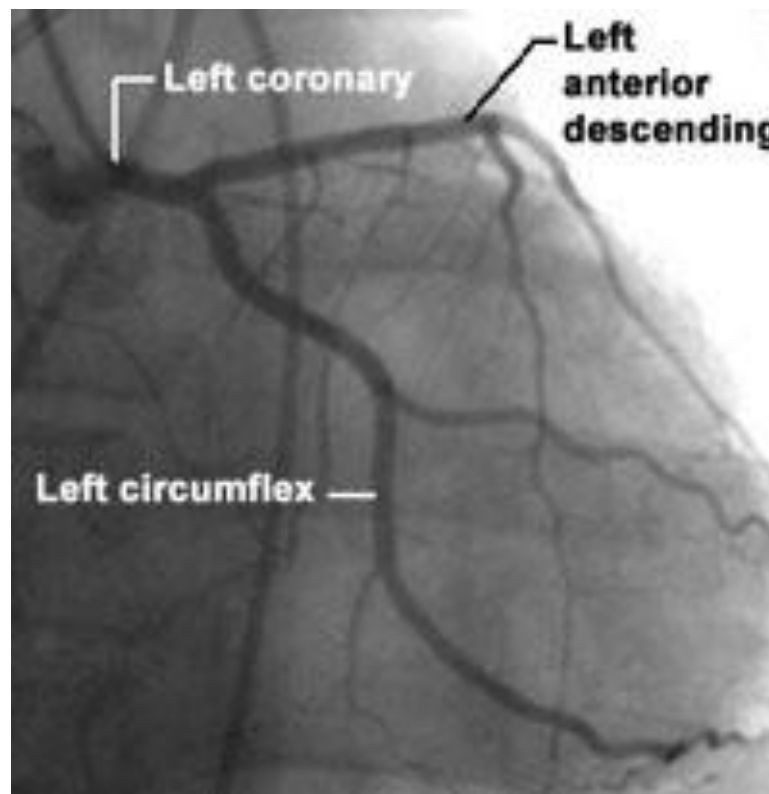

Fig.35 catheter angiogram and CT image of RCA showing severe stenosis in the distal segment



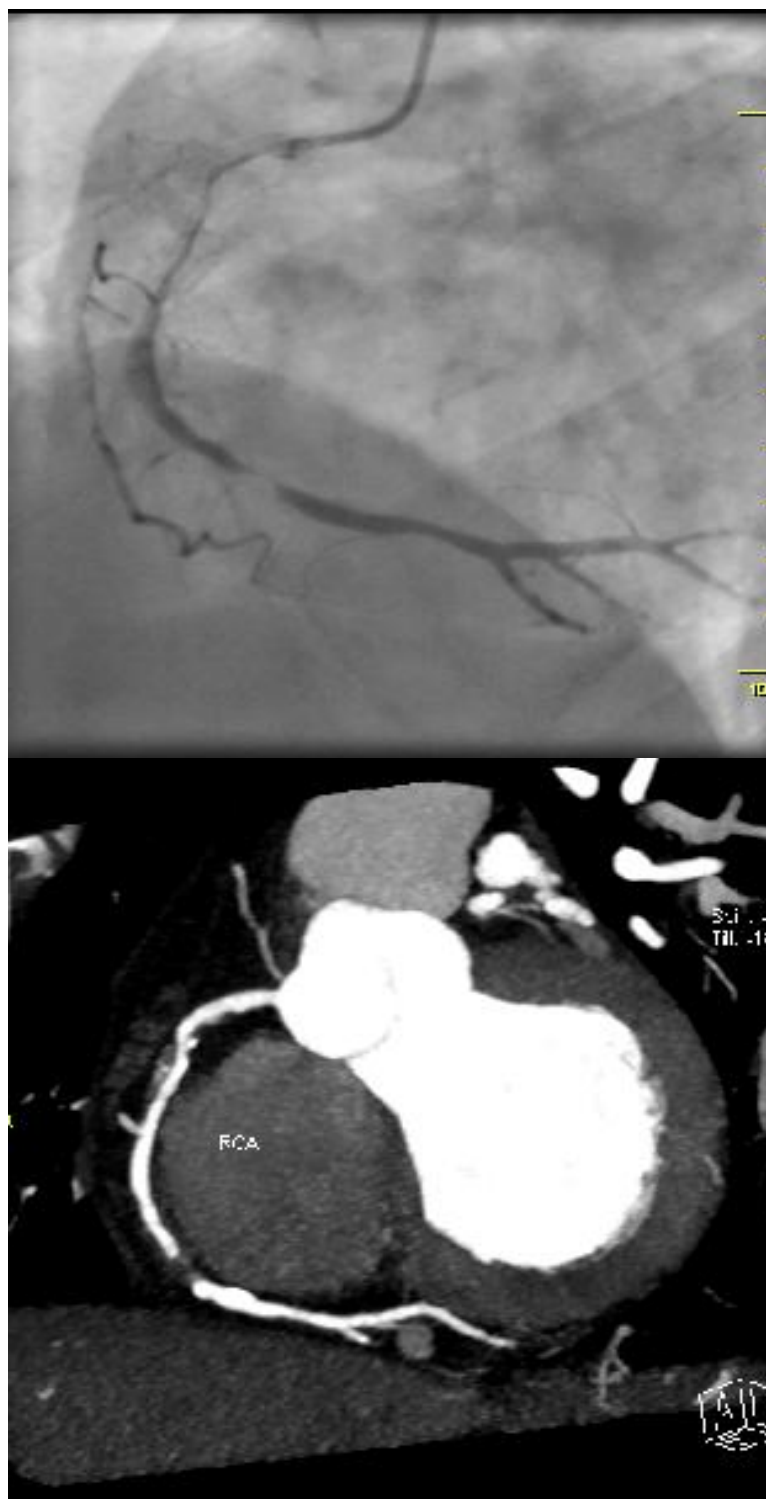

Fig.36 catheter angiogram and CT image of LCx showing stenosis
in proximal segment



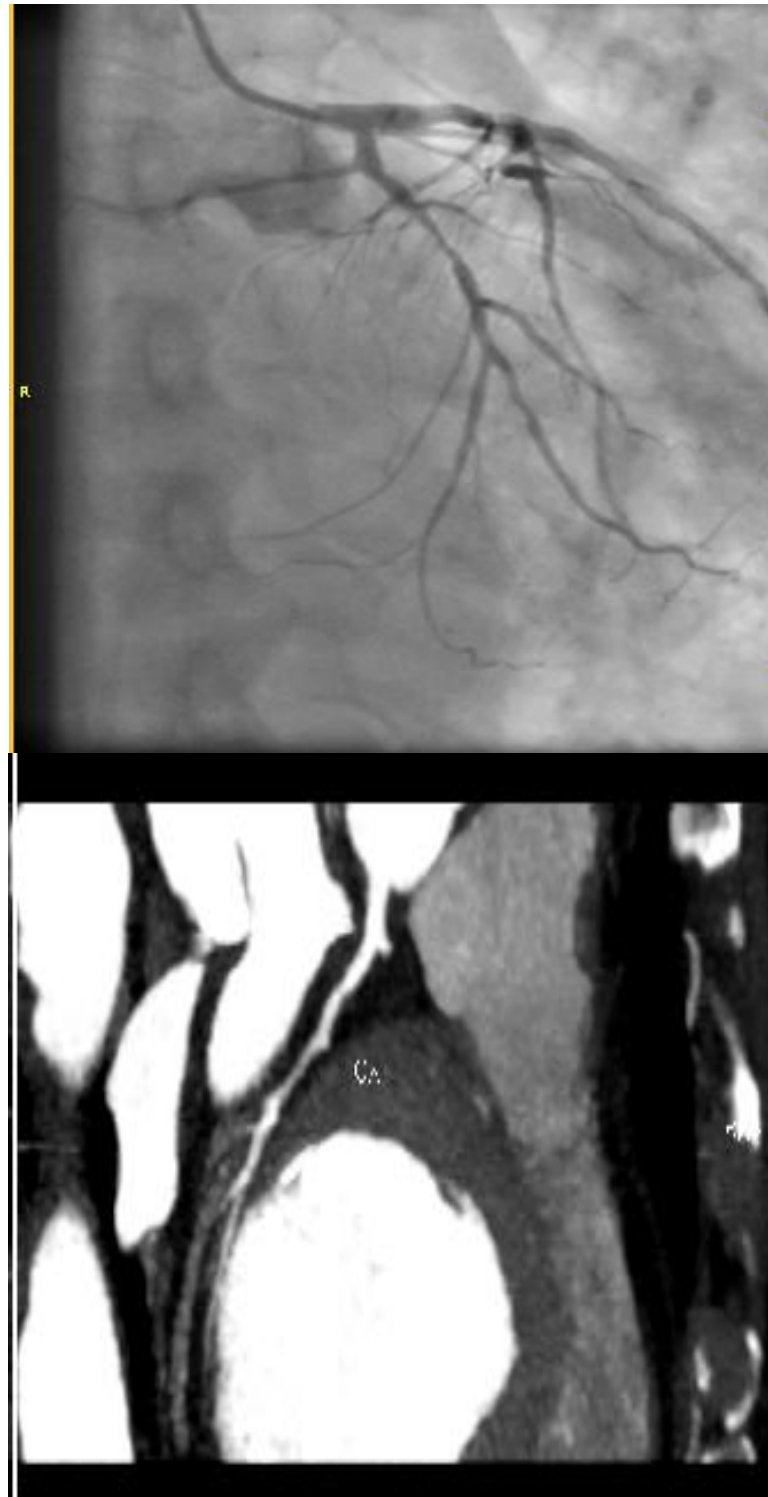

Fig.37 catheter angiogram and CT image of RCA showing total occlusion in proximal segment



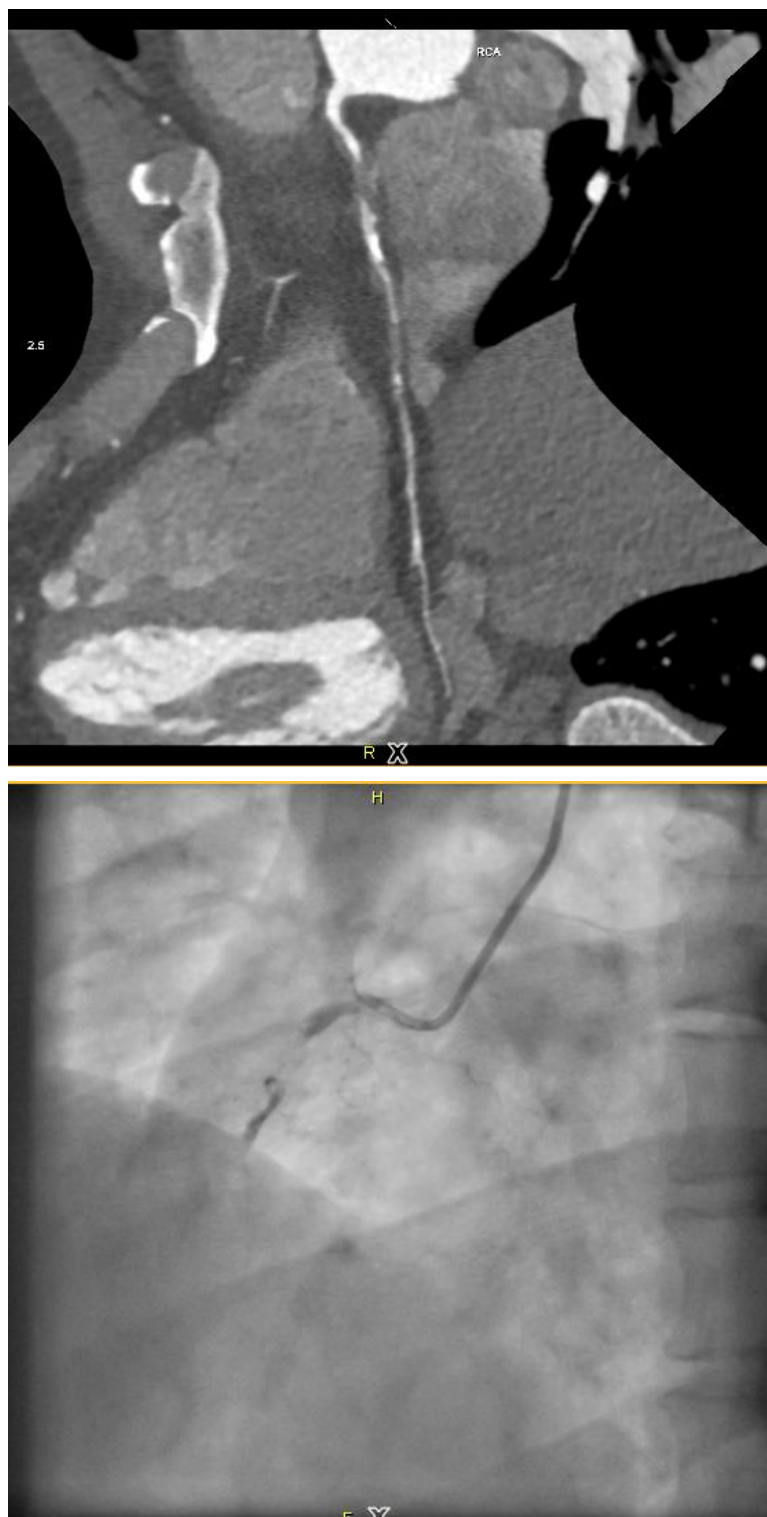

Bibliography

1. Diagnostic accuracy of dual-source multi-slice CT coronary angiography in patients with an intermediate pretest likelihood for coronary artery disease Alexander W. Leber , Thorsten Johnson , Alexander Becker Franz von Ziegler, Janine Tittus, Konstantin Nikolaou, Maximilian Reiser, Gerhard Steinbeck, Christoph R. Becker, and Andreas Knez European Heart Journal (2007) 28, 2354–2360
2. High-Resolution Spiral Computed Tomography Coronary Angiography in Patients Referred for Diagnostic Conventional Coronary Angiography Nico R. Mollet, MD; Filippo Cademartiri, MD; Carlos A.G. van Mieghem, MD; Giuseppe Runza, MD; Eugène P. McFadden, MB, FRCP; Timo Baks, MD; Patrick W. Serruys, MD; Gabriel P. Krestin, MD; Pim J. de Feyter, MD Journal of the American College of Cardiology volume 50, issue 15 9 October 2007, Pages 1469–1475
3. Noninvasive Coronary Angiography by Retrospectively ECG-Gated Multislice Spiral CT Stephan Achenbach, MD; Stefan Ulzheimer, MS; Ulrich Baum, MD; Marc Kachelrieß, PhD; Dieter Ropers, MD; Tom Giesler, MD; Werner Bautz, MD; Werner G.

Daniel, MD; Willi A. Kalender, PhD; Werner Moshage, MD
Circulation 2000 Dec 5;102(23):2823-8.

4. Diagnostic Accuracy of Noninvasive Coronary Angiography Using 64-Slice Spiral Computed Tomography Gilbert L. Raff, MD* (FACC), Michael J. Gallagher, MD, William W. O'Neill, MD(FACC), James A. Goldstein, MD (FACC) Journal of the American College of Cardiology Volume 46, Issue 3, 2 August 2005, Pages 552–557
5. Accuracy of MSCT coronary angiography with 64-slice technology: first experience Sebastian Leschka¹, Hatem Alkadhi¹, Andre' Plass², Lotus Desbiolles¹, Ju'rg Gru'nenfelder², Borut Marincek¹, and Simon Wildermuth^{1*} European Heart Journal (2005) 26, 1482–1487 doi:10.1093/eurheartj/ehi261
6. Quantitative angiography in South Asians reveals differences in vessel size and coronary artery disease severity compared to Caucasians Rani K. Hasan¹, Am J Cardiovasc Dis 2011;1(1):31-37
7. SCCT guidelines for the interpretation and reporting of coronary computed tomographic angiography Gilbert L. Raff, MD*, Chair, Aiden Abidov, MD, PhD, Stephan Achenbach, MD, Daniel S.

Berman, MD, Lawrence M. Bost, MD, Matthew J. Budoff, MD, Victor Cheng, MD, Tony DeFrance, MD, Jeffrey C. Hellinger, MD, Ronald P. Karlsberg, MD Journal of Cardiovascular Computed Tomography (2009) 3, 122–136

8. SCCT guidelines for performance of coronary computed tomographic angiography: A report of the Society of Cardiovascular Computed Tomography Guidelines Committee
Suhny Abbara, MD, Armin Arbab-Zadeh, MD, Tracy Q. Callister, MD, Milind Y. Desai, MD, Wilfred Mamuya, MD, PhD, Louise Thomson, MBChB, FRACP Wm. Guy Weigold, MD
[Society of Cardiovascular Computed Tomography 2009](#)
9. Appropriate Use Criteria for Cardiac Computed Tomography
Allen J. Taylor, MD, FACC, FAHA, Chair, [Manuel Cerqueira, MD, FACC, FASN](#), John McB. Hodgson, MD, FACC, FSCA, Daniel Mark, MD, MPH, FACC, FAHA et al. Journal of Cardiovascular Computed Tomography (2010) 4, 407.e1–407.
10. 2010 Expert Consensus Document on Coronary Computed Tomographic Angiography A Report of the American College of Cardiology Foundation Task Force on Expert Consensus Documents
Daniel B. Mark, MD, MPH, FACC, FAHA, et al
Circulation 2010

11. Noninvasive Coronary Angiography by Retrospectively ECG-Gated Multislice Spiral CT Stephan Achenbach, MD et al. Circulation 2000
12. Quantification of Coronary Arterial Stenoses by Multidetector CT Angiography in Comparison With Conventional Angiography Methods, Caveats, and Implications Armin Arbab-Zadeh, et al. CARDIOVASCULAR IMAGING
13. Normal and variant coronary arterial and venous anatomy on high resolution CT angiography Sunil Kini et al. AJR 2007

ANNEXURE:

LIST OF TABLES:

Table 1	Segmentation of coronary vessels
Table 2:	Age wise distribution of study group
Table 3:	Sex wise distribution
Table 4:	Calcium scoring
Table 5	Segmental luminal diameter of RCA
Table 6	Segmental luminal diameter of LAD
Table 7	Segmental luminal diameter of LCx
Table 8	Comparison of CT with cath angio in detecting stenosis
Table 9	Comparison of CT with cath angio in detecting clinically significant stenosis

LIST OF FIGURES

FIG 1	Origin of vessels
FIG 2	Coronary vessels and its branches
FIG 3	Ramus intermedius vessel
FIG 4	Anatomical variation in origin
Fig 5	Segmentation of coronary vessels
Fig 6	Age wise distribution of study group
Fig 7	Sex wise distribution
Fig 8	Calcification
Fig 9	CT Vs Cath in detecting minimal stenosis (<20%)
Fig10	Grading correlation between CT & CATH ANGIO for minimal stenosis
Fig 11	CT Vs Cath in detecting mild stenosis
Fig12	Grading correlation between CT & CATH ANGIO for mild stenosis
Fig 13	CT Vs Cath in detecting moderate stenosis:

Fig.14	Grading correlation between CT & CATH ANGIO for moderate stenosis
Fig 15	CT Vs Cath in detecting severe stenosis
Fig 16	Grading correlation between CT & CATH ANGIO for severe stenosis
Fig 17	CT Vs Cath in detecting occlusion
Fig 18	Grading correlation between CT & CATH ANGIO for occlusion
Fig 19	Vessel wise distribution of the stenosis
Fig 20	Segment wise distribution of stenosis in RCA
Fig 21	Segment wise distribution of stenosis in LAD
Fig 22	Segment wise distribution of stenosis in LCx
Fig 23	Dominance
Fig 24	Presence of ramus intermedius
Fig 25	Number of vessels with anomalous origin
Fig 26	Segmental luminal diameter of RCA
Fig 27	Segmental luminal diameter of LAD

Fig 28	Segmental luminal diameter of LCx
Fig 29	Segmental luminal diameter of LMA
FIG.30	Reconstructed MIP image showing normal RCA
Fig.31	Reconstructed MIP image showing normal LAD
Fig.32	Reconstructed MIP image showing normal LCx
Fig.33	Catheter angiogram image of normal RCA
Fig.34	Catheter angiogram image of normal LAD and LCx
Fig.35	Catheter angiogram and CT image of RCA showing severe stenosis in the distal segment
Fig.36	Catheter angiogram and CT image of LCx showing stenosis in proximal segment
Fig.37	Catheter angiogram and CT image of RCA showing total occlusion in proximal segment

MASTER CHART

S.no	RCA Dia (mm)			LMA Dia (mm)	LAD Dia(mm)			LCX Dia(mm)		
	Proximal	Mid	Distal		Proximal	Mid	Distal	Proximal	Mid	Distal
1	4	3.5	2	5	3	2.3	1.7	3	2.4	1.6
2	1.8	3	2	3	3	1.9	1.6	1.9	1.7	1.2
3	2.2	2.2	2	5	2.5	2.2	1.7	2	1.4	1.4
4	2.2	1.9	1.8	2.4	2.1	1.5	1.5	1.4	1	0.9
5	2	2.5	2.5	2.5	2.2	2	1.6	1.9	1.6	1.6
6	2.2	2	1.6	4	1.8	1.6	1.4	2.2	1.8	1.6
7	3	2.7	2.7	4	2.1	1.5	1.4	2.4	1.5	1
8	3	2	1.5	3	2.5	1.7	1.6	2	1.5	1.3
9	2	2	2	16	2	1.6	1.3	2.2	1.8	1.4
10	3	2.4	2.3	5	3.7	2.5	2.2	2.7	1.5	1.6
11	3.7	3.7	3.5	3.5	4	2.7	2.2	3.2	2.2	1.5
12	3	3	3	3.5	3	1.5	1.5	1.8	1.7	1.5
13	3	2.2	1.5	1.2	2	1.4	1.5	2.5	2.5	2.4
14	2.5	2.1	1.8	2.5	2.2	1.7	1.5	2	2	1.6
15	2.5	1.5	1.5	3.5	2.4	2.4	1.5	2.7	2.2	2.1
16	2	1.8	1.6	2.5	2.5	1.9	1.7	2.2	2.2	1.6
17	2.5	2.5	2	5	3	2.5	2	3.4	3.1	2.1
18	2	1.7	1.2	3.5	2	1.8	1.4	2	1.5	1.3
19	1.8	2	2	2.8	2.6	2	1.6	1.5	1.3	1
20	2.5	2.2	2.2	3.4	2.3	1.8	1.7	1.9	1.8	1.5
	2.545	2.345	2.035	4.065	2.545	1.925	1.63	2.245	1.835	1.51

S.no	RCA				LMA				LAD				LCx			
	Detection of stenosis		Grading of Stenosis		Detection of stenosis		Grading of Stenosis		Detection of stenosis		Grading of Stenosis		Detection of stenosis		Grading of Stenosis	
	CT	CATH		CATH	CT	CATH	CT	CATH	CT	CATH	CT	CATH	CT	CATH	CT	CATH
1	N	N	N	N	N	N	N	N	N	N	N	N	N	N	N	N
2	1. Proximal RCA + 2. Mid RCA + 3. Distal RCA +	1. + 2. + 3. +	1. Severe 2. Minimal 3. Severe	1. Minimal 2. Mild 3. Severe	N	N	N	N	1. Mid LAD + 2. mid LAD -	1. + 2. +	1. Mild 2. -	1. Moderate 2. Moderate	1. Proximal +	1. +	1. Mild	1. Severe
3	N	N	N	N	N	N	N	N	N	N	N	N	N	N	N	N
4	1. Mid RCA +	1. +	1. Mild	1. Mild	N	N	N	N	1. Proximal LAD +	1. +	1. Severe	1. Severe	1. Normal	1. Normal	1. Normal	1. Normal
5	1. prox. RCA +	1. +	1. Mild	1. Mild	1. Mid LMCA +	1. Mid LMCA +	1. - Minimal	1. Minimal	1. Proximal LAD +	1. +	1. Severe	1. Severe	1. prox LCx +	1. +	1. Severe	1. Severe
6	1. Proximal RCA + 2. Mid RCA -	1. + 2. +	1. Moderate 2. -	1. Severe 2. Minimal	N	N	N	N	1. Proximal LAD + 2. Mid LAD +	1. + 2. +	1. Moderate 2. Occluded	1. Mild 2. Occluded	1. Mid LCX + 2. Mid LCX +	1. + 2. +	1. Moderate 2. Severe	1. Minimal 2. Severe

7	1. Mid RCA +	1.Mid RCA +	1. Modera te	1. Severe	N	N	N	N	1. Mid LAD +	1. Mid LAD +	1. Moderate	1. Severe	1.Proxima l LCx -	1. Proximal LCX +	1. -	1. Mini mal
8	1. Proxima l +	1. Proxim al +	1. Occlud ed	1.Occl uded	N	N	N	N	1. Proximal + Mid +	1. Proxim al + Mid +	1.Moderate 2.Mild	1.Mild 2.Mini mal	N	N	N	N
9	N	N	N	N	N	N	N	N	1. Proximal +	1. Proxim al +	1. Severe	1. Severe	N	N	N	N
10	N	N	N	N	N	N	N	N	N	N	N	N	N	N	N	N
11	N	N	N	N	N	N	N	N	1. Mid + Distal +	1. Mid + Distal +	1.Severe 2.Moderate	1.Seve re 2.Mod erate	N	N	N	N
12	N	N	N	N	N	N	N	N	1. Mid +	1. Mid +	1. Mild	1. Moder ate	N	N	N	N
13	1. Mid +	1. Mid +	1. Modera te	1. Moder ate	N	N	N	N	1. Distal LAD -	1. +	1. -	1. Severe	1. Proximal +	1.Proximal +	1. Mild	1. Seve re
14	N	N	N	N	N	N	N	N	N	N	N	N	N	N	N	N

15	N	N	N	N	N	N	N	N	1. Proximal LAD-	1. +	1. -	1. Minimal	N	N	N	N
16	N	N	N	N	N	N	N	N	1. Mid LAD +	1. -	1. Mild	1. -	1. proximal Lcx +	N	N	N
17	N	N	N	N	N	N	N	N	1. Distal LAD +	+	Severe	Severe	N	N	N	N
18	1. Mid RCA +	+	1. Severe	1. Severe	N	N	N	N	1. Proximal LAD + 2. Distal LAD +	1. + 2. +	1. Severe 2. Severe	1. Severe 2. Severe	1. Proximal LCX +	1. -	1. Mild	1. -
19	1. Proximal + 2. Mid +	1. - 2. +	1. Mild 2. Occluded	1. - 2. Occluded	N	N	N	N	N	N	N	N	N	N	N	N
20	1. Proximal +	1. +	1. Occluded	1. Occluded	N	N	N	N	1. Proximal + 2. Mid +	1. + 2. +	1. Severe 2. Occluded	1. Severe 2. Severe	1. Mid LCx +	1. +	1. Severe	1. Severe