

# **BETACATENIN EXPRESSION IN COLORECTAL ADENOMA AND CARCINOMA**

Submitted to  
**THE TAMILNADU DR. M.G.R. MEDICAL UNIVERSITY  
CHENNAI – 600032.**

*In partial fulfilment of the Regulations  
for the Award of the Degree of*

**M.D. BRANCH - III**

**PATHOLOGY**

**GOVERNMENT KILPAUK MEDICAL COLLEGE**

**CHENNAI**



**THE TAMILNADU DR. M.G.R. MEDICAL UNIVERSITY  
CHENNAI – TAMIL NADU**

**MAY 2019**

## CERTIFICATE

This is to certify that this dissertation entitled "BETACATENIN EXPRESSION IN COLORECTAL ADENOMA AND CARCINOMA" is the bonafide record of the research work done by Dr. T.ANNIE REXALIN PRADEEPA, submitted, in partial fulfilment of the regulations laid down by the Tamilnadu Dr.M.G.R. Medical University, Chennai, for M.D. (Pathology) Degree Examination to be held in May 2019.

**Prof. Dr. N. ANDAL., M.D.**  
HOD & Professor  
Department of Pathology  
Govt. Kilpauk Medical College  
Chennai – 600 010

**Prof. P. VASANTHAMANI**  
**MD, DGO, MNAMS, DCPSY, MBA.**  
The Dean  
Govt. Kilpauk Medical College  
Chennai – 600 010.

## ACKNOWLEDGEMENT FROM GUIDE

This is to certify that Dr. T.ANNIE REXALIN PRADEEPA, Post Graduate Student (2016-2019) in the department of Pathology, GOVERNMENT KILPAUK MEDICAL COLLEGE AND HOSPITAL, Chennai - 600 010, has done this dissertation on "BETACATENIN EXPRESSION IN COLORECTAL ADENOMA AND CARCINOMA" under my guidance and supervision at Government Kilpauk Medical College, Chennai, in partial fulfilment of the regulations laid down by the Tamilnadu Dr.M.G.R. Medical University, Chennai, for M.D. (Pathology) Degree Examination to be held in May 2019.

PROF. Dr. N.ANDAL, M.D (Pathology)  
HOD and Professor  
Department of Pathology  
Govt. Kilpauk Medical College  
Chennai - 10

Place :

Date :

## DECLARATION

I, Dr. T.ANNIE REXALIN PRADEEPA, declare that I carried out this work on "BETACATENIN EXPRESSION IN COLORECTAL ADENOMA AND CARCINOMA" at Department of Pathology, Government Kilpauk Medical College Hospital. I also declare that this bonafide work or a part of this work was not submitted by me or any other for any award, degree, and diploma to any other university.

This is submitted to The Tamil Nadu Dr. M.G.R. Medical University, Chennai in partial fulfilment of the rules and regulation for the M. D. Degree examination in Pathology.

Dr. T.ANNIE REXALIN PRADEEPA

Place :

Date :

# ACKNOWLEDGEMENT

I am very much thankful to Prof. **Dr. P. VASANTHAMANI MD, DGO, MNAMS, DCPSY, MBA.** The Dean, Govt. Kilpauk Medical College & Hospital, Chennai for granting permission to utilize the facilities of the hospital for the study.

I would like to express my gratitude and reverence to Head of the Department of Pathology and my guide, Prof.Dr.N.ANDAL M.D., (PATHOLOGY) Kilpauk Medical College, Chennai, whose guidance and helped me to conduct the study successfully.

I thank my professors, Prof.Dr.B.PUSHPA DGO, M.D., Prof.Dr.J.SAHAYARAJ, M.D., Prof.Dr.VENUANAND, M.D., Prof.Dr.N. JEYALAKSHMI DEVI, M.D., Department of Pathology, Kilpauk Medical College, Chennai-10 for their constant encouragement.

I also thank all my Assistant Professors Dr.G.GAYATHRI M.D., Dr.S.SELVI, M.D., Dr.C. SOFIYA, M.D; Dr.V. RAMYA, M.D, Dr.C.RAMESH BABU, Dr.R.VALLABI, Dr.V. DHAMODHARAN, Dr.P.GOWRI, Dr.S.HEMALATHA, Dr.T.M.VINCY, Dr.G.VEERARAGAVAN and tutor Dr.VIJAYAANANDHI D.C.P., for their valuable advice and guidance.

I wish to express my thanks to my colleagues, Dr.ANUPKUMAR SINGH, Dr. VEDHAMOORTHY and the technical staff members Mrs. GNANAMANI, Mrs. JAYANTHI, Mrs. LALITHA, Mrs. KOMALA and the attender Mrs. UMA for the help they rendered.

No words are enough to express my pride and deep sense of reverence I have for my husband, parents, in laws ,sisters and friends. Above all I remember the master of ceremonies, the powerful God, The Almighty who gave courage, enthusiasm and vigour to accomplish this work.

**INSTITUTIONAL ETHICS COMMITTEE**  
**GOVT. KILPAUK MEDICAL COLLEGE,**  
**CHENNAI-10**

**Protocol ID. No. 02/2017 Meeting held on 14.11.2017**

The Institutional Ethical Committee of Govt. Kilpauk Medical College, Chennai reviewed and discussed the application for approval **"BETA CATENIN EXPRESSION IN COLORECTAL ADENOMA AND CARCINOMA"** submitted by Dr.T.ANNIE RELAXIN PRADEEPA, Post Graduate in Pathology, Govt. Kilpauk Medical College, Chennai-10.

The Proposal is **APPROVED.**

The Institutional Ethical Committee expects to be informed about the progress of the study any Adverse Drug Reaction Occurring in the Course of the study any change in the protocol and patient information /informed consent and asks to be provided a copy of the final report.

DEAN

Govt. Kilpauk Medical College,  
Chennai-10.

Dr  
14-11-17

URKUND

Document

Submitted

Submitted by

Receiver

Message

FinalDocAnnie (1).docx (D42452481)

2018-10-12 07:04 (+05:0-30)

Annie rexalin pradeepa (anniethomas.jes@gmail.com)

anniethomas.jes.mgrmu@analysis.orkund.com

To check plagiarism [Show full message](#)

10% of this approx. 30 pages long document consists of text present in 19 sources.

Sources Highlights

+		<a href="http://jultika.oulu.fi/Record/isbn978-952-62-0641-7">http://jultika.oulu.fi/Record/isbn978-952-62-0641-7</a>	-
+		<a href="http://jultika.oulu.fi/Record/isbn978-951-42-9864-6">http://jultika.oulu.fi/Record/isbn978-951-42-9864-6</a>	-
+		<a href="#">thesis final.docx</a>	-
+		<a href="https://openarchive.ki.se/xmlui/handle/10616/41010">https://openarchive.ki.se/xmlui/handle/10616/41010</a>	-
+		<a href="https://helda.helsinki.fi/handle/10138/40304">https://helda.helsinki.fi/handle/10138/40304</a>	-
+		<a href="http://www.doria.fi/handle/10024/88907">http://www.doria.fi/handle/10024/88907</a>	-
+		EVALUATION OF PROGNOSTIC INDICATORS IN COLORECTA...	-
+		<a href="https://helda.helsinki.fi/handle/10138/154162">https://helda.helsinki.fi/handle/10138/154162</a>	-
+		STUDY OF PERITONEAL ELASTIC LAMINA INVASION AND EX...	-
+		<a href="#">final plagiarism.docx</a>	-
+		<a href="https://helda.helsinki.fi/handle/10138/20597">https://helda.helsinki.fi/handle/10138/20597</a>	-
+		<a href="#">dissertation- FINAL.docx</a>	-
+		<a href="https://openarchive.ki.se/xmlui/handle/10616/41779">https://openarchive.ki.se/xmlui/handle/10616/41779</a>	-
+		<a href="https://helda.helsinki.fi/handle/10138/162207">https://helda.helsinki.fi/handle/10138/162207</a>	-
+		<a href="http://jultika.oulu.fi/Record/isbn951-42-8280-9">http://jultika.oulu.fi/Record/isbn951-42-8280-9</a>	✓
+		<a href="https://www.researchgate.net/publication/20398631_Earl...">https://www.researchgate.net/publication/20398631_Earl...</a>	✓

1 Warnings

Reset

Export

Share

#### ABBREVIATIONS

VEGF Vascular Endothelial Growth Factor FAP Familial Adenomatous Polyposis APC Adenomatous Polyposis Coli HNPCC Hereditary Non-Polyposis Colon Cancer MSI Microsatellite In-stability MMR Mismatch Repair WHO World Health Organization AJCC American Joint Committee on Colon Cancer CEA Carcino EmbryonicAntigen CK CytoKeratin GIST Gastrointestinal Stromal Tumour FFPE Formalin Fixed Paraffin Embedded NSAIDs Non-Steroidal Anti-Inflammatory Drugs IEL IntraepithelialLymphocytes COX Cyclooxygenase



## **ABBREVIATIONS**

VEGF	Vascular Endothelial Growth Factor
FAP	Familial Adenomatous Polyposis
APC	Adenomatous Polyposis Coli
HNPCC	Hereditary Non-Polyposis Colon Cancer
MSI	Microsatellite In-stability
MMR	Mismatch Repair
WHO	World Health Organization
AJCC	American Joint Committee on Colon Cancer
CEA	Carcino EmbryonicAntigen
CK	CytoKeratin
GIST	Gastrointestinal Stromal Tumour
FFPE	Formalin Fixed Paraffin Embedded
NSAIDs	Non-Steroidal Anti-Inflammatory Drugs
IEL	IntraepithelialLymphocytes
COX	Cyclooxygenase

# CONTENTS

S. No.	Title	Page Number
1.	INTRODUCTION	1
2.	AIMS AND OBJECTIVES	2
3.	REVIEW OF LITERATURE	4
4.	MATERIALS AND METHODS	40
5.	OBSERVATIONS AND RESULTS	44
6.	DISCUSSION	67
7.	SUMMARY	71
8.	CONCLUSION	73

ANNEXURES

BIBLIOGRAPHY

MASTER CHART

## ABSTRACT

### INTRODUCTION

Adenocarcinoma of colon is the most common tumor of gastrointestinal tract. Malignant epithelial tumors of colon and rectum accounts for 85% of all cancers worldwide.<sup>1,2</sup> Colorectal cancer is a disease of late middle age and elderly individuals with a peak incidence at 60-70 with a male preponderance. It is the third most common cancer in males and second most common cancer in females.<sup>1,3</sup> Classic adenoma-carcinoma sequence constitutes for about 80% Cases<sup>4</sup>. The prognosis depends mainly on the stage of the disease.

Approximately 30% cases with colorectal cancer have metastasis at the time of first presentation.  $\beta$ -catenin/TCF pathway deregulation play a central role in colorectal cancers. Under physiological condition large fraction of  $\beta$  catenin is bound to cell membrane with E cadherin which is cell to cell adhesion protein and through  $\alpha$  catenin to actin cytoskeleton, free unphosphorylated  $\beta$ catenin translocate to nucleus. unphosphorylated  $\beta$ catenin which binds to transcriptional factors TCF /LEF and activates transcription of specific target gene such as c-myc, cyclin D1, VEGF, MMP7 which leads to cell proliferation and carcinogenesis<sup>5</sup>. APC / $\beta$ -catenin/TCF pathway deregulation play a central role in colorectal Cancers.

## **AIMS & OBJECTIVES**

This study aims,

To assess the expression of beta catenin in colorectal adenoma and carcinoma at a tertiary care hospital –Govt. Kilpauk Medical College, Chennai.

### **OBJECTIVES:**

To find the rate of expression of beta catenin in colorectal adenoma and Carcinoma.

To correlate it with clinico pathological variables (age, sex, clinical features, gross and microscopic findings).

## MATERIALS AND METHODS

50 resected specimens of colorectal carcinoma from January 2016 to May 2018 were studied. immunohistochemistry was done using beta catenin.

### RESULTS:

Among 50 cases studied at Kilpauk medical college from 2016 - 2018, mean age of presentation in colorectal adenoma is 57.7 years and colorectal carcinoma is 48.8 years.

- ☐ Colorectal adenoma showed female preponderance, colorectal carcinoma showed male preponderance.
- ☐ Both adenoma and carcinoma showed left sided preponderance.
- ☐ Well differentiated Infiltrating adenocarcinoma being the predominant histopathological subtype.
- ☐ Immunohistochemically analysis was performed to assess the expression of beta catenin in colorectal adenoma and carcinoma.
- ☐ Significant association is present in membranous and cytoplasmic expression of beta catenin, which is higher in carcinoma when compared with adenoma.
- ☐ Out of 50 cases only 3 cases of carcinoma showed nuclear positivity.
- ☐ This study throws light on the need for targeted therapy against beta catenin which is overexpressed in carcinomas compared with adenoma.

### KEY WORDS:

Colorectal adenoma, carcinoma, beta catenin, immunohistochemistry.

# REVIEW OF LITERATURE

## INTRODUCTION

Colorectal carcinoma is one among the common malignancies of the gastrointestinal tract with a peak age of occurrence is 60-70 years. The classic adenoma-carcinoma sequence is seen in about 80% cases. About 30% patients diagnosed as colorectal carcinoma had already regional or distant metastasis at the time of presentation.

## EPIDEMIOLOGY:

Colorectal cancer is one of the most important public health problem and an important cause of morbidity and mortality all over the world<sup>6</sup>. There is a worldwide difference in global distribution of colorectal cancer. Countries with high risk include Australia, New Zealand, Canada and those with low risk include China, India, Africa, South America<sup>7</sup>.

Global age standardized rates of colorectal carcinoma incidence are higher in men than in women (19.1/1,00,000 in men and 14.4/1,00,000 in women)<sup>8</sup>.

Of all the cases reported worldwide, incidence in developed world accounts for about 63% of cases<sup>9</sup>. Incidence rates varies up to 10-fold between countries with the highest rates and lowest rate<sup>10,11</sup>. Most colorectal cancers arise from benign adenomatous polyps lining the wall of the bowel<sup>12</sup>.

Development of colorectal cancer is a multistep process<sup>13</sup>.

## **INCIDENCE IN INDIA:**

In India, the yearly incidence rates for colon and rectal cancer in men are 4.4 and 4.1/100000 respectively. Incidence in women is 3.9/100000. Colon cancer ranks eighth and rectal cancer ranks ninth among men. In women, rectal cancer does not fit in top ten, whereas colon cancer ranks ninth<sup>14</sup>.

## **MORTALITY:**

Colorectal cancer is the fourth most common cause of death from cancer globally<sup>15</sup>. Survival is very much dependent on stage of the disease at diagnosis and varies from 90% five years survival for cancers detected at the earlier stage, 70% in patients with regional lymph node metastasis and 10% in patients who present with distant metastasis<sup>16,17</sup>.

## **ETIOLOGY AND RISK FACTORS:**

The risk factors are classified as genetic, environmental, life style related factors.

## **GENETIC FACTORS:**

Colorectal carcinomas may be associated with colonic polyposis.

Colonic polyposis syndrome includes:

- ☐ Familial adenomatous polyposis and its variants like Turcot syndrome, Gardner syndrome and attenuated FAP
- ☐ Hereditary non- polyposis colon cancer or Lynch syndrome comprises non-polyposis category.

- Familial adenomatous polyposis is characterized by multiple colonic adenomatous polyps appearing in childhood which later transformed to malignancy at an average age of 45 years and it is due to genetic mutation in APC gene on chromosome 5<sup>18</sup>.
- Turcot syndrome is a variant of Familial adenomatous polyposis, presents with multiple colorectal adenomas and primary neuroepithelial brain tumors.
- Germline mutations of mismatch repair gene is demonstrated.

### **HEREDITARY NON-POLYPOSIS COLON CANCER (LYNCH SYNDROME):**

It is an autosomal dominant condition. Defects in any one of the following mismatch repair genes have been demonstrated- MLH 1, MSH 2, PMS 2 or MSH 6.

### **ENVIRONMENTAL FACTORS:**

Age – risk increase proportionately with in age.

Gender – higher the incidence in males<sup>19</sup>.

Inflammatory Bowel Disease – Both ulcerative colitis and Crohn's disease can cause colorectal cancer<sup>20</sup>. Extent of the disease, duration and activity are the determinants<sup>21</sup>. Ureterocolic anastomosis, long term immunosuppression<sup>22</sup>, following organ transplantation, insulin resistant Diabetes Mellitus (due to long-term effects of insulin-like growth factor)<sup>23,24</sup>, pelvic irradiation<sup>25</sup> predispose to colorectal carcinoma.



### **LIFESTYLE RELATED FACTORS:**

Consumption of fresh red meat and processed meat is associated with Increase in risk<sup>26,27,28</sup>. Alcohol is a risk factor and reduction in alcohol consumption may reduce the incidence of occurrence of colorectal cancer, especially in those with a positive family history of colorectal carcinoma<sup>29</sup>. There is an inverse association with vegetable and fiber intake<sup>30,31</sup>. Obesity<sup>32</sup>, cigarette smoking<sup>33</sup>, sedentary lifestyle<sup>34</sup>, increase the risk. Folate ingestion reduces the risk<sup>35</sup>. Use of NSAIDS, especially daily intake of low-dose aspirin reduces the incidence of colorectal cancer<sup>36</sup>.

Overexpression COX-2 is seen in 90% colorectal carcinomas and 40-90% adenomas. COX-2 is needed for prostaglandin E2 synthesis which in turn leads to epithelial proliferation after epithelial injury. NSAIDS inhibit COX-2, thereby reducing PGE-2 production and so the incidence of colorectal carcinoma<sup>37</sup>.

### **ANATOMY, EMBRYOLOGY & PHYSIOLOGY:**

It is necessary to study the difference between the segments of the large bowel for better understanding of the mechanism of colorectal cancer. The large intestine is from the distal end of ileum to anus and measures about 1.5m; It consists of caecum, ascending colon, transverse colon, descending colon, sigmoid colon and rectum. The junction between ascending colon and transverse colon is called hepatic flexure and the junction between transverse colon and descending flexure is known as splenic flexure. Rectum measures about 8-15 cm, lies in the pelvis and ends at the anal canal.

General characters of the large intestine are its large internal diameter compared to that of the small intestine and the presence of omental appendices which are peritoneum covered accumulations of fat. The longitudinal muscle layer is segregated into 3 narrow bands called taeniae coli, which are prominent in the caecum and colon, less visible in the rectum. Haustrations represent the sacculations of the colon. Mucosa of the colon appears flat as there are no villi. Numerous non-branching crypts are seen punctuating the mucosa.

The proximal and distal colon are intraperitoneal whereas rectum is retroperitoneal. Proximal colon embryologically develops from the midgut, nourished by superior mesenteric artery innervated by vague nerve. The capillary network of the proximal colon is multilayered with increased capillary width to absorb water and electrolytes<sup>38,39</sup>.

Distal colon develops from the hindgut, nourished by the branches of inferior mesenteric artery, innervated by S2-S4 nerves. The capillary network is single-layered. Wall of the colon is thinner when compared to rectum when visualized by endoscopic ultrasonography with a higher average crypt length<sup>40</sup>.

Histologically, the bowel wall consists of four layers namely mucosa, submucosa, muscularis propria or muscularis externa and serosa. The mucosal surface is lined by a single layer of columnar cells. The surface epithelium is composed of absorptive cells and mucin secreting goblet cells. The epithelial cells rests on a thin basement membrane. The crypts of Lieberkühn open directly on to the surface. The crypts have a test-tube like shape and are arranged parallel to each other.

Immunohistochemically, the epithelial cells of the normal colonic mucosa contain CK 18, CK 19, CK 20 but not CK 7. Lamina propria consists of collagen fibers, vessels, nerves, smooth muscle bundles, few lymphocytes, plasma cells and histiocytes.

The submucosa contains loose connective tissue with vessels and nerves. Submucosal layer contains Meissner's plexus of nerves. Muscularis propria consists of inner circular and outer longitudinal layers. Auerbach's myenteric plexus of nerves are present in between these two muscular layers.

Serosa is composed of single layer of flattened mesothelial cells. Mucin secreting goblet cells are higher in rectum and sigmoid colon and there is a high concentration of endocrine cells in the rectum. In descending colon, neutral mucin is predominant, whereas in rectum acidic mucins predominate<sup>41</sup>.

### **SITES OF COLORECTAL MALIGNANCIES:**

Rectum and sigmoid colon are the most common sites for colorectal carcinomas. In recent years, there is an increase in the incidence of right sided colonic cancer<sup>42,43</sup>.

Females, history of cholecystectomy, hormone therapy for breast cancer, multiparity are some of the factors increasing the risk, possibly due to a change in metabolism of bile acids either in the component or quality.

### **PATHOGENESIS OF COLORECTAL CARCINOMAS:**

Most colorectal carcinomas arise from adenomas<sup>44</sup>. Residual adenoma can be identified in about 10-30% cases while the remainder are overgrown, and the precursor lesion is not apparent histologically<sup>45</sup>. Adenomas precede cancer by 15 years<sup>46</sup>.

**ABERRANT CRYPT FOCI:**

It is the earliest morphological precursor of epithelial neoplasia. Aberrant crypt foci have crypts of enlarged caliber and thickened epithelium with mucin depletion<sup>47</sup>. There are two subtypes:

- ☐ Hyperplastic type with RAS protooncogene mutation.
- ☐ Dysplastic type with APC gene mutation

They represent the intermediate step between normal colonic epithelium and grossly apparent adenomatous growth<sup>48</sup>.

**GENETIC MODEL:**

Accumulation of genetic alterations leads to progression of adenoma to Carcinoma<sup>49,50,51</sup>.

**GENOME INSTABILITY:**

It refers to increased acquisition and tolerance of mutation by the cells – which is a hallmark of colorectal cancer development<sup>52,53</sup>.

Genomic Instability is subdivided into:

- ☐ Chromosome instability
- ☐ Microsatellite instability

Accounting for 85% and 15% colon and rectal carcinomas respectively was first identified as the gene mutated in FAP<sup>54</sup>. Sporadic colorectal cancers can also harbor APC mutation<sup>55</sup>. This APC is known as the gatekeeper gene of colorectal neoplasia. Other genetic alterations are the presence of activating KRAS mutations in about 35% of cases, leading to uncontrolled growth and reduced apoptosis<sup>56</sup>. Due to chromosomal deletions, TP53 inactivation occurs in 50-70% cases<sup>57</sup>.

## ADENOMA-CARCINOMA SEQUENCE:

It accounts for 80% of sporadic colon tumors



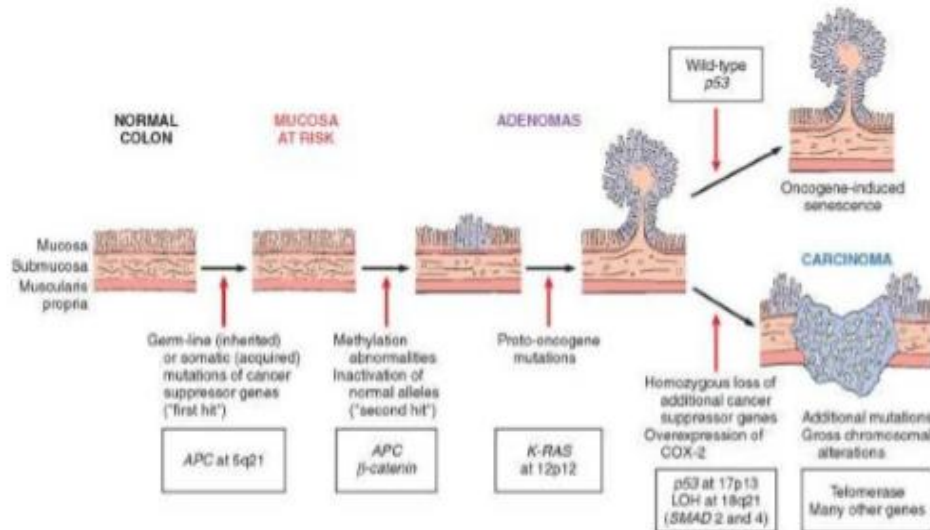

## Molecular basis for the evolution of colorectal cancer through the adenoma- carcinoma sequence

### APC-BETA-CATENIN PATHWAY:

APC / $\beta$  –catenin/TCF pathway deregulation play a central role colorectal cancer.  $\beta$ catenin gene is regulated by APC protein which is mutated in 80% of sporadic colon cancers. Also, APC gene mutation is seen in FAP associated carcinoma.

Under physiological condition large fraction of  $\beta$  catenin is bound to cell membrane with E cadherin which is cell to cell adhesion protein and through  $\alpha$  catenin to actin cytoskeleton.  $\beta$  catenin is incorporated into large protein complex including APC, tumor suppressor protein, glycogen synthase kinase and proteins like axins and conductins. phosphorylation by GSK3 $\beta$  leads to ubiqui-

tion and degradation by ubiquitin – proteasome pathway. Recent studies have shown that there is existence of APC /axins – independent pathway for  $\beta$ catenin phosphorylation.

Inhibition of the GSK 3 $\beta$  leads to dissociation of APC /axins/  $\beta$  catenin complex and cytosolic  $\beta$  catenin accumulation<sup>58</sup>.

The products of these gene are involved in cell proliferation and promote cancer development. Recently it has been shown that down regulation of  $\beta$ -catenin expression by accelerating its proteasomal degradation led to impaired cell proliferation and abolished the tumorigenic potential. Celecoxib was described to have antineoplastic effects especially on tumors arising from dysregulation of APC /  $\beta$ -catenin pathway<sup>59</sup>.

### **ADENOMA:**

Adenoma is a benign epithelial tumor of colon with potential of malignant transformation.adenomas are common in males, but malignant transformation is more common in females because adenoma is larger and more dysplastic in females.Adenoma is uncommon before 40 years of age.size and multiplicity of adenoma are age related.adenoma occurs more frequently in distal colon and rectum.

Usually adenomas are asymptomatic, but large adenomas can cause occult bleeding and frank bleeding.villous adenoma causes increases mucus secretion which leads to water and electrolyte imbalance.autosomal dominant type of inheritance is seen in familial inheritance of adenoma.

**GROSS:**

Adenomas may be sessile or polypoidal same color as that of the surrounding normal mucosa. When the size of the nodule increases they become polypoidal with their head broken into multiple nodules which gives them a baby cauliflower like appearance.

Sessile adenomas are less circumscribed compared with the pedunculated adenoma, so the higher chance of recurrence.



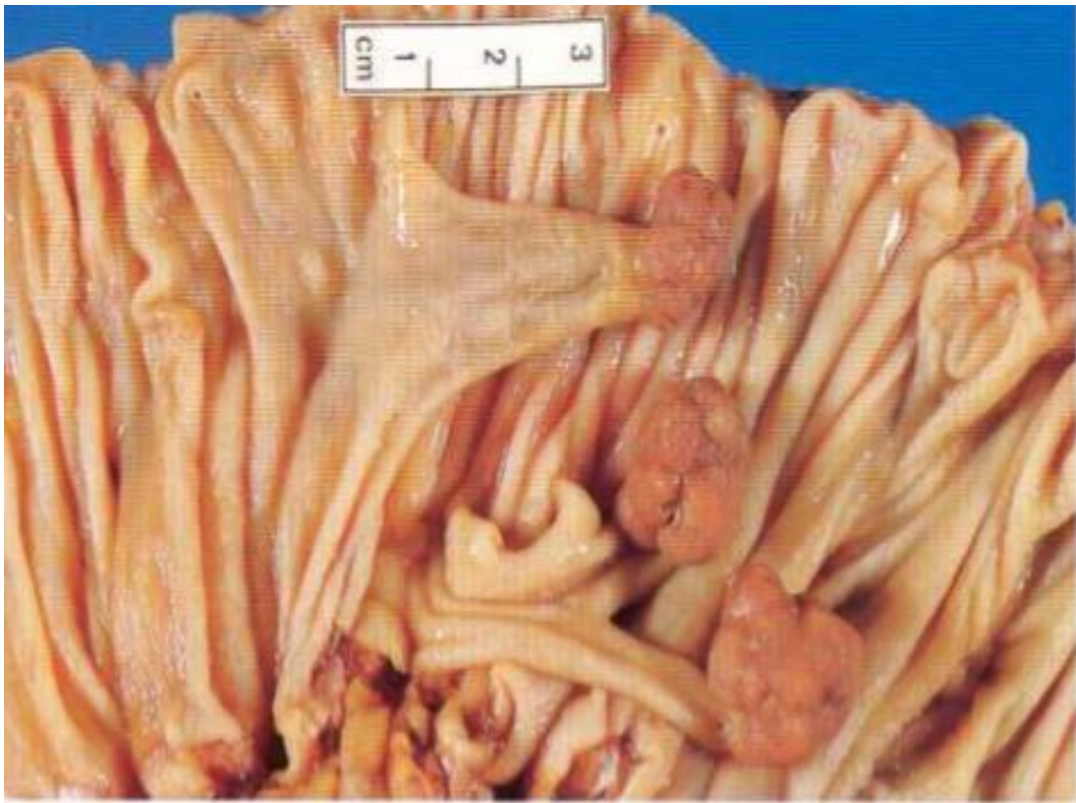

**FIG: 1 ADENOMA – GROSS**

## HISTOPATHOLOGY:

Adenoma may be tubular or villous type with the lining epithelium which has stratified, hyperchromatic, pleomorphic nuclei. Mitotic activity is not only seen in the basal layer but also in surface epithelium. The glands are tightly packed coiled and branched. Paneth and endocrine cells are distributed among them. Based on their architecture the adenomas are classified into tubular, villous and tubulovillous. Tubular adenoma is composed of more than 80% branching tubules in the lamina propria.

- ☐ Villous adenoma is composed 80% of leaf like or finger like component in the lamina propria. villous adenoma is sessile and larger in diameter.
- ☐ Tubulovillous adenoma has both tubular and villous component but both constituting less than 20% of the adenoma.

Based on the epithelial dysplasia they are classified as low grade and high-grade dysplasia. Low grade dysplasia has low nucleo cytoplasmic ratio, nuclear stratification, crowding and elongated nucleus. Mucin secretion is preserved but reduced. In high grade dysplasia the nucleo cytoplasmic ratio is increased, hyperchromatic nuclei with prominent nucleoli is seen. glands are arranged in back to back pattern.





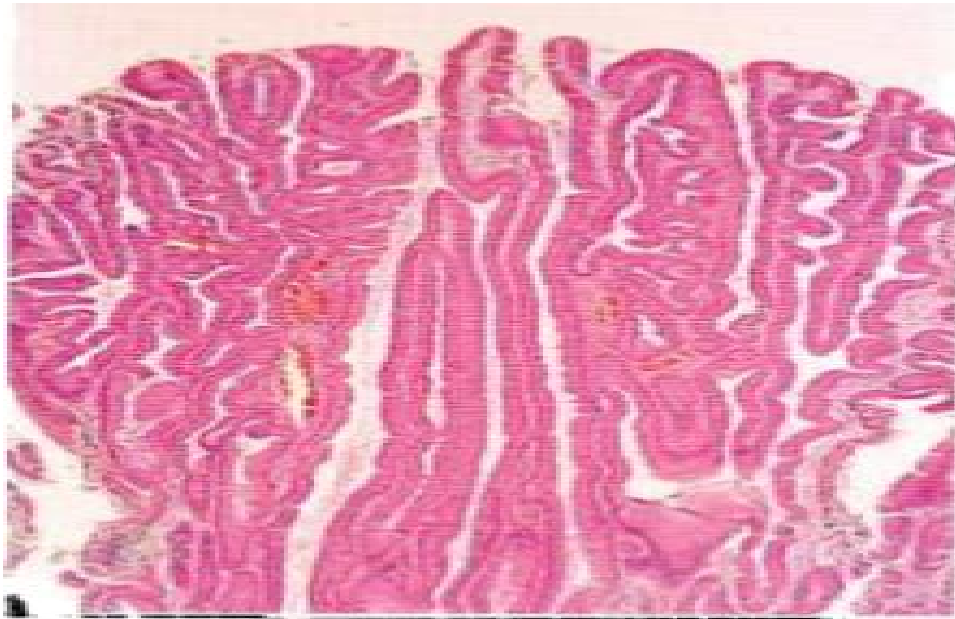

**FIG 2: VILLOUS ADENOMA**

#### **MICROSATELLITE INSTABILITY:**

Mutations accumulate in microsatellite repeats, in patients with DNA mismatch repair deficiency and this is referred to as microsatellite instability. When these mutations involve the coding / promoter region of the gene responsible for regulation of cell growth, uncontrolled cell proliferation occurs, and increased survival of genetically abnormal clones occurs.

BRAF mutations can also occur. Combination of MSI, BRAF mutation and methylation of specific targets are the hallmarks of this pathway. Large intestinal cancers in a panel of 5 microsatellites (BAT 25, BAT 26, D5S346, D2S123, D17S250)<sup>60</sup>.

- ☐ When instability occurs in any of the 2 microsatellites, it is called MSI-H
- ☐ If instability occurs in only one microsatellite it is called MSI-L.

## **GENETIC SUSCEPTIBILITY:**

Colorectal carcinomas can be associated with polyposis syndromes and non-polyposis syndromes.

## **ADENOMATOUS POLYPOSIS SYNDROMES:**

### **FAMILIAL ADENOMATOUS POLYPOSIS:**

It is an autosomal dominant condition. Mutated APC gene can be inherited, or new germline mutation of APC can occur<sup>61</sup>. Adenomas occur because of loss of second APC allele within colonic epithelial cells<sup>62</sup>. FAP is defined as the presence of >100 adenomatous polyps in the colon, many patients have several hundreds to thousands of polyps. Adenocarcinomas occurs in mid-30s and as early as 17 years. FAP accounts for about 1% of colon cancers. Equal sex predilection is seen, and the frequency of occurrence is about 1 in 8000 – 14000 in general population<sup>63</sup>. In FAP, COX2 inhibitors play a role in reducing polyp burden<sup>64</sup>.

### **SUBTYPES:**

Gardner syndrome, Turcot syndrome, attenuated FAP. Treatment includes screening during adolescence and post adolescent prophylactic colectomy.

**GARDNER'S SYNDROME:**

Patients with FAP in addition to those in GI tract, have other manifestations said to have Gardner's syndrome<sup>65,66,67</sup>. Clinical features include epidermal cysts, dental abnormalities, osteomas of mandible, skull and long bones, aggressive desmoid tumors and congenital hypertrophy of retinal pigment epithelium.

**TURCOT SYNDROME:**

It refers to the coexistence of hereditary colon cancer syndrome (FAP / HNPCC) along with CNS Tumor<sup>68,69</sup>, like medulloblastoma, astrocytoma and ependymoma. Distinct germline defects in either APC (in FAP) / DNA mismatch repair genes (in HNPCC).

**ATTENUATED FAP:**

Polyps are less than 100 in number (usually <30)<sup>70,71</sup>. Adenomas and Adenocarcinomas are seen to develop in later stages in life than in classic FAP. But lifetime risk of developing malignancy is 80%.

**HNPCC / LYNCH SYNDROME:**

It has autosomal dominant type of inheritance. Inherited defects in at least one of the family of DNA mismatch repair enzymes are present (hMLH, hMSH2, hMSH6, hPMS2)<sup>72,73</sup> which leads to microsatellite instability and rapid accumulation of somatic mutations in genes that control tumor progression. Risk of developing colon cancer is 80-90%.

HNPCC constitutes about 5% of all colonic cancers, with a right sided preponderance at an early age. The tumors have signet-ring / mucinous component with a microglandular or medullary growth pattern with pushing margins. They are usually poorly differentiated with prominent tumor lymphocytic infiltration.

### **JUVENILE POLYPOSIS SYNDROME:**

It is characterized by the presence of multiple juvenile polyps throughout the bowel. Juvenile polyps are also called retention polyps. Microscopically, juvenile polyps show ulcerated surface with granulation tissue formation with underlying cystically dilated glands filled with mucus and separated by an edematous stroma. This condition is associated with development of multiple adenomatous polyps, leading to adenocarcinoma. Inactivating SMAD 4 mutation have been demonstrated.

### **CRONKHITE – CANADA SYNDROME:**

It is a non- hereditary disorder presents with multiple juvenile polyps associated with ectodermal changes. Adenomatous polyps and adenocarcinoma can develop.

### **PEUTZ- JEGHERS SYNDROME:**

It is characterized by the presence of Peutz – Jegher's polyps. These polyps are defined by the presence of ramifying smooth muscle fibers from the

muscularis mucosa, in between the glands. Germline mutations of LKB 1 gene have been demonstrated. This syndrome can be associated with adenomatous polyps with high grade dysplasia and adenocarcinoma of the large bowel.

### **COWDEN SYNDROME:**

It is an autosomal dominant condition, also called as multiple hamartoma syndrome, the polyps in this syndrome have disorganized proliferation of the muscularis mucosa.

### **TORRE- MUIR SYNDROME:**

It is an autosomal dominant condition. Around 15% of females with this syndrome develop endometrial cancer and colorectal carcinoma is seen 50% of people with this syndrome, most of which are found in the right colon.

NOTE: Any polyposis syndrome involving large intestine can evolve into a malignancy, FAP and Gardner syndrome having the greatest risk.

### **SIGNS AND SYMPTOMS:**

Haematochezia and anemia are the common presenting features. Many patients have altered bowel habits, especially constipation associated with abdominal distention, bowel obstruction or perforation. Rectosigmoid growth may produce tenesmus and bleeding per rectum and other nonspecific symptoms.

**IMAGING:**

Computer assisted tomography, MRI and trans rectal ultrasonography are used to assess the tumor invasion depth and possibility of regional and distant metastasis. Scintigraphy and positron emission tomography are also used to assess the distant metastasis.

**ENDOSCOPY:**

Allows observation of the entire large bowel mucosa in addition with biopsy or for therapeutic removal can be done by snare polypectomy, endoscopic mucosal resection or sub mucosal dissection for superficial carcinomas and adenoma.

**GROSS APPEARANCE:**

The gross appearance of colorectal carcinoma varies depending on the stage of the disease at diagnosis. ‘Small lesions’ may be sessile or pedunculated.

‘Large’ carcinomas can be classified into 4 subtypes.

- ☐ Exophytic or polypoid tumors – which can cause obstruction and occur commonly in the caecum.
- ☐ Annular or constricting tumors – proximal fragment is dilated with flattened mucosa. This produces a ‘apple core appearance’ on radiography and commonly presents as obstruction.

- Infiltrative and ulcerating tumors – they are often raised, with irregular edges and central excavated area infiltrating into deep layers of bowel wall.
- Diffuse tumors – this subtype is similar to linitis plastica of stomach with diffuse flattening and thickening of colon.

Cut section of the tumor appears homogenous admixed with areas of necrosis. Dilatation can occur because of obstruction and retraction of serosa occurs due to invasion of tumor into muscularis propria or subserosa.



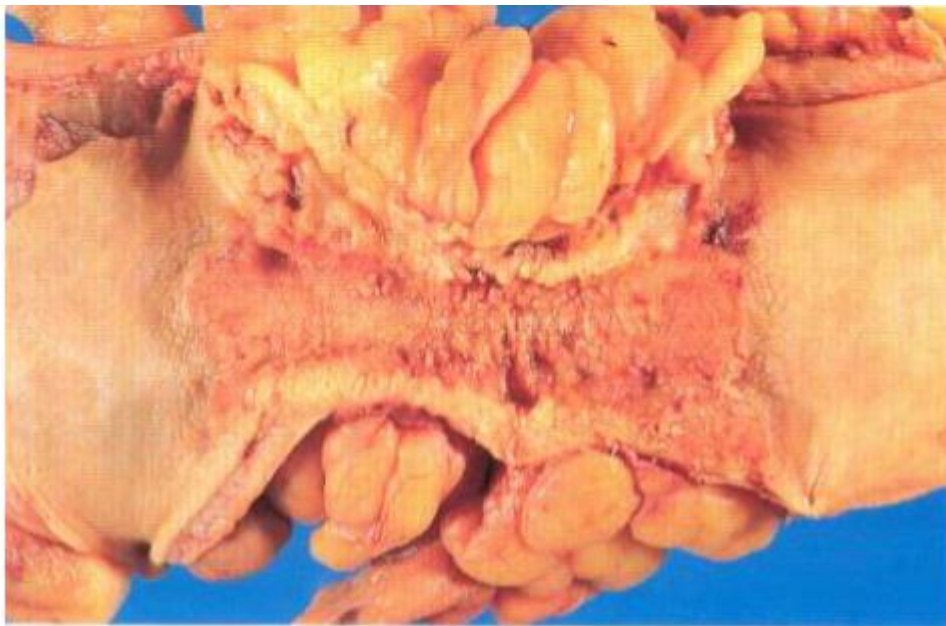

**FIG 3: ADENOCARCINOMA – GROSS**

## **MICROSCOPIC APPEARANCE:**

### **CRITERIA FOR MALIGNANCY:**

Intramucosal adenocarcinoma refers to the malignancy limited to the lamina propria and muscularis mucosa. It is never associated with lymph node metastasis <sup>74</sup> due to the relative paucity of lymphatics. Intramucosal carcinomas are denoted as Tis. Therefore, invasion into submucosa is required to call the colorectal carcinomas as T1.

### **DIAGNOSIS BY BIOPSY:**

Endoscopic biopsies are used for diagnosis. To determine the presence of invasion is the most important aspect of pathological examination. WHO classification of tumors of colon and rectum are given in annexure II. Staging of colorectal carcinoma given in the annexure III

### **ADENOCARCINOMA:**

Colonic adenocarcinoma is usually moderately differentiated, the neoplastic cells being arranged as medium to large sized glandular pattern with variability in their size and configuration with a moderate amount of stroma. Well differentiated tumors contain tall and columnar epithelial cells with as polygonal or cuboidal with decreasing degrees of differentiation. Numerous mitotic figures are present.



### **DIRTY NECROSIS:**

Refers to the presence of inspissated eosinophilic mucus, nuclear and cellular debris within the glandular lumen. Thus, when dirty necrosis is present in a metastasis from an unknown primary, it is worth to search for a colorectal primary.

Leading edge of the tumor is usually having the infiltrating glands. Desmoplastic reaction in the stroma may be prominent. Presence of other cells in variable amounts, for example, Paneth cells, neuroendocrine cells, squamous cells, trophoblasts are of no prognostic significance.

### **Grading:**

Grading is primarily based on the population of the neoplastic cells that forms glands when compared to the areas with solid nests or cords of cells with lumina. Grading system endorsed by AJCC and WHO are used commonly<sup>74,75</sup>. The tumors are graded depending upon the amount of differentiation. When >95% of the tumor cells are arranged as glands, they are said to be well differentiated. When <5% tumor cells are arranged as glands, they are called poorly differentiated tumors. When there is no apparent gland formation; they are known as undifferentiated tumors.

According to this grading system, well, moderate and poorly differentiated tumors amount to 10%, 70%, and 20% cases respectively. The diagnosis of poorly differentiated adenocarcinoma has the highest rate of reproducibility and it is the one with a poor survival rate.

**FIG 4: Well differentiated adenocarcinoma**



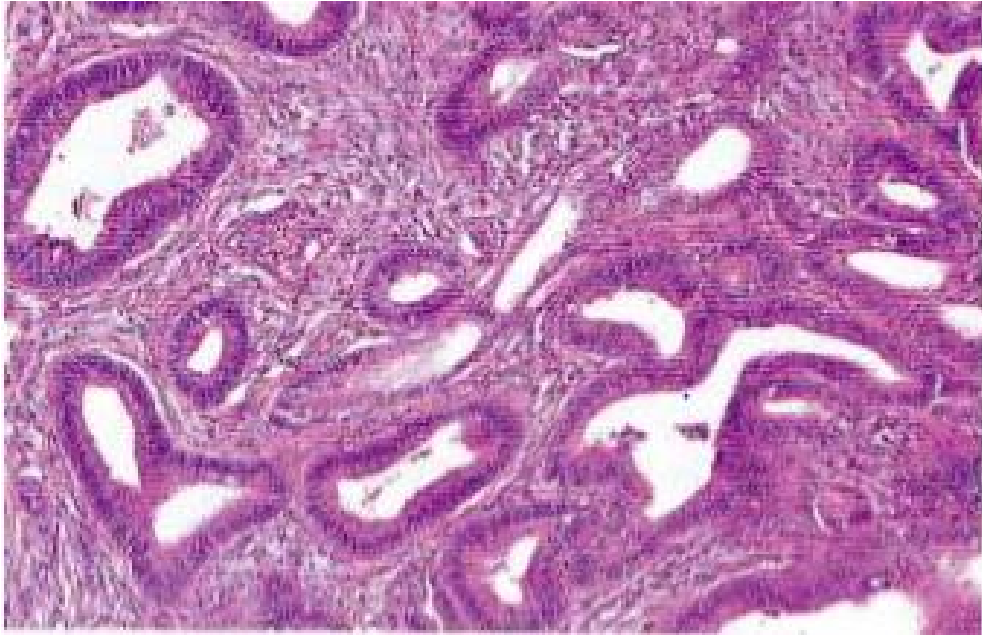

**FIG 5: Poorly differentiated adenocarcinoma**

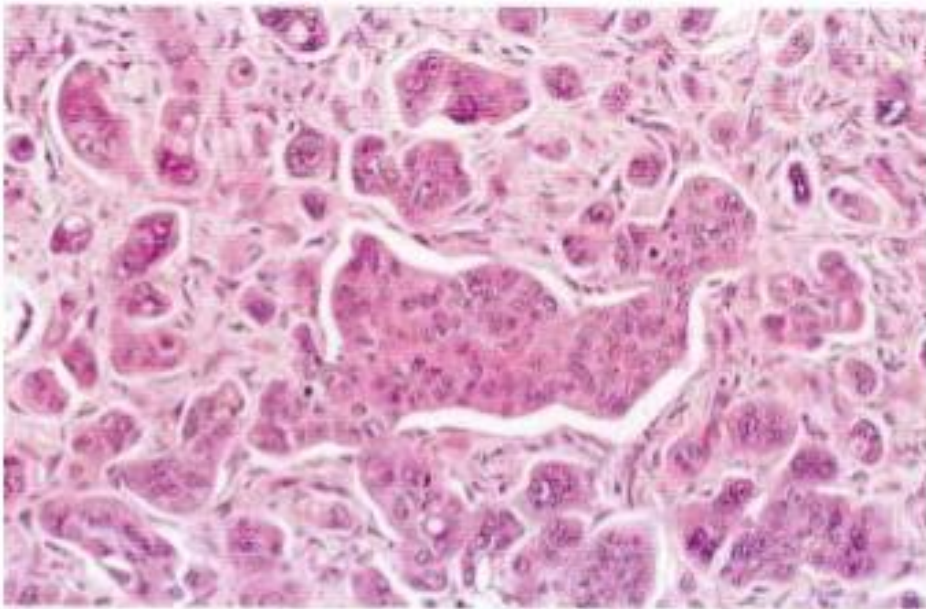

### **Mucinous adenocarcinoma:**

The term mucinous carcinoma means the tumors composed of >50% extracellular mucin. When the mucinous component is >10% or <50%, the tumors are referred to as adenocarcinoma with mucinous differentiation. Mucinous carcinomas contain strips of epithelial cells floating in extracellular pools of mucin and a variable numbers of signet ring cells may also be present. They constitute about 10% of all colonic cancers. They are common in patients with HNPCC and tend to present at a later stage. Microsatellite instability and defects in DNA mismatch repair are common<sup>76</sup>. Grossly, they are exophytic. Cut surface is soft and gelatinous. Paucity of fibrous tissue imparts a 'colloid' appearance to the cut surface. Expression of HATH1, a transcription factor in activation of MUC2 in colonic epithelium is a possible biologic basis for mucinous tumors. Mucinous carcinomas mostly present as right sided colonic tumor.

Microscopically, mucinous adenocarcinomas have abundant large glandular structures embedded in extracellular pools of mucin. The mucin shows positivity with Alcian blue or PAS stains. The tumor with infiltrative margin has the poor Prognosis<sup>77,78,79</sup>. They may also develop peritoneal implants<sup>80</sup> and have a property to invade adjacent viscera<sup>81</sup> and involve lymph nodes beyond the peri colonic region.

**FIG 6: Mucinous carcinoma**



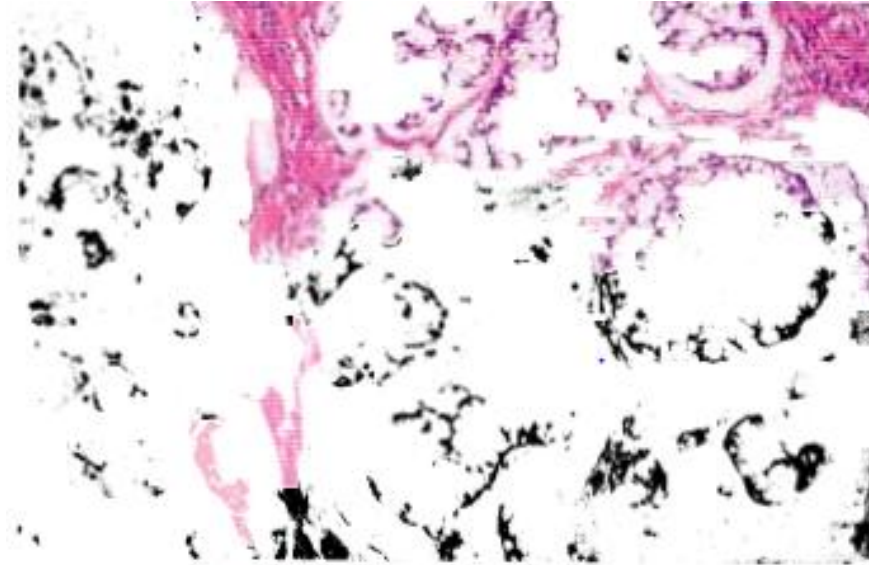

### **Signet ring cell adenocarcinoma**

They constitute about 0.5-1% of colorectal carcinomas and contains at least 50% signet ring cells. They are more common among males and mean age of occurrence is 64 years<sup>82</sup>. IBD is associated with this tumor<sup>83</sup>. They occur in equal frequency in right and left colon. Grossly, they present as a ulcerative mass. Microscopically, the tumor cells have mucin vacuole, which pushes the nuclei to the periphery of the cytoplasm. The mucin is MUC-2 positive<sup>84</sup>. The patients present at a later stage<sup>85</sup>. Peritoneal seeding is common and 5 years survival is less than 10%.

**FIG 7: Signet ring cell adenocarcinoma**



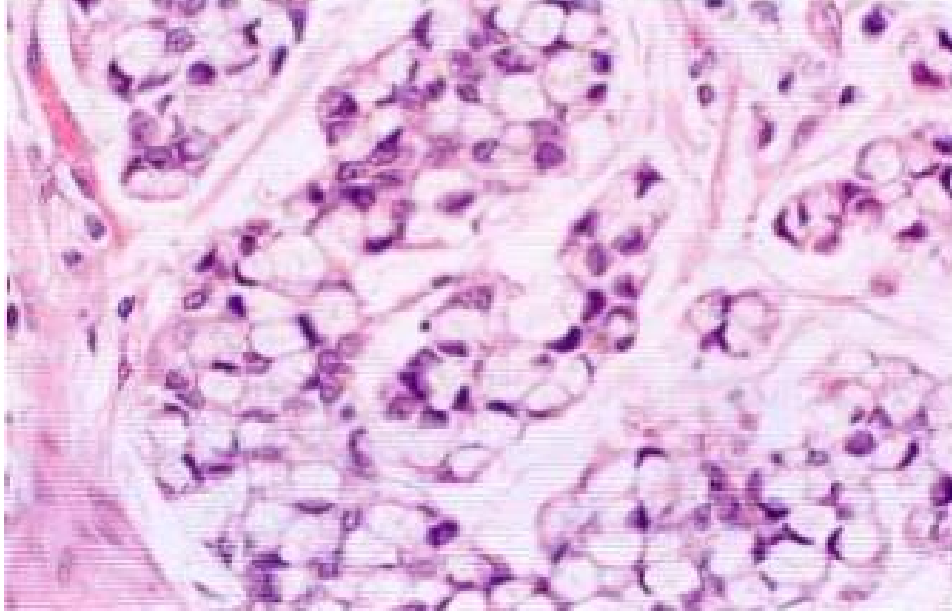

### **Undifferentiated carcinomas**

These tumors show epithelial differentiation but there is no obvious gland formation or there is less than 5% gland formation. Grossly, they are bulky due to increased cellularity and soft due to lack of desmoplastic, contain extensive areas of necrosis. Microscopically, they have an infiltrative type of growth pattern. The tumor cells are arranged as sheets, cords and trabeculae with variable degrees of anaplasia.

**FIG 8: Undifferentiated carcinoma**



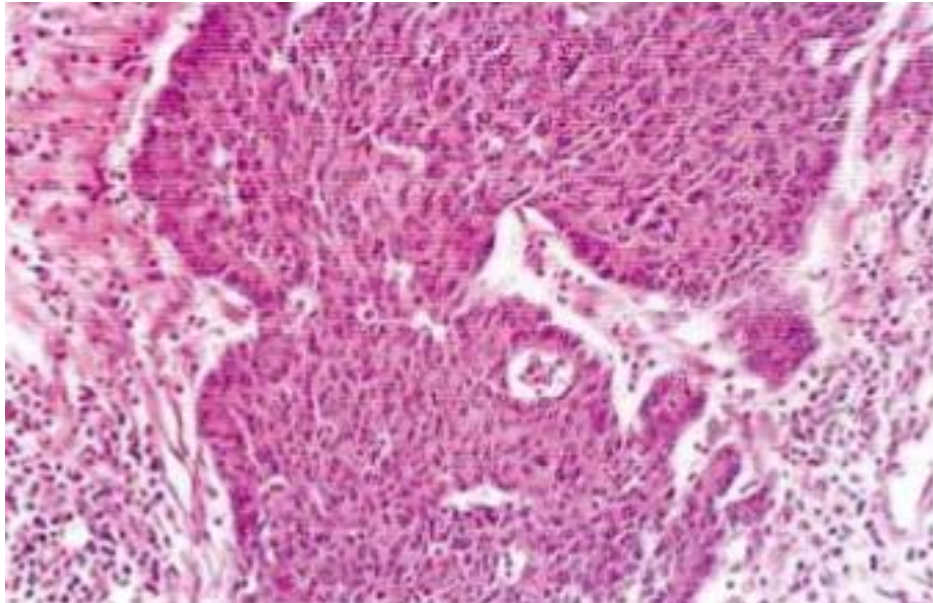

### **Medullary carcinoma**

Also known as large cell minimally differentiated carcinomas<sup>86</sup>. It was first described by Gessures and co-workers<sup>87</sup>. The neoplastic cells have abundant cytoplasm, vesicular nuclei and prominent nucleoli and is associated with marked tumor infiltrating lymphocyte response. These tumors show female preponderance, common in caecum or proximal colon and associated with DNA mismatch repair. They are negative for CK20 and positive for CK7. They have a favorable outcome

### **Adeno squamous carcinoma**

It constitutes about 0.06% of all colorectal cancer. This variant is associated with paraneoplastic hypercalcemia and PTH rP<sup>88,89</sup>. IBD increases the risk<sup>90,91</sup>. Occurrence is right and left colon. Overall 5 years survival rate is 3.1%<sup>92</sup>.

### **Squamous Cell Carcinoma**

It accounts of 0.1% of all colorectal cancer cases. Probable histogenesis is from a pluripotent stem cell<sup>93,94</sup> capable of multidirectional differentiation. HPV plays a role in pathogenesis of the tumor<sup>95</sup>.

### **Criteria for diagnosing primary SCC in colon**

- ☐ To exclude metastasis from other sites.
- ☐ Extension from carcinoma of anus.
- ☐ An associated squamous – lined fistulous tract must be excluded.

### **Micropapillary carcinoma**

It is a rare variant with a aggressive behavior. Microscopically, the neoplastic cells are arranged as balls or clusters and the cells have eosinophilic cytoplasm and vesicular nuclei. Cleft like spaces are seen around the tumor cells. The micropapillary component ranges from 5-80%. This variant is associated with high incidence of nodal and distant metastasis.

The micropapillary pattern can be mistaken for tumor budding. But the tumor cell nests of micropapillary carcinoma are larger than that of budding<sup>96,97</sup>.

### **Small Cell Variant**

Constitutes <1% of all colonic cancers<sup>98</sup>. Microscopically they are same as that of small cell carcinoma of lung. One third of these cases arise from typical adenomas. Areas of squamous differentiation are also present. Expresses NSE, synaptophysin, chromagranin and has an extremely poor prognosis.

### **Serrated Adenocarcinoma**

It refers to cancers arising from sessile serrated polyps or serrated Adenomas<sup>99</sup>. About 7.5% of all colon cancers are associated with serrated precursor lesions<sup>100</sup>. Characteristic features of serrated carcinomas include serration of the glandular lining epithelium, cells with abundant eosinophilic cytoplasm and nuclei with peripheral condensation of chromatin.

### **Subtypes included:**

- ☐ Proximal MSI-H cancers arising from sessile serrated polyps.
- ☐ Distal MSI-H cancers arising from serrated adenomas.



### **Other Variants:**

Carcinomas with spindle cell component are called sarcomatoid carcinoma. The spindle cells are immunoreactive for keratin. Carcinosarcoma refers to malignant tumors with both carcinomatous and heterologous mesenchymal elements. Rare histopathological variants of colorectal carcinoma includes pigmented, clear cell, pleomorphic, paneth cell rich variants.

### **Colorectal cancer in patients younger than 40 years**

It accounts for 1-2% of all colorectal cancers. 21% of cases have some predisposing factor<sup>101</sup>. The patients present at an advanced stage, most are <40 years and have regional or distant metastasis at the time of diagnosis<sup>102,103</sup>. Common histological variants include the mucinous adenocarcinoma and signet ring cell type tumors. Prognosis is poor in these cases.

### **IMMUNOPHENOTYPE**

It is used to differentiate between primary and secondary tumors and for the characterization of several subtypes. CEA is the most commonly used stain to identify primary colonic cancer. CK-7 and CK-20 can also be used. Villin is a protein that shows intestinal differentiation<sup>104</sup>. CDX2, transcriptional factor is expressed in normal crypt epithelium and in 90% of colorectal adenocarcinomas<sup>105,106</sup>. There is a strong relationship between tumor stage and CDX2 expression. MUC-2 is also a specific marker for colorectal carcinoma.

## **COLORECTAL CANCER SCREENING:**

It is done using many tests like stool examination for occult blood, colonoscopy, flexible sigmoidoscopy, radiological tests comprising of double contrast barium enema and CT colonography. Screening for colorectal cancer is recommended for men and women more than 40 years of age as part of their routine annual check-up.

## **PROGNOSIS:**

5 years survival rate for colorectal carcinoma, after curative resection is 40-60%<sup>107,108,109</sup>. Two thirds of regional lymph node metastasis or local recurrences are evident within first 2 years<sup>110</sup>.

## **PROGNOSTIC FACTORS:**

### **Age:**

Extremes of age are associated with poor prognosis<sup>111</sup>.

### **Gender:**

Females have better prognosis.

### **Tumor location:**

Tumors of left colon have a favorable outcome while those arising in sigmoid colon and rectum have a worse outcome<sup>112</sup>.

### **Serum CEA levels:**

Serum CEA levels >5ug/ml is associated with bad prognosis<sup>113,114</sup>.

**Local Extent:**

Tumors extending beyond the bowel wall have worse prognosis.

**Tumor Size:**

Size of the tumor is related with prognosis<sup>115</sup> but not with metastasis to regional lymph nodes<sup>116</sup>.

**Tumor edge:**

Tumors with non-polypoidal edge has good prognosis<sup>117,118</sup>.

**Obstruction:**

Tumors which presents as an obstruction have a poor prognosis<sup>119,120</sup>.

**Perforation:**

Extensive bowel wall infiltration by the tumor leads to perforation, which is associated with a poor prognosis<sup>121</sup>.

**Tumor Margins:**

Tumors with pushing margins have a good prognosis<sup>122,123</sup>.

**Tumor budding:**

It is defined as the presence of individual tumor cells or tumor cell clusters of more than five cells at the invasive edge of the tumor, which migrate into the desmoplastic stroma<sup>124</sup>. It associated with a poor outcome<sup>125,126</sup>.

**Vascular invasion:**

It shows significant increase in incidence of distant metastasis. Extramural venous invasion is an independent prognostic factor<sup>127,128</sup>.

**Angiogenesis:**

Increased tumor angiogenesis is associated with recurrence and reduced survival. Perineural invasion when present is associated with bad prognosis.

**Lymph node involvement**

Adequacy of pathological examination is evaluated by the total number of lymph nodes sampled<sup>129</sup>. Lymph node metastasis away from the primary tumor usually have the poor outcome.

Micro metastasis means solitary lymph node metastasis <2mm in size<sup>130,131</sup>.

**SPECIAL TECHNIQUES TO IMPROVE LYMPH NODE DISSECTION****Sentinel lymph node examination:**

They are the nodes which are the most direct drainage from the tumor. Therefore, examination of the sentinel lymph nodes helps in identifying patients who have primary tumor limited to the bowel wall and having unnoticed metastasis at the time of surgical resection. Sentinel lymph nodes are identified by injecting a blue dye in the sub serosal layer. One to four lymph nodes that change color first is the sentinel node.

**Host lymphatic response:**

Host immunological and inflammatory reactions occur in response to colorectal cancer, which includes peritumoral lymphocytes, tumor infiltrating lymphocytes, reactive hyperplasia of regional lymph nodes etc. It acts as an independent prognostic factor<sup>132,133</sup>. Tumor infiltrating lymphocytes are seen in colorectal cancers containing DNA mismatch repair deficiency<sup>134</sup>. 5-7 IELS/HPF is the cut off and it is highly specific and sensitive marker for identification of MSI-H cancers

**Microscopic tumor types:**

Mucinous carcinoma, signet ring cell carcinoma are variants with poor prognosis.

**Staging:**

Pathological staging is the most important factor to determine the tumor behavior and patient outcome<sup>135</sup>. TNM staging are given in annexure III. Pericolonic tumor deposits, indicate a poor prognostic factor<sup>136</sup>.

**Margin Status:**

The presence of tumor in the radial margin is the most significant factor in predicting local recurrence<sup>137,138</sup>.

**Tumor thickness:**

The thickness of tumor in the central depressed corresponds to the presence of lymph node and liver metastasis<sup>139</sup>.

**Liver metastasis:**

About 15-25% cases have liver metastasis at the time of diagnosis and 20% patients develop metastasis after treatment of primary tumor<sup>140</sup>. Without treatment, median survival years after detection of liver metastasis is about 9 months<sup>141</sup>. In some patients, 5-year survival rates have improved with resection of liver metastasis<sup>142</sup>. After resection, the status of resected margins remains the most important prognostic factor<sup>143</sup>. Clearance of >1cm has a better outcome<sup>144</sup>.

**IMMUNOHISTOCHEMISTRY:**

It uses antigen-antibody reaction for localizing specific antigens in tissues or cells.

In 1940, Coons detected antigens in frozen tissue sections<sup>145</sup>. Taylor and Burns demonstrated antigens in FFPE tissues<sup>146</sup>. The antibody is labeled with an enzyme. The labeled antibody visualized by light microscopy is enabled by using a suitable chromogen substrate. Higher sensitivity is obtained by using detection systems like Avidin-biotin complex, Peroxidase antiperoxidase Biotin-Streptavidin method and polymer based labelling systems.

FLEX Monoclonal Mouse Anti – Human beta catenin, clone betacatenin-1, Ready to use is used in this study. The catenins are structurally related cytoplasmic proteins which have been classified as alpha, beta, gamma according to their electrophoretic mobility<sup>147,148</sup>. The catenin gene is located on chromosome 3p21 and encodes a 88 KDa protein. This cytoplasmic protein is multifunctional, playing an essential role in cadherin mediated anchoring and organization of cytoskeleton. Beta catenin is also involved in regulation of gene expression as a mediator of wnt signaling pathway. Cellular beta catenin levels are tightly regulated by a multi protein complex comprised of serine /threonine kinase GSK3 $\beta$ , the APC tumor suppressor gene product and axin which facilitates phosphorylation and subsequent degradation of beta catenin protein. Dysregulation of beta catenin degradation leads to cytoplasmic accumulation of the protein, followed by translocation to the nucleus. Nuclear beta catenin forms complex with DNA binding proteins such as TCF and LEF, activating gene transcription<sup>149</sup>. Reagent is ready to use monoclonal mouse antibody provided in liquid form in a buffer containing stabilizing protein and 0.015 mol/l sodium azide. Immunogen is Recombinant C- Terminal  $\beta$ - catenin –GST fusion protein. In western blotting of human epithelial A431 cells the antibody labels a band corresponding to human beta catenin protein. No cross –reactivity with alpha and gamma catenin was observed<sup>150</sup>. It is stored at 2 -8 °C.

The technique of immunohistochemistry are as follows:

- ☐ Preparation of adhesive coated slides
- ☐ Cutting of 4-5-micron sections
- ☐ sections are deparaffinized
- ☐ Blocking the endogenous enzymes like peroxidase, alkaline phosphatase to avoid non-specific staining
- ☐ Antigen retrieval to unmask the antigen
- ☐ various methods can be used for antigen retrieval like use of the water bath, autoclaving, microwave heating or pressure cooker treatment.
- ☐ The next step includes blocking of non-specific binding sites
- ☐ Binding of primary antibody
- ☐ Binding of secondary antibody
- ☐ Use of detection methods like peroxidase – antiperoxidase, avidin – biotin conjugates, avidin – streptavidin complexes, polymer based detection systems.
- ☐ Addition of chromogen substrate, usually Diaminobenzidine(DAB)
- ☐ Counterstaining, dehydrating and mounting the sections.

### **Quality control in IHC:**

Quality control measures should be taken care of during the preanalytical, analytical and post analytical studies.



**Use of controls:**

Positive control is used to test the presence of antigen, integrity of the antibody and validates the methodology. The test is done on a tissue known to be immunoreactive for a particular primary antibody. It should have positive staining. For the purpose of negative control, the same section used for positive control should be used. The primary antibody is replaced by a non-immune antiserum in the same dilution of the primary antibody.

**Recent advances in IHC:****GENOGENIC IMMUNOHISTOCHEMISTRY:**

It can be used to trace the molecular changes by IHC. It is used for both diagnosis and therapy. With regard to colon cancer, microsatellite instability can be detected by genogenic immunohistochemistry.

**MONOCLONAL ANTIBODY DEVELOPMENT:**

Development of highly specific antibodies using recombinant technology has paved way for the make of molecules with high stability, high potency and ultra-high affinity.

**AUTOMATION IN IMMUNOHISTOCHEMISTRY:**

Automated techniques are available for the IHC procedure and for microscopic image analysis. Computerized image capture and analysis systems are available at present.

## MATERIALS AND METHODS

This study is done at Government Kilpauk Medical College. This is a prospective study done for the period of 3 years from 2016 to 2018. Study population is the patients diagnosed as having colorectal adenoma and carcinoma by histopathological examination.

### **Inclusion Criteria:**

Histopathologically proven cases of colorectal adenoma and carcinoma

### **Exclusion Criteria:**

Patients diagnosed other than adenocarcinoma like,

- ☐ lymphomas
- ☐ Neuroendocrine tumours
- ☐ Mesenchymal neoplasms
- ☐ Poorly differentiated tumours
- ☐ Metastatic tumours

Sample size is 50 colectomy cases.

### **Data collection and Methodology:**

Colorectal carcinoma and adenoma cases reported in the department of pathology are included in this study. Relevant clinical details and clinicopathological variables – Age, Sex, clinical features, Duration, colonoscopic findings, Gross appearance, histopathological diagnosis and grade at the Department of Pathology, Kilpauk Medical College are obtained.

Formalin fixed,paraffin embedded tissue blocks ,and H AND E sections are used to grade colorectal carcinoma and unstained sections are used for immunohistochemically study for the expression of beta catenin and graded appropriately.

### **Immunohistochemistry Procedure:**

#### **Slide Preparation:**

Sections with a thickness of 4-5u were cut from FFPE tissue and transferred to slides coated with gelatin and chrome alum.The slides were incubated overnight at 58°C. The sections were deparaffinised in xylene for 30 minutes (15 minute x 2 changes) The sections were dehydrated with absolute alcohol for 10 minutes (5 minutes x 2 changes). The sections were then rinsed in distilled water for 5 minutes.

#### **Antigen Retrieval**

Retrieval buffer was prepared and was preheated for 4 minutes at 800W. The sections were then immersed in the retrieval buffer and incubated in the pressure cooker at medium temperature. The slides were cooled at room temperature, washed with distilled water and then with TBS for 3 minutes (2 changes). Peroxidase block was applied over the sections for 10 minutes and then washed with TBS for 2 minutes (2 changes).

**Antibody Application:**

The sections were treated with primary antibody for 30 minutes and washed with TBS for 2 minutes (2 changes).

**Antibody Application:**

The sections were treated with primary antibody for 30 minutes and washed with TBS for 2 minutes (2 changes). They were treated with polyexcel target binder for 15 minutes and washed with TBS for 2 minutes (2 changes). The sections were treated with HRP for 15 minutes and washed with TBS for 2 minutes (2 changes).

**Chromogen Application:**

DAB substrate was prepared by diluting 1 drop of DAB chromogen to 1ml DAB buffer. DAB substrate solution was applied on the sections for 5 minutes. The slides were washed with distilled water for 2 minutes. The sections were counterstained with hematoxylin for 10 seconds. The slides were washed with distilled water for 5 minutes, air dried, cleared with xylene and mounted with DPX.

**Interpretation and scoring system:**

The slides were analyzed for the presence of immune histochemical reaction for beta catenin and scoring was done.

0 – negative

1+ circumferential membrane pattern was incomplete

2+ circumferential staining with weak and intermediate intensity

3+ complete strong circumferential staining

Scoring was done separately for membrane, cytoplasm and nucleus.

0 and 1+ was taken as negative.

2+ and 3+ was taken as positive.

### **Statistical Analysis:**

The statistical analysis was done using Statistical Package for Social Science software. The expression of beta catenin was correlated with variables like age, gender, location, size, grade, stage, histological grade, lymph node involvement and lymph vascular invasion

## OBSERVATION AND RESULTS

### Age Distribution:

In this study age group distribution of colorectal adenoma and carcinoma were from 28 to 72 years. The patients were divided into 6 groups ie (less  $\leq 30$  years ,31 -40 years ,41- 50 years,51 – 60years,61 -70 years,  $\geq 70$  years).

**Table 1:**Age distribution of colorectal adenoma and carcinoma is shown in the following table.

AGE	Age Distribution			
	Adenoma		Carcinoma	
	no of cases	%	no of cases	%
<30	0	0%	6	15%
31-40				
years	0	0%	8	20%
41-50				
years	3	30%	6	15%
51-60				
years	3	30%	12	30%
61-70				
years	1	10%	3	7.50%
>70 years	3	30%	5	13%
Total	10	100%	40	100%

Pearson chi – square =6.094,P value -0.297

From this table highest incidence of colorectal carcinoma is seen in the age group between 51 – 60years. Colorectal adenomas have no age group of distribution.

**Chart 1: Age distribution among the cases**



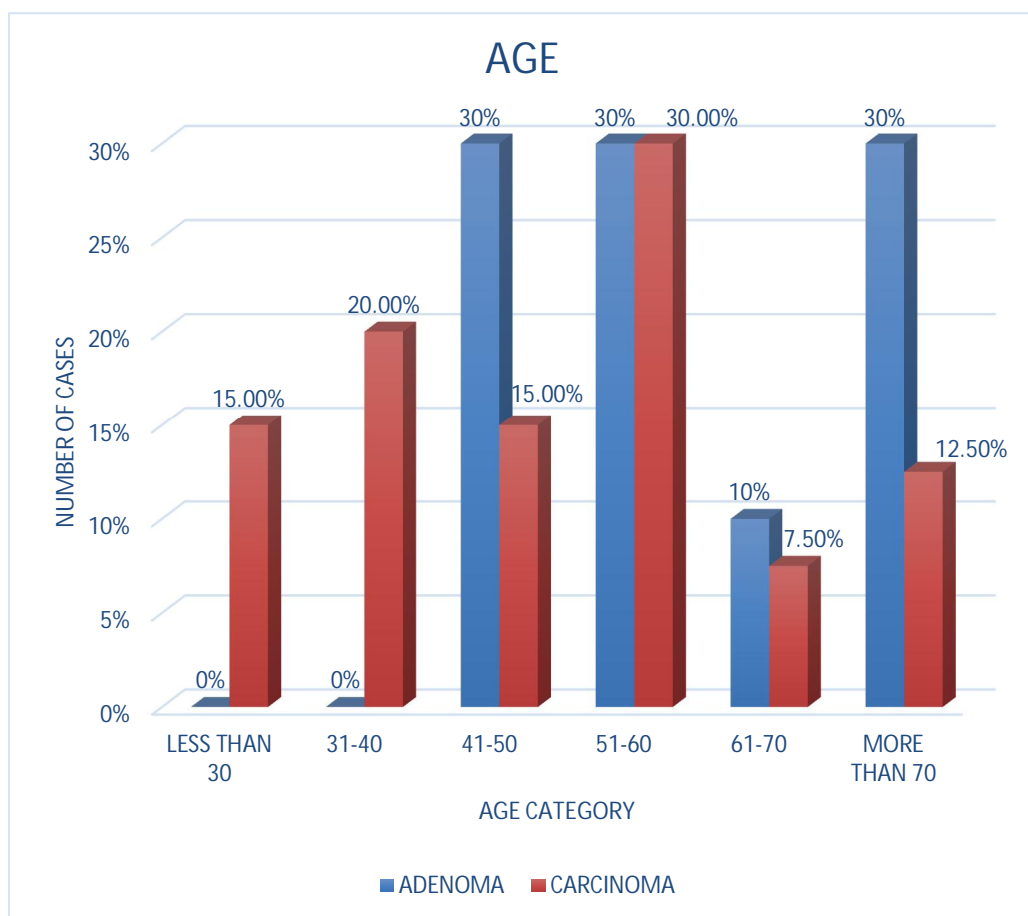

## SEX

**Table 2: Gender wise distribution of colorectal adenoma and carcinoma**

In this study the incidence of colorectal adenoma showed female preponderance, colorectal carcinoma showed male preponderance.

Sex	Type of lesion			
	Adenoma		Carcinoma	
	no of cases	%	no of cases	%
male	3	30%	25	62.5%
female	7	70%	15	37.5%
Total	10	100%	40	100%

Pearson chi square = 3.429 , P value -0.064

**Chart 2: Sex wise distribution of colorectal adenoma and carcinoma**





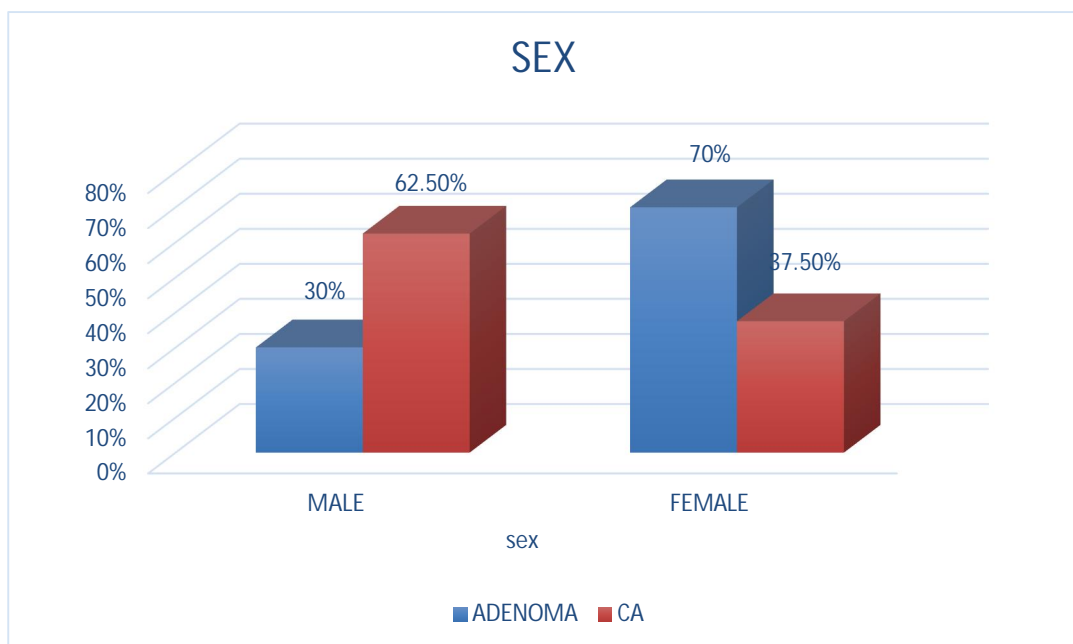

### Site wise distribution of adenoma and carcinoma

In this study both the colorectal adenoma and carcinoma showed left sided preponderance.

LOCATION	type of lesion			
	Adenoma		Carcinoma	
	no of cases	%	no of cases	%
RIGHT	3	30%	15	38%
LEFT	7	70%	25	63%
TOTAL	10	100%	40	100%

Pearson chi square = 0.195,P value -0.659

**Chart 3 site wise distribution of adenoma and carcinoma**



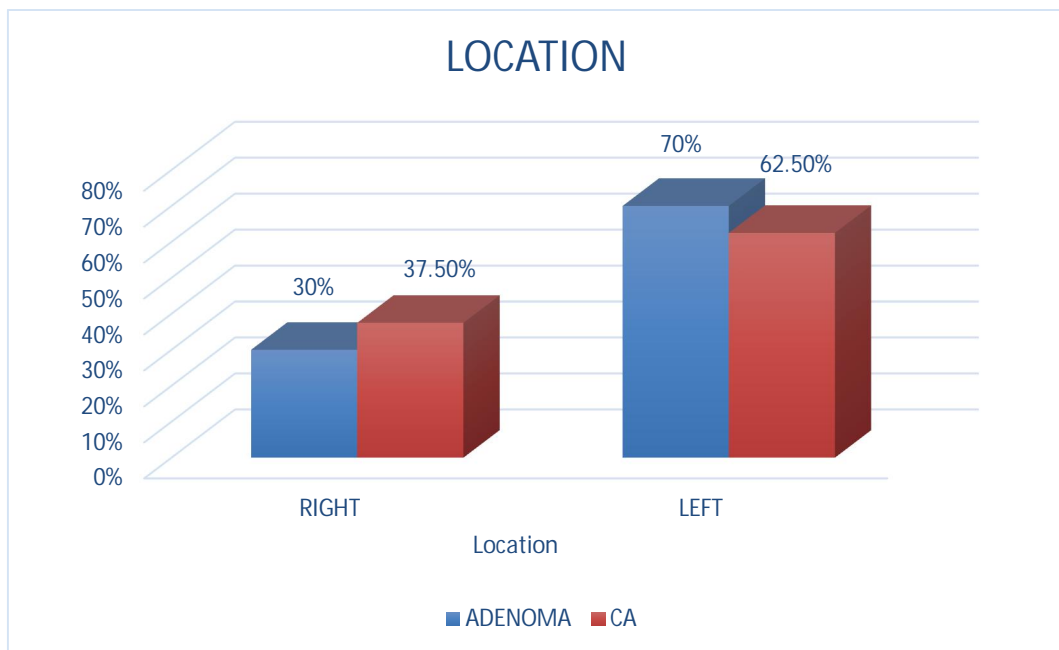

### **Distribution of colorectal adenoma and carcinoma based on gross appearance**

Out of 10 cases of adenoma 6 cases presented as ulcer proliferative growth ,1 as circumferential growth and 3 as polypoidal growth.

Out of 40 cases of carcinoma 28 cases presented as ulceroproliferative growth ,5 as ulcerative growth,3 as ulcer nodular growth,1 as circumferential growth ,1 as stricture and 2 as polypoidal mass.

**Table 4:**

<b>Gross</b>	<b>Gross</b>			
	<b>Adenoma</b>		<b>Carcinoma</b>	
	<b>no of cases</b>	<b>%</b>	<b>no of cases</b>	<b>%</b>
ULCERPROLIF	6	60%	28	70%
ULCERATIVE	0	0%	5	13%
ULCERONODULAR	0	0%	3	8%
CIRCUMFERENTIAL	10	10%	1	3%
STRICTURAL	0	0%	1	3%
POLYPOIDAL	30	30%	2	5%
TOTAL	100	100%	40	100%

Pearson chi square – 8.493,P value – 0.131

**Chart 4: Distribution of cases based on gross appearance**

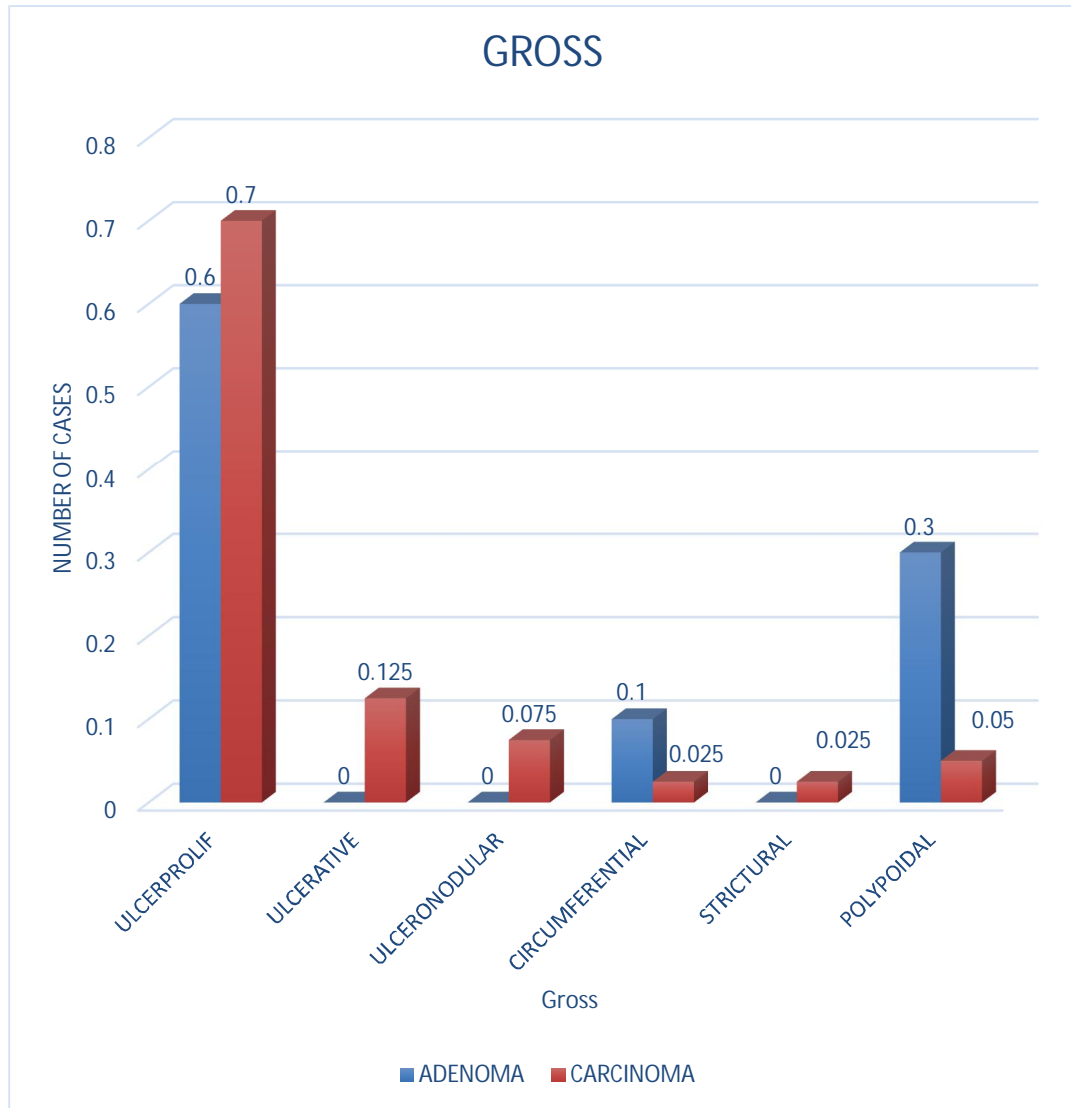

### Distribution of cases based on histopathological subtypes.

Among 50 cases 10 cases were adenoma ,34 where are infiltrating adenocarcinoma ,1 case with infiltrating adenocarcinoma with mucinous differentiation and 5 cases were mucinous carcinoma.

**Table 5:**

HPE	type of lesion			
	Adenoma		Carcinoma	
	no of cases	%	no of cases	%
ADENOMA	10	100%	0	0%
INFILT ADENO-CARCINOMA	0	0%	34	85%
INFLIT CA WITH MUCINOUS	0	0%	1	3%
MUCINOUS ADE-NOCARCINOMA	0	0%	5	13%
TOTAL	10	100%	40	100%

Pearson chi square = 50.000 ,p value – < 0.01

**Chart 5: Distribution of cases based on their histology**

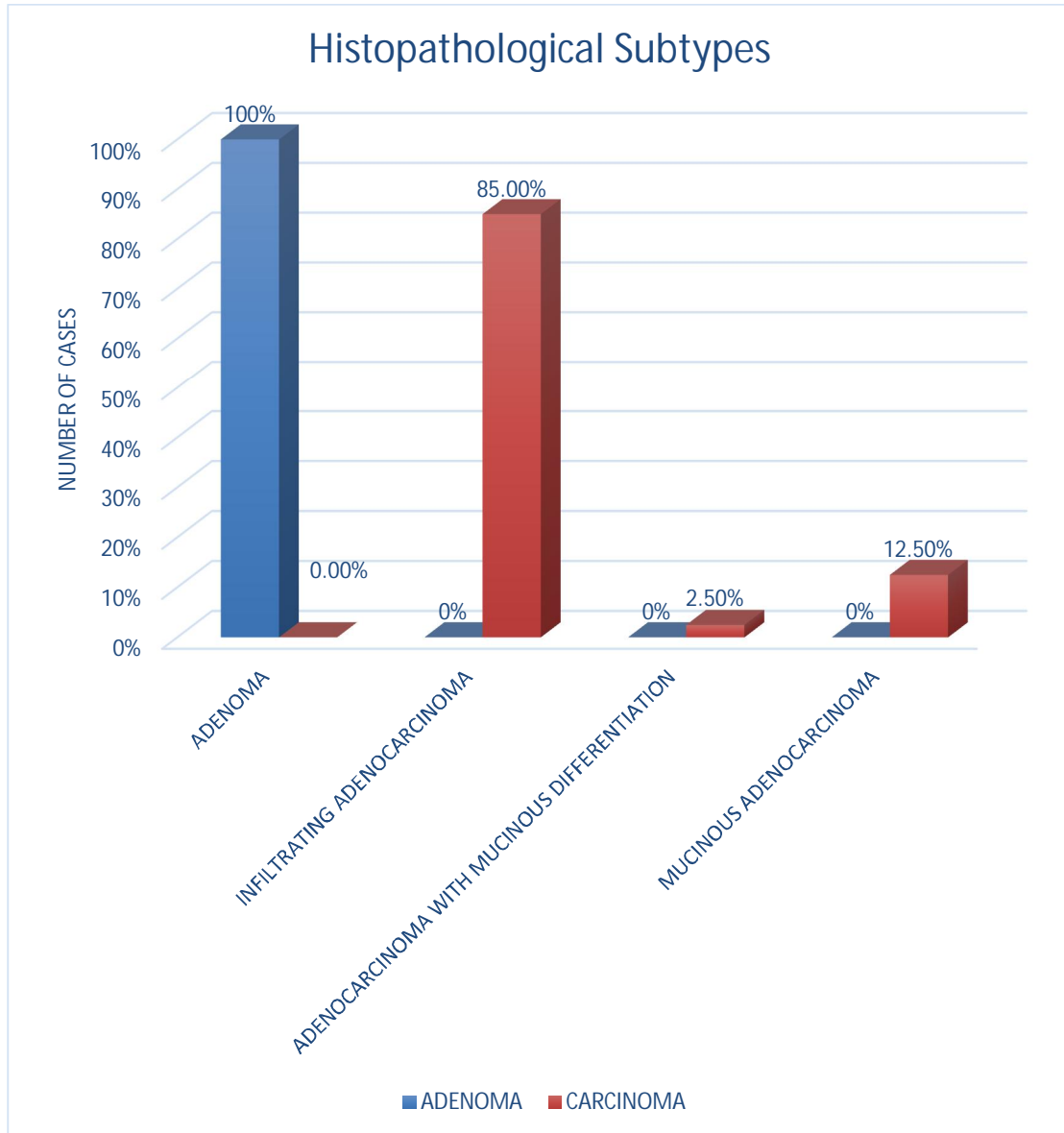

### Distribution of cases based on grades

In this study 10 cases of adenoma were graded as grade 0 out of 40 cases of carcinoma 27 cases were well differentiated ,11 cases were moderately differentiated,2 cases were poorly differentiated.

**Table 6:**

GRADE	type of lesion			
	Adenoma		Carcinoma	
	no of cases	%	no of cases	%
0	10	100%	0	0%
WELL DIFF	0	0%	27	67.5%
MODERA DIFF	0	0%	11	27.5%
POORLY DIFF	0	0%	2	5%
TOTAL	10	100%	40	100%

Pearson chi square =50.000 ,p value – < 0.01

**Chart 6: Distribution of cases based on the grade of the lesion**

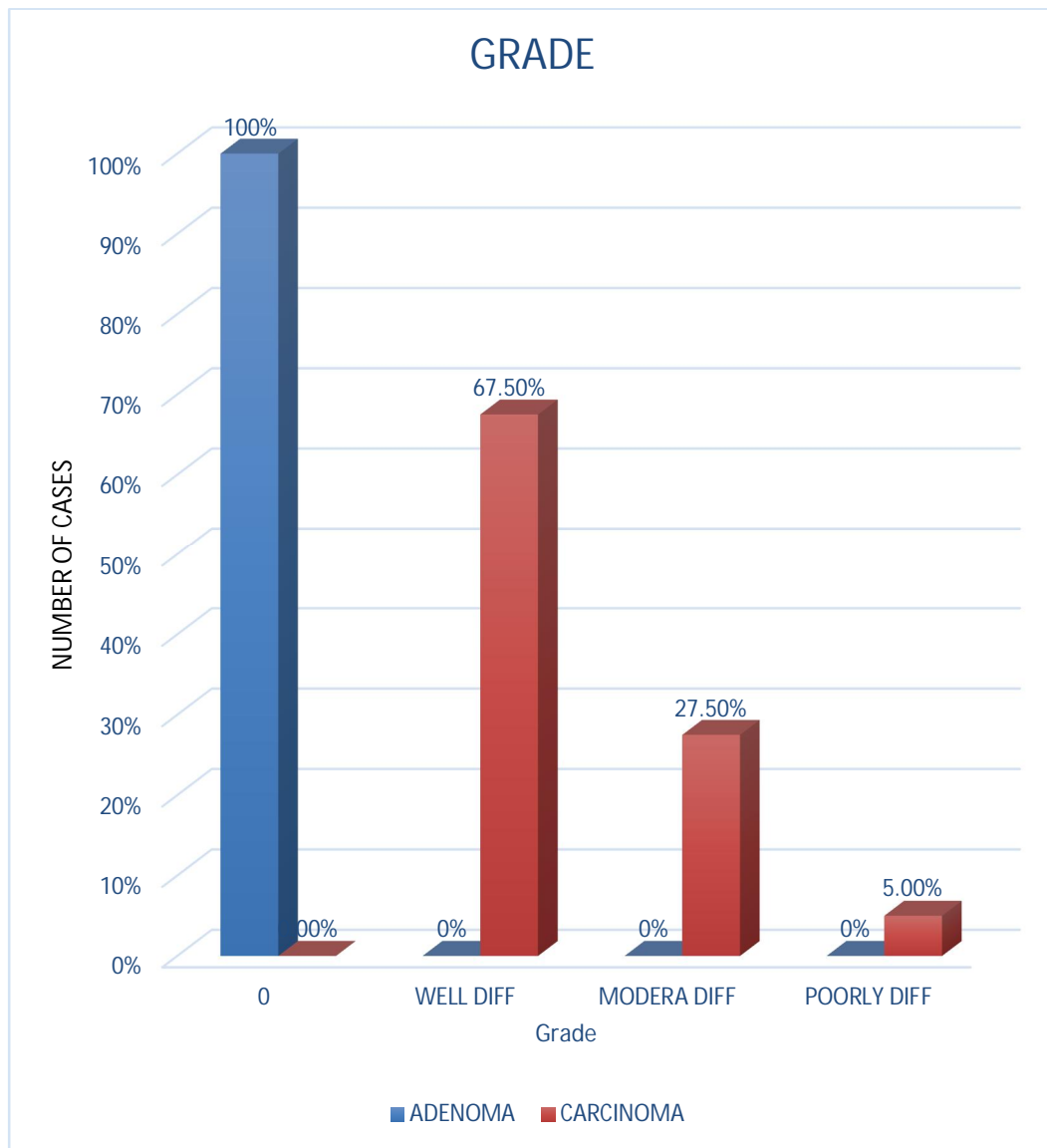

### Stage wise distribution of cases

Out of 50 cases ,10 cases of adenoma were taken as stage 0.Outof 40 cases of carcinoma ,according to AJCC staging, 1 case was in stage IIA,5 cases were in stage IIB , 4 cases were in IIC ,15 cases were in stage IIIA, 9 cases were in IIIB, 6 cases were in stage IIIC

**Table 7:**

STAGE	type of lesion			
	Adenoma		Carcinoma	
	no of cases	%	no of cases	%
0	10	100%	0	0%
IIA	0	0%	1	3%
IIB	0	0%	5	13%
IIC	0	0%	4	10%
IIIA	0	0%	15	38%
IIIB	0	0%	9	23%
IIIC	0	0%	6	15%
TOTAL	100	100%	40	100%

Pearson chi square = 50.00,P value <0.01



**Chart 7: Stage wise distribution of cases**

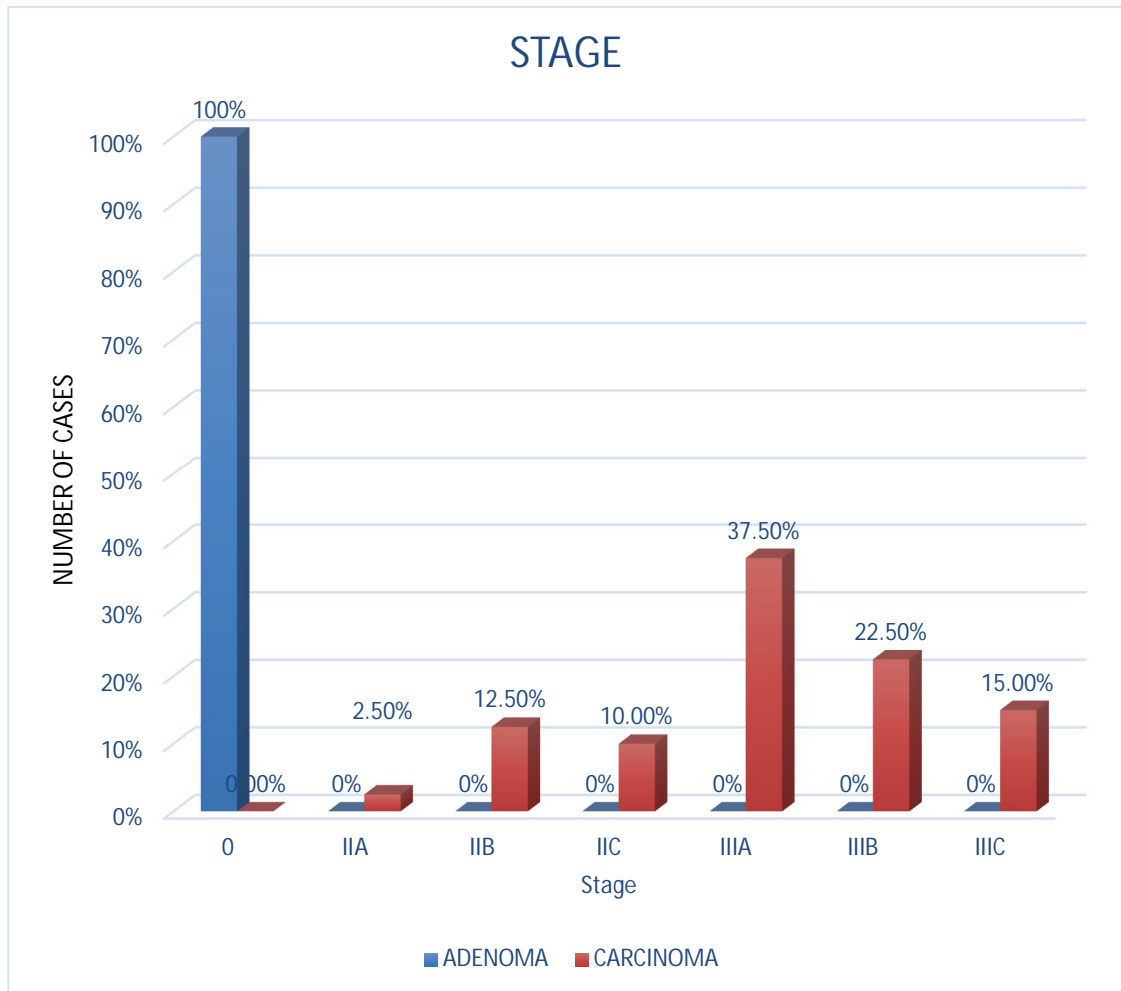

### Lymphocytic infiltration among the cases

No lymphocytic infiltration is seen in 10 cases of adenoma. In colorectal carcinoma out of 40 cases 4 cases showed lymphocytic infiltration.

**Table 8:**

LCI	type of lesion			
	Adenoma		Carcinoma	
	no of cases	%	no of cases	%
YES	0	0%	4	10%
NO	10	100%	36	90%
TOTAL	10	100%	40	100%

Pearson chi square = 1.087, P value – 0.297

**Chart 8: lymphocytic infiltration among the cases**

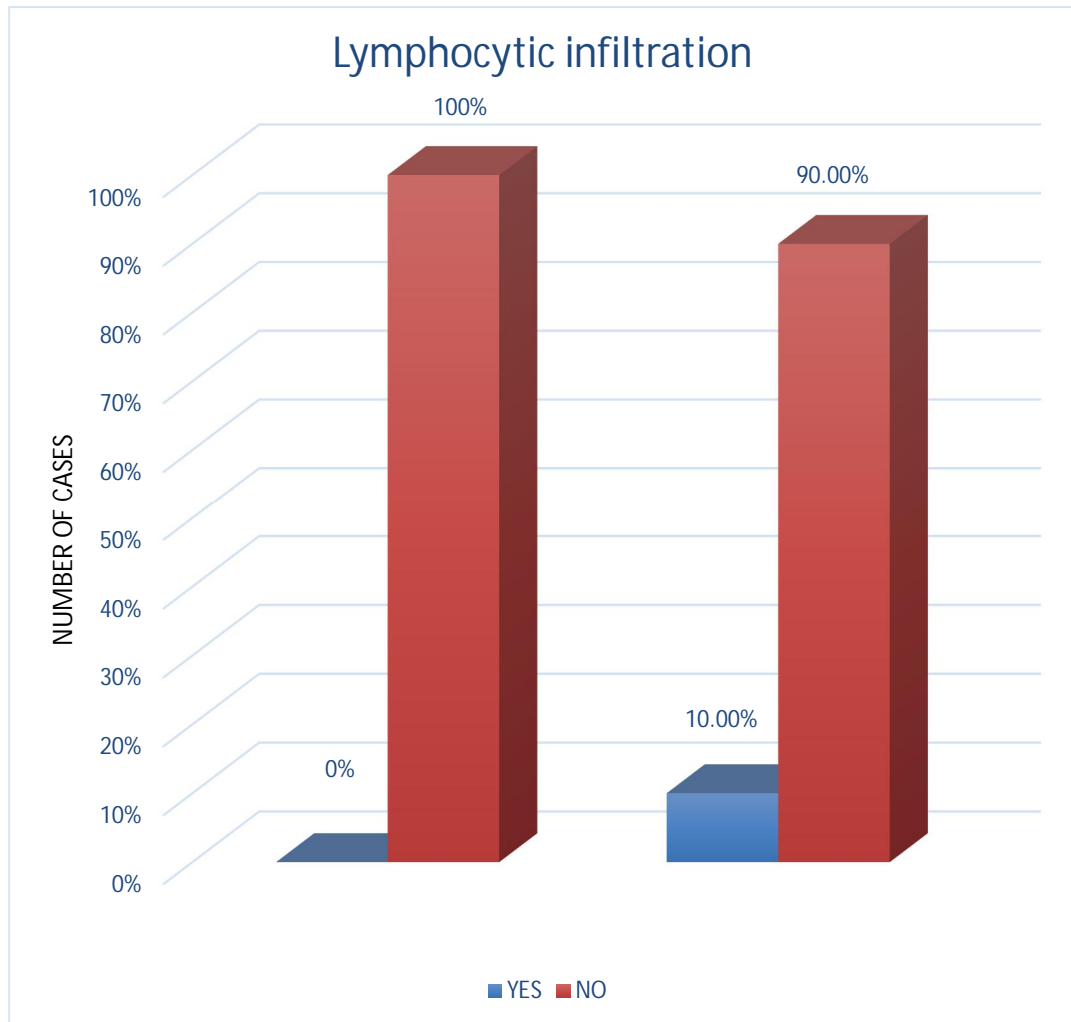

### Lymph node metastasis among the cases

No lymphnode metastasis were seen in 10 cases of adenoma. Out of 40 cases of carcinoma ,15 cases were positive for lymph node metastasis and 25 cases were negative for lymphnode metastasis.

**Table 9:**

LN METS	type of lesion			
	Adenoma		Carcinoma	
	no of cases	%	no of cases	%
YES	0	0%	15	37.5%
NO	10	100%	25	62.5%
TOTAL	10	100%	40	100%

Pearson chi square =5.357, P value 0.02

**Chart 9: Lymph node metastasis distribution among cases**

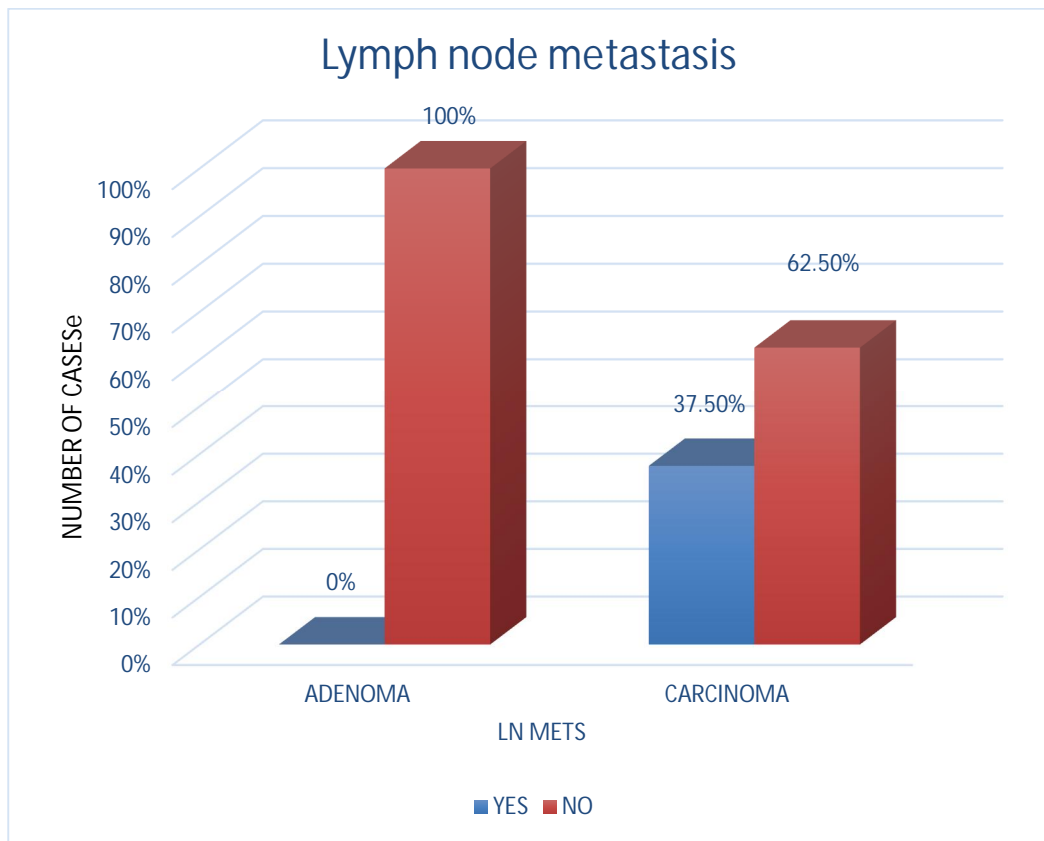

### Lympho vascular invasion among the cases

Out of 10 cases of adenoma no case showed lymphovascular invasion out of 40 cases of carcinoma 15 cases showed lymphovascular invasion.

**Table 10:**

LVI	type of lesion			
	Adenoma		Carcinoma	
	no of cases	%	no of cases	%
YES	0	0%	15	37.5%
NO	10	100%	25	62.5%
TOTAL	10	100%	40	100%

Pearson chi value = 5.357,P value 0.021

**Chart 10 : Lymphovascular invasion among the cases**



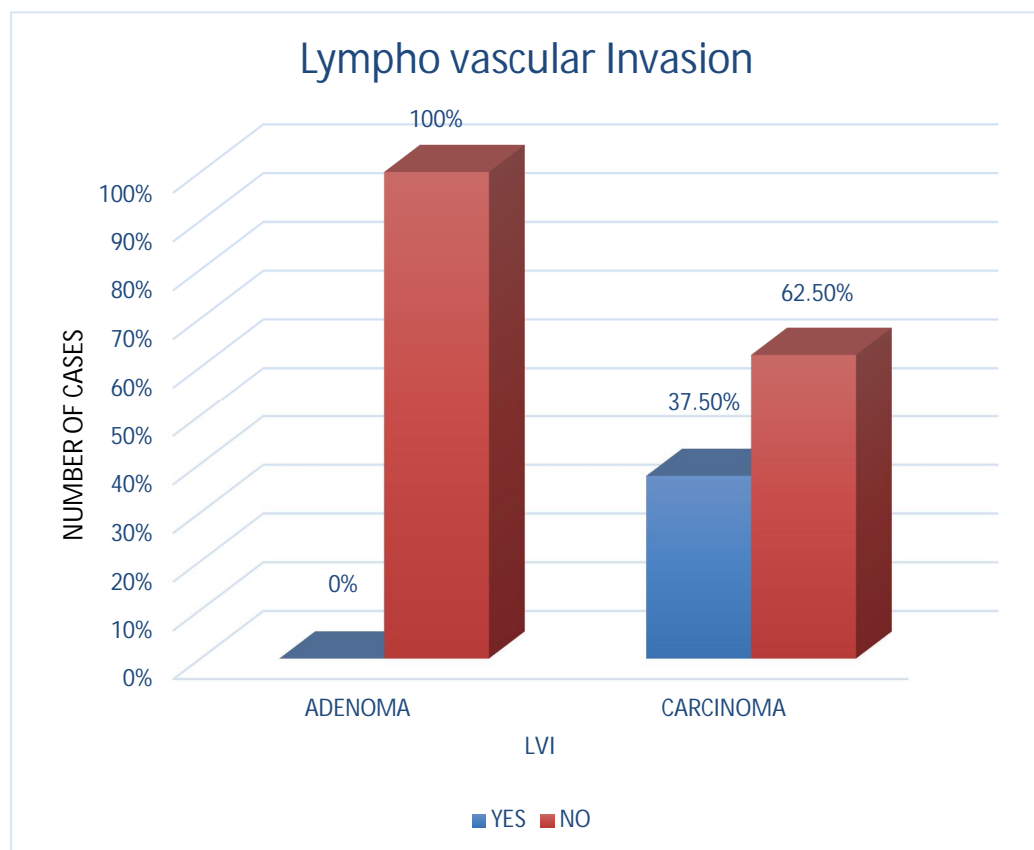

### Results of immunohistochemical analysis

Out of 50 cases ,10 cases were adenoma and 40 cases were carcinoma. Positivity is graded based on their intensity separately for membrane, cytoplasmic and nucleus.

0 – negative

1+ circumferential membrane pattern was incomplete

2+ circumferential staining with weak /intermediate intensity

3+ complete strong circumferential positivity

0,1+ were taken as negative ,2+ and 3+ were taken as positive.

### Membranous expression of beta catenin among adenomas and carcinomas

Out of 10 cases of adenoma ,8 cases showed negative for membranous expression and 2 cases showed membranous positivity. Out of 40 cases of carcinoma 2 cases showed negative for membranous expression and 38 cases showed membranous positivity.

**Table 11:**

Membranous expression of beta catenin	type of lesion			
	Adenoma		Carcinoma	
	no of cases	%	no of cases	%
NEGATIVE	8	80%	2	5%
POSITIVE	2	20%	38	95%
TOTAL	10	100%	40	100%

Pearson chi square = 28.125, p value < 0.01

**Chart 11 : Membranous expression of betacatenin among cases.**





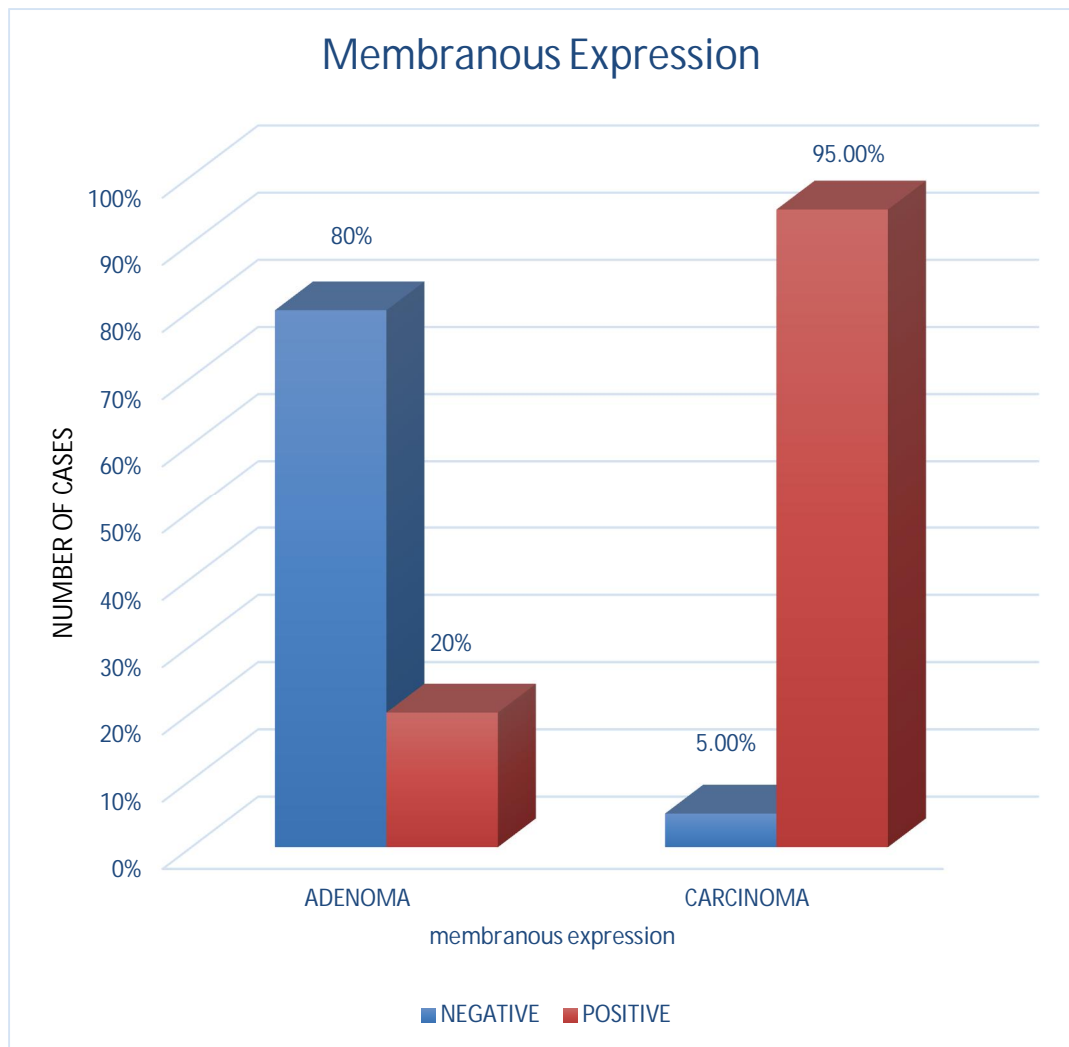

**Distribution of cytoplasmic beta catein expression among adenoma and carcinoma cases**

Out of 10 cases of adenoma ,9 showed cytoplasmic negativity ,1 case showed cytoplasmic positivity.Out of 40 cases of carcinoma ,15showed cytoplasmic negativity and 25 cases showed cytoplasmic positivity.

**Table 12:**

Cytoplasmic expression	type of lesion			
	Adenoma		Carcinoma	
	no of cases	%	no of cases	%
NEGATIVE	9	90%	15	37.5%
POSITIVE	1	10%	25	62.5%
TOTAL	10	100%	40	100%

Pearson chi square – 8.834,P value – 0.003

**Chart 12: cytoplasmic expression of betacatenin among the cases**

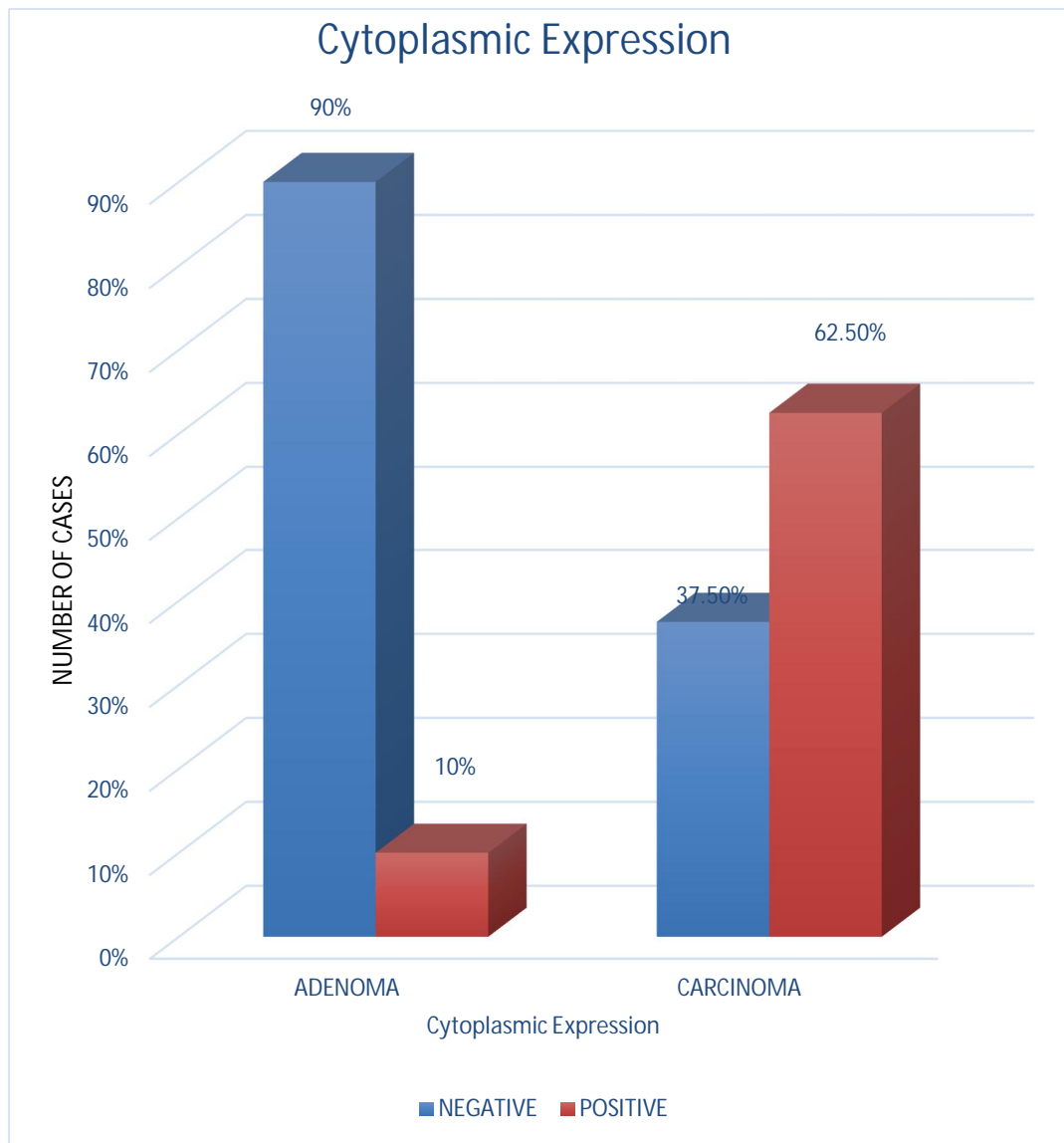

**Distribution of nuclear beta catenin expression among adenoma and carcinoma cases.**

Out of 10 cases of adenoma studied, no case showed nuclear positivity.

Out of 40 cases of carcinoma 3 cases showed nuclear positivity.

**Table 13:**

<b>Nuclear expression of beta-catenin</b>	<b>type of lesion</b>			
	<b>Adenoma</b>		<b>Carcinoma</b>	
	<b>no of cases</b>	<b>%</b>	<b>no of cases</b>	<b>%</b>
No	10	100%	37	92.5%
Yes	0	0%	3	7.5%
TOTAL	10	100%	40	100%

Pearson chi square = 0.798, p value – 0.372

**Chart 13: Nuclear expression of betacatenin among the cases**

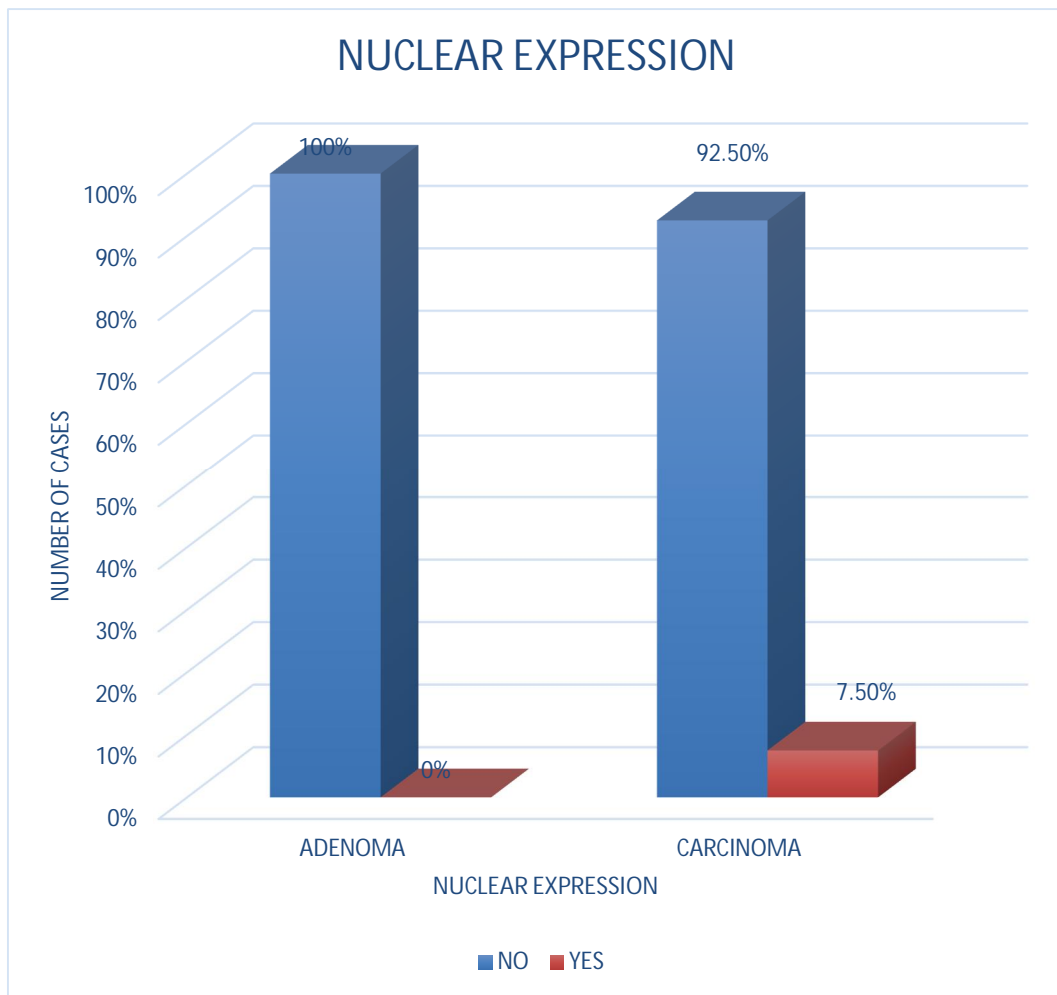

## DISCUSSION

Globally colorectal cancer is a major public health problem. It is the fourth most among the top ten in men and women.

Survival is mainly dependent on the stage of the disease at the time of diagnosis, with a better 5 years survival for the patients diagnosed at the localized stage.

In this study 10 cases of adenoma and 40 cases of carcinoma are taken and is correlated with various clinicopathological parameters.

### **Comparison of age group of occurrences with other studies,**

In this study colorectal adenoma is equally distributed in the age group of 41 –50years,51-60 years and more than 70 years.

**Douglas A Corley et al** <sup>147</sup> conducted a study in 2013 which showed that the estimated risk of adenoma doubled from age 50-54 years to 70-74years, reaching peak at 70-74years.

**Takako Eguchi Nakajima et al** <sup>151</sup> conducted a study in 2010, showed that the mean age of occurrence of colorectal adenoma is 66.8years.

In this study the highest incidence of colorectal carcinoma is distributed in the age group of 51 to 60 years.

**Troisi et al<sup>152</sup>** conducted a study in 223 colorectal carcinoma patients and found that the mean age at diagnosis is 60 years .

**Robin P Burshey et al<sup>153</sup>** conducted a study in 168 colorectal carcinoma patients and conducted that the median age at diagnosis was 72 years.

**Chu Kc et al<sup>154</sup> and Gendi et al<sup>155</sup>** conducted studies in 108 and 159 colorectal carcinoma patients and found that the median age of diagnosis was 58 and 55years.

#### **Comparison of location of adenoma and carcinoma with other studies.**

In this study both adenoma and carcinoma showed left sided preponderance. Study by **Takako Eguchi Nakajima et al<sup>156</sup>** in the year 2010, showed left sided preponderance for adenoma and carcinoma.

In study conducted by **Kazem et al<sup>157</sup>** and **Scott et al<sup>158</sup>**, left sided tumors constituted about 56.7%, 69.2% and right sided constituted about 43% and 30.8% respectively.

### Comparison of histological subtype of colorectal carcinoma with another study

Histological type	Kazem et al	Current study
Infiltrating adenocarcinoma	<b>86.7%</b>	<b>85%</b>
Mucinous adenocarcinoma	<b>10%</b>	<b>12.5%</b>
Infiltrating adenocarcinoma with mucinous differentiation	-	<b>2.5%</b>

In the study conducted by **Kazem et al** in 323 colorectal carcinoma ,the most common microscopic subtype was infiltrating adenocarcinoma which constituted about 86.7% followed by mucinous carcinoma which was about 10%.

The main histological subtype of colorectal carcinoma in the current study is infiltrating adenocarcinoma which is in concurrence with the study of **Kazem et al**.

### Comparison of expression of beta catenin in colorectal adenoma and carcinoma with other studies.

Complete membrane positivity is seen in 20% of adenoma and 95% of carcinoma.In the study conducted by **M.Kobayashi et al**<sup>159</sup> in 75 patients showed all cases of adenoma showed preserved type of cell membrane immune

staining pattern and reduced expression in colorectal carcinoma. In the current study cytoplasmic positivity is seen in 10% of adenoma and 62.5% of carcinoma. In the study conducted by **M.Kobayashi et al** in 75 patients showed cytoplasmic staining intensity is higher in adenoma than carcinoma.

In the current study no case of adenoma showed positivity for nuclear beta catenin, whereas 3 out of 40 cases showed nuclear positivity. In this study conducted by **M.Kobayashi et al** in 75 patients showed no case of adenoma showed diffuse nuclear positivity. 4% of intramucosal and 17% of invasive cancers showed nuclear positivity.



## SUMMARY

50 colectomy specimens from the year 2016-2018 were taken. Out of which 10 were adenomas and 40 were carcinomas. The mean age of occurrence of colorectal adenoma is 57.7 years

Colorectal carcinoma is 48.8 years. Youngest age of occurrence of colorectal adenoma is 42years, colorectal carcinoma is 18years.Oldest age of presentation of colorectal adenoma is 80 years and colorectal carcinoma is 73 years.

There is female preponderance in adenoma and male preponderance in carcinoma. There is left sided preponderance in both adenoma and carcinoma.70% of adenomas and 62.5 % of carcinomas are left sided. Commonest gross appearance is ulceroproliferative growth in adenomas and Carcinomas.

Most common histological subtype is infiltrating adenocarcinoma, which constitutes 85%among the carcinomas.Commonest grade is well differentiated, which constitutes 67.5% of all carcinomas.

37% of cases belong to AJCC classification stage IIIa.10% of carcinomas showed lymphocytic infiltration.Resected margins are free in all 50 cases.15 cases ie 37.5% of cases showed lymph node metastasis.

37.5% of cases showed lymphovascular invasion. Statically significant association P value less than 0.05 is present in membranous and cytoplasmic expression of adenoma and carcinoma. 20% of adenoma and 95% of carcinomas showed membranous positivity. 10% of adenoma and 62.5% of carcinoma showed cytoplasmic positivity. There is no significant association in nuclear expression of beta catenin between adenoma and carcinoma.

## CONCLUSION

Among 50 cases studied at kilpauk medical college from 2016 -2018, mean age of presentation in colorectal adenoma is 57.7 years and colorectal carcinoma is 48.8 years . Colorectal adenoma showed female preponderance, colorectal carcinoma showed male preponderance. Both adenoma and carcinoma showed left sided preponderance. Well differentiated Infiltrating adenocarcinoma being the predominant histopathological subtype. Immunohistochemical analysis was performed to assess the expression of beta catenin in colorectal adenoma and carcinoma Significant association is present in membranous and cytoplasmic expression of beta catenin, which is higher in carcinoma when compared with adenoma. Out of 50 cases only 3 cases of carcinoma showed nuclear positivity. **This study throws light on the need for targeted therapy against beta catenin which is overexpressed in carcinomas compared with adenoma. Nuclear expression of beta catenin has an impact on prognostic features such as invasiveness and metastatic potential. Beta catenin is an important oncoprotein in colorectal carcinoma and its nuclear expression has definitive value as a prognostic factors such as invasiveness and metastatic potential .**

**FIG 9 : COLORECTAL CARCINOMA – GROSS**

**Fig 10 : COLORECTAL ADENOCARCINOMA**

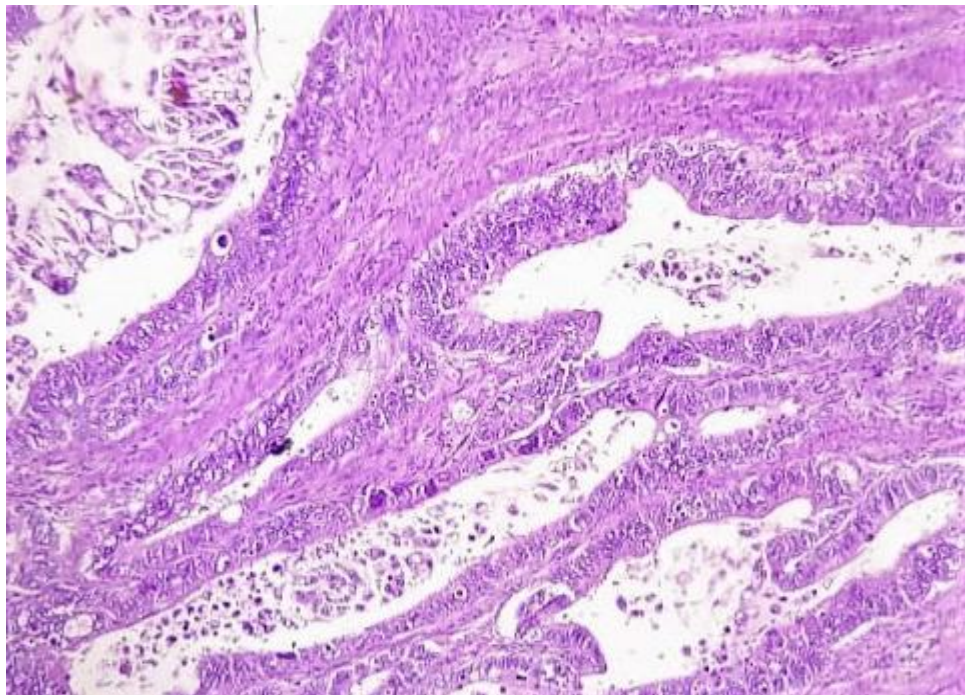

**Fig 11 : TUBULOVILLOUS ADENOMA**

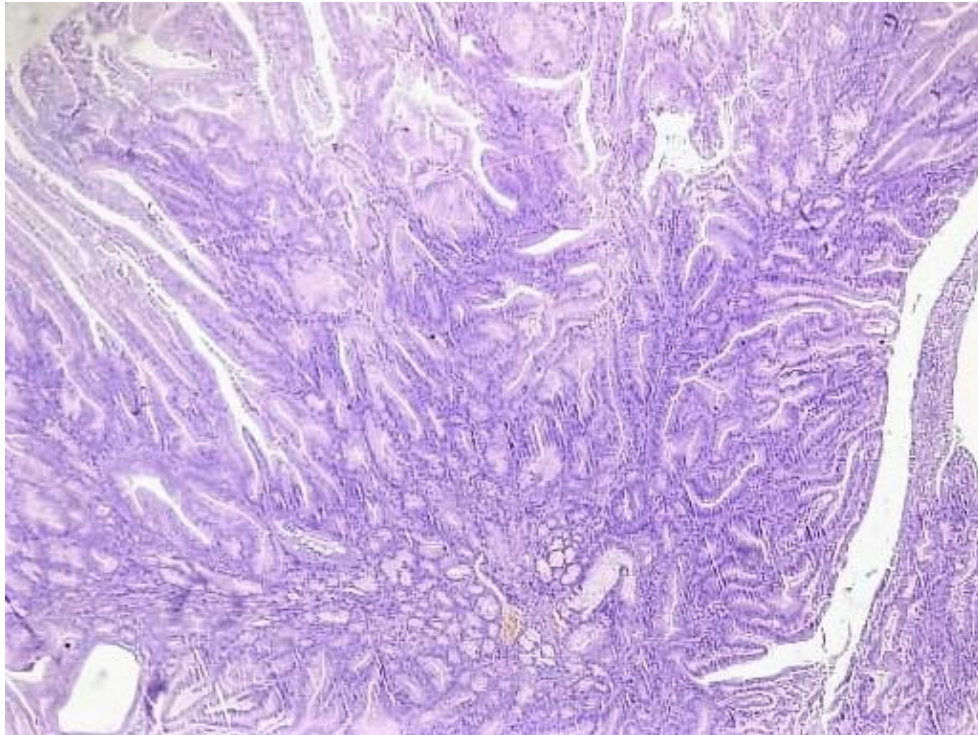

**Fig 12 :BETACATENIN IN NORMAL INTESTINAL MUCOSA**

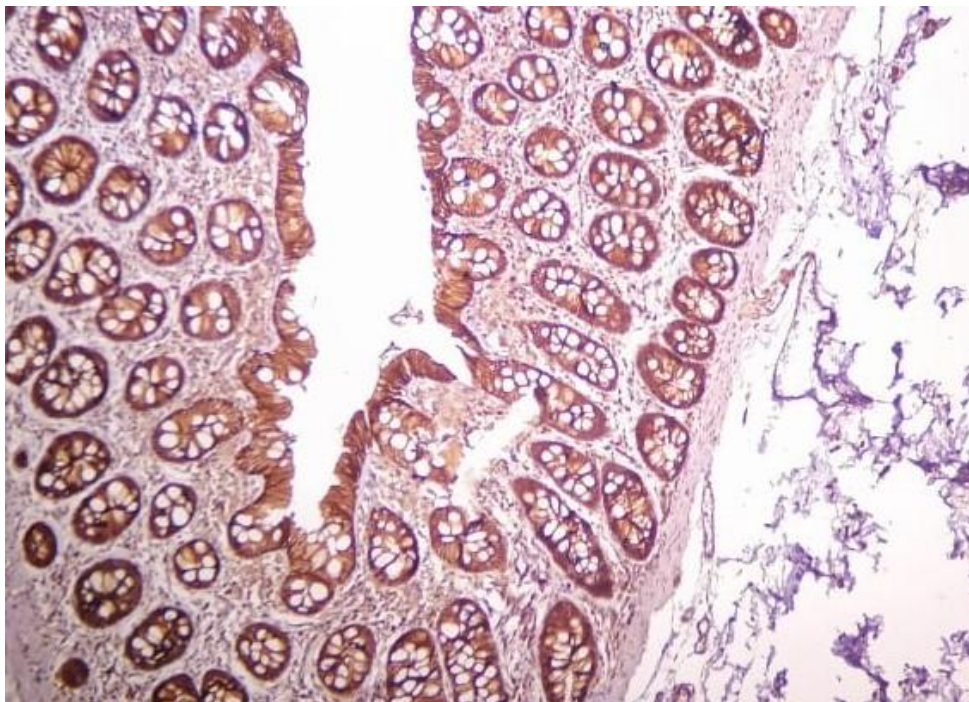

**Fig 13 : BETACATENIN IN ADENOMA**



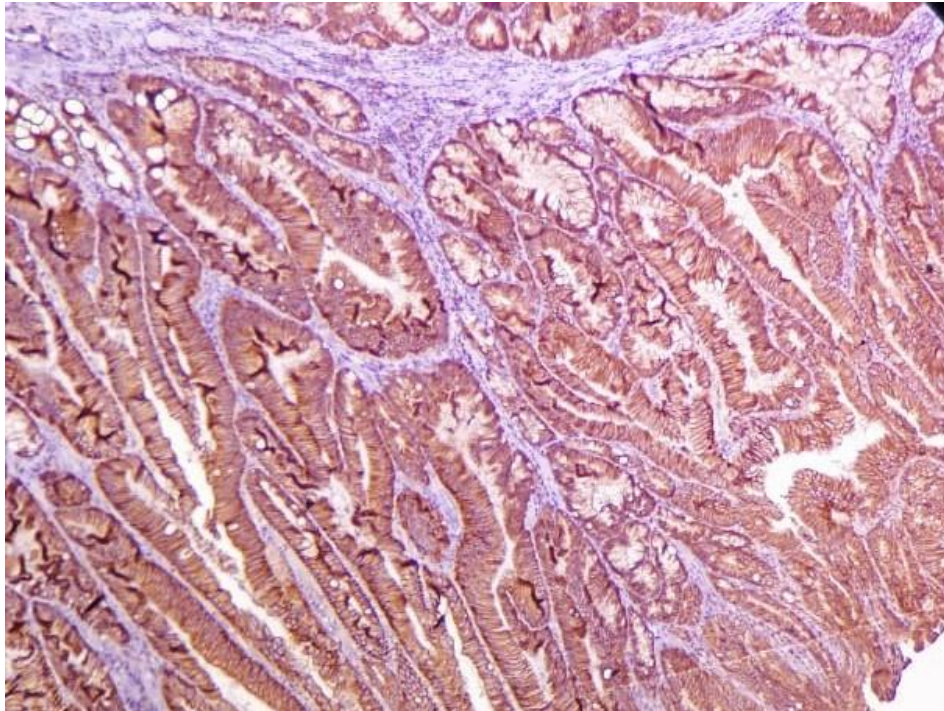

**Fig 14 :BETACATENIN IN COLORECTAL CARCINOMA-  
MEMBRANOUS EXPRESSION**



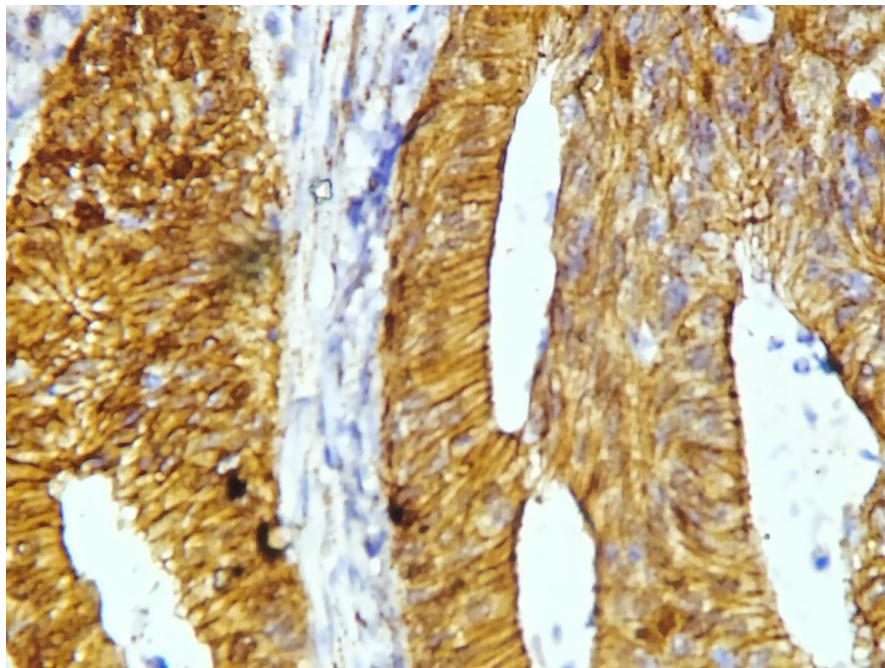

**Fig 15 : NUCLEAR BETACATENIN EXPRESSION**



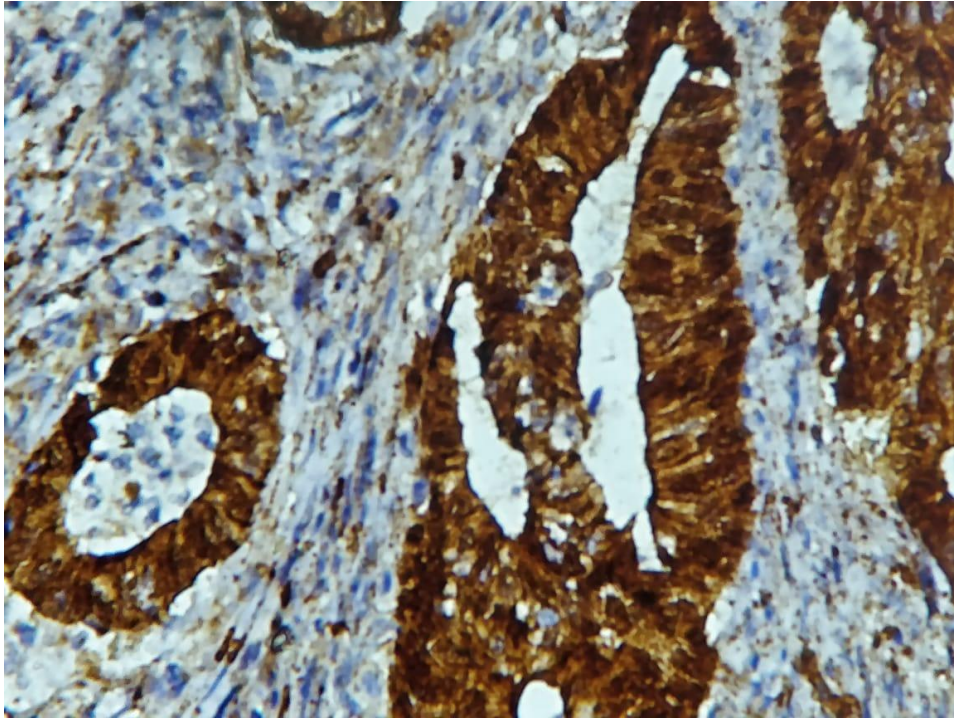

# **BIBLIOGRAPHY**

1. Center MM, Smith RA, et al. Worldwide variations in colorectal cancer. *CACancer J Clin* 2009;59:366-378
2. Boyle P, Smans M, et al. Descriptive epidemiology of colorectal cancer. *Int J Cancer* 1985;36:9-18
3. GLOBOCAN 2012: Estimated cancer incidence, mortality and prevalence worldwide 2013.
4. Silberg DG, Sullivan J, et al. Genetic alterations in adenoma-carcinoma sequence. *Cancer* 1992;70:1727-1731
5. Targeting betacatenin /APC pathway ,a normal mechanism to explain cyclooxygenase 2 independent anticarcinogenic effect of celecoxib in human coloncarcinoma.FASEB Journal express article 10.June 9 .2000.
6. WHO Cancer incidence in five continents. Lyon: The WHO and the International Agency for cancer research;2002.
6. WHO Cancer incidence in five continents. Lyon: The WHO and the International Agency for cancer research; 2002.
7. Boyle P, Langman JS. ABC of colorectal cancer: Epidemiology *BMJ* 2000;321 (7264):800-805
8. Ferlay J, Bray F, et al. GLOBOCAN 2000:Cancer incidence, mortality and prevalence worldwide, version 1.0. IARC Cancer Base No.5 Lyon: IARC,2001



9. Jonout V, Kollarova H. Epidemiology of colorectal cancer. Biomed Pap Med Fac Univ Palacku Olomouc Czech Repub, 2001;145: 5-10
10. Parkin DM, Whelan S, et al. Cancer incidence in five continents, vol VII Lyon: IARC, 1997;143
11. Wilmink A BM. Overview of the epidemiology of colorectal cancer. Dis Colon Rectum 1997;40(4): 483-493
12. Peipens LA,Sandler RS. Epidemiology of colorectal adenomas. Epidemiol Rev 1994;16:273-297
13. Vogelstein B, Fearon ER, et al. Genetic alteration during colorectal tumor development. N Engl J Med 1988;319:525-533
14. NRCP(2013). Three year report of the population based cancer registries-2009-2011. National Cancer Registry Programme, Indian Council of Medical Research,2013
15. Jemal A,Siegel R, et al. 'Cancer statistics'. CA Cancer J Clin 60(5) (2010):277-300
16. Jenn al A, Clegg LX, et al. Annual report to the nation on the status of cancer 1975-2001,with a special feature regarding cancer survival. Cancer 2004;101(1)3-27
17. Ries L AG, Melbert D et al. SEER Cancer statistics review,1975-2005 Bethesda,MD:2008
18. Burt RW, Di Sario JA,et al. 'Genetics of colon cancer: Impact of inheritance on colon cancer risk.' Annu Rev Med 46(1995):371-379

19. Vobecky J, Leduc C, Devroede G. Sex differences in the changing anatomic distribution of colorectal carcinoma. *Cancer*, 1984; 54: 3065.
20. Riedell RH, Goldman H et al. Dysplasia in Inflammatory bowel disease: Standardised classification with provisional clinical applications. *Hum Ptho* 14: 931-968.
21. Ekbom A, Helmick C, et al. “Ulcerative colitis and colorectal cancer”. *N Engl J Med* 323(18)(1990):1228-1233
22. Collins MG, Jeo E ,et al. “Screening for colorectal cancer and advanced colorectal neoplasia in kidney transplant recipients” *BMJ* 345(2012).e4657
23. Giovannucci E. “Insulin and colon cancer”. *Cancer Causes Control* 6(2)(1995):164-179
24. Yuhara H, Steinmaus C, et al. “Is Diabetes Mellitus an important risk factor for colorectal cancer?”. *Am J Gastroenterol* 106(11)(2011):1911-1921
25. Tsunoda A, Ohta H(1997). Colorectal cancer after pelvic irradiation: Case reports. *Anticancer Res* 17/1 B: 729-732
26. Kimura Y, Kono S, et al. “Meat, fish and fat intake in relation to risk of colorectal cancer. *Cancer Sci* 98(4)(2007):590-597
27. Novat T, Bingham S, et al. “Meat, fish and colorectal cancer risk”. *J Natl Cancer Inst* 97(12) (2005):906-916

28. English DR, MacInnis RJ, et al. "Red meat, chicken, fish consumption and colorectal cancer". *Cancer Epidemiol Biomarkers Prev* 13(9)2004:1509-1514
29. Cho E, Lee JE et al. "Alcohol consumption and the risk of colorectal cancer". *Am J Clin Nutr* 95(2)(2012):413-419
30. Levin B: Nutrition and colorectal cancer. *Cancer* 1992;70:1723-1726
31. Mendeloff AI: Dietary fibres and colorectal cancer. Beek JE, ed, Philadelphia;1979
32. Harris DJ, Atkinson G ,et al. " Lifestyle factors and colorectal cancer risk". *Colorectal Dis* 11(7)(2009):689-701
33. Ji B-T, Dai Q et al. " Cigarette, alcohol consumption and risk of colorectal cancer". *Eur J Cancer* 11(3)(2002):237-244
34. Boyle P, Langman JS. ABC of colorectal cancer: Epidemiology. *BMJ* 2000;321(7264):805–808
35. Giovannucci E: Epidemiologic studies of folate and colorectal neoplasia: A review. *J Nutr* 2002; 132(8 Suppl):2350s-2355s
36. Sostres C, Gargallo CJ, Lanas A. Aspirin, cyclooxygenase inhibition and colorectal cancer. *World J Gastrointest Pharmacol Ther* 2014; 5(1): 40-49
37. Brown SL, et al: Myd88-dependent positioning of Ptgs2-expressing stromal cells maintains colonic epithelial proliferation during injury. *J Clin Invest* 2007; 117:258.

38. Araki K, Furuya Y, et al. Comparison of mucosal vasculature between proximal and distal human colon. *J Electron Micro Sc* (Tokyo) 1996;45:202-206
39. Skinner SA, O'Brien PE. The microvascular structure of normal colon in human and rats. *J Surg Res* 1996;61:482-490
40. Arai T, Kino I. Morphometric and cell kinetic studies of normal colorectal mucosa. *Acta Pathol Jpn* 1989;39:725-730
41. Shamsuddin AM, Trump BF, et al. Human large intestinal epithelium: light microscopy, histochemistry, ultrastructure. *Human Pathol* 1982;13:790-803
42. Nomura AMY, Kolonel LN, et al. Trends in the anatomical distribution of colorectal cancer in Hawaii;1968-1978. *Dig Dis Sci*, 1979;26:1116
43. Vobecky J, Ledu C, et al. Sex differences in the anatomical distribution of colorectal cancer. *Cancer*, 1984,54:3065
44. Castleman B, Krikstein HI, et al. Do adenomatous polyps become malignant? *N Engl J Med* 1962;267:469-475
45. Ackerman LV: Malignant potential of polypoidal lesions of the large intestine. *Trans Stud Coll Phys Phila* 1964;32:5-14
46. Eide JJ, Schweder T: Clustering of adenomas in the large intestine . *Gut* 1984;25:1262-1267
47. Takayama T, Ohi M, et al. Aberrant Crypt Foci of the colon as precursors of adenoma and carcinoma. *N Engl J Med* 1998;339:1277-1284

48. Di Gregorio C, Losi L, et al. Histology of aberrant crypt foci in the human colon. *Histopathology* 1997;30:328-334
49. Baker SJ, Fearon ER, et al. Chromosome 17 deletion and p 53 mutation in colorectal cancer. *Science* 1989;244:217-222
50. Cho KR, Vogelstein B: Genetic alteration in adenoma-carcinoma sequence. *Cancer* 1992;70:1727-1731
51. Hamilton SR: Molecular genetics of colorectal cancer. *Cancer* 1992;70:1216-1221
52. Mulder JW, Kern SE, et al. Molecular genetic alterations in adenomacarcinoma sequence of the large bowel *Am J Pathol* 1992;141:797-804
53. Bodmer WF, Bailey CJ ,et al. Localisation of the gene for FAP on Chromosome 5. *Nature* 1987;382:614-616
54. Ando H,Miyoshi Y ,et al. Detection of germline mutation in the APC gene by PCR. *Gastroenterology* 1993;104:989-993
55. Ichii S,Takeda S, et al. Detailed analysis of genetic alterations in colorectal tumors from patients with and without FAP. *Oncogene* 1993;8:2399-2405
56. Chaubert P, Costa J, et al. K-ras mutation in neoplastic and non-neoplastic lesions of colon and rectum. *Am J Pathol* 1994;144:767-775
57. Arai N, Mitomi H, et al.Enhanced epithelial cell turnover associated with p53 accumulation leading to colorectal cancer. *Mod Pathol* 1999;12:604-611

58. Nuclear translocation of betacatenin in colorectal carcinoma, British journal 2000,82.
59. Betacatenin expression in primary and metastatic colorectal carcinoma, International Journal of Cancer volume 82
60. Boland CR, Hamilton SR, et al. A National Cancer Institute Workshop on MicroSatellite Instability for detection and familial predisposition for colorectal cancer. Cancer Res 58: 5248-5251
61. Leppert M, Dobbs M ,et al. The gene for FAP maps to long arm of Chromosome 5. Science 1987;238:1411-1413
62. Erbe RW: Current Concepts in genetics of inherited gastrointestinal polyposis syndromes . N Engl J Med 1976;394:1101-1104
63. Levine JS, Abnen DJ: Clinical practice- adenomatous polyps of the colon. N Engl J Med 2006;355:2551-2557
64. Sandler RS, Baron JA, et al. A randomised trial of aspirin to prevent colorectal adenomas in patients with polyposis syndromes. N Engl J Med 2003;348:883-890
65. Gardner EJ: Follow-up study of a group exhibiting dominant inheritance for a syndrome including intestinal polyps, osteomas, fibromas and epidermoid cysts. Am J Hum Genet 1962;14:374-389
66. Watne AL, Carrier J , et al. The diagnosis and management of patients with Gardner syndrome. Surgery 1977;82:327-333
67. Jones IT, Fazio EW, et al. Desmoid tumors in familial polyposis coli. Ann Surg 1986;204:94-97

68. Hamilton SR, Liu B, et al. The molecular basis of Turcot syndrome. *N Engl J Med* 1995;332:839-847
69. Itoh H, Oshato K, et al. Turcot syndrome and FAP associated with brain tumor. Review of literature. *Int J Colorectal Dis* 1993;8:87-94
70. Sachatello CR: Familial polyposis of the colon. A four decade follow-up. *Cancer* 1971;28:581-587
71. Burt RW, Di Sario JA, et al. "Genetics of colon cancer: impact of inheritance" *Annu Rev Med* 46(1995):371-379
72. Lynch HT, de la Chapelle A: Hereditary colorectal cancer. *N Engl J Med* 2003;348:919-932
73. Marra G, Boland CR, et al. HNPCC- the syndrome, the genes and historical perspectives. *J Natl Cancer Inst* 1995;87:1114-1125
74. Levin MR, Fenton H: Colorectal cancer with invasion restricted to the lamina propria –Intramucosal carcinoma – a follow-up study of 15 cases. *Am J Surg Pathol* 2007;31:1882-1886
75. Dukes CE: Histologic grading of colorectal cancer. *Proc R Soc Med* 1937;30:371-376
76. Greenson JK, Morenov, et al. Pathological predictors MicroSatellite Instability in colorectal cancers. *Am J Surg Pathol* 2009, 22:126-133
77. Connelley JH, Cleary KR, et al. Mucinous carcinoma of colon and rectum. An analysis of 62 stage B and stage C lesions. *Arch Pathol Lab Med* 1991;115:1022-1025

78. Kazama Y, Watanab T, et al. Mucinous carcinoma of the colon and rectum show higher rates of MicroSatellite Instability and lower rates of chromosomal instability, *Cancer* 2005;10:2023-2029
79. Symonds DA, Vickery Jr AL: Mucinous carcinoma of the colon and rectum. *Cancer*1976;37:1891-1900
80. Morson BC: Factors influencing prognosis of mucinous carcinoma of the colon and rectum. *Proc R Soc Med*, 1966;59:607
81. Path ET, Oh HK, et al.prognostic factors in mucinous carcinoma of the colorectum. *Clin Cancer Res.*2006;12:5403-5410
82. Almaro VA:Primary signet-ring cell carcinoma of the colon. *Cancer* 1983;52:1453-1457
83. Counsell PB, Dukes CE: The association of chronic Ulcerative colitis and carcinoma of the colon and rectum. *Br J Surg* 1952;39:485-495
84. Hara A, Hotta K: Colonic mucin-carbohydrate components in colorectal tumors and their possible relationship to MUC-2 immunoreactivity. *Pathol Reg Pract.* 2000;196:159-166
85. Giaccherio A,Aste H , et al: Primary signet-ring cell carcinoma of the large bowel. Report of cases. *Cancer* 1985;56:2723-2726
86. Kende AI, Carr NJ, et al. Expression of CK 7 and CK 20 in colorectal carcinoma. *Histopathology* 2003;42:137-140
87. Jessurun J, Manivel JC: Medullary adenocarcinoma of the colon:Clinicopathological study of 11 cases. *Hum Pathol* 1999;30:843-848



88. Lanza G, Gafa R, Medullary type poorly differentiated adenocarcinoma of the colon characterised by MicroSatellite Instability and improved survival J Clin Oncol1999;17:2429-2438
89. Crissman JD: Adenosquamous and squamous cell carcinoma of the colon. Am J Surg Pathol 1978;2:47-54
90. Chevinsky AH, Hoover Jr HC: Adenosquamous carcinoma of the colon presenting with hypercalcemia. Cancer 1987;60:1111-1116
91. Allen DC, Pyper PC, et al. Large bowel mucosal dysplasia and carcinoma in ulcerative colitis. J Clin Pathol1985;38:30-43
92. Butt JH, Morson BC, et al. Macroscopic lesions, dysplasia and carcinoma complicating ulcerative colitis. Dig Dis Sci 1983;28:18-26
93. Horne BD, Mc Culloch CF: Squamous cell carcinoma of the caecum. A case report. Cancer 1978;42:1879-1882
94. Hickey WF, Corson JM, Squamous cell carcinoma of the colon. A case report. Cancer 1981;47:602-609
95. Kong CS, Welton MC, et al. Role of HPV in squamous cell metaplasia- dysplasia-carcinoma of the rectum. Am J Surg Pathol2007;31:919-925
96. Schwartz MR, Shen SS: Colorectal adenocarcinoma with Micropapillary pattern associated with lymph node metastasis. Mod Pathol 2007;20:729-733

97. Kim MJ, Kim JS, et al. Invasive colorectal micropapillary carcinoma: an aggressive variant of adenocarcinoma. *Human Pathol* 2006;37:809-815
98. Bernick PE, Klimstra DS, et al. Neuroendocrine carcinoma of colon and rectum. *Dis Colon Rectum* 2004;47:163-169
99. Makinen MJ: Colorectal serrated adenocarcinoma. *H Pathol* 2007; 50: 131-150
100. Serrated polyps and colorectal carcinoma: new pathway to malignancy *Annu Rev Pathol* 2009;4 :343-364
101. Shimoda T, Ikegami M, et al. Early colorectal carcinoma with special reference to its development de novo. *Cancer* 1989;64:1138-1146
102. Yantiss RK, Chen YT: Clinical, pathological and molecular features of early-onset colorectal carcinoma. *Am J Surg Pthol* 2009;33:572-582
103. Odone V, Caces J, et al; The natural history of colorectal cancer in adolescents. *Cancer* 1982;49:1716-1720
104. Hickey WF, Seiler MW: Ultrastructural markers of colonic adenocarcinoma. *Cancer* 1981;47:140-145
105. Mazziota RM, Powell A ,et al. CDX 2 immunostaining as a gastrointestinal marker. *Appl Immunohistochem Mol Morphol* 2005;13:55-60

106. Terraxiano L, Bundi M, et al: The homeobox intestinal differentiation factor CDX 2 is selectively expressed in gastrointestinal adenocarcinoma *Mod Pathol* 2004;17:1392-1399
107. Glenn F, Mc Sherry CK: Carcinoma of the distal large bowel -32 year review of 1026 cases. *Ann Surg* 1966;163: 838-849
108. Lockhart-Mummery HE, Ritchie JK, Hawley PR: The results of surgical treatment for carcinoma of the rectum at St. Mark's Hospital from 1948 to 1972. *Br J Surg* 1976; 63:673-677.
109. Patel SC, Tovee EB, Langer B: Twenty-five years of experience with radical surgical treatment of carcinoma of the extraperitoneal rectum. *Surgery* 1977; 82:460-465.
110. Griffin MP, Bergstralh EJ, Coffey RJ, Beart Jr RW, Melton III LJ: Predictors of survival after curative resection of carcinoma of the colon and rectum. *Cancer* 1987; 60:2318-2324.
111. Tominaga T, Sakabe J, et al. Prognostic factors for patients with colon or rectal carcinoma treated with resection only. Five year follow-up report. *Cancer* 1996;78:403-408
112. Russel AH, Tong D et al. Adenocarcinoma of the proximal colon. Sites of initial dissemination and patterns of recurrence following surgery alone. *Cancer* 1984;53:360-367
113. Harrison LE, Guillem JG, et al. Preoperative CEA predicts outcome in node negative colon cancer patients: a multivariate analysis of 572 patients. *JM Coll Surg* 1977;185:55-59

114. Lindmark G, Bergstrom R, et al. Prognostic significance of the microvascular count in colorectal cancer. J Clin Oncol 1996;14:461-466
115. Steinberg SM, Barwick KW, et al. Importance of tumor pathology and morphology in patients with surgically resected colon cancer 1986;58:1340-1345
116. Wolmark N, Cruz I, et al. Tumor size and regional lymph node metastasis in colorectal cancer. Cancer 1983;51:1315-1322
117. Dukes CE: The surgical pathology of the rectal cancer. J Clin Pathol 1949;2:95-98
118. Dukes CE: The surgical pathology of the rectal cancer. J Clin Pathol 1949;2:95-98
119. Steinberg EM, Brkin JS, et al. Prognostic indicators of colon and rectal tumors. Cancer 1986;57:1866-1879
120. Wolmark N, Wieand HS, et al. The prognostic significance of tumor location and bowel obstruction in Dukes B & Dukes C colorectal cancer. Ann Surg 1987;198:743-752
121. Welch JP, Donaldson GA: perforation of carcinoma of colon and rectum. Ann Surg 1974;180:734-740
122. Bauer KD, Bagwell CB, et al. Consensus review of clinical utility of DNA flow cytometry in colorectal cancer. Cytometry 1993;14:486-491
123. Spratt Jr Js, Spjut HJ: Prevalence and prognosis of individual clinical and pathological variables in colorectal cancer. Cancer 1967;20:1976-1985

124. Suzuki A, Yasuda Y: Evaluation of tumor budding predicts local and distant metastasis in colorectal cancer. *Am J Surg Pathol* 2009;33:1601-1607
125. Prall F: Tumor budding in colorectal cancer. *Histopathology* 2007;50:151-162
126. Wang LM, Kevans D , et al. Tumor budding is a strong and reproducible prognostic marker in T3N0 colorectal cancer. *Am J Surg Pathol* 2009;33:134-141
127. Abdulkader M, Abdulla K,et al. Routine elastic staining assists detection of vascular invasion in colorectal cancer. *Histopathology* 2006;49:487-492
128. Bellis D, Marci v, et al. Light microscopic and immunohistochemical evaluation of vascular invasion in colorectal cancer. *Pathol Res Peact* 1993;189:443-447
129. Wong JH , Tom P, et al: number of nodes examined and staging accuracy in colorectal cancer. *J Clin Oncol* 1999;17:2896-2900
130. Gunn J, Yun K ,et al. Detection of micrometastasis in colorectal cancer patients by RT-PCR. *Lab Invest* 1996;75:611-616
131. Andreola S, Leo E, et al. Adenocarcinoma of the colon and rectum, metastasis in lymph nodes less than 5mm and occult micrometastasis. *Ann Surg Oncol* 2001;8:413-417
132. Graham DM,Appelman HD: Crohn's –like lymphoid reaction and colorectal cancer. A potential histologic prognosticator. *Mod Pathol* 1990;3:332-335

133. Horny H-P, Horst H-A: Lymphoreticular infiltrates in adenocarcinoma of large intestine. *Pathol Res Pract* 1987;182:222-227
134. Harrison JC, Dean PJ. Pathological prognostic indicators in rectal cancer. *Hum Pathol* 1994;25:498-505
135. Bearhs OH,: Staging of cancer of the colon and rectum. *Cancer* 1992;70:1393-1396
136. Puppa G, Maisonneuve P, Sonzogni A, Masullo M, Capelli P, Chilosi M, Menestrina F, Viale G, Pelosi G: Pathological assessment of pericolonic tumor deposits in advanced colonic carcinoma: relevance to prognosis and tumor staging. *Mod Pathol* 2007; 20:843-855.
137. Adam IJ, Mohamdee MO, et al: Role of circumferential margin involvement in the local recurrence of rectal carcinoma. *Lancet* 1994;344:707-711
138. Griffin MP, Coffin RJ, et al. Predictors of survival after curative resection carcinoma of the colon and rectum. *Cancer* 1987;60:2318-2324
139. Hermanek P, Altendorf A: Classification of colorectal cancer with regional lymphatic metastasis. *Pathol Res Pract* 1981;173:1-11
140. Inada K, Azuma S: Development of liver metastasis in colorectal cancer. *Acta Pathol Jpn* 1991;41:2240-2245
141. Cady b, Stone MD: The role of surgical resection of liver metastasis in colorectal cancer. *Semin Oncol* 1991;18:399-406

142. Adam IJ, Mohamdee MO, et al: Role of circumferential margin involvement in the local recurrence of rectal carcinoma. *Lancet* 1994;344:707-711
143. Compton CC:Colorectal carcinoma: diagnostic,prognostic and molecular features. *Mod Pathol* 2003;16:376-388
144. Grem JL: Current treatment approaches in colorectal cancer. *Semin Oncol* 1991;18:17-2
145. Coons AH,Creech HJ, et al. Immunological properties of an antibody containing a fluorescent group. *Proc Soc Exp Biol Med* 1941;47:200
146. Taylor CR, Burns J. The demonstration of plasma cells and other immunoglobulin containing cells in formalin fixed paraffin embedded tissues using peroxidise labelled antibody. *J Clin Pathol.* 1974;27:14
147. Brace ME ,Van Roy FM,Mareel MM .The E – cadherin /catenin complex in invasion and metastasis.*Cur Top Microbial Immunol* 1996;213(pt 1) 123-61
148. Ozawa M ,Baribault H,Kemler R. The cytoplasmic domain of the cell adhesion of the cell adhesion molecule uvomorulin associates with three independent proteins structurally related in different species.*EMBO J* 1989;8:1711-7
149. Willert K Nusse R *Curr Opin Genet Dev* 1998;8:95 -102.
150. Antibody certification.On file at DakoCytomation Corporation

151. Chu KC, Taeone RE, et al. Colorectal cancer trends by race and anatomic subsites. Arch Fam Med 2005;4:849-856
152. S. El-Gendi, A. Al-Gendi, et al. Clinicopathological correlation in colorectal carcinoma: association with VEGF expression Journal of the Egyptian National Cancer Institute (2011) 23, 1–9.
153. Dr N. Scott, P. Jackson, T. Al-Jaberi, M. F. Dixon, P. Quirke and P. J. Finan Total mesorectal excision and local recurrence: A study of tumour spread in the mesorectum distal to rectal cancer British Journal of Surgery Volume 82, Issue 8, pages 1031–1033, August 1995.
154. Amani Kazem , Khaled El Sayed , Yasser El Kerm Prognostic significance of expression of VEGF in colorectal carcinoma. Alexandria Journal of Medicine (2013) <http://dx.doi.org/10.1016/j.ajme.2013.05.007>
155. M.Kobayashi et al Nuclear translocation of beta – catenin in colorectal cancer. British Journal Of Cancer (2000) 82(10)



# **ANNEXURE I**

## **PROFORMA**

**Case number : Name :**

**HPE number : Age:**

**IP number : Sex :**

**Clinical features :**

**Clinical diagnosis :**

**Previous HPE report:**

**Nature of specimen :**

**Tumour site :**

**MICROSCOPY:**

**Histological grade :**

**IMMUNOHISTOCHEMISTRY**

**Beta catenin scoring.**

# **ANNEXURE II**

## **WHO CLASSIFICATION OF TUMORS COLON AND RECTUM**

### **Epithelial tumors :**

#### **Premalignant lesions**

- **Adenoma**
- **Tubular**
- **Villous**
- **Tubulovillous**
- **Dysplasia – low grade**
- **Dysplasia – high grade**

#### **Serrated lesions**

- **Hyperplastic polyp**
- **Sessile serrated adenoma / polyp**
- **Traditional serrated adenoma**

#### **Hamartomas**

- **Cowden associated polyp**
- **Juvenile polyp**
- **Peutz – Jeghers polyp**

#### **Carcinomas**

- **Adenocarcinoma**
  1. **Cribriform comedo type adenocarcinoma**
  2. **Medullary adenocarcinoma**

- 3. Micropapillary carcinoma**
- 4. Mucinous adenocarcinoma**
- 5. Serrated adenocarcinoma**
- 6. Signet ring cell carcinoma**

- **Adenosquamous carcinoma**
- **Spindle cell carcinoma**
- **Squamous cell carcinoma**
- **Undifferentiated carcinoma**

#### **Neuroendocrine neoplasms**

- **Neuroendocrine tumor (NET)**

**NET G1 (CARCINOID)**

**NET G2**

- **Neuroendocrine carcinoma**

#### **Large cell NEC**

#### **Small cell NEC**

- **Mixed adenoneuroendocrine carcinoma**
- **EC cell ,serotonin producing NET**
- **L cell, Glucagon – like pepite producing NET**

### **Mesenchymal tumors :**

- **Leiomyoma**
- **Lipoma**
- **Angiosarcoma**
- **Gastrointestinal stromal tumor**
- **Kaposi sarcoma**
- **Leiomyosarcoma**

### **Lymphomas**

### **Secondary tumors**

## ANNEXURE III

### American Joint Committee on Cancer (AJCC) TNM Classification of colorectal carcinoma

#### Tumor

- ☐ Tis in situ dysplasia or intramucosal carcinoma
- ☐ T1 tumor invades submucosa
- ☐ T2 tumor invades but not through muscularis propria
- ☐ T3 tumor invades through muscularis propria
- ☐ T3a invasion less than 0.1 cm beyond muscularis propria
- ☐ T3b invasion 0.1 to 0.5cm beyond muscularis propria
- ☐ T3c invasion 0.5 to 1.5 cm beyond muscularis propria
- ☐ T3d invasion more than 1.5 cm beyond muscularis propria
- ☐ T4 tumor penetrates visceral peritoneum or invades adjacent organs
- ☐ T4a Penetration into visceral peritoneum
- ☐ T4b invasion in to other organs or structures
- ☐ Regional lymph nodes
- ☐ Nx lymph node cannot be assessed
- ☐ N0 no regional lymph node metastasis
- ☐ N1 metastasis in one to three regional lymph nodes
- ☐ N1a metastasis in one regional lymphnode
- ☐ N1b metastasis in one two or three regional lymph nodes
- ☐ N1c tumor deposits in the subserosa ,mesentry, or non peritonealised
  - Pericolic or perirectal tissue without regional nodal metastasis
- ☐ N2 metastasis in four or more regional lymphnodes
- ☐ N2a metastasis in four to six regional lymphnodes
- ☐ N2b metastasis in seven or more regional lymph nodes
- ☐ Distant metastasis
- ☐ Mx distant metastasis cannot be assessed
- ☐ M0 no distant metastasis
- ☐ M1 distant metastasis
- ☐ M1a metastasis confined to one organ or site
- ☐ M1b metastasis in more than one organ / site or the peritoneum

### Colorectal carcinoma staging

Stage	T	N	M
I	T1,T2	N0	M0
IIA	T3	N0	M0
IIB	T4a	N0	M0
IIC	T4b	N0	M0
IIIA	T1-T2	N1/N1c	M0
	T1	N2a	M0
III B	T3, T4a	N2a	M0
	T2, T3	N2a	M0
	T1,T2	N2b	M0
IIIC	T4a	N2a	M0
	T3,T4a	N2b	M0
	T4b	N1,N2	M0
IVA	Any T	Any N	M1a
IV B	Any T	Any N	M1b

## **KEY TO MASTER CHART**

### **SEX**

1-MALE

2-FEMALE

### **P/D-PROCEDURE DONE**

1- RIGHT HEMICOLECTOMY

2- LEFT HEMICOLECTOMY

3- ABDOMINOPERINEAL RESECTION

4- ANTERIOR RESECTION

5- SIGMOID COLON RESECTION

### **LOCATION**

1-RIGHT

2-LEFT

### **GROSS APPEARANCE**

1-ULCEROPROLIFERATIVE

2-ULCERATIVE

3-ULCERONODULAR

4-CIRCUMFERENTIAL

5-STRICTURE

6-POLYPOIDAL

## **HPE-HISTOPATHOLOGICAL EXAMINATION**

1-INFILTRATING ADENOCARCINOMA

2-INFILTRATING ADENOCARCINOMA WITH  
MUCINOUS DIFFERENTIATION

3-MUCINOUS CARCINOMA

## **GRADE**

0 -ADENOMA

1-WELLDIFFERENTIATED

2-MODERATELYDIFFERENTIATED

3-POORLYDIFFERENTIATED

## **LN METS-LYMPH NODE INVOLVEMENT**

P -PRESENT

N-NEGATIVE

## **LVI-LYMPHATIC INVASION**

P -PRESENT

N-NEGATIVE

## **LCI-LYMPHOCYTIC INFILTRATION**

P -PRESENT

N-NEGATIVE



## **STAGING**

1-STAGE 0

2-STAGE I

3-STAGE IIA

4- STAGE IIB

5- STAGE IIC

6- STAGE IIIA

7-STAGE IIIB

8-STAGE IIIC

9-STAGE IVA

10.STAGE IVB

## **IHC SCORE**

0- NEGATIVE

1- 1+ INCOMPLETE WEAK MEMBRANE POSTIVE

2- 2+ COMPLETE WEAK MEMBRANE POSITIVE

3- 3+COMPLETE INTENSE POSITIVE

M – MEMBRANOUS EXPRESSION

C- CYTOPLASMIC EXPRESSION

N – NUCLEAR EXPRESSION

# **MASTER CHART**

s.no	HPE .no	Age	Sex	Location	Size (cm)	P/D	Gross	HPE	Grade	Stage	LN METS	LCI	LVI	B-catenin in adenoma	$\beta$ -catenin in carcinoma
1	334/15	53	m	2	6*5*5	2	1	1	1	IIIa	N	N	N	-	M-2+ C-2+ N-neg
2	933/15	23	f	2	2*2*2	2	1	1	3	IIIb	P	N	P	-	M-2+ C-2+ N -neg
3	976/15	35	m	1	5*2*2	1	6	1	2	IIIb	P	N	P	-	M-2+ C-2+ N-neg
4	1149/15	30	m	2	2*2*2	5	5	1	1	IIIb	P	P	P	-	M-2+ C-2+ N-neg
5	1182/15	79	m	2	4*3*2	4	1	1	2	IIIa	N	N	N	-	M-2+ C-2+ N-neg
6	1453/15	66	m	1	7*6*5	1	1	3	1	IIIa	N	N	N	-	M-2+ C-2+ N-neg

s.no	HPE .no	Age	Sex	Location	Size (cm)	P/D	Gross	HPE	Grade	Stage	LN METS	LCI	LVI	B-catenin in adenoma	$\beta$ -catenin in carcinoma
7	1533/15	51	f	1	6*6*5	1	1	2	1	IIIa	N	N	N	-	M-2+  C-2+  N-neg
8	1823/15	46	m	1	2*2*2	1	6	0	0	0	N	N	N	M-1+  C-1+  N-neg	
9	2206/15	22	m	1	5*3*2	1	2	3	1	IIIa	N	N	N		M-2+  C-2+  N-neg
10	2403/15	45	f	2	7*4*4	5	1	1	1	IIa	N	N	N		M-1+  C-1+  N-neg
11	2500/15	35	m	1	4*2*2	1	1	1	2	IIIa	N	N	N		M-2+  C-1+  N-neg
12	2596/15	60	f	1	3*3*3	1	3	1	3	IIIa	N	N	N		M-2+

s.no	HPE .no	Age	Sex	Location	Size (cm)	P/D	Gross	HPE	Grade	Stage	LN METS	LCI	LVI	B-catenin in adenoma	$\beta$ -catenin in carcinoma
															C-1+ N-neg
13	70/16	51	m	1	4*2*1	1	1	1	2	IIIb	P	N	P		M-3+ C-2+ N-neg
14	370/16	75	m	2	6*6*3	2	3	1	1	IIIb	N	N	N		M-3+ C-2+ N-neg
15	492/16	61	m	2	4*3*3	2	1	1	2	IIIb	p	p	p		M-3+ C-3+ N-neg
16	545/16	67	f	2	4*4*3	2	4	0	0	0	N	N	N	M-1+ C-1+ N-neg	
17	624/16	25	f	2	4*3*2	2	1	1	1	IIIa	P	N	P		M-2+ C-1+ N-neg

s.no	HPE .no	Age	Sex	Location	Size (cm)	P/D	Gross	HPE	Grade	Stage	LN METS	LCI	LVI	B-catenin in adenoma	$\beta$ -catenin in carcinoma
18	671/16	45	m	1	6*5*5	1	1	3	1	IIIb	P	N	P		M-3+ C-3+ N-+
19	1470/16	52	f	2	2*2*2	2	1	1	2	IIIa	N	N	P		M-2+ C-1+ N-neg
20	2110/16	40	f	2	4*3*2	2	2	3	1	IIIb	p	p	p		M-2+ C-2+ N-neg
21	2714/16	50	f	1	4*3*3	1	6	1	1	IIf	P	N	P		M-2+ C-2+ N-neg
22	2778/16	50	f	1	3*3*3	1	1	1	2	IIIb	P	N	P		M-3+ C-3+ N-+
23	105/17	73	f	2	4*3*3	2	1	0	0	0	N	N	N	M-1+ C-1+	

s.no	HPE .no	Age	Sex	Location	Size (cm)	P/D	Gross	HPE	Grade	Stage	LN METS	LCI	LVI	B-catenin in adenoma	$\beta$ -catenin in carcinoma
														N-neg	
24	116/17	75	m	2	4*2*2	2	1	1	2	IIa	N	N	N		M-1+  C-0+  N-neg
25	185/17	72	m	2	5*5*3	2	4	0	0	0	N	N	N	M-1+  C-1+  N-neg	
26	201/17	33	m	2	10*6*4	2	3	3	2	IIIa	N	N	N		M-2+  C-1+  N-neg
27	274/17	58	f	1	4*2*2	1	1	1	1	IIa	N	N	N		M-2+  C-2+  N-neg
28	318/17	18	m	2	7*4*2	2	1	1	1	IIa	N	N	N		M-2+  C-2+  N-neg
29	817/17	48	m	2	8*4*4	2	2	1	1	IIb	N	N	N		M-2+  C-2+

s.no	HPE .no	Age	Sex	Location	Size (cm)	P/D	Gross	HPE	Grade	Stage	LN METS	LCI	LVI	B-catenin in adenoma	$\beta$ -catenin in carcinoma
															N-neg
30	973/17	42	f	2	4*3*3	2	1	0	0	0	N	N	N	M-2+  C-2+  N-neg	
31	1296/17	76	m	2	5*4*4	2	1	1	1	IIIb	P	N	N		M-3+  C-3+  N-neg
32	1339/17	52	m	2	4*3*3	2	1	1	1	IIa	N	N	N		M-2+  C-1+  N-neg
33	1672/17	42	f	2	7*5*5	2	1	1	1	IIa	N	N	N		M-2+  C-1+  N-neg
34	1742/17	78	m	2	3*2*2	2	1	1	1	IIb	N	N	N		M-2+  C-1+  N-neg



s.no	HPE .no	Age	Sex	Location	Size (cm)	P/D	Gross	HPE	Grade	Stage	LN METS	LCI	LVI	B-catenin in adenoma	$\beta$ -catenin in carcinoma
35	1750/17	55	f	2	6*5*5	2	1	1	1	IIIa	N	N	N		M-2+  C-1+  N-neg
36	2056/17	40	m	1	3*2*2	1	4	1	1	IIIa	N	N	N		M-3+  C-2+  N-neg
37	2216/17	40	f	1	12*11*10	1	1	1	1	IIIb	P	N	P		M-3+  C-3+  N-+
38	2344/17	80	F	2	4*3*3	2	1	0	0	0	N	N	N	M-1+  C-1+  N-neg	
39	2632/17	55	F	2	6*4*4	2	1	0	0	0	N	N	N	M-1+  C-1+  N-neg	
40	2915/17	59	M	2	6*3*3	2	1	1	1	IIIa	P	N	P		M-2+  C-2+  N-neg

s.no	HPE .no	Age	Sex	Location	Size (cm)	P/D	Gross	HPE	Grade	Stage	LN METS	LCI	LVI	B-catenin in adenoma	$\beta$ -catenin in carcinoma
41	49/18	53	m	1	3.5*3*2	1	1	1	1	IIIa	N	N	N		M-2+  C-1+  N-neg
42	144/18	38	f	2	7*4*4	2	2	1	1	IIIa	N	N	N		M-2+  C-1+  N- neg
43	356/18	23	f	2	1*1*1	2	2	1	1	IIa	N	N	N		M-2+  C-1+  N-neg
44	458/18	60	f	1	5*5*2	1	1	0	0	0	N	N	N	M-1+  C-2+  N-neg	
45	826/18	42	f	1	6*5*5	1	1	0	0	0	N	N	N	M-2+  C-2+  N-neg	
46	1480/18	33	m	2	6*1.5*1	2	1	1	1	IIIa	N	N	N		M-3+

s.no	HPE .no	Age	Sex	Location	Size (cm)	P/D	Gross	HPE	Grade	Stage	LN METS	LCI	LVI	B-catenin in adenoma	$\beta$ -catenin in carcinoma
															C-2+ N-neg
47	1628/18	58	M	1	5*3*3	1	1	1	1	IIIa	P	N	P		M-3+ C-3+ N-+
48	1256/18	60	f	2	3*3*3	2	1	0	0	0	N	N	N	M-1+ C-2+ N-neg	
49	1360/18	55	f	2	3*2*1	2	1	1	2	IIa	N	N	N		M-2+ C-1+ N-neg
50	1480/18	70	m	2	4*3*3	2	1	1	2	IIIa	N	N	N		M-2+ C-1+ N-neg